

17.e.17.

My production

Feb 1922

Agenda refers to works quoted  
= in this book







My Swainson

17.e.17.

PRACTICAL

AND

SURGICAL ANATOMY.

BY

W. J. ERASMUS WILSON,

LECTURER ON PRACTICAL AND SURGICAL ANATOMY AND  
PHYSIOLOGY.

---

ILLUSTRATED WITH FIFTY ENGRAVINGS ON WOOD  
BY BAGG.

---

LONDON:

PRINTED FOR  
LONGMAN, ORME, BROWN, GREEN, & LONGMANS,  
PATERNOSTER-ROW.

1838.

72044  
TOMMIS



LONDON:  
Printed by A. SPOTTISWOODE,  
New-Street-Square.

TO  
JONES QUAIN, M.D.

THIS WORK

IS INSCRIBED

BY

HIS SINCERE AND GRATEFUL FRIEND,

THE AUTHOR.



## P R E F A C E.

---

IF it be true that, to know the wants and exact position of a people, the legislator should mingle in their pursuits and occupations; it is equally true, that to appreciate thoroughly the obstacles and difficulties with which the Student in Anatomy has to contend, and to clearly understand his wants, the teacher should participate in his labours.

The experience of seven years, engaged in the active duties of the Practical Teacher in the dissecting room, in constant association with his fellow students in the field of nature, has convinced the Author, that much might still be effected towards facilitating the studies of the learner, and promoting his advancement in our beautiful Science.

Impressed with this feeling, and actuated by the hope of assisting in so desirable an object, the Author has designed the present work;—he has endeavoured to interest the student's mind in the admirable mechanism of the animal frame; while, by a simple, succinct, and clear description, he would shorten his labours in the acquirement of individual fragments;—he has also attempted to combine with the mecha-



nical operations of the Anatomist, the practical views and reflections of the Surgeon.

The plan which he has pursued in the arrangement of the chapters, and in the description of the various regions, is that which seems to the Author the best calculated to assist the student in the dissection of the body. He has commenced with the Lower extremity; which from the size and bold development of its component structures is usually selected for the "coup d'essai" of the young dissector. The student is first instructed in what manner to make his incisions and reflect the different layers; — the anatomy of each layer and of each organ is described as he approaches it; and tables and plans are continually introduced to enable him to embrace at a single glance the chief features of the different regions.

The obscurity in which many parts of anatomy have been and are still involved, has led to a general indecision of description among anatomical writers which is highly injurious to the student, as tending to excite doubt and uncertainty in his mind, which it is most difficult and often impossible to entirely remove. To obviate as much as possible this difficulty, the Author has carefully selected the most frequently occurring phenomena as a standard, and has steadfastly adhered to that standard throughout the work; with the feeling that, if a subject be once well known, the occasional peculiarities and varieties may be easily attained. Acting upon this impression, he has adopted a severity and terseness of description that might not be warranted by other circumstances.

For the correctness of the anatomical descriptions, the author pledges himself, and claims the entire confidence of the student;—they have not been copied from the works of his predecessors, but have been penned from the great book of Nature.

Another object which the Author has kept in view, is, to place before the student the recent improvements that have been made in anatomical Science by modern and contemporary discoverers;—for these he has consulted the works of Sir Astley Cooper, Dr. Grant, Kiernan, Swan, Guthrie, Stanley, Solly, Arnold, Horner, King, Hilton, Cocks, &c.

The Author has a pleasing duty to perform in the public expression of his thanks to Mr. Liston, who kindly revised the surgical notices contained in the work; to Mr. Kiernan, for facilities in the examination of his researches on the Liver; to Sir Astley Cooper, for the liberal display of his beautiful preparations of hernia, of the testis and of the thymus gland; to Mr. Guthrie, for a view of his preparations illustrating the deep perineal fascia, and compressor urethræ muscle; to Mr. Dalrymple, for the demonstration of his investigations upon the anatomy of the eye; and to Dr. Grant, for his friendly instruction on every point relating to comparative anatomy.

The illustrations are principally derived from the class diagrams of the Author, and from designs made expressly for the work;—for the accuracy of delineation and delicacy of engraving, he is indebted to the skill of the eminent anatomical artists, the Messrs. Bagg.

In conclusion, the Author would remind the medical students that it is to them, — to the young and rising men of our profession, — that the Science of Anatomy looks for improvement and perfection. The field is open even to the humblest labourer, and assiduity and industry will assuredly be rewarded by discovery and distinction.

# CONTENTS.

---

## INTRODUCTION.

	PAGE
General composition of the body - - -	1
Nature of dissection - - -	ib.
Nature of a surgical operation - - -	2
Integument ; cuticle — rete mucosum — cutis - - -	ib.
Superficial fascia - - -	3
Deep fascia - - -	ib.
Muscles - - -	4
Vessels ; — Arteries — Veins - - -	ib.
Lymphatics — Nerves — Bones - - -	5
Ligaments ; — Joints - - -	6

## CHAPTER I.

### LOWER EXTREMITY.

Surgical observations - - -	7
Anterior femoral region - - -	11
Superficial fascia - - -	ib.
Superficial vessels and nerves - - -	12
Deep fascia ; — fascia lata - - -	13
Saphenous opening - - -	ib.
Cribriform fascia - - -	14
Muscles — Anterior group - - -	15
Internal group - - -	17
Femoral artery, - - -	19
Operation — Relations - - -	20
Branches - - -	21
Profunda artery - - -	ib.
Relations — Branches - - -	22
Obturator artery - - -	24
Veins - - -	ib.
Nerves - - -	ib.
Crural nerve - - -	25
Obturator nerve - - -	26
Femoral hernia - - -	ib.
Coverings — Operation - - -	30

	PAGE
Gluteal region - - - - -	31
Muscles - - - - -	32
Arteries - - - - -	35
Nerves - - - - -	37
Posterior femoral region - - - - -	38
Muscles - - - - -	ib.
Arteries - - - - -	39
Nerves - - - - -	40
Popliteal region - - - - -	ib.
Popliteal artery - - - - -	42
Operation - - - - -	ib.
Relations - - - - -	ib.
Branches - - - - -	43
Popliteal nerve - - - - -	44
Anterior tibial region - - - - -	ib.
Superficial anatomy - - - - -	ib.
Muscles - - - - -	46
Anterior tibial artery - - - - -	47
Relations — Operations - - - - -	48
Branches - - - - -	49
Anterior tibial nerve - - - - -	ib.
Dorsal region of the foot - - - - -	ib.
Muscles - - - - -	ib.
Dorsalis pedis artery - - - - -	50
Operation — Branches - - - - -	51
Nerves - - - - -	ib.
Fibular region - - - - -	52
Muscles - - - - -	ib.
Nerves - - - - -	53
Posterior tibial region - - - - -	54
Superficial anatomy - - - - -	ib.
Muscles — Superficial group - - - - -	55
Deep group - - - - -	56
Posterior tibial artery - - - - -	57
Operations — Branches - - - - -	58
Peroneal artery - - - - -	ib.
Operation — Branches - - - - -	59
Sole of the foot - - - - -	ib.
Plantar fascia - - - - -	ib.
Muscles - - - - -	60
Arteries - - - - -	62
Nerves - - - - -	63
Plantar interossei muscles - - - - -	64
Analysis of the arrangement and action of the muscles of the lower extremity - - - - -	ib.

## CHAPTER II.

## UPPER EXTREMITY.

General principles in the disposition of the Bones - - - - -	67
Muscles - - - - -	68



CONTENTS.

xi

	PAGE
Arteries - - - - -	70
Veins — Lymphatics - - - - -	72
Nerves - - - - -	ib.
Anterior thoracic region - - - - -	73
Muscles - - - - -	ib.
Lateral thoracic region - - - - -	75
Muscles - - - - -	ib.
Subscapular region - - - - -	76
Acromial region - - - - -	ib.
Bend of the elbow - - - - -	ib.
Nerves - - - - -	77
Veins - - - - -	78
Accidents from Bleeding - - - - -	79
False aneurism - - - - -	80
Aneurismal varix - - - - -	ib.
Varicose aneurism - - - - -	ib.
Anterior brachial region - - - - -	81
Muscles - - - - -	ib.
Posterior thoracic region — First layer - - - - -	ib.
Second layer - - - - -	83
Posterior scapular region - - - - -	ib.
Muscles - - - - -	ib.
Posterior brachial region - - - - -	84
Triceps muscle - - - - -	ib.
Axilla - - - - -	86
Axillary artery - - - - -	87
Relations — Operation - - - - -	ib.
Branches - - - - -	88
Brachial artery - - - - -	89
Relations - - - - -	ib.
Branches - - - - -	90
Axillary plexus of nerves - - - - -	ib.
Fore-arm — anterior region - - - - -	93
Muscles — Superficial group - - - - -	94
Deep group - - - - -	95
Radial artery - - - - -	96
Relations — Operations - - - - -	97
Branches - - - - -	ib.
Ulnar artery - - - - -	98
Relations — Operations - - - - -	99
Branches - - - - -	100
Median nerve - - - - -	101
Ulnar nerve - - - - -	102
Musculo-spiral nerve - - - - -	103
Fore-arm — posterior region - - - - -	104
Muscles — Superficial layer - - - - -	105
Deep layer - - - - -	107
Palmar region - - - - -	109
Muscles — Radial group - - - - -	ib.
Ulnar group - - - - -	ib.
Palmar group - - - - -	110

## CHAPTER III.

## THORAX.

	PAGE
Thorax — Boundaries	113
Muscles	ib.
Thoracic fascia	114
Lungs	115
Pleura	116
Anterior mediastinum	117
Middle mediastinum	118
Pericardium	ib.
Heart	119
Circulation	ib.
Right auricle	ib.
Right ventricle	123
Left auricle	126
Left ventricle	ib.
Structure of the heart	127
Coronary arteries	128
Aorta — ascending — arch	129
Pulmonary artery	130
Superior vena cava	131
Pulmonary veins	ib.
Trachea — Bronchi	ib.
Posterior mediastinum	132
Relations — Branches	ib.
Vena azygos major	133
Vena azygos minor	134
Superior intercostal vein	ib.
Thoracic duct	ib.
Esophagus	135
Pneumogastric nerves	ib.
Sympathetic nerve	136
Splanchnic nerves	137
Cardiac ganglion and plexuses	ib.

## CHAPTER IV.

## REGION OF THE BACK.

Arrangement of muscles	139
Third layer	140
Fourth layer	ib.
Fifth layer	142
Sixth layer	143
Table of origins	144
Table of insertions	145
Actions of the muscles of the back	146

## CHAPTER V.

## HEAD AND NECK.

	PAGE
Muscles of the head — arrangement	148
Cranial group	149
Orbital group	150
Nasal group	151
Superior labial group	ib.
Inferior labial group	152
Auricular group	153
Maxillary group	ib.
Muscles of the neck	156
Arrangement into groups	157
Superficial fascia	158
Platysma myoides	ib.
Deep cervical fascia	159
Sterno-cleido-mastoid muscle	ib.
Muscles — groups	160
Depressors of the os hyoides and larynx	ib.
Elevators of the os hyoides	161
Muscles of the tongue	163
Parotid gland	164
Facial nerve	165
Branches	166
Communications	167
External jugular vein	168
Operations	169
Superficialis colli nerve	ib.
Auricularis magnus nerve	170
Occipitalis minor nerve	ib.
Triangles of the neck	171
Great anterior triangle	ib.
Great posterior triangle	ib.
Submaxillary triangle	ib.
Superior carotid triangle	172
Inferior carotid triangle	ib.
Suboccipital triangle	ib.
Subclavian triangle	ib.
Operations on the neck	ib.
Facial artery	ib.
Lingual artery	173
Common carotid artery	ib.
Innominate artery	174
Tracheotomy	ib.
Laryngotomy	175
Subclavian artery	ib.
COMMON CAROTID ARTERY	176
Relations	177

	PAGE
EXTERNAL CAROTID ARTERY - - - - -	177
Relations - - - - -	ib.
Branches - - - - -	178
Superior thyroid artery - - - - -	179
Lingual artery - - - - -	ib.
Facial artery - - - - -	181
Mastoid artery - - - - -	182
Posterior auricular artery - - - - -	ib.
Occipital artery - - - - -	ib.
Transversalis faciei artery - - - - -	188
Temporal artery - - - - -	ib.
Internal maxillary artery - - - - -	184
Ascending pharyngeal artery - - - - -	187
INTERNAL CAROTID ARTERY - - - - -	188
Relations - - - - -	ib.
Branches - - - - -	189
Internal jugular vein - - - - -	ib.
Anterior jugular vein - - - - -	190
SUBCLAVIAN ARTERY - - - - -	ib.
Relations - - - - -	191
Branches - - - - -	192
Vertebral artery - - - - -	ib.
Basilar artery - - - - -	193
Thyroid axis - - - - -	ib.
Inferior thyroid artery - - - - -	ib.
Supra-scapular artery - - - - -	194
Posterior scapular artery - - - - -	ib.
Superficialis cervicis artery - - - - -	ib.
Profunda cervicis artery - - - - -	ib.
Superior intercostal artery - - - - -	ib.
Internal mammary artery - - - - -	ib.
NERVES OF THE NECK - - - - -	196
Glosso-pharyngeal nerve - - - - -	197
Pneumogastric nerve - - - - -	198
Pharyngeal nerve - - - - -	199
Superior laryngeal nerve - - - - -	ib.
Recurrent laryngeal nerve - - - - -	200
Spinal accessory nerve - - - - -	201
Lingual nerve - - - - -	ib.
Sympathetic nerve - - - - -	202
Superior cervical ganglion - - - - -	ib.
Middle cervical ganglion - - - - -	203
Inferior cervical ganglion - - - - -	204
Cervical nerves - - - - -	ib.
Anterior cervical plexus - - - - -	ib.
Phrenic nerve - - - - -	205
Posterior cervical plexus - - - - -	206
ORBIT - - - - -	ib.
Tabular arrangement of structures - - - - -	208
Muscles of the orbit - - - - -	ib.

CONTENTS.

XV

	PAGE
Nerves — arrangement in cavernous sinus	210
Ophthalmic nerve	211
Fourth nerve	213
Third nerve	ib.
Sixth nerve	214
Ciliary ganglion	ib.
Ophthalmic artery	ib.
FIFTH PAIR OF NERVES	216
Superior maxillary nerve	217
Inferior maxillary nerve	218
Gustatory nerve	220
Inferior dental nerve	ib.
Auricular nerve	221
CRANIAL GANGLIA of the sympathetic	ib.
Otic ganglion	222
Spheno-palatine ganglion	ib.
Submaxillary ganglion	223
Naso-palatine ganglion	ib.
PHARYNX	224
Muscles of the pharynx	ib.
Openings into the pharynx	225
Soft palate	226
Fauces	227
Muscles of the soft palate	ib.
Prevertebral region	228
Muscles	ib.

CHAPTER VI.

BRAIN AND SPINAL CORD.

Dura mater	230
Glandulæ Pacchioni	231
Falx cerebri	ib.
Tentorium cerebelli	232
Falx cerebelli	ib.
Sinuses of the dura mater	233
Superior longitudinal sinus	ib.
Inferior longitudinal sinus	234
Straight sinus	ib.
Occipital sinus	ib.
Lateral sinuses	ib.
Torcular Herophili	ib.
Cavernous sinuses	ib.
Inferior petrosal sinus	235
Circular sinus	ib.
Superior petrosal sinus	ib.
Transverse sinus	ib.
Arteries of the dura mater	236
Nerves of the dura mater	ib.



	PAGE
Arachnoid membrane - - - - -	236
Sub-arachnoidean cellular tissue - - - - -	ib.
Sub-arachnoidean fluid - - - - -	ib.
Pia mater - - - - -	237
Arteries of the brain - - - - -	238
Circle of Willis - - - - -	239
Development of the cerebro-spinal axis in animals - - - - -	240
Development of the cerebro-spinal axis in man - - - - -	241
CEREBRUM - - - - -	242
Medullary and cortical substance - - - - -	243
Centrum ovale majus - - - - -	ib.
Corpus callosum - - - - -	244
Lateral ventricles - - - - -	245
Corpus striatum - - - - -	ib.
Tenia semicircularis - - - - -	246
Choroid plexus - - - - -	ib.
Corpus fimbriatum - - - - -	247
Middle cornu - - - - -	ib.
Hippocampus major - - - - -	248
Fascia dentata - - - - -	ib.
Fornix - - - - -	249
Velum interpositum - - - - -	250
Thalami optici - - - - -	251
Third ventricle - - - - -	ib.
Corpora quadrigemina - - - - -	252
Pineal gland - - - - -	ib.
Fourth ventricle - - - - -	ib.
Valve of Vieussens - - - - -	253
Calamus scriptorius - - - - -	ib.
Lining membrane of the ventricles - - - - -	254
CEREBELLUM - - - - -	ib.
Peduncles - - - - -	255
BASE OF THE BRAIN - - - - -	256
Tuber cinereum and infundibulum - - - - -	257
Corpora albicantia - - - - -	ib.
Crura cerebri - - - - -	258
Pons Varolii - - - - -	ib.
MEDULLA OBLONGATA - - - - -	ib.
Corpora pyramidalia - - - - -	ib.
Corpora olivaria - - - - -	259
Corpora restiformia - - - - -	ib.
Diverging fibres of the brain - - - - -	ib.
Arciform fibres - - - - -	260
Converging fibres - - - - -	261
Commissures - - - - -	ib.
CEREBRAL NERVES - - - - -	262
Olfactory - - - - -	263
Optic - - - - -	ib.
Auditory - - - - -	264
Motor tract - - - - -	265

	PAGE
Motores oculorum - - - - -	266
Abducentes - - - - -	ib.
Lingual - - - - -	ib.
Respiratory nerves of Bell - - - - -	ib.
Pathetici - - - - -	ib.
Facial nerve - - - - -	267
Glosso-pharyngeal nerve - - - - -	ib.
Pneumogastric nerve - - - - -	ib.
Spinal accessory nerve - - - - -	ib.
Trifacial nerve - - - - -	ib.
SPINAL CORD - - - - -	268
Membranes of the spinal cord - - - - -	ib.
Sub-arachnoidean fluid - - - - -	269
Membrana dentata - - - - -	ib.
Motor columns - - - - -	271
Sensitive columns - - - - -	272
Spinal nerves — Origins - - - - -	ib.
Arrangement - - - - -	273
Dorsi-spinal veins - - - - -	ib.
Meningo-rachidian veins - - - - -	ib.
Medulli-spinal veins - - - - -	274

## CHAPTER VII.

## ORGANS OF SENSE.

Nose - - - - -	275
Nasal fossæ - - - - -	277
Boundaries - - - - -	ib.
Meatuses - - - - -	278
Pituitary membrane - - - - -	ib.
Vessels of the nose - - - - -	ib.
Nerves of the nose - - - - -	279
Practical observations - - - - -	ib.
EYE - - - - -	280
Sclerotic coat - - - - -	281
Cornea - - - - -	282
Choroid coat - - - - -	283
Ciliary ligament - - - - -	284
Iris - - - - -	285
Ciliary processes - - - - -	ib.
Retina - - - - -	286
Zonula ciliaris - - - - -	287
Aqueous humour - - - - -	288
Chambers of the eye - - - - -	ib.
Vitreous humour - - - - -	289
Crystalline lens - - - - -	ib.
Canal of Petit - - - - -	ib.
Vessels of the eye-ball - - - - -	290
Nerves of the eye-ball - - - - -	ib.

	PAGE
Physiological observations	290
APPENDAGES OF THE EYE	291
Eyebrows	ib.
Eyelids	ib.
Meibomian glands	292
Eyelashes	ib.
Conjunctiva	293
Caruncula lachrymalis	ib.
Plica semilunaris	ib.
LACHRYMAL APPARATUS	ib.
Lachrymal gland	ib.
Puncta lachrymalia	294
Lachrymal sac	295
Nasal duct	ib.
EAR	ib.
Pinna	296
Muscles of the pinna	ib.
Meatus auditorius	297
Vessels and nerves of the pinna	ib.
Tympanum	ib.
Membrana tympani	ib.
Ossicula auditûs	298
Muscles of the tympanum	299
Openings in the tympanum	ib.
Eustachian tube	300
Vessels of the tympanum	302
Nerves of the tympanum	ib.
Labyrinth	303
Vestibule	ib.
Semicircular canals	ib.
Cochlea	305
Auditory nerve	ib.
Arteries of the labyrinth	306
TONGUE	ib.
Papillæ circumvallatæ	ib.
Papillæ conicæ and filiformes	307
Papillæ fungiformes	ib.
Vessels of the tongue	ib.
Nerves of the tongue	ib.
SKIN	308
Cutis	ib.
Corium	309
Papillary layer	ib.
Rete mucosum	310
Cuticle	ib.
Nails	311
Hairs	ib.
Sebaceous follicles	312
Perspiratory ducts	312
Pores	ib.

CONTENTS.

xix

	PAGE
LARYNX - - - - -	312
Thyroid cartilage - - - - -	313
Cricoid cartilage - - - - -	ib.
Arytenoid cartilage - - - - -	ib.
Epiglottis - - - - -	314
Ligaments of the larynx - - - - -	ib.
Chordæ vocales - - - - -	ib.
Muscles of the larynx - - - - -	315
Mucous membrane of the larynx - - - - -	317
Glottis - - - - -	ib.
Ventricle of the larynx - - - - -	ib.
Sacculus laryngis - - - - -	ib.
Glands of the larynx - - - - -	318
Vessels and nerves of the larynx - - - - -	ib.
TRACHEA - - - - -	319
THYROID GLAND - - - - -	320

CHAPTER VIII.

ABDOMEN.

Muscles of the abdomen - - - - -	321
Linea alba — surgery of the - - - - -	322
Linea semilunaris — surgery of the - - - - -	ib.
External oblique muscle - - - - -	323
Poupart's ligament - - - - -	ib.
Gimbernat's ligament - - - - -	ib.
External abdominal ring - - - - -	ib.
Internal oblique muscle - - - - -	325
Transversalis muscle - - - - -	327
Rectus muscle - - - - -	328
Sheath of the rectus - - - - -	ib.
Anatomy of Hernia - - - - -	329
Umbilical Hernia - - - - -	ib.
Ventral Hernia - - - - -	ib.
Inguinal Hernia - - - - -	ib.
Transversalis fascia - - - - -	330
Internal abdominal ring - - - - -	ib.
Spermatic canal - - - - -	ib.
Oblique inguinal Hernia - - - - -	331
Direct inguinal Hernia - - - - -	332
Seat of Stricture - - - - -	ib.
Congenital Hernia - - - - -	333
Encysted Hernia - - - - -	334
Vessels of the abdominal parietes - - - - -	ib.
Nerves of the abdominal parietes - - - - -	335
Cavity of the abdomen - - - - -	ib.
Regions of the abdomen - - - - -	ib.
Position of the viscera - - - - -	336

	PAGE
Peritoneum - - - - -	336
Lesser omentum - - - - -	338
Foramen of Winslow - - - - -	339
Great omentum - - - - -	ib.
Transverse meso-colon - - - - -	340
Mesentery - - - - -	ib.
Meso-rectum - - - - -	ib.
Appendices epiploicæ - - - - -	ib.
Gastro-splenic omentum - - - - -	ib.
VISCERA OF THE ABDOMEN - - - - -	ib.
Stomach - - - - -	341
Small intestine - - - - -	ib.
Duodenum - - - - -	ib.
Jejunum - - - - -	342
Ileum - - - - -	ib.
Large intestine - - - - -	ib.
Cæcum - - - - -	ib.
Colon - - - - -	ib.
Rectum - - - - -	343
Mucous membrane of the alimentary canal - - - - -	ib.
Structure of the mucous membrane - - - - -	ib.
Epithelium - - - - -	344
Papillary layer - - - - -	ib.
Villi - - - - -	ib.
Sub-mucous fibrous layer - - - - -	ib.
Follicles - - - - -	345
Solitary glands - - - - -	ib.
Aggregate glands, Peyer's - - - - -	ib.
Duodenal glands, Brunner's - - - - -	ib.
Gastric follicles - - - - -	ib.
Muscular coat of the alimentary canal - - - - -	ib.
Serous coat of the alimentary canal - - - - -	346
Vessels of the alimentary canal - - - - -	347
Nerves of the alimentary canal - - - - -	ib.
Superior mesenteric artery - - - - -	348
Superior mesenteric vein - - - - -	349
Lacteals — Mesenteric glands - - - - -	ib.
Superior mesenteric plexus - - - - -	ib.
Inferior mesenteric artery - - - - -	349
Cœliac axis - - - - -	350
Gastric artery - - - - -	ib.
Hepatic artery - - - - -	351
Splenic artery - - - - -	ib.
Ductus communis choledochus - - - - -	352
Liver - - - - -	ib.
Lobes - - - - -	353
Fissures - - - - -	ib.
Ligaments - - - - -	354
Vessels - - - - -	ib.
Vessels and nerves of the Liver - - - - -	355



	PAGE
Gall-bladder	355
Kiernan's researches, upon the structure and minute anatomy of the Liver	356
Lobules	ib.
Acini of Malpighi	357
Glisson's capsule	ib.
Portal vein	358
Hepatic duct	360
Hepatic artery	361
Hepatic veins	362
Nerves and Lymphatics	363
Summary	ib.
Physiological deductions	364
Pathological deductions	ib.
Spleen	365
Pancreas	366
Semilunar ganglia	367
Solar plexus	ib.
Sympathetic	ib.
Abdominal aorta	ib.
Relations	ib.
Branches	368
Phrenic arteries	ib.
Supra-renal arteries	ib.
Renal arteries	ib.
Spermatic arteries	ib.
Lumbar arteries	ib.
Sacra media	369
Inferior vena cava	ib.
Relations	ib.
Branches	ib.
Right spermatic vein	370
Renal veins	ib.
Kidneys	ib.
Ureters	371
Diaphragm	372
Openings	373
Posterior abdominal muscles	ib.
Lumbar plexus of nerves	375
Branches	ib.

## CHAPTER IX.

## PELVIS AND ORGANS OF GENERATION.

Bladder	377
Ligaments of the bladder	378
Coats of the bladder	380
Trigone vesicale	381

	PAGE
Uvula vesicæ - - - - -	381
Muscles of the ureters - - - - -	ib.
Urethra - - - - -	382
Prostatic portion - - - - -	ib.
Membranous portion - - - - -	ib.
Spongy portion - - - - -	383
Cowper's glands - - - - -	ib.
Prostate gland - - - - -	ib.
Vesiculæ seminales - - - - -	384
Vasa deferentia - - - - -	ib.
Ejaculatory duct - - - - -	ib.
Pelvic fascia - - - - -	385
Levator ani muscle - - - - -	ib.
Internal iliac artery - - - - -	386
Sacral plexus of nerves - - - - -	387
Penis - - - - -	388
Corpora cavernosa - - - - -	ib.
Corpus spongiosum - - - - -	389
Scrotum - - - - -	390
Testicle - - - - -	ib.
Tunica vaginalis - - - - -	391
Tunica albuginea - - - - -	ib.
Tunica vasculosa - - - - -	392
Epididymis - - - - -	ib.
Vas deferens - - - - -	394
Spermatic cord - - - - -	ib.
Surgery of the testicle and cord - - - - -	ib.
<i>Female pelvis and organs of generation</i> - - - - -	395
Bladder - - - - -	ib.
Female urethra - - - - -	396
Mons Veneris - - - - -	ib.
Labia majora - - - - -	ib.
Labia minora, or Nymphæ - - - - -	ib.
Clitoris - - - - -	397
Hymen - - - - -	ib.
Meatus urinarius - - - - -	ib.
Vagina - - - - -	ib.
Uterus - - - - -	398
Fallopian tubes - - - - -	400
Ovaries - - - - -	ib.

## CHAPTER X.

## PERINEUM.

General idea - - - - -	402
Dissection - - - - -	404
Common superficial fascia - - - - -	ib.

	PAGE
Superficial perineal fascia - - - - -	405
Muscles of the perineum - - - - -	406
Internal pudic artery - - - - -	407
Branches - - - - -	408
Dorsalis penis vein - - - - -	409
Compressor venæ dorsalis muscle - - - - -	ib.
Internal pudic nerve - - - - -	ib.
Compressor urethræ muscle - - - - -	410
Cowper's glands - - - - -	412
Operation for Lithotomy - - - - -	ib.
Structures cut through in the operation - - - - -	414
<i>Perineum in the female</i> - - - - -	415
Muscles of the female perineum - - - - -	ib.
Arteries - - - - -	416
Nerves - - - - -	ib.

## CHAPTER XI.

## SYMPATHETIC NERVE.

General description - - - - -	417
CRANIAL GANGLIA - - - - -	418
Ganglion of Ribes - - - - -	ib.
Ciliary ganglion - - - - -	ib.
Naso-palatine ganglion - - - - -	419
Spheno-palatine ganglion - - - - -	420
Vidian nerve - - - - -	ib.
Submaxillary ganglion - - - - -	422
Otic ganglion - - - - -	ib.
Carotid plexus - - - - -	423
CERVICAL GANGLIA - - - - -	424
Superior cervical ganglion - - - - -	ib.
Middle cervical ganglion - - - - -	425
Inferior cervical ganglion - - - - -	ib.
Vertebral plexus - - - - -	426
Cardiac nerves - - - - -	ib.
Cardiac ganglion - - - - -	ib.
Great cardiac plexus - - - - -	427
Anterior cardiac plexus - - - - -	ib.
Posterior cardiac plexus - - - - -	428
Anterior coronary plexus - - - - -	ib.
Posterior coronary plexus - - - - -	ib.
THORACIC GANGLIA - - - - -	ib.
Great splanchnic nerve - - - - -	429
Lesser splanchnic nerve - - - - -	ib.
Semilunar ganglion - - - - -	ib.
Solar plexus - - - - -	ib.
Abdominal plexuses - - - - -	ib.

	PAGE
LUMBAR GANGLIA - - - - -	430
Aortic plexus - - - - -	ib.
Hypogastric plexus - - - - -	ib.
SACRAL GANGLIA - - - - -	ib.
Ganglion impar or azygos - - - - -	431

## CHAPTER XII.

## ANATOMY OF THE FŒTUS.

Osseous system - - - - -	432
Order of development of bones - - - - -	ib.
Development of vertebræ - - - - -	433
Cranial bones - - - - -	434
Facial bones - - - - -	ib.
Flat bones - - - - -	435
Long bones - - - - -	ib.
Muscular system - - - - -	436
Vascular system - - - - -	ib.
Fœtal circulation - - - - -	ib.
Nervous system - - - - -	439
Organs of sense — Eye - - - - -	ib.
Membrana pupillaris - - - - -	ib.
Ear - - - - -	ib.
Nose - - - - -	ib.
Thyroid gland - - - - -	ib.
Viscera of the thorax - - - - -	ib.
Thymus gland - - - - -	ib.
Lobules - - - - -	440
Reservoir - - - - -	ib.
Analysis of thymic fluid - - - - -	441
Lungs - - - - -	442
Heart - - - - -	ib.
Foramen ovale - - - - -	ib.
Ductus arteriosus - - - - -	433
Viscera of the abdomen - - - - -	ib.
Omphalo-mesenteric vessels - - - - -	ib.
Appendix cœci - - - - -	ib.
Meconium - - - - -	ib.
Liver - - - - -	ib.
Kidneys - - - - -	444
Renal capsules - - - - -	ib.
Viscera of the pelvis - - - - -	ib.
Bladder - - - - -	ib.
Urachus - - - - -	ib.
Uterus - - - - -	ib.
Ovaries - - - - -	ib.
Descent of the testicle - - - - -	ib.

## CHAPTER XIII.

## ON THE LIGAMENTS.

	PAGE
Synarthrosis - - - - -	446
Harmonia - - - - -	ib.
Schindylesis - - - - -	ib.
Gomphosis - - - - -	ib.
Sutura - - - - -	ib.
Amphi-artrosis - - - - -	447
Symphysis - - - - -	ib.
Diarthrosis - - - - -	ib.
Arthrodia - - - - -	ib.
Ginglymus - - - - -	ib.
Enarthrosis - - - - -	448
LIGAMENTS OF THE TRUNK - - - - -	ib.
Articulations of the vertebral column - - - - -	ib.
of the atlas with the occipital bone - - - - -	450
of the axis with the occipital bone - - - - -	451
of the atlas with the axis - - - - -	ib.
of the lower jaw - - - - -	452
Dislocations - - - - -	453
of the ribs with the vertebræ - - - - -	ib.
of the ribs with the sternum - - - - -	454
of the vertebral column with the pelvis - - - - -	455
of the pelvis - - - - -	ib.
LIGAMENTS OF THE UPPER EXTREMITY - - - - -	458
Sterno-clavicular articulation - - - - -	ib.
Dislocations - - - - -	459
Scapulo-clavicular articulation - - - - -	ib.
Dislocations - - - - -	460
Proper ligaments of the scapula - - - - -	ib.
Shoulder joint - - - - -	ib.
Dislocations - - - - -	461
Elbow joint - - - - -	ib.
Dislocations - - - - -	ib.
Radio-ulnar articulation - - - - -	462
Dislocations - - - - -	463
Wrist joint - - - - -	ib.
Dislocations - - - - -	ib.
Articulation between the carpal bones - - - - -	ib.
Dislocations - - - - -	465
Carpo-metacarpal articulation - - - - -	ib.
Dislocations - - - - -	466
Metacarpo-phalangeal articulation - - - - -	ib.
Dislocations - - - - -	ib.
Articulation of the phalanges - - - - -	ib.
Dislocations - - - - -	467
LIGAMENTS OF THE LOWER EXTREMITY - - - - -	ib.

	PAGE
Hip joint - - - - -	467
Dislocations - - - - -	468
Knee joint - - - - -	ib.
Dislocations - - - - -	472
Articulation between the tibia and fibula - - - - -	ib.
Ankle joint - - - - -	473
Dislocations - - - - -	474
Articulation of the tarsal bones - - - - -	ib.
Dislocations - - - - -	475
Articulation of the tarsus with the metatarsus - - - - -	476
Metatarso-phalangeal articulation - - - - -	ib.
Dislocations - - - - -	477
Articulation of the phalanges - - - - -	ib.

---

## APPENDIX.

Mammæ - - - - -	478
Mammary gland - - - - -	ib.
Structure - - - - -	ib.
Vessels and nerves - - - - -	479
Salivary glands - - - - -	ib.
Parotid - - - - -	ib.
Submaxillary - - - - -	ib.
Sublingual - - - - -	ib.
Structure - - - - -	ib.
Vessels and nerves - - - - -	ib.
Common iliac arteries - - - - -	480
Relations - - - - -	ib.
External iliac artery - - - - -	ib.
Relations — branches - - - - -	ib.
Epigastric artery - - - - -	ib.
Circumflexa ilii artery - - - - -	481
Coccygeus muscle - - - - -	ib.

# PRACTICAL AND SURGICAL ANATOMY.

---

---

## INTRODUCTION.

THE human body is composed of certain principal structures, which occupy the same relative position to each other, wheresoever they be examined. To obtain a good knowledge of these, is therefore the first duty of the dissector; the more particularly, that a just conception of their nature and position will greatly facilitate the future progress of his studies. These parts may be thus arranged, in the order of their superposition: —

Integument,  
Superficial fascia,  
Deep fascia,  
Muscles,  
Vessels,  
    Arteries,  
    Veins,  
    Lymphatics,  
Nerves,  
Bones and ligaments,

and cellular tissue, the common connecting medium of the body, by which they are all held together.

The business of dissection, therefore, consists in dividing and turning aside the integument, the superficial fascia, and the deep fascia; in freeing the muscles from their enveloping cellular tissue; in separating them, so as to display the vessels and nerves which lie between them; and in following the latter to their ultimate ramifications.



In the same manner the performance of an operation with the aid of the knife, as, for example, the tying of an artery, requires the division of the integument, superficial fascia, and deep fascia, the separation of the muscles, and the finding and securing of the vessel. So again in amputation, the same structures are to be divided, and in precisely the same order. Thus the student will perceive that one principal object of dissection is the practice of his knife in the division and separation of these parts, so as to enable him to accomplish his end with ease and dexterity. All the operations of dissection should be conducted with the same delicacy that is observed in the treatment of the living subject. The result of such practice must be obvious — the attainment of that confidence and precision in surgical manipulations, which is so necessary to the intelligent surgeon.

Now, let us inquire into the nature of the structures composing the preceding table.

The *integument* (integere, to cover in), is the investing covering of the entire body; in common parlance, the skin: it consists, of

Cuticle,	
Rete mucosum,	
Cutis	{ Papillary layer,
	{ Corium.

The *cuticle* (epidermis, scarf-skin) is the thin horny layer that protects the surface of the integument. The *rete mucosum* is the soft layer interposed between the cuticle and cutis, in which the colouring particles of the skin are deposited. It is modelled upon the papillæ of the cutis, so as to resemble a beautiful network when examined beneath the microscope. Hence its designation *rete*; and *mucosum* from having been seen only when softened by decomposition, or by the irritation of a blister when the cuticle is raised. It may however, with care, be separated from the cutis in layers of considerable size.

The *cutis* (*σκυτος*, the skin, dermis) is formed of two layers — a superficial, the *papillary*, which presents a surface bristled with papillary elevations variously arranged, in which resides the sensibility to touch; and a deep layer, the *corium* (leather), which is firm, elastic, and

resisting, and is made up of fibres and bands closely interwoven into each other, so as to give strength and support to the tegumentary covering.

The *superficial fascia* (fascia, a bandage), placed immediately beneath the tegument over every part of the body, is the medium of connection between that layer and the deeper parts. It consists of cellular tissue, in which is deposited an abundance of adipose matter. The fat, being a bad conductor of caloric, serves to retain the warmth of the body; while it forms at the same time a yielding tissue, through which the minute vessels and nerves may pass to the papillary layer of the skin, without incurring the risk of obstruction from injury or pressure upon the surface. By dissection, the superficial fascia may be separated into *two layers*, between which are found the superficial or cutaneous vessels and nerves; as the superficial epigastric artery, the saphenous veins, the radial and ulnar veins, the superficial lymphatic vessels, or the cutaneous nerves, and in one instance a muscle, *platysma myoides*.

The *deep fascia* is a dense and resisting layer, found chiefly in the extremities and in the neck, where large vessels are carrying onwards the circulating fluids in opposition to the laws of gravity, and where muscles are often acting with prodigious force. In other situations, as over the trunk of the body or upon the head, this layer cannot be said to exist. The deep fascia in the limbs is a tendino-fibrous membrane, formed by a close interlacement of tendinous fibres, which cross each other in various directions. To the eye it presents a brilliant, nacreous lustre. It is strong and unyielding, enclosing the entire limb, and is prolonged into its substance so as to form distinct sheaths to all the muscles. Upon the inner side of the limb it is thin; on the outer and less protected side it is dense and thick. It is connected to the prominent points about the limb, as to the pelvis, knee, and ankle, in the lower extremity, and to the clavicle, scapula, elbow, and wrist, in the upper extremity. Its tension is regulated in some situations by muscular action, as by the tensor vaginæ femoris and gluteus maximus in the thigh, and by the biceps and palmaris longus in the arm.

The deep fascia of the neck is different in its structure from that in the limbs; it is a cellulo-fibrous membrane, and consists of cellular tissue very much condensed. It has no tendinous fibres, and none of their resplendency. In its office, it acts precisely the same part with the *tendino-fibrous fasciæ*.

The *muscles* (musculus, from movere, to move) are the moving organs of the body: they are made up of fibres disposed parallel to each other in a framework of cellular tissue. Towards the extremities of the muscles the fibres cease, and the cellular framework is condensed into a rounded cord, called *tendon* (tendo, a sinew), by which it is attached to the bones. The more fixed extremity of a muscle is called the "*origin*;" its more moveable end the "*insertion*." The muscles which enclose cavities, as the abdominal, are broad and extensive; and their tendon is flattened out into a thin expansion, which is called "*aponeurosis*" (απο, longé — νευρον, nervus — a nerve widely spread out). This derivation demands some explanation. The ancients named all the white fibres of the body νευρα, or nerves.

The *vessels* are of three kinds — *arteries*, *veins*, and *lymphatics*. The former are cylindrical tubes, composed of three layers — an *external*, formed of condensed cellular tissue, the "*cellular coat*;" a *middle*, of fibres of elastic tissue, the "*fibrous coat*;" and a lining membrane, or "*serous coat*." After death they are usually found empty, but preserve their cylindrical form by reason of the thickness of their coats; hence their name (αερ τηρειν, to contain air), from a supposition of the ancients that they were intended to confine the vital spirits. Their office is to convey the vital fluid to every part of the system; and their ultimate terminations are denominated, from their extreme minuteness, *capillaries* (capillus, hair).

The *veins* are found in company with the arteries; with the exception of the superficial veins. They return the blood from the capillary vessels of the arteries to the right side of the heart, to be then circulated through the lungs. They are larger than the arteries, and after death are found filled with dark coloured blood. The coats are the same as those of the arteries, but much thinner; and the internal coat is reflected inwards at various points, so as to



form valves. The position of these valves is evidently marked on the exterior of the tube, by the swellings on that part of the vessel which immediately precedes them.

The *lymphatics* (lymp<sup>h</sup>a, water) are small, delicate vessels which accompany the veins, and present many points of resemblance with them. They return a limpid fluid to the venous circulation, and are provided with a number of valves placed at short distances, which, with the corresponding swellings, give them a knotted appearance. Their coats are the same as those of veins and arteries. Near the flexures of the joints they enter small red bodies, called *glands*, from which they emerge fewer in number, and larger in size. They are too minute to be seen in an ordinary dissection, unless the subject be anasarcaous.

The *nerves* (*νευρα*, nerves) are white flattened cords, composed of filaments, which are connected by one extremity with the cerebro-spinal axis; and, by the other, are distributed to all the textures of the body, communicating to them sensibility and power of motion. The smallest nerve is made up of a number of filaments, enclosed in a peculiar transparent sheath, called *neurilema*; which, when freshly exposed, presents a continuous zigzag line along its cylinder. The nerves are usually found accompanying the arteries, and, in the extremities, are placed nearer to the integument than those vessels, as if to be ready to apprise the neighbouring muscles of the first approach of injury, that they may withdraw the more immediately important organs, the arteries, from its consequences.

The *bones* are the organs of support to the animal frame. They give firmness and strength to the entire fabric, afford points of connection to the numerous muscles, and bestow general form upon the body. In the limbs they are hollow cylinders, calculated by their form and structure to support weight, and resist violence. In the trunk and head, they are flattened and arched, to protect cavities and provide extensive surfaces of attachment. In many situations they present projections of considerable length that serve as levers; and smooth surfaces that possess all the mechanical advantages of the pulley. While strength and solidity are the principal

objects sought for in the shaft of the bone, the extremities are expanded into broad surfaces, that they may transmit the weight of the body with perfect security to the bones below.

In the formation of a joint a new organ is introduced, "the *ligament*" (ligare, to bind). It consists of short strata of fibres passing from bone to bone, in order to connect them together. The different varieties of joint demand a different arrangement of these ligaments. Thus the *hinge joint*, as the elbow, wrist, knee, ankle, moving in one direction only, has necessarily a squareness of form, and is provided with a ligament to each of its four sides. These are named from their position, anterior, posterior, and lateral. A great proportion of the joints of the body are constructed upon this simple principle. When more extensive movements are demanded, the ball and socket joint is provided, and to accommodate its circular form, the four ligaments are, as it were, united into one, which completely surrounds the ends of the two bones. Hence the capsular ligaments of the hip, the shoulder, and the thumb; and when repose and solidity are the great objects, as in the vertebral column, the pelvis, the carpus, and tarsus, small slips of ligaments are seen passing from bone to bone in every direction in which these straight bands can be arranged, without inconvenience to the general plan.

These then are the structures of which, with the exception of the viscera, the whole animal frame is composed; and it is incumbent upon the student of anatomy to possess a clear and distinct idea of all these parts, their uses, and natural dependencies, before he can hope to display and examine them in the body with advantage.

## CHAPTER I.

## THE LOWER EXTREMITY.

BEFORE commencing the dissection of the lower extremity, the student will carefully reflect upon the objects of his proposed dissection, and particularly upon the practical application of the information which he is seeking to acquire. The *lower extremity* comprises all that portion of the body which forms the lower limb, and is bounded above by the external surface of the pelvis. It consists of a thigh, leg, and foot — of the hip, knee, ankle, tarsal, metatarsal, and digital joints — of a complicated apparatus of muscles — of the femoral, popliteal, tibial, pedal, and plantar arteries — of veins, lymphatics, nerves, bones, and ligaments.

Now all these structures are liable to injury; and the surgeon, upon such an occurrence, is called upon to remedy the accident — to apply the knowledge that he shall have gained, through the aid of his eyes and hands, in the dissecting room. Suppose the accident be one involving deep and important parts without affecting the surface, or exposing to the eyes the structure which may be injured: in such a case the surgeon has recourse to the comparative form and position of the adjoining limb; but circumstances may render this comparison unavailing; and he is then obliged to recal the observations he may chance to have made during his anatomical studies. Depend upon it, that a sound knowledge of the relations of the different portions of the limbs will ever be found of the highest possible value to the practitioner who is suddenly called to the aid of a wounded fellow-creature. Indeed, such a knowledge should be considered as the leading characteristic of the accomplished surgeon.

Starting with reflections such as these, the student will perceive that other observations are necessary to him in addition to those which arise out of the mere dissection

of the component parts of the limb which he is about to study. The thigh may be dislocated at the hip, or at the knee; the muscles, or their tendons, may be ruptured; the arteries may be wounded or diseased, requiring that incisions of considerable extent or depth should be made in their course, and a ligature placed around them; or nerves may be ganglionated, and demand removal; lastly, the whole limb may be disorganised, and call for amputation. In each and every of these circumstances, relief is simply and effectually bestowed, if the operator be well acquainted with the situation and dissection of the



Fig. 1 \*

various structures which may be implicated in the accident or disease; and these are to be learnt only in the dissecting room by careful observation and manipulation.

Having the lower extremity extended on the table before him, and the leg everted, let the student carry a line (*fig. 1. 1.*) from the extreme point of the anterior superior spinous process of the ilium to the symphysis pubis, and then another, 2. from the middle of the preceding to that projection upon the inner condyle of the femur, which gives attachment to the internal lateral ligament of the knee-joint; this will mark the course of the femoral artery. If the leg be perfectly straight, without inversion or eversion, the line must be carried to the apex of the patella. Again, if a line, 3., be drawn from the spinous pro-

\* *Fig. 1.* The thigh turned upon its outer side as in dissecting it.  
 No. 1. A line drawn from the anterior superior spine of the ilium to the spine of the pubis; these two points are represented by crosses.  
 2. A second line extended from the middle of the preceding to the



cess of the pubis along the inner border of the thigh to the projection on the internal condyle, a second line, 4., drawn from the anterior superior spinous process of the ilium, and crossing the former at the middle of the thigh, will mark the direction of the upper margin of the sartorius muscle, and enclose a triangular space, which is bounded above by Poupart's ligament. Within this triangle, the femoral artery may be laid bare and secured, in any part of the line 2. which marks its course; the usual situation for ligature of the femoral artery, in popliteal aneurism, being at the point where the upper margin of the sartorius crosses its course, the border of this muscle forming the natural guide for the direction of the incision. At the pubic angle of this triangular space, is situated the saphenous opening, 11., through which the sac of femoral hernia is protruded. In rare cases, the femoral artery is tied below the lower border of the sartorius muscle; under such circumstances, a space, varying from one inch to one inch and a half, and parallel to the oblique line, should be allowed for the breadth of the Sartorius, and the incision commenced immediately below this border, 6., still following the original line of its course.

Besides these, there is another point of equal importance to the surgeon, in the consideration of the proper projections on the surface of the limb, viz., the apophysis named trochanter major. For it is this prominence that

tubercle on the inner condyle of the femur. This line marks the direction of the femoral artery. 3. A third line, drawn from the spine of the pubis to the tubercle on the inner condyle of the femur. 4. A fourth line drawn from the spine of the ilium to the middle of line three; this line marks the upper border of the sartorius muscle, and is the direction for the incision in securing the artery in the upper third of its course. 5. The outline of the sartorius muscle. 6. The direction of the incision in operating upon the femoral artery, below the sartorius muscle, shewn by a dotted line. 7. A line drawn from the trochanter major to the spine of the ilium. 8. Another line drawn from the trochanter major to the crest of the ilium. 9. The internal saphenous vein. 10. The superficial epigastric and superficial circumflexa illi veins, converging to open into it previously to its entrance into the saphenous opening. 11. The saphenous opening in the fascia lata. 12. The external cutaneous nerve. 13. The middle cutaneous nerves, branches of the anterior crural.

marks the altered position of the limb in dislocations or diseases of the hip-joint, or fractures about the neck of the femur. It is a point little liable to variation from strength or muscularity of the limb; but is necessarily more prominent and more sharply defined in an emaciated individual. A line, 8. drawn from the upper point of the trochanter major to the most convex part of the crest of the ilium, and another, 7., extended from the same point to the anterior superior spinous process, may be compared with the same admeasurements on the opposite limb.

An important measurement of the thigh, for the detection of dislocation, is obtained by extending a line from the anterior superior spinous process of the ilium to the apex of the patella, and comparing its length with that on the opposite limb. If shortening be found to exist, whilst the distance, 8., between the trochanter major and the crest of the ilium is the same on both sides of the body, then the cause of the diminution of length must exist in the bone, and be the result of fracture. This may be determined by another admeasurement, made between the apex of the trochanter major and the lower point of the patella.

Let it not be said that these directions are too obvious to deserve attention: they must be followed carefully; and before the student commence his dissection, he should have himself made and repeated the observations here advised; have impressed well upon his memory the relative position of each landmark; and have cut down upon the artery at various points. By such means he will gain confidence in his knowledge and precision in the performance of surgical operations. Again, in displacement of the ends of the bone from fracture of the femur, it is of the greatest importance to their proper adjustment, that he be well acquainted with the position of the patella in relation to the spines of the ilium and pubis.

The lower extremity is divided anatomically into several distinct compartments or regions, the separate and relative study of which serves materially to facilitate the student's apprehension of the whole. The regions of the thigh are, the anterior femoral, internal femoral, gluteal, posterior femoral, and popliteal; of the leg, the anterior

tibial, fibular, sural, or superficial posterior tibial, and deep posterior tibial; of the foot, the dorsal and plantar regions.

*Anterior Femoral Region.*

The dissection of the anterior femoral region is best commenced by making an incision (*fig. 1. 1.*) from the anterior superior spinous process of the ilium along the line of Poupart's ligament to the spinous process of the pubis, then carrying a second, 2. along the course of the femoral artery to the inner condyle of the femur, and bounding it inferiorly by a third, carried transversely across the head of the tibia. The student then nips up the integument with his forceps at the upper angle, and dissects back that layer so as to expose the superficial fascia beneath, and form a broad flap upon the outer side of the limb. He then turns to the opposite side, and repeats the same proceeding.

But the student who handles a scalpel for the first time, will not find its application so easy as this description would lead him to infer. If he examine the edge of his blade attentively with a lens, he will perceive that it is actually a microscopic saw. Now a saw divides by being drawn across the material to be cut; and no direct force applied to the saw, would carry it through the substance without this motion. Let him apply this reasoning to his scalpel, it must be handled lightly, and drawn without pressure across the textures to be divided: if he use force and pressure, the best edge would be useless in his hands. The art of dissecting with neatness and operating with dexterity, owes much to the good understanding existing between the knife and the hand; and the best operators have ever been the best dissectors.

If the student have reflected the integument *well*, he will have exposed the superficial fascia, which may be known by its soft yellow surface, studded with vesicles of fat, surrounded with the white areolæ of cellular tissue in which they are contained. The under surface of the integument, the corium of the skin, will appear quite white, and present a number of depressions, corresponding with the fatty depositions in the superficial fascia.

The *superficial fascia* is composed of two layers, between which are situated the cutaneous vessels and nerves. To examine these, incisions may be made through its superficial layer in the same direction with those pre-

viously described,<sup>1</sup> and this structure dissected back. The parts to be examined in the superficial fasciæ are

Inguinal glands,

Superficial circumflexa ilii artery,

———— epigastric artery,

———— external pudic artery,

Internal saphenous vein, and its tributaries,

External, middle, and internal cutaneous nerves.

The *inguinal glands* are situated in clusters along the line of Poupart's ligament, and near the termination of the saphenous vein. They receive the cutaneous lymphatic vessels from the lower extremity, lower part of the abdomen, and genital organs.

The three small *arteries*, the *superficial circumflexa ilii*, the *superficial epigastric*, and the *superficial external pudic*, are the first branches of the femoral artery. They pierce the deep fasciæ immediately beneath Poupart's ligament, and are distributed to the skin and superficial fasciæ: the circumflexa ilii taking its course along Poupart's ligament towards the crest of the ilium; the epigastric ascending upon the abdomen towards the umbilicus; and the pudic passing inwards to the serotum, or labia pudendi.

The internal *saphenous vein*, *fig. 1. 9.*, (*σαφηνης*, perspicuous, obvious) of considerable size, sometimes consisting of two parallel trunks, receives its current of blood from the superficial veins of the inner side of the foot, leg, and thigh, along which it runs, and terminates in the femoral vein near the pubic extremity of Poupart's ligament, by passing through an aperture in the deep fasciæ, named, from this office, *saphenous opening*, 11. Just as the vein curves inwards to enter this opening, it receives a number of small veins, 10., which converge from the abdomen, hip, and genital organs. These vessels play a conspicuous part in femoral hernia, and, therefore, must not be passed over without remark. The saphenous vein is accompanied by superficial lymphatic vessels throughout the whole of its course.

The *external cutaneous nerve*, *fig. 1. 12.* (cutis, the skin) is derived from the second lumbar nerve, and pierces the fasciæ lata at about two inches below the anterior superior spine of the ilium, where it divides into two sets of branches, one of which crosses the tensor vaginae



femoris muscle to the outer and posterior side of the thigh; the other, consisting of two or three nerves, is distributed along the external and anterior border of the thigh, as far as the knee.

The *middle cutaneous nerves*, 13., two or three in number, are branches of the anterior crural nerve: they pierce the deep fascia, at variable distances, below Poupart's ligament, to be distributed to the superficial fascia and integument on the front of the thigh as low down as the knee.

The *internal cutaneous nerve* is the crural division of the genito-crural nerve; it pierces the deep fascia at about four inches below Poupart's ligament, and runs down the inner side of the thigh towards the knee.

When these structures have been well examined, the deep layer of superficial fascia may be removed, in order to bring into view the deep fascia.

The *deep fascia* of the thigh, from being the most extensive in the body, is named *fascia lata* (latus, broad). It is an extremely dense membrane, consisting of glistening tendinous fibres, disposed longitudinally and circularly around the limb; is thickest upon the outer side of the thigh, and thinner upon its inner side. The fascia lata envelops the whole of the muscles of the thigh, and sends processes inwards, which form distinct sheaths for each. It is attached *above* to the prominent points about the pelvis, viz., to the pubis, Poupart's ligament, crest of the ilium, sacrum, and ischium; *below*, to the condyles of the femur and patella; and *behind*, to the linea aspera. Besides these, it has two muscular attachments, one by means of the tensor vaginæ femoris; the other through the gluteus maximus. It is perforated at several points for the passage of the cutaneous nerves, and near to the pubis is the saphenous opening.

The existence of this opening, *fig. 1. 11.*, causes the division of the upper part of the fascia lata into two portions, an iliac portion situated towards the ilium, and a pubic portion towards the pubis. The *iliac portion* is attached along Poupart's ligament, as far as the spine of the pubis; from this point it is reflected downwards, in a curved direction, forming a sharp edge, called the *falciform process* (falx, a sickle). The edge of the faldi-

form process immediately overlays and is reflected upon the sheath of the femoral vessels; and the lower extremity of the curve is continuous with the pubic portion. The *pubic portion* is also attached to the spine of the pubis, and along the pectineal line, as far as the inner border of the psoas muscle: here it divides into two layers, which embrace that muscle and the iliacus, and are then lost in the fascial coverings surrounding the different muscles on the outer side of the thigh.

From this description, it will be obvious that the *iliac portion*, being attached to Poupart's ligament, must be on a plane considerably anterior to the *pubic portion*, which is attached to the bone; and it is between the two that the femoral vessels are placed, enclosed in their sheath. It follows also from this disposition that the saphenous opening is oblique in its direction with regard to these two layers of fascia. It is, moreover, closed by some dense cellular tissue, which is perforated by a number of minute openings for the transmission of the superficial lymphatic vessels of the lower extremity, and is hence named *cribriform fascia* (cribrum, a sieve). This cribriform fascia would be altogether unworthy the notice of the dissector, were it not for the arbitrary importance attached to every fibre of membrane or process of fascia that may possess the slightest relation to the protrusion of intestine from the cavity of the abdomen. For this reason it is that the saphenous opening is so urgently recommended to the student's attention; and the cribriform fascia, from its position, must necessarily form one of the coverings of the femoral hernia. The student may now remove the fascia lata, by dissecting it from its loose cellular attachment to the muscles, following always the course of their fibres. If the student would dissect well, he must treasure this rule as a golden maxim, — "*muscles must always be dissected in the course of their fibres.*" And, let us remind him again (for we cannot too strenuously insist upon the application of the principles of dissection to the operations of surgery) that, in the living body, the same rule must be rigidly adhered to, if a successful issue be desired.

*Muscles of the Anterior Femoral Region.*

The muscles of the anterior femoral region are arranged in two groups, an *anterior group*, consisting of six muscles —

6.

Tensor vaginæ femoris,  
Sartorius,  
Rectus,  
Vastus internus,  
Vastus externus,  
Crureus.

And an *internal group* of seven, viz. : —

7

Iliacus internus,  
Psoas magnus,  
Pectineus,  
Adductor longus,  
Adductor brevis,  
Adductor magnus,  
Gracilis.

As soon as these two tables are got by heart, the student may commence the dissection of the muscles which they represent.

**ANTERIOR GROUP.**—The *Tensor vaginæ femoris* (stretcher of the sheath of the thigh) is a short flat muscle, situated on the outer side of the hip. It *arises* from the crest of the ilium, near to its anterior superior spinous process, and is *inserted* between two layers of the fascia lata at about one third down the thigh.

The *Sartorius* (tailor's muscle) is a long riband-like muscle, *arising* from the curved notch, between the anterior superior, and anterior inferior spinous processes of the ilium: it crosses obliquely the upper third of the thigh, descends behind the inner condyle of the femur, and is *inserted* by an aponeurotic expansion into the inner tuberosity of the tibia. This expansion covers in the insertion of the tendons of the gracilis and semitendinosus muscles. The upper border of the sartorius muscle is the guide to the operation for tying the femoral artery in the middle of its course.

The *Rectus* (straight) muscle is fusiform in its shape and bipenniform in the disposition of its fibres: it *arises* by two round tendons — one from the anterior inferior spinous process of the ilium, the other from the upper



lip of the acetabulum. It is *inserted* by a broad and strong tendon into the upper border of the patella. It is more correct to consider the patella as a sesamoid bone, developed within the tendon of the rectus; and the ligamentum patellæ as the continuation of the tendon to its insertion into the spine of the tibia.

The rectus must now be divided through its middle, and the two ends turned aside, to bring clearly into view the next muscles.

The three next muscles are generally considered collectively under the name of triceps extensor cruris. Adopting this view, the muscle surrounds the whole of the femur, except the rough line (*linea aspera*) upon its posterior aspect. Its division into three parts is not well defined; the fleshy mass upon each side being distinguished by the names of vastus internus and externus, the middle portion by that of crureus.

The *Vastus externus*, narrow below and broad above, *arises* from the outer border of the patella, and is *inserted* into the femur and outer side of the *linea aspera*, as high as the base of the trochanter major.

The *Vastus internus*, broad below and narrow above, *arises* from the inner border of the patella, and is *inserted* into the femur and inner side of the *linea aspera* as high up as the trochanter minor.

The *Crureus* (*crus*, the leg), *arises* from the upper border of the patella, and is *inserted* into the front aspect of the femur, as high as the anterior inter-trochanteric line. When the crureus is divided from its insertion, a small muscular fasciculus is often seen upon the lower part of the femur, which is inserted into the pouch of synovial membrane, that extends upwards from the knee-joint, behind the patella. This is named, from its situation, *sub-crureus*, and would seem to be intended to support the synovial membrane.

**ACTIONS.** — The tensor vagina femoris renders the fascia lata tense, and slightly inverts the limb. The sartorius flexes the leg upon the thigh, and, continuing to act, the thigh upon the pelvis, at the same time carrying the leg across that of the opposite side, into the position in which tailors sit; hence its name. Taking its fixed point from below, it assists the extensor muscles in steadying the leg for the support of the trunk. The other four muscles

have been collectively named *quadriceps extensor*, from their similarity of action. They extend the leg upon the thigh, and obtain a great increase of power by their attachment to the patella, which acts as a fulcrum. Taking their fixed point from the tibia, they steady the femur upon the leg, and the rectus, by being attached to the pelvis, serves to balance the trunk upon the lower extremity.

INTERNAL GROUP.—The origins of the iliacus and psoas muscles being situated within the abdomen, the entire muscles cannot be seen in this dissection; but as a part of them quit that cavity to be inserted into the femur, that portion necessarily belongs to the anatomy of the thigh.

The *Iliacus internus* is a flat, radiated muscle: it *arises* from the inner concave surface of the ilium, and, after joining with the tendon of the psoas, is *inserted* into the trochanter minor of the femur.

The *Psoas magnus* ( $\psi\omicron\alpha$ , lumbus, a loin,) situated by the side of the vertebral column in the loins, is a long fusiform muscle. It *arises* from the intervertebral substances, part of the bodies and bases of the transverse processes, and from a series of tendinous arches, thrown across the constricted portion of the last dorsal and four upper lumbar vertebræ. These arches are intended to protect the lumbar arteries and sympathetic filaments of nerves from pressure, in their passage beneath the muscle. The tendon of the psoas magnus unites with that of the iliacus, and the conjoined tendon is *inserted* into the posterior part of the trochanter minor.

Two synovial bursæ are found in relation with the two last muscles: the first of considerable size is situated between their under surface and the border of the pelvis; the other much smaller is interposed between the conjoined tendon and the anterior part of the trochanter minor.

The *Pectineus* is the flat quadrangular muscle which *arises* from the pectineal line (pecten, a crest) of the os pubis, and is *inserted* into the line leading from the trochanter minor to the linea aspera.

The *Adductor longus* (adducere, to draw to), the most superficial of the three adductors, *arises* by a round tendon from the angle of the os pubis, and, assuming a flat-

tened form, is *inserted* into the middle third of the *linea aspera*.

The *pectineus* must be divided near its origin and turned outwards, and the *adductor longus* through its middle, turning its ends to either side, to bring into view the *adductor brevis*.

The *Adductor brevis*, placed beneath the *pectineus* and *adductor longus*, is fleshy, and thicker than the *adductor longus*: it *arises* from the body and ramus of the *os pubis*, and is *inserted* into the upper third of the *linea aspera*. It is pierced by the middle perforating artery, and supports the anterior branch of the *obturator nerve* and artery.

The *adductor brevis* may now be divided from its origin and turned outwards, or its inner two thirds may be cut away entirely, after separating the anterior branches of the *obturator artery* and *nerve* from its surface. This exposes the entire extent of the *adductor magnus*, and a fleshy mass of muscle which covers in the *obturator foramen*, — the *obturator externus*.

The *Obturator externus* muscle (*obturare*, to stop up,) *arises* from the *obturator membrane*, and from the surface of bone immediately surrounding it, viz., from the body and ramus of the *os pubis* and *ischium*: its tendon passes behind the neck of the *femur*, to be *inserted* with the *external rotator muscles*, into the *digital fossa* of the *trochanter major*. Although this muscle belongs properly to another group (*glutæal region*), it has been deemed consistent with the object of this work to describe every organ which may come beneath the observation of the student in the progress of his dissection, in the precise situation which it actually occupies.

The *Adductor magnus* is a broad and extensive muscle, forming a septum of division between the muscles situated on the anterior, and those on the posterior aspect of the thigh. It *arises* by fleshy fibres from the ramus and side of the tuberosity of the *ischium*, and radiating in its passage outwards, is *inserted* into the whole length of the *linea aspera*, and inner condyle of the *femur*. The *adductor magnus* is pierced by five openings: the three superior, for the three perforating arteries, and the fourth for the termination of the *profunda*. The fifth is the large, oval opening in the tendinous portion of the muscle, that gives passage to the *femoral vessels*.

The *Gracilis* (slender) is situated along the inner border of the thigh: it *arises* by a broad, but very thin, tendon, from the edge of the ramus of the pubis and ischium, and is *inserted* by a rounded tendon into the inner tuberosity of the tibia, beneath the expansion of the sartorius.

**ACTIONS.** — The iliacus, psoas, pectineus, and adductor longus muscles bend the thigh upon the pelvis, and, at the same time, from the obliquity of their insertion into the lesser trochanter and linea aspera, rotate the entire limb outwards: the pectineus and adductors adduct the thigh powerfully; and, from the manner of their insertion into the linea aspera, they assist in rotating the limb outwards: the gracilis is likewise an adductor of the thigh, but contributes also to the flexion of the leg, by its attachment to the inner tuberosity of the tibia.

#### *Vessels of the Thigh.*

The *arteries* of the anterior aspect of the thigh are next to be examined: they are best dissected by following the branches through their ramifications from the main trunk. The scalpel may be carried along the side of their cylinder without danger of dividing their coats; but if it be turned in the opposite direction, they must inevitably be cut across. They are easily separated from the cellular tissue and adipose substance, and from the smaller veins which surround them. All the veins, excepting the main trunks, had better be removed at once, otherwise their intricacy and bleeding will greatly interfere with the student's progress, and confuse his dissection.

#### *Femoral Artery.*

The arteries situated on the anterior aspect of the thigh are the femoral and its branches: they may be thus arranged: —

Femoral artery.

#### *Branches.*

Superficial circumflex ilii.

———— epigastric.

———— external pudic.

Deep external pudic.

Profunda. { External circumflex.  
Internal circumflex.  
Three perforating.

Muscular.

Anastomotica magna.

The femoral artery and vein are inclosed in a sheath of condensed cellular substance. The sheath is broad and

funnel-shaped above, but narrows considerably in its descent, and becomes more closely applied about the vessels. At the upper third of the thigh, two nerves become placed upon the sheath: these are the long and short saphenous branches of the anterior crural nerve. The larger of the two pierces the sheath and accompanies the femoral vessels within its interior. The smaller lies upon the sheath till it arrives opposite the vastus internus muscle, to which it is distributed.

*Operation.* — These nerves are found to observe the above relation to the femoral artery, in the operation for tying that vessel. The *integument* is first divided, then the *superficial fascia*, next the *deep fascia*; then the edge of the sartorius muscle is drawn aside, and the *sheath* of the vessels exposed, upon which lie these two saphenous nerves, and the operator is careful in opening the sheath to avoid injuring them.

The FEMORAL ARTERY runs down the inner side of the thigh, from Poupart's ligament, at a point exactly midway between the anterior superior spinous process of the ilium and symphysis pubis, to the hole in the adductor magnus, at the junction of the middle with the inferior third of the thigh. The femoral vein is at first to the inner side, and upon the same plane with the artery, but lower down; the vein becomes placed behind the artery, and retains that relation throughout the rest of its course.

RELATIONS. — The upper third of the femoral artery is superficial, being covered only by the integument and superficial and deep fasciæ. The lower two thirds are covered by the sartorius muscle. To its outer side the artery rests first against the psoas, next against the rectus, then against the vastus internus. Behind it has, first, the body of the pubis, then the tendon of the psoas and iliacus; it is next separated from the pectineus by the femoral vein, profunda vein and artery, and then lies on the adductor longus to its termination: near the lower border of the adductor longus, it is placed in an aponeurotic canal, formed by an arch of tendinous fibres, thrown from the border of the adductor longus, and the border of the opening in the adductor magnus, to the side of the vastus internus.

Plan of the *relations* of the femoral artery.

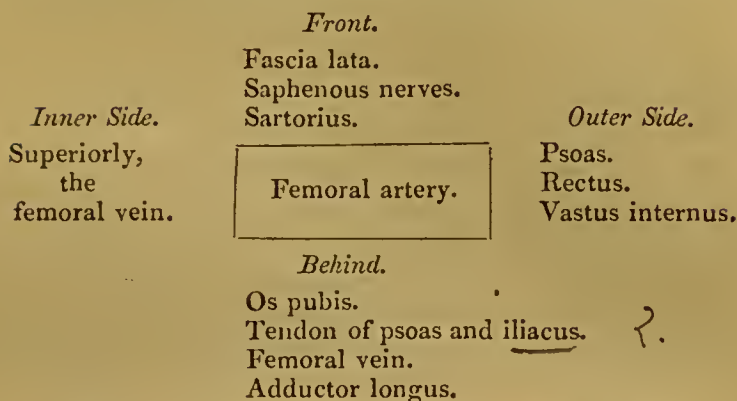

**BRANCHES.** — The superficial circumflexa ilii, superficial epigastric, superficial and deep external pudics, are four small arteries given off from the femoral, immediately below Poupart's ligament. The distribution of the first three has been described at page 12. The superficial epigastric and superficial pudic are important, from their connection with hernial tumours occurring in this region: we have seen both of them crossing an inguinal, and the latter ramifying upon a femoral hernia. In the operation they are liable to division; but, from their small size, would cause very little inconvenience.

The *deep external pudic* is so named from being placed beneath the fascia lata: it is given off from the femoral about an inch below the superficial pudic, and, at the inner border of the thigh, pierces the fascia, to be distributed to the integuments of the scrotum and labium pudendi.

The **PROFUNDA FEMORIS** artery is given off from the femoral, at two inches below Poupart's ligament. From its large size, it may be considered as a division of the femoral rather than a branch: and, in this view, the short trunk has been called the common femoral (*femoralis communis*), and its two divisions, *femoralis superficialis* and *femoralis profunda*; the superficial femoral being intended for the supply of the knee and leg, while the profunda is distributed to the thigh. The profunda artery is best examined by removing the superficial femoral, and dissecting away the femoral and profunda veins, that con-

ceal the artery from view. The adductor longus would also be dissected from its insertion with advantage.

The *Course* of the profunda artery is downwards and backwards, and a little outwards, behind the adductor longus muscle; it then pierces the adductor magnus, and is distributed to the ham-string muscles.

RELATIONS.— It rests successively upon the conjoined tendon of the psoas and iliacus, the pectineus, adductor brevis, and adductor magnus muscles. To its outer side, the tendinous insertion of the vastus internus muscle intervenes between it and the femur, and in front it is separated from the femoral artery above by the profunda vein and femoral vein; and below by the adductor longus muscle.

Plan of the *relations* of the profunda artery.



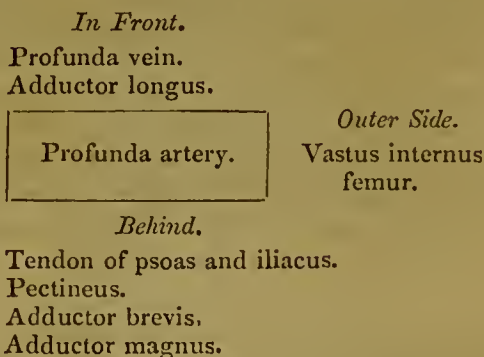

The *branches* of the profunda artery are the external circumflex, internal circumflex, and three perforating arteries.

The *External circumflex* artery passes outwards between the divisions of the crural nerve, then between the rectus and crureus muscles, and divides into three branches; *ascending*, which inosculates with the terminal branches of the gluteal artery; *descending*, which inosculates with the superior external articular artery; and *middle*, which continues the original course of the artery around the thigh, and anastomoses with branches of the ischiatic, internal circumflex, and superior perforating arteries. It supplies the muscles on the anterior and outer side of the thigh.

The *Internal circumflex* artery winds around the inner side of the neck of the femur, passing between the pec-



tineus and psoas, and along the border of the external obturator muscle, to the space between the quadratus femoris and upper border of the adductor magnus, where it anastomoses with the ischiatic, external circumflex, and superior perforating arteries. It supplies the muscles on the upper and inner side of the thigh, anastomosing with the obturator artery, and sends a small branch through the notch in the acetabulum into the hip-joint.

The *Superior perforating* artery passes backwards between the pectineus and adductor brevis, pierces the adductor magnus, and is distributed to the posterior muscles of the thigh; inosculating freely with the circumflex and ischiatic arteries, and with the branches of the middle perforating artery.

The *Middle perforating* artery pierces the adductor brevis and magnus, and is distributed like the superior; inosculating with the superior and inferior perforantes. It gives off the nutritious artery of the femur.

The *Inferior perforating* artery is given off below the adductor brevis, and pierces the adductor magnus, supplying it and the flexor muscles, and inosculating with the middle perforating artery above, and the articular branches of the popliteal below. It is through the medium of these branches, that the collateral circulation is maintained in the limb after ligature of the femoral artery.

We now return to the superficial femoral: its *muscular branches* are distributed on either side to the adjacent muscles.

The *Anastomotica magna* arises from the femoral, while in the tendinous canal formed by the adductors and vastus internus. It runs along the tendon of the adductor magnus to the inner condyle, and inosculates with the superior internal articular artery: some of its branches are distributed to the vastus internus muscle, and the crureus, and terminate by anastomosing with the descending branches of the external circumflex and superior external articular artery.

When the pectineus muscle is divided through its origin and turned down, a small artery will be seen issuing from the opening in the upper part of the obturator membrane; this is the obturator artery, a branch of the internal iliac.

The *Obturator* artery, after passing through the obturator foramen, divides into two branches; *anterior*, which rests upon the adductor brevis, supplying that muscle, together with the pectineus and adductor longus: and *posterior*, which follows the direction of the obturator externus muscle to the space between the gemellus inferior and quadratus femoris, where it inosculates with the ischiatic artery. It sends a branch through the notch in the acetabulum to the hip-joint.

The *Veins* in this region, as in every other of the body, are superficial and deep. The *superficial*, are the internal saphenous, and its tributaries. The *deep*, are the femoral and profunda, with their tributaries. The *femoral vein* commences at the hole in the adductor magnus, and ascends behind the artery to within two inches of Poupart's ligament, where it receives the profunda vein; it then becomes placed to the inner side of the artery, and continues in that position to Poupart's ligament. After passing beneath the ligament, it receives the name of external iliac vein. The *profunda vein*, commencing with the ultimate ramifications of the profunda artery, ascends in front of that vessel to its origin from the common femoral artery, when it joins the femoral vein. The tributary veins are those accompanying the branches of the main arteries. They are usually two to each branch, one on either side: hence they are called *venæ comites*. They communicate freely across the cylinder of the artery by short transverse trunks. Veins are considerably larger than the arteries which they accompany.

#### *Nerves of the Anterior Femoral Region.*

The student will now direct his attention to the nerves of this region, *fig. 2*. They are all derived from the lumbar plexus: and are the

External cutaneous,	
Genito-crural,	
Crural.	{
	Cutaneous branches,
	Muscular,
	Saphenous.
Obturator.	

The *External cutaneous* nerve, 4., is described with the superficial layer at page 12. The *crural* portion of the

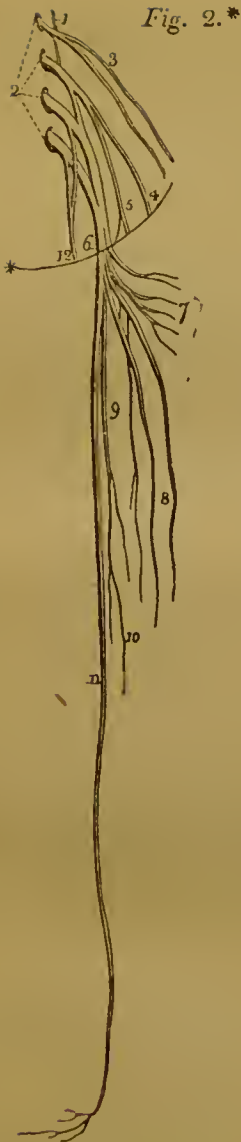

fig. 2. 9. Two long branches larger than the others, which

*genito-crural* nerve, 5., forming the internal cutaneous nerve of the thigh, has also been described (page 13.)

The *Crural or femoral nerve*, 6., is the largest of the branches from the lumbar plexus. It is formed by the union of the second, third, and fourth lumbar nerves, passes beneath the outer border of the *psoas magnus* muscle, and runs downwards in the groove between that muscle and the *iliacus internus* to *Poupart's ligament*. It is there separated from the femoral artery by the breadth of the *psoas* muscle, usually not more than half an inch wide; and immediately below *Poupart's ligament* divides into three sets of branches: — *Cutaneous*— *fig. 1.* 13. *fig. 2.* 8.; three or four in number which pierce the deep fascia to supply the integument, forming the middle cutaneous nerves on the forepart of the thigh. One or two of these will be seen to pass through the *sartorius* muscle. *Muscular*— *fig. 2.* 7. distributed to the muscles on the forepart and outer side of the thigh: and *Saphenous*—

\* *Fig. 2.* The lumbar plexus with its branches.

No. 1. The dorsi-lumbar nerve. 2. The four upper lumbar nerves. 3. The two musculo-cutaneous nerves, branches of the first lumbar nerve. 4. The external cutaneous nerve. 5. The *genito-crural* nerve. 6. The *crural or femoral* nerve. 7. Its muscular branches. 8. Its cutaneous branches, middle cutaneous. 9. Its descending or saphenous branches. 10. The short saphenous nerve. 11. The long or internal saphenous. 12. The obturator nerve.

incline inwards to the sheath of the vessels, upon which they rest for some distance. The smaller of the two is the *short saphenous* nerve, 10. : it leaves the sheath at the lower third of the thigh, and is distributed to the vastus internus muscle. The larger is the *long*, or *internal saphenous* nerve, 11. : it usually enters the sheath, and accompanies the artery, until that vessel is about to pass through the opening in the adductor magnus. The nerve then pierces the aponeurotic canal of the artery, passes between the tendons of the sartorius and gracilis, and gets into relation with the internal saphenous vein, by the side of which it descends along the inner side of the leg, in front of the inner ankle, and along the inner border of the foot and side of the great toe, supplying it and the integuments in its course.

The *Obturator nerve*, 12. is formed by a branch from the third, and another from the fourth lumbar nerve. The nerve runs along the inner border of the brim of the pelvis, to the obturator foramen, where it joins the obturator artery. Having escaped from the pelvis, it divides into two branches—*anterior*, which passes in front of the adductor brevis, supplying that muscle, the pectineus, and adductor longus, and sending a branch downwards to join the long saphenous nerve ; and a *posterior* branch which passes downwards behind the adductor brevis, supplying it, the obturator externus, and the adductor magnus.

We advise the student to have made himself thoroughly master of this region and of each, before he venture to direct his attention to another, and to proceed methodically, following with care every line of proceeding here pointed out, unless, indeed, he can himself suggest a better or one more familiar to his mode of study, for we are well convinced that the same plan will not be found advantageous to all. Let him question his knowledge upon each of the preceding sections, and remark the adage “*Memoria augetur ex colendo.*”

### *Femoral Hernia.*

After proceeding, as we have here directed, with the common anatomy of the anterior femoral region, the student may now turn his attention to the special anatomy of that portion of the region through which the intestine finds its way in femoral hernia. With this ob-



ject the sheath of the vessels should have been left undisturbed.

If now the scalpel be carried along the line of Poupart's ligament, cutting through the intervening structures down to the bone, and leaving only the common femoral artery and vein enclosed in their sheath (*fig. 3.*), it will

*Fig. 3.\**



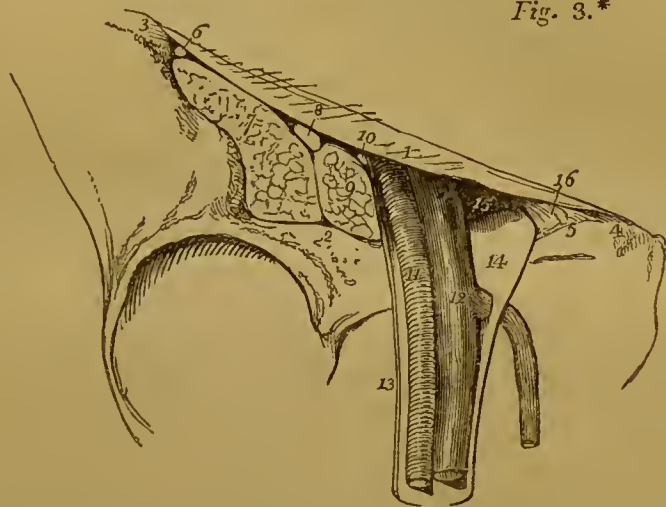

be seen that Poupart's ligament, which is extended from the anterior superior spine of the ilium to the spine of the pubis, forms a considerable arch over the concave border of the pelvis. This is the *femoral arch*, and beneath it will be seen to pass a number of important

\* *Fig. 3.* A section of the structures which leave the pelvis through the femoral arch; — the vessels and their sheath only, being left.

No. 1. Poupart's ligament, the upper boundary of the femoral arch. 2. Its lower boundary, the border of the pubis and ilium. 3. The anterior superior spine of the ilium. 4. The spine of the pubis. 5. The pectineal line of the pubis. 6. The external cutaneous nerve. 7. The iliacus muscle. 8. The crural nerve. 9. The psoas magnus muscle. 10. The crural branch of the genito-crural nerve. 11. The femoral artery. 12. The femoral vein, receiving the internal saphenous vein, which pierces the sheath to open into it. 13. The external portion of the sheath of the femoral vessels, lying in contact with the artery. 14. The large funnel-shaped cavity in the sheath, to the inner side of the vein, which receives the sac of femoral hernia. 15. The femoral ring, bounded in front by Poupart's ligament, behind by the pubis, externally by the femoral vein, and internally by (16.) Gimbernat's ligament.



structures. They are disposed in the following order from without, inwards:—

The external cutaneous nerve, 6.

Iliacus internus muscle, 7.

Anterior crural nerve, 8.

Psoas magnus muscle, 9.

Crural division of the genito-crural nerve, 10.

Femoral artery, 11. }

Femoral vein, 12. }

Lymphatic vessels, }

} enclosed in a common sheath.

The *sheath*, 13. 14., of the femoral vessels is the fibrous covering which invests the artery and vein during their passage beneath the femoral arch. It is formed by the internal lining of the abdomen; and as this has received various names, according to the situations it may occupy, as *transversalis fascia*, *iliac fascia*, *pelvic fascia*, although actually but one and the same membrane, so the sheath is said to be formed in front by the transversalis fascia, to the outer side, by the iliac fascia, and to the inner side by the pelvic fascia; for Poupart's ligament is the line of union of these three regions of the internal abdominal fascia; and in escaping immediately beneath Poupart's ligament the vessels necessarily carry with them a part of each.

The breadth of the sheath of the vessels at Poupart's ligament is two inches, and in the female more; but at four inches below the ligament, the sheath has diminished to three quarters of an inch.

Now it is obvious that the artery and vein, placed side by side, cannot occupy an area two inches in breadth, and therefore that there must be either some other structure situated within the sheath, or an imperfectly filled space. The latter is the fact; for, if we open the sheath, we shall see a space, 14., to the inner side of the vein, which is only occupied by *loose cellular tissue*, *lymphatic vessels*, and a *lymphatic gland*. So that the inner wall of the sheath is separated by a considerable interval from the vein, while the outer wall, 13., is in close contact, and adherent to the artery.

The lymphatic gland is placed immediately under Poupart's ligament, and may be easily pushed into the cavity

of the abdomen by using very slight pressure with the finger.

The *opening*, 15., thus produced by the finger is the *femoral ring*: it is bounded in front by Poupart's ligament, 1., behind by the body of the pubis, 2., to the outer side by the femoral vein, 12., and to the inner side by Gimbernat's ligament, 16. This ligament is one insertion of Poupart's ligament, which expands in a radiated form to be attached along the sharp edge of the pectineal line.

If the student, before passing his finger through the femoral ring from the sheath, should attempt to press it from within the abdomen, after tearing away the peritoneum, he will find an obstacle in a thin cellular membrane which is spread across the opening at its entrance: this is the *septum crurale*.

Now the *course* which the intestine follows in femoral hernia may be thus described. It *first* descends through the femoral ring into the sheath of the vessels, carrying with it the peritoneum and septum crurale. *Secondly*, it advances forwards through the saphenous opening in the fascia lata, this being the weakest side of the sheath of the vessels. In this part of its course it gains two additional coverings, viz. the sheath of the vessels called "*fascia propria*," and the perforated cellular tissue before described (page 14.) as forming the *cribriform fascia*. *Thirdly*, coming in contact with the numerous small veins which open at this point into the saphenous vein, and spread before the descending hernia like a net, it is prevented from farther descent, and is pressed upwards over Poupart's ligament.

To return it again to the cavity of the abdomen we must pursue the converse of the direction which is followed in its descent, *i. e.* we must press it first *downwards* below Poupart's ligament, then *backwards* through the saphenous opening, then *upwards* through the femoral ring.

But should the intestine be strangulated, that is, nipped in its passage, so as to arrest the progress of the aliment, and by distension and pressure cause obstruction to the circulation of the blood, and endanger the life of the patient, we must have recourse to an operation for its

relief. This operation consists in dividing carefully all the structures covering the hernia, down to the intestine. The surgeon must, therefore, know well what parts are likely to meet his knife in the living dissection. Two of these are common to the whole body, and must be divided in every operation; the others are peculiar to the region: they are

The integument,  
 Superficial fascia,  
 Cribriform fascia,  
 Fascia propria (sheath of the vessels),  
 Septum crurale,  
 Peritoneal sac.

After opening the peritoneal sac, the surgeon examines the intestine and feels for the stricture. This is generally at the margin of the femoral ring; and, introducing his finger nail beneath this margin, he divides it slightly with a blunt-pointed bistoury, and returns the intestine into the abdomen, after having satisfied himself of its uninjured condition.

Now the student might ask, What structure produces the stricture? or what band, being thus slightly divided, so immediately liberates it? Let him make this experiment on the dead body. Cut through Poupart's ligament while the finger is forced through the femoral ring: the constriction is not removed. Cut Gimbernat's ligament, the inner boundary of the ring, the constriction still remains; but cut a thin fibrous band which crosses the vessels beneath Poupart's ligament, and the ring falls instantly flaccid. This is the margin of the unopened sheath of the vessels, and therefore must be the seat of the stricture.

This is the anatomical principle of practice in every case of femoral hernia; and pursued in this way no danger is incurred to the patient. But if the operator be a bad dissector, and, by a necessary consequence, a bad operator, he may, instead of loosening the ring by the slight manœuvre here described, carry his incision altogether through Poupart's ligament, or very likely still farther, and cut across the spermatic or epigastric artery, and so complete the operation with the life of his patient.

Such an operator should be forewarned that a variety in the distribution of the arteries sometimes occurs in the vicinity of the femoral ring; and unless he be guarded, his reputation may be for ever destroyed by an unfortunate complication of this kind. This variety consists in the origin of the obturator artery, from the epigastric immediately above the femoral ring. The artery arising in this situation, descends most frequently in contact with the external iliac vein, and would therefore be placed to the *outer* side of the hernial sac, and be comparatively safe. But sometimes the obturator encircles the ring in its course to the obturator foramen, winding along on the margin of Gimbernat's ligament, and would necessarily occupy a very dangerous position in the operation, actually *encircling the neck of the hernial sac*, and might be wounded by the most skilful operator. Therefore the safety of the patient demands that the surgeon should always conduct his operation as if his patient were the subject of this anomalous distribution, and he may then reflect upon his conduct even after an unsuccessful issue with confidence and satisfaction.\*

### *Gluteal Region.*

The subject being turned on its face, and a block placed beneath the pubis to support the pelvis, the student commences the dissection of this region, by carrying an incision from the apex of the coccyx along the crest of the ilium to its anterior superior spinous process, or vice versâ, if he be on the left side. He then makes an incision from the posterior fifth of the crest of the ilium, to the apex of the trochanter major: this marks the upper border of the gluteus maximus; and a third incision from the apex of the coccyx along the fleshy margin of the lower border of the gluteus maximus, to the outer side of the thigh, about four inches below the apex of the trochanter major. He then reflects the integument, superficial fascia, and deep fascia, which latter is very thin over this muscle, from the gluteus maximus, following rigidly the course of its fibres; and having exposed the muscle in its entire extent, he dissects the integument and superficial fascia from off the deep fascia which binds down the gluteus medius, the other portion of this region.

---

\* The author has met with five or six instances of this dangerous distribution in about 300 bodies, which is a large average. In a preparation now before him, a large branch of communication between the epigastric and obturator arteries takes that remarkable course along the margin of Gimbernat's ligament, leaving the femoral ring to its outer side.



The muscles of the *gluteal* region are,

Gluteus maximus,  
 ——— medius,  
 ——— minimus,  
 Piriformis,  
 Gemellus superior,  
 Obturator internus,  
 Gemellus inferior,  
 Obturator externus,  
 Quadratus femoris.

The *Gluteus maximus* (γλουτος, nates) is the thick, fleshy mass of muscle, of a quadrangular shape, which forms the convexity of the nates. In structure, it is extremely coarse, being made up of large fibres, which are collected into fasciculi, and these again into distinct muscular masses, separated by deep cellular furrows. It *arises* from the posterior fifth of the crest of the ilium, from the border of the sacrum and coccyx, and from the great sacro-ischiatic ligament. It passes obliquely outwards and downwards, to be *inserted* into the rough line leading from the trochanter major to the linea aspera, and is continuous by means of its tendon with the fascia lata, covering the outer side of the thigh.

After this muscle has been sufficiently studied, it must be turned down from its origin. Its dissection, however, from the parts beneath demands considerable care, as a number of arteries and nerves are situated immediately below it.

The *Gluteus medius* is placed in front rather than beneath the gluteus maximus, and is covered in by a process of the deep fascia, which is very thick and dense. It *arises* from the outer lip of the crest of the ilium for four fifths of its length, from the surface of bone between that border, and the superior curved line on the dorsum ilii, and from the dense fascia above mentioned. Its fibres converge to the upper part of the trochanter major, into which its tendon is *inserted*.

This muscle should now be removed from its origin and turned down, so as to expose the next which is situated beneath it.

The *Gluteus minimus* (*fig. 4. 1.*) is a pretty, radiated muscle, *arising* from the surface of the dorsum ilii, be-



tween the superior and inferior curved lines: its fibres converge to the anterior border of the trochanter major, into which it is *inserted* by means of a rounded tendon.

To understand the exact relations and origins of the next muscles, the student should consult his skeleton. Upon the posterior and lateral aspect of the pelvis, he will find a considerable vacuity. This is broken in upon by a sharp spinous process projected from the border of the ischium, the *spine* of the ischium: the excavated sweep immediately above this spine is called the *great sacro-ischiatic notch*, in contra-distinction to another sweep beneath the spine, named the *lesser sacro-ischiatic notch*; and the lesser sacro-ischiatic notch is bounded inferiorly by a thick tubercle, the tuberosity of the ischium. In the subject, the narrow extremity of a radiated ligament is attached to the spine of the ischium, while its expanded end is connected to the side of the sacrum and coccyx: hence it is named *sacro-ischiatic*, and is known by the cognomina, *lesser* and *anterior*, which serve to distinguish it from another ligament, radiated at each extremity, attached by the broader end to the posterior spinous process of the ilium, the side of the sacrum and coccyx, and by its smaller end to the inner border of the tuberosity of the ischium. This ligament is necessarily longer than the former, and more posterior: hence it is named the *posterior* or *great sacro-ischiatic* ligament. These two ligaments convert the notches into foramina, which are thence called the *superior* or *great sacro-ischiatic foramen*, and the *inferior* or *lesser sacro-ischiatic foramen*. Let us now proceed to the muscles, *fig. 4*.

The *Pyrisformis* muscle, 3., (pyrum, a pear, i. e. pear-shaped) *arises* from the anterior surface of the sacrum, by little slips that are interposed between the anterior sacral foramina. It passes out of the pelvis, through the great sacro-ischiatic foramen, and is *inserted* by a rounded tendon into the digital fossa of the trochanter major.

Immediately below the pyrisformis is a small slip of muscle, the *Gemellus superior* (gemellus, double, twin): it *arises* from the spine of the ischium, and is *inserted* into the upper border of the tendon of the obturator internus, and into the digital fossa of the trochanter major.

The *Obturator internus* arises from the inner surface of the anterior wall of the pelvis, being attached to the margin of bone around the obturator foramen, and to the obturator membrane. It passes out of the pelvis through the lesser sacro-ischiatic foramen, and is inserted by a flattened tendon into the digital fossa of the trochanter major. The lesser sacro-ischiatic notch, over which this muscle plays as through a pulley, is faced with cartilage, and provided with a synovial bursa to facilitate its movements. The tendon of the obturator is supported on each side by the two gemelli muscles (hence their names), which are inserted into the sides of the tendon, and appear to be auxiliaries or superadded portions of the obturator internus.

The *Gemellus inferior* arises from the posterior point of the tuberosity of the ischium, and is inserted into the lower border of the tendon of the obturator internus, and into the digital fossa of the trochanter major.

Placed deeply between the gemellus inferior and the quadratus femoris, may be seen the tendon of the obturator externus, becoming more superficial as it passes outwards to its insertion into the digital fossa of the trochanter major: it arises from the external surface of the obturator ligament, and from the margin of bone immediately surrounding it. (Page 18.)

The *Quadratus femoris*, 5. (square-shaped) arises from the external border of the tuberosity of the ischium, and is inserted into a rough line on the posterior border of the trochanter major, which is thence named linea quadrati.

ACTIONS. — The glutei muscles are abductors of the thigh, when they take their fixed point from the pelvis. Taking their fixed point from the thigh, they steady the pelvis on the head of the femur: this action is peculiarly obvious in standing on one leg: they assist also in carrying the leg forward, in progression. The gluteus minimus being attached to the anterior border of the trochanter major, rotates the limb slightly inwards. The gluteus medius and maximus, from their insertion into the posterior aspect of the bone, rotate the limb outwards: the latter is, moreover, a tensor of the fascia of the thigh. The other muscles rotate the limb outwards, everting the knee and foot; hence they are named external rotators.

*Vessels and Nerves of the Gluteal Region.*

<i>Arteries.</i>		<i>Nerves.</i>	
Gluteal.	{ Superficial branch. Deep superior branch. Deep inferior branch.	Gluteal.	{ Superficial. Deep superior. Deep inferior.
Ischiatic.	{ Coccygeal. Inferior gluteal. Comes nervi ischiatici.	Lesser Ischiatic.	{ Inferior gluteal. Posterior internal cutaneous. Posterior middle cutaneous. Muscular.
Internal pudic.		Great Ischiatic.	
		Internal pudic.	

Fig. 4.\*



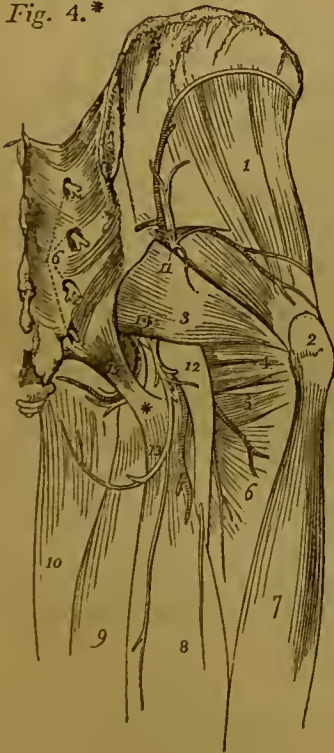

The gluteal artery and nerve (*fig. 4. 11.*) are found immediately above the pyriformis muscle; the other vessels and nerves, 12. 14., immediately beneath that muscle.

The *Gluteal artery* is a branch of the internal iliac; it passes out of the pelvis through the great sacro-ischiatic foramen, above the pyriformis muscle, and immediately divides into three branches. 1st. A *superficial* branch, directed backwards, and distributed to the gluteus maximus. 2. A *deep superior* branch, which passes along the superior curved line of the dorsum of the ilium, between the gluteus

\* *Fig. 4.* A deep posterior view of the anatomy of the hip; — showing the muscles, vessels, and nerves, which are exposed by the removal of the gluteus maximus muscle.

No. 1. The gluteus minimus muscle. 2. The trochanter major of the femur. 3. The pyriformis muscle. 4. The tendon of the obturator internus muscle, bounded above by the gemellus superior,

medius and minimus, to the anterior superior spinous process, where it terminates by anastomosing with the superficial circumflexa ilii and external circumflex arteries. It is distributed to the glutens medius and minimus muscles. 3. A *deep inferior* branch, which descends obliquely upon the gluteus minimus muscle to the trochanter major, and inosculates with the external circumflex artery.

The arteries in this region are all branches of the internal iliac within the pelvis, and the nerves are derived from the sacral plexus; hence, a part of their course cannot, at present, be seen. They all quit the pelvis through the great sacro-ischiatic foramen.

The *Ischiatic artery*, one of the terminal branches of the internal iliac, escapes from the pelvis beneath the pyriformis muscle, and passes downwards with the ischiatic nerves, in the interval between the tuberosity of the ischium and the trochanter major. It gives off three branches. 1st. *Coccygeal*, which pierces the great sacro-ischiatic ligament, and is distributed to the coccygeus and levator ani muscles, and to the integument about the coccyx. 2. *Inferior gluteal*, — several muscular branches supplying the lower part of the gluteus maximus. 3. *Comes nervi ischiatici* (companion to the ischiatic nerve), a small but long and regular branch, which accompanies the great ischiatic nerve. Besides these, branches are distributed to the neighbouring muscles, the external rotators. The ischiatic artery inosculates with all the surrounding arteries, viz. with the gluteal, internal pudic, obturator, the external and internal circumflex, and superior perforating of the profunda.

The *Internal pudic artery*, 14., the other terminal branch of the internal iliac, also issues from the pelvis,

and below by the gemellus inferior. 5. The quadratus femoris muscle. 6. The adductor magnus. 7. The vastus externus muscle. 8. The long head of the biceps. 9. The semitendinosus. 10. The gracilis. 11. The gluteal artery and nerve, escaping from the pelvis above the pyriformis muscle. 12. The great ischiatic nerve. 13. The lesser ischiatic nerve, and between the two the ischiatic artery. 14. The pudic artery and nerve. All these vessels and nerves pass out from the pelvis below the pyriformis muscle. 15. The great or posterior sacro-ischiatic ligament. \* The tuberosity of the ischium. 16. The posterior branches of the sacral nerves.



through the great ischiatic foramen below the pyriformis, to disappear immediately beneath the great sacro-ischiatic ligament, and pursue its course within the pelvis.

From the description usually given of this artery, the student might imagine that its course was extremely eccentric, going out of the pelvis and then going in. But if he refer again to his skeleton and to the subject, he will see that the artery forms the most gentle curve imaginable in this part of its course; and that its various relation to the pelvis depends entirely upon the projection inwards of the spine of the ischium, upon which the artery, with its vein and nerve, rest in this region.

Upon entering, then, the lesser ischiatic foramen, the internal pudic artery crosses the lower part of the obturator internus muscle to the ramus of the ischium, along which, and the ramus of the pubis, it ascends to the symphysis. Its branches are distributed to the perineum.

The *Veins*, as in all the secondary arteries of the body, are placed by the sides of the arteries in pairs, which are called "*venæ comites.*"

### *Nerves of the Gluteal Region.*

The *Gluteal nerve* (*fig. 4. 11., fig. 6. 2.*) is a branch of the lumbo-sacral (5th lumbar): it leaves the pelvis with the gluteal artery, and distributes filaments with each arterial branch.

The *Lesser ischiatic nerve* (*fig. 4. 13. fig. 6. 6.*) is a branch of the sacral plexus; it passes out of the pelvis through the great sacro-ischiatic foramen beneath the pyriformis muscle, and divides into four sets of branches. 1st. *Inferior gluteal*, supplying the lower part of the gluteus maximus. 2. *Internal posterior cutaneous*, a branch that winds around the tuberosity of the ischium, and supplies the integument of the perineum and of the inner and posterior side of the thigh. 3. *Middle posterior cutaneous*, one or two branches which pierce the fascia, and run down the middle of the posterior aspect of the thigh, supplying the integument. 4. The proper continuation of the nerve upon the flexor muscles as far as the popliteal region.



The *Great ischiatic nerve* (*fig. 4. 12., fig. 6. 7.*) is the largest in the body; it is formed by the sacral plexus, or rather it is a prolongation of the plexus. At its exit from the great sacro-ischiatric foramen beneath the pyriformis, it measures three quarters of an inch in breadth. It descends through the middle of the space between the trochanter major and tuberosity of the ischium into the thigh. In its course it rests on the gemellus superior tendon of the obturator internus, gemellus inferior, and quadratus femoris muscles, and in the thigh upon the adductor magnus muscle: it is covered in by the three flexor muscles of the leg. While in the gluteal region, it gives off merely a few muscular branches.

This nerve is sometimes formed of two portions, one of which pierces the pyriformis muscle. At other times, the two portions remain separate all the way down the thigh.

The *Internal pudic nerve* (*fig. 4. 14. fig. 6. 5.*), also a branch of the sacral plexus, follows the course and distribution of the internal pudic artery, giving off filaments with each of its branches.

### *Posterior Femoral Region.*

Carry an incision along the middle of the posterior aspect of the thigh, as far as the bend of the knee. Bound it in this situation by a transverse incision, and reflect the integument to either side. In the superficial fascia will be seen the two cutaneous branches of the lesser ischiatic nerve, and two or three cutaneous branches from the great ischiatic.

Upon removing the superficial fascia, the *deep fascia* will be found to be extremely thin; and, on turning it aside, we bring into view the three muscles of this region, the flexors of the leg —

Biceps.

Semi-tendinosus.

Semi-membranosus.

The *Biceps flexor cruris* (bi, double—caput, head) arises by two heads, one by a common tendon with the semi-tendinosus; the other muscular, and much shorter, from the lower two thirds of the external border of the linea aspera. This muscle forms the outer ham-string, and is *inserted* by a strong tendon into the head of the fibula.

The *Semi-tendinosus*, remarkable for its long tendon, *arises* in common with the long head of the biceps from the tuberosity of the ischium. It is *inserted* into the inner tuberosity of the tibia.

These two muscles must be dissected from the tuberosity of the ischium to bring into view the origin of the next.

The *Semi-membranosus*, remarkable for the tendinous expansion upon its anterior and posterior surfaces, *arises* from the tuberosity of the ischium, in front of the common origin of the two preceding muscles. It is *inserted* into the posterior part of the head of the tibia; at its insertion, the tendon splits into three portions, one of which is inserted in a groove on the inner side of the head of the tibia, beneath the internal lateral ligament. The second is continuous, with an aponeurotic expansion that binds down the popliteus muscle: the popliteal fascia; and the third turns upwards and outwards to the external condyle of the femur, forming the posterior ligament of the knee-joint (ligamentum posticum Winslowii).

The tendons of the two last muscles, viz., the semi-tendinosus and semi-membranosus, with those of the gracilis and sartorius, form the inner hamstring.

If the semi-membranosus muscle be turned down from its origin, the student will bring into view the broad and radiated expanse of the adductor magnus, upon which the three flexor muscles above described rest.

**ACTIONS.**— These three hamstring muscles are the direct flexors of the leg upon the thigh; and, by taking their origin from below, they balance the pelvis on the lower extremities.

#### *Arteries of the Posterior Femoral Region.*

The *Arteries* of this region are the terminal branches of the external and internal circumflex, the three perforating, the termination of the profunda femoris and the popliteal.

The branches of the *external circumflex* are seen piercing the upper part of the vastus externus, to inosculate with the internal circumflex, ischiatic, and superior perforating arteries. The *internal circumflex* makes its appearance between the upper border of the adductor

magnus, and the lower border of the quadratus femoris. It inosculates with the external circumflex, ischiatic, and superior perforating arteries.

The three perforating arteries emerge on the posterior aspect of the thigh, by passing through tendinous arches between the adductor magnus and the linea aspera. They anastomose with each other, with the circumflex and ischiatic arteries above, and with the articular branches of the popliteal below. The profunda escapes through the adductor magnus, close to the linea aspera, and is protected from pressure by a tendinous arch, which is thrown across the bone. It makes its appearance at about an inch above the commencement of the popliteal artery.

The *Nerves* in this region are the greater and lesser ischiatic. The continuation of the lesser ischiatic is seen upon the semi-tendinosus muscle.

The *Great ischiatic nerve* (*fig. 6. 7.*) runs down the middle of the posterior femoral region, being situated between the flexor muscles and the adductor magnus. At the lower third of the thigh it divides into two nerves of nearly equal size, the *popliteal*, 9., and *peroneal*, 8. Its branches are simply muscular and cutaneous.

### *Popliteal Region.*

The lower part of the posterior femoral region is a surgical region of some importance, the popliteal. We shall, therefore, describe it separately.

The popliteal region (*fig. 5.*) is a diamond-shaped space, bounded above on each side by the two hamstrings 1. 2., and below by the two heads, 3. 3., of the great muscle of the calf, the gastrocnemius. On dissecting back the integument, a large vein, 8., which runs up the middle of the posterior part of the leg, *the external saphenous*, is seen between the layers of the superficial fascia. To this several cutaneous veins converge, which must be divided in making an incision for the purpose of reaching the artery. If the superficial fascia be dissected away, the external saphenous vein will be seen passing through an oval foramen in the deep popliteal fascia, to terminate in the popliteal vein.



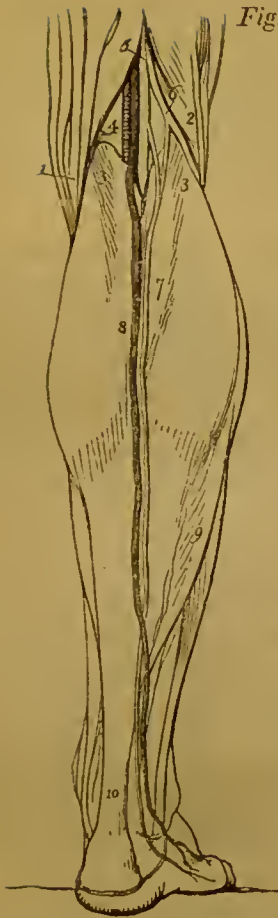

Fig. 5.\*

The *deep popliteal fascia* is thin, and will be removed without being observed, unless the dissector proceed cautiously. It is a part of the common deep fascia investing the entire limb. Beneath the deep fascia is a quantity of adipose substance which fills up the whole popliteal space, from the bone and joint to the surface, and protects and supports the popliteal vessels and nerves.

It will be recollected, that at the upper part of this popliteal space the great ischiatic nerve divides into two branches of nearly equal size — the popliteal and peroneal. The popliteal, 4., runs along the middle line of this space, from apex to apex of its diamond-shaped area. It is placed near to the surface, and is easily found on slightly separating the adipose tissue. This nerve divides the region into two equal halves: in the external one will be found two small nerves, branches of the popliteal and peroneal, called *communicans poplitei* and *communicans*

\* Fig. 5. The popliteal region, and the superficial anatomy of the calf of the leg.

No. 1. The inner hamstring. 2. The outer hamstring. 3, 3. The two heads of the gastrocnemius muscle. 4. The popliteal artery, vein, and nerve, in their relative position from within outwards; the artery being the deepest, next the vein, and the nerve quite superficial. 5. The termination of the ischiatic nerve dividing into the popliteal nerve, and 6. the peroneal. 7. The external saphenous nerve, formed by the union of the *communicans peronei*, from the peroneal, and *communicans poplitei* from the popliteal nerve. 8. The external saphenous vein. 9. The outer border of the soleus muscle. 10. The tendo Achillis.



*peronei*, and the peroneal nerve itself, 6., lying along the tendon of the biceps muscle.

To the *inner* side of the popliteal nerve, at a variable depth, is the *popliteal vein*, to which the external saphenous vein will serve as a guide, and to the *inner* side of the vein, and still deeper, resting on the femur, is the *popliteal artery*.

*Operation.* — In what then does the operation for tying this artery consist? — John Hunter's operation, as it is frequently called, in compliment to that great surgeon, for it was his excellent knowledge of practical anatomy, that bestowed upon surgery this valuable discovery for the cure of aneurism. Why! it consists in making a longitudinal incision along the middle of the popliteal space, which shall divide the *integument*, the *superficial fascia*, remembering the external saphenous vein, the *deep fascia*, then cautiously making your way through the adipose substance, a little to the inner side of the middle line, down to the artery, hooking around it with the aneurismal needle, and tying the ligature.

In the upper part of the popliteal space, the artery lies comparatively superficially; and is altogether to the inner side of the popliteal nerve. In the middle portion it is deepest: and between the heads of the *gastrocnemius*, it again becomes superficial, but is crossed by numerous muscular branches, both of the artery and nerve, which would greatly interfere with the progress of an operation.

The *floor* of the popliteal space is formed by the expanded inferior extremity of the femur, by the knee-joint, and by the popliteal muscle immediately below the joint.

The *Popliteal artery* (*fig. 4. 5.*) runs obliquely outwards, through the middle of the popliteal space, *from* the tendinous opening in the adductor magnus, *to* the lower border of the popliteus muscle, where it divides into the anterior and posterior tibial arteries.

*RELATIONS.* — It rests first on the femur, then on the posterior ligament of the knee-joint, then on the fascia covering the popliteus muscle: superficial and external to it is the popliteal vein, and still more superficial and external, the popliteal nerve.



Plan of the *relations* of the popliteal artery.

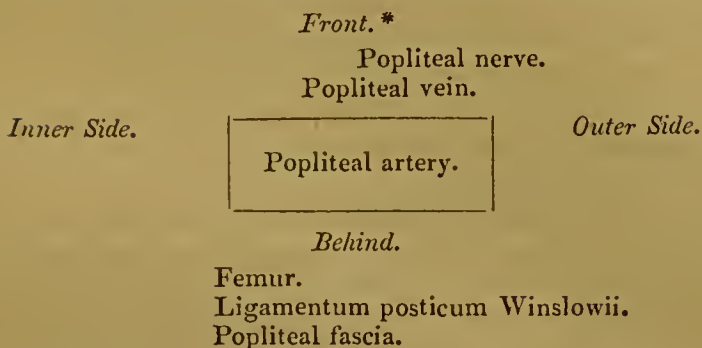

## Branches :

Superior external articular,  
 ——— internal articular,  
 Azygos articular,  
 Inferior external,  
 ——— internal,  
 Sural.

The *Superior articular* arteries, *external* and *internal*, wind around the femur immediately above the condyles, to the front of the knee-joint, anastomosing with each other, with the external circumflex, the anastomotica magna, the inferior articular and the recurrent of the anterior tibial. The external passes beneath the tendon of the biceps, and the internal through an arched opening beneath the tendon of the adductor magnus.

The *Azygos articular* artery pierces the posterior ligament of the joint, ligamentum posticum Winslowii, and supplies the synovial membrane, in its interior.

The *Inferior articular* arteries wind around the head of the tibia, immediately below the joint, and anastomose with each other, the superior articular arteries, and the recurrent of the anterior tibial. The external passes beneath the two external lateral ligaments of the joint, and the internal beneath the internal lateral ligament.

The *Sural* arteries (sura, the calf) are muscular branches of large size and variable number, distributed to the gastrocnemius and soleus muscles.

\* This expression, as in all cases of dissection of the posterior aspect of a limb, has relation to the dissector, and not to the limb itself.

The *Popliteal nerve* (*fig. 5. 4., fig. 6. 9.*) runs through the middle of the popliteal space, from the division of the great ischiatic nerve to the lower border of the popliteus muscle, where it passes with the artery beneath the arch of the soleus, and becomes the posterior tibial nerve. It is superficial in the whole of its course, and lies externally to the vein and artery.

Its *branches* are *muscular* or *sural* (*fig. 6. 10.*), which are distributed to the muscles of the calf; and the *communicans poplitei*, which unites with a similar branch, *communicans peronei*, from the peroneal nerve, to form the external saphenous nerve, *fig. 5. 7., fig. 6. 16.*

The *Peroneal nerve* (*fig. 5. 6., fig. 6. 8.*) descends by the side of the tendon of the biceps to the head of the fibula, pierces the origin of the peroneus longus muscle, and divides into two branches, the anterior tibial, *fig. 6. 13.*, and musculo-cutaneous, 14. It gives off but one branch in its course, the *communicans peronei*, which unites with the *communicans poplitei*.

### *Dissection of the Leg.*

The leg is naturally divided into three regions, *anterior tibial, fibular, and posterior tibial*. Each region is composed of its appropriate muscles, vessels, and nerves. Those of the anterior tibial region may be thus arranged:

#### *Superficial to the fascia.*

Tibial recurrent artery,  
Peroneal cutaneous nerve,  
Internal saphenous vein,  
Internal saphenous nerve.

#### *Beneath the fascia.*

Tibialis anticus,  
Extensor longus digitorum,  
Peroneus tertius,  
Extensor proprius pollicis,  
Anterior tibial artery,  
Anterior tibial nerve.

The student will find it convenient, before commencing the dissection of the leg, to separate the limb from the rest of the body, by dividing the muscles, and sawing across the femur at about its middle. This step is better than disarticulating at the hip-joint, as it gives him an opportunity, at an after period, of studying the ligaments of the hip. The dissection of the anterior tibial region is to be commenced by carrying an incision along the middle of the leg, midway between the tibia and the fibula, from the knee to the ankle, and bounding it inferiorly by a transverse incision, extending from one malleolus to

the other. And to expose the tendons on the dorsum of the foot, the longitudinal incision may be carried onwards to the outer side of the base of the great toe, and be terminated by another incision directed across the heads of the metatarsal bones.

When the integument of these two regions has been turned aside, a small artery must be sought for near the head of the tibia, which pierces the deep fascia, and turns upwards upon the knee-joint, to inosculate with the articular arteries. This is the *recurrent branch* of the *anterior tibial* artery.

The *superficial fascia* may now be dissected from off the deep fascia. At the lower third of the leg, this separation must be conducted with care, for two nerves of considerable size will be found piercing the deep fascia near to the fibula, and running downwards in the superficial fascia to the dorsum of the foot. These are the *peroneal cutaneous nerves* (*fig. 6. 15.*), the cutaneous division of the musculo-cutaneous branch of the peroneal. These branches must be traced with care, following each filament, and separating it from the adhering cellular tissue. They are distributed to all the toes. The *external*, the larger of the two, will be found supplying three toes and a half; the *internal*, the great toe, and one half the second.

If the inner flap of the integument in the leg be dissected farther back, so as to expose the inner condyle of the femur and the superficial fascia behind the tibia and internal malleolus, the course of a vein of considerable size will be exposed in its entire length. Below, it will be seen resting on the internal malleolus, and collecting its blood by numerous small branches from the inner side of the dorsum of the foot. This is the commencement of the *internal saphenous vein*. It next runs upwards along the inner side of the leg, behind the inner condyle of the femur, and may be traced along the inner side of the thigh (*fig. 1. 9.*) to the saphenous opening.

Immediately beneath the inner condyle of the femur, the *internal saphenous nerve* (*fig. 2. 11.*), a branch of the anterior crural, will be seen piercing the deep fascia, after having passed between the tendons of the sartorius and gracilis muscles. The nerve descends by the side of the of vein, giving off cutaneous branches in its course, crosses

the inner malleolus, and is distributed to the inner side of the foot and great toe, and communicates with the internal cutaneous branch of the fibular cutaneous.

The *deep fascia* is strong and tendinous, and firmly attached to the tibia and fibula. By its internal surface it gives origin to the muscles of this region, and between the two malleoli it forms a dense band, called *anterior annular ligament*, which binds down the tendons of the extensor muscles in their passage forwards to the dorsum of the foot.

An incision may now be made through the deep fascia, in the course of a line drawn from the midpoint between the head of the fibula and spine of the tibia, to midway between the inner and outer malleolus. This will mark the course of the anterior tibial artery: and an incision made in any part of this line will expose that vessel in its course between the muscles. The structures to be divided, are the same as in any other part of the body. (Vide Introduction, page 1.)

The deep fascia is easily separated from the muscles in the lower part of the leg, but above it is closely connected to them, and cannot be removed without dividing some of their fibres.

*Muscles of the anterior tibial region :*

Tibialis anticus,  
Extensor communis digitorum,  
Peroneus tertius,  
Extensor proprius pollicis.

The *Tibialis anticus* muscle (flexor tarsi tibialis) arises from the upper two thirds of the tibia, from the interosseous membrane, and from the deep fascia; its tendon passes through a distinct sheath in the annular ligament, and is *inserted* into the inner side of the internal cuneiform bone, and base of the metatarsal bone of the great toe.

The *Extensor longus digitorum* arises from the head of the tibia, from the upper three fourths of the fibula, from the interosseous membrane, and from the deep fascia. Below it divides into four tendons, which pass beneath the annular ligament, to be *inserted* into the second and third phalanges of the four lesser toes. The mode of insertion of the extensor tendons, both in the hand and in the foot,



is remarkable (*fig. 9.*); each tendon spreads into a broad aponeurosis over the first phalanx; this aponeurosis divides into three slips, the middle one is inserted into the base of the second phalanx, and the two lateral slips are continued onwards to be inserted into the base of the third.

The *Peroneus tertius* (flexor tarsi fibularis) arises from the lower fourth of the fibula, and is inserted into the base of the metatarsal bone of the little toe. Although it appears to be merely a part of the extensor longus digitorum, it may be looked upon as analogous to the flexor carpi ulnaris of the fore-arm. Sometimes it is altogether wanting.

The *Extensor proprius pollicis* lies between the tibialis anticus and extensor longus digitorum. It arises from the lower two thirds of the fibula and interosseous membrane. Its tendon passes through a distinct sheath in the annular ligament, and is inserted into the base of the last phalanx of the great toe.

**ACTIONS.**—The tibialis anticus and peroneus tertius are direct flexors of the tarsus upon the leg, acting in conjunction with the tibialis posticus, and peroneus longus and brevis: they direct the foot either inwards or outwards, and preserve its flatness in progression. The extensor longus digitorum, and extensor proprius pollicis, are direct extensors of the phalanges: but continuing their action, they assist the tibialis anticus and peroneus tertius, in flexing the entire foot upon the leg. Taking their origin from below, they increase the stability of the ankle.

*Anterior tibial artery.*—We have seen in a previous section, that the popliteal artery divides into the anterior and posterior tibial. The *anterior tibial* passes forwards between the two heads of the tibialis posticus muscle, then through the opening in the upper part of the interosseous membrane, to the anterior tibial region. From this point it runs down the anterior aspect of the leg to the ankle joint.

**RELATIONS.**—It rests upon the interosseous membrane, the lower part of the tibia, and the anterior ligament of the joint. In the upper third of its course it is situated between the tibialis anticus and extensor communis digitorum, lower down between the tibialis anticus and



extensor proprius pollicis; and just before it reaches the ankle it is crossed by the tendon of the extensor proprius pollicis, and becomes placed between that tendon and the tendons of the extensor longus digitorum.

Plan of the *relations* of the anterior tibial artery.



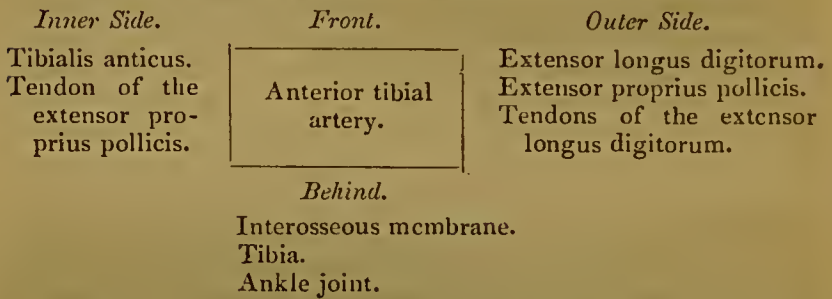

*Operations.*—The anterior tibial artery may be tied in any part of its course after it has escaped through the opening in the interosseous membrane, by making an incision in the direction of a line drawn from the midpoint, between the anterior border of the tibia and fibula in the upper third of the leg, to the middle of the ankle.

The operation in the upper third of the course of the artery is one of considerable difficulty, — 1st. On account of the absence of any positive guide to the interspace between the tibialis anticus and extensor longus digitorum muscles; 2d. On account of the great depth of the artery; and 3dly. On account of the unyielding nature of the deep fascia, which constricts the external orifice of the wound. In consequence of these impediments, the artery is never operated upon in this situation, excepting for the purpose of securing both ends of the vessel in accidental wounds. The incision in the integument and deep fascia must be four or five inches in length. The artery has a vein to either side, *venæ comites*; the nerve lies to its outer side.

In the middle third of the leg, the incision is to be made in the same direction, and between three and four inches in length. The structures to be divided, are the *integument, superficial fascia, and deep fascia.* Then the interspace between the tibialis anticus and extensor proprius pollicis is to be found, and the two muscles separated. Lying at the bottom of the interval between them, and supported by the interosseous membrane, will be seen the artery, accompanied by its *venæ comites*, and having the anterior tibial nerve resting upon it. The nerve is to be drawn carefully aside, the sheath of the vessels opened, and the ligature conveyed, by means of the aneurism needle, around the artery.

In the lower third of the leg, an incision in the same direction, but two inches in length, will suffice. The structures to be cut through are the same as in the former operation. The artery will be found resting on the bone, between the tendons of the tibialis anticus and extensor longus digitorum, or nearer to the ankle, between the tendons of the extensor longus digitorum and extensor proprius pollicis,

The relations to the veins are the same; the nerve lies to its outer side.

The *Branches* of the anterior tibial artery are the following: —

Anterior tibial	{	Recurrent, Muscular, External malleolar, Internal malleolar.
-----------------	---	---

The *Recurrent* branch passes upwards to the front of the knee-joint upon which it is distributed, anastomosing with the articular arteries. It pierces the origin of the tibialis anticus muscle.

The *Muscular* branches supply the muscles of this region.

The *Malleolar arteries* are distributed to the ankle joint; the *external* passing beneath the tendons of the extensor longus digitorum and peroneus tertius, and inosculating with the anterior peroneal artery; the *internal* beneath the tendons of the extensor proprius pollicis and tibialis anticus, inosculates with branches of the posterior tibial artery.

The *Anterior tibial nerve* (fig. 6. 13.) commences at the bifurcation of the peroneal upon the head of the fibula, and passes beneath the upper part of the extensor longus digitorum, to reach the outer side of the anterior tibial artery, just as that vessel has passed through the opening in the interosseous membrane. It descends with the artery, lying at first to its outer side, and then in front of it, and near the ankle becomes again placed to its outer side. It supplies the muscles of the anterior tibial region, and terminates in the dorsalis pedis nerve.

#### *Dorsal Region of the Foot.*

The deep fascia in this region is extremely thin, and can hardly be said to exist: the muscles on the dorsum of the foot are,

Extensor brevis digitorum,

4 Dorsal interossei { bicipital { 1 adductor,  
3 abductors.

The *Extensor brevis digitorum* muscle arises from a tubercle on the outer side of the os calcis, crosses the



foot obliquely, and terminates in four tendons, the innermost of which is *inserted* into the base of the first phalanx of the great toe, and the other three into the sides of the long extensor tendons of the second, third, and fourth toes.

The *Dorsal interossei* muscles are placed between the metatarsal bones; they resemble the analogous muscles in the hand in *arising* by two heads from the adjacent sides of the metatarsal bones; their tendons are *inserted* into the base of the first phalanx, and into the digital expansion of the tendons of the long extensor.

The *First dorsal interosseous* is *inserted* into the inner side of the second toe, and is therefore an *adductor*; the other three are *inserted* into the outer side of the second, third and fourth toes, and are therefore *abductors*.

Communicating arteries (perforantes), between the dorsum and sole of the foot, pass between the bifid origins of these muscles.

The *Artery* of the dorsum of the foot, *Dorsalis pedis*, is the continuation of the anterior tibial; it runs along the dorsum of the foot, from the ankle to the base of the metatarsal bone of the great toe: here it divides into two branches, the *communicating*, which passes between the two heads of the first dorsal interosseous, and inosculates with the termination of the external plantar artery and the *dorsalis hallucis*, which runs forwards upon the first dorsal interosseous muscle, and at the base of the first phalanx divides into two branches, which supply the adjacent sides of the great and second toes.

RELATIONS.—The *dorsalis pedis* is situated along the outer border of the tendon of the extensor proprius pollicis; on its fibular side is the tendon of the extensor longus digitorum, and near to its termination it is crossed by the inner tendon of the extensor brevis digitorum.

Plan of the *relations* of the dorsalis pedis artery.*In Front.*

Deep fascia.  
 Inner tendon of the extensor  
 brevis digitorum.

*Inner Side.*

Tendon of the ex-  
 tensor proprius  
 pollicis.

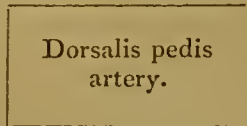

*Outer Side.*

Tendon of the extensor  
 longus digitorum.  
 Border of the extensor  
 brevis digitorum.

Bones of the tarsus, with  
 their ligaments.

*Operation.* — The dorsalis pedis artery is to be exposed, by making an incision two inches in length along the external border of the tendon of the extensor proprius pollicis muscle, beginning at the ankle joint. The artery, accompanied by its two veins and nerve, rests upon the bones of the tarsus, between the tendons of the extensor proprius pollicis and extensor longus digitorum. Near to the base of the metatarsal bones it is crossed by the innermost tendon of the extensor brevis digitorum.

## BRANCHES :

Dorsalis pedis,  
 Tarsea,  
 Metatarsea, — interosseæ,  
 Communicating,  
 Dorsalis hallucis, — collateral digital.

The *Tarsea* arches transversely across the tarsus, supplying the articulations of the tarsal bones and the outer side of the foot; it anastomoses with the external malleolar and posterior peroneal arteries.

The *Metatarsea* forms an arch across the base of the metatarsal bones, and supplies the outer side of the foot; it sends branches (interosseæ) to the dorsal interossei muscles, and receives communicating branches (perforantes) from the plantar arch.

The *Nerves* supplying the dorsum of the foot are five in number :

Internal peroneal cutaneous,  
 External peroneal cutaneous,  
 Anterior tibial,  
 External saphenous,  
 Internal saphenous.



The *Peroneal cutaneous* nerves have been described at page 45.; they communicate with the three other nerves.

The *Anterior tibial* nerve accompanies the dorsalis pedis artery, supplying the extensor brevis digitorum and the great toe, and communicates with the internal peroneal cutaneous.

The *External saphenous* nerve passes from the posterior part of the leg behind the outer malleolus, and is distributed to the outer border of the foot, accompanying the branches of the external saphenous vein. This nerve usually communicates with the external peroneal cutaneous by means of a large branch.

The *Internal saphenous* nerve crosses the inner ankle by the side of the internal saphenous vein, and is distributed to the inner border of the foot and great toe. It sends, or receives, a communicating branch from the internal peroneal cutaneous.

#### *Fibular Region.*

If the leg be turned upon its inner side, and the deep fascia be removed from over the fibula, two muscles will be exposed which arise from that bone; these are the peroneus longus and brevis.

The *Peroneus longus* (*περονη*, fibula, extensor tarsi fibularis longior) *arises* from the upper third of the fibula: its tendon passes behind the outer malleolus to a groove in the cuboid bone, through which it proceeds obliquely across the foot to be *inserted* into the base of the metatarsal bone of the great toe. A sesamoid bone is developed in that part of the tendon which is lodged in the groove of the cuboid bone.

The *Peroneus brevis* (extensor tarsi fibularis brevior) *arises* from the lower two thirds of the fibula, passes behind the external malleolus, with the tendon of the preceding muscle, and is *inserted* into the base of the metatarsal bone of the little toe.

**ACTIONS.** — The peronei muscles are extensors of the foot conjointly with the tibialis posticus. They antagonise the tibialis anticus and peroneus tertius, which are flexors of the foot. The whole of these muscles acting together tend to maintain the flatness of the foot, so necessary to security in walking.



There is no artery in this region; but if the peroneus longus be carefully turned down from its origin, the peroneal nerve and its branches will be exposed.

Fig. 6.\*



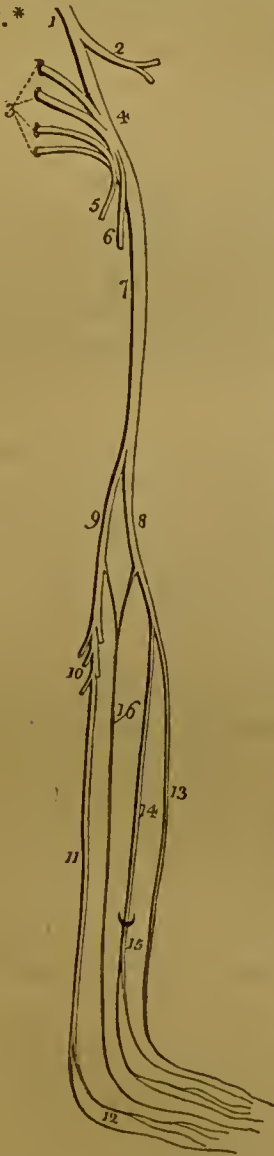

The *Peroneal nerve* (fig. 6. 8.) descends from the division of the great ischiatic nerve, along the tendon of the biceps, to the head of the fibula, where it pierces the origin of the peroneus longus muscle. At this point it divides into two branches, anterior tibial, 13., and musculo-cutaneous, 14.

The *Anterior tibial nerve*, 13. passes through the upper part of the extensor longus digitorum muscle, and accompanies the anterior tibial artery, lying at first to the outer side and then resting upon that vessel. Upon the dorsum of the foot it lies by the side of the dorsalis pedis artery, and is distributed to the adjoining sides of the great and second toes, after having supplied the muscles on the dorsum of the foot.

The *Musculo-cutaneous nerve*, 14. passes for a short distance between the peroneus longus and extensor longus digitorum, both of which muscles it supplies; hence its title "musculo." At the lower third of the leg it

\* Fig. 6. A diagram showing the formation and branches of the sacral plexus.

No. 1. The lumbo-sacral nerve, descending to join the sacral plexus, and giving off a large branch, 2. The gluteal nerve. 3. The anterior branches of the four upper sacral nerves. 4. The sacral plexus. 5. The internal pudic nerve. 6. The lesser ischiatic nerve. 7. The great ischiatic nerve. 8. The peroneal nerve. 9. The

pierces the deep fascia, and divides into the two peroneal cutaneous nerves of the foot; hence "cutaneous."

The *Peroneal cutaneous nerves*, 15., are distributed to the integument on the dorsum of the foot, and to all the toes; the *internal* supplying one and a half, and the *external* three and a half.

### *Posterior Tibial Region.*

This region is best dissected by making an incision from the middle of the popliteal space, down the middle of the posterior part of the leg, to the tuberosity of the os calcis, bounding it inferiorly by a transverse incision to each malleolus. Turning aside the two flaps of integument, the superficial fascia is brought into view, and between its two layers in the middle line of the calf, the external saphenous vein and nerve.

The *External saphenous vein* (*fig. 5. 8.*) commences by small branches on the outer border of the foot, ascends *behind* the external malleolus towards the groove between the two bellies of the gastrocnemius, and terminates by piercing the deep fascia in the middle of the popliteal space, and opening into the popliteal vein.

The *External saphenous nerve* (*fig. 5. 7. fig. 6. 16.*) will be found lying by the side of this vein. It is formed by the union of two branches, *communicans poplitei* and *communicans peronei*, from the two divisions of the great ischiatic nerve. The nerve thus formed pierces the deep fascia below the fleshy part of the gastrocnemius muscle, and descends by the side of the external saphenous vein, supplying the integument in its course to the outer border of the foot to which its branches are distributed, communicating with the external peroneal cutaneous nerve.

The *Deep fascia*, in the upper part of this region, is thin: below it becomes thicker. It is connected on each side with the tibia and fibula, and at the ankle forms the internal and external annular ligaments. If the deep

popliteal nerve. 10. Its sural branches. 11. The posterior tibial nerve, dividing inferiorly into the two plantar nerves 12. 13. The anterior tibial nerve. 14. The musculo-cutaneous nerve, its muscular portion. 15. Its cutaneous portion. 16. The external saphenous nerve, formed by the union of the *communicans poplitei*, and *communicans peronei*.

fascia be turned aside, the three muscles forming the superficial group of this region will be brought into view —

Gastrocnemius,  
Plantaris,  
Soleus.

The *Gastrocnemius* (γαστροκνήμιον, the bellied part of the leg) *arises* by two heads from the two condyles of the femur, the inner head being the longest. They unite to form the beautiful muscle so characteristic of this region of the limb. It is *inserted*, by means of the tendo Achillis, into the lower part of the tuberosity of the os calcis, a synovial bursa being placed between the tendon and the upper part of the tuberosity. The gastrocnemius must be removed from its origin, and turned down, in order to expose the next muscle.

The *Plantaris* (planta, the sole of the foot), an extremely diminutive muscle, situated between the gastrocnemius and soleus, *arises* from the outer condyle of the femur, and is *inserted*, by its long and delicately slender tendon, into the tuberosity of the os calcis, by the side of the tendo Achillis.

The *Soleus* (solea, a sole) is the broad muscle upon which the plantaris rests. It *arises* from the head and upper third of the fibula, from the oblique line, and middle third of the tibia. Its fibres converge to the tendo Achillis, by which it is *inserted* into the tuberosity of the os calcis.

Between the fibular and tibial origins of this muscle is a tendinous arch, beneath which the popliteal vessels and nerve pass into the leg. The soleus muscle must now be divided along its extensive origin, and turned down.

**ACTIONS.** — The three muscles of the calf draw powerfully on the os calcis, and lift the heel; continuing their action, they raise the entire body. This action is attained by means of a lever of the second power, the fulcrum (the toes) being at one end, the weight (the body supported on the tibia) in the middle, and the power (these muscles) at the other extremity.

They are therefore the walking muscles, and perform all movements that require the support of the whole body

from the ground, as dancing, leaping, &c. Taking their fixed point from below, they steady the leg upon the foot.

#### DEEP GROUP.

An *Intermuscular fascia* serves to separate the superficial from the deep group, and by its strong attachments to the bones at each side, binds down the muscles closely in their places. On removing this fascia, the muscles are brought clearly into view —

Popliteus,  
Flexor longus pollicis,  
Flexor longus digitorum,  
Tibialis posticus.

The *Popliteus* muscle (poples, the ham of the leg) forms the floor of the popliteal region at its lower part, and is bound tightly down by a strong fascia derived from the middle slip (page 39.) of the tendon of the semi-membranosus muscle. It *arises* by a rounded tendon from a deep groove on the outer side of the external condyle of the femur, beneath the external lateral ligament. It spreads obliquely over the head of the tibia, and is *inserted* into the surface of bone above its oblique line. This line is often called, from being the limit of insertion of the popliteus muscle, popliteal line.

The *Flexor longus pollicis* is the most superficial of the three next muscles. It *arises* from the lower two thirds of the fibula, passes through a distinct tendinous canal into the sole of the foot, and is *inserted* into the base of the last phalanx of the great toe.

The *Flexor longus digitorum* (perforans) *arises* from the surface of the tibia, immediately below the popliteal line. Its tendon passes through a sheath common to it and the tibialis posticus behind the inner malleolus into the sole of the foot, where it divides into four tendons, which are *inserted* into the base of the last phalanx of the four lesser toes, perforating the tendons of the flexor brevis digitorum.

The flexor longus pollicis must now be removed from its origin, and the flexor longus digitorum drawn aside, to bring into view the entire extent of the tibialis posticus.

The *Tibialis posticus* (extensor tarsi tibialis) lies upon







*Operation.* — One of the most difficult operations in the entire body is the ligature of the posterior tibial artery, in the upper third of its course. It is happily one hardly ever required, excepting in the case of accidental wound, where both extremities of the vessel must be secured. An incision, five or six inches in length, is made parallel with the inner border of the tibia, and about half an inch distant. This will divide the *integument, superficial fascia, and deep fascia*; the border of the gastrocnemius is then to be held aside, and another incision of the same extent with the preceding made through the soleus down to the intermuscular fascia. When the intermuscular fascia is clearly exposed, it may be slit up. The artery, with its venæ comites and nerve, lie immediately beneath it, near the middle line of the leg, and resting upon the tibialis posticus muscle. The nerve lies upon the artery, or directly to its outer side.

At the ankle, an incision two inches in length is sufficient. It must be directed obliquely from the inner border of the tendo Achillis, to the point of the internal malleolus, or in the opposite direction, as may be most convenient. It will divide the *integument, superficial fascia, and deep fascia*. The next step, in the living subject, would be to feel for the pulsation of the artery; but, in the dead, the student will find the sheath containing the vessels at about three quarters of an inch from the edge of the malleolus. The nerve lies to the outer side of the artery. If the student open a sheath lying immediately under cover of the malleolus, he will find it to contain the tendons of the flexor longus digitorum and tibialis posticus muscles. And if he get too near to the tendo Achillis, he will open the sheath of the tendon of the flexor longus pollicis.

*BRANCHES.* — The *Peroneal artery* is given off from the posterior tibial, at about two inches below the lower border of the popliteus muscle; it inclines outwards, and runs along the inner border of the fibula to its lower third, where it divides into its two branches, anterior and posterior peroneal.

*RELATIONS.* — It rests upon the tibialis posticus, and is covered in by the flexor longus pollicis, having the fibula to its outer side.

Plan of the *relations* of the peroneal artery.

*In Front.*

Intermuscular fascia.  
Flexor longus pollicis.



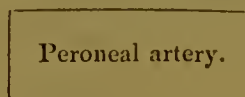

*Outer Side.*  
Fibula.

*Behind.*

Tibialis posticus.

*Operation.* — From the very deep position of the fibular artery beneath the flexor longus pollicis muscle, and behind the fibula, this is a very difficult operation. This may well be conceived, when it is recollected that it has been proposed to saw away a portion of the bone to reach the artery. Like the operation on the upper part of the tibial arteries, it is not likely to be required excepting in the case of accidental wound. The operation is performed in the middle third of the leg, previously to the division of the artery into the anterior and posterior peroneal. An incision, four or five inches in length, must be made parallel with and at about an inch distant from the fibula, the integument, superficial and deep fascia, being drawn aside. The soleus and intermuscular fascia must be divided to the same extent. The flexor longus pollicis is then to be separated from the fibula, and drawn outwards. Beneath this muscle, by the side of the fibula, will be found the artery. It has no accompanying nerve.

The *Anterior peroneal* artery, at the lower third of the leg, pierces the interosseous membrane, and is distributed on the front of the outer malleolus, anastomosing with the external malleolar and tarsal arteries.

The *Posterior peroneal* continues onwards to the posterior aspect of the outer malleolus, anastomosing with the anterior peroneal, tarsal, external plantar, and posterior tibial arteries.

The *Muscular branches* are distributed to the muscles in the course of the posterior tibial artery.

The *Posterior tibial nerve*, which is the only nerve in this region, is a continuation of the popliteal: it lies at first to the outer side of the artery, rests upon it in the middle of its course, and then gets to its outer side again, in which situation it enters the sole of the foot.

### *Sole of the Foot.*

*Dissection.* — The sole of the foot is best dissected by carrying an incision around the heel, and along the inner and outer borders of the foot, to the great and little toes. This incision should divide the integument and superficial fascia, and both together should be dissected from the deep fascia, as far forward as the base of the phalanges, where they may be removed from the foot altogether.

The *Superficial fascia* is closely adherent to the integument; and, when thus turned up, has the appearance of a dense cushion of fat held down at numerous points by strong cellular tissue.

The *Deep, or plantar fascia*, is a beautiful structure stretched between the under surface of the tuberosity of the calcaneum and the bases of the first phalanges of the

toes. It thus serves a double purpose, being mainly instrumental in preserving the convexity of the arch of the foot, while it protects from injurious pressure the soft parts between it and the bones. This fascia is divided into three portions, a middle and two lateral. The *middle portion* is very dense, and is made up of strong tendinous fibres, closely interlaced with each other. It occupies the middle of the sole, and terminates towards the toes in five slips. Each of these slips is subdivided into two smaller slips, which are inserted into the sides of the base of the first phalanx of each toe, and give passage to the flexor tendons. The *lateral portions* are comparatively thin. They cover the muscles on the sides, and are continuous with the deep fascia on the dorsum of the foot. At the junction of the middle with the lateral portions, two septa are sent inwards, and are attached to the under surface of the tarsal bones. These two partitions divide the muscles into three groups, a middle and two lateral.

The lateral portions of the plantar fascia are easily removed from the muscles. The middle portion must be divided through its middle, and each extremity raised separately; the anterior towards the toes, from which it may be divided; the posterior towards the os calcis: this, however, cannot be effected without dividing many of the muscular fibres of the flexor brevis digitorum, which arise from the surface of the fascia.

The muscles of the sole of the foot may be arranged in four layers: —

*First Layer.*

Abductor pollicis,  
Abductor minimi digiti,  
Flexor brevis digitorum.

*Second Layer.*

Tendon of the flexor longus pollicis,  
Tendons of the flexor longus digitorum,  
Accessorius,  
Lumbricales (4).

*Third Layer.*

Flexor brevis pollicis,  
Adductor pollicis,

Flexor brevis minimi digiti,  
Transversus pedis.

*Fourth Layer.*

Three plantar interossei (all adductors).

The *Abductor pollicis* lies along the inner border of the foot; it *arises* by two heads, between which the tendons of the long flexors, arteries, veins, and nerves enter the sole of the foot. One head *arises* from the inner side of the tuberosity of the os calcis, the other from the internal annular ligament and tuberosity of the scaphoid bone. *Insertion*, into the base of the first phalanx of the great toe.

The *Abductor minimi digiti* lies along the outer border of the sole of the foot. It *arises* from the outer side of the os calcis, and from the base of the metatarsal bone of the little toe, and is *inserted* into the base of the first phalanx of the little toe.

The *Flexor brevis digitorum* (perforatus) is placed between the two preceding muscles. It *arises* from the under surface of the os calcis and plantar fascia, and is *inserted* by four tendons into the base of the second phalanx of the four lesser toes. Each tendon divides, previously to its insertion, to give passage to the tendon of the long flexor: hence its cognomen perforatus.

These muscles are to be divided posteriorly from their origin, and anteriorly through their tendons, and removed. This will bring into view the second layer, and the external plantar artery and nerve, which lie obliquely across it.

At the point where the tendons of the long flexors cross each other, a communicating slip is sent between them, which associates their action.

The *Musculus accessorius* *arises* by two slips from either side of the tuberosity of the os calcis; the inner slip being fleshy, the outer tendinous. It is *inserted* into the outer side of the tendon of the flexor longus digitorum.

The *Lumbricales* (lumbricus, an earthworm) are four little muscles *arising* from the tibial side of the tendons of the flexor longus digitorum, and *inserted* into the expansion of the extensor tendons, and into the base of the first phalanx of the four lesser toes.



*Dissection.* — To expose the third layer of muscles without disturbing the vessels; cut the tendons of the long flexors across through the insertion of the accessorius, and draw that muscle with the tendons backwards, by means of hooks, and snip off the digital extremities of the tendons. A little cleaning of fat and cellular tissue will then bring clearly into view the third layer of muscles. In this dissection the branches of the internal plantar nerve will run considerable risk, unless the student be careful.

The *Flexor brevis pollicis* arises by a pointed tendinous process from the side of the cuboid, and from the external and middle cuneiform bones, and is *inserted* by two heads into the base of the first phalanx of the great toe. Two sesamoid bones are developed in the tendons of insertion of these two heads, and the tendon of the flexor longus pollicis lies in the groove between them.

The *Adductor pollicis* arises from the cuboid bone, from the sheath of the tendon of the peroneus longus, and from the base of the third and fourth metatarsal bones. It is *inserted* into the base of the first phalanx of the great toe.

The *Flexor brevis minimi digiti* arises from the base of the metatarsal bone of the little toe, and from the sheath of the tendon of the peroneus longus. It is *inserted* into the base of the first phalanx of the little toe.

The *Transversus pedis* arises by fleshy slips from the heads of the metatarsal bones of the four lesser toes. Its tendon is *inserted* into the base of the first phalanx of the great toe.

The plantar interossei muscles (page 64.) must be left until the arteries and nerves have been dissected and studied.

**ACTIONS.** — The actions of the muscles in the sole of the foot are implied in their names. See analysis (page 64.)

#### *Arteries of the Sole of the Foot.*

The *Arteries* of the sole of the foot are the internal and external plantar, the terminal branches of the posterior tibial artery. Their distribution may be thus expressed in a tabular form: —

Posterior tibial	{	internal plantar	{	muscular.	
		external plantar		digital	{ anterior perforating.
				posterior perforating.	collateral.



The posterior tibial artery immediately behind the inner malleolus divides into its two terminal branches.

The *Internal plantar*, the smaller of the two, runs along the inner border of the foot between the abductor pollicis and flexor brevis digitorum muscles, and supplies the inner border of the foot and great toe.

The *External plantar artery* passes obliquely outwards between the first and second layer of plantar muscles to the fifth metatarsal space. It then turns horizontally inwards between the second and third layers to the first metatarsal space, where it inosculates with the communicating branch from the dorsalis pedis. The horizontal portion of the artery describes a slight curve, having the convexity forwards. This is the plantar arch.

BRANCHES.—1st. *Muscular*, to the muscles in the sole of the foot. 2d. The *digital*, four in number, pass forwards to the cleft between the toes, and divide into collateral branches, which supply the sides of the three external toes, and the outer side of the second. At the bifurcation of the toes, a small branch is sent upwards from each digital artery to inosculate with the interosseous branches of the metatarsæ; these are the *anterior perforating* arteries.

3d. The *Posterior perforating* are three small branches which pass upwards between the heads of the three external dorsal interossei muscles, to inosculate with the arch formed by the metatarsæ artery.

#### *Nerves of the Sole of the Foot.*

The *Nerves* of the sole of the foot are, like the arteries, the internal and external plantar (*fig. 6. 12.*), terminal branches of the posterior tibial.

Posterior tibial	{	internal plantar	{	three toes and a half.
		external plantar	{	one toe and a half. sole of the foot.

There is a difference in the distribution of the nerves in this region, as contrasted with the arteries which it is difficult to explain. However, as far as the student is concerned, it may be possibly as easy to recollect by a mnemonic of opposition as of resemblance.

Thus the external plantar artery supplies three toes

and a half, and the nerve one and a half. The internal plantar artery supplies half a toe, and the nerve three and a half.

The *Internal plantar nerve*, larger than the external, lies in the fissure between the abductor pollicis and flexor brevis digitorum, and divides into four branches, which pass forwards between the first and second layers of muscles to be distributed to the three inner toes and one side of the fourth.

The *External plantar nerve*, the smaller of the two, follows the course of the external plantar artery, to the outer border of the musculus accessorius, beneath which it sends several large muscular branches to supply the sole of the foot. It then gives branches to the outer border of the foot, and sends forwards two digital branches to supply the little toe and one half the next.

When the arteries and nerves have been examined, the muscles may be removed which impede the view of the plantar interossei. The *plantar interossei muscles* are three in number, and are placed *upon* rather than between the metatarsal bones. They *arise* from the base of the metatarsal bones of the three outer toes, and are inserted into the inner side of the extensor tendon, and base of the first phalanx of the same toes. In their action they are all *abductors*.

When the anatomy of the muscles, vessels, and nerves of the sole of the foot is completed, and the student is preparing to study the ligaments, he should lay open the groove in the cuboid bone by dividing the ligamentous sheath in which it is contained, and expose the tendon of the peroneus longus in its passage across the foot, to its insertion into the base of the metatarsal bone of the great toe. In that portion of the tendon which lies in contact with the cuboid, he will find a sesamoid bone. In some instances the deposit of bone has not taken place, and the thickening in that portion of the tendon is merely fibro-cartilaginous.

*Analysis of the Arrangement and Actions of the Muscles of the lower Extremity.*

The lower extremity is composed of, 1st. the femur; 2d. the tibia and fibula; 3d. the tarsus; 4th. the toes. The

trunk is the fixed point from which arise the muscles that move the thigh. The articulation of the hip is an universal joint; hence the movements are very numerous, but they may all be referred to the four primary directions, *forwards, backwards, inwards, outwards*, to which is added *rotation* on its axis.

The articulation of the femur with the tibia is a hinge joint, and is therefore applicable only to *flexion* and *extension*: the muscles performing these actions, arise from the pelvis and femur. But as we descend, we find the length of the bones diminishing while their numbers increase. The foot is a compound organ made up of a number of parts, each part performing distinct movements. We are therefore prepared to find a number of muscles destined to supply these demands. But numerous as they really are, they may, by a careful analysis, be arranged and grouped under a few simple actions.

The movements of the tarsus may be referred to four heads, *flexion, extension, adduction, abduction*, the two latter actions being very imperfect. The muscles performing these movements are the following:—

*Flexion.*

Tibialis anticus,  
Peroneus tertius.

*Extension.*

Tibialis posticus,  
Peroneus longus,  
———— brevis, and where  
forcible action is required  
as in walking,  
Gastrocnemius,  
Plantaris,  
Soleus.

*Adduction.*

Tibialis anticus,  
———— posticus.

*Abduction.*

Peroneus longus,  
———— brevis.

The movements of the toes may in the same manner be reduced to precisely the same simplicity of action thus:—

*Flexion.*

Flexor longus digitorum,  
———— brevis digitorum,  
———— accessorius,  
———— minimi digiti.

*Extension.*

Extensor longus digitorum.  
———— brevis digitorum.

*Adduction.*

Interossei, { 1 dorsal.  
 { 3 plantar.

*Abduction.*

Interossei, 3 dorsal.  
 Abductor minimi digiti.

The great toe, like the thumb in the hand, enjoys an independence of action, and is therefore provided with distinct muscles to perform its movements. But even here the direction of the actions is nothing more than is possessed by each of the other toes, and may be referred to the same plan, thus : —

*Flexion.*

Flexor longus pollicis,  
 ————— brevis pollicis.

*Extension.*

Extensor proprius pollicis,  
 ————— brevis digitorum.

*Adduction.*

Adductor pollicis.

*Abduction.*

Abductor pollicis.

The only muscles excluded from this table are the lumbricales, four small muscles, which, from their attachments to the tendons of the long flexor, appear to be assistants to their action ; and the transversus pedis, a small muscle placed transversely in the foot across the heads of the metatarsal bones, which has for its office the drawing together of the toes.



## CHAPTER II.

## THE UPPER EXTREMITY.

THE upper extremity is the member developed from the upper part of the thoracic arch, as the lower extremity is the member developed from the pelvic arch. It consists of an apparatus of bones, joints, muscles, vessels, and nerves, and is covered by the common investments of the entire body, viz. the deep and superficial fascia, and the integument.

The *bones* of the upper extremity are the clavicle, scapula, humerus, radius and ulna, carpal, metacarpal, and phalanges. The *clavicle* is the medium of connection between the upper extremity and the rest of the skeleton; it is the fulcrum of action of the entire limb, and is prominently characteristic of animals possessing great power in their arms, as man, the bat, the mole, birds, &c. The *scapula* is a flat bone, and affords by its construction peculiar advantages; giving origin, by its extensive surface, to a number of muscles, and being itself movable on the convexity of the thorax. This is the bone which secures the connection of the arm to the trunk, and provides for all that diversity of movement so characteristic of the upper extremity, and which entitles it to the designation of an "universal joint." The next bones, the *humerus*, *radius*, and *ulna*, have for their office the extension of the limb, for the purpose of supplying to the beautiful apparatus of the hand all the advantages which are to be obtained by a voluntary approximation or extension from the body. They are, therefore, denominated *long* bones, and like all bones of this class are divisible into a shaft, an upper and a lower extremity. The shaft is more or less cylindrical and smooth, whilst the extremities are projected into processes which serve as levers for the attachment and action of muscles. The *carpus* is an assemblage of small bones belonging to the



class of *short* bones. They are all slightly movable upon each other, and bestow pliancy and strength by means of the mutual yielding which exists between them. The *metacarpal bones* and *phalanges* are *long* bones, of a length proportionate to the arm and to the moving powers which are intended for their action; they give breadth and extent to the hand, and facility in all the movements which that important organ is destined to perform.

The *Muscles* are naturally divided into groups, which concur mutually in certain actions that are obviously necessary to the effective movements of the limb. The distribution of these groups, with their corresponding duties, will be best seen in a tabular analysis, thus: —

*Anterior Thoracic Group.*

Pectoralis major.  
Pectoralis minor.  
Subclavius.  
Serratus magnus.

*Posterior Thoracic Group.*

Trapezius.  
Levator anguli scapulæ.  
Rhomboides major.  
Rhomboides minor.

*Humeral Group.*

Subscapularis.  
Supra-spinatus.  
Infra-spinatus.  
Teres minor.  
Teres major.

Latissimus dorsi.  
Pectoralis major.  
Deltoid.  
Coraco-brachialis.

*Anterior Brachial Group.*

Biceps.  
Brachialis anticus.

*Posterior Brachial Group.*

Triceps.  
Anconeus.

FORE-ARM.

*Anterior Group.*

Pronator radii teres.  
Pronator radii quadratus.  
Flexor carpi radialis.  
Flexor carpi ulnaris.  
Flexor digitorum sublimis.  
Flexor digitorum profundus.  
Flexor pollicis longus.  
Palmaris longus.

*Posterior Group.*

Supinator radii longus.  
Supinator radii brevis.  
Extensor carpi radialis longior.  
Extensor carpi radialis brevior.  
Extensor carpi ulnaris.  
Extensor communis digitorum.  
Extensor minimi digiti.  
Extensor pollicis ossis metacarpi.  
Extensor pollicis primi internodii.  
Extensor pollicis secundi internodii.  
Extensor indicis.

## HAND.

*Radial Group.*

Flexor ossis metacarpi.  
 Flexor brevis pollicis.  
 Abductor pollicis.  
 Adductor pollicis.

*Ulnar Group.*

Palmaris brevis.  
 Flexor ossis metacarpi.  
 Flexor brevis minimi digiti.  
 Abductor minimi digiti.

*Palmar Group.*

Lumbricales.  
 Interossei palmares.  
 Interossei dorsales.

The *Anterior* and *posterior thoracic groups* preserve the fixity and steadiness of the shoulder, and render it capable of supporting heavy weights and becoming the point of resistance to the actions of the humeral muscles. They also move the scapula freely on the chest, and afford all the advantages of the strongest articulation by bone. The *humeral group* carries the arm throughout all that circle of motion which is so necessary to an universal joint, and so valuable in application to its extensive uses. The muscles of the *anterior brachial group* are the flexors of the elbow, the perfect flexion of the joint being procured by an advantageous attachment to both the radius and ulna. The *posterior brachial group* is the antagonist to the former, and extends the fore-arm. Now, it is fair to anticipate, that as the bones increase in number, and the limb is carried farther from the centre, the movements will increase in proportionate ratio. The movements of the *shoulder* were those of totality: the motions of the *scapulo-humeral joint* were of the most simple kind, such as would result from the application of a round ball against a shallow socket; those of the *elbow* were in one direction only, flexion and extension; but the *wrist* requires an apparatus for the action of the powerful twist which is so remarkable in that joint. And this is provided for by two pairs of the muscles of the fore-arm, the *pronators* and *supinators*, the former throwing the wrist and hand inwards, the latter outwards. Now this action could not be effectively produced without the exertion of muscular force upon the axis of support to the wrist; and we therefore find that the radius alone articulates with the wrist, and administers to all its movements, while the

ulna is reserved as the especial agent in the motions of the elbow. Besides pronation and supination, the wrist possesses powerful flexion and extension, and to this office are assigned the next muscles, *flexores* and *extensores carpi*. The fingers are simply supplied for all their numerous movements of flexion and extension, by three *flexors* situated in the fore-arm, and six *extensors*; one flexor and three extensors being intended for the especial use of the thumb. The remaining muscle, the palmaris longus, is an extensor of the palmar fascia, which provides by its strength and elasticity for a powerful resistance to shocks received upon the surface of the hand. The muscles of the *hand* are *flexors*, *abductors*, and *adductors*. The short flexors of the thumb and little finger are necessary to the strength of grip so characteristic of the human hand. All the remaining muscles are abductors and adductors (see *fig. 10.*), with the exception of the palmaris brevis, which contracts the integument on the side of the hand, and the lumbricales, which are accessory in their actions to the deep flexor. The abductor and adductor of the thumb are known by those names; the analogous muscles of the index finger are the first dorsal and first palmar interossei; of the middle finger the two next dorsal interossei; of the ring finger the fourth dorsal and second palmar; and of the little finger the abductor minimi digiti and third palmar interosseus. These movements of abduction and adduction are highly valuable in the grasp of large or irregular bodies, or in the contraction of the bulk of the hand in various important surgical manipulations.

The main *artery* for the supply of the upper extremity commences within the thorax, and, arching over its brim, passes *beneath* the *clavicle*; hence it is named *subclavian*. On quitting the side of the chest, it is received into the space which intervenes between the scapula and ribs, and acquires the name of that space *axillary*. It then runs along the *arm* to the bend of the elbow, under the name of *brachial*. Now it is an established principle in the distribution of arteries, that they always select the most protected situations for their course. Thus they are constantly placed on the inner side of the limb, and studiously avoid the convexities of joints, where they

would be subjected to injury, both from external pressure and over extension. The brachial artery is therefore placed along the inner side of the arm, as is the femoral in the thigh; the brachial dips deeply into the space of the elbow, as does the popliteal into the space of the ham.

Arrived at the bend of the elbow, the brachial artery accommodates itself to the augmented lateral breadth of the fore-arm, and its increased number of components, the *radius*, the *ulna*, and *intermediate space*, by dividing into three branches corresponding with these three parts, the two bones and the interosseous space. Its branches, therefore, are radial, ulna, and interosseous; as in the leg we find the posterior tibial and fibular corresponding with the two bones, and the anterior tibial with the interosseous space.

The *Radial artery* supplies all the parts placed upon the *radial* side of the fore-arm, and passing between the two heads of the first dorsal interosseous muscle, is distributed to the thumb and deep structures in the hand, under the name of the *deep palmar arch*. The *Ulnar* supplies all the parts placed upon the *ulnar* side of the fore-arm, and in the hand forms the *superficial palmar arch*, from which the branches pass off, which are distributed to the fingers.

In the supply of branches, the *muscles* necessarily come in for a large share, which receive no names unless they assume a remarkable magnitude, as the profunda arteries. Other named branches owe their names to peculiarity of structure, and are, therefore, easily remembered. But the *joints* which are exposed to pressure and are uncovered, except by integument, derive an abundant supply of branches from all the surrounding sources. For instance, the elbow joint is provided with eight nutrient branches, the superior profunda, and its posterior articular branch, inferior profunda, anastomotica magna, radial recurrent, anterior and posterior ulnar recurrences, and interosseous recurrent. The knee has seven named branches, the wrist three, and the ankle four.

Thus it may be shown that the principle of arrangement of the arteries, as of the muscles and the rest of the systems, is the same throughout the entire body: the



exceptions are individualities that associate objects of importance and interest with their existence.

The *Veins* of the upper extremity are the superficial and the deep: the former are placed between the two layers of the superficial fascia, the latter are associated with the arteries. All the arteries of the limbs and trunk which are below the second magnitude are accompanied by two veins, named "*Venæ comites*;" thus the radial, ulnar, interosseous, and brachial arteries, with their branches, have each their corresponding *venæ comites*. The axillary and subclavian have each a single vein.

The *Lymphatic vessels* are rarely seen in an ordinary dissection, excepting under very favourable circumstances, as in anasarca, when they are sometimes observed, as white opaque threads, traversing the transparent jelly like cellular substance, and entering the lymphatic glands at all points of their circumference. They follow in their course the direction of the veins to which they bear a remarkable analogy. The *lymphatic glands* are accumulated in the loose cellular tissue of the axilla, and two or three may be met with in the course of the basilic vein.

The *Nerves* of the upper extremity are derived from the brachial plexus which is formed by the four last cervical and the first dorsal nerves. A *plexus* is the means by which nervous branches destined to a single apparatus are associated in their structure previously to distribution, so that the sensations of each filament may harmonise with all the rest, and produce the unity of impulse which is necessary to perfect action. For it is evident that if an impression were received by the terminal filament of any one nerve, and excited a reflex movement, without a simultaneous impression upon the other nerves of the same limb and consequent muscular movement, that an opposition of action would result; which is inconsistent with natural and healthy function. We are, therefore, interested in the complex interlacements and union of a number of nerves in the formation of a plexus, when we reflect upon the important benefits which such a disposition confers.

The branches which are given off by the brachial or axillary plexus are, 1st., those distributed to the shoulder and neighbouring part of the chest; and 2d., those destined



to the arm. The former are named *thoracic* and *scapular*: the latter consist of six nerves; — one, which supplies the muscles about the shoulder joint, the *circumflex*; two, going to the integument of the arm, *external* and *internal cutaneous*; and three, like the three arteries, supplying the fore-arm and hand, *musculo-spiral*, *ulnar*, and *median*.

Let us now proceed to the *dissection* of the upper extremity.

*Dissection.* — Make an incision along the line of the clavicle, from the upper part of the sternum to the acromion process; a second along the lower border of the great pectoral muscle, from the lower end of the sternum to the insertion of its tendon into the humerus; and connect the two by a third, carried longitudinally along the middle of the sternum. The integument and superficial fascia are to be dissected off the fibres of the muscle together, and always in the direction of their course. For this purpose the dissector, if he have the right arm, will commence with the lower angle of the flap; if the left, with the upper angle. He will thus expose the pectoralis major muscle in its whole extent.

## MUSCLES OF THE SHOULDER AND UPPER ARM.

### *Anterior Thoracic Region.*

Pectoralis major.

Pectoralis minor.

Subclavius.

The *Pectoralis major* muscle arises from the sternal two thirds of the clavicle, half of the sternum its whole length, and from the cartilages of all the true ribs, excepting the first. It is *inserted* by a broad tendon into the anterior bicipital ridge of the humerus.

That portion of the muscle which arises from the clavicle, is separated from that connected with the sternum by a distinct cellular interspace; hence we speak of the *clavicular* portion and *sternal* portion of the pectoralis major. The fibres from this very extensive origin converge towards a narrow insertion, giving the muscle a radiated appearance. But there is a peculiarity about the formation of its tendon which must be carefully noted. The whole of the lower border is folded inwards upon the upper portion, so that the tendon is doubled upon itself. Another peculiarity results from this arrangement: the

fibres of the upper portion of the muscle are inserted into the lower part of the ridge, and those of the lower portion into the upper part.

The pectoralis major muscle is separated from the deltoid by a deep cellular interspace, in which are seen the cephalic vein and the descending branch of the thoracico-acromialis artery. (*Fig. 7. 11.*)

*Dissection.* — The pectoralis major is now to be removed by dividing its fibres along the lower border of the clavicle, and then carrying the incision perpendicularly downwards, parallel to the sternum, and at about three inches from its border. Divide some loose cellular tissue, and several small branches of the thoracic arteries, and reflect the muscle outwards. We thus bring into view a region of considerable interest, from which the fat and cellular tissue must be carefully removed.

In the middle of this region is the pectoralis minor muscle (*fig. 7. 4.*), and above it a triangular space bounded

*Fig. 7.\**



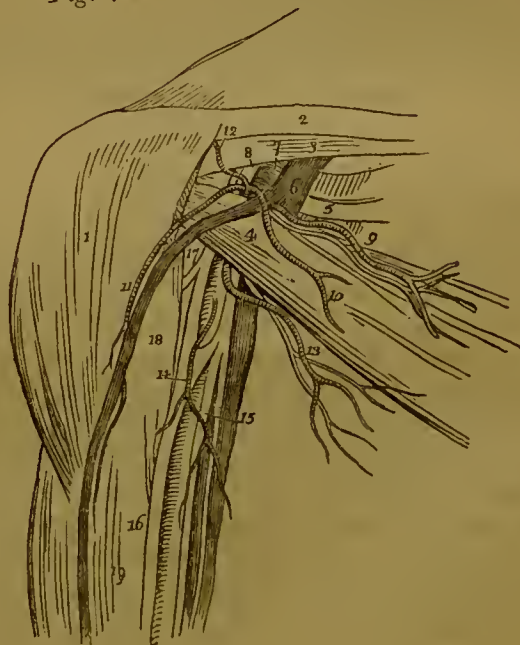

\* *Fig. 7.* The vessels and nerves of the deep pectoral region.  
No. 1. The deltoid muscle. 2. The clavicle. 3. The subclavius muscle, covered in by the costo-coracoid membrane. 4. The pec-

superiorly by the costo-coracoid membrane, 3., which covers in the subclavius muscle, and by the second rib and two adjoining interspaces internally. In this triangular space, 5. are found, the subclavian vein, 6., the subclavian artery, 7., and the brachial plexus of nerves, 8., all resting on the first rib; the acromial thoracic, 10., and superior thoracic arteries, 9., with their veins and nerves, and the cephalic vein, 11. Below the pectoralis minor, the axillary artery is seen embraced by the two heads of the median nerve 16., having to its inner side the axillary vein, and in front the inferior thoracic, 13., and axillary thoracic, 14., branches.

The *Pectoralis minor* arises by three digitations from the third, fourth, and fifth ribs, and is *inserted* into the coracoid process of the scapula.

The *Subclavius* muscle arises by a round tendon from the cartilage of the first rib, and is *inserted* into the under surface of the clavicle. This muscle is concealed by the costo-coracoid membrane, an extension of the deep cervical fascia, by which it is invested.

Before proceeding any farther with the dissection of the arm, the student should turn to chapter 3., on the Thorax, and commence the study of that cavity.

### *Lateral Thoracic Region.*

#### Serratus magnus.

The *Serratus magnus* (serratus, indented like the edge of a saw,) arises by fleshy serrations from the nine upper ribs excepting the first, and extends backwards upon the

---

toralis minor muscle. 5. The triangular space, in which the subclavian artery is tied below the clavicle; and which contains, 6. The subclavian vein. 7. The subclavian artery. 8. The brachial plexus of nerves. 9. The superior thoracic artery and nerve. 10. The thoracic branch of the thoracico-acromialis artery. 11. The descending branch of the thoracico-acromialis, descending by the side of the cephalic vein. 12. The acromial branch of the thoracico-acromialis. 13. The inferior thoracic artery and nerve. 14. The thoracico-alaris branch of the axillary artery. 15. The internal cutaneous and ulnar nerves resting on the axillary vein. 16. The median nerve, embracing the axillary artery, with its two heads. 17. The external cutaneous nerve, piercing the coraco-brachialis muscle. 18. The coraco-brachialis. 19. The biceps muscle.

side of the chest, to be *inserted* into the whole length of the base of the scapula. It indigitates by means of its five lower serrations with the obliquus externus abdominis.

### *Subscapular Region.*

#### Subscapularis.

The *Subscapularis* muscle *arises* from the whole of the under surface of the scapula excepting the superior angle, and terminates by a broad and thick tendon, which is *inserted* into the lesser tuberosity of the humerus. The tendon of this muscle forms a part of the capsule of the joint, and is lined by its synovial membrane.

### *Acromial Region.*

#### Deltoid.

The convexity of the shoulder is formed by a large triangular muscle, the *Deltoid* ( $\Delta$ , delta; εἶδος, resemblance), which *arises* from the outer third of the clavicle, from the acromion process, and from the whole length of the spine of the scapula. The fibres from this broad origin converge to the middle of the outer side of the humerus, where they are *inserted* into a rough triangular elevation. This muscle is remarkable for its coarse texture, and the combination of tendinous and muscular fibres. The deltoid muscle may now be cut away from its origin, and turned down for the purpose of bringing into view the muscles and tendons placed immediately around the shoulder joint. In so doing, a large bursa will be seen between the under surface of the muscle and the head of the humerus.

### BEND OF THE ELBOW.

Before, however, proceeding any farther with the dissection of the shoulder, it would be advisable to study the superficial anatomy of the bend of the elbow. With this view, an incision should be made through the integument, along the middle of the biceps muscle, to about three inches below the elbow, and bounded at its extremity by a transverse incision. The integument is next to be dissected carefully back, and a second incision carried in the same direction to divide the external layer of the superficial fascia. This operation must be conducted with care, for a number of superficial nerves and veins occupy this region of the arm; they may be thus arranged: —



Internal cutaneous nerve.  
 Intercosto-humeral, or nerve of Wrisberg.  
 External cutaneous nerve.  
 Spiral cutaneous nerve.  
 Posterior ulnar vein.  
 Anterior ulnar vein.  
 Basilic vein.  
 Radial vein.  
 Cephalic vein.  
 Median vein.  
 Median cephalic vein.  
 Median basilic vein.

Fig. 8.\*



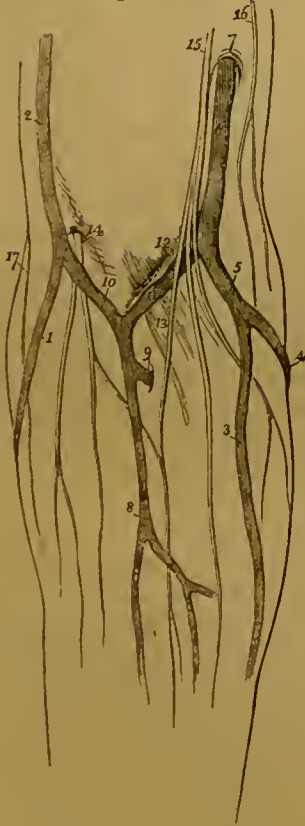

The *Internal cutaneous nerve*, (fig. 8. 15.) is one of the internal and smallest of the branches of the axillary plexus: it pierces the fascia immediately below the axilla, and runs down the inner side of the upper arm, to the bend of the elbow, where it divides into several branches, which pass *in front* of the median basilic vein, and are distributed to the integument on the inner side of the fore-arm as far as the hand, communicating in their course with the external cutaneous.

The *Intercosto-humeral cutaneous nerves* are the external branches of the first, second, and third intercostal nerves: they pierce the external intercostal muscle, and supply the parts in the axilla and the integument on the inner side of the arm. That from the second intercostal nerve is the longest

\* Fig. 8. The superficial anatomy of the bend of the elbow.

No. 1. The radial vein. 2. The cephalic vein. 3. The anterior ulnar vein. 4. The posterior ulnar vein. 5. The common ulnar

of the three, and extends as far as the elbow ; it is sometimes called the nerve of Wrisberg, \* 16.

The *External cutaneous nerve*, 14., pierces the deep fascia just above the bend of the elbow, where it emerges from beneath the tendon of the biceps. It passes *behind* the median cephalic vein, and divides into several branches, which supply the integument on the outer side of the fore-arm as far as the hand, communicating with the internal cutaneous.

The *Spiral cutaneous nerve*, 17., is a branch of the musculo-spiral : it pierces the deep fascia immediately below the insertion of the deltoid muscle, and runs down the outer side of the fore-arm, to the integument of which it is distributed.

Two veins return the blood from the inner side of the hand and fore-arm, the *anterior*, 3., and *posterior ulnar*, 4., veins ; the latter commences by the vein of the little finger, vena salvatella. They ascend the ulna border of the fore-arm, one on the anterior surface, the other on the posterior, and near to the elbow unite to form a *common ulnar vein*, 5. At the bend of the elbow, the common ulnar vein is joined by the median basilic, and the common trunk is called the basilic vein.

The *Basilic vein*, 6. (βασιλικός, royal, or principal,) runs for a short distance along the inner side of the upper arm, then pierces the fascia, and continues upwards in front of the brachial artery to the axilla, where it becomes the axillary, and afterwards the subclavian vein.

vein. 6. The basilic vein. 7. The point at which the basilic vein pierces the fascia. 8. The median vein. 9. The communication between the deep veins of the fore-arm and the median. 10. The median cephalic vein. 11. The median basilic vein. 12. A slight convexity of the deep fascia, formed by the brachial artery. 13. The slip of fascia derived from the tendon of the biceps, which separates the median basilic vein from the brachial artery. 14. The external cutaneous nerve, piercing the fascia and dividing into two branches, which pass behind the median cephalic vein. 15. The internal cutaneous nerve dividing into branches, which pass in front of the median basilic vein. 16. The nerve of Wrisberg. 17. The spiral cutaneous nerve, a branch of the musculo-spiral nerve.

\* Henry Augustus Wrisberg was professor of anatomy at Göttingen. He published several excellent treatises upon practical subjects, and upon the fifth and sympathetic nerves, between the years 1780 and 1800.

The *Radial* vein (*fig. 8. 1.*), collects the returning blood from the back of the hand, and runs up the outer side of the fore-arm to the bend of the elbow, where it is joined by the median cephalic, and becomes the cephalic vein.

The *Cephalic\** vein, 2. (*κεφαλη*, the head), ascends along the outer side of the arm, to the insertion of the deltoid muscle, it enters the groove between the adjoining borders of the deltoid and pectoralis major, and gets in relation with the descending branch of the thoracico-acromialis artery. It then crosses the pectoralis minor muscle, and terminates in the subclavian vein.

The *Median* vein, 8., is so named from its position in the middle of the fore-arm. It receives the returning blood from the front of the hand and fore-arm, and near to the elbow forms a trunk of moderate size, which is increased by a communicating branch, 9., from the deep veins. At the bend of the elbow, the median divides into two branches of equal size: one passes inwards to join the basilic vein, and is thence called *median basilic*, 11., the other outwards to the cephalic vein, thence *median cephalic*, 10. The former immediately overlays the brachial artery, being separated from it only by the deep fascia. Hence in theory, bleeding in this vein is prohibited; in practice it is usually chosen, from being of larger size and more conveniently opened. We would, however, caution the young practitioner or the unsteady hand to choose the side of security, even with the prospect of a less elegant operation.

#### ACCIDENTS FROM BLEEDING.

In the best performed operations on these veins, inconvenience sometimes arises from the wound or division of the cutaneous nerves. This accident is most likely to occur in opening the median basilic, because the internal cutaneous nerves pass *in front* of that vein; the external cutaneous nerves being *behind* the median cephalic vein. The results of such an accident may be slight or serious, in proportion to the dexterity of the operator, or the con-

\* This vein was imagined, by the ancients, to come directly from the head; and was, therefore, selected for operation in all disorders of the head.

dition of the lancet. A sharp blade and a clean wound can never do amiss.

Occasionally the median basilic is completely transfixed, and the process of fascia derived from the edge of the biceps tendon is injured. Inflammation may supervene and be followed by contraction of the fascia, causing great pain and deformity to the patient. Let me refer the student to Mr. Liston's admirable system of "practical surgery," for the means of relief in this very unpleasant termination of a simple operation.

But this is not all; the brachial artery is sometimes wounded also. The lancet has transfixed the entire cylinder of the vein, the process of fascia, and the coats of the artery. The consequences of this accident present three varieties, and for the best information on these we must again refer the student to Mr. Liston. As, however, such accidents are often destructive of a surgeon's reputation and practice, let alone his peace of mind, and cannot be too strongly impressed upon the student's recollection, we will quote their characters from Mr. Liston's work: —

1. "*False aneurism* is the *most common* form of disease following the accidental wound of the artery at the bend of the arm." (Page 175.) In this case the blood rushing from the wounded vessel forms for itself a sac by the condensation of the surrounding tissues.

2. *Aneurismal varix* is the accident next in frequency: "the coats of the vein and artery become firmly agglutinated," and "the arterial blood is poured into the vein at each contraction in a small and forcible stream, occasioning a peculiar shrill sound." — Page 176.

3. The third variety, "*Varicose aneurism*," is rare. It consists in the formation of a false aneurism between the artery and vein, and communicating with both.

Thus it may be shown that this operation, so apparently simple and easy of execution, that is constantly entrusted to the hands of the tyro apprentice, often before he has ever opened a manual of anatomy, is attended with dangers, if caution be not used, equal to those of many of the greater operations of surgery. We, therefore, advise the dissector not to pass hastily over this region, but consider well its relations and appliances. If other reasons for his at-



tention were needed, he should recollect that every man is a judge of so common a proceeding; and that this operation well performed has elevated a surgeon to a baronetcy.

*Anterior Brachial Region.*

The *Deep fascia* of the upper arm may now be dissected back; this will bring into view the muscles of the *anterior brachial region*: these are the

- Coraco-brachialis,
- Biceps,
- Brachialis anticus.

The *Coraco-brachialis*, a name composed of its points of origin and insertion, *arises* from the coracoid process in common with the short head of the biceps, and is *inserted* into a rough line on the inner side of the middle of the humerus.

The *Biceps* (bi — κεφαλη, two heads) *arises* by two tendons, one the *short head* from the coracoid process in common with the coraco-brachialis; the other the *long head*, from the upper part of the glenoid cavity. The muscle is *inserted* by a rounded tendon into the tubercle of the radius. The long head, a long slender tendon passes through the capsular ligament of the shoulder-joint enclosed in a sheath of the synovial membrane; after leaving the cavity of the joint it is lodged in the deep groove that separates the two tuberosities of the humerus, the bicipital groove. A small synovial bursa is interposed between the tendon of insertion, and the tubercle of the radius. *At the bend of the elbow*, the tendon of the biceps gives off from its inner side a narrow tendinous band (*fig. 8. 13.*), which protects the brachial artery, and is continuous with the fascia of the fore-arm.

The *Brachialis anticus* muscle *arises* by two fleshy serrations from the depressions on either side of the insertion of the deltoid, and from the anterior surface of the humerus. Its fibres converge to be *inserted* into the coronoid process of the ulna.

*Posterior Thoracic Region. — First Layer.*

- Trapezius,
- Latissimus dorsi.

If the subject be turned upon its face, the posterior

muscles of the shoulder and arm may be examined. Two of these form the superficial layer of muscles of the back, the trapezius and latissimus dorsi.

*Dissection.* — They are to be dissected by making an incision along the middle line of the back, from the tubercle on the occipital bone to the sacrum. From the upper point of this incision carry a second along the side of the neck, to the middle of the clavicle. Inferiorly, an incision must be made from the extremity of the sacrum, along the crest of the ilium, to about its middle. For the convenience of dissection, a fourth may be carried from the middle of the spine to the acromion process. The integument and superficial fascia, together, are to be dissected off the muscles, in the course of their fibres, over the whole of this region.

The *Trapezius* muscle (trapezium, a quadrangle with unequal sides) *arises* from the superior curved line on the occipital bone, from the ligamentum nuchæ, spinous processes of the two last cervical and all the dorsal vertebræ. The fibres converge from these various points, and are *inserted* into the scapular third of the clavicle, the acromion process, and the whole length of the upper border of the spine of the scapula. The inferior fibres become tendinous near to the scapula, and glide over the triangular surface at the posterior extremity of its spine, being separated from it by a bursa mucosa. When the trapezius is dissected on both sides, the two muscles resemble a trapezium or diamond-shaped quadrangle on the posterior part of the shoulders: hence the muscle was formerly named cucullaris (cucullus, a monk's cowl). The cervical and upper part of the dorsal portion of the muscle is tendinous at its origin, and forms with the muscle of the opposite side a kind of tendinous ellipse.

The *Latissimus dorsi* muscle covers the whole of the lower part of the back and loins. It *arises* from the spinous processes of the six inferior dorsal vertebræ, all the lumbar and sacral, from the posterior third of the crest of the ilium, and from the three lower ribs by muscular slips, which indigitate with the external oblique muscle of the abdomen. The fibres converge as the muscle passes upwards and crosses over the inferior angle of the scapula, to be *inserted* with the teres major into the posterior bicipital ridge of the humerus. A synovial bursa is interposed between the muscle and the lower angle of the scapula: sometimes it has a muscular connection with the scapula at this point.

The latissimus dorsi is occasionally thrown off the inferior angle of the scapula, a painful and puzzling accident, and not easy of reduction. The bursa too is liable to become inflamed, when a tumour of very large size may be found in this situation resulting from the distension of the synovial sac.

The trapezius muscle may now be removed, by cutting it away from its insertion, and turning it to the opposite side; and the latissimus dorsi, by dividing it near to its tendon, and turning it down.

*Posterior Thoracic Region. — Second Layer.*

We thus bring into view a group of three muscles, forming the second layer of muscles of the back, which belong in their actions to the scapula: —

Levator anguli scapulæ,  
Rhomboideus minor,  
Rhomboideus major.

The *Levator anguli scapulæ* arises by distinct slips from the posterior tubercles of the transverse processes of the four upper cervical vertebræ, and is *inserted* into the upper angle and posterior border of the scapula, as far as the triangular smooth surface at the root of its spine.

The *Rhomboideus minor* (rhombus, a parallelogram with four equal sides) is a narrow slip of muscle detached from the *Rhomboideus major* by a slight cellular interspace. It arises from the spinous processes of the two last cervical vertebræ and ligamentum nuchæ, and is *inserted* into the edge of the triangular surface on the posterior border of the scapula.

The *Rhomboideus major* arises from the spinous processes of the four upper dorsal vertebræ and their supraspinous ligaments, and is *inserted* into the posterior border of the scapula as far as its inferior angle.

*Posterior Scapular Region.*

We now proceed to examine a group of muscles, situated upon the dorsum of the scapula, the *posterior scapular region*: these are the

Supra-spinatus,  
Infra-spinatus,  
Teres minor,  
Teres major.

The *Supra-spinatus* muscle (supra, above; spina, the spine,) arises from the whole of the supra-spinous fossa, and is *inserted* into the uppermost depression on the great tuberosity of the humerus. The tendon of this muscle cannot be well seen without cutting away the acromion process with a saw.

The *Infra-spinatus* (infra, beneath; spina, the spine,) is covered in by a layer of tendinous fascia, which must be removed before the fibres of the muscle can be seen, the deltoid muscle having been previously turned down from its scapular origin. It *arises* from the whole of the infra-spinous fossa, and is *inserted* into the middle depression upon the greater tuberosity of the humerus.

The *Teres minor* muscle (teres, round,) *arises* from the middle third of the inferior border of the scapula, and is *inserted* into the lower depression on the great tuberosity of the humerus. The tendons of these three muscles, with that of the subscapularis, are in immediate contact with the joint, and form part of its ligamentous capsule, thereby preserving the solidity of the articulation. They are therefore the structures most frequently ruptured in dislocation of the shoulder-joint with violence.

The *Teres major* muscle *arises* from the lower third of the inferior border of the scapula, encroaching a little upon its dorsal aspect, and is *inserted* in common with the tendon of the latissimus dorsi, into the posterior bicipital ridge.

A large triangular space exists between the two teres muscles, which is divided into two minor spaces by the long head of the triceps.

#### *Posterior Brachial Region.*

The remaining region of the shoulder and upper arm is the *posterior brachial*, in which only one muscle is found, the triceps extensor cubiti.

The *Triceps* (tria — κεφαλαι, three heads,) *arises* by three heads. Considered in relation to their length, these heads have been named long, short, and middle, and, in reference to their position, internal, external, and middle; the term middle, in the former case, referring to the external head, and in the latter case to the long head. This has given rise to much confusion and misunderstanding. We shall,



therefore, confine ourselves to the designations derived from their relations. The external head *arises* from the humerus immediately below the insertion of the *teres minor*. The internal head (short) *arises* from the humerus immediately below the insertion of the *teres major*. The scapular head (long) lies between the two others, and *arises* from the upper third of the inferior border of the scapula. The three heads unite to form a broad aponeurotic tendon, which is *inserted* into the olecranon process of the ulna.

The scapular head of the triceps passes between the *teres minor* and *major*, and divides the triangular space between those two muscles into two smaller spaces, one of which is triangular, the other quadrangular. The *triangular space* is bounded by the *teres minor*, *teres major*, and scapular head of the triceps; it gives passage to the *dorsalis scapulæ* artery and veins. The *quadrangular space* is bounded on three sides by the three preceding muscles, and on the fourth by the humerus. Through this space pass the posterior circumflex artery and veins, and circumflex nerve.

Having thus examined all the muscles of the shoulder and upper arm, let us now inquire into their functions.

ACTIONS.—The *pectoralis major* draws the arm against the thorax, while its upper fibres assist the upper part of the *trapezius* in raising the shoulder, as in supporting weights. The lower fibres depress the shoulder with the aid of the *latissimus dorsi*. Taking its fixed point from the shoulder, the *pectoralis major* assists the *pectoralis minor*, *subclavius*, and *serratus magnus*, in drawing up and expanding the chest. The *pectoralis minor*, in addition to this action, draws upon the coracoid process, and assists in rotating the scapula upon the chest. The *subclavius* draws the clavicle downwards and forwards, and thereby assists in steadying the shoulder. The *serratus magnus* is the great external inspiratory muscle, raising the ribs when the shoulders are fixed, and thereby increasing the cavity of the chest. Acting upon the scapula, it draws the shoulder forwards, as we see to be the case in diseased lungs, where the chest has become almost fixed from apprehension of the expanding action of the respiratory muscles. The *trapezius* muscle carries the entire

shoulder upwards and backwards, and is assisted in this action by the levator anguli scapulæ, rhomboideus minor, and rhomboideus major. Acting in the opposite direction, they flex the vertebral column towards the shoulder. The lower fibres of the trapezius unite with the latissimus dorsi, in drawing the shoulder and arm downwards and backwards. When the arms are fixed, as by crutches, or seizing the branch of a tree, the latissimi dorsi muscles lift the entire trunk and carry it forwards.

The supra-spinatus, infra-spinatus, teres minor, and subscapularis, are the circumductor muscles of the arm; they regulate the movements of the head of the humerus against the glenoid cavity. The deltoid is the elevator muscle of the arm in a direct line, and, by means of its extensive origin, can carry the arm forwards or backwards so as to range with the hand a considerable segment of a large circle. The arm, raised by the deltoid, is a good illustration of a lever of the third power, so common in the animal machine, by which velocity is gained at the expense of power. In this lever the weight (hand) is at one extremity, the fulcrum (the glenoid cavity) at the opposite end, and the power (the insertion of the muscle) between the two, but nearer to the fulcrum than the weight.

The muscles of the anterior brachial region are flexors; the coraco-brachialis flexing the humerus on the scapula, and carrying it inwards. The biceps and brachialis anticus flex the fore-arm upon the arm. The former possesses also the additional action of supinating the fore-arm, by means of the obliquity of its insertion into the tuberosity of the radius. The triceps is an extensor of the fore-arm; hence its title, triceps extensor cubiti.

---

### AXILLA.

THE *Axilla* (arm-pit) is the space between the side of the chest and shoulder. In form it resembles a triangular cone, the apex being above at the clavicle, the base below at the lower borders of the pectoralis major and latissimus dorsi. It is bounded in front by the two pectoral muscles; behind, by the subscapularis, teres major, and latissimus

dorsi ; and, internally, by the serratus magnus and side of the chest. The axillary space contains the

- Axillary artery with its seven branches,
- Axillary vein,
- Axillary plexus of nerves,
- Long thoracic or external respiratory nerve,
- Three intercosto-humeral nerves,
- Lymphatic glands imbedded in cellular tissue.

AXILLARY ARTERY.

The *Axillary artery* forms a gentle curve through the axillary space from the lower border of the first rib to the lower border of the latissimus dorsi. Its relations are, —

<i>In Front.</i>	<i>Internally.</i>	<i>Behind.</i>
Pectoralis major.	First intercostal muscle.	Plexus of nerves.
Pectoralis minor.	First serration of serratus magnus.	Tendon of subscapularis.
Pectoralis major.	Plexus of nerves.	Coraco-brachialis.

The artery is separated from its anterior relations by cellular tissue above, and below by the two heads of the median nerve. The axillary vein lies at first to its inner side, and then gets in front of the artery.

A slight inspection of this artery and its numerous relations, will serve to show that its ligature would be an extremely injudicious and dangerous operation, warranted only by the pressure of extreme circumstances. But the student may be called upon to give the steps of the operation ; he must, therefore, reflect upon the position, depth, and relations of the artery. A superficial vessel requires only a short incision, the length increasing with the depth of the artery.

*Operation.* — An incision is to be made along the middle of the axilla, about two inches in length ; the *integument, superficial, and deep fascia*, which is very thin, are to be divided. The operator bends the fore-arm to relax the nerves ; and, drawing aside the vein, and separating the nerves, he carries the needle around the artery. The objections to this operation are numerous. The breaking up of the loose cellular tissue may give rise to suppuration and sinuses. Nerves may be injured or tied, the vein or veins may be wounded, and, even when the artery is reached, it is tied in the midst of a number of branches.

BRANCHES. — The branches of the *Axillary artery* are seven in number : —

Thoracico-acromialis,  
Superior thoracic,  
Inferior thoracic,  
Thoracico-axillaris,  
Subscapular,  
Circumflex anterior,  
Circumflex posterior.

The thoracico-acromialis and superior thoracic, are found in the triangular space above the pectoralis minor.

The inferior thoracic and thoracico-axillaris, below the pectoralis minor.

And the three remaining branches below the lower border of the subscapularis.

The *Thoracico-acromialis* (*fig. 7.*) is a short trunk that ascends to the space above the pectoralis minor muscle, and divides into three branches, — *thoracic*, 10., which is distributed to the pectoral muscles and mammary gland; *acromial*, 12., passing outwards to the acromion; *descending*, 11., to the space between the deltoid and pectoralis major that lodges the cephalic vein.

The *Superior thoracic*, 9. (short) runs along the upper border of the pectoralis minor, and is distributed to the pectoral muscles and mammary gland.

The *Inferior thoracic*, 13. (long), runs along the lower border of the pectoralis minor, and is distributed to the pectoral and serratus muscles, and mammary gland.

The *Thoracico-axillaris*, 14., is a small branch distributed to the plexus of nerves and glands in the axilla.

The *Subscapular artery*, the largest of the branches of the axillary, runs along the lower border of the subscapularis muscle, to the inferior angle of the scapula, where it inosculates with the posterior scapular, a branch of the subclavian. It supplies the muscles on the under surface, and inferior border of the scapula, and side of the chest. At about an inch and a half from the axillary, it gives off a large branch, the *dorsalis scapulae*, which passes backwards through the triangular space bounded by the teres minor, teres major, and scapular head of the triceps, and beneath the infra-spinatus to the dorsum of



the scapula, where it is distributed, inosculating with the supra-scapular and posterior scapular arteries.

The *Circumflex arteries* wind around the neck of the humerus. The *anterior*, very small, passes beneath the coraco-brachialis and short head of the biceps, and sends a branch upwards along the bicipital groove to supply the shoulder-joint.

The *Posterior circumflex*, of larger size, passes backwards through the quadrangular space bounded by the teres minor and major, the scapular head of the triceps and the humerus, and is distributed to the deltoid muscle and joint: sometimes this artery is a branch of the superior profunda of the brachial. It then ascends behind the tendon of the teres major, and is distributed to the deltoid without passing through the quadrangular space.

### BRACHIAL ARTERY.

The BRACHIAL artery runs down the inner side of the arm, from the lower border of the latissimus dorsi to the bend of the elbow.

RELATIONS.— In its course downwards, it rests upon the coraco-brachialis muscle, internal head of the triceps, and brachialis anticus. To its outer side are the coraco-brachialis and biceps muscles, and in front it has the basilic vein, and is crossed by the median nerve. Its relations, within its sheath, are the venæ comites.

#### Plan of the *relations* of the brachial artery.



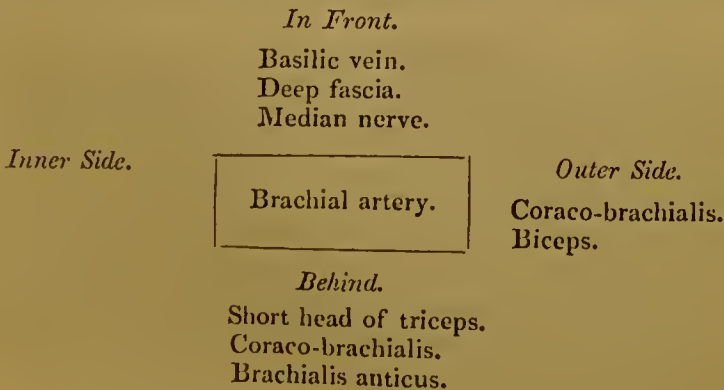

*Operation.* — The *brachial* artery is usually tied at about its middle. An incision, three inches in length, is made along the inner border of the biceps, which shall divide the *integument, superficial, and deep fascia.* The basilic vein, which lies in front of the sheath, is then to be drawn aside, together with the median nerve, which may be seen crossing the sheath at that point. The sheath must then be carefully opened, and a needle passed beneath the artery, taking care to avoid the two veins (*venæ comites*) by which it is accompanied. The only difficulty the student will experience in this operation is the finding of the sheath, which is placed beneath the edge of the biceps.

#### BRACHIAL ARTERY — *Branches* :

Superior profunda — Posterior articular,  
 Inferior profunda,  
 Anastomotica magna.

The *Superior profunda* winds around the humerus, between the triceps and the bone, to the space between the brachialis anticus and supinator longus, where it inosculates with the radial recurrent branch. It accompanies the musculo-spiral nerve. In its course it supplies the triceps muscle, and gives off one remarkable branch (*posterior articular*) which descends to the joint, and inosculates with the posterior interosseous recurrent branch.

The *Inferior profunda* descends to the space between the inner condyle and olecranon in company with the ulnar nerve, and inosculates with the posterior ulnar recurrent.

The *Anastomotica magna* is given off at right angles from the brachial, at about two inches above the joint. It passes directly inwards, and divides into two branches which inosculate with the anterior ulnar recurrent, and inferior profunda.

#### AXILLARY PLEXUS.

The *Axillary plexus* of nerves is formed by the communications of the anterior branches of the four last cervical and first dorsal nerves. The plexus is broad in the neck, but narrows as it approaches the axillary artery, lying at first external to that vessel, then getting behind it, and at about the middle of the axilla completely surrounding it. At this point it divides into its six ultimate branches. The branches given off from the plexus, previously to its division, are thoracic and scapular.

<i>Formed by</i>		<i>Humeral Branches.</i>
Anterior branches of the four last cervical nerves and first dorsal.	} AXILLARY PLEXUS.	{ Short thoracic. Long thoracic. Supra-scapular. Subscapular.

*Descending Branches.*

External cutaneous,  
Median,  
Internal cutaneous,  
Ulnar,  
Circumflex,  
Musculo-spiral.

The *Short thoracic* nerves (*fig. 7. 9. 13.*), two or three in number, are distributed to the muscles and integument at the upper part of the thorax accompanying the superior and inferior thoracic arteries.

The *Long thoracic* (external respiratory of Bell) is a long branch arising from the fourth and fifth cervical nerves, immediately after their escape from the intervertebral foramina. It passes down behind the plexus and upon the side of the chest, resting on the serratus magnus muscle, to which it is distributed.

The *Supra-scapular* nerve passes backwards to the notch in the superior border of the scapula, through which it emerges into the supra-spinous fossa, supplying the supra-spinatus and neighbouring muscles.

The *Subscapular* nerves are three in number; they pass inwards, and supply the subscapularis muscle. One of them, larger than the others, accompanies the subscapular artery, and distributes branches to the adjoining muscles.

The terminal branches of the plexus are arranged in the following order—the external cutaneous, and one head of the median to the outer side of the artery; the other head of the median, internal cutaneous, and ulnar, upon its inner side; and the circumflex and musculo-spiral behind.

The *External cutaneous* nerve (*fig. 7. 17., fig. 8. 14.*) (musculo-cutaneous, perforans Casserii) pierces the coraco-brachialis muscle, then passes between the biceps and brachialis anticus, to the outer side of the bend of the

elbow, where it perforates the fascia, and divides into branches, which run behind the median cephalic vein, and supply the integument on the outer side of the fore-arm as far as the hand. It communicates on the fore-arm with branches of the internal cutaneous.

The *Median* nerve (*fig. 7. 16.*) is so called, because it runs along the middle of the arm to the palm of the hand, and is, therefore, intermediate in position, between the radial and ulnar nerves. It commences by two heads, which embrace the axillary artery; lies at first to the outer side of the brachial artery, which it crosses at its middle, and descends on its inner side to the bend of the elbow. It then passes between the two heads of the pronator radii teres and flexor sublimis digitorum muscles, and runs down the fore-arm, between the flexor sublimis and profundus, and beneath the annular ligament, to the palm of the hand.

The *Internal cutaneous* nerve (*fig. 8. 15.*) is intended for the supply of the integument, on the inner side of the fore-arm as far as the hand: it has already been described in the superficial anatomy of the bend of the elbow (*page 77.*).

The *Ulnar* nerve runs down the inner side of the arm, to the groove between the internal condyle and olecranon, resting upon the internal head of the triceps, and accompanied by the inferior profunda artery. At the elbow it is superficial, and supported by the inner condyle, against which it is easily compressed, giving rise to the thrilling sensation along the inner side of the fore-arm and little finger, ascribed to striking the "funny bone." At this point the nerve passes between the two heads of the flexor carpi ulnaris muscle.

If these nerves together with the brachial artery be drawn aside, the two posterior branches of the plexus, circumflex and musculo-spiral, are brought into view.

The *Circumflex* nerve passes over the border of the subscapularis muscle, and winds around the neck of the humerus, with the posterior circumflex artery, supplying the deltoid muscle and shoulder-joint.

The *Musculo-spiral* nerve is the largest branch of the plexus: it winds around the humerus in the spiral groove, accompanied by the superior profunda artery, to the space



between the brachialis anticus and supinator longus muscles, and thence onwards to the bend of the elbow, where it divides into two branches, the posterior interosseous and radial nerve.

Its *branches* in the upper arm are, 1. *Muscular* to the triceps, hence its designation "musculo;" "spiral" being applied to its course. 2. *Spiral cutaneous* nerve, (*fig. 8.17.*,) which pierces the deep fascia, between the deltoid and external head of the triceps muscle, and supplies the integument on the outer side of the fore-arm, as far as the wrist. It is described at page 78.

The course of the median, ulnar, and radial nerves in the fore-arm will be described in the next section.

### FORE-ARM.

*Dissection.* — The dissection of the fore-arm has been partially commenced in the examination of the bend of the elbow. It must now be continued by carrying the incision along the middle of the fore-arm and over the wrist to the root of the middle finger, where it may be terminated by a transverse incision made across the heads of the metacarpal bones. The integument is then to be turned to either side. In performing this operation on the ulnar side of the hand, care must be taken to avoid raising the thin layer of muscular fibres which forms the palmaris brevis muscle. An incision is to be carried along the middle of the palmar surface of each of the fingers, and the integument turned aside from these to show the flexor tendons, and the artery and nerve at either border of the finger.

The superficial fascia is next to be dissected off, and the cutaneous nerves traced downwards between its layers to the hand. The superficial veins may also be cleared of the surrounding fat and cellular tissue.

The *Deep fascia* of the fore-arm is dense and thick, and very different from the thin layer of the upper arm. Towards the inner condyle, it has a muscular connection, and is strengthened by the band of fascia (*fig. 8.13.*), derived from the tendon of the biceps. It presents all the general characters of deep fascia; surrounding all the muscles of the fore-arm, being attached to the prominent points of bones, forming sheaths for the numerous muscles, and by its inner surface giving origin to muscular fibres. At the wrist it becomes much thickened, and is attached to the projecting points of the scaphoid and trapezium bones on one side, and to the pisiform and unciform bones on the

other, forming the *anterior annular ligament*; posteriorly it forms another band less thick than the anterior. It is attached to the bones by each extremity of the *posterior annular ligament*, and binds down the extensor tendons as they pass forwards to the hand.

In the palm of the hand is a dense tendinous fascia, the *palmar*, which is analogous to the dense layer which we previously examined in the sole of the foot, the plantar fascia. The *Palmar fascia* is narrow towards the wrist, and attached to the annular ligament. Approaching the base of the fingers it becomes broad, and divides into four slips, each of which is subdivided into two smaller slips, which are inserted into the sides of the bases of the first phalanges, giving passage to the flexor tendons. The point of division of these slips is strengthened by a strong interlacement of transverse fibres.

#### MUSCLES OF THE FORE-ARM.

The deep fascia of the fore-arm may now be divided and turned aside, and the superficial layer of muscles of the fore-arm examined. There are eight muscles on the anterior aspect of the fore-arm, all *flexors* and *pronators*, five in the superficial layer, and three in the deep. The superficial muscles in their order, from radius to ulna, are

##### ANTERIOR ASPECT.—*Superficial Group.*

Pronator radii teres,  
 Flexor carpi radialis,  
 Palmaris longus,  
 Flexor sublimis digitorum,  
 Flexor carpi ulnaris.

The *Pronator radii teres* arises by two heads, one from the inner condyle of the humerus and fascia of the fore-arm, the other from the coronoid process of the ulna; the median nerve passing between them. Its tendon is *inserted* into the middle third of the oblique ridge of the radius. The two heads of this muscle are best seen, by cutting away that which arises from the inner condyle, and turning it aside. The second head will then be seen with the median nerve lying across it.

The *Flexor carpi radialis* arises from the inner condyle and the sheath of fascia which surrounds it. Its tendon passes through a groove in the scaphoid bone, to be *inserted* into the base of the metacarpal bone of the index finger.

The *Palmaris longus* muscle arises from the inner condyle, and from the sheath of fascia which surrounds it. It is *inserted* into the palmar fascia.

Cut the flexor carpi radialis and palmaris longus from their origins, in order to obtain a good view of the whole extent of origin of the flexor sublimis digitorum.

The *Flexor sublimis digitorum* (perforatus) arises from the inner condyle, coronoid process of the ulna, and oblique line of the radius. The median nerve and ulnar artery pass between its origins. It divides into four tendons, which are *inserted* into the base of the second phalanges of the fingers, splitting at their terminations to give passage to the tendons of the deep flexors; thence its designation *perforatus*.

The *Flexor carpi ulnaris* arises by two heads, one from the inner condyle, the other from the olecranon and two thirds of the inner border of the ulna. The ulnar nerve passes between its two heads. Its tendon is *inserted* into the pisiform bone.

Remove the flexor sublimis, and draw the pronator teres upwards with hooks, the deep layer will then be exposed: it consists of the

#### *Deep Group.*

Flexor profundus digitorum,  
Flexor longus pollicis,  
Pronator quadratus.

The *Flexor profundus digitorum* (perforans) arises from the upper two thirds of the ulnar and part of the interosseous membrane, and terminates in four tendons, which pass beneath the annular ligament, and between the two slips of the flexor sublimis, (hence its designation perforans), to be *inserted* into the base of the last phalanges.

Four little muscular fasciculi, called *lumbricales*, are connected with the tendons of this muscle in the hand. They will be described with the muscles of the hand.

The *Flexor longus pollicis* arises from the upper two thirds of the radius, and part of the interosseous membrane. Its tendon passes beneath the annular ligament, to be *inserted* into the base of the last phalanx of the thumb.

If the tendons of the two last muscles be drawn aside or divided, the third muscle of this group will be brought into view, lying across the lower part of the two bones.

The *Pronator quadratus* arises from the ulna, and is *inserted* into the lower fourth of the oblique line, on the outer side of the radius. This muscle occupies about the lower fourth of the two bones, is broad at its origin, and narrower at its insertion.

ACTIONS.—The pronator radii teres and pronator quadratus muscles rotate the radius upon the ulnar, and render the hand prone. The remaining muscles are flexors:—two flexors of the wrist, flexor carpi radialis and ulnaris; two of the fingers, flexor sublimis and profundus, the former flexing the second phalanx, the latter the last; one flexor of the last phalanx of the thumb, flexor longus pollicis. The palmaris longus is a tensor of the palmar fascia.

#### ARTERIES OF THE FORE-ARM.

The *Arteries* on the anterior aspect of the fore-arm are the radial, ulnar, and interosseous. The brachial artery at the bend of the elbow divides into two branches, the radial and ulnar.

#### RADIAL ARTERY.

The *Radial artery* runs along the radial side of the fore-arm, from the bend of the elbow to the wrist: it there turns around the base of the thumb, beneath its extensor tendons, and passes between the two heads of the first dorsal interosseous muscle, into the palm of the hand. It then crosses the metacarpal bones to the ulna side of the hand, forming the *deep palmar arch*, and terminates by inosculating with the superficial palmar arch.

In the upper half of its course, the radial artery is situated between the supinator longus muscle, and pronator radii teres, in the lower half between the tendons of the supinator longus and flexor carpi radialis. It rests in



its course downwards, upon the insertions of the supinator brevis, and pronator radii teres, radial origin of the flexor sublimis, flexor longus pollicis, and pronator quadratus, and is covered in by the integument and fasciæ.

Plan of the *relations* of the radial artery in the fore-arm.



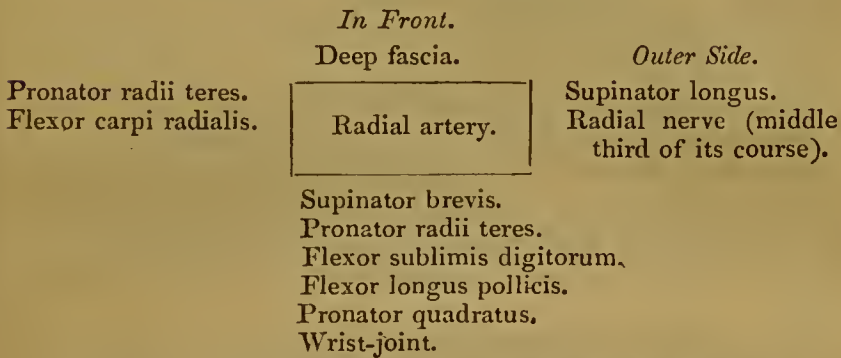

*Operations.* — The radial artery may be tied in any part of its course, either above, where it is placed between the supinator longus and pronator teres, or below, between the tendons of the supinator longus and flexor carpi radialis. In either case the border of the supinator longus is the guide for the incision, and the same parts are to be divided in both, viz., the *integument, superficial, and deep fascia.* The operation, at the upper part of the arm, will require the longer incision on account of the greater depth of the vessel, though the difference in that particular is very trifling. In the middle third of its course the radial artery is accompanied by the radial nerve.

The radial artery may likewise be tied where it is winding around the root of the thumb, to enter the palm of the hand. In this operation the incision should be made along the middle of the space between the tendons of the extensor primi and secundi internodii. In dividing the superficial fascia, one or two branches of veins may be wounded, and a branch of the dorsal division of the radial nerve which crosses this space. The artery is placed deeply upon the trapezium bone, and is accompanied by its two venæ comites.

The *Branches* of the *Radial artery* may be arranged into four groups :—

- Elbow* - - Recurrent radial.
- Fore-arm* - Muscular branches.
- Wrist* - {
  - Superficialis volæ.
  - Carpalis anterior.
  - Carpalis posterior.
  - Metacarpalis.
  - Dorsales pollicis.

<i>Hand</i>	}	Princeps pollicis. Radialis indicis. Interosseæ. Perforantes.
-------------	---	--

The *Recurrent* branch turns upward in the space between the supinator longus and brachialis anticus to supply the structures about the joint. It inosculates with the superior profunda artery.

The *Muscular branches*, as in every other part of the body, supply the muscles adjacent to the artery.

The *Superficialis volæ* is given off from the radial artery while at the wrist. It passes between the fibres of the abductor pollicis muscle, and inosculates with the termination of the ulnar artery, completing the superficial palmar arch.

The *Carpal* branches are intended for the supply of the wrist, the anterior carpal in front, and the posterior, the larger of the two, behind.

The *Metacarpal* branch runs forwards on the second dorsal interosseous muscle, and is distributed to the adjoining sides of the index and middle fingers. Sometimes it is of very large size.

The *Dorsales pollicis* are two small branches, running along the sides of the dorsal aspect of the thumb.

The *Princeps pollicis* descends along the border of the metacarpal bone, between the abductor indicis and adductor pollicis to the base of the first phalanx, where it divides into two branches, which are distributed to the two sides of the palmar aspect of the thumb.

The *Radialis indicis* is also situated between the abductor indicis and adductor pollicis, and runs along the radial side of the index finger, forming its collateral artery.

The *Interosseæ* and *perforantes* are branches of the deep palmar arch, the former supplying the interosseous muscles, the latter passing between the two heads of the dorsal interossei, to inosculate with the carpal and metacarpal branches.

#### ULNAR ARTERY.

The *Ulnar artery* crosses the arm obliquely to the commencement of its middle third, it then runs down the

ulnar side of the fore-arm to the wrist, crosses the annular ligament, and forms the superficial palmar arch, which terminates by inosculating with the superficialis volæ.

RELATIONS.—In the upper or oblique portion of its course, it lies between the superficial and deep layers of muscles of the fore-arm. In the second part of its course, it is placed between the flexor carpi ulnaris, and flexor sublimis digitorum. While crossing the annular ligament, it is protected from injury by a strong tendinous arch, thrown over it from the pisiform bone; and in the palm it rests upon the tendons of the flexor sublimis, being covered in by the palmar fascia.

Plan of the *relations* of the ulnar artery.

*In Front.*

Superficial layer of muscles.  
Deep fascia.

*In the Hand.*

Tendinous arch from the pisiform bone.  
Palmaris brevis muscle.  
Palmar fascia.

*Inner Side.*

Flexor carpi ulnaris.  
Ulnar nerve (lower two thirds).



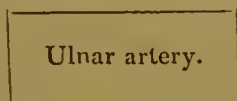

*Outer Side.*

Flexor sublimis digitorum.

Deep layer of muscles.  
Flexor profundus digitorum.

*In the Hand.*

Annular ligament.  
Tendons of the flexor sublimis digitorum.

*Operations.* — The ulnar artery is usually tied in three situations : — 1st. At the commencement of the middle third of the fore-arm, where it emerges from beneath the flexor sublimis. 2d. In the lower third. 3d. As it crosses the annular ligament. In the two first operations the border of the flexor carpi ulnaris muscle is the guide for the incision, in the latter the pisiform bone. The high operation is the most difficult, on account of the depth of the artery and the danger of separating the wrong muscles. The lower operations are simple and easy, the artery lying quite superficially. The ulna nerve lies immediately to the ulnar side of the artery from the commencement of the middle third to the wrist, and therefore is not endangered in the upper operation. The venæ comites are at each side. The structures to be cut through are the *integument, superficial fascia,*

*deep fascia*, the *sheath* of the vessels, and, at the wrist, the *palmaris brevis* muscle and tendinous band.

In wounds of arteries, wherever they occur, both extremities of the vessel are to be tied; and this is the rule of practice for wounds in the palm of the hand.

The *Branches* of the *Ulnar artery* may be arranged into four groups:—

<i>Elbow</i>	{	Anterior ulnar recurrent.
	{	Posterior ulnar recurrent.
<i>Fore-arm</i>	{	Interosseous {
		Ant. inteross.
		Post. inteross.—recurrent.
	{	Muscular.
<i>Wrist</i>	{	Carpalis anterior.
	{	Carpalis posterior.
<i>Hand</i>	-	Digitales, four.

The *Anterior ulnar recurrent* returns upon the elbow, between the pronator teres and brachialis anticus and inosculates with the *anastomotica magna*.

The *Posterior ulnar recurrent* returns upon the elbow, by passing beneath the origins of the superficial layer of muscles, and then between the two heads of the flexor carpi ulnaris. It inosculates with the inferior profunda and *anastomotica magna*.

The *Common interosseous* is a short trunk, which divides into the anterior and posterior interosseous arteries.

The *Anterior interosseous* runs down the fore-arm upon the interosseous membrane, and at the upper border of the pronator quadratus pierces that membrane, and descends to the back of the wrist, where it inosculates with the posterior carpal branches of the radial and ulnar.

The *Posterior interosseous* artery passes back through an opening between the upper part of the interosseous membrane and the oblique ligament, and is distributed to the muscles on the posterior aspect of the fore-arm. It gives off a *recurrent branch*, which returns upon the elbow beneath the anconeus muscle, and anastomoses with the posterior articular branch of the superior profunda.

The *Muscular branches* supply the muscles situated on the ulnar border of the fore-arm.

The *Carpal branches*, *anterior* and *posterior*, are distri-



buted to the anterior and posterior aspects of the wrist joint. The posterior is the largest.

The *Digital branches* supply the collateral branches to the little, ring, and middle fingers, and the ulnar side of the index finger.

The *Superficial palmar arch* receives the termination of the deep arch, near to the carpal extremity of the little finger, and terminates in the superficialis volæ, upon the ball of the thumb.

### NERVES OF THE FORE-ARM.

The *Nerves* of the fore-arm are the cutaneous, the median, ulnar, radial, and posterior interosseous. The cutaneous nerves, derived from the external cutaneous, internal cutaneous, and spiral cutaneous, have been already described (see pages 77, 78.)

#### MEDIAN NERVE.

The *Median nerve* runs down the anterior aspect of the fore-arm, from the bend of the elbow to the hand, where it divides into its five terminal branches.

RELATIONS — At the bend of the elbow, it passes between the two heads of the pronator radii teres and flexor sublimis digitorum muscles.

In the fore-arm, it lies between the flexor sublimis and profundus, and at the wrist it passes with the tendons of these two muscles beneath the annular ligament into the palm of the hand.

BRANCHES. — The branches of the median nerve may be arranged in two groups, there being none given off in the upper arm.

<i>Fore-arm</i>	{ Muscular. Anterior interosseous.
<i>Hand</i>	{ Superficial palmar. Five digital.

The *Muscular branches* are distributed to the muscles on the anterior aspect of the fore-arm.

The *Anterior interosseous* is a large branch, accompanying the anterior interosseous artery, and supplying the

deep layer of muscles in the fore-arm. It passes beneath the pronator quadratus muscle, and pierces the interosseous membrane near to the wrist. On reaching the posterior aspect of the wrist, it joins a large and remarkable ganglion, which gives off a number of branches for the supply of the joint.

The *Superficial palmar branch* arises from the median nerve immediately above the annular ligament, and is distributed to the integument in the palm of the hand.

The *Digital branches* are five in number; two pass outwards to the thumb; one to the radial side of the index finger; one subdivides for the supply of the adjoining sides of the index and middle fingers; and the remaining one, for the supply of the adjoining sides of the middle and ring fingers.

#### ULNAR NERVE.

The *Ulnar nerve* runs along the ulnar side of the fore-arm to the wrist, crosses the annular ligament with the ulnar artery, and divides into two branches, superficial and deep palmar.

RELATIONS.—At the elbow the nerve lies in the groove between the inner condyle of the humerus and olecranon, and between the two heads of the flexor carpi ulnaris muscle. At the commencement of the middle third of the fore-arm, it becomes applied against the artery, and lies to its ulnar side, as far as the hand.

BRANCHES.—The branches of the ulnar nerve may be arranged into four groups:—

<i>Upper arm</i>	-	To the triceps muscle.
<i>Fore-arm</i>	-	Muscular.
<i>Dorsum of hand</i>	-	Dorsal branch.
<i>Palm of hand</i>	{	Superficial palmar.
		Deep palmar.

A few filaments are given to the short head of the triceps.

The *Muscular branches* supply the muscles on the ulnar side of the fore-arm.

The *Dorsal branch* passes beneath the tendon of the flexor carpi ulnaris, at the lower third of the fore-arm,

and divides into branches which supply two fingers and a half on the posterior aspect of the hand, and communicate with the radial nerve.

The *Superficial palmar* branch divides into four filaments, which are distributed to the ulnar border of the hand, to the ulnar side of the little finger, to the adjoining borders of the little and ring fingers, and a communicating branch is sent to join the median nerve.

The *Deep palmar* branch passes between the abductor and flexor minimi digiti, to the deep palmar arch, supplying all the deep parts in the palm of the hand.

#### MUSCULO-SPIRAL NERVE.

The *Musculo-spiral* nerve, at the bend of the elbow, divides into two branches of nearly equal size, the radial and posterior interosseous.

The *Radial* runs along the radial side of the fore-arm to the commencement of its lower third; it then passes beneath the tendon of the supinator longus to the back of the wrist and hand, where it supplies two fingers and a half, and communicates with the dorsal branch of the ulnar nerve. It gives off a few branches to the muscles on the radial side of the fore-arm.

RELATIONS.—In the upper third of the fore-arm it lies beneath the border of the supinator longus muscle. In the middle third it is in relation with the radial artery, lying to its outer side. It then quits the artery, and passes beneath the tendon of the supinator longus, to reach the back of the hand.

The *Posterior interosseous* nerve separates from the radial at the bend of the elbow, pierces the supinator brevis muscle, and emerges from its lower border on the posterior aspect of the fore-arm, where it divides into branches which supply the whole of the muscles on the posterior aspect of the fore-arm. One branch, longer than the rest, descends to the posterior part of the wrist-joint, where it forms a large gangliform swelling (the common character of nerves which supply joints), from which numerous branches are distributed to the wrist-joint.

The *branches* of the *Musculo-spiral* nerve may be thus arranged: —

<i>Upper arm</i>	{	Muscular, Spiral cutaneous.
<i>Fore-arm</i>	{	Radial, Posterior interosseous.

If we make an analysis of the supply of nerves to the muscles of the upper extremity, from the various sources above described, we shall find them disposed according to the following arrangement: —

Deltoid muscle — Circumflex nerve.

<i>Upper arm</i>	{	<i>front</i> — External cutaneous. <i>back</i> — Musculo-spiral.
<i>Fore-arm</i>	{	<i>front</i> — Median, ulnar, and radial. <i>back</i> — Radial and posterior interosseous.
<i>Hand</i>	{	<i>front</i> — Median and ulnar. <i>back</i> — Radial and ulnar.

#### POSTERIOR REGION OF THE FORE-ARM.

No new dissection is required for this region: the integument already thrown back from the anterior region is now to be removed altogether, and with it the superficial fascia: in this proceeding the posterior ulnar vein may be seen throughout its course, taking its origin inferiorly from the vein of the little finger, "*vena salvatella*." On the radial side, the radial vein may be observed commencing by the veins on the back of the hand, and winding around the radial border of the fore-arm to the bend of the elbow. The posterior branches of the internal cutaneous nerve are distributed along the course of the posterior ulnar vein, and the external cutaneous and spiral cutaneous, on the radial border of the fore-arm. At the lower third of the fore-arm, the radial nerve is seen piercing the fascia, to reach the back part of the hand; and, just above the wrist, the dorsal branch of the ulnar emerges from the fascia to the same destination. On removing the deep fascia, the superficial layer of muscles is brought into view.



POSTERIOR ASPECT. — *Superficial Layer* :

Supinator longus,  
 Extensor carpi radialis longior,  
 ————— carpi radialis brevior,  
 ————— communis digitorum,  
 ————— minimi digiti,  
 ————— carpi ulnaris,  
 Anconeus.

The *Supinator longus* muscle is placed along the radial border of the fore-arm. It *arises* from the external condyloid ridge of the humerus, nearly as high as the insertion of the deltoid, and is *inserted* into the base of the styloid process of the radius.

This muscle must be divided through the middle, and the two ends turned to either side to expose the next muscle.

The *Extensor carpi radialis longior* *arises* from the external condyloid ridge below the preceding. Its tendon passes through a groove in the radius, immediately behind the styloid process, to be inserted into the base of the metacarpal bone of the index finger.

The *Extensor carpi radialis brevior* is seen by drawing aside the former muscle. It *arises* from the external condyle of the humerus, and is *inserted* into the base of the metacarpal bone of the middle finger. Its tendon is lodged in the same groove of the radius with the extensor carpi radialis longior.

The *Extensor communis digitorum* *arises* from the external condyle, and divides into four tendons, which are inserted into the second and third phalanges of the fingers. The same peculiarities exist in the arrangement of these tendons as was before noticed in the extensor tendons of the foot. Opposite the first phalanx, the tendon (*fig. 9. 2.*) spreads out so as to form a broad aponeurosis, which covers the whole of the posterior aspect of the finger. At the first joint the aponeurosis divides into three slips. The middle slip, 3., is inserted into the base of the second phalanx, and the two lateral portions are continued onwards on each side of the joint, to be inserted into the last phalanx, 4. Little oblique tendinous slips connect the tendons of this muscle as they cross the back of the hand.

Fig. 9.\*



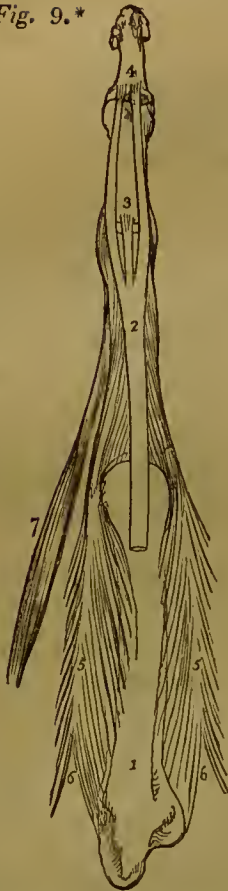

The *Extensor minimi digiti* (auricularis) is an off-set from the extensor communis. It assists in forming the tendinous expansion on the back of the little finger, and is *inserted* into the two last phalanges. It is to this muscle that the little finger owes its power of separate extension, and from being called into action when the point of the finger is introduced into the meatus of the ear for the purpose of removing unpleasant sensations, or producing titillation: the muscle was called by the older writers "auricularis."

The *Extensor carpi ulnaris* arises from the external condyle and the upper two thirds of the border of the ulna. Its tendon passes through the posterior groove in the ulna, to be *inserted* into the base of the metacarpal bone of the little finger.

The *Anconeus* arises from the outer condyle, and is *inserted* into the olecranon and triangular surface on the upper extremity of the ulna.

When these muscles have been examined, the extensor communis digitorum and extensor minimi digiti should be removed, and the extensor carpi ulnaris drawn aside, to

\* Fig. 9. The arrangement of the extensor tendon upon the dorsal surface of a finger.

No. 1. The metacarpal bone of the middle finger. 2. The extensor tendon expanding into a broad aponeurosis, which divides into three slips. 3. The middle slip, inserted into the base of the second phalanx. 4. The two lateral slips, inserted into the base of the third phalanx. 5. 5. Two dorsal interossei, showing their bifid origin, 6. 6., and inserted by an aponeurotic expansion into the sides of the extensor tendon. 7. The second lumbricalis muscle, also inserted into the side of the extensor tendon.

bring into view the deep layer, which consists of five muscles.

*Deep Layer.*

Supinator brevis,  
 Extensor ossis metacarpi pollicis,  
 ———— primi internodii pollicis,  
 ———— secundi internodii pollicis,  
 ———— indicis.

The *Supinator brevis* cannot be seen in its entire extent, until the radial extensors of the carpus are divided from their origin. It *arises* from the external condyle and external lateral ligament, and winds around the upper part of the radius to be inserted into the upper third of its oblique line. The posterior interosseous artery and nerve are seen perforating the lower border of this muscle.

The *Extensor ossis metacarpi pollicis* is placed immediately below the supinator brevis. It *arises* from the ulna, interosseous membrane, and radius, and is *inserted*, as its name implies, into the base of the metacarpal bone of the thumb. Its tendon passes through the groove immediately in front of the styloid process of the radius.

The *Extensor primi internodii pollicis*, the smallest of the muscles in this layer, *arises* from the interosseous membrane and radius, and passes through the same groove with the extensor ossis metacarpi, to be *inserted* into the base of the first phalanx of the thumb.

The *Extensor secundi internodii pollicis* *arises* from the ulna and interosseous membrane. Its tendon passes through a distinct groove in the radius, and is *inserted* into the base of the last phalanx of the thumb.

The *Extensor indicis* *arises* from the ulna as high up as the extensor ossis metacarpi pollicis, and from the interosseous membrane. Its tendon is *inserted* into the aponeurosis formed by the common extensor tendon of the index finger.

When the posterior surface of the lower extremities of the radius and ulna is examined, a number of grooves will be seen, through which the tendons of the muscles of the posterior region of the fore-arm pass to their destination upon the hand. In the subject, the posterior annular

ligament forms for them a number of distinct sheaths. Their relative position from radius to ulna must be attentively studied. Into the base of the styloid process of the radius is inserted the tendon of the supinator longus. Immediately in front of the styloid process, is a groove which lodges the tendons of the extensor ossis metacarpi and primi internodii; immediately behind it another, broad and shallow, for the tendons of the extensor carpi radialis longior and brevior, which are crossed obliquely by a superficial sheath in the annular ligament for the extensor secundi internodii. Farther inwards is a small groove for the tendon of the extensor indicis, and a large one for the extensor communis. Upon the ulna is a groove for the extensor minimi digiti and extensor carpi ulnaris. They may be thus arranged in a tabular form:—

{	Extensor ossis metacarpi, ——— primi internodii.	Styloid process, the insertion of the tendon of the supinator longus.
{	Extensor secundi internodii, ——— carpi radialis longior, ——— carpi radialis brevior.	
	Extensor indicis.	
{	Extensor communis digitorum, ——— minimi digiti, ——— carpi ulnaris.	

**ACTIONS.**—The anconeus is associated in its action with the triceps extensor cubiti: it assists in extending the fore-arm upon the arm. The supinator longus and brevis effect the supination of the fore-arm, and antagonize the two pronators. The extensores carpi radialis, longior, and brevior, and ulnaris extend the wrist in opposition to the two flexors of the carpus. The extensor communis digitorum restores the fingers to the straight position, after being flexed by the two flexors, sublimis and profundus. The extensor ossis metacarpi, primi internodii, and secundi internodii pollicis, are the especial extensors of the thumb, and serve to balance the actions of the flexor ossis metacarpi, flexor brevis, and flexor longus pollicis. The extensor indicis gives the character of extension to the index finger, and is hence named indicator,



and the extensor minimi digiti supplies that finger with the power of exercising a distinct extension.

### PALMAR REGION.

The *Muscles of the hand* are arranged in three groups: a radial group belonging to the thumb; an ulnar group to the little finger; and a palmar group situated in the middle of the palm of the hand.

The muscles of the *Radial group* are the

Abductor pollicis,  
Flexor ossis metacarpi (opponens),  
Flexor brevis pollicis,  
Adductor pollicis.

The *Abductor pollicis* arises from the scaphoid bone and annular ligament. It is *inserted* into the base of the first phalanx.

Cut this muscle from its origin, and turn it upwards; you will then see

The *Flexor ossis metacarpi* (misnamed opponens); it arises from the trapezium and annular ligament, and is *inserted* into the whole length of the metacarpal bone.

The flexor ossis metacarpi may now be divided from its origin and turned aside, in order to show the next muscle.

The *Flexor brevis pollicis* consists of two portions, between which lies the tendon of the flexor longus pollicis. The external portion arises from the trapezium and annular ligament; the internal portion from the trapezoides and os magnum. They are both *inserted* into the base of the first phalanx of the thumb, having a sesamoid bone in each of their tendons to protect the joint.

The *Adductor pollicis* is a triangular muscle; it arises from the os magnum and metacarpal bone of the middle finger; the fibres converge to its *insertion* into the base of the first phalanx.

*Ulnar group.* The muscles of the little finger are the

Abductor minimi digiti,  
Flexor brevis minimi digiti,  
Flexor ossis metacarpi (adductor).

On removing the integument from the ball of the little finger, a thin layer of muscular fibres is found between

the two layers of superficial fascia. This is the *Palmaris brevis*. Its fibres *arise* from the palmar fascia, and pass transversely inwards to be *inserted* into the integument on the inner border of the hand.

When the superficial and deep fascia is removed, the *Abductor minimi digiti* will be seen *arising* from the pisiform bone. It is *inserted* into the base of the first phalanx of the little finger.

The *Flexor brevis minimi digiti* *arises* from the unciform bone and annular ligament, and is *inserted* into the base of the first phalanx.

The *Flexor ossis metacarpi* (adductor, opponens) *arises* from the unciform bone and annular ligament, and is *inserted* into the whole length of the metacarpal bone of the little finger.

*Middle palmar region.*—The muscles in this region are the

Lumbricales,  
Interossei { palmar 3.  
                  dorsal 4.

The *Lumbricales*, four in number, are accessories to the deep flexor muscles. They *arise* from the radial side of the tendons of the deep flexor, and are *inserted* into the aponeurotic expansion of the extensor tendons (*fig. 9. 7.*) on the radial side of the fingers.

The *Palmar interossei*, three in number, are placed upon the metacarpal bones, rather than between them. They *arise* from the base of the metacarpal bone of one finger, and are *inserted* into the base of the first phalanx and aponeurotic expansion of the extensor tendon of the same finger. The first (*fig. 10. 4.*) belongs to the index finger; the second, 6., to the ring finger; and the third, 8., to the little finger. The middle finger being excluded.

On turning to the dorsum of the hand, the four *dorsal interossei* are seen in the four spaces between the metacarpal bones. They are bipenniform muscles (*fig. 9. 5. 5.*), and *arise* by two heads, 6. 6., from the adjoining sides of the base of the metacarpal bones. They are *inserted* into the base of the first phalanges, and aponeurosis of the extensor tendons.

The first (*fig. 10. 3.*) is inserted into the index finger, and from its use is called abductor indicis; the second and

Fig. 10.\*



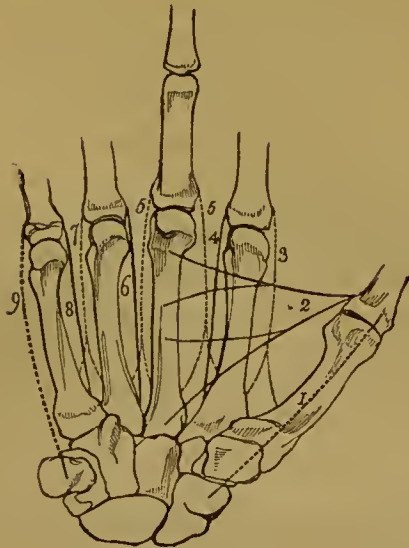

third (*fig. 9. 5. 5.*, *fig. 10. 5. 5.*) are inserted into the middle finger, compensating its exclusion from the palmar group; the fourth (*fig. 10. 7.*) is attached to the ring finger; so that each finger is provided with two interossei, with the exception of the little finger, as may be shown by a table.

*Index finger* { one dorsal (abductor indicis), *fig. 10. 3.*  
                   { one palmar, *fig. 10. 4.*

*Middle finger*, two dorsal, *fig. 10. 5. 5.*

\* *Fig. 10.* A diagram showing the abductor and adductor muscles of the hand, and the attachments and actions of the interossei. The middle finger is made longer than the rest, in order to mark the central axis of the hand, to which the movements of abduction and adduction are referrible. The dotted lines represent the six abductor muscles, and the plain lines the four adductors.

No. 1. The abductor pollicis, arising from the scaphoid bone. 2. The adductor pollicis, arising from the whole length of the middle metacarpal bone. 3. The first dorsal interosseous, the abductor of the index finger: all the dorsal interossei arise by two heads, as is seen in the diagram. 4. The first palmar interosseous, the adductor of the index finger. 5. 5. The second and third dorsal interosseous muscles, both abductors of the middle finger. 6. The second palmar interosseous, adductor of the ring-finger. 7. The fourth dorsal interosseous, abductor of the ring-finger. 8. The third palmar interosseous, adductor of the little finger. 9. The abductor of the little finger, arising from the pisiform bone.

*Ring finger* { one dorsal, *fig.* 10. 6.  
 { one palmar, *fig.* 10. 7.

*Little finger*, remaining palmar, *fig.* 10. 9.

The radial artery passes into the palm of the hand between the two heads of the first dorsal interosseous muscle and the perforating branches of the deep palmar arch, between the heads of the other dorsal interossei.

ACTIONS. — The actions of the muscles of the hand are expressed in their names. Those of the radial group belong to the thumb, and provide for three of its movements, *abduction*, *adduction*, and *flexion*. The ulnar group, in like manner, are subservient to the same motions of the little finger, and the interossei are abductors and adductors of the several fingers. The lumbricales are accessory in their actions to the deep flexors: they were called by the earlier anatomists, *fiduciæ*, i. e. fiddlers' muscles from an idea that they might effect the fractional movements by which the performer is enabled to produce the various notes on that instrument.

In relation to the axis of the hand (*fig.* 10.), the four *dorsal* interossei are *abductors*, and the three palmar, *adductors*. It will therefore be seen that each finger is provided with its proper adductor and abductor, two flexors and (with the exception of the middle and ring fingers) two extensors. The thumb has moreover a flexor and extensor of the metacarpal bone; and the little finger a flexor of the metacarpal bone without an extensor.



## CHAPTER III.

## THORAX.

THE *Thorax* is the conical cavity situated at the upper part of the trunk which contains the chief organs of respiration and circulation.

*Dissection.* — Its dissection consists in dividing the ribs on each side from the second to the fifth, and removing the anterior wall of the chest by separating its muscular connections, and sawing across the sternum.

The *Boundaries* of the chest are the *ribs*, *intercostal muscles*, *vertebral column*, and *sternum*, which form its circumference. The *first rib*, and *thoracic fascia* above, and the *diaphragm* below. It is much deeper on the posterior than on the anterior wall, in consequence of the obliquity of the diaphragm.

The *Muscles* of the chest are the *intercostals* and *triangularis sterni*.

The *intercostals* consist of muscular and tendinous fibres, which are directed obliquely between the ribs. They are disposed in two planes, the external and internal, and cross each other in the direction of their fibres.

The *External intercostals*, eleven on each side, commence posteriorly at the vertebral column, and advance forwards to within a few inches of the sternum, becoming gradually thin and aponeurotic. Their fibres are directed obliquely downwards and inwards, pursuing the same line with those of the external oblique muscle of the abdomen.

The *Internal intercostals*, eleven on each side, commence anteriorly at the sternum, and extend backwards to within a short distance of the vertebral column. Their fibres are directed obliquely downwards and backwards, and correspond in direction with those of the internal oblique muscle of the abdomen.

The intercostal vessels and nerves pursue their course between the two planes of muscles.

The *Triangularis sterni*, situated upon the inner wall of the chest, *arises* by a thin aponeurosis from the side of the sternum and sternal extremities of the costal cartilages, and is *inserted* by fleshy digitations into the cartilages of the third, fourth, fifth, and sixth ribs, and often into that of the second.

ACTIONS. — The intercostal muscles raise the ribs when they act from above, and depress them when they take their fixed point from below. They are, therefore, both inspiratory and expiratory muscles. The *triangularis sterni* draws down the costal cartilages.

The *Thoracic fascia* \* is a dense layer of cellulo-fibrous membrane stretched horizontally across the superior opening of the thorax. It is firmly attached to the concave margin of the first rib, and to the inner surface of the sternum. In front it leaves an opening for the connection of the cervical with the thoracic portion of the thymus gland; and behind it forms an arch across the vertebral column, to give passage to the œsophagus.

At the point where the great vessels and trachea pass through the thoracic fascia it divides into an ascending and descending layer. The *ascending layer* is attached to the trachea, and becomes continuous with the sheath of the carotid vessels and with the deep cervical fascia; and the *descending layer* descends upon the trachea to its bifurcation, surrounds the large vessels arising from the arch of the aorta and the upper part of the arch itself, and is continuous with the fibrous layer of the pericardium. It is connected also with the *venæ innominatæ* and superior cava, and is attached to the cellular capsule of the thymus gland.

“The thoracic fascia,” writes Sir Astley Cooper, “performs three important offices:—

1st. It forms the upper boundary of the chest, as the diaphragm does the lower.

2d. It steadily preserves the relative situation of the parts which enter and quit the thoracic opening.

3d. It attaches and supports the heart in its situation, through the medium of its connection with the aorta and large vessels which are placed at its curvature.”

\* For an excellent description of this fascia, see Sir Astley Cooper's work on the “Anatomy of the Thymus Gland.”

*Vessels and Nerves.* The *Arteries* of the parietes of the chest are the aortic intercostals; superior intercostals, from the subclavian; anterior intercostals, from the internal mammary; and the thoracic branches from the axillary.

The *Nerves* are the intercostal and thoracic branches.

#### VISCERA OF THE THORAX.

The contents of the chest are the *lungs* and *heart*, with their *investing membranes*, and the *great vessels*.

The LUNGS occupy the sides of the chest. In the healthy state they are of a pinkish grey colour mottled with black.

The *Right lung* (*fig. 11. 1.*) is larger than the left, in consequence of the inclination of the heart to the left side; it is also shorter, from the encroachment of the liver upon the right side, which presses the diaphragm upwards considerably above the level of the left.

The right lung has three *lobes*, of which the middle is the smallest, and is placed anteriorly. The *left lung* has only two.

Each lung is retained in its place by its *root* (*fig. 11. 3. 3.*), which is formed by the pulmonary artery and veins and bronchial tubes, together with the bronchial vessels and pulmonary plexuses of nerves.

The large vessels of the root of the lung are arranged in the same order from before, backwards, on both sides, viz, —

Pulmonary veins,  
Pulmonary artery,  
Bronchus.

From above, downwards, on the *right* side, this order is exactly reversed. On the *left* side the bronchus has to stoop beneath the arch of the aorta, which alters its position to the vessels. They are thus disposed on the two sides: —

<i>Right.</i>	<i>Left.</i>
Bronchus,	Artery,
Artery,	Bronchus,
Veins.	Veins.

*Structure.* — The lungs are composed of the ramifications of the bronchial tubes, which terminate in bron-

chial cells (air cells), of the ramifications of the pulmonary artery and veins, bronchial artery and veins, lymphatics and nerves. The whole of these structures being held together by cellular tissue, which forms their *parenchyma*.

*Bronchial tubes.* — The fibro-cartilaginous rings which are observed in the trachea become incomplete and irregular in the bronchi, and in the bronchial tubes are lost altogether. At the termination of these tubes the fibrous coat ceases, and the cell is formed solely by the lining mucous membrane. The ramification of the bronchial tubes is effected by a binary subdivision.

*Vessels and Nerves.* — The nutrition of the lungs is performed by the bronchial arteries. The *lymphatics* terminate at their roots in the *bronchial glands*. These glands are very numerous at the bifurcation of the trachea, and around the bronchi. In early life they resemble lymphatic glands in other situations; but in the adult, and in old age, they are quite black, and filled with carbonaceous matter, and often with calcareous deposits.

The *Nerves* are derived from the pneumogastric and sympathetic. They form two plexuses; 1. *anterior pulmonary plexus*, situated upon the front of the root of the lungs; 2. *posterior pulmonary plexus*, on the posterior aspect of the root of the lungs. The branches from these plexuses follow the course of the bronchial tubes, and are distributed to the bronchial cells.

**PLEURA.** — Each lung is enclosed in a serous membrane (*fig. 11. 5. 4. 4.*), which invests it as far as the root, and is then reflected upon the parietes of the chest. That portion of the membrane which is in relation with the lung is called *pleura pulmonalis*, and that in contact with the parietes, *pleura costalis*. The reflected portion, besides forming the internal lining to the ribs and intercostal muscles, also covers the diaphragm and the thoracic surface of the vessels at the root of the neck.

The pleura must be dissected from off the root of the lung to see the vessels of which it is formed and the pulmonary plexuses.

**MEDIASTINUM.** — The approximation of the two reflected pleuræ in the middle line of the thorax forms a septum which divides the chest into the two pulmonary cavities. This is the mediastinum. The two pleuræ are

not, however, in contact with each other at the middle line in the formation of the mediastinum, but leave a space between them which contains all the viscera of the chest excepting the lungs.

The mediastinum is divided into the *anterior*, *middle*, and *posterior*.

The *Anterior mediastinum* (*fig. 11. 6.*) is a triangular space, bounded in front by the sternum, and on either side by the pleura. It contains a quantity of loose cellular tissue, in which are found some lymphatic glands and vessels passing upwards from the liver; the remains of the thymus gland, the origins of the sterno-hyoid, and sterno-thyroid muscles, and the internal mammary vessels.

*Fig. 11.\**



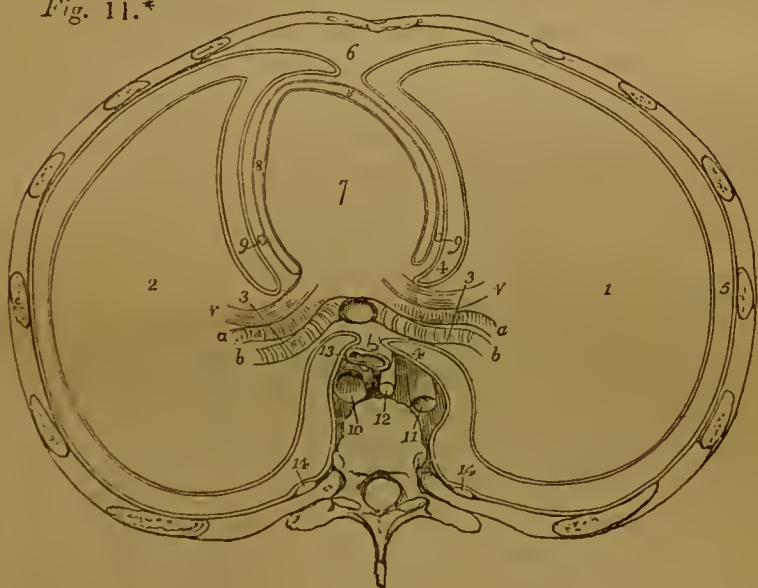

\* *Fig. 11.* A diagram representing a transverse section of the chest, and the relative position of the viscera.

No. 1. The right lung. 2. The left lung. 3. The root of the lungs, with the order of vessels from before backwards, shown. *v.* The pulmonary vein. *a.* The pulmonary artery. *b.* The bronchus. 4. 4. The point of reflection of the pleura, from the root of the lung upon the parietes. 5. The cavity of the pleura: that which is in contact with the lung is the pleura pulmonalis, and that with the wall of the chest, pleura costalis. 6. The anterior mediastinum, bounded by the sternum in front, and by the pleura at each side. 7. The heart, in the middle mediastinum. 8. The cavity of the pericardium. 9. 9. The phrenic nerves lying between the pleura and pericardium,

The *Middle mediastinum* (*fig. 11. 7.*) contains the heart enclosed in its pericardium, 8. 8.; the ascending aorta; the bifurcation of the trachea; the superior vena cava; and the phrenic nerves, 9. 9.

The *Posterior mediastinum* is bounded behind by the vertebral column, in front by the pericardium, and on each side by the pleura. It contains the descending aorta (*fig. 11. 10.*); the greater, 11., and lesser azygos veins, and superior intercostal vein; the thoracic duct, 12.; the œsophagus and pneumogastric nerves, 13.; and the great splanchnic nerves.

Previously to opening the pericardium, if the sides of the middle mediastinum be examined, the *phrenic nerves*, 9. 9., will be seen shining through the pleura in front of the roots of the lungs. The left phrenic nerve is a little longer than the right, in consequence of having to curve around the convexity of the heart, and from the greater depth of the diaphragm on the left, than on the right side. The phrenic nerves arise from the third, fourth, and fifth cervical nerves, and are distributed to the diaphragm, where they communicate, particularly the left, with filaments from the solar plexus.

*Pericardium.* (*fig. 11. 8*) The pericardium is a fibro-serous membrane like the dura mater, and resembles that membrane, also, in deriving its serous layer from the reflected serous membrane of the viscus which it encloses. It consists, therefore, of two layers, an external fibrous and an internal serous. The *fibrous* layer is attached, above, to the great vessels at the root of the heart, being continuous with the thoracic fascia, and below to the tendinous portion of the diaphragm. The serous membrane invests the heart, and is then reflected upon the inner surface of the fibrous layer.

If the pericardium be laid open, the heart is brought into view.

The HEART (*fig. 11. 7., fig. 12.*) is situated obliquely

---

in front of the root of the lungs. 10. The descending aorta. 11. The vena azygos. 12. The thoracic duct. 13. The œsophagus, accompanied by the two pneumogastric nerves. These parts, from No. 10. to 13., are all within the posterior mediastinum, which is bounded on each side by the pleura, and behind by the vertebral column. 14. 14. The sympathetic nerve at each side.

in the chest, the *base* being directed, upwards and backwards towards the right shoulder; the *apex* forwards, and to the left, points to the space between the fifth and sixth ribs, at about two or three inches from the sternum. Its *under side* is flattened and rests upon the tendinous portion of the diaphragm; its *upper side* is rounded and convex, and formed principally by the right ventricle, and partly by the left. Surmounting the ventricles are the corresponding auricles, whose auricular appendages are directed forwards, and slightly overlap the root of the pulmonary artery. The pulmonary artery is the large anterior vessel at the root of the heart: it crosses obliquely the commencement of the aorta. The heart consists of two auricles and two ventricles, which are respectively named, from their position, right and left. The right is the venous side of the heart; it receives into its auricle the venous blood from every part of the body, by the superior and inferior cavæ and coronary vein. From the auricle the blood passes into the ventricle, and from the ventricle through the pulmonary artery, to the capillaries of the lungs. From these it is returned as arterial blood to the left auricle; from the left auricle it passes into the left ventricle; and from the left ventricle is carried through the aorta, to be distributed to every part of the body, and again returned to the heart by the veins. This constitutes the course of the *adult circulation*.

The heart is best studied *in situ*. If, however, it be removed from the body, it should be placed in the position indicated in the above description of its situation. A transverse incision should then be made along the ventricular margin of the right auricle, from the appendix to its right border, and crossed by a perpendicular incision, carried from the superior to the inferior cava. The coagulated blood should be withdrawn. Sometimes some fine specimens of white fibrine are found with the coagulum, at other times it is yellow and gelatinous. This appearance deceived the older anatomists, who called these substances "polypus of the heart:" they are also frequently found in the right ventricle, and sometimes in the left cavities.

The RIGHT AURICLE (*fig. 12. 1.*) is larger than the left, and is divided into a principal cavity, and an appendix

auriculæ, 8. The interior of this auricle presents for examination five openings; two valves; two relicts of fœtal structure; and two peculiarities in the proper structure of the auricle. They may be thus arranged:—

Openings	-	{ Superior cava, Inferior cava, Coronary vein, Foramina Thebesii, Auriculo-ventricular opening.
Valves	-	{ Eustachian valve, Coronary valve.
Relicts of fœtal structure	{	Annulus ovalis, Fossa ovalis.
Structure of the auricle	{	Tuberculum Loweri, Musculi pectinati.

The *Superior cava* (*fig. 12. 2.*) returns the blood from the upper half of the body, and opens into the upper and front part of the auricle.

*Fig. 12.\**



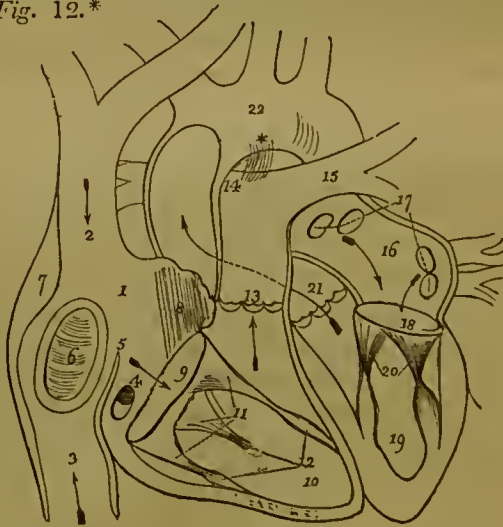

\* *Fig. 12.* The cavities of the heart.

No. 1. The right auricle. 2. The entrance of the superior cava. 3. The entrance of the inferior cava. 4. The opening of the coronary vein, half closed by its valve. 5. The Eustachian valve. 6. The fossa ovalis, surrounded by the annulus ovalis. 7. The tuberculum Loweri. 8. The musculi pectinati. 9. The auriculo-ventricular opening. 10. The right ventricle. 11. The tricuspid valve, attached



The *Inferior cava*, 3., returns the blood from the lower half of the body, and opens into the lower and posterior wall, close to the partition between the auricles (septum auricularum). The direction of these two vessels is such, that a stream forced through the superior cava would be directed towards the auriculo-ventricular opening. In like manner, a stream rushing upwards by the inferior cava would force its current against the septum auricularum; this is the proper direction of the two currents during foetal life.

The *Coronary vein* (*fig. 12. 4.*) returns the venous blood from the substance of the heart; it opens into the auricle between the inferior cava and the auriculo-ventricular opening, under cover of the coronary valve.

The *Foramina Thebesii*\* are minute pore-like openings, by which the venous blood exhales directly from the muscular structure of the heart into the auricle, without entering the venous current. These openings are also

by the chordæ tendineæ to the carneæ columnæ, 12. 13. The pulmonary artery, guarded at its commencement by three semilunar valves. 14. The right pulmonary artery, passing beneath the arch and behind the ascending aorta. 15. The left pulmonary artery, crossing in front of the descending aorta. \* The remains of the ductus arteriosus, acting as a ligament between the pulmonary artery and arch of the aorta. The arrows mark the course of the venous blood through the right side of the heart. Entering the auricle by the superior and inferior cavæ, it passes through the auriculo-ventricular opening into the ventricle, and thence through the pulmonary artery to the lungs. 16. The left auricle. 17. The openings of the four pulmonary veins. 18. The auriculo-ventricular opening. 19. The left ventricle. 20. The mitral valve, attached by its chordæ tendineæ to two large columnæ carneæ, which project from the walls of the ventricle. 21. The commencement and course of the ascending aorta behind the pulmonary artery, marked by an arrow. The entrance of the vessel is guarded by three semilunar valves. 22. The arch of the aorta. The comparative thickness of the two ventricles is shown in the diagram. The course of the pure blood through the left side of the heart is marked by arrows. The blood is brought from the lungs by the four pulmonary veins into the left auricle, and passes through the auriculo-ventricular opening into the left ventricle, from whence it is conveyed by the aorta to every part of the body.

\* Adam Christian Thebesius. His discovery of the openings now known by his name is contained in his "Dissertatio Medica de Circulo Sanguinis in Corde," 1708.

found in the left auricle, and in the right and left ventricles.

The *Auriculo-ventricular opening* (*fig. 12. 9.*) is the large opening of communication between the auricle and ventricle.

VALVES. — The *Eustachian* \* *valve* (*fig. 12. 5.*) is a part of the apparatus of fœtal circulation, and serves to direct the placental blood from the inferior cava, through the foramen ovale into the left auricle. In the adult it is a mere vestige and imperfect, though sometimes it remains of large size. It is formed by a fold of the lining membrane of the auricle, and is situated between the opening of the inferior cava and the auriculo-ventricular opening. It is generally connected with the *Coronary valve*, 4., which is a semilunar fold of the lining membrane, stretching across the mouth of the coronary vein, and preventing the reflux of the blood in the vein during the contraction of the auricle.

The *Annulus ovalis* is situated on the septum auricularum, opposite the termination of the inferior cava. It is the rounded margin of the septum, 6., which occupies the place of the foramen ovale in the fœtus.

The *Fossa ovalis* (*fig. 12. 6.*) is an oval depression corresponding with the foramen ovale in the fœtus. This opening is closed at birth by a thin valvular layer, which is continuous with the left margin of the annulus. The depression or fossa in the right auricle results from this arrangement. There is no fossa ovalis in the left auricle.

The *Tuberculum Loweri* † (*fig. 12. 7.*) is the portion of auricle intervening between the openings of the superior and inferior cavæ. Being thicker than the walls of the veins, it forms a projection, which was supposed, by Lower, to direct the blood from the superior cava into the auriculo-ventricular opening.

The *Musculi pectinati*, 8., are small muscular columns situated in the appendix auriculæ. They are very nume-

\* Bartholomew Eustachius, born at San Severino, in Naples, was Professor of Medicine in Rome, where he died in 1570. He was one of the founders of modern anatomy, and the first who illustrated his works with good engravings on copper.

† Richard Lower, M. D. "Tractatus de Corde; item de Motu et Colore Sanguinis," 1669.

rous, and are arranged parallel with each other; hence their cognomen, "*pectinati*," like the teeth of a comb.

The RIGHT VENTRICLE, 10., is triangular and three-sided in its form. Its anterior side is convex, and forms the larger proportion of the front of the heart. The inferior side is flat, and rests upon the diaphragm; and the inner side corresponds with the partition between the two ventricles, septum ventriculorum.

The right ventricle is to be laid open by making an incision parallel with, and a little to the right of, the middle line, from the pulmonary artery in front, to the apex of the heart, and thence by the side of the middle line behind, to the auriculo-ventricular opening.

It contains, to be examined, two openings, the auriculo-ventricular and that of the pulmonary artery; two apparatuses of valves, the tricuspid and semilunar; and a muscular and tendinous apparatus belonging to the tricuspid valves. They may be thus arranged:—

Auriculo-ventricular opening,  
Opening of the pulmonary artery,  
Tricuspid valves,  
Semilunar valves,  
Chordæ tendineæ,  
Carneæ columnæ.

The *Auriculo-ventricular opening* (*fig.* 12. 9.) is surrounded by a fibrous ring, covered by the lining membrane of the heart. It is the opening of communication between the right auricle and ventricle.

The *Opening of the pulmonary artery*, 13., is situated close to the septum ventriculorum, on the left side of the right ventricle, and upon the anterior aspect of the heart.

The *Tricuspid valves* (*fig.* 12. 11.) are three triangular folds of the lining membrane, strengthened by a thin layer of tendinous fibres. They are connected around the auriculo-ventricular opening by their base. Their sides and apex are thickened, and give attachment to a number of slender tendinous cords, called chordæ tendineæ. The *chordæ tendineæ* are the tendons of the thick muscular columns (*columnæ carneæ*), 12. which stand out from the walls of the ventricle, and serve as

muscles to the valves. A number of these tendinous cords converge to a single muscular attachment. The tricuspid valves prevent the regurgitation of the blood into the auricle during the contraction of the ventricle, and they are prevented from being themselves driven back by the chordæ tendineæ and their muscular attachments.

This connection of the muscular columns of the heart to the valves, has caused their division into active and passive.

The *Active* valves are the tricuspid and mitral; the *Passive* the mere folds of lining membrane, viz. the semi-lunar, Eustachian, and coronary.

Mr. T. W. King, of Guy's Hospital, has made the tricuspid valves a subject of special investigation, and has recorded his observations in a very interesting paper \* in the Guy's Hospital reports. The valves consist, according to Mr. King, of *curtains, cords, and columns*. The *anterior valve, or curtain*, is the largest, and is so placed as to prevent the filling of the pulmonary artery during the distension of the ventricle. The *right valve, or curtain*, is of smaller size, and is situated upon the right side of the auriculo-ventricular opening. The third valve, or "*fixed curtain*," is connected by its cords to the septum ventriculorum. The *cords* (chordæ tendineæ) of the anterior curtain are attached, principally, to a long *column* (columna carnea), which is connected with the "right or thin and *yielding wall*" of the ventricle. From the lower part of this column a transverse muscular band, the "*long moderator band*," is stretched to the septum ventriculorum or "*solid wall*" of the ventricle. The right curtain is connected, by means of its *cords*, partly with the long column, and partly with its own proper column, the *second column*, which is also attached to the "*yielding wall*" of the ventricle. A third and smaller column is generally connected with the right curtain. The "*fixed curtain*" is named from its attachment to the "*solid wall*" of the ventricle, by means of cords only, without fleshy columns.

\* "Essay on the Safety Valve Function in the Right Ventricle of the Human Heart," by T. W. King. Guy's Hospital Reports, vol. 2.



From this remarkable arrangement of the valves, it follows, that if the right ventricle be over distended, the thin, or "*yielding wall*," will give way, and carry with it the columns of the anterior and right valves. The cords connected with these columns will draw down the edges of the valves, and produce an opening between the curtains, through which the superabundant blood may escape, and the ventricle be relieved from its over pressure. This beautiful mechanism is therefore adapted, to fulfil the "*function of a safety valve*."

The *Columnæ carneæ* (fleshy columns) is a name expressive of the appearance of the internal walls of the ventricles, which seem formed of muscular columns interlacing in almost every direction. They are divided into three sets, according to the manner of their connection. 1. The greater number are attached by the whole of one side, and merely form convexities into the cavity of the ventricle. 2. Others are connected by both extremities, being free in the middle. 3. And a few are attached by one extremity only to the walls of the heart, the other giving insertion to the chordæ tendineæ.

The *Semilunar valves* (*fig. 12. 13.*) are three folds of the lining membrane, situated around the commencement of the pulmonary artery. They are attached by their convexities, and free by the concavities, which are directed upwards in the course of the vessel, so that, during the current of the blood along the artery, they are pressed against the sides of the cylinder, but if any attempt at regurgitation ensue, they are immediately expanded, and effectually close the entrance of the tube.

In the centre of the free margin of each of the valves, is a small fibro-cartilaginous tubercle, called *corpus Arantii*\*, which locks in with the two others during the closure of the valves, and secures the triangular space that would otherwise be left by the approximation of three semilunar folds.

Between the semilunar valves and the cylinder of the artery are three pouches, called the *pulmonary sinuses*. Similar sinuses are situated beneath the valves at the com-

\* Julius Cæsar Arantius, Professor of Medicine, in Bologna. He was a disciple of Vesalius, one of the founders of modern anatomy. His treatise "*De Humano Fœtu*" was published at Rome, in 1564.

mencement of the aorta, and are much larger and more capacious than those of the pulmonary artery.

The *Pulmonary artery* commences by a scalloped border, corresponding with the three valves, which are attached along its edge. It is connected to the ventricle by fibrous tissue, and by the lining membrane of the heart.

The LEFT AURICLE (*fig. 12. 16.*) is somewhat smaller than the right; of a cuboid form, and situated more posteriorly. The *appendix auriculæ* is constricted at its junction with the auricle, and has an arborescent appearance. It is directed forwards towards the root of the pulmonary artery, to which the auriculæ of both sides appear to converge.

The left auricle is to be laid open by a  $\perp$  shaped incision, the horizontal section being made along the border which is attached to the base of the ventricle.

It presents for examination five openings, and the muscular structure of the appendix these are :

Four pulmonary veins,  
Auriculo-ventricular opening,  
Musculi pectinati.

The *Pulmonary veins* (*fig. 12. 17.*), two from the right lung, and two from the left, open into the corresponding sides of the auricle. The two left pulmonary veins terminate frequently by a common opening.

The *Auriculo-ventricular opening*, 18., is the aperture of communication between the ventricle and auricle.

The *Musculi pectinati* are fewer in number than in the right auricle, and are situated only in the appendix auriculæ.

LEFT VENTRICLE.—The left ventricle is to be opened, by making an incision a little to the left of the septum ventriculorum, and continuing it around the apex of the heart, to the auriculo-ventricular opening behind.

The left ventricle (*fig. 12. 19.*) is conical, both in external figure, and in the form of its internal cavity. It forms the apex of the heart, by projecting beyond the right ventricle, while the latter has the advantage in length towards the base. Its walls are about seven lines in thickness, those of the right ventricle being about  $2\frac{1}{2}$  lines.

It presents for examination in its interior two openings,

two valves, and the tendinous cords and muscular columns ; they may be thus arranged :

Auriculo-ventricular opening,  
Aortic opening,  
Mitral valves,  
Semilunar valves,  
Chordæ tendineæ,  
Columnæ carneæ.

The *Auriculo-ventricular opening*, 18., is a dense fibrous ring, covered by the lining membrane of the heart, but smaller in size than that of the right side.

The *Mitral valves*, 20., are attached around the auriculo-ventricular opening, as are the tricuspid in the right ventricle. They are thicker than the tricuspid, and consist of only two segments, of which the larger is placed between the auriculo-ventricular opening and the commencement of the aorta, and acts the part of a valve to that foramen, during the filling of the ventricle. The difference of size of the two valves, both being triangular, and the space between them, has given rise to the idea of a "*bishop's mitre*," after which they are named.

These valves, like the tricuspid, are furnished with an apparatus of tendinous cords, *chordæ tendineæ*, which are attached to two very large *columnæ carneæ*.

The *Columnæ carneæ* admit of the same arrangement into three kinds, as on the right side. Those which are free by one extremity are only two in number, and much larger than those on the opposite side.

The *Semilunar valves*, 21., are placed around the commencement of the aorta, like those of the pulmonary artery, and, like them, are attached to the scolloped border, by which the aorta is connected with the ventricle. The tubercle in the centre of each fold is larger than those in the pulmonary valves, and it was these that Arantius particularly described ; but the term "*corpora Arantii*," is now applied indiscriminately to both. The fossæ between the semilunar valves and the cylinder of the artery are much larger than those of the pulmonary artery ; they are called the "*sinus aortici*."

STRUCTURE OF THE HEART.—The muscular fibres of the heart are divided into proper and common. The

*proper fibres* of the auricles form a thin muscular layer over its surface, their extremities being attached to the fibrous rings of the auriculo-ventricular openings. The *common fibres* are wound transversely around both auricles, and serve to bind them together.

The *proper fibres* of the ventricles are oblique, in their direction, and are wound spirally round and round, so as to form two irregular conical cylinders, open at both extremities.

The *common fibres* take their origin from the fibrous rings of the auriculo-ventricular openings, and descend obliquely from the right towards the left, in front, and from the left to the right behind, to the apex of the heart. Here they are reflected inwards, through the opening in the inferior extremity of the cylinder of the proper fibres, and form the inner muscular stratum of the ventricles. They terminate by being inserted, as they arose, into the fibrous rings of the auriculo-ventricular openings.

Thus it is, that the common fibres hold both the auricles and ventricles together, the common point of insertion being the zones of the auriculo-ventricular openings. They form, therefore, the superficial layer of the heart, passing from one ventricle across to the other, and by a peculiar turn upon themselves at the apex are reflected inwards through the inferior openings of the conical cylinders, so as to form the internal or deep layer of the ventricles, enclosing between their two layers the cylinders of the proper fibres.

**VESSELS.**—The *Arteries* of the heart are the right and left coronary.

The *Left* or *anterior coronary* passes forwards, between the pulmonary artery and left appendix auriculæ, and runs along the line of union of the two ventricles to the apex of the heart, where it inosculates with the right coronary. It supplies the left auricle and the adjoining sides of both ventricles.

The *Right* or *posterior coronary* passes forwards, between the root of the pulmonary artery and the right auricle, and winds along the auriculo-ventricular groove, to the posterior median furrow, where it descends upon the posterior aspect of the heart to its apex, and inosculates with the left coronary. It is distributed to the right auricle and to the posterior surface of both ventricles.

Both coronary arteries arise from the root of the aorta in the sinus aortici, behind the semilunar valves.



The *Veins* accompany the arteries, and empty themselves by the common coronary vein into the right auricle.

The *Lymphatics* terminate in the glands about the root of the heart.

NERVES.—The *Nerves* of the heart are derived from the cardiac plexuses, which are formed by communicating filaments from the sympathetic and pneumogastric.

GREAT VESSELS OF THE HEART.

The *Vessels* at the root of the heart may be thus arranged:—

- Superior and inferior cava,
- Pulmonary artery,
- Four pulmonary veins,
- Aorta.

As all these vessels bear a certain relation to the aorta, we shall therefore commence by describing that trunk.

The *Aorta* (*fig. 12. 21, 22.*) arises from the left ventricle, at the middle of the root of the heart. It ascends at first to the right, then curves backwards and to the left, and descends on the left side of the vertebral column to the fourth lumbar vertebra. Hence it is divided into the ascending, arch, and descending aorta.

RELATIONS.—The *Ascending aorta* has in relation with it, in front, the trunk of the pulmonary artery, thoracic fascia, and pericardium; behind, the right pulmonary veins and artery; to the right side, the right auricle and superior cava; and to the left, the left auricle and trunk of the pulmonary artery.

Plan of the *relations* of the ascending Aorta.

*In Front.*

- Pericardium.
- Thoracic fascia.
- Pulmonary artery.

*Right Side.*

- Superior cava.
- Right auricle.



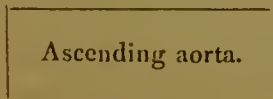

*Left Side.*

- Pulmonary artery.
- Left auricle.

*Behind.*

- Right pulmonary artery.
- Right pulmonary veins.

ARCH. — The upper border of the arch is parallel with the second dorsal vertebra, and it terminates opposite the lower border of the third.

The anterior surface of the arch is crossed by the left pneumogastric nerve, and the cardiac branches of that nerve, and of the sympathetic.

The posterior surface of the arch is in relation with the bifurcation of the trachea and great cardiac plexus, the cardiac and left recurrent nerves, and the thoracic duct.

The superior border gives off the three great arteries, viz. the innominata, left carotid, and left subclavian.

The inferior border or concavity of the arch is in relation with the remains of the ductus arteriosus, the cardiac ganglion and left recurrent nerve, and has passing beneath it the right pulmonary artery and left bronchus.

#### Plan of the *relations* of the arch of the Aorta.



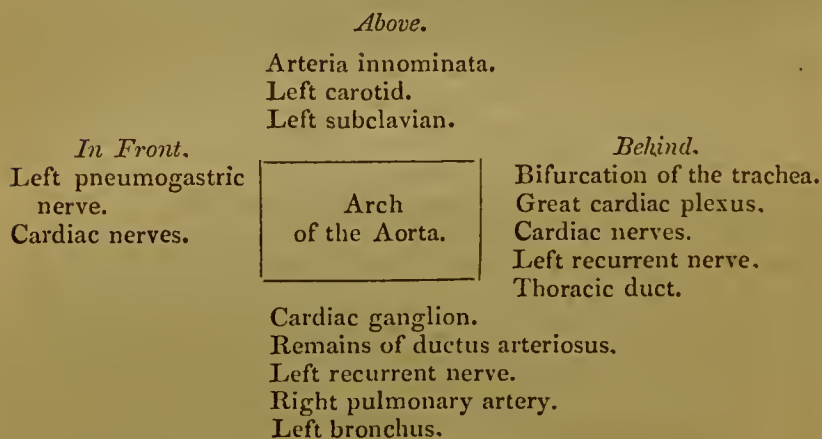

The *Descending aorta* is situated in the posterior mediastinum, and rests upon the vertebral column. Its relations will be described with that space.

The *Pulmonary artery* (*fig. 12. 13.*) arises from the upper part of the left side of the right ventricle, in front of the origin of the aorta. It crosses the root of the aorta somewhat obliquely to the under surface of the arch, to which it is connected by a ligamentous cord (*fig. 12.\**), the remains of the ductus arteriosus. It

then divides into two branches, the right and left pulmonary arteries.

The *Right pulmonary artery*, 14., passes beneath the arch and behind the ascending aorta, to the root of the right lung, where it divides into branches which are distributed to its three lobes.

The *Left pulmonary artery*, 15., rather larger than the right, passes in front of the descending aorta to the root of the left lung.

The *Superior vena cava* (*fig. 12. 2. fig. 13. 1.*) is a short trunk situated to the right, and rather in front of the ascending aorta. It is formed by the junction of the two *venæ innominatæ*.

The *Venæ innominatæ* (*fig. 13. 2, 3.*) are formed by the junction of the internal jugular, 4., and subclavian veins, 5., at each side. The right vena innominata is short, and descends almost vertically to the superior cava. The left is long, and crosses obliquely the branches arising from the arch of the aorta.

The *Inferior cava* (*fig. 12. 3.*) passes through a quadrilateral opening in the tendinous centre of the diaphragm, and immediately enters the right auricle, so that its extent within the chest is not more than half or three quarters of an inch.

PULMONARY VEINS. — The *Right pulmonary veins*, anterior to the other vessels in the root of the lung, pass behind the right auricle to open into the right side of the left auricle.

The *Left pulmonary veins*, also anterior to the other vessels in the root of the lung, pass in front of the descending aorta to open into the left side of the corresponding auricle.

TRACHEA and BRONCHI. — Behind the arch of the aorta, the trachea divides into the two bronchi. The *right bronchus* passes off at right angles, and enters the upper part of the right lung. It crosses behind the superior cava, and has the vena azygos curving around it to terminate in that vein. The *left bronchus* is oblique in its direction, having to stoop beneath the arch of the aorta to reach the root of the lung. It enters the lung, therefore, at the middle, and not at the upper part, as

does the right. Hence the difference of relation of the two bronchi in the roots of the lungs.

POSTERIOR MEDIASTINUM. — If the lungs be removed near to their roots, or thrown to one side, the posterior mediastinum may be dissected and examined.

The contents of the *posterior mediastinum*, are the

Descending aorta,  
Vena azygos major,  
Vena azygos minor,  
Superior intercostal vein,  
Thoracic duct,  
Œsophagus,  
Pneumogastric nerves,  
Great splanchnic nerves.

The *Descending* or *Thoracic aorta* (*fig.* 11. 10.) is situated to the left side of the vertebral column, but approaches the middle line as it descends, and at the aortic opening of the diaphragm is altogether in front of the column. After entering the abdomen, it again falls back to the left side.

RELATIONS. — It is in relation, behind, with the vertebral column and lesser vena azygos; in front, with the œsophagus and right pneumogastric nerve; to the left side, with the pleura; and to the right, with the thoracic duct.

Plan of the *relations* of the descending thoracic Aorta.



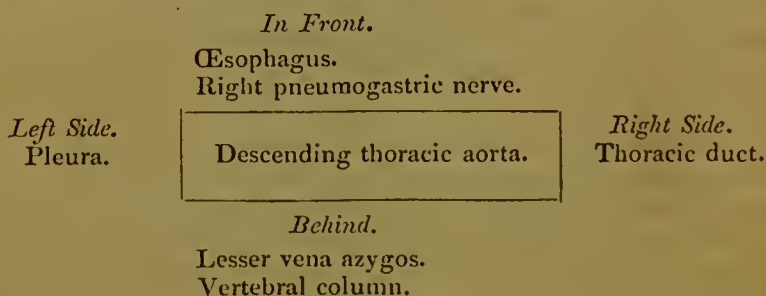

BRANCHES. — Its branches are pericardiac, bronchial, œsophageal, and intercostal arteries.

The *Pericardiac* are a few twigs to the posterior part of the pericardium.



The *Bronchial*, *two superior*, and *two inferior*, arise from the upper part of the artery, and pass to the roots of the lungs, to be distributed with the bronchial tubes. They are the nutritious arteries of the lungs.

The *Œsophageal* are several small branches given off from the front part of the aorta to the œsophagus.

The *Intercostal*, or posterior intercostal branches are ten in number on each side, the two superior spaces being supplied by the superior intercostal artery, a branch of the subclavian. The right intercostals are longer than the left, on account of the position of the aorta. They cross the vertebral column behind the thoracic duct, vena azygos major, and sympathetic nerve, to the intercostal spaces, the left passing beneath the lesser vena azygos and sympathetic. In the intercostal spaces, or rather upon the external intercostal muscles, each artery gives off a dorsal branch for the supply of the muscles of the back. It then comes into relation with its vein and nerve, the former being above, and the latter below, and divides into two branches, which run along the borders of the contiguous ribs between the two planes of intercostal muscles, and anastomose with the anterior intercostal arteries, branches of the internal mammary. The branch corresponding with the lower border of the rib is the larger of the two. They are protected from pressure during the action of the intercostal muscles, by little tendinous arches thrown across and attached by each extremity to the bone.

The venæ azygos and superior intercostal vein, form a kind of system of themselves for returning the venous blood from the parietes of the chest and vertebral column, in the vacant interval left by the two cavæ, as they advance forwards to be connected with the heart. They likewise establish a communication between those two trunks.

The *Vena azygos major* (*fig. 13. 8. fig. 11. 11.*) arises in the lumbar region by a communication with the lumbar veins; sometimes it is joined by a branch directly from the inferior vena cava, or by one from the renal vein. It passes through the aortic opening in the diaphragm, and ascends upon the right side of the vertebral column to the third dorsal vertebra, where it arches forwards over

the right bronchus, and terminates in the superior cava. It receives all the intercostal veins of the right side, together with the bronchial and vena azygos minor.

The *Vena azygos minor* (*fig. 13. 9.*) commences in the lumbar region, on the left side, by a communication with the lumbar or renal veins. It passes beneath the border of the diaphragm, and ascending upon the left side of the vertebral column, crosses the fifth or sixth dorsal vertebra to open into the vena azygos major. It receives the six or seven lower intercostal veins of the left side.

The azygos veins are said to have no valves.

The *Superior intercostal vein* (*fig. 13. 7.*) is the trunk formed by the union of the five or six upper intercostal veins of the left side. It communicates below with the vena azygos minor, and ascends to terminate in the left vena innominata.

The *Thoracic duct* (*fig. 11. 12.*) arises in the abdomen from the *receptaculum chyli*, which is situated on the second lumbar vertebra. It enters the thorax through the aortic opening in the diaphragm, behind and between the aorta and vena azygos. Then ascends per-



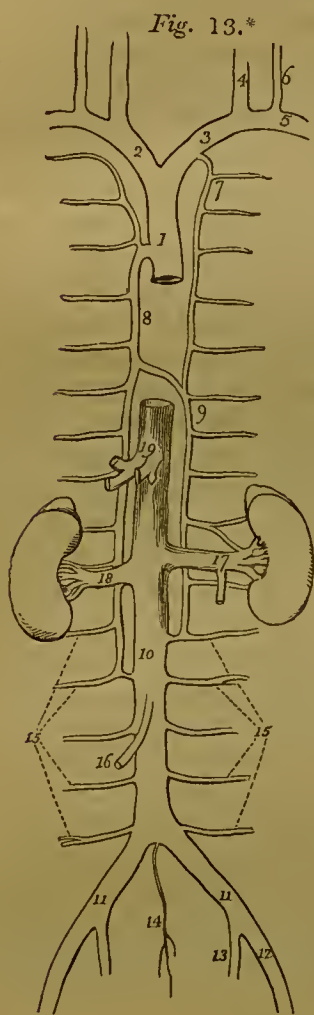

\* *Fig. 13.* The veins of the trunk.

No. 1. The superior vena cava. 2. The right vena innominata. 3. The left vena innominata. 4. The internal jugular vein of the left side. 5. The subclavian vein of the left side. 6. The external jugular vein. 7. The superior intercostal vein. 8. The great vena azygos, communicating inferiorly with one of the lumbar veins. 9. The lesser vena azygos, communicating inferiorly with a lumbar and with the left renal vein. 10. The inferior vena cava. 11. 11. The

pendicularly between the aorta and vena azygos, passes behind the arch of the aorta, and along the course of the left subclavian artery into the neck, where it makes a sudden turn downwards, and terminates at the junction of the left jugular with the left subclavian vein.

In the thorax it often divides into two or three branches, which afterwards reunite. It is provided with valves like the rest of the lymphatic system.

The thoracic duct is the common lymphatic trunk of the whole of the lower half of the body, the left side of the thorax, the left upper extremity, and the left side of the head and neck.

The lymphatic vessels of the right side of the thorax, right upper extremity, and right side of the head and neck, unite to form the *ductus lymphaticus dexter*, which opens into the junction of the right jugular and subclavian veins.

The *Œsophagus* (*fig. 11. 13.*) commences on a level with the lower border of the cricoid cartilage, opposite to the fifth cervical vertebra. It descends upon the vertebral column, a little to the left of the trachea, and passing down behind the arch of the aorta, becomes placed immediately in front of the descending aorta upon which it lies. Near to the lower part of the chest it advances forwards, and passes through a muscular opening in the diaphragm to terminate in the stomach. It is accompanied by the pneumogastric nerves.

**PNEUMOGASTRIC NERVES.** — The *Right pneumogastric nerve*, after its entrance into the chest, between the right subclavian artery and vein, descends obliquely behind the superior cava and behind the root of the lungs, to the posterior surface of the œsophagus, along which it runs to the stomach.

The *Left pneumogastric nerve* runs parallel with the left subclavian artery at its entrance into the chest, crosses the arch of the aorta, then passes behind the root of the

two common iliac veins. 12. The right external iliac. 13. The internal iliac vein. 14. The vena sacra media. 15. 15. The lumbar veins. 16. The right spermatic vein. 17. The left renal vein, into which is seen opening from below the left spermatic vein. 18. The right renal vein. 19. The hepatic veins.

left lung to the anterior surface of the œsophagus, along which it proceeds to the stomach.

BRANCHES. — At their entrance into the chest they both give off *cardiac branches* (*fig. 19. 14.*) to the cardiac plexuses. The left (*fig. 17. 14.*), while crossing the arch of the aorta, gives off the *left recurrent nerve*, which winds around the arch close to the cord of the ductus arteriosus, and ascends by the side of the trachea to be distributed to the larynx.

At the roots of the lungs some branches are distributed upon their anterior aspect, forming the *anterior pulmonary plexuses*, and a larger number behind, constituting by their communications the *posterior pulmonary plexuses*. (*Fig. 19, p.*) The pulmonary plexuses, particularly the anterior, are augmented by branches from the great cardiac plexus. The branches of these plexuses are distributed with the bronchial tubes to the bronchial cells.

On the œsophagus the nerves divide into a number of branches, which communicate with each other and constitute the *œsophageal plexus*. (*Fig. 19. 17.*) Near to the pylorus they collect into two principal trunks, which form a kind of nervous collar around the lower end of the œsophagus, from which branches are distributed to the stomach. The left pneumogastric supplies chiefly the anterior surface of the stomach. The right supplies the posterior surface, and terminates in the solar plexus.

The great splanchnic nerves are derived from the dorsal portion of the sympathetic, with which they are described.

All these parts contained in the posterior mediastinum are held together by a loose cellular tissue, in which are contained a number of lymphatic glands.

The *Sympathetic nerve* (*fig. 11. 14. fig. 50.*) in the chest consists of a chain of ganglia, extending along each side of the vertebral column. The ganglia, twelve in number, rest upon the heads of the ribs, and are covered by the pleura costalis.

Each ganglion, considered as a centre, gives off four sets of branches — 1. to join the ganglion above; 2. to join the ganglion below; 3. to each of the intercostal nerves; 4. to the viscera of the thorax and abdomen. The latter consist of branches to the cardiac and pul-



monary plexuses and posterior mediastinum, and of two named branches, the greater and lesser splanchnic nerves.

The *Greater splanchnic nerve* (*fig. 50. 12.*) is formed by the union of filaments from the sixth, seventh, eighth, ninth, and tenth ganglia. It passes inwards to the posterior mediastinum, resting upon the side of the vertebral column, and pierces the crus of the diaphragm to join the semilunar ganglion in the abdomen.

The *Lesser splanchnic nerve*, 14., is formed by the union of filaments from the tenth and eleventh ganglia. It pierces the diaphragm and joins the renal plexus.

The *Intercostal nerves*, twelve in number, issue from the intervertebral foramina, and divide into two branches:— 1. A posterior branch which passes backwards between the ribs, and is distributed to the muscles of the back; 2. An anterior branch (intercostal) which follows the course of the intercostal artery between the two intercostal muscles. It gives off numerous branches in its course, and near to the sternum pierces the external intercostal muscle, to be distributed to the pectoralis major and integument. At the great convexity of the chest it gives off a *cutaneous branch*, which pierces the muscles, and is distributed to the integument on the side of the trunk.

*Cardiac ganglion and plexuses.*—Beneath the arch of the aorta to the right of the ligament of the ductus arteriosus is a large sympathetic ganglion, the *cardiac ganglion*. It receives the superior cardiac nerve (*superficialis cordis*) from each side, and branches from the pneumogastric and recurrent nerves, and gives off a number of filaments, which form a plexus by their communications—the *anterior cardiac plexus*. The branches of this plexus pass downwards on the right side of the pulmonary artery to the left coronary artery, where they receive the name of *anterior coronary plexus*, and are distributed to the anterior aspect of the heart.

The inferior and middle cardiac nerves converge to the *great cardiac plexus*, which is situated upon the bifurcation of the trachea, behind the arch of the aorta, and above the right pulmonary artery. From this plexus proceed two sets of branches— 1. *Anterior*, which pass

forwards between the aorta and pulmonary artery, and are distributed principally to the right auricle, communicating with the anterior coronary plexus; 2. *Posterior*, more numerous, which follow the course of the right coronary artery, and form the *posterior coronary plexus*. The branches of this plexus are distributed to the left auricle and posterior surface of the ventricle.

Besides those to the heart, numerous branches are sent from the cardiac plexuses to the pulmonary plexuses, particularly to the anterior.

When these nerves have been examined, the student should apply himself to observe the relations of the large vessels and tubes at the upper part of the thorax. He will find the left vena innominata the most superficial, lying obliquely across the three branches of the arch of the aorta, as it descends to form the superior cava with the vena innominata of the right side. It receives the superior intercostal and inferior thyroid veins.

The vessels at the upper part of the thorax may be thus arranged in their order from before backwards: —

Left vena innominata,  
Right vena innominata,  
Arteria innominata,  
Left carotid,  
Trachea,  
Œsophagus,  
Left subclavian artery,  
Thoracic duct.

Having completed the study of the thorax, the student should now continue his dissection of the upper extremity, page 75.

## CHAPTER IV.

## REGION OF THE BACK.

It is customary in most dissecting-rooms to turn the body upon its face after the lapse of a few days, that the student may have an opportunity of studying the muscles of the back and the posterior parts of the limbs. The student must, therefore, endeavour to accommodate his dissection to these rules.

The *region of the back* is, from its extent, common to the neck, the upper extremities, and the abdomen. The muscles of which it is composed are numerous, and may be arranged into six layers.

*First Layer.*

Trapezius,  
Latissimus dorsi.

Transversalis colli,  
Trachelo-mastoideus,  
Complexus.

*Second Layer.*

Levator anguli scapulæ,  
Rhomboides minor,  
Rhomboides major.

*Fifth Layer.*

(Dorsal Group.)

Semi spinalis dorsi,  
Semi spinalis colli,

*Third Layer.*

Serratus posticus superior,  
Serratus posticus inferior,  
Splenius capitis,  
Splenius colli.

(Cervical Group.)

Rectus anticus major,  
Rectus anticus minor,  
Rectus lateralis,  
Obliquus inferior,  
Obliquus superior.

*Fourth Layer.*

(Dorsal Group.)

Sacro lumbalis,  
Longissimus dorsi,  
Spinalis dorsi.

*Sixth Layer.*

Multifidus spinæ,  
Levatores costarum,  
Supra-spinales,  
Inter-spinales,  
Inter-transversales.

(Cervical Group.)

Cervicalis ascendens,

The *two first layers* belong to the shoulder and arm: their origins and insertions, and the mode of dissecting them, have been described at pages 81. and 83.

### THIRD LAYER.

The *Third layer* consists of muscles which arise from the spinous processes of the vertebral column, and pass outwards. It is brought into view by dividing the levator anguli scapulæ near its insertion, and reflecting the two rhomboid muscles upwards from their insertion into the scapula, and removing them altogether.

The *Serratus posticus superior* arises from the spinous processes of the two last cervical and two upper dorsal vertebræ, and is *inserted* by four serrations into the posterior surface of the second, third, fourth, and fifth ribs.

The *Serratus posticus inferior* arises from the spinous processes of the two last dorsal and two upper lumbar vertebræ, and is *inserted* by four serrations into the four lower ribs.

These two muscles are connected by a thin tendinous fascia, called the intervertebral aponeurosis.

The serratus posticus superior must be removed from its origin and turned outwards, to bring into view the whole extent of the splenius muscle.

The *Splenius musele* is single at its origin, but divides soon after into two portions, which are destined to distinct insertions. It *arises* from the spinous processes of ten vertebræ, the four lower cervical and six upper dorsal, and divides as it ascends the neck into the splenius capitis and colli. The *Splenius capitis* is *inserted* into the rough surface of the occipital bone between the two curved lines, and into the mastoid process.

The *Splenius colli* is *inserted* into the transverse processes of the four upper cervical vertebra.

The two serrati and two splenii must be removed by cutting them away from their origins and insertions to bring the fourth layer into view.

### FOURTH LAYER.

Three of these muscles, viz. sacro-lumbalis, longissimus dorsi, and spinalis dorsi, are associated under the name of erector spinæ. They occupy the lumbar and dorsal



portion of the back. The remaining four are situated in the cervical region.

The *Sacro-lumbalis* and *Longissimus dorsi* arise by a common origin from the posterior third of the crest of the ilium, from the posterior surface of the sacrum, and from the lumbar vertebræ: opposite the last rib a line of separation begins to be marked between the two muscles. The *Sacro-lumbalis* is inserted by separate tendons into the angles of the six lower ribs. On turning the muscle a little outwards, a number of tendinous slips will be seen taking their origin from the ribs, and terminating in a muscular fasciculus, by which the sacro-lumbalis is prolonged to the upper part of the thorax. This is the *musculus accessorius ad sacro-lumbalem*: it arises from the angles of the lower ribs, and is inserted by separate tendons into the angles of the six upper ribs.

The *Longissimus dorsi* is inserted into all the ribs, between their tubercles and angles.

The *Spinalis dorsi* arises from the spinous processes of the two upper lumbar and two lower dorsal vertebræ, and is inserted into the spinous processes of all the upper dorsal vertebræ, the two muscles form an ellipse, which appears to enclose the spinous processes of all the dorsal vertebræ.

CERVICAL GROUP.—The *Cervicalis ascendens* appears to be the continuation of the sacro-lumbalis upwards into the neck. It arises from the angles of the four upper ribs, and is inserted into the transverse processes of the four lower cervical vertebræ.

The *Transversalis colli* would appear to be the continuation upwards into the neck of the longissimus dorsi, it arises from the transverse processes of the four upper dorsal vertebræ, and is inserted into the transverse processes of the four middle cervical vertebræ.

The *Trachelo-mastoid* is likewise a continuation upwards from the longissimus dorsi. It is a very slender and delicate muscle, arising from the transverse processes of the four upper dorsal, and four lower cervical vertebræ, and inserted into the mastoid process.

The *Complexus* is a large muscle, and with the splenius forms the great bulk of the back of the neck. It crosses the direction of the splenius, arising from the transverse

processes of the four upper dorsal, and four lower cervical vertebræ, and *inserted* into the rough surface on the occipital bone, between the two curved lines near to the spinous process. A portion of the complexus muscle is named *Biventer cervicis*, from consisting of a central tendon, with two fleshy bellies.

The muscles of this layer are best removed by dividing them transversely through the middle, and turning one extremity upwards, the other downwards. In this way the whole of the muscles of the fourth layer may be got rid of, and the remaining muscles of the spine brought into a state to be examined.

#### FIFTH LAYER.

The *Semi-spinales* muscles are connected with the transverse and spinous processes of the vertebræ, hence their name *semi-spinalis*.

The *Semi-spinalis dorsi* arises from the transverse processes of the six lower dorsal vertebræ, and is *inserted* into the spinous processes of the four upper dorsal, and two lower cervical vertebræ.

The *Semi-spinalis colli* arises from the transverse processes of the four upper dorsal vertebræ, and is *inserted* into the spinous processes of four upper cervical vertebræ, commencing with the axis.

**OCCIPITAL GROUP.**—This group of small muscles, is intended for the varied movements of the cranium on the atlas, and the atlas on the axis. They are extremely pretty muscles in appearance.

The *Rectus posticus major* arises from the spinous process of the axis, and is *inserted* into the inferior curved line, on the occipital bone.

The *Rectus posticus minor* arises from the spinous tubercle of the atlas, and is *inserted* into the rough surface on the occipital bone, beneath the inferior curved line.

The *Rectus lateralis* is interposed between the transverse process of the atlas and the occipital bone; it arises from the transverse process of the atlas, and is *inserted* into the rough surface of the occipital bone, external to the condyle.

The *Obliquus inferior* arises from the spinous process of the axis, and is *inserted* into the extremity of the transverse process of the atlas.

The *Obliquus superior* arises from the extremity of the transverse process of the atlas, and is inserted into the rough surface of the occipital bone, between the curved lines.

#### SIXTH LAYER.

The semi-spinales muscles must both be removed to obtain a good view of the multifidus spinæ which lies beneath them, and fills up the concavity between the spinous and transverse processes, the whole length of the vertebral column.

The *Multifidus spinæ* consists of a great number of fleshy fasciculi, extending between the transverse and spinous processes of the vertebræ, from the sacrum to the axis. Each fasciculus arises from a transverse process, and is inserted into the spinous process of the first or second vertebra above.

The *Levatores costarum* arise from the transverse processes of the dorsal vertebræ, and are inserted into the rough surface between the tubercle and angle of the rib below them.

The *Supra-spinales* are little fleshy bands lying on the spinous processes of the vertebræ in the cervical region.

The *Inter-spinales* are a succession of little pairs of muscles, lying between the bifid tubercles of the spinous processes of the cervical vertebræ.

The *Inter-transversales* are also arranged in pairs, and pass between the bifid tubercles of the transverse processes of the cervical vertebræ. They are sometimes found in the lumbar region.

With regard to the origin and insertion of the muscles of the back, the student should be informed that no regularity attends their attachments. At the best a knowledge of their exact connections, even were it possible to retain, would be but a barren information, if not absolutely injurious, as tending to exclude more valuable learning. We have therefore endeavoured to arrange a plan, by which they may be more easily recollected, by placing them in a tabular form, that the student may see, at a single glance, the origin and insertion of each, and compare the natural grouping and similarity of attachments of the various layers. In this manner also their actions will be better comprehended, and learnt with greater facility.

ORIGIN.				
Layers.	Spinous Processes.	Transverse Processes.	Ribs.	Additional.
<i>1st Layer.</i>				
Trapezius - -	last cervical, 12 dorsal - -	- -	- -	occipital bone, and lig. nuchæ - -
Latissimus dorsi -	6 lower dorsal, 5 lumbar - -	- -	3 lower - -	sacrum and ilium -
<i>2d Layer.</i>				
Levator anguli scapulæ - -	- -	4 upper cervical	- -	- -
Rhomboideus min. }	lig. nuchæ, 2 lower cervical }	- -	- -	- -
Rhomboideus major	4 upper dorsal -	- -	- -	- -
<i>3d Layer.</i>				
Serratus posticus superior - -	2 lower cervical, 2 upper dorsal }	- -	- -	- -
Serratus posticus inferior - -	2 lower dorsal, 2 upper lumbar }	- -	- -	- -
Splenius capitis -	4 lower cervical, }	- -	- -	- -
Splenius colli -	6 upper dorsal }	- -	- -	- -
<i>4th Layer.</i>				
Sacro-lumbalis -	- -	- -	- -	sacrum and ilium -
— accessorius ad sacro-lumbalem }	- -	- -	angles of 6 lower }	- -
Longissimus dorsi -	- -	- -	- -	lumbar vertebræ -
Spinalis dorsi -	2 lower dorsal, 2 upper lumbar }	- -	- -	- -
Cervicalis ascendens	- -	- -	angles of 4 upper }	- -
Transversalis colli -	- -	4 upper dorsal -	- -	- -
Trachelo-mastoideus	- -	4 upper dorsal, 4 lower cervical }	- -	- -
Complexus - -	- -	4 upper dorsal, 4 lower cervical }	- -	- -
<i>5th Layer.</i>				
Semi-spinalis dorsi -	- -	6 lower dorsal -	- -	- -
Semi-spinalis colli -	- -	4 upper dorsal -	- -	- -
Rectus posticus maj.	axis - -	- -	- -	- -
Rectus posticus min.	atlas - -	- -	- -	- -
Rectus lateralis -	- -	atlas - -	- -	- -
Obliquus inferior -	axis - -	- -	- -	- -
Obliquus superior -	- -	axis - -	- -	- -
<i>6th Layer.</i>				
Multifidus spinæ -	- -	from sacrum to 3d cervical - }	- -	- -
Levatores costarum	- -	all the dorsal -	- -	- -
Supra-spinales -	cervical - -	- -	- -	- -
Inter-spinales -	cervical - -	- -	- -	- -
Inter-transversales -	- -	cervical - -	- -	- -



INSERTION.

Spinous Processes.	Transverse Processes.	Ribs.	Additional.
- - -	- -	- - -	{ clavicle and spine of the scapula. posterior bicipital ridge of the humerus.
- - -	- -	- - -	
- - -	- -	- - -	{ angle and base of the scapula. base of the scapula. base of the scapula.
- - -	- -	- - -	
- - -	- -	- - -	
- - -	- -	2d, 3d, 4th, and 5th.	
- - -	- -	4 lower ribs.	
- - - {	- -	- - -	{ occipital bone between the curved lines.
- - - } 4 upper cervical.			
- - -	- -	angles of 6 lower.	
- - -	- -	angles of 6 upper.	
- - -	- -	{ all the ribs between the tubercles and angles.	
8 upper dorsal.			
- - -	4 lower cervical.		
- - -	4 middle cervical.		
- - -	- -	- - -	mastoid process.
- - -	- -	- - -	{ occipital bone between the curved lines.
{ 4 upper dorsal, 2 lower cervical.			
{ 4 upper cervical, except atlas.			
- - -	- -	- - -	occipital bone.
- - -	- -	- - -	occipital bone.
- - -	- -	- - -	occipital bone.
- - -	atlas.	- - -	occipital bone.
{ from last lumbar to axis.			
- - -	- -	{ all the ribs between the tubercles and angles.	
cervical.			
cervical.			
- - -	cervical.		

In examining this table, the student will observe the constant recurrence of the number *four* in the origin and insertion of the muscles. Sometimes the *four* occurs at the top or bottom of a region of the spine, and frequently includes a part of two regions, and takes two from each, as in the case of the serrati. Again, he will perceive that the muscles of the upper half of the table take their origin from spinous processes, and pass outwards to transverse, whereas the lower half arises mostly from transverse processes. To the student, then, we commit these reflections, and leave it to the peculiar tenour of his own mind to make such arrangements as will be best retained by his memory.

**ACTIONS.** — The first two layers are muscles of the shoulder and arm, to move which their efforts are directed. Their actions have been described, with those of the shoulder, at page 85.

The two serrati are respiratory muscles acting in opposition to each other — the *serratus posticus superior*, drawing the ribs upwards, and thereby expanding the chest; and the *inferior*, drawing the lower ribs downwards and diminishing the cavity of the chest. The former is an inspiratory, the latter an expiratory muscle.

The *Splenii* muscles draw the head backwards and to one side, so as to direct the face towards the shoulder. Both muscles, acting together, will draw the head directly backwards. They are the natural antagonists of the sterno-mastoid muscles.

The *Sacro-lumbalis*, with its *accessory muscle*, the *longissimus dorsi* and *spinalis dorsi*, are known by the general term of *erector spinæ*, which sufficiently expresses their actions. They keep the spine supported in the vertical position by their broad origin from below, and through their insertion by distinct tendons into the ribs and spinous processes. Being made up of a number of distinct fasciculi, which alternate in their actions, the spine is kept erect without fatigue, even when they have to counterbalance a corpulent abdominal development. The continuations upwards of these muscles into the neck preserve the steadiness and uprightness of that region. When the muscles of one side act alone, the neck is rotated upon its axis. The *complexus*, by being

attached to the occipital bone, draws the head backwards, and counteracts the muscles on the anterior part of the neck. It assists also in the rotation of the head

The *Semi-spinales* and *multifidus spinæ* muscles act directly on the vertebræ, and contribute to the general action of supporting the vertebral column erect.

The four little muscles situated between the occiput and the two first, vertebræ, effect the various movements between these bones; the *recti* producing the antero-posterior actions, and the *obliqui* the rotatory motions of the atlas on the axis.

The actions of the remaining muscles of the spine, the *supra* and *interspinales* and *intertransversales*, are expressed in their names. They approximate their attachments, and assist the more powerful muscles in preserving the erect position of the body.

The *Levatores costarum* raise the posterior parts of the ribs, and are probably more serviceable in preserving the articulation of the rib from dislocation, than in raising them in inspiration.

## CHAPTER V.

## HEAD AND NECK.

THE *Head* may be considered as an expansion of the superior part of the vertebral column, for the reception of the brain and the principal organs of sense.

The *Neck* is the medium of communication and connection between the head and the rest of the body:—*communication*, by means of the trachea and œsophagus, with the internal organs; *connection*, by means of the muscles and vertebral column, with the superficies and osseous fabric of the trunk.

The head may be divided into the *cranium* and *face*, the former being the osseous recipient of the brain, and the latter the apparatus for the development and protection of the principal organs of sense.

The exterior of the *cranium* presents but little for the study of the anatomist: the *face* is more varied, comprehending—1. The orbits for the organs of vision; 2. The nose or external organ of smell; 3. The mouth, containing the organ of taste; 4. The jaws or apparatus of mastication; and, immediately behind the jaws on the sides of the base of the skull, 5. the external organ of hearing.

We shall commence the dissection of the head and neck, by devoting one side to the learning of the muscles, reserving the other for the study of the vessels and nerves.

The *Muscles* are associated into certain natural groups, which correspond with the divisions of the head and face which we have just established: thus we find—

1. Cranial group,
2. Orbital group,
3. Nasal group,
4. Superior labial group,
5. Inferior labial group,
6. Maxillary group,
7. Auricular group.



The muscles belonging to each of these groups may be thus arranged: —

- |  |  |
|--|--|
| <p>1. <i>Cranial group.</i><br/>Occipito-frontalis.</p>  | <p>Zigomaticus minor,<br/>Depressor labii superioris<br/>alæque nasi.</p>  |
| <p>2. <i>Orbital group.</i><br/>Orbicularis palpebrarum,<br/>Corrugator supercilii,<br/>Tensor tarsi.</p>  | <p>5. <i>Inferior labial group.</i><br/>(* Orbicularis oris),<br/>Depressor labii inferioris,<br/>Depressor anguli oris,<br/>Levator labii inferioris.</p> |
| <p>3. <i>Nasal group.</i><br/>Pyramidalis nasi,<br/>Compressor narium.</p>   | <p>6. <i>Maxillary group.</i><br/>Masseter,<br/>Temporalis,<br/>Buccinator,<br/>Pterygoideus externus,<br/>Pterygoideus internus,</p>                      |
| <p>4. <i>Superior labial group.</i><br/>(* Orbicularis oris),<br/>Levator labii superioris<br/>alæque nasi,<br/>Levator labii superioris<br/>proprius,<br/>Levator anguli oris,<br/>Zigomaticus major,</p> | <p>7. <i>Auricular group.</i><br/>Attollens aurem,<br/>Attrahens aurem,<br/>Retrahens aurem.</p>   |

The *occipito-frontalis* is to be dissected by making a longitudinal incision along the vertex of the head from the tubercle on the occipital bone to the root of the nose, and a second incision along the forehead and around the side of the head to join the two extremities of the preceding. Dissect the integument and superficial fascia carefully outwards, beginning at the anterior angle of the flap, where the muscular fibres are thickest, and remove it altogether. This dissection requires care, for the muscle is very thin, and without attention would be raised with the integument. There is no deep fascia on the face and head, nor is it required, for here the muscles are closely applied against the bones upon which they depend for support, whilst in the extremities the support is derived from the dense layer of fascia by which they are invested, and which forms for each a distinct sheath.

The attachments of the *Occipito-frontalis* are expressed in its name. It *arises* from the rough surface immediately above the superior curved line of the occipital bone, being separated from its fellow by a considerable inter-

\* The orbicularis, from encircling the mouth, belongs necessarily to both the superior and inferior labial regions; therefore to prevent misconceptions we have enclosed it in both within brackets.

val, and arches over the head to be *inserted* into the orbicularis palpebrarum and the nasal tuberosity of the frontal bone. A narrow slip from each muscle is continued downwards upon the nasal bones to form the pyramidalis nasi muscle.

The muscle is fleshy in front over the frontal bone, and behind over the occipital, the two portions being connected by a broad tendinous aponeurosis. The muscles of opposite sides cover the whole of the vertex of the skull, from the middle line to the temporal ridge.

After examining the occipito-frontalis muscle, the student should remove the brain, as being the portion of the head most susceptible of decomposition. The anatomy of the encephalon and spinal cord form the subject of Chapter VI.

The dissection of the face is next to be commenced, for which purpose the longitudinal incision of the vertex is to be continued onwards to the tip of the nose, and thence downwards to the margin of the upper lip; then carry an incision along the margin of the lip to the angle of the mouth, and transversely across the face to the meatus auditorius. Lastly, divide the integument in front of the external ear upwards to the transverse incision which was made for exposing the occipito-frontalis. Dissect the integument and superficial fascia carefully from the whole of the region included by these incisions, and the three next groups of muscles will be brought into view.

## 2. Orbital Group.

Orbicularis palpebrarum,  
Corrugator supercillii,  
Tensor tarsi.

The *Orbicularis palpebrarum* is a sphincter muscle surrounding the orbit and eyelids. It *arises* from the nasal process of the superior maxillary bone, and from a short tendon (*tendo oculi*) extending between that process and the inner angle of the eyelids. Its fibres encircle the orbit and eyelids, forming a broad and thin muscular plane, which is *inserted* into the under surface of the tendon and process of bone from which it arose. Upon the eyelids its fibres are thin and very pale.

The *Corrugator supercillii* is seen by raising the upper segment of the orbicularis palpebrarum from the frontal bone: it *arises* from the inner extremity of the superciliary ridge, and is *inserted* into the under surface of the orbicularis palpebrarum.

The *Tensor tarsi* (Horner's\* muscle) is a thin plane of muscular fibres, about three lines in breadth and six in length. It is best dissected by separating the eyelids from the eye, and turning them over the nose without disturbing the tendo oculi; then dissect away the small fold of mucous membrane called plica semilunaris, and some loose cellular tissue under which the muscle is concealed. It *arises* from the orbital surface of the lachrymal bone, and passing across the lachrymal sac divides into two slips, which are *inserted* into the lachrymal ducts as far as the puncta.

### 3. *Nasal Group.*

Pyramidalis nasi,  
Compressor nasi.

The *Pyramidalis nasi* is a pyramidal slip of muscular fibres sent downwards upon the nose by the occipito-frontalis. It is *inserted* into the tendinous expansion of the compressores nasi.

The *Compressor nasi* muscle *arises* from the canine fossa on the superior maxillary bone, and spreads upon the side of the nose into a thin tendinous expansion, which is continuous across its ridge with that from the opposite side.

### 4. *Superior Labial Group.*

Orbicularis oris,  
Levator labii superioris alæque nasi,  
Levator labii superioris proprius,  
Levator anguli oris,  
Zigomaticus major,  
Zigomaticus minor,  
Depressor labii superioris alæque nasi.

To obtain a complete view of the *Orbicularis oris* muscle, the integument should be raised from the whole circumference of the mouth. It is, however, sufficient for our present purpose to see only a part of the muscle. It is the sphincter of the mouth, and encircles it entirely,

\* W. E. Horner, M. D., Professor of Anatomy in the University of Pennsylvania. The notice of this discovery is contained in a work published in Philadelphia in 1827, entitled "Lessons in Practical Anatomy."

forming a thick muscular plane. Its fibres are continuous all the way round, hence it has neither origin nor insertion.

The *Levator labii superioris alæque nasi* arises from the nasal process of the superior maxillary bone, and, becoming broader as it descends, is *inserted* into the ala of the nose and upper lip.

The *Levator labii superioris proprius* arises from the lower border of the orbit, and is *inserted* into the side of the upper lip.

The *Levator anguli oris* arises from the canine fossa on the superior maxillary bone, and is *inserted* into the angle of the mouth.

The *Zigomatic* muscles both *arise* from the malar bone, and are *inserted* into the angle of the mouth. The zigomaticus minor is sometimes wanting.

The *Depressor labii superioris alæque nasi* is seen by drawing upwards the upper lip, and raising the mucous membrane. It is an extremely small slip of muscle, situated on each side of the frænum. It *arises* from the incisive fossa, and passes upwards to be *inserted* into the upper lip and ala of the nose.

##### 5. Inferior Labial Group.

Depressor labii inferioris,  
Depressor anguli oris,  
Levator labii inferioris.

To dissect the inferior labial region continue the vertical section from the margin of the lower lip to the point of the chin. Then carry an incision along the margin of the lower jaw to its angle, and thence up the border of the ramus to the external ear. Dissect off the integument and superficial fascia from the whole of this surface, and the muscles of the inferior labial region will be exposed.

The *Depressor labii inferioris* arises from the surface of the lower jaw-bone, near to the symphysis, and is *inserted* into the lower lip.

The *Depressor anguli oris* is a triangular plane of muscle *arising* by its base from the side of the body of the inferior maxilla, and *inserted* into the angle of the mouth.

The *Levator labii inferioris* (levator menti) *arises* from the incisive fossa on the inferior maxillary bone, and is *inserted* into the integument of the chin.



Before proceeding to examine the maxillary group, it would be desirable to dissect the three small muscles belonging to the external ear. For this purpose a square of integument should be removed from around it, and the muscles will then be exposed.

### 7. *Auricular Group.*

Attollens aurem,  
Attrahens aurem,  
Retrahens aurem.

The *Attollens aurem* (superior auris), the largest of the three, is a thin triangular plane of muscular fibres *arising* from the temporal fascia, and *inserted* into the upper part of the concha of the ear.

The *Attrahens aurem* (anterior auris) *arises* from the temporal fascia immediately above the zygoma, and is *inserted* into the anterior part of the concha.

The *Retrahens aurem* (posterior auris) *arises* by three or four muscular slips from the mastoid process. They are *inserted* into the posterior surface of the concha.

### 6. *Maxillary Group.*

Masseter,  
Temporalis,  
Buccinator,  
Pterygoideus externus,  
Pterygoideus internus.

The remaining group consists of the masticatory muscles. The first of these is the masseter: it has been already exposed by the dissection which has been directed for the other muscles.

The *Masseter* (*μασσάομαι*, to chew,) muscle is composed of two planes of fibres, superficial and deep. The *superficial* layer *arises* from the tuberosity of the superior maxillary bone, and the lower border of the malar bone and zygoma, and passes backwards to be *inserted* into the ramus and angle of the inferior maxilla. The *deep* layer *arises* from the posterior part of the zygoma, and passes forwards to be *inserted* into the upper half of the ramus. This muscle is tendinous and muscular in its structure. It is crossed by the duct of the parotid gland, by the transverse facial artery, and by several branches of the facial nerve.

The *Temporal* muscle is next to be examined. It is covered in by a very dense fascia (temporal fascia) which is attached along the temporal ridge on the side of the skull, extending from the external angular process of the frontal bone to the mastoid portion of the temporal: inferiorly, it is connected to the upper border of the zigoma.

Make an incision along the upper border of the zigoma, for the purpose of separating this fascia from its attachment. Then saw through the zygomatic process of the malar bone, and through the root of the zigoma, near to the meatus auditorius. Draw down the zigoma, and with it the origin of the masseter, and dissect the latter muscle away from the ramus and angle of the inferior maxilla. Now remove the temporal fascia from the rest of its attachment, and the whole of the temporal muscle will be exposed.

It *arises* from the whole length of the temporal ridge, and from the entire surface of the temporal fossa. Its fibres converge to a strong narrow tendon, which is *inserted* into the apex of the coronoid process, and for some way down upon its inner surface.

By sawing through the coronoid process near to its base, and pulling it upwards, together with the temporal muscle, which may be dissected from the fossa, we obtain a view of the entire extent of the buccinator muscle.

The *Buccinator* (buccina, a trumpet), the trumpeter's muscle, *arises* from the alveolar process of the superior and inferior maxillary bones, and from a ligament stretched between the hamular process of the internal pterygoid plate and the extremity of the molar ridge of the lower jaw, the *pterygo-maxillary* ligament. The buccinator, by means of this ligament, is continuous with the superior constrictor of the pharynx. Its fibres converge to be *inserted* into the angle of the mouth, interlacing with the fibres of the orbicularis oris muscle. This muscle is pierced by the duct of the parotid gland opposite the second molar tooth of the upper jaw.

The *External pterygoid* muscle is also seen in this dissection. It *arises* by two heads, *one* from the crest on the greater ala of the sphenoid bone; the *other* from the external pterygoid plate. The fibres pass backwards to be *inserted* into the neck of the lower jaw and inter-articular cartilage.

The internal maxillary artery, as it curves inwards to enter the pterygo-maxillary fossa, is situated between these two heads.

This muscle must now be removed, the ramus of the lower jaw sawn through its lower third, and the head of the bone dislocated from its socket, and withdrawn for the purpose of seeing the pterygoideus internus muscle.

The *Internal pterygoid* muscle arises from the pterygoid fossa, and descends obliquely backwards to be inserted into the ramus and angle of the lower jaw: it resembles the masseter very remarkably in its appearance and direction.

ACTIONS.—The occipito-frontalis muscle raises the eye-brows, producing the transverse wrinkles of the forehead. Some persons have the power of moving the entire scalp by means of this muscle. The orbicularis palpebrarum acts as a sphincter in closing the eyelids; the corrugatores superciliarum approximate the inner extremities of the eyebrows, and throw the integument at the root of the nose into vertical wrinkles, as in frowning. The tensor tarsi, or lachrymal muscle draws the extremities of the lachrymal ducts inwards, so as to place the puncta in the best position for receiving the tears. It serves also to keep the lids in relation with the surface of the eye, and compresses the lachrymal sac. Dr. Horner is acquainted with two persons who have the voluntary power of drawing the lids inwards by these muscles, so as to bury the puncta in the angle of the eye. The pyramidalis nasi is merely a point of attachment of the occipito-frontalis. It also fixes the expansion of the compressor nasi.

The action of the muscles of the upper lip is expressed in their names. The orbicularis oris is the sphincter of the mouth. The levator labii superioris alæque nasi raises the upper lip, together with the ala of the nose. The depressor labii superioris alæque nasi is the antagonist to this muscle, and draws the upper lip and ala of the nose downwards. The levator labii superioris proprius is the proper elevator of the upper lip, and the levator anguli oris lifts the angle of the mouth. The zygomatic muscles draw the angles of the mouth upwards and outwards, as in laughter.

The muscles of the lower lip are also designated

according to their actions: the depressor labii inferioris draws the lower lip downwards, whilst it is carried upwards by the levator labii inferioris, or levator menti. The depressor anguli oris expresses moroseness and grief, by drawing the angle of the mouth downwards.

The muscles of the auricular region possess but little action in man. They are the analogues of important muscles in brutes. Their use is sufficiently explained in their names.

The maxillary muscles are the active agents in mastication, and form an apparatus beautifully fitted for that office. The buccinator muscle circumscribes the cavity of the mouth, and with the aid of the tongue keeps the food under the immediate pressure of the teeth. By means of its connection with the superior constrictor, it shortens the cavity of the pharynx, from before backwards, and becomes an important auxiliary in deglutition. The temporal, the masseter, and the internal pterygoid are the bruising muscles, drawing the lower jaw against the upper with very great force. The two latter, by the obliquity of their direction, assist the external pterygoid in grinding the food by carrying the lower jaw forward upon the upper; the jaw being brought back again by the deep portion of the masseter and posterior fibres of the temporal. The whole of these muscles, acting in succession, produce a rotatory movement of the teeth upon each other, which, with the direct action of the lower jaw against the upper, effects the proper mastication of the food.

#### MUSCLES OF THE NECK.

The *Neck*, as we have before stated, is the medium of *communication* and *connection*, between the head and the trunk of the body.

*Connection* is established by means of the integument and sterno-mastoid muscle, the muscles of the prevertebral region, and posterior cervical muscles.

*Communication* is effected by means of apparatuses, connected with respiration and deglutition. Associated with *respiration* is the larynx, and with *deglutition* the os hyoides, the tongue, the soft palate, and the pharynx. These may be considered as the elements of the neck,



and form so many regions, by which the muscles may be grouped and arranged. Thus we find the,

1. Superficial group.
2. Depressors of the os hyoides and larynx.
3. Elevators of the os hyoides and larynx.
4. Lingual group.
5. Soft palate group.
6. Pharyngeal group.
7. Prevertebral group.
8. Proper muscles of the larynx.

These eight groups therefore, will form so many distinct ideas, by which the composition of the neck and the arrangement of its muscles may be associated in the mind. To facilitate still more the learning of these muscles, the student is informed, that with the exception of the two first, each group consists of five muscles. This is better shown in the following table:—

<p>1. <i>Superficial group.</i> Platysma myoides, Sterno-cleido-mastoideus.</p>	<p>Stylo-glossus, Palato-glossus.</p>
<p>2. <i>Depressors of the os hyoides and larynx.</i> Sterno-hyoideus, Sterno-thyroideus, Thyro-hyoideus, Omo-hyoideus.</p>	<p>5. <i>Muscles of the soft palate.</i> Levator palati, Tensor palati, Azygos uvulæ, Palato-glossus, Palato-pharyngeus.</p>
<p>3. <i>Elevators of the os hyoides and larynx.</i> Digastricus, Stylo-hyoideus, Mylo-hyoideus, Genio-hyoideus, Genio-hyo-glossus.</p>	<p>6. <i>Muscles of the pharynx.</i> Constrictor inferior, Constrictor medius, Constrictor superior, Stylo-pharyngeus, Palato-pharyngeus.</p>
<p>4. <i>Muscles of the tongue.</i> Genio-hyo-glossus, Hyo-glossus, Lingualis,</p>	<p>7. <i>Prevertebral group.</i> Rectus anticus major, Rectus anticus minor, Scalenus anticus, Scalenus posticus, Longus colli.</p>

8. *Muscles of the larynx.* Crico-arytænoid, lateralis,  
 Crico-thyroid, Thyro-arytænoid,  
 Crico-arytænoid, posticus, Arytænoid.

After this arrangement of the muscles has been well considered, and, we may add, *learnt by heart*, the student should commence the dissection of one side of the neck with a view to see their connections and relations. With this object an incision should be made along the middle line of the neck from the chin to the sternum, and bounded superiorly and inferiorly by two transverse incisions; the superior one carried along the margin of the lower jaw, and across the mastoid process to the tubercle on the occipital bone, the inferior one along the clavicle to the acromion process. The square flap of integument thus included should be turned back from the entire side of the neck, which brings into view the superficial fascia.

The *Superficial fascia* consists of two layers, between which is placed the platysma myoides muscle. The external layer must, therefore, be reflected from off its fibres, to the same extent with the flap of integument, observing to dissect always in the course of the fibres.

The *Platysma myoides* (πλατύς, μύς, εἶδος, broad muscle-like lamella,) is a thin plane of muscular fibres, arising between the two layers of superficial fascia, over the pectoralis major muscle, and passing obliquely upwards and inwards, along the side of the neck, to be inserted into the body of the lower jaw, the angle of the mouth, and side of the chin. The anterior fibres are continuous below the chin with the muscle of the opposite side. That portion of the muscle which is continued upwards to the angle of the mouth, was formerly called risorius Santorini\* (the laughing muscle of Santorinus). The entire muscle is analogous to the cutaneous muscle of brutes, panniculus carnosus.

Upon removing the platysma, and with it the deep layer of superficial fascia, we bring into view the external jugular vein, and ascending branches of the cervical plexus of nerves. The jugular vein is lying obliquely along the neck, parallel with the fibres of the platysma myoides, while it crosses the direction of the sterno-mastoid muscle.

The sterno-mastoid is as yet concealed from view by a

\* John Dominico Santorinus, Professor of Anatomy in Venice. His notice of this muscle is contained in his "Observationes Anatomicæ," published in 1724.

layer of fascia, which covers in the whole of the side of the neck. This is the deep cervical fascia, the reflections of which we have next to examine.

The *Deep cervical fascia* differs in structure from the deep fascia of the limbs, in having no tendinous fibres, and being composed entirely of condensed cellular tissue. It is attached posteriorly along the middle line of the neck to the ligamentum nuchæ, being overlapped by the trapezius muscle. It then passes forwards around the side of the neck to the posterior border of the sterno-mastoid, where it divides into two layers which embrace that muscle, and unite again at its anterior border. It is then directed onwards to the middle line, where it becomes continuous with the deep fascia of the opposite side of the neck. The *anterior layer*, that which is superficial to the sterno-mastoid, is prolonged upwards on the side of the jaw and parotid gland, and downwards over the clavicle and pectoralis major muscle. The *posterior layer*, which can only be examined by removing or drawing aside the sterno-mastoid muscle, is attached superiorly to the styloid process of the temporal bone, and is thence reflected to the angle of the jaw, forming the *stylo-maxillary ligament*. Inferiorly it forms a loop, which acts as a pulley to the omo-hyoid muscle, and is then continued downwards behind the clavicle, so as to enclose the subclavius muscle. The extremities of the latter portion are attached firmly to the cartilage of the first rib and to the coracoid process: hence it is named *costo-coracoid membrane* or *ligament*. In the middle line the deep fascia is continuous with the thoracic fascia.

This fascia is of great importance in a surgical point of view. In its normal condition, it binds down firmly all the structures of the neck, and preserves their natural position. When, however, tumours form beneath it, as bronchocle, enlargements of the lymphatic glands, aneurism, &c., the pressure which is then exerted by this membrane may be fatal to the patient, from the compression of the trachea, larynx, and nerves, unless the tension be relieved by an incision.

The *Sterno-cleido-mastoid* muscle is to be exposed by opening the sheath formed around it by the deep fascia. It *arises*, as its name implies, from the sternum and

clavicle (*κλειδιον*), and passes obliquely upwards and backwards to be *inserted* into the mastoid process and superior curved line of the occipital bone. The sternal portion arises by a rounded tendon, increases in breadth as it ascends, and spreads out to a considerable extent at its insertion. The clavicular portion is broad and fleshy, and separate from the sternal portion below, but becomes gradually blended with its posterior surface as it ascends.

**ACTIONS.** — The platysma produces a muscular traction on the integument of the neck, which prevents it from falling so flaccid in old persons as it would if the extension of the skin were the mere result of elasticity. It draws also upon the angle of the mouth. The sterno-mastoid muscles are the great anterior muscles of connection between the thorax and the head. Both muscles acting together will bow the head directly forwards. The clavicular portions, acting more forcibly than the sternal, give stability and steadiness to the head in supporting great weights. Either muscle acting singly would draw the head towards the shoulder of the same side, and carry the face towards the opposite side.

The anterior border of the sterno-mastoid muscle is the guide for the incisions in ligature of the carotid artery.

The sterno-mastoid may now be removed, by dividing it through the middle, and turning aside its ends. The upper end will be seen to be pierced by a large nerve, the spinal accessory of the eighth pair. The deep layer of fascia is then to be dissected from off the side of the larynx and trachea, towards the middle line, in order to bring into view the second group of muscles of the neck.

*Second Group.—Depressors of the Os Hyoides and Larynx.*

Sterno-hyoid,  
Sterno-thyroid,  
Thyro-hyoid,  
Omo-hyoid.

The *Sterno-hyoideus* is a narrow riband-like muscle, arising from the posterior surface of the first bone of the sternum and sterno-clavicular articulation, and from the



cartilage of the first rib. It is *inserted* into the body of the os hyoides. The sterno-hyoidei are separated by a considerable interval at the root of the neck, but approach each other as they ascend.

The *Sterno-thyroideus*, broader than the preceding, *arises* from the posterior surface of the upper bone of the sternum, and is *inserted* into the oblique line on the ala of the thyroid cartilage.

The *Thyro-hyoideus* is the continuation upwards of the sterno-thyroid muscle. It *arises* from the oblique line on the thyroid cartilage, and is *inserted* into the body and great cornu of the os hyoides.

The *Omo-hyoideus* ( $\omega\mu\omicron\varsigma$ , shoulder) passes obliquely across the neck from the scapula to the os hyoides. It *arises* from the upper border of the scapula, and from the transverse ligament of the supra-scapular notch, and is *inserted* into the body of the os hyoides. It is a double-bellied muscle, its extremities being muscular, and the middle a rounded tendon. The tendon glides through a loop formed by the posterior layer of the deep fascia, which serves it as a pulley.

ACTIONS. — The four muscles of this group are the depressors of the os hyoides and larynx. The three former drawing these parts downwards in the middle line, and the two omo-hyoidei regulating their traction to the one or other side of the neck, according to the position of the head.

*Third Group. — Elevators of the Os Hyoides.*

Digastricus,  
Stylo-hyoid,  
Mylo-hyoid,  
Genio-hyoid,  
Genio-hyo-glossus.

These are best dissected by placing a high block beneath the neck, and throwing the head backwards. The integument has been already dissected away, and the removal of the cellular tissue and fat brings them clearly into view.

The *Digastricus* ( $\delta\iota\varsigma$ , twice,  $\gamma\alpha\sigma\tau\eta\rho$ , belly) is fleshy at each extremity, and tendinous in the middle. It *arises* from the digastric fossa, immediately behind the mastoid process of the temporal bone, and is *inserted* into a de-

pression on the inner side of the lower jaw, close to the symphysis. The middle tendon is held in connection with the body of the os hyoides by an aponeurotic loop, through which it plays as through a pulley.

The *Stylo-hyoideus* is situated in immediate relation with the posterior belly of the digastricus muscle, by which it is pierced. It *arises* from the middle of the styloid process, and is *inserted* into the body of the os hyoides.

The digastricus and stylo-hyoideus must be removed from their connection with the lower jaw and os hyoides, and turned aside to see the next muscle.

The *Mylo-hyoideus* ( $\mu\upsilon\lambda\eta$ , mola, *i. e.* attached to the molar ridge of the lower jaw) is a broad triangular plane of muscular fibres, forming, with its fellow of the opposite side, the inferior wall or floor of the mouth. It *arises* from the molar ridge on the lower jaw, and proceeds obliquely inwards to be *inserted* into the *raphé* of the two muscles and body of the os hyoides.

After the mylo-hyoideus has been examined, it should be cut away from its origin and insertion, and completely removed. The view of the next muscles would also be greatly improved by dividing the lower jaw a little to the side of the symphysis, and drawing it outwards or removing it altogether, if the ramus have been already cut across in dissecting the internal pterygoid muscle. The tongue may then be drawn out of the mouth by means of a hook.

The *Genio-hyoideus* ( $\gamma\acute{\epsilon}\nu\epsilon\iota\omicron\nu$ , the chin) *arises* from a small tubercle upon the inner side of the symphysis of the lower jaw, and is *inserted* into the body of the os hyoides. It is a short prettily formed muscle, very closely connected with the border of the following.

The *Genio-hyo-glossus* ( $\gamma\lambda\omega\sigma\sigma\alpha$ , the tongue) is a triangular muscle, narrow and pointed at its origin from the lower jaw, broad and fan-shaped at its attachment to the tongue. It *arises* from a tubercle immediately above that of the genio-hyoideus, and spreads out to be *inserted* into the whole length of the tongue, from its base to the apex, and into the body of the os hyoides.

**ACTIONS.** — The whole of this group of muscles acts upon the os hyoides, when the lower jaw is closed, and upon the lower jaw when the os hyoides is drawn downwards, and fixed by the depressors of the os hyoides and

larynx. The genio-hyo-glossus is, moreover, a muscle of the tongue; its action upon that organ shall be considered with the next group.

*Fourth Group. — Muscles of the Tongue.*

Genio-hyo-glossus,  
Hyo-glossus,  
Lingualis,  
Stylo-glossus,  
Palato-glossus.

These are already exposed by the preparation we have just made; there remains, therefore, only to dissect and examine them.

The *Genio-hyo-glossus*, the first of these muscles, has been described with the last group.

The *Hyo-glossus* is a square-shaped plane of muscle, arising from the whole length of the great cornu of the os hyoides, and inserted into the side of the tongue. This muscle is remarkable from being crossed by two large nerves, the gustatory and lingual, and by the duct (Wharton's) of the submaxillary gland. See *fig. 15*.

The lingual artery and glosso-pharyngeal nerve pass behind it.

The *Lingualis*.— The fibres of this muscle may be seen towards the apex of the tongue, issuing from the space between the hyo-glossus and genio-hyo-glossus. It is better examined, however, by removing the preceding muscle. It consists of a small fasciculus of fibres, running longitudinally from the base, where it is attached to the os hyoides to the apex of the tongue.

The *Stylo-glossus* arises from the apex of the styloid process, and from the stylo-maxillary ligament, and is inserted into the side of the tongue, nearly as far as the tip, intermingling its fibres with those of the hyo-glossus.

The *Palato-glossus* passes between the soft palate, and the side of the base of the tongue, forming a projection of the mucous membrane, which is called the anterior pillar of the soft palate.

ACTIONS. — The genio-hyo-glossus muscle effects several movements of the tongue, as might be expected from its extent. When the tongue is steadied and pointed by the other muscles, the posterior fibres of the

genio-hyo-glossus would dart it from the mouth, while its anterior fibres would restore it to its original position. The whole length of the muscle acting upon the tongue, would render it concave along the middle line, and form a channel for the current of fluid towards the pharynx, as in sucking. The apex of the tongue is directed to the roof of the mouth, and rendered convex from before backwards by the linguales. The hyo-glossi, by drawing down the sides of the tongue, render it convex along the middle line. It is drawn upwards at its base by the palato-glossi, and backwards or to either side by the stylo-glossi. Thus the whole of the complicated movements of the tongue may be explained, by reasoning upon the direction of the fibres of the muscles, and their probable actions.

We have now proceeded as far as this stage of the dissection will permit us. The examination of the other groups will require a preparation that would be injurious to the opposite side of the neck, which we have as yet kept untouched, for the purpose of studying the arteries and nerves. We postpone, therefore, the consideration of the remaining layers until the progress of the dissection shall enable us to examine them.

The student should now commence the dissection of the opposite side of the face and neck, with a view to study the vessels, nerves, and glands which are situated in those regions. For this purpose he should carry a vertical incision directly downwards in front of the external ear from the posterior part of the temple to the angle of the lower jaw; from this draw four transverse incisions, the uppermost along the middle of the forehead to the middle line, another to the angle of the eyelid, a third to the angle of the mouth, and a fourth along the border of the lower jaw to the chin. Then dissect each of these strips of integument carefully away, so as to expose the superficial fascia over the whole of the side of the face.

Immediately in front of the external ear, between it and the ramus of the lower jaw, is the large salivary gland, the *Parotid* (*παρα*, near; *ους*, *ωτος*, the ear). This gland extends for some little distance over the side of the face, overlapping the masseter muscle. It reaches inferiorly to below the level of the angle of the lower jaw, and posteriorly to the mastoid process, slightly overlapping the insertion of the sterno-mastoid muscle. At its upper extremity near the root of the zygoma, the temporal artery is seen issuing from beneath it; and in front, along its anterior border, the transversalis faciei artery, the excretory duct, and several branches of the facial nerve will be observed.



The *duct* of the parotid gland (Stenon's\* duct,) proceeds from the upper part of the gland, and crosses the masseter muscle transversely to its anterior border, where it pierces the buccinator muscle, and opens upon the mucous membrane of the mouth, opposite the second molar tooth of the upper jaw. A second portion of gland is often developed from the duct, while on the masseter muscle, and is called *socia parotidis*.

If the border of the parotid gland be raised, a plexus of large nerves, branches of the facial (*portio dura*), will be seen beneath, and in its structure. This plexus is named from bearing some resemblance to the spreading foot of a palmipede, *pes anserinus* (goose's foot). By tracing the branches back through the gland, we reach the trunk of the nerve, and with a little care it may be exposed as far as the point where it issues from the stylo-mastoid foramen. We must then follow its branches forwards, in the opposite direction. These will be seen to radiate over the side of the temples, face, and upper part of the neck.

The *Facial nerve* (*portio dura*) arises from the upper part of the respiratory tract in the medulla oblongata. It enters the meatus auditorius internus with the auditory nerve (*portio mollis*), and at the bottom of that cavity passes into the canal which is expressly intended for it, the aqueductus Fallopii. In this canal it directs its course at first forwards towards the hiatus Fallopii, where it forms a gangliform swelling, and receives the petrosal branch of the Vidian nerve. It then curves backwards towards the tympanum, and descends along its inner wall to the stylo-mastoid foramen. Emerging at the stylo-mastoid foramen, it passes forwards within the parotid gland, and crossing the external carotid artery to the ramus of the jaw. While situated within the gland, it is joined by a branch from the auricular nerve, and divides into two trunks, which, by their subdivision and communications, form the *pes anserinus*. The *pes anserinus* divides into the numerous branches which supply the muscles over the whole of the side of the face.

\* Nicholas Stenon, an anatomist of great research. He discovered the parotid duct while in Paris. He was appointed Professor of Medicine in Copenhagen, in 1672. His work "De Musculis et Glandulis Obser.," was published in 1664.

The *Branches* of the *Facial Nerve* are,

<i>Within the aque- ductus Fallopii</i>	}	Tympanic, (Chorda tympani *).
<i>After emerging at the stylo-mastoid foramen</i>	}	Communicating, Posterior auricular, Digastric, Stylo-hyoid.
<i>On the face</i>	}	Temporo-facial, Cervico-facial.

The *Tympanic* branches are two small filaments, which are distributed to the stapedius and tensor tympani muscles.

The *Chorda tympani* quits the facial nerve just before it emerges from the stylo-mastoid foramen. Entering the tympanum at its posterior and superior angle, it crosses its cavity between the handle of the malleus and long process of the incus, to its anterior inferior angle. It then escapes through the fissura Glaseri, and joins the gustatory nerve at an acute angle between the two pterygoid muscles. Enclosed in the neurilema † of the gustatory nerve, it descends to the submaxillary gland, where it unites with the submaxillary ganglion.

The *Communicating branches* are filaments which it receives from the glosso-pharyngeal and pneumogastric nerves.

The *Posterior auricular* nerve ascends behind the ear, and crosses the mastoid process to the occipito-frontalis muscle; it gives branches also to the attollens and retrahens muscles of the pinna.

The *Digastric* branch supplies the posterior belly of the digastricus muscle.

The *Stylo-hyoid* branch is distributed to the stylo-hyoid muscle. The facial nerve then enters the parotid gland, and divides into its two ultimate trunks — temporo-facial and cervico-facial.

\* The chorda tympani is not a branch of the facial, but being in close connection with it, and being given off from it like a branch, we have inserted it here lest it should be overlooked.

† No proof of this independent relation of the chorda tympani to the gustatory nerve has yet been afforded by anatomy; and recent physiological discoveries throw much doubt over the question.

The *Temporo-facial* gives off a number of branches which are distributed over the temple and upper half of the face, supplying the muscles of this region, and communicating with the branches of the supra-orbital nerve. The inferior branches, which accompany Stenon's duct, form a plexus with the terminal branches of the infra-orbital nerve.

The *Cervico-facial* divides into a number of branches that are distributed to muscles on the lower half of the face, and upper part of the neck. The cervical branches form a plexus (*fig. 14. 11.*) with the superficialis colli nerve over the submaxillary gland.

The *Facial nerve* has been named *sympatheticus minor*, on account of the number of communications which it maintains with other nerves. These will be best seen in a tabular arrangement: —

<i>In the petrous bone it communicates with</i>	{	Auditory nerve, Petrosal branch of Vidian, Otic ganglion.
<i>At its exit from the stylo-mastoid foramen, with</i>	{	Glosso-pharyngeal, Pneumogastric.
<i>In the parotid gland with</i>	{	Auricular of the inferior maxillary, Auricularis magnus, Occipitalis minor.
<i>On the face and neck with</i>	{	Supra-orbital, Infra-orbital, Temporo-malar of the superior maxillary, Buccal, Mental, Superficialis colli.

From the supra-orbital, infra-orbital, and mental foramina, will be found issuing the terminal branches of the fifth nerve distributed to the face. They form plexuses of communication with branches of the facial nerve.

Ascending obliquely across the face from the anterior inferior angle of the masseter muscle to the angle of the eye, is the *facial artery*: and descending along the anterior

border of the masseter to join the artery, as it crosses the border of the jaw, is the *facial vein*.

The *Integument*, which has already been partly removed from the neck, may now be dissected back altogether, bounding it by an incision made along the line of the clavicle. The *superficial fascia* is next to be removed, and with it the *platysma myoides*, noting the direction in which its fibres run. The *deep fascia* is thus brought into view, extending from the border of the trapezius to the middle line on the front of the neck. In relation with this fascia on the side of the neck, are certain parts which demand the student's especial attention: they are, —

The external jugular vein,  
 The ascending branches of the cervical plexus, viz.—  
     Superficialis colli,  
     Auricularis magnus,  
     Occipitalis minor.  
 Sterno-mastoid muscle.

The external jugular vein lies upon the deep fascia.

The nerves lie partly between the two layers of the deep fascia, and partly superficial to them.

The muscle is between the two layers, being the cause of their separation.

The *External jugular vein* (*fig. 14. 8.*) is the superficial venous trunk of the neck; it receives the returning blood from the exterior of the side of the head, being formed by the

Temporal vein,  
 Internal maxillary,  
 Posterior auricular,

and near to the clavicle is joined by cutaneous veins from the back of the neck. Immediately beneath the parotid gland it communicates with the internal jugular vein.

**COURSE.** — Emerging from the parotid gland in which it lies imbedded, it descends somewhat obliquely along the side of the neck, and behind the clavicle to the sub-clavian vein.

**RELATIONS.** — It lies upon the sheath of the sterno-



mastoid muscle for nearly its whole course, being placed for a short space to its anterior border above, and upon its posterior border below. It is accompanied by the auricularis magnus nerve, and is covered by the platysma muscle, enclosed between the two layers of superficial fascia.

*Operations.* — Now let us suppose that the student were called upon to open the external jugular vein, what would he cut through? — Why, through the

Integument,  
One layer of superficial fascia,  
Platysma,  
The other layer of superficial fascia,  
The vein.

But here a very important surgical question arises; — in what direction should he carry the point of his lancet? Why, towards the back of the ear, in the direction (*fig.* 14. 10.) of the sterno-mastoid muscle. He will thus cut across the fibres of the platysma, 9.: these will retract\*, the wound will gape, and the blood flow. If he should make his cut in the opposite direction, *i. e.* parallel with the fibres of the platysma, the fibres acting spasmodically will be drawn close together, and close the wound. †

The next step in the dissection is to open the sheath of the sterno-mastoid muscle, and carefully trace the three ascending branches of the cervical plexus to their destination.

The *Superficialis colli* (*fig.* 14. 11.) pierces the fascia at the anterior border of the muscle, and ascends obliquely towards the lower jaw, beneath which it forms a plexus with the cervico-facial branches of the facial nerve. It is distributed to the integument on the front of the neck.

\* It is the property of muscular fibres to contract when cut across; hence the frightful gaping wounds resulting from a trifling cut across a muscle. The same wound in the direction of the muscular fibres would give rise to no alarm. In dissection we apply this principle by drawing the knife always in the direction of the fibres: if the cellular tissue be removed in the opposite direction, a ragged unsightly surface is the consequence.

† A patient might be lost in this way by the unskillfulness of the operator. For, if no blood should flow, the surgeon might infer that all circulation had ceased, and would deem the application of resuscitating means as hopeless; while the true cause of the absence of blood existed in the direction of the wound.

The *Auricularis magnus* (*fig. 14. 13.*), the largest of the three, pierces the fascia, and accompanies the external jugular vein. It is distributed to the integument over the parotid gland, and to the external ear, and communicates with the facial nerve.

The *Occipitalis minor* (*fig. 14. 14.*) ascends along the posterior border of the sterno-mastoid muscle, and is distributed to the integument of the occiput.

Having learned the jugular vein and ascending nerves of the cervical plexus, attention must now be directed to the sterno-mastoid muscle, from which the fascia should be removed so as to expose its entire length. The fascia should also be dissected from the whole of the rest of the neck, both before and behind the sterno-mastoid, so as to enable us to examine the deep parts as an entire layer. Behind the sterno-mastoid some difficulty will arise in the dissection, from the number of branches given off by the cervical plexus.

When this preparation has been entirely completed, the side of the neck will present a pretty regular square;—bounded above by the margin of the lower jaw and occiput, below by the clavicle, in front by the middle line of the neck, and behind by the vertebral column. The sterno-mastoid muscle (*fig. 14. 1.*) extends diagonally across



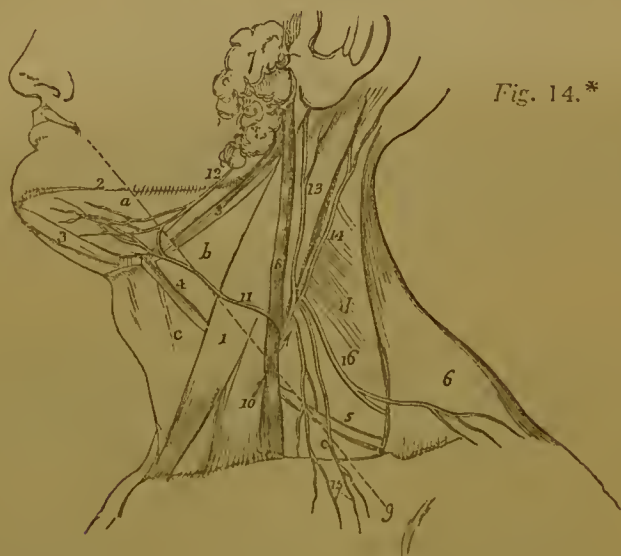

\* *Fig. 14.* The triangles of the neck, with the external jugular vein and ascending branches of the cervical plexus.

No. 1. The sterno-mastoid muscle, which divides the side of the

this space, from the anterior inferior to the posterior superior angle, and divides it into two triangles of nearly equal size, the great anterior and the great posterior triangle.

The *Great anterior triangle* (*fig. 14. a, b, c.*) is bounded above by the body of the lower jaw; in front, by the middle line of the neck; and, behind, by the sterno-mastoid muscle. It is subdivided into three minor triangles: — 1. The *submaxillary* triangle, *a.*, formed by the two bellies of the digastric muscle, 3, 3., and the border of the lower jaw, 2. 2. The *superior carotid* triangle, *b.*, formed by the posterior belly of the digastric muscle, 3., the upper belly of the omo-hyoid, 4., and the sterno-mastoid. And 3. The *inferior carotid* triangle, *c.*, which is bounded by the superior belly of the omo-hyoid muscle, the sterno-mastoid muscle, and the middle line of the neck.

The *Great posterior triangle* (*fig. 14. d, e.*) is bounded, in front, by the sterno-mastoid; behind, by the border of the trapezius muscle; and, below, by the clavicle. It is subdivided into two minor triangles by the inferior belly, 5., of the omo-hyoid muscle. 1. The *suboccipital* triangle, *d.*, situated above the omo-hyoid; and 2. The *subclavian* triangle, *e.*, which is bounded in front by the sterno-mastoid muscle; behind, by the inferior belly of the omo-hyoid; and, below, by the clavicle.

These triangles are thus particularly indicated, because they contain certain important parts; for instance, the *Submaxillary* triangle, *a.*, contains in the posterior half

neck into two great triangles, the anterior and posterior. *a.* The submaxillary triangle. *b.* The superior carotid triangle. *c.* The inferior carotid triangle. *d.* The sub-occipital triangle. *e.* The subclavian triangle. 2. The border of the lower jaw. 3. 3. The digastric muscle. 4. The superior belly of the omo-hyoid muscle. 5. Its inferior belly. 6. The trapezius muscle. 7. The parotid gland. 8. The external jugular vein. 9. A dotted line, marking the direction of the fibres of the platysma myoides muscle. 10. A small arrow, showing the direction of the incision for opening the jugular vein. 11. The superficialis colli nerve, which forms a plexus with (12.) a branch from the facial nerve, over the submaxillary triangle. 13. The auricularis magnus nerve. 14. The occipitalis minor. 15. The descending superficial branches of the plexus. 16. The spinal accessory nerve.

of its area the submaxillary gland in which the facial artery lies embedded, while it conceals from view the commencement of Wharton's duct, the gustatory nerve, and the submaxillary ganglion. The anterior angle is occupied by the mylo-hyoidcus muscle, the submental branch of the facial artery, and the mylo-hyoidcan nerve. And in the inferior angle may be observed a small portion of the lingual nerve.

2. The *Superior carotid* triangle, *b.*, contains the upper portion of the common carotid artery, and its bifurcation into the external and internal carotids; the superior thyroid and the commencement of the lingual and facial arteries; the internal jugular vein and a chain of lymphatic glands; the descendens noni nerve in front of the sheath of the carotid, the pneumogastric within, and the superior laryngeal and sympathetic behind. Crossing the upper angle is the lingual nerve.

3. In the *Inferior carotid* triangle, *c.*, are found the lower part of the common carotid artery and jugular vein, descendens noni, pneumogastric and sympathetic nerves, and recurrent laryngeal nerve.

4. The *Suboccipital* triangle, *d.*, contains the suboccipital nerve at its upper angle, and the spinal accessory nerve and branches of the cervical plexus below.

5. The *Subclavian* triangle, *e.*, contains the termination of the external jugular vein, the third part of the course of the subclavian artery, and the brachial plexus of nerves, and is crossed by the posterior scapular artery.

We would not counsel the student to learn up the contents of these triangles by rote; the notice of their contents is meant chiefly for the dissector, who, in reading each structure, should seek for it in its appropriate place. The names of the regions carry with them the best idea of their principal features, and these the least attentive learner cannot fail of recollecting. The use of a good knowledge of the triangular spaces is its application to the operations for ligature of the arteries of the neck.

*Operations.* — The *Facial artery* is usually tied while resting on the body of the lower jaw, close to the anterior inferior angle of the masseter muscle. It is here superficial, and may be felt and seen pulsating immediately beneath the integument. It is covered by the integument, superficial fascia, and platysma. If it were necessary to



tie the artery below the jaw, the upper border of the posterior belly of the digastric muscle would be the guide to the vessel. The ligature might then be passed around it just before it entered the submaxillary gland, whilst resting against the stylo-maxillary ligament. The structures to be cut through are the

Integument,  
Superficial fascia,  
Platysma,  
Cervical branches of the cervico-facial nerve,  
Deep fascia.

The *Lingual artery* is tied in the upper angle of the *superior carotid triangle*. The external incision should be made parallel with the lower border of the posterior belly of the digastricus muscle. It should cut through the integument, superficial fascia, platysma, and deep fascia. The hyo-glossus will then form the floor of the wound, upon which rests the lingual nerve: this must be carefully avoided by making the incision through the muscle below the nerve. The artery will then be exposed in the second part of its course.

The structures to be cut through are the

Integument,  
Superficial fascia,  
Platysma,  
Superficialis colli nerve,  
Deep fascia,  
Hyo-glossus muscle.

But the *superior carotid triangle* is the seat of a much greater operation, the ligature of the upper part of the *common carotid artery*, the *high operation*, as it is called. Here, the artery is comparatively superficial, and the operation proportionately simple. The incision is to be made along the anterior border of the sterno-mastoid, commencing an inch below the angle of the jaw, and carrying it half way down the neck. It should divide the integument, superficial fascia, platysma, and deep fascia. We then expose the sheath of the vessels, upon which lies the descendens noni nerve. Leave this nerve undisturbed, and open the sheath to its inner side, immediately above the omo-hyoid muscle; then insinuate the needle around the artery *from without inwards*, guarding against including the pneumogastric nerve by keeping the point of the instrument close to the cylinder of the artery. The parts to be cut through are the

Integument,  
Superficial fascia,  
Platysma,  
Superficialis colli nerve,  
Deep fascia,  
Sheath of the vessels.

Two operations are likewise practised in the *inferior carotid triangle* for the ligature of the lower part of the *common carotid* and the *innominata* artery. The former is called the *low operation*. The sterno-mastoid is still the guide for the incision, and the layers to be cut through are precisely the same as in the high operation. The sterno-mastoid is to be drawn aside, and the sheath will be found concealed by the sterno-thyroid muscle. This muscle is to be divided, and the sheath opened as in the previous operation. The *descendens noni*, if it extend so low, lies to the inner side of the sheath. The anterior jugular vein is situated along the inner border of the sterno-mastoid muscle, and should be looked for and avoided. The parts to be cut through are the

Integument,  
Superficial fascia,  
Platysma,  
Deep fascia,  
Sterno-thyroid muscle,  
Sheath of the vessels.

The operation for tying the *Arteria innominata* requires that an incision, three inches in length, should be made obliquely across the space between the two sterno-mastoid muscles, immediately above the sternum. This incision should commence over the right sterno-clavicular articulation, and be carried obliquely upwards to the sterno-mastoid muscle of the opposite side, dividing the integument, superficial, and deep fascia. The operator then separates the two sterno-thyroid muscles; and, following the course of the trachea, reaches that artery as it crosses that tube to the right side. In the injected subject the student will find this by no means a difficult operation: the artery is much more superficial than might be expected, and the practice of it on the subject will not only familiarise him with the natural position of the artery, but also with the proximity of the arch of the aorta, and the possibility of aneurism of that vessel making its appearance in this situation. The inferior thyroid veins are very much in the way in this operation, and care must be taken not to wound them. An inferior thyroid artery, from the *innominata*, is also occasionally met with. The layers to be cut through are the

Integument,  
Superficial fascia,  
Deep fascia,  
Cellular tissue.

There is another operation connected with this region that we must not pass over without remark, although but a trifling one compared with the preceding. Indeed, next to bleeding, it is the most important operation on the human body. Its importance consists in the emergency of the circumstances under which the surgeon is called upon to act, and upon the liability of its occurrence to every practitioner, and at every instant of his life;—we mean *Tracheotomy*. No student should dissect the neck without performing this operation,

which, though trifling in itself, might be the instant means of saving, if not of restoring, life. If called unexpectedly to a patient labouring under symptoms of threatened suffocation, he would not hesitate to perform it with his pen-knife; therefore he must familiarise himself with its steps.

An incision is to be made to the extent of an inch and a half along the middle line of the neck, just above the sternum. This may divide the integument and superficial fascia. The next incision takes him to the space between the two sterno-thyroid muscles: these are to be separated, an opening made into the trachea, and a canula, or writing quill, inserted into it. This is the only part of the operation that requires care; for some large veins, the inferior thyroid, and occasionally an inferior thyroid artery from the innominata, lie immediately upon the trachea. The author has several specimens of this variety in his collection; and the proportion in which he has observed them is about 5 in 100. The bleeding resulting from the wound of any of these vessels might be fatal from pouring into the trachea. In the case of the artery it would be necessary to tie the divided extremities.

A little higher in the neck, immediately below the thyroid cartilage, *Laryngotomy* is performed. The structures are to be divided as in the previous operation, and the point of a bistoury introduced into the larynx through the crico-thyroid membrane, in the space left by the divergence of the two crico-thyroid muscles. A small branch of communication between the two superior thyroid arteries sometimes crosses this ligament, the division of which might give rise to disagreeable hæmorrhage.

In the *subclavian triangle* is performed the operation for tying the *Subclavian artery* in the only \* practicable situation above the clavicle, viz. in the third part of its course, where it issues from between the two scaleni muscles, and rests on the first rib.

An incision is made along the upper border of the clavicle, from the sternal portion of the sterno-mastoid muscle to the edge of the trapezius. This should divide the integument, superficial fascia, platysma, and deep fascia; and more or less of the clavicular portion of the sterno-mastoid muscle, according to its breadth or the depth of the artery. Then lay aside the knife, introduce a finger into the wound behind the vein, and feel for the tubercle on the first rib: immediately behind it is the cylinder of the artery, which may be recognised by its roundness and elasticity, and by its pulsation

---

\* We lately witnessed an operation for subclavian aneurism, above the clavicle, performed by Mr. Liston, in the North London Hospital, in which the subclavian artery was tied at its origin from the innominata. The common carotid was also tied near to its origin. The details of the case will be found in the second volume of the *Lancet* for 1837-38, page 668. We recommend the student to examine the artery at this point in his dissection, and study its important relations, in order to understand fully the knowledge of anatomy and dexterity necessary to accomplish such an operation.

beneath the finger. The chief difficulty in this operation is the position of the subclavian vein, directly in front of the artery; and occasionally the external jugular vein opening into it, in the middle of the space, will prove a great obstacle. The operator has to guard against wounding any of these veins, or taking up the brachial plexus of nerves. The structures to be cut through are the

Integument,  
Superficial fascia,  
Platysma,  
Clavicular branches of the cervical plexus,  
Clavicular origin of the sterno-mastoid muscle,  
Deep fascia,  
Cellular tissue.

When the student has practised these operations, and carefully noted all the structures situated in the triangles of the neck, he should next proceed to the dissection and study of the vessels and nerves.

#### VESSELS OF THE NECK.

Divide the sterno-mastoid muscle through its middle, and turn aside the ends; the upper extremity will be seen to be pierced by the spinal accessory nerve. Then dissect off the posterior layer of the deep fascia, and the sheath of the carotid vessels will be exposed throughout its entire extent. Lying upon the sheath, and forming a loop at about its middle, is a long slender nerve, the *descendens noni*. Open the sheath, and it will be found to contain the carotid artery, jugular vein, and pneumogastric nerve. Behind it is the recurrent laryngeal, and sympathetic nerve. Dissect the cellular tissue and lymphatic glands, which are numerous in the course of the jugular vein, from around the vessels, for the purpose of examining them and their relations more satisfactorily.

The CAROTID ARTERY (*καρα*, the head) of the right side (*fig.* 17. 8.), is shorter and larger than that on the left: the former being a branch of the *innominata*, commences opposite the right sterno-clavicular articulation, the latter from the arch of the aorta. From either point the carotid ascends the side of the neck to a level with the upper border of the thyroid cartilage, where it divides (*fig.* 15. 7.) into the external carotid and internal carotid.

RELATIONS. — The *Common carotid* of the right side rests, first, upon the longus colli muscle, then upon the rectus anticus major, the sympathetic nerve being interposed. The inferior thyroid artery and recurrent laryngeal nerve pass behind it at its lower part. To its *inner side* is the trachea, recurrent laryngeal nerve, and larynx; to its *outer side* the jugular vein and pneumogastric



nerve; and *in front* the sterno-thyroid, sterno-mastoid, omo-hyoid and platysma muscles, and the descendens noni nerve.

The *Left carotid* (*fig. 17. 9.*) is smaller than the right, and more deeply seated. In addition to the relations just enumerated, which are common to both, it is crossed near its commencement by the left vena innominata; lies upon the trachea; then gets to its side, and is in relation with the œsophagus and thoracic duct: to facilitate the study of these relations, we have arranged them in a tabular form: —

*In Front.*

Platysma.  
Descendens noni nerve.  
Omo-hyoid.  
Sterno-mastoid.  
Sterno-thyroid.

*Externally.*

Internal jugular vein.  
Pneumo-gastric nerve.



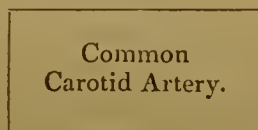

*Internally.*

Trachea.  
Larynx.  
Recurrent laryngeal  
nerve.

*Behind.*

Longus colli.  
Rectus anticus major.  
Sympathetic.  
Inferior hyroid artery.  
Recurrent laryngeal.

Additional relations of the *Left common carotid.*

*In Front.*

Left vena innominata.

*Behind.*

Trachea.  
Thoracic duct.

*Internal.*

Esophagus.

The EXTERNAL CAROTID ARTERY (*fig. 15.*) ascends perpendicularly from opposite the upper border of the thyroid cartilage, to the space between the neck of the lower jaw and the meatus auditorius.

RELATIONS. — *In front* it is crossed by the posterior belly of the digastricus and stylo-hyoideus and platysma myoides muscles; by the lingual nerve (*fig. 15. 21.*) near its origin; and higher up, where it is situated in the substance of the parotid gland, by the facial nerve. *Behind*, it is separated from the internal carotid by the stylo-

pharyngeus and stylo-glossus muscles, glosso-pharyngeal nerve, 20., and part of the parotid gland.

Its relations may be thus arranged :—

*In Front.*

Platysma.  
Digastricus.  
Stylo-hyoid.  
Lingual nerve.  
Facial nerve.  
Parotid gland.

External Carotid Artery.

*Behind.*

Stylo-pharyngeus.  
Stylo-glossus.  
Glosso-pharyngeal nerve.  
Parotid gland.

The *External carotid* artery is intended for the supply of the organs in the neck and the external part of the head. If we reflect upon what these organs and parts should be, we shall find, that taking them in succession, from below upwards, they are, *in front*—1st. The thyroid gland and larynx. 2d. The tongue. 3d. The surface of the face. *Behind*—4th. The mastoid muscle. 5th. The external ear. 6th. The occiput. And *above*—7th. The pharynx. 8th. The side of the face. 9th. The temple and side of the head; and 10th. The deep parts in the face. These are so many arterial regions on the exterior of the head, and upper part of the neck: they are ten in number, and a branch of the external carotid is destined to the supply of each. The branches, therefore, are,—

*Anterior.*

1. Superior thyroid.
2. Lingual.
3. Facial.

*Posterior.*

4. Mastoid.
5. Posterior auricular.
6. Occipital.

*Superior.*

7. Ascending pharyngeal.
8. Transverse facial.
9. Temporal.
10. Internal maxillary.

The *Anterior branches* arise from the commencement of the external carotid, within a short distance of each other. The lingual and facial bifurcate, not unfrequently from a common trunk.

1. The *Superior thyroid artery* (*fig. 15. 8.*) descends to the thyroid gland to which it is distributed, anastomosing with its fellow of the opposite side, and with the inferior thyroid arteries. Its branches are, —

(1.) SUPERIOR THYROID. — *Branches.*

Hyoid,  
Laryngeal,  
Muscular.

The *Hyoid* branch is distributed to the insertion of the depressor muscles into the os hyoides.

The *Laryngeal* pierces the thyro-hyoidean membrane, in company with the superior laryngeal nerve, and supplies the mucous membrane and muscles of the larynx.

The *Muscular* branch is distributed to the depressor muscles of the os hyoides and larynx.

2. *Lingual artery.* — 1st. Crosses obliquely (*fig. 15. 9.*) the great cornu of the os hyoides. 2d. It passes forwards



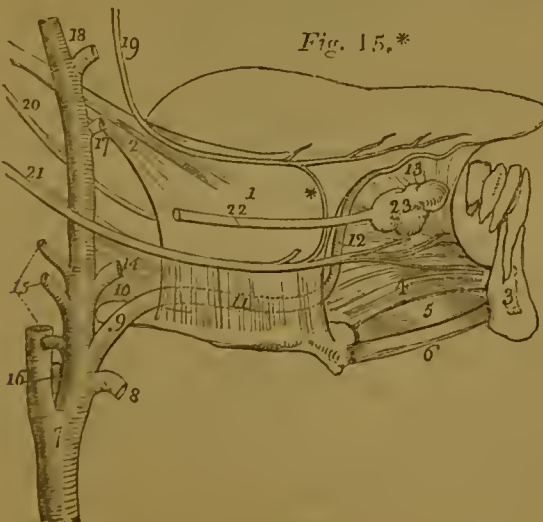

*Fig. 15.\**

\* *Fig. 15.* The anatomy of the side of the tongue, with the relations of the vessels and nerves.

No. 1. The hyo-glossus muscle, arising from the side of the os

parallel, 11., with the upper border of the os hyoides. 3d. Ascends, 12., to the under surface of the tongue; and 4th. Runs forward in a serpentine direction to its tip, under the name of *ranine* artery, 13. Its course is thus divided into four parts, and the relations of each are to be studied separately, with a view to operations on the artery in any part of its course.

RELATIONS.—The *first* part of its course, 9., rests upon the great cornu of the os hyoides, and the origin of the middle constrictor muscle, 10., of the pharynx; the *second*, 11., is situated between the middle constrictor and hyo-glossus muscles, the latter separating it from the lingual nerve, 21. In the *third* part of its course, 12., it lies between the hyo-glossus and genio-hyo-glossus, 4., and in the *fourth*, 13. (*ranine*), rests upon the lingualis to the tip of the tongue. Its branches are, —

(2.) LINGUAL ARTERY.—*Branches.*

Hyoid,  
Dorsalis linguæ,  
Sublingual.

The *Hyoid* branch is distributed to the origins of the elevator muscles of the os hyoides.

---

hyoides below, and inserted into the side of the tongue, where it mingles its fibres with those of the stylo-glossus muscle. 2. 3. A section of the lower jaw at the symphysis. 4. The genio-hyo-glossus muscle. 5. The genio-hyoideus muscle. 6. The cut edge of the mylo-hyoideus. 7. The common carotid artery, dividing into the external and internal carotid. 8. The trunk of the superior thyroid artery. 9. The lingual artery; the first, or oblique portion of its course, resting upon the great cornu of the os hyoides, and upon (10.) the middle constrictor muscle. 11. The second, or horizontal portion of the lingual artery; its course beneath the hyo-glossus muscle is marked by dotted lines. 12. The third, or perpendicular portion of the lingual artery. 13. Its termination, the ranine artery. 14. The trunk of the facial artery. 15. The three posterior branches of the external carotid artery; they are from below, upwards, the mastoid, occipital, and posterior auricular. 16. The trunk of the ascending pharyngeal artery. 17. The trunk of the transverse facial artery. 18. The two terminal branches of the external carotid, the internal maxillary and temporal. 19. The gustatory branch of the fifth nerve. \* Its communication with the lingual nerve. 20. The glosso-pharyngeal nerve. 21. The lingual, or hypoglossal nerve. 22. Wharton's duct. 23. The sublingual gland.



The *Dorsalis linguae* ascends along the posterior border of the hyo-glossus muscle to the dorsum of the tongue, where it is distributed, anastomosing with its fellow of the opposite side.

The *Sublingual* branch runs along the anterior border of the hyo-glossus, and is distributed to the sublingual gland and muscles of the tongue.

3. *Facial artery.* (*Fig. 15. 14.*)—The *facial artery* ascends obliquely to the submaxillary gland, in which it lies embedded. It then curves around the body of the lower jaw, close to the anterior inferior angle of the masseter muscle, ascends to the angle of the mouth, and thence to the angle of the eye, where it is named the *angular artery*.

RELATIONS.—Below the jaw it passes beneath the digastricus and stylo-hyoid muscles, and at the angle of the mouth beneath the zygomatic muscles.

Its *branches* are divided into those which are given off below the jaw and those on the face: they may be thus arranged, —

(3.) FACIAL ARTERY.—*Branches.*

*Below the jaw.*

Inferior palatine,  
Submaxillary,  
Sub-mental.

*On the face.*

Masseteric,  
Inferior labial,  
Inferior coronary,  
Superior coronary,  
Lateralis nasi.

The *Inferior palatine* branch ascends between the stylo-glossus and stylo-pharyngeus muscles, to be distributed to the tonsil and soft palate.

The *Submaxillary* are the numerous small branches supplying the submaxillary gland.

The *Sub-mental* branch runs forwards upon the mylo-hyoid muscle, under cover of the body of the lower jaw, and anastomoses with branches of the sublingual and inferior dental arteries.

The *Masseteric* branch is distributed to the masseter and buccinator muscles.

The *Inferior labial* branch is distributed to the muscles and integument of the lower lip.

The *Inferior coronary* runs along the edge of the lower lip, close to the mucous membrane, and anastomoses with the corresponding artery of the opposite side.

The *Superior coronary* follows the same course along the upper lip, anastomosing with the opposite superior coronary artery.

The *Lateralis nasi* is distributed to the ala and septum of the nose.

The *Inosculation*s of the facial artery are very numerous: thus it anastomoses with the sublingual branch of the lingual, with the inferior dental as it escapes from the mental foramen, infra-orbital at the infra-orbital foramen, transverse facial on the side of the face, and at the angle of the eye with the nasal branch of the ophthalmic artery.

The *Posterior branches* of the external carotid (*fig. 15. 15.*), viz., the mastoid, posterior auricular, and occipital, are next to be dissected and studied.

4. The *Mastoid artery* turns downwards to be distributed to the sterno-mastoid muscle; sometimes it is replaced by two small branches.

5. The *Posterior auricular artery* ascends beneath the lower border of the parotid gland, and behind the concha, to be distributed to the external ear and side of the head, anastomosing with the occipital and temporal arteries: some of its branches pass through the fissures in the fibro-cartilage, to be distributed to the anterior surface of the pinna. The anterior auricular arteries are branches of the temporal.

BRANCHES. — The posterior auricular gives off but one named branch, the *stylo-mastoid*, which enters the stylo-mastoid foramen to be distributed to the aqueductus Fallopii and tympanum.

6. The *Occipital artery* passes backwards beneath the posterior belly of the digastricus, the trachelo-mastoid, and sterno-mastoid muscles, to the occipital groove in the mastoid portion of the temporal bone. It then ascends between the splenius and complexus muscles, and is dis-

tributed upon the occiput, anastomosing with the posterior auricular and temporal arteries.

BRANCHES. — It gives off only two branches, inferior meningeal and princeps cervicis.

The *Inferior meningeal* ascends by the side of the internal jugular vein, and passes through the foramen lacerum posterius to be distributed to the dura mater.

The *Arteria princeps cervicis* is a large but irregular branch. It descends the neck between the complexus and semi-spinalis colli, and inosculates with the profunda cervicis of the subclavian. This branch is the means of establishing a very important collateral circulation between the branches of the carotid and subclavian, in ligature of the common carotid artery.

The *Superior branches* have now to be examined and traced throughout their course; we must commence with the two superficial arteries, the deeper ones requiring an especial dissection.

7. The *Transversalis faciei* (*fig. 15. 17.*) arises from the external carotid whilst that trunk is lodged within the parotid gland; it crosses the masseter muscle in company with Steno's duct, and is distributed to the muscles and integument on the side of the face.

8. The *Temporal artery* (*fig. 15. 18.*) is one of the two terminal branches of the external carotid. It ascends over the root of the zygoma, and divides into three branches:— 1st. *Anterior temporal*, which is distributed on the front of the temple and arch of the skull, anastomosing with the supra-orbital branch of the ophthalmic artery. 2. *Posterior temporal*, which passes towards the back of the head, anastomosing with the posterior auricular and occipital arteries. And 3. *Middle temporal*, which pierces the fascia, and supplies the temporal muscle.

BRANCHES.— While resting upon the zygoma, the temporal artery gives off several branches to the external ear, the *anterior auricular arteries*.

It is sometimes necessary to open the temporal artery for the purpose of producing a powerful effect upon the system; in this case, the more prominent of the two superficial vessels should be chosen. The structures to be cut through are simply the integument and superficial fascia; and the mode of arresting the flow of blood is to

divide the cylinder of the artery completely across, so that the extremities of the vessels may be retracted within the superficial fascia. The middle coat of the artery becomes contracted by this proceeding, and is drawn within the external one.

The internal maxillary artery passes inwards behind the neck of the lower jaw to the deep structures in the face; we require, therefore, to remove several parts for the purpose of seeing it completely. To obtain a good view of the vessel, the zygoma should be sawn across close to the external ear, and the malar bone near to the orbit. Turn down the zygomatic arch with the masseter muscle. In doing this, a small artery and nerve will be seen crossing the sigmoid arch of the lower jaw, and entering the masseter muscle (the *masseteric*). Cut away the tendon of the temporal muscle from its insertion into the coronoid process, and turn it upwards towards its origin: some vessels will be seen entering its under surface; these are the *deep temporal*. Then saw the ramus of the jaw across its middle, and dislocate it from its articulation with the temporal bone. Be careful in doing this to carry the blade of the knife close to the bone, lest any branches of nerves should be injured. Next remove this portion of bone, and with it the external pterygoid muscle. The artery, together with the deep branches of the inferior maxillary nerve, will be seen lying upon the internal pterygoid. These are to be carefully freed of fat and cellular tissue, and then examined.

10. The *Internal maxillary artery* (*fig. 15. 18. fig. 16. 4.*)



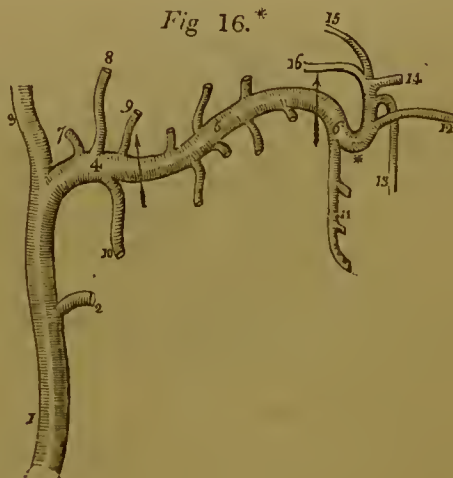

\* *Fig. 16.* The internal maxillary artery, with its branches.  
No. 1. The external carotid artery. 2. The trunk of the transverse



is one of the two terminal branches of the external carotid. Commencing in the substance of the parotid gland, opposite the meatus auditorius externus, it *first* passes horizontally behind the neck of the lower jaw, *next* obliquely upwards between the two pterygoid muscles; it *then* bends suddenly into the pterygo-maxillary fossa. Its course is thus resolved into three portions — 1. That situated behind the neck of the jaw, the *maxillary portion*, 4.; 2. That between the pterygoid muscles, *muscular portion*, 5.; and 3. Its bend into the pterygo-maxillary fossa, *pterygo-maxillary portion*, 6.

RELATIONS. — The *maxillary* portion is situated between the ramus of the jaw and internal lateral ligament, lying parallel to the auricular nerve; the *pterygoid* portion between the two pterygoid muscles, crossing the gustatory and dental nerves. It then makes a remarkable bend (*fig. 16.\**) which projects between the two heads of the external pterygoid muscle, and passes directly inwards to the pterygo-maxillary fossa, where it divides into its terminal branches.

#### INTERNAL MAXILLARY ARTERY. — *Branches.*

<i>Maxillary portion</i> ( <i>fig. 16. 4.</i> )	}	Tympanic, 7.,
		Inferior dental, 10.,
		Arteria meningea media, 8.,
		Arteria meningea parva, 9.

facial artery. 3. 4. The two terminal branches of the external carotid. 3. The temporal artery; and 4. The internal maxillary, the first or *maxillary portion* of its course: the limit of this portion is marked by an arrow. 5. The second, or *muscular portion*, of the artery; the limits are bounded by the arrows. 6. The third, or *pterygo-maxillary portion*. The branches of the maxillary portion are, 7. A tympanic branch. 8. The arteria meningea media. 9. The arteria meningea parva. 10. The inferior dental artery. The branches of the second portion are wholly muscular, the ascending ones being distributed to the temporal, and the descending to the four other muscles of the inter-maxillary region, viz. the two pterygoids, the masseter and buccinator. The branches of the pterygo-maxillary portion of the artery are, 11. The superior dental artery. 12. The infra-orbital artery. 13. The posterior palatine. 14. The sphenopalatine, or nasal. 15. The pterygo-palatine. 16. The Vidian. \* The remarkable bend which the third portion of the artery makes as it turns inwards to enter the pterygo-maxillary fossa.

<i>Muscular portion</i> ( <i>fig.</i> 16. 5.)	}	Deep temporal branches, External pterygoid, Internal pterygoid, Masseteric, Buccal.
<i>Pterygo-maxillary portion</i> ( <i>fig.</i> 16. 6.)	}	Superior dental, 11., Infra-orbital, 12., Pterygo-palatine, 15., Spheno-palatine, 14., Posterior palatine, 13., Vidian, 16.

MAXILLARY PORTION (*fig.* 16. 4.) — The *Tympanic* branch, 7., is very small and not likely to be seen in an ordinary dissection; it passes into the tympanum through the fissura Glaseri.

The *Inferior dental*, 10., descends to the dental foramen, and enters the canal of the lower jaw in company with the dental nerve. At the chin it escapes with the nerve from the mental foramen, and anastomoses with the inferior labial and submental branches of the facial. It supplies the teeth of the lower jaw, sending small branches along the canals in their roots.

The *Arteria meningea media*, 8., is the great artery of the dura mater. It passes between the roots of the dental nerve, and through the foramen spinosum in the spinous process of the sphenoid, to the deep groove at the anterior inferior angle of the parietal bone. It divides into several branches, which ramify upon the external surface of the dura mater, and anastomose with corresponding branches from the opposite side.

The *Meningea parva*, 9., is a small branch which ascends to the foramen ovale, and passes into the skull to be distributed to the dura mater.

MUSCULAR PORTION (*fig.* 16. 5.). — The distribution of the muscular branches is implied in their names, supplying the five muscles of the temporo-maxillary region.

PTERYGO-MAXILLARY PORTION (*fig.* 16. 6.). — The branches of this portion of the artery cannot be seen at the present stage of the preparation; they must be left until the dissection has proceeded more deeply.

The *Superior dental* branch, 11., is given off from the

artery just as it makes its remarkable bend\* inwards. It passes down upon the posterior surface of the superior maxillary bone, and sends its branches through several small foramina to supply the posterior teeth of the upper jaw.

The *Infra-orbital*, 12., would appear, from its size, to be the proper continuation of the artery. It is, however, more convenient to consider it simply as a branch. It runs along the infra-orbital canal with the superior maxillary nerve, sending branches downwards through canals in the bone, to supply the mucous lining of the antrum and teeth of the upper jaw, and escapes from the infra-orbital foramen, inosculating with the facial and transverse facial arteries.

The *Pterygo-palatine*, 15., is a small branch which passes through the pterygo-palatine canal, and supplies the upper part of the pharynx.

The *Spheno-palatine*, 14., or nasal, enters the sphenopalatine foramen with the nasal branches of Meckel's ganglion, and is distributed to the mucous membrane of the nares.

The *Posterior palatine* branch, 13., descends along the posterior palatine canal, in company with the posterior palatine branches of Meckel's ganglion. It is distributed to the palate.

The *Vidian branch*, 16., passes backwards along the pterygoid canal, and is distributed to the sheath of the Vidian nerve.

The external carotid artery should now be divided near its origin, and drawn upwards, or removed altogether. The ramus of the jaw should also be sawn across, and dissected away from the insertion of the internal pterygoid muscle and pterygo-maxillary ligament, in order to bring into view the side of the pharynx. The rest of the parotid gland may then be removed from its situation, and its deep relations attentively observed. We shall thus be enabled to trace the course of the remaining branch of the external carotid artery, and see the relations of the internal carotid.

The *Ascending pharyngeal artery* (*fig. 15. 16.*) arises from the external carotid, near to its bifurcation, and ascends by the side of the pharynx to the base of the skull, where it divides into branches which enter the foramina in that region to be distributed to the dura mater. It supplies the pharynx.

The INTERNAL CAROTID ARTERY ascends perpendicularly from its bifurcation, opposite the upper border of the thyroid cartilage, to the carotid foramen in the petrous bone. It then curves inwards along the carotid canal, passes forwards by the side of the sella turcica, and at the anterior clinoid process pierces the dura mater and divides into three branches. Its course is naturally divided into four portions:— 1. *Cervical*, situated in the neck; 2. *Petrous*, occupying the carotid canal; 3. *Cavernous*, lying by the side of the sella turcica; and 4. *Cerebral*, after it has pierced the dura mater.

RELATIONS.— The *cervical portion* rests upon the rectus anticus major, and superior cervical ganglion of the sympathetic, and partly on the internal jugular vein, lingual and pneumogastric nerves. It is crossed behind by the pharyngeal and superior laryngeal nerves. To its *inner* side it has the pharynx, tonsil, and ascending pharyngeal artery; to its *outer* side the jugular vein, commencement of the eighth pair, and lingual nerve. And it is crossed *in front* by the stylo glossus and stylo-pharyngeus muscles, and glosso-pharyngeal nerve, being covered in by the parotid gland.

Plan of the *relations* of the cervical portion of the *internal carotid artery*.

*In Front.*

Parotid-gland.  
Stylo-glossus muscle.  
Stylo-pharyngeus muscle.  
Glosso-pharyngeal nerve.

*Internally.*

Pharynx.  
Tonsil.  
Ascending pharyngeal artery.

Internal Carotid Artery.
-----------------------------

8th  
pr.

*Externally.*

Jugular vein.  
Nervus accessorius.  
Glosso-pharyngeal.  
Pneumo-gastric.  
Lingual nerve.

*Behind.*

Superior cervical ganglion.  
Pneumo-gastric nerve.  
Pharyngeal nerve.  
Superior laryngeal nerve.  
Lingual nerve.  
Rectus anticus major.



The *Petrous portion* is in relation with the carotid plexus, and is covered by the Casserian ganglion.

The *Cavernous portion* is placed to the inner side of the cavernous sinus, and is crossed by the nerves passing to the orbit, viz. third, fourth, ophthalmic branch of the fifth and sixth, and branches of the sympathetic.

The *Cerebral portion* is lodged in the fissure of Sylvius.

BRANCHES. — There are no branches given off by the cervical portion of the internal carotid: from the other portions are derived the following: —

INTERNAL CAROTID. — *Branches.*

<i>Petrous portion</i>	Tympanic.
<i>Cavernous portion</i>	{ Anterior meningeal, Ophthalmic,
<i>Cerebral portion</i>	{ Anterior cerebral, Middle cerebral, Posterior communicating.

The *Tympanic* is a small branch which enters the tympanum through a minute foramen in the carotid canal.

The *Anterior meningeal* is distributed to the dura mater and Casserian ganglion.

The *Ophthalmic artery* enters the orbit through the foramen opticum, to be distributed to the globe of the eye and surrounding structures. Its course and branches are described with the dissection of the orbit.

The three remaining arteries are described with the membranes of the brain, Chapter VI.

The *Veins* of the head and neck are the *external* and *internal jugular*. The former receives its blood from the temporal, internal maxillary, and auricular veins, and from the superficial parts of the neck, and descends obliquely backwards between the platysma myoides and sterno-mastoid muscle, to terminate in the subclavian vein behind the clavicle.

The *Internal jugular* vein commences at the jugular fossa, in the foramen lacerum posterius, where it receives the blood from the sinuses in the interior of the cranium. It descends the neck at first behind, and then to the outer side of the internal carotid artery, and continues its course within the sheath of the common carotid, and,

lying to its outer side, to the inner border of the first rib, where it unites with the subclavian vein, and forms the vena innominata. On the left side the vein, at its termination, advances rather in front of the artery: on the right it diverges from the artery, leaving a triangular space between them. The internal jugular receives the veins from the deep parts at the base of the skull and neck, and is joined in the submaxillary space by a communicating branch from the external jugular, the facial, and occipital veins.

Along the anterior border of the sterno-mastoid muscle is a small vein, formed by branches from the superficial parts on the front of the neck. It is often of large size, and is named *anterior jugular*.

#### SUBCLAVIAN ARTERY.

The *Subclavian artery*, on the right side (*fig. 17. 5.*)



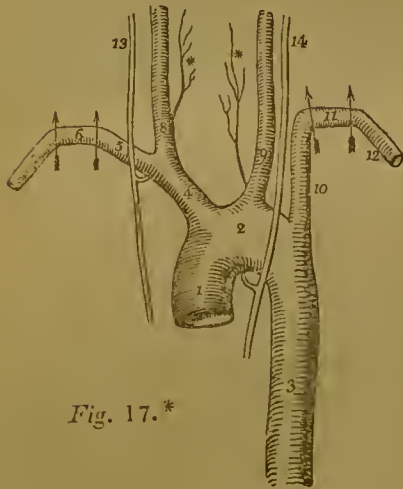

*Fig. 17.\**

arises from the arteria innominata, 4., opposite the sterno-clavicular articulation, and on the left, 10., from the arch of the aorta, 2. The right is consequently shorter than the left, and situated on a plane superficial to it.

The *course* of the artery is divided into three portions, first, second, and third.

The *First portion* on the *right side*, 5., passes *obliquely* outwards to the in-

\* *Fig. 17.* The arch of the aorta, with its branches, and the course of the subclavian arteries.

No. 1. The ascending aorta. 2. Its arch. 3. The descending aorta. 4. The arteria innominata. 5. The right subclavian, the first, or obliquely ascending portion of its course. 6. The second, or transverse portion. 7. The third, or obliquely descending portion. 8. The right carotid artery. 9. The left carotid. 10. The left subclavian artery; the first, or perpendicular portion. 11. The second, or transverse. 12. The third, or oblique portion. 13. The right

ner border of the scalenus anticus. On the *left side*, 10., it ascends *perpendicularly* to the inner border of the scalenus anticus; the remainder of the course of the artery is the same on both sides.

The *Second portion*, 6. 11., passes *transversely* outwards between the two scalmi.

The *Third portion*, 7. 12., *downwards* and *outwards* over the first rib.

The *relations* of the *first portion* are best seen in the accompanying plan.

<i>Right Side (oblique).</i>		<i>Left Side (perpendicular).</i>	
<i>In front.</i>		<i>In front.</i>	
			Pleura.
<i>Parallel.</i>	Vena innominata.	<i>Parallel.</i>	Pneumogastric nerve.
<i>Crossing it.</i>	Pneumogastric nerve.		Cardiac nerves.
	Cardiac nerves.		Phrenic nerve.
	Phrenic nerve.	<i>Crossing.</i>	Vena innominata.
	<i>Behind.</i>		<i>Behind.</i>
			Pleura.
<i>Crossing.</i>	Recurrent laryngeal nerve.	<i>Parallel.</i>	Thoracic duct.

From the superficial and deep position of the two arteries, the *right* lies in front of the pleura which covers its posterior surface, whilst the *left* is situated near the vertebral column, behind the pleura. The innominata vein is in front of the artery on both sides, lying parallel to it on the right, and crossing it at the upper part on the left.

In consequence of the oblique direction of the artery on the right side, it is *crossed* by the pneumogastric, 13., cardiac, and phrenic nerves, and the recurrent winds around it, whilst on the left side they all run parallel with it. The thoracic duct is placed immediately behind and parallel with the first portion of the artery on the left side.

The *Second portion* of the artery is situated between

neumogastric nerve, giving off the recurrent\* around the subclavian artery. 14. The left pneumogastric, sending its recurrent branch\* round the arch of the aorta. \*\* The two recurrent laryngeal nerves.

the two *scaleni* muscles, and is separated from the subclavian vein by the *scalenus anticus*.

The *Third portion* has the brachial plexus almost in contact with it above, the subclavian vein in front, and the first rib below.

BRANCHES. — The *Branches* of the subclavian artery (*fig. 18.*) are given off from its *first portion*; they are five in number.

- |                       |   |                               |   |                            |
|-----------------------|---|-------------------------------|---|----------------------------|
| 3. <i>Ascending.</i>  | { | Vertebral, <i>fig. 18. 6.</i> | { | Inferior thyroid, 7.       |
|                       |   | Thyroid axis, 8.              |   | Supra-scapular, 12.        |
|                       |   | Profunda cervicis, 10.        |   | Posterior scapular, 11.    |
| 2. <i>Descending.</i> | { | Superior intercostal, 14.     | { | Superficialis cervicis, 9. |
|                       |   | Internal mammary, 13.         |   |                            |

The *Vertebral artery* (*fig. 18. 6.*) ascends through the foramina in the transverse processes of all the cervical vertebræ, excepting the last; then winds backwards around the articulating process of the atlas, and piercing the dura mater, enters the skull through the foramen magnum. The two arteries unite at the lower border of the pons Varolii to form the *basilar artery*, which runs forwards to its anterior border, and divides into four terminal branches.



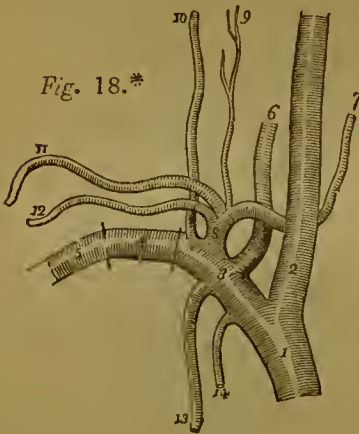

\* *Fig. 18.* The subclavian artery, with its branches.

No. 1. The arteria innominata, dividing into, 2. The right common carotid artery, and 3. The right subclavian artery, the first part of its course, from which all the branches are given off. 4. The second part of its course. 5. The third part of its course. 6. 7. The two visceral branches of the subclavian, 6. The vertebral, 7. The inferior thyroid. 8. The thyroid axis, giving off its four branches. 9, 10. The two cervical branches of the subclavian; — 9. The cervicalis superficialis, 10. The cervicalis profunda. 11. 12. The two scapular branches; — 11. The posterior scapular, 12. The supra-scapular. 13. 14. The two thoracic branches; — 13. The internal mammary artery, 14. The superior intercostal.



The *branches* of the *Vertebral artery* are, —

*Branches.*

<i>Vertebral</i>	{	Lateral spinal,
		Anterior spinal,
		Posterior spinal,
		Posterior meningeal,
		Inferior cerebellar.
<i>Basilar</i>	{	Transverse,
		Superior cerebellar,
		Posterior cerebral.

The *Lateral spinal* branches enter the intervertebral foramina, and are distributed to the dura mater of the spinal cord.

The *Anterior spinal* is a small branch which unites with its fellow of the opposite side, on the front of the medulla oblongata. The artery formed by the union of these two vessels descends along the anterior aspect of the spinal cord, to which it distributes branches as far as the cauda equina.

The *Posterior spinal* is a small branch running down the posterior surface of the spinal cord, parallel with its fellow of the opposite side, and distributing branches as far as the cauda equina.

The *Posterior meningeal* is a small branch to the dura mater, lining the inferior occipital fossæ.

The *Inferior cerebellar* artery is distributed to the under surface of the cerebellum.

BASILAR ARTERY. — *Branches.*

The *Transverse* branches of the basilar artery supply the pons Varolii, and adjacent parts of the brain.

The *Superior cerebellar* and *Posterior cerebral* arteries are the terminal branches of the basilar. The *superior cerebellar* is distributed to the upper surface of the cerebellum, and the *posterior cerebral* to the posterior lobes of the cerebrum, inosculating on the corpus callosum with the anterior cerebral arteries. They are separated from each other at their commencement by the third nerve.

The THYROID AXIS (*fig. 18. 8.*) is a short trunk which immediately divides into its four branches.

The INFERIOR THYROID ARTERY (*fig. 18. 7.*) passes be-

hind the sheath of the carotid vessels, to the inferior part of the thyroid gland, to which it is distributed. It also gives branches to the trachea, lower part of the larynx and œsophagus. It is in relation with the middle cervical ganglion of the sympathetic, which rests upon it.

The SUPRA-SCAPULAR ARTERY, 12., (*transversalis humeri*) passes obliquely backwards behind the clavicle, and across the ligament of the notch, to the supra-spinatus fossa. It is distributed to the muscles on the dorsum of the scapula, and inosculates with the posterior scapular, and beneath the acromion process with the dorsal branch of the subscapular artery.

The POSTERIOR SCAPULAR ARTERY, 11., (*transversalis colli*), passes transversely across the subclavian triangle at the root of the neck, to the superior angle of the scapula. It then descends along the posterior border to its inferior angle, where it inosculates with the subscapular artery, a branch of the axillary.

*RELATIONS.*—It passes behind, and sometimes in front of the scalenus anticus, between the nerves forming the brachial plexus, and beneath the levator anguli scapulæ rhomboideus minor and major muscles.

*BRANCHES.*—Some ascending branches are given off at the superior angle of the scapula, which inosculate with the profunda cervicis.

The SUPERFICIALIS CERVICIS ARTERY, 9., is a small vessel, which ascends upon the anterior tubercles of the transverse processes of the cervical vertebræ, and distributes branches to the muscles on the anterior aspect of the vertebral column in the neck.

The PROFUNDA CERVICIS, 10., passes backwards between the transverse processes of the sixth and seventh cervical vertebræ, and then ascends the back part of the neck, between the complexus and semi-spinalis colli muscles. It inosculates above with the princeps cervicis of the occipital artery, and below with the posterior scapular.

The SUPERIOR INTERCOSTAL ARTERY, 14., descends behind the pleura upon the necks of the two first ribs. Its branches supply the two first intercostal spaces.

The INTERNAL MAMMARY ARTERY, 13., descends by the side of the sternum, resting upon the costal cartilages,

to the diaphragm: it then pierces the anterior fibres of the diaphragm, and enters the sheath of the rectus, where it inosculates with the epigastric artery, a branch of the external iliac.

The *Branches* of the internal mammary are,—

Anterior intercostal — mammary.  
Comes nervi phrenici,  
Mediastinal,  
Pericardiac,  
Musculo-phrenic.

The *Anterior intercostals* supply the intercostal spaces on the front part of the chest, and inosculate with the aortic intercostal arteries. They give off several large branches to the mammary gland, which anastomose freely with the thoracic branches of the axillary artery.

The *Comes nervi phrenici* is a long and slender branch which accompanies the phrenic nerve.

The *Mediastinal* and *pericardiac* branches are small vessels distributed to the anterior mediastinum and pericardium.

The *Musculo-phrenic* artery winds along the attachment of the diaphragm to the ribs, supplying it with branches.

If we now proceed to an analysis of the distribution of the branches of the subclavian artery, we shall find that two,

Internal mammary (*fig.* 18. 13.),  
Superior intercostal, 14.,

are distributed to the parietes of the thorax; two,

Supra-scapular, 12.,  
Posterior scapular, 11.,

are distributed to the shoulder; two others,

Superficialis cervicis, 9.,  
Profunda cervicis, 10.,

supply the neck; and, of the remaining two, one is distributed to the thyroid gland,

Inferior thyroid, 7.,

and the other to the spinal cord and brain,

Vertebral, 6.

The operation for ligature of the subclavian artery has been already described. This operation can only be performed in the *third part* of its course. The *first part* lies too *deeply*, is surrounded with important *relations*, and is

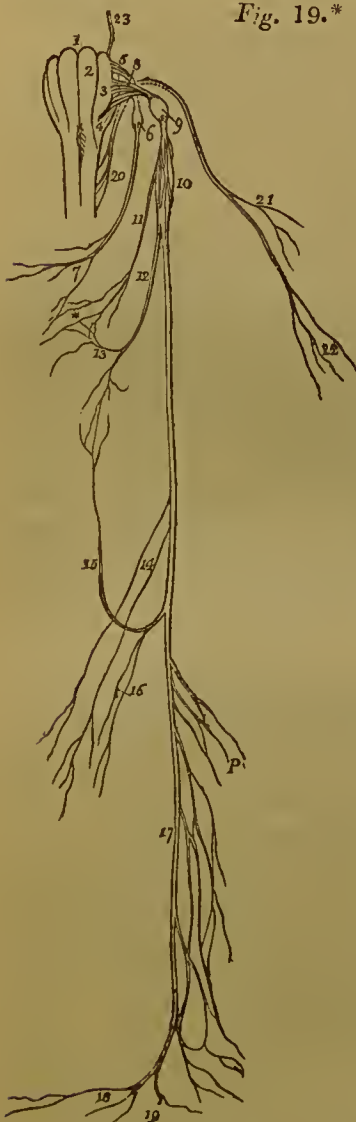

Fig. 19.\*

giving off the five *branches*; and the second lies behind the scalenus anticus muscle. The third part of the artery is, however, comparatively superficial, and the operation may be performed upon it with perfect security.

#### NERVES OF THE NECK.

Having now considered all the vessels of the neck, we must next turn our attention to the nerves which occupy this region; they are the *eighth* and *ninth* pairs of cerebral, the *sympathetic*, and the *eight cervical nerves*.

The EIGHTH PAIR (*fig. 19.*) of cerebral nerves consists of the *glosso-pharyngeal*, 6., *pneumogastric* or *vagus*, 10., and *spinal accessory*, 21. They arise from the respiratory tract of Bell, the two former, 5. 8., between the corpus olivare and restiforme; the latter, 20., from the spinal cord, opposite the fourth cervical vertebra: hence its cognomen, *spinal*. The spinal accessory ascends from its origin between the anterior and posterior roots of the spinal nerves, to join the

\* Fig. 19. Origin and distribution of the eighth pair of nerves of the left side.

No. 1. The medulla oblongata. 2. The corpus pyramidale of the left side. 3. The corpus olivare. 4. The corpus restiforme. 5. T



other two, and the three together escape from the skull, through the foramen lacerum posterius, lying to the inner side, and rather in front of the jugular vein.

The GLOSSO-PHARYNGEAL NERVE presents a gangliform swelling, the ganglion of Andersch †, *fig.* 19. 6. (ganglion petrosum), upon that portion of its cylinder which is situated in the jugular fossa. It then passes forwards between the jugular vein and internal carotid artery, to the stylo-pharyngeus muscle, and descends along its inferior border to the hyo-glossus, beneath which it passes to be distributed to the mucous membrane of the tongue, and to the mucous glands of the mouth and tonsils.

Its *Branches* may be thus arranged: —

Communicating branches with the

Facial,  
Pneumogastric,  
Spinal accessory,  
Sympathetic.  
Tympanic,  
Muscular,  
Pharyngeal.

The *Branches of communication* are common to the facial, eighth pair, and sympathetic; they form a complicated plexus at the base of the skull.

origin of the glosso-pharyngeal nerve. 6. The ganglion of the glosso-pharyngeal nerve, or of Andersch. 7. A branch from the glosso-pharyngeal nerve to the pharyngeal plexus. 8. The origin of the pneumogastric nerve. 9. The upper ganglion of the pneumogastric. 10. The lower, or plexiform ganglion of the nerve. 11. The pharyngeal nerve, descending to form the pharyngeal plexus\*. 12. The superior laryngeal nerve. 13. A branch to the pharyngeal plexus. 14. Cardiac nerves. 15. The recurrent laryngeal nerve. 16. Cardiac branches from the recurrent. 17. Œsophageal plexus. 18. Branches to the stomach. 19. A branch which joins the solar plexus. 20. The origin of the spinal accessory nerve. 21. Its branches to the sterno-mastoid muscle. 22. Terminal branches to the trapezius. 23. The origin of the facial nerve. *p.* The branches forming the pulmonary plexuses.

† Charles Samuel Andersch. *Tractatus Anatomico-Physiologica de Nervis Corporis Humani Aliquibus*, 1797.

The *Tympanic* is a remarkable branch described by Jacobson, and hence called Jacobson's nerve. It arises from the ganglion of Andersch, and passes through a small canal in the petrous bone to the internal wall of the tympanum, where it divides into six branches, which are thus distributed:—

1. To the fenestra rotunda,
2. To the fenestra ovalis,
3. To the Eustachian tube,
4. To the carotid plexus,
5. To the cranial branch of the Vidian,
6. To the otic ganglion.

These filaments are extremely small, and cannot be seen in the adult tympanum, unless by a lucky section. They are best dissected in the ear of the fœtus. In the cat they are very distinct and easily demonstrated.

The *Muscular* branch divides into filaments, which are distributed to the stylo-pharyngeus and to the posterior belly of the digastricus and stylo-hyoideus muscle.

The *Pharyngeal* branches, 7., are two or three filaments sent to the side of the pharynx and pharyngeal plexus.

The PNEUMOGASTRIC NERVE (*vagus*) forms a short rounded ganglion (*fig. 19.9.*) as it passes through the foramen lacerum posterius. Having escaped at this opening, it presents a second gangliform swelling, 10., nearly an inch in length, and surrounded by an irregular plexus of white nerves, which communicate with each other, with the other divisions of the eighth pair, and with the trunk of the pneumogastric below the ganglion. This second, or *plexiform ganglion* (ganglion of the superior laryngeal branch of Sir Astley Cooper), is situated, at first, behind the internal carotid artery, and then between that vessel and the internal jugular vein. The pneumogastric nerve then descends the neck within the sheath of the carotid vessels, lying behind and between the artery and vein to the root of the neck. Here the course of the nerve at opposite sides becomes different.

The *right* passes between the subclavian artery and vein to the posterior mediastinum, then behind the root

of the lung to the œsophagus, which it accompanies to the stomach, lying on its posterior aspect.

The *left* enters the chest parallel with the left subclavian artery, crosses the arch of the aorta, and descends behind the root of the lung, and along the anterior surface of the œsophagus, to the stomach.

The two nerves communicate freely with each other on the stomach, and with the solar plexus.

The *Branches* of the pneumogastric nerve are the following: —

Communicating branches with the

Facial,  
Glosso-pharyngeal,  
Spinal accessory,  
Lingual,  
Sympathetic.

Pharyngeal,  
Superior laryngeal,  
Cardiac,  
Inferior or recurrent laryngeal,  
Pulmonary anterior,  
Pulmonary posterior,  
Œsophageal,  
Gastric.

The *Branches of communication* are the same, with the addition of the lingual, as those we before noticed in connection with the glosso-pharyngeal.

The *Pharyngeal* nerve (*fig.* 19. 11.) arises from the pneumogastric, close to the foramen lacerum posterius, and descends behind the internal carotid artery to the upper border of the middle constrictor, upon which it forms the *pharyngeal plexus* (*fig.* 19. \*), assisted by branches from the glosso-pharyngeal, superior laryngeal, and sympathetic.

The *Superior laryngeal nerve* (*fig.* 19. 12.) arises from the inferior ganglion of the pneumogastric, of which it appears almost a continuation; hence the ganglion has been named by Sir Astley Cooper the "*ganglion of the superior laryngeal branch.*" The nerve descends behind

the internal carotid artery to the opening in the thyrohyoidean membrane, through which it passes with the superior laryngeal artery, and is distributed to the mucous membrane of larynx, communicating on the arytenoid muscle, and behind the cricoid cartilage, with the recurrent laryngeal nerve. Behind the internal carotid it gives off the *external laryngeal branch*, which sends a branch to the pharyngeal plexus, and then descends to supply the inferior constrictor and crico-thyroid muscles and thyroid gland, and communicates by two or three branches with the recurrent laryngeal, and sympathetic nerves.

Mr. John Hilton, demonstrator of anatomy at Guy's Hospital, who has made some able dissections of the nerves of the larynx, of which we refer the student to a masterly description in the 2d vol. of the Guy's Hospital Reports, concludes that the superior laryngeal nerve is the *nerve of sensation* to the larynx, being distributed solely (with the exception of its external laryngeal branch) to the mucous membrane, cellular tissue, and glands. If this fact be taken in connection with the observations of Sir Astley Cooper, and the dissections of the origin of the nerve by Mr. Edward Cock, we shall perceive that, both in the ganglionic origin of the nerve, and in its distribution, we have striking evidence of its sensitive function. The recurrent, or superior laryngeal nerve, is the proper motor nerve, and is distributed to the muscles of the larynx.

The *Cardiac* branches, 14., one or two in number, cross the lower part of the common carotid to communicate with the cardiac branches of the sympathetic, for the supply of the heart.

The *Recurrent laryngeal*, or inferior laryngeal nerve (*fig. 19. 15.*), curves around the subclavian artery on the right (*fig. 17. 13.\**), and the arch of the aorta on the left side (*fig. 17. 14.\**). It ascends in the groove between the trachea and œsophagus, and piercing the lower fibres of the inferior constrictor muscle, enters the larynx close to the articulation of the inferior cornu of the thyroid with the cricoid cartilage. It is distributed to all the muscles of the larynx, with the exception of the cricothyroid, and communicates with the superior laryngeal nerve. As it curves around the subclavian artery and



aorta, it gives branches (*fig.* 19. 16.) to the heart and root of the lungs; and, as it ascends the neck, it gives branches to the œsophagus and trachea, and communicates with the external laryngeal nerve and sympathetic.

In function it is the proper motor nerve of the larynx.

The remaining branches of the pneumogastric have been described with the anatomy of the thorax, page 136.

The SPINAL ACCESSORY NERVE, on escaping from the foramen lacerum posterius, passes backwards behind the internal jugular vein, and descends obliquely to the upper part of the sterno-mastoid muscle, which it pierces (*fig.* 19. 21.). It then passes obliquely across the side of the neck to the trapezius muscle, to which it is distributed, 22. It communicates, like the preceding nerves, with the other branches of the eighth pair, and with the sympathetic. Its branches supply the sterno-mastoid and trapezius muscles.

The LINGUAL NERVE (ninth, hypo-glossal), the true motor nerve of the tongue, arises by several filaments from the side of the corpus pyramidale of the medulla oblongata, and escapes from the skull through the anterior condyloid foramen. It then passes forwards behind the internal jugular vein, and descends along its outer border to a point parallel with the angle of the lower jaw. It next curves inwards around the occipital artery, with which it forms a loop, and crosses the lower part of the hyo-glossus muscle to the genio-hyo-glossus, in which it terminates. It is distributed to the muscles of the tongue, and principally to the genio-hyo-glossus. It is separated from the lingual artery by the hyo-glossus muscle, and, while resting on this muscle, presents a flattened appearance.

The *Branches* of the lingual nerve are, —

Communicating branches with the

Pneumogastric,  
Sympathetic.

Descendens noni,  
Hyoidean branch,

Communicating filaments with the  
Gustatory nerve.

The *Communications* between the lingual nerve, the eighth pair, and the sympathetic, are situated at the base of the skull, as we have before noted for the divisions of the eighth pair.

The *Descendens noni* is a long slender nerve which quits the lingual just as it about to form its arch around the occipital artery, and descends upon the sheath of the carotid vessels. Just below the middle of the neck, it forms a loop with a long branch (*communicans noni*) from the second and third cervical nerves. From the convexity of this loop, branches are sent to the depressor muscles of the larynx. If the *descendens noni* be traced to its connection with the lingual nerve, and examined with care, it will be found to be formed by two filaments, one from the lingual, the other, of larger size, from the first and second cervical nerves.\*

The *Hyoidean branch* is a small branch distributed to the insertions of the depressor muscles of the larynx.

The *Communicating filaments* with the gustatory nerve are two or three small branches which ascend upon the anterior part of the hyo-glossus muscle, and join corresponding branches sent downwards by the gustatory.

The SYMPATHETIC NERVE, in the neck, descends from the carotid foramen in the temporal bone, behind the internal carotid artery and sheath of the common carotid and internal jugular vein, to the head of the first rib, where it forms the first dorsal ganglion, and becomes thoracic. In its course downwards it rests upon the rectus anticus major and longus colli muscles, and forms three ganglia,—superior, middle, and inferior.

The *SUPERIOR CERVICAL GANGLION* is long and fusiform, extending from near the carotid foramen to opposite the bifurcation of the common carotid.

All the ganglia and nerves of the sympathetic present a peculiar reddish-grey appearance and pearly lustre. Since the time of Bichât, the ganglia have been regarded as so many distinct centres, from which nerves are given off in all directions. These directions may, for the convenience of arrangement and description, be reduced to

\* The connection between the lingual and cervical nerves is subject to much irregularity.

four, viz. superior, inferior, external, and internal. The *superior* branches communicate with the ganglion above. The *inferior*, with the ganglion below. The *external*, with the spinal nerves at their exit from the intervertebral foramina. The *internal* branches, however, are distributed to the viscera.

The *Branches* of the superior cervical ganglion are, therefore, *superior*, *inferior*, *external*, and *internal*: to which may be added, as proper to this ganglion, *anterior*.

The *Superior* branch enters the carotid canal and divides into two branches, which form frequent communications with each other (*carotid plexus*), and are ultimately distributed with the terminal branches of the internal carotid artery. They communicate also with the sixth nerve in the cavernous sinus.

The carotid plexus, formed by the communicating filaments passing between these two branches, is augmented by the reception of a branch from the Vidian, and another from the tympanic branch of the glosso-pharyngeal.

The *Inferior* branch, often double, communicates with the middle cervical ganglion: it also sends filaments to the third and fourth cervical nerves.

The *External* branches are the branches of communication with the facial, glosso-pharyngeal, pneumogastric, spinal accessory, and lingual nerves; also with the first and second cervical nerves.

The *Internal* branches are, *pharyngeal*, filaments communicating with the pharyngeal plexus upon the middle constrictor muscle; *laryngeal*, to communicate with the external laryngeal nerve; and a long branch, which descends to the thorax, and is distributed to the heart; the *Superior cardiac nerve* (n. superficialis cordis).

The *Anterior* branches are small soft filaments called *nervi molles*, which accompany the ramifications of the external carotid artery.

The *MIDDLE CERVICAL GANGLION* is of small size, and situated upon the inferior thyroid artery (hence, thyroid ganglion), opposite the fifth or sixth vertebra: sometimes it is behind the artery, or altogether wanting.

*BRANCHES.* — *Superior*, communicating with the first cervical ganglion.

*Inferior*, communicating with the third cervical ganglion.

*External*, communicating with the third, fourth, and fifth cervical nerves.

*Internal*, a large branch which descends to the heart; the *Middle cardiac nerve* (n. cardiacus magnus).

The *INFERIOR CERVICAL GANGLION*, of a semilunar form, is situated immediately behind the vertebral artery, supported by the transverse process of the seventh cervical vertebra.

*BRANCHES*.—*Superior*, to communicate with the second cervical ganglion.

*Inferior*, to communicate with the first dorsal ganglion.

*External*, to communicate with the fifth, sixth, and seventh cervical nerves; and one or two small filaments which ascend along the vertebral artery.

*Internal*, several branches to communicate with the recurrent nerve; and a branch to the heart, the *Inferior cardiac nerve*.

The cardiac nerves are very irregular, both in origin and course: they cross the innominate artery on the right, and the left carotid on the left side, and pass in front of the trachea to the base of the heart.

The *CERVICAL NERVES* are eight in number, and increase in size from above downwards. The first (sub-occipital) passes out of the spinal canal between the occipital bone and the atlas; the last, between the last cervical and first dorsal vertebræ. Each nerve, at its escape from the intervertebral foramen, divides into an anterior and posterior branch. The anterior branches of the four upper cervical nerves form the *cervical plexus*; the posterior branches, the *posterior cervical plexus*.

The anterior branches of the four inferior cervical and first dorsal form the brachial plexus.

The *CERVICAL PLEXUS* is formed by loops of communication which pass from one nerve to another: the communicating branch between the first and second nerves is very small; the others have several communicating branches which are larger in size. The plexus rests upon the levator anguli scapulæ and posterior scalenus muscles.



Its *Branches* may be arranged into three groups, *ascending*, *descending superficial*, and *descending deep*.

<i>Ascending</i>	{	Superficialis colli, Auricularis magnus, Occipitalis minor.						
<i>Descending</i>	{	<table style="border-collapse: collapse; margin-left: 20px;"> <tr> <td style="padding-right: 10px;"><i>Superficial</i></td> <td style="font-size: 2em; padding-right: 10px;">{</td> <td style="vertical-align: middle;">Acromiales, Claviculares.</td> </tr> <tr> <td style="padding-right: 10px;"><i>Deep</i></td> <td style="font-size: 2em; padding-right: 10px;">{</td> <td style="vertical-align: middle;">Communicans noni, Phrenic, Muscular.</td> </tr> </table>	<i>Superficial</i>	{	Acromiales, Claviculares.	<i>Deep</i>	{	Communicans noni, Phrenic, Muscular.
<i>Superficial</i>	{	Acromiales, Claviculares.						
<i>Deep</i>	{	Communicans noni, Phrenic, Muscular.						

The *Superficialis colli* (*fig.* 14. 11.) crosses the sterno-mastoid muscle obliquely, and divides into two branches; *one* is distributed to the integument on the side of the neck, the *other* ascends to the submaxillary region, and forms a plexus with the cervical branches of the facial.

The *Auricularis magnus* (*fig.* 14. 13.), the largest of the three, curves around the posterior border of the sterno-mastoid, and ascends by the side of the jugular vein to the external ear, supplying that organ and the integument over the parotid gland and side of the face. It communicates in the parotid gland with the facial nerve.

The *Occipitalis minor* (*fig.* 14. 14.) ascends along the posterior border of the sterno-mastoid muscle, and is distributed to the integument on the posterior part of the head.

The *Claviculares* (*fig.* 14. 15.) and *acromiales* are several large branches which descend over the clavicle, and are distributed to the integument of the chest and shoulder.

The *Communicans noni* is a long branch formed by filaments from the second and third cervical nerve: it descends and forms a loop with the descendens noni over the sheath of the carotid vessels.

The *Phrenic nerve* is formed by filaments from the third, fourth, and fifth cervical nerves, receiving also a branch from the sympathetic. It descends to the root of the neck, resting upon the scalenus anticus muscle, then crosses the first portion of the subclavian artery, and enters the chest between it and the subclavian vein. Within the chest it passes through the middle mediastinum,

between the pleura and pericardium to the diaphragm to which it is distributed, and communicates in the abdomen with the phrenic and solar plexus, particularly on the left side. The left phrenic nerve is rather longer than the right, from the inclination of the heart to the left side.

POSTERIOR CERVICAL PLEXUS.—The posterior branches of the first, second, and third cervical nerves, send branches of communication between each other, which form a small plexus beneath the complexus muscle. All the branches of the *posterior cervical plexus* are distributed to the muscles on the back part of the neck, with the exception of a large ascending branch of the second cervical nerve, the *occipitalis major*. This nerve pierces the complexus, and ascends with the occipital artery, to be distributed to the integument on the posterior part of the head. It supplies no muscles.

#### THE ORBIT.

The student should now direct his attention to the anatomy of the orbit, and of the fifth pair of nerves.

To open the orbit (the calvarium and brain having been removed) the frontal bone must be sawn through at the inner extremity of the orbital ridge; and externally, at its outer extremity. The roof of the orbit may then be comminuted with the hammer; a process easily performed, on account of the thinness of the orbital plate of the frontal bone and lesser wing of the sphenoid. The superciliary portion of the orbit may now be driven forwards by a smart blow, and the broken fragments of the roof of the orbit removed. The periosteum will then be exposed unbroken and undisturbed.

Remove the periosteum from the whole of the upper surface of the exposed orbit, and the muscles, vessels, and nerves may then be examined.

The contents of the orbit are, 1st. The globe of the eye appended to the extremity of the optic nerve. 2d. The six muscles which move the eyeball, four recti and two obliqui, and the elevator muscle of the upper eyelid. 3d. The ophthalmic artery, with its numerous branches. 4th. The ophthalmic vein with its tributaries. 5th. The nerves, which consist of three branches of the ophthalmic—frontal, lachrymal, and nasal; the third, fourth, and sixth, to the muscles and the ciliary ganglion with its branches. 6th. The lachrymal gland.

We shall pursue the plan of the examination of the orbit, that we have heretofore followed in the examination of the neck. Studying the muscles and the more prominent relations of the various structures on the one side, and the vessels and nerves on the opposite.

In the middle line is the levator palpebræ muscle, and resting upon it the frontal nerve, with its accompanying artery, the supra-orbital. To the inner side is the obliquus superior, and running along its border the fourth nerve posteriorly, and the infra-trochlear branch in front. To the outer side is the upper border of the external rectus supporting the lachrymal artery and nerve, and in front the lachrymal gland.

If now the levator palpebræ muscle, and with it the frontal nerve and artery be divided through the middle and turned aside, the superior rectus will be seen occupying the middle place, and if the obliquus superior be also divided and its ends thrown aside, the upper margin of the internal rectus will occupy the inner side supporting the infra-trochlear nerve.

Next divide the superior rectus through the middle, and draw its ends asunder, in doing which some branches of the third nerve may be seen entering its under surface, and a third plane will be brought into view. This requires to be freed of a large quantity of fat, before the structures situated in it can be fully seen. The student must work cautiously and unweariedly, until he has removed every particle of this fat, which however is not difficult to do from its being contained in areolæ of loose cellular tissue.

In the middle line he will now perceive the optic nerve, crossed from without inwards by the ophthalmic artery and nasal nerve, and having to its outer side the ascending branch of the third nerve, the ciliary ganglion with its branches, the ciliary arteries, and a little more externally, in contact with the external rectus muscle, the sixth nerve.

Next divide the optic nerve through its middle, and draw it forwards, when a layer will be observed, which is formed by the inferior rectus muscle supporting the long branch of the third nerve in the middle line; and in front, the inferior oblique muscle connected with the globe of the eye.

A tabular arrangement of these structures will probably enable the student to learn their respective relations with more facility. The plan represents the right orbit.



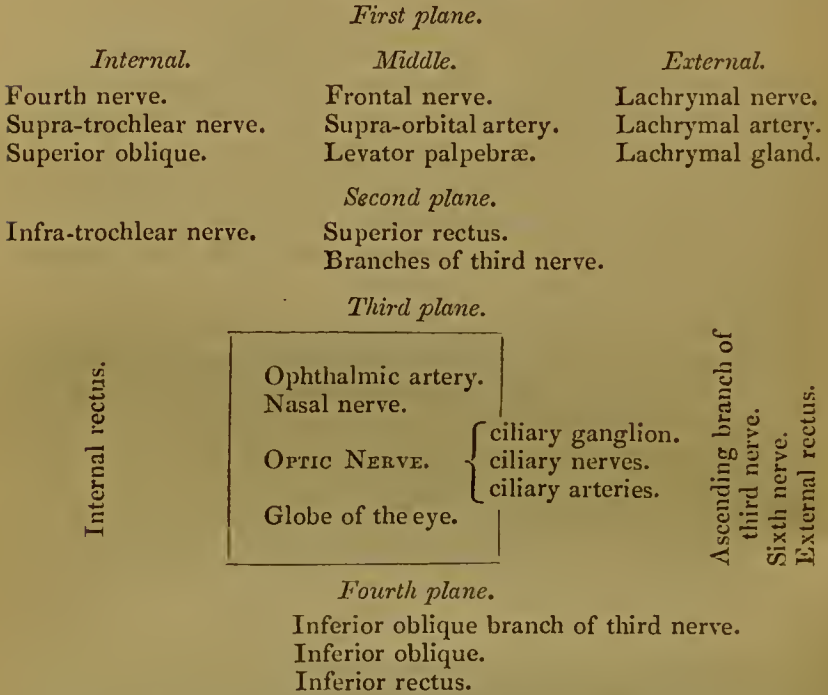

The student should now commence the examination of the muscles of the orbit; and, in order to render them tense and more easy of dissection, he should inject the globe of the eye with tallow or wax. This is easily done by pushing a probe through the optic nerve into the globe of the eye, in order to break down the cribriform plate of the sclerotic coat, and then inserting an injecting pipe.

The *Muscles of the orbit* are seven:—

- Levator palpebræ,
- Superior rectus,
- Inferior rectus,
- External rectus,
- Internal rectus,
- Superior oblique,
- Inferior oblique.

The *Levator palpebræ* arises from the common tendon. This tendon is common to all the muscles of the orbit, with the exception of the inferior oblique, and is attached



to the bones immediately around the optic foramen. The muscle is *inserted* into the tarsal cartilage of the upper eyelid.

The *Superior rectus* arises from the common tendon, and is *inserted* into the upper surface of the globe of the eye.

The *Internal rectus* arises from the common tendon, and is *inserted* into the outer surface of the globe of the eye.

The *External rectus* arises by two heads, one from the common tendon, the other from the edge of the greater ala of the sphenoid bone. It is *inserted* into the outer surface of the globe of the eye.

The *Inferior rectus* arises from the common tendon, and is *inserted* into the under surface of the globe of the eye.

The *Obliquus superior* arises from the common tendon, and runs forwards to the pulley beneath the internal angular process of the frontal bone. Its tendon is thence reflected to its *insertion* upon the posterior and external surface of the globe of the eye, beneath the superior rectus.

The *Inferior oblique* arises from the nasal process of the superior maxillary bone, and passes outwards beneath the inferior rectus and eyeball, to be *inserted* into its posterior and external surface beneath the external rectus.

**ACTIONS.**—The levator palpebræ raises the upper eyelid. The four recti, acting singly, pull the eyeball in the four directions of upwards, downwards, inwards, and outwards. Acting by pairs, they carry the eyeball in the diagonal of these directions, viz. upwards and inwards, upwards and outwards, downwards and inwards, or downwards and outwards. Acting all together, they retract the globe within the orbit, as occurs in cholera. The superior oblique muscle, acting alone, rotates the globe inwards and forwards, and carries the pupil outwards and downwards to the lower and outer angle of the orbit. The inferior oblique, acting alone, rotates the globe outwards and upwards, and carries the pupil outwards and upwards to the upper and outer angle of the eye. Both muscles acting together, draw the eyeball forwards, and

give the pupil that slight degree of eversion which enables it to receive the largest field of view.

The opposite orbit should now be opened in the way already directed, with a view to study the distribution of the nerves and vessels.

### *Nerves of the Orbit.*

The student should remove with a chisel as much of the outer wall of the orbit as possible, and break away the anterior clinoid process. Then let him remove the thin layer of dura mater that forms the outer boundary of the cavernous sinus. He will thus expose the four nerves passing by the side of the "sella turcica" to enter the orbit through the sphenoidal fissure. These should be separately and carefully traced through their course: they are the

- Third or motor oculi (*fig.* 21. 3.),
- Fourth or patheticus, 4.,
- Ophthalmic or first division of the fifth, 13.,
- Sixth or abducens, 6.

They are placed in the above order from above downwards, at their *entrance* into the cavernous sinus; but the ophthalmic nerve soon divides into its three branches, *frontal*, *lachrymal*, and *nasal*, and the relative situation of the others is also changed with regard to each other. At the sphenoidal fissure, the six nerves are disposed in two sets, a *superior* consisting of

- Fourth (*fig.* 21. 4.),
- Frontal, 16.,
- Lachrymal, 17.,

which enter the orbit above the origin of the levator palpebræ muscle; and an *inferior set*, the

- Nasal (*fig.* 21. 18.),
- Third, 3.,
- Sixth, 6.,



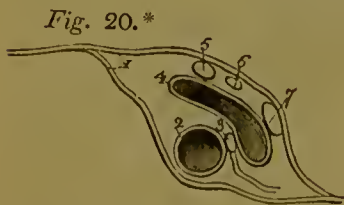

which enter the orbit between the two heads of the external rectus muscle.

While passing by the side of the sella turcica, the third (*fig.* 20. 5.), fourth, 6., and ophthalmic-

\* *Fig.* 20. A transverse section of the cavernous sinus of the right side. No. 1. The dura mater, splitting to enclose the vessels and nerves.

mic, 7., nerves, are situated in the outer wall of the sinus, 4.; the sixth, 3., and internal carotid artery, 2., being placed in the inner wall.

The OPTHALMIC NERVE (*fig. 21. 13. fig. 22. 2.*) arises

*Fig. 21.\**



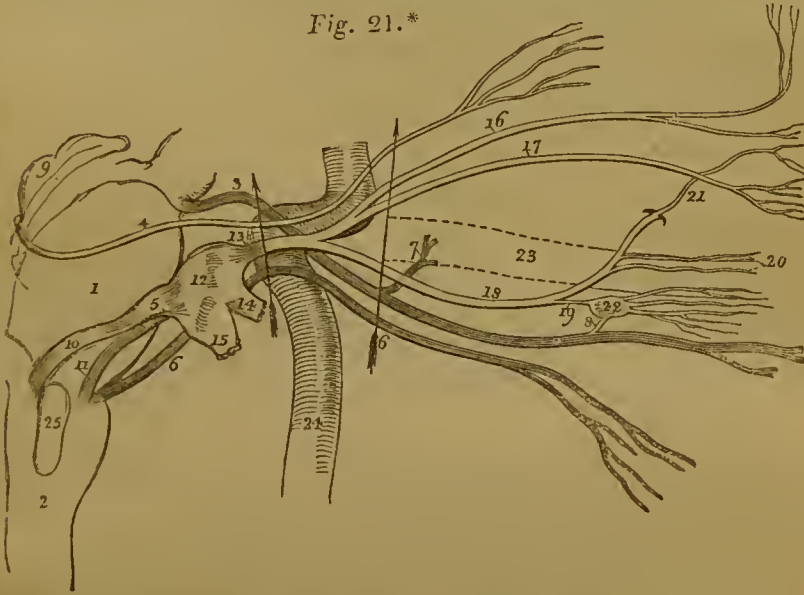

2. The internal carotid artery. 3. The sixth nerve, receiving a branch from the sympathetic. 4. The cavernous sinus. 5. The third nerve. 6. The fourth nerve. 7. The ophthalmic division of the fifth nerve.

*Fig. 21.* The origin, course, and distribution of the nerves of the orbit. The pons Varolii and medulla oblongata are in outline, and the horizontal portion of the carotid artery marks the situation of the cavernous sinus.

No. 1. The pons Varolii. 2. The medulla oblongata. 3. The third nerve, arising from the crus cerebri. 7. Its ascending branch. 8. Its communication with the ciliary ganglion. 4. The fourth nerve, arising from the valve of Vieussens, immediately below the corpora quadrigemina, 9. 5. The fifth nerve, arising by two roots. 10. The posterior root from the corpus restiforme. 11. The anterior root from the corpus pyramidale. 12. The Casserian ganglion. 13. Its ophthalmic division. 14. Its superior maxillary division. 15. Its inferior maxillary division. 16. The frontal branch of the ophthalmic nerve. 17. The lacrimal branch. 18. The nasal. 19. Its communication with the ciliary ganglion. 20. Its ciliary branches. 21. The infra-trochlear branch, given off just as the nerve enters the anterior ethmoidal foramen. 6. 6. The sixth nerve, arising from the corpus pyramidale. 22. The ciliary ganglion, giving off ciliary nerves. 23. The outline of the optic nerve. 24. The internal

from the Casserian ganglion, beneath the dura mater, and passes forwards through the outer wall of the cavernous sinus, lying externally to the other nerves, and divides into its three branches. Previously to its division, it gives off a small *recurrent nerve* \*, that passes backwards between the two layers of tentorium, as far as the lateral sinus.

The *Branches* of the ophthalmic nerve are, the

Frontal,  
Lachrymal,  
Nasal.

The *Frontal* nerve (*fig.* 21. 16.) mounts above the levator palpebræ, and runs forwards, resting upon that muscle to the supra-orbital foramen, through which it escapes upon the forehead, and supplies the integument of that region.

It gives off one small branch, the *supra-trochlear* (*fig.* 22. 4.), which passes inwards above the pulley of the superior oblique muscle, and is distributed to the integument at the inner angle of the eye and root of the nose.

The *Lachrymal* nerve † (*fig.* 21. 17.) is the smallest of

carotid artery. 25. The corpus olivare. The arrow at 3. marks the relative situation of the four nerves of the orbit, as they enter the cavernous sinus. The third is the highest, then the fourth, next the ophthalmic division of the fifth, and then the sixth. The arrow at 6. marks the relation of the six nerves as they enter the sphenoidal fissure; — the three superior, fourth, frontal, and lachrymal enter the orbit above the origin of the levator palpebræ; — the three inferior, nasal, third, and sixth, pass between the two heads of the external rectus.

\* This recurrent nerve to the dura mater is sometimes a branch of the fourth nerve, of which distribution the author has a preparation now before him. Arnold of Heidelberg, an authority of great weight, assigns it solely to the ophthalmic, and has displayed its distribution in a beautifully dissected preparation which the author has also attentively examined. It was from this preparation that his beautiful plate was drawn.

† Mr. Swan, in his dissections of the nerves, has found the *lachrymal nerve* to be formed by a branch from the ophthalmic and one from the fourth nerve; and he describes this mode of formation as its normal origin. We have sometimes seen the lachrymal nerve arising in this manner, but more frequently proceeding directly from the ophthalmic, without any communication with the fourth nerve.



the three. It inclines slightly outwards to the upper border of the external rectus muscle, along which it runs to the lachrymal gland and upper eyelid, to which it is distributed. A small branch pierces the malar bone, and communicates with the facial nerve.

The *Nasal nerve* (*fig. 21. 18.*) passes forwards between the two heads of the external rectus muscle, crosses the optic nerve in company with the ophthalmic artery, and enters the anterior ethmoidal foramen (*fig. 22. 8.*) immediately above the internal rectus. It then traverses the upper part of the ethmoid bone to the cribriform plate, and passes downwards through the most anterior of its foramina into the nose, where it divides into two branches, *one* supplying the mucous membrane, near the anterior openings of the nares; the *other*, passing out between the fibro-cartilages, is distributed on the integument at the extremity of the nose.

*BRANCHES.* — Within the orbit it gives off three branches.

A *ganglionic* branch (*fig. 22. 7.*) (given or received) from the superior angle of the ciliary ganglion.

One or two *ciliary* filaments (*fig. 21. 20.*) which leave the nerve as it crosses the optic nerve. They pierce the sclerotic, and pass between that tunic and the choroid to the iris.

The *Infra-trochlear* (*fig. 22. 9.*) is given off just as the nerve is about to enter the anterior ethmoidal foramen. It passes along the superior border of the internal rectus to the inner angle of the eye, where it is distributed.

The **FOURTH NERVE** (*fig. 21. 4.*) (*patheticus*), the smallest of the cerebral nerves, arises from the valve of Vieussens, and enters the cavernous sinus through a canal in the tentorium, close to the opening which transmits the fifth nerve. It is at first placed below the third nerve, but ascends above it as it passes forwards and crosses the levator palpebræ to be distributed on the orbital surface of the superior oblique muscle.

The **THIRD NERVE** (*fig. 21. 3.*) (*motor oculi*) arises from the crus cerebri, and enters the cavernous sinus by an opening in the dura mater, close to the posterior clinoid process. It then descends to the space between the two heads of the external rectus, and, entering the orbit, divides into

two branches, a superior and an inferior branch: it also communicates with the ciliary ganglion by means of a short trunk.

The *Superior branch*, 7., mounts above the optic nerve to supply the superior rectus, levator palpebræ, and internal rectus.

The *Inferior branch* runs forwards upon the inferior rectus muscle, and is distributed to it and the inferior oblique.

The *Ganglionic branch*, 8., short and thick, passes to the inferior angle of the ciliary ganglion.

The SIXTH NERVE (*fig. 21. 6.*) (abducens) arises from the upper part of the corpus pyramidale. It pierces the dura mater on the basilar process of the sphenoid bone, and enters the cavernous sinus behind the ophthalmic nerve, by which it is concealed in its whole course. Passing between the two heads of the external rectus muscle, it soon enters its substance, and is distributed to that muscle. It is the only nerve situated in the inner wall of the cavernous sinus.

*BRANCHES.* — The two ascending branches of the carotid plexus pass upwards by the side of the internal carotid artery, and communicate with this nerve in the cavernous sinus. See page 203.

The CILIARY GANGLION (*fig. 21. 22.*) (lenticular) is a small square-shaped ganglion, situated close to the outer side of the optic nerve. It receives branches at its two posterior angles, from the nasal branch of the ophthalmic and inferior branch of the third nerve.

*BRANCHES.* — From its anterior border it gives off eight or nine filaments, which arrange themselves into two sets: a *superior* set pierce the sclerotic slightly above the entrance of the optic nerve, and an *inferior* set below it. A posterior filament is described by Arnold as passing backwards from the ganglion to the cavernous sinus, and following the course of the carotid artery to its plexus.

#### *Vessels of the Orbit.*

The OPHTHALMIC ARTERY is a branch of the internal carotid: it enters the orbit through the foramen opticum, immediately to the outer side of the optic nerve. It

then crosses the optic nerve, and runs along the inner wall of the orbit to the inner angle of the eye, where it divides into two branches, the frontal and nasal: the latter inosculates very freely with the *angular artery*.

*BRANCHES.* — Its branches may be arranged into three groups; — 1st, those distributed to the circumference of the orbit; 2d. Muscular branches; 3d. Branches supplying the globe of the eye.

- 1st. Lachrymal,  
Supra-orbital,  
Posterior ethmoidal,  
Anterior ethmoidal,  
Palpebral,  
Frontal,  
Nasal.
- 2d. Muscular — anterior ciliary.
- 3d. Ciliary,  
Centralis retinae.

The *Lachrymal* is the first branch of the ophthalmic artery, and is usually given off before that artery enters the optic foramen. It follows the course of the lachrymal nerve, along the upper border of the external rectus muscle, and is distributed to the lachrymal gland and upper eyelid.

The *Supra-orbital* artery follows the course of the frontal nerve, resting on the levator palpebrae muscle: it passes through the supra-orbital foramen, and is distributed to the muscles and integument of the forehead.

The *Ethmoidal* arteries, *posterior* and *anterior*, pass through the ethmoidal foramina, and are distributed to the ethmoidal cells and nasal fossae.

The *Palpebral* arteries, superior and inferior, encircle the eyelids to which they are distributed.

The *Frontal* artery, one of the terminal branches of the ophthalmic, emerges from the orbit at its inner angle, and is distributed upon the middle of the forehead.

The *Nasal* artery, the other terminal branch of the ophthalmic, distributes a branch to the ridge of the nose, and inosculates with the *angular artery*.

The *Muscular branches*, usually two in number, *supe-*

*rior* and *inferior*, supply the muscles of the orbit; and upon the anterior aspect of the globe of the eye give off the *anterior ciliary* arteries, which pierce the sclerotic near its margin of connection with the cornea, and supply the iris. It is the congestion of these vessels that gives rise to the vascular zone around the cornea in iritis.

The *Ciliary arteries* are divided, according to their extent, into short, long, and anterior.

The *Short ciliary*, very numerous, pierce the sclerotic around the entrance of the optic nerve, and supply the choroid coat and ciliary processes. The *long ciliary*, two in number, pierce the sclerotic upon opposite sides of the globe of the eye, and pass forwards between it and the choroid to the iris to which they are distributed. The *anterior* have been described.

The *Centralis retinae* artery pierces the optic nerve, and passes forwards in the centre of its cylinder to the retina, where it divides into branches, which form the inner layer of that membrane. It supplies the retinae, hyaloid membrane, and capsule of the lens, by means of a branch sent forwards through the centre of the vitreous humour.

The OPTHALMIC VEIN collects the venous blood from all parts of the orbit, and forms a large trunk, which crosses the optic nerve with the ophthalmic artery, and passes between the two heads of the external rectus, to open into the cavernous sinus.

#### FIFTH PAIR OF NERVES.

The student should now proceed to the dissection of the fifth pair of nerves. For this purpose the contents of the orbit should be entirely removed, and its external wall sawn through nearly to a level with its floor. Then reflect the dura mater from the anterior surface of the petrous bone, so as to expose the Casserian\* ganglion and its three divisions.

The *Fifth nerve* (trigeminus, trifacial) arises by two roots, *one* from the corpus pyramidale (*fig.* 21. 11.); the *other*, 10., from the corpus restiforme. The nerve pierces

\* Julius Casserius was appointed to fill the Anatomical Chair in Padua, in 1609. He died in 1627.



the dura mater at the insertion of the tentorium into the extremity of the petrous bone, and forms the large ganglion of a semilunar form called *Casserian* (*fig. 21. 12., fig. 22. 1.*). The ganglion immediately divides into the three large nerves, the ophthalmic, superior maxillary, and inferior maxillary.

The *Ophthalmic* has just been described with the contents of the orbit. We must now examine the maxillary nerves.

The SUPERIOR MAXILLARY NERVE (*fig. 22. 10.*) passes forwards to the foramen rotundum, crosses the sphenomaxillary fossa, and enters the canal in the floor of the orbit, along which it runs to the infra-orbital foramen. Emerging on the face, beneath the levator labii superioris muscle, it divides into a lash of branches, 16., which are distributed to the muscles and integument of the cheek, and form a plexus with the facial nerve.

*Branches : —*

*In the sphenomaxillary fossa.*

Two from Meckel's ganglion, <i>fig. 22. 12.</i>			
Orbital	-	-	11.
Posterior dental	-	-	13.

*In the infra-orbital canal.*

Middle dental	-	-	14.
Anterior dental	-	-	15.

*On the face.*

Muscular	}	-	-	16.
Cutaneous				

The *Two branches* (*fig. 22. 12.*) from Meckel's ganglion descend from that body to join the nerve, as it crosses the sphenomaxillary fossa.

The *Orbital* branch (*fig. 22. 11.*) enters the orbit through the sphenomaxillary fissure, and divides into two branches; *lachrymal*, which ascends along the outer wall of the orbit to the lachrymal gland, and communicates with the lachrymal nerve; *temporo-malar*, which passes forwards and divides into two branches, one piercing the malar bone, and distributed to the integument of the cheek;

the other escaping through the outer wall of the orbit, to supply the temporal muscle.

The *Posterior dental* branches (*fig. 22. 13.*) pass through small foramina, in the posterior surface of the superior maxillary bone, and supply the posterior teeth.

The *Middle* and *Anterior dental* branches (*fig. 22. 14. 15.*) descend to the teeth, the former beneath the lining membrane of the antrum, the latter through distinct canals in the walls of the bone.

The INFERIOR MAXILLARY NERVE (*fig. 22. 17.*) is the largest of the three divisions of the Casserian ganglion, and is augmented in size by the anterior root of the fifth, which passes behind the ganglion, and unites with the inferior maxillary, previously to its exit from the foramen ovale. By turning up the ganglion, this portion of the nerve may be easily seen, as a white rounded cord, altogether different in appearance and structure from the ganglion, against which it lies.



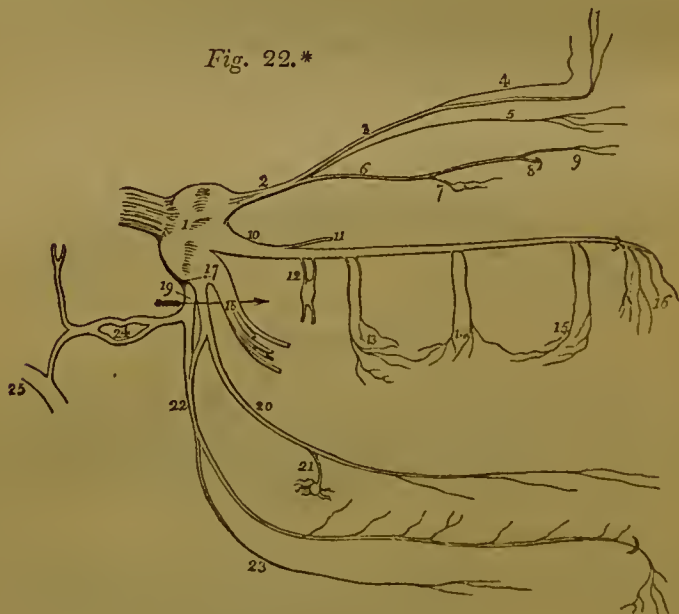

\* *Fig. 22.* The branches of the fifth nerve.

No. 1. The Casserian ganglion. 2. The ophthalmic nerve. 3. The frontal nerve. 4. Its supra-trochlear branch. 5. The lacrimal nerve. 6. The nasal nerve. 7. Its branch of communication with the ciliary ganglion. 8. The passage of the nerve through the ante-

Escaping at the foramen ovale the nerve divides into two portions, an external, 18., into which is traced the whole of the anterior root of the fifth, and an internal, 19.; the two portions being separated from each other by the external pterygoid muscle.

The *External* division, 18., obtaining the whole of the motor function of the fifth, by means of its anterior root, immediately divides into five branches, which are distributed to the muscles of the temporo-maxillary region: these are, —

*Masseteric*, which crosses the sigmoid notch with the masseteric artery to the masseter muscle.

*Temporal*, two branches passing between the upper border of the external pterygoid muscle and the temporal bone to the temporal muscle.

*Buccal*, a large branch which pierces the fibres of the external pterygoid, to reach the buccinator muscle.

*External pterygoid*, to the external pterygoid muscle.

*Internal pterygoid*, to the internal pterygoid muscle.

To see the branches of the internal division requires a little additional dissection. The external wall of the orbit having been already removed to trace the superior maxillary nerve, the student should make a section through the great ala of the sphenoid bone to near the foramen rotundum. Another incision should be carried parallel with the margin of the petrous bone to near the foramen ovale, and the intervening portion of bone broken away with the hammer. The chisel and hammer will complete the removal of the remaining bone, if the nerve be not already exposed as it is passing through the foramen ovale. The external pterygoid muscle, which has hitherto protected the nerves from the saw and hammer, is then to be re-

---

rior ethmoidal foramen. 9. The infra-trochlear nerve. 10. The superior maxillary nerve. 11. Its orbital branch. 12. The branches of communication with Meckel's ganglion. 13. The posterior dental branches. 14. Middle dental branches. 15. The anterior dental branches. 16. The infra-orbital branches. 17. The inferior maxillary nerve. 18. Its external or muscular division. 19. The internal division of the inferior maxillary nerve. The arrow marks the separation of these two divisions of the nerve by the external pterygoid muscle. 20. The gustatory nerve. 21. The branch of communication with the submaxillary ganglion. 22. The inferior dental nerve, rising by two roots. 23. Its mylo-hyoidean branch. 24. The auricular nerve. 25. Its branch of communication with the facial nerve.

moved, and the nerves, as they lie upon the internal pterygoid, cleared of fat and cellular tissue.

The *Internal division* (*fig. 22. 19.*) of the inferior maxillary nerve divides into three large branches: —

Gustatory,  
Inferior dental,  
Auricular.

The GUSTATORY NERVE (*fig. 22. 20.*) descends between the two pterygoid muscles to the side of the tongue, where it becomes flattened, and divides into numerous filaments, which are distributed to the papillæ and mucous membrane.

*RELATIONS.* — It lies at first between the two pterygoid muscles, next between the internal pterygoid and ramus of the jaw, then between the stylo-glossus muscle and submaxillary gland; lastly, it runs along the side of the tongue, resting upon the hyo-glossus muscle, and covered in by the mylo-hyoideus and mucous membrane.

*BRANCHES.* — While between the pterygoid muscles, it receives the chorda tympani, which joins it at an acute angle. At the submaxillary gland, the chorda tympani, 21., quits the nerve to enter the submaxillary ganglion. While resting on the hyo-glossus muscle, it sends filaments of communication (*fig. 15. \**) to the lingual nerve, which is also situated upon this muscle.

The INFERIOR DENTAL NERVE (*fig. 22. 22.*) arises from the inferior maxillary by two nervous cords, between which passes the arteria meningea media. It descends to the dental foramen with the inferior dental artery, between the internal lateral ligament and the ramus of the lower jaw. It then runs along the canal in the inferior maxillary bone, distributing branches to the teeth, and emerges upon the chin at the mental foramen, where it communicates with branches of the facial nerve, and is distributed to the integument.

It gives off but one branch, the *mylo-hyoidean*, 23., which leaves the nerve just as it is about to enter the dental foramen. This branch pierces the insertion of the internal lateral ligament, and descends along a groove in the bone to the external surface of the mylo-hyoid muscle, to which it is distributed.



The AURICULAR NERVE (*fig. 22. 24.*) passes directly backwards behind the articulation of the lower jaw, against which it rests. In this situation it divides into two branches, which reunite, and form a kind of plexus. From the plexus two branches are given off — *one, 25.*, to communicate with the facial nerve in the parotid gland. The *other, or temporal branch*, ascends upon the root of the zigoma in front of the external ear, and is distributed to the pinna, the meatus, and the integument of the temple. It is pressure upon this nerve, which produces the agony of pain in abscess in the meatus.

CRANIAL GANGLIA OF THE SYMPATHETIC.

Six sympathetic ganglia are described as existing in the head: they are, the

- Ganglion of Ribes,
- Ciliary ganglion,
- Spheno-palatine, or Meckel's,
- Naso-palatine, or Cloquet's,
- Otic, or Arnold's,
- Submaxillary ganglion.

The *Ganglion of Ribes* is a small ganglion of communication between the sympathetic filaments of the anterior cerebral arteries. It is situated on the anterior communicating artery.

The remaining five ganglia are situated in relation with the fifth nerve and its branches. Thus,

The *Ciliary ganglion* communicates with the nasal branch of the ophthalmic nerve.

The *Spheno-palatine* is the sympathetic ganglion of the superior maxillary nerve.

The *Naso-palatine* ganglion (if it exist) is a dependence on the spheno-palatine.

The *Otic ganglion* is situated on the internal pterygoid nerve, in relation with the motor root of the inferior maxillary nerve.

The *Submaxillary ganglion* communicates with the gustatory nerve.

We shall describe them here \*, in the order in which

\* A more minute description of these ganglia, with an engraving, will be found in the Chapter "On the Sympathetic Nerve."

they are best dissected; the ganglion of Ribes belongs to the consideration of the brain; and the ciliary has been already noticed, page 214.

**OTIC GANGLION.** — A small ganglion discovered by Arnold of Heidelberg, is situated in contact with the internal surface of the inferior maxillary nerve, near to the foramen ovale. A good demonstration of this ganglion requires a fresh subject and an especial dissection. In an ordinary dissection it will be best seen by dividing the inferior maxillary nerve at the foramen ovale, and drawing it outwards with hooks. The student should then dissect its inner surface carefully, under a strong light, and he will perceive a small ash-coloured body upon the course of the internal pterygoid nerve. Its filaments are too small to be seen in this dissection; they communicate with the motor root of the inferior maxillary, the auricular, tympanic, facial, and sympathetic nerves, and two are distributed to the two muscles, tensor tympani and tensor palati.

The spheno-palatine ganglion should next be examined: for this purpose the root of the pterygoid process must be broken away with the chisel. A glance at the base of the skull will show the student how far this incision should be carried. The two descending branches from the superior maxillary nerve are the proper guides to the ganglion.

The **SPHENO-PALATINE** ganglion (Meckel's) is the largest of the cranial ganglia, and is situated in the pterygo-maxillary fossa. It gives off branches in four different directions.

*Upwards*, two branches to communicate with the superior maxillary nerve.

*Downwards*, the posterior palatine nerves.

*Inwards*, spheno-palatine or nasal branches.

*Backwards*, the Vidian nerve.

The *Posterior palatine* nerves, three in number, descend through the palatine canal to the posterior palatine foramina, distributing branches to the mucous membrane of the nose, Eustachian tube, and palate.

The *Nasal branches* pass into the nose through the spheno-palatine foramen, supplying the mucous membrane, covering the turbinate bones and septum. One of the latter, longer than the rest (*naso-palatine branch*),

descends by the side of the septum to the naso-palatine canal, where it communicates with the naso-palatine ganglion.

The *Vidian*\* nerve passes directly backwards through the pterygoid canal, and divides into two branches, *carotid* and *petrosal*.

The *Carotid branch* enters the carotid canal, and communicates with the carotid plexus (page 203.).

The *Petrosal branch* enters the skull through the foramen lacerum basis cranii, and passes backwards beneath the Casserian ganglion to the hiatus Fallopii, on the anterior aspect of the petrous bone, where it unites with the facial just as that nerve is forming its angular bend. Near to the stylo-mastoid foramen, it is reflected backwards from the facial nerve, and crosses the tympanum in a curved direction between the handle of the malleus and long process of the incus, and assumes the name of *chorda tympani*. Escaping from the tympanum through the fissura Glaseri, it descends to the gustatory nerve, which it joins at an acute angle; and at the submaxillary gland it quits that nerve to enter the submaxillary ganglion.

The SUBMAXILLARY GANGLION is situated in the submaxillary gland, close to the gustatory nerve, to which it is connected by the nerve above described, and by several smaller branches. It sends off a number of filaments, which are distributed upon the ducts of the submaxillary gland.

The NASO-PALATINE GANGLION (Cloquet's) is described by Cloquet as occupying the naso-palatine canal, giving branches, *anterior palatine* to the palate, and communicating with Meckel's ganglion by means of the *naso-palatine* nerve.

Its existence is denied by Arnold, who has shown the naso-palatine passing as a distinct nervous filament through the naso-palatine canal to the papilla on the palate behind the incisor teeth. Cruveilhier, also, has been unable to

\* Vidus Vidius, Professor of Anatomy in the College of France, in 1542, and in Pisa, in 1547. He was the predecessor of Sylvius in the College of France. His "Anatomia Corporis Humani" was published, in 1611, at Venice, after his death.

find this ganglion. The sympathetic system will be found described as a whole in Chapter XI.

### PHARYNX.

The student should now proceed to examine the remainder of the muscles of the neck, together with the anatomy of the pharynx and larynx. For this purpose the following preparation must be made. The trachea and œsophagus are to be cut through at the lower part of the neck, and drawn upwards by dividing the loose cellular tissue which connects the pharynx to the vertebral column. The saw is then to be applied behind the styloid processes, and the base of the skull sawn through. The vessels and loose structures should be removed from the preparation, and the pharynx stuffed with tow or wool for the purpose of distending it, and rendering the muscles more easy of dissection.

The *Pharynx* is a musculo-membranous sac, situated upon the vertebral column, and extending from the base of the skull to a point parallel with the cricoid cartilage, where it becomes constricted to form the œsophagus.

The *Muscles* of the pharynx are, the

Constrictor inferior,  
Constrictor medius,  
Constrictor superior,  
Stylo-pharyngeus,  
Palato-pharyngeus.

The *Constrictor inferior* arises from the two upper rings of the trachea, from the cricoid, and the side of the thyroid cartilage. It is *inserted* into the tendinous *raphé* overlapping the middle constrictor. This muscle must be removed before the next can be examined.

In dissecting the surface of the next muscle, the pharyngeal plexus will require to be removed.

The *Constrictor medius* arises from the great cornu of the os hyoides, from the lesser cornu, and from the stylo-hyoidean ligament. It radiates from its origin upon the side of the pharynx, its lower fibres descending and being overlapped by the constrictor inferior, its upper fibres ascending so as to cover in the constrictor superior. It is *inserted* into the *raphé* and basilar process of the occipital bone.

The upper portion of this muscle must be turned down, to bring the whole of the superior constrictor into view; in so doing, the stylo-pharyngeus muscle will be seen passing beneath its upper border.



The *Constrictor superior* arises from the extremity of the molar ridge of the lower jaw, from the pterygo-maxillary ligament, and from the lower half of the internal pterygoid plate. Its fibres curve around the pharynx, to be *inserted* into the *raphé* and basilar process of the occipital bone. It is overlapped by the middle constrictor. The upper part of the pharynx, on each side between the base of the skull and the upper curved border of the superior constrictor, is deficient of muscular fibres, being completed only by the mucous membrane.

The *Stylo-pharyngeus* muscle arises from the inner side and base of the styloid process: it descends between the superior and middle constrictor muscles, and is *inserted* into the posterior border of the thyroid cartilage. This muscle is the guide in dissection to the glosso-pharyngeal nerve, which runs along its lower border, and crosses it opposite the root of the tongue. Lower down it is in relation with the pharyngeal branch of the pneumogastric nerve, which passes to the middle constrictor to form the pharyngeal plexus.

The *Palato-pharyngeus* is described with the muscles of the soft palate. It arises from the soft palate, and is *inserted* into the inner surface of the pharynx.

ACTIONS. — The three constrictor muscles contract upon the morsel of food as soon as it is received by the pharynx, and convey it gradually downwards into the œsophagus. The stylo-pharyngei draw the pharynx upwards and widen it laterally. The palato-pharyngei also draw it upwards, and narrow the opening of the fauces.

#### *Interior of the Pharynx.*

After examining the exterior of the pharynx with its muscles, it should be laid open in order to examine the interior. For this purpose, an incision should be made along the middle line posteriorly, and the sides drawn out and pinned aside.

There are *seven openings* in the pharynx: —

- Posterior nares, two,
- Eustachian tubes, two,
- Mouth,
- Larynx,
- Œsophagus.

The *Posterior nares* (*fig. 23. 3. 3.*) are the two large openings at the upper and front part of the pharynx. On either side is the irregular depression in the mucous membrane, marking the entrance of the *Eustachian tube*, 4. Beneath the posterior nares is the large opening into the *mouth*, 7., and beneath it the opening of the larynx, 8. The *oesophageal* opening, 10., is the lower constricted portion of the pharynx.

The opening into the mouth is partly concealed by a movable curtain, which is called soft palate, or *velum pendulum palati*: the opening itself is named *fauces*.

**SOFT PALATE** (*fig. 23. 5.*).— Hanging from the middle of the soft palate, is a rounded process, the *uvula*. From the uvula, on each side, the soft palate forms an arch,



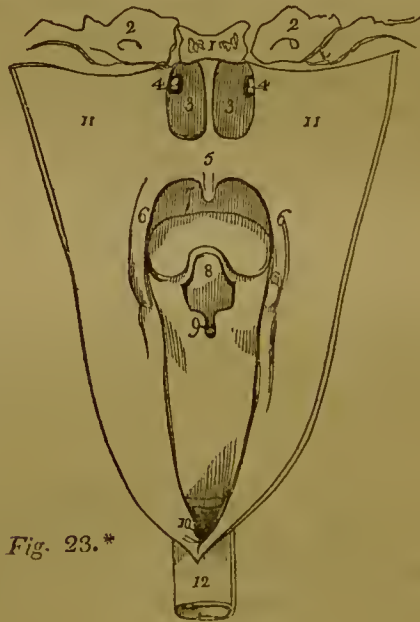

*Fig. 23.\**

\* *Fig. 23.* The openings into the pharynx.

No. 1. The basilar process of the occipital bone. 2. 2. The petrous portion of the temporal bone. 3. 3. The posterior nares, separated by the vomer. 4. 4. The openings of the Eustachian tubes. 5. The soft palate. 6. 6. The posterior arches of the soft palate. 7. The opening from the mouth. 8. The epiglottis. 9. The opening into the larynx. 10. The opening into the oesophagus. 11. 11. The sides of the pharynx drawn open. 12. The oesophagus.

which is continued into two projecting pillars or half arches that are continuous below with the sides of the base of the tongue and pharynx. Between the projecting pillars is a niche lodging the tonsil.

FAUCES. — The boundaries of the fauces are the soft palate above the tongue below, and on either side these two *pillars of the soft palate*, with the intervening tonsil.

The *Muscles* of the soft palate are

Azygos uvulæ,  
Levator palati,  
Tensor palati,  
Palato-glossus,  
Palato-pharyngeus.

If the mucous membrane be carefully raised from off the soft palate, these muscles will be brought distinctly into view.

The *Azygos uvulæ* is not a single muscle, as might be inferred from its name, but a pair of small muscles placed side by side in the middle line of the soft palate. They *arise* from the spine of the palate bone, and are *inserted* into the uvula.

The *Levator palati* *arises* from the extremity of the petrous bone and Eustachian tube, and spreads out in the structure of the soft palate. This muscle must be turned down from its origin on one side, and removed, and the superior constrictor dissected away from its pterygoid origin, to bring the next muscle into view.

The *Tensor palati* (circumflexus) *arises* from the scaphoid fossa at the base of the internal pterygoid plate and from the Eustachian tube, and descends to the hamular process around which it turns, and expands into a tendinous aponeurosis, which is *inserted* into the transverse ridge on the palate plate of the palate bone, and into the *raphé*. The tensor palati is separated from the levator by the Eustachian tube and pterygoid origin of the superior constrictor.

These three muscles are placed in the reverse order of their description from before backwards; the tensor palati being the most anterior, next the levator palati, and then the azygos uvulæ.

The two next muscles are brought into view by raising the mucous membrane from off the pillars of the soft palate at each side.

The *Palato-glossus* (constrictor isthmi faucium) is a small fasciculus of fibres that *arises* in the soft palate, and descends to be *inserted* into the side of the tongue. It is the projection of this small muscle that forms the anterior pillar of the soft palate. It has been named constrictor isthmi faucium from a function it performs in common with the palato-pharyngeus, viz. of constricting the opening of the fauces.

The *Palato-pharyngeus* forms the posterior pillar (*fig.* 23. 6. 6.) of the fauces; it *arises* from the soft palate, and is *inserted* into the muscular structure of the pharynx.

ACTIONS.—The *azygos uvulæ* shortens the uvula. The *levator palati* raises the soft palate, while the *tensor* spreads it out laterally so as to form a septum between the pharynx and posterior nares during deglutition. The *palato-glossus* and *pharyngeus* constrict the opening of the fauces, and press the food from the dorsum of the tongue into the pharynx.

The larynx is described in Chap. VII., on the organs of sense.

### *Prevertebral Region.*

The remaining region of the neck is the prevertebral, which is provided with a group of five muscles. They have been already exposed by the removal of the pharynx; they are the

Rectus anticus major,  
Rectus anticus minor,  
Scalenus anticus,  
Scalenus posticus,  
Longus colli.

The *Rectus anticus major* *arises* from the anterior tubercles of the transverse processes of the third, fourth, fifth, and sixth cervical vertebræ, and is *inserted* into the basilar process of the occipital bone.

The *Rectus anticus minor* *arises* from the anterior border of the atlas, and is *inserted* into the basilar process.



The *Scalenus anticus* appears like a continuation of the *rectus anticus major*; it *arises* from the anterior tubercles of the transverse processes of the third, fourth, fifth, and sixth cervical vertebræ, and is *inserted* into the tubercle upon the first rib.

The phrenic nerve and subclavian vein lie upon the *scalenus anticus*, and the subclavian artery behind it.

The *Scalenus posticus* *arises* from the posterior tubercles of all the cervical vertebræ excepting the first. It is *inserted* by two fleshy slips into the first and second ribs.

The *Longus colli* consists of two portions. The *upper* *arises* from the anterior tubercle of the atlas, and is *inserted* into the transverse processes of the third, fourth, and fifth cervical vertebræ. The *lower* portion *arises* from the bodies of the second, third, and fourth, and transverse processes of the fourth and fifth, and passes down the neck to be *inserted* into the bodies of the three lower cervical and three upper dorsal vertebræ. We should thus arrange these attachments in a tabular form:—

	<i>Origin.</i>	<i>Insertion.</i>
Upper portion.	Atlas - - -	{ 3d, 4th, and 5th transverse processes.
Lower portion.	2d, 3d, and 4th bodies	{ 3 lower cervical vertebræ, bodies.
	4th and 5th transverse processes - -	

In general terms, the muscle is attached to the bodies and transverse processes of the five superior cervical vertebræ above, and to the bodies of the three last cervical and three first dorsal below.

**ACTIONS.**—The *rectus anticus major* and *minor* preserve the equilibrium of the head upon the atlas. The *longus colli* flexes, the anterior part of the vertebral column, and the *scaleni* are inspiratory muscles raising the first and second ribs.

## CHAPTER VI.

## BRAIN AND SPINAL CORD.

To examine the encephalon with its membranes, the upper part of the skull must be removed by sawing through the external table, and breaking the internal table with the chisel and hammer. After the calvarium has been loosened all round, it will require a considerable degree of force to tear the bone away from the dura mater. This adhesion is particularly firm at the sutures, where the dura mater is continuous with a membranous layer interposed between the edges of the bones: in other situations, the connection results from numerous vessels which permeate the inner table of the skull. The adhesion subsisting between the dura mater and bone is greater in the young subject than in the adult.

Upon being torn away, the internal table will present the deeply grooved and ramified channels corresponding with the branches of the *arteria meningea media*. Along the middle line will be seen a groove corresponding with the superior longitudinal sinus, and on either side may be frequently observed some depressed fossæ, corresponding with the Paechionian bodies.

The membranes of the encephalon and spinal cord are the *dura mater*, *arachnoid membrane*, and *pia mater*.

The DURA MATER\* is the firm, bluish, fibrous membrane which is exposed on the removal of the calvarium. It lines the interior of the skull and spinal column, and sends processes inwards for the support and protection of the different parts of the brain. It also sends processes externally, which form sheaths for the nerves as they quit the skull and spinal column. Its external surface is rough and fibrous, and corresponds with the internal table of the skull. The internal surface is smooth, and lined by the thin varnish-like lamella of the arachnoid membrane. The latter is a serous membrane. Hence the dura mater becomes a *fibro-serous* membrane, being composed of its own proper fibrous structure, and the serous layer derived from the arachnoid. There are two other instances of fibro-serous membrane in the body, formed in the same

\* So named from a supposition that it was the source of all the fibrous membranes of the body.

way — the pericardium and tunica albuginea of the testicle.

On either side of the dura mater, the branches of the middle meningeal artery may be seen ramifying; and in the middle line is a depressed groove, formed by the subsidence of the upper wall of the superior longitudinal sinus. If the sinus be opened along its course, it will be found to be a triangular channel, crossed at its lower angle by numerous white bands, called chordæ Willisii \*; granular bodies are also occasionally seen in its interior: these are glandulæ Pacchioni.

The *Glandulæ Pacchioni* † are small, round, whitish granulations, disposed in clusters. They are found in three situations: — 1. On the dura mater, to either side of the superior longitudinal sinus, where they often produce considerable indentations in the inner wall of the skull; 2. In the superior longitudinal sinus; 3. On the under surface of the dura mater, by the side of the sinus, connecting that membrane to the arachnoid and pia mater.

If the student cut through one side of the dura mater, and turn it upwards towards the middle line, he will observe the smooth internal surface of the dura mater. He will perceive also the large cerebral veins filled with dark blood, passing from behind forwards to open into the superior longitudinal sinus, and the firm connections by means of these veins and the Pacchionian bodies between the dura mater and the pia mater. If he separate these with his scalpel, he will see a vertical layer of dura mater descending between the hemispheres, and if he draw one side of the brain a little outwards, he will distinctly perceive its extent: this is the *falx cerebri*.

The processes of dura mater which are sent inwards towards the interior of the skull, are the *falx cerebri*, *tentorium cerebelli*, and *falx cerebelli*.

The *Falx cerebri* (falx, a sickle), so named from its sickle-like appearance, narrow in front, broad behind, and

\* Willis lived in the seventeenth century: he was a great defender of the opinions of Harvey.

† These bodies have no analogy whatsoever with glands. Their nature and use are but imperfectly known. They are not found in infancy. They were described as conglobate glands by Pacchioni, in an epistolary dissertation, "De Glandulis Conglobatis Dura Meningis indeque ortis Lymphaticis ad Piam Matrem productis," published in Rome, in 1705.

forming a sharp curved edge below, is attached in front to the crista galli process of the ethmoid bone, and behind to the tentorium cerebelli.

The *Tentorium cerebelli* (tentorium, a tent,) is a roof of dura mater, thrown across the cerebellum and attached to the margin of the petrous portion of the temporal bone at each side, to the transverse ridge of the occipital bone, which lodges the lateral sinuses behind, and to the clinoid processes in front. It supports the posterior lobes of the cerebrum, and prevents their pressure \* on the cerebellum leaving only a small opening anteriorly, for the transmission of the crura cerebri.

The *Falx cerebelli* is a small process attached to the vertical ridge of the occipital bone beneath the lateral sinus, and to the tentorium. It is received into the indentation between the two lobes of the cerebellum.

The student cannot see the two latter processes until the brain is removed; but he should consider the attachments of the tentorium upon the dried skull, for he will have to divide it in the removal of the brain. He should now proceed to that operation, for which purpose the dura mater is to be incised all round, on a level with the section through the skull, and the scissors are to be carried deeply between the hemispheres of the brain in front, to cut through the anterior part of the falx; then draw the dura mater backwards, and leave it hanging by its attachment to the tentorium. Raise the anterior lobes of the brain carefully with the hand, and lift the olfactory bulbs from the cribriform fossæ with the handle of the scalpel. Then cut across the two optic nerves and internal carotid arteries. Next divide the infundibulum and third nerve, and carry the knife along the margin of the petrous bone at each side, so as to divide the tentorium near its attachment. Cut across the fourth, fifth, sixth, seventh, and eighth nerves in succession with a sharp knife, and pass the scalpel as far down as possible into the vertebral canal, to sever the spinal cord, cutting first to one side and then to the other, in order to divide the vertebral arteries and first cervical nerves. Then let him press the cerebellum gently forwards with the fingers of the right hand, the hemispheres being supported with the left, and the brain will roll into his hand.

We shall now complete the description of the dura mater to avoid perplexing the student by recurring to it in another place; but we would counsel him to commence

\* In leaping animals, as the feline and canine genera, the tentorium forms a bony tent.



the examination and study of the brain, while it is firm and fresh.\*

The layers of the dura mater separate in several situations, so as to form irregular channels which receive the venous blood. These are the *sinuses* of the dura mater: they are lined in their interior by a continuation of the lining membrane of the veins, and may be arranged into two groups:—1st. Those situated at the upper and back part of the skull. 2d. The sinuses at the base of the skull. The former are, the

Superior longitudinal sinus,  
Inferior longitudinal sinus,  
Straight sinus,  
Occipital sinus,  
Lateral sinuses.

The *Superior longitudinal sinus* is formed by the splitting of the layers of the dura mater along the line of attachment of the falx cerebri. It is triangular in form, is narrow anteriorly, and increases in breadth as it proceeds backwards. It terminates at the middle of the occipital bone, by dividing into the two lateral sinuses. This sinus sometimes communicates in front with the nasal veins through the foramen cœcum. In its interior are found the chordæ Willisii above described, and some Pacchionian bodies. The cerebral veins opening into the superior longitudinal sinus present a very peculiar disposition: they enter from behind forwards directly opposite to the venous current in the sinus, and so obliquely that the

\* Some students are in the habit of attempting to harden the brain previously to commencing its dissection: with this object they soak it for some days in dilute acid, which hardens it a little on the exterior, but leaves the interior to decomposition; hence, on commencing to dissect, they find it soft and pulpy, and perfectly useless. There is no satisfactory mode of hardening the brain but by immersing it in pure alcohol after the pia mater has been wholly removed. But even by this plan the advantage is not compensated by the expense which has been incurred; for, although the cerebral substance be truly hard and rigid, the natural colour and texture are wholly destroyed. We are quite satisfied from a practical experience of some years, that a moderately fresh brain cannot be improved by any artificial means for the use of the dissector. The brain is naturally a soft organ, then let the dissector work softly.

inner wall of the vein is enabled to perform the office of a valve, and prevent the reflux of the blood into the veins in an over-distended condition of the sinus.

The *Inferior longitudinal sinus* is much smaller than the superior. It is circular in its form, and contained within the free margin of the falx cerebri. It terminates posteriorly in the straight sinus at the anterior border of the tentorium.

The *Straight sinus* (fourth,) is the sinus of the tentorium. It receives the *venæ Galeni* \* from the velum interpositum, and runs backwards along the arch of the tentorium to the termination of the superior longitudinal sinus.

The *Occipital sinus* is a small venous channel, which collects its blood from around the foramen magnum, and ascends along the fixed border of the falx cerebelli, to terminate in the torcular Herophili.

The *Lateral sinuses*, starting from the termination of the superior longitudinal, curve around the occipital bone in the fixed border of the tentorium, and descend on each side behind the base of the petrous bone to the foramen lacerum posterius, where they pour their current into the internal jugular vein. These sinuses rest successively on the occipital bone, posterior inferior angles of the parietal, temporal, and occipital bones.

The point of termination of the superior longitudinal sinus is therefore the centre of convergence of the straight and occipital sinuses, and the starting point of the lateral sinuses. Hence it is named the conflux of the sinuses or *torcular Herophili*.†

The sinuses of the base of the skull are, the  
 Cavernous,  
 Inferior petrosal,  
 Circular,  
 Superior petrosal,  
 Transverse.

The *Cavernous sinuses* are so named from presenting a cellular structure in their interior. They are placed on

\* Claudian Galen, chief of the Greek physicians after Hippocrates, was born about the year 130.

† Torcular (a press), from a supposition entertained by the older

the side of the sella turcica, receiving the ophthalmic veins anteriorly, and terminating posteriorly in the inferior petrosal sinuses.

In the outer wall of this sinus (*fig. 20.*) are situated the third, fourth, and ophthalmic nerves, and in the inner wall the internal carotid artery, sixth nerve, and branches of the carotid plexus. These parts are separated from the blood of the sinus only by its lining membrane.

The *Inferior petrosal sinuses* are the continuations of the cavernous sinuses backwards along the lower border of the petrous bone to the foramen lacerum posterius, where they open with the lateral sinuses into the internal jugular veins.

The remaining sinuses are communicating channels passing between the preceding; thus,

The *Circular sinus* is situated in the sella turcica, surrounding the pituitary gland, and communicates on either side with the cavernous sinus.

The *Superior petrosal sinus* runs along the attached border of the tentorium, on the upper margin of the petrous bone, and establishes a communication between the cavernous and the lateral sinus at each side.

The *Transverse sinus* (basilar, anterior occipital) passes transversely across the basilar process of the occipital bone, forming a communication between the two inferior petrosal sinuses.

The sinuses of the dura mater communicate with the exterior of the skull by several large veins. On the summit of the skull a considerable vein opens into the superior longitudinal sinus, through the parietal foramen. Behind the ear a large vein opens into the lateral sinus, through the mastoid foramen; and, at the base of the skull, another communicates with the lateral sinus through the posterior condyloid foramen.

They communicate also very freely with the sinuses of the diploë.

---

anatomists that the columns of blood, coming in different directions, compressed each other at this point.

Herophilus was a great anatomist, and was well informed on many parts of the human structure: he lived about 500 years before Christ.

The *Arteries* of the dura mater are the

Anterior meningeal	} From the internal maxillary,
Middle meningeal	
Meningea parva	
Inferior meningeal	From the ascending pharyngeal and occipital arteries,
Posterior meningeal	from the vertebral.

The *Nerves* are derived from the nervi molles of the sympathetic, the Casserian ganglion, the ophthalmic nerve, and sometimes from the fourth ; they are given off while these nerves are situated by the side of the sella turcica. The branches of the ophthalmic and fourth nerves are recurrent, and are distributed between the layers of the tentorium as far as the lateral sinus.

#### *Arachnoid Membrane.*

The *Arachnoid* (*αραχνη* — *ειδος*, like a spider's web), so named from its extreme tenuity, is the serous membrane of the cerebro-spinal centre, and, like other serous membranes, a shut sac. It envelops the brain and spinal cord, and is reflected upon the inner surface of the dura mater, giving to that membrane its serous investment.

The arachnoid is thin and transparent on the upper surface of the brain, and may be demonstrated by inserting a blowpipe, and injecting beneath it a stream of air. In other situations, as at the base of the brain and between the cerebellum and medulla oblongata, it is semi-transparent and dense in its structure, and is rendered very evident by passing across from one convexity to another. In inflammation of the meninges, this membrane is often thickened and opaque.

The arachnoid is attached to the surface of the pia mater by a loose cellular tissue, the sub-arachnoidean. This tissue is filamentous at the base of the brain, between the hemispheres, and around the spinal cord, where the arachnoid is disposed very loosely.

The *Sub-arachnoidean cellular tissue* is the seat of an abundant serous secretion, the *sub-arachnoidean fluid*, which fills all the vacuities existing between the arachnoid and pia mater, and distends the arachnoid of the spinal



cord so completely, as to enable it to occupy the whole of the space included in the sheath of dura mater.

The arachnoid also secretes a serous fluid from its inner surface, which is small in quantity compared with the sub-arachnoidean liquid.

It does not enter into the ventricles of the brain, as imagined by Bichât, but is reflected inwards upon the venæ Galeni for a short distance only, and returns upon those vessels to the dura mater of the tentorium. It surrounds the nerves as they originate from the brain, and forms a sheath around them to their point of exit from the skull. It is then reflected back upon the inner surface of the dura mater. The cerebral nerves are retained in connection with the brain principally by this membrane, so that, in separating it from the brain, the nerves are also torn away.

There are no vessels apparent in the arachnoid, and no nerves have been traced into it.

#### *Pia Mater.*

The *Pia Mater* is a vascular membrane composed of innumerable vessels held together by a thin cellular layer. It invests the whole surface of the brain, dipping into its convolutions, and forming a fold in its interior called *velum interpositum*. It forms folds (choroid plexuses), also, in other situations, as in the fourth ventricle, and in the longitudinal grooves of the spinal cord.

This membrane differs very strikingly in its structure in different parts of the cerebro-spinal axis. Thus, on the surface of the cerebrum, in contact with the soft grey matter of the brain, it is excessively vascular, forming remarkable loops of anastomoses between the convolutions, and distributing multitudes of minute straight vessels to the grey substance. In the substantia perforata, again, and locus perforatus, it gives off tufts of small arterics, which pierce the white matter to reach the grey substance in the interior. But, upon the crura cerebri, pons Varolii, and spinal cord, its vascular character seems almost lost. It has become a *dense fibrous membrane*, difficult to tear off, and forming the proper sheath of the spinal cord.

The pia mater is the nutrient membrane of the brain,

and derives its blood from the internal carotid and vertebral arteries.

Its *Nerves* are the minute filaments of the sympathetic, which accompany the branches of the arteries.

The *Arteries of the brain* maintain a remarkable communication at its base, which is called the *Circle of Willis*. If the arachnoid membrane be removed, and the connections of the pia mater slightly separated, these vessels may be distinctly seen and examined.

At the fissure of Sylvius the internal carotid artery will be seen to divide into three branches : —

Anterior cerebral,  
Middle cerebral,  
Posterior communicating.

The *Anterior cerebral artery* passes forwards in the great longitudinal fissure between the two hemispheres of the brain ; then curves backwards along the corpus callosum, and inosculates with the posterior cerebral artery. It gives branches to the inner surface of the hemispheres. The two anterior cerebral arteries are connected soon after their origin by a short anastomosing trunk, the *anterior communicating*.

The *Middle cerebral artery* passes outwards along the fissure of Sylvius, and divides into several large branches, which supply the anterior and middle lobes. Near its origin it gives off the numerous small branches which enter the substantia perforata.

The *Posterior communicating artery*, very variable in size, sometimes double, and sometimes altogether absent, passes backwards and inosculates with the posterior cerebral, a branch of the basilar.

Commencing at the posterior extremity of the base of the brain, the two *Vertebral arteries* will be seen converging to the inferior border of the pons Varolii, where they form the *Basilar*. The vertebrals are often unequal in size, one being much larger than the other. Their branches within the skull are,

Anterior spinal,  
Posterior spinal,  
Posterior meningeal,  
Inferior cerebellar.

The *Anterior spinal* is a small artery which unites with its fellow of the opposite side, and forming a common trunk, descends on the anterior aspect of the spinal cord to the cauda equina, where it is distributed.

The *Posterior spinal* winds around the medulla oblongata to the posterior aspect of the cord, and descends on either side nearly as far as the cauda equina, communicating very freely with the spinal branches of the intercostal arteries.

The *Posterior meningeal*, often a branch of the inferior cerebellar, is distributed to the dura mater.

The *Inferior cerebellar* arteries wind around the upper part of the medulla oblongata to the under surface of the cerebellum, to which they are distributed. This artery gives off a small branch which accompanies the seventh pair of nerves into the meatus auditorius internus.

The *Basilar artery*, so named from its position at the base of the skull, runs forwards to the upper border of the pons Varolii, where it divides into four ultimate branches, two to either side. While resting against the pons, it gives off several transverse branches to the crura cerebelli. Its branches are,

Transverse,  
Superior cerebellar,  
Posterior cerebral.

The *Superior cerebellar* supplies the upper surface of the cerebellum, and inosculates with the inferior cerebellar.

The *Posterior cerebral* passes off on either side to the posterior lobes of the cerebrum, and communicates on the corpus callosum with the anterior cerebral arteries. It is separated from the superior cerebellar artery, by the third nerve, and is in close relation with the fourth, in its course around the crus cerebri. Anteriorly near its origin, it gives off a tuft of small vessels, which enter the locus perforatus, and it receives the posterior communicating arteries from the internal carotid.

The communications established between the anterior cerebral arteries in front, and the internal carotids and posterior cerebral arteries behind, by the communicating arteries, constitute the Circle of Willis. Were we called

upon to answer how this circle was formed, we should say by the anterior communicating, anterior cerebral arteries, and internal carotids; posterior communicating, posterior cerebrals, and basilar artery.

The *Circle of Willis* includes within its area, several parts of the base of the brain, which should also be attended to. They may probably be more advantageously explained in a diagram, thus:—



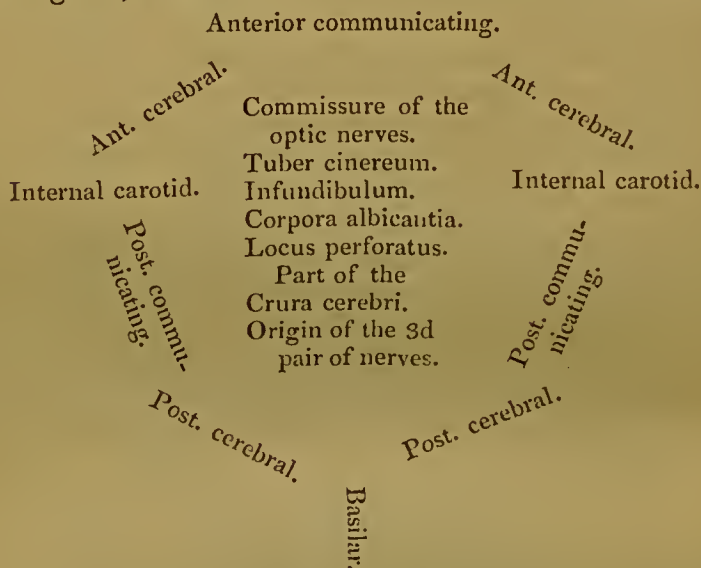

The CEREBRO-SPINAL AXIS or centre consists of the brain and spinal cord. The *Encephalon* (εν κεφαλῇ, within the head,) or contents of the skull, are the *cerebrum*, *cerebellum*, *medulla oblongata*, and *membranes*.

To form a just conception of these structures, it is necessary that the principle of development should be briefly explained.

#### *Development of Cerebro-spinal Axis in Animals.*

The centre of the nervous system in the lowest animals possessed of a lengthened axis, presents itself in the form of a double cord. A step higher in the animal scale, and knots or *ganglia* are developed upon one extremity of this cord; such is the most rudimentary condition of the brain in the lowest forms of vertebrata. In the lowest fishes the anterior extremity of the double cord displays a succession of five pairs of ganglia. The higher fishes and



amphibia appear to have a different disposition of these primitive ganglia. The first two have become fused into a single ganglion, and then follow only three pairs of symmetrical ganglia. But if the larger pair be unfolded after being hardened in alcohol, it will then be seen that the whole number of ganglia exists, but that four have become concealed by a thin covering that has spread across them. This condition of the brain carries us upwards in the animal scale even to mammalia; e.g., in the dog or cat we find, first a single ganglion, the cerebellum, then three pairs following each other in succession; and if we unfold the middle pair, we shall be at once convinced that it is indeed composed of two pairs of primitive ganglia concealed by an additional development. Again it will be observed, that the primitive ganglia of opposite sides, at first separate and disjoined, become connected by means of transverse fibres of communication (*commissures, commissura, a joining*). The office of these commissures is the association in function of the two symmetrical portions. Hence we arrive at the general and important conclusion, that the brain among the lower animals consists of *primitive cords, primitive ganglia* upon those cords, and *commissures* which connect the substances of the adjoining ganglia, and associate their actions. Let us now turn to the

#### *Development of the Cerebro-spinal Axis in Man.*

The earliest indication of the spinal cord in man exhibits a pair of minute longitudinal filaments placed side by side. Upon these towards the anterior extremity five pairs of minute swellings are observed, not disposed in a straight line as in fishes, but curved upon each other so as to correspond with the direction of the future cranium. The posterior pair soon becomes cemented upon the middle line, forming a single ganglion; the second pair also unite with each other; the third and fourth pairs, at first distinct, are speedily veiled by a lateral development, which arches backwards and conceals them; the anterior pairs, at first very small, decrease in size and become almost lost in the increased development of the preceding pairs.

We see here a chain of resemblances corresponding

with the progressive development observed in the lower animals; the human brain is passing through the phases of improving development, which distinguishes the lowest from the lower creatures: and we are naturally led to the same conclusions with regard to the architecture of the human brain, that we were led to establish as the principle of development in the inferior creatures — that it is composed of *primitive cords*, *primitive ganglia* upon those cords, *commissures* to connect those ganglia, and *developments* from those ganglia.

In the adult, the *primitive longitudinal cords* have become cemented together, to form the *spinal cord*. But, at the upper extremity, they separate from each other under the name of *crura cerebri*. The *first pair of ganglia* developed from the primitive cords, have grown into the *cerebellum*; the *second pair* (the optic lobes of animals) have become the *corpora quadrigemina* of man. The *third pair*, the *optic thalami*, and the *fourth*, the *corpora striata*, are the *basis of the hemispheres*, which, the merest lamina in the fish, has become the largest portion of the brain in man. And the *fifth pair* (olfactory lobes), so large in the lowest forms, has dwindled into the *olfactory bulbs* of man.

#### CEREBRUM.

The *Cerebrum* is divided into two hemispheres by the great longitudinal fissure, which lodges the falx cerebri, and marks the original development of the brain by two symmetrical halves.

Each hemisphere, upon its under surface, admits of a division into three lobes, anterior, middle, and posterior. The *anterior lobe* rests upon the roof of the orbit, and is separated from the middle by the fissure of Sylvius.\* The *middle lobe* is received into the middle fossa, in the base of the skull, and is separated from the posterior by a slight impression produced by the ridge of the petrous bone. The *posterior lobe* is supported by the tentorium.

\* James Dubois, a celebrated professor of anatomy in Paris, where he succeeded Vidius in 1550, although known much earlier by his works and discoveries, but particularly by his violence in the defence of Galen. His name was Latinised to Sylvius.

If the upper part of one hemisphere be removed with a scalpel, a centre of white substance will be observed, surrounded by a narrow border of grey, which follows the depressions of the convolutions, and presents a zig-zag outline. This appearance is called *centrum ovale minus*.

The brain is composed of these two substances, the white and grey. The *white*, or *medullary substance*, forms the great bulk of the cerebro-spinal axis. It is distinctly fibrous in structure, and, when hardened in alcohol, may be easily split in the course of its fibres. When cut across in the fresh brain, as in the section showing the *centrum ovale minus*, it will be found studded with small vascular points (*puncta*), which are the divided cylinders of minute arteries and veins.

The *grey*, or *cortical substance* (cineritious), forms a thin layer of equal thickness over the whole surface of the cerebrum and of the cerebellum; hence its denomination, cortical (*cortex*, *bark*). It is softer than the medullary substance, and homogeneous in structure. It is also more vascular, receiving a prodigious number of minute straight arteries from the pia mater. Hence it is denominated the *formative substance* by Gall and Spurzheim, as being the nidus of support to the vessels, which are the source of nutrition to itself as well as to the medullary substance. The grey substance is found also in other situations than the surface, viz. in the interior of primitive ganglia of the cerebrum, the corpora striata, and thalami optici, in the tuber cinereum at the base of the brain, in the commissura mollis of the third ventricle, in the floor of the fourth ventricle, in the centre of each lobe of the cerebellum, each corpus olivare, &c. It also exists in the interior of the spinal cord and crura cerebri, but of a much darker colour than elsewhere. Indeed, the dark appearance in the centre of the section of the crus cerebri, is termed "*locus niger*."

Now separate carefully the two hemispheres of the cerebrum, and a broad band of white substance will be seen to connect them. Remove the upper part of each hemisphere with a knife to a level with this white layer. The appearance resulting from this section is the *centrum ovale majus*.

The *Centrum ovale majus* is the large centre of white

substance presented to the view on the removal of the upper part of each hemisphere; it is surrounded by the thin stratum of grey substance, which follows in a zigzag line all the convolutions and the fissures between them. In the middle of the centrum ovale majus is the broad band which connects the two hemispheres to each other, the corpus callosum.

The *Corpus callosum* (*fig. 24. 1. 1. fig. 25. 1.*) (*callosus, hard*) is a dense layer of transverse fibres, connecting the two hemispheres, and approaching nearer to the anterior than to the posterior extremity of the brain. Anteriorly it forms a rounded border (*fig. 25. 2.*), and may be traced downwards to the base of the brain, in front of the commissure of the optic nerves. Posteriorly it forms a thick rounded fold (*fig. 25. 3.*), which is continuous with the fornix.

Beneath the posterior rounded border of the corpus

*Fig. 24.\**



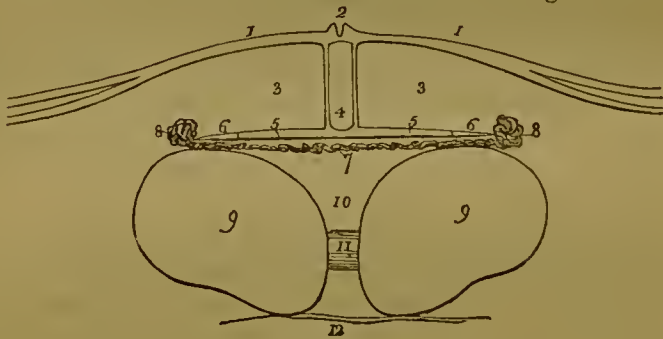

\* *Fig. 24.* A diagram, representing a transverse section of the brain.

Nos. 1. 1. The corpus callosum, or great commissure of the hemispheres, extending transversely into each hemisphere. 2. The raphé, a linear depression between two slightly elevated ridges. 3. 3. The lateral ventricles. 4. The space between the two layers of the septum lucidum, called the fifth ventricle. 5. 5. The fornix. 6. 6. The thin edges of the fornix, called corpora fimbriata. 7. The velum interpositum. 8. 8. The plexiform borders of the velum interpositum, called choroid plexuses. 9. 9. The thalami optici. 10. The space between the two thalami, called third ventricle. 11. The grey commissure of the thalami optici, called middle commissure, or commissura mollis of the third ventricle. 12. The line of the base of the brain.



callosum, is the *transverse fissure* of the brain, which extends beneath the hemispheres from the fissure of Sylvius on one side, to that on the opposite side of the brain. It is through this fissure that the pia mater communicates with the velum interpositum (*fig. 25. 8.*). And it was here that Bichât conceived that the arachnoid entered into the ventricles; hence it is also named the *fissure of Bichât*.

Along the middle line of the corpus callosum, is the *raphé* (*fig. 24. 2.*), a linear depression between two slightly elevated longitudinal bands; and, on either side of the *raphé*, may be seen the *lineæ transversæ*, which mark the direction of the fibres of which the corpus callosum is composed.

The corpus callosum is the commissure of the hemispheres.

If an incision be made through the corpus callosum on either side of the *raphé*, two irregular cavities will be opened, which extend from one extremity of the hemispheres to the other: these are the *lateral ventricles*. To expose them completely the upper boundary should be removed with the scissors.

Each *Lateral ventricle* is divided into a *central cavity*, and three smaller cavities called *cornua*. The *anterior cornu* projects forwards into the anterior lobe; the *middle cornu* descends into the middle lobe; and the *posterior cornu* passes backwards into the posterior lobe.

The central cavity (*fig. 24. 3. 3.*) is triangular in its form, being bounded above (*roof*) by the corpus callosum. It is separated from the opposite ventricle by the septum lucidum, and its *floor* is formed by the following parts, taken in their order of position from before backwards:—

Corpus striatum,  
Tenia semicircularis,  
Thalamus opticus,  
Choroid plexus,  
Corpus fimbriatum,  
Fornix.

The *Corpus striatum* is so named from the striated lines of white and grey matter which are seen upon cutting

into its substance. It is grey on the exterior, and of a pyriform shape. The broad end, directed forwards, rests against the corpus striatum of the opposite side; the small end, backwards, is separated from its fellow by the interposition of the thalami optici.

The corpus striatum is the superior ganglion of the cerebrum.

The *Tenia semicircularis* (*tenia, a fillet*) is a narrow band of medullary substance, extending along the posterior border of the corpus striatum, and serving as a bond of connection between that body and the thalamus opticus.

It is partly concealed by a large vein (*vena corporis striata*), formed by small vessels from the corpus striatum and thalamus opticus. This vein terminates in the venæ Galeni.

The vein is also overlaid by a yellowish band, a thickening of the lining membrane of the ventricle. This was first noticed and described by Tarinus, under the name of the *horny band*. We may, therefore, term it *tenia Tarini*. \*

The *Thalamus opticus* (*thalamus, a bed*) is an oblong body, having a thin coating of white substance on its surface; it has received its name from being the origin of the optic nerve. It is the inferior ganglion of the cerebrum. The border only of the thalamus is seen in the floor of the lateral ventricle. We shall, therefore, defer its further description until we can examine it in its entire extent.

The *Choroid plexus* (*χοριον — ειδος, resembling the chorion*) is a vascular fringe extending obliquely across the floor of the lateral ventricle, and sinking into the middle cornu. Anteriorly it is small and tapering, and communicates with the choroid plexus of the opposite ventricle, through a large oval opening, the *foramen of Munro*.

This foramen (*fig. 25. 9.*) may be distinctly seen by pulling slightly on the plexus, and pressing aside the septum lucidum with the handle of the knife. It is

\* Peter Tarin, a French anatomist: his work, entitled "Adversaria Anatomica," was published in 1750.

situated between the under surface of the fornix, and the anterior extremities of the thalami optici, and forms a transverse communication between the lateral ventricles, and below with the third ventricle.

The choroid plexus is variable in its appearance, and sometimes presents groups and clusters of small serous cysts, which have been mistaken for hydatids.

The *Corpus fimbriatum* (fig. 24. 6.) is a narrow white band, which is situated immediately behind the choroid plexus, and extends with it into the descending cornu of the lateral ventricle. It is the lateral thin edge of the fornix.

The *Fornix* is a white layer of medullary substance, of which a portion only is seen in this view of the ventricle.

The *Anterior cornu* is triangular in its form, sweeping outwards, and terminating in a point in the anterior lobe of the brain, at a short distance only from its surface.

The *Posterior cornu* or *digital cavity* curves inwards, as it extends into the posterior lobe of the brain, and likewise terminates near to the surface. An elevation corresponding with a deep sulcus between two convolutions projects into the floor of this cornu, and is called *hippocampus minor*.

The *middle* or *descending cornu*, in descending into the middle lobe of the brain, forms a very considerable curve, and alters its direction several times as it proceeds. Hence it is described as passing backwards and outwards and downwards, and then turning forwards and inwards. This complex expression of a very simple curve has given birth to a symbol formed of the primary letters of these various letters, and by means of this the student recollects with ease the course of the cornu, BODFI. It is the largest of the three cornua.

The middle cornu should now be laid open by inserting the little finger into its cavity, and making it serve as a director for the scalpel in cutting away the side of the hemisphere, so as to expose it completely.

Its *Superior boundary* is formed by the under surface of the thalamus opticus, upon which are the two projections called corpus geniculatum internum and externum, and the *inferior wall* by the various parts which are often

spoken of as the contents of the middle cornu: these are the

Hippocampus major,  
 Pes hippocampi,  
 Pes accessorius,  
 Corpus fimbriatum,  
 Choroid plexus,  
 Fascia dentata,  
 Transverse fissure.

The *Hippocampus major* or *cornu Ammonis*, so called from its resemblance to a ram's horn, the famous crest of Jupiter Ammon, is a considerable projection from the inferior wall, and extends the whole length of the middle cornu. Its extremity is likened to the clubfoot of some animal, from its presenting a number of knuckle-like elevations upon the surface: hence it is named *pes hippocampi*.

The hippocampus major is the termination of the lateral edge of the hemisphere, which in this situation is very much attenuated and rolled upon itself. If it be cut across, it will be seen to resemble the extremity of a convoluted scroll, consisting of alternate layers of white and grey substance. The hippocampus major is continuous superiorly with the fornix and corpus callosum.

The *Pes accessorius* is a swelling somewhat resembling the hippocampus major, but smaller in size: it is situated on the outer wall of the cornu, and is frequently absent.

The *Corpus fimbriatum* is the narrow white band which is prolonged from the central cavity of the ventricle, and is attached along the inner border of the hippocampus major to its termination.

*Fascia dentata*.—If the corpus fimbriatum be carefully raised a narrow serrated band of grey substance will be seen beneath it: this is the fascia dentata.

Beneath the corpus fimbriatum will be likewise seen the *transverse fissure* of the brain, which has been before described as stretching from the fissure of Sylvius on one side, across to the same fissure on the opposite side of the brain. It is through this fissure that the pia mater communicates with the *choroid plexus*, and the latter obtains its supply of blood. The fissure is bounded on one side



by the corpus fimbriatum, and on the other by the under surface of the thalamus opticus.

The internal boundary of the lateral ventricle is the *septum lucidum* (fig. 25. 7). This septum is thin and semi-transparent, and consists of two laminæ of cerebral substance attached above to the under surface of the corpus callosum at its anterior part, and below to the fornix. Between the two layers is a narrow space, the *fifth ventricle* (fig. 24. 4.), which is lined by a proper membrane.

The *Fifth ventricle* may be shown, by snipping through the septum lucidum transversely with the scissors.

The corpus callosum should now be cut across towards its anterior extremity, and the two ends carefully dissected away. The anterior portion will be retained only by the septum lucidum, but the posterior will be found incorporated with the white layer beneath, which is the fornix.

The *Fornix* (fig. 24. 5. 5. fig. 25. 4.) (arch,) is a triangular lamina of white substance, broad behind, and extending into each lateral ventricle, and narrow in front, where it terminates in two crura (fig. 25. 5.), which arch

Fig. 25.\*



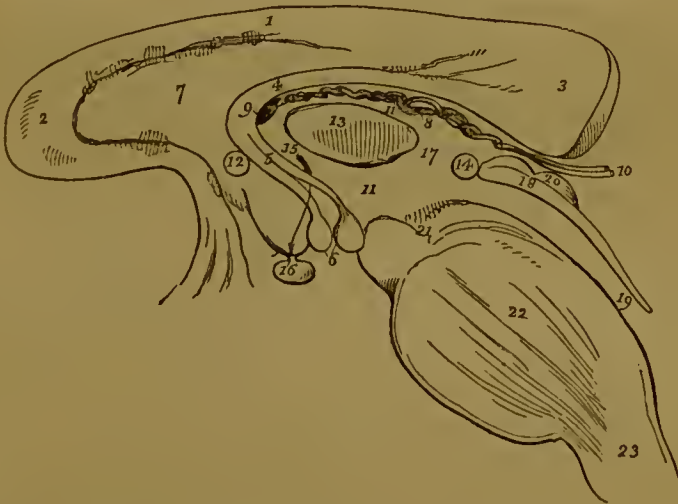

\* Fig. 25. A diagram representing the longitudinal section of the brain between the two hemispheres.

No. 1. The corpus callosum. 2. Its anterior extremity turning downwards to terminate at the base of the brain. 3. Its posterior extremity, much larger than the anterior, forms a rounded border, which is continuous with 4. The fornix. 5. The two crura of the fornix, terminating in 6. The two corpora albicantia. 7. The septum

downwards to the base of the brain. The two crura descend through the foramen commune anterius of the third ventricle, and terminate in the *corpora albicantia*, 6. Opening transversely beneath these two crura, just as they are about to arch downwards is the *foramen of Munro*, 9., through which the two lateral ventricles communicate, and the choroid plexuses are connected anteriorly.

The lateral thin edges of the fornix are continuous posteriorly with the concave border of the hippocampus major at each side, and form the narrow white band called *corpus fimbriatum*. In the middle line the fornix is continuous with the corpus callosum, and at each side with the hippocampus major and minor.

Upon the under surface of the fornix towards its posterior part, some transverse lines are seen passing between the diverging lateral fasciculi: this appearance is termed the *lyra*, from a fancied resemblance to the strings of a harp.

The fornix may now be removed by dividing it across anteriorly, and turning it backwards, at the same time separating its lateral connections with the hippocampi. If the student examine its under surface he will perceive the lyra above described.

Beneath the fornix is the *Velum interpositum* (*fig.* 24. 7. *fig.* 25. 8.), a reflection of pia mater introduced into the interior of the brain, through the transverse fissure.

This velum is connected at either side with the choroid plexus, and contains within its two layers two large veins, the *Venæ Galeni* (*fig.* 25. 10.), which receive the blood

lucidum. 8. The velum interpositum. 9. The foramen of Munro. 10. The venæ Galeni, escaping through the fissure of Bichât to enter the straight sinus. 11. The third ventricle. 12. Section of the anterior commissure. 13. Section of the middle commissure, commissura mollis. 14. Section of the posterior commissure. 15. The foramen commune anterius, or space between the anterior and middle commissure, leading downwards in the direction of the arrow, between the crura of the fornix to the infundibulum: hence it is also named, iter ad infundibulum. 16. The pituitary gland. 17. The foramen commune posterius. 18. The cut edge of the corpora quadrigemina, which forms the superior boundary of the iter à tertio ad quartum ventriculum, leading from the third (11.) into the fourth ventricle. 19. 20. The corpora quadrigemina. 21. The crus cerebri of the right side. 22. Section of the pons Varolii. 23. Section of the medulla oblongata.

from the ventricles, and terminate posteriorly in the straight sinus.

Upon the under surface of the velum interpositum, are two fringe-like bodies which project into the third ventricle. These are the *choroid plexuses* of the *third ventricle*.

If the velum interpositum be raised and turned back, an operation which must be conducted with care, particularly at its posterior part, where it invests the pineal gland, the thalami optici and the cavity of the third ventricle will be exposed.

The *Thalami optici* (*fig. 24. 9. 9.*) are two rounded oblong bodies of a white colour superficially, inserted between the two diverging portions of the corpora striata. In the middle line a fissure exists between them, which is called the *third ventricle*. Posteriorly and inferiorly, they form the superior wall of the descending cornu, and present two rounded elevations called *corpus geniculatum externum* and *internum*. The *corpus geniculatum externum* is the larger of the two, and of a greyish colour; it is the principal origin of the optic nerve.

Inferiorly, the thalami are connected with the corpora albicantia by means of two white bands, which appear to originate in the white substance uniting the thalami to the corpora striata.

In their interior the thalami are composed of white fibres mixed with grey substance. They are essentially the *inferior ganglia of the hemispheres*.

The *Third ventricle* (*fig. 24. 10. fig. 25. 11. 11.*) is the fissure between the thalami optici and corpora striata. It is bounded above by the under surface of the velum interpositum, from which are suspended the choroid plexuses of the third ventricle.

Its *Floor* is formed by the anterior termination of the corpus callosum, the tuber cinereum, corpora albicantia, and locus perforatus.

Its *sides* are formed by the thalami optici and part of the corpora striata.

*Anteriorly*, it is bounded by the anterior commissure and crura of the fornix, and *posteriorly* by the posterior commissure and aqueduct of Sylvius.

The third ventricle is crossed by three commissures, the anterior, middle, and posterior; and between these

are two spaces, called *foramen commune anterius* and *foramen commune posterius*.

The *Anterior commissure* (*fig. 25. 12.*) is a rounded white cord, communicating with the *corpora striata*.

The *Middle*, or *soft commissure* (*fig. 25. 13. fig. 24. 11.*), consists of grey matter, and is very easily broken down; it connects the adjacent sides of the *thalami optici*.

The *Posterior commissure* (*fig. 25. 14.*) is a rounded white cord, connecting the two *thalami optici* posteriorly.

Between the anterior and middle commissure, is the space called *foramen commune anterius* (*fig. 25. 15.*), which, from leading downwards into the *infundibulum*, is also designated *iter ad infundibulum*. The *crura* of the *fornix* descend through this space, surrounded by grey matter, to the *corpora albicantia*.

Between the middle and posterior commissure, is the *foramen commune posterius* (*fig. 25. 17.*) from which a canal leads backwards to the fourth ventricle, the *iter à tertio ad quartum ventriculum*.

Behind the third ventricle is placed the quadrifid ganglion, called *optic lobes* in the inferior animals, and *corpora quadrigemina* (*fig. 25. 20. fig. 27. 1.*) in man.

The two anterior of these bodies are the larger, and are named *nates*; the two posterior *testes*. Resting upon them, and surrounded by a sheath of *pia mater*, obtained from the *velum interpositum*, with which it is liable to be torn off, unless very great care be used, is the *pineal gland*.

The *Pineal gland* consists of soft grey substance, and is of a conical form; hence one of its synonyms, *conarium*. It contains in its interior several brownish granules, which are composed of phosphate and carbonate of lime.

It is connected to the *thalami optici* by two small rounded cords, called *peduncles*. It is very improperly called a gland.

Behind the *corpora quadrigemina* is the *cerebellum*, and beneath the *cerebellum* the fourth ventricle. The student must therefore divide the *cerebellum* down to the fourth ventricle, and turn its lobes aside to examine that cavity.

The *Fourth ventricle* (*fig. 25. 19. fig. 27. 4.*) is the ventricle of the *medulla oblongata*, upon the posterior surface of which it is placed. It is an oblong quadrilateral cavity,



bounded on either side by a thick cord passing between the cerebellum and corpora quadrigemina, called the *processus è cerebello ad testes* (*fig. 27. 2. 2.*), and by the *corpus restiforme*, 3. 3. It is covered in *behind* by the arch of the cerebellum, which forms three remarkable projections into its cavity, named, from their resemblance, *uvula* and *tonsils*; and by a thin lamella of white substance, stretched between the two *processus è cerebello ad testes*, termed the *valve of Vieussens*.\* This layer is easily broken down, and requires that care be used in its demonstration.

In *Front* the fourth ventricle is bounded by the posterior surface of the medulla oblongata; *above* by the corpora quadrigemina, and the termination of the *iter à tertio ad quartum ventriculum*; and *below* by a layer of pia mater and one of arachnoid, passing between the under surface of the cerebellum and the medulla oblongata, called the *valve of the arachnoid*.

We observe within the fourth ventricle the *choroid plexuses*, the *calamus scriptorius*, and *lineæ transversæ*.

The *Choroid plexus* resembles in miniature that of the lateral ventricles: it is formed by the pia mater, and lies against that part of the cerebellum called *uvula* and *tonsils*.

The anterior wall, or floor, of the fourth ventricle is formed of grey substance, which is continuous with that contained within the spinal cord. This grey substance is separated into two bands by a median fissure, which is continuous with the *calamus scriptorius*. The two bands are considered by Mr. Solly as the true *posterior pyramids*; and he has observed in their structure such an arrangement of fibres as induces him to name them the "*posterior ganglia of the medulla oblongata*," in opposition to the *corpora olivaria*, which he describes as the "*anterior ganglia of the medulla*."

The *Calamus scriptorius* (*fig. 27. 6.*) is a groove upon the anterior wall, or floor, of the fourth ventricle. Its pen-like appearance is produced by the divergence of the posterior median columns, 7., the feather by the *lineæ*

\* Raymond Vieussens, a great discoverer in the anatomy of the brain and nervous system. His "*Nevrographia Universalis*" was published in Lyons, in 1685.

transversæ. At the point of the pen is a small cavity lined with grey substance, and called *Ventricle of Arantius*.

The *Lineæ transversæ* (*fig. 27. 8.*) are irregular transverse lines upon the anterior wall of the ventricle, which in some degree resemble the plume of the pen. They are the filaments of origin of the auditory nerve.

There is no communication between the fourth ventricle and the subarachnoidean cellular tissue, as imagined by Magendie.

#### *Lining Membrane of the Ventricles.*

The lining membrane of the ventricles is a serous layer, quite distinct from the arachnoid, and having no communication with it. This membrane lines the whole of the interior of the lateral ventricles, and is connected above and below to the attached border of the choroid plexus, so as to exclude completely all communication between the ventricles and the exterior of the brain. It is reflected through the foramen of Munro on each side into the third ventricle, which it invests throughout. From the third it is conducted into the fourth ventricle, through the *iter à tertio ad quartum ventriculum*, and lines its interior, together with the layer of pia mater which forms its inferior boundary. In this manner a perfect communication is established between all the ventricles, with the exception of the fifth, which has its own proper membrane. It is this membrane which gives them their polished surface, and transudes the secretion which moistens their interior. When this fluid accumulates to an unnatural degree, it may then break down the layer of pia mater at the bottom of the fourth ventricle, and thus pour its fluid into the subarachnoidean cellular tissue; but in the normal condition no communication whatever can exist between the interior of the ventricles and the serous covering of the exterior of the brain.

#### CEREBELLUM.

The *Cerebellum*, according to Cruveilhier, is seven times smaller than the cerebrum. Like it, it is composed of white and grey substance, whereof the grey is in larger

proportion than the white. Its surface is formed by parallel *lamellæ*, separated by fissures; and at intervals deeper fissures exist, which divide it into larger segments, termed *lobules*. The cerebellum is divided into two lateral hemispheres, or lobes, two minor lobes called superior and inferior vermiform processes, and some small lobules.

The *Lateral lobes* are separated from each other posteriorly by a depression which lodges the falx cerebelli, and above and below by the projection of the vermiform processes.

The *Superior vermiform process* is all that exists of the cerebellum in birds, and forms the largest proportion of the organ in many mammalia. It is situated along the middle line, and serves to connect the lateral lobes superiorly.

The *Inferior vermiform process* forms a projection inferiorly, and is the means of connection between the lateral lobes below.

The principal lobules are the pneumogastric, the tonsils, uvula, and linguetta laminosa.

The *Pneumogastric lobule* (flocculus) is situated on the anterior border of the cerebellum, near to the origin of the eighth pair of nerves, and is hence called pneumogastric. It is not unlike a convoluted shell in its form.

The *Tonsils* and *Uvula* resemble those organs in a swollen state very strikingly: they project from the under surface of the cerebellum into the fourth ventricle.

The *Linguetta laminosa* is a thin tonguelet of grey substance, marked by transverse furrows, extending forwards upon the valve of Vieussens from the grey substance of the cerebellum.

When cut into vertically, the cerebellum presents the appearance termed *arbor vitæ*. If the incision be made through the outer third of the organ, a grey body, surrounded by a yellow ziz-zag line of horny structure, will be seen in the centre of the white substance: this is the *corpus rhomboideum*, or ganglion of the cerebellum.

The cerebellum is associated with the spinal cord and cerebrum by three pair of peduncles, the

Corpora restiformia,  
Processus è cerebello ad testes,  
Crura cerebelli.

The *Corpora restiformia*, or *inferior peduncles*, diverge at the upper extremity of the medulla oblongata, and enter the cerebellum, forming, by their divergence, part of the lateral boundaries of the fourth ventricle. Their fibres surround the corpus rhomboideum, and are expanded into the lamellæ of the cerebellum.

The *Processus è cerebello ad testes* are the *superior peduncles*: they ascend from the corpus rhomboideum on each side to the testis, and also form part of the lateral boundaries of the fourth ventricle. The valve of Vieussens, by connecting the two processus è cerebello ad testes from side to side, and the cerebellum and testes from behind forwards, also contributes to the antero-posterior communication.

The *Crura cerebelli* are the terminations of the transverse fibres of the pons Varolii, or great commissure of the cerebellum, which serves to establish a transverse communication between the lateral lobes.

#### *Base of the Brain.*

The student should now prepare to study the base of the brain; for this purpose it should be turned upon its incised surface, and if the dissection have hitherto been conducted with care, he will find the base perfectly uninjured. The arachnoid membrane, some parts of the pia mater, and the circle of Willis, must be carefully cleaned away in order to expose all the structures. These he will find arranged in the following order from before backwards: —

- Longitudinal fissure,
- Olfactory nerves,
- Fissure of Sylvius,
- Substantia perforata,
- Commencement of the transverse fissure,
- Optic commissure,
- Tuber cinereum,
- Infundibulum,
- Corpora albicantia,
- Locus perforatus,
- Crura cerebri,
- Pons Varolii,
- Crura cerebelli,
- Medulla oblongata.



The *Longitudinal* fissure is the space separating the two hemispheres: it is continued downwards to the base of the brain, and divides the two anterior lobes. In this fissure the anterior cerebral arteries ascend towards the corpus callosum; and, if the two lobes be slightly drawn away from each other, the anterior extremity of the corpus callosum will be seen descending to the base.

On either side of the longitudinal fissure, upon the under surface of each anterior lobe, is the *Olfactory nerve*, with its bulb.

The *Fissure of Sylvius* bounds the anterior lobe posteriorly, and separates it from the middle lobe: it lodges the middle cerebral artery.

The *Substantia perforata* is a triangular plane of white substance, situated at the inner extremity of the fissure of Sylvius. It is named perforata from being pierced by a number of openings for small arteries, which enter the brain in this situation to reach the corpus striatum.

Passing backwards on each side beneath the edge of the middle lobe, is the commencement of the *great transverse fissure*, which extends beneath the hemispheres to the same point on the opposite side.

The *Optic commissure* is situated on the middle line: it is the point of communication between the two optic nerves.

The *Tuber cinereum* is an eminence of grey substance immediately behind the optic commissure, and connected with its posterior border. It forms part of the floor of the third ventricle.

The *Infundibulum* is a tubular process of grey substance, opening from the centre of the tuber cinereum, and attached below to the *pituitary gland* (*fig. 25. 16.*), which is lodged in the sella turcica. This gland is retained within the sella turcica by the dura mater and arachnoid, and is with great difficulty removed with the brain. It is, therefore, better left in its place, where it is intended to study afterwards the base of the skull; for any attempt at removal would injure the cavernous sinuses. It consists of two lobes, but presents nothing glandular, either in structure or function.

The *Corpora albicantia* (*fig. 25. 6.*) are two rounded white bodies, placed side by side, of about the size of

peas; hence their synonym, *pisiformia*. They are the anterior extremities of the crura of the fornix, and are connected with the thalami optici by two white cords, which may be easily traced.

The *Locus perforatus* is a layer of whitish grey substance, connected in front with the corpora albicantia, and on either side with the crura cerebri, between which it is situated. It is perforated by several thick tufts of arteries, which are distributed to the thalami optici and third ventricle, of which it assists in forming the floor. It is sometimes called pons Tarini.

The *Crura cerebri* are two thick white cords which issue from beneath the pons Varolii, and diverge to either side to enter the thalami optici. The third nerve will be seen to arise from the inner side of each, and the fourth nerves wind around them from above. If the crus cerebri be cut across, it will be seen to present, in the centre of the section, a dark spot, the locus niger.

The *Pons Varolii*\* (*protuberantia annularis*) is the broad transverse band of white fibres which arches like a bridge across the upper part of the medulla oblongata, and, contracting on either side into a thick rounded cord, enters the substance of the cerebellum under the name of crus cerebelli. There is a groove along its middle which lodges the basilar artery. The pons Varolii is the commissure of the cerebellum, and associates the two lateral lobes in their common function. Resting upon the pons, near its posterior border, is the sixth pair of nerves. On the anterior border of the crus cerebelli, at each side, is the thick bundle of filaments belonging to the fifth nerve, and, lying on its posterior border, the seventh pair of nerves.

The *Medulla oblongata* (*fig. 19. 1.*) is the upper enlarged portion of the spinal cord. Upon its anterior surface are seen two narrow projecting columns, the *corpora pyramidalia* (*fig. 19. 21.*). These bodies are broad above

\* Constant Varolius, Professor of Anatomy in Bologna: he died in 1578. He dissected the brain in the course of its fibres, beginning from the medulla oblongata; a plan which has since been perfected by Vieussens, and by Gall and Spurzheim. The work containing his mode of dissection, "De Resolutione Corporis Humani," was published after his death, in 1591.

and narrow below, and at the point where they enter the pons Varolii they become considerably constricted. They are connected to each other in the middle fissure, at about an inch below the pons, by a *decussation* of their fibres, which form small interlacing bands crossing from side to side.

Externally to the corpora pyramidalia are two oblong and rounded bodies, supposed to resemble olives in their form, and hence called *Corpora olivaria* (*fig. 19. 3.*). If these bodies be divided by a longitudinal section, a grey ziz-zag outline, resembling the corpus rhomboideum of the cerebellum, will be seen in the interior of each. This is the ganglion of the corpus olivare.

Behind the corpus olivare is a narrow white band, which descends along the side of the medulla oblongata at the bottom of the lateral sulcus. This is the *Respiratory tract* of Sir Charles Bell.

The *Corpora restiformia* (*fig. 19. 4.*) (*restis*, a rope) are the remaining columns of the medulla oblongata, and form its posterior segment. They diverge superiorly to enter the cerebellum. Between the two corpora restiformia posteriorly, are two other white bands, which diverge at the point of the calamus scriptorius, and join the corpora restiformia: these are the *posterior median fasciculi* of the medulla oblongata.

If a thin layer of the pons Varolii be carefully raised, or if a longitudinal incision be made across it, it may easily be seen that the corpus pyramidale passes through the pons into the crus cerebri. If the crus cerebri be traced forwards, it will be found to enter the thalamus opticus, and leaving it by its opposite border to plunge into the corpus striatum, and pass from thence onwards to the convolutions of the hemispheres.

From pursuing this remarkable course, and spreading out as they advance, these fibres have been called by Gall the *diverging fibres*. While situated within the pons it is found that the fibres of the *corpus pyramidale* separate and spread out, and have grey substance interposed between them; and that they quit the pons much increased in number and bulk, so as to form the *crus cerebri*. The fibres of the crus cerebri again are separated in the thalamus opticus, and are intermingled with grey matter,

and they also quit that body greatly increased in number and bulk. Precisely the same change takes place in the corpus striatum, and the fibres are now so extraordinarily multiplied as to be capable of forming a large proportion of the hemispheres, viz. the whole of the lower part of the anterior and middle lobes.

From observing this remarkable increase in the white fibres apparently from the admixture of grey substance, Gall and Spurzheim considered the latter as the material of increase or formative substance to the white fibres, and they are borne out in this conclusion by several collateral facts, among the most prominent of which is the great vascularity of the grey substance; and the larger proportion of the nutrient fluid circulating through it is fully capable of effecting the increased growth and nutrition of the structures by which it is surrounded. For a like reason the bodies in which this grey substance occurs, are called by the same physiologists "*ganglia of increase*," and by other authors simply ganglia. Thus the thalami optici and corpora striata are the ganglia of the cerebrum, or in other words the *formative ganglia* of the hemispheres.

Mr. Solly, in a recent work upon "the human brain," has designated the diverging fibres of the corpus pyramidale that pursue the course above described, "*the cerebral fibres*;" to distinguish them from another set of fibres discovered by that gentleman, which also proceed from the corpus pyramidale, and pass outwards beneath the corpus olivare to the cerebellum. These he names the "*arciform fibres*," and divides them into two layers, the *superficial cerebellar*, and *deep cerebellar fibres*. They join the corpus restiforme, forming one fourth of its whole diameter, and spread out in the structure of the cerebellum.

The *Corpora olivaria* owe their convex olive-shaped form to a "*ganglion of increase*" (the anterior ganglia of the medulla oblongata of Solly) placed in their interior. The white fibres which surround this ganglion form a fasciculus that is continued into the pons Varolii along with the corpora pyramidalia. Here its fibres are mixed with grey matter, and pass into the crus cerebri, forming its superior and inner segment. From the crus cerebri they



traverse successively the thalamus opticus and corpus striatum, and become developed into the convolutions of the upper part of the hemispheres and posterior lobe.

The *Corpora restiformia* diverge as they approach the cerebellum, and leave between them the cavity of the fourth ventricle. They then enter the substance of the cerebellum under the form of two rounded cords. These cords envelope the corpora rhomboidea, or ganglia of increase, and then expand on all sides so as to constitute the cerebellum.

In addition to the diverging fibres which are thus shown to constitute both the cerebrum and cerebellum, by their increase and development, another set of fibres are found to exist, which have for their office the association of the symmetrical halves. These are called from their direction *converging fibres*, and from their office *commissures*. The commissures of the cerebrum and cerebellum are, the

Corpus callosum,  
Fornix,  
Septum lucidum,  
Anterior commissure,  
Middle commissure,  
Posterior commissure,  
Peduncles of the pineal gland,  
Processus à cerebello ad testes,  
Valve of Vieussens,  
Pons Varolii.

The *Corpus callosum* is the commissure of the hemispheres. It is therefore of moderate thickness in the middle, where its fibres pass directly from one hemisphere to the other — thicker in front, where the anterior lobes are connected, and thickest behind where the fibres from the posterior lobes are assembled.

The *Fornix* is an antero-posterior commissure, and serves to connect a number of parts. Below it is associated with the thalami optici; on each side by means of the corpora fimbriata with the middle lobes of the brain, and, above, with the corpus callosum, and consequently with the hemispheres.

The *Septum lucidum* is a perpendicular commissure between the fornix and corpus callosum.

The *Anterior commissure* connects together the anterior portions of the posterior lobes of the brain, and the corpora striata.

The *Middle commissure* is a layer of grey substance, uniting the thalami optici.

The *Posterior commissure* is a white rounded cord, connecting the thalami optici.

The *Peduncles of the pineal gland* must also be regarded as commissures, assisted in their function by the grey substance of the gland.

The *Processus è cerebello ad testes* is the means of communication between the white substance of the cerebellum and cerebrum; and the linguetta laminosa and valve of Vieussens perform the same office to the grey substance.

The *Pons Varolii* is the commissure to the two lobes of the cerebellum. It consists of transverse fibres, which are split into two layers by the passage of the fasciculi of the corpora pyramidalia and olivaria. These two layers, the superior and inferior, are collected together on each side, in the formation of the crura cerebelli.

#### CEREBRAL NERVES.

There are *nine pairs* of cerebral nerves. Taken in their order from before, backwards, they are

- 1st. Olfactory.
- 2d. Optic.
- 3d. Motores oculorum.
- 4th. Pathetici (trochleares).
- 5th. Trifacial (trigemini).
- 6th. Abducentes.
- 7th. { Facial (portio dura).  
Auditory (portio mollis).
- 8th. { Glosso-pharyngeal,  
Pneumogastric (vagus, par vagum).  
Spinal accessory.
- 9th. Lingual (hypoglossal).

Functionally or physiologically they are divided into four groups, and in this order we shall examine them.

*Nerves of*

- |                                |   |   |                         |
|--------------------------------|---|---|-------------------------|
| 1. <i>Special sense</i>        | - | { | 1st. Olfactory,         |
|                                |   |   | 2d. Optic,              |
|                                |   |   | 7th. Auditory.          |
| 2. <i>Motion</i>               | - | { | 3d. Motores oculorum,   |
|                                |   |   | 6th. Abducentes,        |
|                                |   |   | 9th. Lingual.           |
| 3. <i>Respiration, (Bell.)</i> |   | { | 4th. Patheticus,        |
|                                |   |   | 7th. Facial,            |
|                                |   |   | 8th. Glosso-pharyngeal. |
|                                |   |   | Pneumogastric,          |
|                                |   |   | Spinal accessory.       |
| 4. <i>Spinal</i>               | - | - | 5th. Trifacial.         |

1st pair, OLFACTORY. — This nerve rests against the under surface of the anterior lobe of the brain, being lodged in the narrow interval between two convolutions, and retained in its place by the arachnoid membrane.

It arises by three roots, 1. *Internal*, from the substantia perforata. 2. *Middle*, from a papilla of grey matter embedded in the anterior lobe. 3. *External*, from a long root which is traced for a considerable distance along the fissure of Sylvius, into the middle lobe. The union of these roots forms a nerve, triangular in form, and soft in structure, which expands into a *bulb* (*bulbus olfactorius*), and rests upon the cribriform plate. Its branches are transmitted through the numerous foramina in the cribriform plate, to be distributed to the mucous membrane of the nose.

2d pair, OPTIC. — The optic nerve (*fig. 26.*) arises by two roots, — *one*, 8., from the *corpus geniculatum externum*, 6.; the *other*, 9., from the *nates*. It winds around the crus cerebri as a flattened band, and unites with its fellow of the opposite side to form the *commissure*, 10. The two nerves then diverge from each other, to enter the orbit through the optic foramen, pierce the sclerotic and choroid coats of the eyeball, and expand in the retina, 11. The commissure rests upon the processus olivaris of the sphenoid bone, and its posterior border is closely connected with the tuber cinereum. On entering the orbit, the nerve obtains a firm sheath from the dura mater, which is continuous with the sclerotic coat of the eyeball.



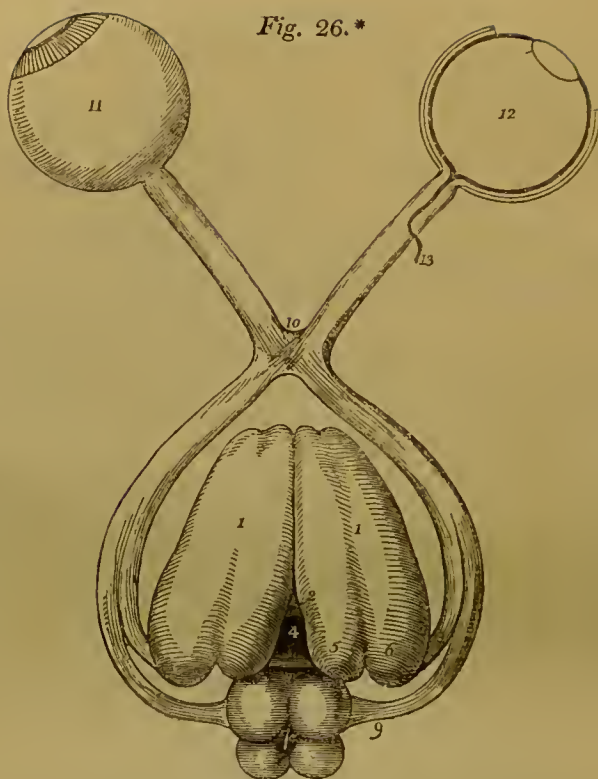

7th pair, AUDITORY (*portio mollis*).—This nerve (*fig.* 27.) arises from the anterior wall or floor, 4., of the fourth ventricle, by means of the white fibres, *lineæ transversæ*,

\* *Fig.* 26. The origin and distribution of the optic nerves.

Nos. 1. 1. The thalami optici, their upper surface. 2. The middle commissure of the third ventricle, connecting the two thalami. 3. The posterior commissure of the third ventricle. 4. The foramen commune posterius. 5. The corpus geniculatum internum. 6. The corpus geniculatum externum. 7. The corpora quadrigemina: the anterior pair are the nates, the posterior the testes. 8. One root of the optic nerve, arising from the corpus geniculatum externum. 9. The other root, arising from the nates. 10. The commissure. 11. The expansion of the optic nerve into the retina. 12. A section of the retina, showing its three layers: the external is Jacob's membrane, the next the nervous, and the internal the vascular, formed by the ramifications of the arteria centralis retinae, which is seen at 13. piercing the optic nerve, and running forwards in the centre of that nerve.



s., of the calamus scriptorius. It winds around the corpus restiforme, and enters the meatus auditorius internus, together with the facial nerve, which lies in a depression on its surface. At the bottom of the meatus it divides into two branches, which are distributed to the internal ear.

It is extremely soft in its structure: hence its synonyme, portio mollis.



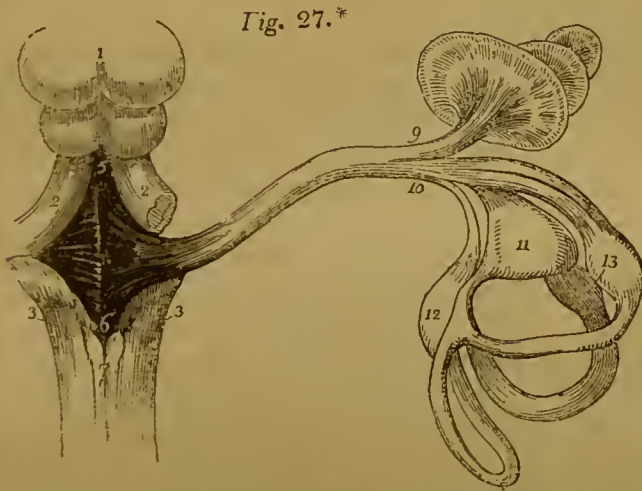

The corpora pyramidalia are the continuations of the *anterior columns* of the spinal cord: hence their function is *motion*. The prolongation of these fasciculi through the pons Varolii into the crura cerebri is the *motor tract*,

\* Fig. 27. The origin and distribution of the auditory nerve.

No. 1. The corpora quadrigemina. 2. 2. The processus è cerebello ad testes, at each side. 3. 3. The corpora restiformia. 4. The space included between these four bodies, the fourth ventricle. 5. The opening of the canal of communication which leads from the third ventricle, the iter a tertio ad quartum ventriculum. 6. The calamus scriptorius. 7. The posterior median columns of the spinal cord, which form by their divergence the point of the calamus, which is also called the ventricle of Arantius. 8. The lineæ transversæ of the fourth ventricle, which are the lines of origin of the auditory nerve. 9. The anterior branch of the auditory nerve, distributed to the cochlea. 10. The posterior, or vestibular branch. 11. The tritculus communis, which conceals the sacculus proprius from view. 12. The ampulla of the oblique semicircular canal. 13. The ampullæ of the perpendicular and horizontal semicircular canals.

*tractus motorius.* Now the three motor nerves arise from the motor tract at different points of its course.

3d pair, *MOTORES OCULORUM.*—This nerve (*fig. 21. 3.*) arises from the inner side of the *crus cerebri.* It pierces the dura mater immediately in front of the posterior clinoid process, descends obliquely along the external wall of the cavernous sinus, and enters the orbit between the two heads of the external rectus, to be distributed to all the muscles of the orbit excepting the superior oblique and external rectus.

6th pair, *ABDUCENTES.*—The abducens nerve (*fig. 21. 6.*) arises from the upper part of the *corpus pyramidale.* It pierces the dura mater upon the basilar process of the sphenoid bone, and ascends to the cavernous sinus. It then runs forwards along the inner wall of the sinus, below all the other nerves, and, resting against the internal carotid artery, passes between the two heads of the external rectus, and is distributed to that muscle.

9th pair, *LINGUAL* (hypoglossal).—The ninth nerve arises by several filaments from the side of the *corpus pyramidale,* and passes out of the skull through the anterior condyloid foramen. It is distributed to the muscles of the tongue.

*Respiratory nerves.*—A narrow white fasciculus exists between the corpus olivare and corpus restiforme in the medulla oblongata, from which arise a series of nerves which Sir C. Bell conceived to be analogous in their function. Hence he named them, in consonance with his views, *respiratory.* This arrangement, however, presents the anomaly of a respiratory nerve being distributed to one of the muscles of the orbit.

4th pair, *PATHETICI* (*fig. 21. 4.*) (trochlearis).—This is the smallest cerebral nerve: it arises from the *testis* and *valve of Vieussens,* pierces the dura mater at the anterior attachment of the tentorium, close to the oval opening which transmits the fifth nerve, and passes along the outer wall of the cavernous sinus to enter the orbit above the origin of the levator palpebræ muscle. In the sinus it is the second nerve from above, but soon rises above the third, and becomes the highest. It is distributed upon the orbital surface of the superior oblique, or trochlearis muscle: hence its synonyme, *trochlearis.*

7th pair, FACIAL (*portio dura*).—The *facial nerve* (*fig. 19. 23.*) arises from the upper part of the respiratory tract, where it joins the pons Varolii. It enters the internal auditory foramen along with the *portio mollis*, and then passes along the aqueductus Fallopii to its exit from the skull at the stylo-mastoid foramen. It is distributed to the muscles of the face and head, and is the true motor nerve of the face.

8th pair. — This pair consists of three nerves, the *glosso-pharyngeal*, *pneumogastric*, and *spinal accessory*.

The GLOSSO-PHARYNGEAL NERVE arises (*fig. 19. 5.*) by several filaments from the respiratory tract, between the corpus olivare and restiforme, and quits the skull at the foramen lacerum posterius, to be distributed principally to the mucous membrane and secreting apparatus of the tongue and pharynx.

The PNEUMOGASTRIC NERVE (*vagus*) arises (*fig. 19. 8.*) by a greater number of filaments immediately below the glosso-pharyngeal, and passes through the foramen lacerum posterius, with the preceding nerve. It is distributed to the respiratory and digestive apparatus and heart: its course is, therefore, long and wandering: hence its synonyme, *vagus*.

The SPINAL ACCESSORY NERVE arises (*fig. 19. 20.*) by several filaments from the respiratory tract, opposite the fourth cervical vertebra. It ascends to the foramen magnum, between the anterior and posterior roots of spinal nerves, and behind the ligamentum denticulatum, and joins the other two nerves at the foramen lacerum posterius, through which it accompanies them.

It is distributed to the sterno-mastoid, trapezius, and levator anguli scapulæ muscles.

*Spinal nerve*, 5th pair, TRIFACIAL (*trigeminus*).—This nerve is analogous to the spinal nerves in its origin by two roots from the anterior and posterior columns of the spinal cord, and in the existence of a ganglion on the posterior root. Hence it ranges with the spinal nerves, and is considered as the spinal cranial nerve.

It arises by two roots, an *anterior root* (*fig. 21. 11.*), of small size, from the *corpus pyramidale*, and a *posterior root*, 10., larger than the anterior, from the corpus restiforme. The two roots pass forwards through the pons

Varolii to the anterior border of the crus cerebelli, where the nerve makes its appearance on the brain. In this situation it consists of from seventy to eighty filaments, held together by arachnoid membrane. The nerve then passes through an oval opening in the border of the tentorium, near to the extremity of the petrous bone, and spreads out into a large semilunar ganglion, the *Casserian*, which divides into three large branches, *ophthalmic*, *superior maxillary*, and *inferior maxillary*. If the ganglion be carefully turned up, the anterior root will be seen as a flattened cord lying against the ganglion, and crossing it to join the inferior maxillary nerve.

The Casserian ganglion rests upon the anterior root of the fifth nerve, the cranial branch of the Vidian, the nervus petrosus superficialis minor, or the communicating branch from Jacobson's nerve, to the otic ganglion, the sixth nerve, and the internal carotid artery.

#### SPINAL CORD.

The dissection of the spinal cord requires that the spinal column should be opened throughout its entire length by sawing through the laminæ of the vertebræ, close to the roots of the transverse processes, and raising the arches with a chisel, after the muscles of the back have been removed.

The *Spinal column* contains the *spinal cord*, or medulla spinalis; the *roots* of the *spinal nerves*; and the membranes of the cord, viz. *dura mater*, *arachnoid*, *pia mater*, and *membrana dentata*.

The *Dura mater* (*fig. 28. 1.*) (*theca vertebralis*) is continuous with the dura mater of the skull: it is closely attached around the border of the occipital foramen, particularly in front, to the posterior common ligament. In the vertebral canal it is connected only by loose cellular tissue, containing an oily fluid, somewhat analogous to the marrow of long bones. On either side, and below, it forms a sheath, 2. 2., for each of the spinal nerves, to which it is closely adherent.

Upon its inner surface it is smooth, being lined by the arachnoid; and on either side may be seen the double opening for the two roots of each of the spinal nerves.



The *Arachnoid* (*fig. 28.*) is a continuation of the serous membrane of the brain. It encloses the cord very loosely, being connected to it only by long slender cellular filaments; passes off on either side with the spinal nerves, to which it forms a sheath; and is then reflected upon the dura mater, to constitute its serous surface. A connection exists in several situations between the arachnoid of the cord and that of the dura mater.

The space between the arachnoid and the spinal cord is identical with that already described as existing between the same parts in the brain, the *Sub-arachnoidean space* (*fig. 28. 4.*). It is filled in both with a serous fluid, sufficient in quantity to expand the arachnoid, and fill completely the cavity of the theca vertebralis. The *Sub-arachnoidean fluid* keeps up a constant and gentle pressure upon the entire surface of the brain and spinal cord, and yields with the greatest facility to the various movements of the cord, giving to those delicate structures the advantage of the principles so usefully applied by Dr. Arnott in the hydrostatic bed.

The *Pia mater* (*fig. 28. 7. 7.*) is the immediate investment of the cord, and, like the other membranes, is continuous with that of the brain. It is not, however, like the pia mater cerebri, a vascular membrane, but is dense and fibrous in its structure, and contains very few vessels. It invests the cord closely, and sends a duplicature into the sulcus longitudinalis anterior, and another, extremely delicate, into the sulcus longitudinalis posterior. It forms a sheath for each of the filaments of the nerves, and for the nerves themselves; and, inferiorly, at the conical termination of the cord, it is prolonged downwards, and forms a slender ligament, which descends through the centre of the cauda equina, and is attached to the dura mater lining the canal of the sacrum.

The *Membrana dentata* (*fig. 28. 6.*) is a process of the pia mater sent off from either side of the cord throughout its entire length, and separating the anterior from the posterior roots of the spinal nerves. Between each of the nerves it forms a serration, which is attached to the dura mater, and unites the two layers of the arachnoid membrane at that point. The processes are about twenty in number at each side. Their use is to maintain the

position of the spinal cord in the midst of the fluid by which it is surrounded.

The *Spinal cord* extends from the pons Varolii to opposite the second lumbar vertebra, where it terminates in a rounded point: it is not of the same thickness throughout, but presents three enlargements. The uppermost of these is the *medulla oblongata*, the next corresponds with the origin of the nerves destined to the upper extremities; and the lower enlargement is situated near to its termination, and corresponds with the attachment of the nerves which are intended for the supply of the lower limb.

In form the spinal cord is a flattened cylinder, and presents on its anterior surface a groove (*fig. 28. 8.*), which extends into the cord to the depth of one third of its diameter. This is the *sulcus longitudinalis anterior*. If the sides of the groove be gently separated, they will be seen to be connected at the bottom by a layer of medullary substance, 9.

*Fig. 28.\**



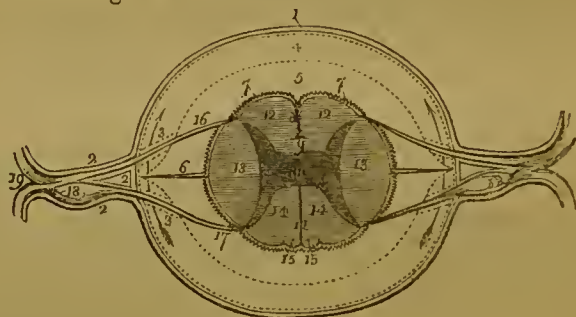

\* *Fig. 28.* Section of the spinal cord with its membranes.

No. 1. The dura mater. 2. 2. The dura mater, forming a sheath for each of the roots of a spinal nerve, and afterwards a sheath for the nerve itself. The dotted line represents the arachnoid membrane. 3. 3. A sheath formed by the arachnoid around each of the roots of the spinal nerve during its passage through that membrane. 4. The space between the two layers of the arachnoid: an arrow at each side shows that this space is continuous all around the spinal cord, and that the disposition of the membrane at 3. 3. is a mere sheath. 5. The space between the arachnoid and pia mater, the sub-arachnoidean space, in which is lodged the sub-arachnoidean fluid. 6. One of the dentations of the ligamentum denticulatum. 7. 7. The pia mater of the cord. 8. The sulcus longitudinalis anterior. 9. The white com-

On the posterior surface another fissure (*fig. 28. 11.*) exists, which is so narrow as to be hardly perceptible without careful examination. This is the *sulcus longitudinalis posterior*. It extends much more deeply into the cord than the anterior sulcus, and terminates in the grey substance of the interior. These two fissures divide the medulla spinalis into two lateral cords, which are connected to each other only by the white layer, 9., which forms the bottom of the anterior longitudinal sulcus.

On either side of the *sulcus longitudinalis posterior* is a slight line, which bounds on either side the posterior median columns (*fig. 28. 15.*). These are most apparent at the upper part of the cord, near to the fourth ventricle, where they are separated by the point of the *calamus scriptorius*.

Two other lines are observed on the medulla, the anterior and posterior lateral sulci, corresponding with the attachment of the anterior and posterior roots of the spinal nerves.

The *Anterior lateral sulcus* is a mere line, marked only by the attachment of the filaments of the anterior roots.

The *Posterior lateral sulcus* is more evident; and is formed by a narrow greyish fasciculus derived from the grey substance of the interior.

These sulci divide the medulla into four fasciculi or cords, viz. —

Anterior columns,  
Lateral columns,  
Posterior columns,  
Median posterior columns.

The *Anterior* (*fig. 28. 12. 12.*) are the *motor columns*,

missure, connecting the two lateral halves of the cord. 10. The grey commissure, connecting the two semilunar processes of grey substance. 11. The *sulcus longitudinalis posterior*. 12. 12. The two anterior or motor columns of the spinal cord. 13. 13. The two lateral columns. 14. 14. The two posterior or sensitive columns. 15. 15. The posterior median columns, bounded by two shallow fissures. 16. The origin of the anterior or motor root of a spinal nerve. 17. The origin of its posterior or sensitive root. 18. The ganglion on the posterior root. 19. The spinal nerve dividing into its two primary branches, anterior and posterior.

and give origin to the motor roots of the spinal nerves. They are continued upwards into the medulla oblongata, under the name of *corpora pyramidalia*.

The *Lateral columns* (*fig. 28. 13. 13.*) are divided in their function between motion and sensation; and contain the fasciculus described by Sir Charles Bell as the respiratory tract. Some anatomists consider the anterior and lateral column on each side as a single column, under the name of *antero-lateral*.

The *Posterior* (*fig. 28. 14. 14.*) are the *columns of sensation*, and give origin to the sensitive roots of the spinal nerves. Their superior terminations are named *corpora restiformia*.

The *Median posterior columns* (*fig. 28. 15. 15.*) have no function at present assigned to them.

If a transverse section (*fig. 28.*) of the spinal cord be made, its internal structure may be seen and examined. It would then appear to be composed of two hollow cylinders of white matter, placed side by side, and connected by a narrow white commissure, 9. Each cylinder is filled with grey substance, which is connected by a commissure of the same matter. The form of the grey substance, as observed in the section, is that of two half moons placed back to back, and joined by a transverse band, 10. The horns of the moons correspond to the sulci of origin of the anterior and posterior roots of the nerves. The anterior horns do not quite reach this surface, but the posterior appear upon the surface, and form a narrow grey line.

SPINAL NERVES. — There are *thirty-one pairs* of spinal nerves, each arising by two roots, an anterior or motor root, and a posterior or sensitive root.

The *Anterior roots* (*fig. 28. 13.*) arise from a narrow white line, and approach nearer to the middle line as they descend.

The *Posterior roots* (*fig. 28. 17.*), more regular than the anterior, arise from a narrow grey band formed by the internal grey substance of the cord. These roots are larger, and the filaments of origin more numerous, than those of the anterior roots. A ganglion, 18., is formed upon each of the posterior roots in the intervertebral foramina. The first cervical nerve forms an ex-



ception to these characters; its anterior root is larger than the posterior, and there is frequently no ganglion on its posterior root.

After the formation of the ganglion, the two roots unite, and constitute a spinal nerve (*fig.* 28. 19.), which escapes through the intervertebral foramen, and divides into an anterior branch, for the supply of the front half of the body, and a posterior branch, for the posterior half.

The *Spinal nerves* are divided into

Cervical	-	-	8 pairs
Dorsal	-	-	12
Lumbar	-	-	5
Sacral	-	-	6
			—
			31

The *Cervical nerves* pass off transversely from the spinal cord; the *dorsal* are oblique in their direction; and the *lumbar* vertical, and form the large assemblage of nerves at the termination of the cord called *cauda equina*.

The ARTERIES of the spinal cord are, the anterior, posterior, and lateral spinal, which are derived from the vertebral; and branches from the intercostal and lumbar arteries, which enter the canal through the intervertebral foramina.

The VEINS of the vertebral column are divided into three sets: —

Dorsi-spinal,  
Meningo-rachidian,  
Medulli-spinal.

The *Dorsi-spinal* form a plexus around the spinous, transverse and articular processes and arches of the vertebræ. They receive the returning blood from the dorsal muscles and surrounding parts, and convey it into the meningo-rachidian veins.

The *Meningo-rachidian* \* veins are situated between

\* These veins are sometimes, though most incorrectly, termed "sinuses:" venous sinuses are canals existing in any structure, and merely lined by the internal coat of a vein; but the meningo-rachidian veins have as many coats as other veins.

the theca vertebralis and the vertebræ. They communicate freely with each other by means of a complicated plexus. In front they form two longitudinal trunks, which extend the whole length of the column on each side of the posterior common ligament, and are joined on the body of each vertebra by transverse trunks, which pass beneath the ligament, and receive the large vertebral veins from the interior of each vertebra. They pour their blood into the vertebral veins in the neck, into the intercostal and azygos veins in the thorax, and into the lumbar and sacral veins in the loins and pelvis, by means of communicating trunks, which escape at the intervertebral foramina.

The *Medulli-spinal* veins are situated between the pia mater and arachnoid; they communicate freely with each other, and form plexuses, and send branches through the intervertebral foramina with each of the spinal nerves, to join the veins of the trunk.

## CHAPTER VII.

## ORGANS OF SENSE.

*The Nose and Nasal Fossæ.*

THE organ of smell consists essentially of two parts : one external, *the nose* ; the other internal, the *nasal fossæ*.

The NOSE is the triangular pyramid projecting from the centre of the face, immediately above the upper lip. Superiorly, it is connected with the forehead, by means of a narrow bridge ; inferiorly, it presents two openings, the *nostrils*, which overhang the mouth, and are so constructed that the odour of all substances must be received by the nose, before they can be introduced within the lips. The septum between the openings of the nostrils is called the *columna*. Their entrance is guarded by a number of stiff hairs (*vibrissæ*), which project across the openings, and act as a filter in preventing the introduction of foreign substances, such as dust, or insects, with the current of air intended for respiration.

The anatomical elements of which the nose is composed are,—1. The integument ; 2. Muscles ; 3. Bones ; 4. Fibro-cartilages ; 5. Mucous membrane ; 6. Vessels and nerves.

1. The *Integument* forming the tip (*lobulus*) and wings (*alæ*) of the nose is extremely thick and dense, so as to be with difficulty separated from the fibro-cartilage. It is furnished with a number of *sebaceous follicles*, which by their oily secretion, protect the extremity of the nose in excessive alternations of temperature. The sebaceous matter of these follicles becomes of a dark colour upon the surface, from the attraction of the carbonaceous matter floating in the atmosphere : hence the spotted appearance which the tip of the nose presents in large cities. When the integument is firmly compressed, the inspissated sebaceous secretion is squeezed out from the follicles, and retaining the form of their interior, has the appearance of small white maggots with black heads.

2. The *Muscles* are brought into view by reflecting the integument: they are the *pyramidalis nasi*; *compressor nasi*; *levator labii superioris alæque nasi*; and *depressor labii superioris alæque nasi*. They have been already described with the muscles of the face.

3. The *Bones* of the nose, are the nasal, and nasal processes of the superior maxillary.

4. The *Fibro-cartilages* give form and stability to the outwork of the nose, providing at the same time, by their elasticity, against injuries. They are five in number, the

Cartilage of the septum,  
Two lateral cartilages,  
Two alar cartilages.

The *Cartilage of the septum*, somewhat triangular in form, divides the nose into its two nostrils. It is connected above with the nasal bones and lateral cartilages; behind with the ethmoidal septum and vomer; and below with the palate processes of the superior maxillary bones. The alar cartilages and *columna* move freely upon the cartilage of the septum, being but loosely connected with it by perichondrium.

The *Lateral cartilages* are also triangular: they are connected, along the *middle line*, with the cartilage of the septum; *above*, with the nasal bones; *behind*, with the nasal processes of the superior maxillary; and *below*, with the alar cartilages.

*Alar cartilages*. — Each of these cartilages is curved in such a manner as to correspond with the opening of the nostril, to which it forms a kind of rim. The inner portion is loosely connected with the same part of the opposite cartilage, so as to form the *columna*. It is expanded and thickened at the point of the nose to constitute the *lobe*; and, upon the side, expands into the oval form of the *ala*.

Besides these, there are some small irregular cartilaginous plates, which will be discovered in the course of the dissection, but which are unworthy a separate description.

The whole of these cartilages are connected with each other, and to the bones, by perichondrium, which, from its



membranous structure, permits of the freedom of motion existing between them.

5. The *Mucous membrane*, lining the interior of the nose, is continuous with the skin externally, and with the pituitary membrane of the nasal fossæ within. Around the entrance of the nostrils it is provided with the *vibrissæ*.

6. *Vessels and Nerves*. — The *arteries* of the nose are the *lateralis nasi* from the facial, and the *nasalis septi* from the superior coronary.

Its *Nerves* are the facial, infra-orbital, and nasal branch of the ophthalmic.

NASAL FOSSÆ.

To obtain a good view of the *nasal fossæ*, the face must be divided through the nose by a vertical incision, a little to one side of the middle line.

The *Nasal fossæ* are two irregular, compressed cavities, extending backwards from the nose to the pharynx. They are bounded, *superiorly*, by the sphenoid and ethmoid bones. *Inferiorly*, by the hard palate, and in the middle line they are separated from each other by a bony septum. The *boundaries* of this cavity will be more simply expressed in a tabular form, thus: —

Nasal bones.  
Cribriform plate of ethmoid.  
Sphenoid.



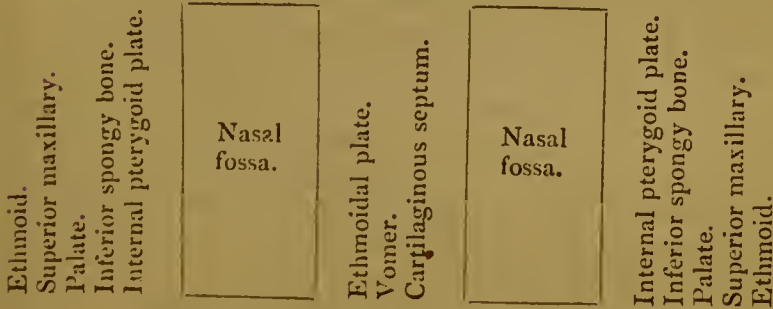

Palate process of superior maxillary bone.  
Palate process of palate bone.

Upon the outer wall of each fossa, in the dried skull, are three projecting processes, termed spongy bones. The

two superior belong to the ethmoid, the inferior is a separate bone. In the fresh fossæ these are covered with the mucous membrane, and serve to increase its surface by their projection and by their convoluted form.

The space intervening between the two superior spongy bones is the *superior meatus*; the space between the superior and middle bones is the *middle meatus*; and that between the inferior and floor of the fossa is the *inferior meatus*.

These *Meatuses* are passages which extend from before backwards, and it is in rushing through and amongst these, that the atmosphere deposits its odorant particles upon the mucous membrane.

There are several *openings* into the nasal fossæ: thus, in the *superior meatus*, are the openings of the sphenoidal and posterior ethmoidal cells; in the *middle*, the anterior ethmoidal cells, the frontal sinuses, and the antrum maxillare; and, in the inferior meatus, the termination of the nasal duct. In the dried bone there are two additional openings, the speno-palatine and the anterior palatine foramen, the former being situated in the superior, and the latter in the inferior meatus.

The *Mucous membrane* of the nasal fossæ is called *pituitary* or *Schneiderian*.\* The former name being derived from its secretion, the latter from Schneider, who was the first to shew that the secretion of the nose proceeded from the mucous membrane, and not from the brain, as was formerly imagined. It is continuous with the general pulmo-digestive mucous membrane, and may be traced through the openings in the meatuses, into the sphenoidal and ethmoidal cells, into the antrum maxillare, through the nasal duct to the surface of the eye, where it is continuous with the conjunctiva, along the Eustachian tubes into the tympanum and mastoid cells, to which it forms the lining membrane, and through the posterior nares into the pharynx and mouth, and thence through the lungs and alimentary canal.

*Vessels and Nerves.*—The *arteries* of the nasal fossæ are the anterior and posterior ethmoidal, from the

\* Conrad Victor Schneider, professor of medicine at Wittenberg. His work, entitled *De Catarrhis, &c.*, was published in 1661.

ophthalmic and spheno-palatine, and pterygo-palatine from the internal maxillary.

The *Nerves* are, the olfactory, the spheno-palatine branches of Meckel's ganglion, and the nasal branch of the ophthalmic.

The *Olfactory* is the special nerve of smell. Its bulb gives off a considerable number of branches, which pass through the cribriform foramina, and spread upon the osseous surface of the mucous membrane, some passing to the septum, and others to the superior and middle spongy bones.

The *Spheno-palatine nerves* are branches of Meckel's ganglion, which enter the fossæ through the spheno-palatine foramen, and are distributed to the mucous membrane; one branch, larger than the rest, crosses to the septum, and descends by its side to the anterior palatine canal, where it communicates with the naso-palatine ganglion. These nerves associate the organ of smell with the other organs of sense and of nutrition, by means of the sympathetic nerve.

The *Nasal nerve* enters the nasal fossæ through the most anterior of the openings in the cribriform lamella, and divides into two branches, one of which is distributed to the mucous membrane of the septum and around the nostril; the other passes between the cartilages of the nose, and is distributed to the integument on its exterior.

*Practical Observations.* — The mucous membrane is rendered an organ of smell by the contact of the odorant particles. If the secretion be deficient, the contact is not appreciable, and there is loss of smell. Or, if the membrane be swollen and thickened, there is likewise loss of smell; both of these conditions are consequences of common cold.

When hæmorrhage occurs from the mucous membrane, it may proceed to so great an extent as to endanger life. In such a case the nasal fossæ must be stopped from behind, by drawing a piece of dry sponge against the posterior nares. This is effected by introducing an instrument, carrying a curved spring with an eye at the end of it, along the inferior meatus to the pharynx. The spring is then pressed onwards, and is directed by its

curve into the posterior part of the mouth; the thread bearing the sponge is passed through the eye of the spring, and the instrument with the thread is withdrawn through the nose. The sponge is then carefully directed beneath the soft palate, and drawn gently against the posterior openings of the nose.

Growths of various kinds (polypi) proceed from the mucous membrane, and increase to a great size, impeding nasal respiration, forcing the bones out of their places, and doing great mischief. They are generally attached by a narrow pedicle, and may be removed with the polypus forceps. In performing this operation, the direction of the meatuses must be recollected, otherwise there would be danger of entangling the instrument, and pulling away one of the spongy bones.

When the tube of the stomach-pump cannot be passed through the mouth, it may be introduced into that viscus by passing it along the inferior meatus of the nose. Patients, with extensive injury to the jaws, have been nourished for a long time solely by liquid food poured into the stomach in this way.

In obstruction of the nasal duct, it is often of great consequence to introduce a probe into it from the inferior meatus. This operation should therefore be practised upon the subject.

### THE EYE, WITH ITS APPENDAGES.

The form of the eyeball is that of a sphere, having a segment of a smaller sphere ingrafted upon its anterior surface, which increases its antero-posterior diameter. The axes of the two eyeballs are parallel with each other, and do not correspond with the axes of the orbits, which are directed outwards. The optic nerves follow the direction of the orbits, and therefore enter the eyeballs to their nasal side.

The *Globe of the eye* is composed of *tunics* and *humours*. The *tunics* are three in number, the

1. Sclerotic and cornea,
2. Choroid, iris, and ciliary processes,
3. Retina and zonula ciliaris.

The *Humours* are also three : —

Aqueous,  
Crystalline (lens),  
Vitreous.

1. The *Sclerotic* and *cornea* form the external tunic of the eyeball, and give to it its peculiar form. Four-fifths of the globe are invested by the sclerotic, the remaining fifth by the cornea.

Fig. 29.\*



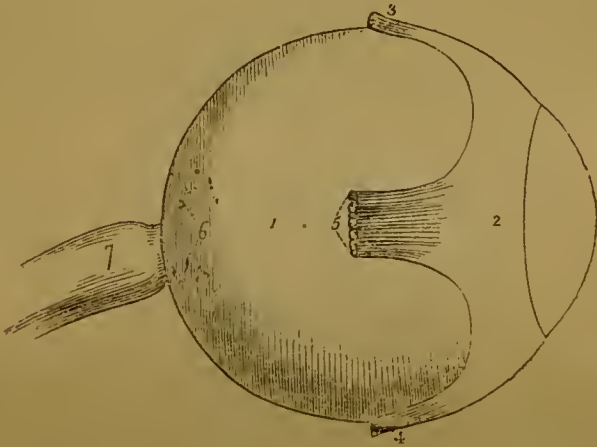

The *Sclerotic* (*fig. 29. 1. fig. 32. 1.*) (*σκληρος*, hard) is a dense fibrous membrane, thicker behind than in front. It is continuous, posteriorly, with the sheath of the optic nerve, which is derived from the dura mater, and it is pierced by that nerve as well as by the ciliary nerves and arteries. Anteriorly it presents a *bevelled edge*, which receives the cornea in the same way that a watch-glass is received by the groove in its case. Its anterior surface is covered by a thin tendinous layer, the *tunica albuginea*

\* *Fig. 29.* The external tunic of the eye.

No. 1. The sclerotic coat. 2. The tunica albuginea, formed by the expansion of the tendons of the four recti muscles. 3. The insertion of the superior rectus. 4. The insertion of the inferior rectus. 5. The insertion of the external rectus. 6. Small openings in the sclerotic for the passage of the ciliary arteries and nerves. 7. The optic nerve, which becomes constricted at its point of entrance into the globe of the eye. 8. The cornea.

(*fig. 29. 2.*), derived from the expansion of the tendons of the four recti muscles. By its posterior surface it gives attachment to the two oblique muscles. The tunica albuginea is covered, for a part of its extent, by the mucous membrane of the front of the eye, the conjunctiva. And, by reason of the brilliancy of its whiteness, gives occasion to the common expression, "The white of the eye."

At the entrance of the optic nerve, the sclerotic forms a thin *cribriform lamella* (*fig. 32. 2.*) (*lamina cribrosa*), which is pierced by a number of minute openings for the passage of the nervous filaments. One of these openings, larger than the rest, and situated in the centre of the lamella, is the *porus opticus* through which the *arteria centralis retinæ* enters the eye.

The *Cornea* (*fig. 29. 8., fig. 32. 3.*) (*corneus, horny*) is the transparent projecting layer that forms the anterior fifth of the globe of the eye. In its form it resembles a watch-glass. In structure it consists of five or six thin lamellæ, connected to each other by a delicate cellular tissue. It is covered by the conjunctiva in front, and lined by the membrane of the aqueous humour behind. By its edge, which is sharp and thin, it is received within the bevelled border of the sclerotic, to which it is very firmly attached. It is thicker than the anterior portion of the sclerotic.

The cornea is not perfectly circular, the transverse diameter being slightly greater than the vertical. This form is particularly evident in animals. The opacity of the cornea, produced by pressure on the globe, results from the infiltration of fluid into the cellular tissue connecting its layers. This appearance cannot be produced in a sound living eye.

The sclerotic and cornea are now to be dissected away from the second tunic; this, with care, may be easily performed, the only connections subsisting between them being at the circumference of the iris, the entrance of the optic nerve, and the perforation of the ciliary nerves and arteries. Pinch up a fold of the sclerotic near its anterior circumference, and make a small opening into it, then raise the edge of the tunic, and with a pair of fine scissors, having a probe point, divide the entire circumference of the sclerotic, and cut it away bit by bit. Then separate it from its attachment around the circumference

of the iris by a gentle pressure with the edge of the knife. The dissection of the eye must be conducted under water.

In the course of this dissection the *ciliary nerves* and *long ciliary arteries* will be seen passing forwards between the sclerotic and choroid, to be distributed to the iris.

2. The *Second tunic* (*fig. 30.*) of the eye-ball is formed by the *choroid* and *iris*; the *ciliary processes* being an appendage developed from its inner surface.

*Fig. 30.\**



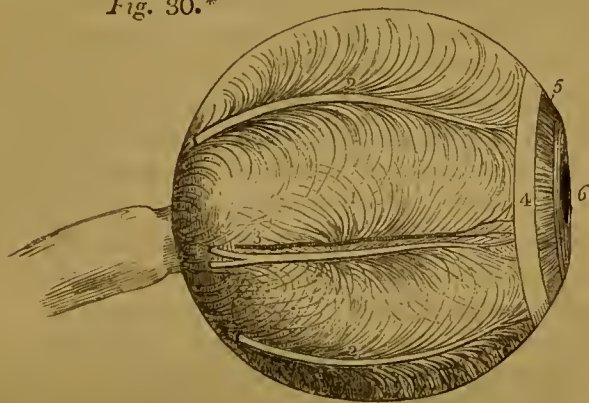

The *Choroid* † (*fig. 30. 1., fig. 32. 4.*) is a vascular membrane of a rich chocolate brown colour upon its external surface, and of a deep black colour within. It is

\* *Fig. 30.* The second tunic of the eye.

No. 1. The choroid membrane upon which are seen the curved lines marking the arrangement of the venæ vorticosæ. 2. 2. Ciliary nerves. 3. A long ciliary artery and nerve. 4. The ciliary ligament. 5. The iris; the two sets of fibres are very distinctly seen, the external, radiating towards the centre, and the internal, circular, surrounding the pupil 6.

† The word *choroid* has been very much abused in anatomical language; it was originally applied to the membrane of the fœtus called chorion, from the Greek word *χοριον*, domicilium, that membrane being, as it were, the abode or receptacle of the fœtus. *Χοριον* comes from *χωρεω*, to take or receive. Now it so happens that the chorion in the ovum is a vascular membrane of a peculiar structure. Hence the term *choroid χοριον ειδος*, like the chorion, has been used indiscriminately to signify vascular structures, as in the choroid membrane of the eye, the choroid plexus, &c., and we find Cruveilhier in his admirable work on *Anatomy*, vol. iii. p. 463., saying in a note, “*Choröide est synonyme de vasculaire.*”

connected to the sclerotic externally by an extremely fine cellular tissue, and by the passage of nerves and vessels. Internally it is in simple contact with the third tunic of the eye, the retina. It is pierced posteriorly for the passage of the optic nerve, and is connected anteriorly with the iris, ciliary processes, and junction of the cornea and sclerotic, by a dense white structure, the *ciliary ligament*, which surrounds the circumference of the iris like a ring.

The choroid membrane is composed of three layers, — 1. an *external venous*, which consists principally of veins arranged in a peculiar manner: hence they have been named *venæ vorticosæ*. The marking upon the surface of the membrane produced by these veins resembles so many centres, to which a number of curved lines converge. It is this layer which is connected with the ciliary ligament. 2. The *middle*, or *arterial layer* (*tunica Ruyschiana* \*) is formed principally of the ramifications of minute arteries, and secretes upon its surface the pigmentum nigrum. It is reflected inwards at its junction with the ciliary ligament, so as to form the ciliary processes. 3. The *internal layer* is a delicate membrane (*membrana pigmenti*) which retains the pigmentum nigrum in its place. This membrane presents a beautiful appearance beneath the microscope, being composed of regular hexagonal plates, and resembling a tessellated pavement.

In animals the pigmentum nigrum is replaced by a layer of metallic brilliancy, called the tapetum.

The *Ciliary ligament*, or circle (*fig. 30. 4., fig. 32. 5.*), is the bond of union between the external and middle tunics of the eye, and serves to connect the cornea and sclerotic with the iris and external layer of the choroid. It is also the point to which the ciliary nerves and vessels proceed previously to their distribution, and it receives the anterior ciliary arteries through the anterior margin of the sclerotic. A minute vascular canal is situated within

\* Ruysch was born at the Hague in 1638, and was appointed professor of Anatomy at Amsterdam in 1665. His whole life was employed in making injected preparations, for which he is justly celebrated. He came to the conclusion that the body was entirely made up of vessels. He died at the advanced age of 93 years.



the ciliary ligament, called the ciliary canal, or the canal of Fontana †, from its discoverer.

The *Iris* (*fig. 30. 5.*, *fig. 32. 6.*) (iris, a rainbow) is so named from its variety of colour in different individuals: it forms a septum between the anterior and posterior chambers of the eye, and is pierced in its centre by a circular opening, which is called the pupil (*fig. 30. 6.*, *fig. 32.\**). By its periphery it is connected with the ciliary ligament, and by its inner circumference forms the margin of the pupil: its anterior surface looks towards the cornea, and the posterior towards the ciliary processes and lens.

It is composed of two layers, an *anterior*, or *fibrous*, consisting of *radiating* fibres which converge from the circumference towards the centre, and have the power of dilating the pupil, and *circular*, which surround the pupil like a sphincter, and by their action produce contraction of its area. The posterior layer is of a deep purple tint, and is thence named *uvea*, from its resemblance in colour to a ripe grape.

The *Ciliary processes* may be seen in two ways, either by removing the iris from its attachment to the ciliary ligament, when a front view of the processes will be obtained, or by making a transverse section through the globe of the eye, when they may be examined from behind.

The ciliary processes consist of a number of triangular folds, formed apparently by the plaiting of the internal layer of the choroid. They are, according to Zinn, about sixty in number, and may be divided into large and small, the latter being situated in the spaces between the former. The base of each triangle is situated towards the circumference of the eye, the apex towards the centre. The periphery is connected with the ciliary ligament, and is continuous with the internal layer of the choroid. The central border is free, and rests against the circumference of the lens. The anterior surface corresponds with the uvea; the posterior receives the folds of the

† Felix Fontana, an anatomist of Tuscany. His "*Description of a New Canal in the Eye*," was published in 1778, in a letter to the Professor of Anatomy in Upsal.

zonula ciliaris between its processes, and thus establishes a connection between the choroid and hyaloid membrane. The ciliary processes are covered by a thick layer of pigmentum nigrum, which is more abundant upon them and upon the anterior part of the choroid than upon the posterior. When the pigment is washed off, the processes are of a whitish colour.

3. The *Third tunic* (*fig. 31.*) of the eye is the *retina*, which is prolonged forwards to the lens by the *zonula ciliaris*.

*Fig. 31.\**



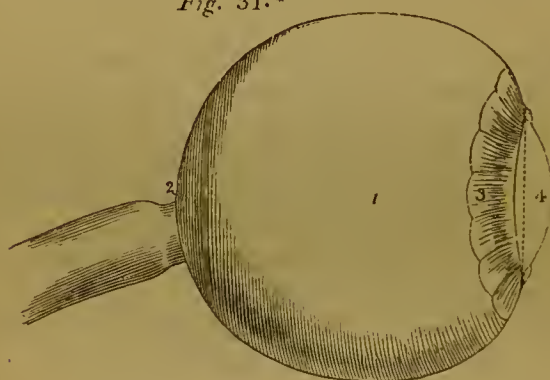

*Dissection.* — If after the preceding dissection the choroid membrane be carefully raised and removed, the eye being kept under water, the retina will be seen very distinctly.

The *Retina* (*fig. 31. 1., fig. 32. 8.*) is composed of three layers : —

<i>External,</i>	or Jacob's membrane,
<i>Middle,</i>	Nervous membrane,
<i>Internal,</i>	Vascular membrane.

*Jacob's membrane* is extremely thin, and is seen as a flocculent film when the eye is suspended in water. It is the supporting membrane to the nervous substance of the second layer. Dr. Jacob considers it a serous membrane.

The *Nervous membrane* is the expansion of the optic

\* *Fig. 31.* The third tunic of the eye.

No. 1. The retina terminating anteriorly in a scalloped border. 2. The foramen of Soemmering. 3. The zonula ciliaris. 4. The lens.

nerve, and forms a thin semi-transparent bluish white layer, which envelopes the vitreous humour, and extends forwards to the commencement of the ciliary processes, where it terminates in an abrupt scolloped margin.

The *Vascular membrane* consists of the ramifications of a minute artery, the *arteria centralis retinæ*, which pierces the optic nerve and enters the globe of the eye through the *porus opticus* in the centre of the *lamina cribrosa*. This artery may be seen very distinctly by making a transverse section of the eyeball. Its branches are continuous anteriorly with the *zonula ciliaris*.

The retina is deficient posteriorly at a spot corresponding with the axis of the globe of the eye. This spot is called the *foramen of Soemmering* \* (*fig. 31. 2.*), and is surrounded by a yellow halo, the *limbus luteus*. It exists only in animals having the axis of the eyeballs parallel with each other, as man, quadrumana, and some reptiles.

The *Zonula ciliaris* (*fig. 31. 3. fig. 32. 9.*), (*Zonula of Zinn* †) is a thin vascular layer which connects the anterior margin of the retina with the circumference of the lens. It presents upon its surface a number of small folds corresponding with the ciliary processes, between which they are received. These processes are arranged in the form of rays around the lens, and the spaces between them are stained by the *pigmentum nigrum* of the ciliary processes. They appear to derive their vessels from the vascular layer of the retina. The under surface of the *zonula* is in contact with the *hyaloid membrane*, and around the lens forms the anterior fluted wall of the *canal of Petit*.

The connection between these folds and the ciliary processes, may be very easily demonstrated by dividing an eye transversely into two portions, then raising the anterior half, and allowing the vitreous humours to separate from its attachment by its own weight. The folds

\* Samuel Thomas Soemmering is celebrated for the beautiful and accurate plates which accompany his works. The account "*De foramine centrali retinæ humanæ, limbo luteo cincto,*" was published in 1779, in the *Commentationes Soc. Reg. Scient. Göttingensis*.

† John Gottfried Zinn, professor of Anatomy in Göttingen; his "*Descriptio Anatomica Oculi Humani,*" was published in 1755; with excellent plates. It was republished by Wrisberg in 1780.

of the zonula will then be seen to be drawn out from between the folds of the ciliary processes.

The *Humours* of the eye are each provided with its proper membrane.

The *Aqueous humour* is situated in the anterior and posterior chambers of the eye.



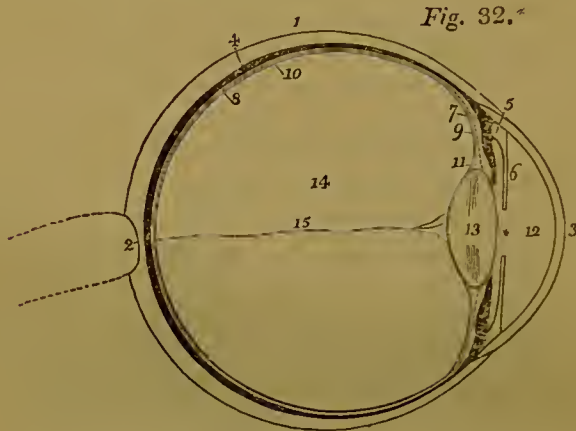

The *Anterior chamber* (fig. 32. 12.) is the space intervening between the cornea in front, and the iris and pupil behind.

The *Posterior chamber*, smaller than the anterior, is the narrow space bounded by the posterior surface of the

\* Fig. 32. A longitudinal section of the globe of the eye.

No. 1. The sclerotic, thicker behind than in front. 2. The lamina cribrosa; the thin layer of the sclerotic, which is pierced with holes for the passage of the nervous substance of the optic nerve. 3. The cornea, which is seen to be inserted into the border of the sclerotic coat. 4. The choroid membrane (the dark layer). 5. The ciliary ligament. 6. The iris. \* The pupil. 7. The ciliary processes. 8. The retina (the white layer). 9. The dotted line represents the zonula ciliaris, which is continued from the anterior border of the retina to the capsule of the lens. 10. The innermost line is the hyaloid membrane, which may be followed behind the lens. 11. The canal of Petit. 12. The anterior chamber of the eye. The narrow space between the iris and the ciliary processes and lens is the posterior chamber. 13. The lens inclosed in its capsule. 14. The posterior cavity of the globe, in which the vitreous humour is lodged. 15. A minute artery, a branch of the arteria centralis retinae, which traverses the centre of the vitreous humour to reach the capsule of the lens.



iris and pupil in front, and by the ciliary process and lens behind.

The two chambers are lined by a thin layer, the *secreting membrane of the aqueous humour*.

The *Vitreous humour* forms the principal bulk of the globe of the eye. It is enclosed in a delicate membrane, the *hyaloid* (*fig. 32. 10.*), which sends processes into its interior, forming cells in which the humour is retained. A small artery, 15., may sometimes be traced through the centre of the vitreous humour to the capsule of the lens. It is surrounded by a sheath of the hyaloid membrane, which is reflected forwards with it. This vessel is easily injected in the fœtus.

The *Crystalline humour* or *lens* (*fig. 32. 13.*) is situated immediately behind the pupil, and is surrounded by the ciliary processes, which slightly overlap its margin. It is more convex on the posterior than on the anterior surface, and is embedded in the anterior part of the vitreous humour, from which it is separated by the hyaloid membrane. It is invested by a proper capsule, which contains a small quantity of fluid called *liquor Morgagni* \*, and is retained in its place by the attachment of the zonula ciliaris.

The *lens* consists of concentric layers, of which the external are soft, the next firmer, and the central form a hardened nucleus. These layers are best demonstrated by boiling, when they separate easily from each other. Another division of the lens takes place at the same time: it splits into three triangular segments, which have the sharp edge directed towards the centre, and the base towards the circumference.

Immediately around the circumference of the lens is a triangular canal, the *canal of Petit* † (*fig. 32. 11.*), which is bounded in front by the flutings of the zonula ciliaris, behind by the hyaloid membrane, and within by the border of the lens.

\* John Baptist Morgagni was born in 1682. He was appointed professor of medicine in Bologna, and published the first part of his 'Adversaria Anatomica,' in 1706. He died in 1771.

† John Louis Petit, a celebrated French surgeon: he published several surgical and anatomical essays, in the early part of the 18th century. He died in 1750.

The **VESSELS** of the globe of the eye are the long and short and anterior ciliary arteries, and the *arteria centralis retinae*. The *long ciliary arteries*, two in number, pierce the posterior part of the sclerotic, and pass forward on each side between that membrane and the choroid, to the ciliary ligament, where they divide into two branches, which are distributed to the iris. The *short ciliary arteries* pierce the posterior part of the sclerotic coat, and are distributed to the internal layer of the choroid membrane. The *anterior ciliary* are branches of the muscular arteries. They enter the eye through the anterior part of the sclerotic, and are distributed to the iris. It is the increased number of these arteries in iritis that forms the peculiar red zone around the circumference of the cornea.

The *Arteria centralis retinae* enters the optic nerve at about half an inch from the globe of the eye, and passing through the porus opticus is distributed upon the inner surface of the retina, forming its vascular layer; one branch pierces the centre of the vitreous humour, and supplies the capsule of the lens.

The **NERVES** of the eyeball are the optic, two ciliary nerves from the nasal branch of the fifth, and the ciliary nerves from the lenticular ganglion.

*Observations.* — The sclerotic is a tunicle of protection, and the cornea a medium for the transmission of light. The choroid supports the vessels destined for the nourishment of the eye, and by its pigmentum nigrum absorbs all loose and scattered rays that might confuse the image impressed upon the retina. The iris, by means of its powers of expansion and contraction, regulates the quantity of light admitted through the pupil. If the iris be thin, and the rays of light pass through its substance, they are immediately absorbed by the uvea, and if that layer be insufficient, they are taken up by the black pigment of the ciliary processes.

In Albinos, where there is a deficiency of pigmentum nigrum, the rays of light traverse the iris and even the sclerotic, and so overwhelm the eye with light, that sight is destroyed, except in the dimness of evening, or at night.

In the manufacture of optical instruments, care is taken to colour their interior black with the same object, the absorption of scattered rays.

The transparent lamellated cornea and the humours of

the eye have for their office the refraction of the rays in such proportion as to direct the image in the most favourable manner upon the retina. Where the refracting medium is too great, as in over convexity of the cornea and lens, the image is thrown beyond the retina (presbyopia, long-sightedness); and where it is too little, the image falls short of the nervous membrane (myopia, short-sightedness). These conditions are rectified by the use of spectacles, which provide a differently refracting medium external to the eye, and thereby correct the transmission of light.

## APPENDAGES OF THE EYE.

The *Appendages of the eye* (*tutamina oculi*) are the *eyebrows, eyelids, eyelashes, conjunctiva, caruncula lachrymalis*, and the *lachrymal apparatus*.

The *Eyebrows* (*supercilia*) are two projecting arches of integument covered with short thick hairs, which form the upper boundary of the orbits. They are connected beneath with the orbicularis, occipito-frontalis, and corrugator supercillii muscles; their use is to shade the eyes from a too vivid light, or protect them from particles of dust and moisture flowing over the forehead.

The *Eyelids* (*palpebræ*) are two valvular layers placed in front of the eye, which defend it from injury by their closure. When they are drawn open they leave between them an elliptic space, the angles of which are called *canthi*. Near to the inner canthus two small projections (*fig. 33. 5.*) are observed on both lids, upon which are seen the openings of the lachrymal ducts (*puncta lachrymalia*). Hence they are named *lachrymal tubercles*.

The eyelids have, entering into their structure, *integument, orbicularis muscle, tarsal cartilages, Meibomian glands, and conjunctiva*.

The tegumentary cellular tissue of the eyelids is remarkable for its looseness and entire absence of adipose substance. It is particularly liable to serous infiltration. The fibres of the orbicularis muscle covering the eyelids, are extremely thin and pale.

The *Tarsal cartilages* are two thin lamellæ of fibro-cartilage, which give form and support to the eyelids. The *superior* (*fig. 33. 1.*) is of a semilunar form, broad in

the middle, and tapering to each extremity. Its lower border is broad and flat, its upper is thin, and gives attachment to the levator palpebræ and to the fibrous membrane of the lids.

The *Inferior fibro-cartilage* (*fig. 33. 2.*) is a narrow elliptical band situated in the substance of the lower lid. Its upper border is flat, and corresponds with the flat edge of the upper cartilage. The lower is held in its place by the fibrous membrane. The cartilages do not extend quite so far as the angles of the lids.

The *Fibrous membrane* of the lids is firmly attached to the periosteum, around the margin of the orbit, by its circumference, and to the tarsal cartilages by its central margin. It is thick and dense on the outer half of the orbit, but becomes thin to its inner side. Its use is to retain the tarsal cartilages in their place, and give support to the lids; hence it has been named the *broad tarsal ligament*.

The *Meibomian glands*\* are embedded in the internal surface of the cartilages, and are very distinctly seen on examining the inner surface of the lids. They have the appearance of parallel strings of pearls, about twenty or twenty-four upon each cartilage, and open by minute foramina (*fig. 33. 1. 2.*) upon the edges of the lids. They correspond in length with the breadth of the cartilage, and are consequently longer in the upper than in the lower lid.

Each gland consists of a single lengthened follicle or tube, into which a number of small rounded follicles open; the latter are so numerous as almost to conceal the tube by which the secretion is poured out upon the margin of the lids. They are figured, after a very careful examination, in Dr. Quain's "Elements of Anatomy." Occasionally an arch is formed between two of them, as is seen in that figure, and produces a very graceful appearance.

The edges of the eyelids are furnished with a triple row of long thick hairs, which curve upwards from the upper lid, and downwards from the lower, so that they may not interlace with each other in the closure of the eyelids, and prove an impediment to the opening of the eyes. These are the *eyelashes* (*cilia*), important organs

\* Henry Meibomius, "de Vasis Palpebrarum Novis," 1666.



of defence to the sensitive surface of so delicate an organ as the eye.

The *Conjunctiva* is the mucous membrane of the eye. It covers the whole of its anterior surface, and is then reflected upon the lids so as to form their internal layer. It is very thin, and closely adherent where it covers the cornea, and no vessels can be traced into it. Upon the sclerotica it is thicker and less adherent, and to the inner surface of the lids is connected by loose cellular tissue. It is continuous with the general pulmono-digestive mucous membrane, and sympathises in its affections, as may be observed in various diseases. From the surface of the eye it may be traced through the lachrymal ducts into the lachrymal gland, along the edges of the lids; it is continuous with the mucous lining of the Meibomian glands, and at the inner angle of the eye may be traced through the puncta lachrymalia into the lachrymal sac, and thence downwards through the nasal duct into the inferior meatus of the nose.

The *Caruncula lachrymalis* (*fig. 33. 3.*) is the small reddish body which occupies the inner angle or canthus of the eye. In health it presents a bright pink tinge, in sickness it loses its colour and becomes pale. It consists in an assemblage of mucous follicles, and is the source of the whitish secretion which so constantly forms at the inner angle of the eye. It is frequently found studded with short hairs.

Immediately to the outer side of the caruncula, is a slight duplicature of the conjunctiva, called *plica semilunaris*, which is the rudiment of the third lid of animals, the *membrana nictitans* of birds.

VESSELS AND NERVES. — The palpebræ are supplied internally with *arteries* from the ophthalmic, and externally from the facial and transverse facial. Their *nerves* are branches of the fifth and of the facial.

#### LACHRYMAL APPARATUS.

The *Lachrymal apparatus* consists of the *lachrymal gland* and *excretory ducts*, the *puncta lachrymalia* and *lachrymal sac*.

The *Lachrymal gland* (*fig. 33. 4.*) is a small flattened body having two lobes, situated at the upper and outer

angle of the eye, resting upon the eyeball by its under surface, and against the wall of the orbit by the upper. Its secretion is poured out upon the surface of the conjunctiva by seven small excretory ducts.



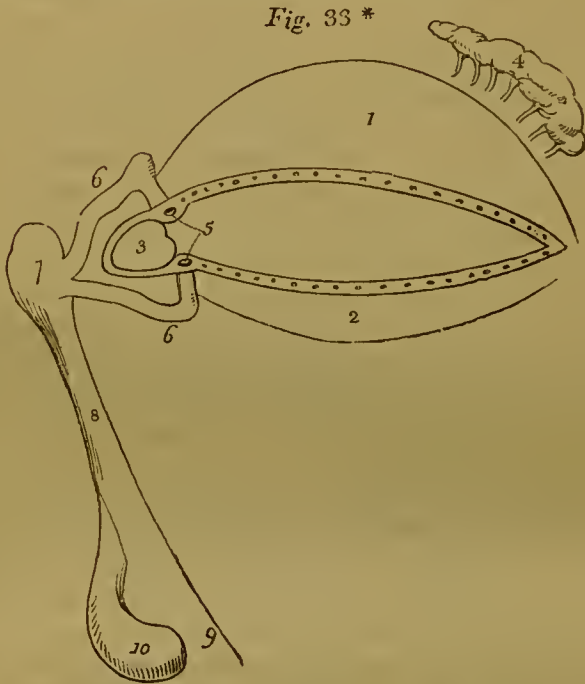

*Puncta lachrymalia.* — Near to the inner canthus are two slight projections on the edges of the eyelids. These are the lachrymal tubercles (*fig. 33. 5.*), and upon the point of each may be seen a small opening, the *punctum lachrymale*, the commencement of the corresponding lachrymal duct. From these points the *lachrymal ducts*, 6. 6., proceed to the lachrymal sac. The *superior* duct

\* *Fig. 33.* The lachrymal apparatus and tarsal cartilages of the eyelids.

No. 1. The tarsal cartilage of the upper lid. 2. The tarsal cartilage of the lower lid; — the openings along the edges of the lids are those of the Meibomian ducts. 3. The caruncula lachrymalis. 4. The lachrymal gland pouring out its secretion by seven small ducts. 5. The lachrymal tubercles with the openings of the lachrymal ducts called *puncta lachrymalia*. 6. 6. The lachrymal ducts. 7. The lachrymal sac. 8. The nasal duct. 9. Its termination in the inferior meatus of the nose. 10. The inferior turbinate bone.

first ascends, then turns suddenly inwards towards the sac, forming an abrupt angle. The inferior duct forms the same kind of angle, by descending at first, and then turning abruptly inwards. They are dense and elastic in structure, and remain constantly open, so that they act like capillary tubes in absorbing the tears from the surface of the eye. The two fasciculi of the tensor tarsi muscle are inserted into these ducts, and serve to draw them inwards.

The *Lachrymal sac* (*fig. 33. 7.*) is the upper extremity of the nasal duct, and is not more dilated than any other portion of the canal. It is lodged in the groove of the lachrymal bone, and is often distinguished internally from the nasal duct by a semilunar or circular valve. It consists of mucous membrane, but is covered in and retained in its place by a fibrous expansion, derived from the tendon of the orbicularis, which is inserted into the ridge on the lachrymal bone. It is also covered by the tensor tarsi muscle, which arises from the same ridge, and in its action upon the lachrymal ducts may serve to compress the lachrymal sac.

The *Nasal duct* (*fig. 33. 8.*) is a short canal directed downwards and backwards and a little inwards to the inferior meatus of the nose, where it terminates. It is lined by the mucous membrane, which is continuous with the conjunctiva above and the pituitary membrane of the nose below. Obstruction to this duct gives origin to the disease called *fistula lachrymalis*.

**VESSELS AND NERVES.**—The lachrymal gland is supplied with blood by the lachrymal branch of the ophthalmic artery, and with nerves by the lachrymal branch of the ophthalmic and orbital branch of the superior maxillary.

#### THE ORGAN OF HEARING.

The *Ear* is composed of three parts,—1. *external ear*; 2. *middle ear*, or *tympanum*; 3. *internal ear*, or *labyrinth*.

The *EXTERNAL EAR* consists of two portions, the *pinna* and *meatus*; the former representing a kind of funnel which collects the vibrations of the atmosphere, called sounds, and the latter a tube which conveys the vibrations to the tympanum.

The *Pinna* presents a number of folds and hollows upon its surface, which have different names assigned to them. Thus the external folded margin is called the *helix* (ἑλιξ, a fold). The elevation parallel to and in front of the helix is called *antihelix* (ἀντι, opposite). The pointed process, projecting like a valve over the opening of the ear from the face, is called the *tragus* (τραγός, a goat), probably from being sometimes covered with bristly hair like that of a goat; and a tubercle opposite to it is the *antitragus*. The lower dependent and fleshy portion of the pinna is the *lobulus*. The space between the helix and antihelix is named the *fossa innominata*. Another depression is observed on the upper extremity of the antihelix, which bifurcates and leaves a triangular space between its branches called the *scaphoid fossa*; and the large central space to which all the channels converge is the *concha*, which opens directly into the *meatus*.

The pinna is composed of *integument*, *fibro-cartilage*, and *muscles*.

The *Integument* is thin, and closely connected with the fibro-cartilage.

The *Fibro-cartilage* gives form to the pinna, and surrounds the commencement of the meatus. It is firmly attached to the external auditory process, and is deficient in the lobulus.

The proper *Muscles* of the pinna are the

Major helixis,  
Minor helixis,  
Tragicus,  
Antitragicus,  
Transversus auriculæ.

The *Major helixis* is a narrow band of muscular fibres situated upon the anterior border of the helix, just above the tragus.

The *Minor helixis* is placed upon the posterior extremity of the helix.

The *Tragicus* is a thin layer of muscular fibres, situated upon the tragus.

The *Antitragicus* arises from the antitragus, and is inserted into the posterior part of the helix.



The *Transversus auriculæ*, partly tendinous and partly muscular, extends transversely from the convexity of the concha to that of the helix, on the posterior surface of the pinna.

These muscles are rudimentary in the human ear, and deserve only the title of muscles in the ears of animals. Two other muscles are described by Mr. Tod\*, the *obliquus auris* and *contractor meatûs*, or *trago-helicus*. There are also a number of ligaments which connect the opposite borders of the fissures in the fibro-cartilage.

The *Meatus auditorius* is a canal, partly cartilaginous and partly osseous, about an inch in length, which extends inwards and a little forwards from the concha to the tympanum. It is narrower in the middle than at each extremity, and forms an oval cylinder, the long diameter being vertical; and is slightly curved upon itself, the concavity looking downwards.

It is lined by an extremely thin pouch of cuticle, which, when withdrawn after maceration, preserves the form of the meatus. Some stiff short hairs are also found in its interior, which stretch across the tube, and prevent the ingress of insects and dust. Beneath the cuticle are a number of small *ceruminous follicles*, which secrete the wax of the ear.

VESSELS AND NERVES. — The pinna is plentifully supplied with *arteries*; by the anterior auricular from the temporal, and by the posterior auricular from the external carotid.

Its *Nerves* are derived from the auricular branch of the fifth, and the auricularis magnus of the cervical plexus.

TYMPANUM. — The tympanum is an irregular bony cavity, compressed from without inwards, and situated within the petrous bone. It is bounded *externally* by the meatus and membrana tympani; *internally*, by its inner wall; and in its *circumference* by the petrous bone and mastoid cells.

The *Membrana tympani* is stretched obliquely from above downwards across the extremity of the meatus auditorius, and gives attachment by its centre and inner

\* "The Anatomy and Physiology of the Organ of Hearing," by David Tod, 1832.

surface to the handle of the malleus. It is depressed towards the centre, and is concave towards the meatus, and convex towards the tympanum. It is composed of *three layers*, an *external* cuticular, *middle* fibrous and muscular, and *internal* mucous, derived from the mucous lining of the tympanum.

The tympanum contains four small bones, *ossicula auditûs*, viz. the

Malleus,  
Incus,  
Orbicularc,  
Stapes.

The *Malleus* (*hammer*) consists of a head, neck, handle (*manubrium*), and two processes, *long* (*processus gracilis*) and *short* (*processus brevis*). It is attached by the manubrium to the membrana tympani, the extremity of the handle extending to the centre of that membrane. Its connection is effected by being inserted between the mucous lining and the fibrous and muscular layer. Its long process descends to the fissura Glaseri \*, and gives attachment to the laxator tympani muscle. Into the short process is inserted the tendon of the tensor tympani, and the head of the bone articulates with the incus.

The *Incus* (*anvil*) is named from an imagined resemblance to an anvil. It has also been likened to a bicuspid tooth, having one root longer, and widely separated from the other. It consists of two processes, which join each other nearly at right angles, and at their junction form a flattened body, which articulates with the head of the malleus. The short process is free; the long process descends nearly parallel with the handle of the malleus, and curves inwards, near to its termination, to articulate with the os orbicularc.

The *Os orbicularc* is a small spherical bone, distinct in the fœtus, but ankylosed to the long process of the incus in the adult, and appearing only as a process of that bone. It articulates with the head of the stapes.

The *Stapes* is shaped like a stirrup, to which it bears a

\* John Henry Glaser. His principal work "De Cerebro," was published in 1680 at Basle, after his death.

very close resemblance. Its head articulates with the os orbiculare, and the two branches are connected at its extremity by a flat oval-shaped plate, representing the foot of the stirrup, which fits accurately the opening from the tympanum into the vestibule, the *fenestra ovalis*. The neck of the stapes gives attachment to the stapedius muscle.

The *Muscles of the tympanum* are also four, the

Tensor tympani,  
Laxator tympani,  
Laxator tympani minor,  
Stapedius.

To these Mr. Tod has added five others, the *posterior mallei*, *superior capitis mallei*, *obliquus incudis externus posterior*, *triangularis incudis*, and *musculus*, or *structura stapedius inferior*; for the history of which we must refer the lover of minute anatomy to the work previously quoted.

The *Tensor tympani* arises from the petrous portion of the temporal bone, and from the Eustachian tube, and passes forwards in a distinct canal separated from the tube by the processus cochleariformis, to be *inserted* into the short process of the malleus.

The *Laxator tympani* arises from the spinous process of the sphenoid bone, and passes through an opening in the fissura Glaseri, to be *inserted* into the long process of the malleus.

The *Laxator tympani minor* arises from the upper margin of the meatus, and is *inserted* into the handle of the malleus.

The *Stapedius* arises from the interior of the pyramid, and escapes from its summit to be *inserted* into the neck of the stapes.

The openings in the tympanum are ten in number, *five large* and *five small*; they are the

*Large openings.*

Meatus auditorius,  
Fenestra ovalis,  
Fenestra rotunda,  
Mastoid cells,  
Eustachian tube.

*Small openings.*

Entrance of the chorda tympani,
Exit of the chorda tympani,
For the laxator tympani,
For the tensor tympani,
For the stapedius.

The opening of the *Meatus auditorius* has been already described.

The *Fenestra ovalis* (*fig. 34. 3.*) is an oval opening, situated in the upper part of the inner wall of the tympanum, directly opposite the meatus; it is the opening of communication between the tympanum and vestibule, and is closed by the foot of the stapes and by the lining membranes of both cavities.

The *Fenestra rotunda* (*fig. 34. 5.*) is somewhat triangular in its form, and situated in the inner wall of the tympanum, below and rather posteriorly to the fenestra ovalis, from which it is separated by a bony elevation, called the *promontory*, 4. It serves to communicate the tympanum with the cochlea. In the fresh subject it is closed by a proper membrane, as well as by the mucous lining of both cavities.

The *Mastoid cells* are very numerous, and occupy the whole of the interior of the mastoid process, and part of the petrous bone. They communicate by a large irregular opening (*fig. 34. 12.*) with the upper and posterior circumference of the tympanum.

The *Eustachian tube* (*fig. 34. 6.*) is a canal of communication extending obliquely between the pharynx and the anterior circumference of the tympanum. In structure it is partly fibro-cartilaginous and partly osseous, is broad and expanded at its pharyngeal extremity, and narrow and compressed at the tympanum.

*Fig. 34.\**



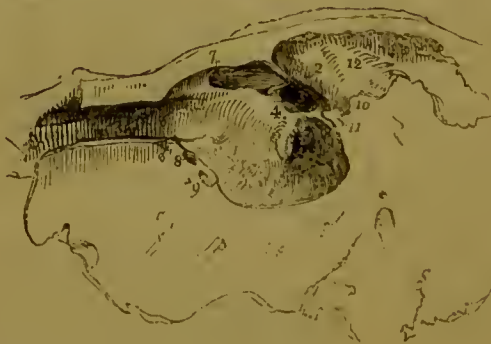

\* *Fig. 34.* The tympanum of the left ear.  
No. 1. Its inner wall. 2. A convex ridge marking the situation of the aqueductus Fallopii; the star shows its termination on the face



The *Smaller openings* serve for the transmission of the chorda tympani nerve, and three of the muscles of the tympanum.

The *Opening* (*fig. 34. 10.*) by which the *chorda tympani* enters the tympanum, is near the root of the pyramid, at about the middle of the *posterior wall*.

The *Opening of exit* (*fig. 34. 9.*) of the *chorda tympani*, is at the fissura Glaseri in the *anterior wall* of the tympanum.

The *Opening for the laxator tympani muscle* (*fig. 34. 8.*) is also situated in the fissura Glaseri, in the *anterior wall* of the tympanum.

The *Opening for the tensor tympani muscle* (*fig. 34. 7.*) is in the *anterior wall*, immediately above the opening of the Eustachian tube.

The *Opening for the stapedius muscle* is at the apex of a conical bony eminence, called the pyramid (*fig. 34. 11.*), which is situated on the *posterior wall* of the tympanum, immediately behind the fenestra ovalis.

Directly *above* the fenestra ovalis is a *rounded ridge* (*fig. 34. 2.*), formed by the projection of the *aqueductus Fallopii*.

*Beneath* the fenestra ovalis, and separating it from the fenestra rotunda, is the *promontory* (*fig. 34. 4.*), a rounded projection channelled upon its surface by three small grooves, which lodge the three tympanic branches of Jacobson's nerve.

The *Foramina* and *processes of the tympanum* may be arranged into four groups, according to their situation.

1. In the *External wall* is the *meatus auditorius*, closed by the *membrana tympani*.

of the section, in its course downwards to the stylo-mastoid foramen. 3. The fenestra ovalis. 4. The promontory. 5. The fenestra rotunda. Anteriorly (6.) is the entrance of the Eustachian tube. 7. The opening for the tensor tympani. 8. The opening for the laxator tympani; and (9.) the opening of exit for the chorda tympani nerve. Posteriorly (10.) is the opening of entrance for the chorda tympani; and (11.) the pyramid with the small opening at its apex which gives passage to the tendon of the stapedius muscle. Superiorly is a large opening (12.) leading backwards to the mastoid cells.

2. In the *Inner wall* (*fig. 34.*), from above downwards, are the

Ridge of the aqueductus Fallopii, 2.,  
Fenestra ovalis, 3.,  
Promontory, 4.,  
Grooves for Jacobson's nerve,  
Fenestra rotunda, 5.

3. In the *Posterior wall* are the

Opening of the mastoid cells, 12.,  
Pyramid, 11.,  
Opening for the stapedius,  
Apertura chordæ (entrance), 10.

4. In the *Anterior wall* are the

Eustachian tube, 6.,  
Opening for the tensor tympani, 7.,  
Opening for the laxator tympani, 8.,  
Apertura chordæ (exit), 9.

The tympanum is lined by a *vascular mucous membrane*, which invests the ossicula and chorda tympani, and forms the internal layer of the membrana tympani. From the tympanum it is reflected into the mastoid cells, which it lines throughout, and passes through the Eustachian tube to become continuous with the mucous membrane of the pharynx.

VESSELS AND NERVES. — The *Arteries* of the tympanum are derived from the internal maxillary, internal carotid, and posterior auricular.

Its *Nerves* are — 1. Minute branches of the *facial*, which are distributed to the muscles. 2. The *chorda tympani*, which leaves the facial nerve near the stylo-mastoid foramen, and arches upwards to enter the tympanum at the root of the pyramid; it then passes forwards between the handle of the malleus and long process of the incus, to the opening in the fissura Glaseri. 3. The *tympanic branches of Jacobson's nerve*, which are distributed to the membranes of the fenestra ovalis and fenestra rotunda, and to the Eustachian tube, and form a plexus by communicating with the carotid plexus and otic ganglion.

## INTERNAL EAR.

The *Internal ear* is called *labyrinth*, from the complexity of its communications, and consists of a series of cavities which are channelled through the substance of the petrous bone. It is situated between the cavity of the tympanum and the meatus auditorius internus.

The *Labyrinth* (*fig. 35.*) consists of the

Vestibule,  
Semicircular canals,  
Cochlea.

The *VESTIBULE* is a small oval cavity, situated immediately within the inner wall of the tympanum. It is named vestibule, from being, as it were, the hall of communication between the other cavities of the ear. It therefore presents a number of openings corresponding with these different cavities. They may be arranged, like those of the tympanum, into *large* and *small*.

The *Large openings* are seven in number, viz. the

Fenestra ovalis,  
Scala vestibuli,  
Five openings of the three semicircular canals.

The *Small openings* are the

Aqueductus vestibuli,  
Openings for small arteries,  
Three openings for branches of the auditory nerve.

The *Fenestra ovalis* (*fig. 34. 3. fig. 35. 2.*) is closed by the lining membrane of the vestibule, and by the foot of the stapes. It is the opening into the tympanum.

The opening of the *Scala vestibuli* is the communication between the vestibule and the cochlea.

The *Aqueductus vestibuli* is the commencement of the small canal which opens upon the posterior surface of the petrous bone. It gives passage to a small vein, which terminates in the superior petrosal sinus.

The *Openings* for the *arteries* and *nerves* are situated in the internal wall of the vestibule, and correspond with the termination of the meatus auditorius internus.

The *SEMICIRCULAR CANALS* are three bony passages which communicate with the vestibule; one is *perpendicular*

(fig. 35. 3.) in its direction, and corresponds with a tubercle upon the anterior surface of the petrous bone; another



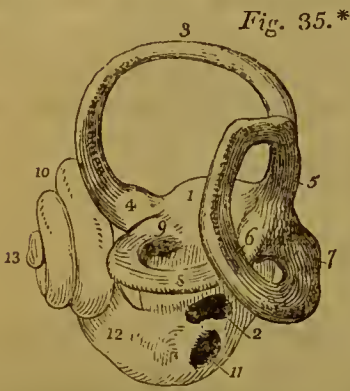

is *oblique*, 6.; and the third is *horizontal*, 8. Each canal presents a dilatation at one extremity, which is called *ampulla*, 4. 9. 7. The two undilated extremities of the perpendicular and oblique canals unite to form a single tube, 5.; all the others open singly into the vestibule, hence the *five openings* of the three canals.

The vestibule contains two sacs formed by the expansion of the auditory nerve. The larger of these is the *utricle communis*, the smaller the *sacculus proprius*. The semicircular canals contain tubes of nervous membrane, which communicate with the utricle communis, and form three dilatations corresponding with the ampullæ at the extremities of the canals. These sacs, together with the nervous tubes lodged in the canals, contain a limpid secretion, which is called *liquor of Cotunnus*. † The sacs likewise contain a calcareous deposit, which is analogous to the otolites or calcareous crystalline masses found in the vestibular sac of fishes. This deposit has been recently described by Breschet, and is called by him *Otoconite* (οὖς, ὠτός, the ear — κοῦς, dust).

The sacs and membranous canals do not completely fill

\* Fig. 35. The labyrinth of the left ear.

No. 1. The vestibule. 2. The fenestra ovalis, in its natural position, looking from the meatus auditorius externus; the entrance into the vestibule from the tympanum. 3. The perpendicular semicircular canal. 4. Its ampulla. 5. Its union with the oblique canal. 6. The oblique semicircular canal. 7. Its ampulla. 8. The horizontal semicircular canal. 9. Its ampulla. 10. The cochlea, internal to and rather in front of the vestibule. 11. The fenestra rotunda, the entrance into the scala tympani of the cochlea. 12. The canal of the cochlea leading from the fenestra rotunda to make its first turn. 13. The extremity of the canal called the cupola.

† Dominico Cotunnus, an Italian physician; his dissertation "De Aquæductibus Auris Humanæ Internæ," was published in Naples, in 1761.



the cavities of the bone, but leave a space which is occupied by another fluid, the liquor of Scarpa\* or *aqua labyrinthi*.

The vestibule and semicircular canals are lined by a thin *mucous membrane* which secretes the *aqua labyrinthi*.

The *Cochlea* (*fig. 35. 10.*) (*snail shell*) is a spiral canal, which describes two turns and a half around a central pillar which is called *modiolus*. It is situated in the anterior part of the petrous bone, its base being directed backwards and inwards, and corresponding with the termination of the cul-de-sac of the meatus auditorius internus.

The canal of the cochlea is divided into two equal parts by a thin bony lamina, *lamina spiralis*, which is wound spirally around the modiolus. The two half canals, thus formed, are called *scala tympani* and *scala vestibuli*.

At the apex of the cochlea the two scalæ communicate and form a dilated cavity, which is termed the *cupola* (*fig. 35. 13.*). The *Lamina spiralis* is not continued entirely across the canal of the cochlea, but is completed by the mucous membrane which lines its interior. Near to the termination of the *scala tympani* is the opening of a small canal, *aqueductus cochleæ*, which passes backwards to the jugular fossa. It transmits a small vein from the cochlea, which opens into the commencement of the internal jugular vein.

The cavity of the cochlea is lined throughout by a thin mucous membrane, which is continuous with that of the vestibule, but which closes the fenestra rotunda. It is filled with the *aqua labyrinthi*.

The *Openings* into the cochlea are, the fenestra rotunda from the tympanum, the opening into the vestibule, the *aqueductus cochleæ*, and the openings for the branches of the auditory nerve.

AUDITORY NERVE. — When the auditory nerve reaches the extremity of the meatus auditorius internus, it divides into two branches, 1. The larger or *anterior* to the cochlea.

\* Antonio Scarpa is celebrated for several beautiful surgical and anatomical monographs; as, for example, his work on "Aneurism," "De Auditu et Olfactu," &c. An account of the *aqua labyrinthi* will be found in his anatomical observations, "De Structurâ Fenestræ Rotundæ, et de Tympano Secundario."

2. The smaller or *posterior* to the vestibule and semicircular canals.

The *Anterior branch* divides into a number of minute filaments which pierce the base of the cochlea, and expand in its mucous lining: others enter the modiolus, which is hollowed into canals, to receive them, and pass off through small openings in its circumference to expand in the mucous membrane covering the lamina spiralis.

The *Posterior or vestibular portion* of the nerve divides into three branches, which are distributed—1. The larger to form the utriculus communis, and the membranous tubes of the perpendicular and horizontal canals. 2. To form the sacculus proprius. 3. The smallest to form the membranous tube of the oblique canal.

The *Arteries* of the labyrinth are derived principally from the auditory branch of the inferior cerebellar artery.

#### ORGAN OF TASTE.

The *Tongue* is composed of muscular fibres, which are distributed in layers arranged in various directions: thus some are disposed *longitudinally*, others *transversely*, others again *obliquely* and *vertically*. Between the muscular fibres is a considerable quantity of adipose substance.

The *tongue* is *connected* posteriorly with the os hyoides by muscular attachment, and to the epiglottis by mucous membrane, forming the three folds which are called *fræna epiglottidis*. On either side it is held in connection with the lower jaw by mucous membrane, and in front a fold of that membrane is formed beneath its under surface, which is named *frænum linguæ*.

The surface of the tongue is covered by a dense layer analogous to the corium of the skin, which gives support to the papillæ. A *raphé* marks the middle line of the organ, and divides it into symmetrical halves.

The *Papillæ* of the *tongue*, are the

- Papillæ circumvallatæ,
- conicæ,
- filiformes,
- fungiformes.

The *Papillæ circumvallatæ* are of large size, and from

fifteen to twenty in number. They are situated on the dorsum of the tongue near its root, and form a row upon each side, which meets its fellow at the middle line, like the two branches of the letter A. They resemble cones attached by the apex to the bottom of a cup-shaped depression: hence they are also named *papillæ calyciformes*. This cup-shaped cavity forms a kind of fossa around the papillæ, hence their name *circumvallatæ*.

At the meeting of the two rows of these papillæ upon the middle of the root of the tongue, is a deep mucous follicle called *foramen cæcum*.

The *Papillæ conicæ* and *filiformes* cover the whole surface of the tongue in front of the *circumvallatæ*, but are most abundant upon its tip. They are conical and filiform in shape, and have their points directed backwards.

The *Papillæ fungiformes* are irregularly dispersed over the dorsum of the tongue, and are easily recognised amongst the other papillæ by their rounded heads and larger size.

Behind the *papillæ circumvallatæ*, at the root of the tongue, are a number of *mucous glands*, which open upon the surface. They have been improperly described as papillæ by some authors.

The papillæ are covered with cuticle, which forms minute sheaths around them. The cuticular sheaths become enormously enlarged and lengthened in some fevers. Dr. Henle\*, of Berlin, has recently shown the cuticular covering, or epithelium, to be formed of irregularly quadrilateral scales, having a nucleus in the centre of each.

**VESSELS AND NERVES.**—The tongue is abundantly supplied with blood by the lingual arteries.

The *Nerves* are three in number, and of large size—  
1. The *gustatory* branch of the fifth, which is distributed to the papillæ, and is the nerve of common sensation.

\* *Symbolæ ad Anatomiam Villorum Intestinalium, imprimis eorum Epithelii, &c.*, by Dr. J. Henle, Berlin, 1837. The author had an opportunity of comparing his own personal observations upon the increased secretion of cuticle around the papillæ of the mucous membrane in some diseases, with those of Dr. Henle, during his late visit with Professor Müller in London.

2. The *glosso-pharyngeal*, which is distributed to the mucous membrane, follicles, and glands of the tongue, and has been shown by the experiments of Panizza to be the true nerve of taste. This nerve also associates the tongue with the pharynx and larynx. 3. The *lingual*, which is the motor nerve of the tongue, and is distributed to the muscles.

The *Mucous membrane*, which invests the tongue, is continuous with the cutis along the margins of the lips. On either side of the *frænum linguæ*, it may be traced through the sublingual ducts into the sublingual glands, and along Wharton's \* ducts into the submaxillary glands; from the sides of the cheeks it passes through the openings of Stenon's † ducts to the parotid gland; in the fauces, it forms the assemblage of follicles called tonsils, and may be thence traced downwards into the larynx and pharynx, where it is continuous with the general pulmono-digestive mucous membrane.

Beneath the mucous membrane of the mouth are a number of small *glandular granules*, which pour their secretion upon the surface. A considerable number of them are situated within the lips, in the palate, and in the floor of the mouth. They are named from the position which they may chance to occupy, *labial, palatine glands, &c.*

#### ORGAN OF TOUCH.

The *Skin* is composed of three layers: viz. the

Cutis,  
Rete-mucosum,  
Cuticle.

The *Cutis* (dermis) or true skin covers the entire surface of the body, and is continuous with the mucous membrane which lines its cavities. It consists of two layers, a deep one called *corium*, and a superficial or *papillary layer*.

\* Thomas Wharton, an English physician, devoted considerable attention to the anatomy of the various glands: his work, entitled "Adenographia," &c. was published in 1656.

† Nicholas Stenon, a Danish anatomist: he was made professor in Copenhagen in 1672.



The *Corium* (fig. 36. 1.) is the base of support to the skin, and owes its density of structure to an interlacement of fibrous bands which form a firm and elastic web.

Fig. 36.\*



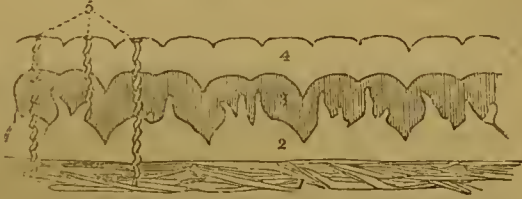

On its under surface it presents a number of areolæ, in which are lodged cells of adipose tissue. It is connected by this surface with the general superficial fascia of the body.

On the upper surface, the fibres are more closely aggregated, and form a smooth plane for the support of the papillary layer.

The corium differs very much in thickness in different parts of the body; thus, on the lips, eyelids, and scrotum, it is extremely thin. On the head, back, soles of the feet, and palms of the hands, it is very thick, and on the more exposed parts of the body it is much thicker than on those which are protected.

The *Papillary layer* (fig. 36. 2.) is soft, and formed by minute papillæ which cover every part of its surface. On the body generally, the papillæ are irregular in their form and distribution: they are best seen in the palm of the hand or sole of the foot, where they are distributed in linear ridges, as is indicated by the linear markings on the cuticle.

In these situations each papilla resembles a molar tooth, having four tubercles, one of them being generally longer than the others. Between each of the papillæ is the opening for the perspiratory duct.

The papillæ beneath the nail have a peculiar arrangement and structure. At the root of the nail the papillæ

\* Fig. 36. A section of the skin.

No. 1. The corium. 2. The papillary layer of the cutis. 3. The rete mucosum modelled upon the papillæ. 4. The cuticle. 5. Spiral sweat ducts, opening at the pores upon the ridges of the cuticle.

are numerous, but small and very vascular; opposite to the part of the nail called *lunula*, they are scarcely raised above the surface, and less vascular, but beyond this point they form lengthened vascular plicæ, which afford a large surface for secretion. These lengthened papillæ deposit the horny secretion in longitudinal lamellæ, which give to the nail the ribbed appearance it presents on its surface.

**VESSELS AND NERVES.**—The papillæ are abundantly supplied with vessels and nerves, the former to enable them to perform the office of secretion in the production of the cuticle, the latter to give them the sensibility necessary to an organ of touch.

The *Rete mucosum* (*fig. 36. 3.*) is a distinct layer, interposed between the cuticle and cutis, and is the seat of the colour in the negro and the darker tribes of mankind. The name *rete mucosum* given to it by Malpighi conveys a very inaccurate notion of its structure, for it is neither a network, nor is it mucous. It is thin upon the general surface of the body, but is thick in the palm of the hand and sole of the foot, where it may be easily separated as a distinct layer. Examined beneath the microscope, it is seen to be moulded accurately upon the papillæ, being thick in the spaces between these, and thin over their convexities; hence arises the appearance of a network. In the *rete mucosum* from the hand, these depressions are seen to be arranged in a linear series, as are the papillæ; in other situations they are more irregular, but correspond always with the distribution of the papillæ. There is no *rete mucosum* beneath the nails.

The colouring particles are situated in the *rete mucosum*, and are most abundant upon the ridges which correspond with the furrows between the papillæ.

**VESSELS AND NERVES.**—The *rete mucosum* has been injected by Mr. Cruikshank, and in a case of small-pox by Sir Astley Cooper. No nerves have been traced into the substance of the *rete*.

The *Cuticle* (*fig. 36. 4.*) (epidermis, scarf-skin) is the horny unorganised lamella secreted by the cutis, which covers and protects the entire surface of the more delicate layers of the skin. At the entrance to the cavities it is continuous with the epithelium or cuticular covering of the mucous membrane.

In situations exposed to pressure, as the palm of the hand and sole of the foot, it is very thick; on other parts it forms only a thin layer. The cuticle is marked on the surface by a network of lines: these are more numerous and larger near to joints, where they form deep wrinkles on account of the inelastic nature of its structure. Their appearance differs in different regions of the body, but every where depends upon the same cause, the inelasticity of the cuticle.

Upon the palms of the hands and soles of the feet the cuticle presents a number of linear elevations which correspond with the rows of papillæ in those parts. This is particularly evident upon the tips of the fingers where there is a circular arrangement of papillæ.

Upon the inner surface of the cuticle a number of depressions and linear furrows are seen corresponding with the projections of the papillæ. A number of conical processes are also observed on this surface, which correspond with the passage of hairs through the cuticle, and with the openings of the perspiratory ducts.

The *openings in the cuticle* are the *pores* or openings for the perspiratory ducts, the openings for the passage of the hairs, and those of the sebaceous follicles.

The *APPENDAGES TO THE SKIN* are the *nails, hairs, sebaceous follicles, and perspiratory ducts.*

The *Nails* are parts of the cuticle secreted in the same manner, composed of the same material, but disposed in a peculiar way to serve an especial purpose — the protection of the tactile extremities of the fingers. The white semilunar mark at the base of the nail is called the *lunula*. The cuticle is closely connected with it all round, and in maceration the nail comes off with that layer.

The *Hairs* have a very different structure and arrangement from that of the nails: they grow by roots which are implanted in the corium, and traverse the papillary layer, the rete mucosum, and the cuticle, to reach the surface. As they pass through the rete mucosum and cuticle, they receive a reflected covering from each, and the cuticle is closely adherent around the cylinder of the hair before it emerges from the surface.

The hair is homogeneous in structure, having no canal

in its interior : it is supplied with the means of nutrition by the vessels at its root.

The *Sebaceous follicles* are abundant in some parts of the skin, as in the armpits, the nose, &c. They are small perpendicular pouches secreting a peculiar oily matter, and lined by a thin layer of cuticle.

The *Perspiratory ducts* (*fig. 36. 5.*) are spiral tubes commencing apparently in the corium, and proceeding upwards between the papillæ, to terminate by open pores upon the surface of the cuticle. They are easily seen by examining with the microscope a thin section of skin made perpendicularly to the surface. Their origin is not yet clearly made out. Breschet asserts that they proceed from distinct globular glands. Analogy is opposed to his view, but we have not yet succeeded in ascertaining their origin satisfactorily. If a portion of skin be scalded with hot water, and the cuticle raised, the perspiratory ducts may be seen most distinctly extended in straight lines between the separating layers.

The *Pores* are best observed during perspiration, when the fluid is seen oozing through their minute openings. In the hand and sole of the foot they are easily seen by the naked eye without this assistance. They are disposed at regular distances along the ridges of the cuticle, and give rise to the appearance of lines cutting the ridges transversely.

#### ORGAN OF VOICE.

Although not an organ of sense, the larynx is very important as an organ of relation : we have therefore given it a place in this chapter.

The *Larynx* is situated at the forepart of the neck between the trachea and the base of the tongue. It is composed of *cartilages, ligaments, muscles, vessels, and nerves, and mucous membrane.*

The *Cartilages* are, the

9  
Thyroid,  
Cricoid,  
Two Arytenoid,  
Epiglottis.

3 simple  
3 paired

{ Santorini cornicula  
{ Wrisberg corniform



Thus to old fashioned Carat

The *Thyroid* ( $\thetaυρεια$  —  $ειδος$ , like a shield) is the largest cartilage of the larynx: it consists of two lateral portions or *alæ*, which meet at an acute angle in front, and form the projection which is known by the name of *pomum Adami*. Where the *pomum Adami* is prominent, a bursa mucosa is often found between it and the skin.

Each ala is quadrilateral, and forms a rounded border posteriorly, which terminates above, in the *superior cornu*, and below, in the *inferior cornu*.

Upon the side of the ala is an *oblique line*, into which the sterno-thyroid muscle is inserted, and from which the thyro-hyoid takes its origin. Behind this is a vertical line which gives origin to the inferior constrictor muscle.

In the receding angle formed by the meeting of the two alæ upon the inner side of the cartilage, and near to its lower border, are attached the epiglottis, the chordæ vocales, the thyro-arytenoid, and thyro-epiglottidean muscles.

The *Cricoid* ( $κρικος$  —  $ειδος$ , like a ring) is a ring of cartilage, narrow in front and broad behind, where it is surmounted by *two rounded surfaces*, which articulate with the arytenoid cartilages. Upon the middle line, posteriorly, is a *vertical ridge* which gives attachment to the œsophagus. On each side of the ridge are the depressions which lodge the crico-arytenoidei postici muscles. On either side of the ring is a *glenoid cavity*, which articulates with the inferior cornu of the thyroid cartilage.

The *Arytenoid cartilages* ( $αρταινα$ \*, a pitcher), two in number, are triangular in form. They are broad below, where they articulate with the upper border of the cricoid, and give attachment to the crico-arytenoidei postici, crico-arytenoidei laterales, and thyro-arytenoidei muscles, and chordæ vocales; and pointed above, where they articulate with two little curved cartilages, called *cornicula aryngis* (*capitula laryngis*). On the posterior surface they are concave, and lodge the arytenoideus muscle.

\* This derivation has reference to the appearance of both cartilages seen together and covered by mucous membrane. In animals, which are the principal subjects of dissection among the ancients, the opening of the larynx with the arytenoid cartilages bears a striking resemblance to the mouth of a pitcher having a large spout.

The *Epiglottis* (ἐπιγλωττίς, upon the tongue) is a fibro-cartilage of a yellowish colour, studded with a number of small mucous glands, which are lodged in shallow pits upon its surface. It is shaped like a cordate leaf, and is placed immediately in front of the opening of the larynx, which it closes completely when the larynx is drawn up beneath the base of the tongue. It is attached by its point to the *receding angle*, between the two alæ of the thyroid cartilage.

Two small cartilaginous tubercles (cuneiform) are often found in the folds of the mucous membrane which bound the opening of the larynx laterally.

LIGAMENTS. — The *ligaments* of the larynx are numerous, and may be arranged into four groups: 1. Those which articulate the thyroid with the os hyoides. 2. Those which connect it with the cricoid. 3. Ligaments of the arytenoid cartilages. 4. Ligaments of the epiglottis.

1. The ligaments which connect the thyroid cartilage with the os hyoides are three in number.

The two *Thyro-hyoidean ligaments* pass between the superior cornua of the thyroid and the extremities of the greater cornua of the os hyoides: a sesamoid bone is found in each.

The *Thyro-hyoidean membrane* is a broad membranous layer, occupying the entire space between the thyroid cartilage and os hyoides. It is pierced by the superior laryngeal nerve and artery.

2. The ligaments connecting the thyroid to the cricoid cartilage are also three in number:—

Two *Capsular ligaments*, with their synovial membranes, which form the articulation between the inferior cornua of the thyroid and the sides of the cricoid, and the *crico-thyroidean membrane*, through which the operation of laryngotomy is performed. The latter is sometimes crossed by a small artery.

3. The ligaments of the arytenoid cartilages are four in number:—

Two *Capsular ligaments* and synovial membranes, which articulate the arytenoid cartilages with the cricoid; and the *thyro-arytenoid ligaments*, or *chordæ vocales*, which pass backwards from the receding angle of the thyroid

} vocal process  
{ muscular process

cartilage, near to its lower border, to be inserted into the bases of the arytenoid cartilages. The space between these two ligaments is the glottis, or rima glottidis.

4. The ligaments of the epiglottis are five in number:—

1. Three folds of mucous membrane, one at the middle, and one at each side, called *fræna epiglottidis*, which hold the epiglottis back to the tongue. 2. *Epiglottohyoidean ligament*, which connects the epiglottis to the posterior surface of the os hyoides. 3. The ligament which attaches the epiglottis to the receding angle of the thyroid cartilage.

The MUSCLES of the larynx are eight in number: the five larger are the muscles of the chordæ vocales and rima glottidis; the three smaller are muscles of the epiglottis.

The five muscles of the chordæ vocales and rima glottidis are the

Crico-thyroid,  
Crico-arytenoideus posticus,  
Crico-arytenoideus lateralis,  
Thyro-arytenoideus,  
Arytenoideus.

The *Crico-thyroid* muscle arises from the anterior surface of the cricoid cartilage, and is inserted into the lower and inner border of the thyroid.

The *Crico-arytenoideus posticus* arises from the depression on the posterior surface of the cricoid cartilage, and is inserted into the base of the arytenoid.

The *Crico-arytenoideus lateralis* arises from the upper border of the side of the cricoid, and is inserted into the base of the arytenoid cartilage.

The *Thyro-arytenoideus* arises from the receding angle of the thyroid cartilage, close to the outer side of the chorda vocalis, and passes backwards parallel with the chord, to be inserted into the base of the arytenoid cartilage.

The *Arytenoideus* muscle occupies the posterior concave surface of the arytenoid cartilages, between which it is stretched. It consists of several planes of transverse and oblique fibres: hence it was formerly considered as

several muscles, under the names of *transversi* and *obliqui*.

The three muscles of the epiglottis are the

Thyro-epiglottideus,  
Aryteno-epiglottideus superior,  
Aryteno-epiglottideus inferior (Hilton's muscle).

The *Thyro-epiglottideus* appears to be formed by the upper fibres of the thyro-arytenoideus muscle: they spread out upon the external surface of the sacculus laryngis, on which they are lost; a few of the anterior fibres being continued onwards to the side of the epiglottis.

The *Aryteno-epiglottideus superior* consists of a few scattered fibres, which pass forwards in the fold of mucous membrane, forming the lateral boundary of the entrance into the larynx, from the apex of the arytenoid cartilage to the side of the epiglottis.

The *Aryteno-epiglottideus inferior*. — This muscle was discovered by Mr. Hilton, and is very important in relation to the sacculus laryngis, with which it is closely connected. It may be found by raising the mucous membrane immediately above the ventricle of the larynx. It *arises* by a narrow and fibrous origin from the arytenoid cartilage, just above the attachment of the chorda vocalis; and passing forwards, and a little upwards, expands over the upper half, or two thirds of the sacculus laryngis, and is *inserted* by a broad attachment into the side of the epiglottis.

**ACTIONS.** — The crico-thyroid and arytenoid muscles are *contractors* of the rima glottidis: the crico-arytenoideus posticus and lateralis, and the thyro-arytenoideus, are *dilators*.

The crico-thyroid muscles elongate, and thereby bring together the chordæ vocales, by drawing the thyroid cartilage downwards and forwards; their posterior attachment at the arytenoid cartilages being fixed. The arytenoid muscle approximates the arytenoid cartilages, and consequently the chordæ vocales, directly.

The crico-thyroidci postici being attached to the outer side of the base of the arytenoid cartilages, draw them



from each other, and stretch the chordæ vocales. The crico-arytenoidei laterales draw the arytenoid cartilages from each other, but relax the chordæ vocales; and the thyro-arytenoidei increase the width of the glottis, by directly relaxing the chordæ vocales.

The thyro-epiglottideus acts principally by compressing the glands of the sacculus laryngis and the sac itself: by its attachment to the epiglottis it would act feebly upon that valve. The aryteno-epiglottideus superior serves to keep the mucous membrane of the sides of the opening of the glottis tense, when the larynx is drawn upwards, and the opening closed by the epiglottis. Of the aryteno-epiglottideus, the "functions appear to be," writes Mr. Hilton, "to compress the subjacent glands which open into the pouch; to diminish the capacity of that cavity, and change its form; and to approximate the epiglottis and the arytenoid cartilage."

*Mucous membrane.* — The larynx is lined by the mucous membrane, which is continued from the mouth and pharynx, and prolonged onwards through the trachea and bronchi to the bronchial cells. The chordæ vocales form two horizontal projections of the mucous membrane, and constitute the lateral boundaries of the *glottis*, or *rima glottidis*. Immediately above the horizontal projection of the chorda vocalis, at each side, is a depressed fossa, the *ventricle of the larynx*. The superior boundary of the ventricle is an arched border of mucous membrane, which is very incorrectly termed the *superior chorda vocalis*. If the rounded extremity of a probe be introduced into the ventricle of the larynx, and then directed upwards, it will enter a considerable pouch, which has been recently described by Mr. Hilton with great care, as the *sacculus laryngis*.\* From the ventricle of the larynx the sacculus

\* This sac was discovered and described by Mr. Hilton before he was aware that it had already been pointed out by the older anatomists. We ourselves made a dissection, which we still possess, of the same sac in an enlarged state during the month of August 1837, without any knowledge either of Mr. Hilton's labours, or Morgagni's account. The sac projected considerably above the upper border of the thyroid cartilage, and the extremity had been snipped off on one side in the removal of the muscles. The larynx was presented to us by Dr. George Moore of Camberwell: he had obtained it from a child who died of bronchial disease; and he conceived that this pecu-

is continued upwards, nearly as high as the upper border of the thyroid cartilage, and sometimes beyond it. When dissected from the interior of the larynx, it is found covered by the aryteno-epiglottideus muscle and a fibrous membrane, which is attached to the superior chorda vocalis below; to the epiglottis in front; and to the upper border of the thyroid cartilage above. If examined from the exterior of the larynx, it will be seen to be covered by the thyro-epiglottideus muscle. On the surface of its mucous membrane are the openings of sixty or seventy small follicular glands, which are situated in the sub-mucous tissue, and give its external surface a rough and ill-dissected appearance. This mucous secretion is intended for the lubrication of the chordæ vocales, and is directed upon them by two small valvular folds of mucous membrane, which are situated at the entrance of the sacculus.

The *Entrance of the larynx* is formed by two folds of mucous membrane, stretched between the apices of the arytenoid cartilages and the sides of the epiglottis. The arytenoid glands and superior aryteno-epiglottidean muscles are situated within these folds.

The GLANDS of the larynx are, 1. The *epiglottic*—most improperly named—for it consists merely of a mass of fat situated between the convexity of the epiglottis and the thyro-hyoid membrane; 2. The *arytenoid* glands, some small granules found in the folds of mucous membrane near the apex of the arytenoid cartilage.

VESSELS AND NERVES.—The *arteries* of the larynx are derived from the superior and inferior thyroid. The *nerves*

---

liar disposition of the mucous membrane might explain some of the symptoms by which the case was accompanied. Cruveilhier made the same discovery in equal ignorance of Morgagni's description, for we read in a note at page 677. vol. ii. of his *Anatomie Descriptive*,—“J'ai vu pour la première fois cette arrière cavité chez un individu affecté de phthisie laryngée, où elle était très-développée. Je fis des recherches sur le larynx d'autres individus, et je trouvai que cette disposition était constante. Je ne savais pas alors que Morgagni avait indiqué et fait représenter la même disposition.” Cruveilhier compares its form very aptly to a “*Phrygian casque*,” and Morgagni's figure, *Advers.* 1. *Epist.* *Anat.* 8. plate 2. fig. 4., has the same appearance. But neither of these anatomists notice the follicular glands described by Mr. Hilton.

are the superior laryngeal and recurrent laryngeal ; both branches of the pneumogastric. The two nerves communicate with each other freely ; but the superior laryngeal is distributed principally to the mucous membrane at the entrance of the larynx ; the recurrent, to the muscles.

In children, and in the female, the larynx is less developed than in the adult male ; the thyroid cartilage forms a more obtuse angle, and is less firm : in the male the angle is acute, and the cartilages often converted into bone.

The TRACHEA extends from opposite the fifth cervical vertebra to opposite the third dorsal, where it divides into the two bronchi. The *right bronchus*, larger than the left, passes off nearly at *right angles*, to the upper part of the corresponding lung. The *left* descends *obliquely*, and passes beneath the arch of the aorta, to reach the left lung.

The *Trachea* is composed of

Fibro-cartilaginous rings,  
Fibrous membrane,  
Mucous membrane,  
Muscular fibres,  
Glands.

The *Fibro-cartilaginous rings* are from fifteen to twenty in number, and extend for two-thirds around the cylinder of the trachea. They are deficient at the posterior part, where the tube is completed by fibrous membrane. The last ring has usually a triangular form in front. The rings are connected to each other by a membrane of *yellow elastic fibrous tissue*, which in the space between the extremities of the cartilages, posteriorly, forms a distinct layer.

The *Muscular fibres* form a thin layer, extending transversely between the extremities of the cartilages. On the posterior surface they are covered in by a cellulofibrous lamella, in which are lodged the *tracheal glands*. These are small flattened ovoid bodies, situated in great number between the fibrous and muscular layers of the membranous portion of the trachea, and also between the

two layers of elastic fibrous tissue connecting the rings. They pour their secretion upon the mucous membrane.

### *Thyroid Gland.*

The *Thyroid gland* consists of two lobes, which are situated one on each side of the trachea, and are connected with each other by means of an *isthmus*, which crosses its upper rings. There is considerable variety in the situation and breadth of this isthmus; which should be recollected in the performance of operations upon the trachea. The gland is larger in young subjects, and in females, than in the adult and males. It is the seat of an enlargement called bronchocele, goitre, or the Derbyshire neck.

A muscle is occasionally found connected with its upper border or with its isthmus, and attached, superiorly, to the body of the os hyoides. It was named by Soemmering the "*Levator glandulæ thyroideæ*."

*Vessels and Nerves.* — It is abundantly supplied with blood by the superior and inferior thyroid arteries. Sometimes an additional artery is derived from the arteria innominata, and ascends upon the front of the trachea to be distributed to the gland. The wound of this vessel in tracheotomy, might be fatal to the patient.

The *Nerves* are derived from the superior laryngeal and sympathetic.



## CHAPTER VIII.

## ABDOMEN.

THE dissection of the abdomen is to be commenced by making three incisions : — The first, *vertical*, in the middle line, from over the lower part of the sternum to the pubes ; the second, *oblique*, from the umbilicus, upwards and outwards, to the outer side of the chest, as high as the fifth or sixth rib ; and the third, *oblique*, from the umbilicus, downwards and outwards, to the middle of the crest of the ilium. The three flaps included by these incisions should then be dissected back in the direction of the fibres of the external oblique muscle, beginning at the angle of each. In the two upper flaps, the integument and superficial fascia should be dissected off together, so as to show the muscle at once. The integument alone should be dissected from the lower flap, leaving the superficial fascia. Between the two layers of the superficial fascia, at the lower part of the abdomen, is the *superficial epigastric artery and vein* ; and, near the crest of the ilium, some branches of the *superficial circumflex ilii artery and vein*. When these have been examined, the superficial fascia may be removed from the lower part of the aponeurosis of the muscle. In turning back the flaps, several superficial nerves will be cut across ; these are cutaneous branches of the lower intercostal and lumbar nerves. If the flaps be in the way, they may be removed altogether. One side of the abdomen should be dissected exclusively for the muscles ; the other should be reserved for studying the relations of hernia.

The *Muscles of the abdomen* are the

External oblique, descendens,  
 Internal oblique, ascendens,  
 Cremaster,  
 Transversalis,  
 Rectus,  
 Pyramidalis,  
 Quadratus lumborum.

If the external oblique muscle be dissected on both sides, a white tendinous line will be seen along the middle of the abdomen, extending from the ensiform cartilage to the pubis: this is the *linea alba*. A little external to it, on each side, two curved lines will be observed extending from the sides of the chest to the pubis, and bounding the recti muscles: these are the *lineæ semilunares*. Some transverse lines, *lineæ transversæ*, three or four in number, connect the *lineæ semilunares* with the *linea alba*.

The *Linea semilunaris* was the situation formerly chosen for the operation of tapping the abdomen in dropsy, *paracentesis abdominis*. But being merely the outer margin of a muscle, it is liable to alter its position with the expansion to which the whole of the abdominal muscles are subjected in that disease. The rectus may, in this way, be spread over the whole anterior half of the abdomen, and the *linea semilunaris* become so much displaced as hardly to be discerned by external examination. Again, the sheath of the rectus contains a large artery (*epigastric*); and with the increased breadth of the muscle, this also changes its course. In a few instances the artery has been wounded in consequence of this change of position, and the operation in the *linea semilunaris* is, therefore, altogether abandoned.

*Ventral hernia* may occur in the course of this line.

The *Linea alba* is now selected for the operation of *paracentesis abdominis*. Being in the middle line it cannot change its place by distension, and there is no risk of wounding an artery. The spot selected for the operation is usually midway between the umbilicus and pubis. It is performed by making a small incision with a bistoury through the integument and superficial fascia, and then introducing the trochar.

This line is also the seat of operation for *puncturing the bladder* above the pubis; which is performed in the same manner as *paracentesis abdominis*.

The *High operation for lithotomy*, a practice wholly disused in this country, has also its seat in the *linea alba*.

The *Cæsarian section* for opening the uterus and removing the fœtus, an operation which is now becoming

frequent, in consequence of success, is also practised in the linea alba.

Moreover, a weakening of the linea alba, from over-distension, or congenital deficiency, gives rise to the protrusion of intestine at the umbilicus, called *umbilical hernia*.

Deficiencies of development also occur in this line, in which some of the abdominal viscera are exposed; the most frequent instance of this arrest is in the case where the mucous membrane of the bladder is protruded through the integument.

The *External oblique muscle* (*obliquus externus abdominis descendens*) is the external flat muscle of the abdomen. Its name is derived from the obliquity of its direction, and the descending course of its fibres. It arises by fleshy digitations from the external surface of the eight inferior ribs. The five upper digitations being received between corresponding processes of the serratus magnus, and the three lower of the latissimus dorsi, it spreads out into a broad aponeurosis, which is inserted into the outer lip of the crest of the ilium for one half its length, the anterior superior spinous process of the ilium, spine of the pubis, pectineal line, front of the pubis, and linea alba.

The lower border of the aponeurosis, which is stretched between the anterior superior spinous process of the ilium (*fig. 37.3.*) and the spine of the pubis, 4., is folded inwards, forming *Poupart's ligament*, 2.

The insertion into the pectineal line is *Gimbernat's ligament*.\*

Just above the crest of the pubis is the *External abdominal ring* (*fig. 37.5.*), a triangular opening formed by the separation of the fibres of the aponeurosis of the external oblique. It is oblique in its direction, and corresponds with the course of the fibres of the aponeurosis. It is bounded below by the crest of the pubis; on either

\* Antonio de Gimbernat, was surgeon to the King of Spain; he published an excellent essay on femoral hernia in 1793, in which he pointed out the relations of this portion of the tendon of the external oblique to the neck of the sac. His work is entitled "Nuevo Método de Operar en la Hernia Crural."

Fig. 37.\*



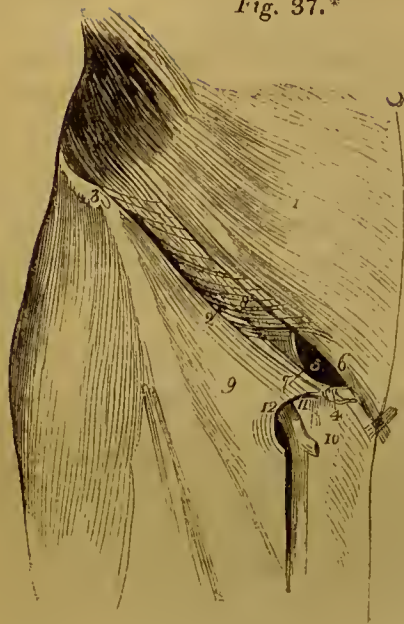

side, by the borders of the aponeurosis, which are called *pillars*; and above, by some curved fibres, which originate from Poupart's ligament, and cross the upper angle of the ring, so as to give it strength. The *external pillar*, 7., which is at the same time *inferior*, from the obliquity of the opening, is inserted into spine of the pubis; the *internal or superior pillar*, 6., forms an interlacement with its fellow of the opposite side, over the front of the symphysis pubis.

The external abdominal ring gives passage to the spermatic cord in the male, and round ligament in the female: they are both invested in their passage through it by a thin fascia derived from the edges of the ring, and called *inter-columnar fascia*, or fascia spermatica.

The pouch of inguinal hernia, in passing through this opening, receives the *inter-columnar fascia*, as one of its coverings.

The posterior border of the external oblique is in close

\* Fig. 37. The anatomy of inguinal hernia, the right inguinal region.

No. 1. The lower part of the aponeurosis of the external oblique muscle of the abdomen. 2. Poupart's ligament, the lower border of the aponeurosis. 3. The anterior superior spinous process of the ilium. 4. The spine of the pubis. 5. The external abdominal ring. 6. The internal and superior pillar of the ring, passing down over the front of the pubis, and decussating with the same pillar of the opposite side. 7. The external and inferior pillar of the ring attached to the spine of the pubis. 8. The semilunar fibres which curve inwards from Poupart's ligament, and strengthen the upper angle of the ring. 9. The iliac portion of the fascia lata. 10. Its pubic portion. 11. The saphenous opening, with the saphenous vein passing through it. 12. The falciform border of the saphenous opening.



relation with the anterior border of the latissimus dorsi, which sometimes overlaps it.

The external oblique is now to be removed by making an incision across the ribs just below its origin to its posterior border, and another along Poupart's ligament and the crest of the ilium. Poupart's ligament should be left entire, as it gives attachment to the next muscles. The muscles may then be turned forwards towards the linea alba, or removed altogether.

The *Internal oblique muscle* (*obliquus internus abdominis ascendens*) is the middle flat muscle of the abdomen. It arises from the outer half of Poupart's ligament, from the middle of the crest of the ilium for two thirds of its length, and by a thin aponeurosis from the spinous processes of the lumbar vertebræ. Its fibres diverge from their origin, so that those from Poupart's ligament curve downwards, those from the anterior part of the crest of the ilium pass transversely, and the rest ascend obliquely. The muscle is inserted into the pectineal line, crest of the pubis, linea alba, and lower borders of the five inferior ribs.

Along the upper three fourths of the linea semilunaris, the aponeurosis of the internal oblique separates into two lamellæ, which pass one in front and the other behind the rectus muscle to the linea alba, where they are inserted; along the lower fourth, the aponeurosis passes altogether in front of the rectus without separation. The two layers which thus enclose the rectus, form for it a partial sheath.

The lowest fibres of the internal oblique are inserted into the pectineal line, in common with those of the transversalis muscle. Hence the tendon of this insertion is called the *conjoined tendon of the internal oblique and transversalis* (*fig. 38. 6.*). This structure corresponds with the external abdominal ring, and forms a protection to what would otherwise be a weak point in the abdomen. Sometimes it is insufficient to resist the pressure from within and becomes forced through the external ring: it then forms the distinctive covering of *direct inguinal hernia*.

The spermatic cord passes beneath the arched border of the internal oblique muscle, between it and Poupart's ligament. During its passage some fibres are given off

Fig. 38.\*



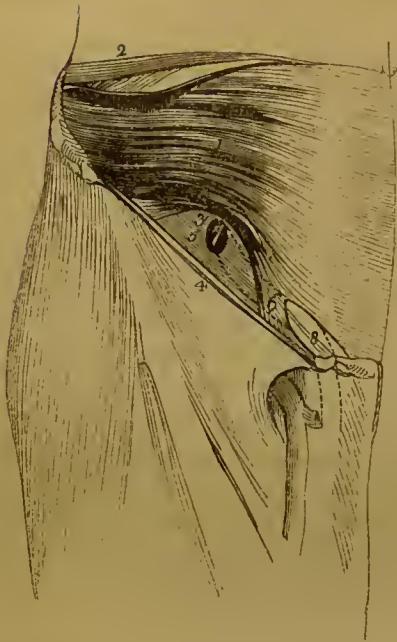

from the lower border of the muscle, which accompany the cord downwards to the testicle, and form loops around it: this is the cremaster muscle. In the descent of oblique inguinal hernia, which travels the same course with the spermatic cord, the cremaster muscle forms one of its coverings.

The *Cremaster*, considered as a distinct muscle, arises from the middle of Poupart's ligament, and forms a series of loops upon the spermatic cord. A few of its fibres are inserted into the tunica vaginalis, the rest ascend along the inner

side of the cord, to be inserted, with the conjoined tendon, into the pectineal line of the pubis.

A large nerve is seen piercing the lower fibres of the internal oblique muscle, and passing through the external abdominal ring with the spermatic cord, to which it is distributed; this is the *scrotal branch* of the *ilio-scrotal nerve* (*superior musculo-cutaneous*).

\* Fig. 38. The internal oblique and transversalis muscles in the inguinal region, with the boundaries of the inguinal canal.

No. 1. The internal oblique muscle. 2. A part of the transversalis muscle seen by drawing down the internal oblique. 3. The lower arched border of the two muscles, forming the upper boundary of the canal. 4. Poupart's ligament, forming the lower boundary of the canal. 5. The fascia transversalis. 6. The conjoined tendon of the internal oblique and transversalis descending behind Poupart's ligament, to be inserted into the pectineal line. Numbers 5 and 6. form the posterior boundary of the canal, the anterior boundary being formed by the aponeurosis of the external oblique muscle which is removed. 7. The internal abdominal ring, an opening in the transversalis fascia, the commencement of the canal. 8. A dark outline marking the situation of the external abdominal ring. The dotted lines between the two rings show the situation and course of the spermatic cord.

The internal oblique muscle is to be removed by separating it from its attachment to the ribs above, and to the crest of the ilium and Poupart's ligament below. It should be divided behind by a vertical incision extending from the last rib to the crest of the ilium, as its lumbar attachment cannot at present be examined. The muscle is then to be turned forwards. Some degree of care will be required in performing this dissection from the difficulty of distinguishing between this muscle and the one beneath. A thin layer of cellular tissue is all that separates them for the greater part of their extent. Near the crest of the ilium the circumflex ilii artery ascends between the two muscles, and forms a valuable guide to their separation. Near to Poupart's ligament they are so closely connected that it is impossible to divide them.

The *Transversalis* is the internal flat muscle of the abdomen; it is transverse in the direction of its fibres, as is implied in its name. It *arises* from the outer third of Poupart's ligament, from the internal lip of the crest of the ilium, its anterior two-thirds; from the lumbar vertebræ, and from the inner surfaces of the six inferior ribs, indigitating with the diaphragm. Its lower fibres curve downwards, to be *inserted*, with the lower fibres of the internal oblique, into the pectineal line, and form the conjoined tendon. Throughout the rest of its extent it is inserted into the crest of the pubis and linea alba. The *lower fourth* of its aponeurosis passes in front of the rectus to the linea alba; the *upper three-fourths*, with the posterior lamella of the internal oblique, behind it.

The *Posterior aponeurosis* of the transversalis divides into three lamellæ:—

1. *Anterior*, which is attached to the bases of the transverse processes of the lumbar vertebræ.
2. *Middle*, to the apices of the transverse processes.
3. *Posterior*, to the apices of the spinous processes.

The anterior and middle lamellæ enclose the quadratus lumborum muscle; and the middle and posterior, the erector spinæ. The union of the posterior lamella of the transversalis with the posterior aponeurosis of the internal oblique, serratus posticus inferior, and latissimus dorsi, constitutes the *lumbar fascia*.

The spermatic cord and oblique inguinal hernia pass beneath the lower border of the transversalis muscle, but have no direct relation with it.

Direct inguinal hernia forces the conjoined tendon before it, which forms one of its coverings.

The muscular branch of the circumflex ilii artery will be seen near to the crest of the ilium, ramifying upon the transversalis. Some muscular and cutaneous branches of the lumbar nerves will also be seen perforating its fibres.

To dissect the *rectus muscle*, the sheath should be opened by a vertical incision extending from over the cartilages of the lower ribs to the front of the pubis. The sheath may then be dissected off and turned to either side: this is easily done excepting at the lineæ transversæ, where a close adhesion subsists between the muscle and the external boundary of the sheath. The sheath contains the rectus and pyramidalis muscles.

The *Rectus muscle arises* by a flattened tendon from the crest of the pubis, and is *inserted* into the cartilages of the fifth, sixth, and seventh ribs. It is traversed by several tendinous ziz-zag lines, called lineæ transversæ. One of these is situated at the umbilicus, two above that point, and one below. They are vestiges of the abdominal ribs of reptiles, and very rarely extend completely through the muscle.

The *Pyramidalis muscle arises* from the crest of the pubis in front of the tendon of the rectus, and is *inserted* into the linea alba at about midway between the umbilicus and the pubis.

The rectus may now be divided across the middle, and the two ends drawn aside for the purpose of examining the mode of formation of its sheath.

The *Sheath of the rectus* is formed *in front* for the upper three fourths of its extent, by the aponeurosis of the external oblique and the anterior lamella of the internal oblique, and *behind* by the posterior lamella of the internal oblique and the aponeurosis of the transversalis. At the commencement of the lower fourth, the posterior wall of the sheath terminates in a thin curved margin, the aponeuroses of the three muscles passing altogether in front of the rectus.

The quadratus lumborum must be left until the viscera of the abdomen have been examined.

**ACTIONS.** — The external oblique muscle, acting singly, would draw the thorax towards the pelvis, and twist the body to the opposite side. Both muscles, acting together, would flex the thorax directly on the pelvis.



The internal oblique of one side draws the chest downwards and outwards: both together bend it directly forwards. Either transversalis muscle, acting singly, will diminish the size of the abdomen on its own side, and both together will constrict the entire cylinder of the cavity. The recti muscles, assisted by the pyramidales, flex the thorax upon the chest.

The abdominal muscles are the chief agents of expulsion; by their action the fœtus is expelled from the uterus, the urine from the bladder, the fæces from the rectum, the bile from the gall-bladder, and the ingesta from the stomach and bowels in vomiting. To produce these efforts they all act together. Their violent and continued action produces hernia; and, acting spasmodically, they may occasion rupture of the viscera.

#### ANATOMY OF HERNIA.

The herniæ occurring in the parietes of the abdomen have been divided by Sir Astley Cooper into four species; namely, *umbilical*, *ventral*, *inguinal*, and *femoral*: to which may be added, as occasionally occurring, *phrenic*, *obturator*, *ischiatric*, *gluteal*, *perineal*, and, in the female, *vaginal*.

*Umbilical hernia* occurs at the umbilicus from weakening of the linea alba, either by over-distension, as in utero-gestation, or from congenital deficiency. Its coverings are, the

Integument,  
Superficial fascia,  
Distended aponeurosis,  
Peritoneum.

*Ventral hernia* occurs chiefly in the linea semilunaris, and from the same causes: its coverings are the same; but it has usually three layers of aponeurosis.

*Inguinal hernia* is of two kinds, *oblique* and *direct*: the former takes the course of the spermatic canal, descending by the side of the spermatic cord.

The latter (*direct*) pushes directly through the external abdominal ring, carrying before it the conjoined tendon of the internal oblique and transversalis muscles.

*Dissection.*—One side of the abdomen having been reserved for the study of hernia, the aponeurosis of the external oblique muscle should now be carefully dissected and turned down. The abdominal parietes, in the inguinal region, should in the next place be cut through, and the flap drawn forwards, so that the internal surface of the region may be examined. When the peritoneum is removed from this surface, it will be found adherent at a part corresponding with the entrance of the spermatic cord into the spermatic canal. The vessels composing the cord will be seen converging to this point, the spermatic artery from over the psoas muscle, and the vas deferens from the side of the bladder. The epigastric artery will also be seen ascending obliquely to the sheath of the rectus.

Beneath the peritoneum, and immediately investing the transversalis muscle, is the *transversalis fascia* (*fig. 39. 2.*), a dense layer of cellular fibrous membrane, continuous with Poupart's ligament, 1., below, and on the inner side with the edge of the sheath of the rectus: above and upon the outer side it is gradually lost in the subserous cellular tissue. In this fascia, which is an important defence to the occurrence of hernia in the inguinal region, is situated the opening for the transmission of the spermatic cord, the *internal abdominal ring*, 3.



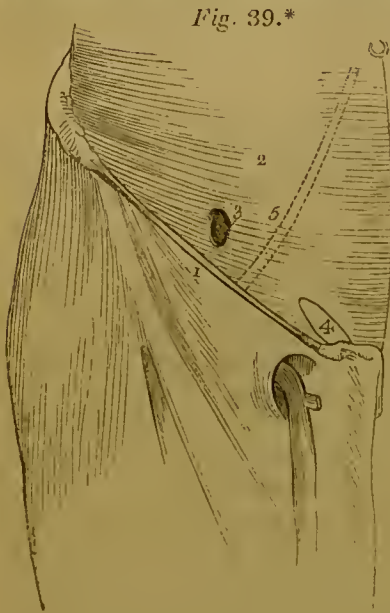

The *Internal abdominal ring* (*fig. 39. 3.*) is an oblique opening in the fascia transversalis, situated midway between the anterior superior spinous process of the ilium and the spine of the pubis, and about half an inch above Poupart's ligament. The border of the ring invests the spermatic cord with an *infundibuliform sheath* in its passage through it, and the hernial protrusion taking the same course obtains necessarily the same sheath or covering.

The *Spermatic canal* is the oblique space in the ab-

\* *Fig. 39.* The transversalis fascia, the abdominal muscles being removed.

dominal parietes, near to Poupart's ligament, which transmits the spermatic cord. It is about an inch and a half in length, is terminated at one extremity by the internal ring, and at the other by the external ring. It is bounded in front by the aponeurosis of the external oblique, and behind by the fascia transversalis (*fig. 38.5.*) and conjoined tendon, 6.; above by the lower margins of the internal oblique and transversalis muscles, and below by the folded edges of Poupart's ligament.

It is along this *oblique* canal that the hernial protrusion travels in its passage from the abdomen: hence it is named *Oblique inguinal hernia*. The intestine, pushing before it a *sac of peritoneum*, enters the internal ring, and receives from it the *infundibuliform process of the transversalis fascia*, which, in the absence of hernia, invests the spermatic cord alone. It then passes beneath the lower border of the transversalis muscle, but without any immediate relation. It next passes beneath the lower border of the internal oblique, and receives the *cremaster muscle* as a covering. Lastly, emerging from the external abdominal ring, it obtains the *inter-columnar fascia*, and becomes placed beneath the superficial fascia and integument.

The different layers which it thus obtains in its progress, and which the surgeon must cut through, were he called to operate on a strangulated hernia of this kind, the *coverings of the hernia*, as they are technically called, are, the

Integument,  
Superficial fascia,  
Inter-columnar fascia,  
Cremaster,  
Fascia transversalis,  
Peritoneal sac.

If the hernia be small and become strangulated while situated within the spermatic canal, the external wall of

---

No. 1. Poupart's ligament. 2. The transversalis fascia. 3. The internal abdominal ring, an opening in the transversalis fascia. 4. The situation of the external abdominal ring. 5. A dotted line marking the course of the epigastric artery between the two rings.

that canal must be laid open. The layers to be divided would then be, the

Integument,  
 Superficial fascia,  
 Aponeurosis of the external oblique,  
 Cremaster,  
 Fascia transversalis,  
 Peritoneal sac.

Oblique inguinal hernia in its course through the spermatic canal lies above the spermatic cord. In rare cases the hernial protrusion may separate the components of the cord, so that some of them may lie in front of the tumour. Hence one of many reasons for extreme care and caution in operating for strangulated hernia.

Turning again to the inner wall of the abdomen, and observing the position of the internal ring, the epigastric artery will be seen ascending to its inner side. And on the inner side of the artery is a smooth and rather depressed triangular surface, which is the seat of the protrusion of intestine in *direct inguinal hernia*.

*Direct inguinal hernia* is named from passing *directly* through the external abdominal ring. It pushes before it a *sac of peritoneum*, the *transversalis fascia*, the *conjoined tendon*, and as it escapes at the external ring receives an investment from the *intercolumnar fascia*. Its coverings are therefore, the

Integument,  
 Superficial fascia,  
 Inter-columnar fascia,  
 Conjoined tendon,  
 Transversalis fascia,  
 Peritoneal sac.

In escaping at the external ring it often carries the spermatic cord before it, so that the vessels of which it is composed become spread over the front of the hernial sac, or slip to one side.

The *Seat of stricture* in all the varieties of inguinal hernia is always the neck of the sac. In recent oblique hernia the neck of the sac is formed by the internal ring. In old and large hernia, the internal ring is dragged down so as to



become placed exactly opposite the external, and the two together form its neck. In direct hernia, the fascia transversalis with the border of the conjoined tendon are the structures forming the neck of the sac.

If oblique and direct hernia existed together, it is obvious from the position of the epigastric artery (*fig. 39. 5.*), that that vessel would be placed between the necks of both; and if either existed separately, the artery would be situated to the *inner side of oblique*, and to the *outer side of direct hernia*. In the division of the stricture, therefore the surgeon would make his incision *upwards and outwards in oblique* and *upwards and inwards in direct hernia*, to avoid wounding this artery. But as the diagnosis of the exact nature of the hernia is always uncertain, and as the division of the epigastric artery would possibly be fatal, and as moreover obliquity in the direction of the incision is quite unnecessary for the safety of the operation, experience has established the rule, that the incision should be made *directly upwards* in every case of inguinal hernia; and if the history of femoral hernia be referred to, it will be seen that a general principle may be established, that in all cases of abdominal hernia, *inguinal, femoral, umbilical, or ventral*, the incision is invariably to be made *directly upwards*.

There are two varieties of oblique inguinal hernia occasionally met with; these are *congenital* and *encysted*. Both result from protrusions, which take the course of the spermatic canal, and they differ from common oblique inguinal, and from each other, only in relation to the tunica vaginalis of the testicle.

In the descent of the testicle from the abdomen into the scrotum in the fœtus, a sac of peritoneum is carried with it. The form of this sac may be familiarly illustrated by the simile of a Florence flask. The neck of the pouch from the internal ring to near the testicle, becomes gradually closed and obliterated, and that portion of it which remains and encloses the testicle is the *tunica vaginalis*.

*Common oblique hernia* (*fig. 40.*), occurring in this condition of the tunica vaginalis, is placed altogether above it, and in a distinct sac or pouch of peritoneum.

*Congenital hernia* (*fig. 41.*) results from the nonclosure

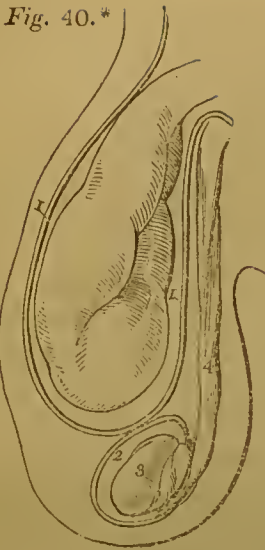

Fig. 40.\*

of the sac of the tunica vaginalis ; the intestine, in its descent, passes along the open canal left by the transit of the testicle, and enters the tunica vaginalis, being in actual contact with the testicle. The sac of congenital hernia is, therefore, the tunica vaginalis itself. In other respects it exactly resembles common oblique hernia.

In *Encysted hernia* † (fig. 42.) (hernia infantilis of Hey) the neck of the pouch of the tunica vaginalis is closed only at the upper part, and the hernia carrying with it a peritoneal sac descends behind the tunica vaginalis, so that, in operating, the surgeon opens first the tunica vaginalis, and, finding no hernia, cuts through its other side until he reaches the hernial sac. He thus divides *three layers of serous membrane*, before arriving at the intestine. In other respects the hernia resembles common oblique inguinal.

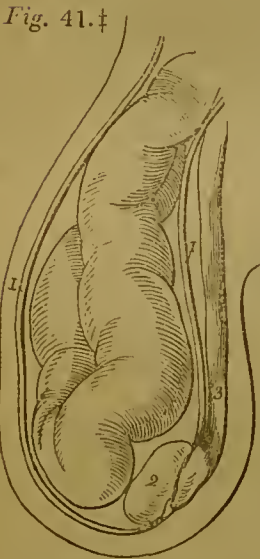

Fig. 41.†

The *Arteries* of the abdominal parietes are the superficial and deep epigastric, superficial and deep circumflex ilii, internal mammary, inferior intercostal, and lumbar.

The *Lymphatics* accompany the veins, those from the lower part of the abdomen passing into the in-

\* Fig. 40. Common oblique inguinal hernia. The intestine in a distinct sac of peritoneum, and separated from the testicle by the tunica vaginalis.

Nos. 1. 1. The sac of the hernia. 2. The tunica vaginalis enclosing the testicle, 3. 4. The spermatic cord.

† A case of this kind occurred to Mr. Liston in 1835. The student will find a full account of it in a Clinical Lecture in the 1st volume of the *Lancet* for 1834-5, page 883.

‡ Fig. 41. Congenital hernia, the intestine being in contact with

Fig. 42.\*



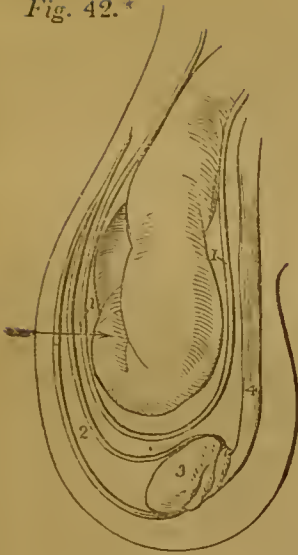

guinal glands, and those from the upper ascending to the mediastinal glands.

The *Nerves* are the inferior intercostal and musculo-cutaneous branches of the lumbar plexus.

The student should now lay open the abdomen by means of a crucial incision, and study its division into regions, the position of the viscera, and the peritoneum.

The *Cavity of the abdomen* is bounded in front and at the sides by the lower ribs and abdominal muscles; behind, by the vertebral column and abdominal muscles; above by the diaphragm; and, below, by the pelvis.

REGIONS.—If two transverse lines be carried around the body, the one parallel with the convexities of the ribs, the other with the highest points of the crests of the ilia, the abdomen will be divided into three zones. Again, if a perpendicular line be drawn at each side from the cartilage of the eighth rib to the middle of Poupart's ligament, the three primary zones will each be subdivided into three compartments or regions, a middle and two lateral.

The middle region of the upper zone being immediately over the small end of the stomach, is called *Epigastric* ( $\epsilon\pi\iota\text{---}\gamma\alpha\sigma\tau\eta\rho$ , over the stomach). The two lateral regions being under the cartilages of the ribs, are called *Hypo-*

the testicle; the tunica vaginalis of the testicle forming the sac of the hernia.

Nos. 1. 1. The tunica vaginalis testis, continuous superiorly with the peritoneum, of which it is a part. 2. The testicle. 3. The spermatic cord.

\* Fig. 42. Encysted hernia; the hernial sac containing the intestine being behind the tunica vaginalis.

Nos. 1. 1. The hernial sac. 2. The cavity of the tunica vaginalis. 3. The testicle. 4. The spermatic cord. The arrow shows that three layers of serous membrane must be divided before the intestine can be reached.

*chondriac* (ὑπὸ — χονδρῶν, under the cartilages). The middle region of the middle zone is the *Umbilical*; the two lateral, the *Lumbar*. The middle region of the inferior zone is the *Hypogastric* (ὑπὸ — γαστήρ, below the stomach); and the two lateral, the *Iliac*.

In addition to these divisions, we constantly use the term *Inguinal region*, meaning thereby the vicinity of Poupart's ligament.

POSITION OF THE VISCERA. — In the *upper zone* will be seen the liver extending across from the right to the left side; the stomach and spleen on the left, and the pancreas and duodenum behind. In the *middle zone* is the transverse portion of the colon, with the upper part of the ascending and descending colon, omentum, small intestine; mesentery; and, behind, the kidneys and their capsules. In the *inferior zone* is the lower part of the omentum and small intestines, the cœcum, ascending and descending colon, with the sigmoid flexure and ureters.

The smooth and polished surface, which the viscera and parietes of the abdomen present, is due to the peritoneum which may now be studied.

#### PERITONEUM.

The *Peritoneum* is a serous membrane, and, therefore, a shut sac: a single exception alone exists in the human subject to this character, viz. in the female, where the peritoneum is perforated by the open extremities of the Fallopian tubes.

The simplest idea that can be given of a serous membrane, which applies equally to all, is, that it invests the viscus or viscera, and is then reflected upon the parietes of the containing cavity. If the cavity contain only a single viscus, the consideration of the serous membrane is extremely simple. But in the abdomen, where there are a number of viscera, the serous membrane passes from one to the other until it has invested the whole before it is reflected on the parietes. Hence its reflections are a little more confused.

In tracing the reflections of the peritoneum in the middle line, we commence with the diaphragm, which is lined by two layers, one from the parietes in front, *anterior*,



and one from the parietes behind, *posterior*. These two layers of the same membrane meet at about the middle of the diaphragm, and descend to the upper surface of the liver, forming the *lateral ligaments* of the liver. They then *surround* the *liver*, and, meeting at its under surface, pass to the stomach, forming the *lesser omentum*. They then *surround* the *stomach*, and meeting at its lower border, descend for some distance in front of the intestines, and return to the transverse colon, forming the *great omentum*; they then *surround* the *transverse colon*, and pass directly backwards to the vertebral column, forming the transverse *meso-colon*. Here the two layers separate; the *posterior* ascends in front of the pancreas and aorta, and returns to the posterior part of the diaphragm, where it forms the posterior layer with which we commenced. The *anterior* descends, *invests* all the *small intestines*, and returning to the vertebral column, forms the *mesentery*. It then descends into the pelvis in front of the rectum, which it holds in its place by means of a fold called *meso-rectum*, forms a pouch between it and the bladder, ascends upon the posterior surface of the bladder, forming its false ligaments, and returns upon the anterior parietes of the abdomen to the diaphragm, whence we first traced it.

In the female, after descending into the pelvis in front of the rectum, it is reflected upon the posterior surface of the vagina and uterus. It then descends on the anterior surface of the uterus, and forms at either side the broad ligaments. From the uterus it ascends upon the posterior surface of the bladder and anterior parietes of the abdomen, and is continued as in the male to the diaphragm.

In this way the continuity of the peritoneum, as a whole, is distinctly shown, and it matters not where the examination commence, or where it terminate, still the same continuity of surface will be discernible throughout. If we trace it from side to side of the abdomen, we may commence at the umbilicus; we then follow it outwards lining the inner side of the parietes to the ascending colon; it surrounds that intestine; it then surrounds the small intestine, and returning on itself forms the mesentery. It then invests the descending colon, and reaches the parietes on the opposite side of the abdomen, whence

it may be traced to the exact point from which we started.

The viscera, which are thus shown to be invested by the peritoneum in its course from above downwards, are the

Liver,  
Stomach,  
Transverse colon,  
Small intestines,  
Pelvic viscera.

The folds, formed between these and between the diaphragm and the liver, are

Diaphragm.  
Transverse and broad ligaments.  
(Liver.)  
Lesser omentum.  
(Stomach.)  
Greater omentum.  
(Transverse colon.)  
Transverse meso-colon,  
Mesentery,  
Meso-rectum,  
False ligaments of the bladder.

And in the female, the

Broad ligaments of the uterus.

The ligaments of the liver will be examined with that organ.

The *Lesser omentum* is the duplicature passing between the liver and the upper border of the stomach: it is extremely thin, excepting at its right border, where it is free, and contains between its layers, the

Hepatic artery,  
Ductus communis choledochus,  
Portal vein,  
Hepatic plexus of nerves,  
Lymphatics.

These structures are enclosed in a loose cellular tissue,

called *Glisson's capsule*.\* The relative position of the three vessels is, — the artery to the left, the duct to the right, and the vein between and behind.

If the finger be introduced behind this right border of the lesser omentum, it will be situated in an opening called the *foramen of Winslow*.† In *front* of the finger will lie the right border of the lesser omentum; *behind* it the diaphragm covered by the ascending or posterior layer of the peritoneum; *below*, the hepatic artery, curving forwards from the cœliac axis; and, *above*, the lobulus Spigelii. These, therefore, are the *boundaries of the foramen of Winslow*, which is nothing more than a constriction of the general cavity of the peritoneum at this point, arising out of the necessity for the hepatic and gastric arteries passing forwards from the cœliac axis to reach their respective viscera.

If air be blown through the foramen of Winslow, it will descend behind the lesser omentum and stomach to the space between the descending and ascending pair of layers, forming the great omentum. This is sometimes called the lesser cavity of the peritoneum, and that external to the foramen the greater cavity; in which case the foramen is considered as the means of communication between the two. There is a great objection to this division, as it might lead the inexperienced to believe that there were really two cavities. There is but one only, the foramen of Winslow being merely a constriction of that one, to facilitate the communication between the nutrient arteries and the viscera of the upper part of the abdomen.

The *Great omentum* consists of *four layers of peritoneum*, the two which descend from the stomach, and the same two, returning upon themselves to the transverse colon. A quantity of adipose substance is deposited in its structure. It would appear to perform a double function in the economy — 1st, protecting the intestines from cold;

\* Francis Glisson, Professor of Medicine in the University of Cambridge. His work, "De Anatomia Hepatis," was published in 1654.

† Jacob Benignus Winslow: his "Exposition Anatomique de la Structure du Corps Humain," was published in Paris in 1732.

and, secondly, facilitating the movements of the intestines upon each other during their distension.

The *Transverse meso-colon* (μεσος, middle), being attached to the middle of the cylinder of the intestine, is the medium of connection between the transverse colon and the posterior wall of the abdomen: it also affords to the nutrient arteries a passage to reach the intestine. It encloses between its layers, at the posterior part, the transverse portion of the duodenum.

The *Mesentery* (μεσον εντερον, being attached to the middle of the cylinder of the small intestine) is the medium of connection between the small intestines and the posterior wall of the abdomen. It is oblique in its direction, being attached to the posterior wall, from the left side of the second lumbar vertebra to the right iliac fossa. It retains the small intestines in their places, and gives passage to the mesenteric arteries, veins, nerves, and lymphatics.

The *Meso-rectum*, in like manner, retains the rectum in connection with the front of the sacrum. Besides this, there are some minor folds in the pelvis, as the *false ligaments of the bladder* and *broad ligaments of the uterus*.

The *Appendices epiploicæ* are small irregular pouches of peritoneum, filled with fat, and situated like fringes upon the large intestine.

Three other duplicatures of peritoneum are situated in the sides of the abdomen: they are the gastro-splenic omentum, the ascending and descending meso-colon.

The *Gastro-splenic omentum* is the duplicature which connects the spleen to the stomach; and the *ascending* and *descending meso-cola* are the folds which retain the corresponding portions of the colon in their situations.

#### VISCERA OF THE ABDOMEN.

The *Viscera of the abdomen* are the *alimentary canal*, the organs subservient to digestion, viz. the *liver*, *pancreas*, and *spleen*, and the organs of excretion, the *kidneys*, and their *capsules*.

The *Alimentary canal* is a musculo-membranous tube, extending from the mouth to the anus. It is variously



named in the different parts of its course: hence it is divided into the

Pharynx,	
Œsophagus,	
Stomach,	
Small intestine	{
	Duodenum,
	Jejunum,
	Ileum.
Large intestine	{
	Cæcum,
	Colon,
	Rectum.

The *Pharynx* is situated behind the mouth, and extends from the base of the skull to the fifth cervical vertebra.

The *Œsophagus* commences opposite the fifth cervical vertebra, and descends the neck, behind and rather to the left of the trachea. It then passes beneath the arch of the aorta, and along the posterior mediastinum in front of the thoracic aorta to the œsophageal opening in the diaphragm, where it enters the abdomen, and terminates at the cardiac orifice of the stomach.

The *STOMACH* is an expansion of the alimentary canal, situated in the left hypochondriac region, and extending into the epigastric. On account of the peculiarity of its form, it is divided into a *greater*, or *splenic*, and a *lesser*, or *pyloric end*, a *lesser curvature* above, and a *greater curvature* below, a *cardiac orifice* and a *pyloric orifice*.

The *Great end* is not only of large size, but expands beyond the point of entrance of the œsophagus. The *pylorus* is the small and contracted extremity of the organ.

The two *Curvatures* give attachment to the peritoneum; the upper curve to the lesser omentum, and the lower to the greater omentum.

The *SMALL INTESTINES* are divided into three portions, *duodenum*, *jejunum*, and *ileum*.

The *Duodenum* (called δωδεκαδακτυλον by Herophilus) is named from being equal in length to the breadth of twelve fingers. Commencing at the pylorus it ascends *obliquely* to the under surface of the liver: it next descends *perpendicularly* in front of the right kidney, and

then passes nearly *transversely* across the vena cava and aorta, opposite the third lumbar vertebra. It terminates in the jejunum on the left side of the second lumbar vertebra.

The *first* part of its course is completely enclosed by the peritoneum: the *second* is in apposition with the peritoneum only in front, and the *third* lies between the diverging layers of the transverse meso-colon. The transverse portion of the duodenum is crossed by the superior mesenteric artery and vein. The perpendicular portion receives the ductus communis choledochus, and pancreatic ducts, near to its lower angle.

The *Jejunum* (jejunus, empty) is named from being found generally empty. It forms the upper two-fifths of the small intestine, commencing at the duodenum on the left side of the second lumbar vertebra, and terminating in the ileum. It is thicker to the touch than the rest of the intestine, and has a pinkish tinge from being more vascular.

The *Ileum* (εἰλεῖν, to twist, to convolute) includes the remaining three-fifths of the small intestine. It is thinner in texture, and paler than the jejunum; but there is no mark by which to distinguish the termination of the one or the commencement of the other. It terminates in the right iliac fossa, by opening into the colon.

The *LARGE INTESTINE* is divided into the *cæcum*, *colon*, and *rectum*.

The *Cæcum* (cæcus, blind) is the blind pouch or cul-de-sac at the commencement of the large intestine. It is situated in the right iliac fossa, and is retained in its place by the peritoneum, which passes over its anterior surface; its posterior surface is connected by loose cellular tissue with the iliac fascia. Attached to its extremity is the appendix vermiformis, a long worm-shaped tube, the rudiment of the lengthened cæcum, found in all mammiferous animals but man and the higher quadrumana.

The *Colon* is divided into *ascending*, *transverse*, and *descending*.

The *Ascending colon* passes upwards from the right iliac fossa, through the right lumbar region, to the under surface of the liver. It then bends inwards, and crosses

the upper part of the umbilical region under the name of *transverse colon*, and on the left side descends (*descending colon*) through the left lumbar region to the left iliac fossa, where it makes a remarkable curve upon itself, which is called *sigmoid flexure*.

*Rectum*. — The large intestine then enters the pelvis, and descends in front of the sacrum, lying rather to its left side. At the lower part of the pelvis it becomes considerably dilated, and makes a sudden bend backwards to terminate at the constricted opening of the anus.

### *Structure of the Intestinal Canal.*

The pharynx and œsophagus have but two coats, the mucous and muscular; the stomach and intestines have three *mucous* and *muscular*, and an external *serous* investment derived from the peritoneum.

MUCOUS COAT.—The mucous membrane of the pharynx is smooth, and is continuous with the mucous lining of the Eustachian tubes, the nares, the mouth, and the larynx. In the œsophagus it is disposed in *longitudinal plicæ*. In the stomach it is arranged in *rugæ* (wrinkles), and at the pylorus forms a spiral fold, called the *pyloric valve*. In the lower half of the duodenum, the whole length of the jejunum, and upper part of the ileum, it forms valvular folds called *valvulæ conniventes*. These folds do not entirely surround the cylinder of the intestine, but extend for about three-fourths of its circumference. In the lower part of the ileum the mucous lining is without folds; hence the thinness of the coats of this intestine as compared with the jejunum and duodenum. At the termination of the ileum in the cœcum, the mucous membrane forms two folds, which are strengthened by the muscular coat, and project into the cœcum. These are the *ileo-cæcal valve*. In the cœcum and colon, the mucous membrane is smooth; but, in the rectum, it forms three valvular folds, one of which is situated near the commencement of the intestine; the second, extending from the side of the tube, is placed opposite the middle of the sacrum; and the third, proceeding from the front of the cylinder, is situated opposite the prostate gland.

*STRUCTURE OF MUCOUS MEMBRANE*. — This membrane is

not simple, like the serous coat, but is composed of three layers like the skin, which it very closely resembles. These are the *epithelium*, the *proper mucous*, and the *fibrous layer*.

The *Epithelium* is the cuticle of the mucous membrane. Throughout the pharynx and œsophagus it resembles the cuticle, both in appearance and character. It is continuous with the cuticle of the skin at the margin of the lips, and terminates by an irregular border at the cardiac orifice of the stomach.

The rest of the mucous membrane has been recently shown by Dr. Henle\* to be equally provided with an epithelium, composed of minute pyriform bodies placed perpendicularly to the surface. These bodies have a central nucleus, and are secreted by the mucous layer; they are delineated and described in Dr. Baly's able translation of Müller's Physiology.

The *Proper mucous* or *papillary layer*, is analogous to the papillary layer of the skin, and, like it, is the secreting structure by which the epithelium is produced. Its surface is covered with minute papillæ (*villi*), which are so numerous in the small intestine, as to present the appearance of the pile of velvet; hence the mucous surface has been named "*villous*."

The *Villi* are largest and most numerous in the stomach and duodenum, covering every part of the surface of the rugæ and valvulæ conniventes. They are not so abundant in the jejunum, but are still in sufficient number to give to that intestine its characteristic thickness and vascularity. In the ileum they are fewer and less developed, and in the large intestine have a particular arrangement.

The mucous layer is very loosely connected with the fibrous. It is continuous at the lips and at the anus with the papillary layer of the cutis.

The *Fibrous layer* (submucous, nervous) is the membrane of support to the mucous membrane, as is the corium to the papillary layer of the skin. It gives to the mucous membrane its strength and resistance. It is but loosely connected with the mucous layer, but is firmly adherent to the muscular coat. It is called, in the older works on anatomy, the "*nervous coat*."

\* Opus citatum.



In the loose cellular tissue connecting the mucous with the fibrous layer, are situated the four kinds of mucous glands belonging to the mucous membrane: these are

Simple follicles (Lieberkuhn's),  
Glandulæ solitariæ,  
Glandulæ aggregatæ (Peyer's),  
Duodenal glands (Brunner's).

The *Simple follicles*, or follicles of Lieberkuhn, are small pouches of the mucous layer, situated in immense numbers in every part of the membrane.

The *Solitary glands* are very generally called Brunner's, but erroneously; for that anatomist confined his description to those situated in the duodenum: we have, therefore, attached his name only to the latter. The solitary glands are found in the stomach, small intestine, and large intestine; but are most numerous in the cœcum. They are small flattened granular bodies, without any apparent opening upon the surface of the membrane.

The *Aggregate*, or Peyer's\* glands, are principally situated near to the lower end of the ileum, and occupy that portion of the intestine which is opposite the attachment of the mesentery. They present the appearance of oval patches, covered with small irregular fissures, which separate the secreting lobules.

The *Duodenal*, or Brunner's† glands, are small flattened granular bodies, compared collectively by Von Brunn to a second pancreas. They resemble in structure the small salivary glands so abundant beneath the mucous membrane of the mouth and lips; and, like them, they open upon the surface by minute secretory ducts.

Besides the mucous follicles and glands, there are a considerable number of small lengthened follicles embedded in the mucous membrane of the stomach, which secrete the gastric juice — the *gastric follicles*.

\* John Conrad Peyer, an anatomist of Schaffhausen, in Switzerland. His essay, "De Glandulis Intestinarum," was published in 1677.

† John Conrad von Brunn; "Glandulæ Duodeni seu Pancreas Secundarium," 1715.

MUSCULAR COAT.—The muscular coat of the pharynx consists of five pairs of muscles, which are described at page 224.

The muscular coat of the rest of the alimentary canal is composed of two planes of fibres, an *external, longitudinal* and an *internal, circular*.

The *Œsophagus* is very muscular; its longitudinal fibres are continuous above with the pharynx, and are attached in front to the ridge on the cricoid cartilage. Below, both sets of fibres are continued upon the stomach.

On the *Stomach* there is a distortion of the longitudinal fibres in consequence of the expansion of its great end, which gives rise to a new order of muscular fibres, the *oblique*. The *longitudinal* are most apparent along the lesser curve, the *oblique* at the great end of the stomach, and the *circular* at the lesser end. At the pylorus the circular fibres produce a constriction, which, with a spiral fold of mucous membrane, forms the *pyloric valve*.

The *Small intestine* is provided with both layers, equally distributed over the whole surface. At the termination of the ileum the circular fibres are continued into the two folds of the ilio-cæcal valve, while the longitudinal fibres pass onwards to the large intestine.

In the *Cæcum* and *colon* these longitudinal fibres are collected into *three bands*, which, being shorter than the intestine, give it the puckered and sacculated appearance which is characteristic of the large intestine. The circular fibres are very thin.

In the *Rectum* the three longitudinal bands spread out and form a thick and very muscular, longitudinal layer. There are no circular fibres: they appear to have slipped downwards to the lower end of the intestine, and to have formed there a thick muscular ring, the internal sphincter ani.

SEROUS COAT.—The pharynx and œsophagus have no other external covering than a layer of condensed cellular tissue.

The alimentary canal within the abdomen has a serous layer, derived from the peritoneum.

The *Stomach* is completely surrounded by the perito-

neum. The *first* or *oblique portion of the duodenum* is also completely included by the serous membrane. The *descending portion* has merely a partial covering on its anterior surface. The *transverse portion* is also behind the peritoneum, being situated between the two layers of the transverse meso-colon, and has but a partial covering.

The rest of the *small intestines* are completely invested by it. The *cæcum* and *commencement of the colon* have the serous membrane only on their anterior surface: to the rest of the colon it forms a complete covering.

The upper third of the rectum is completely enclosed by the peritoneum; the middle third has only an anterior covering, and the inferior third none whatsoever.

The expression complete covering, in the above description, must be received with limitation. No peritoneal investment can be perfectly complete, as a certain space must necessarily be left uncovered in every viscus for the entrance and exit of vessels. This spot corresponds with the point of reflection of the serous membrane.

**VESSELS AND NERVES.**—The *Arteries* of the alimentary canal, as they supply the tube from above downwards, are the ascending pharyngeal, superior thyroid, and inferior thyroid in the neck; œsophageal in the thorax; gastric, hepatic, splenic, superior and inferior mesenteric in the abdomen; and inferior mesenteric, iliac, and internal pudic in the pelvis.

The *Veins* from the abdominal alimentary canal unite to form the vena portæ.

The *Lymphatics* open into the receptaculum chyli.

The *Nerves* of the pharynx and œsophagus are derived from the glosso-pharyngeal, pneumogastric, and sympathetic.

The nerves of the stomach are the pneumogastric and sympathetic branches from the solar plexus; and those of the intestinal canal are the superior and inferior mesenteric and hypo-gastric plexuses. The extremity of the rectum is supplied by the coccygeal nerves from the spinal cord.

*Dissection.*—The student should now raise the transverse colon, and pin it upwards upon the chest. He should then draw the whole of the small intestines over to the left side. Then let him dissect the

peritoneal layer from the middle line, opposite the third lumbar vertebra, and he will expose the superior mesenteric artery, and by its side the superior mesenteric vein. The branches of the artery should be carefully cleared of fat and cellular tissue. In the progress of the dissection the nervous filaments, lacteals, and lymphatic glands will be exposed.

The SUPERIOR MESENTERIC ARTERY is the second single vessel given off by the abdominal aorta: it arises from that trunk behind the pancreas, passes forwards between it and the transverse duodenum, and descends within the layers of the mesentery to the right iliac fossa. It forms a slight curve in its course, the convexity being directed to the left, and the concavity to the right.

*BRANCHES.*— From the convexity are given off from fifteen to twenty branches to the small intestine, which supply the canal, from the commencement of the jejunum to the termination of the ileum; and from the concavity are derived the ilio-colica, colica dextra, and colica media. They may be better studied in a tabular form:— thus,

Vasa intestini tenuis, 15 to 20.  
 Ilio-colica,  
 Colica dextra,  
 Colica media.

The branches of the mesenteric arteries have a peculiar distribution: they form in the first instance a succession of arches, by the communication of their larger branches. From these are developed secondary arches, and from the latter a third series of arches from which the branches arise, which are to be distributed to the coats of the intestine. By means of these arches a direct communication is established throughout the entire length of the alimentary canal, from the stomach to the rectum.

The branches to the small intestines communicate with the pancreatico-duodenalis, a branch of the hepatic, *above*, and with the ilio-colic *below*.

The *Ilio-colic* is given off from about the middle of the trunk of the superior mesenteric; it divides into branches, which are distributed to the lower end of the ileum and the commencement of the colon, and inosculates on the



one hand with the termination of the superior mesenteric artery, and on the other with the colica dextra.

The *Colica dextra* arises from the superior mesenteric, a little above its middle; it is distributed to the ascending colon, and inosculates with the ilio-colic and colica media.

The *Colica media* arises from the upper part of the superior mesenteric, and passes forwards between the layers of the transverse mesocolon, to be distributed to the transverse colon. It inosculates on the right with the colica dextra, and on the left with the colica sinistra, a branch of the inferior mesenteric.

Each branch of the superior mesenteric artery is accompanied by a vein, which is returning the blood from the intestines. The union of these veins forms a large trunk, the *superior mesenteric vein*, which is situated to the right of the artery, and passes behind the pancreas to unite with the inferior mesenteric, splenic, and gastric veins, and thus form the *vena portæ*.

The *LACTEALS* are almost too minute to be seen in an ordinary dissection; but they may often be detected as a number of minute opaque lines, converging to the mesenteric glands. They terminate in the receptaculum chyli.

The *MESENTERIC GLANDS* are lymphatic glands in structure and function; they are most numerous near the attached border of the root of the mesentery.

The *SUPERIOR MESENTERIC PLEXUS* accompanies the branches of the artery, and is distributed to the coats of the intestine; it is derived from the solar plexus.

*Dissection.*—The small intestines should now be removed by cutting through the mesentery near to its intestinal border, and placing a ligature around the jejunum at its commencement, and another around the ileum near its termination. They may then be set aside for the purpose of examining their interior, and the arrangement of the mucous membrane, at a convenient moment. It would be desirable also that the student should inflate a portion of the upper part of the jejunum, and of the lower part of the ileum, that he may observe their appearance when dry. The *valvulæ conniventes* will thus form a pretty and useful preparation. Then dissect carefully the anterior layer of the left meso-colon, and the inferior mesenteric artery, with its branches, will be brought into view.

The *INFERIOR MESENTERIC ARTERY* arises from the abdominal aorta, about two inches below the origin of the superior mesenteric. It descends between the layers of

the left mesocolon, to the left iliac fossa, where it divides into three branches : —

Colica sinistra,  
Sigmoideæ,  
Superior hæmorrhoidal.

The *Colica sinistra* is distributed to the descending colon, and ascends to inosculate with the colica media. This is the largest arterial inosculature in the body.

The *Sigmoideæ* are several branches which are distributed to the sigmoid flexure of the descending colon. They form arches, and inosculate above with the colica sinistra, and below with the superior hæmorrhoidal artery.

The *Superior hæmorrhoidal* artery descends along the meso-rectum, to the upper part of the rectum, to which it is distributed, anastomosing with the middle hæmorrhoidal branches of the internal pudic.

The *INFERIOR MESENTERIC VEIN* is formed by the convergence of branches returning the blood along the course of the artery, and terminates behind the pancreas in the portal vein.

The *LYMPHATICS* pass inwards to the numerous glands situated along the course of the aorta.

The *INFERIOR MESENTERIC PLEXUS* accompanies, with its filaments, all the branches of the artery. It is derived from the solar and aortic plexuses.

*Dissection.* — The large intestines should now be removed altogether, and a ligature placed around the upper part of the rectum. The student should then pin up the liver and inflate the duodenum and stomach with a small quantity of air. The blowpipe may be inserted for this purpose into the upper part of the jejunum, which was left on the removal of the small intestines. Next remove the middle portion of the lesser omentum, and feel for the cœliac axis. The branches of the cœliac axis should then be dissected and followed to their distribution. It would be well to avoid disturbing the cœliac axis itself at present, as it is surrounded by the solar plexus, which must be afterwards examined.

The *CÆLIAC AXIS* is the first single trunk given off by the abdominal aorta; it is very short, and divides into three large arteries, the *gastric*, *hepatic*, and *splenic*.

The *GASTRIC ARTERY* (*coronaria ventriculi*) ascends between the two layers of lesser omentum to the cardiac orifice of the stomach, then runs along the lesser curva-

ture to the pylorus, where it inosculates with the pyloric branch of the hepatic. It is distributed to the lower end of the œsophagus, and the lesser curve of the stomach.

The HEPATIC ARTERY curves forwards and ascends along the right border of the lesser omentum to the liver, where it divides into two branches (right and left) which enter the transverse fissure, and are distributed to the right and left lobes.

The *branches* of the hepatic artery are the

Pyloric.

Gastro-duodenalis { Gastro-epiploica dextra,  
Pancreatico-duodenalis.

Cystic.

The *Pyloric branch* is distributed to the pylorus and lesser curve of the stomach, and inosculates with the gastric.

The *Gastro-duodenalis* descends behind the pylorus, and divides into two branches, the *gastro-epiploica dextra* and *pancreatico-duodenalis*. The *gastro-epiploica dextra* runs along the great curve of the stomach, and inosculates at about its middle with the *gastro-epiploica sinistra*, a branch of the splenic artery. It supplies the great curve of the stomach, and the great omentum, hence the derivation of its name. The *pancreatico-duodenalis* curves along the fixed border of the duodenum, and is distributed to it and to the head of the pancreas: it anastomoses with the first jejunal branch of the superior mesenteric artery.

The *Cystic* is a small branch distributed between the coats of the gall bladder.

The SPLENIC ARTERY passes outwards along the upper border of the pancreas to the spleen, where it divides into five or six large branches, which are distributed to that organ. It usually makes several serpentine bends in its course, and sometimes a complete circular curve upon itself. Its *branches* are, —

Pancreaticæ parvæ,  
Pancreatica magna,  
Vasa brevia,  
Gastro-epiploica sinistra.

The *Pancreaticæ parvæ* are small nutrient branches

distributed to the pancreas, as the splenic artery runs along its upper border. One of these, larger than the rest, follows the course of the pancreatic duct, and is called *pancreatica magna*.

The *Vasa brevia* are several small branches distributed to the great end of the stomach.

The *Gastro-epiploica sinistra* runs forwards from left to right along the great curve of the stomach, and anastomoses with the gastro-epiploica dextra. It is distributed to the greater curve of the stomach and great omentum.

The *GASTRIC* and *SPLenic VEINS* terminate in the portal vein, and the *hepatic veins* in the vena cava.

Each of the arteries is accompanied by a corresponding plexus of nerves derived from the solar plexus; they are the *gastric, hepatic, and splenic plexuses*.

The relations of the vessels situated in the right border of the lesser omentum should now be examined more particularly. The hepatic artery will be found to the left, the ductus communis choledochus to the right, and the portal vein behind and between them. The student will also perceive very distinctly how the lower boundary of the foramen of Winslow is formed by the hepatic artery.

The *DUCTUS COMMUNIS CHOLEDOCHUS* is formed by the junction of the hepatic with the cystic duct. It descends along the right margin of the lesser omentum, and behind the descending duodenum to its inner border. It terminates with the pancreatic duct, near the inferior angle of the duodenum, after running for some distance obliquely between the muscular and mucous coats of the intestine. Just before its termination it is considerably constricted. Its entrance upon the inner surface of the intestine is marked by a small elevated papilla.

The *Liver* may now be removed from the abdomen and examined separately. To effect this object it will be necessary to cut through the folds of peritoneum which are connected with its upper surface, and the hepatic artery, ductus communis choledochus, portal vein, and vena cava from below.

The *LIVER* is situated in the right hypochondriac region, and extends across the epigastrium into the left hypochondrium. It presents a narrow thin border *anteriorly*, which corresponds with the margin of the thorax, and a rounded border *posteriorly*, which rests against the diaphragm. *Superiorly* it is convex, and *inferiorly* concave.



It is divided into *five lobes*, two principal and three minor lobes ; they are the

Right lobe,  
 Left lobe,  
 Lobulus quadratus,  
 ——— Spigellii,  
 ——— caudatus.

The lobes are separated from each other by *fissures*, of which there are also *five*, viz., the

Longitudinal fissure,  
 Fissure for the ductus venosus,  
 Transverse fissure,  
 Fissure for the gall bladder,  
 Fissure for the vena cava.

The *Right* and *Left lobes* are separated by the longitudinal fissure, and in front by the notch which lodges the round ligament. The right is much larger than the left, and presents the subdivisions which give rise to the minor lobes.

The *Lobulus quadratus* is bounded *in front* by the free border of the liver, and, *behind*, by the transverse fissure ; to the *right* by the gall bladder, and to the *left* by the longitudinal fissure.

The *Lobulus Spigellii*\* is a small triangular lobe, which is bounded *in front* by the transverse fissure, and *on the sides* by the fissures for the ductus venosus and vena cava.

The *Lobulus caudatus* is a small tail-like appendage to the lobulus Spigellii, from which it runs outwards like a crest into the right lobe. In some livers it is extremely well marked, in others it is small and ill defined.

The *Longitudinal fissure* runs from before backwards, commencing at a deep notch in the anterior border of the liver. At about half way between the anterior and posterior borders, it is joined by the *transverse fissure* which originates in the right lobe. The continuation of the longitudinal fissure backwards, from the extremity of

\* Adrian Spigel, a Belgian physician, professor at Padua after Casserius in 1616. He assigned considerable importance to this little lobe, but it was described by Sylvius full sixty years before him,

the transverse fissure to the posterior border of the liver, is the *fissure for the ductus venosus*.

The *Fissure for the gall bladder* is simply the depression in which that organ is lodged, and the *fissure for the vena cava* a deep notch, sometimes a short tunnel in the posterior rounded border of the liver through which the vessel passes.

Upon the upper or convex surface of the liver are seen its *ligaments*: these are, the

Two lateral,  
Longitudinal,  
Coronary,  
Round.

The two *Lateral ligaments* are formed by the two layers of peritoneum, which pass from the under surface of the diaphragm to the liver. They correspond with the two lobes; one being the *right*, the other the *left* lateral ligament.

The *Longitudinal ligament* (broad, ligamentum suspensorium hepatis) is an antero-posterior fold of peritoneum, extending from the notch on the anterior border of the liver to the junction of the lateral ligaments.

At the union of the longitudinal ligament with the two lateral, a triangular space is left which is uncovered by peritoneum, and where the diaphragm is in contact with the substance of the liver. The peritoneum around this space forms a kind of corona, hence it is called *coronary ligament*.

The *Round ligament* is a fibrous cord, situated between the two layers of peritoneum in the anterior border of the broad ligament. It may be traced from the umbilicus to the notch in the anterior border of the liver, and through the longitudinal fissure to the vena cava. It is the remains of the umbilical vein of the fœtus.

The vessels entering into the structure of the liver are also *five* in number: they are, the

Hepatic artery,  
Portal vein,  
Hepatic veins,  
Hepatic ducts,  
Lymphatics.

The *Hepatic artery* and *Portal vein* enter the liver at the transverse fissure ; from which point the branches of the portal vein spread out to every part of the liver, so that their direction is from below upwards.

The *Hepatic veins* commence at the circumference of the liver, and proceed from before backwards, to open into the vena cava upon its posterior border. Hence the branches of the two veins cross each other in their course.

The portal vein is accompanied to its ultimate divisions by a loose cellular tissue, the *capsule of Glisson*, which surrounds it in the right border of the lesser omentum. This capsule, by establishing only a loose connection between the vessels and the substance of the liver, permits the veins to contract upon themselves, when emptied of their blood. The branches of the hepatic veins, on the contrary, are closely united by the circumference of their cylinders to the substance of the liver, hence they are unable to contract. The student will, therefore, easily distinguish between the openings of the two veins in a section of the organ : the branches of the *portal vein* will be found *collapsed*, and those of the *hepatic veins* widely *open*. Again, in company with the portal vein, he will observe the hepatic artery and ducts, while the hepatic veins are solitary.

VESSELS AND NERVES. — The liver is supplied with the *hepatic artery* for nutrition ; the *portal vein* for secretion ; and the *hepatic veins* to convey to the inferior cava the residual blood. The smaller *hepatic ducts* unite to form a single duct for each of the two principal lobes, and these again form, by their union, the common hepatic duct.

The *Lymphatics* are variously distributed : those of the convex surface proceed upwards through the anterior mediastinum to the glands about the heart, and those from the concave surface pass backwards to the receptaculum chyli.

The *Nerves* of the liver are the filaments of the hepatic plexus, derived from the solar plexus.

The GALL-BLADDER is of a pyriform shape, and is lodged in a fissure on the under surface of the right lobe.

The apex is directed upwards, and the fundus projects slightly beyond the narrow free border of the liver.

It has three coats, an internal *mucous*, middle *fibrous*, and, external, a partial investment of *peritoneum*.

The *Internal*, or *mucous coat*, presents a beautifully reticulated structure in the interior of the bladder, and at its neck forms a spiral valve. It is continuous through the hepatic duct with the mucous membrane lining all the ducts of the liver, and through the ductus communis choledochus, with the mucous membrane of the alimentary canal.

The *Fibrous membrane* is a thin, but strong layer, formed by an interlacement of tendinous fibres. It is connected on the one side with the liver, and on the other with the peritoneum.

The *Peritoneal* coat is a partial covering, investing only that side of the bladder which is unattached. It serves to bind down the gall-bladder, and keep it in its place.

The excretory duct of the gall-bladder is the *cystic*, which unites with the hepatic to form the *ductus communis choledochus*. It is by the latter that the bile is conveyed into the duodenum.

### *Structure and Minute Anatomy of the Liver, according to Mr. Kiernan.*

The *Liver* is composed of *lobules*, of a connecting medium called *Glisson's capsule*, of the ramifications of the *portal vein*, *hepatic ducts*, *hepatic artery*, *hepatic veins*, *lymphatics*, and *nerves*, and is enclosed and retained in its proper situation by the peritoneum. We shall describe each of these structures singly, following rigidly the discoveries of Mr. Kiernan.

1st. The **LOBULES** are small granular bodies of an irregular form, and presenting a number of rounded projecting processes upon their surface. When divided longitudinally (*fig. 44. 2.*) they have a foliated appearance, and transversely (*fig. 43. 1.*) a polygonal outline with sharp or rounded angles, according to the smaller or greater quantity of Glisson's capsule contained in the liver. The *base* (*fig. 44. 4.*) of each lobule is flattened and rests upon an hepatic vein, which is thence named sublobular. The rest of the surface of the lobule is called *capsular*, and is enclosed in a cellular sheath derived from Glisson's capsule. This cellular sheath separates each lobule from those surrounding it, and the interval in which it is contained is called the *inter-lobular fissure* (*fig. 44. 6. fig. 43. 3.*). At the angle formed by the apposition of several lobules, the inter-lobular fissure



dilates into a small space of a triangular or quadrangular form: this is the *inter-lobular space* (*fig. 43. 13.*) In the centre of each lobule is situated a small vein (*fig. 43. 2. fig. 44. 3.*), the intra-lobular, which runs in the longitudinal direction of the lobule, and passes through the centre of its base to terminate in the sub-lobular vein, and thus forms a principal bond of connection between the lobule and the vein. The intra-lobular vein invariably corresponds with the form of the lobule: it is composed of a central vessel, and of from four to six or eight smaller vessels, which terminate in the central vessel. The central vessel represents the centre of the lobule, and the smaller vessels the number of processes which are developed upon its surface.

There is a slight variety of *form* between the lobules of the centre and those of the surface; the former are more angular, from being compressed by the surrounding substance; the latter have the outline more rounded, and appear larger from being placed obliquely on the hepatic veins which pass nearly parallel with the upper and lower surfaces of the liver to terminate at its posterior border. "The form of the lobules bears no relation to the arrangement of the ducts, the form of each lobule being always correspondent to the branches of the intra-lobular hepatic vein occupying the centre of the lobule."

"Each lobule is *composed* of a plexus of biliary ducts, of a venous plexus formed by branches of the portal vein, of a branch of an hepatic vein, and of minute arteries; nerves and absorbents, it is to be presumed, also enter into their formation, but cannot be traced into them." "Examined with the microscope, a lobule is apparently composed of numerous minute bodies of a yellowish colour, and of various forms, connected with each other by vessels. These minute bodies are the *acini* of Malpighi." "If an uninjected lobule be examined and contrasted with an injected lobule, it will be found that the acini of Malpighi in the former are identical with the injected lobular biliary plexus in the latter, and the blood-vessels in both will be easily distinguished from the ducts."

GLISSON'S CAPSULE is the cellular tissue which envelops the hepatic vessels in the right border of the lesser omentum, and accompanies them through the transverse fissure to their ultimate ramifications. It forms a distinct capsule for each of the lobules, and is continuous with the fibrous layer which invests the entire liver, its *proper capsule*. But "Glisson's capsule," observes Mr. Kiernan, "is not mere cellular tissue; it is to the liver what the pia mater is to the brain; it is a cellulo-vascular membrane in which the vessels divide and subdivide to an extreme degree of minuteness; which lines the portal canals, forming sheaths for the larger vessels contained in them, and a web in which the smaller vessels ramify; which enters the inter-lobular fissures, and with the vessels forms the capsules of the lobules, and which finally enters the lobules, and with the blood-vessels expands itself over the secreting biliary ducts. Hence arises a natural division of the capsule into three portions, a *vaginal*, an *inter-lobular*, and a *lobular portion*."

The *Vaginal portion* encloses the portal vein, hepatic duct, and artery in the canals through which they ramify. In the larger canals

it surrounds the vessels completely, but in the smaller it is situated only to that side on which the duct and artery are placed; the opposite side of the portal vein being in close contact with the capsular surfaces of the lobules.

The *Inter-lobular portion* forming the sheath of each of the lobules, and occupying the inter-lobular fissures, gives support to the ramifications of the portal vein, hepatic ducts, and artery, previously to their entrance into the lobules.

The *Lobular portion* accompanies the vessels into the substance of the lobule.

The PORTAL VEIN ramifies through the liver in canals which commence at the transverse fissure, and spread from below upwards throughout the entire organ. These portal canals are formed by the capsular surfaces of the lobules, and contain, besides the vein, a duct and an artery. The branches of the vein, according to the arrangement established by Mr. Kiernan, are divisible into those which are given off in the canals, *vaginal*; those which ramify into the inter-lobular fissures, *inter-lobular*; and the terminal branches which are distributed within the lobules, *lobular*.

The trunks of the portal vein, hepatic duct, and artery, are completely surrounded by Glisson's capsule in the larger canals; but in the smaller ones (*fig. 43.*) the capsule (9.) is situated only at that side

*Fig. 43.\**



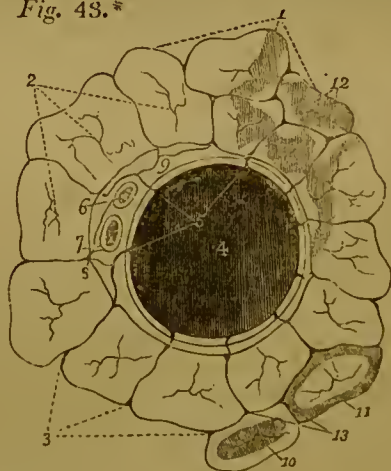

\* *Fig. 43.* Transverse section of a small portal canal and its vessels from Mr. Kiernan's paper in the Philosophical Transactions for 1833.

No. 1. Transverse sections of the lobules of the liver. 2. Intra-lobular hepatic veins in the centres of the lobules. 3. Inter-lobular fissures, in which ramify branches of the portal vein, hepatic artery, and hepatic ducts. 4. The portal vein, from which pass off on all sides inter-lobular veins (5. 5.) which ramify in the inter-lobular fissures. 6. The hepatic artery. 7. The hepatic duct. 8. A branch

on which the duct and artery are placed, the vein on the opposite side of its cylinder being in contact with capsular surfaces of the lobules. The portal vein being thus separated from the lobules, all around in the larger canals, and for one third of its cylinder in the smaller, forms a plexus which ramifies in the capsule of Glisson, and has the effect of bringing the vein in relation with all the lobules forming the canal. The branches of the vein forming this plexus which extends throughout the whole course of the canals, are the *vaginal*, and from the plexus are given off the inter-lobular veins opposite each inter-lobular space. From the side of the vein which is in contact with the lobules in the smaller canals, the inter-lobular veins are given off directly to the inter-lobular spaces, no vaginal branches or plexus being necessary. If the smaller portal veins be laid open, the outline of the lobules bounded by the inter-lobular fissures will be seen through their coats, and the opening of a venous branch will be observed to correspond with each *inter-lobular space*.

“The *Inter-lobular branches* (fig. 43. 5. 5.) of the portal vein cover, with their ramifications, the whole external surface of the lobules, with the exception of their bases, and of those extremities of the superficial lobules which appear on the surfaces of the liver. The freest communications take place between these vessels; when successfully injected, which can be done with size only, the inter-lobular fissures in which they are contained, whether examined on the surfaces of the liver or on the surface of a section, are coloured with the injection. Mercury thrown into a large branch of the portal vein returns by other large branches. This communication takes place through the medium of the inter-lobular branches; for though the vaginal branches in the same canal anastomose freely with each other, yet those of one canal communicate with those of another through the medium of the intervening inter-lobular branches alone. The inter-lobular veins also form communications between the lobular veins of a lobule and those of contiguous lobules. Hence it appears that the freest anastomoses exist between all the branches of the portal vein, and that the inter-lobular branches form the medium of communication.

“When the portal vein is imperfectly injected, and the venous circles, formed by its inter-lobular branches around the lobules, are not brought into view, these branches are seen in the *spaces*, and three or four smaller branches are seen shooting into the fissures communi-

---

from each of the three vessels seen entering one of the inter-lobular fissures. 9. The cellular tissue, Glisson's capsule, by which they are all surrounded. It will be observed that the boundaries of the canal in which the portal vein is lodged, are formed by the sides of the lobules and inter-lobular fissures, and not by the bases of the lobules, as are those of the sub-lobular veins. 10. A lobule in the state of “passive congestion,” or “hepatic venous congestion.” 11. A lobule in the state of portal venous congestion. 12. The patches indicating the existence of “active congestion.”



cating with the spaces. These are the *stellated vessels* of anatomists. When the vessels are well injected the stellæ are all continuous with each other, and the venous circles are formed; the stellated appearance, therefore, arises from the incomplete injection of the vessels."

The *Lobular veins* form a plexus within each lobule, and converge from the circumference to the centre to terminate in the hepatic vein. "This plexus interposed between the inter-lobular portal veins and the intra-lobular hepatic vein, constitutes the venous part of the lobule, and may be called the *lobular venous plexus*. The circular, ovoid, and oblong portions of the biliary plexus, seen," by means of a microscope of moderate power, "between the branches of the venous plexus, are the acini of Malpighi. The venous branches returning the blood from the coats of the ducts, and from the *vasa vasorum* of all the vessels in the liver, terminate in the portal vein."

The HEPATIC DUCT (*fig. 43. 7.*) enters the liver by the transverse fissure, and accompanies the portal vein and hepatic artery throughout all the ramifications of the portal canals, and through the inter-lobular fissures, to the substance of the lobules, wherein it terminates by forming the *lobular biliary plexus*. Hence, the division which Mr. Kiernan has established for the portal vein, hepatic artery, and Glisson's capsule, is equally applicable to the duct, viz. *vaginal, inter-lobular, and lobular*.

The *Vaginal branches* arise from the principal ducts, nearly at right angles, and passing transversely across the capsule, divide into numerous branches, which form the *vaginal plexus*. The branches of the plexus run in the direction of the fissures, so as to form a net-work of vessels, corresponding in form to the fissures upon which they lie. From this net-work of ducts both lobular and inter-lobular branches arise; "the former enter the lobules on the parietes of the canals; the latter leave the canals at the spaces, to ramify between the lobules."

"The transverse branches, and those which arise immediately from them, do not anastomose with each other, but the smaller branches sometimes appear to do so; I cannot, however, from dissection, affirm that they do, for those which appear to anastomose are exceedingly small vessels, and meet each other at the spaces, hence it is difficult to ascertain whether they really anastomose, or enter the spaces together without anastomosing."

The *Inter-lobular ducts* ramify with branches of the portal vein and hepatic artery, upon the capsules of the lobules in the inter-lobular fissures. They communicate very freely with each other, so that injection thrown into the hepatic duct of the left side will return by that of the right.

The *Lobular ducts* enter the substance of the lobules, and form a plexus, the *lobular biliary*, of which the lobule is principally composed. They terminate in cœcal extremities, as do other glands, and form the true glandular portion of the lobule.

"The coats of the ducts are highly vascular: the rugæ on their internal surface, and those on the internal surface of the gall-bladder are formed by the ramifications of the larger blood-vessels, arteries as well as veins, covered by the mucous membrane. This membrane is



studded with vascular papillæ; and to the rupture of the delicate vessels forming these papillæ is to be attributed the facility with which Sæmmering and other anatomists injected the ducts from the arteries and veins, and not to any direct communication between the vessels and the ducts." The venous blood is returned from the ducts into the portal vein.

"From their extreme vascularity alone we might infer, that the ducts serve another purpose besides that of the conveyance of bile; and all anatomists are acquainted with the muciparous follicles of the lining membrane of their larger branches; in the smaller branches the existence of the follicles has been denied. In the former they are irregularly distributed over the surface; in the latter they are closely arranged in two longitudinal lines, occupying opposite sides of the ducts; and arranged in this manner they will be found in the smallest duct that can be examined."

The HEPATIC ARTERY enters the liver with the portal vein and hepatic duct, at the transverse fissure, and accompanies their ramifications to their ultimate terminations. Its branches, therefore, admit of the same division, with those of the portal vein and hepatic duct, into the *vaginal*, *interlobular*, and *lobular*.

In the portal canals, "the hepatic artery (*fig.* 43. 6.) and duct (7.), running together on one side of the canal, or winding spirally within it, are in opposition with but a very limited number of spaces; the two vessels are, however, brought into opposition with all the spaces by means of plexuses, from which the interlobular branches arise." "The branches forming those plexuses are the first which arise from the artery, duct, and vein; they form a vascular sheath around these vessels, and may be called *vaginal branches*."

The *Vaginal branches* anastomose very freely with each other, so much so that "if the left artery be injected in the transverse fissure, the injection will return by the right artery; this communication takes place by means of vaginal branches, which the left artery gives off in the fissure, and which anastomose with similar branches of the right artery."

The *Interlobular arteries* are given off from the vaginal plexus, and enter the interlobular spaces and fissures, and are distributed upon the capsular surface of the lobules, but more particularly within the coats of the interlobular ducts, around which they form a very vascular network. "No anastomoses can be shown to exist between the interlobular arteries;" — "but, as the vaginal arteries communicate freely with each other, and as the interlobular ducts also communicate with each other, and as the arteries ramify in the coats of the ducts, we may conclude that the interlobular arteries anastomose."

"From the superficial interlobular fissures, small arteries emerge and ramify in the *proper capsule*, on the convex and concave surface of the liver, and in the ligaments. These are the *capsular arteries*." Where the capsule is well developed, "these vessels cover the surfaces of the liver with a beautiful plexus," and "anastomose with branches of the phrenic, internal mammary, and supra-renal arteries," and with the epigastric.

"The *Lobular artertes* are exceedingly minute and few in number : they are the nutrient vessels of the lobules, and, probably, terminate in the plexuses formed by the portal vein."

"The **HEPATIC VEINS** are contained in canals, which may be called the *hepatic venous canals*;" they commence in the interior of each lobule, by the intra-lobular vein. The intra-lobular vein, *fig. 44. 3.* pierces the base of each lobule, 5., to enter the sublobular vein, 1.; and the union of the sub-lobular veins forms the large trunks of the hepatic veins, which terminate in the inferior cava. The intra-lobular veins correspond therefore to the inter-lobular branches of the portal vein, duct, and artery; but as the former open directly into the sublobular veins, it follows that the hepatic veins have nothing analogous to the vaginal branches and plexuses of the vessels contained in the portal canals; "and as Glisson's capsule is composed of the vaginal vessels ramifying in cellular tissue, we consequently find nothing similar to this capsule around the hepatic veins." The hepatic veins are, therefore, closely adherent to the surface of the lobules.

The *Intra-lobular veins* (*fig. 44. 3. 3.*), are formed by the converging branches from the lobular-venous plexus; they occupy the centre of each lobule, and pass through its base to terminate in the sublobular veins. They have no communication with the branches of the artery, and "their only office is to convey the blood from the lobular venous plexus."

The *Sublobular veins* (*fig. 44. 1.*), are the branches which unite to

*Fig. 44.\**



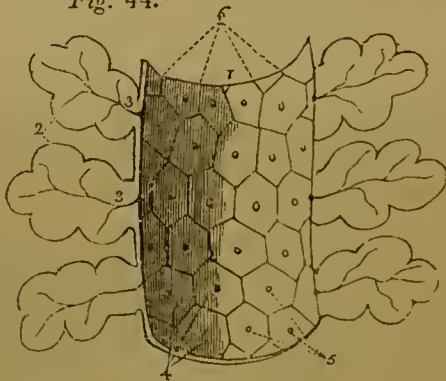

\* *Fig. 44.* The distribution of the hepatic veins, according to Mr. Kiernan. From Mr. Kiernan's paper in the Philosophical Transactions for 1833.

No. 1. A section of a sublobular vein. 2. Longitudinal sections of the lobules, presenting a foliated appearance. 3. 3. Intra-lobular veins. 4. "The bases of other lobules seen through the coats of the vein, and forming the canal in which the vein is contained." 5. The openings of intra-lobular veins, which issue from the centre of the base of each lobule. 6. The interlobular fissures separating the bases of the lobules.

form the trunks of the hepatic veins; they are contained in canals formed solely by the bases of the lobules 4., hence they are named *sublobular*. The bases of all the lobules in the liver are in contact with the cylinder of these veins, and have no intermediate lining of capsular membrane. The coats of the vein are "delicate in texture; they are transparent; the lobules and fissures are seen through them," and "their internal surface is studded with the orifices (5) of the intra-lobular veins," which are seen opening from the centre of the base of each lobule.

"The *trunks*" of the *hepatic veins* "are more dense in structure; their external coat is composed of longitudinal bands; their canals are lined by prolongations of the proper capsule, which render them opaque." The lobules and fissures cannot be seen through them, and "they receive no intra-lobular branches."

"Dense in structure, they are not adapted to receive these minute and delicate veins; their canals, therefore, unlike those containing the sublobular veins, are like those containing the portal veins, composed of the capsular surfaces of the lobules, the intra-lobular branches of which terminate in a neighbouring sublobular vein."

The *nerves* and *deep-seated lymphatics* "ramify in the portal canals; I have not been able to trace them into the interlobular fissures. The *lymphatics* "may always be injected from the duct, and the bile is frequently propelled into the former vessels by injecting the latter." No lymphatics "accompany the hepatic veins." The "*superficial lymphatics* ramify in the proper capsule." "Injection sometimes passes from the arteries and portal veins into the lymphatics."

It is to Mr. Kiernan that anatomical science is indebted for the clear distinct and intelligible idea of the structure of this most complicated organ, which has been furnished by the researches of that anatomist. To value this knowledge as it deserves, we have but to reflect upon the unsuccessful, though not fruitless, labours of those great discoverers in structural anatomy, Malpighi and Ruysch, upon the same subject. It is not, however, in an anatomical or even a physiological point of view merely, that we have to admire these discoveries, for in their practical application to the elucidation of pathological appearances, and the explanation of the phenomena of disease, they are still more interesting.

The liver has been shown to be composed of *lobules*; — the lobules (excepting their bases) are invested and connected together, the vessels supported, and the whole organ enclosed by *Glisson's capsule*; — and they are so arranged that the base of every lobule in the liver is in contact with an hepatic vein.

The *Portal vein* distributes its numberless branches through portal canals which are channelled through every part of the organ; it brings the returning blood from the chylo-poietic viscera; it collects also the venous blood from the ultimate ramifications of the hepatic artery in the liver itself. It gives off branches in the canals which are called *vaginal*, and form a venous *vaginal plexus*; these give off *interlobular branches*, and the latter enter the lobules and form *lobular venous plexuses*, from the blood circulating in which the bile is secreted.



The *Bile* in the lobule is received by a network of minute ducts, the *lobular biliary plexus*; it is conveyed from the lobule into the *interlobular ducts*; it is thence poured into the *biliary vaginal plexus* of the portal canals, and by the transverse branches into the excreting ducts, by which it is carried to the duodenum and gall-bladder, after being mingled in its course with the mucous secretion from the numberless muciparous follicles in the walls of the ducts.

The *Hepatic artery* distributes branches through every portal canal; gives off *vaginal branches* which form an arterial vaginal plexus, from which the *interlobular branches* arise, and these latter terminate in the lobular venous plexuses of the portal vein. It ramifies abundantly in the coats of the hepatic ducts, enabling them to provide their mucous secretion; and supplies the *vasa vasorum* of the portal and hepatic veins, and the nutrient vessels of the entire organ.

The *Hepatic veins* commence in the centre of each lobule by minute radicles, which collect the impure blood from the lobular venous plexus and convey it into the *intra-lobular veins*; these open into the *sublobular veins*, and the sublobular veins unite to form the large hepatic trunks by which the blood is conveyed into the vena cava.

The physiological deduction arising out of this anatomical arrangement, is, that the *bile is secreted from mixed blood*. For the portal veins bringing the returning blood from the chylo-poietic viscera, receive also the venous blood which has resulted from the circulation of the arterial blood in the hepatic arteries, and the arterial blood itself of the terminations of the arteries in the lobular venous plexus. The bile is, therefore, separated from blood derived from *three* different sources.

The pathological deductions depend upon the following facts:— Each lobule is a perfect gland; of uniform structure; of uniform colour; and possessing the same degree of vascularity throughout. It is the seat of a double venous circulation, the vessels of the one (*hepatic*) being situated in the centre of the lobule, and those of the other (*portal*) in the circumference. Now the colour of the lobule, as of the entire liver, depends chiefly upon the proportion of blood contained within these two sets of vessels; and so long as the circulation is natural, the colour will be uniform. But the instant that any cause is developed which shall interfere with the free circulation of either, there will be an immediate diversity in the colour of the lobule.

Thus, if there be any impediment to the free circulation of the venous blood, through the heart or lungs, the circulation in the hepatic veins will be retarded, and the sublobular and the intra-lobular veins will become congested, giving rise to a more or less extensive redness in the centre of each of the lobules (*fig. 43. 10.*), while the marginal or non-congested portion presents a distinct border of a yellowish white, yellow, or green colour, according to the quantity and quality of the bile it may contain. “This is ‘*passive congestion*’ of the liver, the usual and natural state of the organ after death;” and, as it commences with the hepatic vein, it may be called the first stage of *hepatic-venous congestion*.

But if the causes which produced this state of congestion continue,



or be from the beginning of a more active kind, the congestion will extend through the lobular venous plexuses "into those branches of the portal vein situated in the *inter-lobular fissures*, but not to those in the *spaces*, which, being larger, and giving origin to those in the fissures, are the last to be congested." In this second stage the liver has a mottled appearance (*fig. 43. 12.*), the noncongested substance is arranged in isolated, circular, and ramose patches, in the centres of which the spaces and parts of the fissures are seen. This is an extended degree of *hepatic venous congestion*; it is "*active congestion*" of the liver, and very commonly attends diseases of the heart, and acute diseases of the lungs and pleuræ.

There is another form of partial venous congestion which commences in the portal vein: this is, therefore, *portal venous congestion*. It is of very rare occurrence, and Mr. Kiernan has observed it in children only. "In this form the congested substance never assumes the deep red colour which characterises hepatic venous congestion; the inter-lobular fissures and spaces, and the marginal portions of the lobules are of a deeper colour than usual; the congested substance is continuous and cortical, the non-congested substance being medullary, and occupying the centres of the lobules (*fig. 43. 11.*). The second stage of hepatic-venous congestion, in which the congested substance appears, but is not cortical, may be easily confounded with portal venous congestion.

These are instances of *partial congestion*, but there is sometimes *general congestion* of the organ. "In general congestion the whole liver is of a red colour, but the central portions of the lobules are usually of a deeper hue than the marginal portions."

If the stomach be raised and drawn over to the right side, the student will perceive the spleen attached to its greater end.

The SPLEEN is a flattened organ of a dark bluish red colour, convex upon one surface, and concave on the other. Its edges usually present several notches. Its external or convex surface lies in relation with the diaphragm and ribs, the internal or concave, is applied against the great or splenic end of the stomach, and is marked by a fissure (*hilus lienis*), through which the vessels enter and leave the substance of the organ. It is connected to the stomach by a duplicature of peritoneum, which is therefore called gastro-splenic omentum. It is between the two layers of the gastro-splenic omentum, that the vasa brevia reach the great end of the stomach.

*STRUCTURE.*—In addition to its peritoneal covering, the spleen is enclosed in a capsule of elastic tissue, which sends processes into the interior of the organ, and divides it into a number of cells; the fibrous membrane is also

continued inwards, with the vessels forming sheaths for them to their ultimate ramifications.

Some small granular corpuscles are found disseminated through the substance of the spleen in animals, and in a few rare instances they have been observed in man.

The student should now remove the stomach after passing a ligature around the cardiac and pyloric orifices, by dividing the gastro-splenic omentum, and separating its connections with vessels, and with the œsophagus and duodenum.

Having left the duodenum in its normal position, he should inflate it and observe its relations to surrounding parts, and then proceed to examine the pancreas.

The PANCREAS is a conglomerate gland, lying transversely across the posterior wall of the abdomen. It is divided into a greater and lesser end, the great end or head being situated to the right in contact with the descending portion of the duodenum, is enclosed in the triangular space formed by the curved course of that intestine. From the greater end it tapers gradually to the lesser, and terminates in a point near to the concave surface of the spleen. It is covered *in front* by the ascending posterior layer of peritoneum and by the stomach. *Behind* it rests upon the commencement of the vena portæ, the vena cava and the origin of the superior mesenteric artery from the aorta, opposite to the second lumbar vertebra. The transverse duodenum occupies its *lower* border, the superior mesenteric artery and vein being interposed, and the splenic artery and vein are situated along its *upper* margin.

In structure it resembles a salivary gland, consisting of lobules, from which small excretory ducts converge at right angles, to form a single *pancreatic duct*. Near the duodenum this duct is joined by a smaller one (*ductus pancreaticus minor*,) which collects the secretion from the great end of the pancreas. The pancreatic duct terminates near to the inferior angle of the duodenum in a papilla upon the mucous membrane, which is common to it and the ductus communis choledochus. Sometimes the two ducts open separately; at other times they unite previously to piercing the coats of the intestine. Their course between the coats of the duodenum is always very oblique.

The pancreas and duodenum may now be removed, and the nerves and vessels dissected which lie on the lumbar vertebræ.

Near to the cœliac axis on either side and piercing the crus of the diaphragm is a large nerve, the *greater splanchnic* which enters an irregular ganglion of a semilunar form, situated by the side of the cœliac axis.

The SEMILUNAR GANGLIA send numerous branches of communication from one to the other, so as to form an intricate plexus around the cœliac axis, which is called the *solar plexus*. From the *solar plexus*, as from a centre, smaller plexuses are given off, which accompany all the branches of the abdominal aorta, and the aorta itself; hence we have the *gastric plexus*, *hepatic plexus*, *splenic plexus*, *superior mesenteric plexus*, *spermatic plexus*, *inferior mesenteric plexus*, *renal plexus*, *aortic plexus*, &c.

A little external to the greater splanchnic nerve, is the *lesser splanchnic*, which usually pierces the diaphragm over the ligamentum arcuatum internum, and joins the renal plexus.

The SYMPATHETIC nerve, within the abdomen, descends in front of the lumbar vertebræ at each side of the great vessels. It presents four ganglia of a fusiform shape, from which branches are given off to communicate with the spinal nerves and other branches of large size, which pass inwards in front of the great vessels, and unite over the bifurcation of the aorta to form the *hypogastric plexus*. The branches of the hypogastric plexus are distributed to the viscera in the pelvis, and communicate very freely with those of the sacral plexus.

The ABDOMINAL AORTA enters the abdomen through the aortic opening of the diaphragm, and descends, lying rather to the left side of the vertebral column, to the fourth lumbar vertebra, where it divides into the two common iliac arteries.

*RELATIONS.*— It is crossed, *in front*, by the left renal vein, pancreas, transverse duodenum, and mesentery; and, *behind*, is in relation with the thoracic duct and receptaculum chyli. On its *left side* is the left semilunar ganglion and sympathetic nerve; and, on the *right*, the vena cava, right semilunar ganglion, and commencement of the vena azygos.

*BRANCHES.* — The *branches* of the abdominal aorta, in their order of origin, are the

Phrenic,  
 Cœliac axis { Gastric,  
                   { Hepatic,  
                   { Splenic,  
 Superior mesenteric,  
 Supra-renal,  
 Renal,  
 Spermatic,  
 Inferior mesenteric,  
 Lumbar,  
 Sacra-media.

The *Phrenic* are two small arteries which are distributed upon the under surface of the diaphragm.

The *Cœliac axis* is destined to the supply of the stomach and duodenum, liver, spleen, pancreas, and omentum: page 350.

The *Superior mesenteric artery* is distributed to the jejunum, ileum, cœcum, ascending and transverse colon: page 348.

The *Supra-renal* are two small vessels, sometimes branches, of the phrenic or renal arteries, distributed to the renal capsules.

The *Renal arteries* are two large trunks given off on each side of the aorta to the kidneys; the *right* is longer than the left, from the position of the aorta, and crosses behind the vena cava to reach the kidney.

The *Spermatic arteries* are two small vessels given off from the front of the aorta; they pass outwards to the ureters, which they accompany for a short distance, then leave them, and cross the iliacus muscle on each side to the internal abdominal ring, through which they descend along the spermatic canal to the testicle. They are each accompanied by two spermatic veins.

These arteries, in the female, are distributed to the ovaries.

The *Inferior mesenteric artery* supplies the descending colon, sigmoid flexure, and upper part of the rectum: page 349.

The *Lumbar arteries* correspond with the intercostals



in the chest ; they are five in number on each side, and curve around the bodies of the lumbar vertebræ, beneath the psoas muscles, and divide into two branches ; one of which passes backwards between the transverse processes, and is distributed to the muscles of the back, whilst the other supplies the abdominal muscles. In passing between the psoas muscles and the vertebræ, they are protected by a series of tendinous arches, which defend them and the communicating branches of the sympathetic from pressure during the action of the muscle.

The *Sacra media* arises from the aorta at its bifurcation into the two iliacs ; it descends along the front of the sacrum, giving branches on either side, which enter the anterior sacral foramina, and supply the sacral nerves.

The INFERIOR VENA CAVA (*fig.* 13. 10.) commences at the fourth lumbar vertebra, being formed by the union of the two common iliac veins, 11. 11. It ascends along the front of the vertebral column on the right side of the aorta, and reaches the posterior border of the liver. It then passes through a groove in that organ, and through the opening in the central tendon of the diaphragm, and terminates in the under part of the right auricle.

*RELATIONS.* — It is crossed *in front* by the pancreas transverse duodenum and mesentery, and *behind* by the right renal and lumbar arteries. To its *left* is the aorta, and on the *right* the sympathetic nerve.

*BRANCHES.* — The branches which the inferior vena cava receives in the abdomen, are the

Vena-sacra media ( <i>fig.</i> 13. 14.)		
Lumbar	-	15.
Right spermatic	-	16.
Renal	-	17. 18.
Hepatic	-	19.

The *Vena-sacra media* (*fig.* 13. 14.) terminates at the junction of the two common iliac veins.

The *Lumbar veins*, 15. 15., return the venous blood from the muscles of the posterior part of the abdomen, and from the spinal veins. The upper lumbar branches communicate with the azygos veins.

The *Right spermatic vein* (*fig.* 13. 16.) is formed by the union of the veins of the right spermatic cord. It follows the course of the right spermatic artery, and terminates in the inferior cava.

The *Renal veins* (*fig.* 13. 17. 18.) return the venous blood from the kidneys; the left is longer than the right, on account of the position of the vena cava on the right side, and crosses the aorta to open into it. The spermatic vein of the left side terminates, at right angles, in the left renal vein: hence arises an impediment to the return of the blood, both on account of the greater length of the left than the right spermatic vein, and the direction of its entrance into the renal vein. As a consequence of this obstacle, *varicocele* occurs most frequently on the left side.

The *Hepatic veins* are of very large size, and open into the cava while that vessel is situated within the liver.

#### KIDNEYS.

The *Kidneys* are situated in the lumbar regions, on each side of the vertebral column, and behind the peritoneum. They are usually enclosed in a quantity of fat, and rest upon the anterior lamella of the aponeurosis of the transversalis muscle, which separates them from the quadratus lumborum, and upon the lower border of the diaphragm. They are surmounted by the *renal capsules*, two yellowish triangular and flattened bodies, which project inwards towards the vertebral column, and are closely connected with the semilunar ganglia, from which they receive a number of filaments. The renal capsules belong to the economy of the fœtus, in which they are as large as the kidneys themselves. In the adult they consist of two lobes, and have an internal cavity, which contains a dark coloured fluid.

The right kidney is somewhat lower than the left, being pressed downward by the liver; it is in relation in front with the descending portion of the duodenum.

The concavity of the kidney is directed towards the vertebral column, and receives the vessels; the convexity looks outwards towards the parietes.

STRUCTURE. — Each kidney is invested by its proper

*fibrous capsule*. When divided by a perpendicular section, it presents two structures, an external, *vascular* (cortical), which is of a red colour, and consists chiefly of the ramifications of vessels, and an internal, *tubular* (medullary), of a light colour and smooth texture, formed by the aggregation of the minute excretory tubuli. The tubuli are arranged into conical processes, called *Cones*. Each *cone* terminates in a *Papilla*, which is pierced by a number of minute openings, which are the terminations of the tubuli. The points of the papillæ are invested with mucous membrane, which is continuous with the lining of the tubuli, and forms a small cup-like pouch, the *Calyx*, around the extremity of each papilla. There are from fifteen to twenty of these *calices*. Their union at each extremity, and in the middle of the kidney, forms three larger cavities, the *Infundibula*, and the union of the three *infundibula* constitutes the *Pelvis*, from which the ureter passes downwards to the urinary bladder.

The *Ureters* are dilatable tubes, of about the size of a goose quill, and eighteen inches in length. They descend along the posterior wall of the abdomen, and cross, in their course, the psoas muscle, common iliac artery, and vas deferens, and terminate in the posterior and lateral part of the base of the bladder, after passing for some distance obliquely between its coats.

At the concave border of the kidney, the vessels observe the following relation to each other from before backwards, the veins are situated most superficially next the branches of the artery, and then the pelvis and ureter.

The kidney is supplied with *nerves* by the renal plexus, which is derived from the solar plexus and from the lesser splanchnic nerve.

The student must now examine the *Muscles*, which are situated on the posterior wall of the abdomen. These are the

Diaphragm,  
Psoas magnus,  
Psoas parvus,  
Transversalis,  
Quadratus lumborum,  
Iliacus internus.

DIAPHRAGM. — To obtain a good view of this important inspiratory muscle, the peritoneum should be dissected from its under surface. It is the muscular septum between the thorax and abdomen, and is composed of two portions, a greater and a lesser muscle. The *greater muscle arises* from the ensiform cartilage, from the inner surfaces of the six inferior ribs, indigitating with the transversalis, and from the ligamentum arcuatum externum, and internum. From these points which form the internal circumference of the trunk, the fibres converge and are *inserted* into the central tendon.

The *Ligamentum arcuatum externum* is a fibrous band, extending from the last rib to the transverse process of the first lumbar vertebra, it arches across the origin of the quadratus lumborum muscle, and gives attachment to the posterior fibres of the greater muscle of the diaphragm above, and to the anterior lamella of the transversalis below.

The *Ligamentum arcuatum internum*, or proprius, is a tendinous arch thrown across the psoas magnus muscle as it emerges from the chest. It is attached by one extremity to the transverse process of the first lumbar vertebra, and by the other to the body of the second.

The *Tendinous centre* of the diaphragm is shaped like a trefoil leaf; of which the central leaflet points to the ensiform cartilage, and is the largest; the lateral leaflets, right and left, occupy the corresponding portions of the muscle; the right being the larger and more rounded, and the left smaller and lengthened in its form.

Between the sides of the ensiform cartilage and the cartilages of the adjoining ribs, is a small triangular space where the muscular fibres of the diaphragm are deficient. This space is closed only by peritoneum on the side of the abdomen, and by pleura within the chest. It is therefore a weak point, and a portion of the contents of the abdomen might, by violent exertion, be forced through it, producing phrenic or diaphragmatic hernia.

The *Lesser muscle* of the diaphragm takes its origin from the bodies of the lumbar vertebræ by two tendons. The *right*, larger and longer than the left, arises from the anterior surface of the bodies of the second, third, and fourth vertebræ; and the *left* from the side of the second



and third. The tendons form two large fleshy bellies (*crura*), which ascend to be inserted into the central tendon. The inner fasciculi of the two crura cross each other in front of the aorta, and again diverge to surround the œsophagus, so as to present a figure of eight like appearance. The anterior fasciculus of the decussation is formed by the right crus.

The *Openings in the diaphragm* are three: one, quadrilateral in the tendinous centre, at the union of the right and middle leaflets, for the passage of the *inferior cava*; a muscular opening of an elliptic shape, formed by the two crura for the transmission of the *œsophagus* and *pneumo-gastric nerves*; and a third, the *aortic*, which is formed by a tendinous arch thrown from the tendon of one crus to that of the other across the vertebral column, beneath which pass the *aorta*, the *right vena azygos*, and the *thoracic duct*. One of the great splanchnic nerves sometimes passes through the aortic opening, but more frequently they both pierce the crura. The lesser splanchnic nerves pass between the muscular fibres, which proceed from the ligamentum arcuatum internum at each side.

The *Psoas magnus* muscle lies at each side of the vertebral column in the lumbar region. It *arises* from the intervertebral substance of the last dorsal and four upper lumbar vertebræ, and from a tendinous arch thrown across the constricted portion of the bodies of the same bones. These arches are intended to protect the lumbar arteries, and communicating branches of the sympathetic nerve. It is *inserted* with the iliacus muscle by a common tendon into the lesser trochanter of the femur.

The psoas muscle is traversed by the branches of the lumbar plexus, and is pierced by the genito-crural nerve, which runs upon its anterior surface.

The *Psoas parvus* *arises* from the tendinous arches and intervertebral substance of the last dorsal and first lumbar vertebræ, and soon terminates in a long slender tendon which is *inserted* into the pectineal line of the pubis.

The psoas and iliacus muscles are covered in by the *iliac fascia*, which may now be examined. It will be found attached to the inner margin of the crest of the ilium, and to the folded border of Poupert's ligament; in

both of which situations it is continuous with the transversalis fascia. It crosses the psoas muscle, and passes beneath the iliac vessels to be attached to the brim of the pelvis, where it is continuous with the pelvic fascia. *Below* it forms the posterior wall of the sheath of the femoral vessels: and *above* it is continued upon the psoas muscles, to be attached to the sides of the lumbar vertebræ and ligamentum arcuatum internum.

The *Iliacus internus* muscle occupies the fossa on the inner surface of the ilium, from which it *arises*. It is crossed by the external cutaneous nerve; and the crural nerve lies in the groove between it and the psoas magnus. It is *inserted* by a tendon common to it and the psoas magnus, into the trochanter minor.

The psoas magnus should be removed, in order to bring into view the quadratus lumborum muscle.

The *Quadratus lumborum* muscle is concealed from view by the anterior lamella of the aponeurosis of the transversalis muscle, which is inserted into the bases of the transverse processes of the lumbar vertebræ, and ligamentum arcuatum externum. When this lamella is divided, the muscle will be seen *arising* from the last rib, and from the transverse processes of the four upper lumbar vertebræ. It is *inserted* into the posterior fourth of the crest of the ilium. If the muscle be cut across or removed, the middle lamella of the transversalis will be seen attached to the apices of the transverse processes; the quadratus being enclosed between the two lamellæ as in a sheath.

**ACTIONS.**—The diaphragm is an inspiratory muscle the contraction of its fibres increasing the cavity of the chest. It acts also as a muscle of expulsion, by pressing upon the abdominal viscera, as in the expulsion of the excretions of the fœtus, &c. The spasmodic action of the muscle produces hiccup, sobbing, &c.

The psoas and iliacus muscles, flex the trunk upon the lower extremities or the legs upon the pelvis, at the same time everting the foot. The quadratus lumborum is an expiratory muscle, and assists in fixing the chest.

The psoas magnus, if not previously removed, must now be carefully dissected from its origin for the purpose of bringing into view the lumbar plexus of nerves, which is situated behind it.

The LUMBAR PLEXUS of nerves is formed by the anterior branches of the last dorsal and four upper lumbar nerves. The posterior branches passing backwards, to be distributed to the muscles and integument of the loins. The anterior branches increase in size from above downwards, and the posterior diminish in like proportion. The plexus is connected by communicating branches passing from one nerve to the other at their exit from the intervertebral foramina, besides which, each trunk receives one or two filaments from the lumbar ganglia of the sympathetic.

The *Branches* of the *lumbar plexus* are the

Musculo-cutaneous,  
 External cutaneous,  
 Genito-crural,  
 Crural,  
 Obturator.

The *Musculo-cutaneous nerves* (*fig. 2. 3.*), two in number, proceed from the first lumbar nerve. They cross the quadratus lumborum muscle, and, piercing the transversalis, divide into two branches; a *cutaneous branch*, which pierces the muscle, and is distributed to the integument over the hip and buttock; and a *muscular branch*, which winds along the crest of the ilium, and is distributed to the abdominal muscles, lying first between the transversalis and internal oblique, and then between the internal and the external oblique muscle. The *superior nerve*, after piercing the fibres of the internal oblique muscle, passes through the external ring with the spermatic cord, and is distributed to the scrotum; hence it is often called *ilio-scrotal*. The inferior nerve supplies the abdominal muscles.

The *External cutaneous nerve* (*fig. 2. 4.*) (inguino-cutaneous) proceeds from the second lumbar nerve. It pierces the posterior fibres of the psoas muscle, and crossing the iliacus obliquely to the anterior superior spinous process of the ilium, passes into the thigh beneath Poupert's ligament, and distributes cutaneous branches to the integument of the groin and of the outer side of the thigh: see page 12.

The *Genito-crural* (*fig. 2. 5.*) proceeds also from the second lumbar nerve. It traverses the psoas magnus from behind forwards, and runs down on its anterior surface to near Poupart's ligament, where it divides into two branches; *genital*, which passes through the internal abdominal ring, and is distributed to the spermatic cord; and *crural*, which supplies the integument on the inner side of the thigh.

The *Crural nerve* (*fig. 2. 6.*) is formed by the union of branches from the second, third, and fourth lumbar nerves. It passes beneath the psoas magnus, and runs along its outer border to the thigh, where it is distributed: see page 25.

The *Obturator nerve* (*fig. 2. 12.*) is formed by the union of two branches, one from the third and the other from the fourth lumbar nerve. It runs along the inner border of the pelvis, resting upon the pelvic fascia to the obturator foramen, through which it emerges to supply the muscles on the inner side of the thigh.

The last lumbar nerve, the *lumbo-sacral* (*fig. 6. 1.*) descends into the pelvis to join the four upper sacral nerves, and assists in forming the sacral plexus.



## CHAPTER IX.

## PELVIS AND ORGANS OF GENERATION.

THE student must now turn his attention to the study of the viscera of the pelvis; therefore, after examining their relative position from above, he should proceed to separate the os innominatum of the left side, so as to obtain a side view of these organs. For this purpose he must divide the pubis with the saw on the left side, a little external to the symphysis. Then let him cut through the psoas muscle and iliac vessels opposite the sacro-iliac symphysis, and divide the ligaments of that articulation. Next cut away with the scalpel the structures adhering to the inner surface of the pubis and ischium of the same side, force the os innominatum outwards and remove it altogether. We shall first consider the contents of the male, and then of the female pelvis.

The *Viscera* of the *male pelvis* are the

Bladder,  
Prostate gland,  
Vesiculæ seminales,  
Rectum.

A careful dissection of the side of the pelvis, when the os innominatum has been removed, will bring these organs distinctly into view.

**BLADDER.** — The *Bladder* is an oblong membranous viscus, situated behind the pubis and in front of the rectum. It is larger in its vertical axis than from side to side. It is divided into *body*, *fundus*, *base*, and *neck*. The *body* (*fig.* 45. 1.) comprehends the middle zone of the organ; the *fundus*, 2., its upper segment; the *base*, 6., the lower broad extremity, which rests upon the rectum; and the *neck* the narrow constricted portion which is applied against the prostate gland. The bladder is retained in its proper situation by ligaments.

The walls of the pelvis, in addition to the bones by which they are formed, are lined internally by the peritoneum; the pelvic fascia, which is continued downwards from the iliac fascia, and is attached below to the sides of

the bladder and rectum; the levator ani muscles, the obturator fascia, and the internal obturator muscle.

The *Ligaments of the bladder* are the *true and false*;

Fig. 45.\*



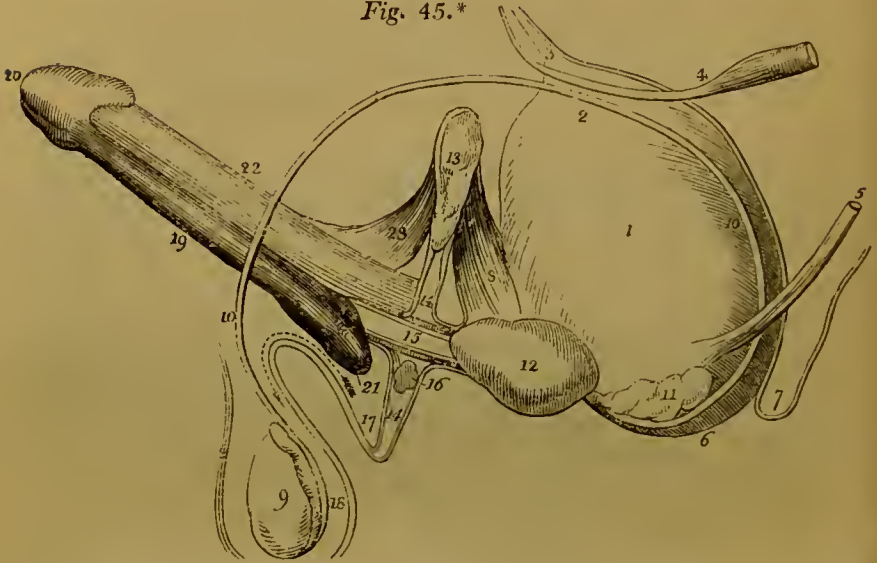

\* Fig. 45. A side view of the male organs of generation, with a section of the perineum, showing the arrangement of the deep and superficial fascia.

No. 1. The body of the bladder. 2. Its fundus. 3. The urachus, proceeding from the apex of the bladder, and covered by peritoneum. 4. The umbilical artery at the point where it becomes obliterated, and forms a fibrous cord which passes forwards by the side of the bladder, and then ascends to the umbilicus. 5. The ureter. 6. The base of the bladder. 7. The fold of peritoneum formed between the rectum and bladder. 8. The anterior ligaments of the bladder. 9. The testicle. 10. 10. The vas deferens. 11. The vesicula seminalis of the left side. 12. The prostate gland. 13. The symphysis pubis. 14. 14. The two layers of the deep perineal fascia, enclosing (15) the membranous portion of the urethra. The dark bands immediately above and below this portion of the urethra, are the cut edges of the compressor urethræ muscle. 16. One of Cowper's glands. 17. The continuation of the two layers of the deep perineal fascia, with the superficial fascia, which proceeds forwards upon the bulb, and is then lost in the dartos of the scrotum (18). The space in which the number (17) is situated, is that occupied by the muscles, vessels, and nerves of the perineum: the arrow marks the direction which urine would take when infiltrated into the perineum. 19. The corpus spongiosum penis. 20. The glans penis. 21. The bulb. 22. The corpus cavernosum of the left side. 23. The ligamentum suspensorium penis.

the *true ligaments* are seven in number, two posterior, two anterior, two umbilical ligaments, and the urachus. The *false ligaments* are four in number, and are formed by the peritoneum.

The two *Posterior ligaments* are formed by the reflection of the pelvic fascia upon the sides of the base of the bladder.

The *Anterior ligaments* (*fig. 45. 8.*) are also formed by the pelvic fascia, which passes from the inner surface of the pubis, on each side of the symphysis, to the front of the bladder.

The *Umbilical ligaments* (*fig. 45. 4.*) are the fibrous cords which result from the obliteration of the umbilical arteries of the fœtus; they pass forwards on each side of the fundus of the bladder, and ascend beneath the peritoneum to the umbilicus.

The *Urachus* (*fig. 45. 3.*) is a fibrous cord formed by the obliteration of a tubular communication in the embryo; it is very strong and is attached to the apex of the bladder, and thence ascends to the umbilicus.

The umbilical ligaments and urachus guide the ascent of the bladder in retention of urine.

The *False ligaments* are folds of the peritoneum.

The two *Posterior* correspond with the passage of the ureters from the pelvis to the base of the bladder; and the two *lateral* are formed by the vasa deferentia, as they pass inwards from the internal abdominal ring to the sides of the fundus of the bladder.

The *Ureters* (*fig. 45. 5.*) terminate in the sides of the base of the bladder, and pass for some distance obliquely between its coats, before they open on the mucous membrane.

Their openings into the bladder are constricted, and surrounded by the thick and dense submucous tissue of the trigone vesicale, which prevents their free dilatation in an over distended state of the bladder, or in the passage of a calculus. The obliquity of their entrance is preserved by the two *muscles of the ureters*, which are attached to their openings of entrance behind, and converge as they advance forwards to be inserted into the fibrous tissue of the uvula.

The ureters are crossed in their course on the sides of

the bladder by the vasa deferentia, which descend internally to them to the necks of the vesiculæ seminales at the base of the prostate gland.

The *Coats of the bladder* are three — a partial external coat, derived from the *peritoneum*, a *muscular coat*, and an internal lining membrane, or *mucous coat*. The *peritoneal coat* covers the posterior surface and sides of the bladder, from about opposite the point of termination of the two ureters to its summit, whence it is guided to the anterior wall of the abdomen by the umbilical ligaments and urachus. The *muscular coat* consists of two layers of muscular fasciculi, which are disposed around the bladder in various directions, and cross each other in their course. Those of the *external layer* are longitudinal; they commence upon the upper surface of the prostate, where they are clustered together, and are firmly connected with the anterior ligaments of the bladder. Hence the lower fibres of these ligaments are sometimes called the *tendons of the bladder*. They then pass upwards upon the anterior surface of the organ, turn around its fundus, and return upon the posterior surface to the base of the prostate gland, where they are inserted into the fibrous tissue of the neck of the bladder. The lateral fibres pass off obliquely upon the sides of the organ, and some form loops of support to the ureters at their entrance between the coats of the bladder. The *internal layer* is best dissected by removing the mucous membrane from the inner surface of the bladder: it may also be demonstrated by dissecting off the longitudinal layer. The internal layer consists of muscular fibres, which are disposed in an oblique, spiral, and transverse direction, and cross each other frequently. They cease almost entirely at the neck of the bladder, and very few transverse fibres can be detected in this situation, so that the term "*sphincter vesicæ*" is very incorrect. This has been very clearly proved by the investigations of Mr. Guthrie.\*

The aggregate of the muscular fibres of the bladder is called *detrusor urinæ*.

The *mucous coat* is thick and smooth, and in a con-

\* "On the Anatomy and Diseases of the Neck of the Bladder and of the Urethra."



tracted state is thrown into a number of rugæ. It lines the interior of the bladder, is continuous, by means of the ureters, with the mucous lining of the kidney and uriferous tubuli, and, through the urethra, with the prostatic cœca, seminiferous tubuli, and Cowper's glands. It is but loosely connected with the muscular coat, and is sometimes, as in violent exertion, or in the continued efforts arising from the irritation of stone, or old stricture, forced between its fibres, and made to form a protrusion externally to the bladder. This is *encysted bladder*, and several of these cysts\* may exist in the same individual. Sometimes they contain calculi; and, when a stone has escaped into one of these sacs, it ceases to be a source of irritation to the patient.

The *Submucous tissue* is moderately thick throughout the whole of the bladder; but around the openings of the ureters, at the trigone vesicale, and around the neck of the bladder and urethra, it becomes still thicker, more dense, and "elastic, and is continuous with the elastic membrane of the urethra." Mr. Guthrie considers it as a "superadded structure," which, by becoming thickened in chronic disease of the bladder, gives rise to the formation of a "bar or dam," quite independent of any enlargement of the prostate gland, and forms a considerable, and even fatal obstruction to the passage of the urine.

Upon the inner wall of the *base of the bladder*, is a triangular smooth surface called "*trigone vesicale*," which is the most sensitive part of the whole organ, so that when rough calculi become placed against it, they give rise to extreme pain. The apex of the angle is situated at the commencement of the urethra, and corresponds with the projection of mucous membrane called *uvula vesicæ*; the posterior angles are formed by the openings of the ureters. The sides are bounded by two elevated ridges of mucous membrane, produced by two muscular bands, which pass from the extremities of the ureters to the commencement of the urethra; these are the *muscles of the ureters*; they consist partly of muscular and partly of elastic tissue.

\* Our respected teacher, Mr. Abernethy, used to show a beautiful specimen of this disease in his lectures; it is still preserved in the Museum of St. Bartholomew's Hospital: there are several fine specimens of it in the Museum of the College of Surgeons.

The three sides of the trigone are about an inch and a quarter in length.

The external surface of the *trigone vesicale* is also triangular, and is closely adherent to the rectum. It is bounded behind by the fold of peritoneum (*fig. 45. 7.*), that passes from the rectum to the bladder; on each side by the vasa deferentia and vesiculæ seminales, and the apex, by the third lobe of the prostate gland. It is through this triangle that the opening is made in the recto-vesical operation for puncture of the bladder. The operator must therefore be careful in selecting the centre of the space: if he push the trochar too near the prostate, he may wound that gland and not enter the bladder; if to either side, the vasa deferentia or vesiculæ seminales may be transfixed; and if too far posteriorly he may wound the peritoneum, and anticipate all the dangers of peritoneal inflammation. The adhesion between the bladder and rectum might also be separated by an inexperienced operator.

The URETHRA is the excretory canal of the bladder, it commences at the neck of that organ, and terminates at the meatus upon the glans penis. It is about nine inches long, and is divided into three portions; the *prostatic*, *membranous*, and *spongy*.

The *Prostatic urethra* is the most dilated part of the canal, and is a little more than an inch in length. It is situated in the prostate gland, one third nearer to the upper than to the lower surface of that body. Upon its inferior wall or floor is a lengthened fold of mucous membrane, called *caput gallinaginis*, (cocks-comb) or *veru montanum*. At the commencement of this fold is a pouch of the mucous membrane, the *sinus pocularis*, and into this pouch open the two *ejaculatory ducts* from the vesiculæ seminales. On either side of the *veru montanum* are a number of openings, the terminations of the *prostatic ducts*.

The *Membranous portion* of the urethra (*fig. 45. 15.*) is the narrowest part of the canal, is a little less than an inch in length, and is situated within the two layers of the deep perineal fascia. Its coverings are, the mucous lining; an elastic fibrous coat; a muscular covering from the compressor urethræ muscle; and a fibrous investment from the deep perineal fascia. Immediately that it

escapes from the deep perineal fascia, it is received into the upper part of the bulb of the urethra, and becomes the spongy portion.

The *Spongy portion* of the urethra is named from being inclosed by the corpus spongiosum penis. The commencement of the corpus spongiosum forms the *bulb*, hence the included urethra is called the *bulbous portion*. Next to the prostatic portion, the bulbous is the most dilated part of the canal. In the body of the corpus spongiosum, the canal diminishes in size, but, within the glans penis, it forms a third dilatation called *fossa navicularis*, and, at the meatus contracts so much as to be smaller than at any other part of the tube.

The bulbous portion has, opening into it, the two small excretory ducts of *Cowper's glands*. These small bodies (*fig. 45. 16. fig. 48. 11.*), about the size of peas, are situated immediately beneath the membranous portion of the urethra, between the two layers of the deep perineal fascia, and are covered by the inferior fasciculus of the compressor urethræ muscle. They are composed of mucous follicles and their ducts, about three quarters of an inch in length, pass forwards to open into the bulbous urethra.

In the mucous membrane are a number of mucous follicles or *lacunæ*. These are most numerous upon the upper wall of the canal, and have their openings directed forwards so as to catch the point of a catheter in its passage into the bladder, and give rise to a temporary impediment. In a case of this kind the instrument should be withdrawn a little, and then pushed gently on, with a slight depression of the point.

One of these lacunæ, larger than the rest, is called *lacuna magna*; it is situated at about an inch and a half from the meatus. It is said to be the seat of the secretion of the drop of matter which is squeezed from the urethra in old gonorrhœa.

PROSTATE GLAND. — The *Prostate gland* (*fig. 45. 12.*) surrounds the upper surface of the neck of the bladder, and is situated within the pelvis. It has the shape and size of a Spanish chesnut; the base being directed backwards towards the bladder, the apex forwards to the deep perineal fascia; the flat side upwards, and the



convex side downwards. The latter lies in contact with the rectum, and may be distinctly felt through its coats.

It is retained in its place by the two tendons of the bladder, which are continuous with the anterior ligaments of the bladder, by the attachments of the pelvic fascia below, and by a process of the internal layer of the deep fascia, which forms a sheath around the membranous urethra, and is inserted into the prostate.

It consists of three lobes, *two lateral* and *a middle lobe*; the latter is a small transverse process connected with the base of the gland. It supports the elastic tissue which forms the projection of mucous membrane at the commencement of the urethra, called uvula vesicæ, and when enlarged presses the uvula inwards towards the interior of the bladder, and produces a great impediment to the flow of urine.

The *Ducts* of the prostate, from twenty to twenty-five in number, open into the prostatic urethra on each side of the veru montanum.

The urethra, in passing through the prostate, lies nearer to its upper than its lower surface.

**VESICULÆ SEMINALES.** — At the base of the prostate gland are the *vesiculæ seminales* (*fig. 45. 11.*) each formed by the convolutions of a single dilated tube, and enclosed in a dense fibrous membrane. Their larger extremities are directed backwards, and are separated from each other by a considerable interval; the smaller converge to a point anteriorly, and almost meet at the base of the prostate gland. They form in this manner the lateral boundaries of a triangular space, which corresponds with the triangle on the inner surface of the bladder, called trigone vesicale.

**VASA DEFERENTIA.** — The *Vas deferens* (*fig. 45. 10.*) from each testicle enters the abdomen at the internal abdominal ring, and passes inwards to the side of the fundus of the bladder; it then descends along its posterior surface, and crosses the direction of the ureter to the base of the prostate gland. When it reaches the vesicula seminalis it becomes connected by cellular tissue to its inner border, and terminates by a small duct, which unites with a similar duct from the vesicula seminalis, to form the *ductus ejaculatorius*. The *ejaculatory duct* is about three



quarters of an inch in length, and passes forwards between the prostate gland and the lining membrane of the urethra, to terminate near its fellow of the opposite side in the sinus pocularis.

If the bladder and rectum be separated from their lateral connections and turned down, the attachments of the pelvic fascia and the levator ani muscle may next be seen and examined.

The *Pelvic fascia* is continuous with the iliac fascia along the border of the pelvis, and is prolonged downwards, so as to line the interior of its cavity. At its lower part it is reflected from the sides of the pelvis upon the rectum, the base of the bladder, and prostate gland, forming the *lateral true ligaments of the bladder*. In front it forms its *anterior true ligaments*. If this fascia be carefully raised, a thin layer of muscular fibres will be seen beneath it, which should now be dissected.

The *Levator ani* is a thin plane of muscular fibres, situated on each side of the pelvis. It *arises* from the inner surface of the pubis, from the spine of the ischium, and between those points from the angle of union between the obturator and the pelvic fascia. Its fibres descend to be *inserted* into a raphé in front of the coccyx, into the lower part of the rectum, base of the bladder, and prostate gland.

Wilson's and Guthrie's muscles (the compressor urethræ) are situated between the two layers of the deep perineal fascia, and are described with the perineum.

**ACTIONS.** — The use of the levator ani is expressed in its name. It is the antagonist to the diaphragm and the rest of the expulsive muscles, and serves to support the rectum and vagina during their expulsive efforts. In the operation for lithotomy on children and emaciated persons, its action is often very remarkable, contracting spasmodically, and producing a fluttering which is very annoying to the operator.

If the levator ani muscle be separated from its origin, and turned downwards, the *obturator fascia* will be seen beneath, and the mode of origin of the middle fibres of the muscle may be examined. The obturator fascia binds down the internal obturator muscle, and covers in the internal pudic vessels and nerve.

The *Arteries and Nerves of the pelvis* should now be dissected. This is easily done by taking the trunk of the internal iliac as a guide to its branches.

The *Nerves* forming the sacral plexus may be traced from the anterior sacral foramina.

The INTERNAL ILIAC ARTERY, as soon as it enters the pelvis, divides into two trunks, an anterior and posterior; the *anterior division* has connected with it the remains of the umbilical artery, and then divides into the ischiatic and internal pudic arteries; the *posterior division* gives off the smaller pelvic branches, and passing out of the pelvis becomes the gluteal artery. The *branches* may be thus arranged.

*Anterior Trunk.*

Umbilical,  
Ischiatic,  
Internal pudic.

*Posterior Trunk.*

Ilio-lumbar,  
Obturator,  
Lateral sacral,  
Gluteal.

The *Umbilical* is the commencement of the fibrous cord, which passes forwards by the side of the fundus of the bladder, and then ascends converging to the urachus, and its fellow of the opposite side, as far as the umbilicus.

It is pervious for a short distance only, and gives off several small branches, called *superior vesical*, which are distributed to the fundus and side of the bladder, and extend as far as the prostate gland.

The *Ischiatic artery* descends to the lower border of the great sacro-ischiatic foramen, and escapes from the pelvis below the pyriformis muscle. It gives off a few small branches within the pelvis to the rectum, fundus of the bladder, and vesiculæ seminales: see page 36.

The *Internal pudic artery* also passes through the great sacro-ischiatic foramen, below the pyriformis muscle, but nearer to the sacrum than the ischiatic. It crosses the spine of the ischium, and re-enters the pelvis through the lesser sacro-ischiatic foramen: it then crosses the tuberosity of the ischium at about an inch from its lower border, resting upon the obturator muscle, and bound down by the obturator fascia. It next ascends along the edge of the ramus of the ischium and pubis, between the

two layers of the deep perineal fascia, giving off branches to the perineum and penis, and terminates in the dorsalis penis artery. Its branches within the pelvis are the middle hemorrhoidal.

In the female it is distributed in the same manner to the perineum and external organs of generation.

The *Ilio-lumbar artery* ascends beneath the psoas muscle to the posterior part of the crest of the ilium, along which it takes its course, supplying the adjoining muscles. It inosculates with the lumbar arteries and with the circumflexa ilii.

The *Obturator artery* passes forwards a little below the brim of the pelvis, to the upper border of the obturator foramen. It enters the thigh through an opening in the obturator ligament, and is distributed to the muscles of the upper and inner part of the thigh, and to the hip joint: see page 24.

The *Lateral sacral* is a small artery which runs by the side of the anterior sacral foramina, and sends branches into them for the supply of the sacral nerves. It anastomoses with the sacra-media.

The *Gluteal artery* passes directly outwards through the upper part of the great sacro-ischiatic foramen, above the pyriformis muscle, and is distributed to the gluteal muscles: see page 35.

SACRAL PLEXUS OF NERVES. — The *Sacral plexus* is formed by the anterior branches of the last lumbar and four upper sacral nerves, and receives filaments from the sympathetic ganglia. The last lumbar nerve is called *lumbo-sacral*; it gives origin to the *gluteal nerve*.

The *Branches* of the sacral plexus are, the *visceral*, which are distributed to the viscera of the pelvis, viz., the bladder, prostate gland, uterus, rectum, &c., and communicate very freely with the termination of the hypogastric plexus; and the *external*, which are three in number.

Internal pudic,  
Lesser ischiatic,  
Greater ischiatic.

The *Gluteal nerve* passes out of the pelvis with the gluteal artery, through the great sacro-ischiatic foramen,

above the pyriformis muscle, and is distributed with the branches of that artery.

The *Internal pudic nerve* passes out of the pelvis through the great sacro-ischiatic foramen, below the pyriformis muscle, and follows the course and distribution of the internal pudic artery.

The *Lesser ischiatic nerve* passes out of the pelvis through the great sacro-ischiatic foramen, in company with the great ischiatic nerve, and is distributed to the muscles of the ischiatic region, and to the integument on the posterior aspect of the thigh : see page 37.

The *Great ischiatic nerve* is formed by the union of all the nerves which form the sacral plexus. It is a thick nervous band of considerable breadth. It leaves the pelvis through the great sacro-ischiatic foramen, below the lower border of the pyriformis muscle, and is distributed to the lower extremity : see page 38.

The two last sacral, or rather, the *Coccygeal nerves*, are distributed to the lower extremity of the rectum and perineum, and communicate with branches of the hypogastric plexus.

The SYMPATHETIC NERVE within the pelvis is composed of four or five small ganglia on each side, which terminate on the coccyx in a single ganglion, called *ganglion impar*. The sacral ganglia give filaments to each of the sacral nerves and visceral filaments, which are distributed to the viscera of the pelvis, and communicate with the filaments of the hypogastric plexus.

### *External Organs of Generation in the Male.*

PENIS. — The *Penis* is composed of three lengthened bodies, closely united to each other, the two *corpora cavernosa*, and the *corpus spongiosum*.

The *Corpora cavernosa* (*fig. 45. 22.*) are firmly attached at their commencement to the ramus of the ischium and pubis, where they form the *crura penis*; they then pass forwards, and meeting in the middle line, become intimately united, and constitute the chief bulk of the body of the penis. They consist of cellular structure enclosed in a very dense fibrous investment, and are separated by



an incomplete partition, which is named *septum pectini-forme*. They terminate anteriorly in a rounded extremity, which is received into a depression on the posterior part of the glans penis.

The *Corpus spongiosum* (*fig. 45. 19.*) is situated in the groove upon the under surface of the two corpora cavernosa. It commences, posteriorly, by a considerable enlargement, which is called the *bulb*, 21., and terminates, anteriorly, in a rounded extremity, named the *glans penis*, 20. The *bulb* is attached to the anterior layer of the deep perineal fascia, by a process which is sent forwards to enclose the membranous portion of the urethra. The corpus spongiosum is connected to the corpora cavernosa by means of cellular tissue, and the glans is applied against their extremity and attached to it by the same medium. The urethra enters the bulb as soon as it escapes from the deep perineal fascia, and runs forwards through the corpus spongiosum to the meatus.

The corpus spongiosum is named from its spongy cellular structure, which resembles that of the interior of the corpus cavernosum. It is enclosed in a thin layer of fibrous membrane.

The *Glans penis* (*fig. 45. 20.*) is covered by a very thin cuticle, and is surrounded by an elevated ridge, called *corona glandis*. A number of sebaceous glands, the *glandulæ odoriferae*, or Tyson's glands, are situated around the *corona*. The glans is protected by a duplicature of integument, called the *prepuce*, which is retained in connection with the under surface of the glans, by a thin fold called the *frænum preputii*. There is a deep fossa around the *corona glandis*, between it and the attachment of the prepuce, in which syphilitic sores occasionally occur; when this is the case, they are extremely troublesome, and often burrow beneath the *corona* to a considerable depth.

The integument of the penis is remarkable for its looseness, and for the absence of adipose substance in its cellular tissue.

The penis is supported by a ligament, *Ligamentum suspensorium* (*fig. 45. 23.*), which descends from the symphysis pubis, to be inserted by two portions into the corpora cavernosa.

VESSELS AND NERVES. — The *Arteries* of the penis are derived from the internal pudic; they are the arteries of the bulb, of the corpora cavernosa, and of the dorsum of the penis. The *Veins* return the blood by the sides of the arteries to a plexus situated around the neck of the bladder. The *dorsal vein* is of very large size, and runs from before backwards in the groove on the dorsum of the penis. It passes between the two portions of the suspensory ligament, and beneath the pubic symphysis, to open into the vesical plexus.

The *Lymphatics* pass outwards to the inguinal glands.

The *Nerves* are branches of the internal pudic nerve and hypogastric plexus, and accompany each branch of the arteries.

SCROTUM. — The *Scrotum* (purse, leather bag) is the tegumentary fold which contains the testicles. It consists of two layers, the *integument* and *dartos*.

The *Integument* is extremely thin, and in very large quantity. It is covered with hairs issuing obliquely from the skin, and having prominent roots. Along the middle line it is marked by a raphé.

The *Dartos* is a contractile fibrous layer, situated immediately beneath the integument, and forming a distinct covering. It also divides the cavity of the scrotum into two equal chambers by a septum (*septum scroti*) of the same structure.

The *Structure of the dartos* is intermediate between muscle and elastic fibrous tissue, and is called by some authors "*dartoid tissue*."

TESTICLE. — The *Testicles* are lodged within the two cavities formed by the dartos, and are surrounded by an extremely loose and abundant cellular tissue, which contains no adipose substance.

The *Coverings* of the *spermatic cord* and *testicle*, are the

Spermatic fascia,  
Cremasteric,  
Fascia propria.

The *Spermatic fascia* is the intercolumnar fascia derived from the external abdominal ring, which is carried downwards with the testicle in its descent in the fœtus.

The *Cremasteric covering* (*erythroid*) is formed by the expansion of the fibres of the cremaster muscle, which are also carried down in the descent of the testicle.

The *Fascia propria* consists of the transversalis fascia, carried down by the testicle in its descent.

The *Proper coverings of the testicle* are, the *tunica vaginalis*, and *tunica albuginea*.

The *Tunica vaginalis* is a pouch of serous membrane derived from the peritoneum in the descent of the testicle, and afterwards obliterated from the abdomen to within a short distance of the testicle. Like other serous coverings, it is a shut sac investing the organ, and thence reflected so as to form a bag around its circumference; hence it is divided into the *tunica vaginalis propria*, and *tunica vaginalis reflexa*.

The *Tunica albuginea* is a thick fibrous membrane of a white colour, and is the proper tunic of the testicle. From the union of a serous membrane with a fibrous tunic, the tunica vaginalis is considered as a fibro-serous membrane, and is ranged with the dura mater and pericardium. If the tunica vaginalis reflexa be laid open, it will be found to contain, in its interior, the testicle and a flattened body lying to its outer side, the epididymis.

The *Testicle* \* is an ovoid gland slightly flattened at its sides. If it be divided by a transverse section, it will be observed that the tunica albuginea (*fig.* 46. 1.), after investing it completely, is reflected inwards along its posterior border, so as to form a projecting ridge in its interior, called *mediastinum testis*, 2., (*corpus Highmorianum*. †) From the mediastinum, a number of *fibrous cords*, 3. pass off and radiate in all directions towards the inner

\* For the anatomy of the testicle, we would advise the student to consult Sir Astley Cooper's beautiful monograph, entitled, "Observations on the Structure and Diseases of the Testis." A sight of the preparations and injections of this organ and of the thymus gland is one of the greatest anatomical treats that this town is capable of affording.

† Nathaniel Highmore, a physician of Oxford, in his "Corporis Humani Disquisitio Anatomica," published in 1651: he considers the *corpus Highmorianum* as a duct formed by the convergence of the fibrous cords, which he mistakes for smaller ducts.

surface of the tunica to which they are firmly attached. For a knowledge of the use of this arrangement, as of many other very important structures in the body, anatomists are indebted to Sir Astley Cooper, who has shown that this simple disposition is beautifully adapted to the purpose of preventing the compression of the substance of the testicle: and, truly, we know of no structure in the animal economy that evinces more striking evidence of design than does this.

In the section of the mediastinum testis, two groups of minute foramina will be observed, one near the external surface of the mediastinum, consisting of divided arteries and veins; the other near to its inner edge, — of the divided tubes of the rete testis.

Upon the inner surface of the tunica albuginea, is the *tunica vasculosa testis* (*fig. 46. 4.*), the nutrient membrane of the testicle. It sends vascular processes inwards between the lobules. Sir Astley Cooper has compared the tunica albuginea to the dura mater, and the tunica vasculosa to the pia mater of the brain.

The *Substance of the testis* is composed of minute tubes, (*tubuli seminiferi*) very much convoluted and arranged in lobules (*fig. 46. 5.*), (*lobuli testis*). The apices of the lobules are directed towards the mediastinum, and terminate in small, straight ducts called *vasa recta*, 6. The vasa recta form a net-work of minute tubes, running from below upwards within the substance of the mediastinum, which is called the *rete testis*, 7. The ducts forming the rete, quit the testis at its upper and posterior part under the name of *vasa efferentia*, 9. 9., which are eight or ten in number, and the vasa efferentia become convoluted into cones, called *coni vasculosi*, 10. The convolutions of the vasa efferentia, external to the testicle, constitute the *epididymis*. The upper end of the epididymis is of large size, from the great assemblage of convoluted tubes in the coni vasculosi; hence it is named *globus major*, 10. The middle portion or body of the epididymis, 11., is formed by the convolutions of a single tube, and the lower portion, or *globus minor*, 12., consists of the convolutions of the vas deferens, previously to commencing its ascending course. The convolutions of these tubes in the epididymis



Fig. 46.\*



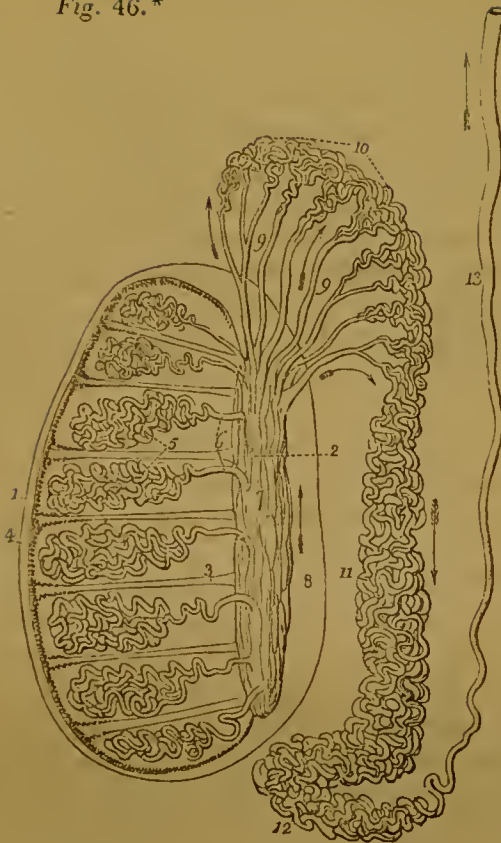

\* Fig. 46. The anatomy of the testicle.

No. 1. The tunica albuginea. 2. The mediastinum testis, or corpus Highmorianum. 3. A fibrous cord passing between two of the lobules from the mediastinum to the inner surface of the tunica albuginea. Similar cords are observed between the other lobules. 4. The tunica vasculosa or pia mater testis. 5. Two of the lobules of which the substance of the testicle is composed. They are seen to consist of the convolutions of minute tubes, tubuli seminiferi. 6. The small straight tubes by which the tubuli seminiferi terminate, vasa recta. 7. The rete testis, an aggregation of tubuli situated in the anterior half of the mediastinum. The posterior half (8.) is occupied by the arteries and veins. 9. 9. The vasa efferentia. 10. The conical convolutions of tubuli called coni vasculosi. This portion of the organ being of large size, and situated externally to the testicle, is the globus major of the epididymis. 11. The body of the epididymis. 12. The globus minor of the epididymis. 13. The vas deferens, ascending to the external abdominal ring. The arrows mark the course of the secretion along the tubes.

are secured by a fibrous membrane, which is covered by the tunica vaginalis.

The *Vas deferens* (*fig. 46. 13., fig. 45. 10.*) commences, therefore, in the globus minor epididymis at the lower part of the testicle, and ascends along the posterior part of the spermatic cord to the external abdominal ring. It then passes along the spermatic canal, and through the internal abdominal ring, to the side of the fundus of the bladder. It next descends along the posterior wall of the bladder, crossing the direction of the ureter, and terminates at the base of the prostate gland by uniting with the duct of the vesicula seminalis to form the ejaculatory duct.

The *Spermatic cord* consists of the vessels and nerves passing to and from the testicle, enclosed in several tunics or fasciæ. The left cord is a little longer than the right: hence the left testicle is the lower of the two. The cord is placed behind the testicle, so that the convexity of the testis looks forwards and a little outwards.

VESSELS AND NERVES. — The arteries of the cord are the *spermatic*, from the aorta; *cremasteric*, from the epigastric; and *deferential*, from the vesical artery. The *Veins* are numerous, and have valves at very short distances. They are sometimes called *vasa pampiniformia*, from the peculiar tendril-like arrangement of the smaller vessels. The *Lymphatics* are beautifully shown in the injections made by Sir A. Cooper: they terminate in the lumbar glands.

The *Nerves* are derived from the *spermatic plexus*, and from the *genito-crural* and *ilio-scrotal* branches of the lumbar plexus.

The *Coverings* of the cord are the *fascia spermatica*, *cremaster*, and *fascia propria*.

### *Surgery of the Testicle and Spermatic Cord.*

When the tunica vaginalis remains unclosed, the intestine being forced into it, lies in contact with the testicle: this is *Congenital hernia* (*fig. 41. page 334.*).

*Hydrocele*, in infants and young children, often communicates with the cavity of the abdomen from the same deficiency of closure.

When the tunica vaginalis is closed at the upper point only, and the hernial sac descends behind it, we have a case of *Encysted hernia* (fig. 42. page 335.). If the hernial sac were to descend *into* the tunica vaginalis, instead of behind it, the serous membrane rising all around it, that also would be a form of encysted hernia.

When the tunica vaginalis is closed from point to point only, fluid may collect in the unobliterated portions, and form one or more sacs. This is the *Hydrocele of the cord*.

If the fluid collect in the tunica vaginalis itself, the case is *common Hydrocele*. If blood in place of serous fluid occupy the tunica vaginalis, the case is one of *Hematocele*.

If the veins of the cord be enlarged and tortuous, or varicose, the case is one of *Varicocele*, or spermatocele.

Swelled testicle is often called *Hernia humoralis*; and inguinal hernia, descending into the scrotum, forms *Scrotal hernia*.

#### FEMALE PELVIS AND ORGANS OF GENERATION.

The contents of the female pelvis are the *bladder*, *vagina*, *uterus*, with its appendages, and *rectum*.

The **BLADDER** is in relation with the pubis in front, and with the vagina beneath. Its form corresponds with that of the pelvis, being broad from side to side, and often bulging more on one side than on the other. This is particularly evident after frequent parturition.

The *Coats* of the bladder are the same as those of the male.

The *Muscular coat* has its two layers, the *external* and the *internal*; the longitudinal fibres of the former are attached to a ring of thickened submucous tissue, which surrounds the commencement of the urethra, and is connected, like the prostate gland in the male, to the inner surface of the os pubis by means of the tendons of the bladder. This enlargement, Mr. Guthrie conceives, to be analogous to the prostate in the male; and he describes it as the *prostate gland of the female*. An opposite opinion, viz. that there is no prostate gland in the female, is entertained by the greater number of anatomists.

The *Urethra* is extremely short, not more than an inch and a half in length. It is enclosed in the upper wall of the vagina, and terminates at its anterior extremity.

The *Female organs of generation* are divided into external and internal.

The *External organs* are the *mons Veneris*, *labia majora*, *labia minora* or *nymphæ*, *clitoris*, *meatus urinarius*, and the *entrance to the vagina*.

The *Internal organs* are the *vagina*, *uterus*, *ovaries*, *Fallopian tubes*, and *ligaments*.

#### *External Organs of Generation.*

The *Mons Veneris* is an eminence of integument, situated upon the pubis. Its cellular tissue is loaded with adipose substance, and the surface covered with hairs.

The *Labia majora* are two large longitudinal folds of integument, consisting of fat and loose cellular tissue. They enclose an elliptic opening called the *vulva*, and are united posteriorly by a thin commissure called the *fourchette*, which is always ruptured in parturition. Immediately within this commissure is a small cavity, the *fossa navicularis*.

The breadth of the perineum is measured from the fourchette to the margin of the anus, and is usually not more than an inch across.

The external surface of the labia is covered with hairs; the inner surface is smooth, and lined by mucous membrane, which contains a number of sebaceous follicles, and is covered by a thin epithelium. The use of the labia majora is to favour the extension of the vulva during parturition; for, in the passage of the head of the child, the labia are completely unfolded and effaced.

The *Labia minora*, or *nymphæ*, are two smaller folds situated within the labia majora. Superiorly they are divided into two processes, which surround the glans clitoridis and form its prepuce, *preputium clitoridis*. Inferiorly, they diminish gradually in size, and are lost on the sides of the opening of the vagina.

The nymphæ consist of mucous membrane, covered in by a thin epithelium. They are provided with a number of sebaceous follicles, and contain, in their interior, a thin layer of erectile tissue.



The *Clitoris* is a small elongated organ, situated in front of the pubis, and supported by a suspensory ligament. It is formed by the union of two small bodies, which are analogous to the corpora cavernosa of the penis, and, like them, arise from the ramus of the pubis and ischium on each side, by two *crura*. The extremity of the clitoris is called its *glans*. It is composed of erectile tissue, enclosed in a dense layer of fibrous membrane, and is susceptible of erection. Like the penis, it is provided with two small muscles, the *erectores clitoridis*, which arise from the ramus of the ischium, and are inserted into the crura.

At about an inch beneath the clitoris is *the entrance of the vagina*, an elliptic opening, marked by a projecting margin. The entrance to the vagina is closed in the virgin by a membrane called the *Hymen*, which is stretched across the opening. Sometimes the membrane forms a complete septum, and gives rise to great inconvenience by preventing the escape of the menstrual effusion. It is then called an *imperforate hymen*. The *hymen* is not by any means a necessary accompaniment to virginity, for it does not constantly exist. When present it assumes a variety of appearances: it may be a membranous fringe, with a round opening in the centre, or it is a semilunar fold, leaving an opening in front; or a transverse septum, having an opening both in front and behind.

The rupture of the hymen or its rudimentary existence, gives rise to the appearance of granulations around the opening of the vagina: these are called *carunculæ myrtiformes*.

The triangular smooth surface between the clitoris and the entrance of the vagina, which is bounded on each side by the upper portions of the nymphæ, is the *Vestibule*.

At the upper angle of the vagina is an elevation formed by the projection of the upper wall of the canal: and immediately in front of this tubercle, and surrounded by it, is the opening of the urethra, the *Meatus urinarius*.

#### *Internal Organs of Generation.*

VAGINA. — The *Vagina* is a membranous canal, leading from the vulva to the uterus, and corresponding in direction with the axis of the outlet of the pelvis. At the

commencement it is constricted, but near the uterus becomes considerably dilated. Its length is very variable; but it is always longer upon the posterior than upon the anterior wall. The former is usually about five or six inches in length, and the latter four or five. It is inserted into the cervix of the uterus, which projects into the upper extremity of the canal.

In *Structure* the vagina is composed of a *mucous lining*, a layer of *erectile tissue*, and an external tunic of a *fibrous* structure, resembling the dartos of the scrotum. The upper half of the posterior wall of the vagina is covered, on its pelvic surface, by the peritoneum; and, in front, the peritoneum is reflected from its upper part to the posterior surface of the bladder.

The *Mucous membrane* presents a number of *transverse papillæ* or *rugæ* upon its upper and lower surfaces, which extend outwards on each side from a middle *raphé*. The transverse papillæ and raphé are more apparent upon the upper than upon the lower surface, and the two raphé are called the *columns of the vagina*. The mucous membrane is covered by a thick epithelium, which is continued from the labia, and terminates by a fringed border at the inner margin of the os uteri.

The *External*, or *dartoid layer* of the vagina, serves to connect it to the surrounding viscera. Thus, it is very closely adherent to the under surface of the bladder, and drags that organ down with it in prolapsus uteri. To the rectum it is more loosely connected, which is therefore less frequently affected in prolapsus.

UTERUS.—The *Uterus* (*fig. 47. 4.*) is a flattened organ of a pyriform shape, having the base directed upwards. Its direction corresponds with the axis of the inlet of the pelvis: it therefore forms a considerable angle with the direction of the vagina. It is about three inches in length, two in breadth across its broadest part, and one in thickness. It is divided into *fundus*, *body*, *cervix*, and *os uteri*.

The *Fundus* (*fig. 47. 5.*) and *Body*, 4. are enclosed in a duplicature of peritoneum, which is connected with the two sides of the pelvis, and forms a transverse septum between the bladder and rectum. The folds on either

side of the uterus are the *broad ligaments*, 6. They contain several important parts.



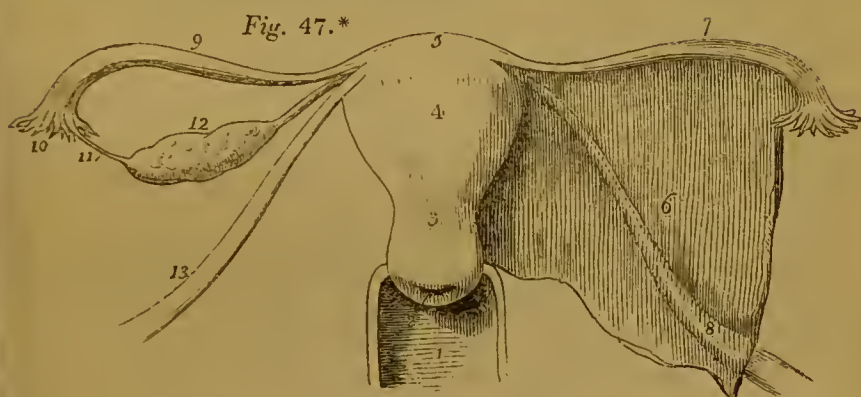

The *Cervix*, 3., gives attachment to the vagina, and the *os uteri*, 2., projects into the upper part of the vagina, and presents a transverse opening. Within and around the os uteri are occasionally found some small vesicles, which are called the *ovula of Naboth*. These are dilated mucous follicles, having the openings closed by adhesion. The posterior lip of the os uteri is thicker and more projecting than the anterior.

The *Cavity of the uterus* is triangular in its form, the upper angles corresponding with the commencement of the Fallopian tubes. In the cervix of the organ is an arborescent arrangement of folds, which is called *arbor vitæ uterina*.

**STRUCTURE.** — The uterus has three coats — an internal, or *mucous*, a *fibrous*, or muscular, and a *peritoneal coat*. In the unimpregnated state the fibrous structure is dense and pale, and very indistinct; but in the impreg-

\* *Fig. 47.* The female internal organs of generation.

No. 1. The upper part of the vagina. 2. The os uteri, projecting into the vagina; the posterior lip is seen to be longer and larger than the anterior. 3. The cervix uteri. 4. The body of the uterus. 5. Its fundus. 6. The broad ligament of the left side, having enclosed between its layers (7.) the Fallopian tube, and (8.) the round ligament. On the right side the broad ligament is removed, so as to bring more clearly into view the structures which it contains. 9. The Fallopian tube. 10. Its fimbriated extremity. 11. One of its fimbriæ attached to the ovary. 12. The ovary attached by its ligament to the upper angle of the uterus. 13. The round ligament.

nated uterus it is decidedly muscular, and may be clearly demonstrated. The fibres are then observed to be disposed in three layers — an *external*, consisting of *longitudinal fibres*, a *middle*, of *oblique fibres*, some of which pass off upon the Fallopian tubes, and others upon the round ligaments; and a *third layer* consists of *concentric circles of fibres*, having their centre at the commencement of the Fallopian tubes. In the cervix uteri the fibres are circular.

**VESSELS AND NERVES.**— The *Arteries* of the uterus are the uterine from the internal iliac, and the spermatic from the aorta. The *Veins* are very large and remarkable; in the impregnated uterus they are called sinuses, and consist of canals channelled through the substance of the organ, and are merely lined by the internal membrane of the veins.

The *Nerves* are derived from the hypogastric and spermatic plexuses, and from the sacral plexus.

The *Appendages of the uterus* are enclosed by the lateral duplicatures of peritoneum, called the broad ligaments. They are the *Fallopian tubes* and *ovaries*.

The **FALLOPIAN**\* **TUBES** (*fig. 47. 7.*) are two tubular prolongations which pass off on each side from the upper angles of the uterus. At their commencement (*ostium uterinum*) they are small, but they gradually increase as they pass outwards, and terminate by expanded *fimbriated extremities*, 10. (*ostium abdominale*). One of these fringes, 11., longer than the rest, is attached to the ovary, and serves to guide the tube in its seizure of that organ.

The tube is lined by mucous membrane, which is continuous with that of the uterus, and at the fimbriated extremity is in connection with the peritoneum. This is the only instance in the human being of a natural opening existing in a serous membrane.

The **OVARIES** (*fig. 47. 12.*) are two oblong flattened bodies of a yellowish colour, situated in the posterior folds of the broad ligaments. They are connected to the

\* Gabriel Fallopius, a nobleman of Modena, was one of the founders of modern anatomy. He was professor at Ferrara, then at Pisa, and afterwards succeeded Vesalius at Padua. His principal observations are collected in a work entitled, “*Observationes Anatomicae*,” which he published in 1561.



upper angles of the uterus at each side by a rounded cord, the *ligament of the ovary*.

The *Structure* of the ovary is a spongy vascular tissue, containing *serous vesicles* (*Graafian*), and enclosed in a dense, fibrous tissue, covered by peritoneum. These vesicles are simple cysts containing a limpid fluid, of various size, and from ten to fifteen in number in each ovary. They are the ova in which the future embryo is developed. Bauer states, that the vesicles which are nearest the surface have a minute floating body in their interior, which is the rudiment of the germ.

After conception, a yellow spot is often found in one or both ovaries, and has been named the *corpus luteum*. It is formed of yellow, condensed substance, deposited in the place of the ovum, which has escaped. This was formerly considered a certain evidence of conception having taken place; but nothing can be more fallacious. It does not always exist in women who have borne children, and it has been found in virgins, and even in a child five years of age.

**VESSELS AND NERVES.**— The *Arteries* of the ovaries are the spermatic. Its *Nerves* are derived from the spermatic plexus.

The uterus is held in its place by two *round ligaments*, which are connected with the angles of the uterus, and pass forwards beneath the peritoneum to the internal abdominal ring: they then follow the course of the spermatic canal on each side to the labia majora. While in the spermatic canal, they have the same relations as the spermatic cord, which they represent in the female.

They are accompanied by a small artery, and several filaments of the spermatic plexus of nerves.

## CHAPTER X.

## ANATOMY OF THE PERINEUM.

THE *Perineum* is the inferior part of the trunk of the body in which are situated the two great excretory outlets, the urethra and the termination of the alimentary canal. These are parts of delicate and complicated structure, and largely supplied with vessels and nerves. They are also peculiarly liable, from the nature of their functions, to causes of irritation and disease. Indeed, disease is more frequent and various in this region, than in any other of the body. Nearly the whole of the affections admit of relief or cure from operative procedure. Hence the perineum is the most important surgical region of the entire system, and incisions are made through it to great depth and in various directions. A good knowledge of its component structures and relations is therefore highly necessary to the Surgeon, for a misdirected incision, by wounding important parts, would involve the most serious consequences, and probably prove fatal to the patient.

The anatomical composition of the perineum is the same as that of any other part of the body, consisting of *integument, superficial fascia, deep fascia, muscles, vessels, and nerves*. But to suit the peculiar functions of this region, they are somewhat differently distributed and arranged.

To obtain a clear and precise idea of the nature of the perineum, the student must take in his hand a pelvis in which the sacro-ischiatic ligaments have been left in their proper positions. Let him now turn to the outlet of the pelvis, and he will be enabled to trace the *boundaries of the perineum*. *In front* he will have the arch of the pubis, *on each side* the ramus and tuberosity of the ischium and great sacro-ischiatic ligaments and *behind* the coccyx.

If he draw a line transversely across this outlet from the anterior extremity of one tuberosity of the ischium to the same point on the other, he will divide the opening into two parts of nearly equal size. The *anterior*

*space* belongs to the organs of generation, the *posterior* to the termination of the alimentary canal. Let us first examine the *anterior* or *genital space*.

A strong, fibrous membrane is stretched across this anterior space from the ramus of the pubis and ischium on one side to the same parts on the opposite side. This is called the "*Deep perineal fascia*." It is a septum of division between the interior and the exterior of the pelvis, between the internal organs of generation and the external. The deep perineal fascia is not, however, a single membrane, but consists of *two layers*, between which are situated the membranous portion of the urethra, the compressor urethræ muscle, part of the internal pudic arteries, the arteries of the bulb, and Cowper's glands.

*Externally* to the deep fascia is the *penis*, which is composed of three lengthened bodies, the two corpora cavernosa above, and the corpus spongiosum below. The corpora cavernosa are firmly attached to the ramus of the pubis and ischium on each side, by two diverging processes, called *crura penis*. The corpus spongiosum is the medium of transmission for the urethra, which enters that body immediately that it escapes from the deep perineal fascia, and takes its course through its interior to its termination at the meatus urinarius.

The extremity of the corpus spongiosum, which receives the urethra, is considerably enlarged, and is called the *bulb*; at its opposite extremity it is again enlarged, and forms the *glans penis*.

The penis is moved by three pairs of muscles, which are the *muscles of the perineum*. It is supplied with blood-vessels and nerves from the internal pudic artery and nerve. The muscles, vessels, and nerves, are in immediate relation with the commencement of the penis, and *directly external* to the deep perineal fascia.

Then the whole of these parts are covered in and held firmly in their places by the *superficial perineal fascia*, which is continuous with the deep perineal fascia posteriorly, and is firmly attached on each side to the ramus of the pubis and ischium, whilst anteriorly it is continuous with the cellular base of the common superficial fascia of the scrotum and abdomen.

So that the genital portion of the perineum consists of

two layers of fascia, which are connected posteriorly and at the sides, and enclose a triangular space, in which are contained the root of the penis, with its muscles, vessels, and nerves. Externally to the superficial perineal fascia, is the common superficial fascia of the body and the integument.

The *Posterior* or *anal portion of the perineum*, instead of a resisting membranous partition, like the deep perineal fascia, is divided from the cavity of the pelvis by a convex muscular septum, the levator ani muscle, which arises from nearly the whole circumference of the interior of the pelvis, and is inserted around the extremity of the rectum. A broad band of muscular fibres embraces the lower end of the intestine, forming the internal sphincter; and superficially to it is the flat ellipse of the external sphincter, which is covered by the common superficial fascia and integument.

*Dissection.* — To dissect the perineum the subject should be fixed in the position for lithotomy, that is, the hands should be bound to the soles of the feet, and the knees kept apart. An easier plan is the drawing of the feet upwards by means of a cord passed through a hook in the ceiling. Both of these means of preparation have for their object the full exposure of the perineum. And as this is a dissection which demands some degree of delicacy and nice manipulation, a strong light should be thrown upon the part. Having fixed the subject, and drawn the scrotum upwards by means of a string or hook, carry an incision from the base of the scrotum along the ramus of the pubis and ischium and tuberosity of the ischium, to a point parallel with the apex of the coccyx; then describe a curve over the coccyx to the same point on the opposite side, and continue the incision onwards along the opposite tuberosity, and ramus of the ischium, and ramus of the pubis, to the opposite side of the scrotum, where the two extremities may be connected by a transverse incision. This incision will completely surround the perineum, following very nearly the outline of its boundaries. Now let the student dissect off the integument carefully from the whole of the included space, and he will expose the fatty cellular structure of the common superficial fascia, which exactly resembles the superficial fascia in every other situation.

Having exposed the *Common superficial fascia*, the student repeats the incision by which he divided the integument, and dissects off the common superficial fascia in the same way as the preceding layer.

This dissection displays the *superficial perineal fascia*, which is analogous to the deep fascia of other regions; but, from the circumstance of another layer in the peri-



neum assuming the title of *deep*, we must for the present submit to this apparent departure from the unity of plan which we have heretofore had ample evidence of in the pursuit of our dissections.

The *Superficial perineal fascia* is very tough and resisting in the genital region, thin and ill-defined in the anal region. The latter portion scarcely deserves our attention; the former requires careful examination. It is firmly attached to the ramus of the pubis and ischium on each side, nearly as far back as the tuberosity, where it becomes continuous with the deep perineal fascia. In front it is continuous with the covering of the scrotum, called *dartos*.

It follows, from this arrangement, that if urine had escaped from the urethra at the point where that tube had just traversed the deep perineal fascia, it would be unable to follow the laws of gravity, and pass backwards towards the anus, on account of the communication between the superficial perineal fascia and the deep perineal fascia. It could not pass outwards into the thighs, on account of the connection of the superficial perineal fascia to the ramus of the pubis and ischium. It would, therefore, burrow among the muscles at the root of the penis, and be constrained to follow the direction of the penis forwards into the scrotum (*fig. 45. 17.*), and thence upwards into the cellular tissue of the lower part of the abdomen.

An abscess in this situation is excessively painful, on account of the tension and resistance of the superficial perineal fascia; and, unless speedily opened by the surgeon, might give rise to consequences dangerous to life.

The best manner of dissecting the superficial perineal fascia is to make an incision from the middle point of the upper incision to the tuberosity of the ischium on each side. We thus form a  $\wedge$  shaped flap, which, on being turned downwards (*fig. 48. 4.*), displays very distinctly the continuity of this fascia with the deep perineal fascia (6.). The two side flaps (5. 5.) are then to be dissected outwards, and the firm connection between this fascia and the ramus of pubis and ischium demonstrated.

When the student has thus satisfied himself of the connections of the superficial perineal fascia, he must proceed to remove the fat and cellular tissue, which conceal from view the muscles and superficial vessels of the perineum. In the middle line is the projection of the corpus spongiosum, and on each side the commencement of the corpora cavernosa (*crura penis*). Upon these bodies are situated two

pairs of muscles, and, between them, the superficial perineal vessels and nerves. To see the muscles clearly, the vessels and nerves on one side had better be dissected away with the fat and cellular tissue.

The *Muscles* of the *genital region of the perineum*, are the

Acceleratores urinæ,  
Erectores penis,  
Transversi perinei.

The *Acceleratores urinæ* arise from a tendinous point in the centre of the perineum and from the raphé. From these origins the fibres diverge like the plumes of a pen; the inferior fibres are *inserted* into the ramus of the pubis and ischium; the middle completely encircle the corpus spongiosum, and meet upon its upper side; and the anterior spread out upon the corpus cavernosum on each side, into which they are inserted.

The insertions of these muscles may be seen by carefully raising one muscle from the corpus spongiosum and tracing its fibres.

The *Erector penis* arises from the ramus and tuberosity of the ischium, and is *inserted* into the corpus cavernosum on each side.

The *Transversus perinei* arises from the tuberosity of the ischium on each side, and is *inserted* into the central tendinous point of the perineum.

The *Anal portion of the perineum* must now be examined. When the superficial fascia is dissected off, a thin layer of muscular fibres will be observed, surrounding the anus like an ellipse: this is the *external sphincter ani*. It is attached anteriorly to the tendinous point of the perineum, and posteriorly to the point of the coccyx. If this muscle be carefully removed, the edge of a flat band of muscular fibres will be found embracing the lower extremity of the rectum: this is the *sphincter ani internus*.

Surrounding the anus is a quantity of loose cellular tissue, containing adipose matter and some small arterial branches,—the external hemorrhoidal: this is the seat of the burrowing sinuses which often occur in this region. When the fat is dissected away, the fibres of the levator ani will be seen converging from the circumference of the

pelvis, to be inserted into the lower extremity of the rectum.

**ACTIONS.**—The *acceleratores urinæ* being continuous at the middle line, and attached on either side to the bone, will support the spongy portion of the urethra, and acting suddenly, will propel the last drops of urine or the semen from the canal. The *erector penis* is rather a depressor than an erector muscle. The erection of this organ results from internal distension. The muscle tends to draw it downwards while in this state, and probably serves the purpose of a stay, to direct its course in its appropriate function. The transverse muscles serve to steady the tendinous centre, that the muscles attached to it may obtain a firm point of support.

The *External sphincter* contracts the integument around the anus, and by its attachment to the tendinous centre, and to the point of the coccyx, assists the levator ani in giving support to the opening during expulsive efforts. The *internal sphincter* contracts the extremity of the cylinder of the intestine. The levator ani acts in unison with the diaphragm, and rises and falls like that muscle in forcible respiration. Yielding to the propulsive action of the abdominal muscles, it enables the outlet of the pelvis to bear a greater force than a resisting structure, and on the remission of such actions, it restores the perineum to its original form.

**Arteries.**—The perineal arteries are branches of the internal pudic, one of the terminal divisions of the internal iliac.

The INTERNAL PUDIC ARTERY leaves the pelvis through the great sacro-ischiatic foramen below the pyriformis muscle, crosses the spine of the ischium, and re-enters the pelvis through the lesser sacro-ischiatic foramen; it then crosses the internal obturator muscle to the ramus of the ischium, being situated at about an inch from the margin of the tuberosity, and bound down by the obturator fascia; it next ascends the ramus of the ischium, enters between the two layers of the deep perineal fascia, lying along the border of the ramus of the pubis, and at the symphysis pierces the anterior layer of the deep perineal fascia, very much diminished in size, and reaches the dorsum of the penis, along which it runs, supplying that organ

under the name of *dorsalis penis*. Its branches are —

Within the pelvis —

Middle hemorrhoidal ;

In the perineum —

External hemorrhoidal (3 or 4),

Superficialis perinei,

Transversalis perinei,

Arteria bulbosi,

Arteria corporis cavernosi,

Arteria dorsalis penis.

The *External hemorrhoidal arteries* are three or four small branches given off by the internal pudic while behind the tuberosity of the ischium. They are distributed to the anus, and to the muscles and fascia in the anal region.

The *Superficial perineal artery* is given off near the attachment of the crus penis: it pierces the connecting layer of the superficial and deep perineal fascia, and runs forwards in front of the transversus perinei muscle, and along the groove between the accelerator urinæ and erector penis to the scrotum, to which it is distributed. It gives nutrient branches to the perineum as it passes forwards. One of these, larger than the rest, crosses the perineum, resting on the transversus perinei muscle, and is therefore named *transversalis perinei*.

The three remaining arteries are the proper vessels of the penis; they are distributed to the corpus spongiosum, corpora cavernosa, and dorsum penis.

The *Artery of the bulb* (*fig. 48. 13.*) is given off from the pudic nearly opposite the opening for the transmission of the urethra: it passes obliquely inwards between the two layers of the deep perineal fascia, and pierces the anterior layer to enter the corpus spongiosum, to which it is distributed.

The *Artery of the corpus cavernosum* (*fig. 48. 14.*) pierces the crus penis, and runs forwards in its interior, supplying its cellular structure.

The *Dorsal artery of the penis* (*fig. 48. 15.*) ascends between the two crura and the symphysis pubis to the dorsum penis, and runs forwards by the side of the suspensory ligament in the groove between the corpora cavernosa to the glans, distributing branches in its course to the body of the organ and to the integument.



The *Veins* of the perineum require no distinct notice : they maintain the same relation to the arteries that the smaller veins do in other parts.

The principal vein of the penis, the *great dorsal vein*, is remarkable both for its mode of origin and for its size. It commences by a number of veins, which return the blood from the glans penis, and which converge to form a vessel of considerable bulk, which runs in the groove between the dorsal arteries, and receives veins from the corpora cavernosa in its course : it passes between the fibres of the suspensory ligament of the penis, and through a tendinous arch beneath the symphysis pubis, to the prostate gland, where it communicates with a remarkable plexus of veins, situated around the neck of the bladder.

The numerous veins which converge from the glans penis to form the dorsal vein have a peculiar arrangement, and form a kind of plexus upon the neck of the penis.

In the dog, the dorsal vein is embraced by a muscle of considerable size, while passing beneath the arch of the pubis, the *compressor venæ dorsalis*. This muscle has been described by Mr. Houston, of Dublin, as existing in the human subject. It *arises* from the ramus of the pubis on each side, and, arching upwards, unites by a thin tendon with its fellow of the opposite side, over the dorsal vein. The two muscles, when in action, would therefore draw down the tendon, and compress the vein against the root of the penis.

The dorsal vein of the penis is so large, and its communications with the pelvic veins so free, that we have frequently succeeded in injecting the right side of the heart and veins of the neck by placing the injecting-pipe in the dorsal vein of the penis.

The *Nerves* of the perineum are branches of the internal pudic.

The *Internal pudic nerve* is an offset of the sacral plexus : it passes out of the pelvis with the internal pudic artery, and lies by the side of that vessel throughout its course. Its branches correspond with the branches of the artery, and need no distinct description.

The dissector may now remove the muscles and vessels of the perineum, that he may see more clearly the texture and position of

the bulbous portion of the corpus spongiosum with the artery entering its posterior part; then let him cut across the corpus spongiosum at about its middle, and, turning it down from the rest of the penis, remove it altogether by dividing the urethra close to the deep perineal fascia. This proceeding displays the convergence of the crura penis, and the round opening in the deep perineal fascia, through which the urethra passes. The student must then carefully dissect off the anterior layer of the deep perineal fascia, which will bring into view the membranous part of the urethra, the compressor urethræ muscle (*fig. 48.* 8, 9, 10.), the artery of the bulb (13.), the internal pudic artery (12.) at each side, and two small yellowish bodies (11.) about the size of lentils, placed immediately beneath the urethra, Cowper's glands.

*Fig. 48.\**



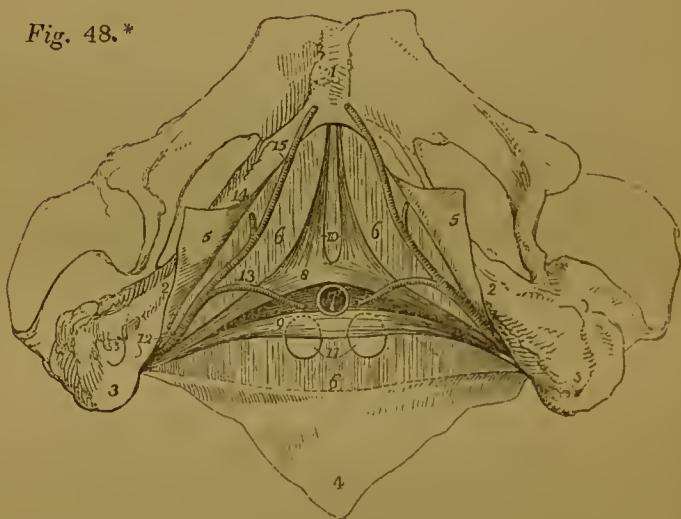

\* *Fig. 48.* The structures contained between the two layers of the deep perineal fascia.

No. 1. The symphysis pubis. 2. 2. The ramus of the pubis and ischium. 3. 3. The tuberosities of the ischia. 4. A triangular portion of the superficial fascia turned down, and shown to be continuous with the deep fascia (6.). 5. 5. Two portions of the superficial perineal fascia, showing its connection to the ramus of the pubis and ischium. 6. 6. The posterior layer of the deep perineal fascia, the anterior layer having been removed. 7. The membranous portion of the urethra cut across. 8. The superior fasciculus of the compressor urethræ muscle of one side. 9. The inferior fasciculus of the compressor urethræ. The two fasciculi (8.) and (9.), constitute Guthrie's muscle of one side. 10. The pubic portions of the compressor urethræ, Wilson's muscles. 11. Cowper's glands, partly embraced by the lower fasciculus of the compressor urethræ muscle. 12. The internal pudic artery passing posteriorly to the crus of the compressor urethræ.

The *Compressor urethræ*\* muscle, *fig.* 48. [Wilson's and Guthrie's muscles], consists of two portions; one of which is *transverse* in its direction, and passes inwards to embrace the membranous urethra; the other is *perpendicular*, and descends from the pubis. The *transverse portion*, discovered by Mr. Guthrie, *arises*, by a narrow tendinous point, from the upper part of the ramus of the ischium, on each side, and divides into two fasciculi, 8. 9., which pass inwards and slightly upwards, and embrace the membranous portion of the urethra and Cowper's glands. As they pass towards the urethra, they spread out and become fan-shaped, and are *inserted* into a tendinous raphé upon the upper and lower surfaces of the urethra, extending from the apex of the prostate gland, to which they are attached posteriorly, to the bulbous portion of the urethra, with which they are connected in front. When seen from above, these portions resemble two fans, connected by their expanded border along the middle line of the membranous urethra, from the prostate to the bulbous portion of the urethra. The same appearance is obtained by viewing them from below.

The *Perpendicular portion* (*fig.* 48. 10.), described by Mr. Wilson, *arises* by two tendinous points from the inner surface of the arch of the pubis, on each side of, and close to the symphysis. The tendinous origins soon become muscular, and descend perpendicularly to be *inserted* into the upper fasciculus of the transverse portion of the muscle; so that it is not a distinct muscle surrounding the membranous portion of the urethra, and supporting it as in a sling, as was described by Mr. Wilson, but merely an upper origin of the more important muscle discovered by Mr. Guthrie.

The compressor urethræ may be considered either as two symmetrical muscles meeting at the raphé, or as a single muscle: we have adopted the latter course in the

---

3. The artery of the bulb. 14. The artery of the corpus cavernosum.  
5. The arteria dorsalis penis.

\* For the opportunity of giving the description of this muscle, we are indebted to the liberality and courtesy of Mr. Guthrie, and also to Mr. Charles Guthrie, who removed the preparation from its bottle that we might examine it thoroughly.

above description, as appearing to us the more consistent with the general connections of the muscle, and with its actions.

The internal pudic artery (*fig.* 48. 12.) lies behind the transverse portion of the muscle at each side, near its attachment to the ischium. The artery of the bulb, 13., is given off from the pudic above the transverse portion, and passes inwards in front of the muscle, to enter the posterior part of the bulb.

**ACTIONS.** — Taking its fixed point from the ramus of the ischium at each side, “it can,” says Mr. Guthrie, “compress the urethra so as to close it; I conceive completely, after the manner of a sphincter.” The transverse portion will also have a tendency to draw the urethra downwards, whilst the perpendicular portion will draw it upwards towards the pubis. The inferior fasciculus of the transverse muscle, enclosing Cowper’s glands, will assist them in evacuating their secretion.

*Cowper’s* \* *glands* (*fig.* 48. 11. *fig.* 45. 16.) are two small clusters of mucous follicles, which pour their secretion by two slender ducts into the bulbous portion of the urethral canal. They are enclosed by the fibres of the compressor urethræ muscle, by which they are assisted in the excretion of their proper fluid.

The rest of the anatomy of this region belongs to the viscera of the pelvis.

The summary of the structures in the perineum may be thus expressed in a tabular form.

Integument,	
Common superficial fascia,	
Superficial perineal fascia,	
Muscles, vessels, and nerves, and root of penis.	
Deep perineal fascia, containing	{
	Membranous urethra,
	Compressor urethræ,
	Artery of the bulb,
	Internal pudic artery,
	Cowper’s glands.

The *Operation for lithotomy* consists in dividing these

\* William Cowper, “Glandularum quarundam earumque ductuum Descriptio et Figuræ.” London, 1702.



different structures, and carrying an incision into the urinary bladder, for the purpose of removing a calculus. Another operation, the puncture of the bladder through the perineum, is also performed by incising in the same direction, and through the same parts. In his second dissection, the student should practise the former operation, and afterwards examine the structures through which his incision has passed, and the liabilities that might ensue from proceeding ignorantly.

In lithotomy, the patient is fixed by binding the palms of the hands against the soles of the feet, and holding apart the knees. The operator has thus the whole expanse of the perineum before his eyes; he observes the elevated line (*raphé*) which runs along the middle of the perineum to the anus, and he feels for the tuberosity of the ischium; he then commences an incision at the raphé, about an inch and a half, more or less, in front of the anus. The exact point for the commencement of the incision must always be left to the judgment of the operator, who will proportion the length of his incision to the size and age of his patient, his fatness, or emaciation; an inch and a half being about the average distance in an adult of ordinary condition.

The incision is carried obliquely downwards and outwards to a point, one-third nearer to the tuberosity of the ischium than to the anus, and should terminate opposite the middle of the anus. The proportional distance between the tuberosity of the ischium and anus, is the Scylla and Charybdis of the operation; for approaching nearer to the former would endanger the internal pudic artery; and to the latter, the rectum; particularly if the Surgeon have neglected the precaution of emptying that bowel previously to the operation.

The *First step*, then, of the operation, is to make a steady incision from the raphé, an inch and a half in front of the anus, obliquely downwards and outwards to a point one-third nearer to the tuberosity of the ischium than to the anus, and opposite the middle of that opening. This incision should divide the integument, the common superficial fascia, the superficial perineal fascia, the lower fibres of the accelerator urinæ, and the transversus perinei muscle and artery.

The operator now inserts his finger into the upper part of the incision, drawing aside the bulb of the urethra, and presses his nail into the groove of the staff, just at the point where the urethra escapes from the deep perineal fascia : he then conveys the point of a knife, guided by his finger nail, into the groove, at the under part of the cylinder of the urethra, and carries it onwards, along the groove in the staff, into the bladder. In withdrawing the knife he depresses the handle, so as to divide but *slightly* the neck of the bladder, prostate gland, and deep perineal fascia, and more extensively any of the other textures which may have remained undivided by the first incision.

The form of the opening thus made must evidently be triangular, the base being at the integument, the apex at the neck of the bladder. The insertion of the knife into the under part of the cylinder of the urethra, is a precaution for avoiding the artery of the bulb \*, which might otherwise be divided, and give rise to unpleasant hemorrhage.

The *Third step* in the operation consists in introducing the finger of the right hand through the wound into the bladder, dilating the neck of that viscus, and *breaking* the prostate gland in the direction of the incision, for the purpose of securing space for the removal of the calculus. Then passing the forceps along the finger, the calculus is seized by its short diameter, and must be withdrawn in the axis of the pelvis.

The structures cut through in this operation in their order of division, are the

Integument,  
 Common superficial fascia,  
 Superficial perineal fascia,  
 Bulbous portion of the accelerator urinæ muscle,  
 Transversus perinei muscle,  
 Transversalis perinei artery,  
 Anterior layer of the deep perineal fascia,  
 Membranous portion of the urethra,

\* The author has seen two or three instances of the early division of this artery, in which no precaution on the part of the surgeon could have availed, and the artery must have been inevitably divided.

Lower fasciculus of the compressor urethræ muscle,  
 Posterior layer of the deep perineal fascia,  
 A few fibres of the levator ani,  
 Prostate gland,  
 Neck of the bladder.

*Perineum in the Female.*

The structures in the female perineum are the same as in the male, but somewhat modified to suit the difference of form in the organs of generation. The integument and superficial fascia are thrown into folds, called labia, to prepare for the enormous distension to which this part is submitted in parturition. The entrance of the vagina is encircled by a sphincter, which is not unlike the accelerator urinæ of the male. The clitoris is the penis of the female, composed of its two corpora cavernosa, and therefore provided with erectores clitoridis analogous to the erectores penis. The transversus perinei, sphincters, and levator ani, are precisely the same as in the male.

The *Muscles* of the *female perineum* are the

Constrictor vaginæ,  
 Transversus perinei,  
 Erector clitoridis,  
 Compressor urethræ,  
 Sphincter ani.

The *Constrictor vaginæ* is analogous to the accelerator urinæ of the male: it *arises* from the tendinous centre of the perineum, where it is continuous with the sphincter ani, and passes forwards on each side of the entrance of the vagina, to be *inserted* into the ramus of the pubis and corpus cavernosum clitoridis.

The *Transversus perinei* is a small muscle *arising* on each side from the ramus of the ischium, and *inserted* into the side of the constrictor vaginæ.

The *Erector clitoridis* *arises* from the ramus of the ischium, and is *inserted* on each side into the crus clitoridis.

The *Compressor urethræ* has the same origins and insertions, and exercises the same functions in the female as in the male.

The *Sphincter ani* surrounds the lower extremity of the rectum, as in the male.

The *Levator ani* is inserted into the side of the vagina and rectum.

The *Arteries* of the perineum are branches of the internal pudic, and are distributed as in the male: they are the

External hemorrhoidal,  
Superficialis perinei,  
Vaginal arteries,  
Artery of the corpus cavernosum,  
Artery of the dorsum clitoridis.

The *Nerves* accompany each of the branches of the artery, and are also derived from the internal pudic and from the hypogastric plexus.



## CHAPTER XI.

## SYMPATHETIC NERVE.

THE *Sympathetic nerve* consists of a chain of ganglia, extending along the side of the vertebral column from the head to the coccyx; communicating with all the other nerves of the body; and distributing branches to all the internal organs and viscera.

It communicates with the other nerves immediately at their exit from the cranium and vertebral canal. The fourth and sixth nerves, however, form an exception to this rule, for with these it unites in the cavernous sinus; and with the olfactory, optic, and auditory, at their ultimate expansions.

The branches of distribution accompany the arteries which are distributed to the different organs; and form communications around them, which are called *plexuses*; and take the name of the artery with which they are associated: thus we have the mesenteric plexus, hepatic plexus, splenic plexus, &c. All the *internal organs* of the head, neck, and trunk, are supplied with branches from the sympathetic, and some of them exclusively; hence it is considered a nerve of *organic life*.

It is called the *ganglionic nerve*, from the circumstance of being formed by a number of *ganglia*; and from the constant disposition which it evidences, in its distribution, to communicate and form small knots or ganglia.

There are *six* sympathetic ganglia in the head; viz., the *ganglion of Ribes*; the *ciliary*, or lenticular; the *naso-lacrimal*, or Cloquet's; the *spheno-palatine*, or Meckel's; the *submaxillary*; and the *otic*, or Arnold's: *three* in the neck; *superior*, *middle*, and *inferior*: *twelve* in the *dorsal region*; *four* in the lumbar region; and four or five in the *cranial region*.

Each ganglion may be considered as a *distinct centre*, giving off branches in four different directions, viz., *superior* or *ascending*, to communicate with the ganglion

above; *inferior* or *descending*, to communicate with the ganglion below; *external*, to communicate with the spinal nerves; and *internal*, to communicate with the sympathetic filaments of the opposite side, and to be distributed to the viscera.

#### CRANIAL GANGLIA.

Ganglion of Ribes,  
 Ciliary, or lenticular ganglion,  
 Naso-palatine, or Cloquet's ganglion,  
 Spheno-palatine, or Meckel's ganglion,  
 Submaxillary ganglion,  
 Otic, or Arnold's ganglion.

1. The GANGLION OF RIBES (*fig. 49. 1.*) is a small ganglion situated upon the anterior communicating artery, and formed by the union of the sympathetic filaments, 2., which accompany the ramifications of the two anterior cerebral arteries. These filaments are derived from the carotid plexus at each side; and, through their intervention, the ganglion of Ribes is brought in connection with the carotid plexus, 3., and with the other ganglia of the sympathetic. This ganglion, though of very small size, is interesting, as being the superior point of union between the sympathetic chains of opposite sides of the body.

2. The CILIARY GANGLION (*lenticular*) (*fig. 49. 4. fig. 21. 22.*) is a small quadrangular flattened ganglion situated within the orbit, between the optic nerve and the external rectus: it is in close contact with the optic nerve, and is surrounded by a quantity of fat, which renders its dissection difficult.

Its *Branches of distribution* are the *ciliary*, which arise from its anterior angles by two groups; the upper group, consisting of about four filaments; and the lower, of five or six. They accompany the ciliary arteries in a waving course, and divide into a number of branches previously to piercing the sclerotic around the optic nerve: they supply the tunics of the eye. A small filament is said, by Tiedemann, to accompany the arteria centralis retinae into the globe of the eye.

Its *Branches of communication* are three: 1. from the posterior superior angle to the *nasal* branch, 6., of the

ophthalmic nerve; 2. a short thick branch from the posterior inferior angle to the inferior division of the *third nerve*, 5.; and, 3., a long filament, 7., which passes backwards to the cavernous sinus, and communicates with the *carotid plexus*.

3. The NASO-PALATINE GANGLION (*fig. 49.*) (Clo-



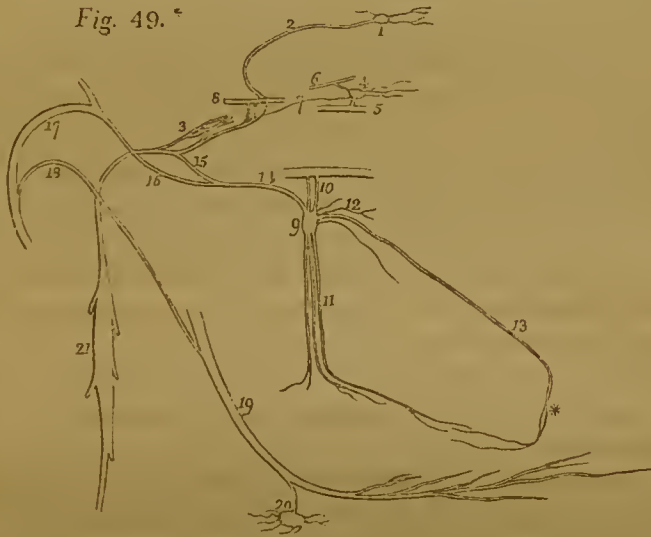

\* *Fig. 49.* The cranial ganglia of the sympathetic nerve.

No. 1. The ganglion of Ribes. 2. The filament by which it communicates with the carotid plexus (3.). 4. The ciliary or lenticular ganglion, giving off ciliary branches for the supply of the globe of the eye. 5. Part of the inferior division of the third nerve, receiving a short thick branch from the ganglion. 6. Part of the nasal nerve, receiving a longer branch from the ganglion. 7. A slender filament sent directly backwards from the ganglion to the sympathetic branches in the cavernous sinus. 8. Part of the sixth nerve in the cavernous sinus; receiving two branches from the carotid plexus. 9. Meckel's ganglion (spheno-palatine). 10. Its ascending branches, communicating with the superior maxillary nerve. 11. Its descending branches, the posterior palatine. 12. Its anterior branches, sphenopalatine or nasal. 13. The naso-palatine branch, one of the nasal branches. \* The point where Cloquet imagined the naso-palatine ganglion to be situated. 14. The posterior branch of the ganglion, the Vidian nerve. 15. Its carotid branch, communicating with the carotid plexus. 16. Its petrosal branch, joining the angular bend of the facial nerve. 17. The facial nerve. 18. The chorda tympani nerve, which descends to join the gustatory nerve. 19. The gustatory nerve. 20. The submaxillary ganglion, receiving the chorda tympani nerve from the gustatory. 21. The superior cervical ganglion of the sympathetic.

quet's), is a small lengthened body, situated in the nasopalatine canal. There is no difficulty in finding it in that situation, but it is still a question whether it be actually a ganglion. Arnold refuses to admit it in his plates of the cranial nerves, and denies its existence; Cruveilhier agrees with him in opinion. But Mr. Charles Guthrie, prosector in King's College, London, has recently satisfied himself of its existence, and of its ganglionic nature.

Its *Branches of distribution* are two or three small filaments to the anterior part of the palate; *anterior palatine nerves*.

Its *Branches of communication* are two long delicate filaments, 13., which ascend upon the septum narium, beneath the mucous membrane, and pass across the posterior part of the roof of the nares, and through the sphenopalatine foramina, to terminate in the sphenopalatine ganglion at each side.

4. The SPHENO-PALATINE GANGLION (*fig. 48. 9.*) (Mecckel's) occupies the pterygo-palatine fossa, and is of considerable size.

Its branches are divisible into four groups: *ascending*; *descending*; *anterior* or *internal*; and *posterior*.

The *Branches of distribution* are, the *internal* or *nasal*, 12., four or five in number, which enter the nose through the sphenopalatine foramen, and supply the mucous membrane on the outer wall of the nares; and the *descending* or *posterior palatine*, 11., branches, three in number, which pass downwards through the posterior palatine canal, and are distributed to the mucous membrane of the nose and antrum maxillare, to the velum palati, and to the palate.

The *Branches of communication* are the *ascending* \* 10., two small branches which pass upwards to join the superior maxillary nerve; and the *posterior branch*, or *Vidian nerve*.

The *Vidian* † *nerve* (*fig. 48. 14.*) passes directly backwards from the sphenopalatine ganglion, through the

\* Arnold figures, in his beautiful plates of the cranial nerves, two small ascending filaments which enter the orbit and join the optic nerve.

† Guido-Guidi, latinised into Vidus-Vidius, was Professor of anatomy and medicine in the College of France in 1542. His work is posthumous, and was published in 1611.



pterygoid or Vidian canal, to the foramen lacerum basis cranii, where it divides into two branches, the *carotid* and *petrosal*. The *Carotid branch*, 15., enters the carotid canal, and joins the carotid plexus. The *Petrosal branch*, 16., enters the cranium through the foramen lacerum basis cranii, and passes backwards beneath the Casserian ganglion, and beneath the dura mater, lying in a groove upon the anterior surface of the petrous bone, to the hiatus Fallopii. Entering the hiatus Fallopii, it immediately joins the facial nerve, just as that nerve is making its angular bend, previously to winding back along the inner wall of the tympanum.\* The petrosal branch accompanies the facial nerve, 17., along the aqueductus Fallopii, enclosed in its neurilema, to within a few lines of the stylo-mastoid foramen. It then quits the facial nerve, returning upon itself at an acute angle, and enters the tympanum near the base of the pyramid. It now takes the name of *chorda tympani*, 18., and crosses the tympanum enveloped in mucous membrane, between the handle of the malleus and long process of the incus to the fissura Glaseri; passing through a small opening in this fissure, it descends behind the condyle of the lower jaw, and behind the auricular and inferior dental nerves to the gustatory nerve, 19., which it joins at an acute angle.† Accompanying the gustatory, enclosed in its neurilema, to the submaxillary

\* Here two rival opinions clash: one set of anatomists, and with them Swan and Arnold, believe that the petrosal branch unites with the substance of the facial nerve; the two latter writers even go so far as to describe a ganglionic enlargement upon the facial nerve at this point, and Arnold would seem to intimate that the nerve is actually a branch of this ganglion: while another set maintain that the petrosal branch merely accompanies the facial nerve, being enclosed in its neurilema. As the question is yet litigated, and as we are prepared with no positive proof to decide for either party, we shall at present adopt the latter view as the more convenient for description, and for explaining the connections between the different cranial ganglia. The latter opinion has for its supporters Cloquet, Ribes, and Hirzel.

† Here, again, the question of fusion of nervous substance, or mere contact, has been warmly agitated, but with no positive and unquestionable results. We shall, therefore, for the reasons given above, adopt the latter opinion until we shall find opportunity to decide the matter for ourselves.

gland, it quits that nerve and communicates with the submaxillary ganglion, 20.

The petrosal branch of the Vidian nerve receives a branch from the tympanic nerve while in the hiatus Fallopii.

The Vidian nerve thus becomes the medium of communication between the sphenopalatine ganglion and submaxillary ganglion; and between both of these ganglia and the carotid plexus; and through the tympanic nerve with the glosso-pharyngeal and pneumogastric nerves: and if the fusion of nervous substance be admitted, between the whole of these and the facial, the auditory, and the gustatory nerves.

5. The SUBMAXILLARY GANGLION (*fig.* 49. 20.) is of small size, but very distinct, and is situated in the submaxillary gland.

Its *Branches of distribution* are numerous, and ramify upon the ducts of the gland, and upon Wharton's duct.

Its *Branches of communication* are — 1. one or two small branches which join the gustatory nerve; and, 2. several minute branches which communicate with the sympathetic filaments ramifying upon the facial artery. It is associated with the carotid plexus, and the other cranial ganglia, by the petrosal branch of the Vidian.

6. The OTIC GANGLION (Arnold's\*) is a small red body, resting against the inner surface of the inferior maxillary nerve, immediately below the foramen ovale; it is in *relation externally* with the trunk of the inferior maxillary nerve, just at the point of union of the motor root; *internally*, it rests against the cartilage of the Eustachian tube and tensor palati muscle; and, *posteriorly*, it is in contact with the arteria meningea media. It is closely adherent to the internal pterygoid nerve, and appears like a swelling upon that branch.

The branches of the otic ganglion are seven in number; two of distribution, and five of communication.

The *Branches of distribution* are — 1. a small fila-

\* Frederick Arnold, "Dissertatio Inauguralis de Parte Cephalica Nervi Sympathetici." Heidelberg, 1826; and "Ueber den Ohrknoten." 1828.

ment to the tensor tympani muscle ; and, 2. one to the tensor palati muscle.

The *Branches of communication* are — 1. two or three small branches to the motor root of the inferior maxillary nerve ; 2. two branches to the auricular nerve ; 3. a filament to the facial nerve ; 4. a long filament, the *nervus petrosus superficialis minor*, to communicate with the tympanic nerve (Jacobson's) in the tympanum ; and, 5. one or two small branches which join the sympathetic filaments of the arteria meningea media artery.

CAROTID PLEXUS. — The ascending branch of the superior cervical ganglion enters the carotid canal with the internal carotid artery, and divides into two branches, which form several loops of communication with each other around the artery. This constitutes the *carotid plexus* (*fig. 49. 3.*) They also form, frequently, a small gangliform swelling upon the under part of the artery, which is called the *carotid ganglion*. It is not, however, constant ; and, as it performs no especial function, we have not included it amongst the cranial ganglia of the sympathetic. A continuation of the carotid plexus onwards with the artery by the side of the sella turcica, is often called the cavernous plexus : this is an unnecessary and useless complication, and we therefore abstain from giving it a place in our description.

The carotid plexus is the centre of communication between all the cranial ganglia ; and being derived from the superior cervical ganglion, between the cranial ganglia and those of the trunk, it also communicates with the greater part of the cerebral nerves, and distributes filaments with each of the branches of the internal carotid, which accompany them in all their ramifications.

Thus, the *Ganglion of Ribes* is formed by the union of the filaments which accompany the anterior cerebral arteries, and which meet on the anterior communicating artery. The *ciliary ganglion* communicates with the plexus by means of the long branch, which is sent back to join it in the cavernous sinus. The *spheno-palatine*, and with it the *naso-palatine ganglion*, joins the plexus by means of the carotid branch of the Vidian. The *sub-maxillary ganglion* is also connected with it through the

Vidian. And the *otic ganglion* is brought in relation with it by means of the tympanic nerve and Vidian.

It communicates with the third nerve in the cavernous sinus, and through the ciliary ganglion; with the Casserian ganglion; with the *ophthalmic* division of the fifth in the cavernous sinus, and by means of the ciliary ganglion; with the superior maxillary, through the sphenopalatine ganglion; and with the inferior maxillary, through the chorda tympani and Vidian. It sends two branches directly to the sixth nerve, 8., which unite \* with it as it crosses the cavernous sinus: it communicates with the facial and auditory nerves, through the medium of the petrosal branch of the Vidian; and with the glossopharyngeal and pneumogastric nerves, through the *nervus petrosus superficialis minor*, a branch from the otic ganglion to the tympanic nerve.

#### CERVICAL GANGLIA.

The *Superior cervical ganglion* (*fig. 49. 21. fig. 50. 1.*) is long and fusiform, of a greyish colour, and smooth on the surface, and of considerable thickness; extending from within an inch of the carotid foramen in the petrous bone, to opposite the lower border of the third cervical vertebra. It is in relation, in front, with the sheath of the internal carotid artery and internal jugular vein; and, behind, with the rectus anticus major muscle.

Its *Branches*, like those of all the sympathetic ganglia in the trunk, are divisible into *superior, inferior, external, and internal*; to which may be added, as proper to this ganglion, *anterior*.

The *Superior, 2.*, is a single branch which ascends by the side of the internal carotid, and divides into two branches; one lying to the outer side, the other to the inner side of that vessel. The two branches enter the carotid canal, and communicate by means of several filaments sent from one to the other, to constitute the *carotid plexus*.

\* Panizza, in his "Experimental Researches on the Nerves," denies this communication, and states very vaguely that "they are merely lost and entwined around it." — *Edinburgh Medical and Surgical Journal*, January 1836.



The *Inferior* or descending branch, 3., sometimes two, is the cord of communication with the middle cervical ganglion.

The *External branches* are numerous, and may be divided into two sets: 1. Those which communicate with the glosso-pharyngeal, pneumogastric, and lingual nerves; and, 2. those which communicate with the three first cervical nerves, 4.

The *Internal branches* are three in number: 1. *Pharyngeal*, to assist in forming the pharyngeal plexus; 2. *Laryngeal*, to join the superior laryngeal nerve and its branches; and, 3. The *superior cardiac nerve*, 6., or *nervus superficialis cordis*.

The *Anterior branches* accompany the carotid artery with its branches around which they form intricate plexuses; they are called, from the softness of their texture, *nervi molles*.

The *Middle cervical ganglion* (thyroid ganglion) is of small size, and is sometimes altogether wanting. It is situated opposite the fifth cervical vertebra, and rests upon the inferior thyroid artery. This relation is so constant, as to have induced Haller to name it the "thyroid ganglion."

Its *Superior branch*, 3., or branches, ascend to communicate with the superior cervical ganglion.

Its *Inferior branches* descend to join the inferior cervical ganglion.

Its *External branches* communicate with the third, fourth, and fifth cervical nerves.

Its *Internal branch*, 7., is the *middle cardiac nerve*, *nervus cardiacus magnus*.

The *Inferior cervical ganglion* (vertebral ganglion) is much larger than the preceding, and is constant in its existence. It is of a semilunar form, and is situated upon the base of the transverse process of the seventh cervical vertebra, immediately behind the vertebral artery: hence its title to the designation "*vertebral ganglion*."

Its *Superior branches* communicate with the middle cervical ganglion.

The *Inferior branches* pass some before and some behind the subclavian artery, to join the first thoracic ganglion.

The *External branches* consist of two sets; one which

communicates with the sixth, seventh, and eighth cervical nerves; and one which accompanies the vertebral artery along the vertebral canal, forming the *vertebral plexus*. This plexus sends filaments to all the branches given off by the artery, and communicates in the skull with the filaments of the carotid plexus accompanying the branches of the internal carotid artery.

The *Internal branch*, 8., is the *inferior cardiac nerve*, *nervus cardiacus minor*.

**CARDIAC NERVES.\***—The *Superior cardiac nerve*, (*fig. 50. 6.*) (*nervus superficialis cordis*) arises from the lower part of the superior cervical ganglion; it then descends the neck behind the common carotid artery, and, parallel with the trachea, crosses the inferior thyroid artery, and accompanying the recurrent laryngeal nerve for a short distance, passes behind the *arteria innominata* to the concavity of the arch of the aorta, where it joins the *cardiac ganglion*.

In its course it receives branches from the pneumogastric nerve, and sends filaments to the thyroid gland and trachea.

The *Middle cardiac nerve*, 7., (*nervus cardiacus magnus*) proceeds from the middle cardiac ganglion, or, in its absence, from the cord of communication between the superior and inferior. It is the largest of the three nerves, and lies nearly parallel with the recurrent laryngeal. At the root of the neck, it divides into several branches, which pass some before and some behind the subclavian artery; it communicates with the superior and inferior cardiac, and with the pneumogastric and recurrent nerves, and descends to the bifurcation of the trachea, to the *great cardiac plexus*.

The *Inferior cardiac nerve* (8.) (*nervus cardiacus minor*) arises from the inferior cervical ganglion, communicates freely with the recurrent laryngeal and middle cardiac nerves, and descends to the front of the trachea to join the *great cardiac plexus*.

The *Cardiac ganglion* is a ganglionic enlargement of

\* There is no constancy with regard to the origin and course of these nerves; therefore the student must not be disappointed in finding the description in discord with his dissection.

Fig. 50.



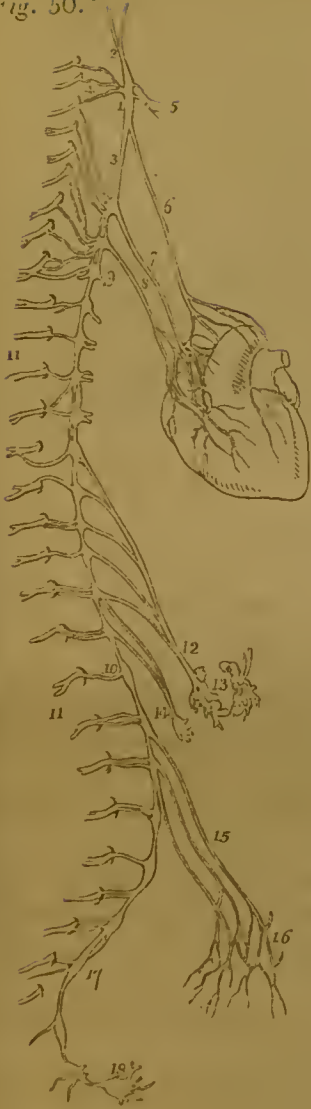

variable size, situated beneath the arch of the aorta, to the right side of the ligament of the ductus arteriosus. It receives the superior cardiac nerves of opposite sides of the neck, and a branch from the pneumogastric nerve, and gives off numerous branches to the cardiac plexuses.

The *Great cardiac plexus* is situated upon the bifurcation of the trachea, above the right pulmonary artery, and behind the arch of the aorta. It is formed by the convergence of the middle and inferior cardiac nerves, and by branches from the pneumogastric nerve.

The *Anterior cardiac plexus* is situated in front of the ascending aorta, near to its origin. It is formed by the communications of filaments that proceed from three different sources; 1stly, from the superior cardiac nerves, crossing the arch of the aorta; 2ndly, from the cardiac ganglion beneath the arch; and 3dly, from the great cardiac plexus, passing between the ascending aorta and the right auricle. The anterior cardiac plexus supplies the anterior as-

\* Fig. 50. The sympathetic nerve, its entire length.

No. 1. The superior cervical ganglion. 2. Its ascending or carotid branch, which divides into two branches. 3. Its descending branch. 4. Its external branches, communicating with the first, second, and third cervical nerves. 5. Internal branches to communicate with the facial eighth and ninth pairs, and with the pharyngeal plexus. 6. The superior cardiac nerve, *superficialis cordis*. 7. The middle or great cardiac nerve, arising from the second cervical ganglion. 8. The inferior cardiac nerve, from the inferior cervical ganglion. 9. The

pect of the heart, distributing numerous filaments with the left coronary artery, which form the *anterior coronary plexus*.

The *Posterior cardiac plexus* is formed by numerous branches from the great cardiac plexus, and is situated upon the posterior part of the ascending aorta, near to its origin. It divides into two sets of branches; one set accompanying the right coronary artery in the auriculo-ventricular sulcus; the other set joining the artery on the posterior aspect of the heart. They both together constitute the *posterior coronary plexus*.

The great cardiac plexus likewise gives branches to the *auricles* of the heart and others, to assist in forming the *anterior and posterior pulmonary plexuses*.

#### THORACIC GANGLIA.

The *Thoracic ganglia* (*fig. 50. 9. 10.*) are twelve in number. They are flattened and triangular or irregular in form, and present the peculiar grey colour and pearly lustre of the other sympathetic ganglia: they rest upon the heads of the ribs, and are covered in by the pleura costalis. The two first and the last ganglia are usually the largest.

Their *Branches* are superior, inferior, external, and internal.

The *Superior* and *inferior* are prolongations of the substance of the ganglia rather than branches; the *former* to communicate with the ganglion above, the *latter* with that below.

The *External branches* \*, two or three in number, to each of the spinal nerves, 11. 11.

The *Internal branches* of the five upper ganglia are

first dorsal ganglion. 10. The last dorsal ganglion. 11. 11. Spinal nerves. 12. Great splanchnic nerve. 13. The two semilunar ganglia, which form by their communications the solar plexus. 14. The lesser splanchnic nerve, forming the renal plexus. 15. Branches from the lumbar ganglia. 16. The hypogastric plexus. 17. Sacral ganglia. 18. The last ganglion of the sympathetic, ganglion impar.

\* Careful observation and numerous dissections have convinced us that these branches are derived from the spinal nerves. We must leave the proofs for future labours.



*aortic*, and follow the course of the intercostal arteries to that trunk: the branches of the lower ganglia unite to form the two *splanchnic nerves*.

The *Great splanchnic nerve*, 12., arises from the sixth dorsal ganglion, and receives branches from the seventh, eighth, ninth, and tenth, which augment it to a nerve of considerable size. It descends in front of the vertebral column, within the posterior mediastinum, pierces the diaphragm immediately to the outer side of each crus, and terminates in the *semilunar ganglion*.

The *Lesser splanchnic nerve (renal)*, 14., is formed by filaments from the tenth, eleventh, and, sometimes, from the twelfth dorsal ganglia. It pierces the diaphragm, and descends to join the *renal plexus*.

The *Semilunar ganglion*, 13., is a large, irregular, gangliform body, pierced by numerous openings, and appearing like the aggregation of a number of smaller ganglia, having spaces between them. It is situated by the side of the *cœliac axis*, and communicates with the ganglion of the opposite side, both above and below that trunk, so as to form a gangliform circle, from which branches pass off in all directions, like rays from a centre. Hence the entire circle has been named the *solar plexus*.

The *Solar plexus* receives the great splanchnic nerves; part of the lesser splanchnic nerves; the termination of the right pneumogastric nerve; some branches from the right phrenic nerve; and, sometimes, one or two filaments from the left. It gives off numerous filaments, which accompany, under the name of *plexuses*, all the branches given off by the abdominal aorta. Thus, we have derived from the solar plexus the

Phrenic plexuses,  
 Gastric plexus,  
 Hepatic plexus,  
 Splenic plexus,  
 Supra-renal plexuses,  
 Renal plexuses,  
 Superior mesenteric plexus,  
 Spermatic plexus,  
 Inferior mesenteric plexus.

The *Renal plexus* is formed chiefly by the lesser

splanchnic nerve, but receives many filaments from the solar plexus.

The *Spermatic plexus* is formed principally by the renal plexus.

The *Inferior mesenteric plexus* receives filaments from the aortic plexus.

#### LUMBAR GANGLIA.

The *Lumbar ganglia* are four in number, of the peculiar pearly grey colour, fusiform, and situated upon the anterior part of the bodies of the lumbar vertebræ.

The *Superior* and *inferior branches* of the lumbar ganglia are branches of communication with the ganglion above and below, as in the dorsal region.

The *External branches*, two or three in number, communicate with the lumbar nerves.

The *Internal branches* consist of two sets; of which the upper pass inwards in front of the abdominal aorta, and form around that trunk a plexiform interlacement, which constitute the *aortic plexus*; the lower branches, 15., cross the common iliac arteries, and unite over the promontory of the sacrum, to form the hypogastric plexus, 16.

The *Aortic plexus* is formed by branches from the lumbar ganglia, and receives filaments from the solar and superior mesenteric plexuses. It sends filaments to the inferior mesenteric plexus, and terminates in the hypogastric plexus.

The *Hypogastric plexus* (*fig. 50. 16.*) is formed by the termination of the aortic plexus, and by the union of branches from the lower lumbar ganglia. It is situated over the promontory of the sacrum, between the two common iliac arteries, and bifurcates inferiorly into two lateral portions, which communicate with the sacral ganglia and sacral plexuses of the spinal nerves. It distributes branches to all the viscera of the pelvis, and to the branches of the internal iliac artery.

#### SACRAL GANGLIA.

The *Sacral ganglia*, 17., are four or five in number. They are situated upon the sacrum, close to the anterior sacral foramina, and resemble the lumbar ganglia in

form and mode of connection, although they are much smaller in size.

The *Superior* and *inferior branches* communicate with the ganglia above and below.

The *External branches* communicate with the sacral and coccygeal nerves.

The *Internal branches* communicate very freely with the lateral divisions of the hypogastric plexus, and are distributed to the pelvic viscera. The last sacral ganglia of opposite sides give off branches which join a small ganglion, situated on the first bone of the coccyx, called the *ganglion impar*, or *azygos*, 18. This ganglion resembles in its position and function the ganglion of Ribes, serving to connect the inferior extremity of the sympathetic nerve, as does the former ganglion its upper extremity. It gives off a few small branches to the coccyx.

## CHAPTER XII.

## ANATOMY OF THE FÆTUS.

THE medium weight of a child of the full period, at birth, is seven pounds; and its length nineteen inches. The head is of large size, and lengthened from before backwards; the face small. The upper extremities are greatly developed, and the thorax expanded and full. The upper part of the abdomen is large, from the great size of the liver; the lower part is small and conical. And the lower extremities are very small in proportion to the rest of the body. The external genital organs are very large, and fully developed.

OSSEOUS SYSTEM.—At the earliest term of embryo existence, there is no distinction of structures, the entire body being one homogeneous mass. At a more advanced period, the situation of the bones is distinguishable only by a transparent trace which marks their future position, this is the *gelatinous state* of ossification. Later than this, the gelatinous trace hardens into cartilage; the *cartilaginous state*. And still later, ossific matter is deposited in the centre of the cartilage; *ossific state*.

In some instances, Mr. Howship observed that the gelatinous state passed directly into the ossific state without any intermediate cartilaginous transformation.

The first point of ossification in the embryo is seen in the clavicle, at the *end of the fourth week*; the second occurs at about the same time in the lower jaw.

During the *sixth week*, ossification commences in the femur, humerus, superior maxillary bone, tibia, radius, and ulna.

During the *seventh and eighth weeks*, it appears in the arches of the cervical vertebræ, in the bodies of the dorsal and upper lumbar vertebræ, ribs, expanded portions of the cranial bones, fibula, scapula, ilium, nasal bones, malar, palate, metacarpal, first phalanges, and metatarsal bones.



During the *ninth and tenth week*, it commences in the condyles and basilar process of the occipital bone, in the body of the sphenoid, in the upper sacral vertebræ, and in the external auditory process of the temporal bone.

During the *eleventh and twelfth weeks* it commences in the petrous portion of the temporal bone, in the ischium, and in the internal pterygoid plate of the sphenoid.

At about the *middle of the fourth month*, in the ossicula auditûs.

During the *fifth month*, in the pubis, calcaneum, last phalanges of the toes, ethmoid, and sternum.

At *birth*, the first vertebra of the coccyx, the anterior arch of the atlas, and the condyloid epiphysis of the femur.

At *one year* after birth, the coracoid process of the scapula, the os magnum, os unciforme, and internal cuneiform bone.

At *three years*, in the patella, and cuneiform bone of the carpus.

At *four years*, in the external and middle cuneiform bone.

At *five years*, in the scaphoid of the tarsus, in the trapezium and os lunare.

At *eight years*, in the scaphoid of the carpus; at *nine years*, in the trapezoides; and at about the *twelfth year*, in the pisiform bone.

The ossicula auditûs are the only bones completely formed at birth.

VERTEBRÆ. — Each vertebra is developed from three primitive centres — two lateral, for the *arches*; and one median, for the *body*: the former are the first deposited. To these are added five additional centres, which appear afterwards; they are, one for each *transverse process*; one for the *spinous process*; and one for the *upper and under surface* of the *body*.

The ossification of the arches commences from the upper part of the spinal column, and proceeds gradually downwards; hence the imperfect development of the arches occurs in the lumbar region, as in spina bifida. That of the bodies commences in the middle of the dorsal region, and spreads upwards and downwards as from a centre,

CRANIUM. — The bones of the calvarium commence ossifying long before those of the base ; but at birth the base is solid and firmly ossified, while those of the calvarium are yet imperfectly developed.

The flat bones of the cranium are developed from one or more centres, which radiate in every direction between two layers of membrane, the pericranium on the external surface, and the dura mater within. At birth, the radiating edges of the bones have not approached each other, so as to unite by suture, but are simply connected by the two layers of membrane in which they are formed ; this permits of their overlapping, during the compression which they undergo in their passage through the pelvis. The open spaces between the bones on the upper part of the skull are called the fontanelles. The *anterior fontanelle* is diamond-shaped, and is bounded by the anterior angles of the two parietal bones, and by the superior angles of the two portions of the frontal. The *posterior fontanelle* is triangular in form, and is bounded by the posterior angles of the parietal, and by the upper angle of the occipital bone.

The *Occipital bone* is developed from four centres : one for the expanded portion ; one for each condyle ; and one for the basilar process.

The *Parietal bone* is developed from a single centre of ossification.

The *Temporal bone* is developed from five centres : one for the squamous portion ; one for the mastoid ; one for the petrous portion ; one for the external auditory process ; and one for the styloid process.

The *Frontal bone* is developed from two centres.

The *Sphenoid bone* has twelve centres of development : four for the body ; two for the two lesser wings ; two for the greater wings ; two for the external pterygoid plates ; and two for the sphenoidal spongy bones.

The *Ethmoid bone* has two centres ; one for each lateral half of the bone.

FACE. — The face is small, forming but a small portion of the entire skull. The rudiments of the teeth are contained within the upper and lower jaws. The lower jaw is as yet ununited at the symphysis. The maxillary, frontal, ethmoidal, and sphenoidal sinuses are not developed.

The bones of the face are each developed from a single centre, with the exception of the superior and inferior maxillary bones.

The *Superior maxillary bone* has two centres; one for the lateral portion, and one for the incisive\* bone.

The *Inferior maxillary bone* has two lateral centres, which join at the symphysis.

The *Flat bones* have many centres of ossification. Thus the *sternum* is developed from centres varying in number from six to fourteen. It consists of three pieces in the adult.

The *Scapula* has six centres of development: one for the body; one for the coracoid process; two for the acromion process; one for the posterior border of the bone; and one for its inferior angle.

The *Os innominatum* has eight centres: three principal, viz., one for the ilium; one for the ischium; and one for the pubis; and five secondary, one in the cotyloid cavity, at the junction of the three principal portions; one for the crest of the ilium; one for the tuberosity of the ischium; one for the anterior inferior spinous process of the ilium; and one for the angle of the pubis: the two latter are often wanting.

The *Long bones* have three principal centres of development: one for the shaft, and one for each extremity. The latter are the *epiphyses* of the long bones. The epiphysis corresponding with the course of the nutritious artery, has been shown by Mr. Stanley to be the first developed, as, for instance, the condyloid epiphysis in the femur. The processes upon the bone, as the trochanters and tuberosities, have likewise distinct centres, which are called *apophyses*.

The *Clavicle* has two centres: one principal, for the whole length of the bone; and a small one, which does not appear until about the sixteenth year, for the anterior part of the sternal extremity.

The *Humerus* is developed from seven centres of ossification: one for the shaft; one for the head of the bone;

\* We possess, in our anatomical collection, a very remarkable specimen of this bone in the human adult. It was obtained in the ossuary at Zug, in Switzerland.

one for the greater tuberosity ; one for the rounded head of the condyle, that articulates with the radius ; one for the trochlear portion of the inner condyle ; and one for each condyle.

The *Ulna* has four points of ossification : viz. the shaft, upper extremity, lower extremity, and olecranon.

The *Radius* has three centres of development ; one for the shaft, and one for each extremity.

The *Femur* is developed from five centres : viz. one for the shaft ; one for the head ; one for the lower extremity ; and one for each trochanter.

The *Tibia* has three centres : one for the shaft, and one for each extremity.

The *Fibula* has also three : one for the shaft, and one for each extremity.

MUSCULAR SYSTEM.—The muscles of the fœtus at birth are large and fully formed. They are of a lighter colour than those of the adult, and of a softer texture.

VASCULAR SYSTEM.—The circulating system presents several peculiarities : 1stly, in the heart ; there is a communication between the two auricles by means of the *foramen ovale*. 2dly, In the arterial system ; there is a communication between the pulmonary artery and descending aorta, by means of a large trunk — the *ductus arteriosus*. 3dly, Also in the arterial system ; the internal iliac arteries, under the name of hypogastric and *umbilical*, are continued from the fœtus to the placenta, to which they return the blood which has circulated in the system of the fœtus. 4thly, In the venous system ; there is a communication between the umbilical vein and the inferior vena cava, called the *ductus venosus*.

FŒTAL CIRCULATION.—The pure blood is brought from the placenta by the *umbilical vein*. The umbilical vein passes through the umbilicus and enters the liver, where it divides into several branches, which may be arranged under three heads : — 1st., two or three which are distributed to the left lobe ; 2d., a single branch which communicates with the portal vein in the transverse fissure, and supplies the right lobe ; and, 3d., a large branch, the *ductus venosus*, which passes directly backwards and joins the inferior cava. In the inferior cava, the pure blood becomes mixed with that which is returning from the



lower extremities, and is carried through the right auricle, guided by the Eustachian valve, and through the *foramen ovale* into the left auricle. From the left auricle, it passes into the left ventricle, and from the left ventricle into the aorta, whence it is distributed by means of the carotid and subclavian arteries principally to the head and upper extremities. From the head and upper extremities, the impure blood is returned by the superior vena cava to the right auricle; from the right auricle, it is propelled into the right ventricle; and from the right ventricle into the pulmonary artery. In the adult, the blood would now be circulated through the lungs and decarbonised; but in the fœtus the lungs are solid, and almost impervious. Only a small quantity of the blood passes therefore into the lungs; the greater part rushes through the *ductus arteriosus*, into the commencement of the descending aorta.

Passing along the aorta, a small quantity of the impure blood is distributed by the external iliac arteries to the lower extremities; the greater portion enters the internal iliacs, and is carried onwards by the side of the bladder, and up the anterior wall of the abdomen, and through the umbilicus, under the name of *umbilical arteries*, to the placenta, to which they return the blood that has been circulated through the system of the fœtus.

From a careful consideration of this circulation, we shall perceive—1st. That the pure blood from the placenta is distributed in considerable quantity to the liver, before entering the general circulation. Hence arises the abundant nutrition of that organ, and its enormous size in comparison with the other viscera.

2dly. That the right auricle is the scene of meeting of a double current; the one coming from the inferior cava, the other from the superior, and that they must cross each other in their respective course. How this crossing is effected the theorist will wonder; not so the practical anatomist; for a cursory examination of the fœtal heart will show, 1. That the direction of entrance of the two vessels is so opposite, that they may discharge their currents through the same cavity without admixture. 2. That the inferior cava opens almost directly into the right auricle; and 3. That by the aid of the Eustachian

valve, the current in the inferior cava will be almost entirely excluded from the right ventricle.

3dly. That the blood which circulates through the arch of the aorta comes directly from the placenta; and, although mixed with the impure blood of the inferior cava, yet is propelled in so great abundance to the head and upper extremities, as to provide for the increased nutrition of those important parts, and prepare them, by their greater size and development, for the functions which they are required to perform at birth.

4thly. That the blood circulating in the descending aorta, is very impure, being obtained principally from the returning current in the superior cava; a small quantity only being derived from the left ventricle. Yet is it from this impure blood that the nutrition of the lower extremities is provided. Hence we are not surprised at their insignificant development at birth; while we admire the providence of nature, that directs the nutrient current in abundance to the organs of sense, of prehension, and of deglutition, so necessary even at the instant of birth to the safety and welfare of the creature.

After birth, the *foramen ovale* becomes gradually closed by a membranous layer, that is developed from the margins of the opening from below upwards, and completely separates the two auricles. The situation of the foramen is seen in the adult heart, upon the septum auricularum, and is called the *fossa ovalis*: the projecting margin of the opening forms the *annulus ovalis*.

As soon as the lungs have become inflated by the first spasmodic act of inspiration, the blood of the pulmonary artery rushes through its right and left branches into the lungs, to be returned to the left auricle by the pulmonary veins. Thus the pulmonary circulation is established, and the *ductus arteriosus* contracts, and degenerates to an impervious fibrous cord, serving in after life merely as a bond of union between the trunk of the pulmonary artery and the concavity of the arch of the aorta.

The current through the umbilical cord being arrested, the *umbilical arteries* likewise contract and become impervious, and degenerate into the *umbilical ligaments* of the bladder.

The *Umbilical vein* and *ductus venosus*, also deprived

of their circulating current, become reduced to fibrous cords, the former forming the *round ligament* of the liver, and the latter a fibrous band which may be traced along the fissure for the ductus venosus to the inferior cava.

**NERVOUS SYSTEM.** — The brain is very soft, almost pulpy, and has a reddish tint throughout: the difference between the white and grey substance is not well marked. The nerves are firm and well developed.

**ORGANS OF SENSE.** — *Eye.* — The eyeballs are of large size and well developed at birth. The pupil is closed by a vascular membrane called the *membrana pupillaris*, which disappears at about the seventh month. Sometimes it remains permanently, and produces blindness. It consists of two thin membranous layers, between which the ciliary arteries are prolonged from the edge of the iris, and form arches by returning to it again, without anastomosing with those of the opposite side.

*Ear.* — The ear is remarkable for its early development: the labyrinth and ossicula auditûs are ossified at an early period, and the latter are completely formed before birth. The only parts remaining incomplete are the mastoid cells, and the meatus auditorius. The membrana tympani in the fœtal head is very oblique, occupying almost the basilar surface of the skull; hence probably arises a deficient acuteness in the perception of sound. It is also extremely vascular.

*Nose.* — The sense of smell is very imperfect in the infant, as may be inferred from the small capacity of the nasal fossæ, and the non-development of the ethmoid, sphenoid, frontal, and maxillary sinuses.

The **THYROID GLAND** is of large size in the fœtus, and is developed by two lateral halves, which approach and become connected at the middle line so as to form a single gland. It is doubtful whether it performs any especial function in fœtal life.

**VISCERA OF THE THORAX.** — The *Thymus gland* \* consists “ of a thoracic and a cervical portion on each side.

\* In the description of this gland we have adhered closely to the history of it given by the great authority on this subject, Sir Astley Cooper, in his beautiful monograph “ On the Anatomy of the Thymus Gland,” 1832.

The former is situated in the anterior mediastinum, and the latter is placed in the neck just above the first bone of the sternum, and behind the sterno-hyoidei and sterno-thyroidei muscles." It extends upwards from the fourth rib as high as the thyroid gland, resting upon the pericardium, and separated from the arch of the aorta and great vessels by the thoracic fascia in the chest, and lying on each side of the trachea in the neck.

Although described usually as a single gland, it consists actually of two lateral, almost symmetrical glands, connected with each other by cellular tissue only, and having no structural communication: they may therefore be "properly called a right and left thymus gland."

Between the second and third month of embryo existence, the thymus is so small as to be only "just perceptible;" and continues gradually increasing with the growth of the fœtus until the seventh. At the eighth month it is large; but, during the ninth, it undergoes a sudden change, assumes a greatly increased size, and at birth weighs 240 grains. After birth it continues to enlarge until the expiration of the first year, when it ceases to grow, and gradually diminishes, until at puberty it has almost disappeared.

The thymus is a conglomerate gland, being composed of lobules disposed in a spiral form around a central cavity. The lobules are held together by a firm cellular tissue ("reticulated"), and the entire gland is inclosed in a coarse cellular capsule.

The *Lobules* are very numerous, and vary in size from that of the head of a pin to a moderate-sized pea. Each lobule contains in its interior a small cavity, or "*secretory cell*," and several of these cells open into a small "*pouch*" which is situated at their base, and leads to the central cavity, the "*reservoir of the thymus*."

The *Reservoir* is lined in its interior by a vascular mucous membrane, which is raised into ridges by a layer of ligamentous bands situated beneath it. The ligamentous bands proceed in various directions, and encircle the open mouths of the pouches. This ligamentous layer serves to keep the lobules together, and prevents the injurious distension of the cavity.

When either gland is carefully unravelled by removing



the cellular capsule and vessels, and dissecting away the reticulated cellular tissue, which retains the lobules in contact, the reservoir, from being folded in a serpentine manner upon itself, admits of being drawn out into a lengthened tubular *cord*\*, around which the lobules are clustered in a spiral manner, and resemble knots upon a cord, or a string of beads.

The reservoir, pouches, and cells, contain a white fluid “like chyle,” or “like cream, but with a small admixture of red globules.” In the human fœtus this fluid has been found by Sir Astley in too small proportion to be submitted to chemical analysis. But the thymic fluid of the fœtal calf, which exists in great abundance, gave the following analytical † results: — one hundred parts of the fluid contained sixteen parts of solid matter, which consisted of,

Incipient fibrine,  
Albumen,  
Mucus, and muco-extractive matter,  
Muriate and phosphate of potass,  
Phosphate of soda,  
Phosphoric acid, a trace.

The *Arteries* of the thymus gland are derived from the internal mammary, and from the superior and inferior thyroid.

The *Veins* terminate in the left vena innominata, and some small branches in the thyroid veins.

The *Nerves* are very minute, and are derived chiefly through the internal mammary plexus, from the superior thoracic ganglion of the sympathetic. Sir Astley Cooper has also seen a branch from the junction of the pneumogastric and sympathetic pass to the side of the gland.

The *Lymphatics* terminate in the general union of the lymphatic vessels at the junction of the internal jugular and subclavian veins. Sir Astley Cooper has injected them only once in the human fœtus, but in the calf he finds two large lymphatic ducts, which commence in the upper extremities of the glands, and pass downwards to

\* See the beautiful plates in Sir Astley Cooper's work.

† This analysis was conducted by Dr. Dowler of Richmond.

terminate at the junction of the jugular and subclavian vein at each side. These vessels he considers the “*absorbent ducts* of the glands; they are the carriers of the fluid from the thymus into the veins.”

Sir Astley Cooper concludes his anatomical description of this gland with the following interesting physiological observation: —

“As the thymus secretes all the parts of the blood, viz. albumen, fibrine, and particles, is it not probable that the gland is designed to prepare a fluid well fitted for the fœtal growth and nourishment from the blood of the mother, before the birth of the fœtus, and consequently before chyle is formed for food? — and this process continues for a short time after birth, the quantity of fluid secreted from the thymus gradually declining as that of chyfication becomes perfectly established.”

The *Lungs*, previously to the act of inspiration, are dense and solid in structure, and of a deep red colour; their specific gravity is greater than water, in which they sink to the bottom, whereas lung which has respired will float upon that fluid. The specific gravity is, however, no test of the real weight of the lung; the respired lung being actually heavier than the fœtal. Thus the weight of the fœtal lung, at about the middle period of uterine life, is to the weight of the body as 1 to 60.\* But after respiration, the relative weight of the lung to the entire body is as 1 to 30.

The *Heart* of the fœtus is large in proportion to the size of the body; it is also developed very early, representing at first a simple vessel, and undergoing various degrees of complication until it arrives at the compound character which it presents after birth. The two ventricles form, at one period, a single cavity, which is afterwards divided into two by the septum ventriculorum. The two auricles communicate up to the moment of birth, the septum being incomplete, and leaving a large opening between them, the *foramen ovale* (foramen of Botal †).

\* Cruveilhier, Anatomie Descriptive, vol. ii. p. 621.

† Leonard Botal, of Piedmont, was the first of the moderns who gave an account of this opening in a work published in 1565. His description is very imperfect. The foramen was well known to Galen.

The *Ductus arteriosus* is another peculiarity of the fœtus connected with the heart: it is a communication between the pulmonary artery and the aorta. It degenerates into a fibrous cord after birth, from the double cause of a diversion in the current of the blood towards the lungs, and from the pressure of the left bronchus, caused by its distension with air.

#### VISCERA OF THE ABDOMEN.

At an early period of uterine life, and sometimes at the period of birth, as occurred to ourselves in an anencephalous fœtus, two minute fibrous threads may be seen passing from the umbilicus to the mesentery. These are the remains of the omphalo-mesenteric vessels.

The *Omphalo-mesenteric* are the first developed vessels of the germ: they ramify upon the vesicula umbilicalis, or yolk-bag, and supply the newly-formed alimentary canal of the embryo. From them, as from a centre, the general circulating system is produced. After the establishment of the placental circulation, they cease to carry blood, and dwindle to the size of mere threads, which may be easily demonstrated in the early periods of uterine life; but are completely removed, except under peculiar circumstances, at a later period.

The *Appendix vermiformis cæci* is long and of large size, and is continued directly from the central part of the cul-de-sac of the cæcum, of which it appears to be a constricted continuation. This is the character of the appendix cæci in the higher quadrumana.

The large intestines are filled with a dark green viscous secretion, called *meconium* (*μηκων*, poppy), from its resemblance to the inspissated juice of the poppy.

The *Liver* is the first formed organ in the embryo. It is developed from the alimentary canal, and, at about the third week, fills the whole abdomen, and is one half the weight of the entire embryo. At the fourth month the liver is of immense size in proportion to the bulk of the fœtus. At birth it is of very large size, and occupies the whole upper part of the abdomen. The left lobe is as large as the right, and the falciform ligament corresponds with the middle line of the body. The liver diminishes

rapidly after birth, probably from the obliteration of the umbilical vein.

The *Kidneys* present a lobulated appearance in the fœtus, which is the permanent type amongst some animals, as in the bear.

The *Renal capsules* are organs which appear, from their early and considerable development, to belong especially to the economy of the fœtus. They are distinctly formed at the second month of embryo life, and are greater in size and weight than the kidneys. At the fourth month they are equalled in bulk by the kidneys, and at birth they are about one-third less than those organs.

#### ISCERA OF THE PELVIS.

The *Bladder* in the fœtus is long and conical, and is situated altogether above the upper border of the pubis, which is as yet small and undeveloped. It is, in point of fact, an abdominal viscus. It is connected superiorly with a fibrous cord, called the *urachus*, of which it almost appears an expansion.

The *Urachus* is continued upwards to the umbilicus, and becomes connected with the umbilical cord. In animals it is a pervious duct, and is continuous with one of the membranes of the embryo — the *allantois*. It has been found pervious in the human fœtus, and the urine has been passed through the umbilicus. Calculous concretions have also been found in its course.

The *Uterus*, in the early periods of embryo existence, appears to be bifid, from the large size of the Fallopian tubes, and the small development of the body of the organ. At the end of the fourth month, the body assumes a larger bulk, and the bifid appearance is lost. The cervix uteri in the fœtus is larger than the body of the organ.

The *Ovaries* are situated, like the testicles, in the lumbar region near to the kidneys, and descend from thence gradually into the pelvis.

#### RGANS OF GENERATION.

The *Testicles* in the embryo are situated in the lumbar regions immediately below the kidneys. The spermatic



canal, at this period, is occupied by a cellular cord of considerable thickness, called the *gubernaculum testis*. The cells of this structure appear to be filled with a gelatinous fluid; and its use would seem to be to keep the spermatic canal properly dilated, and to direct and precede the testicle in its course downwards. The upper extremity of the gubernaculum is attached to the posterior border of the testicle, and its lower end is connected with the cellular interior of the scrotum.

The *Descent of the testicle* is very gradual and progressive. Between the fifth and sixth month it has reached the lower part of the psoas muscle, and during the seventh it makes its way through the spermatic canal, and is drawn onwards by the gubernaculum.

While situated in the lumbar region it is behind the peritoneum, and is covered on its anterior surface and sides by that membrane, which constitutes its proper serous covering, the *tunica vaginalis propria*. As it descends into the scrotum it carries with it its investing peritoneum, and thus forms a pouch of serous membrane, which communicates with the cavity of the peritoneum. This pouch being constricted by the spermatic canal, becomes gradually closed from above downwards, until it leaves only a small bag which surrounds the testicle, and forms the *tunica vaginalis reflexa*.

If the pouch do not immediately close, fluid collects within it, and may be pressed upwards into the cavity of the peritoneum; this is *congenital hydrocele*. At other times the intestine descends into the pouch, and gives rise to the formation of *congenital hernia*. See *fig. 41.* page 334.

## CHAPTER XIII.

## ON THE LIGAMENTS.

THE mechanism by which the different bones of the skeleton are connected with each other is called a "joint." Every bone in the body articulates with one or more bones, and as each differs from the other in its form and in its use, we are prepared to expect a great variety in the forms of joints. They may all, however, be reduced to three classes — 1. Synarthrosis; 2. Amphiarthrosis; and 3. Diarthrosis.

**SYNARTHROSIS** (*συν*, together; *αρθρωσις*, articulation,) is that form of joint in which the bones are intimately and *immoveably* connected with each other. There are four kinds of synarthrosis.

1. *Harmonia* (*αρω*, to adapt,) in which the bones merely lie in opposition with each other; as in the palate processes of the superior maxillary and palate bones with those of the opposite side, and with each other; the basilar process of the occipital bone with that of the sphenoid; the nasal bones with each other, and with the superior maxillary bones.

2. *Schindylesis* (*σχινδυλησις*, a fissure,) in which a projection of one bone is inserted into a groove or fissure in another; as in the articulations of the vomer with the rostrum of the sphenoid, and with the central lamella of the ethmoid bone.

3. *Gomphosis* (*γομφος*, a nail,) a mode of articulation, of which the insertion of the teeth into the alveolar processes is the only example; their roots being fixed into the alveoli, like nails into a board.

4. *Sutura* (*sutura*, a seam,) is the most solid of the four forms of synarthrosis; it is that which is employed for the articulation of the flat bones of the skull with each other. It presents two varieties, *sutura serrata*, which is illustrated in the serrated union of the frontal with the parietal bones, the parietal bones with each

other, or with the occipital; and *sutura squamosa*, the scale-like connection of the temporal bone with the parietal.

AMPHI-ARTHROSIS (*αμφι*, both; *αρθρωσις*,) is a form of joint which receives its name from being intermediate between synarthrosis or the fixed form of articulation and the diarthrosis or moveable joint.

It is characterised by having an intervening substance between the contiguous ends of the bones, and permitting of only a slight or obscure degree of motion.

The instances of this articulation are, the connection between the bodies of the vertebræ, the union of the two first pieces of the sternum and the sacro-iliac and pubic *symphises* (*συν*, together; *φω*, to grow).

DIARTHROSIS (*δια*, through; *αρθρωσις*,) is the moveable form of articulation, and constitutes the greater proportion of the joints of the body. The degree of motion permitted by these articulations has given rise to their division into three groups.

1. *Arthrodia*, in which the extent of motion is limited; as in the articulations of both extremities of the clavicle, and ribs; in the articulations of the radius with the ulna; of the fibula with the tibia; of the articular processes of the vertebræ; and of the bones of the carpus and tarsus with each other, and with the metacarpal bones.

2. *Ginglymus* (*γινγλυμος*, a hinge,) or hinge-joint, is the movement of bones upon each other in two directions only, viz. forwards and backwards; but the degree of motion may be very considerable. The instances of this form of joint are numerous; they comprehend, the elbow, wrist, metacarpal and phalangeal joints in the upper extremity; and the knee, ankle, metatarsal and phalangeal joints in the lower extremity. The lower jaw may also be admitted in this category, as partaking more of the character of the hinge-joint than the less moveable *arthrodia*.

The form of the ginglymoid joint is somewhat quadrilateral, and each of its four sides is provided with a ligament, which is named from its position, *anterior*, *posterior*, *internal*, or *external lateral*. The *lateral ligaments* are thick and strong, and are the chief bond of union between

the bones. The *anterior* and *posterior* are thin and loose in order to permit of the required extent of movement.

3. *Enarthrosis* (*εν, in*; *αρθρωσις*) is the most extensive in its range of motion of all the moveable joints. From the manner of connection and form of the bones in this articulation, it is called the ball and socket joint. There are three instances in the body, viz. the hip, the shoulder, and the articulation of the metacarpal bone of the thumb with the trapezium.

The ball and socket joint has a circular form, and, in place of the four distinct ligaments of the ginglymus, is enclosed in a bag of ligamentous fibres, called a *capsular ligament*.

The *Joints* may, for the convenience of the student, be divided into those of the *trunk*; those of the *upper extremity*; and those of the *lower extremity*.

#### LIGAMENTS OF THE TRUNK.

The *Ligaments of the trunk* will be considered and described in the following order:—

1. Of the Vertebral column.
2. Of the Atlas, with the Occipital bone.
3. Of the Axis, with the Occipital bone.
4. Of the Atlas, with the Axis.
5. Of the Lower jaw.
6. Of the Ribs, with the Vertebrae.
7. Of the Ribs, with the Sternum, and with each other.
8. Of the Vertebral column, with the Pelvis.
9. Of the Pelvis.

¶ 1. *Articulation of the vertebral column*.—The vertebrae are divided into—*body, arches, articular, spinous, and transverse processes*; and their ligaments admit of precisely the same arrangement.

The ligaments of the *bodies* are the

Anterior common ligament,  
Posterior common ligament.

Of the *arches*,

Ligamenta subflava.



Of the *articular processes*,

Capsular ligaments,  
Synovial membranes.

Of the *spinous processes*,

Inter-spinous,  
Supra-spinous.

Of the *transverse processes*,

Inter-transverse.

The *Anterior common ligament* is a broad and riband-like band of ligamentous fibres, extending along the front surface of the vertebral column, from the axis to the sacrum. It is intimately connected with the intervertebral substances, and less closely with the bodies of the vertebræ.

It is composed of three layers of fibres which are closely interwoven with each other; the *first layer* consists of short fibres, which cross the intervertebral substances from each vertebra to the next; the fibres of the *second layer* pass from each vertebra to the third above or below it; and those of the *third, or superficial layer*, from each vertebra to the fourth or fifth vertebra above or below it.

The *Posterior common ligament* lies upon the posterior surface of the bodies of the vertebræ, and extends from the axis to the sacrum. It is broad opposite the intervertebral substances, to which it is closely adherent; and narrow and thick over the bodies of the vertebræ, from which it is separated by the communicating branches between the great spinal veins.

The *Intervertebral substance* is a disc of fibro-cartilage, interposed between each of the vertebræ from the axis to the sacrum. It is composed of concentric layers, which diminish in density from the circumference to the centre, where it is soft, pulpy, and elastic. When examined from the exterior, each layer is found to consist of oblique fibres, which alternate in their direction, proceeding from left to right in one layer, and from right to left in the next, and so on for the rest.

ARCHES. — The *Ligamenta subflava* are situated be-

tween the arches of the vertebræ from the axis to the sacrum, and are composed of yellow elastic tissue. They are attached below to the posterior surface of the arches, and are inserted into the anterior surface of the arches of the vertebra above. They meet upon the middle line, but are not continuous with each other at that point.

**ARTICULAR PROCESSES.** — The ligaments of the articular processes of the vertebræ are loose *capsules*, which surround the articulating surfaces. They are lined on their interior with *synovial membrane*, which is continued over the cartilaginous surfaces of the bones.

**SPINOUS PROCESSES.** — The *Inter-spinous* ligaments are thin and membranous, and are extended between the spinous processes in the dorsal and lumbar regions.

The *Supra-spinous* are short, thick, ligamentous bands, passing from the apex of one spinous process to the next. They exist, like the inter-spinous, only in the dorsal and lumbar regions.

**TRANSVERSE PROCESSES.** — The *Inter-transverse* are thin and membranous: they are found only between the transverse processes of the lower dorsal vertebræ.

2. *Articulation of the atlas with the occipital bone:* — The ligaments of this articulation are *four* in number,

Anterior occipito-atloid,  
Posterior occipito-atloid,  
Two capsular.

The *Anterior ligament* is a thin membranous layer, which is thicker in the middle than at each side. It is attached above to the margin of the occipital foramen, and below to the anterior arch of the atlas.

The *Posterior ligament* is also thin and membranous; it is attached above to the margin of the occipital foramen, and below to the posterior arch of the atlas. It is closely adherent to the dura mater by its inner surface, and forms a ligamentous arch for the passage of the vertebral arteries.

The *Capsular ligaments* are the thin and loose ligamentous capsules which surround the synovial membranes of the articulations, between the condyles of the occipital bone and the superior articular processes of the atlas.

3. *Articulation of the axis with the occipital bone.* — The ligaments of this articulation are *four* in number,

Anterior occipito-axoid,  
Posterior occipito-axoid,  
Two odontoid.

The *Anterior ligament* is a narrow band of fibres ascending from the body of the axis to the basilar process, close to the foramen magnum.

The *Posterior ligament* (apparatus ligamentosus colli) is a broad band, and apparently a continuation of the posterior common ligament: it is attached below to the posterior surface of the body of the axis, and spreads out superiorly to be inserted into the inner surface of the basilar process. It covers in the odontoid process and alar ligaments.

The *Odontoid ligaments* (alar) are two short and thick fasciculi of fibres that pass outwards from the apex of the odontoid process to the sides of the occipital foramen and condyles.

4. *Articulation of the atlas with the axis.* — The ligaments of this articulation are *five* in number: —

Anterior atlo-axoid,  
Posterior atlo-axoid,  
Two capsular,  
Transverse.

The *Anterior ligament* is a membranous layer, passing between the lower border of the anterior arch of the atlas, and the body of the axis.

The *Posterior ligament* is a membranous layer, passing between the posterior arch of the atlas, and the arches of the axis.

The *Capsular ligaments* surround the articular processes of the atlas and axis, and are provided with synovial membranes.

The *Transverse ligament* is a strong ligamentous band, crossing the area of the ring of the atlas from the inner surface of one articular process to the other. It serves to retain the odontoid process of the axis, in connection with the anterior arch of the atlas. As it crosses the odontoid process, some fibres are sent downwards to be

attached to its root, and others pass upwards to be attached to the basilar process of the occipital bone; hence the ligament has a cross-like appearance, and is sometimes called *cruciform*. A synovial membrane is situated between the transverse ligament and the odontoid process; and another between that process and the inner surface of the anterior arch of the atlas.

5. *Articulation of the lower jaw*.—The ligaments of this articulation are *three* in number; to which may be added, as appertaining to the mechanism of the joint, an inter-articular fibro-cartilage, and two synovial membranes:—

External lateral,  
Internal lateral,  
Capsular.  
Inter-articular fibro-cartilage,  
Two synovial membranes.

The *External lateral ligament* is a short band of fibres, passing from the tubercle of the zygoma, to the external surface of the neck of the lower jaw.

The *Internal lateral ligament* is a thin band of ligamentous fibres, extending between the extremity of the spinous process of the sphenoid bone to the margin of the dental foramen. It is pierced at its insertion by the mylo-hyoidean nerve.

A triangular space is left between the internal lateral ligament and the neck of jaw, in which are situated the internal maxillary artery and auricular nerve, and inferior dental artery and nerve.

The *Capsular ligament* is thin and loose, and completely surrounds the joint. It is lined upon its inner surface by the synovial membranes, and is firmly connected with the inter-articular cartilage, which it serves to keep in its place.

The *Inter-articular fibro-cartilage* is a thin oval plate, thicker at the edges than in the centre, placed horizontally between the head of the condyle of the lower jaw and the glenoid cavity. It is connected by its circumference with the capsular ligament, and is sometimes incomplete in the centre. It divides the joint into two distinct cavities, one above and the other below the cartilage, which are each



lined by a synovial membrane; hence *the two synovial membranes*.

Besides the lower jaw, there are several other joints provided with a complete inter-articular fibro-cartilage, and, consequently, with two synovial membranes: they are, the *sterno-clavicular articulation*, the *acromio-clavicular*, and the *articulation of the ulna with the cuneiform bone*.

The inter-articular fibro-cartilages of the *knee-joint* are partial, and there is but one synovial membrane.

The articulations of the heads of the ribs with the vertebræ have two synovial membranes, separated by an inter-articular ligament without fibro-cartilage.

DISLOCATIONS.—The dislocations of the lower jaw are three — 1. Complete; 2. Partial; and, 3. Subluxation.

In *Complete dislocation*, both condyles are thrown forwards into the zygomatic fossæ.

In *Partial dislocation*, one condyle is thrown forwards into the zygomatic fossa.

In *Subluxation*, the condyle is displaced from its inter-articular fibro-cartilage.

6. *Articulation of the ribs with the vertebræ*.—The ligaments of these articulations are divisible into two groups — 1st, those connecting the *head of the rib* with the *vertebræ*; and, 2d, those connecting the *neck and tubercle of the rib* with the *transverse processes*. They are,

#### 1st Group.

Anterior costo-vertebral, or stellate,  
Capsular,  
Inter-articular ligament,  
Two synovial membranes.

#### 2d Group.

Anterior costo-transverse,  
Middle costo-transverse,  
Posterior costo-transverse.

The *Anterior costo-vertebral* or *stellate ligament* consists of three short bands of ligamentous fibres that radiate from the anterior part of the head of the rib. The *superior band* passes upwards and is attached to the vertebra above;

the *middle fasciculus* is attached to the inter-vertebral substance; and the *inferior* to the vertebra below.

The *Capsular ligament* is a very thin layer of ligamentous fibres that surrounds the joint in the interval left by the anterior ligament, and protects the synovial membranes.

The *Inter-articular ligament* passes between the sharp crest on the head of the rib and the inter-vertebral substance. It divides the joint into two cavities, which are each furnished with a separate *synovial membrane*. The *first, eleventh and twelfth ribs* have no inter-articular ligament, and consequently but one synovial membrane.

The *Anterior costo-transverse ligament* is a broad band, which ascends from the neck of the rib to the transverse process immediately above it.

The *Middle costo-transverse ligament* is an interosseous ligament, passing directly between the posterior surface of the neck of the rib, and the transverse ligament against which it rests.

The *Posterior costo-transverse ligament* is a small but strong fasciculus, passing from the tubercle on the rib to the apex of the transverse process. The articulation between the tubercle of the rib and the transverse ligament is provided with a small synovial membrane.

There is no anterior costo-transverse ligament between the first and second ribs; and no posterior costo-transverse to the eleventh and twelfth ribs.

7. *Articulation of the ribs with the sternum, and with each other.*—The ligaments of the costo-sternal articulations are,

Anterior costo-sternal,  
Posterior costo-sternal.

The *Anterior costo-sternal ligament* is a thin band of ligamentous fibres that passes in a radiated direction from the extremity of the costal cartilage to the anterior surface of the sternum, and intermingles its fibres with those of the ligament of the opposite side.

The *Posterior costo-sternal ligament* is much smaller than the anterior, and consists of only a thin fasciculus of fibres situated on the posterior surface of the articulation.

This articulation is provided with a synovial membrane.

The sixth, seventh, and eighth, and sometimes the fifth and ninth costal cartilages, have articulations with each other, and a perfect synovial capsule. They are connected by ligamentous fibres which pass from one cartilage to the other *external* and *internal ligaments*.

The ninth and tenth are connected at their extremities by ligamentous fibres, but have no synovial membranes.

8 *Articulation of the vertebral column with the pelvis.* — The last lumbar vertebra is connected with the sacrum by the same ligaments with which the various vertebræ are connected with each other; viz., the anterior and posterior common ligaments, inter-vertebral substance, ligamenta subflava, capsular ligaments, and inter and supraspinous ligaments.

There are only *two* proper ligaments connecting the vertebral column with the pelvis; they are, the

Lumbo-sacral,  
Lumbo-iliac.

The *Lumbo-sacral ligament* is a thick triangular fasciculus of ligamentous fibres, connected above with the transverse process of the last lumbar vertebra, and below with the upper border of the sacrum.

The *Lumbo-iliac ligament* passes from the apex of the transverse process of the last lumbar vertebra to the posterior part of the crest of the ilium.

9. *The Articulations of the pelvis.* — The ligaments belonging to the articulations of the pelvis are divisible into four groups—1st., those connecting the *sacrum* and *ilium*; 2d., those passing between the *sacrum* and *ischium*; 3rd, between the *sacrum* and *coccyx*; and 4th., between the *two pubic bones*.

1st. *Between the Sacrum and Ilium.*

Sacro-iliac anterior,  
Sacro-iliac posterior,  
Sacro-iliac interosseous.

2d. *Between the Sacrum and Ischium.*

Sacro-ischiatic anterior (*short*).  
Sacro-ischiatic posterior (*long*).

3d. *Between the Sacrum and Coccyx.*

Sacro-coccygean anterior,  
Sacro-coccygean posterior.

4th. *Between the Ossa Pubis.*

Anterior pubic,  
Posterior pubic,  
Superior pubic,  
Sub-pubic,  
Inter-articular fibro-cartilage.

1. The *Anterior sacro-iliac ligament* consists of short ligamentous fibres, passing from bone to bone on the anterior surface of the joint.

The *Posterior sacro-iliac ligament* is composed of stronger fasciculi, passing in the same direction on the posterior aspect of the joint. One of these, longer and larger than the rest, is distinguished by the name of the *oblique sacro-iliac ligament*. It is attached by one extremity to the posterior superior spine of the ilium; and by the other, to the posterior surface of the third piece of the sacrum.

The *Interosseous ligament* consists of a number of strong ligamentous fibres, which pass horizontally between the two rough surfaces, on the *posterior half* of the sacro-iliac articulation. This ligament is the principal bond of connection between the sacrum and the ilium.

The surfaces of the two bones forming the sacro-iliac articulation, are partly covered by cartilage, and partly rough and connected by the interosseous ligament. The *anterior half* is coated with cartilage, which is thicker on the sacrum than the ilium. The surface of the cartilage is irregular, and is provided with a very delicate synovial membrane, which cannot be demonstrated in the adult; but is apparent in the young subject, and in the female during pregnancy.

2. *Between the sacrum and ischium.*—The *Anterior sacro-ischiatic ligament* is triangular in its form; it is attached by its apex to the spine of the ischium, and by its broad extremity to the side of the sacrum and coccyx.

The *Posterior sacro ischiatic ligament*, considerably larger and more posterior than the preceding, is narrower in the



middle than at each extremity. It is attached by its smaller end to the inner margin of the tuberosity and ramus of the ischium, where it forms a falciform process which protects the internal pudic artery and is continuous with the obturator fascia. By its larger extremity it is inserted into the side of the coccyx, sacrum, and posterior inferior spine of the ilium.

It forms a part of the lateral boundary of the perineum and is pierced by the coccygeal artery. The two ligaments convert the sacro-ischiatic notches into foramina.

### 3. *Between the sacrum and coccyx.*

The *Anterior sacro-coccygean ligament* is a thin fasciculus passing from the anterior surface of the sacrum to the front of the coccyx,

The *Posterior sacro-coccygean ligament* is a thick ligamentous layer which completes the lower part of the sacral canal, and connects the sacrum with the coccyx posteriorly.

Between the two bones is a thin disc of soft intervertebral substance. In females there is frequently a small synovial membrane.

### 4. *Between the ossa pubis.*

The *Anterior pubic ligament* is composed of ligamentous fibres, which pass obliquely across the union of the two bones from side to side, and form an interlacement in front of the symphysis.

The *Posterior pubic ligament* consists of a few irregular fibres uniting the pubic bones posteriorly.<sup>1</sup>

The *Superior pubic ligament* is a thick band of fibres connecting the angles of the pubic bones superiorly, and filling the inequalities upon the surface of the bones.

The *Sub-pubic ligament* is a thick arch of fibres connecting the two bones inferiorly, and forming the upper boundary of the pubic arch.

The *Interarticular fibro-cartilage* unites the two surfaces of the pubic bones in the same manner that the intervertebral substance connects the bodies of the vertebræ. It resembles the intervertebral substance also in being composed of concentric layers, which are more dense towards the surface than near the centre. It is broad in front, and narrow behind. A thin synovial membrane is sometimes found in the posterior half of the articulation.

The *Obturator ligament* or *membrane* is not a ligament of articulation, but simply a tendino-fibrous membrane stretched across the obturator foramen. It gives attachment by its surfaces to the two obturator muscles; and it leaves a space in the upper part of the foramen for the passage of the obturator vessels and nerve.

#### LIGAMENTS OF THE UPPER EXTREMITY.

The *Ligaments of the upper extremity* may be arranged in the order of the articulations between the different bones; they are, the

1. Sterno-clavicular articulation.
2. Scapulo-clavicular articulation.
3. Ligaments of the scapula.
4. Shoulder joint.
5. Elbow joint.
6. Radio-ulnar articulation.
7. Wrist joint.
8. Articulation between the carpal bones.
9. Carpo-metacarpal articulation.
10. Metacarpo-phalangeal articulation.
11. Articulation of the phalanges.

1. The *Sterno-clavicular articulation*. The ligaments of this articulation are,

Anterior sterno-clavicular,  
 Posterior sterno-clavicular,  
 Interclavicular,  
 Costo-clavicular (*rhomboid*),  
 Interarticular fibro-cartilage.  
 Two synovial membranes,

The *Anterior sterno-clavicular ligament* is a broad ligamentous layer, covering the anterior aspect of the articulation.

The *Posterior sterno-clavicular ligament* is a broad fasciculus covering its posterior surface.

The *Interclavicular ligament* crosses from the extremity of one clavicle to the other, and is closely connected with the upper border of the sternum.

The *Costo-clavicular ligament (rhomboid)* is a thick fasciculus of fibres connecting the sternal extremity of

the clavicle with the cartilage of the first rib. It is situated obliquely between the rib and the clavicle. It is the rupture of this ligament in dislocation of the sternal end of the clavicle, that gives rise to the consequent deformity.

The *Interarticular fibro-cartilage* is circular in form, and thicker at the edges than in the centre. It is attached above to the clavicle, and below to the cartilage of the first rib. It divides the joint into two cavities, which are lined by *two synovial membranes*.

DISLOCATIONS. — The dislocations of the sternal extremity are *two, forwards and backwards*. The dislocation forwards may be partial.

The *Dislocation forwards*, if complete, is accompanied by the rupture of all the ligaments of the joint.

The *Dislocation backwards* is extremely rare. Sir Astley Cooper records only a single case, which occurred in consequence of distortion of the spine.

2. The *Scapulo-clavicular articulation*. — The ligaments of the scapular end of the clavicle are, the

- Superior acromio-clavicular,
- Inferior acromio-clavicular,
- Coraco-clavicular (*trapezoid* and *conoid*),
- Interarticular fibro-cartilage,
- Two synovial membranes.

The *Superior acromio-clavicular ligament* is a thin plane of fibres passing between the extremity of the clavicle and the acromion, upon the upper surface of the joint.

The *Inferior acromio-clavicular ligament* is a thin plane situated upon the under surface.

The *Coraco-clavicular ligament* (*trapezoid, conoid*) is a thick fasciculus of ligamentous fibres passing obliquely between the base of the coracoid process and the under surface of the clavicle, and holding the end of the clavicle in firm connection with the scapula. When seen from *before* it has a quadrilateral form, hence it is named *trapezoid*; and examined from *behind* it has a triangular form, the base being upwards: hence another name, *conoid*.

The *Interarticular fibro-cartilage* is often indistinct from having partial connections with the fibro-cartila-

ginous surfaces of the two bones between which it is placed. The *synovial membranes* are very delicate.

DISLOCATIONS. — The scapular end of the clavicle can be dislocated in *one* direction only, viz. *upwards*. If the dislocation be severe, the coraco-clavicular ligament is completely ruptured. It is a more frequent accident than dislocation of the sternal end of the clavicle.

3. The *Proper ligaments of the Scapula* are, the

Coraco-acromial,  
Transverse.

The *Coraco-acromial ligament* is a broad and thick band, which is attached to the coracoid and acromial processes of the scapula, and forms a protecting arch over the shoulder joint.

The *Transverse* or *coracoid ligament* is a narrow fasciculus which crosses the notch in the upper border of the scapula, and converts it into a foramen.

4. The *Shoulder joint*. — The ligaments of the scapulo-humeral articulation are, the

Capsular,  
Coraco-humeral,  
Glenoid.

The *Capsular ligament* completely encircles the articulating head of the scapula and the head of the humerus, and is attached to the neck of each bone. It is thick above, where resistance is most required, and is strengthened by the tendons of the supra-spinatus, infra-spinatus, teres minor, and subscapularis muscles: below it is thin and loose. The capsule is incomplete at the point of contact with the tendons of the muscle, so that they obtain upon their inner surface a covering of synovial membrane.

The *Coraco-humeral ligament* is a broad band which descends obliquely from the coracoid process to the neck of the humerus, and serves to strengthen the capsular ligament.

The *Glenoid ligament* is formed by the splitting of the tendon of the long head of the biceps, which divides at its origin into two slips, which are attached around the margin of the glenoid depression, and deepen its cavity.

The cavity of the articulation is traversed by the long



tendon of the biceps, which is enclosed in a sheath of synovial membrane in its passage through the joint.

DISLOCATIONS. — The dislocations of the head of the humerus are *four* in number:—

1. *Downwards*, and *inwards* ; into the axilla.
2. *Forwards*, under the pectoral muscles.
3. *Backwards*, on the dorsum of the scapula.
4. *Partial*, when the anterior part of the capsular ligament is torn through, and the head of the bone rests against the coracoid process.

5. *Elbow joint*.—The ligaments of this articulation are *four* in number:—

Anterior,  
Posterior,  
Internal lateral,  
External lateral.

The *Anterior ligament* is a broad and thin membranous layer, descending from the anterior surface of the humerus immediately above the joint, to the coronoid process of the ulna and annular ligament.

The *Posterior ligament* is a broad and loose fold passing between the posterior surface of the humerus to the anterior surface of the base of the olecranon.

The *Internal lateral ligament* is a thick triangular layer, attached above, by its apex, to the internal condyle of the humerus ; and below, by its expanded border, to the margin of the greater sigmoid cavity of the ulna, extending from the coronoid process to the olecranon.

The *External lateral ligament* is a strong and narrow band, which descends from the external condyle of the humerus, to be inserted into the annular ligament.

The *Synovial membrane* is extensive, and is reflected from the cartilaginous surfaces of the bones upon the inner surface of the ligaments.

DISLOCATIONS. — The dislocations occurring at this articulation are *five* in number:—

1. Radius and ulna backwards.
2. Radius and ulna to either side.
3. Ulna backwards.
4. Radius forwards.
5. Radius backwards. This is a very rare accident.

In the two latter dislocations the annular ligament of the head of the radius is ruptured.

6. The *Radio-ulnar articulation*.—The radius and ulna are firmly held together by ligaments which are connected with both extremities of the bones, and with the shaft; they are, the

Annular,  
Oblique,  
Interosseous,  
Anterior inferior,  
Posterior inferior,  
Interarticular fibro-cartilage.

The *Annular ligament (orbicular, coronary)* is a firm band that surrounds the head of the radius, and is attached by each end to the extremities of the lesser sigmoid cavity. It is lined on its inner surface by the synovial membrane of the shoulder joint, and gives attachment to the external lateral ligament of that articulation.

The rupture of this ligament permits of the dislocation of the head of the radius.

The *Oblique ligament* is a narrow slip of ligamentous fibres, descending obliquely from the base of the coronoid process of the ulna, to the side of the radius.

The *Interosseous ligament* is a broad and thin plane of ligamentous fibres passing obliquely from the sharp ridge on the radius to that on the ulna. It is perforated at its lower part for the passage of the anterior interosseous artery.

The *Anterior inferior ligament* is a thin fasciculus of fibres passing transversely between the radius and ulna.

The *Posterior inferior ligament* is also thin and loose, and has the same disposition on the posterior surface of the articulation.

The *Interarticular or triangular fibro-cartilage* acts the part of a ligament between the lower extremities of the radius and ulna.

It is attached by its apex to the inner surface of the styloid process of the ulna, and by its base to the edge of the radius. This fibro-cartilage is lined upon its upper surface by a synovial membrane, which forms a dupli-

ture between the radius and ulna, and is called the *membrana sacciformis*. By its lower surface it enters into the articulation of the wrist-joint.

DISLOCATIONS. — The dislocation of these two bones from each other at the upper end, have been indicated in the dislocations occurring at the elbow joint. They are, the displacement of the head of the radius forwards and backwards, and are accompanied with rupture of the annular ligament. At the lower end of the two bones the ulna may be separated from the radius by the rupture of the connections of the interarticular fibro-cartilage.

7. The *Wrist joint*. — The ligaments of the articulation of the wrist are *four*, the

Anterior,  
Posterior,  
Internal lateral,  
External lateral.

The *Anterior ligament* is a broad membranous layer which passes between the lower part of the radius and ulna, and the scaphoid, semilunar, and cuneiform bones.

The *Posterior ligament*, also thin and loose, passes between the posterior surface of the radius, and the posterior surface of the scaphoid, semilunar, and cuneiform bones.

The *Internal lateral ligament* extends from the styloid process of the ulna to the cuneiform bone.

The *External lateral ligament* is attached by one extremity to the styloid process of the radius, and by the other to the side of the scaphoid bone and trapezium.

The *Synovial membrane* of the wrist joint lines the under surface of the radius and interarticular fibro-cartilage above, and the first row of bones of the carpus below.

DISLOCATIONS. — The dislocations at the wrist-joint are of *three* kinds : —

1. Of both bones *backwards* or *forwards* ; a rare accident.
2. Of the *radius*, *forwards*.
3. Of the *ulna*, from its connection with the radius.

8. *Articulation between the Carpal bones.*—The ligaments connecting together the different bones of the carpus, are, the

Dorsal,  
Palmar,  
Interosseous,  
Anterior annular.

The *Dorsal ligaments* are ligamentous bands that pass from bone to bone in every direction, upon the dorsal surface of the carpus.

The *Palmar ligaments* are fasciculi of the same kind, and having the same disposition upon the palmar surface.

The *Interosseous ligaments* are situated between the adjoining bones in each rank: in the upper rank they close the upper part of the spaces between the scaphoid, semi-lunar, and cuneiform bones; in the lower rank they leave spaces through which the synovial membrane is continued to the metacarpal bones.

The *Anterior annular ligament* is a firm ligamentous band which connects the bones of the two sides of the carpus. It is attached by one extremity to the trapezium and scaphoid, and by the other to the unciform process of the unciform and the base of the pisiform bone, and forms an arch over the anterior surface of the carpus, beneath which the tendons of the long flexors and median nerve pass into the palm of the hand.

The *Articulation of the pisiform bone* with the cuneiform, is provided with a distinct synovial membrane, which is protected by ligamentous fibres which form a kind of capsule around the joint.

*Synovial membranes.*—There are *five synovial membranes* entering into the composition of the articulations of the carpus:—

1. The *first* is situated between the lower end of the ulnar and the interarticular fibro-cartilage; it is called *sacciform*, from forming a sacculus between the lateral articulation of the ulna with the radius.

2. The *second* is situated between the lower surface of the radius and interarticular fibro-cartilage *above*, and the first rank of bones of the carpus *below*.

3. The *third* is the most extensive of the synovial



membranes of the wrist; it is situated between the two rows of carpal bones, and passes between the bones of the second rank, to invest the carpal surfaces of the four metacarpal bones of the fingers.

4. The *fourth* is the synovial membrane of the articulation of the metacarpal bone of the thumb with the trapezium.

5. The *fifth* is situated between the pisiform and cuneiform bones.

The carpal bones have numerous articulations; — thus the scaphoid articulates with five bones, the semilunar with five; the cuneiform with three, and the pisiform with one; — forming together, in the order of position from the radial to the ulnar side, the cipher 5531.

Of the bones of the second row, the trapezium articulates with four, the trapezoides with four; the magnum with seven, and the unciform with five; which form, in the same order, the cipher 4475.

DISLOCATIONS. — The dislocation of a carpal bone from violence is of very rare occurrence. The *os magnum* and *cuneiform* bones are sometimes partially dislocated from relaxation of their ligaments: this is more frequent in the former than in the latter bone.

9. The *Carpo-metacarpal articulation*. — The second row of bones of the carpus articulates with the metacarpal bones of the four fingers by *dorsal* and *palmar* ligaments; and the metacarpal bone of the thumb with the trapezium by a true *capsular ligament*.

The *Dorsal ligaments* pass from the carpal to the metacarpal bones, and transversely between the bases of the metacarpal bones.

The *Palmar ligaments* are arranged upon the same plan on the palmar surface.

The *Synovial membrane* is a continuation of the great synovial membrane of the two rows of carpal bones.

The *Capsular ligament* of the thumb is one of the three true capsular ligaments of the skeleton; the other two being the shoulder joint and hip-joint. The articulation has a proper *synovial membrane*.

The metacarpal bones have a variable number of articulations with the carpal bones: the *first* articulates with the trapezium only; the *second* with the trapezium, tra-

pezoides, and magnum; the *third* with the magnum only; the *fourth* with the magnum and unciform; and the *fifth* with the unciform bone only; the cipher resulting from this arrangement is 13121.

DISLOCATIONS of these articulations only occur from great violence, as the bursting of a gun, or the crushing of the hand by a great weight. The kind of displacement depends therefore upon the nature of the injury, and not upon the peculiar conformation of the joint.

The metacarpal bone of the thumb may be dislocated from the trapezium, and thrown *inwards*, so as to rest between the trapezium and the base of the metacarpal bone of the index finger.

10. The *Metacarpo-phalangeal articulation*.—The ligaments of this articulation are *four*; the

Anterior,  
Two lateral,  
Transverse.

The *Anterior ligaments* are thick and almost fibro-cartilaginous, and form part of the articulating surface of the joints.

The *Lateral ligaments* are strong narrow fasciculi, holding the bones together at each side.

The *Transverse ligaments* are strong ligamentous bands passing between the anterior ligaments, and connecting together the heads of the metacarpal bones of the four fingers.

The expansion of the extensor tendon over the back of the fingers takes the place of a posterior ligament.

DISLOCATIONS.—The observations upon the dislocations of the bases of the metacarpal bones, relate also to their heads.

The first phalanx of the thumb may be dislocated *backwards*, so as to rest with its base upon the metacarpal bone. This accident is frequently rendered *compound* by the laceration of the integument.

11. The *Articulation of the Phalanges*.—The phalanges are articulated with each other by *three* ligaments;

Anterior,  
Two lateral.

The *Anterior ligament* is firm and fibro-cartilaginous.

The *Lateral ligaments* are very strong; they are the principal bond of connection between the bones.

The extensor tendon takes the place and performs the office of a posterior ligament.

DISLOCATIONS. — The second phalanges are but rarely dislocated from the first. The last phalanges are dislocated from the second *backwards*; the base of the last phalanx resting upon the back of the second beneath the extensor tendon. The same dislocation occurs in the thumb.

#### LIGAMENTS OF THE LOWER EXTREMITY.

The *Ligaments of the lower extremity*, like those of the upper, may be arranged in the order of the joints to which they belong; they are, the

1. Hip joint.
2. Knee joint.
3. Articulation between the tibia and fibula.
4. Ankle joint.
5. Articulation of the tarsal bones.
6. Tarso-metatarsal articulation.
7. Metatarso-phalangeal articulation.
8. Articulation of the phalanges.

1. *Hip joint.* — The *Ligaments* of the ilio-femoral articulation are *five* in number; they are, the

Capsular,  
Ilio-femoral,  
Teres,  
Cotyloid,  
Transverse.

The *Capsular ligament* is a strong ligamentous capsule attached around the acetabulum and around the neck of the femur, and connecting the two bones firmly together. It is much thicker upon the upper part of the joint, where more resistance is required, than upon the under part. It likewise extends farther upon the neck of the femur on the anterior, than on the posterior side.

The *Ilio-femoral ligament* is an accessory band, which descends from the anterior inferior spinous process of the ilium to the neck of the femur, and strengthens the anterior surface of the capsular ligament.

The *Ligamentum teres* is somewhat triangular in form ; it is attached by its base to the lower part of the cup of the acetabulum, and by a rounded apex into the depression upon the middle of the head of the femur.

The *Cotyloid ligament* is a strong ligamentous cord attached to the margin of the acetabulum, which it serves to deepen.

The *Transverse ligament* is the extension of the cotyloid ligament across the notch in the acetabulum. It forms an arch across the notch, beneath which the articular branches of the internal circumflex and obturator arteries enter the joint.

In the bottom of the acetabulum is a deep depression, which is filled with fat covered by synovial membrane, which serves as a kind of elastic cushion to the head of the bone. This was formerly considered as the synovial gland of the joint.

The *Synovial membrane* is extensive ; it invests the head of the femur, and is continued around the ligamentum teres into the acetabulum, and is thence reflected upon the inner surface of the capsular ligament.

DISLOCATIONS. — The dislocations of the hip joint are four in number : —

1. *Upwards*, upon the dorsum of the ilium.
2. *Downwards*, into the foramen ovale.
3. *Backwards and upwards*, into the ischiatic notch.
4. *Forwards and upwards*, upon the body of the pubis.

2. *Knee joint*. — The ligaments of the knee joint are *thirteen* in number ; they are,

Anterior or ligamentum patellæ,  
 Posterior or ligamentum posticum Winslowii,  
 Internal lateral,  
 Two external lateral,

Anterior or external crucial,  
 Posterior or internal crucial,  
 Transverse,

Two coronary,

Ligamentum mucosum, } *false*,  
 Ligamenta alaria, }

Two semilunar fibro-cartilages,

Synovial membrane.



The *five* first are *external* to the articulation; the *five* next are *internal* to the articulation; the three remaining are mere folds of mucous membrane, and have no title to the name of ligaments. In addition to the ligaments, there are two fibro-cartilages which are sometimes very erroneously considered among the ligaments; and a synovial membrane, which is still more improperly described by some authors as a *capsular ligament*.\*

The *Anterior ligament*, or *ligamentum patellæ*, is the prolongation of the tendon of the extensor muscles of the thigh downwards to the tubercle of the tibia. It is, therefore, no ligament; and as we have before stated, in our first chapter, that the patella is simply a sesamoid bone, developed in the tendon of the extensor muscles for the defence of the front of the knee joint, it has no title to consideration, either as a ligament of the knee joint or as a ligament of the patella.

A small *Bursa mucosa* is situated between the ligamentum patellæ, near to its insertion, and the front of the tibia.

The *Posterior ligament*, — *ligamentum posticum Winslowii*, is a broad band of ligamentous fibres, passing obliquely across the back part of the knee joint, from the posterior part of the inner head of the tibia to the space between the two condyles of the femur. It is formed chiefly by the ascending slip of the tendon of the semi-membranosus muscle: see page 39.

The *Internal lateral ligament* is a broad diamond-shaped layer of ligamentous fibres, which descends over the inner side of the joint to be inserted into the head of the tibia. It is crossed at its lower part by the tendons of the inner hamstring, and covers in the anterior slip of the semi-membranosus tendon and the inferior internal articular artery.

\* Some students are in the habit of *getting up* seventeen ligaments for the knee-joint, in which number they include the ten *true* ligaments with the three *false* above noticed, the two interarticular fibro-cartilages! the synovial membrane!! with a posterior transverse ligament that has no existence. We would advise them not to abuse either their own judgment or that of their examiners any longer by such downright nonsense.

The *External lateral ligaments* descend from the projection on the external condyle of the femur to the head of the fibula. The *posterior* is shorter than the anterior, but the division into two is often indistinct. They are covered by the tendon of the biceps, and have passing beneath them the tendon of origin of the popliteus muscle, and the inferior external articular artery.

The true ligaments *within the joint* are the crucial, transverse, and coronary.

The *Anterior, or external crucial ligament*, arises from the depression upon the head of the tibia in front of the spinous process, and passes upwards and backwards to be inserted into the inner surface of the outer condyle of the femur.

The *Posterior, or internal crucial ligament*, arises from the depression upon the head of the tibia, behind the spinous process, and passes upwards and forwards to be inserted into the inner condyle of the femur.

The *Transverse ligament* is a small slip of fibres which extends transversely between the two semilunar cartilages, and connects them anteriorly.

The *Coronary ligaments* are the short fibres by which the convex border of the semilunar cartilages is connected to the head of the tibia, and to the ligaments surrounding the joint.

The *Semilunar fibro-cartilages* are two falciform plates of fibro-cartilage, situated around the margin of the head of the tibia, and serving to deepen the surface of articulation for the condyles of the femur. They are thick along their convex border, and thin and sharp along the concave edge.

The *Internal semilunar fibro-cartilage* forms an oval cup for the reception of the internal condyle: it is connected by its convex border to the head of the tibia, and to the internal and posterior ligaments, by means of its coronary ligament; and by its two extremities is firmly implanted into the depressions immediately in front and behind the spinous process. The *external semilunar fibro-cartilage* bounds a circular fossa for the external condyle: it is connected by its convex border with the head of the tibia, and external and posterior ligaments, by means of

its coronary ligament; and by its two extremities is inserted into the depression between the two projections which constitute the spinous process of the tibia. The two extremities of the external cartilage being inserted into the same spot, form almost a complete circle, and being somewhat broader than the internal, nearly cover the cartilaginous surface of the tibia.

The two fibro-cartilages are connected anteriorly by the transverse ligament.

The *ligamentum mucosum* and *ligamenta alaria* are the *false* ligaments of the knee joint: they are mere folds of the synovial membrane.

The *Ligamentum mucosum* is a small cylindrical process which crosses from the apex of the patella to the space between the two condyles.

It encloses a small quantity of fat; hence it has been called "adipose ligament."

The *Alar ligaments* are two fringed folds of the synovial membrane, situated on either side of the patella, to which they give the semblance of wings.

The *Synovial membrane* of the knee joint is the most extensive in the entire skeleton. It invests the cartilaginous surfaces of the condyles of the femur, of the head of the tibia, and of the inner surface of the patella; it covers both surfaces of the semilunar fibro-cartilages, and is reflected upon the crucial ligaments, and upon the inner surface of the ligaments which form the circumference of the joint. On each side of the patella, it lines the tendinous aponeuroses of the vastus internus and vastus externus muscles, and forms a pouch of considerable size between the extensor tendon and the front of the femur. It also forms the folds in the interior of the joint, called "*ligamentum mucosum*," and "*ligamenta alaria*."

When the knee joint becomes distended with fluid from effusion into the synovial cavity, a remarkable swelling is observed upon each side of the patella, particularly upon its inner side. This appearance results from the distension of the two lateral portions of the membrane, which line the inner surface of the aponeurosis of the vasti muscles. A third swelling is also perceived immediately

above the patella, from the filling of the superior pouch of the synovial membrane.

The superior pouch of the synovial membrane is supported and raised during the movements of the limb by a small muscle, the *subcrureus*, which is inserted into it; see page 16.

A quantity of oily fat is situated between the tendon of the patella and the synovial membrane, which pushes the membrane inwards towards the joint.

DISLOCATIONS.—The *Patella* may be dislocated in three directions:—

1. *Outwards*, which is the most frequent.
2. *Inwards*, less frequent; in both these cases there will be rupture of the ligamentum patellæ, unless there has been previous weakness of the joint.
3. *Upwards*, accompanied with rupture of the ligamentum patellæ.

The dislocations of the *Knee-joint* are *four* in number:—

1. *Tibia forwards*.
2. *Tibia backwards*.
3. *Tibia to either side*.

The dislocations to either side are incomplete.

The *Semilunar fibro-cartilages* may become displaced from relaxation of the ligaments of the knee, and become fixed between the condyles of the femur and the tibia, so as to render the joint immovable.

3. *Articulation between the Tibia and Fibula*.—The tibia and fibula are held firmly connected by means of *seven* ligaments: viz.

Anterior,	}	above.
Posterior,		
Interosseous superior,		
Interosseous inferior,		
Anterior,	}	below.
Posterior,		
Transverse.		

The *Anterior superior ligament* is a thin fasciculus passing between the anterior surface of the head of the fibula and the inner tuberosity of the tibia.

The *Posterior superior ligament* is disposed in the same manner upon the posterior surface of the articulation.



The *Superior interosseous ligament* is a broad layer of ligamentous fibres passing obliquely downwards and outwards, from the sharp ridge on the tibia, to the inner edge of the fibula. There is an opening in its upper part, through which the anterior tibial artery takes its course forwards to the anterior aspect of the leg.

The *Inferior interosseous ligament* consists of short and strong fibres, which hold the bones firmly together inferiorly, where they are nearly in contact.

The *Anterior inferior ligament* is a broad fasciculus that passes obliquely across the anterior aspect of the articulation of the two bones, at their inferior extremity.

The *Posterior inferior ligament* is a similar band upon the posterior surface of the articulation.

The *Transverse ligament* is a narrow band of ligamentous fibres, which passes transversely across the back of the ankle joint, between the two malleoli.

4. *Ankle joint.* — The ligaments of the ankle joint are three in number : —

Anterior,  
Internal lateral,  
External lateral.

The *Anterior ligament* is a thin membranous layer, passing from the margin of the tibia and fibula, to the astragalus in front of the articular surface.

The *Internal lateral ligament*, or *deltoid*, is a triangular layer of fibres, attached superiorly by its apex to the internal malleolus, and inferiorly by an expanded base to the astragalus and os calcis.

The *External lateral ligament* consists of three strong fasciculi, which proceed from the inner side of the external malleolus, and diverge in three different directions. The *anterior fasciculus* passes *forwards*, and is attached to the astragalus; the *posterior*, backwards, and is connected with the astragalus posteriorly; and the *middle*, longer than the other two, descends to be inserted into the outer side of the os calcis.

“It is the strong union of this bone,” says Sir Astley Cooper, with the tarsal bones by means of the external lateral ligaments, “which leads to its being more frequently fractured than dislocated.”

The transverse ligament of the tibia and fibula occupies the place of a posterior ligament.

The *Synovial membrane* invests the cartilaginous surfaces of the tibia and fibula, sending a duplicature upwards between their lower ends and the upper surface and two sides of the astragalus. It is then reflected upon the anterior and lateral ligaments, and upon the transverse ligament posteriorly.

DISLOCATIONS.— The dislocations occurring at this joint, are *four* in number:—

1. *Tibia inwards*, the foot being turned outwards. This is Pott's dislocation, and in this case the deltoid ligament is ruptured, and the fibula fractured, at about three inches from its lower extremity. In a more severe case, a portion of the fibular side of the tibia is split off, and the broken end of the fibula rests upon the cartilaginous surface of the astragalus.

2. *Tibia outwards*, the foot being turned inwards. In this case, which is the most serious of the accidents occurring to the ankle joint, the inner condyle of the tibia is fractured, the deltoid ligament remaining whole; the fibula is splintered, and the astragalus is sometimes fractured. The external ligaments generally remain whole; if the fibula be uninjured, they must be ruptured,

3. *Tibia forwards*: this is a partial dislocation; the tibia is thrown forwards so as to rest partly on the scaphoid bone; and the fibula is fractured.

4. Both bones *backwards*: this is extremely rare; there are not more than one or two cases on record.

5. *Articulation of the Tarsal bones*.— The ligaments which connect the seven bones of the tarsus to each other are of three kinds,—

Dorsal,  
Plantar,  
Interosseous.

The *Dorsal ligaments* are small, flattened fasciculi, which pass from each bone to all the neighbouring bones with which it articulates.

The *Plantar ligaments* have the same disposition on

the plantar surface of the foot; three of them, however, are of large size and have especial names, viz. the

Calcaneo-scaphoid,  
Long calcaneo-cuboid,  
Short calcaneo-cuboid.

The *Calcaneo-scaphoid ligament* is a broad and dense band of ligament which passes forwards, from the anterior border of the os calcis to the edge of the scaphoid bone. In addition to connecting the os calcis and scaphoid bone, it supports the astragalus, and forms part of the cavity in which its rounded head is received. It is lined upon its upper surface with the synovial membrane of the astragalo-scaphoid articulation.

The *Long calcaneo-cuboid, or ligamentum longum plantæ*, is a long band of ligamentous fibres, which proceeds from the under surface of the os calcis to the rough surface on the under surface of the cuboid bone, its fibres being continued onwards to the bases of the third and fourth metatarsal bones.

It forms the inferior boundary of a canal in the cuboid bone, through which the tendon of the peroneus longus passes to its insertion into the base of the metatarsal bone of the great toe.

The *Short calcaneo-cuboid, or ligamentum breve plantæ*, is situated beneath the long plantar ligament; it is broad and extensive, and ties the under surfaces of the os calcis and cuboid bones firmly together.

The *Interosseous ligaments* are short and strong ligamentous fibres situated between the adjoining bones, and attached to all their rough surfaces. One of these, the *Calcaneo-astragaloid*, is lodged in the groove upon the upper surface of the os calcis, and the lower of the astragalus. It is large and very strong, and serves to unite the calcis and astragalus solidly together.

The Os calcis articulates with *two* bones; the external cuneiform with *six*; and the five other bones of the tarsus with *four* each.

DISLOCATIONS. — The dislocations of these bones recorded by Sir Astley Cooper are,

1. Dislocation of the astragalus: in this case the cal-

caneo-astragaloid interosseous ligament, must be ruptured.

2. Dislocation of the five anterior bones of the tarsus from the astragalus and os calcis.

3. Dislocation of the internal cuneiform bone.

6. *Tarso-metatarsal articulation*. — The ligaments of this articulation are,

Dorsal,  
Plantar,  
Interosseous.

The *Dorsal ligaments* connect the metatarsal to the tarsal bones, and the metatarsal bones with each other.

The *Plantar ligaments* have the same disposition on the plantar surface.

The *Interosseous ligaments* are situated between the metatarsal bones of the four lesser toes, and also between the base of the second metatarsal bone, and the internal and external cuneiform bones.

The metatarsal bone of the great toe has a distinct synovial membrane.

The metatarsal bone of the second toe is implanted by its base between the internal and external cuneiform bones. This disposition must be recollected in amputation at the tarso-metatarsal articulation.

DISLOCATIONS. — These bones are not dislocated, except by extreme violence.†

7. *Metatarso-phalangeal articulation*. — The ligaments of this articulation, like those of the articulation between the first phalanges and metacarpal bones of the hand, are,—

Anterior or plantar,  
Two lateral,  
Transverse.

The *Anterior or plantar ligaments* are thick and fibro-cartilaginous, and form part of the articulating surface of the joint.

The *Lateral ligaments* are short and very strong, and situated on each side of the joints.

The *Transverse ligaments* are strong bands, which pass transversely between the anterior ligaments.



The expansion of the extensor tendon supplies the place of a dorsal ligament.

DISLOCATION of the first phalanges from the heads of the metacarpal bones is extremely rare.

8. *Articulation of the Phalanges.* — The ligaments of the phalanges are the same as those of the fingers, and have the same disposition; they are, therefore,

Anterior or plantar,  
Two lateral.

The *Dislocations* are also the same with those of the fingers, but are less frequent of occurrence.

# APPENDIX.

---

## MAMMARY GLANDS.

THE *Mammæ* are situated in the pectoral region; and are separated from the pectoralis major muscle by a thin layer of superficial fascia. They exist in the male as well as in the female, but in a rudimentary state, unless excited into growth by some peculiar action, such as the loss or atrophy of the testes.

Their base is somewhat elliptical, the long diameter corresponding with the direction of the fibres of the pectoralis major muscle. The left mamma is generally a little larger than the right.

Near the centre of the convexity of each mamma is a small projection of the integument, called the *nipple*, which is surrounded by an *areola* having a coloured tint. In the female before impregnation, the colour of the areola is a delicate pink; after impregnation it assumes a brownish hue which deepens in colour as pregnancy advances; and after the birth of a child, the brownish tint continues through life.

The areola is furnished with a considerable number of *sebaceous follicles*, which secrete a peculiar substance for the protection of the delicate cuticle around the nipple, against the friction of dress. During suckling these follicles are very much increased in size, and have the appearance of small pimples, projecting from the skin. At this period they serve by their increased secretion to defend the nipple and areola from the excoriating action of the saliva of the infant.

In *Structure*, the mamma is a conglomerate gland, and consists of lobes, which are held together by a dense and firm cellular tissue; the lobes are composed of lobules; and the lobules of minute cœcal vesicles, from which the secretion is conveyed by minute ducts. The ducts from a number of these cœcal vesicles unite to form a single duct, and the union of a number of these ducts constitutes an excretory duct.

The *Excretory ducts* converge from the lobules towards the centre of the gland, where they run parallel with each other, without forming any communications, to the extremity of the nipple. Near the base of the nipple they present a number of dilatations (*ampullæ*), which serve the purpose of reservoirs to the secretion.

The ducts and cœcal vesicles are lined throughout by a mucous membrane, which is continuous at the apex of the nipple with the integument.

In the nipple the excretory ducts are surrounded by a tissue analogous to the dartos of the scrotum, to which they owe their power of erectility. There is no appearance of any structure resembling erectile tissue.

**VESSELS AND NERVES.**—The mammæ are supplied with *arteries* from the thoracic branches of the axillary, from the intercostals, and from the internal mammary.

The *Lymphatics* follow the border of the pectoralis major to the axillary glands.

The *Nerves* are derived from the thoracic, and intercostals.

### SALIVARY GLANDS.

The *Salivary glands*, are the parotid, submaxillary, and sublingual.

The *Parotid gland* is described at page 164.

The *Submaxillary gland* is situated in the posterior angle of the submaxillary triangle of the neck. It rests upon the hyo-glossus and mylo-hoideus muscles, and is covered in by the body of the lower jaw and by the deep cervical fascia. It is separated from the parotid gland by the stylo-maxillary ligament, and from the sublingual by the mylo-hyoideus muscle.

Embedded amongst its lobules is the facial artery and the submaxillary ganglion.

The *Excretory duct* (Wharton's,) of the submaxillary gland, passes obliquely forwards behind the mylo-hyoideus muscle, and resting upon the hyo-glossus to the papilla situated at each side of the frænum linguæ. It is in contact throughout its course with the mucous membrane of the floor of the mouth.

The *Sublingual gland* is situated beneath the mucous membrane of the floor of the mouth, on each side of the frænum linguæ.

It is in relation, *above*, with the mucous membrane; *in front*, with the depression on each side of the symphysis of the lower jaw; *externally*, with the mylo-hyoideus muscles; and *internally*, with the lingual nerve and genio-hyo-glossus muscle.

It pours its secretion into the mouth by seven or eight small ducts, which open upon the mucous membrane on each side of the frænum linguæ.

**STRUCTURE.**—The salivary are conglomerate glands, and consist of lobes, which are made up of angular lobules, and these of still smaller lobules.

The most minute lobule is apparently composed of granules, which are cœcal vesicles having each a minute duct. These minute ducts unite to form lobular ducts, and the lobular ducts constitute by their union a single excretory duct.

The cœcal vesicles are connected by cellular tissue, so as to form a minute lobule; the lobules are held together by a more condensed cellular layer; and the larger lobes are enveloped by a dense cellulobrous capsule, which is firmly attached to the deep cervical fascia.

**VESSELS AND NERVES.**—The parotid gland is supplied with *arteries*

by the external carotid; the submaxillary by the faeial; and the sublingual by the sublingual branch of the lingual artery.

The *Nerves* of the parotid gland are derived from the auricular branch of the inferior maxillary nerve; from the auricularis magnus, and from the nervi molles of the external carotid artery. The submaxillary gland is supplied by the branches of the submaxillary ganglion, and by filaments from the mylo-hyoidean nerve; and the sublingual, from the gustatory nerve.

#### ILIAIC ARTERIES.

The abdominal aorta divides upon the fourth lumbar vertebra, into the two common iliac arteries.

The *Common iliac arteries*, diverge at an acute angle, and divide opposite the sacro-iliae symphysis into the internal iliac and external iliac. The right common iliac is rather longer than the left, and forms a more obtuse angle with the termination of the aorta. The average length of the common iliac arteries is about two inches and a half.

The *Relations* of the two arteries is different.

The *Right common iliac* is in relation, *in front*, with the peritoneum, and is crossed near its bifurcation by the ureter and spermatic vessels and nerves. *Behind*, it crosses the left common iliac vein, and rests upon its own common iliac vein.

The *Left common iliac* is in relation, *in front*, with the peritoneum, and is crossed by the inferior mesenteric artery, and near its bifurcation by the ureter and by the spermatic vessels and nerves. *Behind*, it rests upon the left common iliac vein.

The *Internal iliac artery* is described at page 386.

The *External iliac artery* passes obliquely along the brim of the pelvis, from opposite the sacro-iliae symphysis to the femoral arch, where it becomes the femoral artery.

**RELATIONS.** — It is covered by the peritoneum, and is in relation *in front* with the termination of the ileum on the right side, and with the sigmoid flexure of the colon on the left. It is crossed on both sides by the ureter; and near its termination by the genito-erural nerve. *Externally*, it lies along the inner border of the psoas magnus, being separated from it by the iliac fascia. *Posteriorly*, it is in relation with the external iliac vein, which lies to its inner side near the femoral arch.

**BRANCHES.** — The branches of the external iliac artery are, the

Epigastric,  
Circumflexa ilii.

The *Epigastric artery* arises from the external iliac near to Poupart's ligament, and passing forwards between the peritoneum and transversalis fascia, ascends obliquely to the border of the sheath of the rectus. It enters the sheath near to its lower third, and passing upwards behind the rectus muscle, inosculates near the ensiform cartilage with the superior epigastric branches of the internal mammary artery. It lies internally to the internal abdominal ring, and is crossed near to its origin by the vas deferens in the male, and by the round ligament in the female.



The *Circumflexa ili* arises from the outer side of the external iliac, nearly opposite the epigastric artery. It ascends obliquely along Poupart's ligament, and curving around the crest of the ilium inosculates with the ilio-lumbar artery. It is situated between the peritoneum and iliac fascia, and pierces the iliac and transversalis fasciæ, to be distributed to the muscles of the parietes of the abdomen.

The *Coccygeus muscle* is a tendino-muscular layer of a triangular form. It arises from the spine of the ischium, and is inserted into the side of the coccyx and lower part of the sacrum. It is in immediate contact with the lesser sacro-ischiatic ligament.

# INDEX.

---

- Abdomen, 321.  
 Abdominal regions, 335.  
 Acini, 357.  
 Alimentary canal, 340.  
 Amphi-arthritis, 447.  
 Annulus ovalis, 122.  
 Anti-helix, 296.  
 Anti-tragus, *ib.*  
 Aorta, abdominal, 367.  
     arch, 130.  
     ascending, 129.  
     descending, 132.  
 Aortic sinuses, 127.  
 Aponeurosis, 4.  
 Appendices epiploicæ, 340.  
 Appendix vermiformis cæci, 342.  
 Aqueductus cochleæ, 305.  
 Aqueous humour, 288.  
 Arachnoid membrane, 236.  
 Arbor vitæ, 255.  
     uterina, 399.  
 Arch, femoral, 27.  
     palmar superficial, 101.  
 Arciform fibres, 260.  
 Areola, 478.  
 ARTERIES, 4.  
     anastomotica femoralis, 23.  
         magna, 90.  
     angular, 181.  
     aorta, 129.  
     articular azygous, 43.  
         inferior, *ib.*  
         superior, *ib.*  
     auricular anterior, 183.  
         posterior, 182.  
     axillary, 87.  
     basilar, 192. 229.  
     brachial, 89.  
     bronchial, 133.  
     buccal, 186.  
     capsular, 361.  
     carotid common, 176.  
         external, 177.  
         internal, 188.  
     carpal ulnar anterior, 100.  
         posterior, *ib.*  
         radial anterior, 98.  
         posterior, *ib.*  
     centralis retinae, 290.  
     cerebellar inferior, 193. 239.  
         superior, *ib. ib.*  
     cerebral anterior, 238.  
         middle, *ib.*  
         posterior, 193. 239.  
     cervicalis profunda, 194.  
         superficialis, *ib.*
- ARTERIES, ciliary, 216. 290.  
     circumflex anterior, 89.  
         external, 22.  
         ili superficialis, 12. 21.  
         internal, 22.  
         posterior, 89.  
     coccygeal, 36.  
     cœliac, 350.  
     colica dextra, 349.  
         media, *ib.*  
         sinistra, 350.  
     comes nervi ischiatici, 36.  
         phrenici, 195.  
     communicans cerebri ante-  
         rior, 238.  
     communicans cerebri poste-  
         rior, *ib.*  
     coronaria dextra, 128.  
         labii inferioris, 182.  
         superioris, *ib.*  
         sinistra, 128.  
         ventriculi, 350.  
     corporis bulbosi, 408.  
         cavernosi, *ib.*  
     cremasteric, 394.  
     cystic, 351.  
     dental inferior, 186.  
         superior, *ib.*  
     digitales manûs, 101.  
         pedis, 63.  
     dorsales pollicis, 98.  
     dorsalis linguæ, 181.  
         carpi radialis, 98.  
         ulnaris, 100.  
         pedis, 50.  
         penis, 408.  
         pollicis pedis, 50.  
         scapulæ, 88.  
     epigastric, 480.  
         superficial, 12. 21.  
     ethmoidal, 215.  
     facial, 181.  
     femoral, 19.  
     frontal, 215.  
     gastric, 350.  
     gastro-duodenalis, 351.  
         epiploica dextra, *ib.*  
             sinistra, 352.  
     glutæal, 35. 387.  
     hæmorrhoidal external, 408.  
         middle, 357.  
         superior, 350.  
     hepatic, 350. 361.  
     iliac, common, 480.  
         external, *ib.*  
         internal, 386.

- ARTERIES, ilio-colic, 348.  
 lumbar, 387.  
 infra-orbital, 187.  
 innominata, 130.  
 intercostal, 133.  
 anterior, 195.  
 superior, 194.  
 inter-osseous, 100.  
 anterior, *ib.*  
 posterior, *ib.*  
 intestini tenuis, 348.  
 ischiatic, 36. 386.  
 lachrymal, 215.  
 laryngeal, 179.  
 lingual, 180.  
 lumbar, 368.  
 malleolar external, 49.  
 internal, *ib.*  
 mammary internal, 194.  
 masseteric, 186.  
 mastoid, 182.  
 maxillary internal, 184.  
 mediastinal, 195.  
 meningeæ anterior, 189.  
 inferior, 183.  
 media, 186.  
 parva, *ib.*  
 posterior, 193.  
 mesenteric, 348.  
 inferior, 349.  
 metatarsæ, 51.  
 musculo-phrenic, 195.  
 nasal, 215.  
 obturator, 24. 387.  
 occipital, 182.  
 œsophageal, 133.  
 ophthalmic, 214.  
 palatine inferior, 181.  
 posterior, 187.  
 palpebral, 215.  
 pancreatica magna, 352.  
 pancreaticæ parvæ, 351.  
 pancreatico-duodenalis, *ib.*  
 perforantes femoralis, 23.  
 plantaris, 63.  
 pericardiac, 132. 195.  
 perinei superficialis, 408.  
 peroneal, 58.  
 anterior, 59.  
 posterior, *ib.*  
 pharyngea ascendens, 187.  
 phrenic, 368.  
 plantar external, 63.  
 internal, *ib.*  
 popliteal, 42.  
 princeps cervicis, 183.  
 pollicis, 98.  
 profunda cervicis, 194.  
 femoris, 21.  
 inferior, 90.  
 superior, *ib.*  
 pterygoid, 186.  
 pterygo-palatine, 187.  
 pudic external, 12. 21.  
 internal, 36. 386. 407.  
 pulmonary, 130.  
 pyloric, 351.  
 radial, 96.  
 radialis indicis, 98.  
 ranine, 180.
- ARTERIES, recurrens inter-osseæ, 100.  
 radialis, 98.  
 tibialis, 49.  
 ulnaris, anterior, 100.  
 ulnaris, posterior, *ib.*  
 renal, 368.  
 sacra media, 369.  
 lateralis, 387.  
 scapular posterior, 194.  
 sigmoid, 350.  
 spermatic, 368.  
 sphæno-palatine, 187.  
 spinalis anterior, 193. 239.  
 posterior, *ib. ib.*  
 splenic, 351.  
 stylo-mastoid, 182.  
 subclavian, 190.  
 sublingual, 181.  
 submental, *ib.*  
 subscapular, 88.  
 superficialis volæ, 98.  
 supra-orbital, 215.  
 renal, 368.  
 scapular, 194.  
 sural, 43.  
 tarsea, 51.  
 temporales profundæ, 186.  
 temporal, 183.  
 anterior, *ib.*  
 media, *ib.*  
 posterior, *ib.*  
 thoracica acromialis, 88.  
 axillaris, *ib.*  
 inferior, *ib.*  
 superior, *ib.*  
 thyroidea inferior v. ascendens, 193.  
 superior v. descendens, 179.  
 tibialis antica, 47.  
 postica, 57.  
 transversalis colli, 194.  
 faciei, 183.  
 humeri, 194.  
 perinei, 408.  
 tympanic, 186. 189.  
 ulnar, 98.  
 umbilical, 386.  
 uterine, 400.  
 vasa brevia, 352.  
 vertebral, 192.  
 vesical superior, 386.  
 vidian, 187.
- Articulations, 440.  
 Arytænoid cartilages, 313.  
 glands, 318.  
 Auditory tube, 297.  
 Auricles of the heart, 119. 126.  
 Auriculo-ventricular openings, 123. 127.  
 Axilla, 86.
- Base of the brain, 256.  
 Bladder, 377.  
 Bones, 5.  
 Brain, 242.  
 Bronchial tubes, 116.  
 Bronchi, 131. 319.  
 Brunner's glands, 345.  
 Bulb of the corpus spongiosum, 389.  
 Bulbous part of the urethra, 393.

Bulbus olfactorius, 263.

Calamus scriptorius, 253.

Calices, 371.

Canal of Fontana, 285.  
Petit, 289.

Canthi, 291.

Capillaries, 4.

Capsule of Glisson, 355. 357.

Capsulcs supra-renal, 370. 444.

Caput gallinaginis, 382.

Cardia, 341.

Cartilages :

inter-articular of the clavicle,  
459.

inter-articular of the jaw, 452.

inter-articular of the wrist,  
462

semi-lunar, 470.

Caruncula lachrymalis, 293.

Carunculæ myrtiformes, 397.

Casserian ganglion, 217. 268.

Cauda equina, 273.

Centrum ovale minus, 243.  
majus, *ib.*

Cerebellum, 254.

Cerebro-spinal axis, 240.

Cerebrum, 242.

Cervical ganglia, 202. 424.

Chordæ tendineæ, 123.

vocales, 314.

Willisii, 233.

Choroid membrane, 283.

plexus, 246.

Cilia, 292.

Ciliary ligament, 284.

processes, 285.

Circle of Willis, 240.

Circulation, adult, 119.  
fœtal, 436.

Clitoris, 397.

Cochlea, 305.

Cœcum, 342.

Colon, *ib.*

Columnæ carneæ, 125.

Commissures, 261.

anterior, 252.

great, 261.

soft, 252.

posterior, *ib.*

Conarium, 252.

Concha, 296.

Coni vasculosi, 392.

Conjunctiva, 293.

Corium, 2. 309.

Cornea, 282.

Cornicula laryngis, 313.

Cornu ammonis, 248.

Cornua ventriculorum, 247.

Corona glandis, 389.

Corpora albicantia, 257.

Arantii, 125. 127.

cavernosa, 388.

olivaria, 259.

pyramidalia, 258.

quadrigemina, 252.

restiformia, 259.

striata, 245.

Corpus callosum, 244.

fimbriatum, 247. 250.

Corpus geniculatum externum, 251.  
internum, *ib.*

Highmorianum, 391.

luteum, 401.

rhomboideum, 255.

spongiosum, 389.

striatum, 245.

Cowper's glands, 383. 412.

Cribriform fascia, 14. 29.

Cricoid cartilage, 313.

Crico-thyroid membrane, 314.

Crura cerebelli, 256.

cerebri, 258.

penis, 388.

Crystalline lens, 289.

Cuticle, 2. 310.

Cutis, 2. 308.

Cystic duct, 356.

Dartos, 390.

Deep fascia, 3.

Dermis, 2.

Detrusor urinæ, 380.

Diaphragm, 372.

Diarthrosis, 447.

Dorsi-spinal vcins, 273.

Ductus ad nasum, 295.

arteriosus, 437. 443.

communis choledochus, 352.

cysticus, 356.

ejaculatorius, 382. 384.

hepaticus, 360.

lymphaticus, 135.

pancreaticus, 366.

prostaticus, 382.

thoracicus, 134.

venosus, 436.

Duodenum, 341.

Dura mater, 230.

Ear, 295.

Encephalon, 240.

Epidermis, 2. 310.

Epididymis, 392.

Epiglottic gland, 318.

Epiglottis, 314.

Epithelium, 344.

Eustachian tube, 300.

valve, 122.

Eye, 280.

brows, 291.

globe, 280.

lashes, 292.

lids, 291.

Falciform process, 13.

Fallopian tubes, 400.

Falx cerebelli, 232.

cerebri, 231.

Fascia cervical, deep, 159.

superficial, 153.

cribriform, 14. 29.

deep, 3.

dentata, 248.

inter-columnar, 324.

lata, 13.

lumbar, 327.

palmar, 94.

pelvic, 385.

perineal, deep, 403. 410.



- Fascia perineal, superficial, 405.  
   plantar, 59.  
   propria, 29. 391.  
   spermatia, 324. 390.  
   superficial, 3.  
   thoracic, 114.  
   transversalis, 330.  
 Fauces, 227.  
 Femoral arch, 26.  
   hernia, *ib.*  
   ring, 29.  
 Fenestra ovalis, 300.  
   rotunda, *ib.*  
 Fimbriæ, Fallopiæ, 400.  
 Fissure of Bichât, 245.  
   Sylvius, 242. 257.  
 Flocculus, 255.  
 Fœtal circulation, 436.  
 Follicles of Lieberkuhn, 345.  
 Foramen cœcum, 307.  
   commune anterius, 252.  
     posterius, *ib.*  
   of Monro, 246. 250.  
   of Soemmering, 287.  
   of Winslow, 339.  
   ovale, 436. 442.  
   saphenum, 13.  
 Foramina Thebesii, 121.  
 Fornix, 249.  
 Fossa innominata, 296.  
   navicularis urethræ, 383.  
     vaginæ, 396.  
   ovalis, 122.  
   scaphoides, 296.  
 Fourchette, 396.  
 Fræna epiglottidis, 306.  
 Frænum linguæ, *ib.*  
   præputii, 389.  
 Gall-bladder, 355.  
 Ganglia, cervical, 202. 424.  
   lumbar, 430.  
   sacral, *ib.*  
   semi-lunar, 367.  
   thoracic, 136. 428.  
 Ganglion of Andersch, 197.  
   azygos, 431.  
   cardiac, 137. 426.  
   carotid, 423.  
   Cassarian, 217.  
   ciliary, 214. 418.  
   lenticular, 214. 418.  
   Meckel's, 222. 420.  
   naso-palatine, 223. 419.  
   of Ribes, 221. 418.  
   otic, 222. 422.  
   spheno-palatine, 222. 420.  
   submaxillary, 223. 422.  
   thyroid, 425.  
   vertebral, *ib.*  
 Gubernat's ligament, 323.  
 Gland, epiglottic, 318.  
   lachrymal, 293.  
   parotid, 164.  
   pineal, 252.  
   pituitary, 257.  
   prostate, 383.  
   thymus, 439.  
   thyroid, 320.  
 Glands, arytoid, 318.  
   Brunner's, 345.  
   Cowper's, 383. 412.  
   inguinal, 12.  
   lymphatic, 5.  
   mammary, 478.  
   Meibomian, 292.  
   Pacchionian, 231.  
   Peyer's, 345.  
   salivary, 479.  
   solitary, 345.  
   sublingual, 479.  
   submaxillary, *ib.*  
 Glandulæ odoriferæ, 389.  
   Pacchioni, 231.  
   Tysoni, 389.  
 Glans clitoridis, 397.  
   penis, 389.  
 Glisson's capsule, 355. 357.  
 Globus major epididymis, 392.  
   minor epididymis, *ib.*  
 Glottis, 317.  
 Gomphosis, 446.  
 Gubernaculum testis, 445.  
 Guthrie's muscle, 410.  
 Hair, 311.  
 Harmonia, 446.  
 Heart, 119.  
 Helix, 296.  
 Hepatic ducts, 360.  
 Hernia, 329.  
   encysted, 334.  
   femoral, 26.  
   inguinal, 329.  
   umbilical, *ib.*  
   ventral, *ib.*  
 Hilus lienis, 365.  
 Hippocampus major, 248.  
   minor, 247.  
 Humours of the eye, 288.  
 Hyaloid membrane, 289.  
 Hymen, 397.  
 Ilio-colic valve, 343.  
 Ileum, 342.  
 Incus, 298.  
 Infundibula, 371.  
 Infundibulum, 257.  
 Integument, 2.  
 Inter-articular cartilage, clavicle, 459.  
   jaw, 452.  
   wrist, 462.  
 Intestinal canal, 341.  
 Iris, 285.  
 Iter ad infundibulum, 252.  
   a tertio ad quartum ventriculum, *ib.*  
 Jacob's membrane, 286.  
 Jejunum, 342.  
 Joint, ankle, 473.  
   elbow, 461.  
   hip, 467.  
   lower jaw, 452.  
   knee, 468.  
   shoulder, 460.  
   wrist, 463.  
 Kidneys, 370.  
 Labia majora, 396.  
   minora, *ib.*

- Labyrinth, 303.  
 Lachrymal ducts, 294.  
     gland, 293.  
     puncta, 294.  
     sac, 295.  
 Lacteals, 349.  
 Lacunæ, 383.  
 Lamina cribrosa, 282.  
     spiralis, 305.  
 Larynx, 312.  
 Lenticular ganglion, 214. 418.  
 LIGAMENTS, 6. 446.  
     acromio-clavicular superior, 459.  
         inferior, *ib.*  
     alar, 471.  
     ankle, of the, 473.  
     annular ankle, anterior, 46.  
         radius, 462.  
         wrist, anterior, 94.  
             posterior, *ib.*  
     arcuatum externum, 372.  
         internum, *ib.*  
     atlo-axoid anterior, 451.  
         posterior, *ib.*  
     breve plantæ, 475.  
     calcaneo-astragaloid, 475.  
         cuboid, long, 475.  
             short, *ib.*  
         scaphoid, 475.  
     capsular of the hip, 467.  
         jaw, 452.  
         rib, 454.  
         shoulder, 460.  
         thumb, 465.  
     carpus dorsal, 464.  
         palmar, *ib.*  
     common anterior, 549.  
         posterior, *ib.*  
     conoid, 459.  
     coracoid, 460.  
     coraco-acromial, *ib.*  
         clavicular, 459.  
         humeral, 460.  
     coronary, 462.  
         of the knee, 470.  
     costo-clavicular, 458.  
         coracoid, 159.  
         sternal anterior, 454.  
             posterior, *ib.*  
         transverse anterior, *ib.*  
             middle, *ib.*  
             posterior, *ib.*  
         vertebral anterior, 453.  
     cotyloid, 468.  
     crucial, 470.  
     cruciform, 452.  
     deltoid, 473.  
     dorsal of the carpus, 464.  
         tarsus, 474.  
     elbow, of the, 461.  
     glenoid, 460.  
     hip-joint, of the, 467.  
     ilio-femoral, 467.  
     inter-articular of the ribs, 454.  
     inter-clavicular, 458.  
         osseous, astragalo-calca-  
         neoid, 475.  
         peronco-tibial, 473.  
         peronco-tibial inferior,  
         *ib.*
- LIGAMENTS, inter-osseous, radio-ulnar,  
     462.  
     inter-spinous, 450.  
     inter-transverse, *ib.*  
     inter-vertebral, 549.  
     knee, of the, 468.  
     lateral of the ankle, 473.  
         elbow, 461.  
         jaw, 452.  
         knee, 469.  
         phalanges, foot, 477.  
         phalanges, hand, 466.  
         wrist, 463.  
     longum plantæ, 475.  
     lumbo-iliac, 455.  
         sacral, *ib.*  
     metacarpus dorsal, 465.  
         palmar, *ib.*  
     metatarsus phalangeal, 476.  
     mucosum, 471.  
     oblique, 462.  
     obturator, 458.  
     occipito-atloid anterior, 450.  
         posterior, *ib.*  
         axoid anterior, 451.  
         posterior, *ib.*  
     odontoid, 451.  
     of the liver, 354.  
     orbicular, 462.  
     palmar of the carpus, 464.  
     patella, 469.  
     peroneo-tibial anterior superior,  
         472.  
         posterior superior,  
         *ib.*  
         anterior inferior,  
         473.  
         posterior inferior,  
         *ib.*  
     phalanges, of the foot, 477.  
         hand, 466.  
     plantar, long, 475.  
         short, *ib.*  
     posticum Winslowii, 469.  
     pterygo-maxillary, 154.  
     pubic anterior, 457.  
         posterior, *ib.*  
         superior, *ib.*  
     rhomboid, 458.  
     rotundum, hepatis, 354.  
     sacro-coccygean anterior, 457.  
         posterior, *ib.*  
     sacro-iliac anterior, 456.  
         oblique, *ib.*  
         posterior, *ib.*  
         ischiatric anterior, 456.  
         posterior, *ib.*  
     stellate, 453.  
     sterno-clavicular anterior, 458.  
         posterior, *ib.*  
     stylo-maxillary, 159.  
     sub-flava, 549.  
     sub-pubic, 457.  
     supra-spinous, 450.  
     suspensorium hepatis, 354.  
         penis, 389.  
     tarsal dorsal, 474.  
         plantar, *ib.*  
     tarso-metatarsal, 476.  
     teres, 468.

- LIGAMENTS**, transverse, of the acetabulum, 468.  
 of the ankle, 473.  
 of the atlas, 451.  
 of the metacarpus, 466.  
 of the metatarsus, 476.  
 of the scapula, 460.  
 of the semilunar cartilages, 470.  
 trapezoid, 459.  
 wrist, of the, 463.
- Limbus luteus**, 287.
- Linea alba**, 322.
- Lineæ transversæ**, *ib.*  
 semi-lunares, *ib.*
- Linguetta laminosa**, 255.
- Liquor Cotunnii**, 304.  
 Morgagni, 289.  
 of Scarpa, 305.
- Lithotomy**, 412.
- Liver**, 352.
- Lobules of the liver**, 356.
- Lobuli testis**, 392.
- Lobulus auris**, 286.  
 caudatus, 353.  
 pneumo-gastricus, 255.  
 quadratus, 353.  
 Spigelii, *ib.*
- Locus niger**, 243.  
 perforatus, 258.
- Lungs**, 115.
- Lurula**, 311.
- Lymphatic vessels**, 5.
- Lyra**, 250.
- Malleus**, 298.
- Mastoid cells**, 300.
- Mammæ**, 478.
- Mammary gland**, *ib.*
- Meatus auditorius externus**, 297.  
 urinarius, female, 397.  
 male, 389.
- Meatuses of the nares**, 278.
- Meckel's ganglion**, 222. 420.
- Mediastinum anterior**, 117.  
 middle, 118.  
 posterior, 132.  
 testis, 391.
- Medulla oblongata**, 258.
- Meibomian glands**, 292.
- Membrana dentata**, 269.  
 pigmenti, 284.  
 pupillaris, 439.  
 sacciformis, 463.  
 tympani, 297.
- Membrane**, choroid, 283.  
 hyaloid, 289.  
 Jacob's, 286.
- Membranous part of the urethra**, 382.
- Mesenteric glands**, 349.
- Mesentery**, 340.
- Meso-cola**, *ib.*
- Meso-rectum**, *ib.*
- Mitral valves**, 127.
- Modiolus**, 305.
- Mons Veneris**, 396.
- Motor tract**, 265.
- Mucous membrane**, structure, 343.
- MUSCLES**, 4.  
 abductor minimi digiti, 110.
- MUSCLES**, abductor minimi pedis, 61.  
 indicis, 110.  
 pollicis, 109.  
 pedis, 61.
- accelerator urinæ**, 406.
- accessorius**, 61.
- adductor brevis**, 18.  
 minimi digiti, 110.  
 longus, 17.  
 magnus, 18.  
 pollicis, 109.  
 pedis, 62.
- anconeus**, 106.
- anti-tragicus**, 296.
- arytenoideus**, 315.
- aryteno-epiglottideus**, inferior, 316.  
 superior, *ib.*
- attollens aurem**, 153.
- atrahens aurem**, *ib.*
- azygos uvulæ**, 227.
- biceps flexor eruris**, 38.  
 cubiti, 81.
- biventer cervicis**, 142.
- brachialis anticus**, 81.
- buccinator**, 154.
- cervicalis ascendens**, 141.
- circumflexus palati**, 227.
- coccygeus**, 431.
- complexus**, 141.
- compressor nasi**, 151.  
 urethræ, 410.  
 venæ dorsalis penis, 409.
- constrictor inferior**, 224.  
 isthmi faucium, 228.  
 medius, 224.  
 superior, 225.  
 vagina, 415.
- coraco-brachialis**, 81.
- corrugator supercilii**, 150.
- cremaster**, 326.
- crico-arytænoideus** lateralis, 315.  
 posticus, *ib.*  
 thyroideus, 239.
- crureus**, 16.
- deltoid**, 76.
- depressor anguli oris**, 152.  
 labii inferioris, *ib.*  
 labii superioris alæque nasi, *ib.*
- detrusor urinæ**, 380.
- diaphragm**, 372.
- digastricus**, 161.
- erector clitoridis**, 415.  
 penis, 406.  
 spinæ, 140.
- extensor carpi radialis brevior**, 105.  
 carpi radialis longior, *ib.*  
 carpi ulnaris, 106.  
 digiti minimi, *ib.*  
 digitorum brevis, 19.  
 digitorum communis, 105.  
 digitorum longus, 46.

- MUSCLES, extensor indicis, 107.  
 ossis metacarpi pollicis, *ib.*  
 primi internodii pollicis, *ib.*  
 pollicis proprius, 47.  
 secundi internodii pollicis, *ib.*  
 flexor accessorius, 61.  
 brevis digiti minimi, 110.  
 brevis digiti minimi pedis, 62.  
 carpi radialis, 95.  
 ulnaris, *ib.*  
 digitorum brevis, 61.  
 profundus, 95.  
 sublimis, *ib.*  
 longus digitorum pedis, 56.  
 longus pollicis pedis, *ib.*  
 ossis metacarpi dig. min., 110.  
 ossis metacarpi pollicis, 109.  
 pollicis brevis, *ib.*  
 longus, 96.  
 gastrocnemius, 55.  
 gemellus inferior, 34.  
 superior, 33.  
 genio-hyo-glossus, 162.  
 hyoideus, *ib.*  
 gluteus maximus, 32.  
 medius, *ib.*  
 minimus, *ib.*  
 gracilis, 19.  
 helicis major, 296.  
 minor, *ib.*  
 hyo-glossus, 163.  
 iliacus, 17. 374.  
 indicator, 107.  
 infra-spinatus, 84.  
 inter-costal external, 113.  
 internal, *ib.*  
 inter-ossei manûs, 110.  
 pedis dorsales, 50.  
 plantares, 64.  
 inter-spinales, 143.  
 inter-transversales, *ib.*  
 latissimus dorsi, 82.  
 laxator tympani major, 299.  
 minor, *ib.*  
 levator anguli oris, 152.  
 scapulæ, 83.  
 ani, 385.  
 glandulæ thyroidæ, 320.  
 labii inferioris, 152.  
 superioris, *ib.*  
 superioris alæque nasi, *ib.*  
 palati, 227.  
 palpebræ, 208.  
 levatores costarum, 143.  
 lingualis, 163.  
 longissimus dorsi, 141.  
 longus colli, 229.  
 lumbricales manûs, 110.  
 pedis, 61.  
 masseter, 153.  
 multifidus spinæ, 143.
- MUSCLES, mylo-hyoideus, 162.  
 obliquus abdominis externus, 323.  
 abdominis internus, 325.  
 capitis inferior, 142.  
 superior, 143  
 oculi inferior, 209.  
 superior, *ib.*  
 obturator externus, 18.  
 internus, 33.  
 occipito-frontalis, 149.  
 omo-hyoideus, 161.  
 opponens digiti minimi, 110.  
 pellicis, 109.  
 orbicularis oris, 151.  
 palpebrarum, 150.  
 palato-glossus, 163. 228.  
 pharyngeus, 225. 228.  
 palmaris brevis, 110.  
 longus, 95.  
 pectineus, 17.  
 pectoralis major, 73.  
 minor, 75.  
 peroneus brevis, 52.  
 longus, *ib.*  
 tertius, 47.  
 plantaris, 55.  
 platysma myoides, 158.  
 popliteus, 56.  
 pronator quadratus, 96.  
 radii teres, 94.  
 psoas magnus, 17. 373.  
 parvus, 373.  
 pterygoideus externus, 154.  
 internus, 155.  
 pyramidalis abdominis, 328.  
 nasi, 151.  
 pyriformis, 33.  
 quadratus femoris, 34.  
 lumborum, 374.  
 rectus abdominis, 328.  
 capitis anticus major, 228.  
 minor, *ib.*  
 lateralis, 142.  
 posticus major, *ib.*  
 minor, *ib.*  
 femoris, 15.  
 oculi externus, 209.  
 inferior, *ib.*  
 internus, *ib.*  
 superior, *ib.*  
 retrahens aurem, 153.  
 rhomboideus major, 83.  
 minor, *ib.*  
 risorius Santorini, 153.  
 sacro-lumbalis, 141.  
 sartorius, 15.  
 scalenus anticus, 229.  
 posticus, *ib.*  
 semi-spinalis colli, 142.  
 dorsi, *ib.*  
 semi-membranosus, 39.  
 semi-tendinosus, *ib.*  
 serratus magnus, 75.  
 posticus inferior, 140.  
 superior, *ib.*  
 soleus, 55.  
 sphincter ani externus, 406.  
 internus, *ib.*  
 vesicæ, 380.



MUSCLES, spinalis dorsii, 141.  
 splenius capitis, 140.  
   colli, *ib.*  
 stapedius, 299.  
 sterno-cleido-mastoideus, 159.  
   hyoidcus, 160.  
   thyroideus, 161.  
 stylo-glossus, 163.  
   hyoidcus, 162.  
   pharyngeus, 225.  
 subclavius, 75.  
 subcrureus, 16.  
 subscapularis, 76.  
 supinator radii brevis, 107.  
   longus, 105.  
 supra-spinales, 143.  
 supra-spinatus, 84.  
 temporalis, 154.  
 tensor palati, 227.  
   tarsi, 151.  
   tympani, 299.  
   vaginæ femoris, 15.  
 teres major, 84.  
   minor, *ib.*  
 thyro-arytenoideus, 315.  
   epiglottideus, 316.  
   hyoideus, 161.  
 tibialis anticus, 46.  
   posticus, 57.  
 trachelo-mastoideus, 141.  
 tragicus, 296.  
 transversalis abdominis, 327.  
   colli, 141.  
 transversus auriculæ, 297.  
   pedis, 62.  
   perinci, 406.  
 trapezius, 82.  
 triangularis sterni, 114.  
 triceps extensor cruris, 16.  
   cubiti, 84.  
 vastus externus, 16.  
   internus, *ib.*  
 zygomaticus major, 152.  
   minor, *ib.*

Musculi pectinati, 122.

Nails, 311.

Nasal duct, 295.  
 fossæ, 277.

NERVES, 5

abduccentes, 214. 266.  
 accessorius, 201. 267.  
 acromiales, 205.  
 auditory, 264. 306.  
 auricularis anterior, 221.  
   magnus, 170. 205.  
   posterior, 166.  
 buceal, 219.  
 cardiac, 426.  
 cardiacus inferior, 204.  
   magnus, *ib.* 426.  
 cardiacus medius, *ib. ib.*  
   superior, 203. *ib.*  
 cervical, 204. 273.  
 cervico-facial, 167.  
 chorda tympani, 166. 223. 421.  
 ciliary, 418.  
 circumflex, 92.  
 claviculares, 205.  
 communicans poplitei, 44.

NERVES, communicans peronei, 44.  
 noni, 265.

cruralis, 25.  
 cutaneus externus brachialis, 78.  
   91.  
     externus femoralis, 12.  
     24. 375.  
   internus brachialis, 77.  
     92.  
     posterior femoris, 37.  
     spiralis, 78.  
 dental anterior, 218.  
   inferior, 220.  
   posterior, 218.  
 descendens noni, 202.  
 digastric, 166.  
 dorsales, 273.  
 eighth pair, 196. 267.  
 facial, 165. 267.  
 femoral, 25.  
 fifth pair, 216. 267.  
 first pair, 263.  
 fourth pair, 213. 266.  
 frontal, 212.  
 genito-crural, 376.  
 glutæi inferiores, 37.  
 glosso-pharyngeal, 197. 267.  
 gluteal, 37. 387.  
 gustatory, 220.  
 hypo-glossal, 201. 266.  
 ilio-scrotal, 375.  
 inferior maxillary, 218.  
 infra-trochlear, 213.  
 inguino-cutaneous, 375.  
 intercostal, 137.  
 intercosto-humeral, 77.  
 inter-osseus anticus, 101.  
   posticus, 103.  
 isehiaticus major, 38. 40. 388.  
   minor, 37. 388.  
 lachrymal, 212.  
 laryngeal inferior, 200.  
   superior, 199.  
 lingual, 201. 266.  
 lumbales, 273.  
 lumbo-sacral, 376.  
 masseteric, 219.  
 maxillaris inferior, 218.  
   superior, 217.  
 median, 92. 101.  
 molles, 203.  
 motor oculi, 213. 266.  
 museulo-cutaneus, arm, 91.  
   leg, 63. 375.  
 museulo-spiral, 92. 103.  
 mylo-hyoid, 220.  
 nasal, 213.  
 obturator, 26. 376.  
 occipitalis minor, 170. 205.  
 olfactory, 263.  
 ophthalmic, 211.  
 optic, 263.  
 orbital, 217.  
 palatine posterior, 222. 420.  
   anterior, 223. 420.  
 palmaris cutaneus, 102.  
 patheticus, 213. 266.  
 perforans Casserii, 91.  
 peroneal, 44. 53.  
 pharyngeal, 199.

- NERVES, phrenic, 205.  
   plantar external, 64.  
     internal, *ib.*  
   pneumo-gastric, 135. 198. 267.  
   popliteal, 44.  
   portio dura, 165.  
     mollis, 264. 306.  
   pterygoid, 219.  
   pudic internal, 38. 388. 409.  
   radial, 103.  
   recurrent, 200.  
   respiratory external, 91.  
   saphenus externus, 52. 54.  
     major, 25. 45.  
     minor, *ib.*  
   second pair, 263.  
   sixth pair, 214.  
   spinal accessory, 201. 267.  
   splanchnicus major, 137. 429.  
     minor, *ib. ib.*  
   stylo-hyoid, 166.  
   subscapular, 91.  
   superficialis colli, 169. 205.  
     cordis, 203. 426.  
   superior maxillary, 217.  
   supra-orbital, 212.  
     scapular, 91.  
     trochlear, 212.  
   sympatheticus major, 202. 417.  
   temporales profundi, 219.  
   temporo-facial, 167.  
     malar, 217. :  
   third pair, 213. 266.  
   thoracic short, 91.  
     long, *ib.*  
   tibialis anticus, 49. 53.  
     posticus, 59.  
   trifacial, 216. 267.  
   trigeminus, *ib. ib.*  
   trochlear, 213. 266.  
   tympanic, 198.  
   ulnar, 92. 102.  
   vagus, 135. 198. 267.  
   Vidian, 223. 420.  
  
 Nipple, 478.  
 Nose, 275.  
 Nymphæ, 396.  
  
 Œsophagus, 341.  
 Omentum, great, 339.  
   lesser, 338.  
   splenic, 340.  
 Omphalo-mesenteric vessels, 443.  
 Optic commissure, 263.  
   thalami, 246.  
 Orbiculare os, 293.  
 Orbit, 206.  
 Ossicula auditûs, 298.  
 Ossification, 432.  
 Ostium abdominale, 400.  
   uterinum, *ib.*  
 Ovaries, 400.  
 Ovula Graafiana, 401.  
 Ovula of Naboth, 399.  
  
 Palpebræ, 291.  
 Pancreas, 366.  
 Papillæ, 306.  
   calyciformes, *ib.*  
   circumvallatæ, *ib.*  
  
 Papillæ, conicæ, 307.  
   filiformes, *ib.*  
   fungiformes, *ib.*  
   of the skin, 309.  
 Parotid gland, 164.  
 Penis, 388.  
 Pericardium, 118.  
 Perineum, 402.  
 Peritoneum, 326.  
 Perspiratory ducts, 312.  
 Pes accessorius, 248.  
   anserinus, 165.  
   hippocampi, 248.  
 Peyer's glands, 345.  
 Pharynx, 224.  
 Pores, 312.  
 Pia mater, 237.  
 Pigmentum nigrum, 234.  
 Pineal gland, 252.  
 Pinna, 295.  
 Pituitary gland, 257.  
 Pleura costalis, 116.  
   pulmonalis, *ib.*  
 Plexus, aortic, 430.  
   axillary, 90.  
   cardiac, 137. 427.  
   carotid, 203. 423.  
   cervical anterior, 204.  
     posterior, 206.  
   choroid, 246.  
   cœliac, 429.  
   coronary anterior, 137. 428.  
     posterior, 138. 428.  
   hepatic, 355.  
   hypogastric, 367. 430.  
   lumbar, 375.  
   mesenteric inferior, 350.  
     superior, 349.  
   œsophageal, 136.  
   pharyngeal, 199.  
   pulmonary anterior, 136.  
     posterior, *ib.*  
  
   renal, 429.  
   sacral, 337.  
   solar, 429.  
   spermatic, 394.  
   splenic, 352.  
   submaxillary, 169.  
   vertebral, 426.  
 Plica semi-lunaris, 293.  
 Plicæ longitudinal, 343.  
 Pomum Adami, 313.  
 Pons Tarmi, 238.  
   Varolii, *ib.*  
 Portio dura, 165. 267.  
   mollis, 264.  
 Porus opticus, 282.  
 Poupart's ligament, 323.  
 Prepuce, 389.  
 Processus è cerebello ad testes, 256.  
   vermiformis inferior, 255.  
     superior, *ib.*  
  
 Promontory, 301.  
 Prostate gland, 383.  
 Prostatic part of the urethra, 382.  
 Pulmonary artery, 130.  
   plexuses, 136.  
   sinuses, 125.  
   veins, 131.  
 Puncta lachrymalia, 294.

- Pupil, 285.  
 Pylorus, 341.  
 Pyramid, 301.  
 Raphé corporis callosi, 245.  
     perinei, 413.  
 Receptaculum chyli, 134.  
 Rectum, 343.  
 Respiratory nerves, 266.  
     tract, 259.  
 Renal capsules, 370.  
 Rete mucosum, 2. 310.  
     testis, 392.  
 Retina, 286.  
 Uvula glottidis, 317.  
 Ring, external abdominal, 323.  
     femoral, 29.  
     internal abdominal, 330.  
 Rugæ, 343.  
 Sacculus laryngis, 317.  
     proprius, 304.  
 Sphenous opening, 13.  
     vein, internal, 12.  
     external, 54.  
 Scala tympani, 305.  
     vestibuli, *ib.*  
 Schindylesis, 416.  
 Schneiderian membrane, 278.  
 Sclerotic coat, 281.  
 Scrotum, 390.  
 Sebaceous follicles, 312.  
 Semicircular canals, 303.  
 Semilunar cartilages, 470.  
     valves, 125. 127.  
 Septum auricularum, 122.  
     lucidum, 249.  
     pectiniforme, 389.  
     scroti, 390.  
     ventriculorum, 126.  
 Sheath of the rectus, 328.  
 Sigmoid valves, 125. 127.  
 Sinus aortic, 127.  
     basilar, 235.  
     cavernous, 234.  
     circular, 235.  
     fourth, 234.  
     lateral, *ib.*  
     longitudinal inferior, 234.  
         superior, 233.  
     occipital anterior, 235.  
         posterior, 234.  
     petrosal inferior, 235.  
         superior, *ib.*  
     pocularis, 382.  
     pulmonary, 125.  
     rectus or straight, 234.  
     transverse, 235.  
 Sinus, 303.  
 Sinus parotidis, 165.  
 Soft palate, 226.  
 Sphenoidal canal, 330.  
     cord, 394.  
 Sphenopalatine ganglion, 222. 420.  
 Sphenoidal cord, 268.  
     nerves, 272.  
     veins, 273.  
 Sphenoid, 265.  
 Spongy part of the urethra, 383.  
 Sphincter, 298.  
 Stenon's duct, 165.  
 Stomach, 341.  
 Sub-arachnoidean fluid, 236. 269.  
     space, 269.  
 Sublingual gland, 479.  
 Submaxillary gland, *ib.*  
 Substantia perforata, 257.  
 Sulcus longitudinalis hepatis, 353.  
     transversus, *ib.*  
 Supercilia, 291.  
 Superficial fascia, 3.  
 Supra-renal capsules, 370. 444.  
 Suspensory ligament of the liver, 354.  
     penis, 389.  
 Sympathetic nerve, 202. 417.  
 Synarthrosis, 446.  
 Tenia semicircularis, 246.  
 Tapetum, 284.  
 Tarini, 246.  
 Tarsal cartilages, 291.  
 Tendo Achillis, 55.  
 Tendon, 4.  
 Tentorium cerebelli, 232.  
 Testicles, 390.  
     descent, 445.  
 Thalami optici, 246. 251.  
 Thacca vertebralis, 268.  
 Thoracic duct, 134.  
 Thorax, 113.  
 Thymus gland, 439.  
 Thyro-hyoid membrane, 314.  
 Thyroid cartilage, 313.  
     gland, 320.  
 Tongue, 306.  
 Tonsils, 227.  
 Torcular Herophili, 234.  
 Trachea, 131. 319.  
 Tractus motorius, 265.  
     respiratorius, 259.  
 Tragus, 296.  
 Tricuspid valves, 123.  
 Trigone vesicale, 381.  
 Tuber cinereum, 257.  
 Tubercula quadrigemina, 252.  
 Tuberculum Loweri, 122.  
 Tubuli seminiferi, 392.  
     uriniferi, 371.  
 Tunica albuginea oculi, 281.  
     testis, 391.  
     crythroides, 391.  
     nervosa, 344.  
     vaginalis, 391.  
     vasculosa testis, 392.  
 Tympanum, 297.  
 Tyson's glands, 389.  
 Urachus, 379. 444.  
 Ureters, 371. 379.  
 Urethra, female, 396.  
     male, 382.  
 Uterus, 398.  
 Utriculus communis, 304.  
 Uvea, 285.  
 Uvula palati, 226.  
     vesicæ, 381.  
 Vagina, 397.  
 Valve, arachnoid, 253.  
     coronary, 122.

- Valve, Eustachian, 122.  
 ilio-colic, 343.  
 of Vieussens, 253.  
 mitral, 127.  
 of the rectum, 343.  
 semi-lunar, 125. 127.  
 sigmoid, *ib.*  
 tricuspid, 123.
- Valvulæ conniventes, 343.
- Vasa efferentia, 392.  
 lactea, 349.  
 lymphatica, 5.  
 pampiniformia, 394.  
 recta, 392.
- Vas deferens, 384. 394.
- Veins, 4.  
 azygos, 133.  
   minor, 134.  
 basilic, 78.  
 cava inferior, 369.  
   superior, 131.  
 cephalic, 79.  
 coronary, 121.  
 corporis striati, 246.  
 dorsalis penis, 390. 409.  
 dorsi-spinales, 273.  
 femoral, 24.  
 Galeni, 250.  
 gastric, 352.  
 hepatic, 355. 362.  
 innominatæ, 131.  
 intercostal superior, 134.  
 jugular anterior, 190.  
   external, 168.  
   internal, 189.  
 median, 79.  
   basilic, *ib.*  
   cephalic, *ib.*  
 medullæ-spinal, 274.  
 meningo-rachidian, 273.  
 mesenteric inferior, 350.
- Veins, mesenteric superior, 349.  
 ophthalmic, 216.  
 portæ, 349. 358.  
 profunda femoris, 24.  
 pulmonary, 131.  
 radial, 79.  
 renal, 370.  
 sacra media, 369.  
 salvatella, 78.  
 saphena interna, 12.  
   externa, 54.  
 spermatic, 370.  
 splenic, 352.  
 ulnar anterior, 78.  
   posterior, *ib.*
- Velum interpositum, 250.  
 pendulum palati, 226.
- Venæ vorticosæ, 234.
- Ventricle of Arantius, 254.
- Ventricles of the brain,  
 fifth, 249.  
 fourth, 252.  
 lateral, 245.  
 third, 251.  
 of the heart, 123. 126.  
   larynx, 317.
- Vermiform processes, 255.
- Veru-montanum, 382.
- Vesiculæ seminales, 384.
- Vestibule, 303.
- Vestibulum vaginæ, 297.
- Vibrissæ, 275.
- Villi, 344.
- Vitreous humour, 289.
- Vulva, 396.
- Wharton's duct, 479.
- Wilson's muscles, 410.
- Zonula ciliaris, 287.

THE END.



# NEW WORKS

IN MISCELLANEOUS AND GENERAL LITERATURE,

PUBLISHED BY

MESSRS. LONGMAN, BROWN, GREEN, AND LONGMANS,

PATERNOSTER ROW, LONDON.

## CLASSIFIED INDEX.

### AGRICULTURE & RURAL AFFAIRS.

	Pages
Bayldon on Valuing Rents, etc.	6
Crocker's Land Surveying	9
Johnson's Farmer's Encyclopædia	16
Loudon's Encyclopædia of Agriculture	19
" Self-Instruction for Farmers, etc.	18
" (Mrs.) Lady's Country Companion	18
Low's Elements of Agriculture	19
" On Landed Property	19
" On the Domesticated Animals	19
Thomson on Fattening Cattle, etc.	30

### ARTS, MANUFACTURES, AND ARCHITECTURE.

Ball on the Manufacture of Tea	5
Bourne's Catechism of the Steam Engine	7
Brande's Dictionary of Science, etc.	7
Budge's Miner's Guide	7
Cresy's Encycl. of Civil Engineering	9
D'Agincourt's History of Art	24
Dresden Gallery	9
Eastlake on Oil Painting	10
Evans's Sugar Planter's Manual	10
Fergusson on Beauty in the Arts	11
Gwilt's Encyclopædia of Architecture	12
Havdon's Lectures on Palating & Design	12
Holland's Manufactures in Metal	17
Humphreys' Illuminated Books	15
Jameson's Sacred and Legendary Art	15
Loudon's Rural Architecture	19
Moseley's Engineering and Architecture	23
Porter's Manufacture of Silk	17
" Porcelain & Glass	17
Scoffern on Sugar Manufacture	27
Steam Engine (The), by the Artisan Club	5
Twining on Painting	31
Ure's Dictionary of Arts, etc.	31

### BIOGRAPHY.

Bell's Lives of the British Poets	17
Collins's Life of Collins	8
Dunham's Early Writers of Britain	17
" Lives of the British Dramatists	17
Forster's Statesmen of the Commonwealth	17
Foss's Judges of England	11
Gielg's British Military Commanders	17
Grant (Mrs.) Memoir and Correspondence	11
Head's Memoirs of Cardinal Pacca	13
Humphreys's Black Prince	14
James's Eminent Foreign Statesmen	17
Kindersley's De Bayard	16
Lealie's Life of Bonaparte	18
Maunder's Biographical Treasury	22
Roscoe's Lives of Eminent British Lawyers	17
Russell's Bedford Correspondence	6
Shelley's Literary Men of Italy, etc.	17
" Eminent French Writers	17
Southey's Lives of the British Admirals	17
" Life of Wesley	29

	Pages
Southey's Life and Correspondence	29
Stephen's Ecclesiastical Biography	29
Taylor's Loyola	30
Townsend's Twelve eminent Judges	31
Waterton's Autobiography and Essays	32

### BOOKS OF GENERAL UTILITY.

Acton's (Eliza) Cookery Book	5
Black's Treatise on Brewing	6
Cabinet Lawyer (The)	7
Donovan's Domestic Economy	17
Foster's Hand book of Literature	11
Hints on Etiquette	13
Hudson's Executor's Guide	14
" On Making Wills	14
Loudon's Self Instruction	18
" (Mrs.) Amateur Gardener	18
Maunder's Treasury of Knowledge	21
" Scientific and Literary Treasury	21
" Treasury of History	21
" Biographical Treasury	22
" Natural History	21
Parkes's Domestic Duties	24
Pocket and the Stud	12
Pycroft's Course of English Reading	25
" Collegio's Guide	25
Reader's Time Tables	26
Reece's Medical Guide	26
Rich's Companion to the Latin Dictionary	26
Riddle's Latin Dictionaries and Lexicon	26
Robinson's Art of Curing, Pickling, etc.	26
" Art of Making British Wines,	26
Rowton's Debater	27
Short Whist	27
Stod (The) for Practical Purposes	12
Thomson's Management of Sick Room	30
" Interest Tables	30
Webster's Encycl. of Domestic Economy	32

### BOTANY AND GARDENING.

Ball on the Cultivation of Tea	5
Callcott's Scripture Herbal	7
Conversations on Botany	8
Evans's Sugar Planter's Manual	10
Henslow's Botany	17
Hoare On the Grape Vine on Open Walls	13
" On the Roots of Vines	13
Hooker's British Flora	13
" Guide to Kew Gardens	13
Lindley's Theory of Horticulture	18
" Introduction to Botany	18
" Synopsis of British Flora	18
Loudon's Hortus Britannicus	19
" Hortus Lignosus Londinensis	19
" Encyclopædia of Trees & Shrubs	19
" Gardening	19
" Encyclopædia of Plants	19
" Self-Instruction for Gardeners	18
" (Mr.) Amateur Gardener	18
Rivers's Rose Amateur's Guide	26
Rogers's Vegetable Cultivator	26
Schleiden's Botany, by Lankester	27

	Pages		Pages
<b>CHRONOLOGY.</b>			
Allen on the Rise of the Royal Prerogative, etc.	5	Nicolas's Chronology of History	17
Blair's Chronological Tables	6	Passages from Modern History	23
Bunsen's Ancient Egypt	7	Rauke's History of the Reformation	26
Nicolas's Chronology of History	17	Rich's Companion to the Latin Dictionary	26
<b>COMMERCE AND MERCANTILE AFFAIRS.</b>		Riddle's Latin Dictionaries	26
Banfield and Weld's Statistics	5	Rogers's Essays from the Edinburgh Rev.	27
Gilbart's Treatise on Banking	11	Rome, History of	17
Gray's Tables of Life Contingencies	12	Russell's Bedford Correspondence	6
Lorimer's Letters to a Master Mariner	18	Scott's History of Scotland	17
M'Culloch's Dictionary of Commerce	20	Smith's (S.) Lectures on Moral Philosophy	23
Reader's Time Tables	26	Southey's Doctor, etc.	29
Steel's Shipmaster's Assistant	29	Stebbing's History of the Christian Church	17
Thomson's Tables of Interest	30	"    Church History	17
Walford's Customs' Laws	31	Stephen's Essays	29
<b>GEOGRAPHY AND ATLASES.</b>		Switzerland, History of	17
Butler's Ancient and Modern Geography	7	Sydney Smith's Works	23
"    Atlas of General Geography	9	Taylor's Loyola	30
De Strzelecki's New South Wales	7	Thiriwall's History of Greece	30
Erman's Travels through Siberia	10	Tooke's Histories of Prices	31
Forster's Historical Geography of Arabia	11	Townsend's State Trials	31
Hall's Large Library Atlas	12	Twining's Philosophy of Painting	31
"    Railway Map of England	12	Zumpt's Latin Grammar	32
Johnston's General Gazetteer	16	<b>JUVENILE BOOKS.</b>	
M'Culloch's Geographical Dictionary	20	Amy Herbert	27
Mitchell's Australian Expedition	22	Earl's Daughter (The)	27
Murray's Encyclopædia of Geography	23	Gertrude	27
<b>HISTORY AND CRITICISM.</b>		Gower's Scientific Phenomena	11
Bell's History of Russia	17	Howitt's Boy's Country Book	14
Blair's Chron. and Historical Tables	6	"    Children's Year	13
Bloomfield's Edition of Thucydides	6	Laneton Parsonage	27
Bunsen's Ancient Egypt	7	Mrs. Marcet's Conversations	20, 21
Coad's Memorandum	8	Margaret Percival	27
Conyheare and Howson's St. Paul	8	Marryat's Masterman Ready	21
Cooley's Maritime and Inland Discovery	17	"    Privateer's-Mau	21
Crowe's History of France	17	"    Settlers in Canada	21
De Sismouidi's Fall of the Roman Empire	17	"    Mission; or, Scenes in Africa	21
"    Italian Republics	17	Osborne's Oceanus	24
Dunham's History of Spain and Portugal	17	Passages from Modern History	23
"    Europe in the Middle Ages	17	Pycroft's Course of English Reading	25
"    History of the German Empire	17	Twelve Years Ago: a Tale	31
"    Denmark, Sweden, and Norway	17	<b>MEDICINE.</b>	
"    History of Poland	17	Bull's Hints to Mothers	7
Dunlop's History of Fiction	10	"    Management of Children	7
Eastlake's History of Oil Painting	10	Copland's Dictionary of Medicine	8
Eccleston's English Antiquities	10	Elliottson's Human Physiology	10
Foss's Judges of England	11	Latham On Diseases of the Heart	16
Foster's European Literature	11	Moore On Health, Disease, and Remedy	22
Fergus's United States of America	17	Pereira On Food and Diet	25
Gibbon's Roman Empire	11	Reece's Medical Guide	26
Grant (Mrs.) Memoir and Correspondence	11	Thomson On Food	30
Grattan's History of Netherlands	17	<b>MISCELLANEOUS.</b>	
Harrison On the English Language	12	Allen on Royal Prerogative	5
Haydon's Lectures on Painting and Design	12	Biakey's Philosophy of Mind	6
Hend's Memoirs of Cardinal Pæccn	13	Coad's Memorandum	8
Humphreys's Black Prince	14	Colton's Lacon	8
Jeffrey's (Lord) Contributions	15	De Morgan On Probabilities	17
Keightley's Outlines of History	17	De Strzelecki's New South Wales	9
Kemble's Anglo-Saxons in England	16	Dresden Gallery	9
Macaulay's Essays	20	Dnnlop's History of Fiction	10
"    History of England	19	Gower's Scientific Phenomena	11
Mackintosh's History of England	17	Graham's English	11
"    Miscellaneous Works	20	Grant's Letters from the Mountains	11
M'Culloch's Dictionary, Historical, Geographical, and Statistical	20	Hooker's Kew Guide	13
Maunder's Treasury of History	21	Howitt's Rural Life of England	14
Merivale's History of Rome	22	"    Visits to Remarkable Places	14
Millner's Church History	22	"    Rural and Social Life of Germany	14
Moore's History of Ireland	17	Jeffrey's (Lord) Contributions	15
Moshcim's Ecclesiastical History	23	Kny on Education, etc. in Europe	16
Mure's Ancient Greece	23	Loudon's (Mrs.) Lady's Country Companion	18
		Macaulay's Critical and Historical Essays	20
		Mackintosh's (Sir J.) Miscellaneous Works	20
		Maltland's Church in the Centaoms	20
		Necker De Saussure's on Education	23

	Pages
Pascal's Miscellaneous Writings	25
"    Provincial Letters	25
Plunkett On the Navy	25
Pycroft's Collegian's Guide	25
"    Course of English Reading	25
Rich's Companion to the Latin Dictionary	26
Richter's Levana	26
Riddle's Latin Dictionaries and Lexicon	26
Rowton's Debater	26
Sandford's Parochialla	27
Seaward's Narrative of his Shipwreck	27
Sir Roger De Coverley	28
Southey's Common-Place Book	29
"    Doctor, etc.	29
Stow's Training System	30
Sydney Smith's Works	28
Thomson on Food of Animals, etc.	30
Townsend's State Trials	31
Walker's Chess Studies	32
Willoughby's (Lady) Diary	32
Zumpt's Latin Grammar	32

**NATURAL HISTORY IN GENERAL.**

Catlow's Popular Conchology	7
Doubleday's Butterflies and Moths	9
Ephemera and Young on the Salmon	10
Gray and Mitchell's Ornithology	12
Kirby and Spence's Entomology	16
Lee's Taxidermy	18
"    Elements of Natural History	18
Manner's Treasury of Natural History	21
Stephens' British Beetles	29
Swainson on the Study of Natural History	17
"    Animals	17
"    Quadrupeds	17
"    Birds	17
"    Animals in Menageries	17
"    Fish, Amphibla, and Reptiles	17
"    Insects	17
"    Malacology	17
"    Habits and Instincts	17
"    Taxidermy	17
Turton's Shells of the British Islands	31
Waterson's Essays on Natural History	32
Westwood's Classification of Insects	32
Youatt's The Dog	32
"    The Horse	32

**NOVELS AND WORKS OF FICTION.**

Dunlop's History of Fiction	10
Edwards' Village Notary	10
Hall's Midsummer Eve	12
Lady Willoughby's Diary	32
Londor's Fountain of Arethusa	16
Madame De Malignet	20
Marryat's Masterman Ready	21
"    Privateer's-Man	21
"    Settlers In Canada	21
"    Mission; or, Scenes in Africa	21
Sinclair's Sir Edward Graham	27
Sir Roger de Coverley	28
Southey's Doctor, etc.	29
Twelve Years Ago: a Tale	31

**ONE VOLUME ENCYCLOPÆDIAS AND DICTIONARIES.**

Blaine's, of Rural Sports	6
Brand's, of Science, Literature, and Art	7
Copland's, of Medicine	8
Cresy's, of Civil Engineering	9
Gwilt's, of Architecture	12
Johnson's Farmer	16
Johnston's Geographical Dictionary	16
London's, of Trees and Shrubs	19
"    of Gardening	19

	Pages
Loudon's, of Agriculture	19
"    of Plants	19
"    of Rural Architecture	19
M'Culloch's Geographical Dictionary	20
"    Dictionary of Commerce	20
Murray's Encyclopædia of Geography	23
Ure's Arts, Manufactures, and Mines	31
Webster's Domestic Economy	32

**POETRY AND THE DRAMA.**

Aikin's (Dr.) British Poets	5
Flowers and their Kindred Thoughts	24
Fruits from the Garden and Field	24
Goldsmith's Poems, illustrated	11
Gray's Elegy, illuminated	24
Hey's Moral of Flowers	13
"    Sylvan Musings	13
Kent's Alethela	16
L. E. L.'s Poetical Works	16
Linwood's Anthologia Oxoniensis	18
Macaulay's Lays of Ancient Rome	20
Mackay's English Lakes	20
Montgomery's Poetical Works	22
Moore's Irish Melodies	24
"    Lalla Rookh	24
"    Poetical Works	23
"    Songs and Ballads	23
Shakespeare, by Bowdler	27
Southey's Poetical Works	29
"    British Poets	29
Swain's English Melodies	30
Taylor's Virgin Widow	30
Thomson's Seasons, illustrated	30
"    with Notes, by Dr. A. T. Thomson	30

**POLITICAL ECONOMY AND STATISTICS.**

Banfield and Weld's Statistics	5
Gilhart's Treatise on Banking	11
Gray's Tables of Life Contingencies	12
Kay on the Social Condition, etc. of Europe	16
Laing's Notes of a Traveller	16
M'Culloch's Geographical, Statistical, and Historical Dictionary	20
M'Culloch's Dictionary of Commerce	20
"    On Succession to Property	20
"    On Taxation and Funding	20
"    Statistics of the British Empire	20
Marcet's Conversations on Polit. Economy	21
Tooke's Histories of Prices	31

**RELIGIOUS AND MORAL WORKS, ETC.**

Amy Herbert, edited by Rev. W. Sewell	27
Blakey on Christianity	6
Bloomfield's Greek Testament	6
"    College and School ditto	6
"    Lexicon to Greek Testament	6
Book of Ruth (illuminated)	14
Burder's Oriental Customs	7
Burns's Christian Philosophy	7
Callcott's Scripture Herbal	7
Conybeare and Howson's St. Paul	8
Cook's Edition of the Acts	8
Cooper's Sermons	8
Dale's Domestic Liturgy	9
Dublin's Sunday Library	9
Discipline	9
Earl's Daughter (The)	27
Ecclesiastes (illuminated)	24
Englishman's Hebrew Concordance	10
"    Greek Concordance	10
Etheridge's Acts and Epistles	10



	Pages
Forster's Historical Geography of Arabia	11
Gcrtude, edited by the Rev. W. Sewell	27
Hook's (Dr.) Lectures on Passion Week	13
Horne's Introduction to the Scriptures	13
" Compendium of ditto	13
" on Happiness	14
Howson's Sunday Evening	15
Jamesou's Sacred and Legendary Art	15
" Monastic Legends	15
Jebb's Translation of the Psalms	15
Jeremy Taylor's Works	15
Kip's Christmas in Rome	16
" Early Conflicts of Christianity	16
Laneton Parsonage	27
Letters to my Unknown Friends	18
" on Happiness	18
Maitland's Church in the Catacombs	20
" on Prophecy	20
Margaret Percival	27
Marriage Service (illuminated)	24
Maxims, etc. of the Saviour	15
Milner's Church History	22
Miracles of Our Saviour	15
Montgomery's God and Man	22
Moore on the Power of the Soul	22
" on the Use of the Body	22
" on Man and his Motives	22
Morell's Philosophy of Religion	23
Mosheim's Ecclesiastical History	23
Neale's Closing Scene	23
Newman's (J. H.) Discourses	23
Paley's Evidences, etc., by Potts	24
Parables of Our Lord	15
Parke's Domestic Duties	24
Pascal's Works, by Pearce	25
Rauke's Reformation	26
Sandford's Parochialia	27
Sermon on the Mount (The)	24
Sinclair's Journey of Life	28
" Business of Life	28
Sketches (The)	28
Smith's (G.) Perilous Times	28
" Religion of Ancient Britain	28
" Sacred Annals	28
" (J.) St. Paul's Shipwreck	28
" (S.) Lectures on Moral Philosophy	28
Soames's Latin Church	28
Solomon's Song (illuminated)	24
Southey's Life of Wesley	29
Stebbing's Christian Church	17
" Reformation	17
Stephen's Church of Scotland	29
" (Sir J.) Essays	29
Sydney Smith's Sermons	28
Tate's History of St. Paul	30
Taylor's (Rev. C. B.) Margaret	30
" Lady Mary	30
Taylor's (J.) Thumb Bible	31
" (Isaac) Loyula	30
Tomline's Introduction to the Bible	31
Turner's Sacred History	31
Twelve Years Ago	31
Walker's Elementa Liturgica	31
Wilherforce's View of Christlanly	32
Willoughby's (Lady) Diary	32
Wilson's Lands of the Bible	32
Wisdom of Johnson's Rambler, etc.	15
Woodcock's Scripture Lands	32

## RURAL SPORTS.

Blaine's Dictionary of Sports	6
Ephmera on Angling	10
" 's Book of the Salmon	10
Hawker's Instructions to Sportsmen	12
Loudon's (Mrs.) Lady's Country Companion	18
Pocket and the Stud	12
Practical Horsemanship	12
Ronald's Fly-Fisher	12
Stable Talk and Table Talk	12

	Pages
The Stud, fur Practical Men	12
Wheatley's Rod and Line	32

THE SCIENCES IN GENERAL,  
AND MATHEMATICS.

Baker's Railway Engineering	5
Bourne's Catechism of the Steam Engine	6
Brande's Dictionary of Science, etc.	7
Brewster's Optics	17
Conversations on Mineralogy	8
Dela Beche on the Geology of Cornwall, etc.	9
Donovan's Chemistry	17
Farey on the Steam Engine	11
Fosbroke on the Arts of the Ancients	17
Gower's Scientific Phenomena	11
Herschel's Natural Philosophy	17
" Astronomy	17
" Outlines of Astronomy	13
Holland's Manufactures in Metal	17
Humboldt's Aspects of Nature	14
" Cosmos	14
Hunt's Researches on Light	15
Kane's Chemistry	16
Kater and Lardner's Mechanics	17
Lardner's Cabinet Cyclopaedia	17
" Hydrostatics and Pneumatics	17
" and Walker's Electricity	17
" Arithmetic	17
" Geometry	17
" Treatise on Heat	17
Marcel's Conversations	20, 21
Matteucci On Physical Phenomena	21
Memoirs of the Geological Survey	22
Moseley's Practical Mechanics	23
" Engineering and Architecture	23
Owen's Comparative Anatomy	24
Peschel's Physics	25
Phillips's Palaeozoic Fossils of Cornwall, etc.	26
" Mineralogy, by Prof. Miller	25
" Treatise on Geology	17
Portlock's Geology of Londonderry	25
Powell's Natural Philosophy	17
Schleiden's Scientific Botany	27
Steam Engine (Ure), by the Artisan Club	5
Thomson's School Chemistry	30

## TRAVELS.

Baxter's Impressions of Europe	6
Borrer's Campaign in Algeria	6
Chesney's Euphrates and Tigris	8
Costello's (Miss) North Wales	8
Conlter's Pacific	9
De Strzelecki's New South Wales	9
Erman's Travels through Siberia	10
Forester and Biddulph's Norway	11
Head's Tour in Rome	13
Humboldt's Aspects of Nature	14
Kip's Holydays in Rome	16
Laing's Notes of a Traveller	16
Mackay's English Lakes	20
Marryat's Borneo	21
Mitchell's Expedition into Australia	22
Power's New Zealand Sketches	25
Senward's Narrative of his Shipwreck	27
Wilson's Travels in the Holy Land	32
Woodcock's Scripture Lands	32

## VETERINARY MEDICINE.

Pocket and the Stud	12
Practical Horsemanship	12
Stable Talk and Table Talk	12
The Stud, for Practical Purposes	12
Thomson on Fattening Cattle	30
Youatt's The Dog	32
" The Horse	32



## NEW WORKS AND NEW EDITIONS

PUBLISHED BY

MESSRS. LONGMAN, BROWN, GREEN, AND LONGMANS.

### ACTON.—MODERN COOKERY,

In all its Branches, reduced to a System of Easy Practice. For the use of Private Families. In a Series of Practical Receipts, all of which have been strictly tested, and are given with the most minute exactness. By Eliza Acton. New Edition, with Directions for Carving, and other Additions. Foolscap 8vo. with Plates and Woodcuts, 7s. 6d. cloth.

### AIKIN—SELECT WORKS OF THE BRITISH POETS:

From Ben Jonson to Coleridge. With Biographical and Critical Prefaces by Dr. Aikin. A New Edition, with additional Selections, from more recent Poets, by Lucy Aikin. Medium 8vo. 18s. cloth.

### ALLEN ON THE ROYAL PREROGATIVE.—INQUIRY INTO THE RISE AND GROWTH OF THE ROYAL PREROGATIVE.

By the late John Allen, Master of Dulwich College. A New Edition, with the Author's last corrections; preceded by M. Bérenger's "Rapport" on the Work read before the Institute of France; an Article on the same from the "Edinburgh Review;" and a Biographical Notice of the Author. To which is added, an Inquiry into the Life and Character of King Edward, from the Author's MS. 8vo. 12s. cloth.

### ARTISAN CLUB (THE).—A TREATISE ON THE STEAM-ENGINE.

In its application to Mines, Mills, Steam Navigation, and Railways. By the Artisan Club. Edited by John Bourne, C.E. New Edition. With 30 Steel Plates, and about 350 Wood Engravings. 4to. 27s. cloth.

### BAKER.—RAILWAY ENGINEERING;

Containing the most approved Methods of laying out Railway Curves, and of setting out the Cuttings, Embankments, and Tunnels of Railways: with a General and two Auxiliary Tables, for the Calculation of Earthworks of Railways, Canals, etc. Also, the Investigation of the Formula for the Superelevation of the exterior Rail in Curves. By T. Baker, Surveyor and Civil Engineer. 8vo. 5s. cloth.

### BAILL.—AN ACCOUNT OF THE CULTIVATION AND MANUFACTURE

OF TEA IN CHINA: derived from Personal Observation during an Official Residence in that Country of upwards of Twenty Years; and illustrated by the best Authorities, Chinese as well as European. With some Remarks on the Experiments now making for the Introduction of the Culture of the Tea Tree in other parts of the World. By S. Baill, Esq. late Inspector of Teas to the East India Company in China. 8vo. with Plates and Woodcuts, 14s. cloth.

### BANFIELD AND WELD.—THE STATISTICAL COMPANION FOR 1850;

Exhibiting the most interesting Facts in Moral and Intellectual, Vital, Economical, and Political Statistics, at home and abroad. Compiled from Official and other authentic Sources, by T. C. Banfield, Statistical Clerk to the Council of Education; and C. R. Weld, Assistant Secretary to the Royal Society. New Edition (1850), corrected and extended to the present Time. Foolscap 8vo. 5s. cloth.

- BAXTER.—IMPRESSIONS OF CENTRAL AND SOUTHERN EUROPE :**  
Being Notes of Successive Journeys in Germany, Austria, Italy, Switzerland, and the Levant. By William Edward Baxter, Esq. 8vo. 12s. cloth.
- BAYLDON.—THE ART OF VALUING RENTS AND TILLAGES,**  
And the Tenant's Right of Entering and Quitting Farms, explained by several Specimens of Valuations; and Remarks on the Cultivation pursued on Soils in different Situations. Adapted to the Use of Landlords, Laud-Agents, Appraisers, Farmers, and Tenants. By J. S. Bayldon. New Edition, corrected and revised by John Donaldsoo. 8vo. 10s. 6d. cloth.
- BEDFORD CORRESPONDENCE.—CORRESPONDENCE OF JOHN, FOURTH DUKE OF BEDFORD,** selected from the Originals at Woburn Abbey, (1742-70). With Introductions by Lord John Russell. 3 vols. 8vo. with Portrait, 48s. cloth.
- BLACK.—A PRACTICAL TREATISE ON BREWING.**  
Based on Chemical and Economical Principles: with Formulæ for Public Brewers, and Instructions for Private Families. By William Black, Practical Brewer. New Edition, with considerable Additions. 8vo. 10s. 6d. cloth.
- BLAINE.—AN ENCYCLOPÆDIA OF RURAL SPORTS ;**  
Or, a complete Account, Historical, Practical, and Descriptive, of Hunting, Shooting, Fishing, Racing, and other Field Sports and Athletic Amusements of the present day. By Delabere P. Blaine, Esq., author of "Canine Pathology," etc. With nearly 600 Engravings on Wood, by R. Branston, from Drawings by Alken, T. Laodsecr, Dickes, etc. In One large Volume, 8vo. A new and thoroughly revised Edition is in the press.
- BLAIR'S CHRONOLOGICAL AND HISTORICAL TABLES,**  
From the Creation to the present Time: with Additions and Corrections from the most authentic Writers; including the Computation of St. Paul, as connecting the Period from the Exode to the Temple. Under the revision of Sir Henry Ellis, K.H., Principal Librarian of the British Museum. Imperial 8vo. 31s. 6d. half-bound morocco.
- BLAKEY.—HISTORY OF THE PHILOSOPHY OF MIND :**  
Embracing the Opinions of all Writers on Mental Science, from the Earliest Period to the Present Time. By Robert Blakey, Esq. author of "History of Moral Science," "The Temporal Benefits of Christianity," etc. 4 vols. 8vo. 60s. cloth.
- BLAKEY.—THE TEMPORAL BENEFITS OF CHRISTIANITY ;**  
Exemplified in its influence on the Social, Intellectual, and Political Condition of Mankind, from its First Promulgation to the Present Day. By Robert Blakey, author of the "History of the Philosophy of Mind," etc. 8vo. 9s. cloth.
- BLOOMFIELD.—THE HISTORY OF THE PELOPONNESIAN WAR.**  
By Thucydides. A New Recension of the Text, with a carefully amended Punctuation; and copious Notes, Critical, Philological, and Explanatory, almost entirely original, but partly selected and arranged from the best Expositors: accompanied with full Indexes. Illustrated by Maps and Plans. By the Rev. S. T. Bloomfield, D.D. F.S.A. 2 vols. 8vo. 38s. cloth.
- BLOOMFIELD.—THE GREEK TESTAMENT :**  
With copious English Notes, Critical, Philological, and Explanatory. Formed for the use of advanced Students of Divinity and Candidates for Holy Orders. By the Rev. S. T. Bloomfield, D.D. F.S.A. New Edition. 2 vols. 8vo. with a Map of Palestine, 40s. cloth.
- BLOOMFIELD.—THE GREEK TESTAMENT FOR COLLEGES AND SCHOOLS ;** with shorter English Notes, Critical, Philological, and Explanatory. By the Rev. S. T. Bloomfield, D.D. New Edition, enlarged, with a New Map and an Index. Foolscep 8vo. 10s. 6d. cloth.
- BLOOMFIELD.—GREEK AND ENGLISH LEXICON TO THE NEW TESTAMENT ;** especially adapted to the use of Colleges, and the Higher Classes in Public Schools; but also intended as a convenient Manual for Biblical Students in general. By Dr. Bloomfield. New Edition, improved. Foolscep 8vo. 10s. 6d. cloth.
- BORRER.—NARRATIVE OF A CAMPAIGN WITH A FRENCH COLUMN**  
against the Kabails of Algeria: with the Mission of M. Suchet to the Emir Abd-el-Kader, for an Exchange of Prisoners. By Dawson Borrer, F.R.G.S. Membre Correspondant de la Société Orientale à Paris, author of "A Journey from Naples to Jerusalem." Post 8vo. 10s. 6d. cloth.

**BOURNE.—A CATECHISM OF THE STEAM ENGINE,**

Illustrative of the Scientific Principles upon which its Operation depends, and the Practical Details of its Structure, in its Applications to Mines, Mills, Steam Navigation, and Railways; with various Suggestions of Improvement. By John Bourne, C. E. Editor of "The Artisan Cluh's Treatise on the Steam Engine." 3d Edition, revised and corrected. Foolscap 8vo. 6s. cloth.

**BRANDE.—A DICTIONARY OF SCIENCE, LITERATURE, AND ART;**

Comprising the History, Description, and Scientific Principles of every Branch of Human Knowledge; with the Derivation and Definition of all the Terms in general use. Edited by W. T. Brande, F.R.S.L. and E.; assisted by Dr. J. Cauviu. In One large Volume, 8vo. with Woodcuts. A new Edition, in the press.

**BUDGE (J.).—THE PRACTICAL MINER'S GUIDE.**

Comprising a Set of Trigonometrical Tables adapted to all the purposes of Oblique or Diagonal, Vertical, Horizontal, and Traverse Dialling; with their application to the Dial, Exercise of Drifts, Lodes, Slides, Levelling, Inaccessible Distances, Heights, etc. By J. Budge. New Edition, enlarged. 8vo. with Portrait, 12s. cloth.

**BULL.—HINTS TO MOTHERS,**

For the Management of their Health during the Period of Pregnancy and in the Lying-in Room; with an Exposure of Popular Errors in connexion with those subjects, etc.; and Hints upon Nursing. By Thomas Bull, M.D. New Edition, carefully revised and enlarged. Foolscap 8vo. 5s. cloth.

**BULL.—THE MATERNAL MANAGEMENT OF CHILDREN,**

IN HEALTH AND DISEASE. By Thomas Bull, M.D. late Physician Accoucheur to the Finsbury Midwifery Institution. New Edition, revised and enlarged. Fcap. 8vo. 5s. cloth.

**BUNSEN.—EGYPT'S PLACE IN UNIVERSAL HISTORY:**

An Historical Investigation, in Five Books. By C. C. J. Bunsen, D. Ph. and D.C.L. Translated from the German, by C. H. Cottrell, Esq. M.A. Vol. 1. containing the First Book, or Sources and Primeval Facts of Egyptian History; with an Egyptian Grammar and Dictionary, and a complete List of Hieroglyphical Signs; an Appendix of Authorities, embracing the complete Text of Manetho and Eratosthenes, Ægyptiaca from Pliny, Strabo, etc.; and Plates representing the Egyptian Divinities. 8vo. with numerous Illustrations, 28s. cloth.

**BURDER.—ORIENTAL CUSTOMS,**

Applied to the Illustration of the Sacred Scriptures. By Dr. Samuel Burder. New Edition, with Additions. Foolscap 8vo. 8s. 6d. cloth.

**BURNS.—THE PRINCIPLES OF CHRISTIAN PHILOSOPHY;**

Containing the Doctrines, Duties, Admonitions, and Consolations of the Christian Religion. By John Burns, M.D. F.R.S. 6th Edition. Foolscap 8vo. 6s. 6d. cloth.

**BUTLER.—A SKETCH OF MODERN AND ANCIENT GEOGRAPHY,**

for the use of Schools. By Samuel Butler, D.D., late Lord Bishop of Lichfield and Coventry; and formerly Head Master of Shrewsbury School. New Edition, revised by the Author's Son. 8vo. 9s. boards.

**BUTLER.—A GENERAL ATLAS OF MODERN AND ANCIENT GEOGRAPHY.**

Consisting of Forty-five coloured Maps, and copious Indices referring to the Latitudes and Longitudes. By the late Bishop Butler. New Edition, re-engraved; with corrections (in the Modern Maps) from the Government Surveys and other recent Sources of Information; and (in the Ancient Maps) from the most approved writers on Ancient Geography. 4to. 24s. half-bound.

*Separately*—The Ancient Atlas, 8vo. 12s. half-bound; the Modern Atlas, 8vo. 12s. half-bound.

**CABINET LAWYER (THE).**

A Popular Digest of the Laws of England, Civil and Criminal; with a Dictionary of Law Terms, Maxims, Statutes, and Judicial Antiquities; Correct Tables of Assessed Taxes, Stamp Duties, Excise Licences, and Post-Horse Duties; Post-Office Regulations, and Prison Discipline. Fifteenth Edition (1850), enlarged, and corrected throughout, with the Legal Decisions and Statutes to Michaelmas Term, 12 and 13 Victoria. Fcap. 8vo. 10s. 6d. cloth.

**CALLCOTT.—A SCRIPTURE HERBAL:**

With upwards of 120 Wood Engravings. By Lady Callcott. Square crown 8vo. 11. 5s. cloth.

**CATLOW.—POPULAR CONCHOLOGY;**

Or, the Shell Cabinet arranged: being an Introduction to the modern System of Conchology; with a sketch of the Natural History of the Animals, an account of the Formation of the Shells, and a complete Descriptive List of the Families and Genera. By Agnes Catlow. Foolscap 8vo. with 312 Woodcuts, 10s. 6d. cloth.



**CHESNEY.—THE EXPEDITION FOR THE SURVEY OF THE RIVERS EUPHRATES AND TIGRIS**, carried on by order of the British Government, in the Years 1835, 1836, and 1837. By Lieut.-Col. Chesney, R.A. F.R.S., Commander of the Expedition. Vols. I. and II. in royal 8vo., with a coloured Index Map, and numerous Plates and Woodcuts, 63s. cloth.

Also, an Atlas of Thirteen Charts, etc. of the Expedition, price 1l. 11s. 6d. in case.

\*.\* *The entire work will consist of four volumes, royal 8vo. embellished with Ninety-seven Plates, besides numerous Woodcut Illustrations, from Drawings chiefly made by Officers employed in the Surveys.*

**JOHN COAD'S MEMORANDUM.**

A contemporary Account of the Sufferings of the Rebels sentenced to Transportation by Judge Jefferies; being, A Memorandum of the Wonderful Providences of God to a Poor Unworthy Creature during the Time of the Duke of Monmouth's Rebellion, and to the Revolution in 1688. By John Coad, one of the Sufferers. Square foolscap 8vo. 4s. 6d. cloth.

**COLLINS.—MEMOIRS OF THE LIFE OF WILLIAM COLLINS, ESQ. R.A.**

Including Selections from his Journals and Correspondence, Notices of many of his eminent Contemporaries, and a Description of his principal Works. By his Son, W. Wilkie Collins, Esq., author of "Antoina." With Portrait after Linnell, and 2 Vignettes from Sketches by the Painter. 2 vols. post 8vo. 21s. cloth.

**COLTON—LACON; OR, MANY THINGS IN FEW WORDS.**

By the Rev. C. C. Colton. New Edition. 8vo. 12s. cloth.

**CONVERSATIONS ON BOTANY.**

New Edition, improved. Foolscap 8vo. with 22 Plates, 7s. 6d. cloth; with coloured Plates, 12s.

**CONVERSATIONS ON MINERALOGY.**

With Plates, engraved by Mr. and Mrs. Lowry, from Original Drawings. Third Edition, enlarged. 2 vols. foolscap 8vo. 14s. cloth.

**CONYBEARE AND HOWSON.—THE LIFE AND EPISTLES OF ST. PAUL;**

comprising a complete Biography of the Apostle, and a Paraphrastic Translation of his Epistles inserted in Chronological order. Edited by the Rev. W. J. Conybeare, M.A. late Fellow of Trinity College, Cambridge; and the Rev. J. S. Howson, M.A. late Principal of the Collegiate Institution, Liverpool. 2 vols. 4to. copiously illustrated by numerous Engravings on Steel and Wood of the Principal Places visited by the Apostle, from Original Drawings made on the spot by W. H. Bartlett; and by Maps, Charts, Woodcuts of Coins, etc.

\*.\* *In course of publication in Monthly Parts, price 2s. each; of which seven are now ready.*

**COOK.—THE ACTS OF THE APOSTLES:**

With a Commentary, and Practical and Devotional Suggestions, for the Use of Readers and Students of the English Bible. By the Rev. F. C. Cook, M.A., one of Her Majesty's Inspectors of Church Schools. Post 8vo. 8s. 6d. cloth.

**COOPER.—PRACTICAL AND FAMILIAR SERMONS.**

Designed for Parochial and Domestic Instruction. By the Rev. Edward Cooper. New Edition. 7 vols. 12mo. 1l. 18s. boards.

**COOPER'S DOCTRINAL SERMONS.**

Sermons chiefly designed to elucidate some of the leading Doctrines of the Gospel. By the Rev. Edward Cooper. New Edition. 2 vols. 12mo. 10s. boards.

**COPLAND.—A DICTIONARY OF PRACTICAL MEDICINE;**

Comprising General Pathology, the Nature and Treatment of Diseases, Morbid Structures, and the Disorders especially incidental to Climates, to Sex, and to the different Epochs of Life, with numerous approved Formulæ of the Medicines recommended. By James Copland, M.D., etc. etc. Vols. I. and II., 8vo. 3l. cloth; and Parts X. to XIV. 4s. 6d. each.

**COSTELLO.—FALLS, LAKES, AND MOUNTAINS OF NORTH WALES;**

being a Pictorial Tour through the most interesting parts of the Country. By Miss Louisa Stuart Costello. Profusely illustrated with Views, from Original Sketches by D. H. McKean, engraved on wood, and lithographed, by T. and E. Gilks. Square 8vo. with Map, 14s. cloth.



**COULTER.—ADVENTURES IN THE PACIFIC;**

With Observations on the Natural Productions, Manners and Customs of the Natives of the various Islands; Remarks on the Missionaries, British and other Residents, etc. By John Coulter, M.D. Post 8vo. 7s. 6d. cloth.

**CRESY.—AN ENCYCLOPÆDIA OF CIVIL ENGINEERING, HISTORICAL, THEORETICAL, and PRACTICAL.** By Edward Cresy, F.S.A. C.E. Illustrated by upwards of Three Thousand Engravings on Wood, explanatory of the Principles, Machinery, and Constructions which come under the Direction of the Civil Engineer. One large Volume 8vo. upwards of 1,600 pages, 3l. 13s. 6d. cloth.

**CROCKER'S ELEMENTS OF LAND SURVEYING.**

Fifth Edition, corrected throughout, and considerably improved and modernised, by T. G. Bunt, Land Surveyor, Bristol. To which are added, TABLES OF SIX-FIGURE LOGARITHMS, etc., superintended by Richard Farley, of the Nautical Almanac Establishment. Post 8vo. 12s. cloth.

\*. \* *Mr. Farley's Tables of Six-Figure Logarithms may be had separately, price 4s. 6d.*

**DALE.—THE DOMESTIC LITURGY AND FAMILY CHAPLAIN:**

in Two Parts: the First Part being Church Services adapted for Domestic Use, with Prayers for every Day of the Week, selected exclusively from the Book of Common Prayer. Part II. comprising an appropriate Sermon for every Sunday in the Year. By the Rev. Thomas Dale, M.A., Canon-Residentiary of St. Paul's Cathedral. 2d Edition. Post 4to. 21s. cloth; or, bound by Hayday, 31s. 6d. calf lettered; 50s. morocco.

Separately:—

THE FAMILY CHAPLAIN, price 12s. cloth.

THE DOMESTIC LITURGY, price 10s. 6d. cloth.

**DE LA BECHE.—REPORT ON THE GEOLOGY OF CORNWALL, DEVON, AND WESTSOMERSET.** By Henry T. De la Beche, F.R.S. etc., Director of the Ordnance Geological Survey. Published by Order of the Lords Commissioners of H. M. Treasury. 8vo. with Maps, Woodcuts, and 12 large Plates, 14s. cloth.

**DE STRZELECKI (P. E.)—PHYSICAL DESCRIPTION OF NEW SOUTH WALES AND VAN DIEMAN'S LAND.** Accompanied by a Geological Map, Sections, and Diagrams, and Figures of the Organic Remains. By P. E. De Strzelecki. 8vo. with coloured Map and numerous Plates, 24s. cloth.

**DIBDIN (THE REV. T. F.)—THE SUNDAY LIBRARY:**

Containing nearly One hundred Sermons by eminent Divines. With Notes, etc. by the Rev. T. F. Dibdin, D.D. 6 vols. foolscap 8vo. with 6 Portraits, 30s. cloth; neatly half-bound in morocco, with gilt edges, 2l. 12s. 6d.

**DISCIPLINE.**

By the Author of "Letters to my Unknown Friends," "Twelve Years Ago," "Some Passages from Modern History," and "Letters on Happiness." 18mo. 2s. cloth.

**DOUBLEDAY AND HEWITSON'S BUTTERFLIES.—THE GENERA OF DIURNAL LEPIDOPTERA;** comprising their Generic Characters—a Notice of the Habits and Transformations—and a Catalogue of the Species of each Genus. By Edward Doubleday, Esq. F.L.S. etc., late Assistant in the Zoological Department of the British Museum. Continued by J. O. Westwood, Esq. Illustrated with 75 coloured Plates, by W. C. Hewitson, Esq. author of "British Oology." Imperial 4to., uniform with Gray and Mitchell's "Genera of Birds."

\*. \* *In course of publication, in Monthly Parts, 5s. each. The publication, which has been suspended for a few months, in consequence of the death of Mr. Doubleday, will be resumed shortly, and continued regularly until the completion of the work.*

**DRESDEN GALLERY —THE MOST CELEBRATED PICTURES OF THE ROYAL GALLERY at DRESDEN,** drawn on Stone, from the Originals, by Frau Haufstaengel; with Descriptive and Biographical Notices, in French and German. Nns. 1. to LVI., imperial folio, each containing 3 Plates with accompanying Letter-press, price 20s. to Subscribers; to Non-subscribers, 30s. Single Plates, 12s. each.

\*. \* *To be completed in four more numbers, price 20s. each, to Subscribers; Nos. LI to LX. containing each 4 Plates and Letter-press.*

**DUNLOP (JOHN).—THE HISTORY OF FICTION:**

Being a Critical Account of the most celebrated Prose Works of Fiction, from the earliest Greek Romances to the Novels of the Present Age. By John Dunlop. New Edition, complete in One Volume. Medium 8vo. 15s. cloth.

**EASTLAKE.—MATERIALS FOR A HISTORY OF OIL PAINTING.**

By Charles Lock Eastlake, Esq. R.A. F.R.S. F.S.A. Secretary to the Royal Commission for Promoting the Fine Arts in connexion with the rebuilding of the Houses of Parliament, etc. 8vo. 16s. cloth.

\*.\* Vol. II. *On the Italian Practice of Oil Painting, is preparing for publication.*

**ECCLESTON (JAMES).—AN INTRODUCTION TO ENGLISH ANTIQUITIES.**

Intended as a Companion to the History of England. By James Eccleston, B.A. Head Master of Sutton Coldfield Grammar School. 8vo. with numerous Engravings on Wood, 21s. cloth.

**ELLIOTSON.—HUMAN PHYSIOLOGY:**

With which is incorporated much of the Elementary Part of the "Institutiones Physiologicae" of J. F. Blumenbach, Professor in the University of Gottingen. By John Elliotson, M.D. Cantab. F.R.S. Fifth Edition, 8vo. with numerous Woodcuts, 21.2s. cloth.

**THE ENGLISHMAN'S GREEK CONCORDANCE OF THE NEW TESTAMENT;**

being an attempt at a Verbal Connexion between the Greek and the English Texts; including a Concordance to the Proper Names, with Indexes, Greek-English and English-Greek. 2d Edition, carefully revised, with a new Index, Greek and English. Royal 8vo. 42s.

**THE ENGLISHMAN'S HEBREW AND CHALDEE CONCORDANCE OF THE OLD TESTAMENT;**

being an attempt at a Verbal Connexion between the Original and the English Translations; with Indexes, a List of the Proper Names and their Occurrences, etc. etc. 2 vols. royal 8vo. 3l. 13s. 6d. cloth; large paper, 4l. 14s. 6d.

**EÖTVÖS.—THE VILLAGE NOTARY:**

A Romance of Hungarian Life. Translated from the Hungarian of Baron Eötvös, by Otto Wenckstern. With an Introduction written expressly for the present Translation, by Francis Pulszky. 3 vols. post 8vo. 31s. 6d. boards.

**EPHEMERA.—THE BOOK OF THE SALMON:**

In Two Parts. Part I. The Theory, Principles, and Practice of Fly-Fishing for Salmon; with Lists of good Salmon Flies for every good River in the Empire.—Part II. the Natural History of the Salmon, all its known Habits described, and the best way of artificially Breeding it explained. Usefully illustrated with numerous coloured engravings of Salmon Flies and Salmon Fry. By Ephemera, Author of "A Hand-Book of Angling;" assisted by Andrew Young, of Invershin, Manager of the Duke of Sutherland's Salmon Fisheries. Foolscap 8vo. with coloured Plates, 14s. cloth.

**EPHEMERA.—A HAND-BOOK OF ANGLING;**

Teaching Fly Fishing, Trolling, Bottom Fishing, and Salmon Fishing. With the Natural History of River Fish, and the best Modes of Catching them. By Ephemera. New Edition, enlarged and improved. Foolscap 8vo. with Wood Engravings, 9s. cloth.

**ERMAN.—TRAVELS IN SIBERIA:**

Including Excursions Northwards, down the Obi, to the Polar Circle, and Southwards, to the Chinese Frontier. By Adolph Erman. Translated by W. D. Cooley, Esq. author of "The History of Maritime and Inland Discovery." 2 vols. 8vo. with Map, 31s. 6d. cloth.

**ETHERIDGE.—THE APOSTOLICAL ACTS AND EPISTLES,**

From the Peschito, or Ancient Syriac. To which are added, the remaining Epistles, and the Book of Revelation, after a later Syrian Text. Translated, with Prolegomena and Indexes, by J. W. Etheridge, M.A. Doctor in Philosophy of the University of Heidelberg, and Member of the Asiatic Society of Paris; author of "The Syrian Churches; their early History, Liturgies, and Literature." Royal 12mo. 7s. 6d. cloth.

**EVANS.—THE SUGAR PLANTER'S MANUAL;**

Being a Treatise on the Art of obtaining Sugar from the Sugar Cane. By W. J. Evans, M.D. 8vo. 9s. cloth.

**FAREY.—TREATISE ON THE STEAM-ENGINE,**

Historical, Practical, and Descriptive. By John Farey, Engineer. Illustrated with numerous Woodcuts, and 25 Plates. 4to. 5l. 5s. boards.

**FERGUSSON.—AN HISTORICAL INQUIRY INTO THE TRUE PRIN-**

**CIPLES OF BEAUTY IN ART,** more especially with reference to ARCHITECTURE. By James Fergusson, Esq., author of "An Essay on the Ancient Topography of Jerusalem," "Picturesque Illustrations of Ancient Architecture in Hindostan," etc. With five Steel Plates, a coloured Lithographic Engraving, and upwards of 100 Woodcuts. Imperial 8vo. 30s. cloth.

**FORESTER AND BIDDULPH.—NORWAY IN 1848 & 1849:**

Containing Rambles among the Fjelds and Fjords of the Central and Western Districts; and including Remarks on its Political, Military, Ecclesiastical, and Social Organisation. By Thomas Forester, Esq. With Extracts from the Journals of Lieutenant M. S. Biddulph, Royal Artillery. With a new coloured Map, Wood Engravings, and 10 tinted Lithographic Plates from Drawings made on the spot. 8vo. 18s. cloth.

**FORSTER (REV. C.)—THE HISTORICAL GEOGRAPHY OF ARABIA;**

Or, the Patriarchal Evidences of Revealed Religion. A Memoir, with Illustrative Maps and an Appendix, containing Translations. By the Rev. Charles Forster. 2 vols. 8vo. 30s. cloth.

**FOSS.—THE JUDGES OF ENGLAND:**

With Sketches of their Lives, and Miscellaneous Notices connected with the Courts at Westminster from the time of the Conquest. By Edward Foss, F.S.A., of the Inner Temple. Vols. I. and II. 8vo. 22s. cloth.

**FOSTER.—A HAND-BOOK OF MODERN EUROPEAN LITERATURE:**

British, Danish, Dutch, French, German, Hungarian, Italian, Polish and Russian, Portuguese, Spanish, and Swedish. With a full Biographical and Chronological Index. By Mrs. Foster. Foolscap 8vo. 8s. 6d. cloth.

\*.\* *The object of this book is, not so much to give elaborate criticisms on the various writers in the languages to whose literature it is intended as a guide, as to direct the student to the best writers in each, and to inform him upon what subjects they have written.*

**GIBBON.—HISTORY OF THE DECLINE AND FALL OF THE ROMAN**

**EMPIRE.** A new Edition, in One Volume; with an Account of the Author's Life and Writings, by Alexander Chalmers, Esq. F.A.S. 8vo. with Portrait, 18s. cloth.

\*.\* *An Edition in 8 vols. 8vo. 60s. boards.*

**GILBART.—A PRACTICAL TREATISE ON BANKING.**

By James William Gilbart, F.R.S. General Manager of the London and Westminster Bank. 5th Edition, with Portrait of the Author, and View of the "London and Westminster Bank," Lothbury. 2 vols. 8vo. 24s. cloth.

**GOLDSMITH—THE POETICAL WORKS OF OLIVER GOLDSMITH.**

Illustrated by Wood Engravings, from Designs by Members of the Etching Club. Edited by Bolton Corney, Esq. Square crown 8vo., uniform with "Thomson's Seasons," 21s. cloth; or 36s. bound in morocco, by Hayday.

**GOWER.—THE SCIENTIFIC PHENOMENA OF DOMESTIC LIFE FAMILIARLY**

**EXPLAINED.** By Charles Foote Gower. New Edition. Foolscap 8vo. with Engravings on Wood, 5s. cloth.

**GRAHAM.—ENGLISH; OR, THE ART OF COMPOSITION**

explained in a Series of Instructions and Examples. By G. F. Graham. New Edition, revised and improved. Foolscap 8vo. 6s. cloth.

**GRANT (MRS.)—LETTERS FROM THE MOUNTAINS.**

Being the Correspondence with her Friends, between the years 1773 and 1803. By Mrs. Grant, of Laggan. 6th Edition. Edited, with Notes and Additions, by her Son, J. P. Grant, Esq. 2 vols. post 8vo. 21s. cloth.

**GRANT (MRS.)—MEMOIR AND CORRESPONDENCE OF THE LATE**

**MRS. GRANT,** of Laggan, author of "Letters from the Mountains," etc. Edited by her Son, J. P. Grant, Esq. New Edition. 3 vols. post 8vo. Portrait, 1l. 11s. 6d. cloth.



**GRAY AND MITCHELL'S ORNITHOLOGY.—THE GENERA OF BIRDS:**

Comprising their Generic Characters, a Notice of the Habits of each Genus, and an extensive List of Species, referred to their several Genera. By George Robert Gray, Acad. Imp. Georg. Florent. Soc. Corresp. Senior Assistant of the Zoological Department, British Museum; and author of the "List of the Genera of Birds," etc. Illustrated with 350 coloured and plain Plates, drawn on Stone, by David William Mitchell, B.A., Secretary to the Zoological Society. 3 vols. imperial 4to. 31l. 10s. half-bound morocco, gilt tops.

**GRAY.—TABLES AND FORMULÆ FOR THE COMPUTATION OF LIFE**

CONTINGENCIES; with copious Examples of Annuity, Assurance, and Friendly Society Calculations. By Peter Gray, F.R.A.S. Associate of the Institute of Actuaries of Great Britain and Ireland. Royal 8vo. 15s. cloth.

**GWILT.—AN ENCYCLOPÆDIA OF ARCHITECTURE;**

Historical, Theoretical, and Practical. By Joseph Gwilt, Esq., F.S.A. Illustrated with upwards of 1,000 Engravings on Wood, from Designs by J.S. Gwilt. 8vo. 2l. 12s. 6d. cloth.

**HALL.—MIDSUMMER EVE:**

A Fairy Tale of Love. By Mrs. S. C. Hall. Illustrated with nearly 300 beautiful Wood Engravings. Square crown 8vo. 21s. cloth, gilt edges.

**HALL'S (SIDNEY) GENERAL LARGE LIBRARY ATLAS OF FIFTY-**

THREE MAPS (size 20 in. by 76 in.), with the Divisions and Boundaries carefully coloured; and an Alphabetical Index of all the Names contained in the Maps, with their Latitude and Longitude. An entirely New Edition, corrected throughout from the best and most recent Authorities; with all the Railways laid down, and many of the Maps re-drawn and re-engraved. Colombier 4to. 5l. 5s. half-bound in russia.

**SIDNEY HALL'S RAILWAY MAP OF ENGLAND AND WALES.**

Square foolscap 8vo. price 2s. 9d. cloth.

\* \* \* *The Map of England and Wales, contained in "Sidney Hall's large Library Atlas," (size 20 in. by 16 in.) corrected and re-engraved, with all the Lines of Railway laid down, may be had separately, price 2s. 6d., coloured and mounted on folding canvas in a case, for the pocket.*

**HARRISON.—ON THE RISE, PROGRESS, AND PRESENT STRUCTURE OF THE ENGLISH LANGUAGE.**

By the Rev. M. Harrison, M.A., late Fellow of Queen's College, Oxford. Post 8vo. 8s. 6d. cloth.

**HARRY HIEOVER.—STABLE TALK AND TABLE TALK;**

Or, SPECTACLES for YOUNG SPORTSMEN. By Harry Hieover. New Edition. 2 vols. 8vo. with Portrait, 24s. cloth.

**HARRY HIEOVER.—PRACTICAL HORSEMANSHIP.**

By Harry Hieover, Author of "Stable Talk and Table Talk; or Spectacles for Young Sportsmen." With 2 Plates, one representing "Going like Workmen;" the other, "Going like Muffs." Foolscap 8vo. 5s. half-bound.

**HARRY HIEOVER.—THE STUD, FOR PRACTICAL PURPOSES AND**

PRACTICAL MEN: being a Guide to the Choice of a Horse for use more than for show. By Harry Hieover, Author of "Stable Talk and Table Talk." With 2 Plates, one representing "A pretty good sort for most purposes;" the other "'Rayther' a bad sort for any purpose." Foolscap 8vo. 5s. half-bound.

**HARRY HIEOVER.—THE POCKET AND THE STUD;**

Or, Practical Hints on the Management of the Stable. By Harry Hieover, Author of "Stable Talk and Table Talk; or, Spectacles for Young Sportsmen." With a Portrait of the Author on his favourite Horse "Harlequin." Foolscap 8vo. 5s. half-bound.

**HAWKER.—INSTRUCTIONS TO YOUNG SPORTSMEN**

In all that relates to Guns and Shooting. By Lieut. Col. P. Hawker. 9th edition, corrected, enlarged, and improved, with Eighty-five Plates and Woodcuts, by Adlard and Branston, from Drawings by C. Varley, Dicks, etc. 8vo. 21s. cloth.

**HAYDON (B. R.)—LECTURES ON PAINTING AND DESIGN,**

Delivered at the London Institution, the Royal Institution, Alhambra Street, to the University of Oxford, etc. By B. R. Haydon, Historical Painter. 2 vols. 8vo. with Portraits of the Author and Sir David Wilkie, and numerous other Illustrations, 24s. cloth.



**HEAD.—HISTORICAL MEMOIRS OF CARDINAL PACCA,**

Prime Minister to Pope Pius VII. Written by Himself. Translated from the Italian, by Sir George Head, author of "Rome: a Tour of Many Days." 2 vols. post 8vo. 21s. cloth.

**SIR GEORGE HEAD.—ROME: A TOUR OF MANY DAYS.**

By Sir George Head. 3 vols. 8vo. 36s. cloth.

**SIR JOHN HERSCHEL.—OUTLINES OF ASTRONOMY.**

By Sir John F. W. Herschel, Bart. etc. New Edition; with Plates and Engravings on Wood. 8vo. 18s. cloth.

**MRS. HEY.—THE MORAL OF FLOWERS;**

Or, Thoughts gathered from the Field and the Garden. By Mrs. Hey. Being a New Edition of "The Moral of Flowers;" and consisting of Poetical Thoughts on Garden and Field Flowers, accompanied by Drawings beautifully coloured after Nature. Square crown 8vo. uniform in size with "Thomson's Seasons illustrated by the Etching Club." 21s. cloth.

**MRS. HEY.—SYLVAN MUSINGS;**

Or, the Spirit of the Woods. By Mrs. Hey. Being a New Edition of "The Spirit of the Woods;" and consisting of Poetical Thoughts on Forest Trees, accompanied by Drawings of Blossoms and Foliage, beautifully coloured after Nature. Square crown 8vo. uniform in size with "Thomson's Seasons illustrated by the Etching Club." 21s. cloth.

**HINTS ON ETIQUETTE AND THE USAGES OF SOCIETY:**

With a Glance at Bad Habits. By *Αγαγός*. "Manners make the Man." New Edition, revised (with additions) by a Lady of Rank. Foolscap 8vo. 2s. 6d. cloth.

**HOARE.—A PRACTICAL TREATISE ON THE CULTIVATION OF THE GRAPE VINE ON OPEN WALLS.**

By Clement Hoare. New Edition. 8vo. 7s. 6d. cloth.

**HOARE.—A DESCRIPTIVE ACCOUNT OF A NEW METHOD OF PLANTING AND MANAGING THE ROOTS OF GRAPE VINES.**

By Clement Hoare, author of "A Treatise on the Cultivation of the Grape Vine on Open Walls." 12mo. 5s. cl.

**HOOK (DR. W. F.)—THE LAST DAYS OF OUR LORD'S MINISTRY;**

A Course of Lectures on the principal Events of Passion Week. By Walter Farquhar Hook, D.D., Vicar of Leeds, Prebendary of Lincoln, and Chaplain in Ordinary to the Queen. New Edition. Foolscap 8vo. 6s. cloth.

**HOOKEK.—KEW GARDENS;**

Or a Popular Guide to the Royal Botanic Gardens of Kew. By Sir William Jackson Hooker, K.H. D.C.L. F.R.A. & L.S. etc. etc. Director. New Edition; with numerous Wood-Engravings. 16mo. price 6d. sewed.

**HOOKEK.—THE BRITISH FLORA;**

Comprising the Phænogamous or Flowering Plants, and the Ferns. By Sir William Jackson Hooker, K.H. LL.D. F.R.A. and L.S. etc. New Edition (1850), with numerous Additions and Corrections by the Author and G. A. Walker Arnott, LL.D. M.A. F.L.S. and R.S. Ed. and Regius Professor of Botany in the University of Glasgow; with 12 Lithographic Plates, containing 173 Figures, illustrative of the Umbelliferous Plants, the Composite Plants, the Grasses, and the Ferns. 1 vol. foolscap 8vo. [Nearly ready.]

**HORNE (THE REV. T. H.)—AN INTRODUCTION TO THE CRITICAL STUDY AND KNOWLEDGE OF THE HOLY SCRIPTURES.**

By the Rev. Thomas Hartwell Horne, B.D. of St. John's College, Cambridge. New Edition, revised and corrected. 5 vols. 8vo. with Maps and Fac-similes, 3l. 3s. cloth; or 5l. bound in calf by Hayday.

**HORNE (THE REV. T. H.)—A COMPENDIOUS INTRODUCTION TO THE STUDY OF THE BIBLE.**

By the Rev. Thomas Hartwell Horne, B.D. of St. John's College, Cambridge. Being an Analysis of his "Introduction to the Critical Study and Knowledge of the Holy Scriptures." New Edition. 12mo. with Maps and Engravings, 9s. boards.

**HOWITT.—THE CHILDREN'S YEAR.**

By Mary Howitt. With Four Illustrations, engraved by John Absolon, from Original Designs by Anna Mary Howitt. Square 16mo. 5s. cloth.

**HOWITT.—THE BOY'S COUNTRY BOOK:**

Being the real Life of a Country Boy, written by Himself; exhibiting all the Amusements, Pleasures, and Pursuits of Children in the Country. Edited by William Howitt, author of "The Rural Life of England," etc. New Edition. Fcap. 8vo. with 40 Woodcuts, 6s. cloth.

**HOWITT.—VISITS TO REMARKABLE PLACES;**

Old Halls, Battle-Fields, and Scenes illustrative of Striking Passages in English History and Poetry. By William Howitt. New Edition. Medium 8vo. with 40 Woodcuts, 2s. cloth.

SECOND SERIES, chiefly in the Counties of DURHAM and NORTHUMBERLAND, with a Stroll along the BORDER. With upwards of 40 highly-finished Woodcuts, from Drawings made on the spot. Medium 8vo. 2s. cloth.

**HOWITT.—THE RURAL LIFE OF ENGLAND.**

By William Howitt. New Edition, corrected and revised. With Engravings on Wood by Bewick and Williams; uniform with "Visits to Remarkable Places." Medium 8vo. 2s. cloth.

**HOWITT.—THE RURAL AND DOMESTIC LIFE OF GERMANY:**

With Characteristic Sketches of its chief Cities and Scenery. Collected in a General Tour, and during a Residence in that Country in the Years 1840-42. By William Howitt, author of "The Rural Life of England," etc. Medium 8vo., with above 50 Woodcuts, 2s. cloth.

**HOWSON.—SUNDAY EVENING:**

Twelve Short Sermons for Family Reading. 1. The Presence of Christ; 2. Inward and Outward Life; 3. The Threefold Warning; 4. Our Father's Business; 5. Spiritual Murder; 6. The Duty of Amiability; 7. Honesty and Candour; 8. St. Peter and Cornelius; 9. The Midnight Traveller; 10. The Grave of Lazarus; 11. The Resurrection of the Body. By the Rev. J. S. Howson, M.A., Principal of the Collegiate Institution, Liverpool, and Chaplain to the Duke of Sutherland. Foolsap 8vo. 2s. 6d. cloth.

**HOWSON AND CONYBEARE.—THE LIFE AND EPISTLES OF ST.**

PAUL. By the Rev. J. S. Howson, M.A., and the Rev. W. J. Conybeare, M.A. 2 vols. 4to. very fully illustrated by W. H. Bartlett. [See p. 8.]

**HUDSON.—THE EXECUTOR'S GUIDE.**

By J. C. Hudson, Esq., late of the Legacy Duty Office, London; author of "Plain Directions for Making Wills," and "The Parent's Hand-Book." New Edition. Foolsap 8vo. 5s. cloth.

**HUDSON.—PLAIN DIRECTIONS FOR MAKING WILLS**

In conformity with the Law, and particularly with reference to the Act 7 Wm. IV. and 1 Vict. c. 26. To which is added, a clear Exposition of the Law relating to the Distribution of Personal Estate in the case of Intestacy; with two Forms of Wills, and much useful Information, etc. By J. C. Hudson, Esq. New Edition, corrected. Fcap. 8vo. 2s. 6d. cloth.

\*.\* *The above two works may be had in One volume, price 7s. cloth.*

**HUMBOLDT.—ASPECTS OF NATURE,**

In Different Lands and Different Climates; with Scientific Elucidations. By Alexander Von Humboldt. Translated, with the Author's sanction and co-operation, and at his express desire, by Mrs. Sabine. 16mo. 6s. cloth: or in 2 vols. 3s. 6d. each cloth; 2s. 6d. each sewed.

**BARON HUMBOLDT'S COSMOS;**

Or, a Sketch of a Physical Description of the Universe. Translated, with the Author's sanction and co-operation, under the superintendence of Lieutenant-Colonel Edward Sabine, F.R.S. For. Sec. R.S. New Edition. Vols. I. and II. 16mo. 3s. 6d. each cloth; 2s. 6d. each sewed: or in post 8vo. price 12s. each.

**HUMPHREYS.—A RECORD OF THE BLACK PRINCE;**

Being a Selection of such Passages in his Life as have been most quaintly and strikingly narrated by the Chroniclers of the Period. Embellished with highly-wrought Miniatures and Borderings, selected from various Illuminated MSS. referring to Events connected with English History. By Henry Noel Humphreys. Post 8vo. in a richly carved and deeply pierced binding, 21s.

**HUMPHREYS.—THE BOOK OF RUTH.**

From the Holy Scriptures. Embellished with brilliant coloured Borders, selected from some of the finest Illuminated MSS. in the British Museum, the Bibliothèque Nationale, Paris, the Soane Museum, etc.; and with highly-finished Miniatures. The Illuminations executed by Henry Noel Humphreys. Square foolscap 8vo. in deeply embossed leather covers, 21s.

**HUMPHREYS.—MAXIMS AND PRECEPTS OF THE SAVIOUR:**

Being a Selection of the most beautiful Christian Precepts contained in the Four Gospels; illustrated by a series of Illuminations of original character, founded on the Passages—"Behold the Fowls of the Air," etc., "Consider the Lilies of the Field," etc. The Illuminations executed by Henry Noel Humphreys. Square foolscap 8vo. 21s. richly bound in stamped calf; or 30s. in morocco, by Hayday.

**HUMPHREYS.—THE MIRACLES OF OUR SAVIOUR.**

With rich and appropriate Borders of original Design, a series of Illuminated Figures of the Apostles, from the Old Masters, six Illuminated Miniatures, and other Embellishments. The Illuminations executed by Henry Noel Humphreys. Square foolscap 8vo. in massive carved covers, 21s.; or bound in morocco, by Hayday, 30s.

**HUMPHREYS.—PARABLES OF OUR LORD.**

Richly Illuminated, with appropriate Borders, printed in colours and in black and gold; with a Design from one of the early German Engravers. The Illuminations executed by Henry Noel Humphreys. Square foolscap 8vo. 21s. in a massive carved binding; or 30s. bound in morocco.

**HUMPHREYS AND JONES.—THE ILLUMINATED BOOKS OF THE**

MIDDLE AGES: a series of Fac-similes of the most beautiful MSS. of the Middle Ages, printed in gold, silver, and colours, by Owen Jones; selected and described by Henry Noel Humphreys. Elegantly bound in antique calf: royal folio, 10l. 10s.; imperial folio (large paper), 16l. 16s.

**HUNT.—RESEARCHES ON LIGHT:**

An Examination of all the Phenomena connected with the Chemical and Molecular Changes produced by the Influence of the Solar Rays; embracing all the known Photographic Processes, and new Discoveries in the Art. By Robert Hunt, Keeper of Mining Records, Museum of Economic Geology. 8vo. with Plate and Woodcuts, 10s. 6d. cloth.

**JAMESON (MRS.)—LEGENDS OF THE MONASTIC ORDERS:**

Comprising the History of the Franciscans, as connected with the Revival of Art; Legends of those Royal Personages who died in the Religious Habit; and Notes on the Remains of English Legendary Art. By Mrs. Jameson, Author of "Sacred and Legendary Art," etc. Square crown 8vo. with numerous Illustrations. [Nearly ready.

\*• To be followed by "*Legends of the Madonna*," by the same Author, similarly illustrated.

**JAMESON (MRS.)—SACRED AND LEGENDARY ART.**

By Mrs. Jameson. With 16 Etchings by the Author, and numerous Wood Engravings. 2 vols. square crown 8vo. 42s. cloth.

"To all who have seen or who contemplate seeing the early art of Italy, these volumes will be as necessary a handbook as any of Murray's. Even to those who visit only our own National Gallery, Mrs. Jameson's essay will be interesting, for it will give them a vast quantity of information they did not possess before, and which will add incalculably to the pleasure with which they will inspect the pictures of the Old Masters—often perfectly unintelligible without such an explanation of them as is here given."—Critic.

**JEBB.—A LITERAL TRANSLATION OF THE BOOK OF PSALMS;**

Intended to illustrate their Poetical and Moral Structure. To which are added, Dissertations on the word "Selah," and on the Authorship, Order, Titles, and Poetical Features of the Psalms. By the Rev. John Jebb, A.M., Rector of Peterstow. 2 vols. 8vo. 21s. cloth.

**JEFFREY (LORD).—CONTRIBUTIONS TO THE EDINBURGH REVIEW.**

By Francis Jeffrey, late one of the Judges in the Court of Session in Scotland. 2d Edition. 3 vols. 8vo. 42s. cloth.

**BISHOP JEREMY TAYLOR'S ENTIRE WORKS:**

With the Life of Bishop Heber. Revised and corrected by the Rev. Charles Page Eden, Fellow of Oriel College, Oxford. Vols. II. III. IV. V. VI. and VII. 8vo. 10s. 6d. each, cloth.

\*• In course of publication in 10 vols. price half-a-guinea each. Vol. I. (the last in order of publication) will contain Bishop Heber's Life of Jeremy Taylor, extended by the Editor. [Vol. VIII. is in the press.

**JOHNSON.—THE WISDOM OF THE RAMBLER, ADVENTURER, AND**

IDLER. Comprising a Selection of 110 of the best Essays. By Samuel Johnson, LL.D. Foolscap 8vo. 7s. cloth.



**JOHNSON.—THE FARMER'S ENCYCLOPÆDIA,**  
And **DICTIONARY of RURAL AFFAIRS:** embracing all the recent Discoveries in Agricultural Chemistry; adapted to the comprehension of unscientific Readers. By Cuthbert W. Johnson, Esq., F.R.S. Barrister-at-Law, Editor of the "Farmers' Almanack," etc. 8vo. with Wood Engravings, 2l. 10s. cloth.

**JOHNSTON.—A NEW DICTIONARY OF GEOGRAPHY,**  
Descriptive, Statistical, Physical, and Historical: forming a complete General Gazetteer. By Alexander Keith Johnston, F.R.G.S. F.G.S., Geographer at Edinburgh in Ordinary to Her Majesty; author of "The Physical Atlas of Natural Phenomena," "The National Atlas of Commercial and Political Geography," and "The Atlas to Alison's History of Europe." 8vo.

**SIR ROBERT KANE.—ELEMENTS OF CHEMISTRY,**  
Theoretical and Practical; including the most Recent Discoveries and Applications of the Science of Medicine and Pharmacy to Agriculture and to Manufactures. By Sir Robert Kane, M.D. M.R.I.A. 2d Edition, corrected and greatly enlarged; illustrated by 230 Wood Engravings. In one large volume, 8vo. of about 1,100 pages, 28s. cloth.

**KAY.—THE SOCIAL CONDITION AND EDUCATION OF THE PEOPLE IN ENGLAND AND EUROPE:** shewing the results of the Primary Schools and of the Division of Landed Property in Foreign Countries. By Joseph Kay, Esq. M.A., of Trinity College, Cambridge; Barrister-at-Law; and late Travelling Bachelor of the University of Cambridge. 2 thick vols. post 8vo. 2ls. cloth.

**KEMBLE.—THE SAXONS IN ENGLAND:**  
A History of the English Commonwealth till the period of the Norman Conquest. By John Mitchell Kemble, M.A. F.C.P.S., etc. 2 vols. 8vo. 28s. cloth.

**KENT.—ALETHEIA;**  
Or, the Doom of Mythology. With other Poems. By William Charles Kent. Fcap. 8vo. 7s. 6d. cloth.

**KINDERSLEY.—THE VERY JOYOUS, PLEASANT, AND REFRESHING HISTORY** of the Feats, Exploits, Triumphs, and Achievements of the Good Knight, without Fear and without Reproach, the gentle Lord De Bayard. Set forth in English by Edward Cockburn Kindersley, Esq. With Ornamental Headings, and Frontispiece, by E. H. Wehnert. Square post 8vo. 9s. 6d. cloth.

**THE REV. DR. W. I. KIP.—THE EARLY CONFLICTS OF CHRISTIANITY.**  
Contents.—1. Judaism, 2. Grecian Philosophy; 3. The Licentious Spirit of the Age; 4. Barbarism; 5. The Pagan Mythology. By the Rev. Dr. W. Ingraham Kip, M.A., author of "The Christmas Holydays in Rome." Foolscep 8vo. 5s. cloth.

**THE REV. DR. W. I. KIP.—THE CHRISTMAS HOLYDAYS IN ROME.**  
By the Rev. W. Ingraham Kip, D.D. Edited by the Rev. W. Sewell, B.D. Fellow and Tutor of Exeter College, Oxford. New Edition. Foolscep 8vo. 5s. cloth.

**KIRBY AND SPENCE.—AN INTRODUCTION TO ENTOMOLOGY;**  
Or, Elements of the Natural History of Insects: comprising an account of noxious and useful Insects, of their Metamorphoses, Food, Stratagems, Habitations, Societies, Motions, Noises, Hybernation, Instinct, etc. By W. Kirby, M.A. F.R.S. & L.S. Rector of Barham; and W. Spence, Esq., F.R.S. & L.S. New Edition, enlarged. 2 vols. 8vo. 3ls. 6d. cloth.

**L. E. L.—THE POETICAL WORKS OF LETITIA ELIZABETH LANDON;**  
Comprising the IMPROVISATRICE, the VENETIAN BRACELET, the GOLDEN VIOLET, the TROUBADOUR, and other Poetical Remains. New Edition, uniform with Moore's "Songs, Ballads, and Sacred Songs;" with 2 Vignettes by Richard Doyle. 2 vols. 16mo. 10s. cloth; morocco, 21s.

\* Also an edition in 4 vols. foolscep 8vo. with Illustrations by Howard, etc. 28s. cloth; or bound in morocco, with gilt edges, 2l. 4s.

**LAING.—OBSERVATIONS ON THE SOCIAL AND POLITICAL STATE OF THE EUROPEAN PEOPLE IN 1848 AND 1849:** being the Second Series of "Notes of a Traveller." By Samuel Laing, Esq., author of "A Journal of a Residence in Norway," "A Tour in Sweden," the Translation of "The Heimskringla," and of "Notes of a Traveller on the Social and Political State of France, Prussia," etc. 8vo. 14s. cloth.

**LANDOR.—THE FOUNTAIN OF ARETHUSA.**  
By Robert Eyres Landor, M.A., author of "The Fawn of Scertulous," "The Impious Feast," "Tragedies, etc. 2 vols. post 8vo. 18s. cloth.



## LARDNER'S CABINET CYCLOPÆDIA;

Being a Series of Original Works on History, Biography, Natural Philosophy, Natural History, Literature, the Sciences, Arts, and Manufactures. By Bishop Thirlwall, Sir James Mackintosh, Sir John Herschel, Sir Walter Scott, Thomas Moore, Robert Soubey, and other Eminent Writers. Conducted and edited by Dr. Lardner.

The Series complete in One Hundred and Thirty-three Volumes, 39l. 18s. The Works separately, 6s. per volume.

*The Series comprises:—*

- |  |   |
|--|---|
| 1. Bell's History of Russia . . . . . 3 vols. 18s.   | 32. Keightley's Outlines of History . . . . . 1 vol. 6s.  |
| 2. Bell's Lives of British Poets . . . . . 2 vols. 12s.                                      | 33. Lardner's Treatise on Arithmetic . . . . . 1 vol. 6s.   |
| 3. Brewster's Treatise on Poets . . . . . 1 vol. 6s.   | 34. Lardner's Treat. on Geometry . . . . . 1 vol. 6s.   |
| 4. Cooley's History of Maritime and Inland Discovery . . . . . 3 vols. 18s.                  | 35. Lardner's Treatise on Heat . . . . . 1 vol. 6s.   |
| 5. Crowe's History of France . . . . . 3 vols. 18s.  | 36. Lardner's Treatise on Hydrostatics and Pneumatics . . . . . 1 vol. 6s.                            |
| 6. De Morgan's Treatise on Probabilities . . . . . 1 vol. 6s.                                | 37. Lardner and Walker's Electricity and Magnetism . . . . . 2 vols. 12s.                             |
| 7. De Sismondi's History of the Italian Republics . . . . . 1 vol. 6s.                       | 38. Mackintosh, Wallace, and Bell's History of England, 10 vols. 60s.                                 |
| 8. De Sismondi's Fall of the Roman Empire . . . . . 2 vols. 12s.                             | 39. Montgomery and Shelley's Lives of Italian, Spanish, and Portuguese Authors . . . . . 3 vols. 18s. |
| 9. Donovan's Treatise on Chemistry . . . . . 1 vol. 6s.                                      | 40. Moore's History of Ireland . . . . . 4 vols. 24s.   |
| 10. Donovao's Domestic Economy, 2 vols. 12s.   | 41. Nicolas's Chronology of History . . . . . 1 vol. 6s.  |
| 11. Dunham's History of Spain and Portugal . . . . . 5 vols. 30s.                            | 42. Phillips's Treat. on Geology . . . . . 2 vols. 12s.   |
| 12. Dunham's History of Denmark, Sweden, and Norway . . . . . 3 vols. 18s.                   | 43. Powell's History of Natural Philosophy . . . . . 1 vol. 6s.                                       |
| 13. Dunham's History of Poland . . . . . 1 vol. 6s.  | 44. Porter's Treatise on the Manufacture of Silk . . . . . 1 vol. 6s.                                 |
| 14. Dunham's History of the Germanic Empire . . . . . 3 vols. 18s.                           | 45. Porter's Treatise on the Manufacture of Porcelain and Glass . . . . . 1 vol. 6s.                  |
| 15. Dunham's History of Europe during the Middle Ages . . . . . 4 vols. 24s.                 | 46. Roscoe's Lives of British Lawyers . . . . . 1 vol. 6s.  |
| 16. Dunham's Lives of British Dramatists . . . . . 2 vols. 12s.                              | 47. Scott's History of Scotland . . . . . 2 vols. 12s.  |
| 17. Dunham's Lives of Early Writers of Great Britain . . . . . 1 vol. 6s.                    | 48. Shelley's Lives of French Authors . . . . . 2 vols. 12s.  |
| 18. Fergus's History of the United States . . . . . 2 vols. 12s.                             | 49. Shockard and Swainson's Treatise on Insects . . . . . 1 vol. 6s.                                  |
| 19. Fnsbroke's Grecian and Roman Antiquities . . . . . 2 vols. 12s.                          | 50. Southey's Lives of British Admirals . . . . . 5 vols. 30s.  |
| 20. Forster's Lives of the Statesmen of the Commonwealth . . . . . 5 vols. 30s.              | 51. Stebbing's History of the Church . . . . . 2 vols. 12s.   |
| 21. Forster, Mackintosh, and Courtenay's Lives of British Statesmen . . . . . 7 vols. 42s.   | 52. Stebbing's History of the Reformation . . . . . 2 vols. 12s.                                      |
| 22. Gleg's Lives of Military Commanders . . . . . 3 vols. 18s.                               | 53. Swainson's Preliminary Discourse on Natural History, 1 vol. 6s.                                   |
| 23. Grattan's History of the Netherlands . . . . . 1 vol. 6s.                                | 54. Swainson's Natural History and Classification of Animals . . . . . 1 vol. 6s.                     |
| 24. Henslow's Treatise on Botany . . . . . 1 vol. 6s.  | 55. Swainson's Habits and Instincts of Animals . . . . . 1 vol. 6s.                                   |
| 25. Herschel's Treatise on Astronomy . . . . . 1 vol. 6s.                                    | 56. Swainson's Quadrupeds . . . . . 1 vol. 6s.  |
| 26. Herschel's Preliminary Discourse on the Study of Natural Philosophy . . . . . 1 vol. 6s. | 57. Swainson's Birds . . . . . 2 vols. 12s.   |
| 27. History of Rome . . . . . 2 vols. 12s.   | 58. Swainson's Fish, Reptiles, etc. . . . . 2 vols. 12s.  |
| 28. History of Switzerland . . . . . 1 vol. 6s.  | 59. Swainson's Shells and Shellfish . . . . . 1 vol. 6s.  |
| 29. Holland's Treatise on the Manufactures in Metal . . . . . 3 vols. 18s.                   | 60. Swainson's Animals in Menageries . . . . . 1 vol. 6s.   |
| 30. James's Lives of Foreign Statesmen . . . . . 5 vols. 30s.                                | 61. Swainson's Taxidermy and Bibliography . . . . . 1 vol. 6s.  |
| 31. Kater and Lardner's Treatise on Mechanics . . . . . 1 vol. 6s.                           | 62. Thirlwall's History of Greece . . . . . 8 vols. 48s.  |

**LATHAM.—ON DISEASES OF THE HEART.**

Lectures on Subjects connected with Clinical Medicine; comprising Diseases of the Heart. By P. M. Latham, M.D. Physician Extraordinary to the Queen; and late Physician to St. Bartholomew's Hospital. New Edition. 2 vols. 12mo. 16s. cloth.

**LEE.—TAXIDERMY;**

Or, the Art of Collecting, Preparing, and Mounting Objects of Natural History. For the use of Museums and Travellers. By Mrs R. Lee. New Edition, improved; with an account of a Visit to Walton Hall, and Mr. Waterton's Method of Preserving Animals. Fcap. 8vo. with Woodcuts, 7s.

**LEE.—ELEMENTS OF NATURAL HISTORY; OR, FIRST PRINCIPLES**

OF ZOOLOGY. For the Use of Schools and Young Persons; comprising the Principles of Classification, interspersed with amusing and instructive Accounts of the most remarkable Animals. By Mrs. R. Lee. New Edition, revised and enlarged; with numerous additional Woodcuts. Foolscap 8vo. 7s. 6d. cloth.

**LESLIE (C.R.)—MEMOIRS OF THE LIFE OF JOHN CONSTABLE, ESQ.**

R. A. Composed chiefly of his Letters. By C. R. Leslie, R. A. Second Edition, with further Extracts from his Correspondence, two Portraits (one from a new Sketch, by Mr. Leslie), and a Plate of "Spring," engraved by Lucas. Square crown 8vo. 21s. cloth.

**LETTERS ON HAPPINESS.**

By the Authoress of "Letters to My Unknown Friends," "Twelve Years Ago, a Tale," "Some Passages from Modern History," and "Discipline." Foolscap 8vo.

**LETTERS TO MY UNKNOWN FRIENDS.**

By a Lady. Third Edition. Foolscap 8vo. 6s. cloth.

**LINDLEY.—AN INTRODUCTION TO BOTANY.**

By Prof. J. Lindley, Ph.D., F.R.S. L.S. etc. New Edition, with Corrections and numerous Additions. 2 vols. 8vo. with Six Plates and numerous Woodcuts, 24s. cloth.

**LINDLEY.—A SYNOPSIS OF THE BRITISH FLORA,**

Arranged according to the Natural Orders. By Professor John Lindley, Ph. D., F.R.S., etc. New Edition, with numerous Additions and Improvements. 12mo. 10s. 6d. cloth.

**LINDLEY.—THE THEORY OF HORTICULTURE;**

Or, an Attempt to Explain the Principal Operations of Gardening upon Physiological Principles. By John Lindley, Ph.D. F.R.S. 8vo. with Illustrations on Wood, 12s. cloth.

**LINWOOD (W.)—ANTHOLOGIA OXONIENSIS;**

Sive, Florilegium e lusibus poeticis diversorum Oxoniensium Græcis et Latinis decerptum. Curante Gulielmo Linwood, M.A. Ædis Christi Alummo. 8vo. 14s. cloth.

**LORIMER.—LETTERS TO A YOUNG MASTER MARINER**

On some Subjects connected with his Calling. By the late Charles Lorimer. A New Edition. Foolscap 8vo. 5s. 6d. cloth.

**LOUDON.—THE AMATEUR GARDENER'S CALENDAR;**

Being a Monthly Guide, as to what should be avoided as well as what should be done in a Garden in each Month: with plain Rules *how to do* what is requisite; Directions for laying out and planting Kitchen and Flower Gardens, Pleasure Grounds, and Shrubberies; and a short account, in each Month, of the Quadrupeds, Birds, and Insects, then most injurious to Gardens. By Mrs. Loudon. 16mo. with numerous Wood Engravings, 7s. 6d. cloth.

**LOUDON.—THE LADY'S COUNTRY COMPANION;**

Or, How to Enjoy a Country Life Rationally. By Mrs. Loudon, author of "Gardening for Ladies," etc. New Edition. Foolscap 8vo., with Plate and Woodcuts, 7s. 6d. cloth.

**LOUDON'S SELF-INSTRUCTION FOR YOUNG GARDENERS,**

Foresters, Bailiffs, Land Stewards, and Farmers; in Arithmetic, Book-keeping, Geometry, Mensuration, Practical Trigonometry, Mechanics, Land-Surveying, Levelling, Planning and Mapping, Architectural Drawing, and Isometrical Projection and Perspective; with Examples shewing their applications to Horticultural and Agricultural Purposes. With a Portrait of Mr. Loudon, and a Memoir by Mrs. Loudon. 8vo. with Wood Engravings, 7s. 6d. cloth.

**LOUDON'S ENCYCLOPÆDIA OF TREES AND SHRUBS;**

Being the "Arboretum et Fruticetum Britannicum" abridged: containing the Hardy Trees and Shrubs of Great Britain, Native and Foreign, scientifically and popularly described: with their Propagation, Culture, and Uses in the Arts. 8vo. with upwards of 2,000 Engravings on Wood, 2l. 10s. cloth.

**LOUDON'S ENCYCLOPÆDIA OF GARDENING;**

Comprising the Theory and Practice of Horticulture, Floriculture, Arboriculture, and Landscape Gardening: including all the latest Improvements; a General History of Gardening in all Countries; and a Statistical View of its Present State; with Suggestions for its Future Progress in the British Isles. By J. C. Loudon, F.L.S. H.S., etc. Illustrated with many hundred Engravings on Wood by Branston. An entirely New Edition (1850), corrected throughout and considerably improved by Mrs. Loudon. In One large Volume, 8vo. 50s. cloth.

\* \* \* *The present New Edition is also in course of publication in Ten Monthly Parts, price 5s. each, of which the First Two are now ready.*

**LOUDON'S ENCYCLOPÆDIA OF AGRICULTURE;**

Comprising the Theory and Practice of the Valuation, Transfer, Laying-out, Improvement, and Management of Landed Property, and of the cultivation and economy of the Animal and Vegetable Productions of Agriculture, including all the latest improvements. Fifth Edition. 8vo. with upwards of 1,100 Engravings on Wood, by Branston, 2l. 10s. cloth.

**LOUDON'S ENCYCLOPÆDIA OF PLANTS;**

Including all the Plants which are now found in, or have been introduced into, Great Britain; giving their Natural History, accompanied by such Descriptions, Engraved Figures, and Elementary Details, as may enable a beginner, who is a mere English reader, to discover the name of every Plant which he may find in flower, and acquire all the information respecting it which is useful and interesting. By J. C. Loudon, F.L.S., etc. The Specific Characters by an Eminent Botanist; the Drawings by J. D. C. Sowerby, F.L.S. A new Edition, with a new Supplement and a new Index. 8vo. with nearly 10,000 Wood Engravings, 73s. 6d. cloth.

**LOUDON'S ENCYCLOPÆDIA OF COTTAGE, FARM, AND VILLA**

ARCHITECTURE and FURNITURE. Containing Designs for Cottages, Villas, Farm Houses, Farmhouses, Country Inns, Public Houses, Parochial Schools, etc.; with the requisite Fittings-up, Fixtures, and Furniture, and appropriate Offices, Gardens, and Garden Scenery: each Design accompanied by Analytical and Critical Remarks. By J. C. Loudon, F.L.S. etc. New Edition, Edited by Mrs. Loudon. 8vo. with more than 2,000 Engravings on Wood, 63s. cloth.

**LOUDON'S HORTUS BRITANNICUS;**

Or, Catalogue of all the Plants indigenous to or introduced into Britain. An entirely New Edition (1850), corrected throughout: with a Supplement, including all the New Plants down to March, 1850; and a New General Index to the whole Work. Edited by Mrs. Loudon and W. H. Baxter, Esq. 8vo. *(Nearly ready.)*

**LOUDON'S HORTUS LIGNOSUS LONDINENSIS;**

Or, a Catalogue of all the Ligneous Plants cultivated in the neighbourhood of London. To which are added their usual Prices in Nurseries. 8vo. 7s. 6d. cloth.

**LOW.—ON LANDED PROPERTY, AND THE ECONOMY OF ESTATES;**

Comprehending the Relations between Landlord and Tenant, and the Principles and Forms of Leases; of Farm Buildings, Enclosures, Drains, Embankments, Roads, and other Rural Works, Minerals, and Woods. By David Low, Esq. F.R.S.E. etc., author of "Elements of Practical Agriculture," etc. 8vo. with numerous Wood Engravings, 21s. cloth.

**LOW.—ON THE DOMESTICATED ANIMALS OF GREAT BRITAIN,**

Comprehending the Natural and Economical History of the Species and Breeds; Illustrations of the Properties of External Form; and Observations on the Principles and Practice of Breeding. By David Low, Esq., F.R.S.E., Professor of Agriculture in the University of Edinburgh, etc.; author of "Elements of Practical Agriculture," etc. 8vo. with Engravings on Wood, 25s. cloth.

**LOW.—ELEMENTS OF PRACTICAL AGRICULTURE;**

Comprehending the Cultivation of Plants, the Husbandry of the Domestic Animals, and the Economy of the Farm. By David Low, Esq. F.R.S.E., Professor of Agriculture in the University of Edinburgh. New Edition. 8vo. with an entirely new set of above 200 Woodcuts, 21s. cloth.

**MACAULAY.—THE HISTORY OF ENGLAND,**

From the Accession of James II. By Thomas Babington Macaulay. New Edition. Vols. I. and II. 8vo. 32s. cloth.



**MACAULAY.—CRITICAL AND HISTORICAL ESSAYS CONTRIBUTED TO THE EDINBURGH REVIEW.** By Thomas Babington Macaulay. New Edition, complete in One Volume; with Portrait by E. U. Eddis, engraved in Line by G. W. Greatbach, and Vignette. Square crown 8vo: 21s. cloth; 30s. calf extra, by Hayday. Or in 3 vols. 8vo. 36s. cloth.

**MACAULAY.—LAYS OF ANCIENT ROME.**

With "Ivry" and "The Armada." By Thomas Babington Macaulay. New Edition. 16mo. 4s. 6d. cloth; morocco, 10s. 6d. (bound by Hayday).

**MR. MACAULAY'S LAYS OF ANCIENT ROME.**

With numerous Illustrations, Original and from the Antique, drawn on Wood by George Scharf, jun.; and engraved by Samuel Williams. New Edition. Fcp. 4to. 21s. boards; morocco, 42s. (bound by Hayday).

**MACKAY (CHARLES).—THE SCENERY AND POETRY OF THE ENGLISH LAKES: a Summer Ramble.** By Charles Mackay, Esq. LL.D. author of "Legends of the Isles," "The Salamandrine," "The Thames and its Tributaries," etc. 8vo. with beautiful Wood Engravings, from Original Sketches, 14s. cloth.

**MACKINTOSH'S (SIR JAMES) MISCELLANEOUS WORKS;**

Including his contributions to The EDINBURGH REVIEW. Edited by Robert James Mackintosh, Esq. 3 vols. 8vo. 42s. cloth.

**M'CULLOCH.—A DICTIONARY, GEOGRAPHICAL, STATISTICAL, AND HISTORICAL, of the various Countries, Places, and Principal Natural Objects in the World.** By J. R. M'Culloch, Esq. Illustrated with Six large Maps. New Edition (1850), corrected and in part re-written; with a Supplement. In two thick volumes, 8vo.

\*.\* In course of publication in TWELVE MONTHLY PARTS, each containing as much letter-press as a large 8vo. volume. Price 5s. each.

**M'CULLOCH.—A DICTIONARY, PRACTICAL, THEORETICAL, AND HISTORICAL, OF COMMERCE, AND COMMERCIAL NAVIGATION.** By J. R. M'Culloch, Esq. A New Edition (1850), corrected, enlarged, and improved; with a Supplement. 8vo. with Maps and Plans, 50s. cloth; or 55s. strongly half-bound in russia.

\*.\* A SUPPLEMENT to the last Edition, published in 1849, may be had separately, price 4s. 6d. sewed.

**M'CULLOCH.—AN ACCOUNT, DESCRIPTIVE, AND STATISTICAL, OF the BRITISH EMPIRE; exhibiting its Extent, Physical Capacities, Population, Industry, and Civil and Religious Institutions.** By J. R. M'Culloch, Esq. 3d Edition, corrected, enlarged, and greatly improved. 2 thick vols. 8vo. 42s. cloth.

**M'CULLOCH.—A TREATISE ON THE PRINCIPLES AND PRACTICAL INFLUENCE OF TAXATION AND THE FUNDING SYSTEM.** By J. R. M'Culloch, Esq. 8vo. 10s. cloth.

**MADAME DE MALGUET:**

A Tale of 1820. 3 vols. post 8vo. 31s. 6d. boards.

**MAITLAND.—THE APOSTLES' SCHOOL OF PROPHETIC INTERPRETATION: with its History to the Present Time.** By Charles Maitland, author of "The Church in the Catacombs." 8vo. 12s. cloth.

**MAITLAND.—THE CHURCH IN THE CATACOMBS:**

A Description of the Primitive Church of Rome, illustrated by its Sepulchral Remains. By Charles Maitland. New Edition, revised. 8vo. with numerous Engravings on Wood. 14s.

**MARCET.—CONVERSATIONS ON CHEMISTRY;**

In which the Elements of that Science are familiarly Explained and Illustrated by Experiments. By Jane Marcet. New Edition, corrected. 2 vols. foolscap 8vo. 14s. cloth.

**MARCET.—CONVERSATIONS ON NATURAL PHILOSOPHY;**

In which the Elements of that Science are familiarly explained, and adapted to the comprehension of Young Persons. By Jane Marcet. New Edition, enlarged and corrected. Fcap. 8vo. with 23 Plates, 10s. 6d. cloth.



**MARCEZ.—CONVERSATIONS ON POLITICAL ECONOMY;**

In which the Elements of that Science are familiarly explained. By Jane Marcet. New Edition, revised and enlarged. Foolscap 8vo. 7s. 6d. cloth.

**MARCEZ.—CONVERSATIONS ON VEGETABLE PHYSIOLOGY;**

Comprehending the Elements of Botany, with their application to Agriculture. By Jane Marcet. New Edition. Foolscap 8vo. with Four Plates, 9s. cloth.

**MARCEZ.—CONVERSATIONS ON LAND AND WATER.**

By Jane Marcet. New Edition revised and corrected. Foolscap 8vo. with coloured Map shewing the comparative Altitude of Mountains, 5s. 6d. cloth.

**MARRYAT.—BORNEO AND THE EAST INDIAN ARCHIPELAGO.**

By Francis S. Marryat, late Midshipman of H.M.S. Samarang, Surveying Vessel, With many Drawings of Costume and Scenery, from Original Sketches made on the spot by Mr. Marryat. Imperial 8vo. with numerous Lithographic Plates and Wood Engravings, 31s. 6d.

**MARRYAT (CAPT.).—MASTERMAN READY;**

Or, the Wreck of the Pacific. Written for Young People. By Captain Marryat, C.B. author of "Peter Simple," etc. 3 vols. fcap. 8vo. with numerous Engravings on Wood, 22s. 6d. cloth.

**MARRYAT.—THE PRIVATEER'S—MAN ONE HUNDRED YEARS AGO.**

By Captain F. Marryat, C.B. author of "Peter Simple," "Masterman Ready," etc. 2 vols. fcap. 8vo. 12s. cloth.

**MARRYAT.—THE MISSION;**

Or, Scenes in Africa. Written for Young People. By Captain Marryat, C.B., author of "Peter Simple," "Masterman Ready," etc. 2 vols. fcap. 8vo. 12s. cloth.

**MARRYAT.—THE SETTLERS IN CANADA.**

Written for Young People. By Captain Marryat, C.B. author of "Peter Simple," "Masterman Ready," etc. New Edition. Fcap. 8vo. with two Illustrations, 7s. 6d. cloth.

**MATTEUCCI.—LECTURES ON THE PHYSICAL PHENOMENA OF**

LIVING BEINGS. By Signor Carlo Matteucci, Professor of the University of Pisa. Translated under the superintendence of J. Pereira, M.D. F.R.S. Vice-President of the Royal Medical and Chirurgical Society. 12mo. 9s. cloth.

**MAUNDER.—THE SCIENTIFIC AND LITERARY TREASURY:**

A New and Popular Encyclopædia of Science and the Belles Lettres; including all Branches of Science, and every Subject connected with Literature and Art. The whole written in a familiar style, adapted to the comprehension of all persons desirous of acquiring information on the subjects comprised in the work, and also adapted for a Manual of convenient Reference to the more instructed. By Samuel Maunder. New Edition. Fcap. 8vo. 10s. cloth; bound in roan, 12s.

**MAUNDER'S TREASURY OF HISTORY;**

Comprising a General Introductory Outline of Universal History, Ancient and Modern, and a Series of separate Histories of every principal Nation that exists; developing their Rise, Progress, and Present Condition, the Moral and Social Character of their respective Inhabitants, their Religion, Manners, and Customs, etc. etc. New Edition. Foolscap 8vo. 10s. cloth; bound in roan, 12s.

**MAUNDER'S TREASURY OF NATURAL HISTORY;**

Or, a Popular Dictionary of Animated Nature: in which the Zoological Characteristics that distinguish the different Classes, Genera, and Species are combined with a variety of interesting Information illustrative of the Habits, Instincts, and General Economy of the Animal Kingdom. To which are added, a Syllabus of Practical Taxidermy, and a Glossarial Appendix. Embellished with 900 Engravings on Wood, from Drawings made expressly for this Work. New Edition. Fcap. 8vo. 10s. cloth; bound in roan, 12s.

**MAUNDER'S TREASURY OF KNOWLEDGE,**

And LIBRARY OF REFERENCE: Comprising an English Grammar; Tables of English Verbal Distinctions; Proverbs, Terms, and Phrases, in Latin, Spanish, French, and Italian, translated; new and enlarged English Dictionary; Directions for Pronunciation; new Universal Gazetteer; Tables of Population and Statistics; List of Cities, Boroughs, and Market Towns in the United Kingdom; Regulations of the General Post-Office; List of Foreign Animal, Vegetable, and Mineral Productions; compendious Classical Dictionary; Scripture Proper Names accented, and Christian Names of Men and Women; with Latin Maxims translated; List of Abbreviations; Chronology and History; compendious Law Dictionary; Abstract of Tax Acts; Interest and other Tables; Forms of Epistolary Address; Tables of Precedency; Synopsis of the British Peerage; and Tables of Number, Money, Weights and Measures. 15th Edition, revised throughout and greatly enlarged. Foolscap 8vo. 10s. cloth; bound in roan, 12s.

**MAUNDER'S BIOGRAPHICAL TREASURY :**

Consisting of Memoirs, Sketches, and brief Notices of above 12,000 Eminent Persons of all Ages and Nations, from the Earliest Period of History; forming a new and complete Dictionary of Universal Biography. New Edition, revised throughout; with a copious Supplement. Foolscap 8vo. 10s. cloth; bound in roan, 12s.

**MEMOIRS OF THE GEOLOGICAL SURVEY OF GREAT BRITAIN,**

And of the Museum of Economic Geology in London. Published by order of the Lords Commissioners of Her Majesty's Treasury. Vol. I. royal 8vo. with Woodcuts and 9 Plates, (seven coloured), 21s. cloth; and Vol. II. in two thick Parts, with 63 Plates (three coloured) and numerous Woodcuts, 42s. cloth, or, separately, 21s. each Part.—Also,

**BRITISH ORGANIC REMAINS;** consisting of Plates and Figures engraved on Steel, with descriptive Letterpress, and forming a portion of the Memoirs of the Geological Survey. Decades I. and II. royal 8vo. 2s. 6d. each, or royal 4to. 4s. 6d. each.

**MIRIVALE.—A HISTORY OF THE ROMANS UNDER THE EMPIRE.**

By the Rev. Charles Mirivale, late Fellow and Tutor of St. John's College, Cambridge. Vols. I. and II. 8vo. 28s. cloth.

**MILNER (REV. J. AND I.)—THE HISTORY OF THE CHURCH OF**

**CHRIST.** By the Rev. Joseph Milner, A.M. With Additions and Corrections by the late Rev. Isaac Milner, D.D. F.R.S. A New Edition, revised, with additional Notes, by the Rev. Thomas Grantham, B.D., Chaplain to the Bishop of Kildare. 4 vols. 8vo. 52s. cloth.

**MITCHELL.—JOURNAL OF AN EXPEDITION INTO THE INTERIOR OF**

**TROPICAL AUSTRALIA,** in Search of a Route from Sydney to the Gulf of Carpentaria. By Lieut.-Colonel Sir T. L. Mitchell, Knt. D.C.L. Surveyor-General of New South Wales, and late elective Member of the Legislative Council of that Colony. 8vo. with Maps, Views, and Engravings of Objects of Natural History, 21s. cloth.

**MONTGOMERY'S (JAMES) POETICAL WORKS.**

With some additional Poems, and the Author's Autobiographical Prefaces. A New Edition, complete in One Volume, uniform with Southey's "The Doctor," etc. and "Commonplace Book;" with Portrait and Vignette. Square crown 8vo. 10s. 6d. cloth; morocco, 21s. Or in 4 vols. foolscap 8vo. with Portrait, and seven other Plates, 20s. cloth; bound in morocco, 17. 16s.

**MONTGOMERY.—COD AND MAN.**

By the Rev. R. Montgomery, M.A. Oxou., author of "The Gospel in Advance of the Age," "The Christian Life," etc. 8vo. [Nearly ready.]

**MOORE.—HEALTH, DISEASE, AND REMEDY,**

Familiarly and practically considered in a few of their Relations to the Blood. By George Moore, M.D., Member of the Royal College of Physicians, etc., author of "The Power of the Soul over the Body," etc. Post 8vo. 7s. 6d. cloth.

**MOORE.—THE POWER OF THE SOUL OVER THE BODY,**

Considered in relation to Health and Morals. By George Moore, M.D. Member of the Royal College of Physicians, London, etc. New Edition. Post 8vo. 7s. 6d. cloth.

**MOORE.—THE USE OF THE BODY IN RELATION TO THE MIND.**

By George Moore, M.D. Member of the Royal College of Physicians, London, etc. New Edition. Post 8vo. 9s. cloth.

**MOORE.—MAN AND HIS MOTIVES.**

By George Moore, M.D. Member of the Royal College of Physicians, London, etc. New Edition. Post 8vo. 8s. cloth.

**MOORE'S POETICAL WORKS;**

Containing the Author's recent Introduction and Notes. Complete in One Volume, uniform with Lord Byron's Poems. Medium 8vo. with Portrait and Vignette, 17. 1s. cloth; or 42s. bound in morocco, by Hayday. Or in 10 vols. foolscap 8vo. with Portrait, and 19 Plates, 21. 10s. cloth; morocco, 47. 10s.

**THOMAS MOORE'S SONGS, BALLADS, AND SACRED SONGS.**

First collected Edition, uniform with the new Edition of Moore's "Irish Melodies" and "Lalla Rookh;" with Vignette by Richard Doyle. 16mo. 5s. cloth; or 12s. 6d. bound in morocco, by Hayday.

**MOORE'S IRISH MELODIES.**

New Edition, uniform in size with the smaller Edition of Mr. Macaulay's "Lays of Ancient Rome." With the Autobiographical Preface from the Collective Edition of Mr. Moore's Poetical Works, and a Vignette by D. Maclise, R.A. 16mo. 5s. cloth; 12s. 6d. bound in morocco, by Hayday. Or in foolscap 8vo. with Vignette by Corbould, 10s. cloth; bound in morocco, 13s. 6d.

**MOORE'S IRISH MELODIES.**

Illustrated by D. Maclise, R.A. Imperial 8vo. with 161 Designs, engraved on Steel, 3l. 3s. boards; or 4l. 14s. 6d. bound in morocco, by Hayday. Proof Impressions (only 200 copies printed, of which a few remain), 6l. 6s. boards.

**MOORE'S LALLA ROOKH: AN ORIENTAL ROMANCE.**

New Edition, uniform in size with the smaller Edition of Mr. Macaulay's "Lays of Ancient Rome." With the Autobiographical Preface from the Collective Edition of Mr. Moore's Poetical Works, and a Vignette by D. Maclise, R.A. 16mo. 5s. cloth; 12s. 6d. bound in morocco, by Hayday. Or in foolscap 8vo. with 4 Plates, by Westall, 10s. 6d. cloth; or 14s. bound in morocco.

**MOORE'S LALLA ROOKH: AN ORIENTAL ROMANCE.**

New Edition. Medium 8vo. illustrated with 13 fine Engravings, 21s. cloth; morocco, 35s.; with India Proof Plates, 42s. cloth.

**MORELL.—THE PHILOSOPHY OF RELIGION.**

By J. D. Morell, M.A., author of an Historical and Critical "View of the Speculative Philosophy of Europe in the Nineteenth Century." 8vo. 12s. cloth.

**MOSELEY.—ILLUSTRATIONS OF PRACTICAL MECHANICS.**

By the Rev. H. Moseley, M.A., Professor of Natural Philosophy and Astronomy in King's College, London; author of "The Mechanical Principles of Engineering and Architecture." New Edition. Fcap. 8vo. with Woodcuts, 8s. cloth.

**MOSELEY.—THE MECHANICAL PRINCIPLES OF ENGINEERING AND ARCHITECTURE.**

By the Rev. H. Moseley, M.A. F.R.S., Professor of Natural Philosophy and Astronomy in King's College, London; and author of "Illustrations of Practical Mechanics," etc. 8vo. with Woodcuts and Diagrams, 1l. 4s. cloth.

**MOSHEIM'S ECCLESIASTICAL HISTORY,**

Ancient and Modern. Translated, with copious Notes, by James Murdock, D.D. New Edition, revised, and continued, by the Rev. Henry Soames, M.A. 4 vols. 8vo. 48s. cloth.

**MURE.—A CRITICAL HISTORY OF THE LANGUAGE AND LITERATURE OF ANCIENT GREECE.**

By William Mure, M.P., of Caldwell. 3 vols. 8vo. 36s. cloth.

**MURRAY.—AN ENCYCLOPÆDIA OF GEOGRAPHY;**

Comprising a complete Description of the Earth: exhibiting its Relation to the Heavenly Bodies, its Physical Structure, the Natural History of each Country, and the Industry, Commerce, Political Institutions, and Civil and Social State of all Nations. By Hugh Murray, F.R.S.E. New Edition; with 82 Maps, and upwards of 1,000 other Wood Engravings. In One large Volume, 8vo. 3l. cloth.

**NECKER DE SAUSSURE.—PROGRESSIVE EDUCATION;**

Or, Considerations on the Course of Life. Translated and Abridged from the French of Madame Necker De Saussure, by Miss Holland. 3 vols. foolscap 8vo. 19s. 6d. cloth.

\*.\* Separately—Vols. I. and II. 12s.; Vol. III. 7s. 6d.

**NEALE.—THE CLOSING SCENE;**

Or, Christianity and Infidelity contrasted in the Last Hours of Remarkable Persons. By the Rev. Erskine Neale, M.A., Rector of Kirton, Suffolk; author of "The Bishop's Daughter," "Self-Sacrifice," "The Life-Book of a Labourer," etc. 2 vols. fcap. 8vo. 13s. cloth.

\*.\* Separately—Vol. I. (First Series), 6s.; Vol. II. (Second Series), 7s.

**NEWMAN.—DISCOURSES ADDRESSED TO MIXED CONGREGATIONS.**

By John Henry Newman, Priest of the Oratory of St. Philip Nerl. Second Edition. 8vo. 12s. cloth.



**OSBORNE.—OCEANUS;**

Or, a Peaceful Progress o'er the Unpathed Sea. By Mrs. David Osborne. With Five Illustrations, engraved on Wood from Designs by A. Cooper, R.A. Square 12mo. 7s. 6d. cloth.  
 \* \* Her Majesty the Queen has been graciously pleased to accept and acknowledge a copy of this Work for the use of the Royal Children.

**OWEN JONES.—FLOWERS AND THEIR KINDRED THOUGHTS:**

A Series of Stanzas. By Mary Anne Bacon, author of "Fruits from the Garden and the Field." With beautiful Illustrations of Flowers, designed and printed in Colours by Owen Jones. Imperial 8vo. 3ls. 6d. elegantly bound.

**OWEN JONES.—FRUITS FROM THE GARDEN AND THE FIELD.**

A Series of Stanzas. By Mary Anne Bacon, author of "Flowers and their kindred Thoughts." With beautiful Illustrations of Fruit, designed and printed in Colours by Owen Jones. Imperial 8vo. 3ls. 6d. elegantly bound.

**OWEN JONES'S ILLUMINATED EDITION OF GRAY'S ELEGY.**

GRAY'S ELEGY, WRITTEN IN A COUNTRY CHURCHYARD. Illuminated, in the Missal style, by Owen Jones, Architect. Imperial 8vo. 3ls. 6d. elegantly bound.

**OWEN JONES'S ILLUMINATED EDITION OF THE SERMON ON THE MOUNT.**

THE SERMON ON THE MOUNT. Printed in Gold and Colours, in the Missal style; with Ornamental Borders by Owen Jones, Architect; and an Illuminated Frontispiece by W. Boxall, Esq. New Edition. Square foolscap 8vo., in rich silk covers, 21s.; or bound in morocco, by Hayday, 25s.

**OWEN JONES'S ILLUMINATED EDITION OF THE MARRIAGE SERVICE.**

THE FORM OF SOLEMNIZATION OF MATRIMONY. From "The Book of Common Prayer." Illuminated, in the Missal style, by Owen Jones. Square 18mo. 21s. elegantly bound in white calf.

**OWEN JONES'S ILLUMINATED EDITION OF THE PREACHER.**

The Words of the Preacher, Son of David, King of Jerusalem. From the Holy Scriptures. Being the Twelve Chapters of the Book of Ecclesiastes, elegantly illuminated, in the Missal style, by Owen Jones. Imperial 8vo. in very massive carved covers, 42s.; or handsomely bound in calf, 31s. 6d.

**OWEN JONES'S ILLUMINATED EDITION OF SOLOMON'S SONG.**

THE SONG OF SONGS, WHICH IS SOLOMON'S. From the Holy Scriptures. Being the Six Chapters of the Book of the Song of Solomon, richly illuminated, in the Missal style, by Owen Jones. Elegantly bound in relieve leather. Imperial 16mo. 21s.

**OWEN JONES'S TRANSLATION OF D'ACINCOURT'S HISTORY OF ART.**

THE HISTORY OF ART, BY ITS MONUMENTS, from its Decline in the Fourth Century to its Restoration in the Sixteenth. Translated from the French of Seroux d'Agincourt, by Owen Jones, Architect. In 3,335 Subjects, engraved on 323 Plates. Vol. I.—Architecture, 73 Plates; Vol. II.—Sculpture, 51 Plates; Vol. III.—Painting, 204 Plates. 3 vols. royal folio, 5l. 5s. sewed.

**OWEN.—LECTURES ON THE COMPARATIVE ANATOMY AND PHYSIOLOGY OF THE INVERTEBRATE ANIMALS,**

delivered at the Royal College of Surgeons in 1843. By Richard Owen, F.R.S. Hunterian Professor to the College. From Notes taken by William White Cooper, M.R.C.S. and revised by Professor Owen. With Glossary and Index. 8vo. with nearly 140 Woodcuts, 14s. cloth.

**OWEN.—LECTURES ON THE COMPARATIVE ANATOMY AND PHYSIOLOGY OF THE VERTEBRATE ANIMALS,**

delivered at the Royal College of Surgeons in 1844 and 1846. By Richard Owen, F.R.S. Hunterian Professor to the College. In 2 vols. Vol. I. 8vo. with numerous Woodcuts, 14s. cloth.

**PALEY'S EVIDENCES OF CHRISTIANITY; AND HORÆ PAULINÆ.**

A New Edition, with Notes, an Analysis, and a Selection of Papers from the Senate-House and College Examination Papers. Designed for the use of Students in the University. By Robert Potts, M.A. Trinity College, Cambridge. 8vo. 10s. 6d. cloth.

**PARKES.—DOMESTIC DUTIES;**

Or, Instructions to Young Married Ladies on the Management of their Households and the Regulation of their Conduct in the various Relations and Duties of Married Life. By Mrs. W. Parkes. New Edition. Foolscap 8vo. 9s. cloth.



**PASCAL.—THE PROVINCIAL LETTERS OF PASCAL :**

With an "Essay on Pascal, considered as a Writer and Moralist." By M. Villemaio, Peer of France, late Minister of Public Instruction, etc. Newly Translated from the French, with Memoir, Notes, and Appendix, by George Pearce, Esq. Post 8vo. 8s. 6d. cloth.

**PASCAL.—THE MISCELLANEOUS WRITINGS OF PASCAL.**

Consisting of Correspondence with Relatives and Friends; Letter on the Death of his Father, in a complete state, from original Sources; Philosophical Treatises; Discourse on the "Passion of Love" (lately discovered); Essay on the Art of Persuasion, and Notes on the "Eloquence and Style"; Conversations—on the Condition of the Great, etc.; Detached Thoughts and Notes, etc. etc.: the greater Part never before published in this Country, and large Portions from original Manuscripts. Arranged and Translated from the French Edition of M. P. Faugère, with Introduction, Editorial Notices, Notes, etc., by George Pearce, Esq. Post 8vo. 8s. 6d. cloth.

**PASCAL'S THOUGHTS ON RELIGION, AND EVIDENCES OF CHRISTIANITY.**

Newly translated and arranged, with large Additions, from Original Manuscripts, from the French Edition of Mons. P. Faugère: with Introduction, Notes, etc. By G. Pearce, Esq. Forming the Third and concluding Volume of Mr. Pearce's Translation of Pascal's Works. Post 8vo. 8s. 6d. cloth.

**PEREIRA.—A TREATISE ON FOOD AND DIET:**

With Observations on the Dietetical Regimen suited for Disordered States of the Digestive Organs; and an Account of the Dietaries of some of the principal Metropolitan and other Establishments for Paupers, Lunatics, Criminals, Children, the Sick, etc. By Jon. Pereira, M.D. F.R.S., author of "Elements of Materia Medica." 8vo. 16s. cloth.

**PESCHEL (C. F.)—ELEMENTS OF PHYSICS,**

By C. F. Peschel, Principal of the Royal Military College, Dresden, etc. etc. Translated from the German, with Notes, by E. West. 3 vols. fcap. 8vo. with Woodcuts, 21s. cloth.

Separately { Part I. The Physics of Ponderable Bodies. Fcap. 8vo. 7s. 6d. cloth.  
Part II. Imponderable Bodies (Light, Heat, Magnetism, Electricity, and Electro-Dynamics). 2 vols. fcap. 8vo. 13s. 6d. cloth.

**PHILLIPS.—FIGURES & DESCRIPTIONS OF THE PALÆOZOIC FOSSILS OF**

CORNWALL, DEVON, and WEST SOMERSET; observed in the course of the Ordnance Geological Survey of that District. By John Phillips, F.R.S. F.G.S. etc. Published by Order of the Lords Commissioners of H. M. Treasury. 8vo. with 60 Plates, comprising very numerous Figures, 9s. cloth.

**PHILLIPS.—AN ELEMENTARY INTRODUCTION TO MINERALOGY ;**

Comprising a Notice of the Characters, Properties, and Chemical Constitution of Minerals: with Accounts of the Places and Circumstances in which they are found. By William Phillips, F.L.S. M.G.S. etc. A New Edition, corrected, enlarged, and improved, by W. H. Miller, M.A. F.R.S. Professor of Mineralogy in the University of Cambridge. 8vo. with numerous Wood Engravings. [In the press.]

**PLUNKETT.—THE PAST AND FUTURE OF THE BRITISH NAVY.**

By Captain the Hon. E. Plunkett, R.N. 2d Edition, corrected and enlarged; with Notes, and New Information communicated by several Officers of Distinction. Post 8vo. 8s. 6d.

**PORTLOCK.—REPORT ON THE GEOLOGY OF THE COUNTY OF**

LONDONDERRY, and of Parts of Tyrone and Fermanagh, examined and described under the Authority of the Master-General and Board of Ordnance. By J. E. Portlock, F.R.S. etc. 8vo. with 48 Plates, 24s. cloth.

**POWER.—SKETCHES IN NEW ZEALAND,**

with Pen and Pencil. By W. Tyrone Power, D.A.C.G. From a Journal kept in that Country, from July 1846 to June 1848. With 8 Plates and 2 Woodcuts, from Drawings made on the spot. Post 8vo. 12s. cloth.

**PYCROFT.—THE COLLECIAN'S GUIDE ;**

Or, Recollections of College Days; setting forth the Advantages and Temptations of a University Education. By the Rev. James Pycroft, B.A., author of "A Course of English Reading," etc. Post 8vo. 10s. 6d. cloth.

**PYCROFT.—A COURSE OF ENGLISH READING;**

Adapted to every Taste and Capacity. With Literary Anecdotes. By the Rev. James Pycroft, B.A., author of "The Colleeian's Guide," etc. New Edition. Fcap. 8vo. 5s. cloth.

**RANKE (PROFESSOR).—RANKE'S HISTORY OF THE REFORMATION.**  
Translated by Sarah Austin, translator of Ranke's "History of the Popes." Vols. I. and II.  
8vo. 30s.; Vol. III. 18s. cloth.

**READER (THOMAS).—TIME TABLES, CONSISTING OF 365 TABLES,**  
Shewing, without calculation, the Number of Days from every Day in the Year to any other  
Day, for any Period not exceeding 365 Days. Compiled to facilitate the Operation of  
Discounting Bills, and the Calculation of Interest on Banking and Current Accounts, etc.  
By Thomas Reader. Post 8vo. 14s. cloth, or 17s. calf lettered.

**DR. REECE'S MEDICAL GUIDE;**

For the use of the Clergy, Heads of Families, Schools, and Junior Medical Practitioners.  
Comprising a complete Modern Dispensatory, and a Practical Treatise on the distinguishing  
Symptoms, Causes, Prevention, Cure, and Palliation of the Diseases incident to the Human  
Frame. With the latest Discoveries in the different Departments of the Healing Art,  
Materia Medica, etc. Seventeenth Edition (1850), with considerable Additions; revised  
and corrected by the Author's Son, Dr. Henry Reece, M.R.C.S. etc. 8vo. 12s. cloth.

**RICH.—THE ILLUSTRATED COMPANION TO THE LATIN DICTIONARY  
AND GREEK LEXICON:** forming a Glossary of all the Words respecting Visible Objects  
connected with the Arts, Manufactures, and Every-day Life of the Ancients. With Repre-  
sentations of nearly Two Thousand Objects from the Antique. By Anthony Rich, jun. B.A.  
late of Caius College, Cambridge. Post 8vo. with about 2,000 Woodcuts, 21s. cloth.

**RICHTER.—LEVANA; OR, THE DOCTRINE OF EDUCATION.**  
Translated from the German of Jean Paul Fr. Richter. Post 8vo. 10s. 6d. cloth.

**RIDDLE.—A COPIOUS AND CRITICAL LATIN-ENGLISH LEXICON,**

Founded on the German-Latin Dictionaries of Dr. William Freund. By the Rev. J. E.  
Riddle, M.A., author of "A Complete Latin-English and English-Latin Dictionary,"  
"Ecclesiastical Chronology," etc. Post 4to. uniform with "Yonge's English-Greek Lexi-  
con," 50s. cloth.

**RIDDLE.—A COMPLETE LATIN-ENGLISH AND ENGLISH-LATIN DIC-  
TIONARY,** for the use of Colleges and Schools. By the Rev. J. E. Riddle, M.A. New  
Edition. 8vo. 31s. 6d. cloth.

•• Separately—The English-Latin Dictionary, 10s. 6d.; the Latin-English Dictionary, 21s.

**RIDDLE.—A DIAMOND LATIN-ENGLISH DICTIONARY.**

A Guide to the Meaning, Quality, and right Accentuation of Latin Classical Words. By  
the Rev. J. E. Riddle, M.A. New Edition. Royal 32mo. 4s. bound.

**RIVERS.—THE ROSE AMATEUR'S GUIDE:**

Containing ample Descriptions of all the fine leading varieties of Roses, regularly classed in  
their respective Families; their History and Mode of Culture. By T. Rivers, Jun. Fourth  
Edition, corrected and improved. Foolscap 8vo. 6s. cloth.

**ROBINSON.—THE WHOLE ART OF MAKING BRITISH WINES, CORDIALS,  
AND LIQUEURS, IN THE GREATEST PERFECTION; AS ALSO STRONG AND  
CORDIAL WATERS.** To which is added, a Collection of Valuable Recipes for Brewing  
Fine and Strong Ales, and Miscellaneous Articles connected with the Practice. By James  
Robinson. Fcap. 8vo. 6s. cloth.

**ROBINSON (JAMES).—THE WHOLE ART OF CURING, PICKLING,  
and SMOKING MEAT and FISH,** both in the British and Foreign Modes. With many  
useful Miscellaneous Recipes, and full Directions for the Construction of an Economical  
Drying-Chimney and Apparatus, on an entirely new Plan. By James Robinson, Eighteen  
Years a Practical Curer. Fcap. 8vo. 4s. 6d. cloth.

**ROGERS.—ESSAYS SELECTED FROM CONTRIBUTIONS TO THE EDINBURGH  
REVIEW.** By Henry Rogers. 2 vols. 8vo. 24s. cloth.

**ROGERS.—THE VEGETABLE CULTIVATOR;**

Containing a plain and accurate Description of all the different Species of Culinary Vegetables,  
with the most approved Method of Cultivating them by Natural and Artificial Means, and the  
best Modes of Cooking them. By John Rogers, author of "The Fruit Cultivator." New  
Edition. Foolscap 8vo. 7s. cloth.

**RONALDS.—THE FLY-FISHER'S ENTOMOLOGY.**

Illustrated by coloured Representations of the Natural and Artificial Insect; and accompanied by a few Observations and Instructions relative to Trout-and-Grayling Fishing. By Alfred Ronalds. Fourth Edition, corrected; with 20 Copperplates. 8vo. 14s. cloth.

**ROWTON (F.)—THE DEBATER;**

Being a Series of complete Debates, Outlines of Debates, and Questions for Discussion. With ample references to the best sources of information upon each particular topic. By Frederic Rowton, Lecturer on General Literature. Foolscap 8vo. 6s. cloth.

**SANDFORD (REV. JOHN).—PAROCHIALIA,**

Or Church, School, and Parish. By the Rev. John Sandford, B.D. Vicar of Dunchurch, Chaplain to the Lord Bishop of Worcester, Hon. Canon of Worcester, and Rural Dean. 8vo. with numerous Woodcuts, 16s. cloth.

**SCHLEIDEN.—PRINCIPLES OF SCIENTIFIC BOTANY;**

or, Botany as an Inductive Science. By Dr. M. J. Schleiden, Extraordinary Professor of Botany in the University of Jena. Translated by Edwin Lankester, M.D., F.L.S., Lecturer on Botany at the St. George's School of Medicine, London. 8vo. with Plates and Woodcuts, 21s. cloth.

**SCOFFERN.—THE MANUFACTURE OF SUGAR,**

in the Colonies and at Home, chemically considered. By John Scoffern, M.B. Lond., late Professor of Chemistry at the Aldersgate School of Medicine. 8vo. with Illustrations (one coloured), 10s. 6d. cloth.

**SEAWARD.—SIR EDWARD SEAWARD'S NARRATIVE OF HIS SHIPWRECK,**

and consequent Discovery of certain Islands in the Caribbean Sea: with a Detail of many extraordinary and highly interesting Events in his Life, from 1733 to 1749, as written in his own Diary. Edited by Miss Jane Porter. New Edition. 2 vols. post 8vo. 21s. cloth.

**SEWELL.—AMY HERBERT.**

By a Lady. Edited by the Rev. William Sewell, B.D., Fellow and Tutor of Exeter College, Oxford. New Edition. 2 vols. foolscap 8vo. 9s. cloth.

**SEWELL.—THE EARL'S DAUGHTER.**

By the Author of "Amy Herbert," "Gertrude," "Laneton Parsonage," "Margaret Percival," and "The Child's History of Rome." Edited by the Rev. William Sewell, B.D., Fellow and Tutor of Exeter College, Oxford. Foolscap 8vo.

**SEWELL.—GERTRUDE.**

A Tale. By the author of "Amy Herbert." Edited by the Rev. William Sewell, B.D., Fellow and Tutor of Exeter College, Oxford. New Edition. 2 vols. foolscap 8vo. 9s. cloth.

**SEWELL.—LANETON PARSONAGE:**

A Tale for Children, on the practical use of a portion of the Church Catechism. By the author of "Amy Herbert." Edited by the Rev. W. Sewell, B.D., Fellow and Tutor of Exeter College, Oxford. New Edition. 3 vols. fcap. 8vo. 16s. cloth.

**SEWELL.—MARGARET PERCIVAL.**

By the Author of "Amy Herbert." Edited by the Rev. W. Sewell, B.D., Fellow and Tutor of Exeter College, Oxford. New Edition. 2 vols. foolscap 8vo. 12s. cloth.

**SHAKSPEARE, BY BOWDLER.**

THE FAMILY SHAKSPEARE, in which nothing is added to the Original Text; but those Words and Expressions are omitted which cannot with propriety be read aloud. By T. Bowdler, Esq. F.R.S. New Edition. 8vo. with 36 Illustrations after Smirke, etc., 21s. cloth; or, without Illustrations, 8 vols. 8vo. 4f. 14s. 6d. boards.

**SHORT WHIST:**

Its Rise, Progress, and Laws; with the recent Decisions of the Clubs, and Observations to make any one a Whist Player. Containing also the Laws of Piquet, Cassino, Ecarte, Cribbage, Backgammon. By Major A . . . . . New Edition. To which are added, Precepts for Tyros. By Mrs. B . . . . . Foolscap 8vo. 3s. cloth, gilt edges.

**SINCLAIR.—SIR EDWARD GRAHAM.**

By Catherine Sinclair, author of "Modern Accomplishments," etc. 3 vols. post 8vo. 31s. 6d. boards.



**SINCLAIR.—THE BUSINESS OF LIFE.**

By Catherine Sinclair, author of "The Journey of Life," "Jane Bouverie," "Modern Accomplishments," "Modern Society," etc. 2 vols. fcap. 8vo. 10s. cloth.

**SINCLAIR.—THE JOURNEY OF LIFE.**

By Catherine Sinclair, author of "The Business of Life," "Modern Society," "Jane Bouverie," etc. New Edition, corrected and enlarged. Fcap. 8vo. 5s. cloth.

**SIR ROGER DE COVERLEY.**

By the Spectator. With Notes and Illustrations by W. Henry Willis; and numerous Designs by Frederick Taylor, Member of the Society of Painters in Water Colours, engraved on Wood by John Thompson. Crown 8vo. [Nearly ready.]

**THE SKETCHES;**

Three Tales. By the Authors of "Amy Herbert," "The King's Messengers," and "Hawthorne." New Edition. Fcap. 8vo. with six Plates, 8s. cloth.

**THE WORKS OF THE REV. SYDNEY SMITH.**

Comprising the Author's Miscellaneous Writings, and Contributions to the Edinburgh Review. New Edition, complete in One Volume; with Portrait by E. U. Eddis, engraved in Line by W. Greatbach, and View of Combe Florey Rectory, Somerset. Square crown 8vo. 21s. cloth; 30s. calf extra, by Hayday. Or in 3 vols. 8vo. with Portrait, 36s. cloth.

**SMITH.—ELEMENTARY SKETCHES OF MORAL PHILOSOPHY,**

Delivered at the Royal Institution in the Years 1804, 1805, and 1806. By the late Rev. Sydney Smith, M.A. With an Introductory Letter to Mrs. Sydney Smith, by the late Lord Jeffrey. 8vo. 12s. cloth.

**SMITH.—SERMONS PREACHED AT ST. PAUL'S CATHEDRAL,**

the Foundling Hospital, and several Churches in London; together with others addressed to a Country Congregation. By the late Rev. Sydney Smith, Canon Residentiary of St. Paul's Cathedral. 8vo. 12s. cloth.

**SMITH.—THE VOYAGE AND SHIPWRECK OF SAINT PAUL:**

with Dissertations on the Sources of the Writings of St. Luke, and the Ships and Navigation of the Antients. By James Smith, Esq. of Jordahill, F.R.S. etc. 8vo. with illustrative Views, Charts, and Woodcuts, 14s. cloth.

**SMITH.—SACRED ANNALS:**

Or, Researches into the History and Religion of Mankind, from the Creation of the World to the Death of Isaac; deduced from the Writings of Moses and other Inspired Authors, copiously illustrated and confirmed by the ancient Records, Traditions, and Mythology of the Heathen World. By George Smith, F.S.A. etc. Crown 8vo. 10s. cloth.

\* \* \* *Vol. II. comprising the History and Religion of the Hebrew People, from the origin of the Nation to the time of Christ. Crown 8vo. in 2 Parts, 12s. cloth.*

**THE RELIGION OF ANCIENT BRITAIN HISTORICALLY CONSIDERED:**

Or, a Succinct Account of the several Religious Systems which have obtained in this Island from the Earliest Times to the Norman Conquest: including an Investigation into the Early Progress of Error in the Christian Church, the Introduction of the Gospel into Britain, and the State of Religion in England till Popery had gained the Ascendancy. By George Smith, F.A.S. New Edition. 8vo. 7s. 6d. cloth.

**PERILOUS TIMES:**

Or, the Aggressions of Anti-Christian Error on Scriptural Christianity: considered in reference to the Dangers and Duties of Protestants. By George Smith, F.A.S. Member of the Royal Asiatic Society, and of the Royal Society of Literature. Foolscap 8vo. 6s. cloth.

**SOAMES.—THE LATIN CHURCH DURING ANGLO-SAXON TIMES.**

By the Rev. Henry Soames, M.A., Editor of "Mosheim's Institutes of Ecclesiastical History." 8vo. 14s. cloth.

**SOME PASSAGES FROM MODERN HISTORY.**

By the Author of "Letters to My Unknown Friends," and "Twelve Years Ago." Foolscap 8vo. 6s. 6d. cloth.



**THE SONG OF SONGS, WHICH IS SOLOMON'S.**

From the Holy Scriptures. Being the Six Chapters of the Book of the Song of Solomon, richly illuminated, in the Missal Style, by Owen Jones. Elegantly bound in relieve leather. Imperial 16mo. 21s.

**SOUTHEY.—THE LIFE AND CORRESPONDENCE OF THE LATE ROBERT SOUTHEY.** Edited by his Son, the Rev. Charles Cuthbert Southey, M.A. To be completed in Six Volumes, each containing a Family Portrait, and a Landscape Illustration by W. Westall. Vols. 1. to IV. are now ready; Vol. V. will be published at the end of June, and Vol. VI. at the end of August.

**SOUTHEY'S COMMON-PLACE BOOK.**

Edited by his Son-in-Law, the Rev. John Wood Warter. *First Series*, comprising CHOICE PASSAGES, Moral, Religious, Political, Philosophical, Historical, Poetical, and Miscellaneous; and COLLECTIONS for the History of Manners and Literature in England. Forming a volume complete in itself. New Edition; with medallion Portrait of Southey. Square crown 8vo. 18s. cloth.

**SOUTHEY'S COMMON-PLACE BOOK.**

Edited by his Son-in-Law, the Rev. John Wood Warter, B.D. *Second Series*, being SPECIAL COLLECTIONS; comprising, 1.—Ecclesiasticals, or Notes and Extracts on Theological Subjects; 2.—Collections concerning Cromwell's Age; 3.—Spanish and Portuguese Literature; 4.—Middle Ages, etc.; 5.—Notes for the History of the Religious Orders; 6.—Orientalia, or Eastern and Mahomedan Collections; 7.—American Tribes; Incidental and Miscellaneous Illustrations; 8.—Physica, or Remarkable Facts in Natural History; and 9.—Curious Facts, quite Miscellaneous. Forming a Volume complete in itself. Square crown 8vo. 18s. cloth.

\*.\* *The Third Series, comprising ANALYTICAL READINGS, is nearly ready.*

**SOUTHEY—THE DOCTOR, ETC.**

By the late Robert Southey. Complete in One Volume. Edited by the Author's Son-in-Law, the Rev. John Wood Warter. With Portrait, Vignette Title-page, Bust of the Author, and Coloured Plate. New Edition. Square crown 8vo. 21s. cloth.

**SOUTHEY.—THE LIFE OF WESLEY,**

And Rise and Progress of Methodism. By Robert Southey, Esq. LL.D. New Edition, with Notes by the late Samuel Taylor Coleridge, Esq., and Remarks on the Life and Character of John Wesley, by the late Alexander Knox, Esq. Edited by the Rev. Charles Cuthbert Southey, M.A. 2 vols. 8vo. with two Portraits, 11.8s. cloth.

**ROBERT SOUTHEY'S COMPLETE POETICAL WORKS:**

Containing all the Author's last Introductions and Notes. Complete in One Volume, 24s. 6d., with Portrait and Vignette, uniform with Byron's and Moore's Poetical Works. Medium 8vo. 21s. cloth; 42s. bound in morocco, by Hayday. Or in 10 vols. foolscap 8vo. with Portrait and 19 Plates, 24. 10s.; morocco, 44. 10s.

**SOUTHEY.—SELECT WORKS OF THE BRITISH POETS:**

From Chaucer to Withers. With Biographical Sketches, by R. Southey, LL.D. Medium 8vo. 30s. cloth; or, with gilt edges, 31s. 6d.

**STEEL'S SHIPMASTER'S ASSISTANT.**

Compiled for the use of Merchants, Owners and Masters of Ships, Officers of Customs, and all Persons connected with Shipping or Commerce; containing the Law and Local Regulations affecting the Ownership, Charge, and Management of Ships and their Cargoes; together with Notices of other Matters, and all necessary Information for Mariners. New Edition, rewritten throughout. Edited by Graham Willmore, Esq. M.A. Barrister-at-Law; George Clements, of the Customs, London, and William Tate, author of "The Modern Cambist." 8vo. 28s. cloth; or 29s. bound.

**STEPHEN.—ESSAYS IN ECCLESIASTICAL BIOGRAPHY.**

By the Right Hon. Sir James Stephen, K.C.B. 2 vols. 8vo. 24s. cloth.

**STEPHEN.—THE HISTORY OF THE CHURCH OF SCOTLAND,**

From the Reformation to the Present Time. By Thomas Stephen, author of "The Book of the Constitution," "Spirit of the Church of Rome," etc. 4 vols. 8vo. with 24 highly-finished Portraits, engraved on Steel, 32s. cloth.

**STEPHENS.—A MANUAL OF BRITISH COLEOPTERA;**

Or, BEETLES: containing a Description of all the Species of Beetles hitherto ascertained to inhabit Great Britain and Ireland, etc. By J. F. Stephens, F.L.S. Post 8vo. 14s. cloth.

- STOW.—THE TRAINING SYSTEM, THE MORAL TRAINING SCHOOL, AND THE NORMAL SEMINARY.** By David Stow, Esq., Honorary Secretary to the Glasgow Normal Free Seminary; author of "Moral Training," etc. Eighth Edition, enlarged; with Plates and Woodcuts. Post 8vo. 6s. cloth.
- SWAIN.—ENGLISH MELODIES.**  
By Charles Swain, author of "The Mind, and other Poems." Fcap. 8vo. 6s. cloth.
- TATE.—THE CONTINUOUS HISTORY OF THE LIFE AND WRITINGS OF ST. PAUL,** on the basis of the Acts; with Intercalary Matter of Sacred Narrative, supplied from the Epistles, and elucidated in occasional Dissertations: with the *Horæ Paulinæ* of Dr. Paley, in a more correct edition, subjoined. By James Tate, M.A. 8vo. Diap, 13s. cloth.
- TAYLER (REV. CHARLES B.)—MARGARET;**  
Or, the Pearl. By the Rev. Charles B. Tayler, M.A., author of "Lady Mary; or, Not of the World;" etc. New Edition. Foolscep 8vo. 6s. cloth.
- TAYLER (REV. CHARLES B.)—LADY MARY; OR, NOT OF THE WORLD.**  
By the Rev. Charles B. Tayler, author of "Margaret, or the Pearl," etc. New Edition. Foolscep 8vo. with Frontispiece, 6s. 6d. cloth.
- TAYLOR.—THE VIRGIN WIDOW:**  
A Play. By Henry Taylor, author of "The Statesman," "Philip Van Artevelde," "Edwin the Fair," etc. Foolscep 8vo. 6s. cloth.
- TAYLOR.—LOYOLA AND JESUITISM:**  
In its Rudiments. By Isaac Taylor, author of "Natural History of Society." With medalion Portrait. Post 8vo. 10s. 6d. cloth.
- THIRLWALL.—THE HISTORY OF GREECE.**  
By the Right Rev. the Lord Bishop of St. David's. A new Edition, revised; with Notes. Vols. I. to V. 8vo. with Maps, 12s. each cloth. To be completed in 8 volumes.  
\*.\* Also, an Edition in 8 vols. fcap. 8vo. with *Vignette Titles*, 2l. 8s. cloth.
- THOMSON'S SEASONS.**  
Edited by Bolton Corney, Esq. Illustrated with Seventy-seven Designs drawn on Wood by the Members of the Etching Club. Engraved by Thompson and other eminent Engravers. Square crown 8vo. uniform with "Goldsmith's Poems," 2l. cloth; bound in morocco, by Hayday, 36s.
- THOMSON'S SEASONS.**  
Edited, with Notes, Philosophical, Classical, Historical, and Biographical, by Anthony Todd Thomson, M.D. F.L.S., Professor of Materia Medica and Therapeutics, and of Forensic Medicine, in University College, London, etc. Fcap. 8vo. 7s. 6d. cloth.
- THOMSON.—THE DOMESTIC MANAGEMENT OF THE SICK ROOM,**  
Necessary, in Aid of Medical Treatment, for the Cure of Diseases. By Anthony Todd Thomson, M.D. F.L.S. etc. New Edition. Post 8vo. 10s. 6d. cloth.
- THOMSON (JOHN).—TABLES OF INTEREST,**  
At Three, Four, Four-and-a-half, and Five per Cent., from One Pound to Ten Thousand, and from One to Three Hundred and Sixty-five Days, in a regular progression of Single Days; with Interest at all the above Rates, from One to Twelve Months, and from One to Ten Years. Also, Tables shewing the Exchange on Bills, etc. etc. etc. By John Thomson, Accountant. New Edition. 12mo. 8s. bound.
- THOMSON.—EXPERIMENTAL RESEARCHES ON THE FOOD OF ANIMALS, AND THE FATTENING OF CATTLE:** with Remarks on the Food of Man. By Robert Dundas Thomson, M.D. author of "School Chemistry, or Practical Rudiments of the Science." Fcap. 8vo. 5s. cloth.
- THOMSON.—SCHOOL CHEMISTRY;**  
Or Practical Rudiments of the Science. By Robert Dundas Thomson, M.D. Master in Surgery in the University of Glasgow; Lecturer on Chemistry in the same University; and formerly in the Medical Service of the Honourable East India Company. Foolscep 8vo. with Woodcuts, 7s. cloth.

**THE THUMB BIBLE ;**

Or, Verbum Sempiternum. By J. Taylor. Being an Epitome of the Old and New Testaments in English Verse. Printed from the Edition of 1693, by C. Whittingham, Chiswick. 6mo. 1s. 6d. bound and clasped.

**TOMLINE (BISHOP).—AN INTRODUCTION TO THE STUDY OF THE BIBLE :**

Being the First Volume of the Elements of Christian Theology ; containing Proofs of the Authenticity and Inspiration of the Holy Scriptures ; a Summary of the History of the Jews ; an Account of the Jewish Sects ; and a brief Statement of the Contents of the several Books of the Old Testament. By the late George Tomline, D.D. F.R.S. New Edition. Foolscap 8vo. 5s. 6d. cloth.

**TOOKE.—THE HISTORY OF PRICES ;**

With reference to the Causes of their principal Variations, from the year 1792 to the year 1838, inclusive. Preceded by a Sketch of the History of the Corn Trade in the last Two Centuries. By Thomas Tooke, Esq. F.R.S. 3 vols. 8vo. 2l. 8s. cloth.

**TOOKE.—THE HISTORY OF PRICES,**

And of the State of the Circulation, from 1839 to 1847, inclusive: with a General Review of the Currency Question, and Remarks on the Operation of the Act 7 and 8 Vict. c. 32: being a continuation of "The History of Prices from 1792 to 1839." By Thomas Tooke, Esq. F.R.S. 8vo. 18s. cloth.

**TOWNSEND.—MODERN STATE TRIALS.**

Revised and Illustrated with Essays and Notes. By William Charles Townsend, Esq. M.A. Q.C., late Recorder of Macclesfield ; author of "Lives of Twelve Eminent Judges of the Last and of the Present Century," etc. 2 vols. 8vo. 30s. cloth.

**TOWNSEND (CHARLES).—THE LIVES OF TWELVE EMINENT JUDGES**

OF THE LAST AND OF THE PRESENT CENTURY. By W. Charles Townsend, Esq., M.A. Q.C. late Recorder of Macclesfield. 2 vols. 8vo. 28s. cloth.

**TURNER.—THE SACRED HISTORY OF THE WORLD,**

Attempted to be Philosophically considered, in a Series of Letters to a Son. By Sharon Turner, F.S.A. and R.A.S.L. Eighth Edition, edited by the Rev. Sydney Turner. 3 vols. post 8vo. 3l. 6d. cloth.

**TURTON'S (DR.) MANUAL OF THE LAND AND FRESHWATER SHELLS OF**

THE BRITISH ISLANDS. A new Edition, thoroughly revised, with Additions. By John Edward Gray. Post 8vo. with Woodcuts, and 12 coloured Plates, 15s. cloth.

**TWELVE YEARS AGO :**

A Tale. By the Author of "Letters to My Unknown Friends." Foolscap 8vo. 6s. 6d. cloth.

**TWINING.—ON THE PHILOSOPHY OF PAINTING :**

A Theoretical and Practical Treatise ; comprising Æsthetics in reference to Art—the Application of Rules to Painting—and General Observations on Perspective. By H. Twining, Esq. Imperial 8vo. with numerous Plates and Wood Engravings, 2l. cloth.

**URE.—DICTIONARY OF ARTS, MANUFACTURES, AND MINES :**

Containing a clear Exposition of their Principles and Practice. By Andrew Ure, M.D. F.R.S. M.G.S. M.A.S. Lond., M. Acad. N.S. Phillad. ; S. Ph. Soc. N. Germ. Hanov. ; Mullin, etc. etc. 3d Edition, corrected. 8vo. with 1,240 Woodcuts 50s. cloth.

By the same Author,

SUPPLEMENT OF RECENT IMPROVEMENTS. 2d Edition. 8vo. 14s. cloth.

**WALFORD (J. E.).—THE LAWS OF THE CUSTOMS,**

Compiled by Direction of the Lords Commissioners of Her Majesty's Treasury, and published under the Sanction of the Commissioners of Her Majesty's Customs ; with Notes and a General Index. Edited by J. G. Walford, Esq. Solicitor for the Customs. Printed for Her Majesty's Stationery Office, and published by Authority. 8vo. 10s. 6d. cloth.

**WALKER.—ELEMENTA LITURGICA ;**

Or, the Churchman's Primer, for the Scholastic Study of the Book of Common Prayer. By G. A. Walker, A.M., of Christ College, Cambridge. New Edition, entirely rearranged and considerably enlarged. Fcap. 8vo. 4s. 6d. cloth.



**WALKER (GEO.)—CHESS STUDIES :**

Comprising 1,000 Games actually Played during the last Half Century ; presenting a unique Collection of Classical and Brilliant Specimens of Chess Skill in every stage of the Game, and forming an Encyclopædia of Reference. By George Walker. 8vo. 10s. 6d. sewed.

**WATERTON.—ESSAYS ON NATURAL HISTORY,**

Chiefly Ornithology. By Charles Waterton, Esq., author of "Wanderings in South America." With an Autobiography of the Author, and Views of Walton Hall. New Editions. 2 vols. foolscap 8vo. 14s. 6d. cloth.

\*\*\* Separately—Vol. I. (First Series), 8s.; Vol. II. (Second Series), 6s. 6d.

**WEBSTER.—AN ENCYCLOPÆDIA OF DOMESTIC ECONOMY ;**

Comprising such subjects as are most immediately connected with Housekeeping ; as, The Construction of Domestic Edifices, with the Modes of Warming, Ventilating, and Lighting them—A Description of the various Articles of Furniture, with the Nature of their Materials—Duties of Servants, etc. etc. By Thomas Webster, F.G.S., etc. etc.; assisted by the late Mrs. Parkes. New Edition. 8vo. with nearly 1,000 Woodcuts, 50s. cloth.

**WESTWOOD (J. O.)—AN INTRODUCTION TO THE MODERN CLASSIFI-**

CATION OF INSECTS; founded on the Natural Habits and comparative Organisation of the different Families. By J. O. Westwood, F.L.S. etc. 2 vols. 8vo. with numerous Illustrations, 2l. 7s. cloth.

**WHEATLEY.—THE ROD AND LINE ;**

Or, Practical Hints and Dainty Devices for the sure taking of Trout, Grayling, etc. By Hewett Wheatley, Esq., Senior Angler. Foolscap 8vo. with Nine coloured Plates, 10s. 6d. cloth.

**WILBERFORCE (W.)—A PRACTICAL VIEW OF THE PREVAILING**

RELIGIOUS SYSTEMS OF PROFESSED CHRISTIANS, in the Higher and Middle Classes in this Country, contrasted with Real Christianity. By William Wilberforce, Esq. M.P. for the County of York. New Editions. 8vo. 8s. boards. 12mo. 4s. 6d. cloth.

**WILSON.—THE LANDS OF THE BIBLE VISITED AND DESCRIBED,**

In an Extensive Journey undertaken with special referenece to the Promotion of Biblical Research and the Advancement of the Cause of Philanthropy. By John Wilson, D.D. F.R.S. Honorary President of the Bomhay Branch of the Royal Asiatic Society, etc. 2 vols. 8vo. with Maps and numerous Illustrations, 1l. 16s. cloth.

**WILLOUGHBY (LADY)—SO MUCH OF THE DIARY OF LADY WIL-**

LOUGHBY as relates to her Domestic History, and to the Eventful Period of the reign of King Charles the First, the Protectorate, and the Restoration (1635 to 1663). Printed, ornamented, and bound in the style of the period to which *The Diary* refers. New Editions. Parts I. and II. Square foolscap 8vo. 8s. each, boards; or 18s. each, bound in morocco, by *Hayday*.

**WOODCOCK.—SCRIPTURE LANDS :**

Being a Visit to the Scenes of the Bible. By the Rev. W. J. Woodcock, St. Agnes, Nassau, New Providence. With 4 coloured Plates. Post 8vo. 10s. 6d. cloth.

**YOUATT.—THE HORSE.**

By William Youatt. With a Treatise of Draught. A New Edition; with numerous Wood Engravings from Designs by William Harvey. 8vo. 10s. cloth.

**YOUATT.—THE DOG.**

By William Youatt. A New Edition; with numerous Wood Engravings from Designs by William Harvey. 8vo. 6s. cloth.

\* \* \* *The above works, which were prepared under the superintendance of the Society for the Diffusion of Useful Knowledge, are now published by Messrs. Longman and Co., by assignment from Mr. Charles Knight. It is to be observed, that the edition of Mr. Youatt's book on the Horse which Messrs. L. and Co. have purchased from Mr. Knight, is that which was thoroughly revised by the author, and thereby rendered in many respects a new work. The engravings also were greatly improved. Both works are the most complete treatises in the language on the History, Structure, Diseases, and Management of the Animals of which they treat.*

**ZUMPT—A GRAMMAR OF THE LATIN LANGUAGE.**

By C. G. Zumpt, Ph. D. Professor in the University, and Member of the Royal Academy of Berlin. Translated from the 9th Edition of the original, and adapted to the use of English Students, by Leonhard Schmitz, Ph. D., Rector of the High School of Edinburgh; with numerous Additions and Corrections by the Author. New Edition. 8vo. 14s. cloth.

[June 1, 1850.]







KING'S  
*College*  
LONDON

---

---

TOMAS QM34 WLL

WELSON, *Library* WILLIAM JAMES  
ERASMUS'  
PRACTICAL AND SURGICAL  
ANATOMY  
1838

201108790 X



KING'S COLLEGE LONDON

PRINTED BY  
T. EYRE & CO.  
LONDON

