施藥院解男體臟圖

別 10
25

施藥院解男體臟圖

別 10 25

国立国会
27.6.10
図書館

U 28125

施藥院解體圖　三雲環善著、木下應受書　著作年代　一七九八　原寫一卷　富士川游出品
施藥院三雲氏が刑屍を解視し吉村蘭洲が寫生せるを、木下應受（丸山應擧の子）が寫せるものなり。

國立國會圖書館

頭首面相

頸首面相

頸首斷口

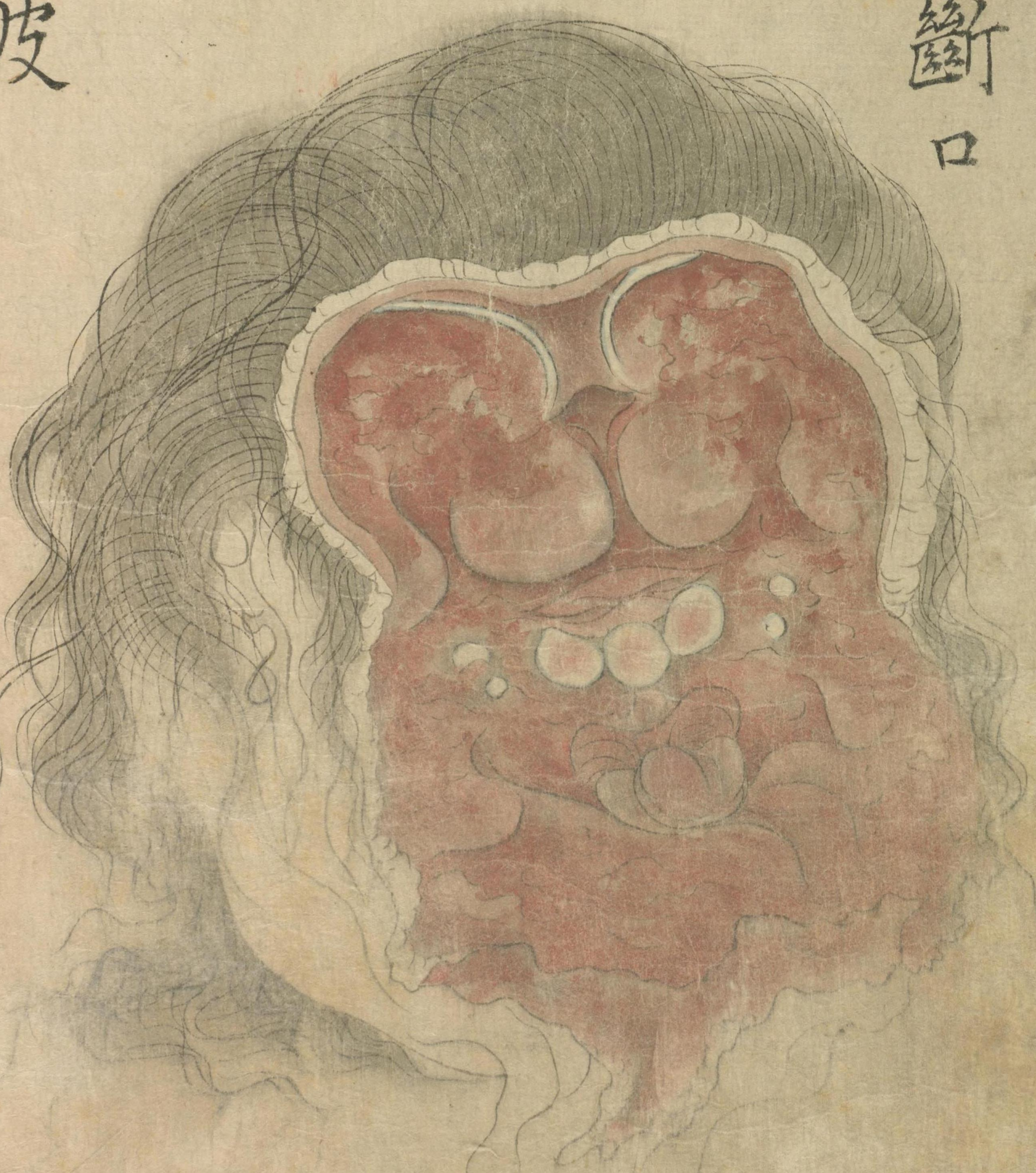

剮面皮

剮面皮

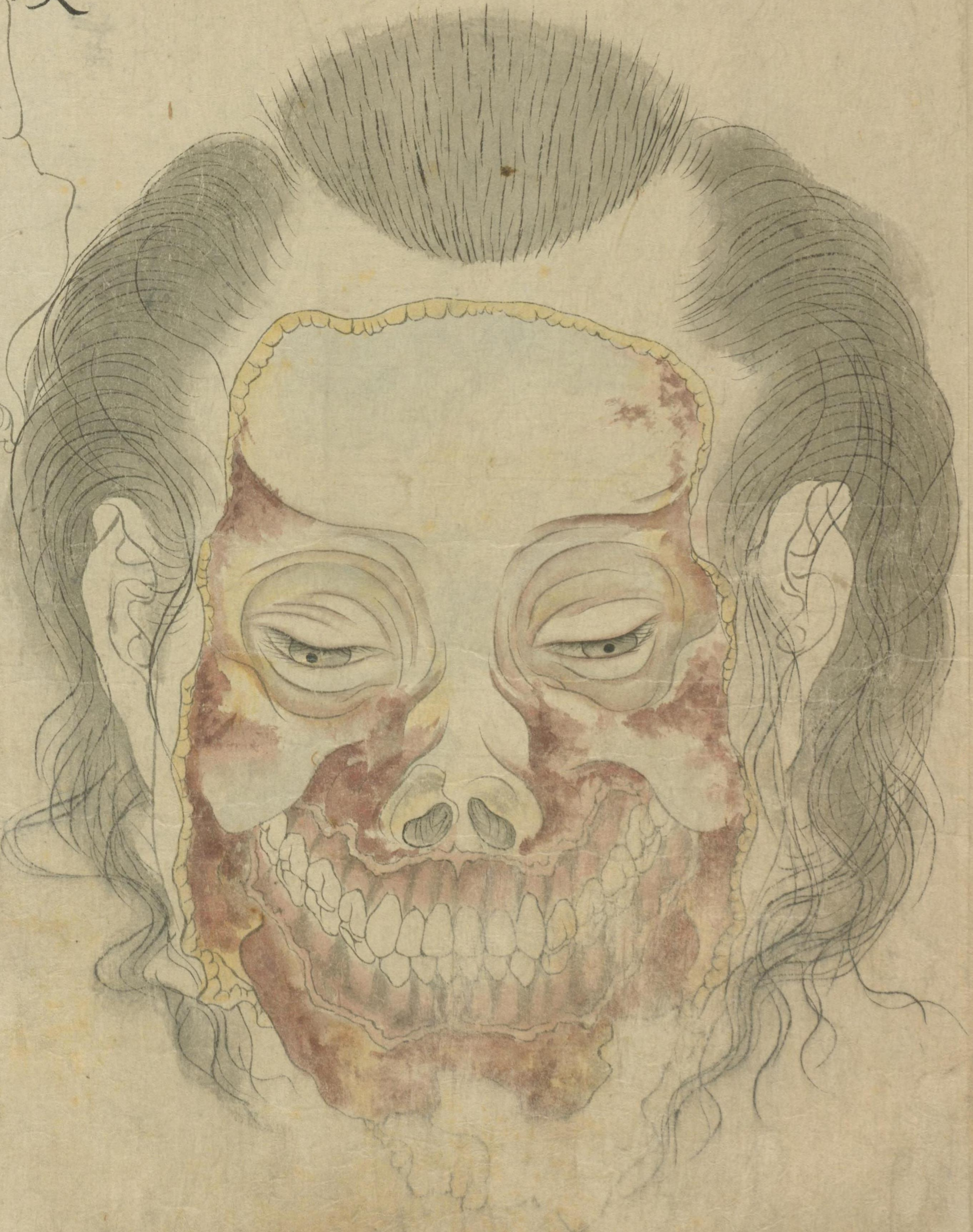

面皮

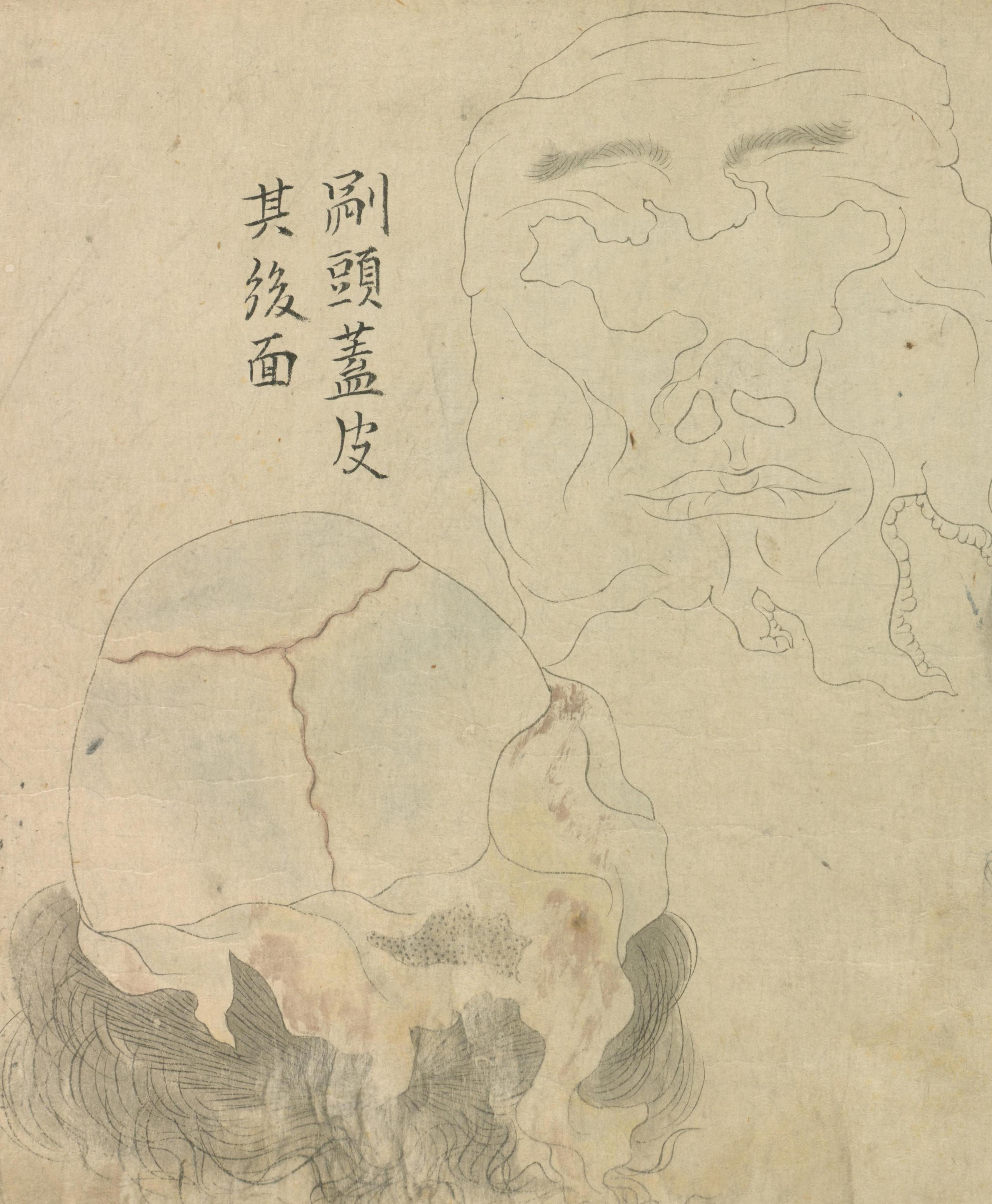

剮頭蓋皮
其後面

除腦蓋骨之上辺以見腦蓋膜

腦蓋

腦蓋骨裡面

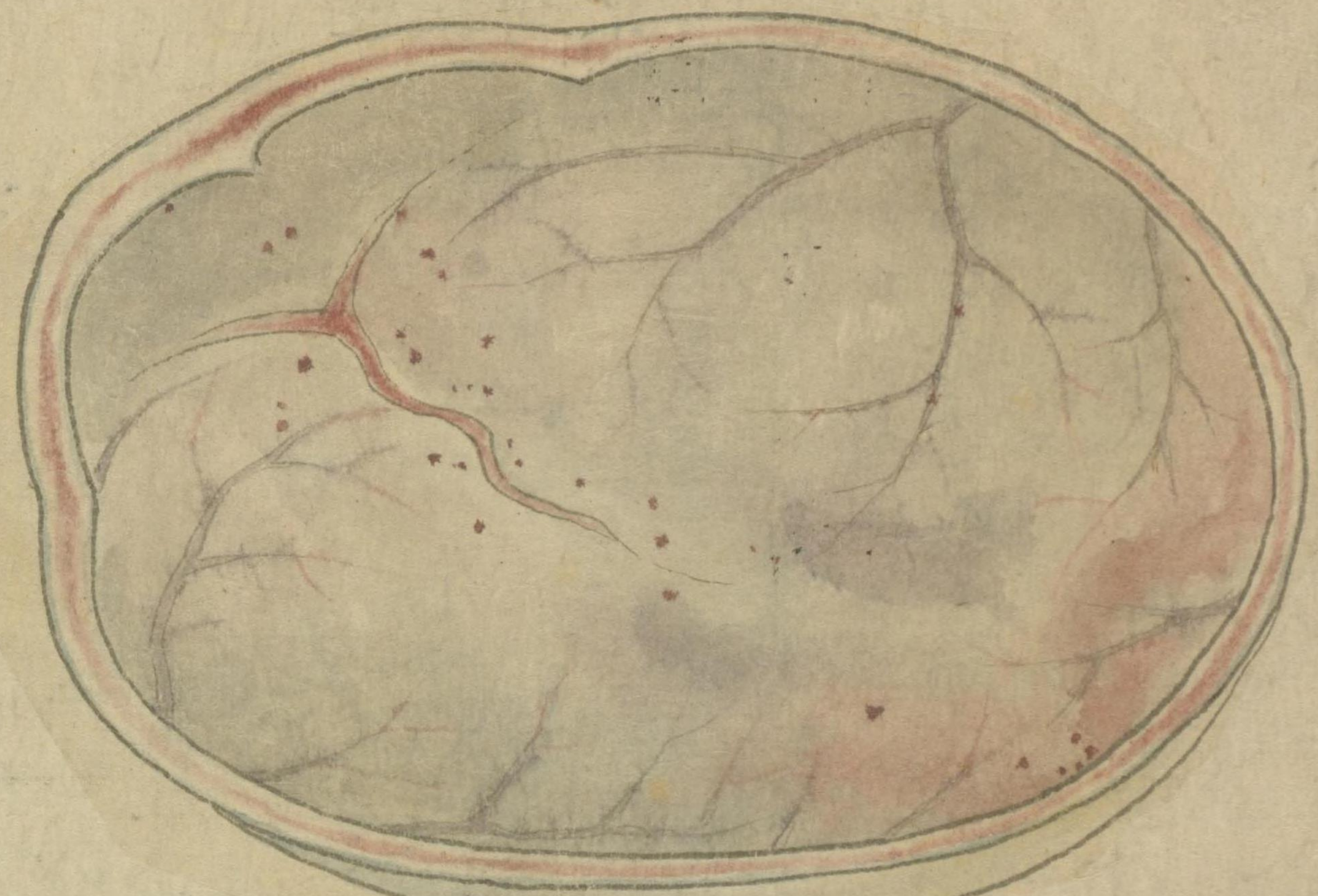

除腦蓋骨之上辺以見腦蓋膜

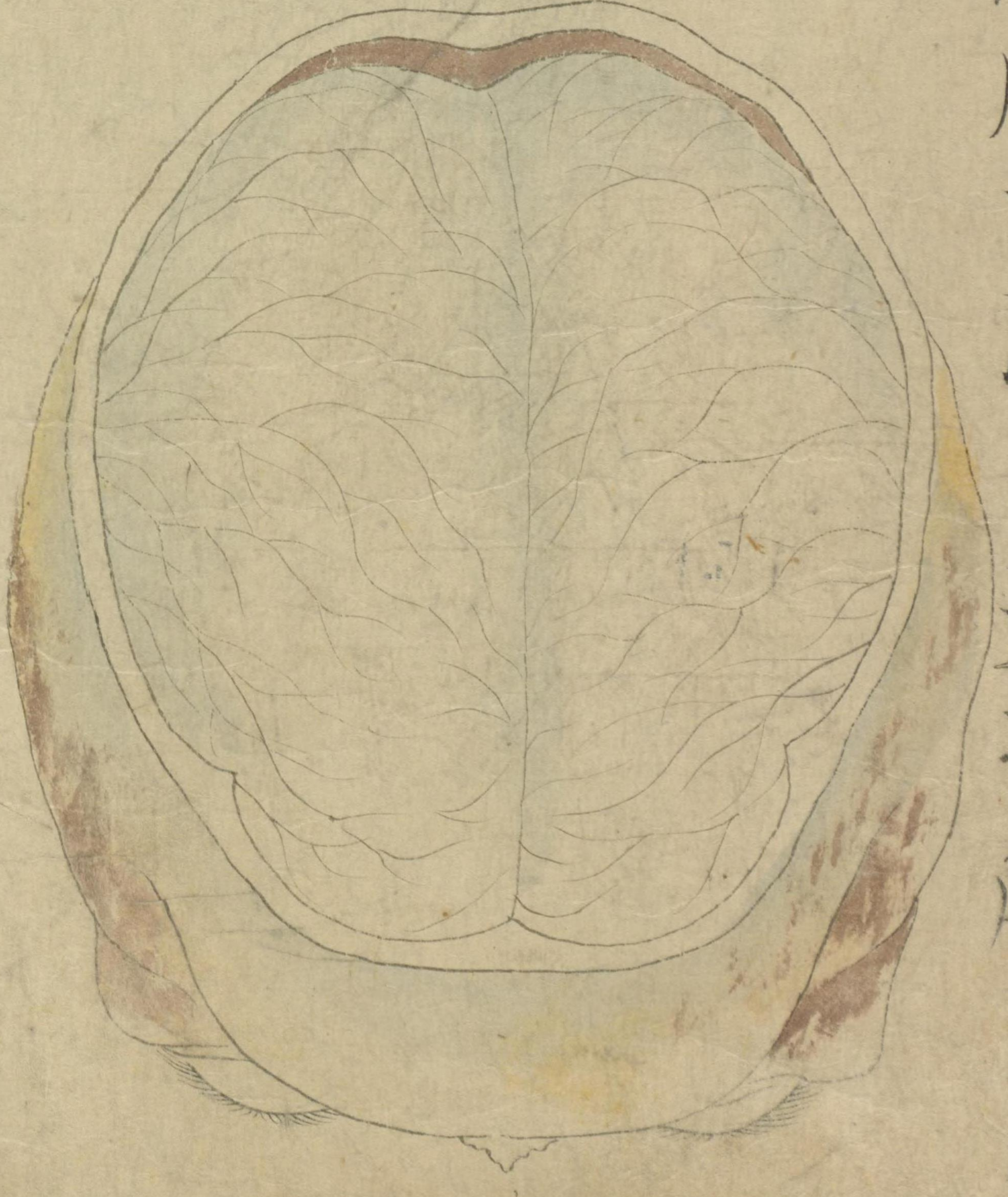

同上腦之上面

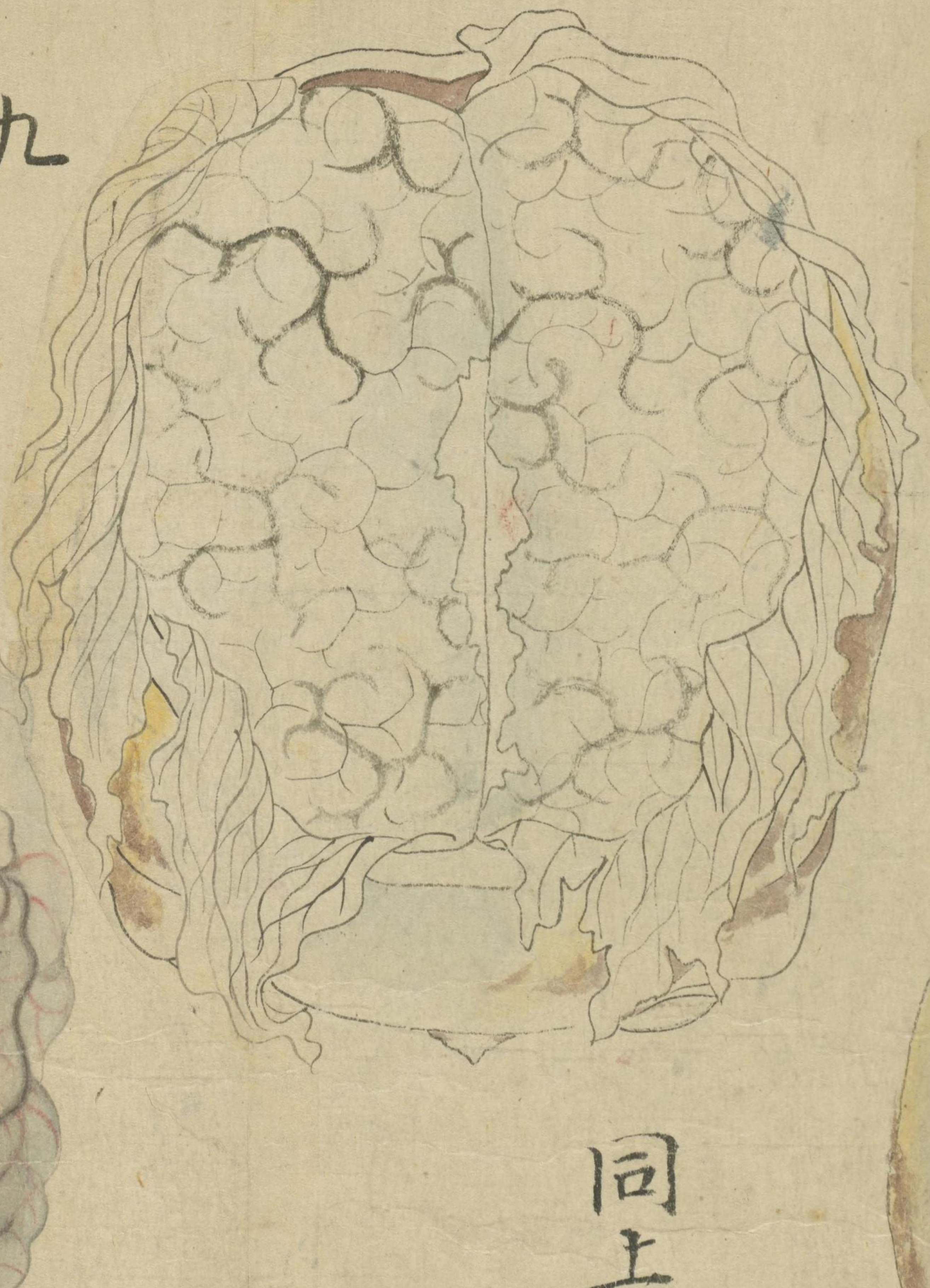

九

出上腦

其外面

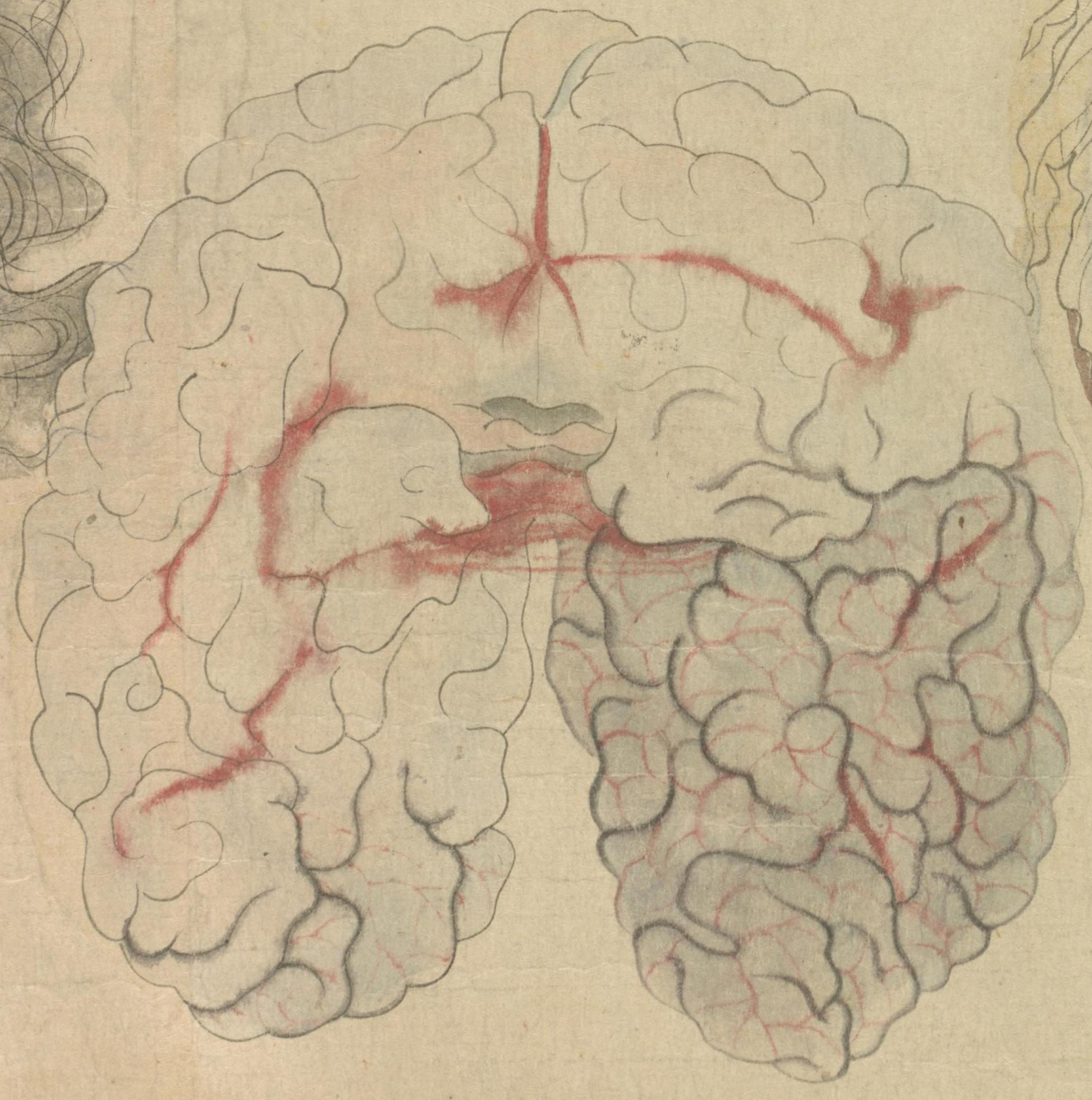

出上腦見

諸神経

同出下腦見骨空之接

於脊梁骨髄

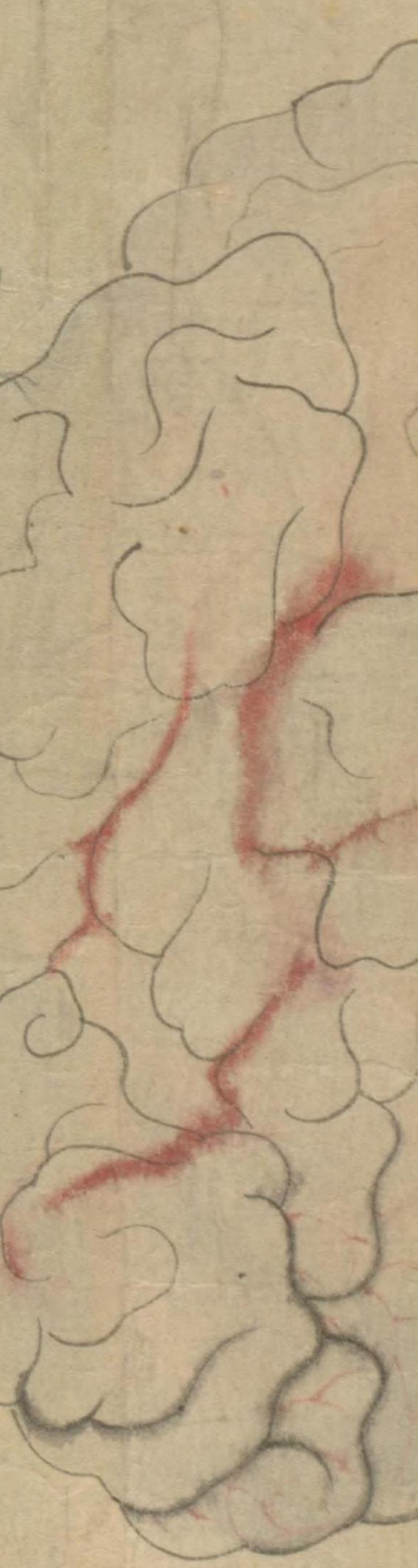

出上腦見諸神経

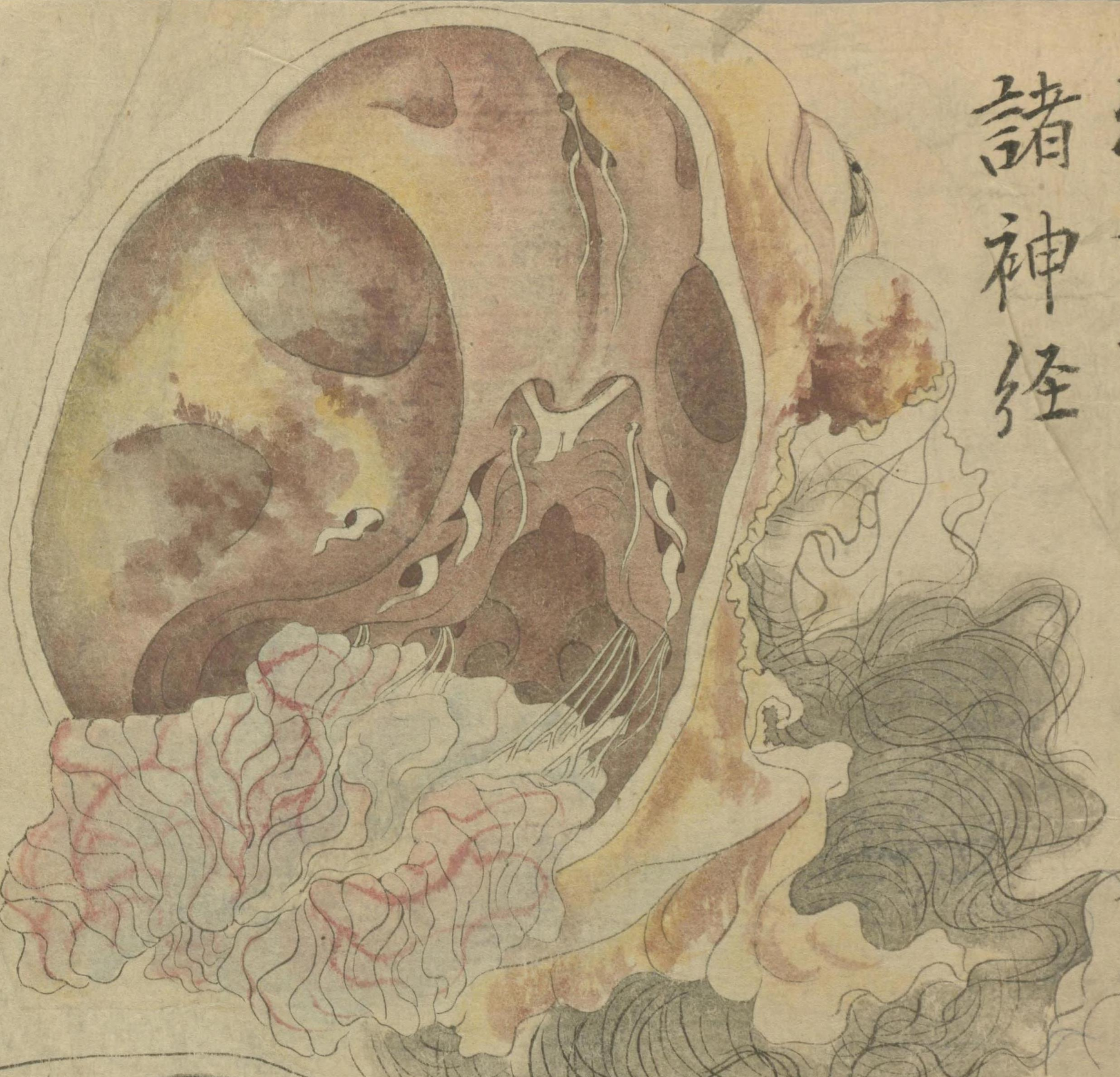

同出下腦見骨空之様於脊梁骨髄

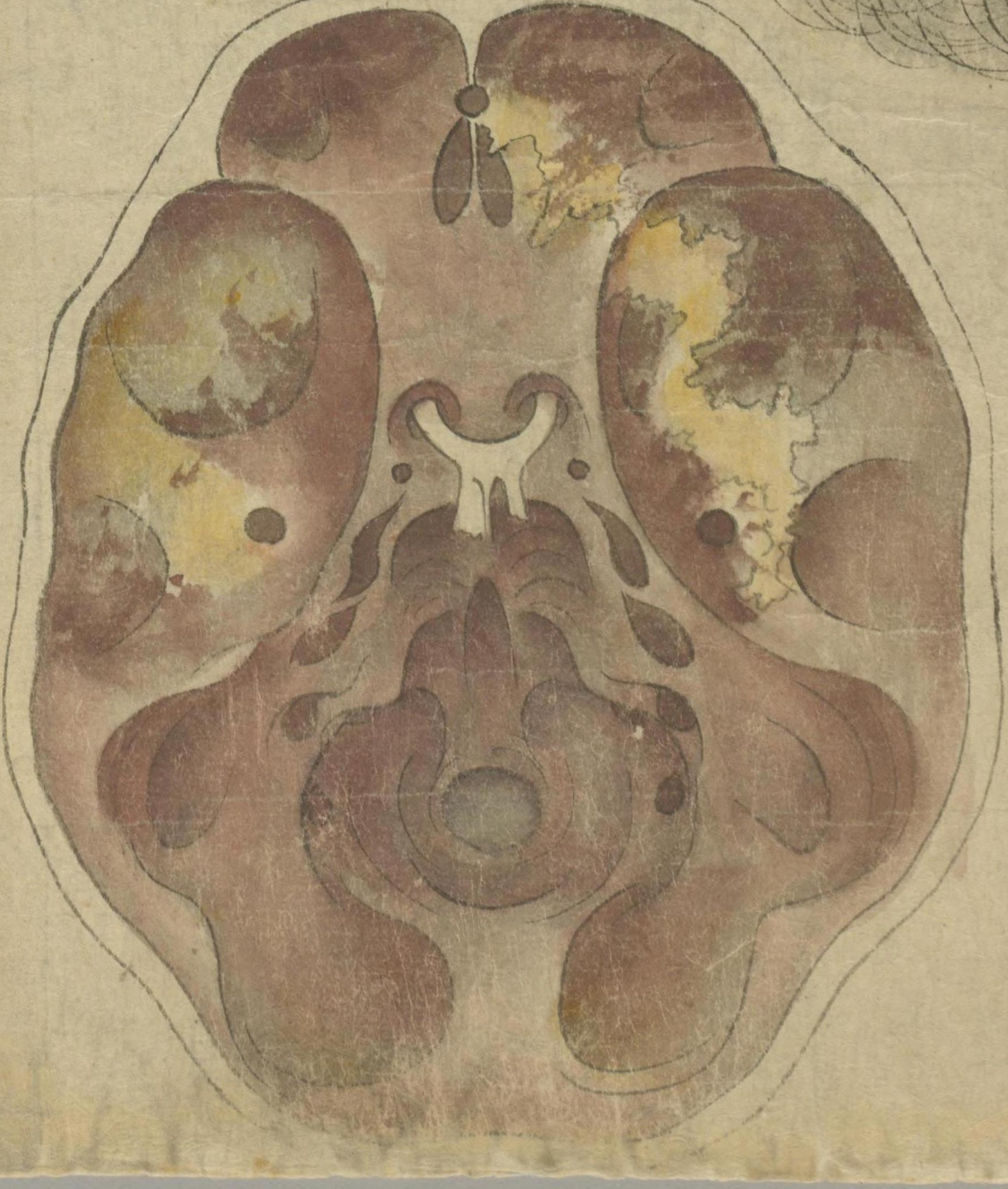

下腦全象

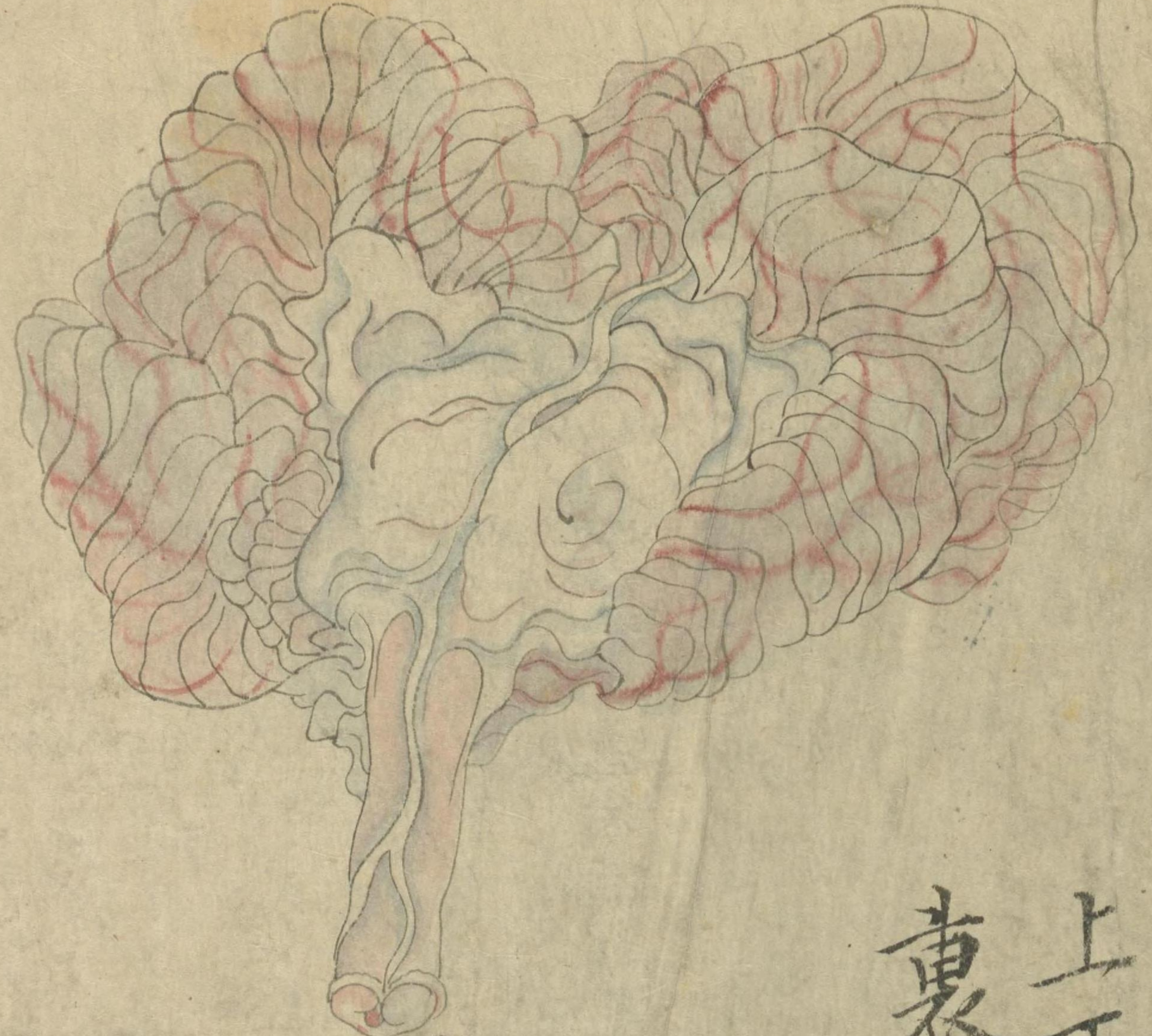

上下顎之裏面

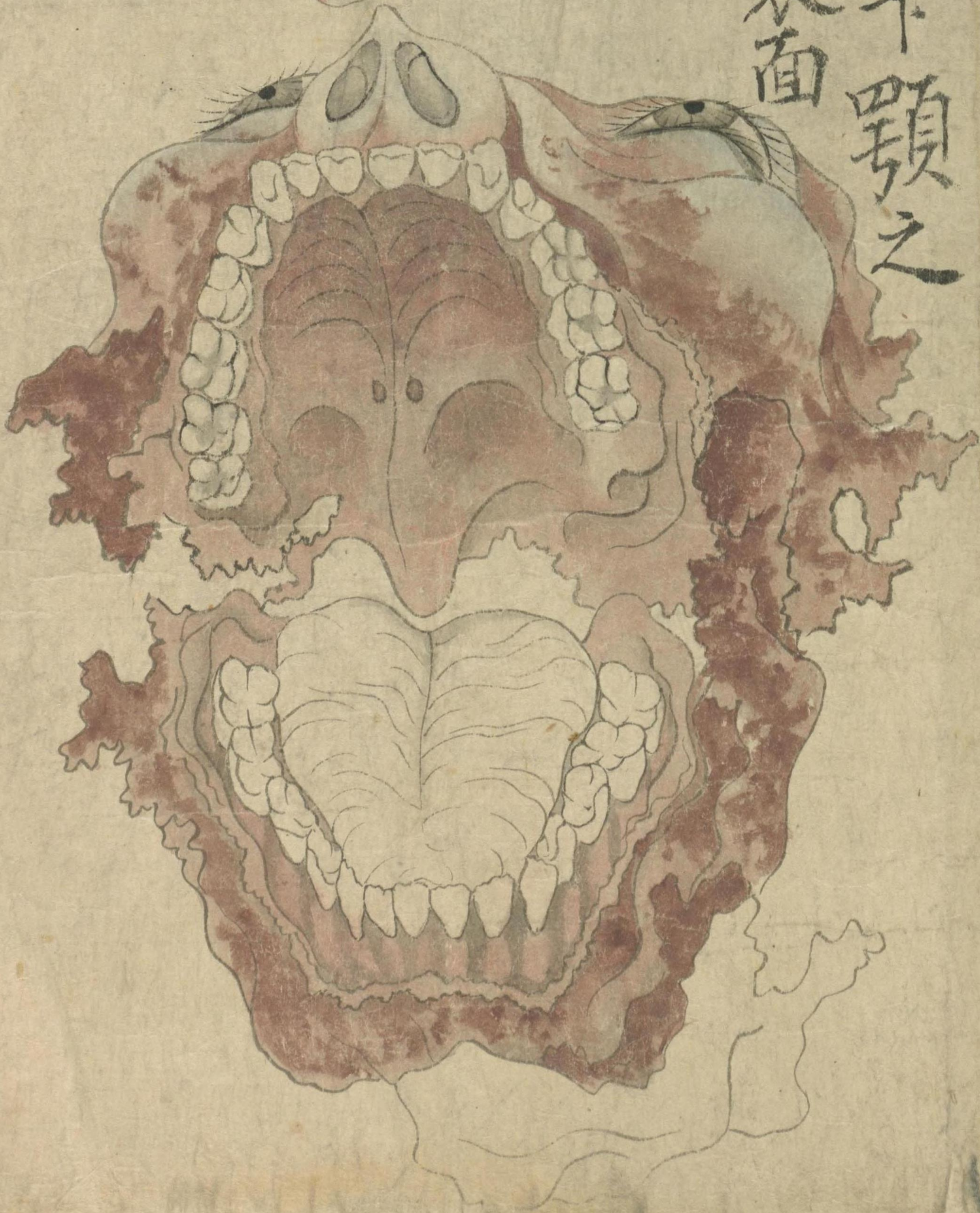

舌縦割

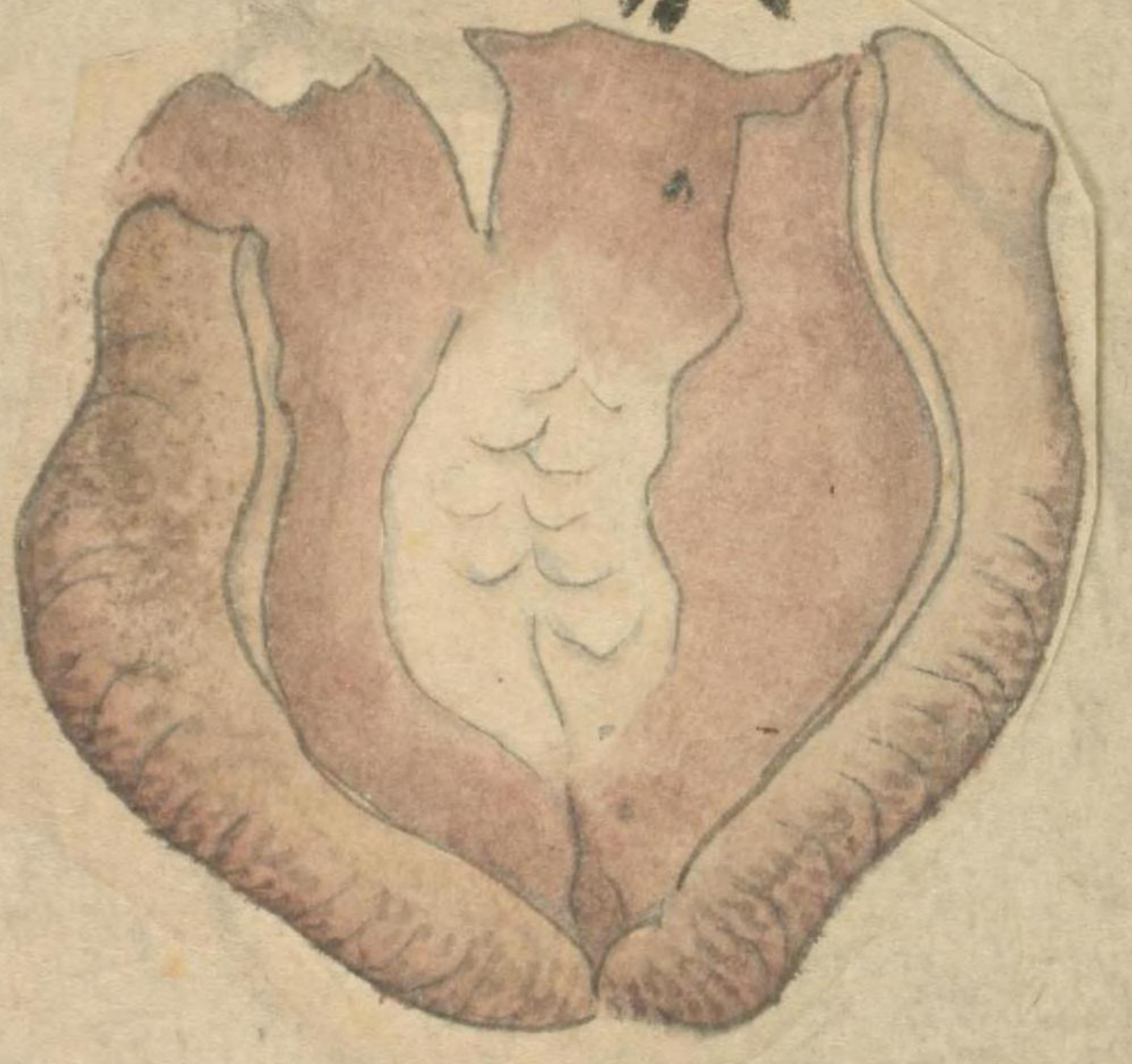

同裡面

同裡面

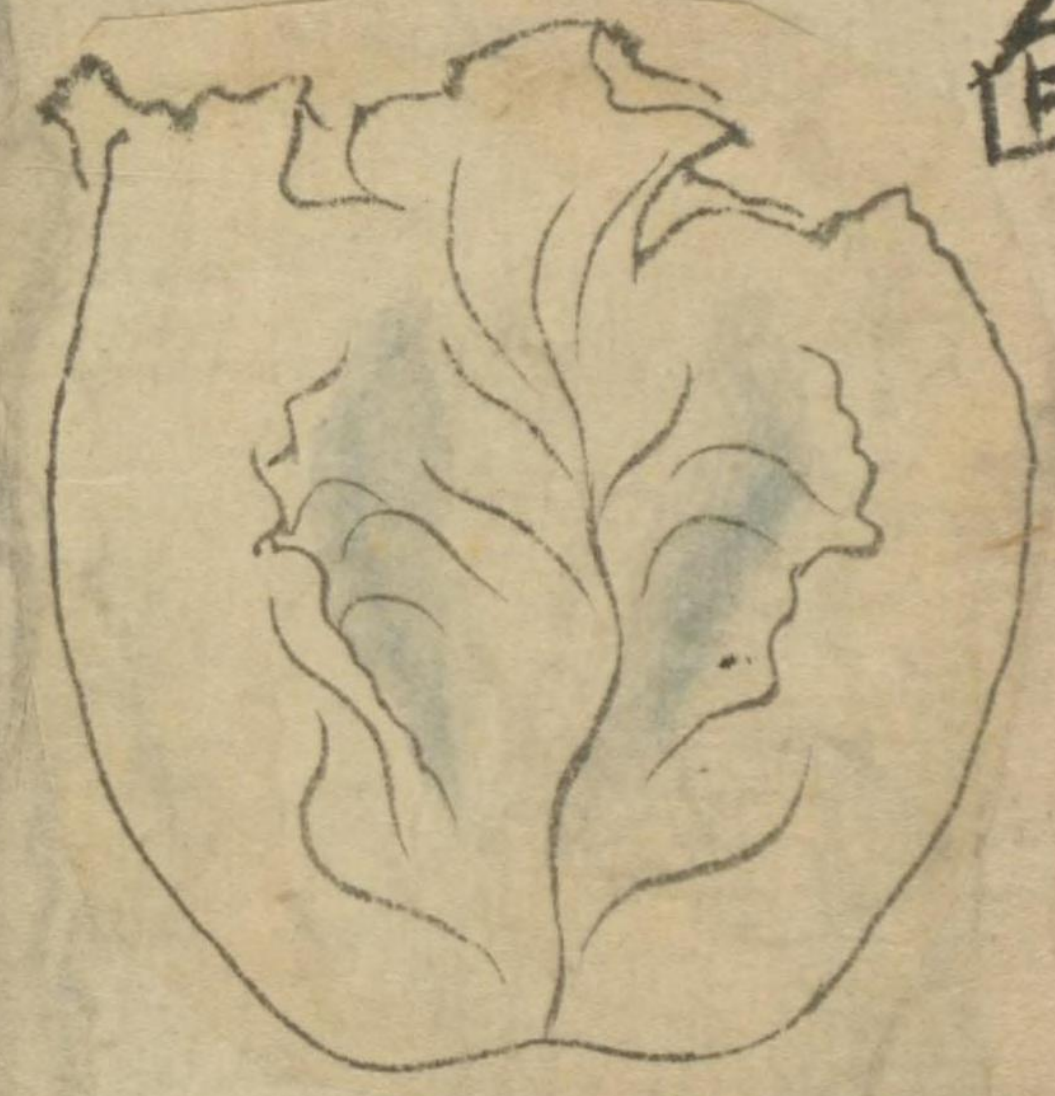

十七
刑屍之自軀

細墨去
次ニアイ曲

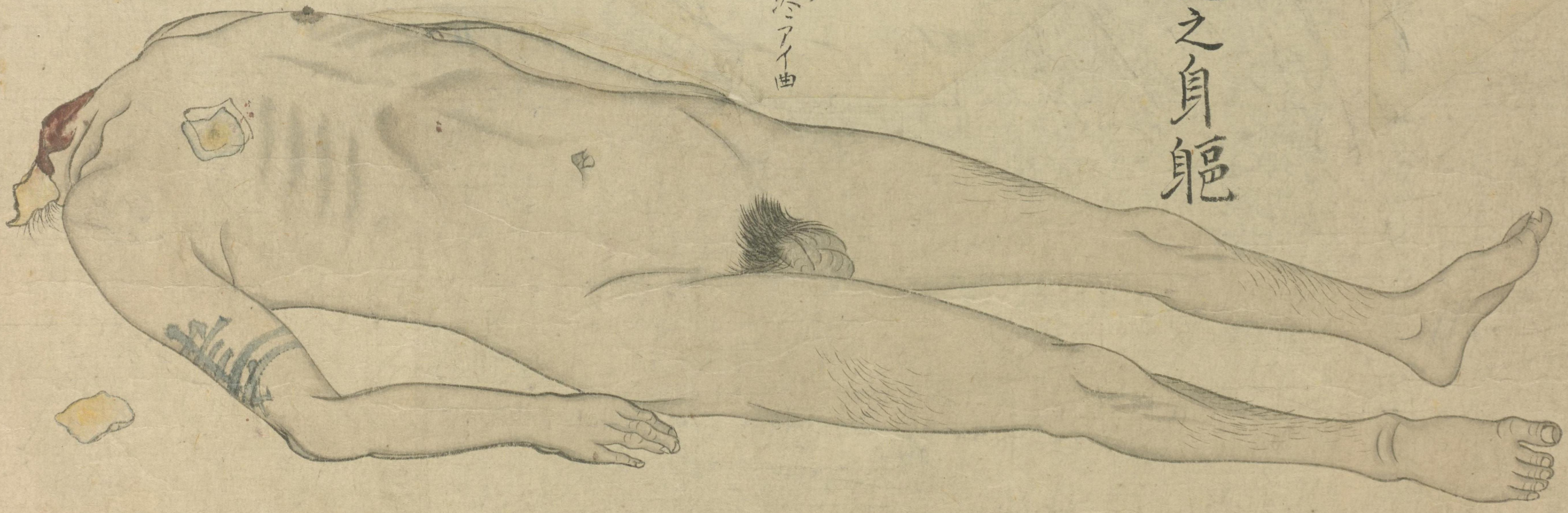

自斷首口

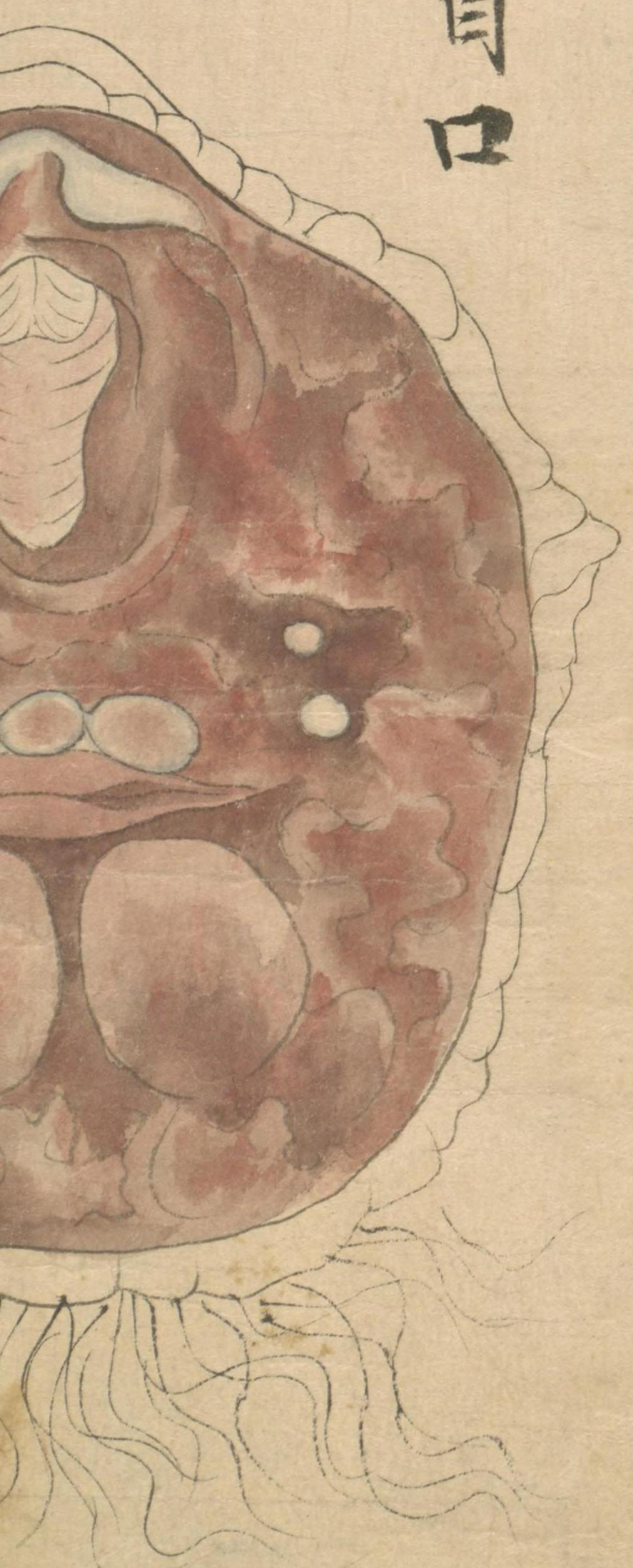

自斷首口

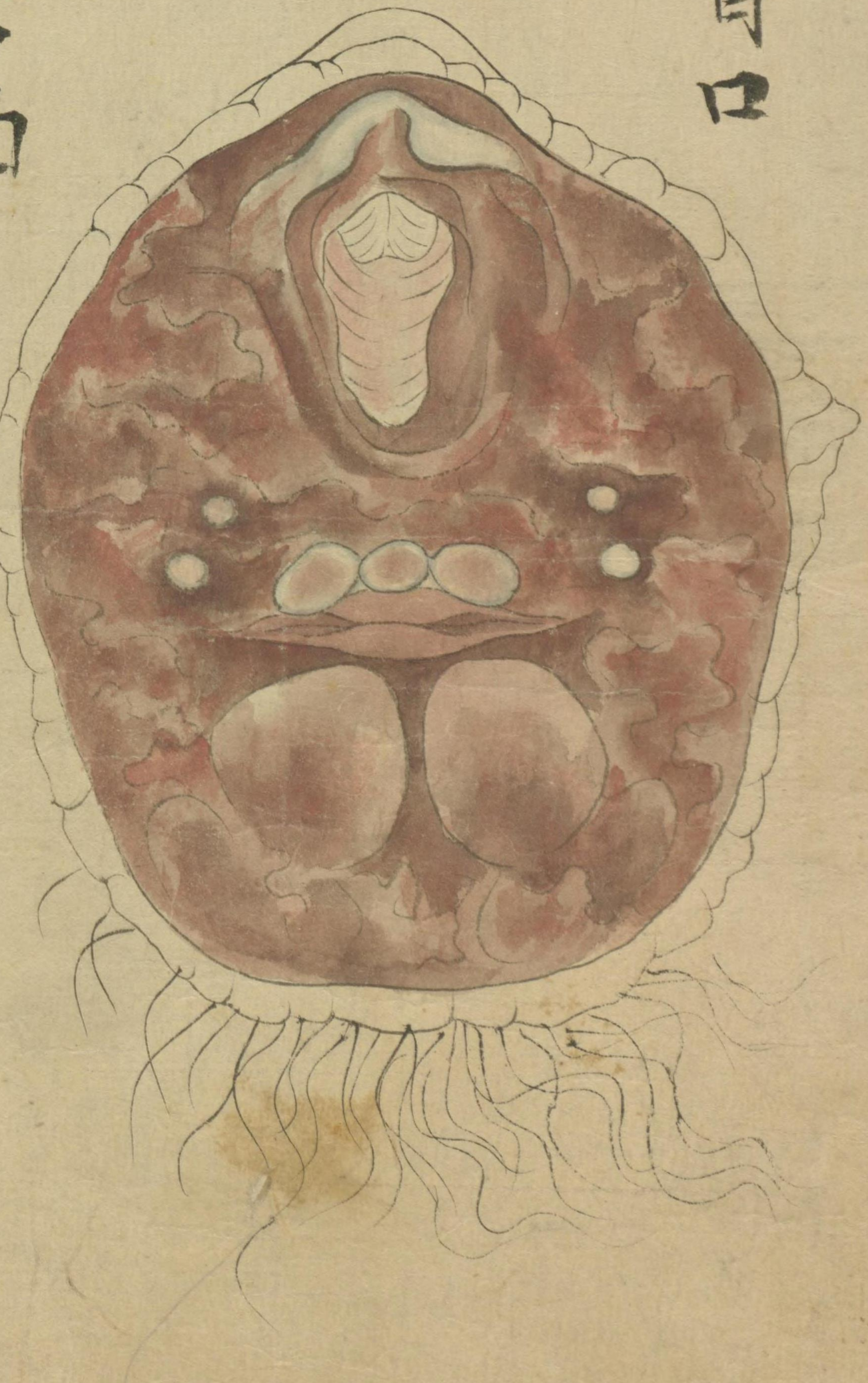

剮胸皮其下面

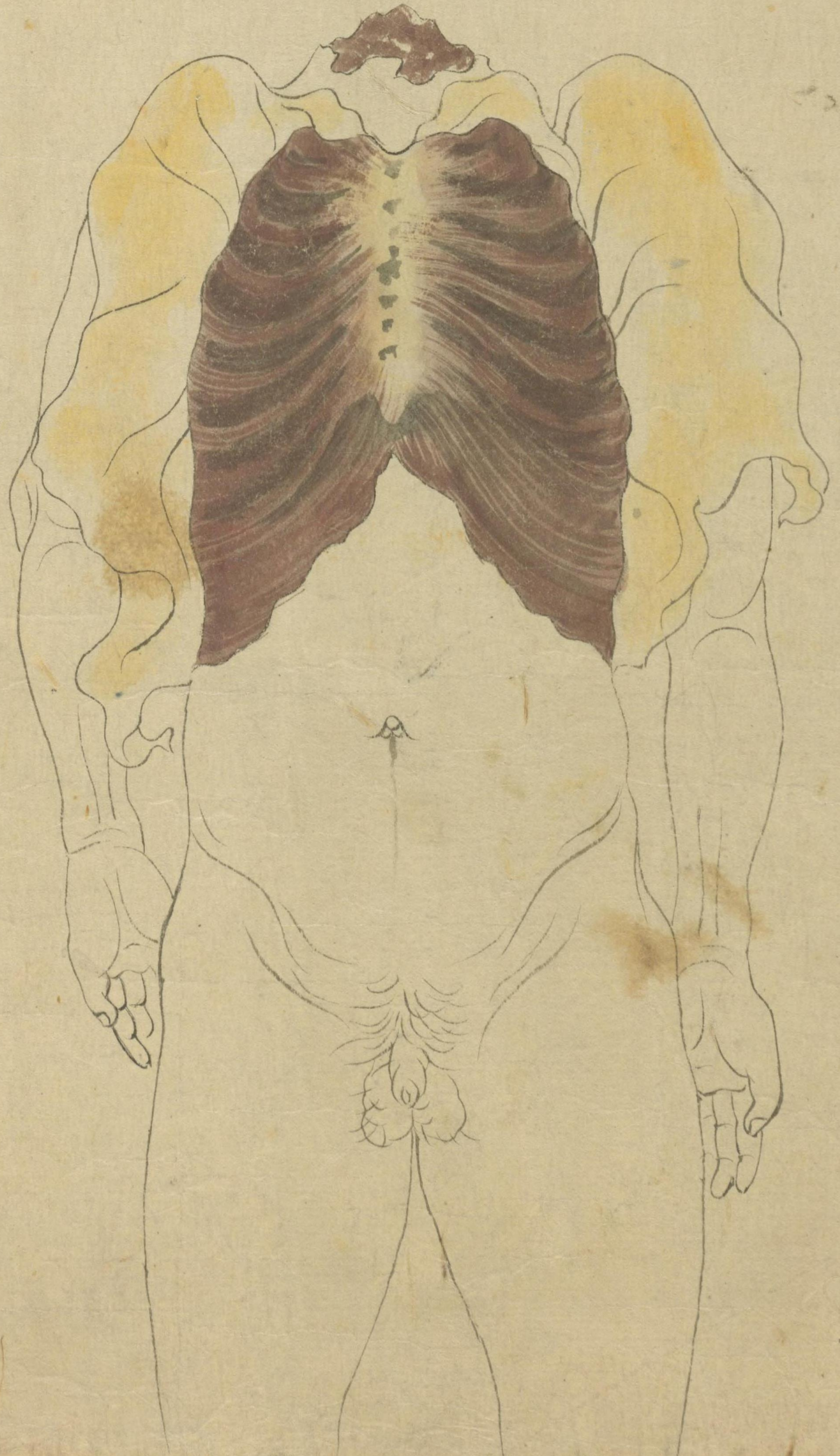

排肋骨其下面

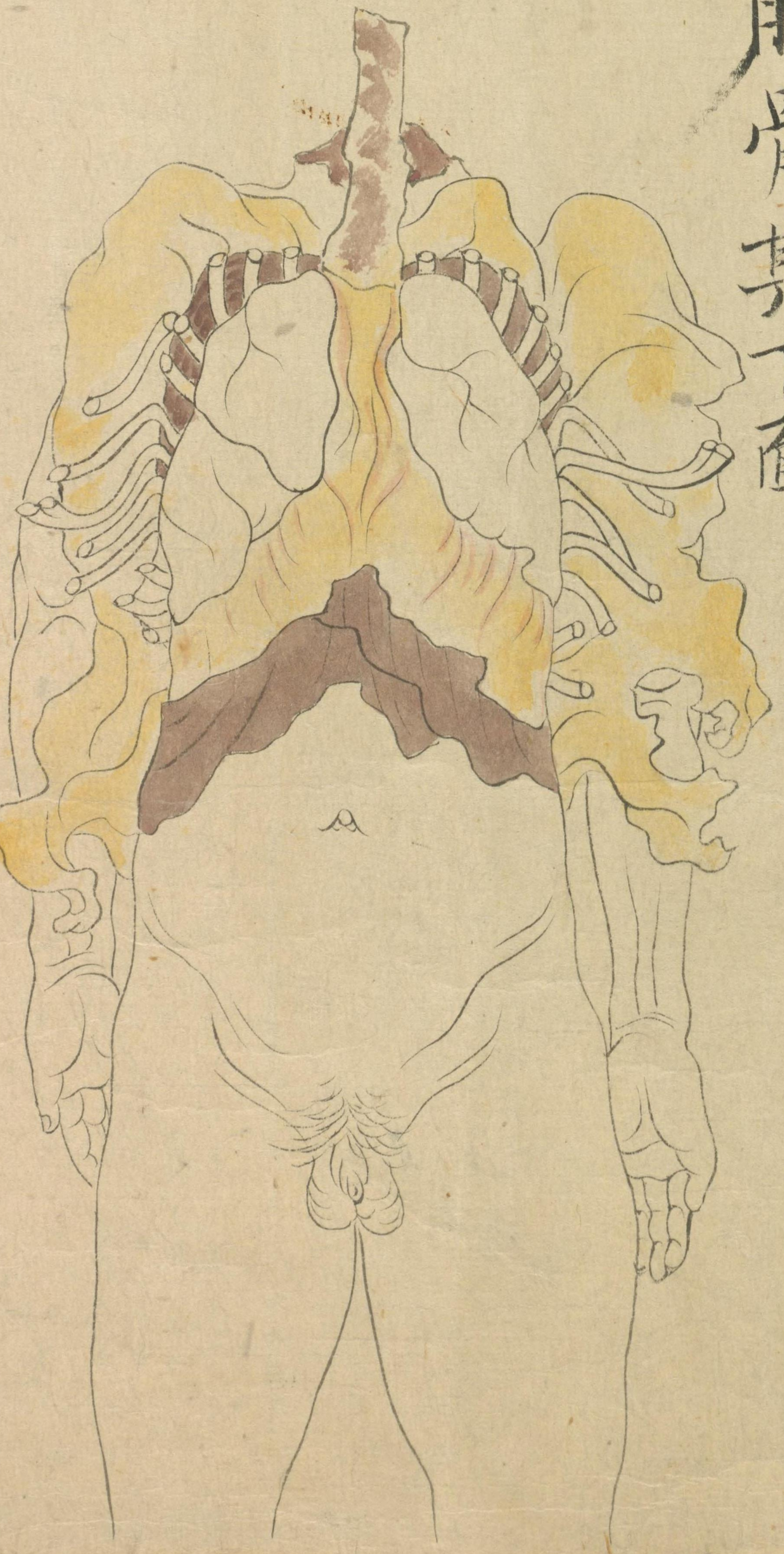

開胸腹見其内象

開胸腹見其内象

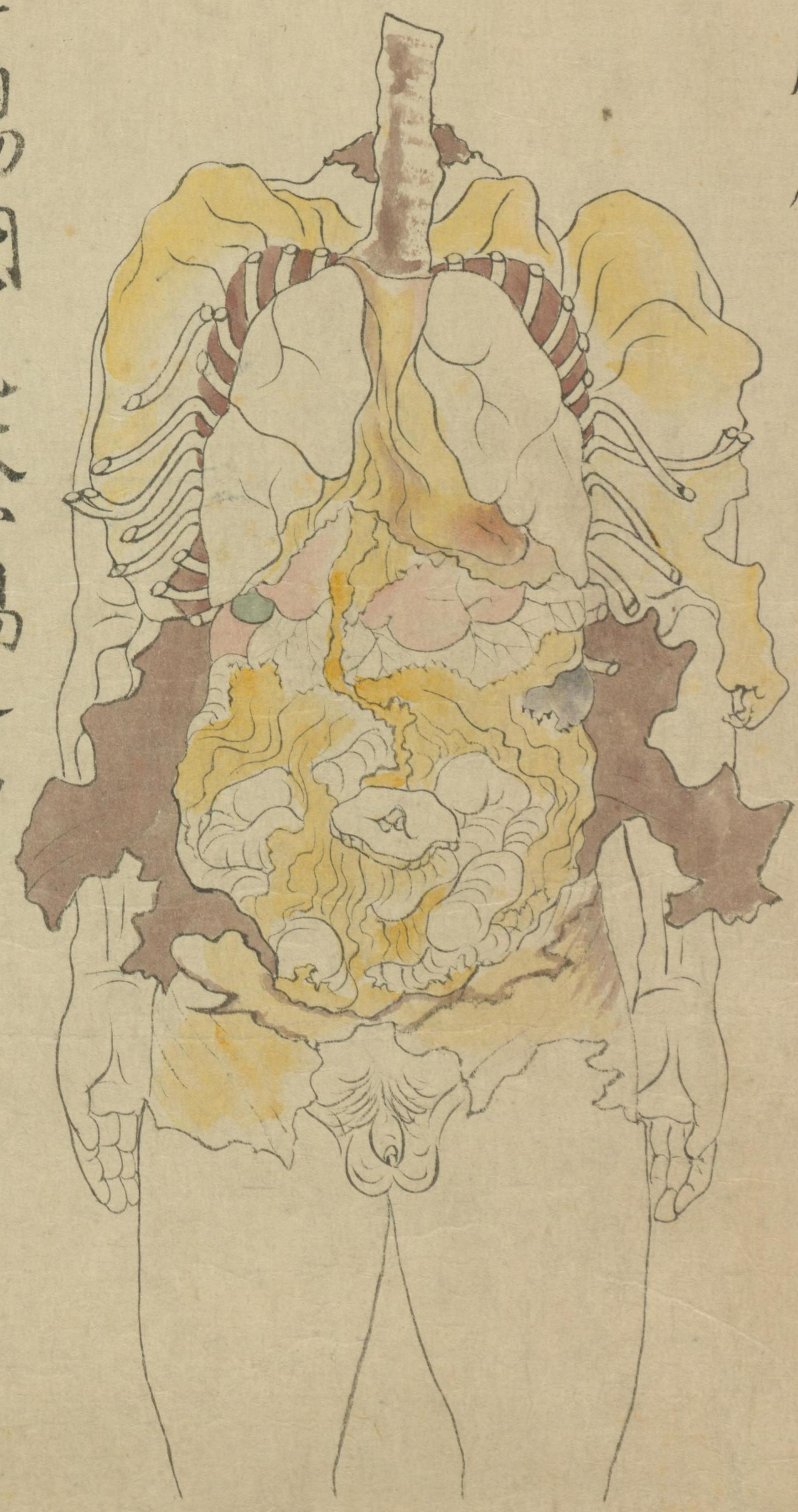

絳腸網見大小腸之序列

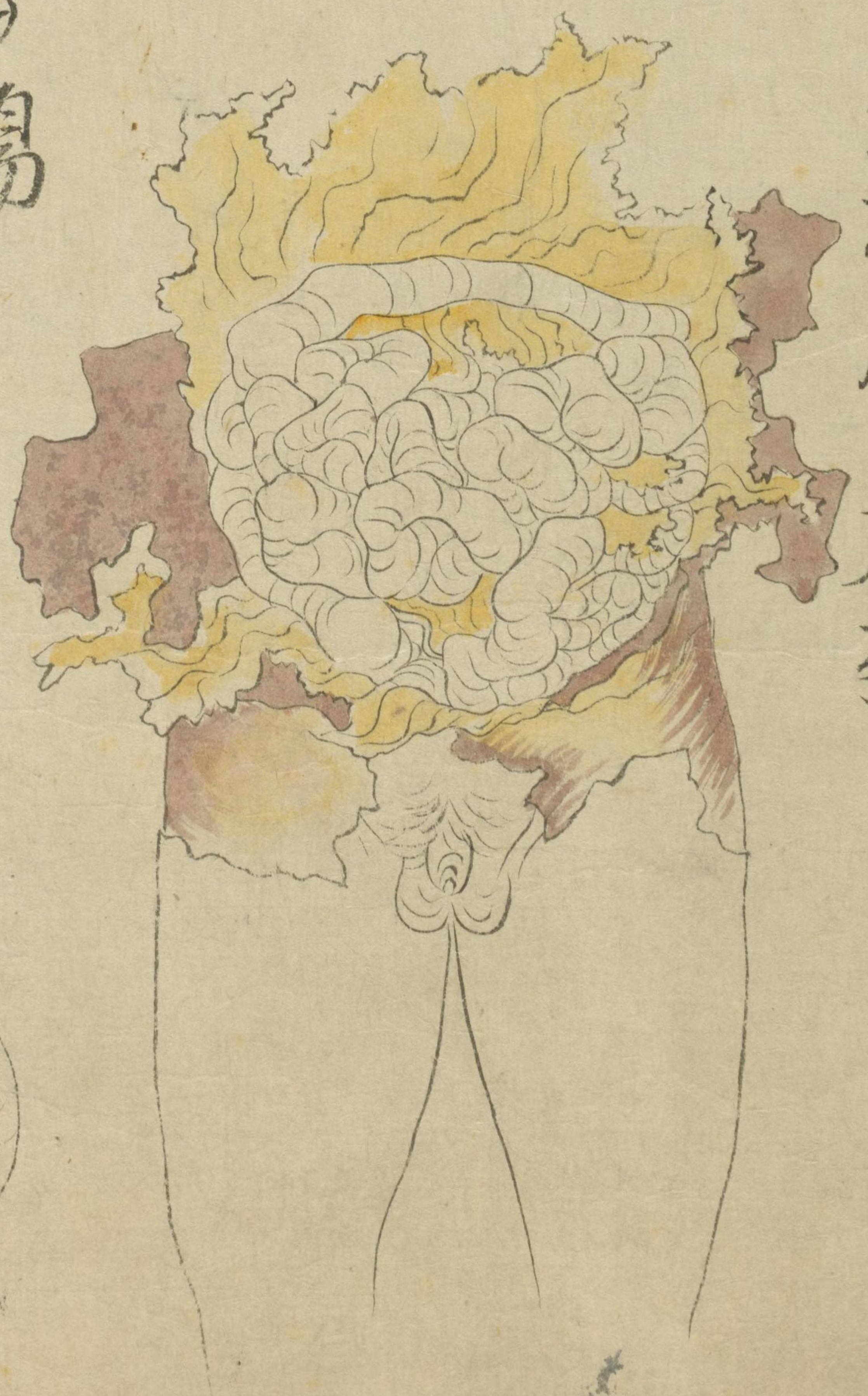

出腸

出諸臓府見其連属之全
前面

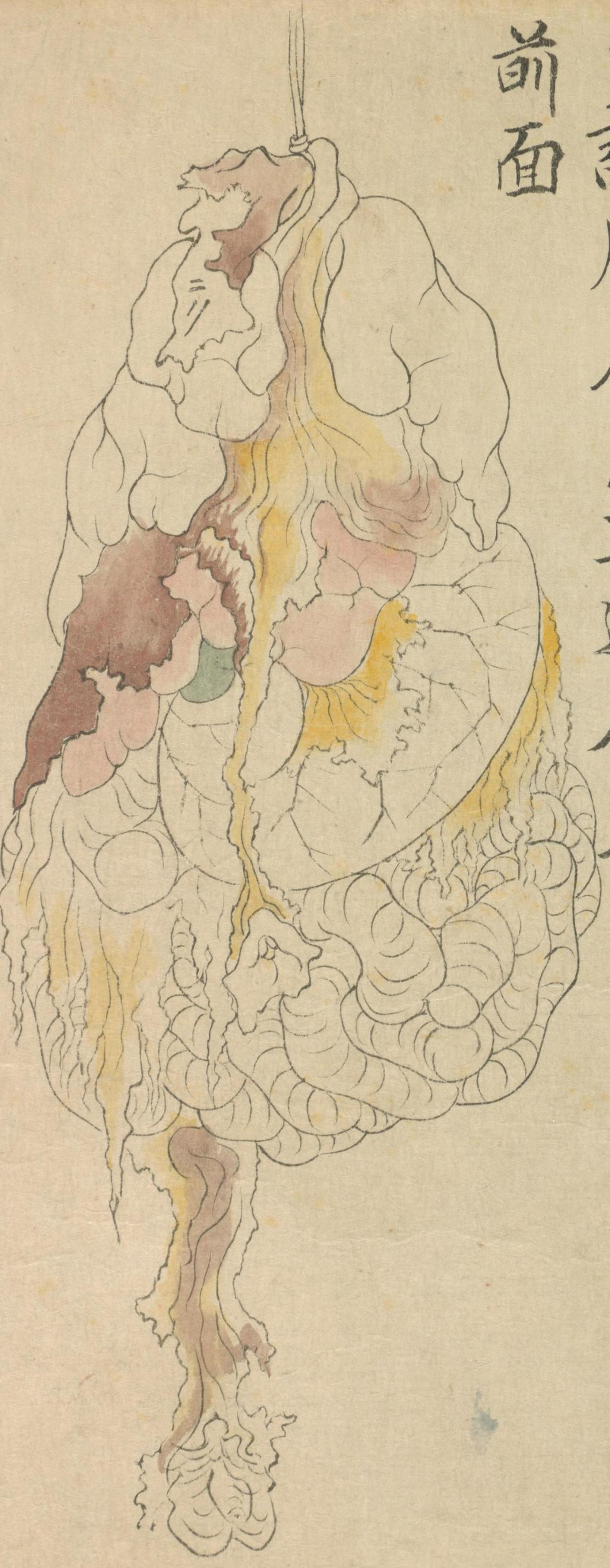

出諸臓府懸之扵架
背面

出諸臓府見其連屬之全
前面

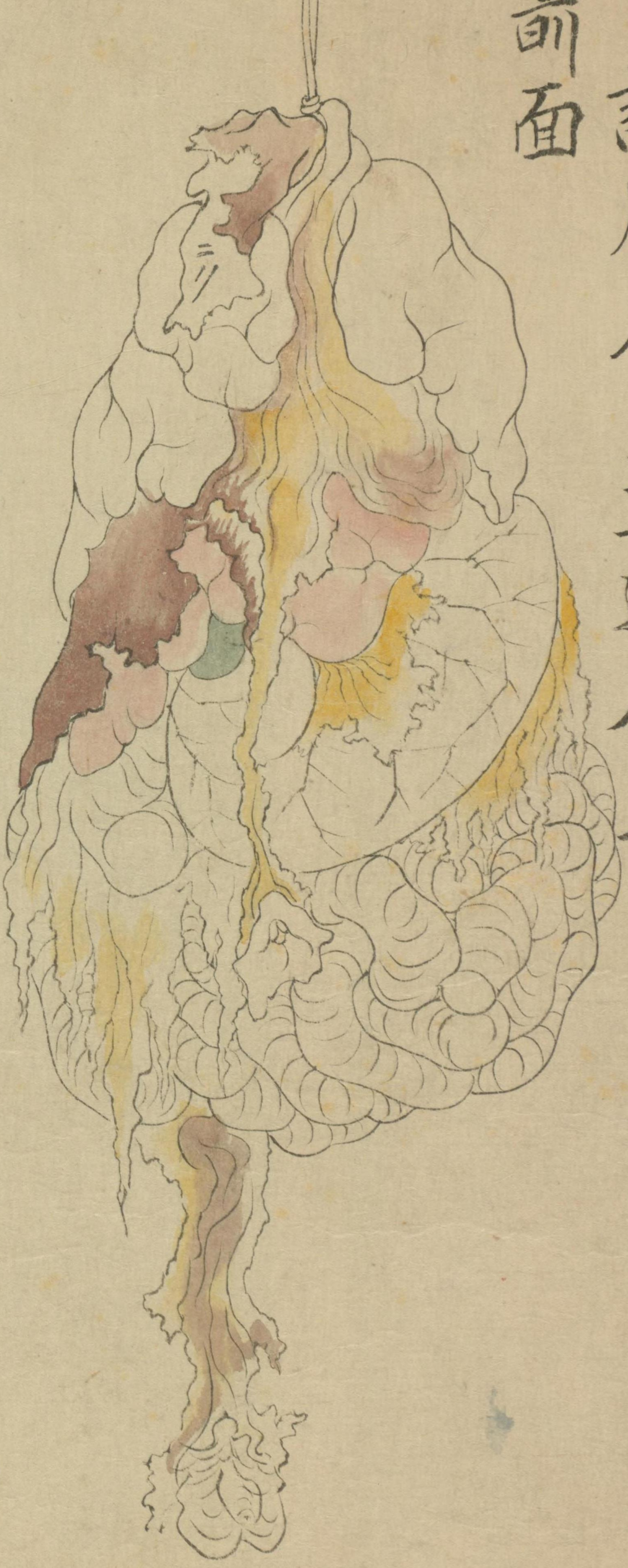

出諸臓府懸之於架
背面

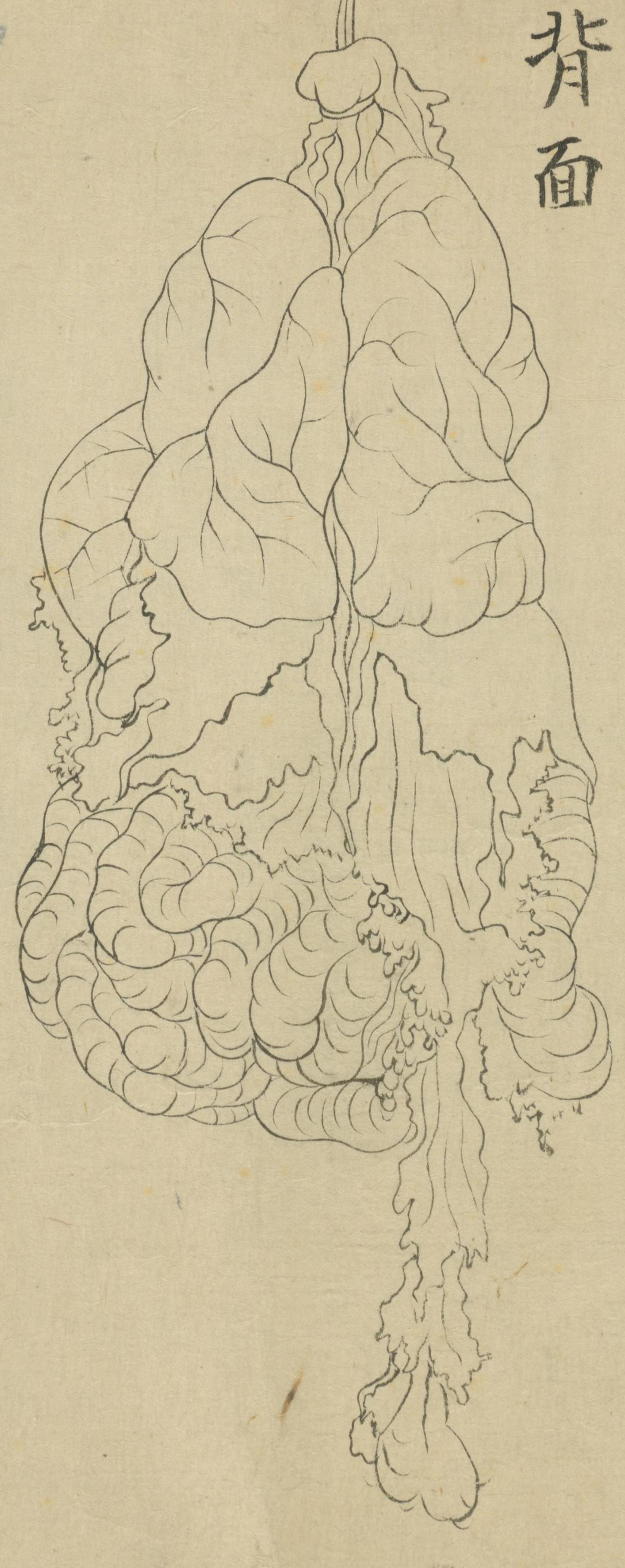

二十五
肺前面

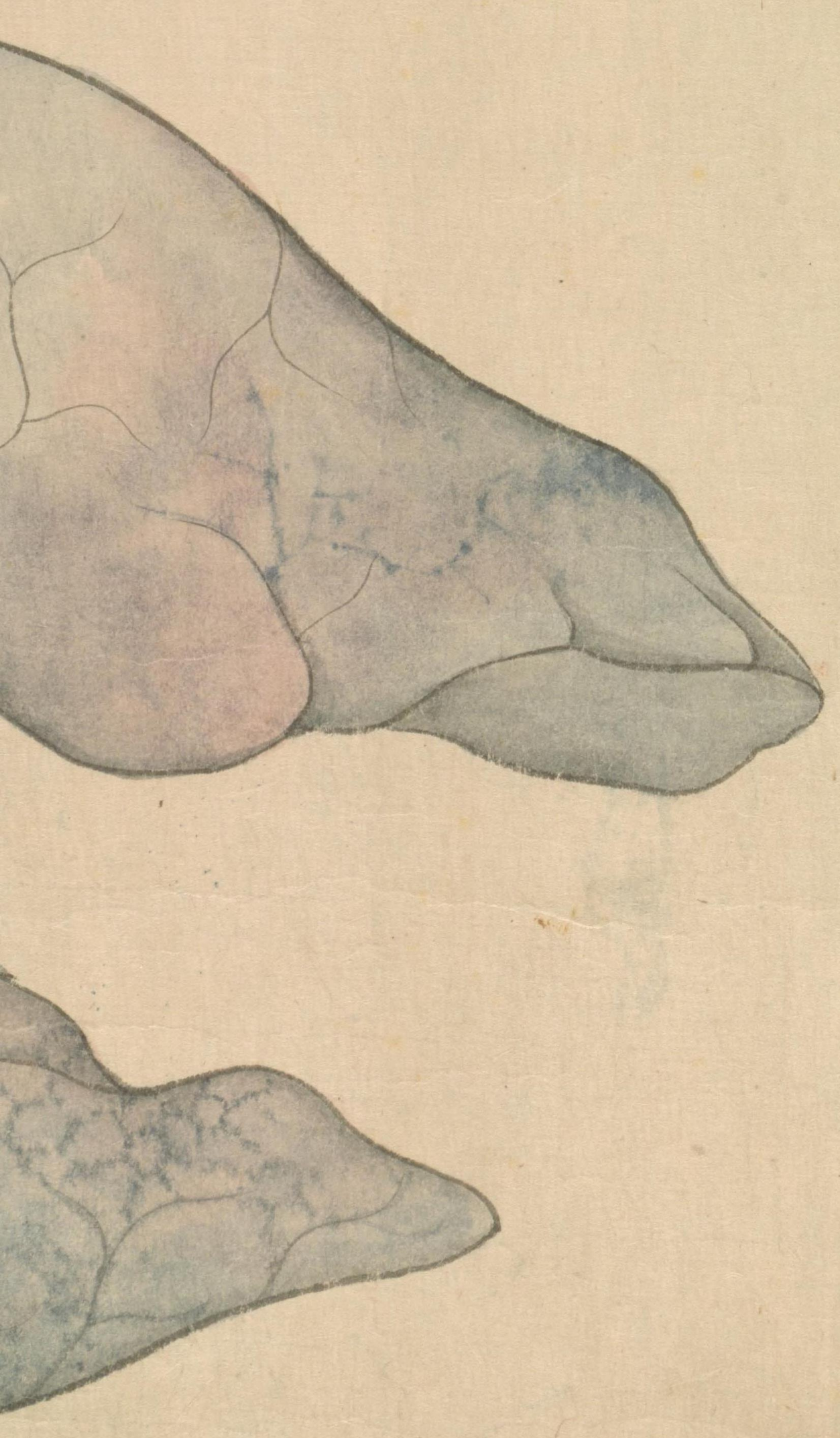

二十五
肺前面

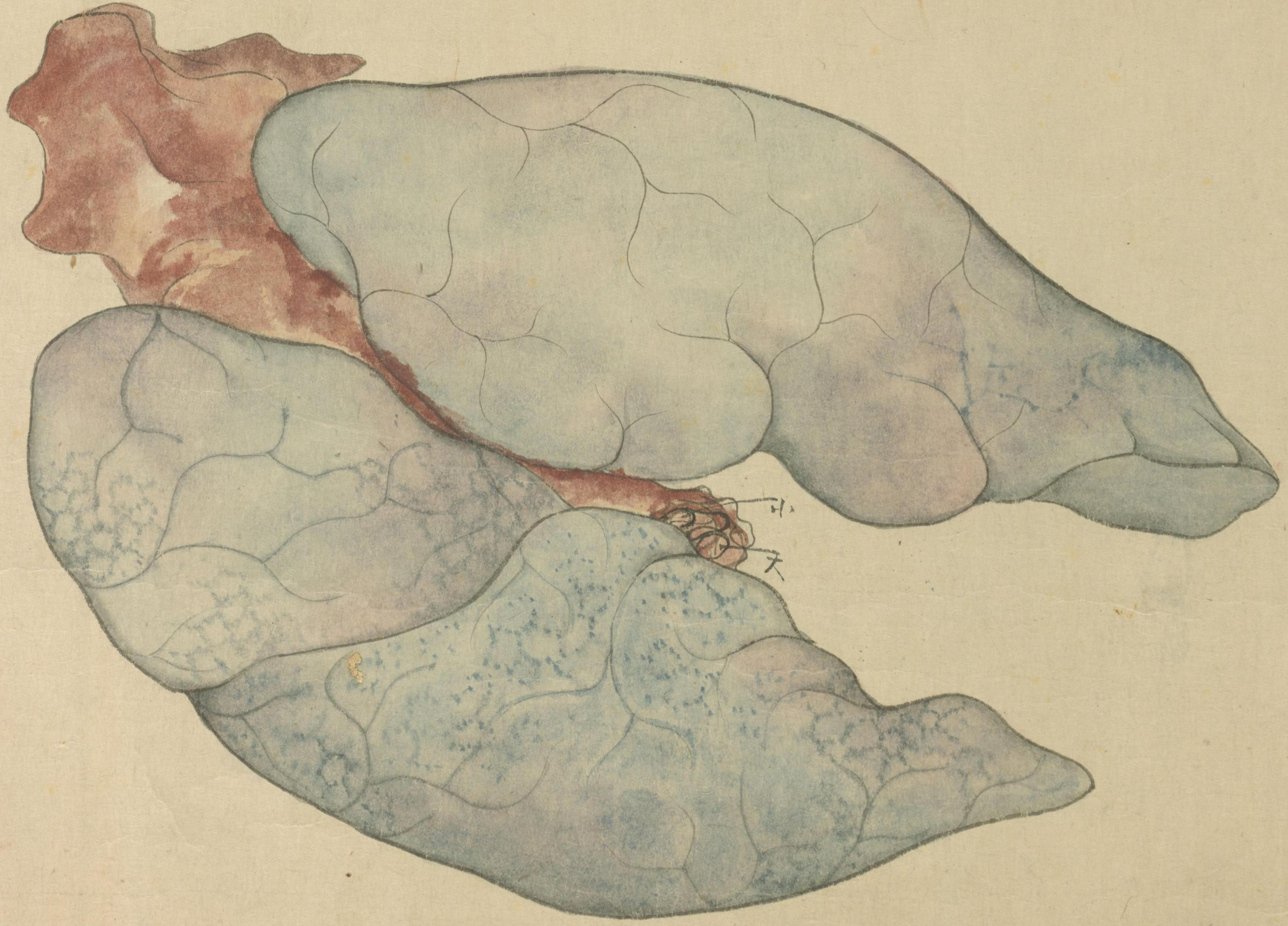

二十六
同後面

二十六
同後面

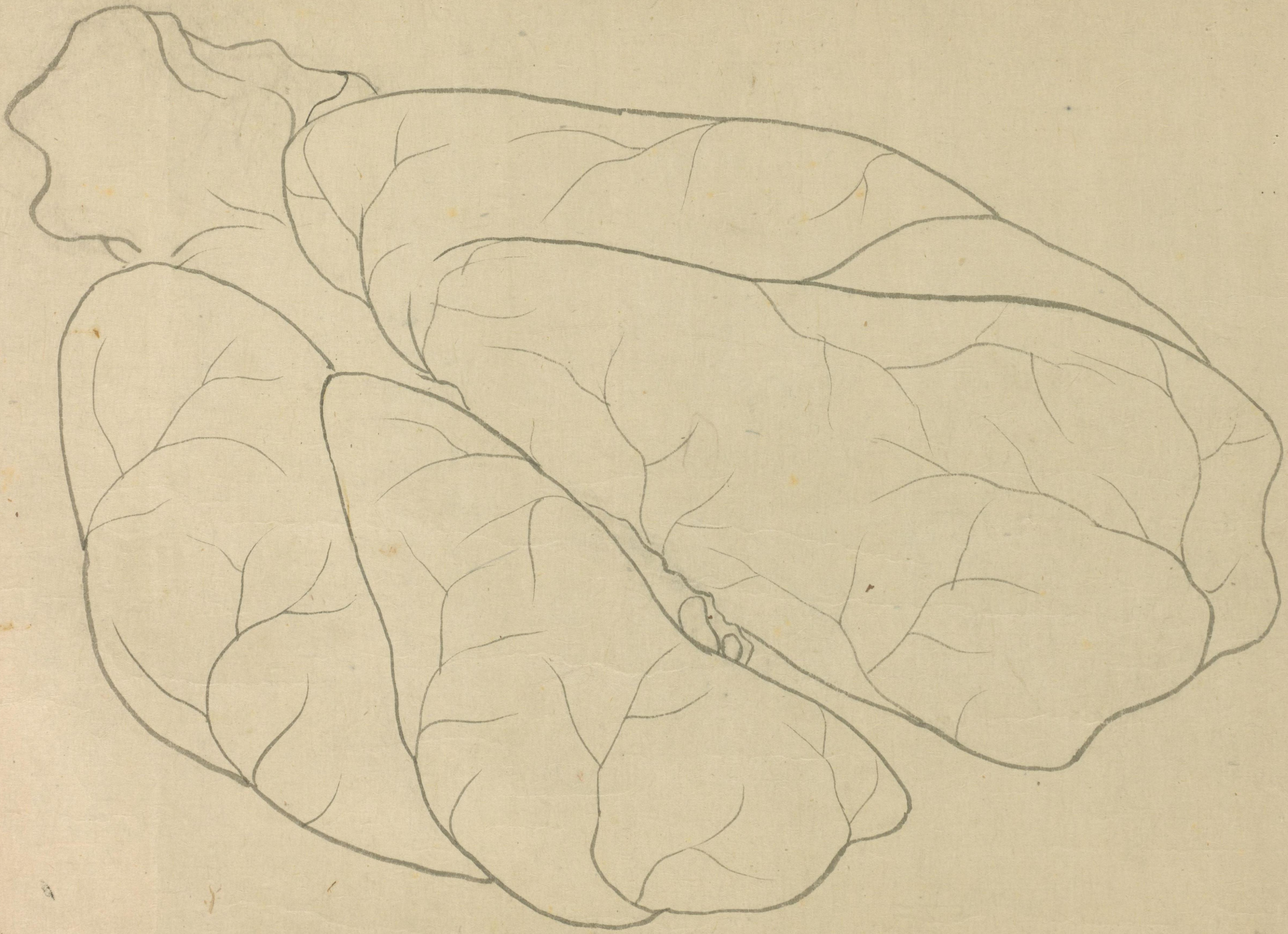

二十七

二十七
肺前面横断之図

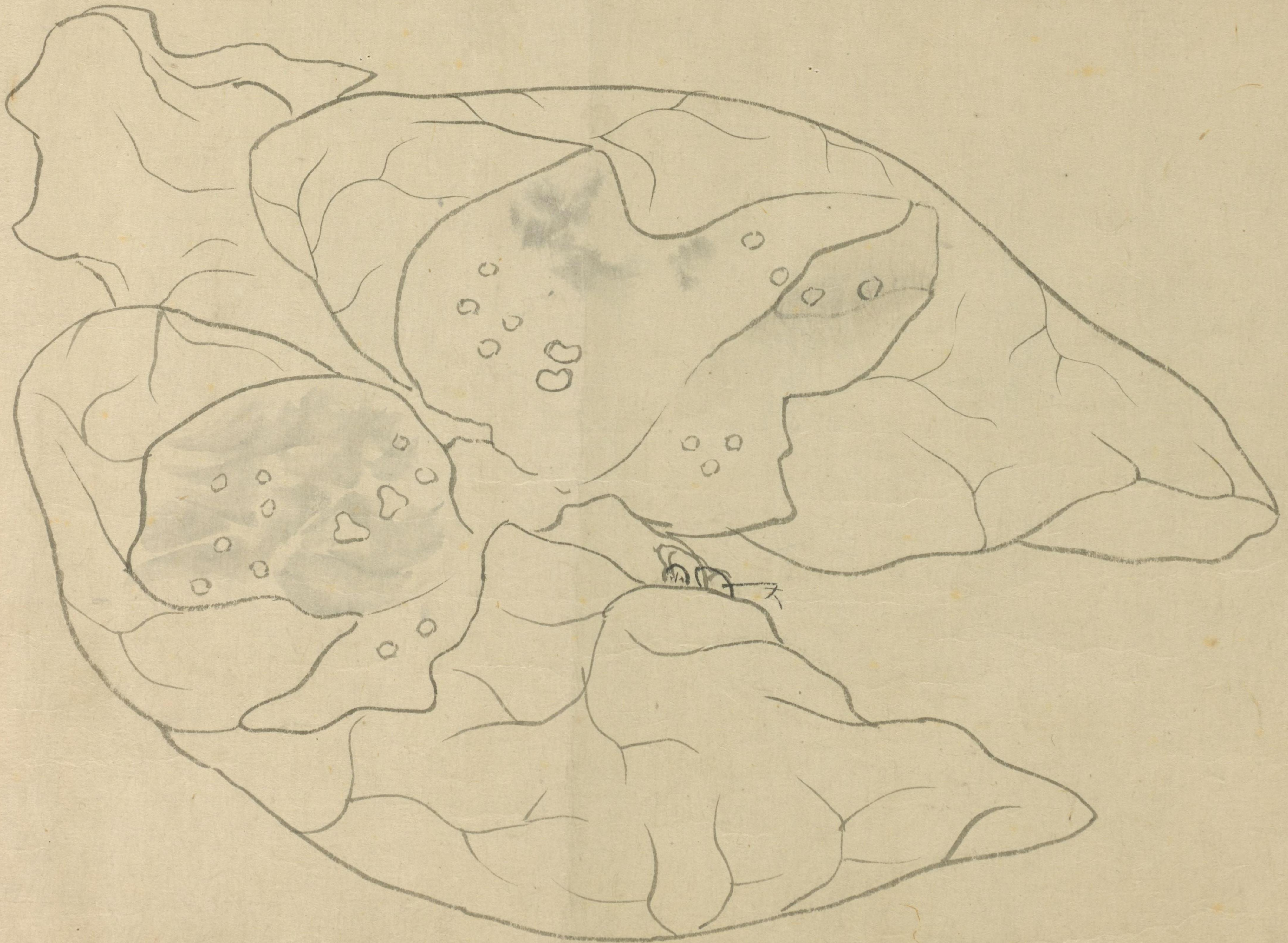

心臓前面

同後面

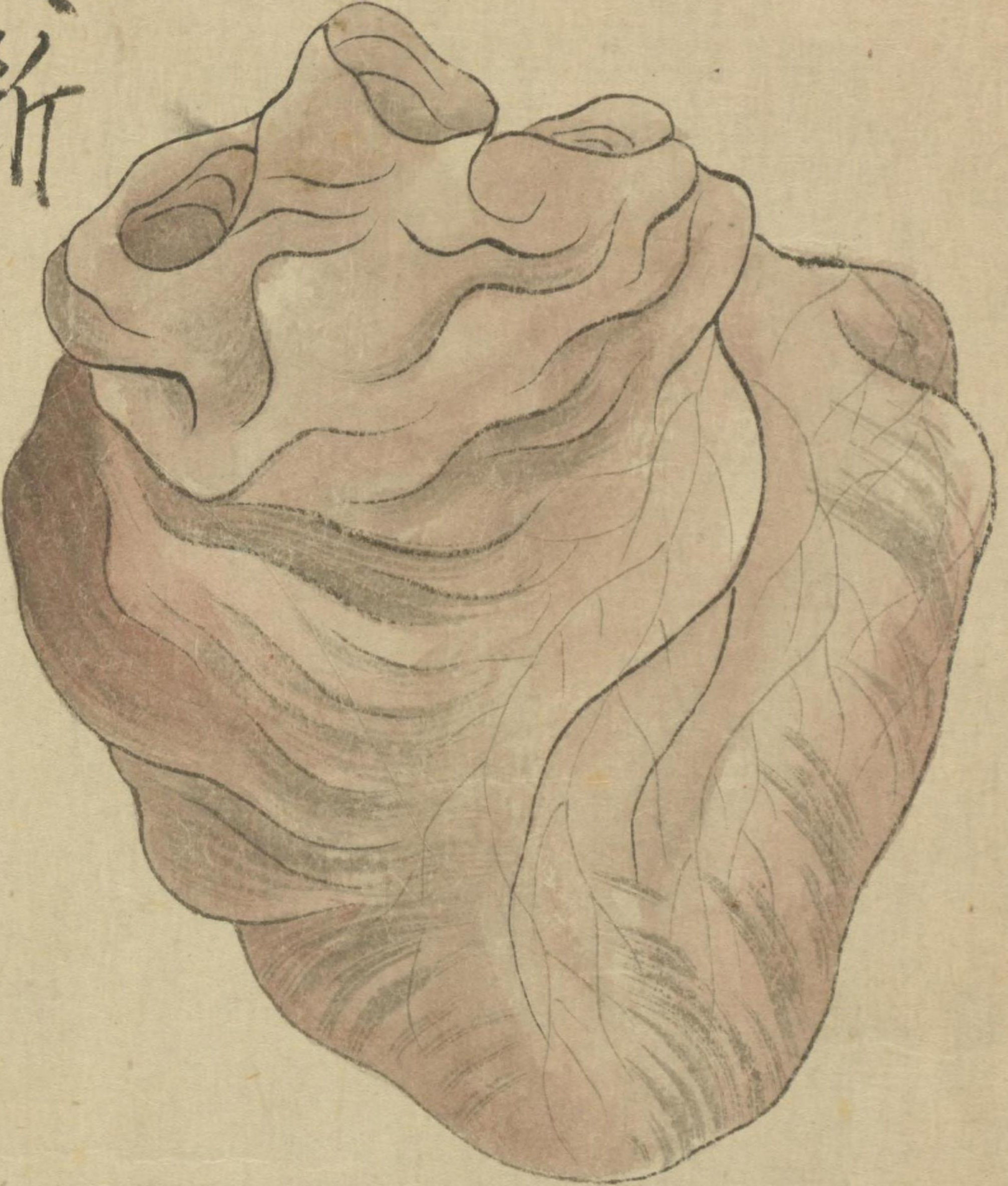
心臓前面

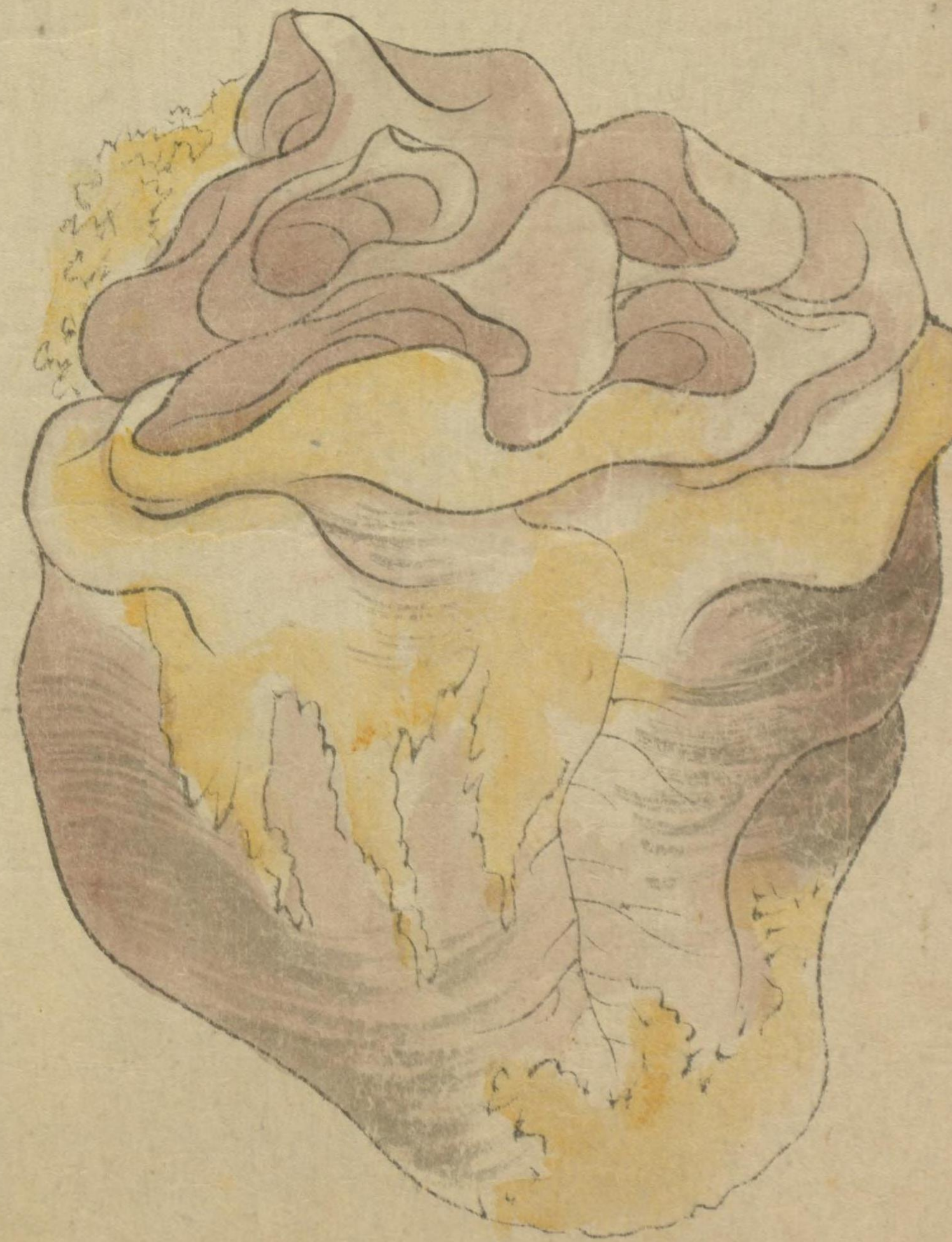
同後面

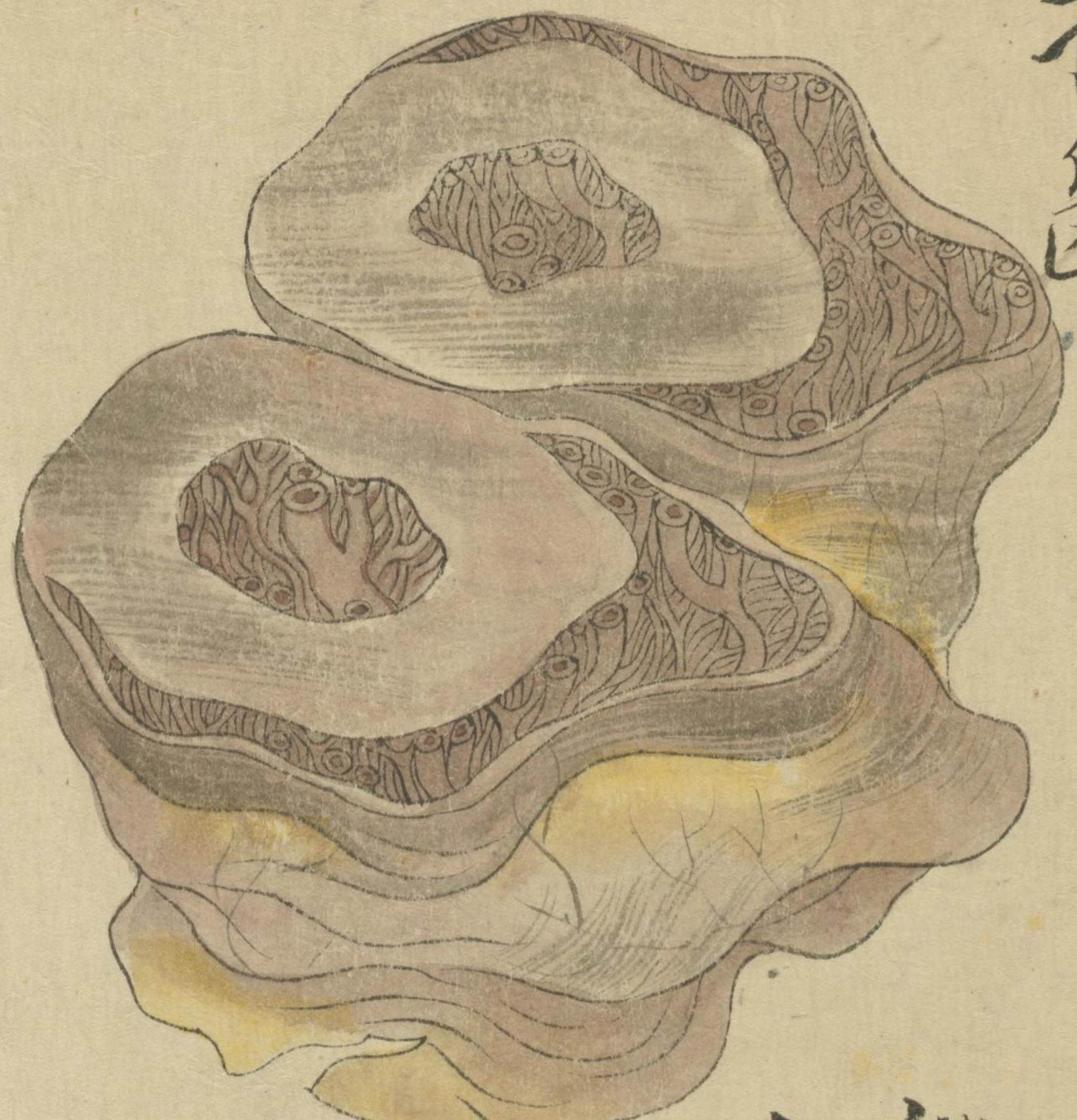
横断

縦断心之上辺

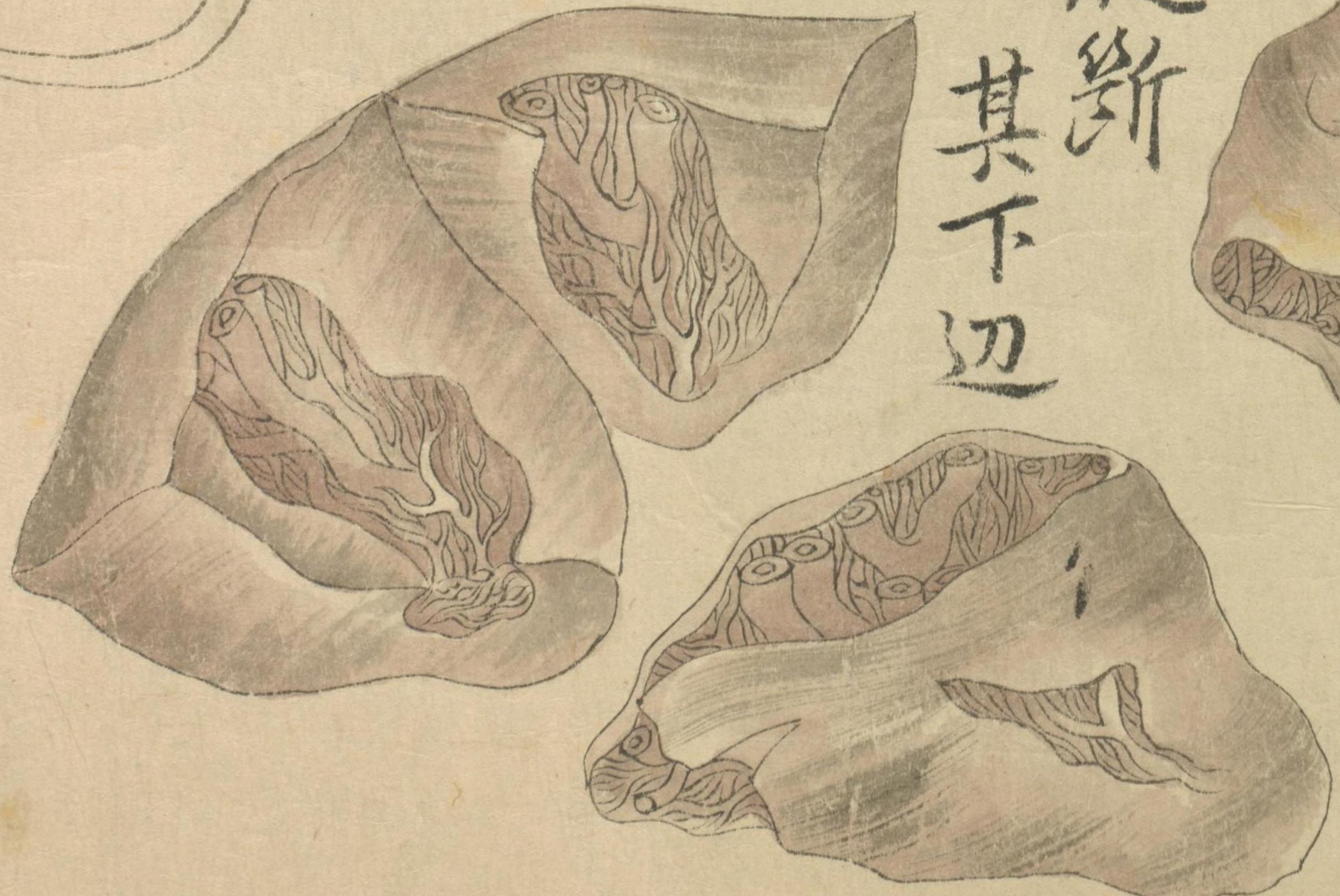
同縦断其下辺

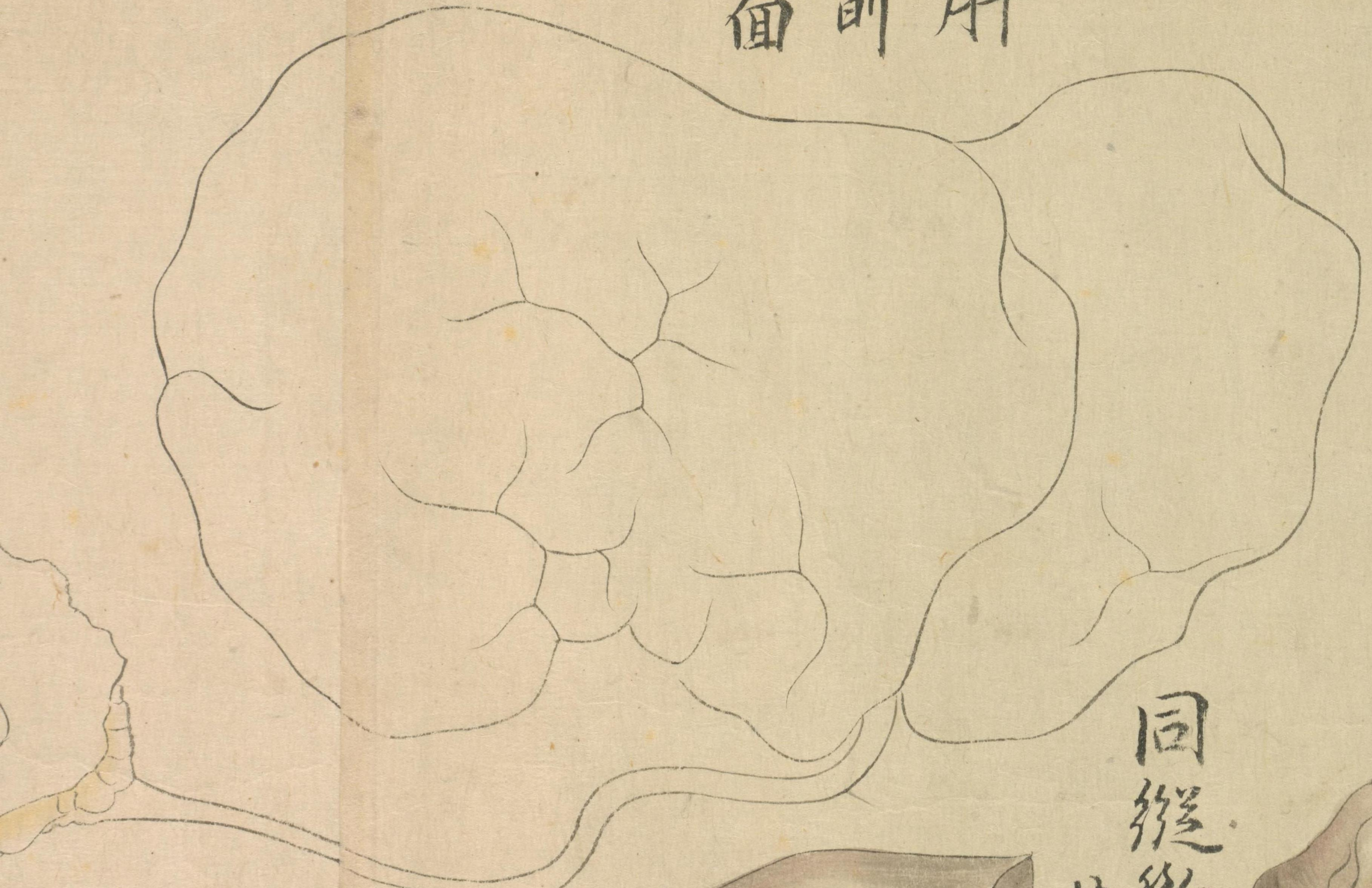
肝前面

肝後面與膽連

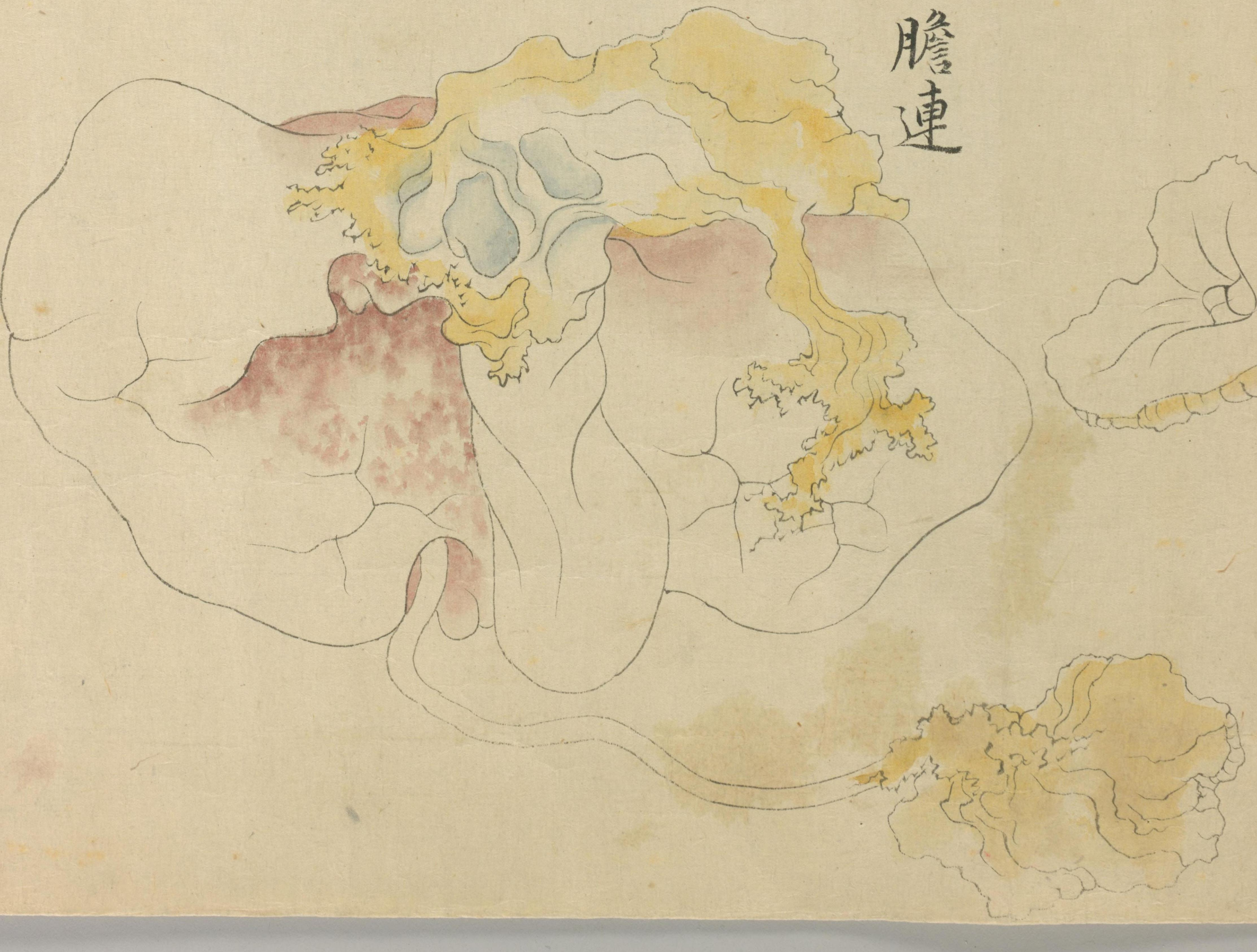

肝除膽以見其裏面

肝附胆以見其裏面

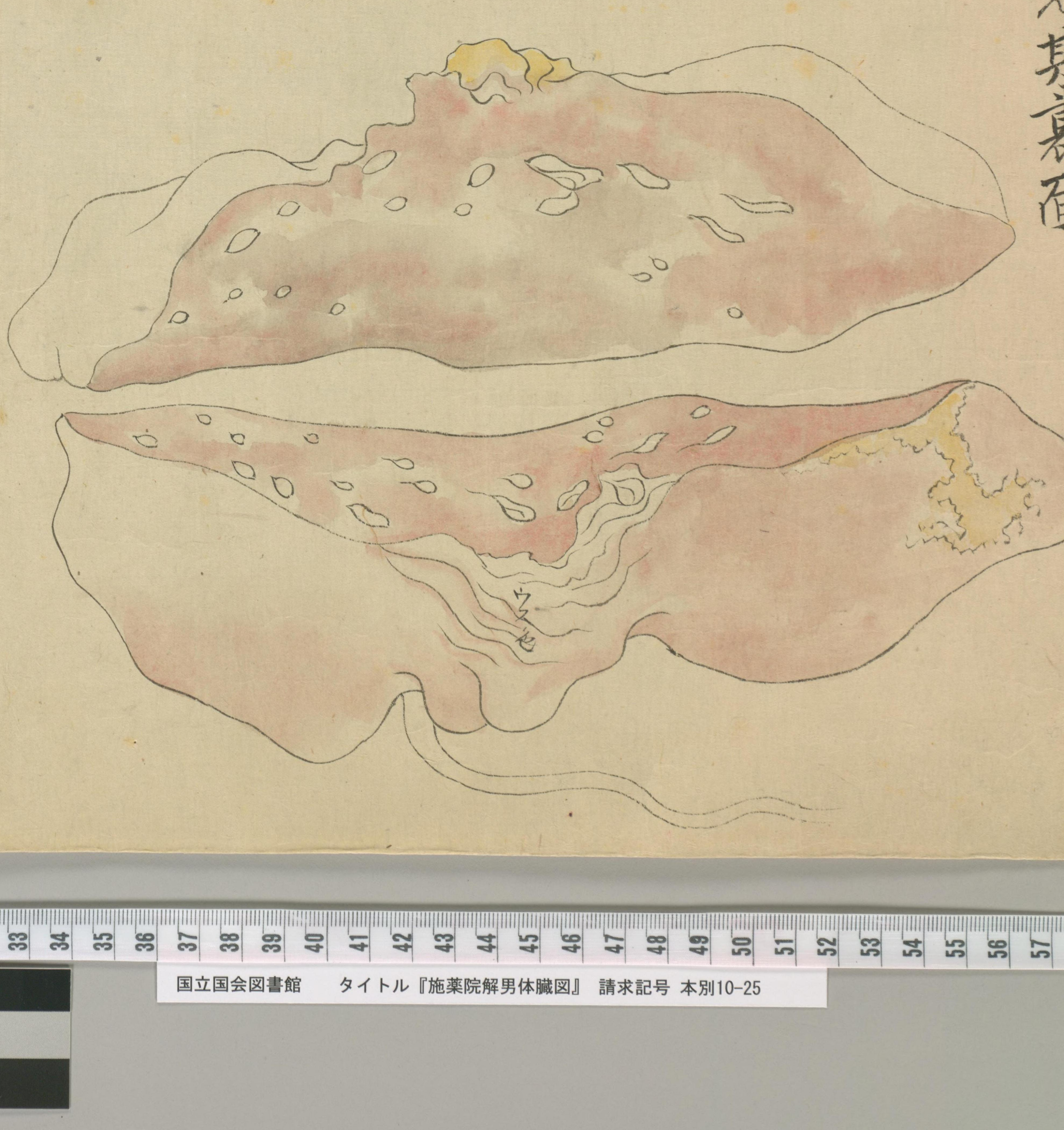

脾前面　三十五

小脾

横断

脾後面　三十五ノ内

横断脾

横断脾

（凡十分縮九分）
胃全象
前面

胃後面
脾附著之図

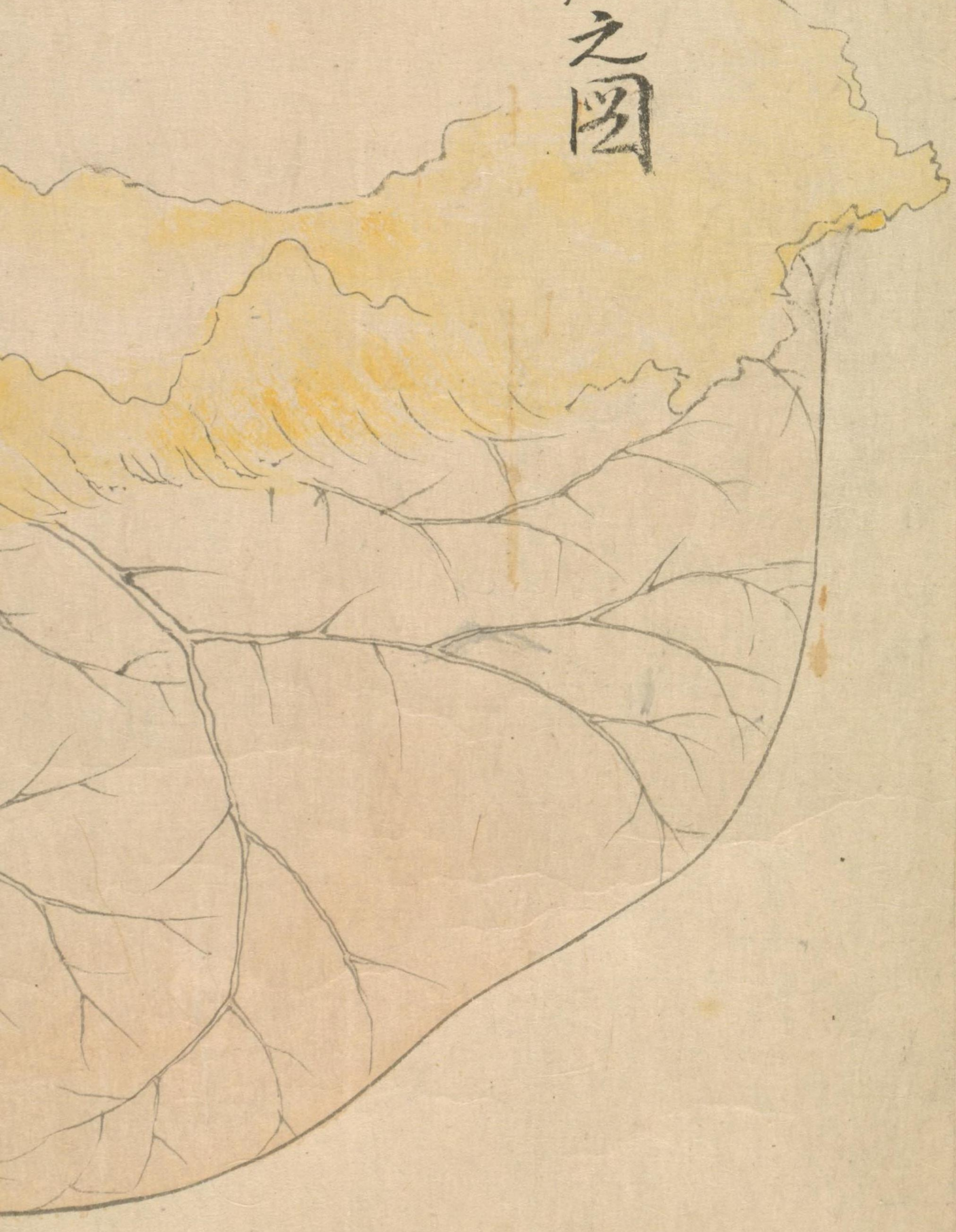

胃後面
脾附著之図

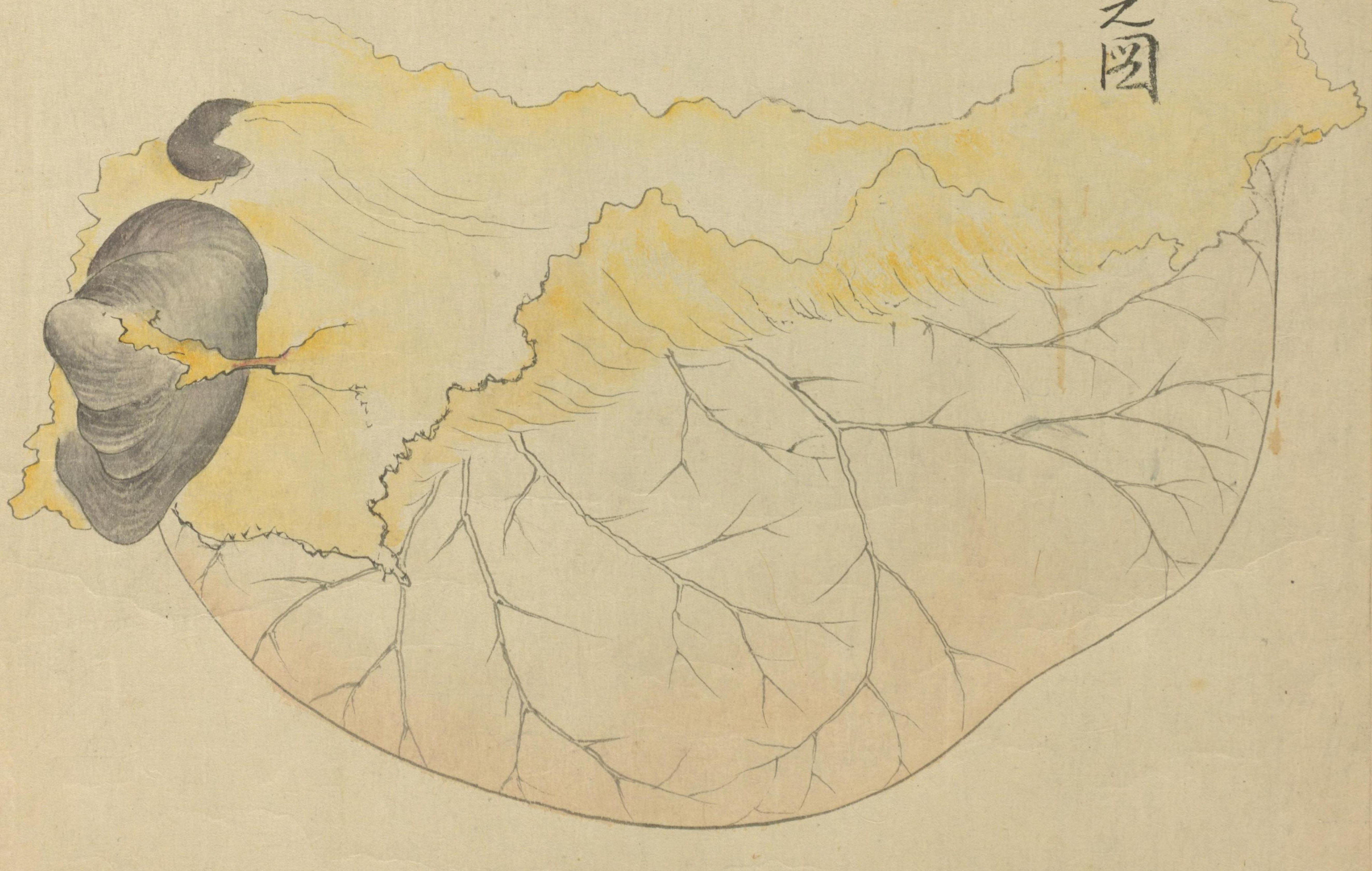

披胃見
内面

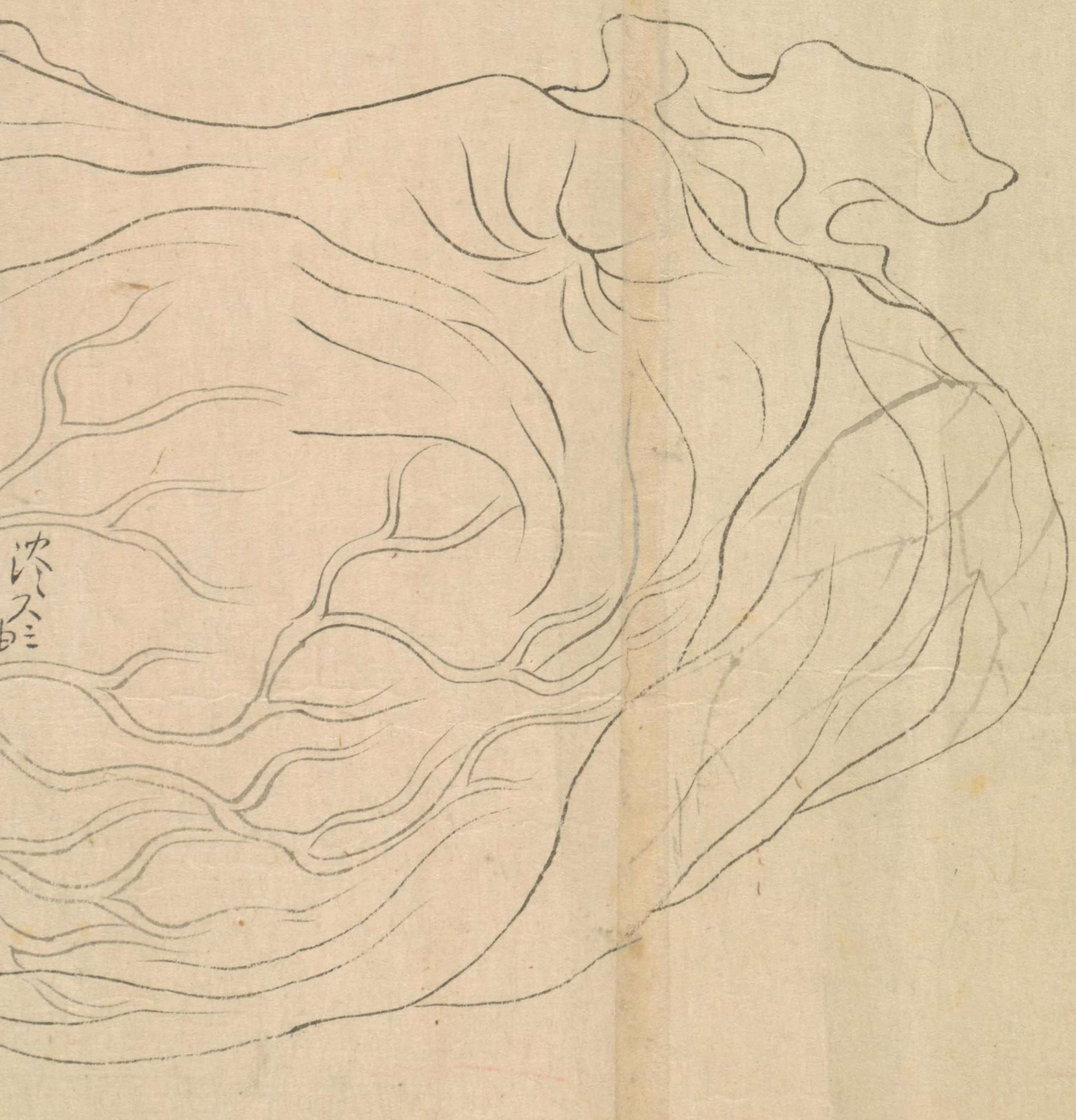

披胃見内面

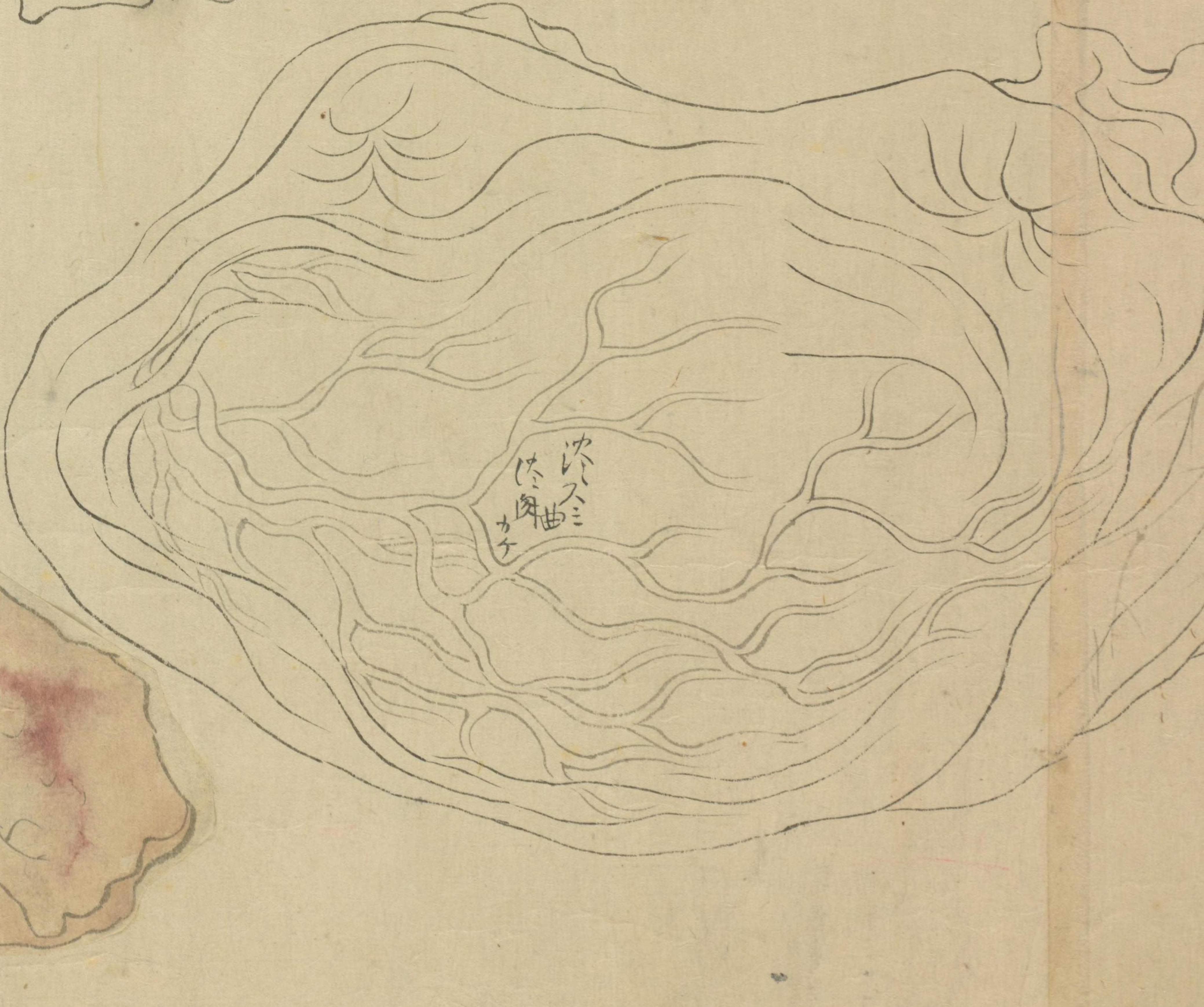
淡く入三曲
淡く肉カケ

大機里爾

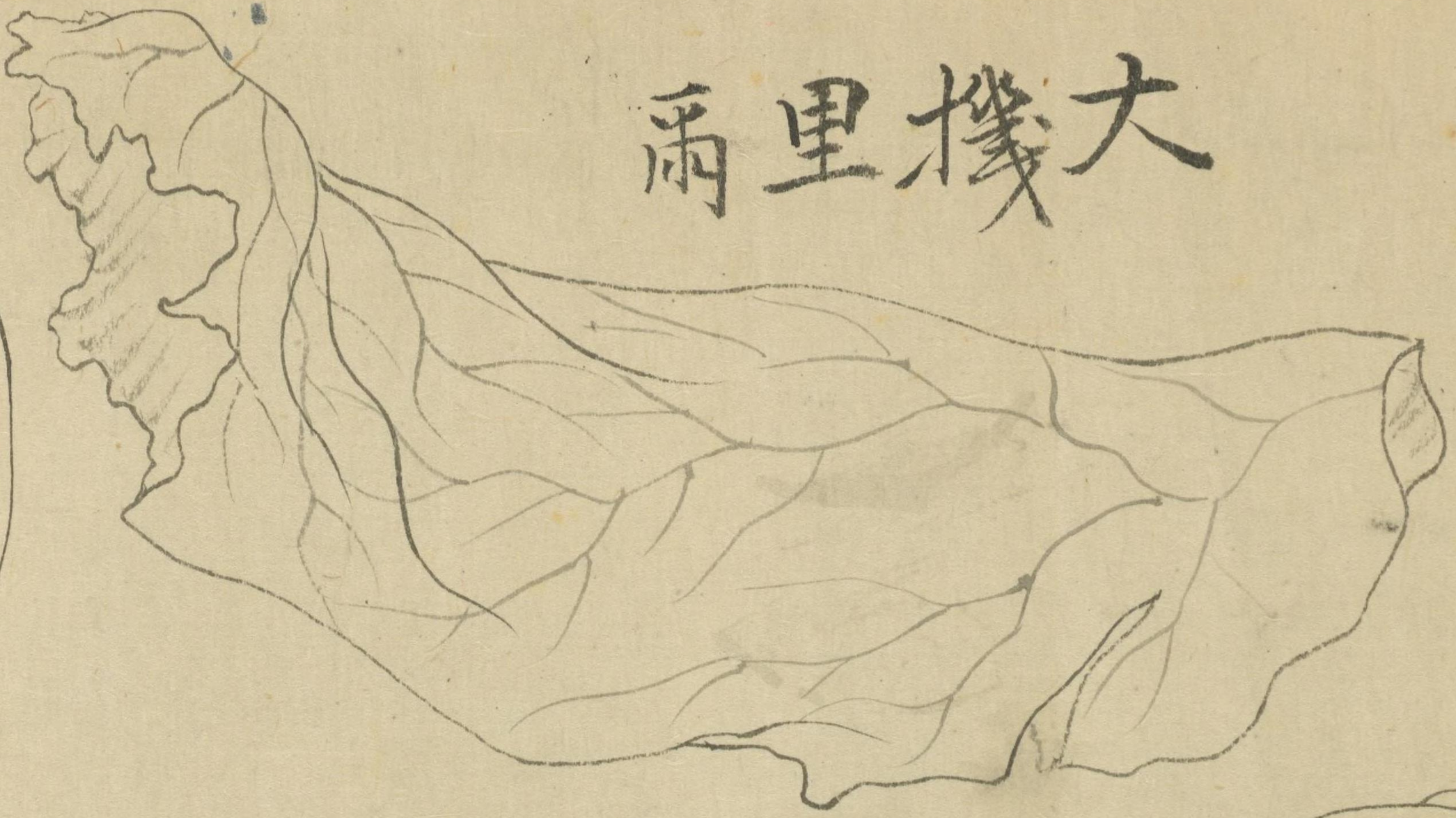

横断大機里爾

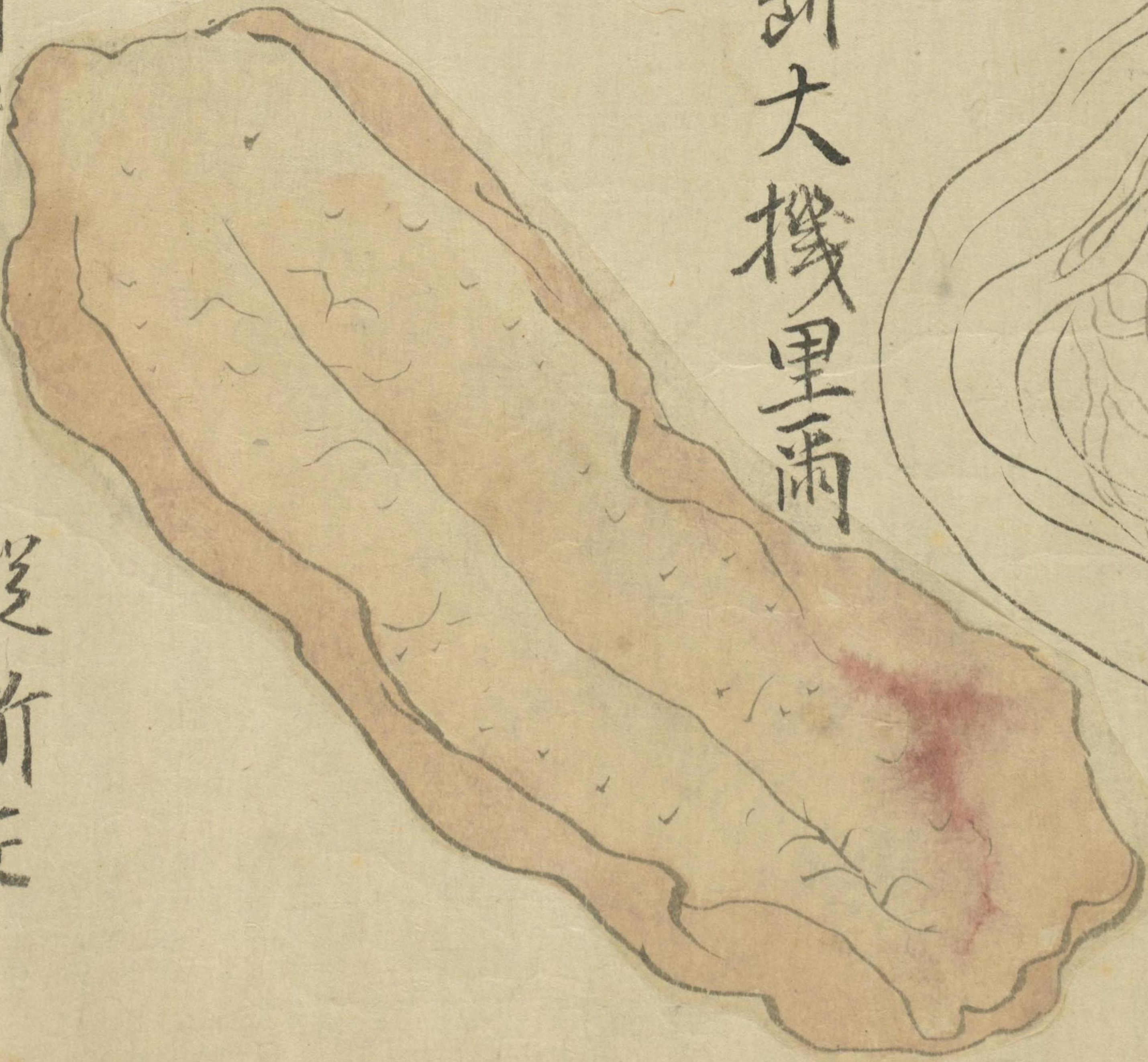

左右腎

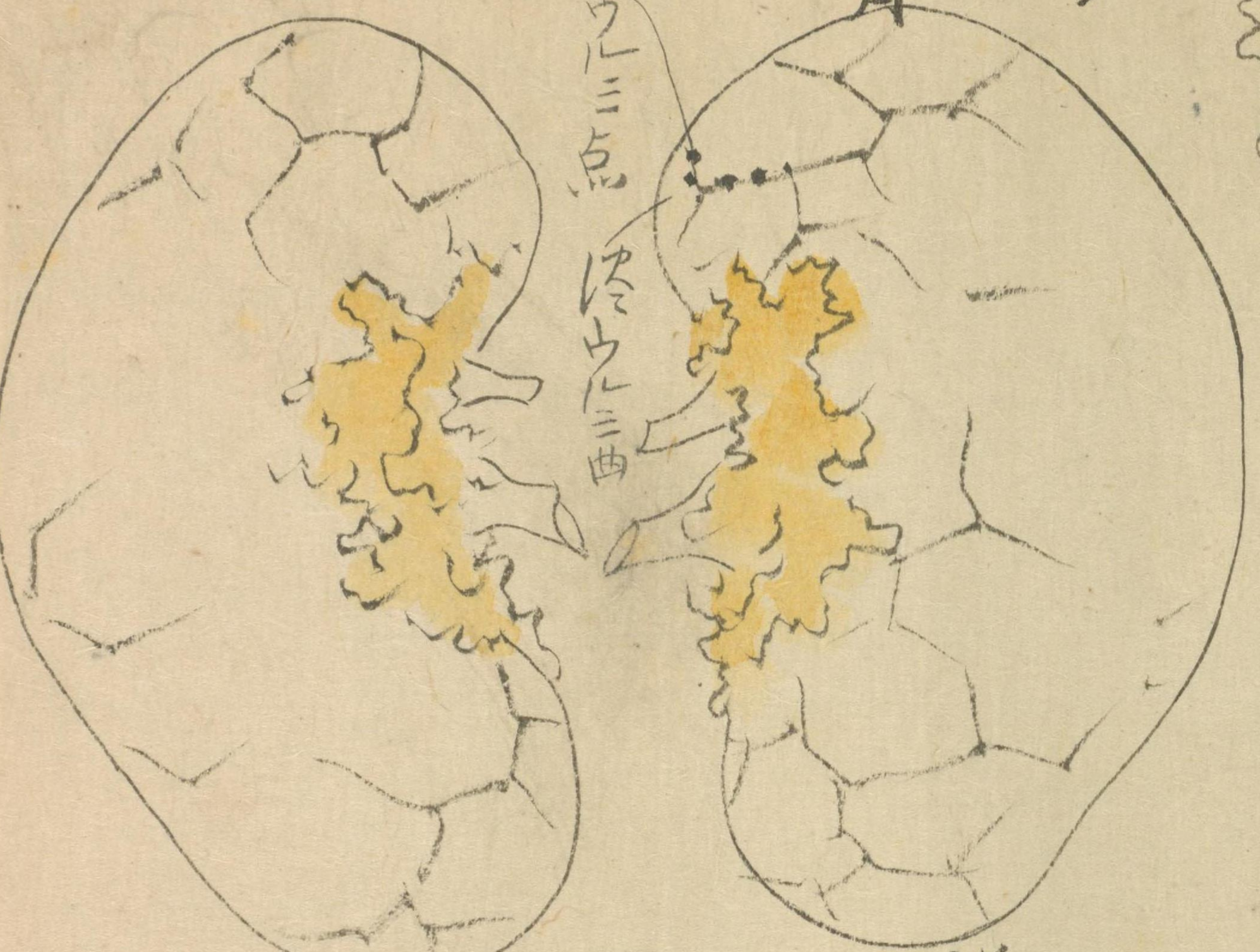

横断右

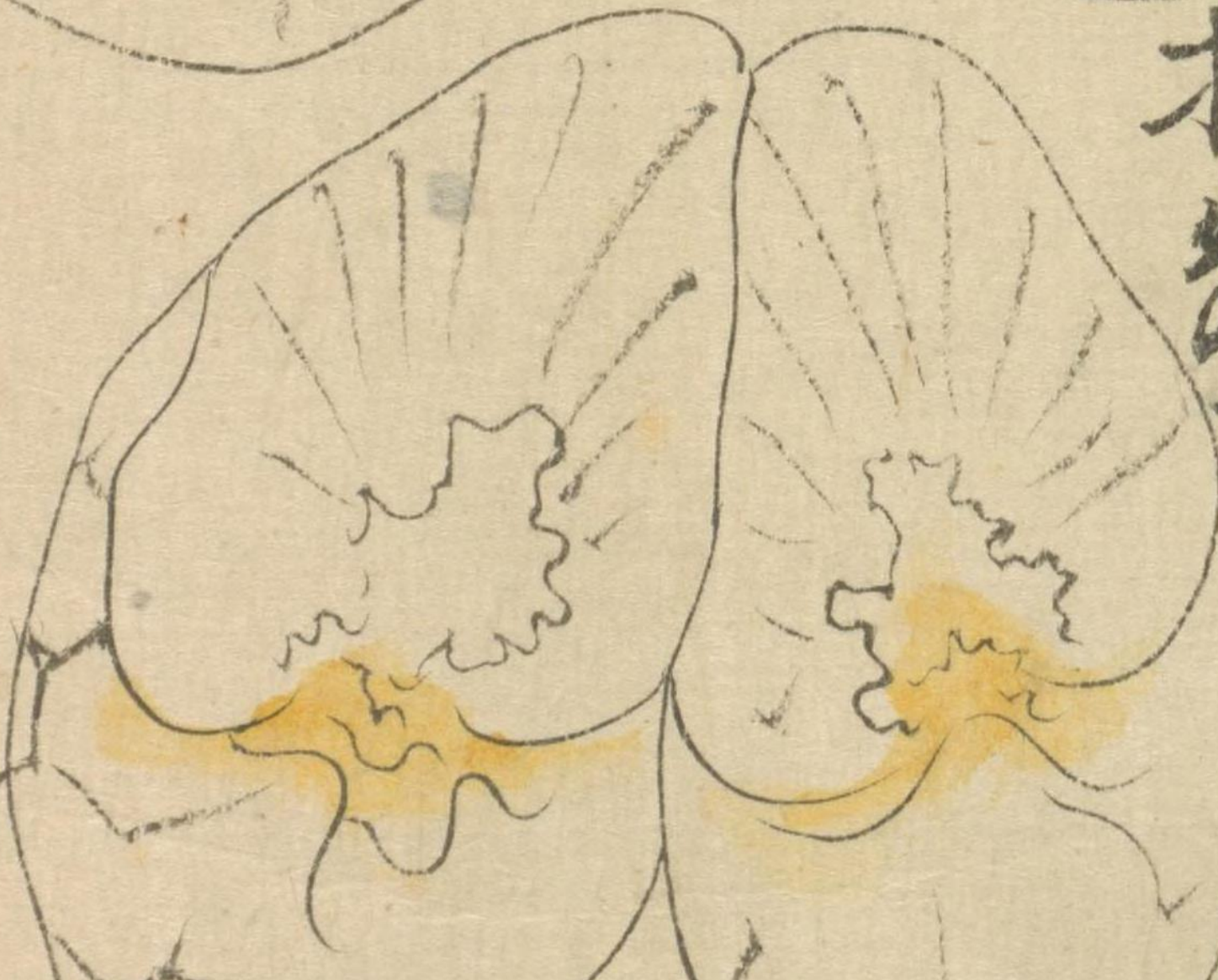

縦断左

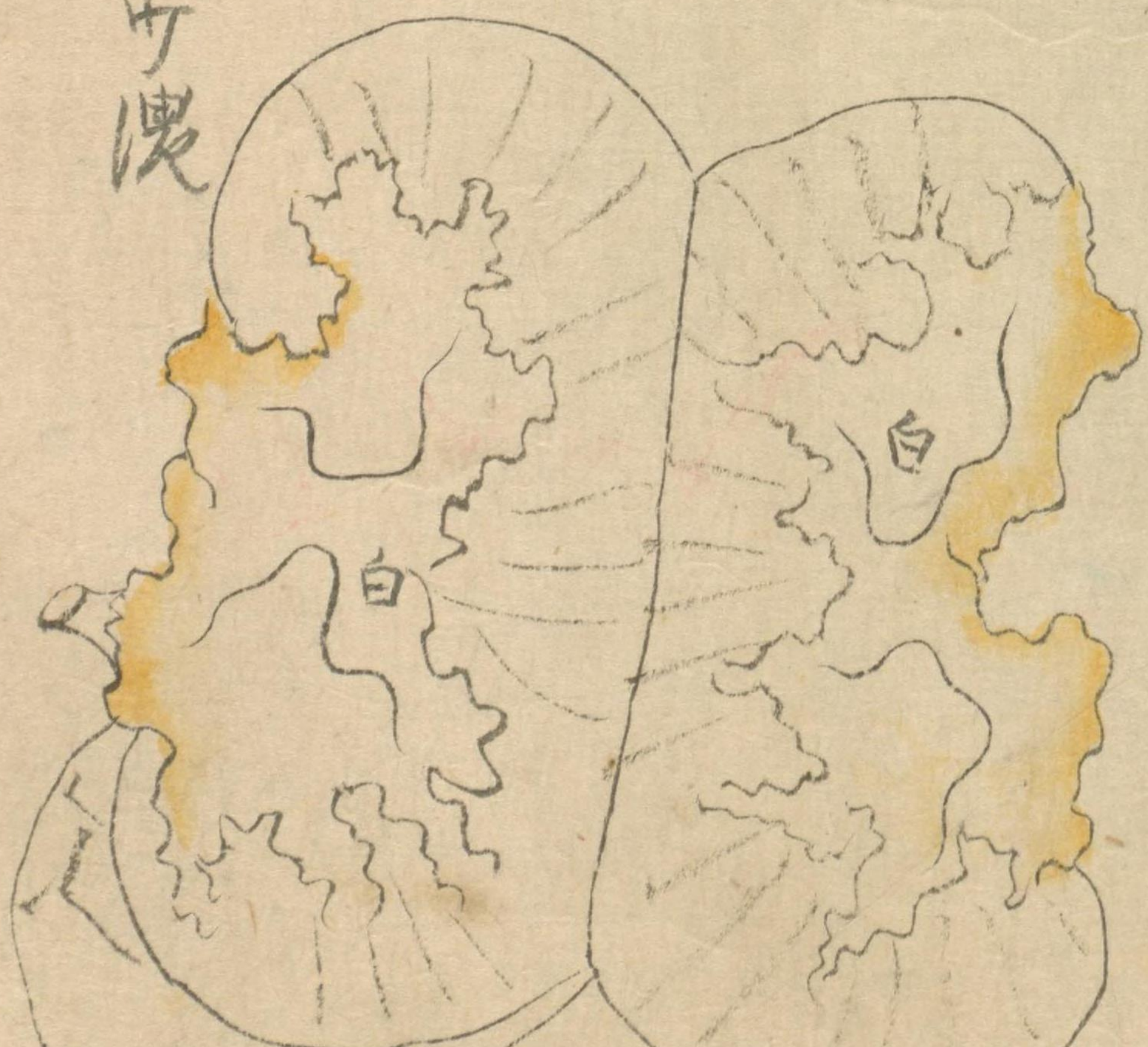

切口色ヶ淡

前

四十三

四十三之内

ウルニ点滲ウルニ曲

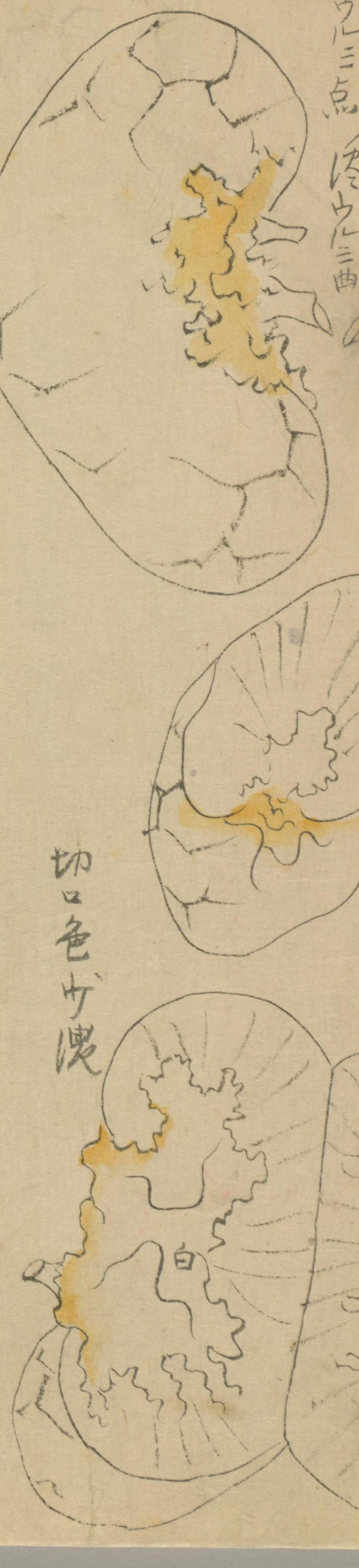

切口色少淡

前

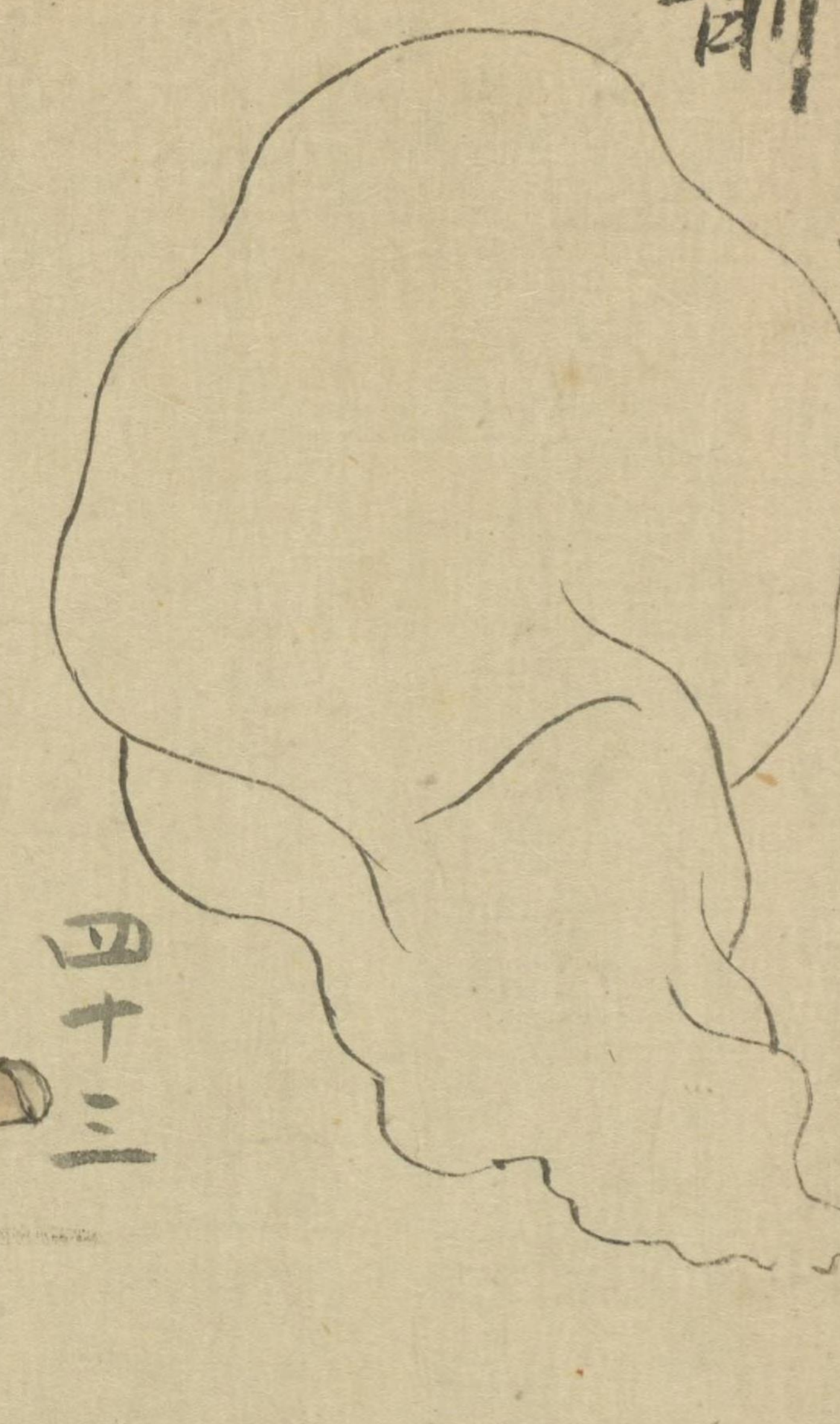

膀胱

後

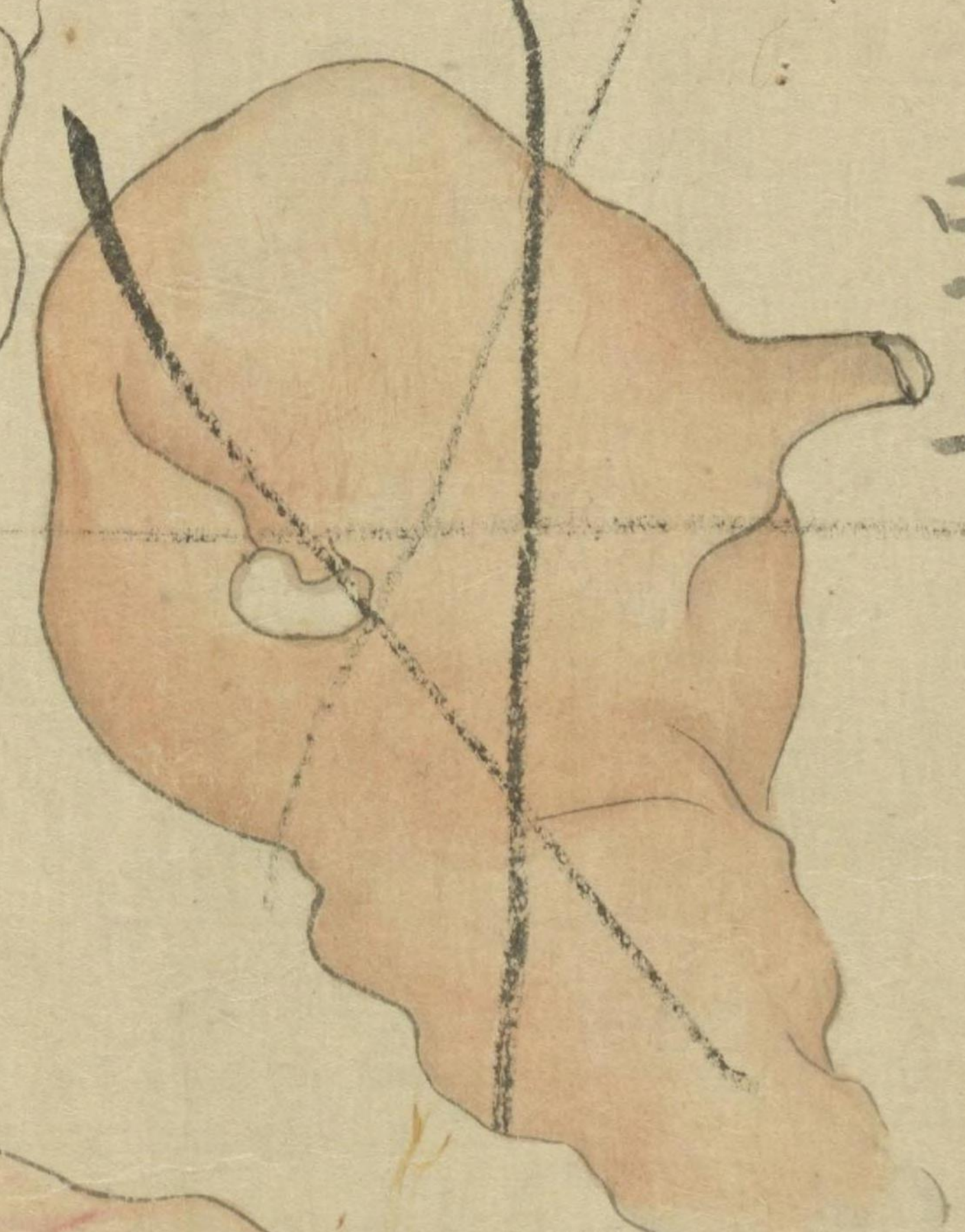

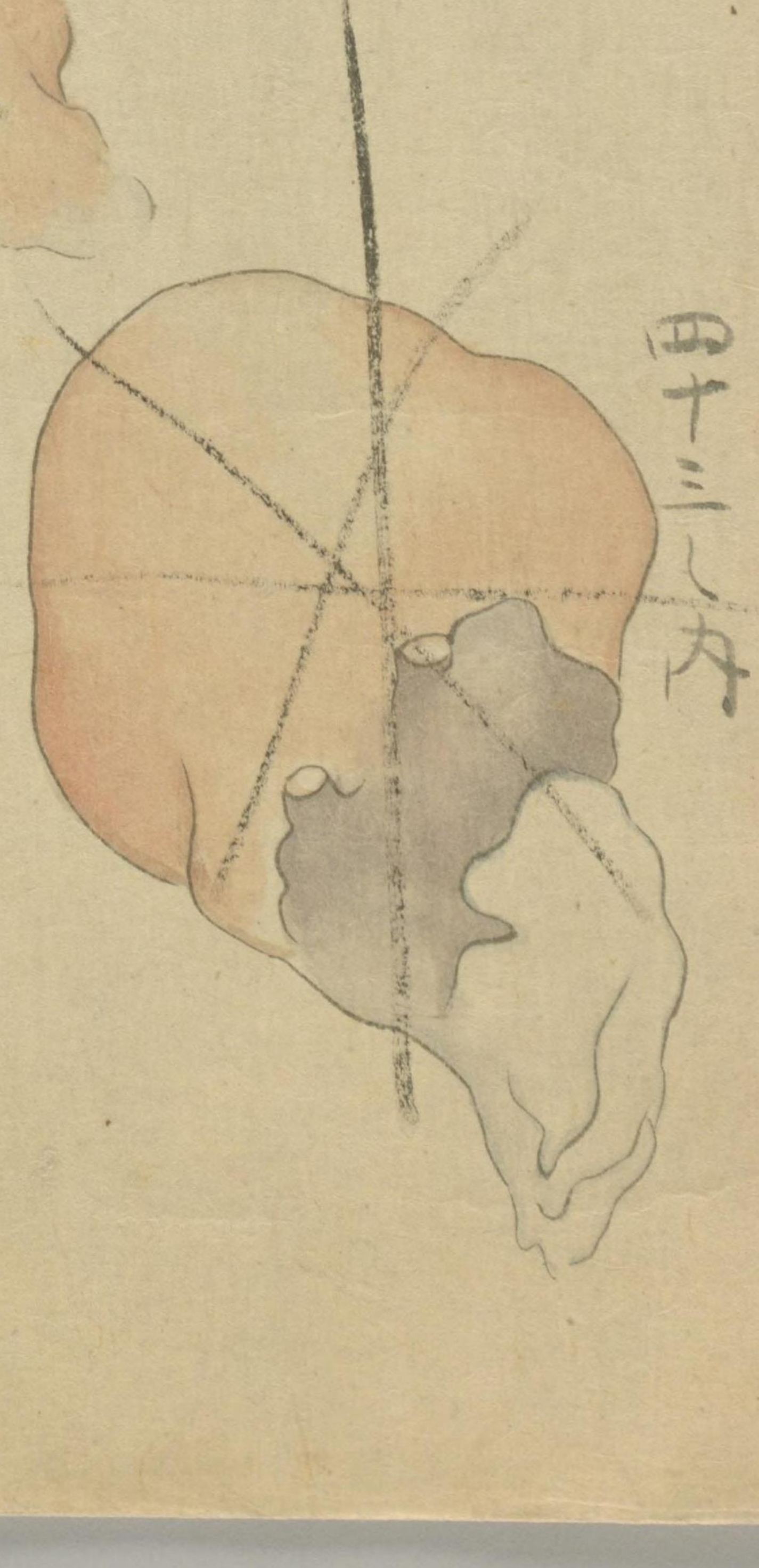

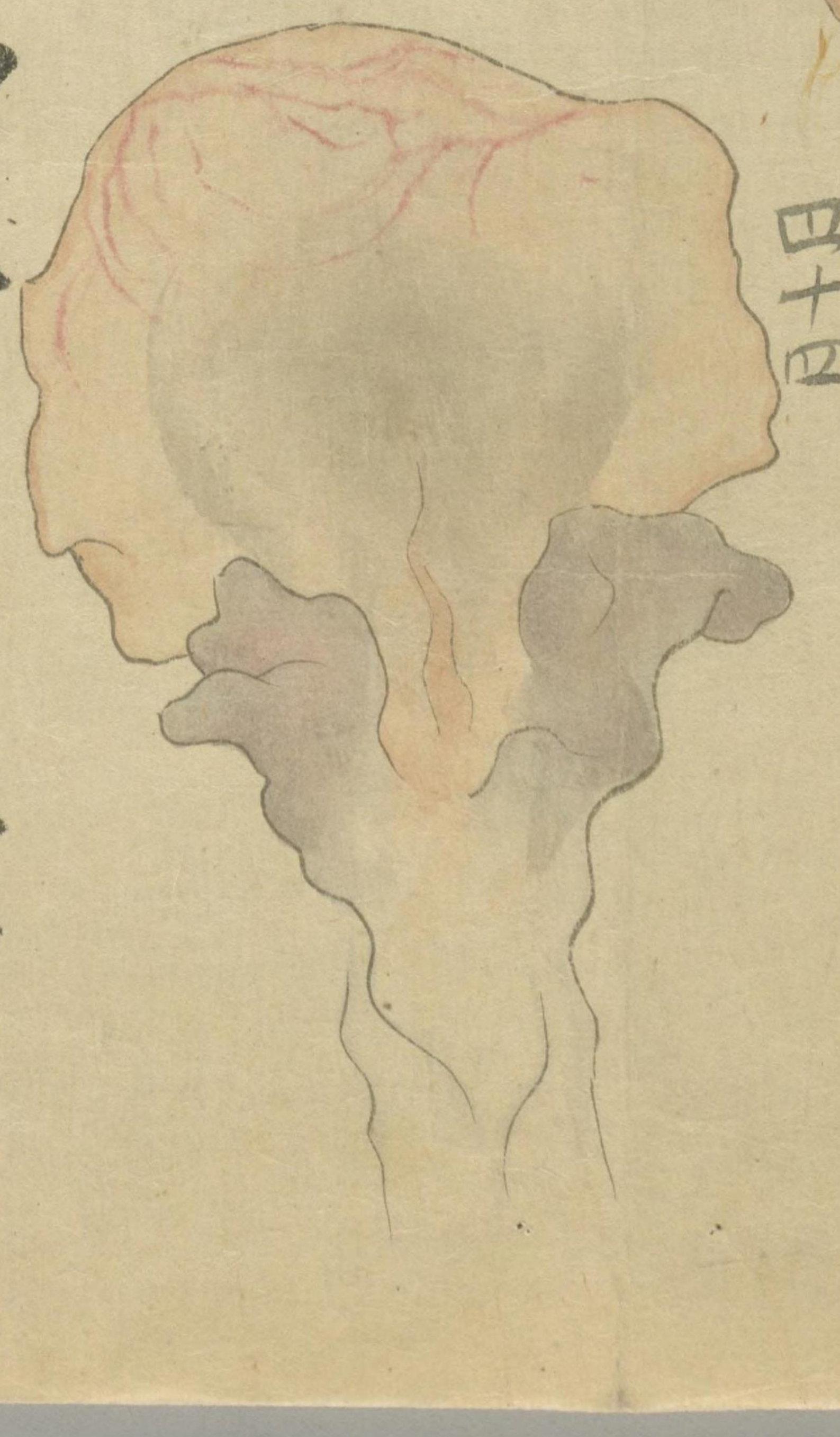

膀胱裏面見精囊

下膈膜全象

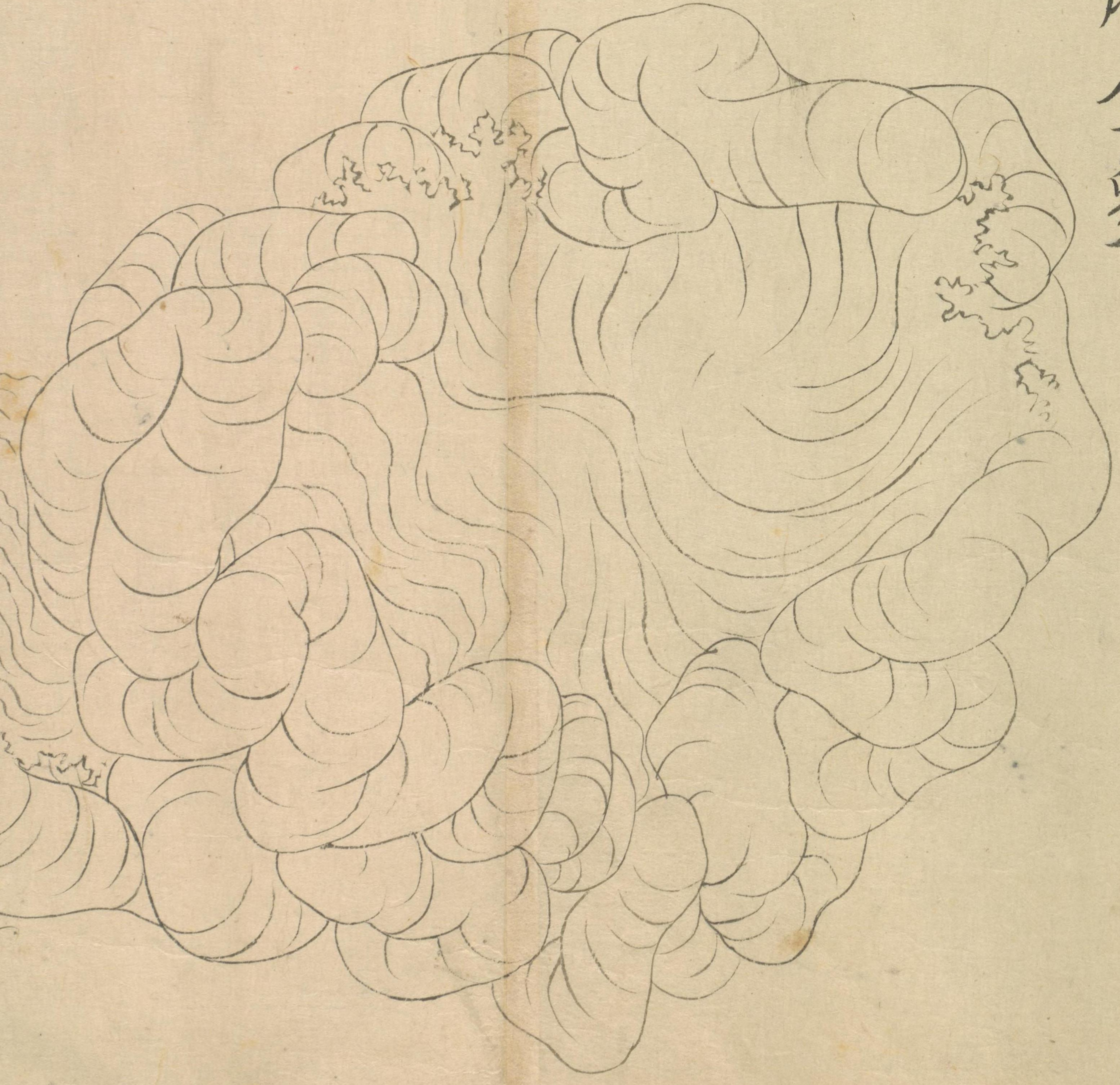

大小腸全象

凡大腸長サ五尺四寸
小腸長サ丈六尺五寸

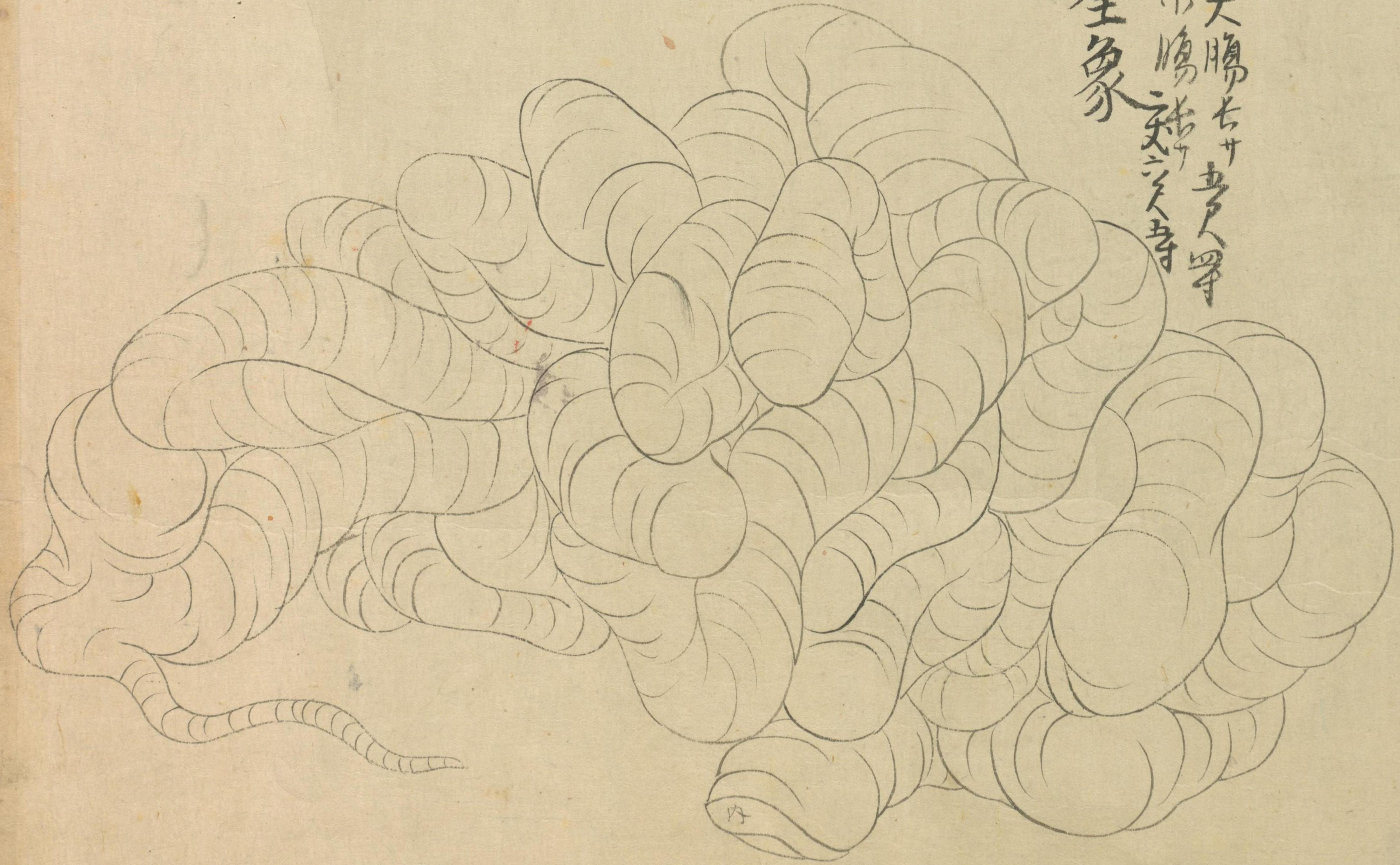

陰茎

横断

陰茎

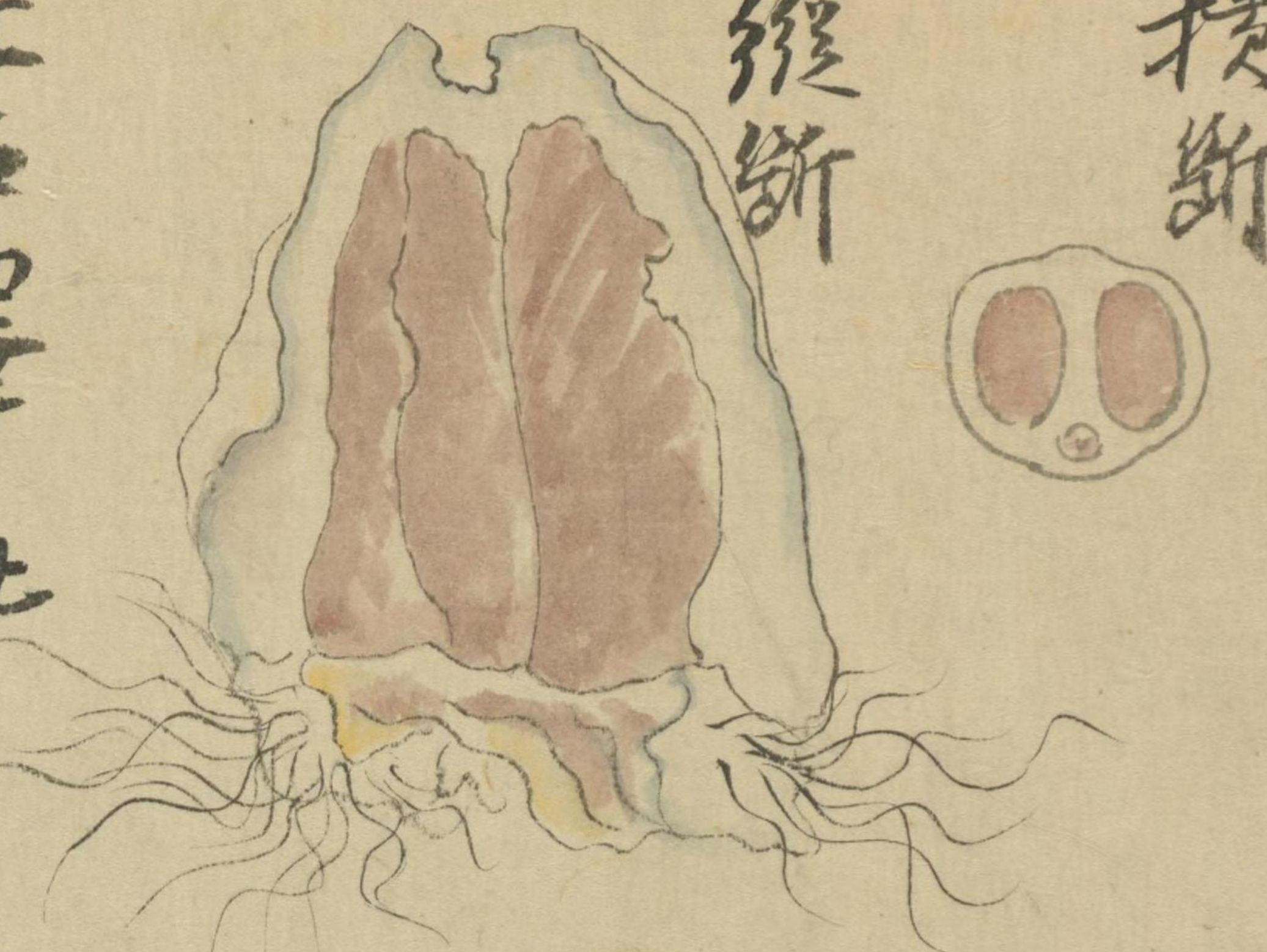

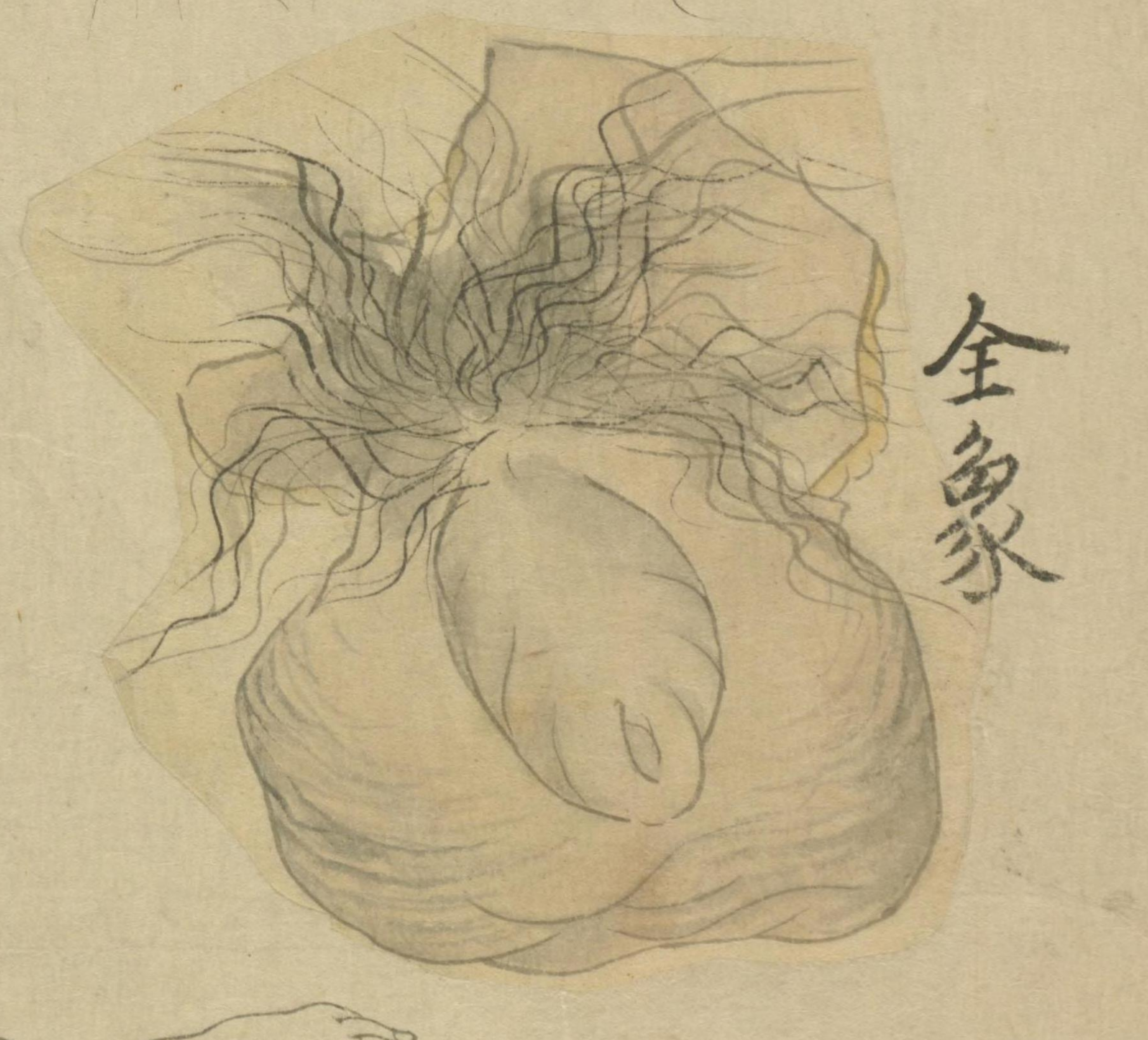

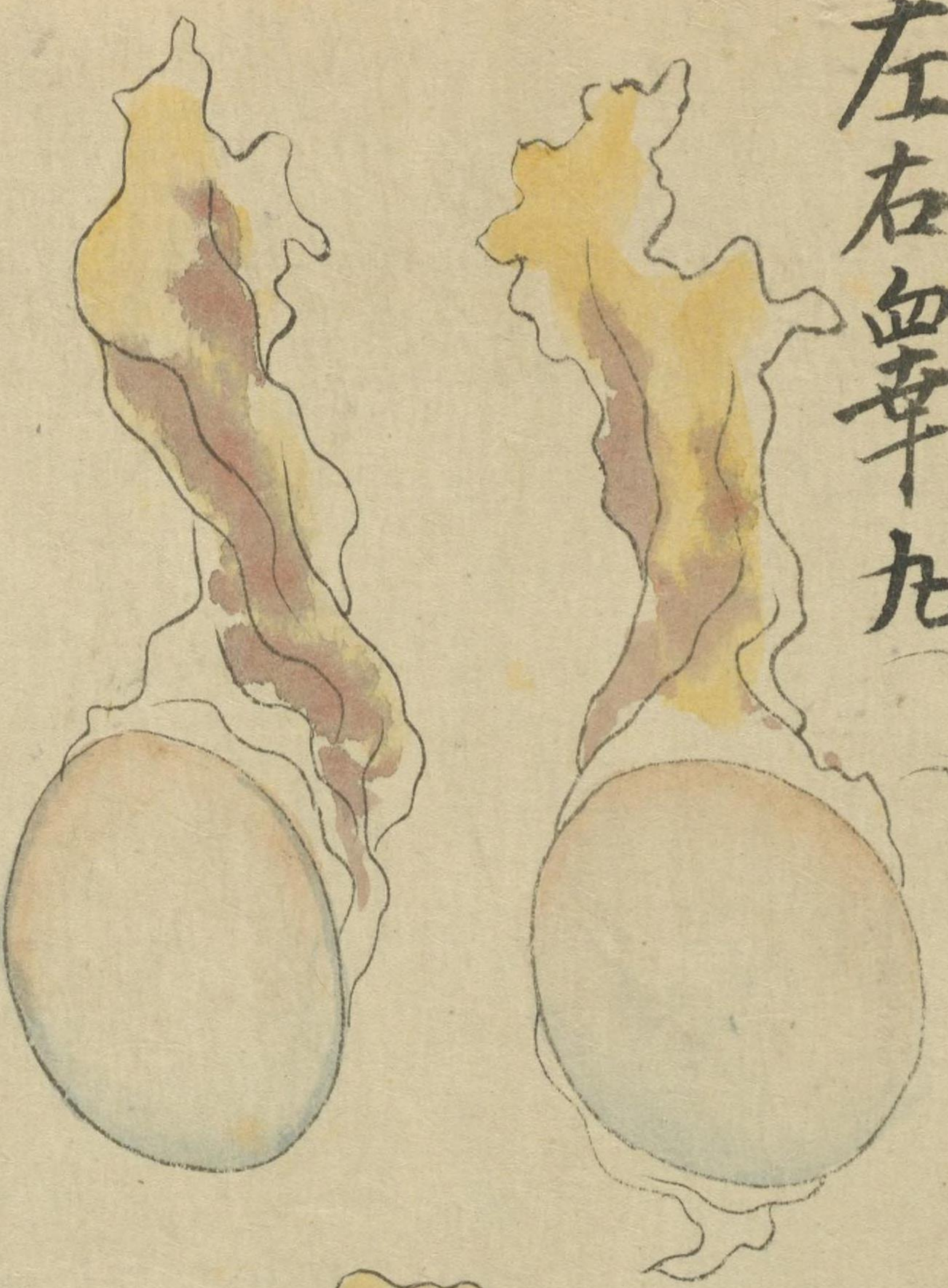

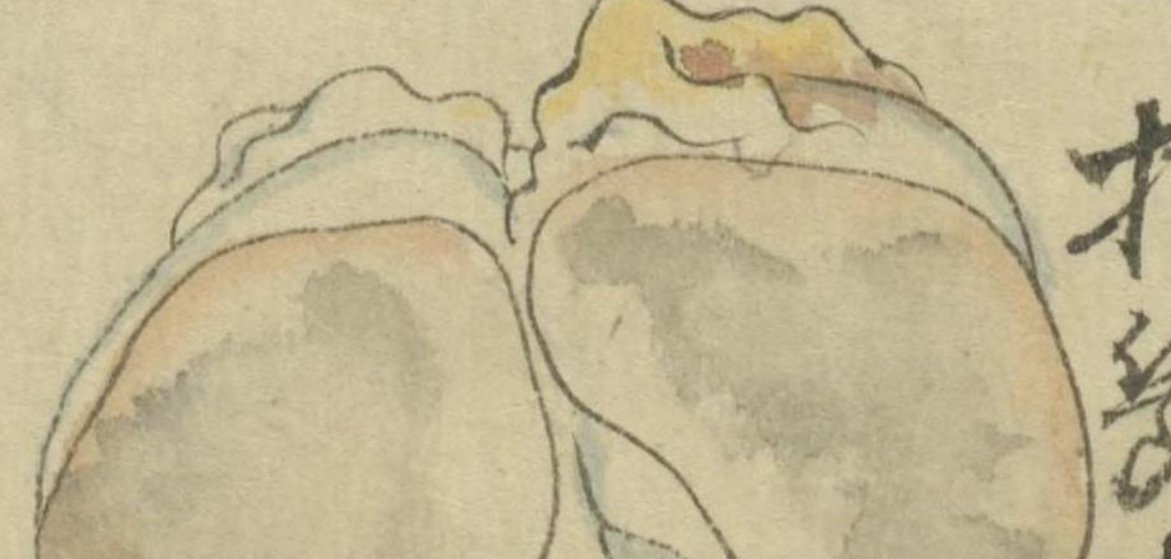

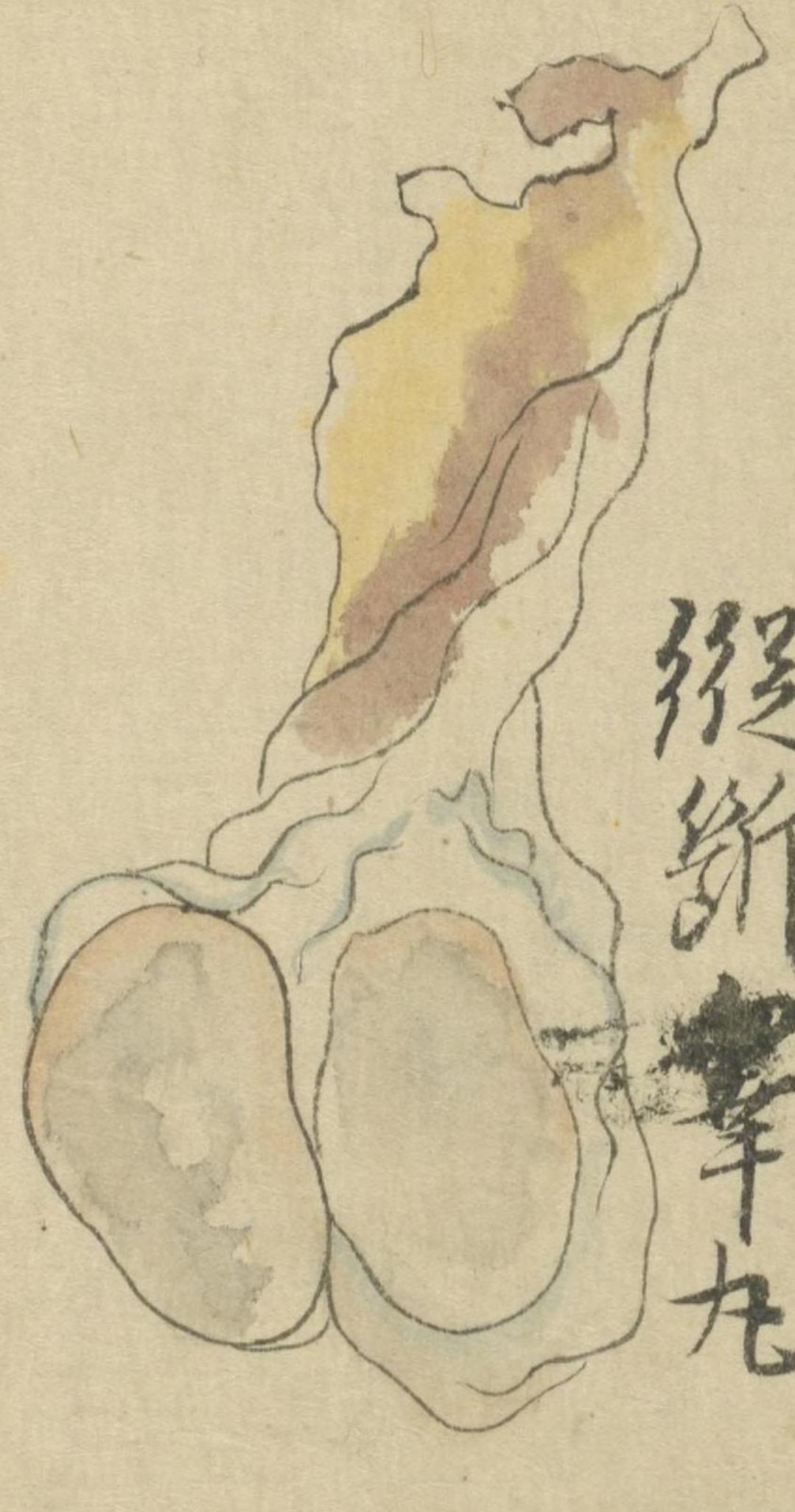

除去諸臓府以見其軀殻并示脊梁骨之内面

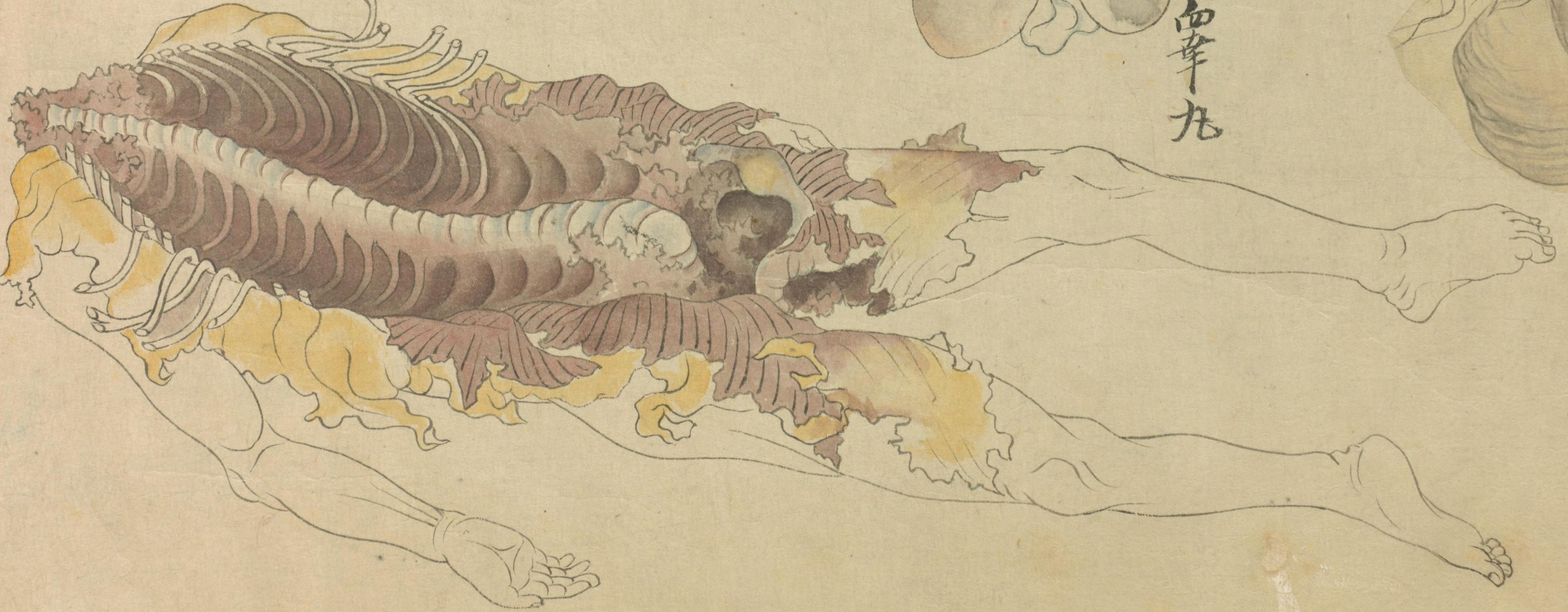

縦割脊内見神経

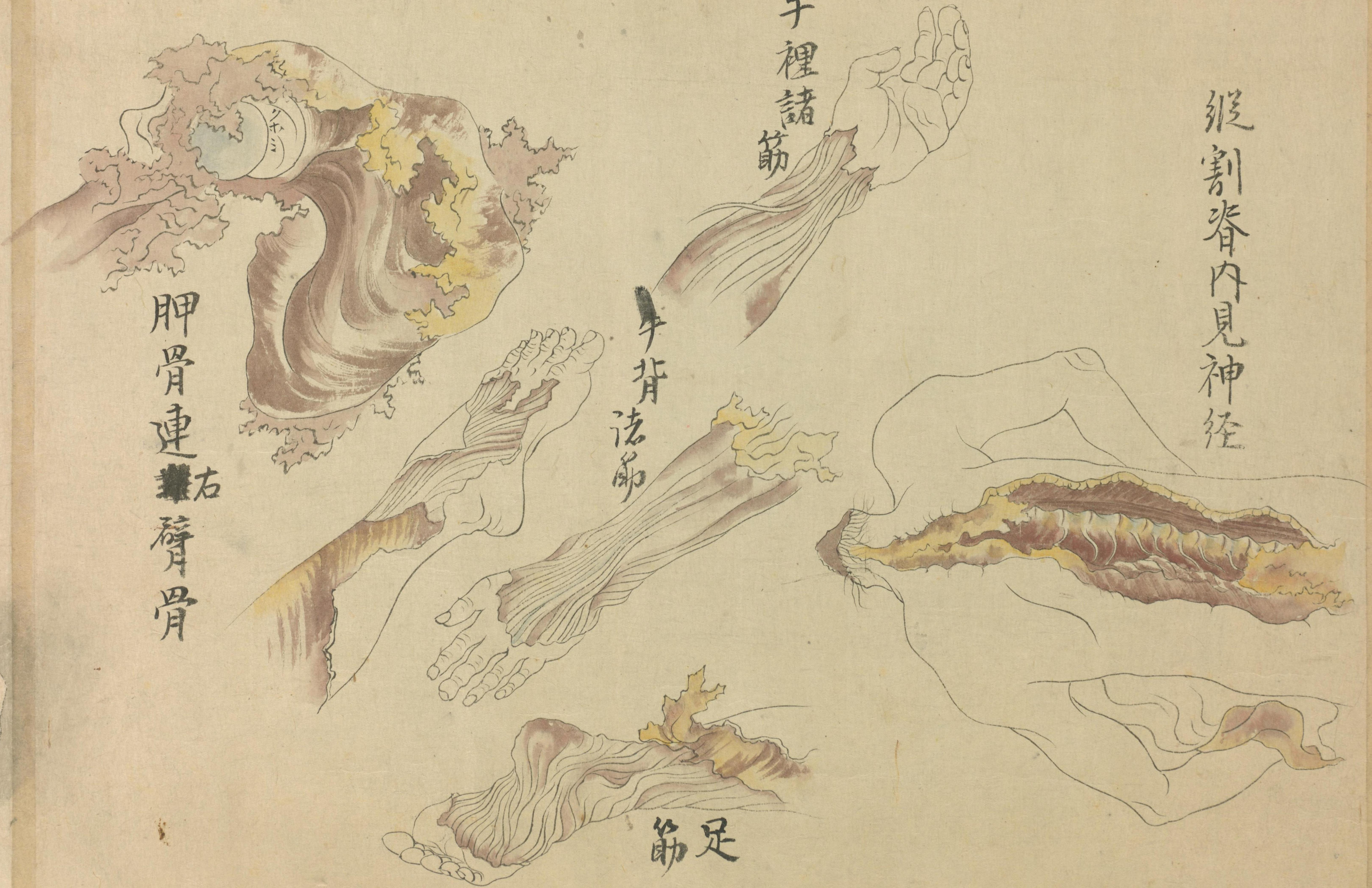

縦割脊内見神経

手裡諸筋

[illegible]手背諸筋

足筋

胛骨連[illegible]右臂骨

令股骨頭脱出之以見大蛮度

令股骨頭脫出之以見大蛮度

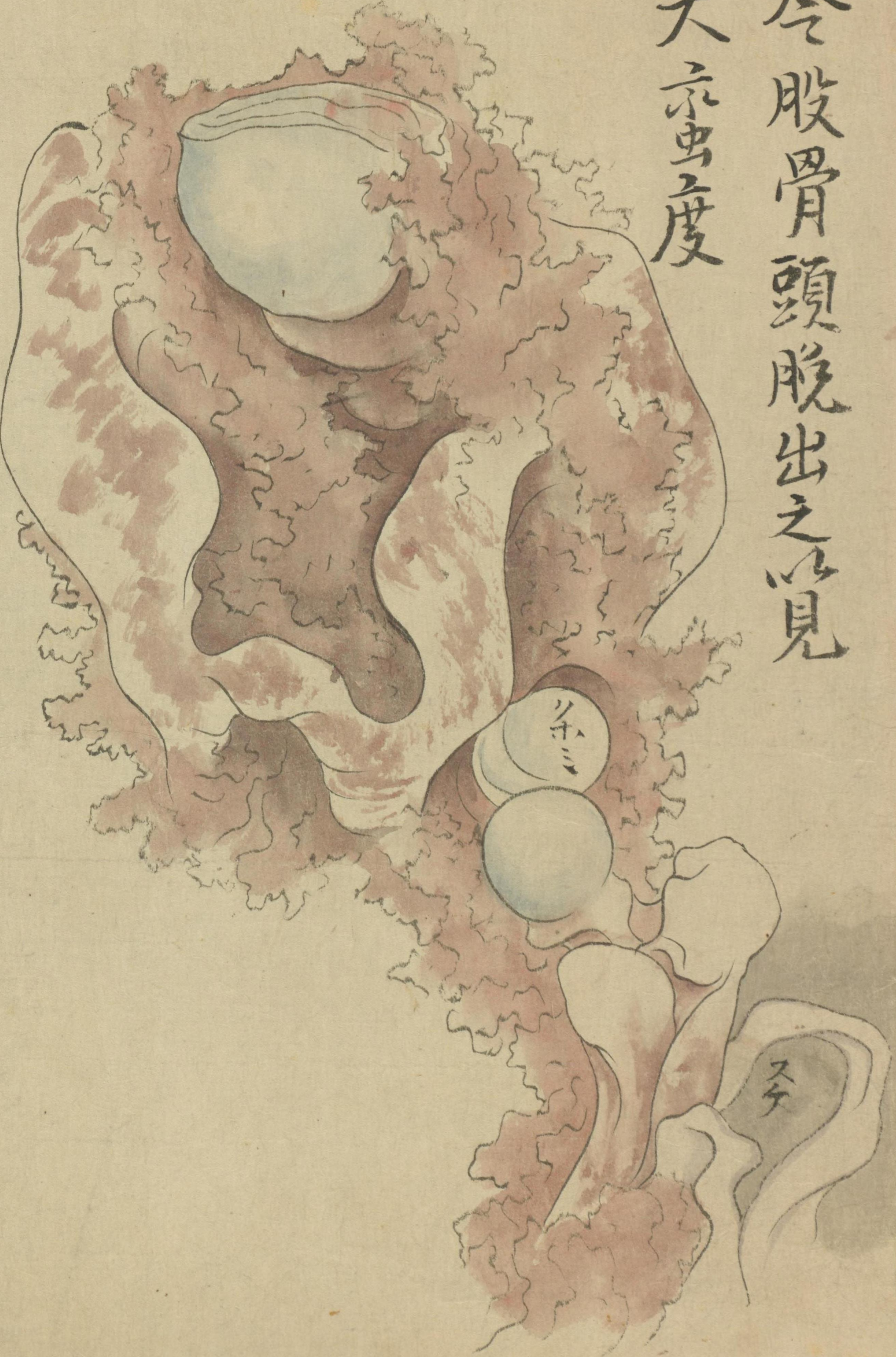

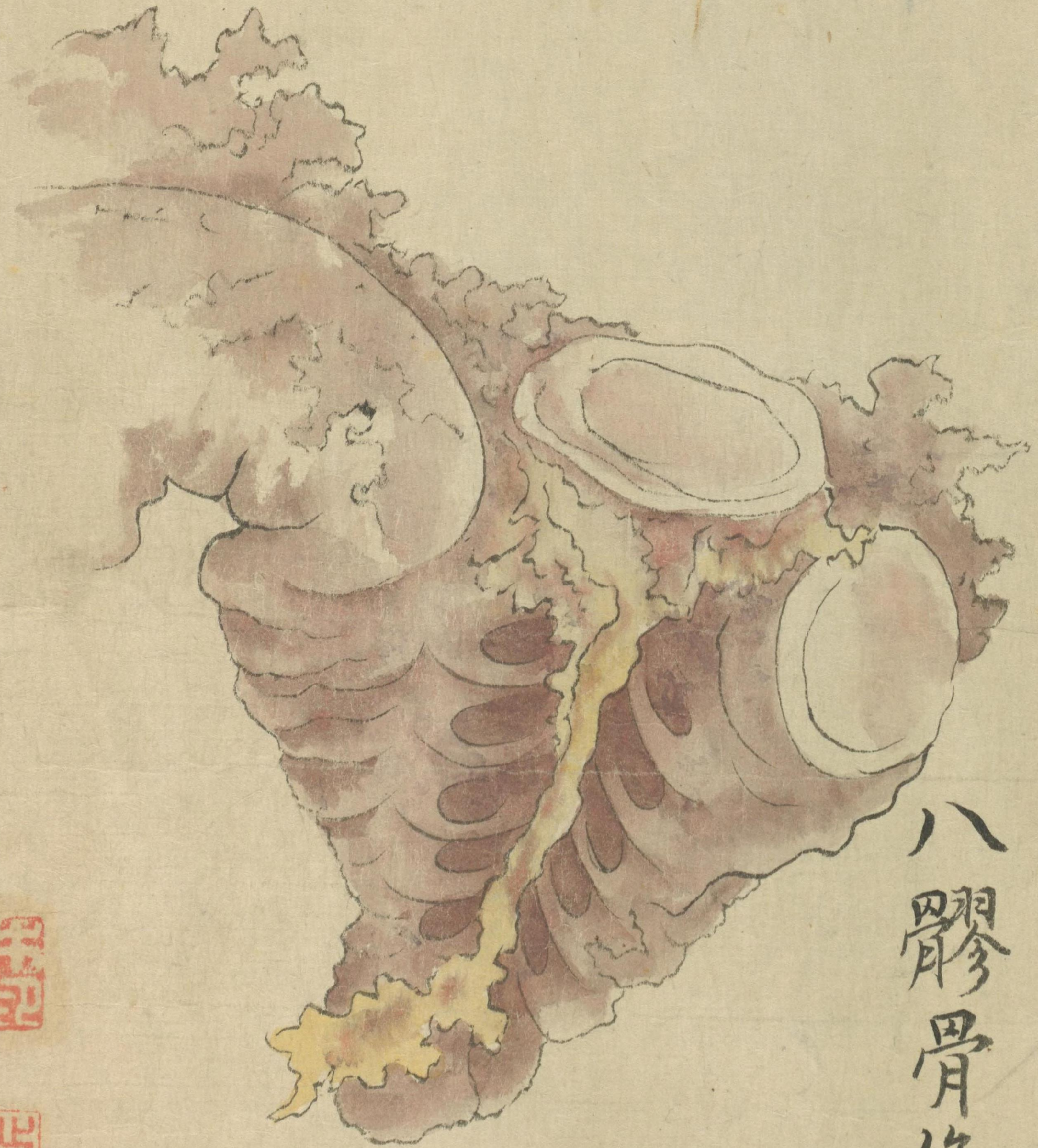

八髎骨後面

右 木下寫

寛政十年二月十三日 三雲環善先生有解剖男屍之擧 蘭方大家小石元俊先生受囑任其事 画士吉村蘭洲為之図 其子孝敬其友木下應受助之 因施藥院解男體臓図一巻是也 此図即

寛政十年二月十三日三雲環善先生有解剖男屍之擧蘭方大家小石元俊先生受囑任其事画士吉村蘭洲為之図其子孝敬其友木下應受助之図施藥院御男體臓図一巻是也此図即副本係木下應受自画

富士川家藏

右 木下寫