W Henry Thayer.

1841.

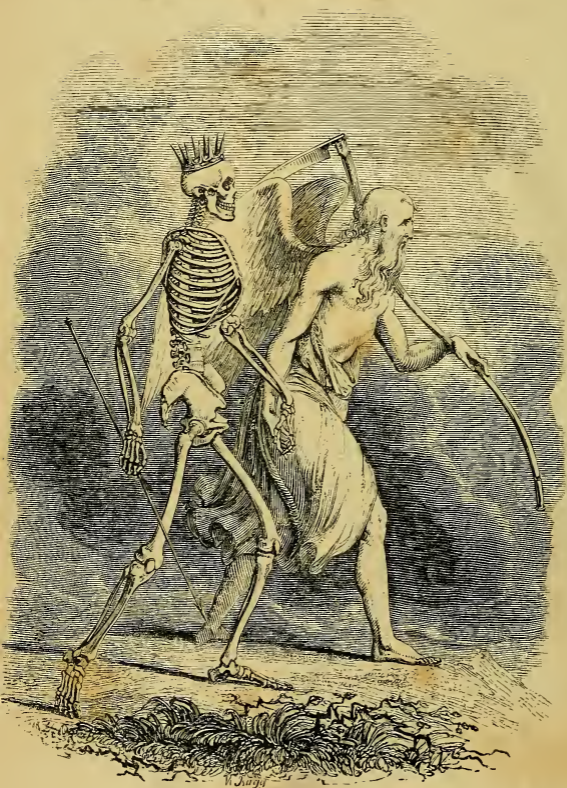

THE ANATOMIST'S VADE MECUM:

A SYSTEM OF

HUMAN ANATOMY.

BY

W. J. ERASMUS WILSON.

WITH UPWARDS OF 150 ILLUSTRATIONS BY BAGG.
LONDON:
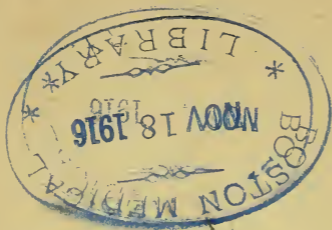

PREFACE.

THE favourable reception which my recent Work on Practical and Surgical Anatomy has received, both from the Profession and the press, commands my first attention and grateful remembrance on again presenting myself to public notice as an aspirant for honours in the field of Medical Science. On the present occasion, I submit the Anatomist's Vade Mecum to the Members of the Profession, with the fullest assurance that they will find it to be a complete system of descriptive Anatomy, recording in its pages, in a clear, precise, and perspicuous style of expression, every important detail of human structure, and the most modern and valuable discoveries and researches in the Science of Anatomy.

To the established practitioner it is a matter of great importance that he should be possessed of the means, during the few spare hours which he can abstract from his anxious and responsible duties, of easily and agreeably refreshing his acquaintance with that science which is the acknowledged basis of all safe and skilful medi-

cal practice.   Of this application of my present labours
I have not been unmindful, in composing the Anato-
mist's Vade Mecum ; and I sincerely trust that the
work will prove to be the instructive and interesting
companion of his important practical avocations.

The Student of Medicine, from the first moment of
commencing his labours in the study of Anatomy, must
be made aware of the absolute necessity that exists for
clearness of thought, exactness of language, and a rigor-
ous arrangement of ideas.   He must feel confidence in
the knowledge which he possesses, and he will then
exhibit that confidence in the decision by which all his
actions will be characterised.   As a text-book for illus-
trating in a precise method the materials of instruction,
this Work is especially designed ; and the severity and
inflexibility of order have not been departed from in
treating of a single branch of the subject.

Among the modern investigations of great interest of
which I have availed myself, I may particularly enume-
rate those of Sir Astley Cooper, Kiernan, Henle,
Goodsir, and Searle, in addition to the important ob-
servations of other excellent anatomists.

My thanks are especially due to Sir Astley Cooper,
who, with his usual urbanity, has furnished me with
much useful information, and has permitted me to em-
blazon my pages with the flattering patronage of his
name.   I have regarded this condescension of so distin-
guished a surgeon and physiologist as a sacred trust
reposed in my hands, and I have exerted myself to
render my labours not unworthy of such gratifying con-
fidence.

I hope I may be permitted to say that the Engravings are beautiful examples of a most instructive and valuable art. The advantages of such illustrations in a demonstrative science cannot be too highly appreciated. The mode in which the Engravings have been printed, —a distinct branch of art in itself,—will not pass unnoticed by those who are acquainted with the complicated process and extreme care which are necessary to the production of the delicacy and force of effect of such graphic illustrations.

In conclusion, it gives me much pleasure to express the obligations which are due from me to my friend and late pupil Mr. Oliver Thomas Miller, of Her Majesty's Navy, for the patient and industrious perseverance with which he devoted his time and ability during the summer months to assist me in the prosecution of my labours.

55, Upper Charlotte Street,
    Fitzroy Square.

CONTENTS.

CHAPTER I.

OSTEOLOGY.

CHAPTER II.

ON THE LIGAMENTS.

CHAPTER III.

ON THE MUSCLES.

CHAPTER IV.

ON THE FASCIÆ.

CHAPTER V.

ON THE ARTERIES.

CHAPTER VI.

OF THE VEINS.

CHAPTER VII.

OF THE LYMPHATICS.

CHAPTER VIII.

OF THE NERVOUS SYSTEM.

CHAPTER IX.

ORGANS OF SENSE.

CHAPTER X.

OF THE VISCERA.

CHAPTER XI.

ANATOMY OF THE FŒTUS.

APPENDIX.

TABLE OF ILLUSTRATIONS.

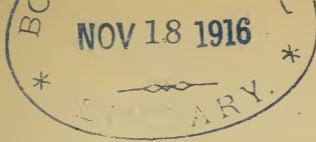

THE

ANATOMIST'S VADE MECUM.

CHAPTER I.

OSTEOLOGY.

THE bones are the organs of support to the animal frame ; they give firmness and strength to the entire fabric, afford points of connection to the numerous muscles, and bestow individual character upon the body. In the limbs they are hollow cylinders, admirably calculated by their conformation and structure to resist violence and support weight. In the trunk and head, they are flattened and arched to protect cavities and provide an extensive surface for attachment. In some situations they present projections of variable length, which serve as levers ; and in others are grooved into smooth surfaces, which act as pulleys for the passage of tendons. Moreover, besides supplying strength and solidity, they are equally adapted, by their numerous divisions and mutual apposition, to fulfil every movement which may tend to the preservation of the creature, or be conducive to his welfare.

According to the latest analysis by Berzelius, bone is composed of an animal substance, which is almost completely reducible to gelatine by boiling, and of earthy matters in the following proportions :—

Cartilage	32·17 parts.
Blood-vessels	1·13
Phosphate of lime	51·04
Carbonate of lime	11·30
Fluate of lime	2
Phosphate of magnesia . . .	1·16
Soda, Chloride of sodium . . .	1·20
	———
	100·00

Bones are divisible into four classes :—*Long, short, flat,* and *irregular.* The *long* bones are found principally in the limbs, and consist of a shaft and two extremities. The shaft is cylindrical or prismod

B

in form, dense and hard in texture, and hollowed in the interior into a medullary canal. The extremities are broad and expanded, to articulate with adjoining bones; and cellular or cancellous in internal structure. Upon the exterior of the bone are processes and rough surfaces for the attachment of muscles, and foramina for the transmission of vessels and nerves. The character of long bones is, therefore, their general type of structure and divisibility into a central portion and extremities, and not so much their length; for there are some long bones—as the second phalanges of the toes—which are less than a quarter of an inch in length, and are almost equal in breadth to their longitudinal axis. The long bones are, the clavicle, humerus, radius and ulna, femur, tibia and fibula, metacarpal bones, metatarsal, phalanges and ribs.

Short bones are such as have no predominance of length or breadth, but are irregularly cuboid in form: they are spongy in internal texture, and enclosed by a thin crust of condensed osseous tissue. The short bones are, the vertebræ, coccyx, carpal and tarsal bones, patellæ, and sesamoid bones.

Flat bones are composed of two layers of dense bone with an intermediate cellular structure, and are divisible into surfaces, borders, angles, and processes. They are adapted to enclose cavities; have processes upon their surface for the attachment of muscles; and are perforated by foramina, for the passage of nutrient vessels to their cells, and for the transmission of vessels and nerves. They articulate with long bones by means of smooth surfaces plated with cartilage, and with each other either by cartilaginous substance, as at the symphysis pubis; or by suture, as in the bones of the skull. The two condensed layers of the bones of the skull are named tables; and the intermediate cellular structure, diplöe. The flat bones are the occipital, parietal, frontal, nasal, lachrymal, vomer, sternum, scapulæ, and ossa innominata.

Irregular bones are those which are not distinctly referrible to any of the above heads; but present a mixed character, being partly short and partly flat in their conformation. The bones of this class are, the temporal, sphenoid, ethmoid, superior maxillary, inferior maxillary, palate, inferior turbinate bones, os hyoides, and sacrum.

Structure. — In structure, bone is composed of lamellæ, which are concentric in long and parallel in flat bones. Between the lamellæ are situated numerous small longitudinal canals and minute oval corpuscles. The longitudinal canals (canals of Havers) contain medullary substance and vessels, and communicate with each other, and with the medullary canal or cells; they are surrounded by minute concentric laminæ crossed by radiating lines.* In the extremities of long, in short, and in flat bones, the cells represent the Haversian

---

* Discovered by Deutsch, who supposed them to be fine prismoid tubes containing calcareous matter. This opinion is questionable.

canals, and are each surrounded by concentric laminæ, and the medullary canal of long bones may indeed be considered as a single Haversian canal exceedingly dilated. The oval corpuscules * are minute cells, from which are given off a number of radiating and branching tubuli,† which anastomose with the corresponding tubuli of neighbouring cells. The cells and tubuli are filled with calcareous substance; hence they have been named calcigerous cells and tubuli.

In the fresh state bones are invested by a dense fibrous membrane, the *periosteum*, covering every part of their surface with the exception of the articular extremities which are coated by a thin layer of cartilage. The periosteum of the bones of the skull is termed *pericranium*; and the analogous membrane of external cartilages, *perichondrium*. Lining the interior of the medullary canal of long bones, the Haversian canals, the cells of the cancelli, and the cells of short, flat, and irregular bones, is the medullary membrane, which acts as an internal periosteum. It is through the medium of the vessels supplying these membranes that the changes required by nutrition occur in bones, and the secretion of medulla into their interior is effected. The medullary canal of long bones, and the cells of other bones, are filled with a yellowish oily substance—the *medulla*, which is contained in a loose cellular tissue formed by the medullary membrane.

Developement of Bone.—The earliest trace of skeleton in the human embryo is observed in the existence of semi-opaque lines which are seen through the transparent embryonic mass. This trace is composed of a consistent granular jelly, and constitutes the *gelatinous* state of osteo-genesis. In the second or *cartilaginous* state, the semi-opaque jelly becomes dense, transparent, and homogeneous, the change taking place from the surface towards the centre and constituting *cartilaginification*. In the third stage, the cartilage is traversed by vessels carrying red blood, which proceed from the fibrous investment and ramify in its interior. The cartilage immediately surrounding these vessels, becomes opaque and of a yellowish red colour. In the fourth stage, the earthy constituents are attracted from the blood by the opaque cartilage, which becomes altered in character, and shoots into the transparent cartilage in the form of reddish grey fibres, which communicate with each other at acute angles and constitute an areolar osseous tissue. This is the state of *ossification*. The succeeding changes are those of condensation and the formation of cells, Haversian and medullary canals.

Cartilaginification is complete in the human embryo at about the sixth week; and the first point of ossification is observed in the

---

* Discovered by Purkinje. They are about $\frac{1}{60}$th of a line through their long diameter.

† Discovered by Müller. They are very distinct. Their larger trunks are about $\frac{1}{3000}$th of a line in diameter.

clavicle about the seventh week. Ossification commences at the centre, and thence proceeds towards the surface ; in flat bones the osseous tissue radiates between two membranes from a central point towards the periphery, in short bones from a centre towards the circumference, and in long bones from a central portion, *diaphysis,* towards a secondary centre, *epiphysis,* situated at each extremity. Large processes, as the trochanters, are provided with a distinct centre which is named *apophysis.*

The *growth* of bone in length takes place at the extremity of the diaphysis, and in bulk by fresh deposition on the surface ; while the medullary canal is formed and increased by absorption from within.

The *period* of ossification * is different in different bones ; the order of succession may be thus arranged :—

From the sixth to the eighth week, ossification commences first in the clavicle, then in the lower jaw, upper jaw, and femur.

From the eighth to the tenth week, in the frontal, occipital, humerus, radius and ulna, tibia and fibula, scapulæ, ribs.

From the tenth to the twelfth week, in the temporal, sphenoid, malar, parietal, palate, nasal, vertebræ, metacarpus, metatarsus, last phalanges of the hands and feet.

From the third to the fourth month, in the vomer, first and second phalanges, ossa innominata.

From the fourth to the fifth month, in the ethmoid, lachrymal, and spongy bones.

From the fifth to the sixth month, in the sternum, carpus, and tarsus.

From the sixth to the tenth month in the os hyoides, coccyx, and cuboid bone.

At one year, in the coracoid process of the scapula, os magnum, os unciforme, and internal cuneiform bone.

At three years, in the patella, and carpal cuneiform bone.

At four years, in the external and middle cuneiform bones.

At five years, in the tarsal scaphoid bone, trapezium, and semilunare.

At eight years, in the carpal scaphoid.

At nine, in the trapezoid, and at the twelfth year, in the pisiform bone.

The ossicula auditûs are the only bones fully ossified at birth.

The entire osseous framework of the body constitutes the skeleton, which in man is composed of two hundred and forty-six distinct bones.   They may be thus arranged :—

Head	.	.	.	.	.	.	8
Ossicula auditûs	.	.	.	.	.		6
Face	.	.	.	.	.	.	14
Teeth	.	.	.	.	.	.	32

---

* Burdach, Physiologie.

Vertebral column	24
Os hyoides, sternum, and ribs . . .	26
Upper extremities	64
Pelvis	4
Lower extremities	60
Sesamoid bones	8
	246

The *skeleton* is divisible into 1st. The vertebral column or central axis. 2. The head and face or superior developement of the central axis. 3. The hyoid arch. 4. The thoracic arch and upper extremities. 5. The pelvic arch and lower extremities.

VERTEBRAL COLUMN.

The *vertebral column* is the first and only rudiment of internal skeleton in the lower Vertebrata, and constitutes the type of that great division of the animal kingdom. It is also the first developed portion of the skeleton in man, and the centre from which all the other parts are produced. In its earliest formation it is a simple cartilaginous cylinder, surrounding and protecting the primitive trace of the nervous system ; but, as it advances in growth and organisation, it becomes divided into distinct pieces, which constitute *vertebræ*.

The vertebræ are divided into true and false. The true vertebræ are twenty-four in number, and are divisible according to the three regions of the trunk into the cervical, dorsal, and lumbar. The false vertebræ consist of nine pieces united into two bones, — the sacrum and coccyx. The arrangement of the vertebræ may be better seen in the accompanying table :—

True vertebræ 24 { 7 Cervical,
12 Dorsal,
5 Lumbar.

False vertebræ 9 { 5 Sacrum,
4 Coccyx.

Characters of a Vertebra.—A vertebra consists of a body, two laminæ, a spinous process, two transverse processes, and four articular processes. The *body* is the solid part of the vertebra ; and by its articulation with adjoining vertebræ, gives strength and support to the trunk. It is flattened above and below, convex in front, and slightly concave behind. Its anterior surface is constricted around the middle, and pierced by a number of small openings which give passage to nutritious vessels. Upon its posterior surface is a single irregular opening, or several, for the exit of the venæ basis vertebræ.

The *laminæ* commence upon the sides of the posterior part of the body of the vertebra by two *pedicles ;* they then expand ; and arching backwards, enclose a foramen which serves for the protection of the

spinal cord. The upper and lower borders of the laminæ are rough
for the attachment of the ligamenta subflava. The concavities above
and below the pedicles are the *intervertebral notches*. The *spinous
process* stands backwards from the angle of union of the laminæ of the
vertebra. It is the succession of these projecting processes along the
middle line of the back, that has given rise to the common designation
of the vertebral column—the spine. The use of the spinous process is
for the attachment of muscles. The *transverse processes* project one at
each side from the laminæ of the vertebra ; they are intended for the
attachment of muscles. The *articular processes*, four in number,
stand upwards and downwards from the laminæ of the vertebra to
articulate with the vertebra above and below.

Cervical Vertebræ. — In
a cervical vertebra the body
is smaller than in the other
regions ; it is thicker be-
fore than behind, broad from
side to side, concave on the
upper surface and convex
below ; so that when arti-
culated, the vertebræ lock
one into the other. The
laminæ are broad and long,
and the included foramen
large and triangular. The
superior and *inferior inter-
vertebral notches* are nearly

Fig. 1.*
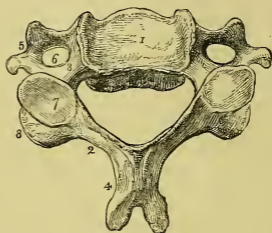

equal in depth. The *spinous process* is short and bifid at the extre-
mity, increasing in length from the fourth to the seventh. The
transverse processes are also short and bifid and grooved along the
upper surface for the cervical nerves. Through the base of the trans-
verse process is the vertebral foramen† for the passage of the verte-
bral artery and vein, and vertebral plexus of nerves. The transverse
processes in this region, are formed by two small developements which
proceed, the one from the side of the body, and the other from the
pedicle of the vertebra, and unite by their extremities so as to enclose

---

*ˊ A central cervical vertebra, seen upon its upper surface. 1.
The body, concave in the middle, and rising on each side into a
sharp ridge. 2. The lamina. 3. The pedicle rendered concave by
the superior intervertebral notch. 4. The bifid spinous process. 5.
The bifid transverse process. 6. The vertebral foramen. 7. The
superior articular process. 8. The inferior articular process.

† Sometimes, as in a vertebra now before me, a small additional
opening exists by the side of the vertebral foramen, in which case it is
traversed by a second vein.

the circular area of the vertebral foramen. The anterior of these de-
velopements is the rudiment of a cervical rib; and the posterior, the true
transverse process analogous to the transverse processes of the verte-
bræ in the dorsal and lumbar regions. The extremities of these de-
velopements constitute the two tubercles of the transverse process.

The *articular processes* are oblique; the superior looking upwards
and backwards; and the inferior, downwards and forwards.

There are three peculiar
vertebræ in the cervical
region:—The first or atlas;
the second or axis; and the
seventh or vertebra promi-
nens.

Fig. 2.*

The *Atlas* (named from
supporting the head) is a
simple ring of bone without
body, and composed of
arches and processes. The
anterior arch has a tubercle
upon its anterior surface, for
the attachment of the longus
colli muscle; and upon its
posterior part is a smooth surface, for the articulation of the odontoid
process of the axis.

The *posterior arch* is longer and more slender than the anterior, and
flattened from above downwards; at its middle is a rudimentary spi-
nous process; and upon its upper surface, near the articular processes,
a shallow groove† at each side, which represents a superior interver-
tebral notch, and supports the vertebral artery previously to its pas-
sage through the dura mater and the first cervical nerve. The inter-
vertebral notches are peculiar from being situated behind the articular
processes instead of before them, as in the other vertebræ. The
transverse processes are remarkably large and long, and pierced by the
foramen for the vertebral artery. The *articular processes* are situated
upon the most bulky and strongest part of the atlas. The superior
are oval and concave, and look inwards, so as to form a kind of cup
for the condyles of the occipital bone, and are adapted to the nodding

---
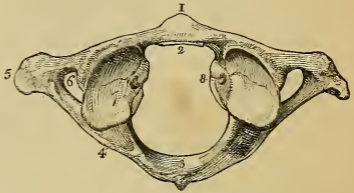

* The upper surface of the atlas.   1. The anterior tubercle pro-
jecting from the anterior arch.   2. The articular surface for the
odontoid process upon the posterior surface of the anterior arch.
3. The posterior arch, with its rudimentary spinous process.   4.
The intervertebral notch.   5. The transverse process.   6. The ver-
tebral foramen.   7. Superior articular surface.   8. The tubercle for
the attachment of the transverse ligament.

† This groove is sometimes converted into a foramen.

movements of the head ; the inferior are circular, and nearly horizon-
tal, to permit of the rotatory movements.   Upon the inner side of the
lateral mass which supports the articular processes, is a small tubercle
at each side, into which the extremities of the transverse ligament are
attached, a ligament which divides the ring of the atlas into two un-
equal segments ; the smaller for receiving the odontoid process of the
axis, and the latter to give passage to the spinal cord and its mem-
branes.

The *Axis* is named from having a
process upon which the head turns
as on a pivot.   The *body* is of large
size, and supports a strong process,
—the odontoid,—which rises per-
pendicularly from its upper surface.
The *odontoid process* presents two
articulating surfaces ; one on its an-
terior face, to articulate with the an-
terior arch of the atlas; the other on
its posterior face, for the transverse
ligament.   Upon each side of its apex
is a rough depression, for the attach-

Fig. 3.*

ment of the alar ligaments.   The *laminæ* are large and strong, and
unite posteriorly to form a long and projecting *spinous process*.   The
transverse processes are quite rudimentary, not bifid, and project only
so far as to enclose the vertebral foramen, which is directed obliquely
outwards instead of perpendicularly as in the other vertebræ.   The
superior articulating processes are situated upon the body of the ver-
tebra on each side of the odontoid process.   They are circular and
nearly horizontal, having a slight inclination outwards.   The *inferior
articulating processes* look downwards and forwards, as do the same
processes in the other cervical vertebræ.   The lower surface of the
body is convex, and is received into the concavity upon the upper sur-
face of the third vertebra.

The *Vertebra prominens*, or seventh cervical, approaches in charac-
ter to the upper dorsal vertebra.   It has received its designation from
having a very long spinous process, which is single, and terminated by
a tubercle, and forms a considerable projection on the back part of the
neck; to the extremity of this process the ligamentum nuchæ is at-

---
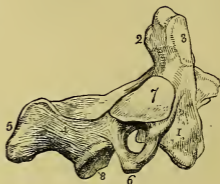

* A lateral view of the axis.   1. The body.   2. The odon-
toid process.   3. The smooth facet on the anterior surface of the
odontoid process to articulate with the anterior arch of the atlas.   4.
The lamina.   5. The spinous process.   6. The transverse process
pierced obliquely by the vertebral foramen.   7. The superior articular
surface.   8. The inferior articular process.

tached. The transverse processes have each a small foramen for the transmission of a vertebral vein.

Dorsal Vertebræ. — The *body* of a dorsal vertebra is longer from before backwards than from side to side, particularly in the middle of the dorsal region ; it is thicker behind than before, and marked on each side by two half-articulating surfaces for the heads of two ribs. The *pedicles* are strong and the *laminæ* broad ; the *foramen* round, and the inferior *intervertebral notch* of large size.

*Fig. 4.**

The *spinous process* is long, almost perpendicular in direction, and terminated by a tubercle. The *transverse processes* are large and strong, and directed obliquely backwards. Upon their points is a small depression for the articulation of the tubercle of a rib. The *articular processes* are vertical, the superior facing directly backwards, and the inferior directly forwards.

The peculiar vertebræ in the dorsal region are the first, ninth, tenth, eleventh, and twelfth. The *first* dorsal vertebra approaches very closely in character to the last cervical. The body is broad from side to side, and concave above. The superior articular processes are oblique, and the spinous process horizontal. It has an entire articular surface for the first rib, and a half surface for the second. The *ninth* dorsal vertebra has only one half articular surface at each side. The *tenth* has a single entire articular surface at each side. The *eleventh* and *twelfth* have each a single entire articular surface at each side. They approach in character to the lumbar vertebræ ; their transverse processes are very short, and have no articulation with the corresponding ribs. The transverse processes of the twelfth dorsal vertebra are quite rudimentary.

---
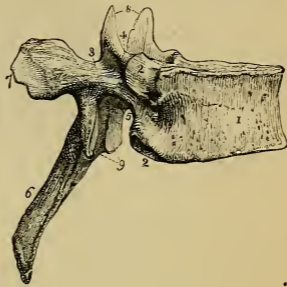

* A lateral view of a dorsal vertebra. 1. The body. 2, 2. Articular facets for the heads of ribs. 3. The pedicle. 4. The superior intervertebral notch. 5. The inferior intervertebral notch. 6. The spinous process. 7. The extremity of the transverse process marked by an articular surface for the tubercle of a rib. 8. The two superior articular processes looking backwards. 9. The two inferior articular processes looking forwards.

Lumbar Vertebræ.—
These are the largest
pieces of the vertebral
column. The *body* is
broad and large, and
thicker before than be-
hind. The *pedicles* ve-
ry strong; the *laminæ*
thick and narrow; the
*inferior intervertebral
notches* very large, and
the *foramen* large and
oval. The *spinous pro-
cess* is thick and broad.
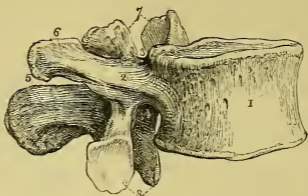

The *transverse processes*

Fig 5.*
slender, pointed, and directed only slightly backwards. The superior
articular processes are concave, and look backwards and inwards; the
inferior, convex, and look forwards and outwards. The last lumbar
vertebra differs from the rest in having the body very much bevelled
posteriorly, so as to be broad in front and narrow behind.

General Considerations.—Viewed as a whole, the vertebral column
represents two pyramids applied base to base, the superior being
formed by all the vertebræ from the second cervical to the last lum-
bar, and the inferior by the sacrum and coccyx. Examined more at-
tentively, it will be seen to be composed of four irregular pyramids,
applied to each other by their smaller extremities and by their bases.
The smaller extremity of the uppermost pyramid is formed by the
axis, or second cervical vertebra; and its base, by the first dorsal.
The second pyramid is inverted; having its base at the first dorsal,
and the smaller end at the fourth. The third pyramid commences at
the fourth dorsal, and gradually enlarges to the fifth lumbar. The
fourth pyramid is formed by the sacrum and coccyx.

The *bodies* of the vertebræ are broad in the cervical region, nar-
rowed almost to an angle in the middle of the dorsal, and again broad
in the lumbar region. The *arches* are broad and imbricated in the
cervical and dorsal regions, the inferior border of each overlapping the
superior of the next. In the lumbar region they are narrow, and
leave a considerable interval between them.

The *spinous processes* are horizontal in the cervical, and become
gradually oblique in the upper part of the dorsal region. In the mid-

---

* A lateral view of the lumbar vertebra.   1. The body.
2. The pedicle.   3. The superior intervertebral notch.   4. The
inferior intervertebral notch.   5. The spinous process.   6. The
transverse process.   7. The superior articular processes.   8. The in-
ferior articular processes.

dle of the dorsal region they are vertical and imbricated, and towards its lower part assume the direction of the lumbar spines, which are quite horizontal. The *transverse processes* developed in their most rudimentary form in the axis, gradually increase in length to the first dorsal vertebra. In the dorsal region they project obliquely backwards, and diminish suddenly in length in the eleventh and twelfth vertebræ, where they are very small. In the lumbar region they increase to the middle transverse process, and again subside in length to the last. The *intervertebral foramina* formed by the juxta-position of the notches, are smallest in the cervical region, and gradually increase to the last lumbar. On either side of the spinous processes, and extending the whole length of the column, is the *vertebral groove*, which is shallow in the cervical, and deeper in the dorsal and lumbar regions. It lodges the principal muscles of the back.

Viewed from the side, the vertebral column presents several curves, the principal of which is situated in the dorsal region, the concavity looking forwards. In the cervical and lumbar regions the column is convex in front; and in the pelvis an anterior concave curve is formed by the sacrum and coccyx. Besides the antero-posterior curves, a slight lateral curve exists in the dorsal region, having its convexity towards the right side.

Developement.—The vertebræ, with the exception of the atlas, axis, and vertebra prominens, are developed by three points of ossification, one for each lamella, and one for the body. To these are afterwards added six additional centres; one for each transverse process, two (sometimes united into one) for the spinous process, and one for the upper and under surface of the body. The atlas has five centres; one (sometimes two) for the anterior arch, one for each lateral mass, and two for the posterior arch. The axis has five original centres; one (sometimes two) for the body, two for the odontoid process, and one for each lamella. The vertebra prominens has likewise five; one for the body, one for each anterior segment of the transverse process, and one for each lamella.

The ossification of the arches of the vertebræ commences from above, and proceeds gradually downwards; hence arrest of developement gives rise to spina bifida, generally in the loins. Ossification of the bodies, on the contrary, commences from the centre, and proceeds from that point towards the extremities of the column; hence imperfection of the bodies occurs either in the upper or lower vertebræ.

Attachment of Muscles.—To the *Atlas* are attached ten pairs of muscles : the longus colli, rectus anticus minor, rectus lateralis, rectus posticus minor, obliquus superior and inferior, splenius colli, levator anguli scapulæ, first interspinous, and first intertransverse.

To the *axis* are attached eleven pairs, viz. : the longus colli, intertransversales, rectus posticus major, obliquus inferior, intertransverse, semi-spinalis colli, multifidus spinæ, levator anguli scapulæ, splenius colli, transversalis colli, and scalenus posticus.

To the remaining *vertebræ* generally, thirty-two pairs; — viz. *posteriorly*, the trapezius, latissimus dorsi, levator anguli scapulæ, rhomboideus minor and major, serratus posticus superior and inferior, splenius, sacro-lumbalis, longissimus dorsi, spinalis dorsi, cervicalis ascendens, transversalis colli, trachelo-mastoideus, complexus, semi-spinalis dorsi and colli, multifidus spinæ, interspinales, supraspinales, intertransversales, levatores costarum; — *anteriorly*, the rectus anticus major, longus colli, scalenus anticus and posticus, psoas magnus, psoas parvus, quadratus lumborum, diaphragm, obliquus internus and transversalis.

THE SACRUM is a triangular bone, situated at the lower extremity of the vertebral column, and formed by the consolidation of five false vertebræ. It is divisible into an anterior and posterior surface, two lateral and a superior border, and an inferior extremity.

The *anterior surface* is concave, and marked by four transverse lines, which indicate its original constitution of five separate pieces. At the extremities of these lines, on each side, are the four anterior sacral foramina, which diminish in size from above downwards, and transmit the anterior sacral nerves. The projection of the superior piece is called the *promontory* of the sacrum.

The *posterior surface* is convex. Upon the middle line is a rough crest formed by the rudiments of four spinous processes, the fifth remaining undeveloped, and exposing the lower termination of the

*Fig. 6.**
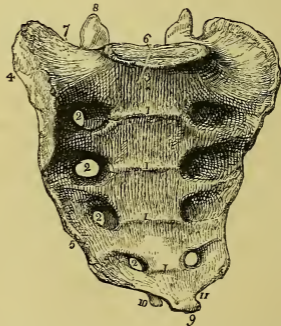

* The sacrum seen upon its anterior surface. 1, 1. The transverse lines marking the original constitution of the bone of four pieces. 2, 2. The anterior sacral foramina. 3. The promontory of the sacrum. 4. The ear-shaped surface which articulates with the ilium. 5. The sharp edge to which the sacro-ischiatic ligaments are attached. 6. The vertebral articular surface. 7. The broad triangular surface which supports the psoas muscle and lumbo-sacral nerve. 8. The articular process of the right side. 9. The inferior extremity, or apex of the sacrum. 10. One of the sacral cornua. 11. The notch which is converted into a foramen by the coccyx.

sacral canal. The rudiments of the fifth are situated one on each side of the termination of the sacral canal; they are named the *sacral cornua*, and articulate with the cornua of the coccyx. Parallel with the middle line, on each side, are the openings of the four posterior sacral foramina; they are smaller than the anterior, and transmit the posterior sacral nerves. The *lateral border* presents superiorly a broad and ear-shaped surface to articulate with the ilium; and inferiorly a sharp edge, to which the great and lesser sacro-ischiatic ligaments are attached. On the *superior border*, in the middle line, is an oval articular surface, which corresponds with the under part of the body of the last lumbar vertebra; and on each side, a broad triangular surface which supports the lumbo-sacral nerve and psoas magnus muscle. Immediately behind the vertebral articular surface is the triangular entrance of the sacral canal; and on each side of this opening an articular process, which looks backwards and inwards, like the superior articular processes of the lumbar vertebræ. In front of each articular process is an intervertebral notch. The *inferior extremity* presents a small oval surface which articulates with the coccyx; and on each side a notch, which with a corresponding notch in the upper border of the coccyx, forms the foramen for the transmission of the fifth sacral nerve.

Developement.—By *twenty-one* points of ossification; five for each of the three first pieces, viz.—one for the body, one for each lateral portion, and one for each lamina; and three for each of the two last, viz.—one for the body, and one for each lateral portion.

Articulations.—With *four* bones; the last lumbar vertebra, ossa innominata, and coccyx.

Attachment of Muscles.—To *seven* pairs; *in front* the pyriformis, *on the side* the coccygeus, and *behind* the gluteus maximus, latissimus dorsi, longissimus dorsi, sacro-lumbalis, multifidus spinæ.

The COCCYX (κόκκυξ, cuckoo, from resembling a cuckoo's beak) is composed of four small pieces, which form the caudal termination of the vertebral column. The superior piece is broad, and expands laterally into two transverse processes; it is surmounted by an oval articular surface and two cornua; the former to articulate with the apex of the sacrum, and the latter with the sacral cornua. The three latter pieces diminish in size from above downwards, and are frequently consolidated into a single bone.

Developement.—By *four* centres, one for each piece.

Articulations.—With the sacrum.

Attachment of Muscles.—To *three* pairs, and one single muscle: gluteus maximus, coccygeus, posterior fibres of the levator ani and sphincter ani.

OF THE SKULL.

The skull, or superior expansion of the vertebral column, is divisible into two parts,—the cranium and the face, the former being adapted by its form, structure, and strength to contain and protect the brain, and the latter the chief organs of sense.

The CRANIUM is composed of eight separate bones ; viz. the

Occipital,	Two temporal,
Two parietal,	Sphenoid,
Frontal,	Ethmoid.

OCCIPITAL BONE.—This bone is situated at the posterior part and base of the cranium. It is trapezoid in form, and divisible into two surfaces, four borders, and four angles.

External Surface.—Crossing the middle of the bone transversely,

Fig. 7.*
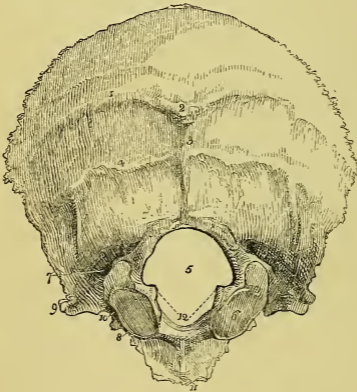

from one lateral angle to the other, is a prominent ridge, the *superior curved line.* In the middle of the ridge is a projection, called the

---

* The external surface of the occipital bone. 1. The superior curved line.   2. The occipital protuberance.   3. The spine. 4. The inferior curved line.   5. The foramen magnum.   6. The condyle of the right side.   7. The posterior condyloid fossa, in which the posterior condyloid foramen is found.   8. The anterior condyloid

occipital protuberance ; and descending from it a small vertical ridge, the *spine.* Above and below the superior curved line the surface is rough, for the attachment of muscles. About three-quarters of an inch below this line is another transverse ridge, the *inferior curved line,* and beneath this the *foramen magnum.* On each side of the foramen magnum, nearer its anterior than its posterior segment, and encroaching somewhat upon the opening, is an oblong articular surface—the *condyle,* for articulation with the atlas. The condyles approach towards each other anteriorly, and their articular surfaces look downwards and outwards. Directly behind each condyle is an irregular fossa and a small opening, the *posterior condyloid foramen,* for the transmission of a vein to the lateral sinus. In front of the condyle is the *anterior condyloid foramen,* for the lingual nerve, and on each side of each condyle a projecting ridge, the *transverse process,* excavated in front by a notch which forms part of the jugular foramen. In front of the foramen magnum is a thick square mass, the *basilar process,* and in the centre of the basilar process a small tubercle for the attachment of the superior and middle constrictor muscles.

Internal Surface.—Upon the internal surface is a crucial ridge, which divides the bone into four fossæ ; the two superior or cerebral fossæ lodging the posterior lobes of the cerebrum ; and the two inferior or cerebellar, the lateral lobes of the cerebellum. The superior arm of the crucial ridge is grooved for the superior longitudinal sinus, and gives attachment to the falx cerebri ; the inferior arm is sharp and prominent, for the attachment of the falx cerebelli, and slightly grooved, for the occipital sinuses. The transverse ridge gives attachment to the tentorium cerebelli, and is deeply grooved, for the lateral sinuses. At the point of meeting of the four arms, is a projection, the *internal occipital protuberance,* which corresponds with the similar process situated upon the external surface of the bone. The convergence of the four grooves forms a slightly depressed fossa, upon which rests the torcular Herophili. In the centre of the basilar portion of the bone is the foramen magnum, oblong in form and larger behind than before, transmitting the spinal cord, spinal accessory nerves, and vertebral arteries. Upon the lateral margins of the foramen magnum are two rough eminences, which give attachment to the odontoid ligaments, and immediately above these the openings of the anterior condyloid foramina. In front of the foramen magnum is the basilar process, grooved on its surface, for supporting the medulla

---

foramen, concealed by the margin of the condyle. 9. The transverse process ; this process upon the internal surface of the bone forms the jugular eminence. 10. The notch in front of the jugular eminence, which forms part of the jugular foramen. 11. The basilar process. 12, 12. The rough projections into which the odontoid ligaments are inserted.

oblongata ; and on each side of the foramen a groove, for the termina-
tion of the lateral sinus, a smooth surface, which forms part of the
jugular fossa, and a projecting process which divides the two and is

Fig. 8.*
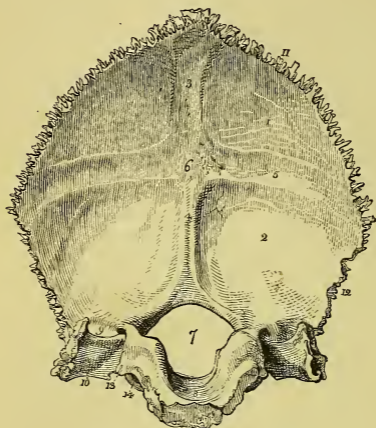

called the *jugular eminence.* Into the jugular fossa will be seen open-
ing the posterior condyloid foramen.

The *superior borders* are very much serrated and assist in forming
the lambdoidal suture ; the *inferior* are rough, but not serrated, and

---

* The internal surface of the occipital bone. 1. The left cere-
bral fossa. 2. The left cerebellar fossa. 3. The groove for the
posterior part of the superior longitudinal sinus. 4. The spine for the
falx cerebelli, and groove for the occipital sinuses. 5. The groove for
the left lateral sinus. 6. The internal occipital protuberance which
lodges the torcular Herophili. 7. The foramen magnum. 8. The basi-
lar process, grooved for the medulla oblongata. 9. The termination of
the groove for the lateral sinus, bounded externally by the jugular
eminence. 10. The jugular fossa ; this fossa is completed by the
petrous portion of the temporal bone. 11. The superior border.
12. The inferior border. 13. The border which articulates with the
petrous portion of the temporal bone. 14. The anterior condyloid
foramen.

articulate with the mastoid portion of the temporal bone by means of the additamentum suturæ lambdoidalis. The jugular eminence and the side of the basilar process articulate with the petrous portion of the temporal bone, and the intermediate space is irregularly notched, so as to form the posterior boundary of the jugular foramen, or foramen lacerum posterius.

Developement.—By *four* centres; one (sometimes two) for the posterior portion, one for each condyle, and one for the basilar process.

Articulations.—With *six* bones; two parietal, two temporal, sphenoid, and atlas.

Attachment of Muscles.—To *thirteen* pairs; to the rough surface above the superior curved line, the occipito-frontalis; to the superior curved line, the trapezius and sterno-mastoid; to the rough space between the curved lines, complexus, and splenius capitis; to the space between the inferior curved line and the foramen magnum, the rectus posticus major and minor, obliquus superior; to the transverse process, the rectus lateralis; and to the basilar process the rectus anticus major and minor, and superior and middle constrictor muscles.

Fig. 9.*

---

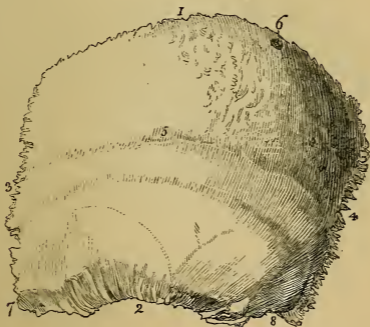

* The external surface of the left parietal bone. 1. The superior or sagittal border. 2. The inferior or squamous border. 3. The anterior or coronal border. 4. The posterior or lambdoidal border. 5. The temporal ridge; the figure is situated immediately below the parietal eminence. 6. The parietal foramen. 7. The anterior inferior angle. 8. The posterior inferior angle.

PARIETAL BONE.—The parietal bone is situated at the side and vertex of the skull ; it is quadrilateral in form, and divisible into an external and internal surface, four borders, and four angles. The superior border is straight, to articulate with its fellow of the opposite side. The inferior border is arched and thin, to articulate with the temporal bone. The anterior border is concave, and the posterior somewhat convex.

External Surface.— Crossing the bone in a longitudinal direction from the anterior to the posterior border, is an arched line, the *temporal ridge*, to which the temporal fascia is attached. In the middle of this line, and nearly in the centre of the bone is the projection called the *parietal eminence* which marks the centre of ossification. Above the temporal ridge the surface is rough, and covered by the aponeurosis of the occipito-frontalis ; below the ridge the bone is smooth, for the attachment of the temporal muscle. Near the superior border of the bone, and at about one-third from its posterior extremity, is the *parietal foramen*, which transmits a vein to the superior longitudinal sinus.

<p align="center">*Fig.* 10.*</p>

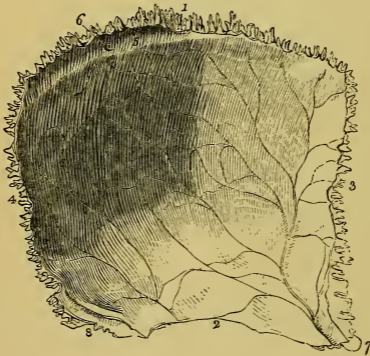

* The internal surface of the left parietal bone. 1. The superior or sagittal border. 2. The inferior, or squamous border. 3. The anterior, or coronal border. 4. The posterior, or lambdoidal border. 5. Part of the groove for the superior longitudinal sinus. 6. The internal termination of the parietal foramen. 7. The anterior inferior angle of the bone on which is seen the groove for the trunk of the arteria meningea media. 8. The posterior inferior angle, upon which is seen a portion of the groove for the lateral sinus.

Internal Surface. — The internal table is smooth, and marked over every part of its surface by numerous furrows, which correspond with the ramifications of the arteria meningea media.   Along the upper border is part of a shallow groove, completed by the opposite parietal bone, which serves to contain the superior longitudinal sinus.   Some slight pits are also observable near to this groove, which lodge the glandulæ Pacchioni.

The *anterior inferior angle* is thin and lengthened, and articulates with the greater wing of the sphenoid bone.   Upon its inner surface it is deeply channelled by a groove for the trunk of the arteria meningea media.   This groove is frequently converted into a canal.   The *posterior inferior angle* is thick, and presents a broad and shallow groove for the lateral sinus.

Developement.—By a single centre.

Articulations.—With *five* bones; with the opposite parietal bone, the occipital, frontal, temporal, and sphenoid.

Attachment of Muscles.—To *one* only,—the temporal.   The occipito-frontalis glides over its upper surface.

FRONTAL BONE.—The frontal bone bears some resemblance in form to the under valve of a scallop shell.   It is situated at the anterior part of the cranium, forming the forehead, and assists in the construction of the roof of the orbits and nose.   Hence it is divisible into a superior or frontal portion, and an inferior or orbito-nasal portion. Each of these portions presents for examination an external and internal surface, borders, and processes.

External surface.—At about the middle of each lateral half of the frontal portion is a projection, the *frontal eminence*, which denotes the situation of the centre of ossification.   Below these points are the *superciliary ridges*, large towards their inner termination, and becoming gradually smaller as they arch outwards: they support the eyebrows.   Beneath the superciliary ridges are the sharp and prominent arches which form the upper margin of the orbits, the *supra-orbital ridges.*   Externally the supra-orbitar ridge terminates in the *external angular process*, and internally in the *internal angular process;* at the inner third of this ridge is a notch, sometimes converted into a foramen, the *supra-orbital notch*, which gives passage to the supra-orbital artery, veins, and nerve.   Between the two superciliary ridges is a rough projection, the *nasal tuberosity:* the whole of this portion of the bone is somewhat expanded, and denotes the situation of the frontal sinuses.   Extending upwards and backwards from the external angular process is a sharp ridge, the commencement of the *temporal ridge*, and beneath this a depressed surface that forms part of the *temporal fossa.*

The *orbito-nasal portion* of the bone is composed of two thin processes, the *orbital plates*, which form the roofs of the orbits, and an intervening notch which lodges the ethmoid bone, and is called the *ethmoidal fissure.*   The edges of the ethmoidal fissure are hollowed

into cavities, which, by their union with the ethmoid bone, complete the ethmoidal cells; and upon these edges are two transverse grooves, sometimes canals, which open into the orbit by the anterior and pos-

Fig. 11.*
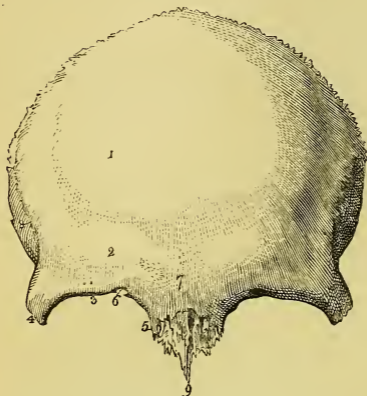

terior ethmoidal foramina. At the anterior terminations of these edges, are the irregular openings which lead into the frontal sinuses; and between the two internal angular processes, a rough excavation and projecting spine, the *nasal spine*, which supports the nasal bones. Upon each orbital plate, immediately beneath the external angular process, is a shallow depression which lodges the lachrymal gland; and beneath the internal angular process a small pit, sometimes a tubercle,

---

* The external surface of the frontal bone. 1. The situation of the frontal eminence of the right side. 2. The superciliary ridge. 3. The supra-orbital ridge. 4. The external angular process. 5. The internal angular process. 6. The supra-orbital notch, almost converted into a foramen for the transmission of the supra-orbital nerve and artery. 7. The nasal tuberosity; the swelling around this point denotes the situation of the frontal sinuses. 8. The temporal ridge commencing from the external angular process (4). The depression in which the figure 8 is situated is a part of the temporal fossa. 9. The nasal spine.

to which the cartilaginous pulley of the superior oblique muscle is attached.

Internal Surface.—Along the middle line of this surface is a

Fig. 12.*
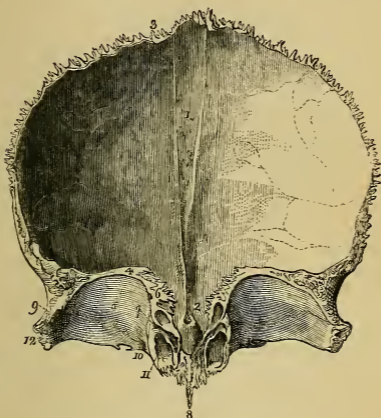

grooved ridge, the edges of the ridge giving attachment to the falx cerebri and the groove lodging the superior longitudinal sinus. At the

---

* The internal surface of the frontal bone; the bone is raised in such a manner as to show the orbito-nasal portion. 1. The grooved ridge for the lodgment of the superior longitudinal sinus and attachment of the falx. 2. The foramen cæcum. 3. The superior, or coronal border of the bone; the figure is situated near that part which is bevelled at the expense of the internal table. 4. The inferior border of the bone. 5. The orbital plate of the left side. 6. The cellular border of the ethmoidal fissure. The foramen cæcum (2) is seen through the ethmoidal fissure. 7. The anterior and posterior ethmoidal foramina; the anterior is seen leading into its canal. 8. The nasal spine. 9. The depression within the external angular process (12) for the lachrymal gland. 10. The depression for the pulley of the superior oblique muscle of the eye; immediately to the left of this number is the supra-orbital notch, and to its right the internal angular process. 11. The

commencement of the ridge is an opening, sometimes completed by the ethmoid bone, the *foramen cæcum*. This opening lodges a process of the dura mater, and occasionally gives passage to a small vein which communicates with the nasal veins. On each side of the vertical ridge are some slight depressions which lodge the glandulæ Pacchioni, and on the orbital plates a number of irregular pits called *digital fossæ*, which correspond with the convolutions of the anterior lobes of the cerebrum. The *superior border* is thick and strongly serrated, bevelled at the expense of the internal table in the middle line, where it rests upon the junction of the two parietal, and at the expense of the external table, on each side, where it receives the lateral pressure of those bones. The *inferior border* is thin, irregular, and squamous, and articulates with the sphenoid bone.

Developement.—By *two* centres, one for each lateral half.

Articulations.—With *twelve* bones ; the two parietal, the sphenoid, ethmoid, two nasal, two superior maxillary, two lachrymal, and two malar.

Attachment of Muscles.—To four pairs ; occipito-frontalis, orbicularis palpebrarum, corrugator supercilii, and temporal.

TEMPORAL BONE.—The temporal bone is situated at the side and base of the skull, and is divisible into a squamous, mastoid, and petrous portion.

The *squamous portion*, forming the anterior part of the bone, is thin, translucent, and contains no diploë. Upon its *external surface* it is smooth, to give attachment to the fleshy fibres of the temporal muscle, and has projecting from it an arched and lengthened process, the *zygoma*. Near the commencement of the zygoma upon its lower border, is a projection called the *tubercle*, to which is attached the external lateral ligament of the lower jaw, and continued horizontally inwards from the tubercle a rounded eminence, the *eminentia articularis*. The process of bone which is continued from the tubercle of the zygoma into the eminentia articularis is the *inferior root* of the zygoma. The *superior root* is continued upwards from the upper border of the zygoma, and forms the posterior part of the temporal ridge, serving by its projection to mark the division of the squamous from the mastoid portion of the bone, and the *middle root* is continued directly backwards, and terminates abruptly at a narrow fissure—the fissura Glaseri. The *internal surface* is marked by several shallow fossæ, which correspond with the convolutions of the cerebrum, and by a furrow for a branch of the arteria meningea media. The *superior*, or *squamous border*, is very thin and bevelled at the expense of the inner surface, so as to overlap the lower and arched border of the parietal bone. The *inferior border* is thick

---

opening eading into the frontal sinuses. The same parts are seen upon the opposite side of the figure.

and dentated to articulate with the spinous process of the sphenoid bone.

Fig. 13.*

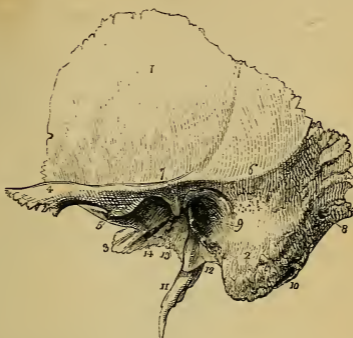

The *Mastoid portion* forms the posterior part of the bone; it is thick and hollowed between its plates into a loose and cellular diploë. Upon its *external surface* it is rough for the attachment of muscles, and contrasts strongly with the smooth and polished-like surface of the squamous portion; every part of this surface is pierced by small foramina, giving passage to minute arteries and veins, and one of them oblique in its direction, of large size, and situated near the posterior border of the bone, the *mastoid foramen*, transmits a vein to the lateral sinus. This foramen is not unfrequently situated in the occipital bone. The inferior part of this portion is round and expanded,—the *mastoid process*,—and excavated in its interior into numerous cells,

---

* The external surface of the temporal bone of the left side. 1. The squamous portion. 2. The mastoid portion. 3. The extremity of the petrous portion. 4. The zygoma. 5. The anterior root of the zygoma turning inwards to form the eminentia articularis. 6. The superior root of the zygoma, forming the posterior part of the temporal ridge. 7. The middle root of the zygoma terminated abruptly by the glenoid fissure. 8. The mastoid foramen. 9. The meatus auditorius externus, surrounded by the processus auditorius. 10. The digastric fossa, situated immediately behind (2) the mastoid process. 11. The styloid process. 12. The vaginal process. 13. The glenoid or Glaserian fissure; the leading line from this number crosses the rough posterior portion of the glenoid fossa. 14. The opening and part of the groove for the Eustachian tube.

which form part of the organ of hearing. In front of the mastoid process, and between the superior and middle roots of the zygoma, is the large oval opening of the *meatus auditorius externus*, surrounded by a rough lip, the *processus auditorius*. Directly behind the mastoid process is a deep groove, the *digastric fossa;* and a little behind this the *occipital groove*, which lodges the occipital artery. Upon its *internal surface* the mastoid portion presents a broad and shallow groove for the lateral sinus; and terminating in this groove is the internal opening of the mastoid foramen. The *superior border* of the mastoid portion is dentated, and its posterior border thick and less serrated for articulation with the inferior border of the occipital bone.

The *petrous portion* of the temporal bone is named from its extreme hardness and density. It is a three-sided pyramid, projecting horizontally forwards into the base of the skull, the base being applied against the internal surface of the squamous and mastoid portions, and the apex received into the triangular interval between the spinous process of the sphenoid and the occipital bone. For convenience

*Fig. 14.**

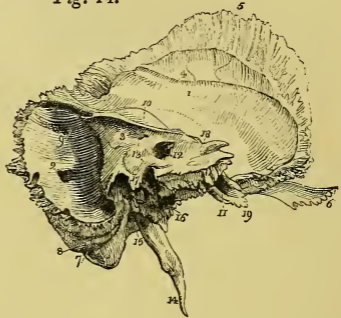

of description it is divisible into three surfaces :—anterior, posterior, and basilar; and three borders—superior, anterior, and posterior.

---

* The left temporal bone, seen from within. 1. The squamous portion. 2. The mastoid portion. The number is placed immediately above the inner opening of the mastoid foramen. 3. The petrous portion. 4. The groove for a branch of the arteria meningea media. 5. The bevelled edge of the squamous border of the bone. 6. The zygoma. 7. The digastric fossa immediately internal to the mastoid process. 8. The occipital groove. 9. The groove for the lateral sinus. 10. The elevation upon the anterior surface of the petrous bone marking the situation of the perpendicular semicircular canal. 11. The opening of termination of the carotid canal. 12. The meatus auditorius internus. 13. A dotted line leads upwards from this number to the narrow fissure which lodges a process of the dura mater. Another line leads downwards to the sharp edge which conceals the opening of the aquæductus cochleæ while the number itself is situated

Surfaces.—The *anterior surface*, forming the posterior boundary of the middle fossa of the interior of the base of the skull, presents for examination from base to apex, first, an *eminence* caused by the projection of the perpendicular semicircular canal; next, a groove leading to an irregular oblique opening — the *hiatus Fallopii* — for the transmission of the petrosal branch of the Vidian nerve; thirdly, another and smaller oblique foramen, immediately beneath the preceding, for the passage of the nervus petrosus superficialis minor, — a branch of Jacobson's nerve; and lastly, a large foramen near the apex of the bone, the termination of the carotid canal.

The *posterior surface* forms the front boundary of the posterior fossa of the base of the skull; near its middle is the oblique entrance of the *meatus auditorius internus*. The meatus is short and terminates in a cul de sac: at its extremity, superiorly is a large opening, the commencement of the aquæductus Fallopii, for the facial nerve; and below, a cribriform lamella giving passage to the branches of the auditory nerve. Above the meatus auditorius internus is a small oblique fissure, and a minute foramen; the former lodges a process of the dura mater, and the foramen gives passage to a small vein. Further outwards, towards the mastoid portion of the bone, is a small slit, almost hidden by a thin plate of bone; this is the *aquæductus vestibuli*, and transmits a small artery and vein of the vestibule. Below the meatus, and partly concealed by the margin of the posterior border of the bone, is the *aquæductus cochleæ*, through which passes a vein from the cochlea to the internal jugular vein.

The *basilar surface* is rough and irregular, and enters into the formation of the under surface of the base of the skull. Projecting downwards, near its middle, is a long sharp spine,—the *styloid process*, — occasionally connected with the bone only by cartilage, and lost during maceration, particularly in the young subject. At the base of this process is a rough sheath-like ridge, into which the styloid process appears implanted, the *vaginal process*. In front of the vaginal process is a broad triangular depression, the *glenoid fossa*, bounded in front by the eminentia articularis, behind by the vaginal process, and externally by the rough lip of the processus auditorius.

This fossa is divided transversely by the *glenoid fissure* (fissura Glaseri) which lodges the extremity of the processus gracilis of the

---

on the bony lamina which overlays the opening of the aquæductus vestibuli. 14. The styloid process. 15. The stylo-mastoid foramen. 16. The carotid foramen. 17. The jugular process. The deep excavation to the left of this process forms part of the jugular fossa, and that to the right is the groove for the vein of the cochlea. 18. The notch for the fifth nerve upon the upper border of the petrous bone, near to its apex. 19. The extremity of the petrous bone which gives origin to the levator palati and tensor tympani muscles.

malleus, and transmits the laxator tympani muscle, chorda tympani nerve, and anterior tympanic artery. The surface of the fossa in front of this fissure is smooth, to articulate with the condyle of the lower jaw; and that behind the fissure is rough, for the reception of a part of the parotid gland. At the apex of the triangle formed by the glenoid fossa is the foramen for the *Eustachian tube;* and separated from it by a thin lamella of bone, called *processus cochleariformis,* is a small canal for the transmission of the tensor tympani muscle. Directly behind, and at the root of the styloid process, is the *stylo-mastoid foramen,* the opening of exit to the facial nerve, and of entrance to the stylo-mastoid artery. Nearer to the apex of the bone is a large oval opening, the *carotid foramen*—the commencement of the carotid canal, which lodges the internal carotid artery and the carotid plexus. And between the stylo-mastoid and carotid foramen in the posterior border, is an irregular excavation forming part of the jugular fossa, and divided into two parts by a ridge and a sharp spine, the *jugular process.* Upon this ridge, at the posterior margin of the carotid foramen, is a small opening leading into the canal which transmits the tympanic branch of the glosso-pharyngeal nerve (Jacobson's nerve).

Borders.—The *superior border* is sharp and gives attachment to the tentorium cerebelli. It is grooved for the superior petrosal sinus, and near its extremity is marked by a smooth notch upon which reclines the fifth nerve.

The *anterior border* is grooved for the Eustachian tube, and forms the posterior boundary of the foramen lacerum basis cranii; by its sharp extremity it gives attachment to the tensor tympani and levator palati muscles. The *posterior border* is grooved for the inferior petrosal sinus, and excavated for the jugular fossa, and forms the anterior boundary of the foramen lacerum posterius.

Developement.—By *five* centres; one for the squamous portion, one for the mastoid, one for the petrous portion, one for the auditory process, and one for the styloid process.

Articulations.—With *five* bones; occipital, parietal, sphenoid, inferior maxillary, and malar.

Attachment of Muscles.—To *fourteen;* by the squamous portion, to the temporal; by the zygoma, to the masseter; by the mastoid portion, to the occipito-frontalis, splenius capitis, sterno-mastoid, trachelo-mastoid, digastricus and retrahens aurem; by the styloid process, to the stylo-pharyngeus, stylo-hyoideus, stylo-glossus, and two ligaments — the stylo-hyoid and stylo-maxillary; and by the petrous portion, to the levator palati, tensor tympani, and stapedius.

SPHENOID BONE.—The sphenoid (σφὴν, a wedge) is an irregular bone situated at the base of the skull, wedged between the other bones of the cranium, and entering into the formation both of the cranium and face. It bears some resemblance in form to a bat with its wings extended, and is divisible into body, wings, and processes.

The *body* forms the central mass of the bone, from which the wings

and processes are projected. From the upper and anterior part of the body extend on each side two small triangular plates,—the lesser wings; from either side and expanding laterally are the greater wings; proceeding backwards from the base of the greater wings, the spinous processes; and downwards, the pterygoid processes.

Fig. 15.*
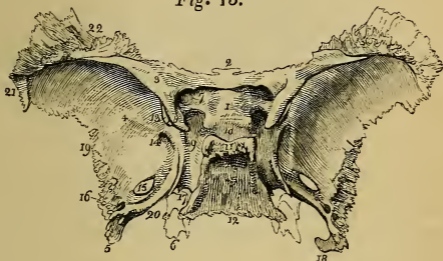

The *body* presents for examination a superior or cerebral surface, an antero-inferior surface, and a posterior surface.

Superior Surface.—At the anterior extremity of this surface is a small projecting plate, the *ethmoidal spine*, and spreading out on either side the lesser wings. Behind the ethmoidal spine in the middle line is a rounded elevation, the *olivary process*, which supports the commissure of the optic nerves. Passing outwards and forwards from the olivary process, are the *optic foramina*, which transmit the optic nerves and ophthalmic arteries. Behind the optic foramina are two sharp tubercles, the *anterior clinoid processes*, which are the inner terminations of the lesser wings. Beneath these processes, on

---

* The superior or cerebral surface of the sphenoid bone. 1. The processus olivaris. 2. The ethmoidal spine. 3. The lesser wing of the left side. 4. The cerebral surface of the greater wing of the same side. 5. The spinous process. 6. The extremity of the pterygoid process of the same side, projecting downwards from the under surface of the body of the bone. 7. The foramen opticum. 8. The anterior clinoid process. 9. The groove by the side of the sella Turcica; for lodging the internal carotid artery, cavernous sinus, and orbital nerves. 10. The sella Turcica. 11. The posterior boundary of the sella Turcica; its projecting angles are the posterior clinoid processes. 12. The basilar portion of the bone. 13. Part of the sphenoidal fissure. 14. The foramen rotundum. 15. The foramen

the sides of the olivary process, are two slight depressions for the last turn of the internal carotid arteries. Behind the olivary process is the *sella Turcica*, the deep fossa which lodges the pituitary gland and circular sinus; behind and somewhat overhanging the sella Turcica, is a broad rough plate, bounded at each angle by a tubercle, the *posterior clinoid processes;* and behind this plate an inclining surface, which is continuous with the basilar process of the occipital bone. On either side of the sella Turcica is a broad groove (*carotid*) which lodges the internal carotid artery, the cavernous sinus, and its nerves. Immediately external to this groove, at the junction of the greater wings with the body, are four foramina: the first is a broad interval, the *sphenoidal fissure,* which separates the greater and lesser wings, and transmits the third, fourth, the three branches of the ophthalmic division of the fifth and the sixth nerves, and the ophthalmic vein. Behind and beneath this fissure is the *foramen rotundum* for the superior maxillary nerve; and still farther back, in the base of the spinous process, the *foramen ovale* for the inferior maxillary nerve, arteria meningea parva, and nervus petrosus superficialis minor. Behind the foramen ovale, near the apex of the spinous process, is the foramen spinosum for the arteria meningea media.

Upon the *antero-inferior surface* is a long flattened spine, the *rostrum,* which articulates with the vomer; and on each side of the rostrum an irregular opening, leading into the sphenoidal cells: these openings are sometimes partially closed by two thin plates of bone, the *sphenoidal spongy bones.* On each side of the sphenoidal cells are the outlets of the optic foramina, sphenoidal fissures, and foramina rotunda, the lesser and greater wings; and below, the pterygoid processes. Upon the under surface of the body are two small fissures, converted into canals by the vomer, the *pterygo-palatine* canals, which transmit the pterygo-palatine arteries; and traversing the roots of the pterygoid processes at their union with the body, two *pterygoid* or *Vidian* canals, which give passage to the Vidian nerve and artery at each side. The *posterior surface* is flat and rough, and articulates with the ba-

---

ovale. 16. The foramen spinosum. 17. The angular interval which receives the apex of the petrous portion of the temporal bone. The posterior extremity of the Vidian canal terminates at this angle. 18. The spine of the spinous process; it affords attachment to the internal lateral ligament of the lower jaw. 19. The border of the greater wing and spinous process which articulates with the anterior part of the squamous portion of the temporal bone. 20. The internal border of the spinous process, which assists in the formation of the foramen lacerum basis cranii. 21. That portion of the greater ala which articulates with the anterior inferior angle of the parietal bone. 22. The portion of the greater ala which articulates with the orbital process of the frontal bone.

Fig. 16.*
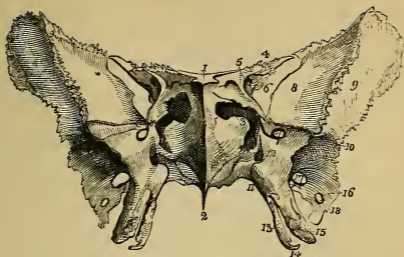

silar process of the occipital bone. In the adult this union is usually completed by bone; and the sphenoid, in conjunction with the occipital, has been described by Soemmering and Meckel as a single bone, under the name of *spheno-occipital.* This surface is continuous on each side with the spinous process, and at the angle of union is the termination of the Vidian canal.

The *lesser wings* (processes of Ingrassias) are thin and triangular, the base being attached to the upper and anterior part of the body of the sphenoid, and the apex extended outwards, and terminating in an acute point. The anterior border is irregularly serrated, the posterior being free and rounded, and received into the fissure of Sylvius of the cerebrum. The inner extremity of this border forms the anterior clinoid process, which is supported by a short pillar of bone, giving attachment to a part of the common tendon of the muscles of the orbit. The lesser wing forms the posterior part of the roof of the orbit, and its base is traversed by the optic foramen.

The *greater wings* present three surfaces; a superior or cerebral, which forms part of the middle fossa of the base of the skull, an ante-

---

* The antero-inferior view of the sphenoid bone. 1. The ethmoid spine. 2. The rostrum. 3. The sphenoidal spongy bone, partly closing the left opening of the sphenoidal cells. 4. The lesser wing. 5. The foramen opticum piercing the base of the lesser wing. 6. The sphenoidal fissure. 7. The foramen rotundum. 8. The orbital surface of the greater wing. 9. Its temporal surface. 10. The pterygoid ridge. 11. The pterygo-palatine canal. 12. The foramen of entrance to the Vidian canal. 13. The internal pterygoid plate. 14. The hamular process. 15. The external pterygoid plate. 16. The foramen spinosum. 17. The foramen ovale. 18. The extremity of the spinous process of the sphenoid.

rior surface which assists in forming the outer wall of the orbit, and an external surface, divided into two parts by the *pterygoid ridge*. The superior part of this surface enters into the formation of the temporal fossa, and the inferior portion forms part of the zygomatic fossa. The pterygoid ridge, dividing the two, gives attachment to the upper origin of the pterygoideus externus muscle.

The *spinous processes* project backwards at each side from the base of the greater wings of the sphenoid, and are received into the angular intervals between the squamous and petrous portions of the temporal bones. Piercing the base of each process is a large oval opening, the *foramen ovale ;* nearer its apex a smaller opening, the *foramen spinosum ;* and extending downwards from the apex a short spine, which gives attachment to the internal lateral ligament of the lower jaw and to the laxator tympani muscle. The external border of the spinous process is rough, to articulate with the lower border of the squamous portion of the temporal bone ; the internal forms the anterior boundary of the foramen lacerum basis cranii, and is somewhat grooved for the reception of the Eustachian tube.

The *pterygoid processes* descend perpendicularly from the base of the greater wings, and form in the articulated skull the lateral boundaries of the posterior nares. Each process consists of an external and internal plate, and an anterior surface. The external plate is broad and thin, giving attachment, by its external surface, to the external pterygoid muscle, and by its internal surface to the internal pterygoid. This plate is sometimes pierced by a foramen, which is frequently formed by a process of communication passing between it and the spinous process. The internal pterygoid plate is long and narrow, and terminated at its extremity by a curved hook, the *hamular process*, around which plays the tendon of the tensor palati muscle. At the base of the internal pterygoid plate is a small oblong depression, the *scaphoid fossa*, from which arises the circumflexus, or tensor palati muscle. The interval between the two pterygoid plates is the *pterygoid fossa ;* and the two plates are separated inferiorly by an angular notch (*palatine*), which receives the tuberosity, or *pterygoid process*, of the palate bone. The anterior surface of the pterygoid process is broad near its base, and supports Meckel's ganglion. The base of the process is pierced by the Vidian canal.

Developement.—By twelve centres ; four for the body, two for its anterior, and two for its posterior part ; four for the wings ; two for the external pterygoid plates, and two for the sphenoidal spongy bones.

Articulations.—With twelve bones ; all the bones of the head and five of the face, viz. the two malar, two palate, and the vomer.

Attachment of Muscles. — To twelve pairs ; temporal, external pterygoid, internal pterygoid, superior constrictor, tensor palati, laxator tympani, levator palpebræ, obliquus superior, superior rectus, internal rectus, inferior rectus, and external rectus.

ETHMOID BONE.—The ethmoid (ἠθμὸς, a sieve) is a square-shaped cellular bone, situated between the two orbits, at the root of the nose, and perforated upon its upper surface by a number of small openings, from which peculiarity it has received its name. It consists of a perpendicular lamella and two lateral masses.

The *perpendicular lamella* is a thin central plate, which articulates with the vomer and cartilage of the septum, and assists in forming the septum of the nose. It is surmounted superiorly by a thick and strong process, the *crista galli,* which projects into the cavity of the skull, and gives attachment to the falx cerebri. On each side of the crista galli, upon the upper surface of the bone, is a thin and grooved plate, perforated by a number of small openings, the *cribriform lamella*, which supports the bulb of the olfactory nerve, and

Fig. 17.*

gives passage to its filaments, and to the nasal branch of the ophthalmic nerve. The cribriform lamella serves to connect the lateral masses with the perpendicular plate.
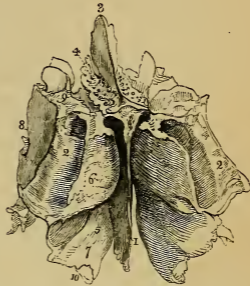

The *lateral masses* are divisible into an internal and external surface, and four borders—superior, inferior, anterior, and posterior. The *internal surface* is rough and slightly convex, and forms the external boundary of the upper part of the nasal fossæ. Towards the posterior border of this surface is a narrow horizontal fissure,—the *superior meatus* of the nose,—the upper margin of which is thin, and somewhat curled inwards; hence it is named the *superior turbinated bone.* Below the meatus is the convex surface of another thin plate, which is curled outwards, and forms the lower border of the mass, the *middle turbinated bone.* The *external surface* is quadrilateral and smooth, hence it is

---

* The ethmoid bone seen from above and behind. 1. The central lamella. 2, 2. The lateral masses. 3. The crista galli process. 4. The cribriform plate of the left side, pierced by the cribriform foramina. 5. The hollow space immediately above and to the left of this figure is the superior meatus. 6. The superior turbinated bone. 7. The inferior turbinated bone. The interval between these bones is the superior meatus. 8. The external surface of the lateral mass, or os planum. 9. The superior or frontal border of the lateral mass, grooved by the anterior and posterior ethmoidal canals. 10. Refers to the concavity of the middle turbinated bone, which is the upper boundary of the middle meatus.

named *os planum*, and enters into the formation of the inner wall of the orbit.

The *superior border* is irregular and cellular, the cells being completed by the edges of the ethmoidal fissure of the frontal bone. This border is crossed by two grooves, sometimes complete canals, opening into the orbit by the anterior and posterior ethmoidal foramina. The *inferior border* is formed internally by the lower border of the middle turbinated bone, and externally by a concave irregular fossa, the upper boundary of the middle meatus. The *anterior surface* presents a number of incomplete cells, which are closed by the superior maxillary and lachrymal bone; and the *posterior surface* is irregularly cellular, to articulate with the sphenoid and palate bones.

The lateral masses are composed of cells, which are divided by a thin partition into anterior and posterior ethmoidal cells. The anterior, the most numerous, communicate with the frontal sinuses, and open by means of the infundibulum into the middle meatus. The posterior cells, fewer in number, open into the superior meatus.

Developement.—By *three* centres; one for each lateral mass, and one for the perpendicular lamella.

Articulations.—With *thirteen* bones; two of the cranium,—the frontal and sphenoid; the rest of the face, viz. the nasal, superior maxillary, lachrymal, palate, the inferior turbinated, and the vomer.

No muscles are attached to this bone.

BONES OF THE FACE.

The face is composed of fourteen bones; viz. the

Two nasal,	Two palate,
Two superior maxillary,	Two inferior turbinated,
Two lachrymal,	Vomer,
Two malar,	Inferior maxillary.

NASAL BONES. — The nasal (fig. 18) are two small quadrangular bones, forming by their union the bridge and base of the nose. Upon the upper surface they are convex, and pierced by a foramen for a small artery; on the under surface they are somewhat concave, and marked by a groove, which lodges the nasal branch of the ophthalmic nerve. The superior border is narrow and thick, the inferior broad, thin, and irregular.

Developement.—By a *single* centre for each bone.

Articulations.—With *four* bones; frontal, ethmoid, nasal, and superior maxillary.

Attachment of Muscles. — It has in relation with it the pyramidalis nasi, and compressor nasi; but neither of these muscles is inserted into it.

SUPERIOR MAXILLARY BONES. — The superior maxillary are the largest bones of the face, with the exception of the lower jaw; they form, by their union, the whole of the upper jaw, and assist in the

construction of the nose, the orbit, the cheek, and the palate. Each bone is divisible into a body and four processes.

The *body* is triangular in form, and hollowed in its interior into a large cavity, the *antrum maxillare* (antrum of Highmore). It presents for examination three sides; an external or facial, internal or nasal, and a posterior or zygomatic, and a superior surface — the orbital. The *external*, or *facial surface*, forms the anterior part of the bone; it is irregularly concave, and presents a deep depression towards its centre, — the *canine fossa*, which gives attachment to two muscles, the *compressor nasi* and *levator anguli oris*. Immediately above this fossa is the *infra-orbital foramen*,—the termination of the

Fig. 18.*

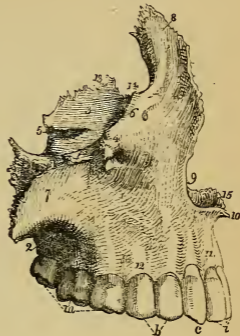

infra-orbital canal,—transmitting the superior maxillary nerve, and infra-orbital artery; and above the infra-orbital foramen, the lower margin of the orbit, continuous externally with the rough articular surface of the malar process, and internally with a thick ascending plate, the nasal process. Towards the middle line of the face this surface is bounded by the concave border of the opening of the nose, which is projected forwards at its inferior termination into a sharp process, forming, with a similar process of the opposite bone, the *nasal spine*. Beneath

---

* The superior maxillary bone of the right side, as seen from the lateral aspect. 1. The external, or facial surface; the depression in which the figure is placed is the canine fossa. 2. The posterior, or zygomatic surface. 3. The superior, or orbital surface. 4. The infra-orbital foramen; it is situated immediately below the figure. 5. The infra-orbital canal, leading to the infra-orbital foramen. 6. The inferior border of the orbit. 7. The malar process. 8. The nasal process. 9. The concavity forming the lateral boundary of the anterior nares. 10. The nasal spine. 11. The incisive, or myrtiform fossa. 12. The alveolar process. 13. The internal border of the orbital surface, which articulates with the ethmoid and palate bone. 14. The concavity which articulates with the lachrymal bone, and forms the commencement of the nasal duct. 15. The palate process. *i.* The two incisor teeth. *c.* The canine. *b.* The two bicuspidati. *m.* The three molares.

the nasal spine, and above the two superior incisor teeth, is a depressed surface, the *incisive*, or *myrtiform fossa*, which gives origin to the depressor labii superioris alæque nasi muscle. The myrtiform fossa is divided from the canine fossa by a perpendicular ridge, corresponding with the direction of the root of the canine tooth. The inferior boundary of the facial surface is the alveolar process which contains the teeth of the upper jaw, and it is separated from the zygomatic surface by a strong projecting eminence, the malar process. The *internal*, or *nasal surface*, presents a large irregular opening, leading into the antrum maxillare; this opening is nearly closed in the articulated skull by the ethmoid, palate, lachrymal, and inferior turbinated bones. The cavity of the antrum is somewhat triangular, corresponding in shape with the form of the body of the bone. Upon its internal walls are numerous grooves, lodging branches of the superior maxillary nerve, and projecting into its floor several conical processes, corresponding with the roots of the first and second molar teeth. In front of the opening of the antrum is the strong ascending plate of the nasal process, marked inferiorly by a rough horizontal ridge, which gives attachment to the inferior turbinated bone. The concave depression immediately above this ridge corresponds with the middle meatus of the nose, and that below the ridge with the inferior meatus. Between the nasal process and the opening of the antrum, is a deep groove, which is converted into a canal by the lachrymal bone, and constitutes the nasal duct. The *superior border* of the nasal surface is irregularly cellular, and articulates with the lachrymal and ethmoid bone; the *posterior border* is rough, and articulates with the palate bone; the *anterior border* is sharp, and forms the free margin of the opening of the nose; and from the *inferior border* projects inwards a strong horizontal plate, the palate process.

The *posterior surface* may be called *zygomatic*, from forming part of the zygomatic fossa; it is bounded externally by the malar process, and internally by a rough and rounded border, the *tuberosity*, which is pierced by a number of small foramina, giving passage to the posterior dental nerves and branches of the superior dental artery. The lower part of this tuberosity presents a rough oval surface, to articulate with the palate bone, and immediately above and to the inner side of this articular surface a smooth groove, which forms part of the posterior palatine canal. The *superior border* is smooth and rounded to form the lower boundary of the spheno-maxillary fissure, and is marked by a notch, the commencement of the infra-orbital canal. The *inferior* boundary is the alveolar process, containing the two last molar teeth.

The *orbital surface* is triangular and thin, and constitutes the floor of the orbit. It is bounded internally by an irregular edge, which articulates with the palate, ethmoid, and lachrymal bone; posteriorly, by the smooth border which enters into the formation of the spheno-maxillary fissure; and, anteriorly, by a convex margin, partly smooth and partly rough, the smooth portion forming part of the lower

border of the orbit, and the rough articulating with the malar bone. The middle of this surface is channelled by a deep groove and canal, the infra-orbital, which terminates at the infra-orbital foramen.

The four processes of this bone are, the nasal, malar, alveolar, and palate.

The *nasal process* ascends by the side of the nose, to which it forms the lateral boundary, and articulates with the frontal and nasal bone. By its external surface it gives attachment to the levator labii superioris alæque nasi, and to the orbicularis palpebrarum muscles; its internal surface contributes to form the inner wall of the nares, and the posterior border is thick and hollowed into a groove for the nasal duct. The margin of the nasal process, which is continuous with the lower border of the orbit, is sharp and marked by a small *tubercle,* which serves as a guide to the introduction of the knife in the operation for fistula lachrymalis.

The *malar process,* large and irregular, is situated at the angle of separation between the facial and zygomatic surfaces, and presents a large triangular surface for articulation with the malar bone.

The *alveolar process* forms the lower margin of the bone; it is spongy and cellular in texture, and excavated into deep holes for the reception of the teeth.

The *palate process* is thick and strong, and projects horizontally inwards from the inner surface of the body of the bone. Superiorly, it is concave, and forms the floor of the nares; inferiorly, it is also concave, and assists in the formation of the roof of the palate. Its internal edge is raised into a ridge, which, with a corresponding ridge in the opposite bone, forms a groove for the reception of the vomer. At the anterior extremity of its nasal surface is a foramen, which leads into a canal formed conjointly by the two superior maxillary bones,—the naso-palatine canal. The termination of this canal is situated immediately behind the incisor teeth, hence it is also named the incisive foramen.

Developement.—By six centres; one for the body, one for each of the three processes, nasal, malar, and palate; and two for the alveolar process.

Articulations. — With *nine* bones, viz.; with two of the cranium and with all the bones of the face, excepting the inferior maxillary. These are, the frontal and ethmoid, nasal, lachrymal, malar, inferior turbinated, palate, vomer, and with its fellow of the opposite side.

Attachment of Muscles.—To *nine*; orbicularis palpebrarum, obliquus inferior oculi, levator labii superioris alæque nasi, levator labii superioris proprius, levator anguli oris, compressor nasi, depressor labii superioris alæque nasi, buccinator, masseter.

LACHRYMAL BONE—(os unguis, from an imagined resemblance to a finger nail). The lachrymal (fig. 22) is a thin oval-shaped plate of bone, situated at the anterior and inner angle of the orbit. It may be

divided into an external and internal surface and borders. The *external surface* is smooth and marked by a vertical ridge,—the lachrymal crest,—into two portions, one of which is flat and enters into the formation of the orbit, hence may be called the orbital portion ; the other is concave, and lodges the lachrymal sac, hence the lachrymal portion. The *internal surface* is rough and completes the anterior ethmoid cells, and assists in forming the wall of the nasal fossæ and nasal duct.

Developement.—By a single centre.

Articulations.—With *four* bones ; two of the cranium, frontal and ethmoid ; and two of the face, superior maxillary, and inferior turbinated bone.

Attachment of Muscles.—To *one* muscle, the tensor tarsi, and to an expansion of the tendo oculi, the former arising from the orbital surface, the other being attached to the lachrymal crest.

MALAR BONE — (mala, the cheek). The malar (fig. 22) is the strong quadrangular bone which forms the prominence of the cheek. It is divisible into an external and internal surface and four processes, the frontal, orbital, maxillary, and zygomatic. The *external surface* is smooth and convex, and pierced by several small openings which give passage to filaments of the temporo-malar nerve and minute arteries. The *internal surface* is concave, partly smooth and partly rough ; smooth where it forms part of the temporal fossa, and rough where it articulates with the superior maxillary bone.

The *frontal process* ascends perpendicularly to form the outer border of the orbit, and articulates with the external angular process of the frontal bone. The *orbital process* is a thick plate, which projects inwards from the frontal process, and unites with the great ala of the sphenoid to constitute the outer wall of the orbit. It is pierced by several small foramina for the passage of temporo-malar filaments of the superior maxillary nerve. The *maxillary process* is broad, and articulates with the superior maxillary bone. The *zygomatic process,* narrower than the rest, projects backwards to unite with the zygoma of the temporal bone.

Developement.—By a single centre.

Articulations.—With *four* bones ; three of the cranium, frontal, temporal, and sphenoid ; and one of the face, the superior maxillary bone.

Attachment of Muscles.—To *six* ; orbicularis palpebrarum, levator labii superioris proprius, zygomaticus minor and major, masseter, and temporal.

PALATE BONE.—The palate bones are situated at the posterior part of the nares, where they enter into the formation of the palate, the side of the nose, and the posterior part of the floor of the orbit ; hence they might with great propriety be named the palato-naso-orbital bones. Each bone resembles in general form the letter L, and is divisible into a horizontal plate, a perpendicular plate, and a pterygoid process or tuberosity.

The *horizontal plate* is quadrilateral ; and presents two surfaces, one superior, which enters into the formation of the floor of the nares, the other inferior, forming the posterior part of the hard palate.   The *superior surface* is concave and rises towards the middle line, where it unites with its fellow of the opposite side and forms a crest, which articulates with the vomer.   The *inferior surface* is marked by a slight transverse ridge, to which is attached the tendinous expansion of the tensor palati muscle, and near to the external border are two openings, the *posterior palatine foramina*, which transmit the posterior palatine nerves and artery.

Fig. 19.*

The posterior border is concave, and presents at its extremity a sharp point, which with a corresponding point in the opposite bone constitutes the *palate spine* for the attachment of the azygos uvulæ muscle.

The *perpendicular plate* is also quadrilateral ; and presents two surfaces, one internal or nasal, forming a part of the wall of the nares ; the other external, bounding the spheno-maxillary fossa.   The *internal surface* is marked near its middle by a horizontal ridge, to which is united the inferior turbinated bone.   The slightly concave surface below this ridge enters into the formation of the inferior meatus of the nose, and that above the ridge of the middle and superior meatuses. The external surface, extremely irregular, is rough on each side for articulation with the neighbouring bones, and smooth in the middle to

---

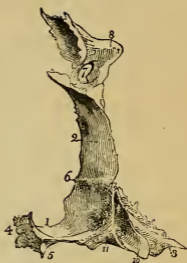

* A posterior view of the palate bone in its natural position ; it is slightly turned to one side to obtain a sight of the internal surface of the perpendicular plate (2).   1. The horizontal plate of the bone ; its upper or nasal surface.   2. The perpendicular plate, its internal or nasal surface.   3. 10, 11. The pterygoid process or tuberosity.   4. The broad internal border of the horizontal plate, which articulates with the similar border of the opposite bone.   5. The pointed process, which with a similar process of the opposite bone forms the palate spine.   6. The horizontal ridge which gives attachment to the inferior turbinated bone ; the concavity below this ridge enters into the formation of the inferior meatus, and the concavity (2) above the ridge into that of the middle and superior meatus.   7. The spheno-palatine foramen. 8. The orbital portion.   10. The middle facet of the tuberosity, which enters into the formation of the pterygoid fossa.   The facets 11 and 3 articulate with the two pterygoid plates,—11 with the internal, and 3 with the external.

form the inner boundary of the spheno-maxillary fossa. This smooth surface terminates inferiorly in a deep groove, which being completed by the tuberosity of the superior maxillary bone forms the *posterior palatine canal.*

Near the upper part of the perpen-
dicular plate is a large opening, the
spheno-palatine foramen, which trans-
mits the spheno-palatine nerves and
artery, and serves to divide the upper
extremity of the bone into two por-
tions, an anterior or orbital, and a
posterior or sphenoidal portion. The
orbital portion presents five surfaces;
three articular, and two free; the three
articular are the anterior, which looks
forwards and articulates with the su-
perior maxillary bone, internal with the
ethmoid, and posterior with the sphe-
noid. The free surfaces are the su-
perior or orbital, which forms the pos-
terior part of the floor of the orbit, and
the external, which looks into the spheno-maxillary fossa.

Fig. 20.*

The *pterygoid process* or *tuberosity* of the palate bone is the thick and rough process which stands backwards from the angle of union between the horizontal and perpendicular portions of the bone. It is received into the angular fissure, which exists between the two plates of the pterygoid process at their inferior extremity, and presents three sur-
faces: one concave and smooth, which forms part of the pterygoid fossa; and one at each side to articulate with the pterygoid plates. The ante-
rior face of this process articulates with the superior maxillary bone.

Developement.—By a single centre.

Articulations.—With *six* bones; two of the cranium, the sphenoid and ethmoid; and four of the face, the superior maxillary, inferior tur-
binated bone, vomer, and with the palate bone of the opposite side.

---

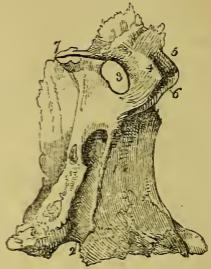

* The perpendicular plate of the palate bone seen upon its external or spheno-maxillary surface. 1. The rough surface of this plate, which articulates with the superior maxillary bone. 2. The posterior palatine canal, completed by the tuberosity of the superior maxillary bone. The rough surface to the left of the canal (2), articulates with the internal pterygoid plate. 3. The spheno-palatine foramen. 4, 5, 6. The orbital portion of the perpendicular plate. 4. The spheno-
maxillary facet of this portion; 5, its orbital facet; 6, its maxillary facet, to articulate with the superior maxillary bone. 7. The sphe-
noidal portion of the perpendicular plate. 8. The pterygoid process or tuberosity of the bone.

Attachment of Muscles.—To *four;* the tensor palati, azygos uvulæ, internal, and external pterygoid.

INFERIOR TURBINATED BONE.—The inferior turbinated or spongy bone is a thin layer of loose and spongy bone, slightly curled upon itself, and projecting inwards from the inner wall of the nares.   It is developed from a single centre, and gives attachment to no muscles.

Articulations.—With *four* bones ; the ethmoid, superior maxillary, lachrymal, and palate.

VOMER.—The vomer is a thin and quadrilateral plate, forming a part of the septum of the nares. *Superiorly,* it is broad and expanded, and forms a sheath for the rostrum of the sphenoid ; *inferiorly,* it is thin, and received into a groove, formed by the articulation between the palate processes of the superior maxillary and palate bone of opposite sides.   The *posterior border* is free, and divides the posterior nares ; the *anterior* is rough, and often slit into two layers, to receive the sharp edge of the perpendicular lamella of the ethmoid bone, and of the cartilage of the septum.

The vomer frequently presents a convexity to one or the other side ; it is developed by a single centre, and has no muscles attached to it.

Articulations.—With *four* bones ; the sphenoid, ethmoid, superior maxillary, and palate bone, and with the cartilage of the septum.

INFERIOR MAXILLARY BONE.—The *lower* jaw is the arch of bone which contains the inferior teeth ; it is divisible into a horizontal portion or body, and perpendicular portion, the ramus.

Upon the *external surface* of the *body* of the bone, at the middle line, and extending from between the two first incisor teeth to the chin, is a slight ridge, called the *symphysis.*   Immediately external to this ridge is a depression which gives origin to the depressor labii inferioris muscle ; and corresponding with the root of the lateral incisor tooth, another depression, the *incisive fossa,* for the levator labii inferioris.   Further outwards is an oblique opening, the *mental foramen,* for the exit of the inferior dental nerve and artery, and below this foramen, an oblique ridge which gives attachment to the depressor anguli oris, and platysma myoides.   Near the posterior part of this surface is a rough impression made by the masseter muscle ; and immediately in front of this impression, a groove may occasionally be seen for the facial artery.   The projecting tuberosity at the posterior extremity of the lower jaw, at the point where the body and ramus meet, is the *angle.*

Upon the *internal surface* of the *body* of the bone at the symphysis, are two small pointed tubercles ; immediately beneath these, two other tubercles less marked and pointed, beneath them a ridge, and beneath the ridge a rough depression of some size.   These four points give attachment from above downwards to the genio-hyo-glossi, genio-hyoidei, part of the mylo-hyoidei and digastric muscles.   Running outwards into the body of the bone from the above ridge, is a prominent line, the *mylo-hyoidean ridge,* which gives attachment to the mylo-hyoideus

muscle, and by its ex-
tremity to the pterygo-
maxillary ligament and
superior constrictor.   Im-
mediately above the ridge,
and by the side of the
symphysis, is a smooth
concave surface, which cor-
responds with the sub-
lingual gland ; and below
the ridge, and more ex-
ternally, a deeper fossa for
the submaxillary gland.

*Fig. 21.**

The *ramus* is a strong
square-shaped process, dif-
fering in direction at va-
rious periods of life ; thus, in the fœtus and infant it is almost parallel
with the body ; in youth it is oblique, and gradually increases in the
vertical direction until manhood ; in old age, after the loss of the teeth,
it again declines and assumes the oblique direction.   Upon its external
surface it is rough, for the attachment of the masseter muscle ;
and at the junction of its posterior border with the body of the bone,
is a rough tuberosity, the *angle* of the lower jaw, which gives attach-
ment by its inner margin to the stylo-maxillary ligament.

The upper extremity of the ramus presents two processes, separated
by a concave sweep, the *sigmoid notch*.   The anterior is the *coronoid
process;* it is sharp and pointed, and gives attachment by its inner sur-
face to the temporal muscle.   The anterior border of the coronoid pro-
cess is grooved at its lower part for the buccinator muscle.   The
posterior process is the *condyle* of the lower jaw, which is flattened
from before backwards, and smooth upon its upper surface, to articu-
late with the inter-articular fibro-cartilage.   The constriction around
the base of the condyle is its *neck*, into which is inserted the external
pterygoid muscle.   The sigmoid notch is crossed by the masseteric
artery and nerve.

The *internal surface* of the ramus is marked near its centre by a
large oblique foramen, the *inferior dental*, for the inferior dental artery

---

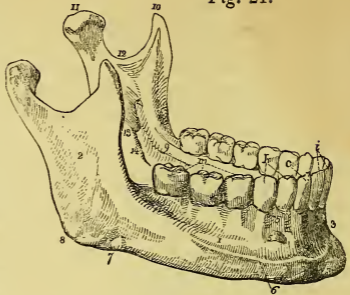

* The lower jaw. 1. The body. 2. The ramus. 3. The sym-
physis. 4. The fossa for the depressor labii inferioris muscle. 5. The
mental foramen. 6. The external oblique ridge. 7. The groove for
the facial artery. 8. The angle. 9. The extremity of the mylo-
hyoidean ridge. 10. The coronoid process. 11. The condyle. 12.
The sigmoid notch. 13. The inferior dental foramen. 14. The mylo-
hyoidean groove. 15. The alveolar process. *i*. The middle and
lateral incisor tooth of one side. *c*. The canine tooth. *b*. The two
bicuspides. *m*. The three molares.

and nerve.   Around this opening is a rough margin, to which is attached the internal lateral ligament, and passing downwards from the opening a narrow groove which lodges the mylo-hyoidean nerve.   To the rough surface above, and in front of the inferior dental foramen, is attached the temporal muscle, and to that below it the internal pterygoid. The internal surface of the neck of the condyle gives attachment to the external pterygoid muscle, and the angle to the stylo-maxillary ligament.

Developement.—By *two* centres ; one for each lateral half, the two sides meeting at the symphysis, where they become united.

Articulations.—With the glenoid fossæ of the two temporal bones, through the medium of a fibro-cartilage.

Attachment of Muscles.—To *fourteen* pairs ; by the external surface commencing at the symphysis, and proceeding outwards,—levator labii inferioris, depressor labii inferioris, depressor anguli oris, platysma myoides, buccinator and masseter ; by the internal surface also commencing at the symphysis, the genio-hyo-glossus, genio-hyoideus, mylo-hyoideus, digastric, superior constrictor, temporal, external pterygoid, and internal pterygoid.

Table of the points of developement, articulations, and attachment of muscles, of the bones of the head.

	Developement.	Articulations.	Attachment of muscles.
Occipital	4	6	13 pairs.
Parietal	1	5	1 muscle.
Frontal	2	12	4 pairs.
Temporal	5	5	14 muscles.
Sphenoid	12	12	12 pairs.
Ethmoid	3	13	
Nasal	1	4	
Superior maxillary	6	9	9 muscles.
Lachrymal	1	4	1 ib.
Malar	1	4	6 ib.
Palate	1	6	4 ib.
Inferior turbinated	1	4	
Vomer	1	4	
Lower jaw	2	2	14 pairs.

SUTURES.

The bones of the cranium and face are connected with each other by means of sutures (sutura, a seam), of which there are four principal varieties,—serrated, squamous, harmonia, and schindylesis.

The *serrated suture* is formed by the union of two borders possessing serrated edges, as in the coronal, sagittal, and lambdoid sutures.   In these sutures the serrations are formed almost wholly by the external table, the edges of the internal table lying merely in apposition.

The *squamous suture* (squama, a scale) is formed by the apposition of the bevelled edge of one bone to that of another, as in the articula-

tion between the temporal and lower border of the parietal. In this suture the approximated surfaces are roughened, so as to adhere mechanically with each other.

The *harmonia suture* (ἄρω, to adapt) is the simple apposition of contiguous surfaces, the surfaces being more or less rough and retentive. This suture is seen in the connection between the superior maxillary bones, or of the palate processes of the palate bones with each other.

The *schindylesis suture* (σχινδύλησις, a fissure) is the reception of one bone into a sheath or fissure of another, as occurs in the articulation of the sphenoid with the vomer, or of the latter with the perpendicular lamella of the ethmoid, and with the palate processes of the superior maxillary and palate bones.

The serrated suture is formed by the interlocking of the radiating fibres along the edges of the flat bones of the cranium during growth. When this process is retarded in the infant by over distention of the head, as in hydrocephalus, and sometimes without any such apparent cause, distinct ossific centres are developed in the interval between the edges; and, being surrounded by the suture, form independent pieces, which are called *ossa triquetra*, or ossa Wormiana. In the lambdoid suture there is generally one or more of these bones; and, in a beautiful adult hydrocephalic skeleton in the possession of Mr. Liston, there are upwards of one hundred.

The *coronal suture* (fig. 22) extends transversely across the vertex of the skull, from the upper part of the greater wing of the sphenoid to the same point on the opposite side: it connects the frontal with the parietal bones. In the formation of this suture the edges of the articulating bones are bevelled, so that the parietal rest upon the frontal at each side, and in the middle the frontal rests upon the parietal, so as to afford each other mutual support in the consolidation of the skull.

The *sagittal suture* (fig. 22) extends longitudinally backwards along the vertex of the skull, from the middle of the coronal to the apex of the lambdoid suture. It is very much serrated, and serves to unite the two parietal bones. Sometimes this suture is continued through the middle of the frontal bone to the root of the nose, under the name of the frontal suture.

The *lambdoid suture* is named from some resemblance to the Greek letter Λ, consisting of two branches, which diverge at an acute angle from the extremity of the sagittal. This suture connects the occipital with the parietal bones. At the posterior and inferior angle of the parietal bone, the lambdoid suture is continued onwards in a curved direction into the base of the skull, and serves to unite the occipital bone with the mastoid portion of the temporal, under the name of the *additamentum suturæ lambdoidalis*. It is in the lambdoid suture that the ossa triquetra occur most frequently.

The *squamous suture* (fig. 22) unites the squamous portion of the temporal bone with the greater ala of the sphenoid and with the parietal, overlapping its lower border. That portion of the suture

which is continued backwards from the squamous portion of the bone to the lambdoid suture, and connects the mastoid portion with the posterior inferior angle of the parietal, is the *additamentum suturæ squamosæ.*

Across the upper part of the face is an irregular suture, the *transverse,* which connects the frontal bone with the nasal, superior maxillary, lachrymal, ethmoid, sphenoid, and malar bones. The other sutures are too unimportant to deserve particular names or description.

REGIONS OF THE SKULL.

The skull, considered as a whole, is divisible into four regions,—a superior region, or vertex; a lateral region; an inferior region, or base; and an anterior region, the face.

The *superior region,* or vertex of the skull, is bounded anteriorly by the frontal eminences; on each side by the temporal ridges and parietal eminences; and behind by the superior curved line of the occipital bone and occipital protuberance. It is crossed transversely by the coronal suture, and marked from before backwards by the sagittal, which terminates posteriorly in the lambdoid suture. Near the posterior extremity, and on each side of the sagittal suture, is the parietal foramen. Upon the *inner,* or *cerebral surface* of this region, is a shallow groove, extending along the middle line from before backwards for the superior longitudinal sinus; on either side of this groove are several small fossæ for the Pacchionian bodies, and still further outwards numerous ramified markings for lodging the branches of the arteria meningea media.

The *lateral region* of the skull is divisible into three portions; temporal, mastoid, and zygomatic.

The *temporal portion,* or *temporal fossa,* is bounded above and behind by the temporal ridge, in front by the external angular process of the frontal bone and by the malar bone, and below by the zygoma. It is formed by part of the frontal, great wing of the sphenoid, parietal, squamous portion of the temporal and malar bones, and lodges the temporal muscle.

The *mastoid portion* is rough, for the attachment of muscles. Upon its posterior part is the mastoid foramen, and below, the mastoid process. In front of the mastoid process is the external auditory foramen, surrounded by the external auditory process; and in front of this foramen the glenoid cavity, bounded above by the middle root of the zygoma, and in front by its tubercle.

The *zygomatic portion,* or *fossa,* is the irregular cavity below the zygoma, bounded in front by the superior maxillary bone, internally by the external pterygoid plate, above by part of the great wing of the sphenoid and squamous portion of the temporal bone, and by the temporal fossa, and externally by the zygomatic arch and ramus of the lower jaw. It contains the external pterygoid, with part of the temporal and internal pterygoid muscles; the internal maxillary artery

and the inferior maxillary nerve with their branches.   At the bottom of the zygomatic fossa are two fissures, the spheno-maxillary and the pterygo-maxillary.

Fig. 22.*
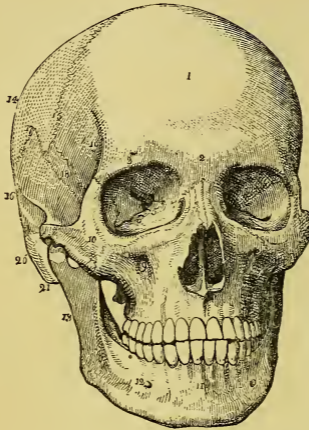

The *spheno-maxillary fissure* is horizontal in direction, opens into the orbit, and is situated between the great ala of the sphenoid and the superior maxillary bone.

The *pterygo-maxillary fissure* is vertical, and descends at right angles from the extremity of the preceding.   It is situated between the pterygoid process and the tuberosity of the superior maxillary

* A front view of the skull.   1. The frontal portion of the frontal bone.   The 2. immediately over the root of the nose, refers to the nasal tuberosity ; the 3. over the orbit to the supra-orbitar ridge. 4. The optic foramen.   5. The sphenoidal fissure.   6. The spheno-maxillary fissure.   7. The lachrymal fossa in the lachrymal bone, the commencement of the nasal duct.   The figures 4, 5, 6, 7, are within the orbit.   8. The opening of the anterior nares, divided into two parts by the vomer.   9. The infra-orbital foramen.   10. The malar bone.   11. The symphysis of the lower jaw.   12. The mental foramen. 13. The ramus of the lower jaw.   14. The parietal bone.   15. The coronal suture.   16. The temporal bone.   17. The squamous suture. 18. The upper part of the great ala of the sphenoid bone.   19. The commencement of the temporal ridge.   20. The zygoma of the temporal bone, assisting to form the zygomatic arch.   21. The mastoid process.

bone, and transmits the internal maxillary artery. At the angle of junction of these two fissures is a small cavity, the *spheno-maxillary fossa*, bounded by the sphenoid, palate, and superior maxillary bones, in which are seen the openings of five foramina, the foramen rotundum,

Fig. 23.*
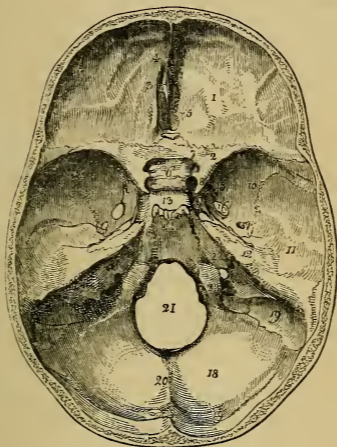

* The cerebral surface of the base of the skull.   1. One side of the anterior fossa ; the number is placed on the roof of the orbit, formed by the orbital plate of the frontal bone.   2. The lesser wing of the sphenoid.   3. The crista galli.   4. The foramen cæcum.   5. The cribriform lamella of the ethmoid.   6. The processus olivaris.   7. The foramen opticum.   8. The anterior clinoid process.   9. The carotid groove upon the side of the sella Turcica, for the internal carotid artery and cavernous sinus.   10, 11, 12. The middle fossa of the base of the skull.   10. Marks the great ala of the sphenoid.   11. The squamous portion of the temporal bone.   12. The petrous portion of temporal.   13. The sella Turcica.   14. The basilar portion of the sphenoid bone surmounted by the posterior clinoid processes.   15. The foramen rotundum.   16. The foramen ovale.   17. The foramen spinosum ; the small irregular opening between 17 and 12 is the hiatus Fallopii.   18. The posterior fossa of the base of the skull.   19, 19. The groove for the lateral sinus.   20. The ridge upon the occipital bone, giving attachment to the falx cerebelli.   21. The foramen magnum.   22. The meatus auditorius internus.   23. The jugular foramen.

spheno-palatine, pterygo-palatine, posterior palatine, and Vidian. It lodges Meckel's ganglion and the termination of the internal maxillary artery.

The *base of the skull* presents an internal or cerebral, and an external or basilar surface.

The *cerebral surface* is divisible into three parts, which are named the anterior, middle, and posterior fossæ of the base of the cranium. The *anterior fossa* is somewhat convex on each side, where it corresponds with the roofs of the orbits ; and concave in the middle, where it corresponds with the ethmoid bone and the anterior part of the body and lesser wings of the sphenoid which constitute its posterior boundary. It supports the anterior lobes of the cerebrum. In the middle line of this fossa, at its anterior part, is the *crista galli*, immediately in front of this process, the *foramen cæcum* ; and on each side the *cribriform plate*, with its *foramina*, for the transmission of the filaments of the olfactory and nasal branch of the ophthalmic nerve. Farther back in the middle line is the processus olivaris, and to the sides of this process the optic foramina, anterior clinoid processes, and grooves for the internal carotid arteries.

The *middle fossa* of the base, deeper than the preceding, is bounded in front by the lesser wing of the sphenoid ; behind, by the petrous portion of the temporal bone ; and is divided into two lateral parts by the sella Turcica. It is formed by the posterior part of the body, great ala, and spinous process of the sphenoid, and by the petrous and squamous portions of the temporal bone. In the centre of this fossa is the *sella Turcica* which lodges the pituitary gland, bounded in front and behind by the *anterior* and *posterior clinoid processes*. On each side of the sella Turcica is the *carotid groove* for the internal carotid artery, the cavernous sinus, and the orbital nerves, and a little farther outwards the following foramina from before backwards, *sphenoidal fissure* (foramen lacerum anterius) for the transmission of the third, fourth, three branches of the ophthalmic division of the fifth, and the sixth nerve, and ophthalmic vein ; *foramen rotundum*, for the superior maxillary nerve ; *foramen ovale*, for the inferior maxillary nerve, arteria meningea parva, and nervus petrosus superficialis minor ;—*foramen spinosum*, for the arteria meningea media ; *foramen lacerum basis cranii*, which gives passage to the internal carotid artery, carotid plexus, and petrosal branch of the Vidian nerve. On the anterior surface of the petrous portion of the temporal bone is a groove, leading to a fissured opening, the *hiatus Fallopii*, for the petrosal branch of the Vidian nerve ; and immediately beneath this a smaller foramen, for the nervus petrosus superficialis minor. Towards the apex of this portion of bone is the notch for the fifth nerve, and below it a slight depression for the Casserian ganglion. Farther outwards is the eminence which marks the position of the perpendicular semi-circular canal. Proceeding from the foramen spinosum are two grooves which mark the course of the trunks of the arteria meningea media. The whole fossa lodges the middle lobes of the cerebrum.

The *posterior fossa*, larger than the other two, is formed by the occipital bone, by the petrous and mastoid portion of the temporal, and by a small part of the sphenoid and parietal. It is bounded in front by the upper border of the petrous portion, and by the posterior clinoid processes, and along its posterior circumference by the groove for the lateral sinuses, and gives support to the pons *Varolii*, medulla oblongata, and cerebellum. In the centre of this fossa is the *foramen magnum* bounded on each side by a rough tubercle, which gives attachment to the alar ligament, and by the anterior condyloid foramen. In front of the foramen magnum is the concave surface which supports the medulla oblongata and pons Varolii, and on each side the following foramina from before backwards. The *internal auditory foramen*, for the auditory and facial nerves and auditory artery; behind this a small foramen leading into the *aquæductus vestibuli*; and below it, partly concealed by the edge of the petrous bone, the *aquæductus cochleæ*; next, a long fissure, the *foramen lacerum posterius*, or jugular foramen, giving passage to the commencement of the internal jugular vein and the eighth pair of nerves. Converging towards this foramen from behind is the deep groove for the lateral sinus, and from the front the groove for the inferior petrosal sinus.

Behind the foramen magnum is a longitudinal ridge, which gives attachment to the falx cerebelli, and divides the two inferior fossæ of the occipital bone; and above the ridge is the elevation corresponding with the tubercle of the occipital bone and the transverse groove lodging the lateral sinus.

The *external surface* of the base of the skull is extremely irregular. From before backwards it is formed by the palate processes of the superior maxillary and palate bones, vomer, pterygoid, spinous processes, and part of the body of the sphenoid, under surface of the squamous portions, and mastoid portions of the temporal, and by the occipital bone. The palate processes of the superior maxillary and palate bones constitute the hard palate, which is raised above the level of the rest of the base, and is surrounded by the alveolar processes containing the teeth of the upper jaw. At the anterior extremity of the hard palate, and directly behind the front incisor teeth, is the *incisive foramen*, the termination of the naso-palatine canal which contains the naso-palatine ganglion, and transmits the anterior palatine nerves. At the posterior angles of the palate are the *posterior palatine foramina*, for the posterior palatine nerves and arteries. Passing inwards from these foramina are the *transverse ridges* to which are attached the expansions of the tensor palati muscles, and at the middle line of the posterior border the *palate spine* which gives origin to the azygos uvulæ. The hard palate is marked by a crucial suture, which distinguishes the four processes of which it is composed. Behind, and above the hard palate, are the *posterior nares*, separated by the vomer, and bounded on each side by the pterygoid processes. At the base of the vomer, and partly formed by its expansion, are the

pterygo-palatine canals. The internal pterygoid plate is long and narrow, terminated at its apex by the hamular process, and at its base by the scaphoid fossa. The external plate is broad, and the space between the two is the pterygoid fossa, which contains part of the internal

Fig. 24.*

---
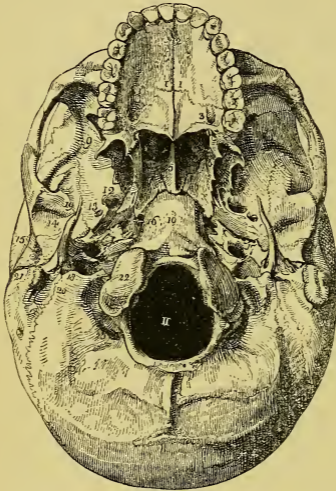

* The external or basilar surface of the base of the skull. 1, 1. The hard palate. The figures are placed upon the palate processes of the superior maxillary bones. 2. The incisive, or anterior palatine foramen. 3. The palate process of the palate bone. The large opening near the figure is the posterior palatine foramen. 4. The palate spine. 5. The vomer, dividing the openings of the posterior nares. 6. The internal pterygoid plate. 7. The scaphoid fossa. 8. The external pterygoid plate. The interval between 6 and 8 is the pterygoid fossa. 9. The zygomatic fossa. 10. The basilar process of the occipital bone. 11. The foramen magnum. 12. The foramen ovale. 13. The foramen spinosum. 14. The glenoid fossa. 15. The meatus auditorius externus. 16. The foramen lacerum basis cranii. 17. The carotid foramen of the left side. 18. The foramen lacerum posterius, or jugular foramen. 19. The styloid process. 20. The stylo-mastoid foramen. 21. The mastoid process. 22. One of the condyles of the occipital bone.

pterygoid muscle and the tensor palati. Externally to the external pterygoid plate is the zygomatic fossa. Behind the nasal fossæ, in the middle line, is the under surface of the body of the sphenoid, and the basilar process of the occipital bone, and still further back, the foramen magnum. At the base of the external pterygoid plate, on each side, is the *foramen ovale*, and behind this the *foramen spinosum*, with the prominent spine which gives attachment to the internal lateral ligament of the lower jaw and the laxator tympani muscle. Running outwards from the apex of the spinous process of the sphenoid bone, is the fissura Glaseri, which crosses the glenoid fossa transversely, and divides it into an anterior smooth surface, bounded by the eminentia articularis, for the condyle of the lower jaw, and a posterior rough surface for a part of the parotid gland. Behind the foramen ovale and spinosum, is the irregular fissure between the spinous process of the sphenoid bone and the petrous portion of the temporal, the foramen lacerum basis cranii, which lodges the internal carotid artery and Eustachian tube, and in which the carotid branch of the Vidian nerve joins the carotid plexus. Following the direction of this fissure outwards is the foramen for the Eustachian tube, and that for the tensor tympani muscle, separated from each other by the processus cochleariformis. Behind the fissure is the pointed process of the petrous bone which gives origin to the levator palati muscle, and, externally to this process, the carotid foramen for the transmission of the internal carotid artery and the ascending branch of the superior cervical ganglion of the sympathetic ; and behind the carotid foramen, the foramen lacerum posterius and jugular fossa. Externally, and somewhat in front, is the styloid process, and at its base the vaginal process. At the root of the styloid process is the stylo-mastoid fo-ramen, for the facial nerve and stylo-mastoid artery, and further out-wards the mastoid process. Upon the inner side of the root of the mastoid process is the digastric fossa ; and a little farther internally, the occipital groove. On either side of the foramen magnum, and near to its anterior circumference, are the condyles of the occipital bone. In front of each condyle, and piercing its base, is the anterior condyloid foramen, and directly behind the condyle the irregular fossa in which the posterior condyloid foramen is situated. Behind the foramen magnum are the two curved lines of the occipital bone, the spine, and protuberance, with the rough surfaces for the attachment of muscles.

The *Face* is somewhat oval in contour, irregular in surface, and excavated for the reception of two principal organs of sense,—the eye and the nose. It is formed by part of the frontal bone and by the bones of the face. Superiorly it is bounded by the frontal eminences; beneath these are the superciliary ridges, converging towards the nasal tuberosity ; beneath the superciliary ridges are the supra-orbital ridges, terminating externally in the external border of the orbit, and inter-nally in the internal border, and presenting towards their inner third the supra-orbital notch, for the supra-orbital nerve and artery. Be-

E

neath the supra-orbital ridges are the openings of the orbits. Between
the orbits is the arch of the nose, overhanging the anterior nares; and
on each side of this opening the canine fossa of the superior maxillary
bone and the infra-orbital foramen, and still farther outwards the pro-
minence of the malar bone; at the lower margin of the anterior nares
is the nasal spine, and beneath this the anterior alveolar arch contain-
ing the teeth of the upper jaw. Forming the lower boundary of the
face is the lower jaw, containing in its alveolar process the lower
teeth, and projecting inferiorly to form the chin; on either side of the
chin is the mental foramen. If a perpendicular line be drawn from
the inner third of the supra-orbital ridge to the inner third of the
body of the lower jaw, it will be found to intersect three openings;—
the supra-orbital, infra-orbital, and mental, each giving passage to the
facial branches of the fifth nerve.

ORBITS.

The *orbits* are two quadrilateral hollow cones, situated in the upper
part of the face, and intended for the reception of the eye-balls, with
their muscles, vessels, and nerves, and the lachrymal glands. The cen-
tral axis of each orbit is directed outwards, so that the axes of the two
continued into the skull through the optic foramina, would intersect
over the middle of the sella Turcica. The *superior boundary* of the
orbit is formed by the orbital plate of the frontal bone, and by part of
the lesser wing of the sphenoid; the *inferior*, by part of the malar
bone and by the orbital processes of the superior maxillary and palate
bone; the *internal* by the lachrymal and os planum of the ethmoid ;
and the *external*, by the orbital process of the malar bone and the
great ala of the sphenoid ; these may be expressed more clearly in a
tabular form :—

	Frontal.	
	Sphenoid (lesser wing).	
Malar.		Lachrymal.
Sphenoid (greater wing).	Orbit.	Ethmoid (os planum).
	Malar.	
	Superior maxillary.	
	Palate.	

There are *nine* openings communicating with the orbit:—the *optic*,
for the admission of the optic nerve and ophthalmic artery; the *sphe-
noidal fissure*, for the transmission of the third, fourth, the three
branches of the ophthalmic division of the fifth and the sixth nerve,
and the ophthalmic vein ; the *spheno-maxillary fissure*, for the passage
of the superior maxillary nerve and artery to the opening of entrance

of the *infra-orbital canal; temporo-malar foramina* — two or three small openings in the orbital process of the malar bone, for the passage of filaments of the orbital branch of the superior maxillary nerve; *anterior* and *posterior ethmoidal foramina* in the suture between the os planum and frontal bone, the former transmitting the nasal nerve and anterior ethmoidal artery, and the latter the posterior ethmoidal artery and vein; the opening of the *nasal duct;* and the *supra-orbital notch* or foramen, for the supra-orbital nerve and artery.

NASAL FOSSÆ.

The nasal fossæ are two irregular cavities, situated in the middle of the face, and extending from before backwards. They are bounded *above* by the nasal bones, ethmoid, and sphenoid; *below* by the palate processes of the superior maxillary and palate bones; *externally* by the superior maxillary, lachrymal, inferior turbinated, ethmoid, palate, and internal pterygoid plate of the sphenoid; and the two fossæ are separated by the vomer and perpendicular lamella of the ethmoid. These may be more clearly expressed in a tabular form:—

Nasal bones.
Ethmoid.
Sphenoid.

Internal pterygoid plate. Palate. Inferior turbinated. Lachrymal. Superior maxillary.	Nasal fossa.	Vomer and ethmoidal plate.	Nasal fossa.	Superior maxillary. Lachrymal. Inferior turbinated. Palate. Internal pterygoid plate.
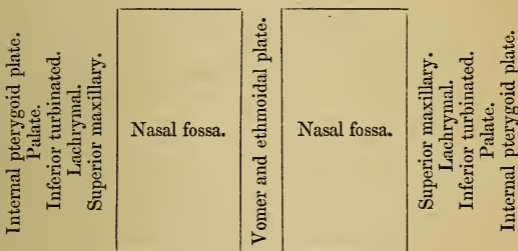

Palate processes of superior maxillary.
Palate processes of palate bone.

Each nasal fossa is divided into three irregular longitudinal passages, or *meatuses,* by three processes of bone, which project from its outer wall,—the superior, middle, and inferior turbinated bones; the superior and middle turbinated bones being processes of the ethmoid, and the inferior a distinct bone of the face. The *superior meatus* occupies the superior and posterior part of each fossa; it is situated between the superior and middle turbinated bones, and has opening into it three foramina, viz. the opening of the posterior ethmoid cells, the opening of the sphenoid cells, and the spheno-palatine foramen. The *middle meatus* is the space between the middle and inferior turbinated bones;

it also presents three foramina, the opening of the frontal sinuses, of the anterior ethmoid cells, and of the antrum. The largest of the three passages is the *inferior meatus*, which is the space between the inferior turbinated bone and the floor of the fossa; in it there are two foramina, the termination of the nasal duct, and the opening of the naso-palatine canal. The nasal fossæ commence upon the face by a large irregular opening,—the anterior nares,—and terminate posteriorly in the two posterior nares.

TEETH.

Man is provided with two successions of teeth; the first are the teeth of childhood, which are called temporary or deciduous; the second continue until old age, and are named permanent.

The *permanent teeth* are thirty-two in number, sixteen in each jaw; they are divisible into four classes,—*incisors*, of which there are four in each jaw; *canine*, two above and two below; *bicuspid*, four above and four below; and *molars*, six above and six below.

The *temporary teeth* are twenty in number; eight incisors, four canine, and eight molars. The temporary molars have four tubercles, and are succeeded by the permanent bicuspides, which have only two tubercles.

Each tooth is divisible into a *crown*, which is the part apparent above the gum; of a constricted portion around the base of the crown, the *neck;* and of a *root* or *fang*, which is contained within the alveolus. The root is invested by periosteum, which lines the alveolus, and is then reflected upon the root of the tooth as far as its neck.

The *incisor teeth* (cutting teeth) are named from presenting a sharp and cutting edge, formed at the expense of the posterior surface. The crown is flattened from before backwards, being somewhat convex in front and concave behind; the neck is considerably constricted, and the root compressed from side to side; at its apex is a small opening for the passage of the nerve and artery of the tooth.

The *canine teeth* (cuspidati) follow the incisors in order from before backwards; two are situated in the upper jaw, one on each side, and two in the lower. The crown is larger than that of the incisors, convex before, and concave behind, and tapering to a blunted point. The root is longer than that of all the other teeth, compressed at each side, and marked by a slight groove.

The *bicuspid teeth* (small molars), two on each side in each jaw, follow the canine, and are intermediate in size between them and the molars. The crown is compressed from before backwards, and surmounted by two tubercles, one internal, the other external; the neck is oval; the root compressed, and marked on each side by a deep groove, and bifid near its apex. The teeth of the upper jaw have a greater tendency to the division of their roots than the lower, and the posterior than the anterior pair.

The *molar teeth* (grinders), three on each side in each jaw, are the largest of the permanent set. The crown is quadrilateral, and sur-

mounted with four tubercles, the neck large and round, and the root divided into several fangs. In the upper jaw the first and second molar teeth have three roots, sometimes four, which are more or less widely separated from each other, two of the roots being external, the other internal. In the lower there are but two roots, which are anterior and posterior; they are flattened from behind forwards, and grooved so as to mark a tendency to division. The third molars, or dentes sapientiæ, are smaller than the other two; they present three tubercles on the surface of the crown; and the root is single and grooved, or partially divided.

*Structure.**—The base of the crown of each tooth is hollowed into a small cavity, which is continuous with a canal passing through the middle of each fang. The cavity and canal, or canals, constitute the cavitas pulpæ, and contain a soft and secreting vascular organ,—the *pulp*,—which receives its supply of vessels and nerves through the small opening at the apex of each root.

The tooth is composed of three distinct structures; the ivory or tooth-bone, enamel, and a cortical substance or cementum. The *ivory* consists of microscopic undulating and branching tubuli, which open by their larger extremities upon the walls of the cavitas pulpæ and radiate towards the surface of the ivory, where they terminate in ramifications of infinite minuteness. These tubuli have distinct walls, are separated from each other by intervals equal in breadth to the diameter of two or three of the tubes, and composed of dense dental substance, and they contain within their cylinders a calcareous substance disposed in irregular masses. As the growth of the tooth takes place from the surface towards the centre, the most minute ramifications are first formed, and the trunks of the tubuli are the last deposited.

The *enamel* forms a crust over the whole exposed surface of the crown of the tooth to the commencement of its root; it is thickest over the upper part of the crown, and becomes gradually thinner as it approaches the neck. It is composed of minute hexagonal crystalline fibres, applied by one extremity at a right angle against the surface of the ivory, and forming by the other the free surface of the crown. The enamel is separated from the ivory by a thin layer of membrane, continuous with a thin organic sheath which encloses each enamel fibre, and marks it by means of transverse lines into irregular divisions. Mr. Nasmyth is of opinion, that the enamel is invested by a thin layer of membrane, which is continued over the root, and is reflected through the opening in the apex of the fang into the

---

* The structure of the tooth was discovered by Purkinje and Retzius, and has been farther prosecuted in this country by Mr. Nasmyth, to whose beautiful work, " Researches on the Developement, Structure, and Diseases of the Teeth," I must refer those who may feel interested in this important subject.

cavitas pulpæ, which it lines throughout. This membrane is considered by Mr. Nasmyth to be the "*persistent dental capsule.*"

The *cortical substance,* or cementum, forms a thin coating over the root of the tooth, from the termination of the enamel to the opening in the apex of the fang. In structure it consists of true bone, characterised by the existence of numerous calcigerous cells and tubuli. The terminal ramifications of the tubuli of the ivory have been traced into this layer by Mr. Tomes of King's College. The cementum increases in thickness with the advance of age, and gives rise to those exostosed appearances occasionally seen in the teeth of very old persons, or in those who have taken much mercury. In old age the cavitas pulpæ is often found filled up and obliterated by osseous substance analogous to the cementum.

Developement.—The developement of the teeth in the human subject has been most successfully investigated by our countryman, Mr. Goodsir, to whose interesting researches I am indebted for the following narrative :*—

The inquiries of Mr. Goodsir commenced as early as the sixth week after conception, in an embryo, which measured seven lines and a half in length and weighed fifteen grains. At this early period each jaw presents two semicircular folds around its circumference ; the most external is the true lip ; the internal, the rudiment of the palate ; and between these is a deep groove, lined by the common mucous membrane of the mouth. A little later a ridge is developed from the floor of this groove in a direction from behind forwards, this is the rudiment of the external alveolus ; and the arrangement of the appearances from without inwards at this period is the following :—Most externally, and forming the boundary of the mouth, is the *lip* ; next we find a *deep groove,* which separates the lip from the future jaw ; then comes the *external alveolar ridge* ; fourthly, another groove, in which the germs of the teeth are developed, the *primitive dental groove* ; fifthly, a rudiment of the *internal alveolar ridge* ; and, sixthly, the rudiment of the *future palate* bounding the whole internally. At the seventh week the germ of the first deciduous molar of the upper jaw has made its appearance, in the form of a "simple, free, granular papilla" of the mucous membrane, projecting from the floor of the primitive dental groove ; at the eighth week, the papilla of the canine tooth is developed ; at the ninth week the papillæ of the four incisors (the middle preceding the lateral) appear ; and at the tenth week the papilla of the second molar is seen behind the anterior molar in the primitive dental groove. So that at this early period, the tenth week, the papillæ or germs of the whole of the ten deciduous teeth of the upper jaw are quite distinct. Those of the lower jaw are

---

* "On the Origin and Developement of the Pulps and Sacs of the Human Teeth," by John Goodsir, jun. in the Edinburgh Medical and Surgical Journal, January 1839.

a little more tardy, the papilla of the first molar is merely a slight bulging at the seventh week, and the tenth papilla is not apparent until the eleventh week.

From about the eighth week the primitive dental groove becomes contracted before and behind the first deciduous molar, and laminæ of the mucous membrane are developed around the other papillæ, which increase in growth and enclose the papillæ in follicles with open mouths. At the tenth week the follicle of the first molar is completed, then that of the canine ; during the eleventh and twelfth weeks the follicles of the incisors succeed, and at the thirteenth week the follicle of the posterior deciduous molar.

During the thirteenth week the papillæ undergo an alteration of form, and assume the shape of the teeth they are intended to represent. And at the same time small membranous processes are developed from the mouths of the follicles ; these processes are intended to serve the purpose of opercula to the follicles, and they correspond in shape with the form of the crowns of their appertaining teeth. To the follicles of the incisor teeth there are two opercula ; to the canine three ; and to the molars a number relative to the number of their tubercles, either four or five. During the fourteenth and fifteenth weeks the opercula have completely closed the follicles, so as to convert them into *dental sacs*, and at the same time the papillæ have become *pulps*.

The deep portion of the primitive dental groove, viz. that which contains the dental sacs of the deciduous teeth, being thus closed in, the remaining portion, that which is nearer the surface of the gum, is still left open, and to this Mr. Goodsir has given the title of *secondary dental groove ;* as it serves for the developement of all the permanent teeth, with the exception of the anterior molars. During the fourteenth and fifteenth weeks small lunated inflections of the mucous membrane are formed, immediately to the inner side of the closing opercula of the deciduous dental follicles, commencing behind the incisors and proceeding onwards through the rest ; these are the rudiments of the follicles or *cavities of reserve* of the four permanent incisors, two permanent canines, and the four bicuspides. As the secondary dental groove gradually closes, these follicular inflections of the mucous membrane are converted into closed *cavities of reserve*, which recede from the surface of the gum and lie immediately to the inner side and in close contact with the dental sacs of the deciduous teeth, being enclosed in their submucous cellular tissue. At about the fifth month the anterior of these cavities of reserve dilate at their distal extremities, and a fold or papilla projects into their fundus, constituting the rudiment of the germ of the permanent tooth ; at the same time two small opercular folds are produced at their proximal or small extremities, and convert them into true dental sacs.

During the fifth month the posterior part of the primitive dental groove behind the sac of the last deciduous tooth has remained open, and in it has developed the papilla and follicle of the first permanent

molar. Upon the closure of this follicle by its opercula, the secondary dental groove upon the summit of its crown forms a large cavity of reserve, lying in contact with the dental sac upon the one side and with the gum upon the superficial side. At this period the deciduous teeth, and the sacs of the ten anterior permanent teeth, increase so much in size, without a corresponding lengthening of the jaws, that the first permanent molars are gradually pressed backwards and upwards into the maxillary tuberosity in the upper jaw, and into the base of the coronoid process of the lower jaw; a position which they occupy at the eighth and ninth months of foetal life. In the infant of seven or eight months the jaws have grown in length, and the first permanent molar returns to its proper position in the dental range. The cavity of reserve, which had been previously elongated by the upward movement of the first permanent molar, now dilates into the cavity which that tooth has just quitted; a papilla is developed from its fundus, the cavity becomes constricted, and the dental sac of the second molar tooth is formed, still leaving a portion of the great cavity of reserve in connection with the superficial side of the sac. As the jaws continue to grow in length, the second permanent dental sac descends from its elevated position and advances forwards into the dental range, following the same curve with the first permanent molar. The remainder of the cavity of reserve, already lengthened backwards by the previous position of the second molar, again dilates for the last time, developes a papilla and sac in the same manner with the preceding, and forms the third permanent molar or wisdom tooth, which, at the age of nineteen or twenty, upon the increased growth of the jaw, follows the course of the first and second molars into the dental range.

From a consideration of the foregoing phenomena, Mr. Goodsir has divided the process of dentition into three natural stages :—1. follicular; 2. saccular; 3. eruptive. The first, or *follicular stage*, he makes to include all the changes which take place from the first appearance of the dental groove and papillæ to the closure of their follicles; occupying a period which extends from the sixth week to the fourth or fifth month of intra-uterine existence. The second, or *saccular stage*, comprises the period when the follicles are shut sacs, and the included papillæ pulps; it commences at the fourth and fifth months of intra-uterine existence, and terminates for the median incisors, at the seventh or eighth month of infantile life, and for the wisdom teeth at about the twenty-first year. The third, or *eruptive stage*, includes the completion of the teeth, the eruption and shedding of the temporary set, the eruption of the permanent, and the necessary changes in the alveolar processes. It extends from the seventh month till the twenty-first year.

"The *anterior permanent molar*," says Mr. Goodsir, "is the most remarkable tooth in man, as it forms a transition between the milk and the permanent set." If considered anatomically, *i. e.* in its developement from the primitive dental groove, by a papilla and follicle,

" it is decidedly a milk tooth ;" if physiologically, " as the most efficient grinder in the adult mouth, we must consider it a permanent tooth." " It is a curious circumstance, and one which will readily suggest itself to the surgeon, that laying out of view the wisdom teeth, which sometimes decay at an early period from other causes, the anterior molars are the permanent teeth which most frequently give way first, and in the most symmetrical manner and at the same time, and frequently before the milk set."

Growth of Teeth.—Immediately that the dental follicles have been closed by their opercula, the pulps become moulded into the form of the future teeth ; and the bases of the molars divided into two or three portions, representing the future fangs. The dental sac is composed of two layers, an internal or vascular layer, which was originally a part of the mucous surface of the mouth, and a cellulo-fibrous layer, analogous to the corium of the mucous membrane. Upon the formation of this sac by the closure of the follicle, the mucous membrane resembles a serous membrane in being a shut sac, and may be considered as consisting of a tunica propria, which invests the pulp ; and a tunica reflexa, which is adherent by its outer surface with the structures in the jaw, and by the inner surface is free, being separated from the pulp by an intervening cavity. As soon as the moulding of the pulp has commenced, this cavity increases and becomes filled with a gelatinous granular substance, the *enamel organ,* which is adherent to the whole internal surface of the tunica reflexa, but not to the tunica propria and pulp. At the same period, viz. during the fourth or fifth month, a thin lamina of ivory is secreted by the pulp, and deposited upon its most prominent point: if the tooth be incisor or canine, the secreted layer has the form of a small hollow cone ; if molar, there will be four or five small cones corresponding with the number of tubercles on its crown. These cones are united by the secretion of additional layers, the pulp becomes gradually surrounded and diminishes in size, depositing fresh layers during its retreat into the jaws until the entire tooth with its fangs is completed, and the small cavitas pulpæ of the perfect tooth alone remains, communicating through the opening in the apex of each fang with the dental vessels and nerves. The number of roots appears to depend upon the number of nervous filaments sent to each pulp. When the secretion of the ivory has commenced, the enamel organ becomes transformed into a laminated tissue, corresponding with the direction of the fibres of the enamel, and the crystalline substance of the enamel is secreted into its meshes by the vascular lining of the sac.

The *cementum* appears to be formed at a later period of life, either by a deposition of osseous substance by that portion of the dental sac which continues to enclose the fang, and acts as its periosteum, or by the conversion of that membrane itself into bone ; the former supposition is the more probable.

The secretion of ivory commences in the first permanent molar previously to birth.

Eruption.—When the crown of the tooth has been formed and coated with enamel, and the fang has grown to the bottom of its socket by the progressive lengthening of the pulp, the deposition of ivory, and the adhesion of the ivory to the contiguous portion of the sac, the pressure of the socket causes the reflected portion of the sac and the edge of the tooth to approach, and the latter to pass through the gum. The sac has thereby resumed* its original follicular condition, and has become continuous with the mucous membrane of the mouth. The opened sac now begins to shorten more rapidly than the fang lengthens, and the tooth is quickly drawn upwards by the contraction, leaving a space between the extremity of the unfinished root and the bottom of the socket, in which the growth and completion of the fang is more speedily effected.

During the changes which have here been described as taking place among the dental sacs contained within the jaws, the septa between the sacs, which at first were composed of spongy tissue, soon became fibrous, and were afterwards formed of bone, which was developed from the surface and proceeded by degrees more deeply into the jaws, to constitute the alveoli. The sacs of the ten anterior permanent teeth, at first enclosed in the submucous cellular tissue of the deciduous dental sacs, and received during their growth into crypts situated behind the deciduous teeth, advanced by degrees beneath the fangs of those teeth, and became separated from them by distinct osseous alveoli. The necks of the sacs of the permanent teeth, by which they originally communicated with the mucous lining of the secondary groove, still exist, in the form of minute obliterated cords, separated from the deciduous teeth by their alveolus, but communicating through a minute osseous canal with the fibrous tissue of the palate, immediately behind the corresponding deciduous teeth. " These cords and foramina are not obliterated in the child," says Mr. Goodsir, " either because the cords are to become useful as ' *gubernacula*' and the canals as ' *itinera dentium* ;' or, much more probably, in virtue of a law, which appears to be a general one in the developement of animal bodies, viz. *that parts, or organs, which have once acted an important part, however atrophied they may afterwards become, yet never altogether disappear, so long as they do not interfere with other parts or functions.*"

Succession.— The periods of appearance of the teeth are extremely irregular ; it is necessary, therefore, to have recourse to an average, which, for the temporary teeth, may be stated as follows, the teeth of the lower jaw preceding those of the upper by a short interval : —

7th month, two middle incisors.	18th month, canine.
9th month, two lateral incisors.	24th month, two last molares.
12th month, first molares.	

---

* Mr. Nasmyth is of opinion that it is " by a process of absorption, and not of disruption, that the tooth is emancipated." Medico-chirurgical Transactions. 1839.

The periods for the permanent teeth are,

6½ year, first molares.
7th year, two middle incisors.
8th year, two lateral incisors.
9th year, first bicuspides.

10th year, second bicuspides.
11th to 12th year, canine.
12th to 13th year, second molares.
17th year to 21st year, last molares.

OS HYOIDES.

The *os hyoides* forms the second arch developed from the cranium, and gives support to the tongue, and attachment to numerous muscles in the neck. It is named from its resemblance to the Greek letter *υ*, and consists of a central portion, or body, of two larger cornua, which project backwards from the body, and two lesser cornua, which ascend from the angles of union between the body and the greater cornua.

The body is somewhat quadri-lateral, rough and convex on its anterior surface, where it gives attachment to muscles; concave and smooth on the posterior surface, by which it lies in contact with the epiglottis. The greater cornua are flattened from above downwards, and terminated posteriorly in a tubercle; and the lesser

Fig. 25.*

cornua, conical in form, give attachment to the stylo-hyoid ligaments. In early age and in the adult, the cornua are connected with the body by cartilaginous surfaces and ligamentous fibres; but in old age they become united by bone.

Developement.—By five centres, one for the body and one for each cornu.

Attachment of Muscles.—To eleven pairs; sterno-hyoid, thyro-hyoid, omo-hyoid, pulley of the digastricus, stylo-hyoid, mylo-hyoid, genio-hyoid, genio-hyo-glossus, hyo-glossus, lingualis, and middle constrictor of the pharynx. It also gives attachment to the stylo-hyoid, thyro-hyoid, and hyo-epiglottic ligaments, and to the thyro-hyoidean membrane.

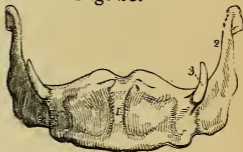

THORAX AND UPPER EXTREMITY.

The bones of the thorax are the sternum and ribs; and, of the upper extremity, the clavicle, scapula, humerus, ulna, and radius, bones of the carpus, metacarpus, and phalanges.

---

* The os hyoides seen from before. 1. The anterior convex side of the body. 2. The great cornu of the left side. 3. The lesser cornu of the same side. The cornua were ossified to the body of the bone in the specimen from which this figure was drawn.

STERNUM.—The sternum (fig. 26) is situated in the middle line of the front of the chest; it is flat, or slightly concave in front, and convex behind; broad and thick above, and flattened and pointed below. It consists of three pieces; superior, middle, and inferior.

The *superior* (1) is nearly quadrilateral; broad and thick above, and somewhat narrowed at its junction with the middle piece. At each superior angle is a deep articular depression for the clavicle, and on either side two notches, for the articulation of the cartilage of the first rib, and one half of the second.

The *middle piece* (2), considerably longer than the superior, is broad in the middle, and somewhat narrower at each extremity. It presents on each side six articular notches, for the lower half of the second rib, the four next ribs, and the upper half of the seventh.

The *inferior piece*, or *ensiform cartilage* (3), is the smallest of the three, often merely cartilaginous, and very various in appearance, being sometimes pointed, at other times broad and thin, and at other times again, perforated by a round hole, or bifid. It presents a notch at each side for the articulation of the lower half of the cartilage of the seventh rib.

Developement.—By a number of centres, varying from six to fourteen.

Articulations.—With sixteen bones; viz. with the clavicle, and with seven true ribs at each side.

Attachment of Muscles.—To nine pairs and one single muscle; viz. to the pectoralis major, sterno-mastoid, sterno-hyoid, sterno-thyroid, triangularis sterni, aponeurosis of the obliquus externus, internus, and transversalis muscles, rectus, and diaphragm.

RIBS.—The ribs are twelve in number at each side; the seven first are connected with the sternum, and hence named *true;* the remaining five are the *false* ribs, and the two last shorter than the rest, and free at their extremities are the *floating* ribs. The ribs increase in length from the first to the eighth, whence they again diminish to the twelfth; in breadth they diminish gradually from the first to the last. Each rib presents an external and internal surface, a superior and inferior border, and two extremities; it is curved to correspond with the arch of the thorax, and twisted upon itself, so that, when laid upon its side, one end is tilted up, while the other rests upon the surface.

The *external surface* is convex, and marked by the attachment of muscles; the *internal* is flat, and corresponds with the pleura; the *superior border* is rounded; and the *inferior* sharp and grooved upon its inner side, for the origin of the intercostal muscles. Near its vertebral extremity, the rib is suddenly bent upon itself; and opposite the bend, upon the external surface, is a rough oblique ridge, which gives attachment to a tendon of the sacro-lumbalis muscle, and is called the *angle*. The distance between the vertebral extremity and the angle increases gradually, from the second to the eleventh rib. Beyond the angle is a rough elevation, the *tuberosity;* and immediately

Fig. 26. *
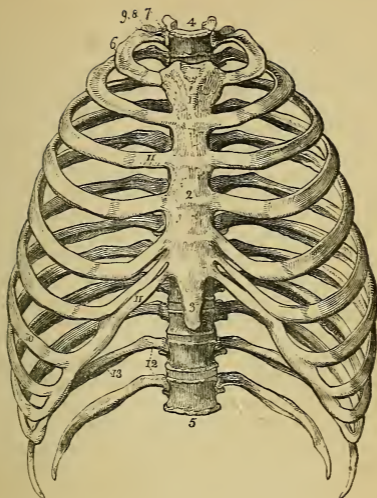

at the base and rather below the tuberosity a smooth surface for articulation with the extremity of the transverse process of the corresponding vertebra. Beyond the tuberosity is the *neck;* and at the extremity of the neck an oval surface, the *head,* divided by a ridge into two facets for articulation with two contiguous vertebræ. The posterior surface of the neck is rough, for the attachment of the middle costo-transverse ligament; and upon its upper border is a crest, which gives attachment to the anterior costo-transverse ligament. The sternal extremity is

---

* An anterior view of the thorax. 1. The superior piece of the sternum. 2. The middle piece. 3. The inferior piece, or ensiform cartilage. 4. The first dorsal vertebra. 5. The last dorsal vertebra. 6. The first rib. 7. Its head. 8. Its neck, resting against the transverse process of the first dorsal vertebra. 9. Its tuberosity. 10. The seventh or last true rib. 11. The costal cartilages of the true ribs. 12. The two last false ribs—the floating ribs. 13. The groove along the lower border of a rib, for the lodgment of the intercostal vessels and nerve.

flattened, and presents an oval depression, into which the costal cartilage is received.

The ribs that demand especial consideration are the first, and the three last.

The *first* is the shortest rib ; it is broad and flat, and placed horizontally at the upper part of the thorax, the surfaces looking upwards and downwards, in place of forwards and backwards as in the other ribs. At about the anterior third of the upper surface of the bone, and near its internal border, is a tubercle which gives attachment to the scalenus anticus muscle, and immediately before and behind this tubercle, a shallow oblique groove, the former for the subclavian vein, and the latter for the subclavian artery. Near the posterior extremity of the bone is a thick and prominent tuberosity, with a smooth articular surface for the transverse process of the first dorsal vertebra. There is no angle. Beyond the tuberosity is a narrow constricted neck ; and quite at the extremity, a head, presenting a single articular surface. The second rib approaches in some of its characters to the first.

The *tenth* rib has a single articular surface on its head.

The *eleventh* and *twelfth* have each a single articular surface on the head, no neck or tuberosity, and are pointed at the extremity. The eleventh has a slight ridge, representing the angle, and a shallow groove on the lower border ; the twelfth has neither.

COSTAL CARTILAGES.—The costal cartilages (fig. 26. 11, 11) serve to prolong the ribs forwards to the anterior part of the chest, and contribute mainly to the elasticity of the thorax. They are broad at their attachment to the ribs, and taper slightly towards their opposite extremities ; they gradually diminish in breadth from the first to the last, and increase in length from the first to the seventh, and then diminish to the last.

The seven first cartilages articulate with the sternum ; the three next, with the lower border of the cartilage immediately preceding. All the cartilages of the false ribs terminate by pointed extremities.

Developement.—The ribs are developed by three centres ; one for the central part, one for the head, and one for the tuberosity. The two last have only one centre.

Articulations.—Each rib articulates with two vertebræ, and one costal cartilage, with the exception of the first, tenth, eleventh, and twelfth, which articulate each with a single vertebra only.

Attachment of Muscles.—To the ribs and their cartilages are attached twenty-two pairs, and one single muscle. To the *cartilages*, the subclavius, sterno-thyroid, pectoralis major, internal oblique, rectus, transversalis, diaphragm, triangularis sterni, internal and external intercostals. To the *ribs*, the intercostal muscles, scalenus anticus, scalenus posticus, pectoralis minor, serratus magnus, obliquus externus, obliquus internus, latissimus dorsi, quadratus lumborum, serratus posticus superior, serratus posticus inferior, sacro-lumbalis, longissimus dorsi, cervicalis ascendens, levatores costarum, transversalis, and diaphragm.

CLAVICLE.—The clavicle is a long bone shaped somewhat like the italic letter *s*, the convexity at one end being anterior and internal, at the other posterior and external. The inner half of the bone is rounded or irregularly quadrilateral, and terminates in a broad articular surface. The outer half is flattened from above downwards, and broad at its extremity, the articular surface occupying only part of its extent. The upper surface is smooth and convex, and partly subcutaneous; while the under surface is rough and depressed, for the insertion of the subclavius muscle. At the sternal extremity of the under surface is a very rough prominence, which gives attachment to the rhomboid ligament; and at the other extremity a rough tubercle and ridge, for the coraco-clavicular ligament. The opening for the nutritious vessels is seen upon the under surface of the bone.

Developement.—By two centres; one for the shaft, and one for the anterior prominence of the sternal extremity.

Articulations.—With the sternum and scapula.

Attachment of Muscles.—To six; the sterno-mastoid, trapezius, pectoralis major, deltoid, subclavius, and sterno-hyoid.

SCAPULA.—The *scapula* is a flat triangular bone, situated upon the posterior aspect and side of the thorax. It is divisible into an anterior and posterior surface, superior, inferior, and posterior border, anterior, superior, and inferior angle and processes.

The *anterior surface*, or subscapular fossa, is concave and irregular, and marked by several oblique ridges. The whole concavity is occupied by the subscapularis muscle, with the exception of a small triangular portion near the superior angle. The *posterior surface* or dorsum is convex, and unequally divided into two portions by the spine; that portion above the spine is the supra-spinous fossa; and that below, the infra-spinous fossa.

The *superior border* is the shortest of the three; it is thin and concave, and terminated at one extremity by the superior angle, and at the other by the coracoid process. At its inner termination, and formed partly by the base of the coracoid process, is the supra-scapular notch, for the transmission of the supra-scapular nerve.

The *inferior* or *anterior border* is thick, and marked by several grooves and depressions; it terminates superiorly at the glenoid cavity, and inferiorly at the inferior angle. Immediately below the glenoid cavity is a rough ridge, which gives origin to the long head of the triceps muscle. Upon the posterior surface of the border is a depression for the teres minor; and upon its anterior surface a deeper groove for the teres major: near the inferior angle is a projecting lip, which increases the surface of origin of the latter muscle.

The *posterior border*, the longest of the three, is also named the *base*. It is intermediate in thickness between the superior and inferior, and convex, being considerably inflected forwards towards the superior angle.

The anterior angle is the thickest part of the bone, and forms the

head of the scapula; it is immediately surrounded by a depressed sur-
face, the *neck*. The head presents a shallow pyriform articular surface.

the *glenoid cavity*, having
the pointed extremity up-
wards; and at its apex is
a rough depression, which
gives attachment to the
long tendon of the biceps.
The superior angle is thin
and pointed. The inferior
angle is thick and smooth
upon the external surface
for the origin of the teres
major, and for a large bursa
over which the upper border
of the latissimus dorsi mus-
cle plays.

Fig. 27.*

The *spine* of the scapula
crosses the upper part of
its dorsum; it commences
at the posterior border by
a smooth triangular surface
over which the trapezius
glides upon a bursa, and
terminates at the point of
the shoulder in the acro-
mion process. The upper
border of the spine is rough
and subcutaneous, and gives attachment by two projecting lips to the
trapezius and deltoid muscles.

The *acromion* is somewhat triangular and flattened from above
downwards, and overhangs the glenoid cavity, the upper surface being
rough and subcutaneous, and the lower smooth and corresponding with
the shoulder-joint. Near its extremity is an oval articular surface, for
the end of the clavicle. The nutritious foramina are situated in the
base of the spine.

---
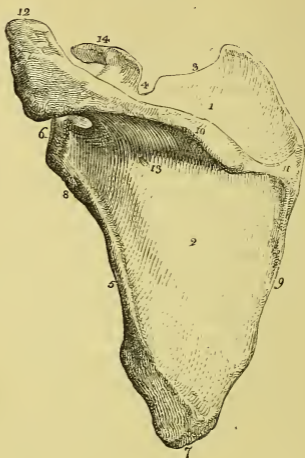

* A posterior view of the scapula. 1. The supra-spinous fossa.
2. The infra-spinous fossa. 3. The superior border. 4. The supra-
scapular notch. 5. The anterior or inferior border. 6. The head of
the scapula and glenoid cavity. 7. The inferior angle. 8. The neck
of the scapula, the ridge opposite the figure gives origin to the long
head of the triceps. 9. The posterior border or base of the scapula.
10. The spine. 11. The triangular smooth surface, over which the
tendon of the trapezius glides. 12. The acromion process. 13. One
of the nutritious foramina. 14. The coracoid process.

The *coracoid process* is a thick, round, and curved process of bone, arising from the upper part of the neck of the scapula, and overarching the glenoid cavity. It is about two inches in length and very strong, and gives attachment to several ligaments and muscles.

Developement.—By *six* centres; one for the body, one for the coracoid process, two for the acromion, one for the posterior border, and one for the inferior angle.

Articulations.—With the clavicle and humerus.

Attachment of Muscles.—To *sixteen;* by its anterior surface to the subscapularis; posterior surface, supra-spinatus and infra-spinatus; superior border, omo-hyoid; posterior border, levator anguli scapulæ, rhomboideus minor, rhomboideus major, and serratus magnus; anterior border, long head of the triceps, teres minor, and teres major; upper angle of the glenoid cavity, to the long tendon of the biceps; spine and acromion, to the trapezius and deltoid; coracoid process, to the pectoralis minor, short head of the biceps, and coraco-brachialis. The ligaments attached to the coracoid process are, the coracoid, coraco-clavicular, and coraco-humeral, and the costo-coracoid membrane.

HUMERUS.—The humerus is a long bone divisible into a shaft and two extremities.

The *superior extremity* presents a rounded *head*, a constriction immediately around the base of the head, the *neck*, a *greater* and a *lesser tuberosity.* The greater tuberosity is situated most externally, and is separated from the lesser by a vertical furrow — the *bicipital groove*,—which lodges the long tendon of the biceps. The edges of this groove below the head of the bone are raised and rough, and are called the *anterior* and *posterior bicipital ridge;* the former serves for the insertion of the pectoralis major muscle, and the latter for the latissimus dorsi and teres major.

The constriction of the bone below the tuberosities is the surgical neck, and is so named in contradistinction to the true neck from being the seat of the accident called by surgical writers *fracture of the neck of the humerus.*

The *shaft* of the bone is prismoid at its upper part, and flattened from before backwards below. Upon its outer side, at about its middle, is a rough triangular eminence, which gives insertion to the deltoid; and immediately on each side a smooth depression, corresponding with the two heads of the brachialis anticus. Upon the inner side of the middle of the shaft is a ridge, for the attachment of the coraco-brachialis muscle; and behind, an oblique and shallow groove, which lodges the musculo-spiral nerve and superior profunda artery. The foramen for the medullary vessels is situated upon the inner surface of the shaft of the bone, a little below the coraco-brachial ridge; it is directed downwards.

The *lower extremity* is flattened from before backwards, and terminated inferiorly by a long articular surface, divided into two parts by

F

an elevated ridge. The external portion of the articular surface is a rounded head, which articulates with the cup-shaped depression on the head of the radius; the internal portion is a concave and pulley-like surface, which articulates with the ulna. Projecting beyond the articular surface on each side are the *external* and *internal condyles*, the latter being considerably the longer; and running upwards from the condyles upon the borders of the bone are the condyloid ridges, of which the external is the most prominent. Immediately in front of the articular surface is a small depression, for receiving the coronoid process of the ulna during flexion of the fore-arm; and immediately behind it a large and deep fossa, for containing the olecranon process in extension.

Fig. 28.*

Developement. — By *seven* centres; one for the shaft, one for the upper extremity, one for the greater tuberosity, one for the rounded head and one for the trochlear portion of the articular surface, and one for each condyle.

Articulations. — With the glenoid cavity of the scapula, and with the ulna and radius.

Attachment of Muscles. — To *twenty-four*; by the greater tuberosity to the supra-spinatus, infra-spinatus, and teres minor; lesser tuberosity, subscapularis; anterior bicipital ridge, pectoralis major; posterior bicipital ridge, latissimus dorsi and teres major; shaft, external and internal heads of the triceps, deltoid, coraco-brachialis, and brachialis anticus; external condyloid ridge and condyle, extensors and supinators of the fore-arm, viz. supinator longus, extensor carpi

---
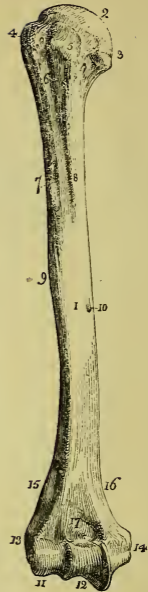

* The humerus of the right side; its anterior surface. 1. The shaft of the bone. 2. The head. 3. The anatomical neck. 4. The greater tuberosity. 5. The lesser tuberosity. 6. The bicipital groove. 7. The anterior bicipital ridge. 8. The posterior bicipital ridge. 9. The rough surface into which the deltoid is inserted. 10. The nutritious foramen. 11. The rounded head of the articular surface. 12. The pulley-like surface. 13. The external condyle. 14. The internal condyle. 15. The external condyloid ridge. 16. The internal condyloid ridge. 17. The fossa for the coronoid process.

radialis longior, extensor carpi radialis brevior, extensor communis digitorum, extensor minimi digiti, extensor carpi ulnaris, anconeus, and supinator brevis ; internal condyle, flexors and one pronator, viz. pronator radii teres, flexor carpi radialis, palmaris longus, flexor sublimis digitorum, and flexor carpi ulnaris.

ULNA.—The ulna is a long bone, divisible into a shaft and two extremities. The upper extremity is large, and forms principally the articulation of the elbow ; while the lower extremity is small, and excluded from the wrist-joint by an inter-articular fibro-cartilage.

The *superior extremity* presents a semilunar concavity of large size, the *greater sigmoid notch*, for articulation with the humerus ; and upon the outer side a *lesser sigmoid notch*, which articulates with the head of the radius. Bounding the greater sigmoid notch posteriorly is the *olecranon process ;* and overhanging it in front, a pointed eminence with a rough triangular base — the *coronoid process.* Behind the lesser sigmoid notch, and extending downwards on the side of the olecranon, is a triangular rough surface, for the anconeus muscle ; and upon the posterior surface of the olecranon another triangular surface, which is subcutaneous.

The *shaft* is prismoid in form and presents three surfaces,— anterior, posterior, and internal ; and three borders. The *anterior surface* is occupied by the flexor profundus digitorum for the upper three-fourths of its extent ; and below by a depression, for the pronator quadratus muscle. A little above the middle is the nutritious foramen, which is directed upwards. Upon the *posterior surface* at the upper part of the bone is the triangular rough depression for the anconeus muscle, bounded inferiorly by an oblique ridge which runs downwards from the posterior extremity of the lesser sigmoid notch. Below the ridge the surface is marked into several grooves, for the attachment of the extensor ossis metacarpi, extensor secundi internodii, and extensor indicis muscles. The *internal surface* is covered in for its whole extent by the flexor carpi ulnaris. The *anterior border* is rounded, and gives origin by its lower fourth to the pronator quadratus ; the *posterior* is more prominent, and affords attachment to the flexor carpi ulnaris and extensor carpi ulnaris. At its upper extremity it expands into the triangular subcutaneous surface of the olecranon. The *external* or *radial border* is sharp and prominent, for the attachment of the interosseous membrane.

The *lower extremity* terminates in a small rounded head, from the side of which projects the *styloid process.* Upon the posterior surface of the head is a groove, for the tendon of the flexor carpi ulnaris ; and upon the side opposite to the styloid process a smooth surface, for articulation with the side of the radius.

Developement.—By *four* centres ; one for the shaft, one for each extremity, and one for the olecranon.

Articulations.—With *two* bones ; the humerus and radius.

Attachment of Muscles. — To *twelve* ; by the olecranon, to the

triceps extensor cubiti, one head of the flexor carpi ulnaris and
anconeus; by the coronoid process, to the bra-
chialis anticus, pronator radii teres, flexor sub-
limis digitorum, and flexor profundus digito-
rum; by the shaft, to the flexor profundus
digitorum, flexor carpi ulnaris, pronator qua-
dratus, anconeus, extensor carpi ulnaris, ex-
tensor ossis metacarpi pollicis, extensor secundi
internodii pollicis, and extensor indicis.

Fig. 29.*

RADIUS.—The radius is the rotatory bone
of the fore-arm; it is divisible into a shaft and
two extremities: unlike the ulna, its upper ex-
tremity is small, and merely accessory to the
formation of the elbow-joint; while the lower
extremity is large, and forms almost solely the
joint of the wrist.

The *superior extremity* presents a rounded
head, depressed upon its upper surface into a
shallow cup. Around the margin of the head
is a smooth articular surface, which is broad on
the inner side, where it articulates with the
lesser sigmoid notch of the ulna, and narrow in
the rest of its circumference, to play in the
orbicular ligament. Beneath the head is a
round constricted *neck;* and beneath the neck
on its internal aspect a prominent process—the
tuberosity. The surface of the tuberosity is
partly smooth, and partly rough; rough below,
where it receives the attachment of the tendon
of the biceps; and smooth above, where a bursa
is interposed between the tendon and the
bone.

The *shaft* of the bone is prismoid, and presents three surfaces.

---
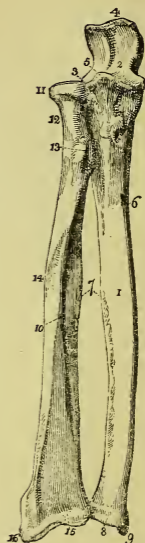

* The two bones of the fore-arm seen from the front. 1. The
shaft of the ulna. 2. The greater sigmoid notch. 3. The lesser
sigmoid notch, with which the head of the radius is articulated. 4.
The olecranon process. 5. The coronoid process. 6. The nutritious
foramen. 7. The sharp ridges upon the two bones to which the in-
terosseous membrane is attached. 8. The rounded head at the lower
extremity of the ulna. 9. The styloid process. 10. The shaft of the
radius. 11. Its head surrounded by the smooth border for articula-
tion with the orbicular ligament. 12. The neck of the radius. 13.
Its tuberosity. 14. The oblique line. 15. The lower extremity of
the bone. 16. Its styloid process.

The *anterior surface* is somewhat concave superiorly, where it lodges the flexor longus pollicis ; and flat below, where it supports the pronator quadratus. At about the upper third of this surface is the nutritious foramen, which is directed upwards. The *posterior surface* is round above, where it supports the supinator brevis muscle, and marked by several shallow oblique grooves below, which afford attachment to the extensor muscles of the thumb. The *external surface* is rounded and convex, and marked by an *oblique ridge*, which extends from the tuberosity to the styloid process at the lower extremity of the bone. Upon the inner margin of the bone is a sharp and prominent crest, which gives attachment to the interosseous membrane. The *lower extremity* of the radius is broad and triangular, and provided with two articular surfaces; one at the side of the bone, which is concave to receive the rounded head of the ulna; the other at the extremity, and marked by a slight ridge into two facets,—one external and triangular, corresponding with the scaphoid; the other square, with the semilunar bone. Upon the outer side of the extremity is a strong conical projection, the *styloid process*, which gives attachment by its base to the tendon of the supinator longus, and by its apex to the external lateral ligament.

Immediately in front of the styloid process is a groove, which lodges the tendons of the extensor ossis metacarpi pollicis, and extensor primi internodii; and behind the process a broader groove, for the tendons of the extensor carpi radialis longior and brevior, and extensor secundi internodii ; behind this is a prominent ridge, and a deep and narrow groove, for the tendon of the extensor indicis; and still farther back part of a broad groove, completed by the ulna, for the tendons of the extensor communis digitorum.

Developement.—By *three* centres ; one for the shaft, and one for each extremity.

Articulations. — With *four* bones ; humerus, ulna, scaphoid, and semilunar.

Attachment of Muscles.—To *nine*; by the tuberosity and oblique ridge, to the biceps, supinator brevis, pronator radii teres, flexor sublimis digitorum, and pronator quadratus ; by the anterior surface, to the flexor longus pollicis and pronator quadratus; by the posterior surface, to the extensor ossis metacarpi pollicis, and extensor primi internodii; and by the styloid process, to the supinator longus.

CARPUS.—The bones of the carpus are eight in number, they are arranged in two rows. In the first row, commencing from the radial side, are the os scaphoides, semilunare, cuneiforme, pisiforme; and in the second row, in the same order, the os trapezium, trapezoides, os magnum and unciforme.

The *scaphoid* bone is named from bearing some resemblance to the shape of a boat, being broad at one end, and narrowed like a prow at the opposite, concave on one side, and convex upon the other. It is, however, more similar in form to a cashew nut, flattened and con-

Fig. 30.*
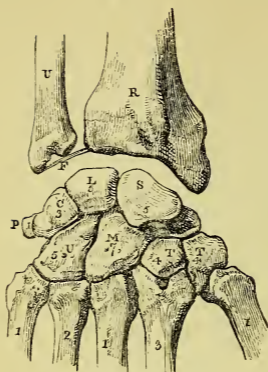

cave upon one side. If carefully examined, it will be found to pre-
sent a *convex* and a *concave surface*, a *convex* and a *concave bor-
der*, a *broad* end, and a *narrow* and pointed *extremity*—the tuberosity.

To ascertain to which hand it belongs, let the student hold it ho-
rizontally, so that the convex surface may look backwards (*i. e.* to-
wards himself), and the convex border upwards: the broad extremity
will indicate its appropriate hand ; if it be directed to the right,
the bone belongs to the right; and if to the left, to the left carpus.

Articulations.—With *five* bones ; by its convex surface with the
radius; by its concave surface, with the os magnum and semilunare;
and by the extremity of its upper or dorsal border, with the trapezium
and trapezoides.

---

* A diagram showing the dorsal surface of the bones of the carpus,
with their articulations.—The right hand. R. The lower end of the
radius. U. The lower extremity of the ulna. F. The inter-articular
fibro-cartilage attached to the styloid process of the ulna, and to the
margin of the articular surface of the radius. S. The scaphoid bone :
the numeral (5) indicates the number of bones with which it articulates.
L. The semilunare, articulating with five bones. C. The cuneiforme,
articulating with three bones. P. The pisiforme articulating with the
cuneiforme only. T. The first bone of the second row—the trape-
zium, articulating with four bones. T. The second bone—the trape-
zoides, articulating also with four bones. M. The os magnum, articu-
lating with seven. U. The unciforme, articulating with five. The
numerals, 1, 3, 1, 2, 1, on the metacarpal bones, refer to the number
of their articulations with the carpal bones.

Attachments.—By its tuberosity to the abductor pollicis, and annular ligament.

The *semilunar* bone may be known by having a crescentic concavity, and a somewhat crescentic outline. It presents for examination four articular surfaces and two extremities; the *articular surfaces* are, one *concave*, one *convex*, and two *lateral*—one lateral surface being crescentic, the other nearly circular, and divided generally into two facets: and the *extremities*, one *dorsal*, which is quadrilateral, flat, and indented, for the attachment of ligaments; the other *palmar*, which is convex, rounded, and of larger size.

To determine to which hand it belongs, let the bone be held perpendicularly, so that the dorsal or flat extremity look upwards, and the convex side backwards (towards the holder). The circular lateral surface will point to the side corresponding with the hand to which the bone belongs.

Articulations.—With *five* bones, but occasionally with only four; by its convex surface, with the radius; by its concave surface, with the os magnum; by its crescentic lateral facet, with the scaphoid; and by the circular surface, with the cuneiform bone and with the point of the unciform. This surface is divided into two parts by a ridge, when it articulates with the unciform as well as with the cuneiform bone.

The *cuneiform* bone, although somewhat wedge-shaped in form, may be best distinguished by a circular and isolated facet, which articulates with the pisiform bone. It presents for examination *three surfaces*, a *base*, and an *apex*. One surface is very rough and irregular; the opposite forms a concave articular surface, while the third is partly rough and partly smooth, and presents that circular facet which is characteristic of the bone. The base is an articular surface, and the apex is rough and pointed.

To distinguish its appropriate hand, let the base be directed backwards and the pisiform facet upwards; the concave articular surface will point to the hand to which it belongs.

Articulations.—With *three* bones, and with the triangular fibrocartilage. By the base, with the semilunare; by the concave surface, with the unciforme; by the circular facet, with the pisiforme; and by the superior angle of the rough surface, with the fibro-cartilage.

The *pisiform* bone may be recognized by its small size, and by possessing a single articular facet. If it be examined carefully, it will be observed to present four sides and two extremities; one side is articular, the smooth facet approaching nearer to the superior than the inferior extremity. The side opposite to this is rounded, and the remaining sides are, one slightly concave, the other slightly convex.

If the bone be held so that the articular facet shall look downwards, and the extremity which overhangs the articular facet forwards, the concave side will point to the hand to which it belongs.

Articulations.—With the cuneiform bone only.

Attachments.—To *two* muscles—the flexor carpi ulnaris, and abductor minimi digiti; and to the annular ligament.

The *trapezium* is too irregular in form to be compared to any known object; it may be distinguished by a deep groove, for the tendon of the flexor carpi radialis muscle. It is somewhat compressed, and may be divided into two surfaces which are smooth and articular, and three rough borders. One of the *articular surfaces* is *oval*, concave in one direction, and convex in the other; the other is marked into *three facets*. One of the *borders* presents the groove for the tendon of the flexor carpi radialis, which is surmounted by a prominent tubercle for the attachment of the annular ligament ; the other two borders are rough, and form the outer side of the carpus. The grooved border is narrow at one extremity and broad at the other, where it presents the groove and tubercle.

If the bone be held so that the grooved border look upwards while the apex of this border be directed forwards, and the base with the tubercle backwards, the concavo-convex surface will point to the hand to which the bone belongs.

Articulations.—With *four* bones ; by the concavo-convex surface, with the metacarpal bone of the thumb; and by the three facets of the other articular surface, with the scaphoid, trapezoid, and second metacarpal bone.

Attachments.—To *two* muscles—flexor ossis metacarpi, and flexor brevis pollicis; and by the tubercle, to the annular ligament.

The *trapezoides* is a small, oblong, and quadrilateral bone, bent near its middle upon itself. It presents four articular surfaces and two extremities. One of the surfaces is *concavo-convex,—i. e.* concave in one direction and convex in the other ; another, contiguous to the preceding, is *concave,* so as to be almost angular in the middle, and is often marked by a small rough depression, for an interosseous ligament; the two remaining sides are *flat,* and present nothing remarkable. One of the two extremities is broad and of large size,—the *dorsal* ; the other, or *palmar,* is small and rough.

If the bone be held perpendicularly, so that the broad extremity be upwards, and the concavo-convex surface forwards, the angular concave surface will point to the hand to which the bone belongs.

Articulations.—With *four* bones ; by the concavo-convex surface, with the second metacarpal bone ; by the angular concave surface, with the os magnum ; and by the other two surfaces, with the trapezium and scaphoid.

Attachments.—To the flexor brevis pollicis muscle.

The *os magnum* is the largest bone of the carpus, and is divisible into a body and head. The *head* is round for the greater part of its extent, but is flattened on one side. The *body* is irregularly quadrilateral, and presents four sides and a smooth extremity. Two of the sides are rough, the one being square and flat—the dorsal, the other rounded and prominent—the palmar ; the other two sides are articular, the one being concave, the other convex. The extremity is a triangular articular surface, divided into three facets.

If the bone be held perpendicularly, so that the articular extremity look upwards and the broad dorsal surface backwards (towards the holder), the concave articular surface will point to the hand to which the bone belongs.

Articulations.—With *seven* bones ; by the rounded head, with the cup formed by the scaphoid and semilunar bones ; by the side of the convex surface, with the trapezoides ; by the concave surface, with the unciforme ; and by the extremity, with the second, third, and fourth metacarpal bones.

Attachments.—To the flexor brevis pollicis muscle.

The *unciforme* is a triangular-shaped bone, remarkable for a long and curved process, which projects from its palmar aspect. It presents five surfaces ;—three articular, and two free. One of the articular surfaces is divided by a slight ridge into two facets ; the other two converge, and meet at a flattened angle.* One of the free surfaces—the dorsal—is rough and triangular ; the other—palmar, also triangular, but somewhat smaller, gives origin to the unciform process.

If the bone be held perpendicularly, so that the articular surface with two facets look upwards, and the unciform process backwards (towards the holder), the concavity of the unciform process will point to the hand to which the bone belongs.

Articulations.—With *five* bones ; by the two facets on its base, with the fourth and fifth metacarpal bones ; by the two lateral articulating surfaces, with the magnum and cuneiforme ; and by the flattened angle of its apex, with the semilunare.

Attachments.—To *two* muscles—the adductor minimi digiti, and flexor brevis minimi digiti ; and to the annular ligament.

Developement.—The bones of the carpus are each developed by a single centre.

The number of articulations which each bone of the carpus presents with surrounding bones, may be expressed in figures, which will materially facilitate their recollection ; the number for the first row is 5531, and for the second 4475.

METACARPUS.—The bones of the metacarpus are five in number. They are long bones, divisible into a head, shaft, and base.

The *head* is rounded at the extremity, and flattened at each side, for the insertion of strong ligaments ; the *shaft* is prismoid, and marked deeply on each side, for the attachment of the interossei muscles ; and the *base* is irregularly quadrilateral and rough, for the insertion of tendons and ligaments. The *base* presents three articular surfaces, one at each side, for the adjoining metacarpal bones ; and one at the extremity, for the bones of the carpus.

The metacarpal bone of the thumb is one-third shorter than the

---

* When the unciforme does not articulate with the semilunare, this angle is sharp.

rest, flattened and broad on its dorsal aspect, and convex on its palmar side ; the articular surface of the head is not so round as that of the other metacarpal bones ; and the base has a single concavo-convex surface, to articulate with the similar surface of the trapezium.

Fig. 31.*
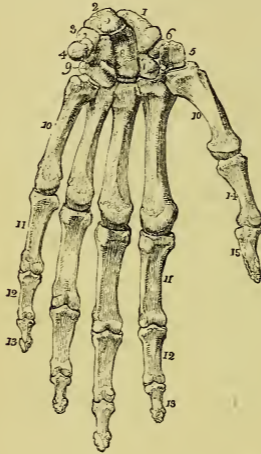

The metacarpal bones of the different fingers may be distinguished by certain obvious characters. The base of the metacarpal bone of the index finger is the largest of the four, and presents four articular surfaces. That of the middle finger may be distinguished by a rounded projecting process upon the radial side of its base, and two

* The hand viewed upon its anterior or palmar aspect. 1. The scaphoid bone. 2. The semilunare. 3. The cuneiforme. 4. The pisiforme. 5. The trapezium. 6. The groove in the trapezium that lodges the tendon of the flexor carpi radialis. 7. The trapezoides. 8. The os magnum. 9. The unciforme. 10, 10. The five metacarpal bones. 11, 11. The first row of phalanges. 12, 12. The second row. 13, 13. The third row, or ungual phalanges. 14. The first phalanx of the thumb. 15. The second and last phalanx of the thumb.

small circular facets upon its ulnar lateral surface. The base of the metacarpal bone of the ring finger is small and square, and has two small circular facets to correspond with those of the middle metacarpal. The metacarpal bone of the little finger has only one lateral articular surface.

Developement. — By *two* centres; one for the shaft, and one for the digital extremity.

Articulations. — The first with the trapezium; second, with the trapezium, trapezoides, and os magnum; third, or middle, with the os magnum; fourth, with the os magnum and unciforme; and, fifth, with the unciforme.

The figures resulting from the number of articulations which each metacarpal bone possesses, taken from the radial to the ulnar side, are 13121.

Attachment of Muscles.—To the metacarpal bone of the thumb, *three*—the flexor ossis metacarpi, extensor ossis metacarpi, and first dorsal interosseous; of the index finger, *five*—the extensor carpi radialis longior, flexor carpi radialis, first and second dorsal interosseous, and first palmar interosseous; of the middle finger, *four*—the extensor carpi radialis brevior, adductor pollicis, and second and third dorsal interosseous; of the ring finger, *three*—the third and fourth dorsal interosseous, and second palmar; and of the little finger, *four*—extensor carpi ulnaris, adductor minimi digiti, fourth dorsal, and third palmar interosseous.

PHALANGES.—The phalanges are the bones of the fingers; they are named from their arrangement in rows, and are fourteen in number,—three to each finger, and two to the thumb. In conformation they are long bones, divisible into a shaft, and two extremities.

The *shaft* is compressed from before backwards, convex on its posterior surface, and flat with raised edges in front. The metacarpal extremity of the first row is a simple concave articular surface — of the other two rows a double concavity, separated by a slight ridge. The digital extremities of the first and second row present a pulley-like surface, concave in the middle, and convex on each side. The ungual extremity of the last phalanx is broad, rough, and expanded into a semilunar crest.

Developement.—By *two* centres; one for the shaft, and one for the metacarpal extremity.

Articulations.—The first row, with the metacarpal bones and second row of phalanges; the second row, with the first and third; and the third, with the second row.

Attachment of Muscles.—To the base of the *first phalanx* of the thumb *four* muscles —abductor pollicis, flexor brevis pollicis, adductor pollicis, and extensor primi internodii; and to the *second phalanx*, *two* —the flexor longus pollicis, and extensor secundi internodii. To the *first phalanx* of the second, third, and fourth fingers, one dorsal and one palmar interosseous and lumbricalis and to the first phalanx of

the little finger, the abductor minimi digiti, flexor brevis minimi digiti, one palmar interosseous and lumbricalis. To the *second phalanges*—the flexor sublimis and extensor communis digitorum; and to the *last phalanges*—the flexor profundus and extensor communis digitorum.

Fig. 32.*
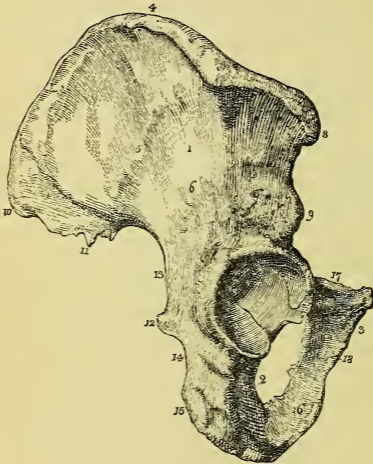

PELVIS AND LOWER EXTREMITY.

The bones of the pelvis are the two ossa innominata, the sacrum, and the coccyx; and of the lower extremity, the femur, patella, tibia, and fibula, tarsus, metatarsus, and phalanges.

---

* The os innominatum of the right side. 1. The ilium; its external surface. 2. The ischium. 3. The os pubis. 4. The crest of the ilium. 5. The superior curved line. 6. The inferior curved line. 7. The surface for the gluteus maximus. 8. The anterior superior spinous process. 9. The anterior inferior spinous process. 10. The posterior superior spinous process. 11. The posterior inferior spinous process. 12. The spine of the ischium. 13. The great sacro-ischiatic notch. 14. The lesser sacro-ischiatic notch. 15. The tuberosity of the ischium, showing its three facets. 16. The ramus of the ischium. 17. The body of the os pubis. 18. The ramus of the pubis.

Os INNOMINATUM. — The os innominatum is an irregular flat bone, consisting in the young subject of three parts, which meet at the acetabulum. Hence it is usually described in the adult as divisible into three portions, — ilium, ischium, and pubis. The *ilium* is the superior broad and expanded portion which forms the prominence of the hip, and articulates with the sacrum. The *ischium* is the inferior and strong part of the bone on which we sit. The *pubis* is that portion which forms the front of the pelvis, and gives support to the external organs of generation.

The *ilium* may be described as divisible into an internal and external surface, a crest, and an anterior and posterior border.

The *internal surface* is bounded above by the crest, below by a prominent line — the linea ilio-pectinea, and before and behind by the anterior and posterior borders; it is concave and smooth for the anterior two-thirds of its length, and lodges the iliacus muscle. The posterior third is rough, for articulation with the sacrum; and divided into two parts by a deep groove;—an anterior or *auricular portion*, which is shaped like the pinna, and coated by cartilage in the fresh bone; and a posterior portion, which is very rough, for the attachment of interosseous ligaments.

The *external surface* is rough, partly convex, and partly concave; it is bounded above by the crest; below, by a prominent arch, which forms the upper segment of the acetabulum; and before and behind, by the anterior and posterior borders. Crossing this surface in an arched direction, from the anterior extremity of the crest to a notch upon the lower part of the posterior border, is a groove, which lodges the gluteal vessels and nerve—the *superior curved line;* and below this, at a short distance, a rough ridge,—the *inferior curved line.* The surface included between the superior curved line and the crest, gives origin to the gluteus medius muscle; that between the curved lines, to the gluteus minimus; and the rough interval between the inferior curved line and the arch of the acetabulum, to one head of the rectus. The posterior sixth of this surface is rough and raised, and gives origin to part of the gluteus maximus.

The *crest* of the ilium is arched and sigmoid in its direction, being bent inwards at its anterior termination, and outwards towards the posterior. It is broad for the attachment of three planes of muscles, which are connected with its external and internal borders or lips, and with the intermediate space.

The *anterior border* is marked by two projections,—the *anterior superior spinous process*, which is the anterior termination of the crest; and the *anterior inferior spinous process;* the two processes being separated by a notch for the attachment of the sartorius muscle. The border terminates inferiorly in the lip of the acetabulum. The *posterior border* also presents two projections,—the *posterior superior* and the *posterior inferior spinous process,*—separated by a notch. Inferiorly this border is broad and arched, and forms the upper part of the great sacro-ischiatic notch.

The *ischium* is divisible into a thick and solid portion—the *body*, and into a thin and ascending part — the *ramus ;* it may be considered also for the convenience of description, as presenting an external and internal surface, and three borders, — posterior, inferior, and superior.

The *external surface* is rough, for the attachment of muscles; and broad and smooth above, where it enters into the formation of the acetabulum. Below the inferior lip of the acetabulum is a notch, which lodges the obturator externus muscle in its passage outwards to the trochanteric fossa of the femur. The *internal surface* is smooth, and somewhat encroached upon at its posterior border by the spine.

The *posterior border* of the ischium presents towards its middle a remarkable projection,—the *spine.* Immediately above the spine is a notch of large size—the *great sacro-ischiatic,* and below the spine the *lesser sacro-ischiatic notch ;* the former being converted into a foramen by the lesser sacro-ischiatic ligament, gives passage to the pyriformis muscle, and to the gluteal vessels and nerve, pudic vessels and nerve, and ischiatic vessels and nerves; and the lesser completed by the great sacro-ischiatic ligament, to the obturator internus muscle, and to the internal pudic vessels and nerve. The *inferior border* is thick and broad, and is called the *tuberosity.* The surface of the tuberosity is divided into three facets; one anterior, which is rough for the origin of the semi-membranosus; and two posterior, which are smooth, and separated by a slight ridge for the semi-tendinosus and biceps muscles. The inner margin of the tuberosity is bounded by a sharp ridge, which gives attachment to a prolongation of the great sacro-ischiatic ligament. The *superior border* of the ischium is thin, and forms the lower circumference of the obturator foramen. The *ramus* of the ischium is continuous with the ramus of the pubis, and is slightly everted.

The *pubis* is divided into a horizontal portion or *body,* and descending portion or *ramus ;* it presents for examination an external and internal surface, a superior and inferior border, and symphysis.

The *external surface* is rough, for the attachment of muscles; and prominent at its outer extremity, where it forms part of the acetabulum. The *internal surface* is smooth. The *superior border* is marked by a rough ridge—the *crest;* the inner termination of the crest is the *angle;* and the outer end, the *spine* or *tuberosity.* Running outwards from the spine is a sharp ridge, the *pectineal line*—or linea ilio-pectinea, which marks the brim of the true pelvis. In front of the pectineal line is a smooth depression, which supports the femoral vein, and a little more externally an elevated prominence, the *pectineal eminence,* which divides the surface for the vein from another depression which overhangs the acetabulum, and lodges the psoas and iliacus muscles. The *inferior border* is broad and deeply grooved, for the passage of the obturator vessels and nerve ; and sharp

upon the side of the ramus, to form part of the boundary of the obturator foramen. The *symphysis* is the inner extremity of the body of the bone; it is oval and rough, for the attachment of a ligamentous structure analogous to the intervertebral substance. The *ramus* of the pubis descends, and is continuous with the ramus of the ischium. Its inner border is considerably everted, to afford a strong attachment to the crus penis.

The *acetabulum* is a deep cup-shaped cavity, situated at the point of union between the ilium, ischium, and pubis; a little less than two-fifths being formed by the ilium, a little more than two-fifths by the ischium, and the remaining fifth by the pubis. It is bounded by a deep rim or lip, which is broad and strong above, where most resistance is required, and marked by a deep notch in front, which transmits the nutrient vessels into the joint. At the bottom of the cup, and communicating with the notch, is a deep and circular pit, which lodges a mass of fat, and gives attachment to the broad extremity of the ligamentum teres.

The *obturator* or *thyroid foramen* is a large oval interval between the ischium and pubis, bounded by a narrow rough margin, to which a ligamentous membrane is attached. The upper part of the foramen is increased in depth by the groove in the under surface of the os pubis, which lodges the obturator vessels and nerve.

Developement.—By *eight* centres; three principal—one for the ilium, one for the ischium, and one for the pubis; and five secondary—one for the crest of the ilium, and one for its anterior inferior spinous process, one for the centre of the acetabulum, one for the tuberosity of the ischium, and one (not constant) for the angle of the pubis.

Articulations.—With *three* bones; sacrum, opposite innominatum, and femur.

Attachment of Muscles and Ligaments.—To *thirty-five* muscles; to the ilium, *thirteen ;* by the outer lip of the crest, to the obliquus externus for two-thirds, and to the latissimus dorsi for one-third its length, and to the tensor vaginæ femoris by its anterior fourth; by the middle of the crest, to the internal oblique for three-fourths its length, by the remaining fourth to the erector spinæ; by the internal lip, to the transversalis for three-fourths, and to the quadratus lumborum by the posterior part of its middle third. By the external surface, to the gluteus medius, minimus and maximus, and to one head of the rectus; by the internal surface, to the iliacus, and by the anterior border, to the sartorius, and the other head of the rectus. To the ischium *sixteen ;* by its external surface, the adductor magnus and obturator externus; by the internal surface, the obturator internus and levator ani ; by the spine, the gemellus superior, levator ani, coccygeus, and lesser sacro-ischiatic ligament ; by the tuberosity, the biceps, semi-tendinosus, semi-membranosus, gemellus inferior, quadratus femoris, erector penis, transversus perinei, and great sacro-ischiatic ligament ; and by the ramus, the gracilis, accelerator urinæ, and compressor

urethræ. To the pubis *fifteen*; by its upper border, the obliquus externus, obliquus internus, transversalis, rectus, pyramidalis, pectineus, and psoas parvus; by its external surface, the adductor longus, adductor brevis and gracilis; by its internal surface, the levator ani, compressor urethræ, and obturator internus; and by the ramus, the adductor magnus, and accelerator urinæ.

<center>PELVIS.</center>

The pelvis considered as a whole is divisible into a *false* and *true* pelvis; the former is the expanded portion, bounded on each side by the ossa ilii, and separated from the true pelvis by the linea ilio-pectinea. The true pelvis is all that portion which is situated beneath the linea ilio-pectinea. This line forms the margin or *brim* of the true pelvis, while the included area is called the *inlet*. The form of the inlet is heart-shaped, obtusely pointed in front at the symphysis pubis, expanded on each side, and encroached upon behind by a projection of the upper part of the sacrum, which is named the promontory. The cavity is somewhat encroached upon at each side by a smooth quadrangular plane of bone, corresponding with the internal surface of the acetabulum, and leading to the spine of the ischium. In front are two fossæ around the obturator foramina, for lodging the obturator internus muscle, at each side. The inferior termination of the pelvis is very irregular, and is termed the *outlet*. It is bounded in front by the convergence of the rami of the ischium and pubis, which constitute the arch of the pubis, on each side by the tuberosity of the ischium, and by two irregular fissures formed by the greater and lesser sacro-ischiatic notches, and behind by the inferior borders of the sacrum, and by the coccyx.

The pelvis is placed obliquely with regard to the trunk of the body, so that a line drawn through the central axis of the inlet, would touch by one extremity the lower part of the sacrum, and by the other would pass through the umbilicus. The *axis of the inlet* is therefore directed *downwards and backwards*, while that of the *outlet* points *downwards and forwards*, and corresponds with a line drawn from the upper part of the sacrum, through the centre of the outlet. The axis of the cavity represents a curve, the extremities of which will be indicated by the central points of the inlet and outlet. A knowledge of the direction of these axes is most important to the surgeon, as indicating the line in which instruments should be used in operations upon the viscera of the pelvis, and the direction of force in the removal of calculi from the bladder; and to the accoucheur, as explaining the course of the foetus during parturition.

There are certain striking differences between the male and female pelvis. In the male the bones are thicker, stronger, and more solid, and the cavity deeper and narrower. In the female the bones are lighter and more delicate, the iliac fossæ are large and the ilia pro-

jecting ; the inlet, the outlet, and the cavity are large, and the aceta-
bula farther removed from each other ; the cavity is shallow, the tu-
berosities widely separated—the obturator foramina triangular, and the
arch of the pubis wide. The precise diameter of the inlet and outlet,
and the depth of the cavity, are very important to the accoucheur.

The diameters* of the inlet or brim are three :—1. Antero-
posterior, sacro-pubic or conjugate ; 2. transverse ; and 3. oblique.
The *antero-posterior* extends from the symphysis pubis to the middle
of the promontory of the sacrum, and measures four inches and a half.
The *transverse* extends from the middle of the brim on one side to
the same point on the opposite, and measures five inches and a quarter.
The *oblique* extends from the sacro-iliac symphysis on one side, to
the margin of the brim corresponding with the acetabulum on the op-
posite, and measures five inches and one-eighth.

The diameters of the outlet are two, antero-posterior, and transverse.
The *antero-posterior* diameter extends from the lower part of the sym-
physis pubis, to the apex of the coccyx ; and the *transverse*, from the
posterior part of one tuberosity to the same point on the opposite side ;
they both measure four inches. The cavity of the pelvis measures in
depth four inches and a-half, posteriorly ; three inches and a half at the
side ; and one and a half at the symphysis pubis.

FEMUR.—The femur is a long bone, divisible, like other bones of
the same class, into a shaft, a superior and inferior extremity.

At the *superior extremity* is a rounded *head*, directed upwards and
inwards, and marked just below its centre by an oval depression for
the ligamentum teres. The head is supported by a *neck*, which varies
in length and obliquity at various periods of life, being long and
oblique in the adult—short and almost horizontal in the aged. Ex-
ternally to the neck is a large process,—the *trochanter major*, which
presents upon its anterior surface an oval facet, for the attachment of
the tendon of the gluteus minimus muscle ; and above, a double facet,
for the insertion of the gluteus medius. On its posterior side is a
vertical ridge—the *linea quadrati*, for the attachment of the quadratus
femoris muscle. Upon the inner side of the trochanter major is a deep
pit, the *trochanteric* or *digital fossa*, in which are inserted the tendons
of the pyriformis, gemellus superior and inferior, and obturator exter-
nus, and internus muscles. Leading downwards from the trochanter
major, in front of the bone is an oblique ridge, which forms the
inferior boundary of the neck,—the *anterior intertrochanteric line*; and
behind, another oblique ridge, the *posterior intertrochanteric line*,
which terminates in a rounded tubercle upon the posterior and inner
side of the bone, the *trochanter minor*.

The *shaft* of the femur is convex and rounded in front, and covered

---

* These diameters are quoted from an excellent " Manual of Prac-
tical Midwifery," By Dr. James Reid.

with muscles, and somewhat concave and raised into a rough and prominent ridge behind, the *linea aspera*. The linea aspera near the upper extremity of the bone divides into three branches. The anterior branch is continued forwards in front of the lesser trochanter, and is continuous with the anterior intertrochanteric line ; the middle is continued directly upwards into the linea quadrati ; and the posterior, broad and strongly marked, ascends to the base of the trochanter major. Towards the lower extremity of the bone the linea aspera divides into two ridges, which descend to the two condyles, and enclose a triangular space upon which rests the popliteal artery. The internal condyloid ridge is less marked than the external, and presents a broad and shallow groove, for the passage of the femoral artery. The nutritious foramen is situated in or near the linea aspera, at about one-third from its upper extremity, and is directed obliquely from below upwards.

The *lower extremity* of the femur is broad and porous, and divided by a smooth depression in front, and by a considerable notch behind, into two condyles.

The *external condyle* is the broadest and most projecting, and the internal the narrowest and longest. The difference in length depending upon the obliquity of the femur, in consequence of the separation of the two bones at their upper extremities by the breadth of the pelvis. The external condyle is marked upon its outer side by a prominent tuberosity, which gives attachment to the external lateral ligaments ; and immediately beneath this is the groove which lodges the tendon of origin of the popliteus. By the internal surface it gives

*Fig. 33.**

* The right femur, seen upon the anterior aspect. 1. The shaft. 2. The head. 3. The neck. 4. The great trochanter. 5. The anterior intertrochanteric line. 6. The lesser trochanter. 7. The external condyle. 8. The internal condyle. 9. The tuberosity for the attachment of the external lateral ligaments. 10. The groove for the tendon of origin of the popliteus muscle. 11. The tuberosity for the attachment of the internal lateral ligament.

attachment to the anterior crucial ligament of the knee-joint; and by its upper and posterior part, to the external head of the gastrocnemius and plantaris. The *internal condyle* projects upon its inner side into a tuberosity, to which is attached the internal lateral ligament; above this tuberosity, at the extremity of the internal condyloid ridge, is a tubercle, for the insertion of the tendon of the adductor magnus; and beneath the tubercle, upon the upper surface of the condyle, a depression, from which the internal head of the gastrocnemius arises. The outer side of the internal condyle is rough and concave, for the attachment of the posterior crucial ligament.

Developement.—By *five* centres; one for the shaft, one for each extremity, and one for each trochanter.

Articulations.—With *three* bones; with the os innominatum, tibia, and patella.

Attachment of Muscles.—To *twenty-three;* by the greater trochanter, to the gluteus medius and minimus, pyriformis, gemellus superior, obturator internus, gemellus inferior, obturator externus, and quadratus femoris; by the lesser trochanter, to the common tendon of the psoas and iliacus. By the linea aspera, its outer lip, to the vastus externus, gluteus maximus, and short head of the biceps; by its inner lip, to the vastus internus, pectineus, adductor brevis, and adductor longus; by its middle, to the adductor magnus; by the anterior part of the bone, to the crureus and subcrureus; and by its condyles, to the gastrocnemius, plantaris and popliteus.

PATELLA.—The patella is a sesamoid bone, developed in the tendon of the quadriceps extensor muscle, and usually described as a

*Fig. 34.**

---
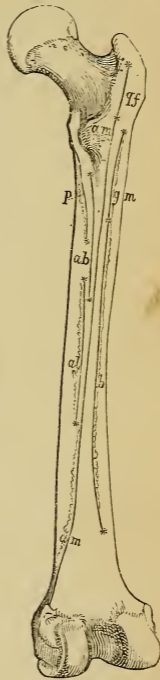

* A diagram of the posterior aspect of the right femur, showing the lines of attachment of the muscles. The muscles attached to the inner lip are,—*p*, the pectineus; *a b*, the adductor brevis; and *a l*, the adductor longus. The middle portion is occupied for its whole extent by *a m*, the adductor magnus; and is continuous superiorly with *q f*, the linea quadrati, into which the quadratus femoris is inserted. The outer lip is occupied by *g m*, the gluteus maximus; and *b*, the short head of the biceps.

bone of the lower extremity. It is heart-
shaped in figure, the broad side being directed
upwards and the apex downwards, the ex-
ternal surface convex, and the internal divided
by a ridge into two smooth surfaces, to arti-
culate with the condyles of the femur. The
external articular surface corresponding with
the external condyle is the larger of the two,
and serves to indicate the leg to which the
bone belongs.

Articulations.—With the two condyles of
the femur.

Attachment of Muscles. — To *four ;* the
rectus, cruræus, vastus internus, and vastus
externus, and the ligamentum patellæ.

TIBIA.—The tibia is the large bone of the
leg ; it is prismoid in form, and divisible into
a shaft, an upper and lower extremity.

The *upper extremity,* or head, is large, and
expanded on each side into two *tuberosities.*
Upon the upper surface the tuberosities are
smooth, to articulate with the condyles of the
femur ; the internal articular surface being
oval and oblong, to correspond with the in-
ternal condyle ; and the external broad and
nearly circular. Between the two articular
surfaces is a *spinous process;* and in front and
behind the spinous process a rough depression,
giving attachment to the anterior and poste-
rior crucial ligaments. Between the two tube-
rosities on the front aspect of the bone is a
prominent elevation,—the *tubercle,*—for the
insertion of the ligamentum patellæ, and im-
mediately above the tubercle a smooth sur-

Fig. 35.*

face, corresponding with a bursa. Upon the outer side of the external
tuberosity is an articular surface, for the head of the fibula ; and upon
the posterior part of the internal tuberosity a depression, for the insertion
of the tendon of the semi-membranosus muscle.

The *shaft* of the tibia presents three surfaces ; *internal,* which is

* The tibia and fibula of the right leg, articulated and seen from
the front. 1. The shaft of the tibia. 2. The inner tuberosity. 3.
The outer tuberosity. 4. The spinous process. 5. The tubercle.
6. The internal or subcutaneous surface of the shaft. 7. The lower
extremity of the tibia. 8. The internal malleolus. 9. The shaft of
the fibula. 10. Its upper extremity. 11. Its lower extremity, the
external malleolus.

subcutaneous and superficial ; *external*, which is concave and marked by a sharp ridge, for the insertion of the interosseous membrane ; and *posterior*, grooved, for the attachment of muscles. Near the upper extremity of the posterior surface is an oblique ridge,—the *popliteal line*, for the attachment of the fascia of the popliteus muscle ; and immediately below the oblique line, the nutritious canal, which is directed downwards.

The *inferior extremity* of the bone is somewhat quadrilateral, and prolonged on its inner side into a large process, the *internal malleolus*. Behind the internal malleolus is a broad and shallow groove, for lodging the tendons of the tibialis posticus and flexor longus digitorum ; and farther outwards another groove, for the tendon of the flexor longus pollicis. Upon the outer side the surface is concave and triangular,—rough above, for the attachment of the interosseous ligament ; and smooth below, to articulate with the fibula. Upon the extremity of the bone is a triangular smooth surface, for articulating with the astragalus.

Developement.—By *three* centres ; one for the shaft, and one for each extremity.

Articulations.—With *three* bones ; femur, fibula, and astragalus.

Attachment of Muscles.—To *ten ;* by the internal tuberosity, to the sartorius, gracilis, semitendinosus, and semimembranosus ; by the external tuberosity, to the tibialis anticus and extensor longus digitorum ; by the tubercle, to the ligamentum patellæ ; by the external surface of the shaft, to the tibialis anticus ; and by the posterior surface, to the popliteus, soleus, flexor longus digitorum, and tibialis posticus.

FIBULA.—The fibula is a long and slender prismoid bone, divisible into a shaft and two extremities.

The *superior extremity* or head is thick and large, and depressed upon the upper part by a concave surface, which articulates with the external tuberosity of the tibia. Externally to this surface is a thick and rough prominence, for the attachment of the external lateral ligaments of the knee, terminated behind by a styloid process, for the insertion of the tendon of the biceps.

The *lower extremity* is flattened from without inwards, and prolonged downwards beyond the articular surface of the tibia, forming the *external malleolus.* Its external side presents a rough and triangular surface, which is subcutaneous. Upon the internal surface is a smooth triangular facet, to articulate with the astragalus ; and a rough depression, for the insertion of the interosseous ligament. The *anterior border* is thin and sharp ; and the *posterior*, broad and grooved, for the tendons of the peronei muscles.

To place the bone in its proper position, and ascertain to which leg it belongs, let the inferior or flattened extremity be directed downwards, and the narrow border of the malleolus forwards ; the triangular subcutaneous surface will then point to the side corresponding with the limb of which the bone forms a part.

The *shaft* of the fibula is prismoid, and presents three surfaces ; external, internal, and posterior ; and three borders. The *external surface* is the broadest of the three ; it commences upon the anterior part of the bone above, and curves around it so as to terminate upon its posterior side below. This surface is completely occupied by the two peronei muscles. The *internal surface* commences on the side of the superior articular surface, and terminates below, by narrowing to a ridge, which is continuous with the anterior border of the malleolus. It is marked along its middle by the *interosseous ridge*, which is lost above and below in the inner border of the bone. The *posterior surface* is twisted like the external, it commences above on the posterior side of the bone, and terminates below on its internal side ; at about its middle is the *nutritious foramen*, which is directed downwards.

The *internal border* commences superiorly in common with the interosseous ridge, and bifurcates inferiorly into two lines, which bound the triangular subcutaneous space of the external malleolus. The *external border* begins at the base of the styloid process upon the head of the fibula, and winds around the bone, following the direction of the corresponding surface. The *posterior border* is sharp and prominent, and is lost inferiorly in the interosseous ridge.

Developement.—By *three* centres ; one for the shaft, and one for each extremity.

Articulations.—With the tibia and astragalus.

Attachment of Muscles.—To *nine* ; by the head, to the tendon of the biceps and soleus ; by the shaft,—its external surface,—to the peroneus longus and brevis ; internal surface, to the extensor longus digitorum, extensor proprius pollicis, peroneus tertius, and tibialis posticus ; by the posterior surface, to the popliteus and flexor longus pollicis.

Tarsus.—The bones of the tarsus are *seven* in number ; viz. the astragalus, os calcis, scaphoid, internal, middle, and external cuneiform and cuboid.

The Astragalus may be recognised by a rounded head, a broad articular facet upon its convex surface, and two articular facets, separated by a deep groove, upon its concave surface.

The bone is divisible into a superior and inferior surface, an external and internal border, and an anterior and posterior extremity. The *superior surface* is convex, and presents a large quadrilateral and smooth facet somewhat broader in front than behind, to articulate with the tibia. The *inferior surface* is concave, and divided by a deep and rough groove, which lodges a strong interosseous ligament, into two facets— the posterior large and quadrangular, and the anterior smaller and elliptic,—which articulate with the os calcis. The *internal border* is flat and irregular, and marked by a pyriform articular surface, for the inner malleolus. The *external* presents a large triangular articular facet, for the external malleolus, and is rough and concave in front.

The *anterior extremity* presents a
rounded head, surrounded by a con-
striction somewhat resembling a
neck; and the *posterior extremity*
is narrow, and marked by a deep
groove, for the tendon of the flexor
longus pollicis.

Hold the astragalus with the
broad articular surface upwards, and
the rounded head forwards; the
triangular lateral articular surface
will point to the side to which the
bone belongs.

Articulations.— With *four* bones;
tibia, fibula, calcis, and scaphoid.

The OS CALCIS—may be known
by its large size and oblong figure,
by the large and irregular portion
which forms the heel, and by two
articular surfaces, separated by a
deep groove upon its upper side.

The os calcis is divisible into
four surfaces,—superior, inferior, ex-
ternal, and internal; and two ex-
tremities,—anterior and posterior.
The *superior surface* is convex
behind and irregularly concave in
front, where it presents two, and
sometimes three articular facets,
divided by a broad and shallow
groove, for the interosseous ligament.
The *inferior surface* is convex and rough, and bounded posteriorly
by two tuberosities, of which the internal is broad and large, and the
external smaller and prominent. The *external surface* is convex and
subcutaneous, and marked towards its anterior third by two grooves,
often separated by a tubercle, for the tendons of the peroneus longus

Fig. 36.*
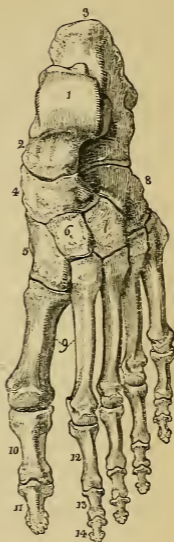

* The dorsal surface of the left foot. 1. The astragalus, its superior
quadrilateral articular surface. 2. The anterior extremity of the astra-
galus, which articulates with (4.) the scaphoid bone. 3. The os calcis.
4. The scaphoid bone. 5. The internal cuneiform bone. 6. The middle
cuneiform bone. 7. The external cuneiform bone. 8. The cuboid bone.
9. The metatarsal bones of the first and second toes. 10. The first
phalanx of the great toe. 11. The second phalanx of the great toe.
12. The first phalanx of the second toe. 13. Its second phalanx. 14.
Its third phalanx.

and brevis. The *internal surface* is concave and grooved, for the tendons and vessels which pass into the sole of the foot. At the anterior extremity of this surface is a projecting process, which supports the anterior articulating surface for the astragalus, and serves as a pulley to the tendon of the flexor longus digitorum. Upon the *anterior extremity* is a flat articular surface, surmounted by a rough projection, which affords one of the guides to the surgeon in the performance of Chopart's operation. The *posterior surface* is prominent and convex, smooth for the upper half of its extent, where it corresponds with a bursa; and rough below, for the insertion of the tendo Achillis; the lower part of this surface is bounded by the two tuberosities.

Articulations.—With *two* bones; the astragalus and cuboid.

Attachment of Muscles.—To *nine*; by the posterior surface, to the tendo Achillis and plantaris; by the tuberosities and under surface, to the abductor pollicis, abductor minimi digiti, flexor brevis digitorum, flexor accessorius, and flexor brevis pollicis, and to the plantar fascia; and by the external surface, to the extensor brevis digitorum.

The SCAPHOID bone may be distinguished by its boat-like figure, concave on one side, and convex with three facets upon the other. It presents for examination an anterior and posterior surface, a superior and inferior border, and two extremities—one broad, the other pointed and thick. The *anterior surface* is convex, and divided into three facets, to articulate with the three cuneiform bones; and the *posterior* concave, to articulate with the rounded head of the astragalus. The *superior border* is convex and rough, and the *inferior* somewhat concave and irregular. The *external extremity* is broad and rough, and the *internal* pointed and projecting, so as to form a tuberosity.

If the bone be held so that the convex surface with three facets look forwards, and the convex border upwards, the broad extremity will point to the side corresponding with the foot to which the bone belongs.

Articulations.—With *four* bones; astragalus and three cuneiform bones.

Attachment of Muscles.—To the tendon of the tibialis posticus.

The INTERNAL CUNEIFORM may be known by its irregular wedge-shape, and by being larger than the two other bones bearing the same name. It presents for examination a convex and a concave surface, a long and a short articular border, and a small and a large extremity.

Place the bone so that the small extremity may look upwards and the long articular border forwards, the concave surface will point to the side corresponding with the foot to which it belongs.

The *convex surface* is internal and free, and assists in forming the inner border of the foot, and the *concave* is external, and in apposition with the middle cuneiform and second metatarsal bone; the *long border* articulates with the metatarsal bone of the great toe, and the

short border with the scaphoid bone. The small extremity is sharp, and the larger extremity rounded into a broad tuberosity.

Articulations.—With *four* bones ; scaphoid, middle cuneiform, and the two first metatarsal bones.

Attachment of Muscles.—To the tibialis anticus, and posticus.

The MIDDLE CUNEIFORM is the smallest of the three ; it is wedge-shaped, the broad extremity being placed upwards, and the sharp end downwards in the foot. It presents for examination four articular surfaces and two extremities. The *anterior* and *posterior surfaces* have nothing worthy of remark. One of the *lateral* surfaces has a long articular facet, extending its whole length, for the internal cuneiform ; the *other* has only a partial articular facet for the external cuneiform bone.

If the bone be held so that the square extremity look upwards, the broadest side of the square being towards the holder, the small and partial articular surface will point to the side to which the bone belongs.

Articulations.—With *four* bones ; scaphoid, internal and external cuneiform, and second metatarsal bone.

Attachment of Muscles.—To the flexor brevis pollicis.

The EXTERNAL CUNEIFORM is intermediate in size between the two preceding, and placed, like the middle, with the broad end upwards and the sharp extremity downwards. It presents for examination five surfaces, and a superior and an inferior extremity. The *upper extremity* is flat, of an oblong square form, and bevelled posteriorly, at the expense of the outer surface, into a sharp edge.

If the bone be held so that the square extremity look upwards and the sharp border backwards, the bevelled surface will point to the side corresponding with the foot to which the bone belongs.

Articulations.—With *six* bones ; scaphoid, middle cuneiform, cuboid, and second, third, and fourth metatarsal bones.

Attachment of Muscles.—To its inferior extremity, the flexor brevis pollicis.

The CUBOID BONE is irregularly cuboid in form, and marked upon its under surface by a deep groove, for the tendon of the peroneus longus muscle. It presents for examination six surfaces, three articular and three non-articular. The *non-articular surfaces* are the *superior*, which is slightly convex, and assists in forming the dorsum of the foot ; the *inferior*, marked by a prominent ridge and a deep groove, for the tendon of the peroneus longus ; and an *external*, the smallest of the whole, and deeply notched by the commencement of the peroneal groove. The *articular surfaces* are, the *posterior*, which is of large size, and concavo-convex, to articulate with the os calcis ; *anterior*, of smaller size, divided by a ridge into two facets, for the fourth and fifth metatarsal bones ; and *internal*, a small oval articular facet, upon a large and quadrangular surface, for the external cuneiform bone.

If the bone be held so that the plantar surface, with the peroneal

groove, look downwards, and the largest articular surface backwards, the small non-articular surface, marked by the deep notch, will point to the side corresponding with the foot to which the bone belongs.

Articulations.—With *four* bones; os calcis, external cuneiform, and fourth and fifth metatarsal bones.

*Fig. 37.**

Attachment of Muscles. — To *three* ; the flexor brevis pollicis, adductor pollicis, and flexor brevis minimi digiti.

Upon a consideration of the tarsus it will be observed, that each bone articulates with four adjoining bones, with the exception of the os calcis, which articulates with two, and the external cuneiform with six.

Developement. — By a single centre for each bone, with the exception of the os calcis, which has two centres of ossification ; the second centre makes its appearance at about the ninth year, and is not united with the preceding until the fifteenth.

The METATARSAL BONES, *five* in number, are long bones, and divisible therefore into a shaft and two extremities. The shaft is prismoid, and compressed from side to side ; the posterior extremity, or base, is square-shaped, to articulate with the tarsal bones and with each other ; and the anterior extremity

presents a rounded head, circumscribed by a neck, to articulate with the first row of phalanges.

---
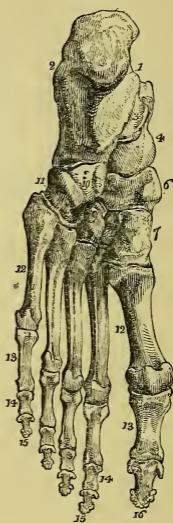

* The sole of the left foot. 1. The inner tuberosity of the os calcis. 2. The outer tuberosity. 3. The groove for the tendon of the flexor longus digitorum. 4. The rounded head of the astragalus. 5. The scaphoid bone. 6. Its tuberosity. 7. The internal cuneiform bone ; its broad extremity. 8. The middle cuneiform bone. 9. The external cuneiform bone. 10, 11. The cuboid bone. 11. Refers to the groove for the tendon of the peroneus longus. 12, 12. The metatarsal bones. 13, 13. The first phalanges. 14, 14. The second phalanges of the four lesser toes. 15, 15. The third, or ungual phalanges of the four lesser toes. 16. The last phalanx of the great toe.

Peculiar Metatarsal bones.—The *first* is shorter and larger than the rest, forming the inner border of the foot ; its posterior extremity presents only one articular surface on the side, and an oval rough surface upon a prominent process beneath, for the insertion of the tendon of the peroneus longus. The anterior extremity has, upon its plantar surface, two grooved facets, for sesamoid bones.

The *second* is the longest and largest of the remaining metatarsal bones ; it presents at its base three articular facets, for the three cuneiform bones ; a large oval facet, but often no articular surface, on its inner side to articulate with the metatarsal bone of the great toe, and two externally, for the third metatarsal bone.

The *third* may be known by two facets upon the outer side of its base, corresponding with the second, and may be distinguished by its smaller size.

The *fourth* may be distinguished by its smaller size, and by having a single articular surface on each side of the base.

The *fifth* is recognised by its broad base, and by the absence of articular surface upon its outer side.

Developement.—Each bone by *two* centres ; one for the body and one for the digital extremity in the four outer metatarsal bones ; and one for the body, the other for the base in the metatarsal bone of the great toe.

Articulations.—With the tarsal bones by one extremity, and with the first row of phalanges by the other. The number of tarsal bones with which each metatarsal articulates from within outwards, is the same as between the metacarpus and carpus,—one for the first, three for the second, one for the third, two for the fourth, and one for the fifth ; forming the cipher 13121.

Attachment of Muscles.—To *fourteen ;* to the first, the peroneus longus and first dorsal interosseous muscle ; to the second, two dorsal interossei and transversus pedis ; to the third, two dorsal and one plantar interosseous, adductor pollicis and transversus pedis ; to the fourth, two dorsal and one plantar interosseous and adductor pollicis ; to the fifth, one dorsal and one plantar interosseous, peroneus brevis, peroneus tertius, abductor minimi digiti, flexor brevis minimi digiti, and transversus pedis.

PHALANGES.—There are two phalanges in the great toe, and three in the other toes, as in the hand. They are long bones, divisible into a central portion and extremities.

The phalanges of the first row are convex above, and concave upon the under surface, and compressed from side to side. The posterior extremity has a single concave articular surface, for the head of the metatarsal bone ; and the anterior extremity, a pulley-like surface, for the second phalanx.

The *second phalanges* are short and diminutive, but somewhat broader than the first row.

The *third*, or *ungual phalanges*, including the second phalanx

of the great toe, are flattened from above downwards, and spread out laterally at the base, to articulate with the second row, and, at the opposite extremity, to support the nail and the rounded extremity of the toe.

Developement.—By *two* centres; one for the body and one for the metacarpal extremity.

Articulations.—The first row with the metatarsal bones and second phalanges; the second, of the great toe with the first phalanx, and of the other toes with the first and third phalanges; and the third, with the second row.

Attachment of Muscles.—To *twenty-three*; to the *first phalanges*; *great toe,* the innermost tendon of the extensor brevis digitorum, abductor pollicis, adductor pollicis, flexor brevis pollicis, and transversus pedis; *second toe,* first dorsal and first palmar interosseous and lumbricalis; *third toe,* second dorsal and second palmar interosseous and lumbricalis; *fourth toe,* third dorsal and third palmar interosseous and lumbricalis; *fifth toe,* fourth dorsal interosseous, abductor minimi digiti, flexor brevis minimi digiti, and lumbricalis. *Second phalanges;* *great toe,* extensor longus pollicis, and flexor longus pollicis; *other toes,* one slip of the common tendon of the extensor longus digitorum, and extensor brevis digitorum, and flexor brevis digitorum. *Third phalanges;* two slips of the common tendon of the extensor longus and extensor brevis digitorum, and the flexor longus digitorum.

SESAMOID BONES.—These are small osseous masses, developed in those tendons which exert a certain degree of force upon the surface over which they glide, or where, by continued pressure and friction, the tendon would become a source of irritation to neighbouring parts, as to joints. The best example of a sesamoid bone is the patella, developed in the common tendon of the quadriceps extensor, and resting upon the front of the knee-joint. Besides the patella, there are four pairs of sesamoid bones included in the number of pieces which compose the skeleton, two upon the metacarpo-phalangeal articulation of each thumb, and existing in the tendons of insertion of the flexor brevis pollicis, and two upon the corresponding joint in the foot, in the tendons of the muscles inserted into the base of the first phalanx. In addition to these there is often a sesamoid bone upon the metacarpo-phalangeal joint of the little finger, and upon the corresponding joint in the foot, in the tendons inserted into the base of the first phalanx; there is one also in the tendon of the peroneus longus muscle, where it glides through the groove in the cuboid bone; sometimes in the tendons, as they wind around the inner and outer malleolus, and occasionally in the psoas and iliacus, where they glide over the body of the os pubis.

The bones of the tympanum, belonging to the apparatus of hearing, will be described in the section upon the ear.

CHAPTER II.

ON THE LIGAMENTS.

THE bones are variously connected with each other in the construction of the skeleton, and the connection between any two bones constitutes a joint or articulation. If the joint be immovable, the surfaces of the bones are applied in direct contact ; but if motion be intended, the opposing surfaces are expanded and coated by an elastic substance, named cartilage ; a fluid secreted by a membrane closed on all sides lubricates their surface, and they are firmly held together by means of short bands of glistening fibres, which are called ligaments (ligare, to bind). The study of the ligaments is named syndesmology (σὺν together, δεσμὸς bond), which, with the anatomy of the articulations, forms the subject of the present chapter.

The forms of articulation met with in the human frame may be considered under three classes :—Synarthrosis, Amphi-arthrosis and Diarthrosis.

SYNARTHROSIS (σὺν, ἄρθρωσις articulation) is expressive of the fixed form of joint in which the bones are immovably connected with each other. The kinds of synarthrosis are four in number. 1. *Sutura*. 2. *Harmonia*. 3. *Schindylesis*. 4. *Gomphosis*. The characters of the three first have been explained in the preceding chapter, p. 42. The fourth, Gomphosis (γόμφος, a nail) is expressive of the insertion of one bone into another, in the same manner that a nail is fixed into a board ; this is illustrated in the articulation of the teeth with the alveoli of the maxillary bones.

AMPHI-ARTHROSIS (ἀμφὶ both, ἄρθρωσις) is a joint intermediate in aptitude for motion between the immovable synarthrosis and the movable diarthrosis. It is constituted by the approximation of surfaces partly coated with cartilage lined by synovial membrane, and partly connected by interosseous ligaments, or by the intervention of an elastic fibro-cartilage which adheres to the ends of both bones. Examples of this articulation are seen in the union between the bodies of the vertebræ, of the sacrum with the coccyx, of the two first pieces of the sternum, the sacro-iliac and pubic symphyses (συν, φυεῖν to grow together).

DIARTHROSIS (διὰ through, ἄρθρωσις) is the movable articulation, which constitutes by far the greater number of the joints of the body. The degree of motion in this class has given rise to a subdivision into three genera, Arthrodia, Ginglymus, and Enarthrosis.

Arthrodia is the movable joint in which the extent of motion is slight and limited, as in the articulation of the clavicle, of the ribs, articular processes of the vertebræ, axis with the atlas, radius with the ulna, fibula with the tibia, carpal and metacarpal, tarsal and metatarsal bones.

Ginglymus (γιγγλυμὸς, a hinge), or hinge-joint, is the movement of bones upon each other in two directions only, viz. forwards and backwards ; but the degree of motion may be very considerable. The instances of this form of joint are numerous ; they comprehend the elbow, wrist, metacarpo-phalangeal and phalangeal joints in the upper extremity ; and the knee, ankle, metatarso-phalangeal and phalangeal joints in the lower extremity. The lower jaw may also be admitted into this category, as partaking more of the character of the hinge-joint than of the less movable arthrodia.

The form of the ginglymoid joint is somewhat quadrilateral, and each of its four sides is provided with a ligament, which is named from its position, *anterior, posterior, internal,* or *external lateral.* The *lateral ligaments* are thick and strong, and are the chief bond of union between the bones. The *anterior* and *posterior* are thin and loose in order to permit the required extent of movement.

Enarthrosis (ἐν in, ἄρθρωσις) is the most extensive in its range of motion of all the movable joints. From the manner of connection and form of the bones in this articulation, it is called the ball and socket joint. There are three instances in the body, viz. the hip, the shoulder, and the articulation of the metacarpal bone of the thumb with the trapezium.

The ball and socket joint has a circular form ; and, in place of the four distinct ligaments of the ginglymus, is enclosed in a bag of ligamentous membrane, called a *capsular ligament.*

The kinds of articulation may probably be conveyed in a more satisfactory manner in the tabular form, thus,

		Examples.
Synarthrosis.	Sutura	bones of the skull.
	Harmonia . . .	superior maxillary bones.
	Schindylesis . .	vomer with rostrum.
	Gomphosis . .	teeth with alveoli.

Amphi-arthrosis . Bodies of the vertebræ . Symphyses.

Diarthrosis.	Arthrodia . . .	carpal and tarsal bones.
	Ginglymus . . .	elbow, wrist, knee, ankle.
	Enarthrosis . .	hip, shoulder.

The motions permitted in joints may be referred to four heads, viz. 1. Gliding. 2. Angular movement. 3. Circumduction. 4. Rotation.

1. *Gliding* is the simple movement of one articular surface upon another, and exists to a greater or less extent in all the joints. In the least movable joints, as in the carpus and tarsus, this is the only motion which is permitted.

2. *Angular Movement* may be performed in four different directions, either forwards and backwards, as in flexion and extension ; or inwards and outwards, constituting adduction and abduction. Flexion and extension are illustrated in the ginglymoid joint, and exist in a large proportion of the joints of the body. Adduction and abduction conjoined with flexion and extension, are met with only in the most movable joints, as in the shoulder and hip.

3. *Circumduction* can be performed only in the shoulder and hip joints ; it consists in the slight degree of motion which takes place in the head of a bone against its articular cavity, while the extremity of the limb is made to describe a large circle upon a plane surface.

4. *Rotation* is the movement of a bone upon its own axis, and is illustrated in the hip and shoulder, or better in the rotation of the cup of the radius, against the rounded articular surface of the humerus. Rotation is also observed in the movements of the atlas upon the axis, in which the odontoid process serves as a pivot around which the atlas turns.

The structures entering into the composition of a joint are bone, cartilage, fibro-cartilage, ligament, and synovial membrane.

Cartilage is an elastic and apparently homogeneous substance of a pearly whiteness, which forms the thin incrustation upon the articular surfaces of bones. Upon convex surfaces it is thickest in the centre, and thin towards the circumference, and presents upon concave surfaces an opposite arrangement. It is composed of a number of minute fibres placed perpendicularly to the surface, attached by one extremity to the bone, and forming by the other a smooth plane, covered by synovial membrane.

Fibro-cartilage, as expressed in its name, is a compound structure, consisting in the combination of fibrous and cartilaginous tissues in variable proportions. It is found in joints under three forms :—1. Of interarticular fibro-cartilages. 2. Of fibro-cartilages of circumference. 3. Of intervertebral substance.

The *interarticular fibro-cartilages* (menisci), composed chiefly of cartilage, are found in the articulations of the lower jaw, sternal and acromial end of the clavicle, knee, and wrist-joint. The triangular cartilage of the wrist is not admitted by Dr. Todd [*] among the fibro-cartilages, but is considered by him to be merely an extension of the cartilaginous incrustation of the inferior extremity of the radius.

The *fibro-cartilages of circumference* contain a large proportion of fibrous tissue ; they are situated upon the margins of the glenoid and cotyloid cavities, and serve to deepen those articulations, and at the same time protect the edges from injurious pressure.

The *intervertebral substance* is composed of concentric lamellæ of fibrous structure, surrounding, towards the centre, a soft cartilaginous

---

[*] Cyclopædia of Anatomy and Physiology ; article, Articulation.

and almost pulpy mass. The fibres of which the lamellæ are formed, interlace with each other obliquely; the intervening meshes being filled with a cartilaginous substance, and becoming larger towards the central pulp.

Ligament is composed of numerous straight fibres collected together, and arranged into short bands (fasciculi) of various breadth, or interwoven so as to form a broad layer which completely surrounds the articular extremities of the bones, and constitutes a capsular ligament.

All the ligaments of the joints consist of fibres of this kind, which are white, glistening and inelastic. But besides these there are other ligaments, which are composed of *yellow elastic tissue*, and serve to connect parts which are subject to frequent and considerable separation, as the arches of the vertebræ, where they form the ligamenta subflava.

The *synovial membrane* is a thin membranous layer, which invests the articular cartilages of the bones, and is thence reflected upon the surfaces of the ligaments which surround and enter into the composition of a joint. It resembles the serous membranes in being a shut sac, and secretes a transparent and viscous fluid, which is named synovia. Synovia is an alkaline fluid, containing albumen, which is coagulable at a boiling temperature. The continuation of this membrane over the surface of the articular cartilage, a much agitated question, has lately been decided by the interesting discoveries of Henle, who has ascertained the existence of an epithelium upon cartilage, identical with that secreted by the reflected portion of the membrane. In some of the joints the synovial membrane is pressed into the articular cavity by a cushion of fat, which serves the purpose of facilitating the movements of the surfaces. This mass was called by Havers the synovial gland, from an incorrect supposition that it was the source of the synovia. It is found in the hip and in the knee-joint. In the knee-joint, moreover, the synovial membrane forms folds, which are most improperly named ligaments,—as the mucous and alar ligaments,—the two latter being an appendage to the cushion of fat. Besides the synovial membranes entering into the composition of joints, there are numerous smaller sacs of a similar kind interposed between surfaces which move upon each other so as to cause friction, they are often associated with the articulations. These are the *bursæ mucosæ;* they are shut sacs, analogous in structure to synovial membranes, and secreting a similar synovial fluid.

ARTICULATIONS.

The joints may be arranged, according to a natural division, into those of the trunk, those of the upper extremity, and those of the lower extremity.

LIGAMENTS OF THE TRUNK.—The articulations of the trunk are divisible into nine groups, viz.—

1. Of the vertebral column.
2. Of the atlas, with the occipital bone.
3. Of the axis, with the occipital bone.
4. Of the atlas, with the axis.
5. Of the lower jaw.
6. Of the ribs, with the vertebræ.
7. Of the ribs, with the sternum, and with each other.
8. Of the vertebral column, with the pelvis.
9. Of the pelvis.

1. *Articulation of the vertebral Column.*—The ligaments connecting together the different pieces of the vertebral column, admit of the same arrangement with that of the vertebræ themselves.   Thus the ligaments

Of the *bodies* are the—Anterior common ligament.
Posterior common ligament.
Intervertebral substance.

Of the *arches,*—Ligamenta subflava.

Of the *articular processes,*—Capsular ligaments.
Synovial membranes.

Of the *spinous processes,*—Inter-spinous.
Supra-spinous.

Of the *transverse processes,*—Inter-transverse.

BODIES.—The *Anterior common ligament* is a broad and riband-like band of ligamentous fibres, extending along the front surface of the vertebral column, from the axis to the sacrum.   It is intimately

Fig. 38.*
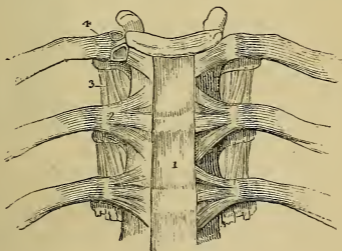

* The anterior ligaments of the vertebræ, and ligaments of the ribs.   1. The anterior common ligament.   2. The anterior costo-vertebral or stellate ligament.   3. The anterior costo-transverse ligament. 4. The interarticular ligament connecting the head of the rib to the intervertebral substance, and separating the two synovial membranes of this articulation.

H

connected with the intervertebral substances, and less closely with the bodies of the vertebræ.

This ligament is composed of three layers of fibres, which are closely interwoven with each other ; the *first layer* consists of short fibres, which cross the intervertebral substances from each vertebra to the next ; the fibres of the *second layer* pass from each vertebra to the third above or below it ; and those of the *third* or *superficial layer*, from each vertebra to the fourth or fifth vertebra above or below it.

The *posterior common ligament* lies upon the posterior surface of the bodies of the vertebræ, and extends from the axis to the sacrum. It is broad opposite the intervertebral substances, to which it is closely adherent ; and narrow and thick over the bodies of the vertebræ, from which it is separated by the communicating branches between the great spinal veins.

The *intervertebral substance* is a lenticular disc of fibro-cartilage, interposed between each of the vertebræ from the axis to the sacrum, and retaining them firmly in connection with each other. It differs in thickness in different parts of the column, and varies in depth at different points of its extent ; thus, it is thickest in the lumbar region, deepest in front in the cervical and lumbar regions, and behind in the dorsal region ; and contributes, in a great measure, to the formation of the natural curves of the vertebral column.

Fig. 39.*

ARCHES.—The *ligamenta subflava* are composed of yellow elastic tissue, and are situated between the arches of the vertebræ, from the axis to the sacrum. From the imbricated position of the laminæ they are attached to the posterior surface of the vertebra below, and to the anterior surface of the arch of the vertebra above, and are separated from each other at the middle line by a slight fissure. They counteract, by their elasticity, the efforts of the flexor muscles of the trunk ; and by preserving the upright position of the spine, limit the expenditure of muscular force.

----
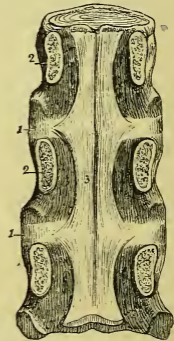

* A posterior view of the bodies of three dorsal vertebræ, connected by their intervertebral substance 1, 1. The laminæ (2) have been sawn away near to the bodies of the vertebræ, and the arches and processes removed, in order to show (3) the posterior common ligament. A part of one of the openings in the posterior surface of the vertebra, for the transmission of the vena basis vertebræ, is seen at 4, by the side of the narrow and unattached portion of the ligament.

ARTICULAR PROCESSES. — The ligaments of the articular processes of the vertebræ, are loose *capsules*, which surround the articulating surfaces. They are lined in their interior by *synovial membrane*, which is continued over the cartilaginous surfaces of the bones.

SPINOUS PROCESSES. — The *inter-spinous* ligaments are thin and membranous, and are extended between the spinous processes in the dorsal and lumbar regions.

The *supra-spinous* ligament (fig. 48) is a strong fibrous cord, which extends from the apex of the spinous process of the last cervical vertebra to the sacrum being attached to each spinous process in its course ; it is thickest in the lumbar region.

*Fig. 40.**

TRANSVERSE PROCESSES.—The *inter-transverse ligaments* are thin and membranous ; they are found only between the transverse processes of the lower dorsal vertebræ.

2. *Articulation of the Atlas with the Occipital bone.*—The ligaments of this articulation are *five* in number,—

> Two anterior occipito-atloid,
> Posterior occipito-atloid,
> Two capsular.

Of the two anterior ligaments one is a *rounded* cord, situated in the middle line, and superficially to the other. It is attached above, to the basilar process of the occipital bone ; and below, to the anterior tubercle of the atlas. The deeper ligament is a broad membranous layer, attached above, to the margin of the occipital foramen; and below, to the whole length of the anterior arch of the atlas.

The *posterior ligament* is also thin and membranous ; it is attached above, to the margin of the occipital foramen; and below, to the posterior arch of the atlas. It is closely adherent to the dura mater, by its inner surface ; and forms a ligamentous arch at each side, for the passage of the vertebral arteries.

The *capsular ligaments* are the thin and loose ligamentous capsules, which surround the synovial membranes of the articulations, between

---
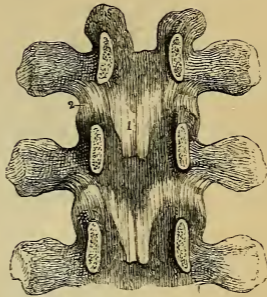

* An internal view of the arches of the vertebræ. To obtain this view the laminæ have been divided through their pedicles. 1. One of the ligamenta subflava. 2. The capsular ligament of one side.

*Fig. 41.**
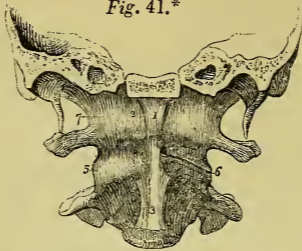

the condyles of the occipital bone and the superior articular processes
of the atlas, and serve as lateral ligaments to the articulation.

Fig. 42.†
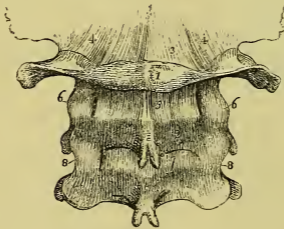

* An anterior view of the ligaments connecting the atlas, the axis,
and the occipital bone. A transverse section has been carried through
the base of the skull, dividing the basilar process of the occipital bone
and the petrous portions of the temporal bones. 1. The anterior
round occipito-atloid ligament. 2, 2. The anterior broad occipito-
atloid ligament. 3. The commencement of the anterior common liga-
ment. 4. The anterior atlo-axoid ligament, which is continuous in-
feriorly with the commencement of the anterior common ligament. 5.
One of the atlo-axoid capsular ligaments ; the one on the opposite side
(6) has been removed, to show the approximated surfaces of the
articular processes. 7. One of the occipito-atloid capsular ligaments.

† The posterior ligaments of the occipito-atloid, and atlo-axoid arti-

3. *Articulation of the Axis with the Occipital bone.*—The ligaments of this articulation are *three* in number,—

<div style="text-align:center">

Occipito-axoid,

Two odontoid.
</div>

The *occipito-axoid ligament* (apparatus ligamentosus colli) is a broad band, which covers in the odontoid process and its ligaments. It is attached below to the body of the axis, and is continuous with the posterior common ligament ; superiorly it is inserted by a broad expansion, into the basilar groove of the occipital bone. It is firmly connected opposite the body of the axis, with the dura mater.

<div style="text-align:center">

Fig. 43.*
</div>
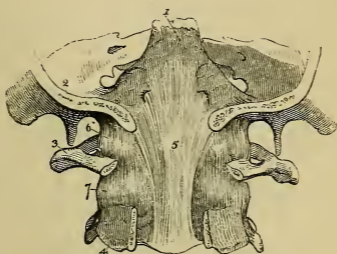

The *odontoid ligaments* (alar) are two short and thick fasciculi of fibres, that pass outwards from the apex of the odontoid process to the sides of the occipital foramen and condyles. A third and smaller fasciculus also proceeds from the apex of the odontoid process, to the anterior margin of the foramen magnum.

---

culations. 1. The atlas. 2. The axis. 3. The posterior ligament of the occipito-atloid articulation. 4, 4. The capsular ligaments of this articulation. 5. The posterior ligament of the atlo-axoid articulation. 6, 6. Its capsular ligaments. 7. The ligamentum subflavum passing between the axis and the third cervical vertebra. 8, 8. Their capsular ligaments.

* The upper part of the vertebral canal, opened from behind in order to show the occipito-axoid ligament. 1. The basilar portion of the sphenoid bone. 2. Section of the occipital bone. 3. The atlas, its posterior arch removed. 4. The axis, the posterior arch also removed. 5. The occipito-axoid ligament, rendered prominent at its middle by the projection of the odontoid process. 6. Capsular ligament between the atlas and condyle of the occipital bone. 7. Capsular ligament between the articulating processes of the atlas and axis.

4. *Articulation of the Atlas with the Axis.*—The ligaments of this articulation are *five* in number :—

Anterior atlo-axoid.	Two capsular.
Posterior atlo-axoid.	Transverse.

The *anterior ligament* consists of ligamentous fibres, which pass from the anterior tubercle and arch of the atlas to the base of the odontoid process and body of the axis, where they are continuous with the commencement of the anterior common ligament.

The *posterior ligament* is a membranous layer, passing between the posterior arch of the atlas and the laminæ of the axis.

The *capsular ligaments* surround the articular processes of the atlas and axis, and are provided with synovial membranes.

Fig. 44.*
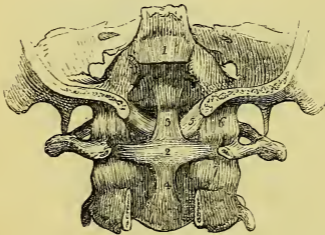

The *transverse ligament* is a strong ligamentous band, crossing the area of the ring of the atlas from a rough tubercle upon the inner surface of one articular process to the other. It serves to retain the odontoid process of the axis, in connection with the anterior arch of the atlas. As it crosses the odontoid process, some fibres are sent downwards to be attached to the body of the axis, and others pass upwards to be inserted into the basilar process of the occipital bone ;

---

* A posterior view of the ligaments connecting the atlas, the axis, and the occipital bone. The posterior part of the occipital bone has been sawn away, and the arches of the atlas and axis removed. 1. The superior part of the posterior occipito-axoid ligament, which has been cut away in order to show the ligaments beneath. 2. The transverse ligament of the atlas. 3, 4. The ascending and descending slips of the transverse ligament, which have obtained for it the title of cruciform ligament. 5. One of the odontoid ligaments. 6. One of the occipito-atloid capsular ligaments. 7. One of the atlo-axoid capsular ligaments.

hence the ligament has a cross-like appearance, and has been denominated *cruciform*. A synovial membrane is situated between the transverse ligament and the odontoid process ; and another between that process and the inner surface of the anterior arch of the atlas.

5. *Articulation of the Lower Jaw.*—The ligaments of this articulation are *three* in number ; to which may be added, as appertaining to the mechanism of the joint, an interarticular fibro-cartilage, and two synovial membranes :—

> External lateral,
> Internal lateral,
> Capsular.
>> Interarticular fibro-cartilage,
>> Two synovial membranes.

The *external lateral ligament* is a short and thick band of fibres, passing from the tubercle of the zygoma, to the external surface of the neck of the lower jaw.

Fig. 45.[*]
The *internal lateral ligament* is a thin band of ligamentous fibres extending from the extremity of the spinous process of the sphenoid bone to the margin of the dental foramen. It is pierced at its insertion, by the mylo-hyoidean nerve.

A triangular space is left between the internal lateral ligament and the neck of the jaw, in which are situated the internal maxillary artery and auricular nerve, and inferior dental artery and nerve.

---

* An external view of the articulation of the lower jaw. 1. The zygomatic arch. 2. The tubercle of the zygoma. 3. The ramus of the lower jaw. 4. The mastoid portion of the temporal bone. 5. The external lateral ligament. 6. The stylo-maxillary ligament.

Fig. 46.*

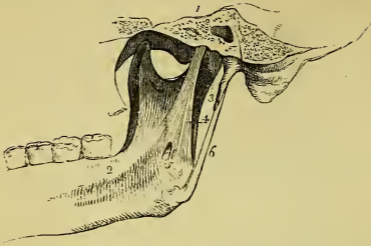

The *capsular ligament* is thin and loose, and completely surrounds the joint. It is lined upon its inner surface by the synovial membranes, and is firmly connected with the interarticular fibro-cartilage, which it serves to keep in its proper position.

The *interarticular fibro-cartilage* is a thin oval plate, thicker at the edges than in the centre, and placed horizontally between the head of the condyle of the lower jaw and the glenoid cavity. It is connected by its circumference with the capsular ligament, and is sometimes incomplete in the centre. It divides the joint into two distinct cavities, one above and the other below the cartilage, which are each lined by a synovial membrane ; hence *the two synovial membranes.*

Besides the lower jaw, there are several other joints provided with a complete interarticular fibro-cartilage, and, consequently, with two synovial membranes ; they are, the *sterno-clavicular articulation*, the *acromio-clavicular*, and the *articulation of the ulna* with the *cuneiform bone.*

The interarticular fibro-cartilages of the *knee-joint* are partial, and there is but one synovial membrane.

The articulations of the heads of the ribs with the vertebræ have two synovial membranes, separated by an interarticular ligament without fibro-cartilage.

---

* An internal view of the articulation of the lower jaw. 1. A section through the petrous portion of the temporal bone and spinous process of the sphenoid. 2. An internal view of the ramus, and part of the body of the lower jaw. 3. The internal portion of the capsular ligament. 4. The internal lateral ligament. 5. A small interval at its insertion through which the mylo-hyoidean nerve passes. 6. The stylo-maxillary ligament.

*Fig. 47.**
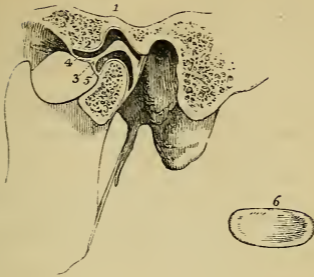

6. *Articulation of the Ribs with the Vertebræ.*—The ligaments of these articulations are divisible into two groups:—1. Those connecting the *head of the rib* with the *vertebræ;* and, 2. Those connecting the *neck* and *tubercle of the rib* with the *transverse processes.* They are,

<div style="text-align:center">

1st *Group.*

Anterior costo-vertebral or stellate,
Capsular,
Interarticular ligament.
Two synovial membranes.

2nd *Group.*

Anterior costo-transverse,
Middle costo-transverse,
Posterior costo-transverse.

</div>

The *anterior costo-vertebral* or *stellate ligament* (fig. 38) consists of three short bands of ligamentous fibres that radiate from the anterior part of the head of the rib. The *superior band* passes upwards, and is attached to the vertebra above; the *middle fasciculus* is attached to the intervertebral substance; and the *inferior,* to the vertebra below.

In the *first,* *eleventh* and *twelfth* ribs, the three fasciculi are attached to the body of the corresponding vertebra.

---

* In this sketch a section has been carried through the joint, in order to show the natural position of the interarticular fibro-cartilage. 1. The glenoid fossa. 2. The eminentia articularis. 3. The interarticular fibro-cartilage. 4. The superior synovial cavity. 5. The inferior synovial cavity. 6. An interarticular fibro-cartilage, removed from the joint, in order to show its oval and concave form.

The *capsular ligament* is a very thin layer of ligamentous fibres surrounding the joint in the interval left by the anterior ligament; it protects the synovial membranes.

The *interarticular ligament* passes between the sharp crest on the head of the rib and the intervertebral substance. It divides the joint into two cavities, which are each furnished with a separate *synovial membrane.* The *first, eleventh,* and *twelfth* ribs have no interarticular ligament, and consequently but one synovial membrane.

The *anterior costo-transverse ligament* is a broad band composed of several fasciculi, which ascend from the crest upon the neck of the rib, to the transverse process immediately above.

The *middle costo-transverse ligament* is an interosseous ligament, passing directly between the posterior surface of the neck of the rib, and the transverse process against which it rests.

The *posterior costo-transverse ligament* is a small but strong fasciculus, passing from the tubercle of the rib, to the apex of the transverse process. The articulation between the tubercle of the rib and the transverse process is provided with a small synovial membrane.

Fig. 48.*

There is no anterior costo-transverse ligament to the first rib; and no posterior costo-transverse to the eleventh and twelfth ribs.

7. Articulation of the Ribs with the Sternum, and with each other. — The ligaments of the costo-sternal articulations are,

Anterior costo-sternal,
Posterior costo-sternal.

The *anterior costo-sternal ligament* is a thin band of ligamentous fibres, that passes in a radiated direction from the extremity of the costal cartilage to the anterior surface of the sternum, and intermingles its fibres with those of the ligament of the opposite side.
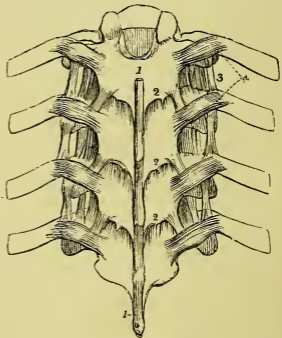

* A posterior view of a part of the thoracic portion of the vertebral column, showing the ligaments connecting the vertebræ with each other and the ribs with the vertebræ. 1. The supra-spinous ligament. 2, 2. The ligamenta subflava, connecting the laminæ. 3. The anterior costo-transverse ligament. 4. The posterior costo-transverse ligaments.

The *posterior costo-sternal ligament* is much smaller than the anterior, and consists of only a thin fasciculus of fibres situated on the posterior surface of the articulation.

This articulation is provided with a synovial membrane.

The cartilage of the *first* rib is usually continuous with the sternum, and has no synovial membrane; that of the second rib has an interarticular ligament, with two synovial membranes.

The *sixth*, *seventh*, and *eighth*, and sometimes the *fifth* and *ninth* costal cartilages, have articulations with each other, and a perfect synovial capsule. They are connected by ligamentous fibres which pass from one cartilage to the other, *external* and *internal ligaments*.

The *ninth* and *tenth* are connected at their extremities by ligamentous fibres, but have no synovial membranes.

8. *Articulation of the Vertebral Column with the Pelvis.*—The last lumbar vertebra is connected with the sacrum by the same ligaments with which the various vertebræ are connected to each other; viz. the anterior and posterior common ligaments, intervertebral substance, ligamenta subflava, capsular ligaments, and inter and supra-spinous ligaments.

There are only *two* proper ligaments connecting the vertebral column with the pelvis; they are, the

<div style="text-align:center">

Lumbo-sacral,
Lumbo-iliac.

</div>

The *lumbo-sacral ligament* is a thick triangular fasciculus of ligamentous fibres, connected above, with the transverse process of the last lumbar vertebra; and below, with the upper border of the sacrum.

The *lumbo-iliac ligament* passes from the apex of the transverse process of the last lumbar vertebra to that part of the crest of the ilium which surmounts the sacro-iliac articulation.

9. The *Articulations of the Pelvis.*—The ligaments belonging to the articulations of the pelvis are divisible into four groups :—1. Those connecting the *sacrum* and *ilium*; 2. those passing between the *sacrum* and *ischium*; 3. between the *sacrum* and *coccyx*; and 4. between the two pubic bones.

<div style="margin-left:2em">

1st, *Between the sacrum and ilium.*
    Sacro-iliac anterior,
    Sacro-iliac posterior.

2nd, *Between the sacrum and ischium.*
    Sacro-ischiatic anterior (*short*),
    Sacro-ischiatic posterior (*long*).

3rd, *Between the sacrum and coccyx.*
    Sacro-coccygean anterior,
    Sacro-coccygean posterior.

4th, *Between the ossa pubis.*
    Anterior pubic,
    Posterior pubic,

</div>

Superior pubic,
Sub-pubic,
Interosseous fibro-cartilage.

1. *Between the Sacrum and Ilium.*—The *anterior sacro-iliac liga-ment* consists of numerous short ligamentous fibres, passing from bone to bone on the anterior surface of the joint.

Fig. 49.*
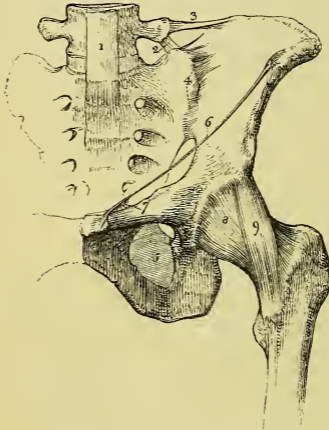

The *posterior sacro-iliac or interosseous ligament* is composed of strong ligamentous fibres, which pass horizontally between the rough surfaces, on the *posterior half* of the sacro-iliac articulation, and con-stitute the principal bond of connection between the sacrum and the ilium. One fasciculus of this ligament, longer and larger than the rest, is distinguished from its direction, by the name of the *oblique*

---

* The ligaments of the pelvis and hip-joint. 1. The lower part of the anterior common ligament of the vertebræ, extending downwards over the front of the sacrum. 2. The lumbo-sacral ligament. 3. The lumbo-iliac ligament. 4. The anterior sacro-iliac ligaments. 5. The obturator membrane. 6. Poupart's ligament. 7. Gimbernat's liga-ment. 8. The capsular ligament of the hip-joint. 9. The ilio-femo-ral or accessory ligament.

sacro-iliac ligament. It is attached by one extremity, to the posterior superior spine of the ilium; and by the other, to the posterior surface of the third piece of the sacrum.

The surfaces of the two bones forming the sacro-iliac articulation, are partly covered with cartilage, and partly rough and connected by the interosseous ligament. The *anterior or auricular half* is coated with cartilage, which is thicker on the sacrum than on the ilium. The surface of the cartilage is irregular, and provided with a very delicate synovial membrane, which cannot be demonstrated in the adult; but is apparent in the young subject, and in the female during pregnancy.

Fig. 50.*

---
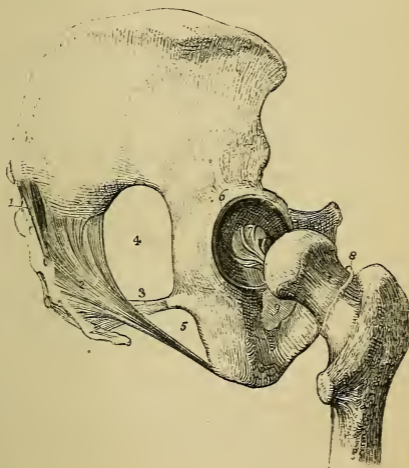

* Ligaments of the pelvis and hip-joint. The view is taken from the side. 1. The oblique sacro-iliac ligament. The other fasciculi of the posterior sacro-iliac ligaments are not seen in this view of the pelvis. 2. The posterior sacro-ischiatic ligament. 3. The anterior sacro-ischiatic ligament. 4. The great sacro-ischiatic foramen. 5. The lesser sacro-ischiatic foramen. 6. The cotyloid ligament of the acetabulum. 7. The ligamentum teres. 8. The cut edge of the capsular ligament, showing its extent posteriorly as compared with its anterior attachment. 9. The obturator membrane only partly seen.

2. *Between the Sacrum and Ischium.*—The *anterior sacro-ischiatic ligament* is triangular in form; it is attached by its apex to the spine of the ischium; and by its broad extremity to the side of the sacrum and coccyx.

The *posterior sacro-ischiatic ligament*, considerably larger and more posterior than the preceding, is narrower in the middle than at each extremity. It is attached by its smaller end, to the inner margin of the tuberosity and ramus of the ischium, where it forms a falciform process, which protects the internal pudic artery, and is continuous with the obturator fascia. By its larger extremity it is inserted into the side of the coccyx, sacrum, and posterior inferior spine of the ilium.

It forms a part of the lateral boundary of the perineum and is pierced by the coccygeal artery. The two ligaments convert the sacro-ischiatic notches into foramina.

3. *Between the Sacrum and Coccyx.*—The *anterior sacro-coccygean ligament* is a thin fasciculus passing from the anterior surface of the sacrum to the front of the coccyx.

The *posterior sacro-coccygean ligament* is a thick ligamentous layer, which completes the lower part of the sacral canal, and connects the sacrum with the coccyx posteriorly, extending as far as the apex of the latter bone.

Between the two bones is a thin disc of soft intervertebral substance. In females there is frequently a small synovial membrane.

The ligaments connecting the different pieces of the coccyx consist of a few scattered *anterior* and *posterior* fibres, and a thin disc of intervertebral substance; they exist only in the young subject.

4. *Between the Ossa Pubis.*—The *anterior pubic ligament* is composed of ligamentous fibres, which pass obliquely across the union of the two bones from side to side, and form an interlacement in front of the symphysis.

The *posterior pubic ligament* consists of a few irregular fibres uniting the pubic bones posteriorly.

The *superior pubic ligament* is a thick band of fibres connecting the angles of the pubic bones superiorly, and filling the inequalities upon the surface of the bones.

The *sub-pubic ligament* is a thick arch of fibres connecting the two bones inferiorly, and forming the upper boundary of the pubic arch.

The *interosseous fibro-cartilage* unites the two surfaces of the pubic bones, in the same manner that the intervertebral substance connects the bodies of the vertebræ. It resembles the intervertebral substance also in being composed of concentric layers, which are more dense towards the surface than near the centre. It is broad in front, and narrow behind. A thin synovial membrane is sometimes found in the posterior half of the articulation.

The *obturator ligament* or *membrane* is not a ligament of articulation, but simply a tendino-fibrous membrane stretched across the ob-

turator foramen. It gives attachment by its surfaces, to the two obtu-rator muscles ; and leaves a space in the upper part of the foramen, for the passage of the obturator vessels and nerve.

LIGAMENTS OF THE UPPER EXTREMITY.

The *Ligaments of the upper extremity* may be arranged in the order of the articulations between the different bones ; they are, the

1. Sterno-clavicular articulation.
2. Scapulo-clavicular articulation.
3. Ligaments of the scapula.
4. Shoulder joint.
5. Elbow joint.
6. Radio-ulnar articulation.
7. Wrist joint.
8. Articulation between the carpal bones.
9. Carpo-metacarpal articulation.
10. Metacarpo-phalangeal articulation.
11. Articulation of the phalanges.

1. *Sterno-clavicular Articulation.*—The ligaments of this articulation are,

> Anterior sterno-clavicular,
> Posterior sterno-clavicular,
> Inter-clavicular,
> Costo-clavicular (*rhomboid*),
> > Interarticular fibro-cartilage,
> > Two synovial membranes.

The *anterior sterno-clavicular ligament* is a broad ligamentous layer, covering the anterior aspect of the articulation.

The *posterior sterno-clavicular ligament* is a broad fasciculus, cover-ing its posterior surface.

The *inter-clavicular ligament* is a cord-like band which crosses from the extremity of one clavicle to the other, and is closely connected with the upper border of the sternum.

The *costo-clavicular ligament* (*rhomboid*) is a thick fasciculus of fibres, connecting the sternal extremity of the clavicle with the cartilage of the first rib. It is situated obliquely between the rib and the under surface of the clavicle. The rupture of the rhomboid ligament in dislocation of the sternal end of the clavicle, gives rise to the de-formity peculiar to this accident.

The *interarticular fibro-cartilage* is nearly circular in form, and thicker at the edges than in the centre. It is attached above, to the clavicle ; and below, to the cartilage of the first rib ; and divides the joint into two cavities, which are lined by distinct *synovial membranes.* This cartilage is sometimes pierced through its centre, and not un-frequently absorbed to a greater or less extent, particularly at its lower part.

Fig. 51.*
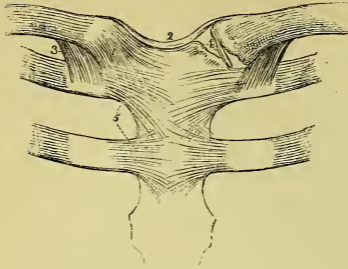

2. *Scapulo-clavicular Articulation.*— The ligaments of the scapular end of the clavicle are, the

> Superior acromio-clavicular,
> Inferior acromio-clavicular,
> Coraco-clavicular (*trapezoid* and *conoid*),
>   Interarticular fibro-cartilage,
>   Two synovial membranes.

The *superior acromio-clavicular ligament* is a thin plane of fibres passing between the extremity of the clavicle and the acromion, upon the upper surface of the joint.

The *inferior acromio-clavicular ligament* is a thin plane situated upon the under surface.

The *coraco-clavicular ligament* (*trapezoid, conoid*) is a thick fasciculus of ligamentous fibres, passing obliquely between the base of the coracoid process and the under surface of the clavicle, and holding the end of the clavicle in firm connection with the scapula. When seen from *before*, it has a quadrilateral form: hence it is named *trapezoid*: and, examined from *behind*, it has a triangular form, the base being upwards ; hence another name, *conoid*.

The *inter-articular fibro-cartilage* is often indistinct, from having partial connections with the fibro-cartilaginous surfaces of the two

---

* The ligaments of the sterno-clavicular and costo-sternal articulations. 1. The anterior sterno-clavicular ligament. 2. The inter-clavicular ligament. 3. The costo-clavicular or rhomboid ligament, seen on both sides. 4. The inter-articular fibro-cartilage, brought into view by the removal of the anterior and posterior ligaments. 5. The anterior costo-sternal ligaments of the first and second ribs.

bones between which it is placed, and not unfrequently absent. The *synovial membranes* are very delicate.

3. The *Proper ligaments of the Scapula* are, the

<div style="text-align:center">Coraco-acromial,
Transverse.</div>

The *coraco-acromial ligament* is a broad and thick band, which is attached to the coracoid and acromial processes of the scapula, and forms a protecting arch over the shoulder joint.

The *transverse* or *coracoid ligament* is a narrow fasciculus which crosses the notch in the upper border of the scapula, from the base of the coracoid process, and converts it into a foramen.

*Fig. 52.**

---
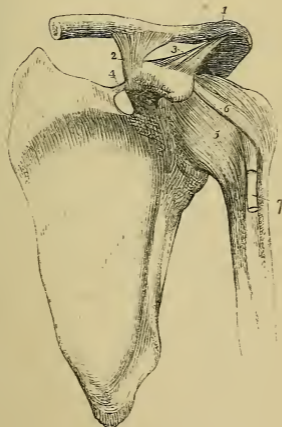

* The ligaments of the scapula and shoulder joint. 1. The superior acromio-clavicular ligament. 2. The coraco-clavicular ligament. 3. The coraco-acromial ligament. 4. The transverse ligament. 5. The capsular ligament. 6. The coraco-humeral ligament. 7. The long tendon of the biceps escaping from the capsular ligament, and entering the bicipital groove.

I

4. *Shoulder Joint.* —— The scapulo-humeral articulation is an enarthrosis, or ball and socket joint—its ligaments are, the

> Capsular,
> Coraco-humeral,
> Glenoid.

The *capsular ligament* completely encircles the articulating head of the scapula and the head of the humerus, and is attached to the neck of each bone. It is thick above, where resistance is most required, and is strengthened by the tendons of the supra-spinatus, infra-spinatus, teres minor, and subscapularis muscles: below it is thin and loose. The capsule is incomplete at the point of contact with the tendons, so that they obtain upon their inner surface a covering of synovial membrane.

Fig. 53.*

The *coraco-humeral ligament* is a broad band which descends obliquely from the border of the coracoid process to the neck of the humerus, and serves to strengthen the superior and anterior part of the capsular ligament.

The *glenoid ligament* is the prismoid band of fibro-cartilage, which is attached around the margin of the glenoid cavity for the purposes of protecting its edges, and deepening its cavity. It divides superiorly into two slips which are continuous with the long tendon of the biceps; hence the ligament is frequently described as being formed by the splitting of that tendon. The cavity of the articulation is traversed by the long tendon of the biceps, which is enclosed in a sheath of synovial membrane in its passage through the joint.

The muscles immediately surrounding the shoulder joint are the subscapularis, supraspinatus, infraspinatus, teres minor, long head of the triceps and deltoid; the long tendon of the biceps is within the capsular ligament.

---
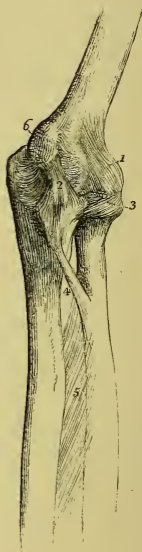

* An internal view of the ligaments of the elbow joint. 1. The anterior ligament. 2. The internal lateral ligament. 3. The orbicular ligament. 4. The oblique ligament. 5. The interosseous ligament. 6. The internal condyle of the humerus, which conceals the posterior ligament.

5. *Elbow Joint.*—The elbow is a ginglymoid articulation ; its ligaments are *four* in number : —

<div style="text-align:center">
Anterior,
Posterior,
Internal lateral,
External lateral.
</div>

Fig. 54.*

The *anterior ligament* is a broad and thin membranous layer, descending from the anterior surface of the humerus, immediately above the joint, to the coronoid process of the ulna and orbicular ligament.

The *posterior ligament* is a broad and loose fold passing between the posterior surface of the humerus and the anterior surface of the base of the olecranon.

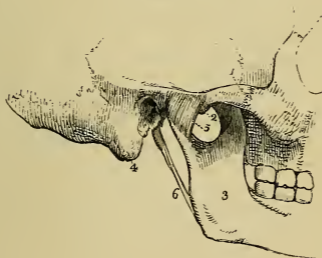

The *internal lateral ligament* is a thick triangular layer, attached above, by its apex, to the internal condyle of the humerus ; and below, by its expanded border, to the margin of the greater sigmoid cavity of the ulna, extending from the coronoid process to the olecranon.

The *external lateral ligament* is a strong and narrow band, which descends from the external condyle of the humerus, to be inserted into the orbicular ligament.

The *synovial membrane* is extensive, and is reflected from the cartilaginous surfaces of the bones upon the inner surface of the ligaments. It surrounds inferiorly the head of the radius, and forms an articulating sac between it and the lesser sigmoid notch.

The muscles immediately surrounding, and in contact with, the elbow joint, are the brachialis anticus, pronator radii teres, flexor sublimis digitorum, flexor carpi ulnaris, extensor carpi radialis brevior, extensor communis digitorum, extensor carpi ulnaris, anconeus, supinator brevis, and triceps.

---
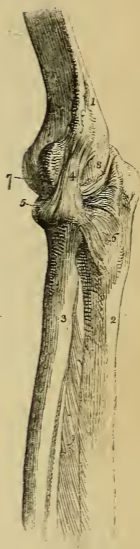

* An external view of the elbow-joint. 1. The humerus. 2. The ulna. 3. The radius. 4. The external lateral ligament inserted inferiorly into (5), the orbicular ligament. 6. The posterior extremity of the orbicular ligament, spreading out at its insertion into the ulna. 7. The anterior ligament, scarcely apparent in this view of the articulation. 8. The posterior ligament, thrown into folds by the extension of the joint.

6. The *Radio-ulnar Articulation.*—The radius and ulna are firmly held together by ligaments which are connected with both extremities of the bones, and with the shaft; they are, the

Orbicular,	Anterior inferior,
Oblique,	Posterior inferior,
Interosseous,	Interarticular fibro-cartilage.

The *Orbicular ligament* (*annular, coronary*) is a firm band that surrounds the head of the radius, and is attached by each end to the extremities of the lesser sigmoid cavity. It is lined on its inner surface by the synovial membrane of the elbow joint, and gives attachment to the external lateral ligament of that articulation.

The rupture of this ligament permits of the dislocation of the head of the radius.

The *oblique ligament* is a narrow slip of ligamentous fibres, descending obliquely from the base of the coronoid process of the ulna to the side of the radius.

The *interosseous ligament* is a broad and thin plane of ligamentous fibres passing obliquely from the sharp ridge on the radius to that on the ulna. It is perforated at its lower part for the passage of the anterior interosseous artery. The posterior interosseous artery passes backwards between the oblique and upper border of the interosseous ligament.

The *anterior inferior ligament* is a thin fasciculus of fibres, passing transversely between the radius and ulna.

The *posterior inferior ligament* is also thin and loose, and has the same disposition on the posterior surface of the articulation.

The *interarticular,* or *triangular fibro-cartilage,* acts the part of a ligament between the lower extremities of the radius and ulna. It is attached by its apex to the inner surface of the styloid process of the ulna, and by its base to the edge of the radius. This fibro-cartilage is lined upon its upper surface by a synovial membrane, which forms a duplicature between the radius and ulna, and is called the *membrana sacciformis.* By its lower surface it enters into the articulation of the wrist-joint.

7. *Wrist Joint.*— The wrist is a ginglymoid articulation; its ligaments are *four* in number.

Anterior,	Internal lateral,
Posterior,	External lateral.

The *anterior ligament* is a broad membranous layer, which passes between the lower part of the radius, and the scaphoid, semilunar, and cuneiform bones.

The *posterior ligament,* also thin and loose, passes between the posterior surface of the radius, and the posterior surface of the semilunar and cuneiform bones.

The *internal lateral ligament* extends from the styloid process of the ulna to the cuneiform and pisiform bone.

The *external lateral ligament* is attached by one extremity to the

styloid process of the radius, and
by the other to the side of the
scaphoid bone and trapezium.

The *synovial membrane* of the
wrist joint lines the under surface
of the radius and interarticular
fibro-cartilage above, and the first
row of bones of the carpus below.

8. *Articulations between the
Carpal Bones.* — These are arth-
rodial joints, with the exception
of the conjoined head of the os
magnum and unciform, which is
received into a cup formed by
the scaphoid, semilunar, and cu-
neiform bones, and constitutes
an enarthrosis.   The ligaments
are,

> Dorsal,
> Palmar,
> Interosseous,
> Anterior annular.

The *dorsal ligaments* are liga-
mentous bands, that pass from
bone to bone in every direction,
upon the dorsal surface of the
carpus.
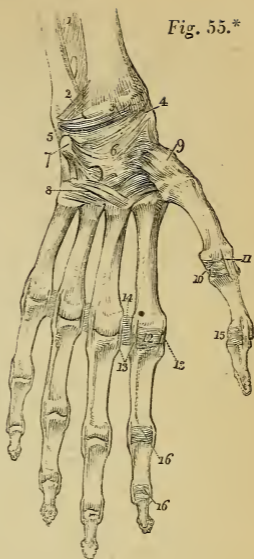

Fig. 55.*

* The ligaments of the anterior aspect of the wrist and hand.
1. The lower part of the interosseous membrane. 2. The anterior
inferior radio-ulnar ligament.   3. The anterior ligament of the wrist
joint.   4. Its external lateral ligament.   5. Its internal lateral liga-
ment.   6. The palmar ligaments of the carpus. 7. The pisiform bone,
with its ligaments.   8. The ligaments connecting the second range of
carpal bones with the metacarpal, and the metacarpal with each other.
9. The capsular ligament of the carpo-metacarpal articulation of the
thumb. 10. Anterior ligament of the metacarpo-phalangeal articulation
of the thumb. 11. One of the lateral ligaments of that articulation.
12. Anterior ligament of the metacarpo-phalangeal articulation of the
index finger ; these ligaments have been removed in the other fingers.
13. Lateral ligaments of the same articulation ; the corresponding liga-
ments are seen in the other articulations.   14. Transverse ligament con-
necting the heads of the metacarpal bones of the index and middle fin-
gers ; the same ligament is seen between the other fingers. 15. Anterior
and one lateral ligament of the phalangeal articulation of the thumb.
16. Anterior and lateral ligaments of the phalangeal articulations of the
index finger ; the anterior ligaments are removed in the other fingers.

The *palmar ligaments* are fasciculi of the same kind, having the like disposition upon the palmar surface.

The *interosseous ligaments* are situated between the adjoining bones in each range : in the upper range they close the upper part of the spaces between the scaphoid, semilunar, and cuneiform bones ; in the lower range they connect the os magnum on the one side to the unciform, on the other to the trapezoides, and leave intervals through which the synovial membrane is continued to the bases of the metacarpal bones.

The *anterior annular ligament* is a firm ligamentous band, which connects the bones of the two sides of the carpus. It is attached by one extremity to the trapezium and scaphoid, and by the other to the unciform process of the unciforme and the base of the pisiform bone, and forms an arch over the anterior surface of the carpus, beneath which the tendons of the long flexors and median nerve pass into the palm of the hand.

The *articulation of the pisiform bone* with the cuneiform, is provided with a distinct synovial membrane, which is protected by fasciculi of ligamentous fibres, which form a kind of capsule around the joint ; they are inserted into the cuneiforme, unciforme, and base of the metacarpal bone of the little finger.

Synovial Membranes.—There are *five* synovial membranes entering into the composition of the articulations of the carpus :—

The *first* is situated between the lower end of the ulna and the interarticular fibro-cartilage ; it is called *sacciform,* from forming a sacculus between the lateral articulation of the ulna with the radius.

The *second* is situated between the lower surface of the radius and interarticular fibro-cartilage *above,* and the first range of bones of the carpus *below.*

The *third* is the most extensive of the synovial membranes of the wrist ; it is situated between the two rows of carpal bones, and passes between the bones of the second range, to invest the carpal extremities of the four metacarpal bones of the fingers.

The *fourth* is the synovial membrane of the articulation of the metacarpal bone of the thumb with the trapezium.

The *fifth* is situated between the pisiform and cuneiform bones.

9. The *Carpo-metacarpal Articulation.*—The second row of bones of the carpus articulates with the metacarpal bones of the four fingers by *dorsal* and *palmar* ligaments ; and the metacarpal bone of the thumb with the trapezium by a true *capsular ligament.*

The *dorsal ligaments* pass from the second range of carpal to the metacarpal bones.

The *palmar ligaments* are arranged upon the same plan on the palmar surface.

The *synovial membrane* is a continuation of the great synovial membrane of the two rows of carpal bones.

The *capsular ligament* of the thumb is one of the three true capsular

ligaments of the skeleton; the other two being the shoulder-joint and hip-joint. The articulation has a proper *synovial membrane*.

Fig. 56.*
The *metacarpal bones* of the four fingers are firmly connected at their bases by means of dorsal and palmar ligaments, which extend transversely from one bone to the other, and by interosseous ligaments which pass between their contiguous surfaces. Their lateral articular

---

* A diagram showing the disposition of the five synovial membranes of the wrist joint. 1. The sacciform membrane. 2. The second synovial membrane. 3, 3. The third, or large synovial membrane. 4. The synovial membrane between the pisiform bone and the cuneiforme. 5. The synovial membrane of the metacarpal articulation of the thumb. 6. The lower extremity of the radius. 7. The lower extremity of the ulna. 8. The interarticular fibro-cartilage. S. The scaphoid bone. L. The semilunare. C. The cuneiforme; the interosseous ligaments are seen passing between these three bones and separating the articulation of the wrist (2) from the articulation of the carpal bones (3). P. The pisiforme. T. The trapezium. T^2. The trapezoides. M. The os magnum. U. The unciforme; interosseous ligaments are seen connecting the os magnum with the trapezoides and unciforme. 9. The base of the metacarpal bone of the thumb. 10, 10. The bases of the other metacarpal bones.

facets are lined by a reflection of the great synovial membrane of the two rows of carpal bones.

10. *Metacarpo-phalangeal Articulation.*—The metacarpo-phalangeal articulation is a ginglymoid joint : its ligaments are four in number,

<div align="center">

Anterior,

Two lateral,

Transverse.

</div>

The *anterior ligaments* are thick and fibro-cartilaginous, and form part of the articulating surface of the joints.

The *lateral ligaments* are strong narrow fasciculi, holding the bones together at each side.

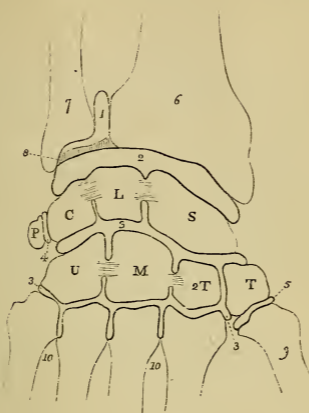

The *transverse ligaments* are strong ligamentous bands passing between the anterior ligaments, and connecting together the heads of the metacarpal bones of the four fingers.

The expansion of the extensor tendon over the back of the fingers takes the place of a posterior ligament.

11. *Articulation of the Phalanges.*—These articulations are ginglymoid joints : they are formed by three ligaments.

<div align="center">

Anterior,

Two lateral.

</div>

The *anterior ligament* is firm and fibro-cartilaginous.

The *lateral ligaments* are very strong ; they are the principal bond of connection between the bones.

The extensor tendon takes the place and performs the office of a posterior ligament.

LIGAMENTS OF THE LOWER EXTREMITY.

The *ligaments of the lower extremity*, like those of the upper, may be arranged in the order of the joints to which they belong ; they are, the

1. Hip joint.
2. Knee joint.
3. Articulation between the tibia and fibula.
4. Ankle joint.
5. Articulation of the tarsal bones.
6. Tarso-metatarsal articulation.
7. Metatarso-phalangeal articulation.
8. Articulation of the phalanges.

1. *Hip Joint.*—The articulation of the head of the femur with the acetabulum constitutes an enarthrosis, or ball and socket joint. Its ligaments are *five* in number ; viz.

<div align="center">

Capsular,	Cotyloid,
Ilio-femoral,	Transverse.
Teres,	

</div>

The *capsular ligament* (fig. 49, 8) is a strong ligamentous capsule, embracing the acetabulum superiorly, and inferiorly the neck of the femur, and connecting the two bones firmly together. It is much thicker upon the upper part of the joint, where more resistance is required, than upon the under part, and extends farther upon the neck of the femur on the anterior and superior than on the posterior and inferior side.

The *ilio-femoral ligament* (fig. 49, 9) is an accessory band, which descends from the anterior inferior spinous process of the ilium to the base of the neck of the femur, and strengthens the anterior portion of the capsular ligament.

The *ligamentum teres* (fig. 50, 7), triangular in shape, is attached by its base to the lower part of the cup of the acetabulum, and by a rounded apex into the depression just below the middle of the head of the femur. It is formed by a fasciculus of fibres of variable size, surrounded by synovial membrane ; sometimes the synovial membrane alone exists, or the ligament is wholly absent.

The *cotyloid ligament* (fig. 50, 6) is a prismoid cord of fibro-cartilage, attached around the margin of the acetabulum, and serving to deepen the cavity and protect its edges.

The *transverse ligament* is a strong fasciculus of ligamentous fibres, continuous with the cotyloid ligament, and extended across the notch in the acetabulum. It converts the notch into a foramen, through which the articular branches of the internal circumflex and obturator arteries enter the joint.

The fossa at the bottom of the acetabulum is filled by a mass of fat, covered with synovial membrane, which serves as an elastic cushion to the head of the bone during its movements. This was considered by Havers as the synovial gland.

The *synovial membrane* is extensive ; it invests the head of the femur, and is continued around the ligamentum teres into the acetabulum, and is thence reflected upon the inner surface of the capsular ligament.

The muscles immediately surrounding and in contact with the hip-joint are the psoas and iliacus, rectus, gluteus minimus, pyriformis, gemellus superior, obturator internus, gemellus inferior, and obturator externus.

2. *Knee Joint.*—The knee is a ginglymoid articulation of large size, and is provided with numerous ligaments ; they are thirteen in number.

> Anterior or ligamentum patellæ,
> Posterior or ligamentum posticum Winslowii,
> Internal lateral,
> Two external lateral,
> Anterior or external crucial,
> Posterior or internal crucial,
> Transverse,

    Two coronary,
      Ligamentum mucosum, } *false.*
      Ligamenta alaria, }
        Two semilunar fibro-cartilages,
        Synovial membrane.

The *five* first are *external* to the articulation ; the *five* next are *internal* to the articulation ; the three remaining are mere folds of synovial membrane, and have no title to the name of ligaments. In addition to the ligaments, there are two fibro-cartilages, which are sometimes very erroneously considered among the ligaments ; and a synovial membrane, which is still more improperly named the *capsular ligament.*

The *anterior ligament*, or *ligamentum patellæ*, is the prolongation of the tendon of the extensor muscles of the thigh downwards to the tubercle of the tibia. It is, therefore, no ligament ; and, as we have before stated, that the patella is simply a sesamoid bone, developed in the tendon of the extensor muscles for the defence of the front of the knee joint, it has no title to consideration, either as a ligament of the knee joint or a ligament of the patella.

Fig. 57.*

A small *bursa mucosa* is situated between the ligamentum patellæ, near to its insertion, and the front of the tibia, and another of larger size is placed between the patella and the fascia lata, which extends over its anterior surface.

The *posterior ligament — ligamentum posticum Winslowii*,†—is a broad band of ligamentous fibres, passing obliquely across the back part of the knee joint, from the posterior part of the inner tuberosity of the tibia to the space between the two condyles of the femur. It is formed chiefly by the ascending slip of the tendon of the

---
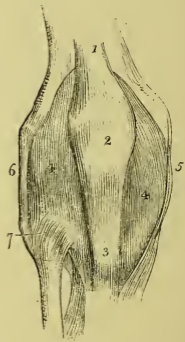

* The anterior view of the ligaments of the knee joint. 1. The tendon of the quadriceps extensor muscle of the leg. 2. The patella. 3. The anterior ligament, or ligamentum patellæ, near its insertion. 4, 4. The synovial membrane. 5. The internal lateral ligament. 6. The long external lateral ligament. 7. The anterior superior tibio-fibular ligament.

† In a recent dissection in Sydenham College, Mr. Joseph Chapman observed a small fleshy muscle, connected by one extremity with the external condyle of the femur, and inserted by the other into this ligament.

semi-membranosus muscle, and is pierced by several foramina, for the passage of branches of the azygos articular artery.

The *internal lateral ligament* is a broad and trapezoid layer of ligamentous fibres, attached above to the tubercle on the internal condyle of the femur, and below to the side of the inner tuberosity of the tibia. It is crossed at its lower part by the tendons of the inner hamstring, and covers in the anterior slip of the semi-membranosus tendon and the inferior internal articular artery.
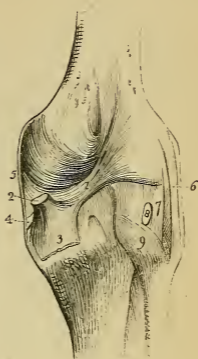

External lateral ligaments. — The *long* external lateral ligament is a strong rounded cord, which descends from the tubercle upon the external condyle of the femur to the head of the fibula. The *short* external lateral ligament is an irregular fasciculus, situated behind the preceding, arising from the external condyle near the origin of the

Fig. 58.*

head of the gastrocnemius muscle, and inserted into the posterior part of the head of the fibula. It is firmly connected with the external semilunar fibro-cartilage, and appears principally intended to connect that cartilage with the fibula. The long external lateral ligament is covered in by the tendon of the biceps, and has passing beneath it the tendon of origin of the popliteus muscle, and the inferior external articular artery.

The true ligaments *within the joint* are the crucial, transverse, and coronary.

The *anterior,* or *external crucial ligament,* arises from the depression upon the head of the tibia in front of the spinous process, and passes upwards and backwards to be inserted into the inner surface of the outer condyle of the femur, as far as its posterior border.

The *posterior,* or *internal crucial ligament,* arises from the depres-

---

* A posterior view of the ligaments of the knee joint. 1. The ligamentum posticum Winslowii, partly derived form. 2. The tendon of the semi-membranous muscle cut short. 3. The process of the tendon which spreads out in the fascia of the popliteus muscle. 4. The process which is sent inwards beneath the internal lateral ligament. 5. The posterior margin of the internal lateral ligament. 6. The long external lateral ligament. 7. The short external lateral ligament. 8. The tendon of the popliteus muscle cut short. 9. The posterior superior tibio-fibular ligament.

sion upon the head of the tibia, behind the spinous process, and
passes upwards and forwards to be in-
serted into the inner condyle of the   *Fig. 59.**
femur.

The *transverse ligament* is a small slip
of fibres which extends transversely from
the external semilunar fibro-cartilage, near
its anterior extremity, to the anterior con-
vexity of the internal cartilage.

The *coronary ligaments* are the short
fibres by which the convex borders of the
semilunar cartilages are connected to the
head of the tibia, and to the ligaments
surrounding the joint.

The *semilunar fibro-cartilages* are two
falciform plates of fibro-cartilage, situated
around the margin of the head of the tibia,
and serving to deepen the surface of arti-
culation for the condyles of the femur.
They are thick along their convex borders,
and thin and sharp along the concave
edge.

The *internal semilunar fibro-cartilage* forms an oval cup for the
reception of the internal condyle : it is connected by its convex border
to the head of the tibia, and to the internal and posterior ligaments,
by means of its coronary ligament ; and by its two extremities is
firmly implanted into the depressions in front and behind the spinous
process.   The *external semilunar fibro-cartilage* bounds a circular
fossa for the external condyle : it is connected by its convex border
with the head of the tibia, and external and posterior ligaments, by
means of its coronary ligament ; and by its two extremities is in-
serted into the depression between the two projections which con-

---
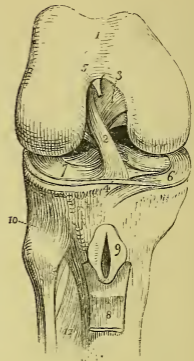

* The right knee joint laid open from the front, in order to show
the internal ligaments.   1. The cartilaginous surface of the lower
extremity of the femur with its two condyles ; the figure 5 rests upon
the external ; the figure 3 upon the internal condyle.   2. The anterior
crucial ligament.   3. The posterior crucial ligament.   4. The trans-
verse ligament.   5. The attachment of the ligamentum mucosum, the
rest has been removed.   6. The internal semilunar fibro-cartilage.
7. The external fibro-cartilage.   8. A part of the ligamentum patellæ
turned down.   9. The bursa, situated between the ligamentum patellæ
and the head of the tibia, it has been laid open.   10. The anterior
superior tibio-fibular ligament.   11. The upper part of the inter-
osseous membrane, the opening above this membrane is for the passage
of the anterior tibial artery.

stitute the spinous process of the tibia. The two extremities of the external cartilage being inserted into the same fossa, form almost a complete circle, and the cartilage being somewhat broader than the internal, nearly covers the articular surface of the tibia. The external semilunar fibro-cartilage besides giving off a fasciculus from its anterior border to constitute the transverse ligament, is continuous by some of its fibres with the extremity of the anterior crucial ligament ; posteriorly it divides into three slips, one, a strong cord, ascends obliquely forwards and is inserted into the anterior part of the inner condyle in front of the posterior crucial ligament ; another is the fasciculus of insertion into the fossa of the spinous process; and the third, of small size, is continuous with the posterior part of the anterior crucial ligament.

Fig. 60.*

---
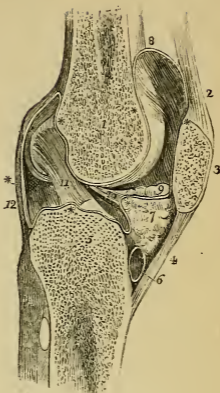

* A longitudinal section of the right knee joint, showing the reflections of its synovial membrane. 1. The cancellous structure of the lower part of the femur. 2. The tendon of the extensor muscles of the leg. 3. The patella. 4. The ligamentum patellæ. 5. The cancellous structure of the head of the tibia. 6. A bursa situated between the ligamentum patellæ and the head of the tibia. 7. The mass of fat projecting into the cavity of the joint below the patella. * * The synovial membrane. 8. The pouch of synovial membrane which ascends between the tendon of the extensor muscles of the leg, and the front of the lower extremity of the femur. 9. One of the alar ligaments ; the other has been removed by the section. 10. The ligamentum mucosum left entire ; the section being made to its inner side. 11. The anterior or internal crucial ligament. 12. The posterior ligament. The scheme of the synovial membrane which is here presented to the student, is divested of all unnecessary complications. It may be traced from the sacculus (at 8), along the inner surface of the patella ; then over the adipose mass from which it throws off the mucous ligament (10) ; then over the head of the tibia, forming a sheath to the crucial ligaments ; then upwards along the posterior ligament and condyles of the femur, to the sacculus from whence its examination commenced.

The *ligamentum mucosum* is a slender conical process of synovial membrane enclosing a few ligamentous fibres which proceed from the transverse ligament. It is connected by its apex, with the anterior part of the condyloid notch, and by its base is lost in the mass of fat which projects into the joint beneath the patella.

The *alar ligaments* are two fringed folds of synovial membrane, extending from the ligamentum mucosum, along the edges of the mass of fat to the sides of the patella.

The *synovial membrane* of the knee joint is by far the most extensive in the skeleton. It invests the cartilaginous surfaces of the condyles of the femur, of the head of the tibia, and of the inner surface of the patella ; it covers both surfaces of the semilunar fibro-cartilages, and is reflected upon the crucial ligaments, and upon the inner surface of the ligaments which form the circumference of the joint. On each side of the patella, it lines the tendinous aponeuroses of the vastus internus and vastus externus muscles, and forms a pouch of considerable size between the extensor tendon and the front of the femur. It also forms the folds in the interior of the joint, called " ligamentum mucosum," and " ligamenta alaria." The superior pouch of the synovial membrane is supported and raised during the movements of the limb by a small muscle, the *subcrureus*, which is inserted into it.

Beneath the ligamentum patellæ and the synovial membrane is a considerable mass of fat, which presses the membrane towards the interior of the joint, and occupies the fossa between the two condyles.

Besides the proper ligaments of the articulation, the joint is protected on its anterior part by the fascia lata, which is thicker upon the outer than upon the inner side, by a tendinous expansion from the vastus internus, and by some scattered ligamentous fibres which are inserted into the sides of the patella.

3. *Articulation between the Tibia and Fibula.*—The tibia and fibula are held firmly connected by means of *seven* ligaments, viz.

> Anterior, } above.
> Posterior, }
>
> Interosseous membrane,
> Interosseous inferior,
>
> Anterior, } below.
> Posterior, }
> Transverse.

The *anterior superior ligament* is a strong fasciculus passing obliquely between the anterior surface of the head of the fibula and the inner tuberosity of the tibia.

The *posterior superior ligament* is disposed in the same manner upon the posterior surface of the articulation.

The *interosseous membrane* or *superior interosseous ligament* is a broad layer of ligamentous fibres passing obliquely downwards and

outwards, from the sharp ridge on the tibia, to the inner edge of the fibula. There is an opening in its upper part, through which the anterior tibial artery takes its course forwards to the anterior aspect of the leg, and another near its lower third for the anterior peroneal artery.

The *inferior interosseous ligament* consists of short and strong fibres, which hold the bones firmly together inferiorly, where they are nearly in contact.

The *anterior inferior ligament* is a broad fasciculus that passes obliquely across the anterior aspect of the articulation of the two bones, at their inferior extremity.

The *posterior inferior ligament* (fig. 63. 2) is a similar band upon the posterior surface of the articulation.

The *transverse ligament* (fig. 63. 3) is a narrow band of ligamentous fibres, continuous with the preceding and passing transversely across the back of the ankle joint between the two malleoli.

4. *Ankle joint.*—The ankle is a ginglymoid articulation, its ligaments are three in number :—

> Anterior,
> Internal lateral,
> External lateral.

The *anterior ligament* is a thin membranous layer, passing from the margin of the tibia to the astragalus in front of the articular surface.

The *internal lateral ligament,* or *deltoid,* is a triangular layer of fibres, attached superiorly by its apex to the internal malleolus, and inferiorly by an expanded base to the astragalus and os calcis.

The *external lateral ligament* consists of three strong fasciculi, which proceed from the inner side of the external malleolus, and diverge in three different directions. The *anterior fasciculus* passes *for-*

Fig. 61.*

---

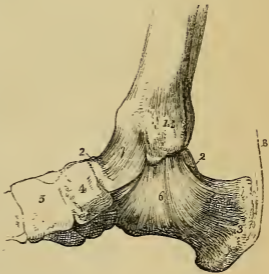

* An internal view of the ankle joint. 1. The internal malleolus of the tibia. 2, 2. Part of the astragalus ; the rest is concealed by the ligaments. 3. The os calcis. 4. The scaphoid bone. 5. The internal cuneiform bone. 6. The internal lateral or deltoid ligament. 7. The anterior ligament. 8. The tendo Achillis ; a small bursa is seen interposed between this tendon and the tuberosity of the os calcis.

wards, and is attached to the astragalus ; the *posterior*, backwards, and is connected with the astragalus posteriorly ; and the *middle*, longer than the other two, descends to be inserted into the outer side of the os calcis.

" It is the strong union of this bone," says Sir Astley Cooper, with the tarsal bones by means of the external lateral ligaments, " which leads to its being more frequently fractured than dislocated."

The transverse ligament of the tibia and fibula occupies the place of a posterior ligament.

Fig. 62.*

The *Synovial membrane* invests the cartilaginous surfaces of the tibia and fibula, sending a duplicature upwards between their lower ends ; and the upper surface and two sides of the astragalus. It is then reflected upon the anterior and lateral ligaments, and upon the transverse ligament posteriorly.

5. *Articulation of the Tarsal Bones.* — The ligaments which connect the seven bones of the tarsus to each other are of three kinds,—

Dorsal,
Plantar,
Interosseous.

The *dorsal ligaments* are small flattened fasciculi, which pass from each bone to all the neighbouring bones with which it articulates.

The *plantar ligaments* have the same disposition on the plantar surface of the foot ; three of them, however, are of large size and have especial names, viz. the

Calcaneo-scaphoid,
Long calcaneo-cuboid,
Short calcaneo-cuboid.

The *Calcaneo-scaphoid ligament* is a broad and fibro-cartilaginous

---
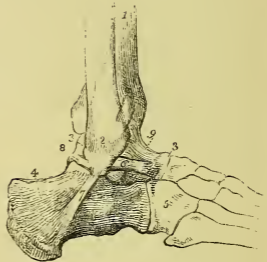

* An external view of the ankle joint. 1. The tibia. 2. The external malleolus of the fibula. 3, 3. The astragalus. 4. The os calcis. 5. The cuboid bone. 6. The anterior fasciculus of the external lateral ligament attached to the astragalus. 7. Its middle fasciculus, attached to the os calcis. 8. Its posterior fasciculus, attached to the astragalus. 9. The anterior ligament of the ankle.

band of ligament which passes forwards, from
the anterior border of the os calcis to the edge
of the scaphoid bone.   In addition to connect-
ing the os calcis and scaphoid, it supports the
astragalus, and forms part of the cavity in which
its rounded head is received.   It is lined
upon its upper surface by the synovial mem-
brane of the astragalo-scaphoid articulation.

The *long calcaneo-cuboid,* or *ligamentum
longum plantæ,* is a long band of ligamentous
fibres, which proceeds from the under surface of
the os calcis to the rough surface on the under
part of the cuboid bone, its fibres being con-
tinued onwards to the bases of the third and
fourth metatarsal bones.

It forms the inferior boundary of a canal in
the cuboid bone, through which the tendon of
the peroneus longus passes to its insertion into
the base of the metatarsal bone of the great toe.

Fig. 63.*

The *short calcaneo-cuboid,* or *ligamentum breve plantæ,* is situated
beneath the long plantar ligament ; it is broad and extensive, and
ties the under surfaces of the os calcis and cuboid bones firmly to-
gether.

The *interosseous ligaments* are short and strong ligamentous fibres
situated between the adjoining bones, and attached to all their rough
surfaces.   One of these, the *calcaneo-astragaloid,* is lodged in the
groove upon the upper surface of the os calcis, and the lower of the
astragalus.   It is large and very strong, and serves to unite the
calcis and astragalus solidly together.

6. *Tarso-metatarsal Articulation.*—The ligaments of this articula-
tion are,

> Dorsal,
> Plantar,
> Interosseous.

The *dorsal ligaments* connect the metatarsal to the tarsal bones,
and the metatarsal bones with each other.

The *plantar ligaments* have the same disposition on the plantar
surface.

---
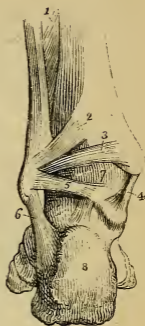

* A posterior view of the ankle joint.   1. The lower part of the
interosseous membrane.   2. The posterior inferior ligament connecting
the tibia and fibula.   3. The transverse ligament.   4. The internal
lateral ligament.   5. The posterior fasciculus of the external lateral
ligament.   6. The middle fasciculus of the external lateral ligament.
7. The synovial membrane of the ankle joint.   8. The os calcis.

The *interosseous ligaments* are situated between the bases of the metatarsal bones of the four lesser toes, and also between the base of the second metatarsal bone, and the internal and external cuneiform bones.

The metatarsal bone of the great toe has a distinct synovial membrane.

The metatarsal bone of the second toe is implanted by its base between the internal and external cuneiform bones. This disposition must be recollected in amputation at the tarso-metatarsal articulation.

7. *Metatarso-phalangeal Articulation.* — The ligaments of this articulation, like those of the articulation between the first phalanges and metacarpal bones of the hand, are,

> Anterior or plantar,
> Two lateral,
> Transverse.

The *anterior or plantar ligaments* are thick and fibro-cartilaginous, and form part of the articulating surface of the joint.

The *lateral ligaments* are short and very strong, and situated on each side of the joints.

The *transverse ligaments* are strong bands, which pass transversely between the anterior ligaments.

The expansion of the extensor tendon supplies the place of a dorsal ligament.

8. *Articulation of the Phalanges.* — The ligaments of the phalanges are the same as those of the fingers, and have the same disposition ; they are, therefore,

> Anterior or plantar,
> Two lateral.

Fig. 64.*

---
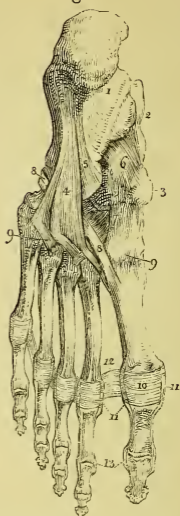

* The ligaments of the sole of the foot. 1. The os calcis. 2. The astragalus. 3. The tuberosity of the scaphoid bone. 4. The long calcaneo-cuboid ligament. 5. Part of the short calcaneo-cuboid ligament. 6. The calcaneo-scaphoid ligament. 7. The plantar tarsal ligaments. 8, 8. The tendon of the peroneus longus muscle. 9, 9. Plantar tarso-metatarsal ligaments. 10. Plantar ligament of the metatarso-phalangeal articulation of the great toe ; the same ligament is seen upon the other toes. 11. Lateral ligaments of the metatarsophalangeal articulation. 12. Transverse ligament. 13. The lateral ligaments of the phalanges of the great toe ; the same ligaments are seen upon the other toes.

CHAPTER III.

ON THE MUSCLES.

Muscles are the moving organs of the animal frame, they constitute by their size and number the great bulk of the body, upon which they bestow form and symmetry. In the limbs they are situated around the bones which they invest and defend, and they form to some of the joints a principal protection. In the trunk they are spread out to enclose cavities, and constitute a defensive wall capable of yielding to internal pressure, and again returning to its original form.

Their colour presents the deep red which is characteristic of flesh, and their form is variously modified, to execute the varied range of movements which they are required to effect.

Muscle is composed of a number of parallel fibres placed side by side, and supported and held together by a delicate web of cellular tissue ; so, that if it were possible to remove the muscular substance, we should have remaining a beautiful cellular frame work, possessing the exact form and size of the muscle without its colour and solidity. Towards the extremity of the organ the muscular fibre ceases, and the cellular structure becomes aggregated and modified, so as to give rise to those glistening fibres and cords by which the muscle is tied to the surface of bone, and which are called *tendons*. Almost every muscle in the body is connected with bone, either by tendinous fibres, or by an aggregation of those fibres constituting a tendon, and the union is so firm, that under extreme violence, the bone itself rather breaks than permits of the separation of the tendon from its attachment. In the broad muscles the tendon is spread so as to form an expansion, called *aponeurosis* (ἀπὸ, longe; νεῦρον,* nervus —a nerve widely spread out).

Muscles present various modifications in the arrangement of their fibres in relation to the tendinous structure. Sometimes they are completely longitudinal, and terminate at each extremity in tendon, the entire muscle being *fusiform* in its shape ; in other situations

---

* The ancients named all the white fibres of the body νεῦρα, the term has since been limited to the nerves.

they are disposed like the rays of a fan, converging to a tendinous point, as the temporal, pectoral, glutei, &c., and constitute a *radiate* muscle. Again, they are *penniform*, converging like the plumes of a pen to one side of a tendon which runs the whole length of the muscle as in the peronei, or *bipenniform*, converging to both sides of the tendon. In other muscles the fibres pass obliquely from the surface of a tendinous expansion spread out on one side, to that of another extended on the opposite side, as in the semimembranosus ; or, they are composed of penniform or bipenniform fasciculi as in the deltoid, and constitute a compound muscle.

The nomenclature of the muscles is defective and confused, and is generally derived from some prominent character which each muscle presents ; thus, some are named from their situation, as the tibialis, peroneus ; others from their uses, as the flexors, extensors, adductors, abductors, levators, tensors, &c. Some again from their form, as the trapezius, triangularis, deltoid, &c. ; and others from their direction, as the rectus, obliquus, transversalis, &c. Some have received names expressive of their attachments, as the sterno-mastoid, sterno-hyoid, &c.; and others of their divisions, as the biceps, triceps, digastricus, complexus, &c.

In the description of a muscle we express its attachment by the words origin and insertion ; the term *origin* is generally applied to the more fixed or central attachment, or to the point towards which the motion is directed, while *insertion* is assigned to the more moveable point, or to that most distant from the centre ; but there are many exceptions to this principle, and as many muscles pull equally by both extremities ; the use of such terms must be regarded as purely arbitrary.

In structure, muscle is composed of bundles of fibres of variable size called fasciculi, and is enclosed in a cellular membranous investment or sheath which is continuous with the cellular frame work of the fibres. Each *fasciculus* is composed of a number of smaller bundles, and these of single fibres, which, from their minute size and independent appearance have been distinguished by the name of ultimate fibres. The *ultimate fibre* is found by microscopic investigation, to be itself made up of a number of *ultimate fibrils* enclosed in a delicate sheath or myolema. Two kinds of ultimate muscular fibres exist in the animal economy, viz., that of voluntary or animal life, and that of involuntary or organic life.

The *fibre of animal life* is recognised from being marked by transverse and slightly waving striæ ; while the *fibre of organic life* is known by the negative character of an absence of transverse striæ.

The *ultimate fibrils* are minute, beaded or varicose filaments in the fibre of animal life, and cylindrical and uniform in the organic fibre.

Muscles are divided into two great classes, voluntary and involuntary, to which may be added as an intermediate and connecting link, the muscle of the vascular system, the heart.

The *voluntary* or *system of animal life* is developed from the external or serous layer of the germinal membrane, and comprehends the whole of the muscles of the limbs, and of the trunk. The *involuntary* or *organic system* is developed from the internal or mucous layer, and constitutes the thin muscular structure of the intestinal canal, bladder, and internal organs of generation. At the commencement of the alimentary canal in the œsophagus, and near its termination in the rectum, the muscular coat is formed by a blending of the fibres of both classes. The heart is developed from the middle, or vascular layer of the germinal membrane; and although involuntary in its action, is composed of ultimate fibres having the transverse striæ of the muscles of animal life.

The muscles may be arranged in conformity with the general division of the body into. 1. Those of the head and neck. 2. Those of the trunk. 3. Those of the upper extremity. 4. Those of the lower extremity.

1. MUSCLES OF THE HEAD AND NECK.

The muscles of the head and neck admit of a subdivision into those of the head and face, and those of the neck.

Muscles of the Head and Face. — These muscles may be divided into groups corresponding with the natural regions of the head and face ; the groups are eight in number, viz. —

1. Cranial group,   5. Superior labial group,
2. Orbital group,   6. Inferior labial group,
3. Ocular group,   7. Maxillary group,
4. Nasal group,   8. Auricular group.

The muscles of each of these groups may be thus arranged—

1. *Cranial group.*
Occipito-frontalis.

2. *Orbital group.*
Orbicularis palpebrarum,
Corrugator supercilii,
Tensor tarsi.

3. *Ocular group.*
Levator palpebræ
Rectus superior,
Rectus inferior,
Rectus internus,
Rectus externus,
Obliquus superior,
Obliquus inferior.

4. *Nasal group.*
Pyramidalis nasi,
Compressor nasi.

5. *Superior labial group.*
(Orbicularis oris),
Levator labii superioris alæque nasi,
Levator labii superioris proprius,
Levator anguli oris,
Zygomaticus major,
Zygomaticus minor,
Depressor labii superioris alæque nasi.

6. *Inferior labial group.*
(Orbicularis oris),*
Depressor labii inferioris,
Depressor anguli oris,
Levator labii inferioris.

7. *Maxillary group.*
Masseter,
Temporalis,

Buccinator,
Pterygoideus externus,
Pterygoideus internus.

8. *Auricular group.*
Attollens aurem,
Attrahens aurem,
Retrahens aurem.

Dissection. — The *occipito-frontalis* is to be dissected by making a longitudinal incision along the vertex of the head, from the tubercle on the occipital bone to the root of the nose; and a second incision along the forehead and around the side of the head, to join the two extremities of the preceding. Dissect the integument and superficial fascia carefully outwards, beginning at the anterior angle of the flap, where the muscular fibres are thickest, and remove it altogether. This dissection requires care; for the muscle is very thin, and without attention would be raised with the integument. There is no deep fascia on the face and head, nor is it required; for here the muscles are closely applied against the bones upon which they depend for support, whilst in the extremities the support is derived from the dense layer of fascia by which they are invested, and which forms for each a distinct sheath.

The *occipito-frontalis* is a broad musculo-tendinous layer, which covers the whole of one side of the vertex of the skull, from the occiput to the eyebrow. It *arises* from the outer two-thirds of the superior curved line of the occipital bone, and from the mastoid portion of the temporal, and is *inserted* into the orbicularis palpebrarum muscle and nasal tuberosity of the frontal bone. The muscle is fleshy in front over the frontal bone and behind over the occipital, the two portions being connected by a broad aponeurosis. The two muscles cover the whole of the vertex of the skull, hence its designation *galea capitis*; they are loosely adherent to the pericranium, but very closely to the integument, particularly over the forehead.

Action.—To raise the eyebrows, thereby throwing the integument of the forehead into transverse wrinkles. Some persons have the power of moving the entire scalp upon the pericranium by means of these muscles.

Dissection.—The dissection of the face is to be effected by continuing the longitudinal incision of the vertex of the previous dissection onwards to the tip of the nose, and thence downwards to the margin of the upper lip ; then carry an incision along the margin of

* The orbicularis oris, from encircling the mouth, belongs necessarily to both the superior and inferior labial regions ; it is therefore enclosed within brackets in both.

Fig. 65.*
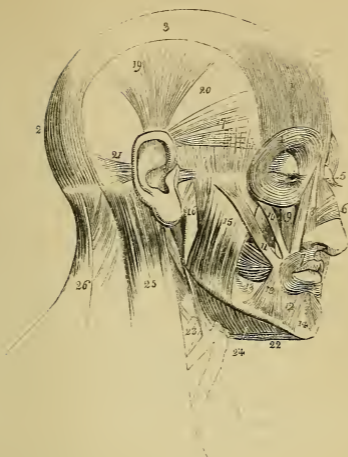

the lip to the angle of the mouth, and transversely across the face to the meatus auditorius. Lastly, divide the integument in front of the external ear upwards to the transverse incision which was made for

---

* The muscles of the head and face. 1. The frontal portion of the occipito-frontalis. 2. Its occipital portion. 3. Its aponeurosis. 4. The orbicularis palpebrarum, which conceals the corrugator supercilii and tensor tarsi. 5. The pyramidalis nasi. 6. The compressor nasi. 7. The orbicularis oris. 8. The levator labii superioris alæque nasi. 9. The levator labii superioris proprius ; the lower part of the levator anguli oris is seen between the muscles 10 and 11. 10. The zygomaticus minor. 11. The zygomaticus major. 12. The depressor labii inferioris. 13. The depressor anguli oris. 14. The levator menti. 15. The superficial portion of the masseter. 16. Its deep portion. 17. The attrahens aurem. 18. The buccinator. 19. The attollens aurem. 20. The temporal fascia which covers in the temporal muscle. 21. The retrahens aurem. 22. The anterior belly of the digastricus muscle ; the tendon is seen passing through its aponeurotic pulley. 23. The stylo-hyoid muscle pierced by the posterior belly of the digastricus. 24. The mylo-hyoideus muscle. 25. The upper part of the sterno-mastoid. 26. The upper part of the trapezius.

exposing the occipito-frontalis. Dissect the integument and superficial fascia carefully from the whole of the region included by these incisions, and the three next groups of muscles will be brought into view.

    2. *Orbital group.*—Orbicularis palpebrarum,
                          Corrugator supercilii,
                          Tensor tarsi.

    The *orbicularis palpebrarum* is a sphincter muscle, surrounding the orbit and eyelids. It *arises* from the internal angular process of the frontal bone, from the nasal process of the superior maxillary, and from a short tendon (*tendo oculi*) which extends from the nasal process of the superior maxillary bone, to the inner extremities of the tarsal cartilages of the eyelids. The fibres encircle the orbit and eyelids, forming a broad and thin muscular plane, which is *inserted* into the lower border of the tendo oculi and into the nasal process of the superior maxillary bone. Upon the eyelids the fibres are very thin and pale, and possess an involuntary action. The tendo oculi, in addition to its insertion into the nasal process of the superior maxillary bone, sends a process inwards which expands over the lachrymal sac, and is attached to the ridge of the lachrymal bone; this is the reflected aponeurosis of the tendo oculi.

    The *corrugator supercilii* is situated immediately above the orbit and beneath the upper segment of the orbicularis palpebrarum muscle. It *arises* from the inner extremity of the superciliary ridge, and is *inserted* into the under surface of the orbicularis palpebrarum.

    The *tensor tarsi* (Horner's[*] muscle) is a thin plane of muscular fibres, about three lines in breadth and six in length. It is best dissected by separating the eyelids from the eye, and turning them over the nose without disturbing the tendo oculi ; then dissect away the small fold of mucous membrane called plica semilunaris, and some loose cellular tissue under which the muscle is concealed. It *arises* from the orbital surface of the lachrymal bone, and passing across the lachrymal sac divides into two slips, which are *inserted* into the lachrymal ducts as far as the puncta.

    Actions.—The palpebral portion of the orbicularis acts involuntarily in closing the lids, and from the greater curve of the upper lid, upon that principally. The entire muscle acts as a sphincter, drawing at the same time by means of its osseous attachment the integument and lids inwards towards the nose. The corrugatores superciliorum draw the eyebrows downwards and inwards, and produce the vertical

---

    [*] W. E. Horner, M.D. Professor of anatomy in the University of Pennsylvania. The notice of this discovery is contained in a work published in Philadelphia in 1827, entitled " Lessons in Practical Anatomy."

wrinkles of the forehead. The *tensor tarsi*, or lachrymal muscle, draws the extremities of the lachrymal ducts inwards, so as to place the puncta in the best position for receiving the tears. It serves also to keep the lids in relation with the surface of the eye, and compresses the lachrymal sac. Dr. Horner is acquainted with two persons who have the voluntary power of drawing the lids inwards by these muscles, so as to bury the puncta in the angle of the eye.

3. *Ocular group.*—Levator palpebræ,
Rectus superior,
Rectus inferior,
Rectus internus,
Rectus externus,
Obliquus superior,
Obliquus inferior.

Dissection.—To open the orbit (the calvarium and brain having been removed) the frontal bone must be sawn through at the inner extremity of the orbital ridge ; and, externally, at its outer extremity. The roof of the orbit may then be comminuted with the hammer ; a

Fig. 66.*

---
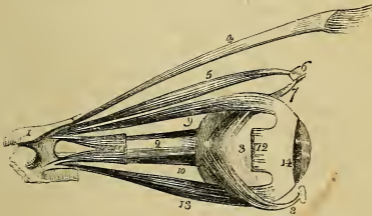

* The muscles of the eyeball ; the view is taken from the outer side of the right orbit. 1. A small fragment of the sphenoid bone around the entrance of the optic nerve into the orbit. 2. The optic nerve. 3. The globe of the eye. 4. The levator palpebræ muscle. 5. The superior oblique muscle. 6. Its cartilaginous pulley. 7. Its reflected tendon. 8. The inferior oblique muscle, the small square knob at its commencement is a piece of its bony origin broken off. 9. The superior rectus. 10. The internal rectus almost concealed by the optic nerve. 11. Part of the external rectus, showing its two heads of origin. 12. The extremity of the external rectus at its insertion ; the intermediate portion of the muscle having been removed. 13. The inferior rectus. 14. The tunica albuginea, formed by the expansion of the tendons of the four recti.

process easily accomplished, on account of the thinness of the orbital plate of the frontal bone and lesser wing of the sphenoid. The superciliary portion of the orbit may now be driven forwards by a smart blow, and the broken fragments of the roof of the orbit removed. The periosteum will then be exposed unbroken and undisturbed. Remove the periosteum from the whole of the upper surface of the exposed orbit, and the muscles may then be examined.

The *levator palpebræ arises* from the under surface of the lesser wing of the sphenoid, immediately above the optic foramen, and from the fibrous sheath of the optic nerve, and is *inserted* into the upper border of the superior tarsal cartilage.

The *rectus superior* (attollens) *arises* from the margin of the optic foramen, and from the fibrous sheath of the optic nerve, and is *inserted* into the upper surface of the globe of the eye.

The *rectus inferior* (depressor) *arises* from the inferior margin of the optic foramen by a tendon (ligament of Zinn) which is common to it, and the internal and external rectus, and from the fibrous sheath of the optic nerve ; it is *inserted* into the inferior surface of the globe of the eye.

The *rectus internus* (adductor) *arises* from the common tendon, and from the fibrous sheath of the optic nerve; and is *inserted* into the inner surface of the globe of the eye.

The *rectus externus* (abductor) *arises* by two distinct heads, one from the common tendon, the other with the origin of the superior rectus from the margin of the optic foramen; the nasal, third and sixth nerves passing between its heads. It is *inserted* into the outer surface of the globe of the eye.

The insertion of the four recti muscles into the globe of the eye forms a tendinous expansion, which is continued as far as the margin of the cornea, and is called the tunica albuginea.

The *obliquus superior* (trochlearis) *arises* from the margin of the optic foramen, and from the fibrous sheath of the optic nerve; it passes forwards to the pulley beneath the internal angular process of the frontal bone ; its tendon is then reflected beneath the superior rectus muscle, to the outer and posterior part of the globe of the eye, where it is *inserted* into the sclerotic coat, near the entrance of the optic nerve. The tendon is surrounded by a synovial membrane, while passing through the cartilaginous pulley.

The *obliquus inferior arises* from the inner margin of the superior maxillary bone, immediately external to the lachrymal groove, and passes beneath the inferior rectus, to be *inserted* into the outer and posterior part of the eye-ball, at about two lines from the entrance of the optic nerve.

Actions. — The levator palpebræ raises the upper eyelid. The four recti, acting singly, pull the eyeball in the four directions of upwards, downwards, inwards, and outwards. Acting by pairs, they carry the eyeball in the diagonal of these directions, viz. upwards and

inwards, upwards and outwards, downwards and inwards, or downwards and outwards. Acting all together, they directly retract the globe within the orbit. The superior oblique muscle, acting alone, rolls the globe inwards and forwards, and carries the pupil outwards and downwards to the lower and outer angle of the orbit. The inferior oblique, acting alone, rolls the globe outwards and backwards, and carries the pupil outwards and upwards to the upper and outer angle of the eye. Both muscles acting together, draw the eyeball forwards, and give the pupil that slight degree of eversion which enables it to admit the largest field of vision.

4. *Nasal Group.*—Pyramidalis nasi,
　　　　　　　Compressor nasi.

The *pyramidalis nasi* is a pyramidal slip of muscular fibres sent downwards upon the nose by the occipito-frontalis. It is *inserted* into the tendinous expansion of the compressores nasi.

The *compressor nasi* is a triangular muscle; it *arises* by its apex from the canine fossa of the superior maxillary bone, and spreads out upon the side of the nose into a thin tendinous expansion, which is continuous across its ridge with the muscle of the opposite side.

Actions. — The pyramidalis nasi as a point of attachment of the occipito-frontalis assists that muscle in its action : it also draws down the inner angle of the eyebrow, and by its insertion fixes the aponeurosis of the compressores nasi. The compressores nasi appear to act in expanding rather than in compressing the nares ; hence probably the compressed state of the nares from paralysis of these muscles in the last moments of life, or in compression of the brain.

5. *Superior Labial Group.*

　　Orbicularis oris,
　　Levator labii superioris alæque nasi,
　　Levator labii superioris proprius,
　　Levator anguli oris,
　　Zygomaticus major,
　　Zygomaticus minor,
　　Depressor labii superioris alæque nasi.

The *orbicularis oris* is a sphincter muscle, completely surrounding the mouth, and possessing consequently neither origin nor insertion. It is composed of two thick semicircular planes of fibres, which embrace the rima of the mouth, and interlace at their extremities, where they are continuous with the buccinator, and the other muscles connected with the angle of the mouth. The upper segment is attached by means of a small muscular fasciculus (naso-labialis) to the columna of the nose.

The *levator labii superioris alæque nasi arises* from the nasal process of the superior maxillary bone; and, becoming broader as it descends, is *inserted* into the ala of the nose and upper lip.

The *levator labii superioris proprius* is a broad and quadrilateral muscle; it *arises* from the lower border of the orbit, and is *inserted* into the side of the upper lip. This muscle covers in the infra-orbital nerve and artery.

The *levator anguli oris arises* from the canine fossa of the superior maxillary bone, and passes outwards to be *inserted* into the angle of the mouth, intermingling its fibres with those of the orbicularis, zygomatici and depressor anguli oris.

The *zygomatic* muscles *arise* from the malar bone, and are *inserted* into the angle of the mouth, where they are continuous with the other muscles attached to this part. The zygomaticus minor is situated in front of the major, and is continuous at its insertion with the levator labii superioris proprius; it is not unfrequently wanting.

The *depressor labii superioris alæque nasi* (myrtiformis) is seen by drawing upwards the upper lip, and raising the mucous membrane. It is a small oval slip of muscle, situated on each side of the frænum, *arising* from the incisive fossa, and passing upwards to be *inserted* into the upper lip and ala of the nose.

Actions. — The orbicularis oris produces the direct closure of the lips by means of its continuity at the angles of the mouth, with the fibres of the buccinator. When acting singly in the forcible closure of the mouth, the integument is thrown into wrinkles in consequence of its firm connection with the surface of the muscle. The levator labii superioris alæque nasi lifts the upper lip with the ala of the nose, and expands the opening of the nares. The depressor labii superioris alæque nasi is the antagonist to this muscle drawing the upper lip and ala of the nose downwards, and diminishing the opening of the nares. The levator labii superioris proprius is the proper elevator of the upper lip. The levator anguli oris lifts the angle of the mouth and draws it inwards, while the zygomatici pull it upwards and outwards, as in laughing.

6. *Inferior Labial Group.* — Depressor labii inferioris,
Depressor anguli oris,
Levator labii inferioris.

Dissection. — To dissect the inferior labial region continue the vertical section from the margin of the lower lip to the point of the chin. Then carry an incision along the margin of the lower jaw to its angle, and thence up the border of the ramus to the external ear. Dissect off the integument and superficial fascia from the whole of this surface, and the muscles of the inferior labial region will be exposed.

The *depressor labii inferioris* (quadratus menti) *arises* from the depression by the side of the symphysis of the lower jaw, and is *inserted* into the orbicularis muscle and integument of the lower lip.

The *depressor anguli oris* (triangularis oris) is a triangular plane of muscle *arising* by a broad base from the external oblique ridge of the

lower jaw, and *inserted* by its apex into the angle of the mouth where it is continuous with the levator anguli oris, and zygomaticus major ; this muscle covers in the mental nerve and artery.

The *levator labii inferioris* (levator menti) is a small slip *arising* from the incisive fossa of the lower jaw, and *inserted* into the integument of the chin.

Actions.—The depressor labii inferioris draws the lower lip directly downwards, and at the same time a little outwards. The depressor anguli oris, from the radiate direction of its fibres, will pull the angle of the mouth either downwards and inwards, or downwards and outwards, and be expressive of grief; or acting with the levator anguli oris, and zygomaticus major, it will draw the angle of the mouth directly backwards. The levator labii inferioris raises and protrudes the integument of the chin.

    7. *Maxillary Group.*—Masseter,
                       Temporalis,
                       Buccinator,
                       Pterygoideus externus,
                       Pterygoideus internus.

Dissection.—The masseter has been already exposed by the preceding dissection.

The *masseter* (μασσάομαι, to chew) muscle is composed of two planes of fibres, superficial and deep. The *superficial* layer *arises* by a strong aponeurosis from the tuberosity of the superior maxillary bone, and the lower border of the malar bone and zygoma, and passes backwards to be *inserted* into the ramus and angle of the inferior maxilla. The *deep* layer *arises* from the posterior part of the zygoma, and passes forwards, to be *inserted* into the upper half of the ramus. This muscle is tendinous and muscular in its structure. It is crossed by the duct of the parotid gland, by the transverse facial artery, and by several branches of the facial nerve.

Dissection.—Make an incision along the upper border of the zigoma, for the purpose of separating the temporal fascia from its attachment. Then saw through the zygomatic process of the malar bone, and through the root of the zygoma, near to the meatus auditorius. Draw down the zygoma, and with it the origin of the masseter, and dissect the latter muscle away from the ramus and angle of the inferior maxilla. Now remove the temporal fascia from the rest of its attachment, and the whole of the temporal muscle will be exposed.

The *temporal* muscle is covered in by a very dense fascia (temporal fascia) which is attached along the temporal ridge on the side of the skull, extending from the external angular process of the frontal bone to the mastoid portion of the temporal; inferiorly, it is connected to the upper border of the zygoma. The muscle *arises* by tendinous fibres from the whole length of the temporal ridge and by muscular fibres from the temporal fascia, and from the entire surface of the temporal fossa. Its fibres converge to a strong and narrow tendon, which

is *inserted* into the apex of the coronoid process, and for some way down upon its inner surface.

By sawing through the coronoid process near to its base, and pulling it upwards, together with the temporal muscle, which may be dissected from the fossa, we obtain a view of the entire extent of the buccinator and of the external pterygoid muscle.

The *buccinator* (*buccina*, a trumpet), the trumpeter's muscle, *arises* from the alveolar process of the superior maxillary and the external oblique line of the inferior maxillary bone, as far forward as the second bicuspid tooth, and from the pterygo-maxillary ligament. This ligament is the raphé of union between the buccinator and superior constrictor muscle, and is attached between the hamular process of the internal pterygoid plate and the extremity of the molar ridge. The fibres of the muscle converge towards the angle of the mouth where they cross each other, the superior being continuous with the inferior segment of the orbicularis oris, and the inferior with the superior segment. The buccinator is pierced opposite the second molar tooth of the upper jaw for the passage of Stenon's duct.

The *external pterygoid* muscle *arises* by two heads, *one* from the pterygoid ridge on the greater ala of the sphenoid; the *other* from the external pterygoid plate and tuberosity of the palate bone. The fibres pass backwards to be *inserted* into the neck of the lower jaw and interarticular fibro-cartilage. The internal maxillary artery frequently passes between the two heads of this muscle.

The external pterygoid muscle must now be removed, the ramus of the lower jaw sawn through its lower third, and the head of the bone dislocated from its socket and withdrawn, for the purpose of seeing the pterygoideus internus.

The *internal pterygoid* muscle *arises* from the pterygoid fossa, and descends obliquely backwards, to be *inserted* into the ramus and angle of the lower jaw : it resembles the masseter in appearance and direction, and was named by Winslow the internal masseter.

Actions.—The maxillary muscles are the active agents in mastication, and form an apparatus beautifully fitted for that ·office. The buccinator circumscribes the cavity of the mouth, and with the aid of the tongue keeps the food under the immediate pressure of the teeth. By means of its connection with the superior constrictor, it shortens the cavity of the pharynx, from before backwards, and becomes an important auxiliary in deglutition. The temporal, the masseter, and the internal pterygoid are the bruising muscles, drawing the lower jaw against the upper with great force. The two latter, by the obliquity of their direction, assist the external pterygoid in grinding the food by carrying the lower jaw forward upon the upper ; the jaw being brought back again by the deep portion of the masseter and posterior fibres of the temporal. The whole of these muscles, acting in succession, produce a rotatory movement of the teeth upon each other, which, with the direct action of the lower jaw against the upper, effects the proper mastication of the food.

*Fig. 67.**
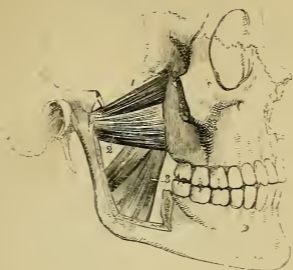

8. *Auricular Group.*—Attollens aurem,
                          Attrahens aurem,
                          Retrahens aurem.

Dissection.—The three small muscles of the ear may be exposed by removing a square of integument from around the auricula. This operation must be performed with care, otherwise the muscles will be raised with the superficial fascia.

The *attollens aurem* (superior auris), the largest of the three, is a thin triangular plane of muscular fibres *arising* from the edge of the aponeurosis of the occipito-frontalis, and *inserted* into the upper part of the concha.

The *attrahens aurem* (anterior auris) *arises* from the edge of the aponeurosis of the occipito-frontalis; and is *inserted* into the anterior part of the concha, covering in the anterior and posterior temporal arteries.

The *retrahens aurem* (posterior auris) *arises* by three or four muscular slips from the mastoid process. They are *inserted* into the posterior surface of the concha.

Actions.—The muscles of the auricular region possess but little action in man; they are the analogues of important muscles in brutes. Their use is sufficiently explained in their names.

Muscles of the neck.—The muscles of the neck may be arranged into eight groups corresponding with the natural divisions of the region; they are the—

———————————

* The two pterygoid muscles. The zygomatic arch and the greater part of the ramus of the lower jaw have been removed in order to bring these muscles into view. 1. The sphenoidal origin of the external pterygoid muscle. 2. Its pterygoid origin. 3. The internal pterygoid muscle.

1. Superficial group.
2. Depressors of the os hyoides and larynx.
3. Elevators of the os hyoides and larynx.
4. Lingual group.
5. Pharyngeal group.
6. Soft palate group.
7. Prævertebral group.
8. Proper muscles of the larynx.

And each of these groups consists of the following muscles:—viz.

1. *Superficial Group.*

Platysma myoides,
Sterno-cleido-mastoideus.

2. *Depressors of the os hyoides and larynx.*

Sterno-hyoideus,
Sterno-thyroideus,
Thyro-hyoideus,
Omo-hyoideus.

3. *Elevators of the os hyoides and larynx.*

Digastricus,
Stylo-hyoideus,
Mylo-hyoideus,
Genio-hyoideus,
Genio-hyo-glossus.

4. *Muscles of the tongue.*

Genio-hyo-glossus,
Hyo-glossus,
Lingualis,
Stylo-glossus,
Palato-glossus.

5. *Muscles of the Pharynx.*

Constrictor inferior,
Constrictor medius,
Constrictor superior,
Stylo-pharyngeus,
Palato-pharyngeus.

6. *Muscles of the soft Palate.*

Levator palati,
Tensor palati,
Azygos uvulæ,
Palato-glossus,
Palato-pharyngeus.

7. *Prævertebral Group.*

Rectus anticus major,
Rectus anticus minor,
Scalenus anticus,
Scalenus posticus,
Longus colli.

8. *Muscles of the Larynx.*

Crico-thyroid,
Crico-arytænoid, posticus,
Cricro-arytænoid, lateralis,
Thyro-arytænoid,
Arytænoid.

Dissection. — The dissection of the neck should be commenced by making an incision along the middle line of the neck from the chin to the sternum, and bounding it superiorly and inferiorly by two transverse incisions; the superior one being carried along the margin of the lower jaw, and across the mastoid process to the tubercle on the occipital bone, the inferior one along the clavicle to the acromion process. The square flap of integument thus included should be turned back from the entire side of the neck, which brings into view the superficial fascia, and on the removal of a thin layer of superficial fascia the platysma myoides will be exposed.

The *platysma myoides* (πλατὺς, μῦς, εἶδος, broad muscle-like lamella,) is a thin plane of muscular fibres, situated between the two

layers of the superficial cervical fascia ; it *arises* from the integument over the pectoralis major and deltoid muscles, and passes obliquely upwards and inwards along the side of the neck to be *inserted* into the side of the chin, oblique line of the lower jaw, the angle of the mouth,

Fig. 68.*
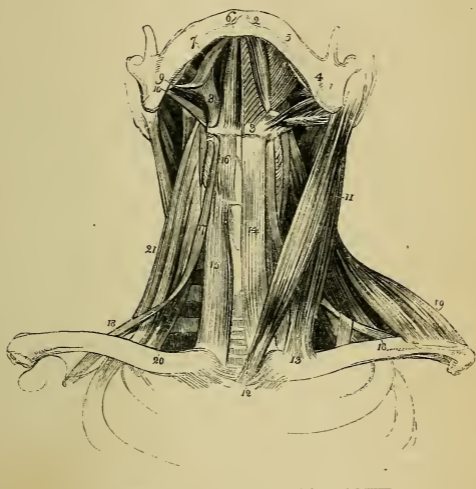

* The muscles of the anterior aspect of the neck ; on the left side the superficial muscles are seen, and on the right the deep. 1. The posterior belly of the digastricus muscle. 2. Its anterior belly. The aponeurotic pulley, through which its tendon is seen passing, is attached to the body of the os hyoides 3. 4. The stylo-hyoideus muscle, transfixed by the posterior belly of the digastricus. 5. The mylo-hyoideus. 6. The genio-hyoideus. 7. The tongue. 8. The hyo-glossus. 9. The stylo-glossus. 10. The stylo-pharyngeus. 11. The sterno-mastoid muscle. 12. Its sternal origin. 13. Its clavicular origin. 14. The sterno-hyoid. 15. The sterno-thyroid of the right side. 16. The thyro-hyoid. 17. The hyoid portion of the omo-hyoid. 18, 18. Its scapular portion ; on the left side, the tendon of the muscle is seen to be bound down by a portion of the deep cervical fascia. 19. The clavicular portion of the trapezius. 20. The scalenus anticus, of the right side. 21. The scalenus posticus.

and into the cellular tissue of the face. The most anterior fibres are continuous beneath the chin, with the muscle of the opposite side ; the next interlace with the depressor anguli oris, and depressor labii inferioris, and the most posterior fibres are disposed in a transverse direction across the side of the face, arising in the cellular tissue covering the parotid gland, and inserted into the angle of the mouth, constituting the risorius Santorini. The entire muscle is analogous to the cutaneous muscle of brutes, the panniculus carnosus. On raising the platysma throughout its whole extent, the sterno-mastoid is brought into view.

The *sterno-cleido-mastoid* muscle is situated between two layers of the deep cervical fascia. It *arises* as implied in its name from the sternum and clavicle ($\varkappa\lambda\epsilon\iota\delta\iota o\nu$), and passes obliquely upwards and backwards to be *inserted* into the mastoid process and into the superior curved line of the occipital bone. The sternal portion arises by a rounded tendon, increases in breadth as it ascends, and spreads out to a considerable extent at its insertion. The clavicular portion is broad and fleshy, and separate from the sternal portion below, but becomes gradually blended with its posterior surface as it ascends.

The anterior border of the sterno-mastoid muscle is the guide for the incisions in ligature of the carotid artery. It is pierced at its upper third by the spinal accessory nerve.

Actions.—The platysma produces a muscular traction on the integument of the neck, which prevents it from falling so flaccid in old persons as would be the case if the extension of the skin were the mere result of elasticity. It draws also upon the angle of the mouth, and is one of the depressors of the lower jaw. The transverse fibres draw the angle of the mouth outwards and slightly upwards. The sterno-mastoid muscles are the great anterior muscles of connection between the thorax and the head. Both muscles acting together will bow the head directly forwards. The clavicular portions, acting more forcibly than the sternal, give stability and steadiness to the head in supporting great weights. Either muscle acting singly would draw the head towards the shoulder of the same side, and carry the face towards the opposite side.

Second Group.—*Depressors of the Os Hyoides and Larynx.*

Sterno-hyoid,
Sterno-thyroid,
Thyro-hyoid,
Omo-hyoid.

Dissection. — These muscles are brought into view by removing the deep fascia from off the front of the neck between the two sternomastoid muscles. The omo-hyoid to be seen in its whole extent requires that the sterno-mastoid muscle be divided from its origin and turned aside.

The *sterno-hyoideus* is a narrow riband-like muscle, *arising* from the posterior surface of the first bone of the sternum and inner extremity of the clavicle. It is *inserted* into the lower border of the body of the os hyoides. The sterno-hyoidei are separated by a considerable interval at the root of the neck, but approach each other as they ascend; they are frequently traversed by a tendinous intersection.

The *sterno-thyroideus*, broader than the preceding beneath which it lies, *arises* from the posterior surface of the upper bone of the sternum, and from the cartilage of the first rib; and is *inserted* into the oblique line, on the great ala of the thyroid cartilage. The inner borders of these muscles lie in contact along the middle line, and they are generally marked by a tendinous intersection at their lower part.

The *thyro-hyoideus* is the continuation upwards of the sterno-thyroid muscle. It *arises* from the oblique line on the thyroid cartilage, and is *inserted* into the lower border of the body and great cornu the os hyoides.

The *omo-hyoideus* (ὦμος, shoulder) is a double-bellied muscle passing obliquely across the neck from the scapula to the os hyoides; it forms an obtuse angle behind the sterno-mastoid muscle, by means of a process of the deep cervical fascia which is connected to the inner border of its tendon. It *arises* from the upper border of the scapula, and from the transverse ligament of the supra-scapular notch, and is *inserted* into the lower border of the body of the os hyoides.

Actions. — The four muscles of this group are the depressors of the os hyoides and larynx. The three former drawing these parts downwards in the middle line, and the two omo-hyoidei regulating their traction to the one or other side of the neck, according to the position of the head. The omo-hyoid muscles by means of their connection with the cervical fascia are rendered tensors of that portion of the deep cervical fascia which covers in the lower part of the neck, between the two sterno-mastoid muscles.

Third Group.—Elevators of the Os Hyoides.

Digastricus,
Stylo-hyoid,
Mylo-hyoid,
Genio-hyoid,
Genio-hyo-glossus.

Dissection. — These are best dissected by placing a high block beneath the neck, and throwing the head backwards. The integument has been already dissected away, and the removal of the cellular tissue and fat brings them clearly into view.

The *digastricus* (δὶς, twice, γαστὴρ, belly) is fleshy at each extremity, and tendinous in the middle. It *arises* from the digastric fossa, immediately behind the mastoid process of the temporal bone, and is *inserted* into a depression on the inner side of the lower jaw,

close to the symphysis. The middle tendon is held in connection with the body of the os hyoides by an aponeurotic loop, through which it plays as through a pulley ; the loop being lubricated by a synovial membrane.

The *stylo-hyoideus* is situated in immediate relation with the posterior belly of the digastricus muscle, being pierced by its tendon. It *arises* from the middle of the styloid process, and is *inserted* into the body of the os hyoides.

The digastricus and stylo-hyoideus must be removed from their connection with the lower jaw and os hyoides, and turned aside in order to see the next muscle.

The *mylo-hyoideus* (μύλη, mola, *i.e.* attached to the molar ridge of the lower jaw) is a broad triangular plane of muscular fibres, forming, with its fellow of the opposite side, the inferior wall or floor of the mouth. It *arises* from the molar ridge on the lower jaw, and proceeds obliquely inwards to be *inserted* into the *raphé* of the two muscles and into the body of the os hyoides.

After the mylo-hyoideus has been examined, it should be cut away from its origin and insertion, and completely removed. The view of the next muscles would also be greatly improved by dividing the lower jaw a little to the side of the symphysis, and drawing it outwards or by removing it altogether if the ramus have been already cut across in dissecting the internal pterygoid muscle. The tongue may then be drawn out of the mouth by means of a hook.

The *genio-hyoideus* (γένειον, the chin) *arises* from a small tubercle upon the inner side of the symphysis of the lower jaw, and is *inserted* into the body of the os hyoides. It is a short prettily formed muscle, very closely connected with the border of the following.

The *genio-hyo-glossus* (γλῶσσα, the tongue) is a triangular muscle, narrow and pointed at its origin from the lower jaw, broad and fan-shaped at its attachment to the tongue. It *arises* from a tubercle immediately above that of the genio-hyoideus, and spreads out to be *inserted* into the whole length of the tongue, from its base to the apex, and into the body of the os hyoides.

Actions. — The whole of this group of muscles acts upon the os hyoides, when the lower jaw is closed, and upon the lower jaw when the os hyoides is drawn downwards, and fixed by the depressors of the os hyoides and larynx. The genio-hyo-glossus is, moreover, a muscle of the tongue ; its action upon that organ shall be considered with the next group.

Fourth Group. — Muscles of the Tongue.

> Genio-hyo-glossus,
> Hyo-glossus,
> Lingualis,
> Stylo-glossus,
> Palato-glossus.

Fig. 69.*

---
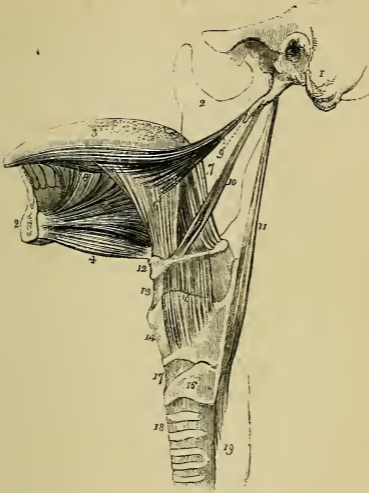

* The styloid muscles and the muscles of the tongue. 1. A portion
of the temporal bone of the left side of the skull, including the styloid
and mastoid processes, and meatus auditorius externus. 2, 2. The
right side of the lower jaw, divided at its symphysis ; the left side
having been removed. 3. The tongue. 4. The genio-hyoideus
muscle. 5. The genio-hyo-glossus. 6. The hyo-glossus muscle ; its
basio-glossus portion. 7. Its cerato-glossus portion. 8. The anterior
fibres of the lingualis issuing from between the hyo-glossus and genio-
hyo-glossus. 9. The stylo-glossus muscle, with a small portion of the
stylo-maxillary ligament. 10. The stylo-hyoid. 11. The stylo-
pharyngeus muscle. 12. The os hyoides. 13. The thyro-hyoidean
membrane. 14. The thyroid cartilage. 15. The thyro-hyoideus
muscle arising from the oblique line on the thyroid cartilage. 16. The
cricoid cartilage. 17. The crico-thyroidean membrane, through which
the operation of laryngotomy is performed. 18. The trachea. 19.
The commencement of the œsophagus.

These are already exposed by the preparation we have just made ; there remains, therefore, only to dissect and examine them.

The *genio-hyo-glossus*, the first of these muscles, has been described with the last group.

The *hyo-glossus* is a square-shaped plane of muscle, *arising* from the whole length of the great cornu, and from the body of the os hyoides, and *inserted* between the stylo-glossus and lingualis into the side of the tongue. The direction of the fibres of that portion of the muscle which arises from the body is obliquely backwards ; and that from the great cornu obliquely forwards, hence they are described by Albinus as two distinct muscles, under the names of the basio-glossus, and cerato-glossus, to which he added a third fasciculus, arising from the lesser cornu, and spreading along the side of the tongue, the chondro-glossus. The basio-glossus slightly overlaps the cerato-glossus at its upper part, and is separated from it by the transverse portion of the stylo-glossus.

The hyoglossus muscle is crossed transversely by the gustatory and lingual nerves and Wharton's duct, and covers in the glosso-pharyngeal nerve and lingual artery.

The *lingualis.*—The fibres of this muscle may be seen towards the apex of the tongue, issuing from the interval between the hyo-glossus and genio-hyo-glossus ; it is best examined by removing the preceding muscle. It consists of a small fasciculus of fibres, running longitudinally from the base, where it is attached to the os hyoides, to the apex of the tongue.

The *stylo-glossus arises* from the apex of the styloid process, and from the stylo-maxillary ligament, and divides upon the side of the tongue into two portions, one transverse, which passes transversely inwards between the two portions of the hyo-glossus, and is lost among the transverse fibres of the substance of the tongue, and another longitudinal, which spreads out upon the side of the tongue as far as its tip.

The *palato-glossus* passes between the soft palate, and the side of the base of the tongue, forming a projection of the mucous membrane, which is called the anterior pillar of the soft palate. Its fibres are lost superiorly among the muscular fibres of the palate, and inferiorly upon the side of the tongue. This muscle with its fellow constitutes the constrictor isthmi faucium.

Actions.— The genio-hyo-glossus muscle effects several movements of the tongue, as might be expected from its extent. When the tongue is steadied and pointed by the other muscles, the posterior fibres of the genio-hyo-glossus would dart it from the mouth, while its anterior fibres would restore it to its original position. The whole length of the muscle acting upon the tongue, would render it concave along the middle line, and form a channel for the current of fluid towards the pharynx, as in sucking. The apex of the tongue is directed to the roof of the mouth, and rendered convex from before backwards by the

linguales. The hyo-glossi, by drawing down the sides of the tongue, render it convex along the middle line. It is drawn upwards at its base by the palato-glossi, and backwards or to either side by the stylo-glossi. Thus the whole of the complicated movements of the tongue may be explained, by reasoning upon the direction of the fibres of the muscles, and their probable actions.

Fifth Group.—Muscles of the pharynx.

Constrictor inferior,
Constrictor medius,
Constrictor superior,
Stylo-pharyngeus,
Palato-pharyngeus.

Dissection.—To dissect the pharynx, the trachea and œsophagus are to be cut through at the lower part of the neck, and drawn up-wards by dividing the loose cellular tissue which connects the pharynx to the vertebral column. The saw is then to be applied behind the styloid processes, and the base of the skull sawn through. The vessels and loose structures should be removed from the preparation, and the pharynx stuffed with tow or wool for the purpose of distend-ing it, and rendering the muscles more easy of dissection.

The *constrictor inferior,* the thickest of the three muscles of this class, *arises* from the upper rings of the trachea, from the cricoid and the side of the thyroid cartilage. Its fibres spread out and are *insert-ed* into the fibrous *raphé* of the middle of the pharynx, the inferior fibres being almost horizontal, and the superior oblique, and over-lapping the middle constrictor. This muscle must be removed before the next can be examined.

The *constrictor medius arises* from the great cornu of the os hyoides, from the lesser cornu, and from the stylo-hyoidean ligament. It radiates from its origin upon the side of the pharynx, the lower fibres descending and being overlapped by the constrictor inferior, and the upper fibres ascending so as to cover in the constrictor supe-rior. It is *inserted* into the *raphé* and by a fibrous aponeurosis into the basilar process of the occipital bone.

The upper portion of this muscle must be turned down, to bring the whole of the superior constrictor into view; in so doing, the stylo-pharyngeus muscle will be seen passing beneath its upper border.

The *constrictor superior* is a thin and quadrilateral plane of muscu-lar fibres *arising* from the extremity of the molar ridge of the lower jaw, from the pterygo-maxillary ligament, and from the lower half of internal pterygoid plate and *inserted* into the *raphé* and basilar pro-cess of the occipital bone. Its superior fibres are arched and leave an interval between its upper border and the basilar process which is de-ficient in muscular fibres, and it is overlapped inferiorly by the middle constrictor.

The *stylo-pharyngeus* muscle *arises* from the inner side of the base of the styloid process : it descends between the superior and middle constrictor muscles, and spreads out beneath the mucous membrane of the pharynx, its inferior fibres being *inserted* into the posterior border of the thyroid cartilage. This muscle is the guide in dissection to the glosso-pharyngeal nerve, which runs along its lower border, and crosses it opposite the root of the tongue.

Fig. 70.*

The *palato-pharyngeus* is described with the muscles of the soft palate. It *arises* from the soft palate, and is *inserted* into the inner surface of the pharynx, and posterior border of the thyroid cartilage.

Actions.—The three constrictor muscles contract upon the morsel of food as soon as it is received by the pharynx, and convey it gradually downwards into the œsophagus. The stylopharyngei draw the pharynx upwards and widen it laterally. The palato-pharyngei also draw it upwards, and narrow the opening of the fauces.

Sixth Group.—*Muscles of the soft Palate.*

Levator palati,
Tensor palati,
Azygos uvulæ,
Palato-glossus,
Palato-pharyngeus.

---
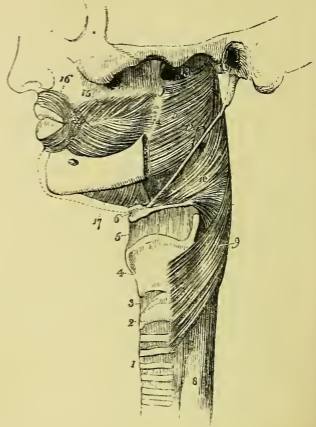

* A side view of the muscles of the pharynx. 1. The trachea. 2. The cricoid cartilage. 3. The crico-thyroid membrane. 4. The thyroid cartilage. 5. The thyro-hyoidean membrane. 6. The os hyoides. 7. The stylo-hyoidean ligament. 8. The œsophagus. 9. The inferior constrictor. 10. The middle constrictor. 11. The superior constrictor. 12. The stylo-pharyngeus muscle passing down between the superior and middle constrictor. 13. The upper concave border of the superior constrictor ; at this point the muscular fibres of the pharynx are deficient. 14. The pterygo-maxillary ligament. 15. The buccinator muscle. 16. The orbicularis oris. 17. The mylo-hyoideus.

Dissection.—To examine these muscles, the pharynx must be opened from behind, and the mucous membrane carefully removed from off the posterior surface of the soft palate.

The *levator palati arises* from the extremity of the petrous bone and from the Eustachian tube, and spreads out in the structure of the soft palate as far as the middle line.

This muscle must be turned down from its origin on one side, and removed, and the superior constrictor dissected away from its pterygoid origin, to bring the next muscle into view.

*Fig. 71.**

The *tensor palati* (circumflexus) *arises* from the scaphoid fossa at the base of the internal pterygoid plate and from the Eustachian tube, and descends to the hamular process around which it turns, and expands into a tendinous aponeurosis, which is *inserted* into the transverse ridge on the horizontal portion of the palate bone, and

---
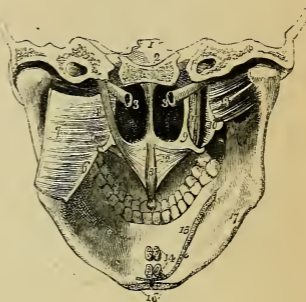

* The muscles of the soft palate. 1. A transverse section through the middle of the base of the skull, dividing the basilar process of the occipital bone in the middle line, and the petrous portion of the temporal bone at each side. 2. The vomer covered by mucous membrane and separating the two posterior nares. 3, 3. The Eustachian tubes. 4. The levator palati muscle of the left side; the right has been removed. 5. The hamular process of the internal pterygoid plate of the left side, around which the aponeurosis of the tensor palati is seen turning. 6. The pterygo-maxillary ligament. 7. The superior constrictor muscle of the left side, turned aside. 8. The azygos uvulæ muscle. 9. The internal pterygoid plate. 10. The external pterygoid plate. 11. The tensor palati muscle. 12. Its aponeurosis expanding in the structure of the soft palate. 13. The external pterygoid muscle. 14. The attachments of two pairs of muscles cut short; the superior pair belong to the genio-hyo-glossi muscles; the inferior pair, to the genio-hyoidei. 15. The attachment of the mylo-hyoideus of one side and part of the opposite. 16. The anterior attachments of the digastric muscles. 17. The depression on the lower jaw corresponding with the submaxillary gland.   The depression above the mylo-hyoideus on which the number 15 rest corresponds with the sublingual gland.

into the *raphé.* The tensor palati is separated from the levator by the Eustachian tube and by the pterygoid origin of the superior constrictor.

These three muscles are placed in the reverse order of their description from before backwards; the tensor palati being the most anterior, next the levator palati, and then the azygos uvulæ.

The *azygos uvulæ* is not a single muscle, as might be inferred from its name, but a pair of small muscles placed side by side in the middle line of the soft palate. They *arise* from the spine of the palate bone, and are *inserted* into the uvula.

The two next muscles are brought into view throughout the whole of their extent, by raising the mucous membrane from off the pillars of the soft palate at each side.

The *palato-glossus* (constrictor isthmi faucium) is a small fasciculus of fibres that *arises* in the soft palate, and descends to be *inserted* into the side of the tongue. It is the projection of this small muscle that forms the anterior pillar of the soft palate. It has been named constrictor isthmi faucium from a function it performs in common with the palato-pharyngeus, viz. of constricting the opening of the fauces.

The *palato-pharyngeus* forms the posterior pillar of the fauces; it *arises* by an expanded fasciculus from the posterior surface of the soft palate, and is inserted into the muscular structure of the pharynx and posterior border of the thyroid cartilage.

Actions.—The azygos uvulæ shortens the uvula. The levator palati raises the soft palate, while the tensor spreads it out laterally so as to form a septum between the pharynx and posterior nares during deglutition. The palato-glossus and pharyngeus constrict the opening of the fauces, and by drawing down the soft palate they serve to press the mass of food from the dorsum of the tongue into the pharynx.

<div align="center">

Seventh Group.—Prævertebral muscles.

Rectus anticus major,
Rectus anticus minor,
Scalenus anticus,
Scalenus posticus,
Longus colli.

</div>

Dissection. — These muscles have already been exposed, by the removal of the face from the anterior aspect of the vertebral column.

The *rectus anticus major arises* from the anterior tubercles of the transverse processes of the third, fourth, fifth, and sixth cervical vertebræ, and is *inserted* into the basilar process of the occipital bone.

The *rectus anticus minor arises* from the anterior border of the lateral mass of the atlas, and is *inserted* into the basilar process.

The *scalenus anticus* appears like a continuation of the rectus

anticus major ; it *arises* from the anterior tubercles of the transverse processes of the third, fourth, fifth, and sixth cervical vertebræ, and is *inserted* into the tubercle upon the inner border of the first rib. The phrenic nerve and subclavian vein lie upon the scalenus anticus, and the subclavian artery behind it.

The *scalenus posticus arises* from the posterior tubercles of all the cervical vertebræ excepting the first. It is *inserted* by two fleshy slips into the first and second ribs. Hence the scalenus medius and posticus of some anatomists.

The *longus colli* consists of two portions. The *upper arises* from the anterior tubercle of the atlas, and is *inserted* into the transverse processes of the third, fourth, and fifth cervical vertebræ. The *lower* portion *arises* from the bodies of the second and third, and transverse processes of the fourth and fifth, and passes down the neck, to be *inserted* into the bodies of the three lower cervical and three upper dorsal vertebræ. We should thus arrange these attachments in a tabular form, —

Fig. 72.

	Origin.		Insertion.
Upper portion.	Atlas . . .	{	3d, 4th, and 5th transverse processes.
Lower portion.	{ 2d and third bodies 4th and 5th transverse processes . .	{	3 lower cervical vertebræ bodies. 3 upper dorsal bodies.

---
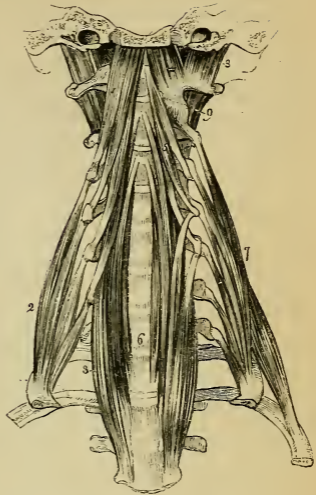

* The prævertebral group of muscles of the neck. 1. The rectus anticus major muscle. 2. The scalenus anticus. 3. The lower part of the longus colli of the right side; it is concealed superiorly by the rectus anticus major. 4. The rectus anticus minor. 5. The upper portion of the longus colli muscle. 6. Its lower portion ; the figure rests upon the seventh cervical vertebra. 7. The scalenus posticus. 8. The rectus lateralis of the left side. 9. One of the intertransversalis muscles.

In general terms, the muscle is attached to the bodies and transverse processes of the five superior cervical vertebræ above, and to the bodies of the three last dorsal below.

Actions.—The rectus anticus major and minor preserve the equilibrium of the head upon the atlas; and, acting conjointly with the longus colli, they flex and rotate the head and the cervical portion of the vertebral column. The scaleni muscles, taking their fixed point from below, are flexors of the vertebral column; and, from above, elevators of the ribs, and therefore inspiratory muscles.

Eighth Group.—Muscles of the Larynx.

These muscles are described with the anatomy of the larynx, in Chapter X.

MUSCLES OF THE TRUNK.

The muscles of the trunk may be subdivided into four natural groups; viz.

1. Muscles of the back.
2. Muscles of the thorax.
3. Muscles of the abdomen.
4. Muscles of the perineum.

1. *Muscles of the back.*—The *region of the back*, in consequence of its extent, is common to the neck, the upper extremities, and the abdomen. The muscles of which it is composed are numerous, and may be arranged into six layers.

First Layer.

Trapezius,
Latissimus dorsi.

Second Layer.

Levator anguli scapulæ,
Rhomboideus minor,
Rhomboideus major.

Third Layer.

Serratus posticus superior,
Serratus posticus inferior,
Splenius capitis,
Splenius colli.

Fourth Layer.

(Dorsal Group.)
Sacro-lumbalis,
Longissimus dorsi,
Spinalis dorsi.

(Cervical Group.)
Cervicalis ascendens,

Transversalis colli,
Trachelo-mastoideus,
Complexus.

Fifth Layer.

(Dorsal Group.)
Semi-spinalis dorsi,
Semi-spinalis colli.

(Cervical Group.)
Rectus anticus major,
Rectus anticus minor,
Rectus lateralis,
Obliquus inferior,
Obliquus superior.

Sixth Layer.

Multifidus spinæ,
Levatores costarum,
Supra-spinales,
Inter-spinales,
Inter-transversales.

First Layer.

Dissection.—The muscles of this layer are to be dissected by making an incision along the middle line of the back, from the tubercle on the occipital bone to the coccyx. From the upper point of this incision carry a second along the side of the neck, to the middle of the clavicle. Inferiorly, an incision must be made from the extremity of the sacrum, along the crest of the ilium, to about its middle. For convenience of dissection, a fourth may be carried from the middle of the spine to the acromion process. The integument and superficial fascia, together, are to be dissected off the muscles, in the course of their fibres, over the whole of this region.

The *trapezius* muscle (trapezium, a quadrangle with unequal sides) *arises* from the superior curved line of the occipital bone, from the ligamentum nuchæ, supra-spinous ligament, and spinous processes of the last cervical and all the dorsal vertebræ. The fibres converge from these various points, and are *inserted* into the scapular third of the clavicle, the acromion process, and the whole length of the upper border of the spine of the scapula. The inferior fibres become tendinous near to the scapula, and glide over the triangular surface at the posterior extremity of its spine, upon a bursa mucosa. When the trapezius is dissected on both sides, the two muscles resemble a trapezium, or diamond-shaped quadrangle, on the posterior part of the shoulders: hence the muscle was formerly named cucullaris (cucullus, a monk's cowl). The cervical and upper part of the dorsal portion of the muscle is tendinous at its origin, and forms, with the muscle of the opposite side, a kind of tendinous ellipse.

The ligamentum nuchæ is a thin cellulo-fibrous layer extended from the tubercle and spine of the occipital bone, to the spinous process of the seventh cervical vertebra, and attached to the spinous processes of all the cervical vertebræ excepting the atlas. It is the analogue of an important elastic ligament in animals.

The *latissimus dorsi* muscle covers the whole of the lower part of the back and loins. It *arises* from the spinous processes of the six inferior dorsal vertebræ, all the lumbar and sacral, from the posterior third of the crest of the ilium, and from the three lower ribs by muscular slips, which indigitate with the external oblique muscle of the abdomen. The fibres converge as the muscle passes upwards and crosses the inferior angle of the scapula, to be *inserted* with the teres major into the posterior bicipital ridge of the humerus. A synovial bursa is interposed between the muscle and the lower angle of the scapula, and another between its tendon and that of the teres major. The muscle frequently receives a small fasciculus from the scapula as it crosses its inferior angle.

Second Layer.

Dissection. — This layer is brought into view by dividing the two

*Fig. 73.**

---
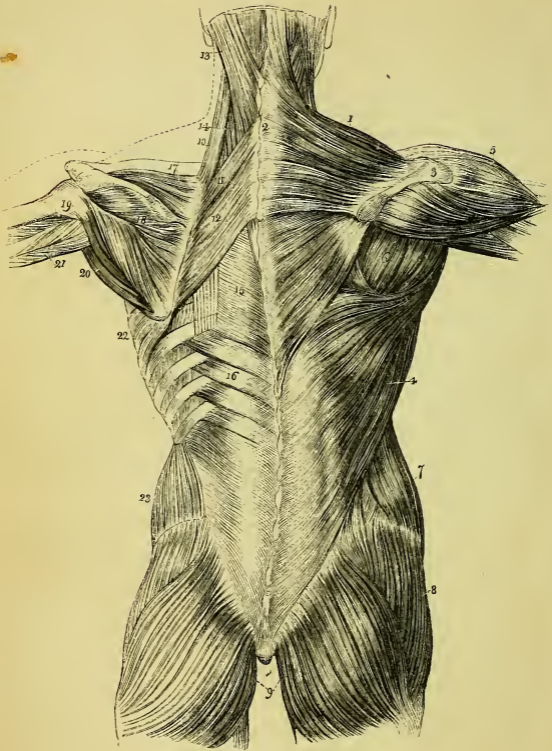

    * The first and second, and part of the third layer of muscles of the
back; the first layer being shown upon the right, and the second on
the left side. 1. The trapezius muscle. 2. The tendinous portion
which, with a corresponding portion in the opposite muscle, forms the
tendinous ellipse on the back of the neck. 3. The acromion process
and spine of the scapula. 4. The latissimus dorsi muscle. 5. The

preceding muscles near to their insertion, and turning them to the opposite side.

The *levator anguli scapulæ arises* by distinct slips, from the posterior tubercles of the transverse processes of the four upper cervical vertebræ, and is *inserted* into the upper angle and posterior border of the scapula, as far as the triangular smooth surface at the root of its spine.

The *rhomboideus minor* (rhombus, a parallelogram with four equal sides) is a narrow slip of muscle, detached from the rhomboideus major by a slight cellular interspace. It arises from the spinous processes of the two last cervical vertebræ and ligamentum nuchæ, and is *inserted* into the edge of the triangular surface, on the posterior border of the scapula.

The *rhomboideus major arises* from the spinous processes of the four upper dorsal vertebræ and from the supraspinous ligament, and is *inserted* into the posterior border of the scapula as far as its inferior angle.

Third Layer.

Dissection. — The *third layer* consists of muscles which arise from the spinous processes of the vertebral column, and pass outwards. It is brought into view by dividing the levator anguli scapulæ near its insertion, and reflecting the two rhomboid muscles upwards from their insertion into the scapula, and removing them altogether.

The *serratus posticus superior arises* from the spinous processes of the two last cervical and two upper dorsal vertebræ, and is *inserted* by four serrations into the posterior surface of the second, third, fourth, and fifth ribs.

The *serratus posticus inferior arises* from the spinous processes of the two last dorsal and two upper lumbar vertebræ, and is *inserted* by four serrations into the four lower ribs.

These two muscles are connected by a thin tendinous fascia, called

---

deltoid. 6. The muscles of the dorsum of the scapula, infra-spinatus, teres minor, and teres major. 7. The external oblique muscle. 8. The gluteus medius. 9. The glutei maximi. 10. The levator anguli scapulæ. 11. The rhomboideus minor. 12. The rhomboideus major. 13. The splenius capitis; the muscle immediately above, and overlaid by the splenius, is the complexus. 14. The splenius colli, only partially seen; the common origin of the splenius is seen attached to the spinous processes below the lower border of the rhomboideus major. 15. The vertebral aponeurosis. 16. The serratus posticus inferior. 17. The supra-spinatus muscle. 18. The infra-spinatus. 19. The teres minor muscle. 20. The teres major. 21. The long head of the triceps, passing between the teres minor and major to the upper arm. 22. The serratus magnus, proceeding forwards from its origin at the base of the scapula. 23. The internal oblique muscle.

the vertebral aponeurosis, which serves to bind down the muscles of the fourth layer.

The serratus posticus superior must be removed from its origin and turned outwards, to bring into view the whole extent of the splenius muscle.

The *splenius muscle* is single at its origin, but divides soon after into two portions, which are destined to distinct insertions. It *arises* from the spinous processes of ten vertebræ, the four lower cervical and six upper dorsal, and divides as it ascends the neck into the splenius capitis and colli. The *splenius capitis* is *inserted* into the rough surface of the occipital bone between the two curved lines, and into the mastoid portion of the temporal bone.

The *splenius colli* is *inserted* into the posterior tubercles of the transverse processes of the four upper cervical vertebræ.

Fourth Layer.

Dissection.—The two serrati and two splenii must be removed by cutting them away from their origins and insertions, to bring the fourth layer into view.

Three of these muscles, viz. sacro-lumbalis, longissimus dorsi, and spinalis dorsi, are associated under the name of erector spinæ. They occupy the lumbar and dorsal portion of the back. The remaining four are situated in the cervical region.

The *sacro-lumbalis* and *longissimus dorsi arise* by a common origin from the posterior third of the crest of the ilium, from the posterior surface of the sacrum, and from the lumbar vertebræ: opposite the last rib a line of separation begins to be marked between the two muscles. The *sacro-lumbalis* is *inserted* by separate tendons into the angles of the six lower ribs. On turning the muscle a little outwards, a number of tendinous slips will be seen taking their origin from the ribs, and terminating in a muscular fasciculus, by which the sacro-lumbalis is prolonged to the upper part of the thorax. This is the *musculus accessorius ad sacro-lumbalem*: it *arises* from the angles of the six lower ribs, and is *inserted* by separate tendons into the angles of the six upper ribs.

The *longissimus dorsi* is *inserted* into all the ribs, between their tubercles and angles.

The *spinalis dorsi arises* from the spinous processes of the two upper lumbar and two lower dorsal vertebræ, and is *inserted* into the spinous processes of all the upper dorsal vertebræ, the two muscles form an ellipse, which appears to enclose the spinous processes of all the dorsal vertebræ.

CERVICAL GROUP. — The *cervicalis ascendens* appears to be the continuation of the sacro-lumbalis upwards into the neck. It *arises* from the angles of the four upper ribs, and is *inserted* into the transverse processes of the four lower cervical vertebræ.

The *transversalis colli* would appear to be the continuation upwards

Fig 74.*
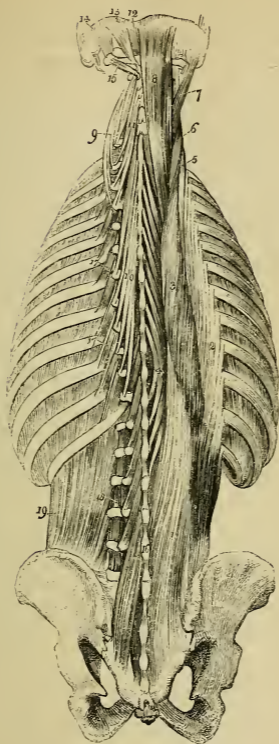

* The fourth and fifth, and part of the sixth layer of the muscles of the back. 1. The common origin of the erector spinæ muscle. 2. The sacro-lumbalis. 3. The longissimus dorsi. 4. The spinalis dorsi. 5. The cervicalis ascendens. 6. The transversalis colli. 7. The trachelo-mastoideus. 8. The complexus. 9. The transversalis colli, showing its origin. 10. The semispinalis dorsi. 11. The semispinalis colli. 12. The rectus posticus minor. 13. The rectus posticus major. 14. The obliquus superior. 15. The obliquus inferior. 16. The multi-fidus spinæ. 17. The levatores costarum. 18. Intertransversales. 19. The quadratus lumborum.

into the neck of the longissimus dorsi, it *arises* from the transverse processes of the four upper dorsal vertebræ, and is *inserted* into the transverse processes of the four middle cervical vertebræ.

The *trachelo-mastoid* is likewise a continuation upwards from the longissimus dorsi. It is a very slender and delicate muscle, *arising* from the transverse processes of the four upper dorsal, and four lower cervical vertebræ, and *inserted* into the mastoid process.

The *complexus* is a large muscle, and with the splenius forms the great bulk of the back of the neck. It crosses the direction of the splenius, *arising* from the transverse processes of the four upper dorsal, and four lower cervical vertebræ, and *inserted* into the rough surface on the occipital bone between the two curved lines, near to the occipital spine. A portion of the complexus muscle is named *biventer cervicis*, from consisting of a central tendon, with two fleshy bellies.

Fifth Layer.

Dissection.—The muscles of the preceding layer are to be removed by dividing them transversely through the middle, and turning one extremity upwards, the other downwards. In this way the whole of the muscles of the fourth layer may be got rid of, and the remaining muscles of the spine brought into a state to be examined.

The semi-spinales muscles are connected with the transverse and spinous processes of the vertebræ, spanning one half of the vertebral column, hence their name semi-spinalis.

The *semi-spinalis dorsi* arises from the transverse processes of the six lower dorsal vertebræ, and is *inserted* into the spinous processes of the four upper dorsal, and two lower cervical vertebræ.

The *semi-spinalis colli* arises from the transverse processes of the four upper dorsal vertebræ, and is *inserted* into the spinous processes of four upper cervical vertebræ, commencing with the axis.

Occipital Group. — This group of small muscles is intended for the varied movements of the cranium on the atlas, and the atlas on the axis. They are extremely pretty in appearance.

The *rectus posticus major* arises from the spinous process of the axis, and is *inserted* into the inferior curved line, on the occipital bone.

The *rectus posticus minor* arises from the spinous tubercle of the atlas, and is *inserted* into the rough surface on the occipital bone, beneath the inferior curved line.

The *rectus lateralis* is extended between the transverse process of the atlas and the occipital bone; it *arises* from the transverse process of the atlas, and is *inserted* into the rough surface of the occipital bone, external to the condyle.

The *obliquus inferior* arises from the spinous process of the axis, and is *inserted* into the extremity of the transverse process of the atlas.

The *obliquus superior arises* from the extremity of the transverse process of the atlas, and is *inserted* into the rough surface of the occipital bone, between the curved lines.

Sixth layer.

Dissection. — The semi-spinales muscles must both be removed to obtain a good view of the multifidus spinæ which lies beneath them, and fills up the concavity between the spinous and transverse processes, the whole length of the vertebral column.

The *multifidus spinæ* consists of a great number of fleshy fasciculi, extending between the transverse and spinous processes of the vertebræ, from the sacrum to the axis. Each fasciculus *arises* from a transverse process, and is *inserted* into the spinous process of the first or second vertebra above.

The *levatores costarum arise* from the transverse processes of the dorsal vertebræ, and are *inserted* into the rough surface between the tubercle and angle of the rib below them.

The *supra-spinales* are little fleshy bands lying on the spinous processes of the vertebræ in the cervical region.

The *inter-spinales* are a succession of little pairs of muscles, lying between the bifid tubercles of the spinous processes of the cervical vertebræ.

The *inter-transversales* are also arranged in pairs, and pass between the bifid tubercles of the transverse processes of the cervical vertebræ. They are sometimes found in the lumbar region.

With regard to the origin and insertion of the muscles of the back, the student should be informed that no regularity attends their attachments. At the best, a knowledge of their exact connections, even were it possible to retain it, would be but a barren information, if not absolutely injurious, as tending to exclude more valuable learning. I have therefore endeavoured to arrange a plan, by which they may be more easily recollected, by placing them in a tabular form, that the student may see, at a single glance, the origin and insertion of each, and compare the natural grouping and similarity of attachments of the various layers. In this manner also their actions will be better comprehended, and learnt with greater facility.

In examining the following table, the student will observe the constant recurrence of the number *four* in the origin and insertion of the muscles. Sometimes the *four* occurs at the top or bottom of a region of the spine, and frequently includes a part of two regions, and takes two from each, as in the case of the serrati. Again, he will perceive that the muscles of the upper half of the table take their origin from spinous processes, and pass outwards to transverse, whereas the lower half arises mostly from transverse processes. To the student, then, we commit these reflexions, and leave it to the peculiar tenor of his own mind to make such arrangements as will be best retained by his memory.

ORIGIN.

Layers.	Spinous Processes.	Transverse Processes.	Ribs.	Additional.
1st Layer.				
Trapezius	last cervical, 12 dorsal	. .	. .	occipital bone, and ligamentum nuchæ
Latissimus dorsi	6 lower dorsal, 5 lumbar	. .	3 lower	sacrum and ilium
2nd Layer.				
Levator anguli scapulæ	. .	4 upper cervical	.	.
Rhomboideus min.	lig. nuchæ, 2 lower cervical	. .	.	.
Rhomboideus major	4 upper dorsal	. .	.	.
3rd Layer.				
Serratus posticus superior	2 lower cervical, 2 upper dorsal	. .	.	.
Serratus posticus inferior	2 lower dorsal, 2 upper lumbar	. .	.	.
Splenius capitis	4 upper cervical, 6 upper dorsal	. .	.	.
Splenius colli		. .	.	.
4th Layer.				
Sacro-lumbalis	. .	. .	angles of 6 lower	sacrum and ilium
—— accessorius ad sacro-lumbalem	. .	. .		. .
Longissimus dorsi	. .	. .	. .	lumbar vertebræ
Spinalis dorsi	2 lower dorsal, 2 upper lumbar	. .	. .	.
Cervicalis ascendens	. .	. .	angles of 4 upper	.
Transversalis colli	. .	4 upper dorsal	. .	.
Trachelo-mastoideus	. .	4 upper dorsal, 4 lower cervical	. .	.
Complexus	. .	4 upper dorsal, 4 lower cervical	. .	.
5th Layer.				
Semi-spinalis dorsi	. .	6 lower dorsal	. .	.
Semi-spinalis colli	. .	4 upper dorsal	. .	.
Rectus posticus maj.	axis	. .	.	.
Rectus posticus min.	atlas	.	.	.
Rectus lateralis	. .	atlas	.	.
Obliquus inferior	axis	.	.	.
Obliquus superior	. .	axis	.	.
6th Layer.				
Multifidus spinæ	. .	from sacrum to 3d cervical	.	.
Levatores costarum	. .	all the dorsal	.	.
Supra-spinales	cervical	. .	.	.
Inter-spinales	cervical	. .	.	.
Inter-transverses	. .	cervical	.	.

INSERTION.

Spinous Processes.	Transverse Processes.	Ribs.	Additional.
. . .	. .	. . ⟨	clavicle and spine of the scapula.
. . .	. .	. . ⟨	posterior bicipital ridge of the humerus.
. . .	. .	. . ⟨	angle and base of the scapula.
. . .	. .	. . .	base of the scapula.
. . .	. .	. . .	base of the scapula.
. . .	. .	2nd, 3rd, 4th, and 5th.	
. . .	. .	4 lower ribs.	
. . .	4 upper cervical.	. . . ⟨	occipital and mastoid portion of temporal bone.
. . .	. .	angles of 6 lower.	
. . .	. .	angles of 6 upper.	
. . .	. . ⟨	all the ribs between the tubercles and angles.	
8 upper dorsal.			
. . .	4 lower cervical.		
. . .	4 middle cervical.		
. . .	. .	. . .	mastoid process.
. . .	. .	. . ⟨	occipital bone between the curved lines.
⟨ 4 upper dorsal, 2 lower cervical.			
⟨ 4 upper cervical, except atlas.			
. . .	. .	. . .	occipital bone.
. . .	. .	. . .	occipital bone.
. . .	atlas.	. . .	occipital bone.
. . .	. .	. . .	occipital bone.
⟨ from last lumbar to axis.			
. . .	. . ⟨	all the ribs between the tubercles and angles.	
cervical.			
cervical.			
. . .	cervical.		

Actions. — The upper fibres of the trapezius draw the shoulder upwards and backwards ; the middle fibres, directly backwards ; and the lower, downwards and backwards. The lower fibres also act by producing rotation of the scapula upon the chest. If the shoulder be fixed the upper fibres will flex the spine towards the corresponding side. The latissimus dorsi is a muscle of the arm, drawing it backwards and downwards, and at the same time rotating it inwards ; if the arm be fixed, the latissimus dorsi will draw the spine to that side, and raising the lower ribs be an inspiratory muscle ; and if both arms be fixed, the two muscles will draw the whole trunk forwards, as in climbing or walking on crutches. The levator anguli scapulæ lifts the upper angle of the scapula, and with it the entire shoulder, and the rhomboidei carry the scapula and shoulder upwards and backwards.

The serrati are respiratory muscles acting in opposition to each other — the *serratus posticus superior*, drawing the ribs upwards, and thereby expanding the chest ; and the *inferior*, drawing the lower ribs downwards and diminishing the cavity of the chest. The former is an inspiratory, the latter an expiratory muscle. The splenii muscles of one side draw the vertebral column backwards and to one side, and rotate the head towards the corresponding shoulder. The muscles of opposite sides acting together, will draw the head directly backwards. They are the natural antagonists of the sterno-mastoid muscles.

The *sacro-lumbalis*, with its *accessory muscle*, the *longissimus dorsi* and *spinalis dorsi*, are known by the general term of *erector spinæ*, which sufficiently expresses their actions. They keep the spine supported in the vertical position by their broad origin from below, and by means of their insertion by distinct tendons into the ribs and spinous processes. Being made up of a number of distinct fasciculi, which alternate in their actions, the spine is kept erect without fatigue, even when they have to counterbalance a corpulent abdominal developement. The continuations upwards of these muscles into the neck preserve the steadiness and uprightness of that region. When the muscles of one side act alone, the neck is rotated upon its axis. The *complexus*, by being attached to the occipital bone, draws the head backwards, and counteracts the muscles on the anterior part of the neck. It assists also in the rotation of the head.

The *semi-spinales* and *multifidus spinæ* muscles act directly on the vertebræ, and contribute to the general action of supporting the vertebral column erect.

The four little muscles situated between the occiput and the two first vertebræ, effect the various movements between these bones ; the *recti* producing the antero-posterior actions, and the *obliqui* the rotatory motions of the atlas on the axis.

The actions of the remaining muscles of the spine, the *supra* and *inter-spinales* and *intertransversales*, are expressed in their names.

They approximate their attachments, and assist the more powerful muscles in preserving the erect position of the body.

The *levatores costarum* raise the posterior parts of the ribs, and are probably more serviceable in preserving the articulation of the rib from dislocation, than in raising them in inspiration.

Muscles of the Thorax.

The principal muscles situated upon the thorax belong in their action to the upper extremity with which they will be described. They are the pectoralis major and minor, subclavius and serratus magnus. The true thoracic muscles are few in number, and appertain exclusively to the actions of the ribs, they are, the—

> Intercostales externi,
> Intercostales interni,
> Triangularis sterni.

The intercostal muscles are two planes of muscular and tendinous fibres directed obliquely between the adjacent ribs and closing the intercostal spaces. They are seen upon the removal of the pectoral muscles, or upon the inner surface of the chest. The triangularis sterni is within the chest, and requires the removal of the anterior part of the thorax to bring it into view.

The *intercostales externi*, eleven on each side, commence posteriorly at the vertebral column, and advance forwards to the costal cartilages where they terminate in a thin aponeurosis which is continued onwards to the sternum. Their fibres are directed obliquely downwards and inwards, pursuing the same line with those of the external oblique muscle of the abdomen.

The *intercostales interni*, also eleven on each side, commence anteriorly at the sternum, and extend backwards to within a short distance of the vertebral column. Their fibres are directed obliquely downwards and backwards, and correspond in direction with those of the internal oblique muscle of the abdomen. The two muscles cross each other in the direction of their fibres.

Connected with the internal intercostals are a variable number of muscular fasciculi which pass from the inner surface of one rib near its middle to the next or next but one below; these are the subcostal or more correctly the *intracostal muscles.*

The *triangularis sterni*, situated upon the inner wall of the chest, *arises* by a thin aponeurosis from the side of the sternum, ensiform cartilage, and sternal extremities of the costal cartilages; and is *inserted* by fleshy digitations into the cartilages of the third, fourth, fifth, and sixth ribs, and often into that of the second.

Actions.—The intercostal muscles raise the ribs when they act from above, and depress them when they take their fixed point from below. They are, therefore, both inspiratory and expiratory muscles. The

Fig. 75.*
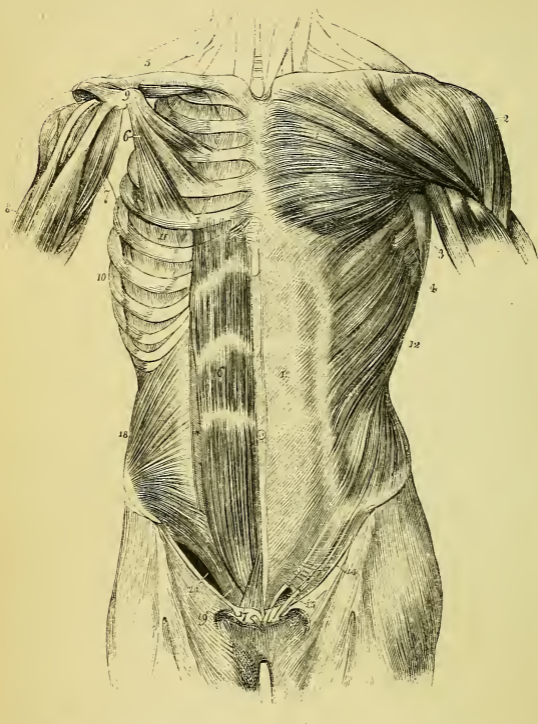

* The muscles of the anterior aspect of the trunk; on the left side the superficial layer is seen, and on the right the deeper layer. 1. The pectoralis major muscle. 2. The deltoid; the interval between these muscles lodges the cephalic vein. 3. The anterior border of the latissimus dorsi. 4. The serrations of the serratus magnus. 5. The subclavius muscle of the right side. 6. The pectoralis minor. 7. The coraco-brachialis muscle. 8. The upper part of the biceps muscle, showing its two heads. 9. The coracoid process of the scapula. 10. The serratus magnus of the right side. 11. The external intercostal

triangularis sterni draws down the costal cartilages, and is therefore an expiratory muscle.

Muscles of the Abdomen.

The muscles of this region are the —

> Obliquus externus (descendens),
> Obliquus internus (ascendens),
> Cremaster,
> Transversalis,
> Rectus,
> Pyramidalis,
> Quadratus lumborum,
> Psoas parvus,
> Diaphragm.

Dissection.—The dissection of the abdominal muscles is to be commenced by making three incisions :—The first, *vertical*, in the middle line, from over the lower part of the sternum to the pubes; the second, *oblique*, from the umbilicus, upwards and outwards, to the outer side of the chest, as high as the fifth or sixth rib ; and the third, *oblique*, from the umbilicus, downwards and outwards, to the middle of the crest of the ilium. The three flaps included by these incisions should then be dissected back in the direction of the fibres of the external oblique muscle, beginning at the angle of each. The integu-

---

muscle of the fifth intercostal space. 12. The external oblique muscle. 13. Its aponeurosis ; the median line to the right of this number is the linea alba ; the flexuous line to its left is the linea semilunaris ; and the transverse lines above and below the number, the lineæ transversæ of which there were only three in this subject. 14. Poupart's ligament. 15. The external abdominal ring ; the margin above the ring is the superior or internal pillar ; the margin below the ring, the inferior or external pillar ; the curved intercolumnar fibres are seen proceeding upwards from Poupart's ligament to strengthen the ring. The numbers 14 and 15 are situated upon the fascia lata of the thigh ; the opening immediately to the right of 15 is the saphenous opening. 16. The rectus muscle of the right side brought into view by the removal of the anterior segment of its sheath ; * the posterior segment of its sheath with the divided edge of the anterior segment. 17. The pyramidalis muscle. 18. The internal oblique muscle. 19. The conjoined tendon of the internal oblique and transversalis descending behind Poupart's ligament to the pectineal line. 20. The arch formed between the lower curved border of the internal oblique and Poupart's ligament ; it is beneath this arch that the spermatic cord and hernia pass.

ment and superficial fascia should be dissected off together so as to expose the fibres of the muscle at once.

If the external oblique be dissected on both sides, a white tendinous line will be seen along the middle of the abdomen, extending from the ensiform cartilage to the pubis : this is the *linea alba*. A little external to it, on each side, two curved lines will be observed extending from the sides of the chest to the pubis, and bounding the recti muscles : these are the *lineæ semilunares*. Some transverse lines, *lineæ transversæ*, three or four in number, connect the lineæ semilunares with the linea alba.

The *external oblique muscle* (*obliquus externus abdominis, descendens*) is the external flat muscle of the abdomen. Its name is derived from the obliquity of its direction, and the descending course of its fibres. It *arises* by fleshy digitations from the external surface of the eight inferior ribs. The five upper digitations being received between corresponding processes of the serratus magnus, and the three lower of the latissimus dorsi, it spreads out into a broad aponeurosis, which is *inserted* into the outer lip of the crest of the ilium for one half its length, the anterior superior spinous process of the ilium, spine of the pubis, pectineal line, front of the pubis, and linea alba.

The lower border of the aponeurosis, which is stretched between the anterior superior spinous process of the ilium and the spine of the pubis, is folded inwards, forming *Poupart's ligament ;* the insertion into the pectineal line is *Gimbernat's ligament.*

Just above the crest of the pubis is the *external abdominal ring*, a triangular opening formed by the separation of the fibres of the aponeurosis of the external oblique. It is oblique in its direction, and corresponds with the course of the fibres of the aponeurosis. It is bounded below by the crest of the pubis ; on either side, by the borders of the aponeurosis, which are called *pillars ;* and above, by some curved fibres (*intercolumnar*), which originate from Poupart's ligament, and cross the upper angle of the ring, so as to give it strength. The *external pillar*, which is at the same time *inferior*, from the obliquity of the opening is inserted into the spine of the pubis ; the internal or superior pillar forms an interlacement with its fellow of the opposite side over the front of the symphysis pubis. The external abdominal ring gives passage to the spermatic cord in the male, and round ligament in the female : they are both invested in their passage through it by a thin fascia derived from the edges of the ring, and called *inter-columnar fascia*, or fascia spermatica.

The pouch of inguinal hernia, in passing through this opening, receives the *inter-columnar fascia*, as one of its coverings.

The posterior border of the external oblique is in close relation with the anterior border of the latissimus dorsi, by which it is frequently overlapped.

The external oblique is now to be removed by making an incision across the ribs, just below its origin, to its posterior border, and another

along Poupart's ligament and the crest of the ilium. Poupart's ligament should be left entire, as it gives attachment to the next muscles. The muscle may then be turned forwards towards the linea alba, or removed altogether.

The *internal oblique muscle* (*obliquus internus abdominis, ascendens*) is the middle flat muscle of the abdomen. It *arises* from the outer half of Poupart's ligament, from the middle of the crest of the ilium for two-thirds of its length, and by a thin aponeurosis from the spinous processes of the lumbar vertebræ. Its fibres diverge from their origin, so that those from Poupart's ligament curve downwards, those from the anterior part of the crest of the ilium pass transversely, and the rest ascend obliquely. The muscle is *inserted* into the pectineal line, crest of the pubis, linea alba, and lower borders of the five inferior ribs.

Along the upper three fourths of the linea semilunaris, the aponeurosis of the internal oblique separates into two lamellæ, which pass one in front and the other behind the rectus muscle to the linea alba, where they are inserted; along the lower fourth, the aponeurosis passes altogether in front of the rectus without separation. The two layers which thus enclose the rectus, form for it a partial sheath.

The lowest fibres of the internal oblique are inserted into the pectineal line, in common with those of the transversalis muscle. Hence the tendon of this insertion is called the *conjoined tendon of the internal oblique and transversalis*. This structure corresponds with the external abdominal ring, and forms a protection to what would otherwise be a weak point in the abdomen. Sometimes it is insufficient to resist the pressure from within, and becomes forced through the external ring: it then forms the distinctive covering of *direct inguinal hernia*.

The spermatic cord passes beneath the arched border of the internal oblique muscle, between it and Poupart's ligament. During its passage some fibres are given off from the lower border of the muscle, which accompany the cord downwards to the testicle, and form loops around it: this is the cremaster muscle. In the descent of oblique inguinal hernia, which travels the same course with the spermatic cord, the cremaster muscle forms one of its coverings.

The *cremaster*, considered as a dictinct muscle, *arises* from the middle of Poupart's ligament, and forms a series of loops upon the spermatic cord. A few of its fibres are inserted into the tunica vaginalis, the rest ascend along the inner side of the cord, to be *inserted*, with the conjoined tendon, into the pectineal line of the pubis.

The internal oblique muscle is to be removed by separating it from its attachment to the ribs above, and to the crest of the ilium, and Poupart's ligament below. It should be divided behind by a vertical incision extending from the last rib to the crest of the ilium, as its lumbar attachment cannot at present be examined. The muscle is

Fig. 76. *
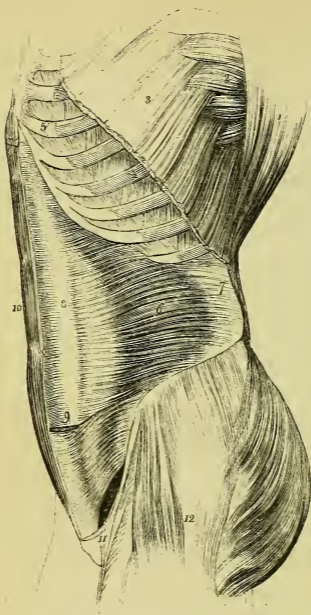

* A lateral view of the trunk of the body, showing its muscles, and
particularly the transversalis abdominis.   1. The costal origin of the
latissimus dorsi muscle.   2. The serratus magnus.   3. The upper
part of the external oblique muscle divided in the direction best cal-
culated to show the muscles beneath without interfering with its di-
gitations with the serratus magnus.   4. Two of the external intercos-
tal muscles.   5. Two of the internal intercostals.   6. The transversa-
lis muscle.   7. Its posterior aponeurosis.   8. Its anterior aponeurosis
forming the posterior boundary of the sheath of the rectus.   9. The
lower part of the left rectus with the aponeurosis of the transversalis
passing in front.   10. The right rectus muscle.   11. The arched
opening left between the lower border of the transversalis muscle and
Poupart's ligament, through which the spermatic cord and hernia
pass.   12. The gluteus maximus, and medius, and tensor vaginæ
femoris muscles invested by fascia lata.

then to be turned forwards. Some degree of care will be required in performing this dissection from the difficulty of distinguishing between this muscle and the one beneath. A thin layer of cellular tissue is all that separates them for the greater part of their extent. Near the crest of the ilium the circumflex ilii artery ascends between the two muscles, and forms a valuable guide to their separation. Just above Poupart's ligament they are so closely connected that it is impossible to divide them.

The *transversalis* is the internal flat muscle of the abdomen; it is transverse in the direction of its fibres, as is implied in its name. It *arises* from the outer third of Poupart's ligament, from the internal lip of the crest of the ilium, its anterior two-thirds; from the spinous and transverse processes of the lumbar vertebræ, and from the inner surfaces of the six inferior ribs, indigitating with the diaphragm. Its lower fibres curve downwards, to be *inserted*, with the lower fibres of the internal oblique, into the pectineal line, and form the conjoined tendon. Throughout the rest of its extent it is inserted into the crest of the pubis and linea alba. The *lower fourth* of its aponeurosis passes in front of the rectus to the linea alba; the upper *three-fourths*, with the posterior lamella of the internal oblique, behind it.

The *posterior aponeurosis* of the transversalis divides into three lamellæ :—*anterior*, which is attached to the bases of the transverse processes of the lumbar vertebræ; *middle*, to the apices of the transverse processes; and *posterior*, to the apices of the spinous processes. The anterior and middle lamellæ enclose the quadratus lumborum muscle; and the middle and posterior, the erector spinæ. The union of the posterior lamella of the transversalis with the posterior aponeurosis of the internal oblique, serratus posticus inferior, and latissimus dorsi, constitutes the *lumbar fascia*.

The spermatic cord and oblique inguinal hernia pass beneath the lower border of the transversalis muscle, but have no direct relation with it.

To dissect the *rectus muscle*, the sheath should be opened by a vertical incision extending from over the cartilages of the lower ribs to the front of the pubis. The sheath may then be dissected off and turned to either side : this is easily done excepting at the lineæ transversæ, where a close adhesion subsists between the muscle and the external boundary of the sheath. The sheath contains the rectus and pyramidalis muscles.

The *rectus muscle arises* by a flattened tendon from the crest of the pubis, and is *inserted* into the cartilages of the fifth, sixth, and seventh ribs. It is traversed by several tendinous zig-zag lines, called lineæ transversæ. One of these is usually situated at the umbilicus, two above that point, and sometimes one below. They are vestiges of the abdominal ribs of reptiles, and very rarely extend completely through the muscle.

The *pyramidalis muscle arises* from the crest of the pubis in front

of the rectus, and is *inserted* into the linea alba at about midway between the umbilicus and the pubis.

The rectus may now be divided across the middle, and the two ends drawn aside for the purpose of examining the mode of formation of its sheath.

The *sheath of the rectus* is formed *in front* for the upper three-fourths of its extent, by the aponeurosis of the external oblique and the anterior lamella of the internal oblique, and *behind* by the posterior lamella of the internal oblique and the aponeurosis of the transversalis. At the commencement of the lower fourth, the posterior wall of the sheath terminates in a thin curved margin, the aponeuroses of the three muscles passing altogether in front of the rectus.

The two next muscles can only be examined when the whole of the viscera are removed. To see the quadratus lumborum, it is also necessary to divide and draw aside the psoas muscle and the anterior lamella of the aponeurosis of the transversalis.

The *quadratus lumborum* muscle is concealed from view by the anterior lamella of the aponeurosis of the transversalis muscle, which is inserted into the bases of the transverse processes of the lumbar vertebræ, and ligamentum arcuatum externum. When this lamella is divided, the muscle will be seen *arising* from the last rib, and from the transverse processes of the four upper lumbar vertebræ. It is *inserted* into the crest of the ilium. If the muscle be cut across or removed, the middle lamella of the transversalis will be seen attached to the apices of the transverse processes; the quadratus being enclosed between the two lamellæ as in a sheath.

The *psoas parvus arises* from the tendinous arches and intervertebral substance of the last dorsal and first lumbar vertebra, and terminates in a long slender tendon which is *inserted* into the pectineal line of the pubis. The tendon is continuous by its outer border with the iliac fascia.

Diaphragm. — To obtain a good view of this important inspiratory muscle, the peritoneum should be dissected from its under surface. It is the muscular septum between the thorax and abdomen, and is composed of two portions, a greater and a lesser muscle. The *greater muscle arises* from the ensiform cartilage; from the inner surfaces of the six inferior ribs, indigitating with the transversalis; and from the ligamentum arcuatum externum and internum. From these points which form the internal circumference of the trunk, the fibres converge and are *inserted* into the central tendon.

The *ligamentum arcuatum externum* is the upper border of the anterior lamella of the aponeurosis of the transversalis; it arches across the origin of the quadratus lumborum muscle, and is attached by one extremity to the extremity of the transverse process of the first lumbar vertebra, and by the other to the apex and lower margin of the last rib.

Fig. 77.*
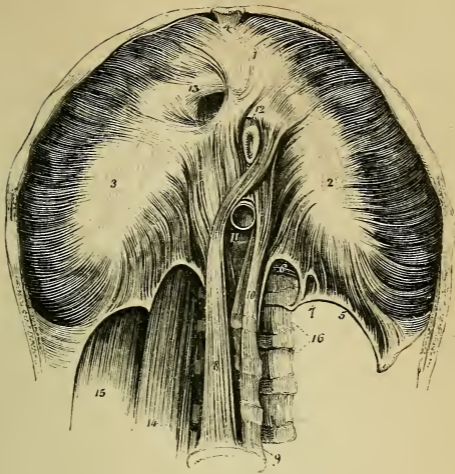

* The under or abdominal side of the diaphragm. 1, 2, 3. The greater muscle; the figure 1 rests upon the central leaflet of the tendinous centre; the number 2 on the left or smallest; and number 3 on the right leaflet. 4. The thin fasciculus which arises from the ensiform cartilage, a small triangular space is left on either side of this fasciculus, which is completed only by the serous membranes of the abdomen and chest. 5. The ligamentum arcuatum externum of the left side. 6. The ligamentum arcuatum internum. 7. A small arched opening occasionally found, through which the lesser splanchnic nerve passes. 8. The right or larger tendon of the lesser muscle; a muscular fasciculus from this tendon curves to the left side of the greater muscle between the œsophageal and aortic openings. 9. The fourth lumbar vertebra. 10. The left or shorter tendon of the lesser muscle. 11. The aortic opening through which the aorta is seen issuing. 12. A portion of the œsophagus issuing through the œsophageal opening. 13. The opening for the inferior vena cava, in the tendinous centre of the diaphragm. 14. The psoas magnus muscle passing beneath the ligamentum arcuatum internum; it has been removed on the opposite side to show the arch more distinctly. 15. The quadratus lumborum passing beneath the ligamentum arcuatum externum; this muscle has also been removed on the left side. 16. Intertransversales muscles.

The *ligamentum arcuatum internum*, or *proprium*, is a tendinous arch thrown across the psoas magnus muscle as it emerges from the chest. It is attached by one extremity to the transverse process of the first lumbar vertebra, and by the other to the body of the second.

The *tendinous centre* of the diaphragm is shaped like a trefoil leaf; of which the central leaflet points to the ensiform cartilage, and is the largest; the lateral leaflets, right and left, occupy the corresponding portions of the muscle; the right being the larger and more rounded, and the left smaller and lengthened in its form.

Between the sides of the ensiform cartilage and the cartilages of the adjoining ribs, is a small triangular space where the muscular fibres of the diaphragm are deficient. This space is closed only by peritoneum on the side of the abdomen, and by pleura within the chest. It is therefore a weak point, and a portion of the contents of the abdomen might, by violent exertion, be forced through it, producing phrenic, or diaphragmatic hernia.

The *lesser muscle* of the diaphragm takes its origin from the bodies of the lumbar vertebræ by two tendons. The *right*, larger and longer than the left, arises from the anterior surface of the bodies of the second, third, and fourth vertebræ; and the *left* from the side of the second and third. The tendons form two large fleshy bellies (*crura*), which ascend to be inserted into the central tendon. The inner fasciculi of the two crura cross each other in front of the aorta, and again diverge to surround the œsophagus, so as to present a figure of eight like appearance. The anterior fasciculus of the decussation is formed by the right crus.

The *openings in the diaphragm* are three : one, quadrilateral, in the tendinous centre, at the union of the right and middle leaflets, for the passage of. the *inferior vena cava ;* a muscular opening of an elliptic shape, formed by the two crura for the transmission of the œsophagus and *pneumogastric nerves ;* and a third, the *aortic,* which is formed by a tendinous arch thrown from the tendon of one crus to that of the other, across the vertebral column, beneath which pass the *aorta,* the *right vena azygos,* and *thoracic duct.* The great splanchnic nerves pass through openings in the lesser muscle on each side, and the lesser splanchnic nerves through the fibres which arise from the ligamentum arcuatum internum.

Actions.— The external oblique muscle, acting singly, would draw the thorax towards the pelvis, and twist the body to the opposite side. Both muscles, acting together, would flex the thorax directly on the pelvis. The internal oblique of one side draws the chest downwards and outwards : both together bend it directly forwards. Either transversalis muscle, acting singly, will diminish the size of the abdomen on its own side, and both together will constrict the entire cylinder of the cavity. The recti muscles, assisted by the pyramidales, flex the thorax upon the chest, and, through the medium of the lineæ

transversæ, are enabled to act when their sheath is curved inwards by the action of the transversales. The pyramidales are tensors of the linea alba. The abdominal are expiratory muscles, and the chief agents of expulsion; by their action the fœtus is expelled from the uterus, the urine from the bladder, the fæces from the rectum, the bile from the gall-bladder, the ingesta from the stomach and bowels in vomiting, and the mucous and irritating substances from the bronchial tubes, trachea, and nasal passages during coughing and sneezing. To produce these efforts they all act together. Their violent and continued action produces hernia; and, acting spasmodically, they may occasion rupture of the viscera. The quadratus lumborum draws the last rib downwards, and is an expiratory muscle; it also serves to bend the vertebral column to one or the other side. The psoas parvus is a tensor of the iliac fascia, and, taking its fixed origin from below, it may assist in flexing the vertebral column forwards. The diaphragm is an inspiratory muscle, and the sole agent in tranquil inspiration. When in action, the muscle is drawn downwards, its plane being rendered oblique from the level of the ensiform cartilage, to the upper lumbar vertebræ. During relaxation it is convex, and encroaches considerably on the cavity of the chest, particularly at the sides, where it corresponds with the lungs. It assists the abdominal muscles powerfully in expulsion, every act of that kind being preceded or accompanied by a deep inspiration. Spasmodic action of the diaphragm produces hiccough and sobbing, and its rapid alternation of contraction and relaxation, combined with laryngeal and facial movements, laughing and crying.

Muscles of the Perineum.

The muscles of the perineum are situated in the outlet of the pelvis, and consist of two groups, one of which belongs especially to the organs of generation and urethra, the other to the termination of the alimentary canal. To these may be added the only pair of muscles which is proper to the pelvis, the coccygeus. The muscles of this region in the male, are the

> Accelerator urinæ,
> Erector penis,
> Transversus perinei,
> Compressor urethræ,
> Sphincter ani,
> Levator ani,
> Coccygeus.

Dissection.—To dissect the perineum, the subject should be fixed in the position for lithotomy, that is, the hands should be bound to the soles of the feet, and the knees kept apart. An easier plan is the drawing of the feet upwards by means of a cord passed through a hook

N

in the ceiling. Both of these means of preparation have for their object the full exposure of the perineum. And as this is a dissection which demands some degree of delicacy and nice manipulation, a strong light should be thrown upon the part. Having fixed the subject, and drawn the scrotum upwards by means of a string or hook, carry an incision from the base of the scrotum along the ramus of the pubis and ischium and tuberosity of the ischium, to a point parallel with the apex of the coccyx; then describe a curve over the coccyx to the same point on the opposite side, and continue the incision onwards along the opposite tuberosity, and ramus of the ischium, and ramus of the pubis, to the opposite side of the scrotum, where the two extremities may be connected by a transverse incision. This incision will completely surround the perineum, following very nearly the outline of its boundaries. Now let the student dissect off the integument carefully from the whole of the included space, and he will expose the fatty cellular structure of the common superficial fascia, which exactly resembles the superficial fascia in every other situation. The common superficial fascia is then to be removed to the same extent, exposing the superficial perineal fascia. This layer is also to be turned aside, when the muscles of the genital region of the perineum will be brought into view.

The *acceleratores urinæ arise* from a tendinous point in the centre of the perineum and from the raphé. From these origins the fibres diverge, like the plumes of a pen; the posterior fibres to be *inserted* into the ramus of the pubis and ischium; the middle to encircle the corpus spongiosum, and meet upon its upper side; and the anterior to spread out upon the corpus cavernosum on each side, and be inserted, partly into its fibrous structure, and partly into the fascia of the penis. The posterior and middle insertions of these muscles are best seen, by carefully raising one muscle from the corpus spongiosum and tracing its fibres.

The *erector penis arises* from the ramus and tuberosity of the ischium, and curves around the root of the penis, to be *inserted* into the upper surface of the corpus cavernosum, where it is continuous with a strong fascia which covers the dorsum of the organ, the fascia penis.

The *transversus perinei arises* from the tuberosity of the ischium on each side, and is *inserted* into the central tendinous point of the perineum.

To dissect the *compressor urethræ*, the whole of the preceding muscles should be removed, so as to render the glistening surface of the deep perineal fascia quite apparent. The anterior layer of this fascia should then be carefully dissected away, and the corpus spongiosum penis divided through its middle, separated from the corpus cavernosum, and drawn forwards, to put the membranous portion of the urethra, upon which the muscle is spread out, upon the stretch. The muscle is, however, better seen in a dissection made from within the pelvis, after

Fig. 78.*
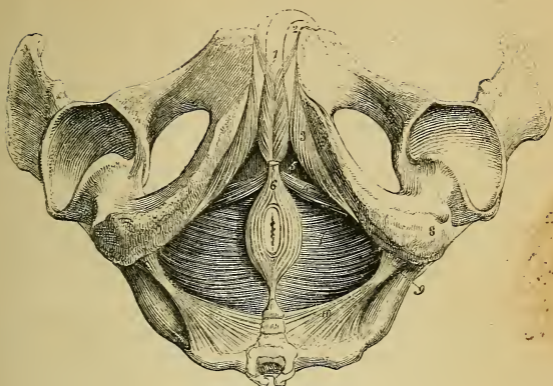

having turned down the bladder from its attachment to the os pubis, and removed a plexus of veins and the posterior layer of the deep perineal fascia.

The *compressor urethræ* (Wilson's and Guthrie's muscles), consists of two portions; one of which is *transverse* in its direction, and passes inwards, to embrace the membranous urethra; the other is *perpendicular*, and descends from the pubis. The *transverse portion*, particularly described by Mr. Guthrie, *arises*, by a narrow tendinous point, from the upper part of the ramus of the ischium, on each side, and divides into two fasciculi, which pass inwards and slightly upwards, and embrace the membranous portion of the urethra and Cowper's glands. As they pass towards the urethra, they spread out

---

* The muscles of the perineum. 1. The acceleratores urinæ muscles; the figure rests upon the corpus spongiosum penis. 2. The corpus cavernosum of one side. 3. The erector penis of one side. 4. The transversus perinei of one side. 5. The triangular space through which the deep perineal fascia is seen. 6. The sphincter ani; its anterior extremity is cut off. 7. The levator ani of the left side; the large space between the tuberosity of the ischium (8) and the anus, is the ischio-rectal fossa; the same fossa is seen upon the opposite side. 9. The spine of the ischium. 10. The left coccygeus muscle. The boundaries of the perineum are well seen in this engraving.

and become fan-shaped, and are *inserted* into a tendinous raphé upon the upper and lower surfaces of the urethra, extending from the apex of the prostate gland, to which they are attached posteriorly, to the bulbous portion of the urethra, with which they are connected in front. When seen from above, these portions resemble two fans, connected by their expanded border along the middle line of the membranous urethra, from the prostate to the bulbous portion of the urethra. The same appearance is obtained by viewing them from below.

The *perpendicular portion** described by Mr. Wilson, *arises* by two tendinous points from the inner surface of the arch of the pubis, on each side of, and close to the symphysis. The tendinous origins soon become muscular, and descend perpendicularly, to be *inserted* into the upper fasciculus of the transverse portion of the muscle ; so that it is not a distinct muscle surrounding the membranous portion of the urethra, and supporting it as in a sling, as described by Mr. Wilson, but merely an upper origin of the transverse muscle.

The compressor urethræ may be considered either as two symmetrical muscles meeting at the raphé, or as a single muscle : I have adopted the latter course in the above description, as appearing to me the more consistent with the general connections of the muscle, and with its actions.

The *sphincter ani* is a thin and elliptical plane of muscle closely adherent to the integument, and surrounding the opening of the anus. It *arises* posteriorly in the superficial fascia around the coccyx, and by a fibrous raphé from the apex of that bone ; and is *inserted* anteriorly into the tendinous centre of the perineum, and into the raphé of the integument, nearly as far forwards as the commencement of the scrotum.

The *sphincter ani internus* is a muscular ring embracing the extremity of the intestine, and formed by an aggregation of the circular muscular fibres of the rectum.

Part of the levator ani may be seen during the dissection of the anal portion of the perineum by removing the fat which surrounds the termination of the rectum. But to study the entire muscle, a lateral section of the pelvis must be made by sawing through the pubis a little to one side of the symphysis, separating the bones behind at the sacro-iliac symphysis, and turning down the bladder and rectum. The

---

* Mr. Tyrrell, who has made many careful dissections of the muscles of the perineum, has not observed this portion of the muscle, but considers Wilson's muscle (with many other anatomists) to be the anterior fibres of the levator ani, not uniting beneath the urethra as described by Mr. Wilson ; but inserted into a portion of the pelvic fascia situated between the prostate gland and rectum, the recto-vesical fascia.

pelvic fascia is then to be carefully raised, beginning at the base of the bladder and proceeding upwards, until the whole extent of the muscle is exposed.

The *levator ani* is a thin plane of muscular fibres, situated on each side of the pelvis. It *arises* from the inner surface of the pubis, from the spine of the ischium, and between those points from the angle of division between the obturator and the pelvic fascia. Its fibres descend to be *inserted* into the extremity of the coccyx into a fibrous raphé in front of that bone, into the lower part of the rectum, base of the bladder, and prostate gland.

In the female this muscle is inserted into the coccyx and fibrous raphé, extremity of the rectum and vagina.

The *coccygeus muscle* is a tendino-muscular layer of a triangular form. It *arises* from the spine of the ischium, and is *inserted* into the side of the coccyx and lower part of the sacrum. It is in immediate contact with the lesser sacro-ischiatic ligament.

The muscles of the perineum in the female are the same as in the male, and have received analagous names. They are smaller in size, and are modified to suit the different form of the organs ; they are—

> Constrictor vaginæ,
> Erector clitoridis,
> Transversus perinei,
> Compressor urethræ,
> Sphincter ani,
> Levator ani,
> Coccygeus.

The *constrictor vaginæ* is analogous to the acceleratores urinæ ; it is continuous posteriorly with the sphincter ani, interlacing with its fibres, and is *inserted* anteriorly into the sides of the corpora cavernosa, and fascia of the clitoris.

The *transversus perinei* is *inserted* into the side of the constrictor vaginæ, and the levator ani into the side of the vagina.

The other muscles are precisely similar in their attachments to those in the male.

Actions. — The acceleratores urinæ being continuous at the middle line, and attached on each side to the bone, by means of their posterior fibres will support the bulbous portion of the urethra, and acting suddenly will propel the semen, or the last drops of urine from the canal. The posterior and middle fibres, according to Krause *, contribute towards the erection of the corpus spongiosum, by producing compression upon the venous structure of the bulb, and the anterior fibres, according to Tyrrell,† assist in the erection of the entire organ by com-

---

* Müller, Archiv für Anatomie, Physiologie, &c. 1837.

† Lectures at the College of Surgeons. 1839.

pressing the vena dorsalis, by means of their insertion into the fascia penis. The erector penis becomes entitled to its name from spreading out upon the dorsum of the organ, into a membranous expansion (fascia penis), which, according to Krause compresses the dorsal vein during the action of the muscle, and especially after the erection of the organ has commenced. The transverse muscles serve to steady the tendinous centre, that the muscles attached to it may obtain a firm point of support. According to Cruveilhier, they draw the anus backwards during the expulsion of the fæces, and antagonise the levatores ani which carry the anus forwards. The compressor urethræ taking its fixed point from the ramus of the ischium at each side, can, says Mr. Guthrie, " compress the urethra so as to close it ; I conceive completely, after the manner of a sphincter." The transverse portion will also have a tendency to draw the urethra downwards, whilst the perpendicular portion will draw it upwards towards the pubis. The inferior fasciculus of the transverse muscle, enclosing Cowper's glands, will assist those bodies in evacuating their secretion. The *external sphincter* being a cutaneous muscle contracts the integument around the anus, and by its attachment to the tendinous centre, and to the point of the coccyx, assists the levator ani in giving support to the opening during expulsive efforts. The *internal sphincter* contracts the extremity of the cylinder of the intestine. The use of the levator ani is expressed in its name. It is the antagonist of the diaphragm and the rest of the expulsory muscles, and serves to support the rectum and vagina during their expulsive efforts. The levator ani acts in unison with the diaphragm, and rises and falls like that muscle in forcible respiration. Yielding to the propulsive action of the abdominal muscles, it enables the outlet of the pelvis to bear a greater force than a resisting structure, and on the remission of such actions, it restores the perineum to its original form. The coccygei muscles restore the coccyx to its natural position, after it has been pressed backwards during defecation or during parturition.

MUSCLES OF THE UPPER EXTREMITY.

The muscles of the upper extremity may be arranged into groups corresponding with the different regions of the limb thus :—

Anterior thoracic region.	*Lateral thoracic region.*
Pectoralis major,	Serratus magnus.
Pectoralis minor,	
Subclavius.	

Anterior scapular region.
Subscapularis.

Posterior scapular region.
Supra-spinatus,
Infra-spinatus,
Teres minor,
Teres major.

Acromial region.
Deltoid.

Anterior humeral region.
Coraco-brachialis,
Biceps,
Brachialis anticus.

Posterior humeral region.
Triceps.

Anterior brachial region.
Superficial layer.
Pronator radii teres,
Flexor carpi radialis,
Palmaris longus,
Flexor sublimis digitorum,
Flexor carpi ulnaris.

Posterior brachial region.
Superficial layer.
Supinator longus,
Extensor carpi radialis longior,
Extensor carpi radialis brevior,
Extensor communis digitorum,
Extensor minimi digiti,
Extensor carpi ulnaris,
Anconeus.

Deep layer.
Flexor profundus digitorum,
Flexor longus pollicis,
Pronator quadratus.

Deep layer.
Supinator brevis,
Extensor ossis metacarpi pollicis,
Extensor primi internodii pollicis,
Extensor secundi internodii pollicis,
Extensor indicis.

HAND.

Radial region.
Abductor pollicis,
Flexor ossis metacarpi (oppo-
nens),
Flexor brevis pollicis,
Adductor pollicis.

Ulnar region.
Palmaris brevis,
Abductor minimi digiti,
Flexor brevis minimi digiti,
Adductor minimi digiti.

Palmar region.
Lumbricales,
Interossei palmares,
Interossei dorsales.

Anterior thoracic region.

Pectoralis major,
Pectoralis minor,
Subclavius.

Dissection.—Make an incision along the line of the clavicle, from the upper part of the sternum to the acromion process; a second along the lower border of the great pectoral muscle, from the lower end of the sternum to the insertion of its tendon into the humerus; and connect the two by a third, carried longitudinally along the middle of the sternum. The integument and superficial fascia are to be dissected together from off the fibres of the muscle, and always in the direction of their course. For this purpose the dissector, if he have the right arm, will commence with the lower angle of the flap; if the left, with the upper angle. He will thus expose the pectoralis major muscle in its whole extent.

The *pectoralis major* muscle *arises* from the sternal two-thirds of the clavicle, from one half the breadth of the sternum its whole length, and from the cartilages of all the true ribs, excepting the first. It is *inserted* by a broad tendon into the anterior bicipital ridge of the humerus.

That portion of the muscle which arises from the clavicle, is separated from that connected with the sternum by a distinct cellular interspace; hence we speak of the *clavicular* portion and *sternal* portion of the pectoralis major. The fibres from this very extensive origin converge towards a narrow insertion, giving the muscle a radiated appearance. But there is a peculiarity about the formation of its tendon which must be carefully noted. The whole of the lower border is folded inwards upon the upper portion, so that the tendon is doubled upon itself. Another peculiarity results from this arrangement: the fibres of the upper portion of the muscle are inserted into the lower part of the ridge; and those of the lower portion, into the upper part.

The pectoralis major muscle is separated from the deltoid by a deep cellular interspace, in which are seen the cephalic vein and the descending branch of the thoracico-acromialis artery. The pectoralis major is now to be removed by dividing its fibres along the lower border of the clavicle, and then carrying the incision perpendicularly downwards, parallel to the sternum, and at about three inches from its border. Divide some loose cellular tissue, and several small branches of the thoracic arteries, and reflect the muscle outwards. We thus bring into view a region of considerable interest, in the middle of which is situated the pectoralis minor.

The *pectoralis minor arises* by three digitations from the third,

fourth, and fifth ribs, and is *inserted* into the coracoid process of the scapula.

The *subclavius* muscle *arises* by a round tendon from the cartilage of the first rib, and is *inserted* into the under surface of the clavicle. This muscle is concealed by the costo-coracoid membrane, an extension of the deep cervical fascia, by which it is invested.

Actions. — The pectoralis major draws the arm against the thorax, while its upper fibres assist the upper part of the trapezius in raising the shoulder, as in supporting weights. The lower fibres depress the shoulder with the aid of the latissimus dorsi. Taking its fixed point from the shoulder, the pectoralis major assists the pectoralis minor, subclavius, and serratus magnus, in drawing up and expanding the chest. The pectoralis minor, in addition to this action, draws upon the coracoid process, and assists in rotating the scapula upon the chest. The subclavius draws the clavicle downwards and forwards, and thereby assists in steadying the shoulder. All the muscles of this group are agents in forced respiration, but are unable to act until the shoulders be fixed.

Lateral thoracic Region.

Serratus magnus.

The *serratus magnus* (serratus, indented like the edge of a saw,) *arises* by fleshy serrations from the nine upper ribs excepting the first, and extends backwards upon the side of the chest, to be *inserted* into the whole length of the base of the scapula. It indigitates by means of its five lower serrations with the obliquus externus abdominis.

Actions. — The serratus magnus is the great external inspiratory muscle, raising the ribs when the shoulders are fixed, and thereby increasing the cavity of the chest. Acting upon the scapula, it draws the shoulder forwards, as we see to be the case in diseased lungs, where the chest has become almost fixed from apprehension of the expanding action of the respiratory muscles.

Anterior scapular Region.

Subscapularis.

The *subscapularis* muscle *arises* from the whole of the under surface of the scapula excepting the superior angle, and terminates by a broad and thick tendon, which is *inserted* into the lesser tuberosity of the humerus. The tendon of this muscle forms a part of the capsule of the joint, glides over a large bursa which separates it from the base of the coracoid process, and communicates with the synovial membrane of the articulation.

Action. — It rotates the head of the humerus inwards, and is a powerful defence to the joint. When the arm is raised, it draws the humerus downwards.

Posterior scapular Region.

| Supra-spinatus, | Teres minor, |
| Infra-spinatus, | Teres major. |

The *supra-spinatus* muscle (*supra*, above ; *spina*, the spine) arises from the whole of the supra-spinous fossa, and is *inserted* into the uppermost depression on the great tuberosity of the humerus. The tendon of this muscle cannot be well seen without cutting away the acromion process with a saw.

The *infra-spinatus* (*infra*, beneath ; *spina*, the spine,) is covered in by a layer of tendinous fascia, which must be removed before the fibres of the muscle can be seen, the deltoid muscle having been previously turned down from its scapular origin. It *arises* from the whole of the infra-spinous fossa, and is *inserted* into the middle depression upon the greater tuberosity of the humerus.

The *teres minor* muscle (*teres*, round) *arises* from the middle third of the inferior border of the scapula, and is *inserted* into the lower depression on the great tuberosity of the humerus. The tendons of these three muscles, with that of the subscapularis, are in immediate contact with the joint, and form part of its ligamentous capsule, thereby preserving the solidity of the articulation. They are therefore the structures most frequently ruptured in dislocation of the shoulder-joint with violence.

The *teres major* muscle *arises* from the lower third of the inferior border of the scapula, encroaching a little upon its dorsal aspect, and is *inserted* in common with the tendon of the latissimus dorsi, into the posterior bicipital ridge. A bursa is situated between the two tendons.

A large triangular space exists between the two teres muscles, which is divided into two minor spaces by the long head of the triceps.

Actions.— The supra-spinatus raises the arm from the side ; but only feebly, from the disadvantageous direction of its force. The infra-spinatus and teres minor are rotators of the head of the humerus outwards. The most important use of these three muscles is the protection of the joint, and defence against displacement of the head of the humerus, in which action they co-operate with the subscapularis. The teres major combines, with the latissimus dorsi, in rotating the arm inwards, and at the same time carrying it towards the side, and somewhat backwards.

Acromial Region.
Deltoid.

The convexity of the shoulder is formed by a large triangular muscle, the *deltoid* (Δ, delta; εἶδος, resemblance), which *arises* from the outer third of the clavicle, from the acromion process, and from the whole length of the spine of the scapula. The fibres from this broad origin converge to the middle of the outer side of the humerus, where they are *inserted* into a rough triangular elevation. This muscle is remarkable for its coarse texture, and the combination of tendinous and muscular fibres. The deltoid muscle may now be cut away from its origin, and turned down, for the purpose of bringing into view the muscles and tendons immediately around the shoulder joint. In so doing, a large bursa will be seen between the under surface of the muscle and the head of the humerus.

Action. — The deltoid is the elevator muscle of the arm in a direct line, and, by means of its extensive origin, can carry the arm forwards or backwards so as to range with the hand a considerable segment of a large circle. The arm, raised by the deltoid, is a good illustration of a lever of the third

Fig. 79.*

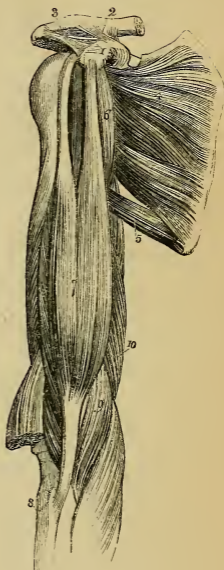

* The muscles of the anterior aspect of the upper arm. 1. The coracoid process of the scapula. 2. The coraco-clavicular ligament (trapezoid), passing upwards to the scapular end of the clavicle. 3. The coraco-acromial ligament, passing outwards to the acromion. 4. The subscapularis muscle. 5. The teres major. 6. The coraco-brachialis. 7. The biceps. 8. The upper end of the radius. 9. The brachialis anticus. 10. The internal head of the triceps. 11. Its external head. 12. A part of the third, or middle head. 13. The supinator longus muscle cut off.

power, so common in the animal machine, by which velocity is gained at the expense of power. In this lever, the weight (hand) is at one extremity, the fulcrum (the glenoid cavity) at the opposite end, and the power (the insertion of the muscle) between the two, but nearer to the fulcrum than the weight.

Anterior Humeral Region.

Coraco-brachialis,
Biceps,
Brachialis anticus.

Dissection.— These muscles are exposed, on the removal of the integument and fascia from the anterior half of the upper arm, and clearing away the cellular tissue.

The *coraco-brachialis,* a name composed of its points of origin and insertion, *arises* from the coracoid process in common with the short head of the biceps, and is *inserted* into a rough line on the inner side of the middle of the humerus.

The *biceps* (*bi* — κεφαλαὶ, two heads) *arises* by two tendons, one the *short head,* from the coracoid process in common with the coraco-brachialis; the other the *long head,* from the upper part of the glenoid cavity. The muscle is *inserted* by a rounded tendon, into the tubercle of the radius. The long head, a long slender tendon, passes through the capsular ligament of the shoulder-joint enclosed in a sheath of the synovial membrane; after leaving the cavity of the joint, it is lodged in the deep groove that separates the two tuberosities of the humerus, the bicipital groove. A small synovial bursa is interposed between the tendon of insertion, and the

Fig. 80.*

---

* A posterior view of the upper arm, showing the triceps muscle.
1. Its external head.   2. Its long, or scapular head.   3. Its internal, or short head.   4. The olecranon process of the ulna.   5. The radius.
6. The capsular ligament of the shoulder-joint.

tubercle of the radius. *At the bend of* the elbow, the tendon of the biceps gives off from its inner side a broad tendinous band, which protects the brachial artery, and is continuous with the fascia of the fore-arm.

The *brachialis anticus* muscle *arises* by two fleshy serrations from the depressions on either side of the insertion of the deltoid, and from the anterior surface of the humerus. Its fibres converge to be *inserted* into the coronoid process of the ulna.

Actions.—The coraco-brachialis draws the humerus inwards, and assists in flexing it upon the scapula. The biceps and brachialis anticus are flexors of the fore-arm, and the former a supinator. The brachialis anticus is a powerful protection to the elbow-joint.

Posterior Humeral region.

Triceps extensor cubiti.

Dissection.—Remove the integument and fascia from the posterior aspect of the upper arm.

The *triceps* (τεῖς κεφαλαὶ, three heads,) *arises* by three heads. Considered in relation to their length, these heads have been named long, short, and middle; and, in reference to their position, internal, external, and middle; the term middle, in the former case, referring to the external head, and in the latter case to the long head. This has given rise to much confusion and misunderstanding. I shall, therefore, confine myself to the designations derived from their relations. The external head *arises* from the humerus immediately below the insertion of the teres minor. The internal head (short) *arises* from the humerus immediately below the insertion of the teres major. The scapular head (long) lies between the two others, and *arises* from the upper third of the inferior border of the scapula. The three heads unite to form a broad muscle, which is *inserted* by an aponeurotic tendon into the olecranon process of the ulna: a small bursa is situated between its tendon and the upper part of the olecranon.

The scapular head of the triceps passes between the teres minor and major, and divides the triangular space between those two muscles into two smaller spaces, one of which is triangular, the other quadrangular. The *triangular space* is bounded by the teres minor, teres major, and scapular head of the triceps; it gives passage to the dorsalis scapulæ artery and veins. The *quadrangular space* is bounded on three sides by the three preceding muscles, and on the fourth by the humerus. Through this space pass the posterior circumflex artery and veins, and circumflex nerve.

Action.—The triceps is an extensor of the fore-arm.

Anterior Brachial region.
Superficial layer.

Pronator radii teres,	Flexor sublimis digitorum,
Flexor carpi radialis,	Flexor carpi ulnaris.
Palmaris longus,	

Dissection. — These muscles are seen by making an incision through the integument along the middle line of the fore-arm, crossing each extremity by a transverse incision, and turning aside the flaps. The superficial and deep fascia are then to be removed.

The *pronator radii teres* arises by two heads; one from the inner condyle of the humerus and fascia of the fore-arm; the other, from the coronoid process of the ulna; the median nerve passing between them. Its tendon is *inserted* into the middle third of the oblique ridge of the radius. The two heads of this muscle are best seen, by cutting away that which arises from the inner condyle, and turning it aside. The second head will then be seen with the median nerve lying across it.

The *flexor carpi radialis* arises from the inner condyle and the sheath of fascia which surrounds it. Its tendon passes through a groove in the scaphoid bone, to be *inserted* into the base of the metacarpal bone of the index finger.

The *palmaris longus* muscle arises from the inner condyle, and from the sheath of fascia which surrounds it. It is *inserted* into the palmar fascia.

Fig. 81*.
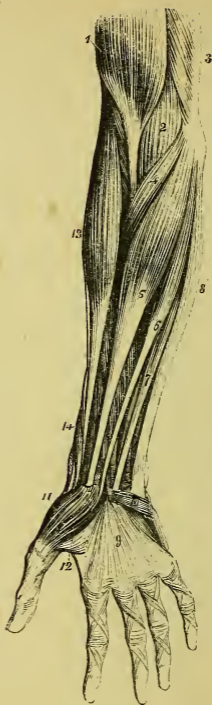

* Superficial layer of muscles of the fore-arm. 1. The lower part of the biceps, with its tendon. 2. A part of the brachialis anticus, seen beneath the biceps. 3. A part of the triceps. 4. The pronator radii teres. 5. The flexor carpi radialis. 6. The palmaris longus. 7. One of the fasciculi of the flexor sublimis digitorum; the rest of the muscle is seen beneath the tendons of the palmaris longus and flexor carpi radialis. 8. The flexor carpi ulnaris. 9. The palmar fascia. 10. The palmaris brevis muscle. 11. The abductor pollicis muscle. 12. One portion of the flexor brevis pollicis. 13. The supinator longus muscle. 14. The extensor ossis metacarpi, and primi internodii pollicis, curving around the lower border of the fore-arm.

Cut the flexor carpi radialis and palmaris longus from their origins, in order to obtain a good view of the whole extent of origin of the flexor sublimis digitorum.

The *flexor sublimis digitorum* (perforatus) *arises* from the inner condyle, coronoid process of the ulna, and oblique line of the radius. The median nerve and ulnar artery pass between its origins. It divides into four tendons, which are *inserted* into the base of the second phalanges of the fingers, splitting at their terminations to give passage to the tendons of the deep flexors; thence its designation, *perforatus*.

The *flexor carpi ulnaris arises* by two heads, one from the inner condyle, the other from the olecranon and upper two-thirds of the inner border of the ulna. The ulnar nerve passes between its two heads. Its tendon is *inserted* into the pisiform bone, and base of the metacarpal bone of the little finger.

Deep layer.

Flexor profundus digitorum,
Flexor longus pollicis,
Pronator quadratus.

Dissection.—This group is brought into view by removing the flexor sublimis, and drawing aside the pronator radii teres.

Fig. 82. *
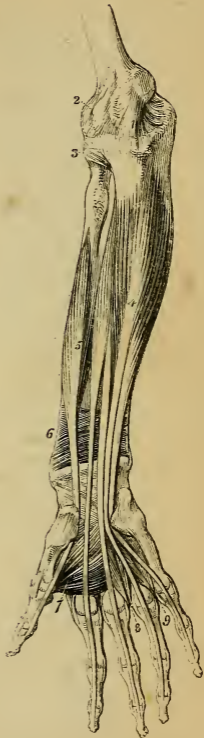

* The deep layer of muscles of the fore-arm. 1. The internal lateral ligament of the elbow-joint. 2. The anterior ligament. 3. The orbicular ligament of the head of the radius. 4. The flexor profundus digitorum muscle. 5. The flexor longus pollicis. 6. The pronator quadratus. 7. The adductor pollicis muscle. 8. The dorsal interosseous muscle of the middle finger, and palmar interosseous of the ring-finger. 9. The dorsal interosseous muscle of the ring-finger, and palmar interosseous of the little-finger.

The *flexor profundus digitorum* (perforans) *arises* from the upper two-thirds of the ulna and part of the interosseous membrane, and terminates in four tendons, which pass beneath the annular ligament, and between the two slips of the tendons of the flexor sublimis (hence its designation, perforans), to be *inserted* into the base of the last phalanges.

Four little muscular fasciculi, called *lumbricales*, are connected with the tendons of this muscle in the hand. They will be described with the muscles of the hand.

The *flexor longus pollicis arises* from the upper two-thirds of the radius, and part of the interosseous membrane. Its tendon passes beneath the annular ligament, to be *inserted* into the base of the last phalanx of the thumb.

If the tendons of the two last muscles be drawn aside or divided, the third muscle of this group will be brought into view, lying across the lower part of the two bones.

The *pronator quadratus arises* from the ulna, and is *inserted* into the lower fourth of the oblique line, on the outer side of the radius. This muscle occupies about the lower fourth of the two bones, is broad at its origin, and narrower at its insertion.

Actions. — The pronator radii teres and pronator quadratus muscles rotate the radius upon the ulna, and render the hand prone. The remaining muscles are flexors : — two flexors of the wrist, flexor carpi radialis and ulnaris ; two of the fingers, flexor sublimis and profundus, the former flexing the second phalanges, the latter the last ; one flexor of the last phalanx of the thumb, flexor longus pollicis. The palmaris longus is a tensor of the palmar fascia.

<div style="text-align:center">

Posterior brachial Region.

Superficial Layer.

Supinator longus,
Extensor carpi radialis longior,
Extensor carpi radialis brevior,
Extensor communis digitorum,
Extensor minimi digiti,
Extensor carpi ulnaris,
Anconeus.

</div>

Dissection. — The integument is to be divided and turned aside, and the fasciæ removed in the same manner as for the anterior brachial region.

The *supinator longus* muscle is placed along the radial border of the fore-arm. It *arises* from the external condyloid ridge of the humerus, nearly as high as the insertion of the deltoid, and is *inserted* into the base of the styloid process of the radius.

This muscle must be divided through the middle, and the two ends turned to either side to expose the next muscle.

The *extensor carpi radialis longior arises* from the external condy-

loid ridge below the preceding. Its tendon passes through a groove in the radius, immediately behind the styloid process, to be *inserted* into the base of the metacarpal bone of the index finger.

The *extensor carpi radialis brevior* is seen by drawing aside the former muscle. It *arises* from the external condyle of the humerus, and is *inserted* into the base of the metacarpal bone of the middle finger. Its tendon is lodged in the same groove on the radius with the extensor carpi radialis longior.

The *extensor communis digitorum arises* from the external condyle, and divides into four tendons, which are *inserted* into the second and third phalanges of the fingers. Opposite the first phalanx each tendon spreads out so as to form a broad aponeurosis, which covers the whole of the posterior aspect of the finger. At the first joint the aponeurosis divides into three slips.

Fig. 83. *

---

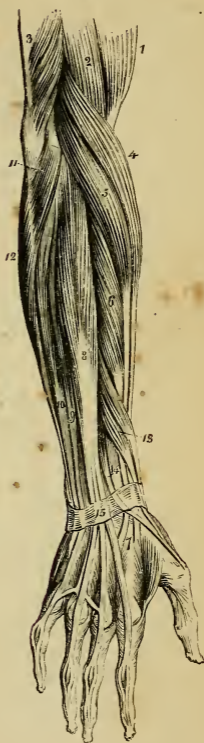

* The superficial layer of muscles on the posterior aspect of the forearm. 1. The lower part of the biceps. 2. Part of the brachialis anticus. 3. The lower part of the triceps, inserted into the olecranon. 4. The supinator longus. 5. The extensor carpi radialis longior. 6. The extensor carpi radialis brevior. 7. The tendons of insertion of these two muscles. 8. The extensor communis digitorum. 9. The extensor minimi digiti. 10. The extensor carpi ulnaris. 11. The anconeus. 12. Part of the flexor carpi ulnaris. 13. The extensor ossis metacarpi and primi internodii muscles lying together. 14. The extensor secundi internodii; its tendon is seen crossing the two tendons of the extensor carpi radialis longior and brevior. 15. The posterior annular ligament. The tendons of the common extensor are seen upon the back of the hand, and their distribution on the dorsum of the fingers.

The middle slip is inserted into the base of the second phalanx, and the two lateral portions are continued onwards on each side of the joint, to be inserted into the last. Little oblique tendinous slips connect the tendons of this muscle as they cross the back of the hand.

The *extensor minimi digiti* (auricularis) is an off-set from the extensor communis. It assists in forming the tendinous expansion on the back of the little finger, and is *inserted* into the two last phalanges. It is to this muscle that the little finger owes its power of separate extension ; and from being called into action when the point of the finger is introduced into the meatus of the ear, for the purpose of removing unpleasant sensations, or producing titillation, the muscle was called by the older writers " auricularis."

The *extensor carpi ulnaris arises* from the external condyle and from the upper two-thirds of the border of the ulna. Its tendon passes through the posterior groove in the lower extremity of the ulna, to be *inserted* into the base of the metacarpal bone of the little finger.

The *anconeus arises* from the outer condyle, and is *inserted* into the olecranon and triangular surface on the upper extremity of the ulna.

Deep Layer.

> Supinator brevis,
> Extensor ossis metacarpi pollicis,
> Extensor primi internodii pollicis,
> Extensor secundi internodii pollicis,
> Extensor indicis.

Dissection.—The muscles of the superficial layer should be removed, in order to bring the deep group completely into view.

The *supinator brevis* cannot be seen in its entire extent, until the radial extensors of the carpus are divided from their origin. It *arises* from the external condyle and external lateral ligament, and winds around the upper part of the radius, to be *inserted* into the upper third of its oblique line. The posterior interosseous artery and nerve are seen perforating the lower border of this muscle.

The *extensor ossis metacarpi pollicis* is placed immediately below the supinator brevis. It *arises* from the ulna, interosseous membrane, and radius, and is *inserted*, as its name implies, into the base of the metacarpal bone of the thumb. Its tendon passes through the groove immediately in front of the styloid process of the radius.

The *extensor primi internodii pollicis*, the smallest of the muscles in this layer, *arises* from the interosseous membrane and radius, and passes through the same groove with the extensor ossis metacarpi, to be *inserted* into the base of the first phalanx of the thumb.

The *extensor secundi internodii pollicis arises* from the ulna and interosseous membrane. Its tendon passes through a distinct canal in the annular ligament, and is *inserted* into the base of the last phalanx of the thumb.

The *extensor indicis arises* from the ulna as high up as the extensor

ossis metacarpi pollicis, and from the interosseous membrane. Its tendon passes through a distinct groove in the radius, and is *inserted* into the aponeurosis formed by the common extensor tendon of the index finger.

The tendons of the extensors, as of the flexor muscles of the fore-arm, are provided with synovial bursæ as they pass beneath the annular ligaments: those of the back of the wrist have distinct sheaths, formed by the posterior annular ligament.

Actions. — The anconeus is associated in its action with the triceps extensor cubiti: it assists in extending the fore-arm upon the arm. The supinator longus and brevis effect the supination of the fore-arm, and antagonize the two pronators. The extensor carpi radialis longior, and brevior, and ulnaris extend the wrist in opposition to the two flexors of the carpus. The extensor communis digitorum restores the fingers to the straight position, after being flexed by the two flexors, sublimis and profundus. The extensor ossis metacarpi, primi internodii, and secundi internodii pollicis, are the especial extensors of the thumb, and serve to balance the actions of the flexor ossis metacarpi, flexor brevis, and flexor longus pollicis. The extensor indicis gives the character of extension to the

Fig. 84.*

---

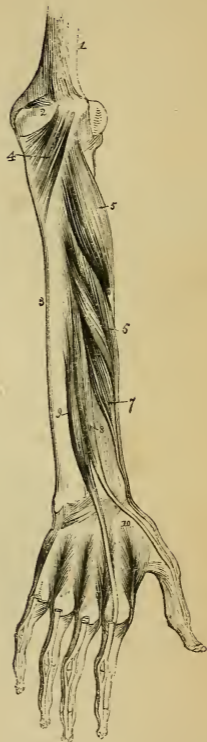

* The deep layer of muscles on the posterior aspect of the fore-arm. 1. The lower part of the humerus. 2. The olecranon. 3. The ulna. 4. The anconeus muscle. 5. The supinator brevis muscle. 6. The extensor ossis metacarpi pollicis. 7. The extensor primi internodii pollicis. 8. The extensor secundi internodii pollicis. 9. The extensor indicis. 10. The first dorsal interosseous muscle. The other three dorsal interossei are seen between the metacarpal bones of the other fingers.

index finger, and is hence named indicator, and the extensor minimi digiti supplies that finger with the power of exercising a distinct extension.

MUSCLES OF THE HAND.

Radial Region.

Abductor pollicis,
Flexor ossis metacarpi (opponens),
Flexor brevis pollicis,
Adductor pollicis.

Dissection.—The hand is best dissected by making an incision along the middle of the palm, from the wrist to the base of the fingers, and crossing it at each extremity by a transverse incision, then turning aside the flaps of integument. For exposing the muscles of the radial region, the removal of the integument and fasciæ on the radial side will be sufficient.

Fig. 85.*

---
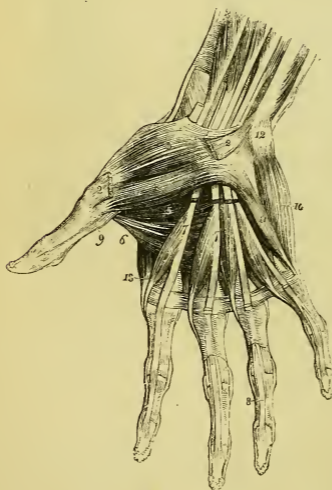

* The muscles of the hand. 1. The annular ligament. 2, 2. The origin and insertion of the abductor pollicis muscle; the middle portion has been removed. 3. The flexor ossis metacarpi, or opponens pollicis. 4. One portion of the flexor brevis pollicis. 5. The deep

The *abductor pollicis arises* from the scaphoid bone and annular ligament. It is *inserted* into the base of the first phalanx.

This muscle must be divided from its origin and turned upwards, in order to see the next.

The *flexor ossis metacarpi* (opponens) *arises* from the trapezium and annular ligament, and is *inserted* into the whole length of the metacarpal bone.

The flexor ossis metacarpi may now be divided from its origin and turned aside, in order to show the next muscle.

The *flexor brevis pollicis* consists of two portions, between which lies the tendon of the flexor longus pollicis. The external portion *arises* from the trapezium and annular ligament; the internal portion from the trapezoides and os magnum. They are both *inserted* into the base of the first phalanx of the thumb, having a sesamoid bone in each of their tendons to protect the joint.

The *adductor pollicis* is a triangular muscle; it *arises* from the whole length of the metacarpal bone of the middle finger; the fibres converge to its *insertion* into the base of the first phalanx.

Ulnar Region.

Palmaris brevis,
Abductor minimi digiti,
Flexor brevis minimi digiti,
Flexor ossis metacarpi (adductor).

Dissection.— Turn aside the ulnar flap of integument in the palm of the hand; in doing this a small subcutaneous muscle, the palmaris brevis, will be exposed. After examining this muscle, remove it with the deep fascia, in order to bring into view the muscles of the little finger.

The *palmaris brevis arises* from the palmar fascia, and passes transversely inwards, to be *inserted* into the integument on the inner border of the hand.

The *abductor minimi digiti arises* from the pisiform bone, and is *inserted* into the base of the first phalanx of the little finger.

---

portion of the flexor brevis pollicis. 6. The adductor pollicis. 7, 7. The lumbricales muscles, arising from the radial side of the deep flexor tendons, upon which the numbers are placed. The tendons of the flexor sublimis have been removed from the palm of the hand. 8. The tendon of the deep flexor, passing between the two terminal slips of the tendon of the flexor sublimis to reach the last phalanx. 9. The tendon of the flexor longus pollicis, passing between the two portions of the flexor brevis to the last phalanx. 10. The abductor minimi digiti. 11. The flexor brevis minimi digiti. The edge of the flexor ossis metacarpi, or adductor minimi digiti, is seen projecting beyond the inner border of the flexor brevis. 12. The prominence of the pisiform bone. 13. The first dorsal interosseous muscle.

The *flexor brevis minimi digiti arises* from the unciform bone and annular ligament, and is *inserted* into the base of the first phalanx.

The *flexor ossis metacarpi* (adductor, opponens) *arises* from the unciform bone and annular ligament, and is *inserted* into the whole length of the metacarpal bone of the little finger.

Palmar Region.

Lumbricales,
Interossei palmares,
Interossei dorsales.

The *lumbricales*, four in number, are accessories to the deep flexor muscles. They *arise* from the radial side of the tendons of the deep flexor, and are *inserted* into the aponeurotic expansion of the extensor tendons on the radial side of the fingers.

The *palmar interossei*, three in number, are placed upon the metacarpal bones, rather than between them. They *arise* from the base of the metacarpal bone of one finger, and are *inserted* into the base of the first phalanx and aponeurotic expansion of the extensor tendon of the same finger. The first belongs to the index finger; the second, to the ring finger; and the third, to the little finger; the middle finger being excluded.

On turning to the dorsum of the hand, the four *dorsal interossei* are seen in the four spaces between the metacarpal bones. They are bipenniform muscles, and *arise* by two heads, from the adjoining sides of the base of the metacarpal bones. They are *inserted* into the base of the first phalanges, and aponeurosis of the extensor tendons.

The first is inserted into the index finger, and from its use is called abductor indicis; the second and third are inserted into the middle finger, compensating its exclusion from the palmar group; the fourth is attached to the ring finger; so that each finger is provided with two interossei, with the exception of the little finger, as may be shown by the adjoining table :—

Index finger	one dorsal (abductor indicis), one palmar,
Middle finger,	two dorsal.
Ring finger	one dorsal, one palmar,
Little finger,	remaining palmar.

The radial artery passes into the palm of the hand between the two heads of the first dorsal interosseous muscle and the perforating branches of the deep palmar arch, between the heads of the other dorsal interossei.

Actions.—The actions of the muscles of the hand are expressed in their names. Those of the radial region belong to the thumb, and provide for three of its movements, *abduction*, *adduction*, and *flexion*. The ulnar group, in like manner, is subservient to the same motions of

the little finger, and the interossei are abductors and adductors of the several fingers. The lumbricales are accessory in their actions to the deep flexors : they were called by the earlier anatomists, *fiducinæ* ; *i. e.* fiddlers' muscles from an idea that they might effect the fractional movements by which the performer is enabled to produce the various notes on that instrument.

In relation to the axis of the hand, the four *dorsal* interossei are *abductors*, and the three palmar, *adductors*. It will therefore be seen that each finger is provided with its proper adductor and abductor, two flexors and (with the exception of the middle and ring fingers) two extensors. The thumb has moreover a flexor and extensor of the metacarpal bone ; and the little finger a flexor of the metacarpal bone without an extensor.

MUSCLES OF THE LOWER EXTREMITY.

The muscles of the lower extremity may be arranged into groups corresponding with the different regions of the hip, thigh, leg, and foot, as in the following table :—

HIP.

Gluteal Region.

Gluteus maximus,
Gluteus medius,
Gluteus minimus,
Pyriformis,
Gemellus superior,
Obturator internus,
Gemellus inferior,
Obturator externus,
Quadratus femoris.

THIGH.

Anterior femoral Region.

Tensor vaginæ femoris,
Sartorius,
Rectus,
Vastus internus,
Vastus externus,
Crureus.

Internal femoral Region.

Iliacus internus,
Psoas magnus,
Pectineus,
Adductor longus,
Adductor brevis,
Adductor magnus,
Gracilis.

Posterior femoral Region,

Biceps,
Semitendinosus,
Semimembranosus.

LEG.

Anterior tibial Region.

Tibialis anticus,
Extensor longus digitorum,
Peroneus tertius,
Extensor longus pollicis.

Fibular Region.

Peroneus longus,
Peroneus brevis.

Posterior tibial Region.
Superficial Group.

Gastrocnemius,
Plantaris,
Soleus.

Deep layer.

Popliteus,
Flexor longus pollicis,
Flexor longus digitorum,
Tibialis posticus.

FOOT.

Dorsal Region.

Extensor brevis digitorum,
Interossei dorsales.

Plantar Region.

1st Layer.

Abductor pollicis,
Abductor minimi digiti,
Flexor brevis digitorum.

2nd Layer.

Musculus accessorius,
Lumbricales.

3rd Layer.

Flexor brevis pollicis,
Adductor pollicis,
Flexor brevis minimi digiti,
Transversus pedis.

4th Layer.

Interossei plantares.

Gluteal Region.

Gluteus maximus,
Gluteus medius,
Gluteus minimus,
Pyriformis,
Gemellus superior,

Obturator internus,
Gemellus inferior,
Obturator externus,
Quadratus femoris.

Dissection.—The subject being turned on its face, and a block
placed beneath the pubis to support the pelvis, the student commences

the dissection of this region, by carrying an incision from the apex of the coccyx along the crest of the ilium to its anterior superior spinous process; or *vice versâ*, if he be on the left side. He then makes an incision from the posterior fifth of the crest of the ilium, to the apex of the trochanter major—this marks the upper border of the gluteus maximus; and a third incision from the apex of the coccyx along the fleshy margin of the lower border of the gluteus maximus, to the outer side of the thigh, about four inches below the apex of the trochanter major. He then reflects the integument, superficial fascia, and deep fascia, which latter is very thin over this muscle, from the gluteus maximus, following rigidly the course of its fibres; and having exposed the muscle in its entire extent, he dissects the integument and superficial fascia from off the deep fascia which binds down the gluteus medius, the other portion of this region.

The *gluteus maximus* (γλουτὸς, nates) is the thick, fleshy mass of muscle, of a quadrangular shape, which forms the convexity of the nates. In structure, it is extremely coarse, being made up of large fibres, which are collected into fasciculi, and these again into distinct muscular masses, separated by deep cellular furrows. It *arises* from the posterior fifth of the crest of the ilium, from the border of the sacrum and coccyx, and from the great sacro-ischiatic ligament. It passes obliquely outwards and downwards, to be *inserted* into the rough line leading from the trochanter major to the linea aspera, and is continuous by means of its tendon with the fascia lata covering the outer side of the thigh. A large bursa is situated between the broad tendon of this muscle and the femur.

The gluteus maximus must be turned down from its origin, in order to bring the next muscles into view.

The *gluteus medius* is placed in front of, rather than beneath the gluteus maximus; and is covered in by a process of the deep fascia, which is very thick and dense. It *arises* from the outer lip of the crest of the ilium for four-fifths of its length, from the surface of bone between that border, and the superior curved line on the dorsum ilii, and from the dense fascia above mentioned. Its fibres converge to the upper part of the trochanter major, into which its tendon is *inserted*.

This muscle should now be removed from its origin and turned down, so as to expose the next which is situated beneath it.

The *gluteus minimus* is a radiated muscle, *arising* from the surface of the dorsum ilii, between the superior and inferior curved lines; its fibres converge to the anterior border of the trochanter major, into which it is *inserted* by means of a rounded tendon.

Fig. 86.*
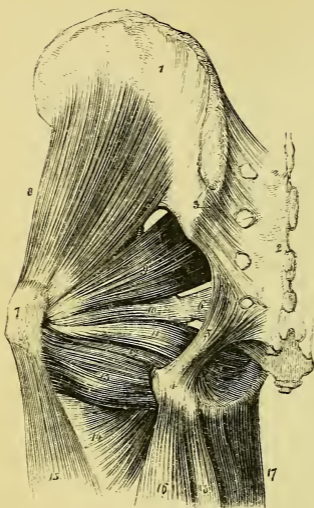

The *pyriformis* muscle (pyrum, a pear, *i. e.* pear-shaped) *arises* from the anterior surface of the sacrum, by little slips that are interposed between the anterior sacral foramina. It passes out of the pelvis, through the great sacro-ischiatic foramen, and is *inserted* by a rounded tendon into the trochanteric fossa of the femur.

---

* The deep muscles of the gluteal region. 1. The external surface of the ilium. 2. The posterior surface of the sacrum. 3. The posterior sacro-iliac ligaments. 4. The tuberosity of the ischium. 5. The great or posterior sacro-ischiatic ligament. 6. The lesser or anterior sacro-ischiatic ligament. 7. The trochanter major. 8. The gluteus minimus. 9. The pyriformis. 10. The gemellus superior. 11. The obturator internus muscle, passing out of the lesser sacro-ischiatic foramen. 12. The gemellus inferior. 13. The quadratus femoris. 14. The upper part of the adductor magnus. 15. The vastus externus. 16. The biceps. 17. The gracilis. 18. The semi-tendinosus.

Immediately below the pyriformis is a small slip of muscle, the *gemellus superior* (gemellus, double, twin) ; it *arises* from the spine of the ischium, and is *inserted* into the upper border of the tendon of the obturator internus, and into the trochanteric fossa of the femur.

The *obturator internus arises* from the inner surface of the anterior wall of the pelvis, being attached to the margin of bone around the obturator foramen, and to the obturator membrane. It passes out of the pelvis through the lesser sacro-ischiatic foramen, and is *inserted* by a flattened tendon into the trochanteric fossa of the femur. The lesser sacro-ischiatic notch, over which this muscle plays as through a pulley, is faced with cartilage, and provided with a synovial bursa to facilitate its movements. The tendon of the obturator is supported on each side by the two gemelli muscles (hence their names), which are inserted into the sides of the tendon, and appear to be auxiliaries or superadded portions of the obturator internus.

The *gemellus inferior arises* from the posterior point of the tuberosity of the ischium, and is *inserted* into the lower border of the tendon of the obturator internus, and into the trochanteric fossa of the femur.

In this region the tendon only of the obturator externus can be seen, situated deeply between the gemellus inferior and the upper border of the quadratus femoris. To expose this muscle fully, it is necessary to dissect it from the anterior part of the thigh, after the removal of the pectineus and adductor longus and brevis muscles.

The *obturator externus* muscle (obturare, to stop up) *arises* from the obturator membrane, and from the surface of bone immediately surrounding it, viz., from the body and ramus of the os pubis and ischium : its tendon passes behind the neck of the femur, to be *inserted* with the external rotator muscles, into the trochanteric fossa of the femur.

The *quadratus femoris* (square-shaped) *arises* from the external border of the tuberosity of the ischium, and is *inserted* into a rough line on the posterior border of the trochanter major, which is thence named linea quadrati.

Actions. — The glutei muscles are abductors of the thigh, when they take their fixed point from the pelvis. Taking their fixed point from the thigh, they steady the pelvis on the head of the femur—this action is peculiarly obvious in standing on one leg ; they assist also in carrying the leg forward, in progression. The gluteus minimus being attached to the anterior border of the trochanter major, rotates the limb slightly inwards. The gluteus medius and maximus, from their insertion into the posterior aspect of the bone, rotate the limb outwards ; the latter is, moreover, a tensor of the fascia of the thigh. The other muscles rotate the limb outwards, everting the knee and foot ; hence they are named external rotators.

Anterior Femoral Region.

Fig. 87.*

Tensor vaginæ femoris,
Sartorius,
Rectus,
Vastus internus,
Vastus externus,
Crureus.

Dissection. — Make an incision along
the line of Poupart's ligament, from the
anterior superior spinous process of the
ilium to the spine of the pubis; and a
second, from the middle of the preceding
down the inner side of the thigh, and
across the inner condyle of the femur, to
the head of the tibia, where it may be
bounded by a transverse incision. Turn
back the integument from the whole of
this region, and examine the superficial
fascia; which is next to be removed in the
same manner. After the deep fascia has
been well considered, it is likewise to
be removed, by dissecting it off in the
course of the fibres of the muscles. As
it might not be convenient to the junior
student to expose so large a surface at
once as ordered in this dissection, the
vertical incision may be crossed by one
or two transverse incisions, as may be
deemed most proper.

The *tensor vaginæ femoris* (stretcher
of the sheath of the thigh) is a short
flat muscle, situated on the outer side
of the hip. It *arises* from the crest of the
ilium, near to its anterior superior
spinous process, and is *inserted* between
two layers of the fascia lata at about
one fourth down the thigh.

---
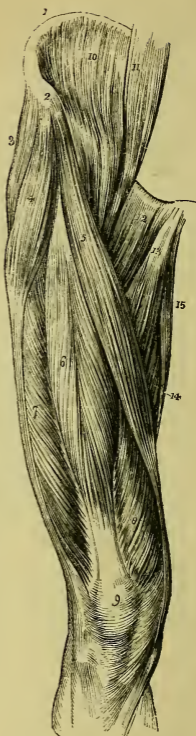

* The muscles of the anterior femoral region. 1. The crest of the
ilium. 2. Its anterior superior spinous process. 3. The gluteus
medius. 4. The tensor vaginæ femoris ; its insertion into the fascia
lata is shown inferiorly. 5. The sartorius. 6. The rectus. 7. The
vastus externus. 8. The vastus internus. 9. The patella. 10. The
iliacus internus. 11. The psoas magnus. 12. The pectineus. 13.
The adductor longus. 14. Part of the adductor magnus. 15. The
gracilis.

The *sartorius* (tailor's muscle) is a long riband-like muscle, *arising* from the notch, immediately beneath the anterior superior spinous process of the ilium: it crosses obliquely the upper third of the thigh, descends behind the inner condyle of the femur, and is *inserted* by an aponeurotic expansion into the inner tuberosity of the tibia. This expansion covers in the insertion of the tendons of the gracilis and semitendinosus muscles. The inner border of the sartorius muscle is the guide to the operation for tying the femoral artery in the middle of its course.

The *rectus* (straight) muscle is fusiform in its shape and bipenniform in the disposition of its fibres. It *arises* by two round tendons — one from the anterior inferior spinous process of the ilium, the other from the upper lip of the acetabulum. It is *inserted* by a broad and strong tendon, into the upper border of the patella. It is more correct to consider the patella as a sesamoid bone, developed within the tendon of the rectus ; and the ligamentum patellæ as the continuation of the tendon to its insertion into the spine of the tibia.

The rectus must now be divided through its middle, and the two ends turned aside, to bring clearly into view the next muscles.

The three next muscles are generally considered collectively under the name of triceps extensor cruris. Adopting this view, the muscle surrounds the whole of the femur, excepting the rough line (linea aspera) upon its posterior aspect. Its division into three parts is not well defined ; the fleshy mass upon each side being distinguished by the names of vastus internus and externus, the middle portion by that of crureus.

The *vastus externus*, narrow below and broad above, *arises* from the outer border of the patella, and is *inserted* into the femur and outer side of the linea aspera, as high as the base of the trochanter major.

The *vastus internus*, broad below and narrow above, *arises* from the inner border of the patella, and is *inserted* into the femur and inner side of the linea aspera as high up as the anterior intertrochanteric line.

The *crureus* (crus, the leg) *arises* from the upper border of the patella, and is *inserted* into the front aspect of the femur, as high as the anterior intertrochanteric line. When the crureus is divided from its insertion, a small muscular fasciculus is often seen upon the lower part of the femur, which is inserted into the pouch of synovial membrane, that extends upwards from the knee-joint, behind the patella. This is named, from its situation, *sub-crureus*, and would seem to be intended to support the synovial membrane.

Actions. — The tensor vagina femoris renders the fascia lata tense, and slightly inverts the limb. The sartorius flexes the leg upon the thigh; and, continuing to act, the thigh upon the pelvis, at the same time carrying the leg across that of the opposite side, into the position in which tailors sit ; hence its name. Taking its fixed point from below, it assists the extensor muscles in steadying the leg, for the sup-

port of the trunk. The other four muscles have been collectively named *quadriceps extensor*, from their similarity of action. They extend the leg upon the thigh, and obtain a great increase of power by their attachment to the patella, which acts as a fulcrum. Taking their fixed point from the tibia, they steady the femur upon the leg, and the rectus, by being attached to the pelvis, serves to balance the trunk upon the lower extremity.

Internal femoral Region.

> Iliacus internus,
> Psoas magnus,
> Pectineus,
> Adductor longus,
> Adductor brevis,
> Adductor magnus,
> Gracilis.

Dissection. — These muscles are exposed by the removal of the inner flap of integument recommended in the dissection of the anterior femoral region. The iliacus and psoas arising from within the abdomen can only be seen in their entire extent after the removal of the viscera from that cavity.

The *iliacus internus* is a flat radiated muscle. It *arises* from the inner concave surface of the ilium; and, after joining with the tendon of the psoas, is *inserted* into the trochanter minor of the femur.

The *psoas magnus* (ψόα, lumbus, a loin), situated by the side of the vertebral column in the loins, is a long fusiform muscle. It *arises* from the intervertebral substances, part of the bodies and bases of the transverse processes, and from a series of tendinous arches, thrown across the constricted portion of the last dorsal and four upper lumbar vertebræ. These arches are intended to protect the lumbar arteries and sympathetic filaments of nerves from pressure, in their passage beneath the muscle. The tendon of the psoas magnus unites with that of the iliacus, and the conjoined tendon is *inserted* into the posterior part of the trochanter minor.

Two synovial bursæ are found in relation with the two last muscles: the first, of considerable size, is situated between their under surface and the border of the pelvis ; the other, much smaller, is interposed between the conjoined tendon and the anterior part of the trochanter minor.

The *pectineus* is the flat quadrangular muscle which *arises* from the pectineal line (pecten, a crest) of the os pubis, and is *inserted* into the line leading from the anterior intertrochanteric line to the linea aspera.

The *adductor longus* (adducere, to draw to), the most superficial of the three adductors, *arises* by a round tendon from the angle of the os pubis; and, assuming a flattened form, is *inserted* into the middle third of the linea aspera.

The pectineus must be divided near its origin and turned outwards, and the adductor longus through its middle, turning its ends to either side, to bring into view the adductor brevis.

The *adductor brevis*, placed beneath the pectineus and adductor longus, is fleshy, and thicker than the adductor longus: it *arises* from the body and ramus of the os pubis, and is *inserted* into the upper third of the linea aspera. It is pierced by the middle perforating artery, and supports the anterior branch of the obturator nerve and artery.

The adductor brevis may now be divided from its origin and turned outwards, or its inner two-thirds may be cut away entirely, when the adductor magnus muscle will be exposed in its entire extent.

The *adductor magnus* is a broad and extensive muscle, forming a septum of division between the muscles situated on the anterior, and those on the posterior aspect of the thigh. It *arises* by fleshy fibres from the ramus and side of the tuberosity of the ischium; and radiating in its passage outwards, is *inserted* into the whole length of the linea aspera, and inner condyle of the femur. The adductor magnus is pierced by five openings: the three superior, for the three perforating arteries; and the fourth, for the termination of the profunda. The fifth is the large oval opening in the tendinous portion of the muscle, that gives passage to the femoral vessels.

The *gracilis* (slender) is situated along the inner border of the thigh. It *arises* by a broad, but very thin, tendon, from the edge of the ramus of the pubis and ischium; and is *inserted* by a rounded tendon into the inner tuberosity of the tibia, beneath the expansion of the sartorius.

Actions.—The iliacus, psoas, pectineus, and adductor longus muscles bend the thigh upon the pelvis, and, at the same time, from the obliquity of their insertion into the lesser trochanter and linea aspera, rotate the entire limb outwards: the pectineus and adductors adduct the thigh powerfully; and, from the manner of their insertion into the linea aspera, they assist in rotating the limb outwards. The gracilis is likewise an adductor of the thigh; but contributes also to the flexion of the leg, by its attachment to the inner tuberosity of the tibia.

Posterior femoral Region.

Biceps,
Semi-tendinosus,
Semi-membranosus.

Dissection.—Remove the integument and fascia on the posterior part of the thigh by two flaps, as on the anterior region, and turn aside the gluteus maximus from the upper part; the muscles may then be examined.

The *biceps flexor cruris* (bi, double, κεφαλὴ, head) *arises* by two

heads, one by a common tendon with the semi-tendinosus; the other muscular, and much shorter, from the lower two-thirds of the external border of the linea aspera. This muscle forms the outer hamstring, and is *inserted* by a strong tendon, into the head of the fibula.

The *semi-tendinosus*, remarkable for its long tendon, *arises* in common with the long head of the biceps, from the tuberosity of the ischium. It is *inserted* into the inner tuberosity of the tibia.

These two muscles must be dissected from the tuberosity of the ischium, to bring into view the origin of the next.

The *semi-membranosus*, remarkable for the tendinous expansion upon its anterior and posterior surfaces, *arises* from the tuberosity of the ischium, in front of the common origin of the two preceding muscles. It is *inserted* into the posterior part of the inner tuberosity of the tibia; at its insertion, the tendon splits into three portions, one of which is inserted in a groove on the inner side of the head of the tibia, beneath the internal lateral ligament. The second is continuous, with an aponeurotic expansion that binds down the popliteus muscle — the popliteal

Fig. 88.*

---
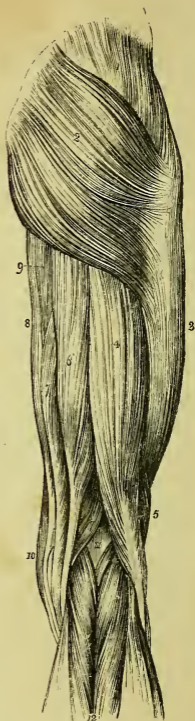

* The muscles of the posterior femoral and gluteal region. 1. The gluteus medius. 2. The gluteus maximus. 3. The vastus externus covered in by fascia lata. 4. The long head of the biceps. 5. Its short head. 6. The semi-tendinosus. 7. The semi-membranosus. 8. The gracilis. 9. A part of the inner border of the adductor magnus. 10. The edge of the sartorius. 11. The popliteal space. 12. The gastrocnemius muscle; its two heads. The tendon of the biceps forms the outer hamstring; and the sartorius with the tendons of the gracilis, semi-tendinosus, and semi-membranosus, the inner hamstring.

fascia; and the third turns upwards and outwards to the external condyle of the femur, forming the posterior ligament of the knee-joint (ligamentum posticum Winslowii).

The tendons of the two last muscles, viz. the semi-tendinosus and semi-membranosus, with those of the gracilis and sartorius, form the inner hamstring.

If the semi-membranosus muscle be turned down from its origin, the student will bring into view the broad and radiated expanse of the adductor magnus, upon which the three flexor muscles above described rest.

Actions. — These three hamstring muscles are the direct flexors of the leg upon the thigh; and, by taking their origin from below, they balance the pelvis on the lower extremities. The biceps from the obliquity of its direction everts the leg when partly flexed, and the semi-tendinosus turns the leg inwards when in the same state of flexion.

Anterior tibial Region.

Tibialis anticus,
Extensor communis digitorum,
Peroneus tertius,
Extensor proprius pollicis.

Dissection.—The dissection of the anterior tibial region is to be commenced by carrying an incision along the middle of the leg, midway between the tibia and the fibula, from the knee to the ankle, and bounding it inferiorly by a transverse incision, extending from one malleolus to the other. And to expose the tendons on the dorsum of the foot, the longitudinal incision may be carried onwards to the outer side of the base of the great toe, and be terminated by another incision directed across the heads of the metatarsal bones.

The *tibialis anticus* muscle (flexor tarsi tibialis) *arises* from the upper two-thirds of the tibia, from the interosseous membrane, and from the deep fascia; its tendon passes through a distinct sheath in the annular ligament, and is *inserted* into the inner side of the internal cuneiform bone, and base of the metatarsal bone of the great toe.

The *extensor longus digitorum arises* from the head of the tibia, from the upper three-fourths of the fibula, from the interosseous membrane, and from the deep fascia. Below, it divides into four tendons, which pass beneath the annular ligament, to be *inserted* into the second and third phalanges of the four lesser toes. The mode of insertion of the extensor tendons, both in the hand and in the foot, is remarkable; each tendon spreads into a broad aponeurosis over the first phalanx; this aponeurosis divides into three slips, the middle one is inserted into the base of the second phalanx, and the two lateral slips are continued onwards, to be inserted into the base of the third.

Fig. 89.*

The *peroneus tertius* (flexor tarsi fibularis) *arises* from the lower fourth of the fibula, and is *inserted* into the base of the metatarsal bone of the little toe. Although apparently but a mere division of the extensor longus digitorum, this muscle may be looked upon as analogous to the flexor carpi ulnaris of the fore-arm. Sometimes it is altogether wanting.

The *extensor proprius pollicis* lies between the tibialis anticus and extensor longus digitorum. It *arises* from the lower two-thirds of the fibula and interosseous membrane. Its tendon passes through a distinct sheath in the annular ligament, and is *inserted* into the base of the last phalanx of the great toe.

Actions.—The tibialis anticus and peroneus tertius are direct flexors of the tarsus upon the leg; acting in conjunction with the tibialis posticus they direct the foot inwards, and with the peroneus longus and brevis outwards. They assist also in preserving the flatness of the foot during progression. The extensor longus digitorum, and extensor proprius pollicis, are direct extensors of the phalanges; but continuing their action, they assist the tibialis anticus and peroneus tertius, in flexing the entire foot upon the leg. Taking their origin from below, they increase the stability of the ankle joint.

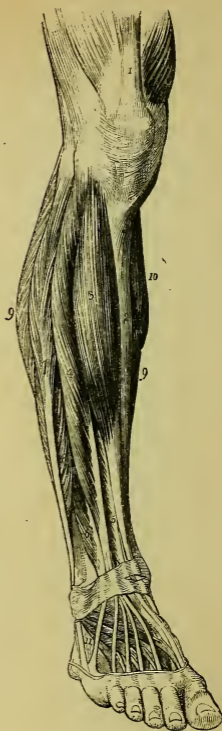

* The muscles of the anterior tibial region. 1. The extensor muscles inserted into the patella. 2. The subcutaneous surface of the tibia. 3. The tibialis anticus. 4. The extensor communis digitorum. 5. The extensor proprius pollicis. 6. The peroneus tertius. 7. The peroneus longus. 8. The peroneus brevis. 9, 9. The borders of the soleus muscle. 10. A part of the inner belly of the gastrocnemius. 11. The extensor brevis digitorum; the tendon in front of this number is that of the peroneus tertius; and that behind it the tendon of the peroneus brevis.

Posterior tibial region.

Superficial Group.

Gastrocnemius,
Plantaris,
Soleus.

Fig 90.*

Dissection.—Make an incision from the middle of the popliteal space down the middle of the posterior part of the leg to the heel, bounding it inferiorly by a transverse incision passing between the two malleoli. Turn aside the flaps of integument and remove the fasciæ from the whole of this region; the gastrocnemius muscle will then be exposed.

The *gastrocnemius* (γαστροκνήμιον, the bellied part of the leg) *arises* by two heads from the two condyles of the femur, the inner head being the longest. They unite to form the beautiful muscle so characteristic of this region of the limb. It is *inserted*, by means of the tendo Achillis, into the lower part of the tuberosity of the os calcis, a synovial bursa being placed between that tendon and the upper part of the tuberosity. The gastrocnemius must be removed from its origin, and turned down, in order to expose the next muscle.

The *plantaris* (planta, the sole of the foot), an extremely diminutive muscle, situated between the gastrocnemius and soleus, *arises* from the outer condyle of the femur; and is *inserted*, by its long and delicately

---

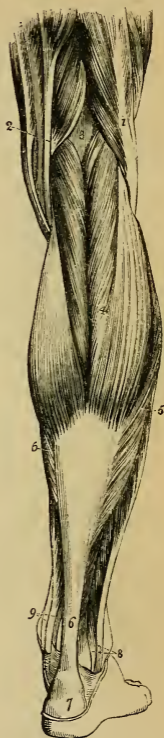

* The superficial muscles of the posterior aspect of the leg. 1. The biceps muscle forming the outer hamstring. 2. The tendons forming the inner hamstring. 3. The popliteal space. 4. The gastrocnemius muscle. 5, 5. The soleus. 6. The tendo Achillis. 7. The os calcis. 8. The tendons of the peroneus longus and brevis muscles passing behind the outer ankle. 9. The tendons of the deep layer passing into the foot behind the inner ankle.

slender tendon, into the inner side of the tuberosity of the os calcis, by the side of the tendo Achillis.

The *soleus* (solea, a sole) is the broad muscle upon which the plantaris rests. It *arises* from the head and upper third of the fibula, from the oblique line and middle third of the tibia. Its fibres converge to the tendo Achillis, by which it is *inserted* into the tuberosity of the os calcis. Between the fibular and tibial origins of this muscle is a tendinous arch, beneath which the popliteal vessels and nerve pass into the leg.

Actions.—The three muscles of the calf draw powerfully on the os calcis, and lift the heel; continuing their action, they raise the entire body. This action is attained by means of a lever of the second power, the fulcrum (the toes) being at one end, the weight (the body supported on the tibia) in the middle, and the power (these muscles) at the other extremity.

They are, therefore, the walking muscles, and perform all movements that require the support of the whole body from the ground, as dancing, leaping, &c. Taking their fixed point from below, they steady the leg upon the foot.

Deep Layer.

Popliteus,
Flexor longus pollicis,
Flexor longus digitorum,
Tibialis posticus.

Dissection.—After the removal of the soleus, the deep layer will be found bound down by an intermuscular fascia which is to be dissected away; the muscles may then be examined.

The *popliteus* muscle (poples, the ham of the leg) forms the floor of the popliteal region at its lower part, and is bound tightly down by a strong fascia derived from the middle slip of the tendon of the semimembranosus muscle. It *arises* by a rounded tendon from a deep groove on the outer side of the external condyle of the femur, beneath the external lateral ligament; and spreading obliquely over the head of the tibia, is *inserted* into the surface of bone above its oblique line. This line is often called, from being the limit of insertion of the popliteus muscle, the popliteal line.

The *flexor longus pollicis* is the most superficial of the three next muscles. It *arises* from the lower two-thirds of the fibula, passes through a distinct tendinous canal into the sole of the foot, and is *inserted* into the base of the last phalanx of the great toe.

The *flexor longus digitorum* (perforans) *arises* from the surface of the tibia, immediately below the popliteal line. Its tendon passes through a sheath common to it and the tibialis posticus behind the inner malleolus into the sole of the foot, where it divides into four tendons, which are *inserted* into the base of the last phalanx of the

four lesser toes, perforating the tendons of the flexor brevis digitorum.

The flexor longus pollicis must now be removed from its origin, and the flexor longus digitorum drawn aside, to bring into view the entire extent of the tibialis posticus.

The *tibialis posticus* (extensor tarsi tibialis) lies upon the interosseous membrane, between the two bones of the leg. It *arises* by two heads from the adjacent sides of the tibia and fibula their whole length, and from the interosseous membrane. Its tendon passes inwards beneath the tendon of the flexor longus digitorum, and runs in the same sheath, lying internally to it, into the sole of the foot, to be *inserted* into the tuberosity of the scaphoid and internal cuneiform bone.

The student will observe that the two latter muscles change their relative position to each other in their course. Thus, in the leg, the position of the three muscles from within outwards, is flexor longus digitorum, tibialis posticus, flexor longus pollicis. At the inner malleolus, the relation of the tendons is tibialis posticus, flexor longus

Fig. 91.*

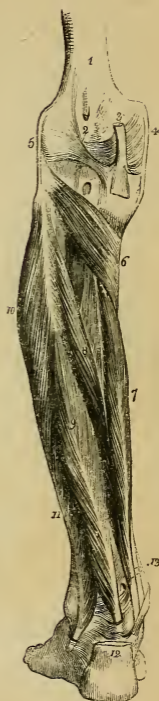

* The deep layer of muscles of the posterior tibial region. 1. The lower extremity of the femur. 2. The ligamentum posticum Winslowii. 3. The tendon of the semi-membranosus muscle dividing into its three slips. 4. The internal lateral ligament of the knee-joint. 5. The external lateral ligament. 6. The popliteus muscle. 7. The flexor longus digitorum. 8. The tibialis posticus. 9. The flexor longus pollicis. 10. The peroneus longus muscle. 11. The peroneus brevis. 12. The tendo Achillis divided at its insertion into the os calcis. 13. The tendons of the tibialis posticus and flexor longus digitorum muscles, just as they are about to pass beneath the internal annular ligament of the ankle; the interval between the latter tendon and the tendon of the flexor longus pollicis is occupied by the posterior tibial vessels and nerve.

digitorum, both in the same sheath ; then a broad groove, which lodges
the posterior tibial artery, venæ comites, and nerve ; and lastly, the
flexor longus pollicis.

Actions. — The popliteus is a flexor of the tibia upon the thigh,
carrying it at the same time inwards so as to invert the leg.   The
flexor longus pollicis, and flexor longus digitorum are the long flexors
of the toes ; their tendons are connected in the foot by a short tendi-
nous band, hence they necessarily act together.   The tibialis posticus
is an extensor of the tarsus upon the leg, and an antagonist to the
tibialis anticus.   It combines with the tibialis anticus in adduction of
the foot.

<div align="center">FOOT.</div>

<div align="center">*Dorsal Region.*</div>

<div align="center">Extensor brevis digitorum,
Interossei dorsales.</div>

The *extensor brevis digitorum* muscle *arises* from the outer side of
the os calcis, crosses the foot obliquely, and terminates in four tendons,
the innermost of which is *inserted* into the base of the first phalanx of
the great toe, and the other three into the sides of the long extensor
tendons of the second, third, and fourth toes.

The *dorsal interossei* muscles are placed between the metatarsal
bones ; they resemble the analogous muscles in the hand in *arising*
by two heads from the adjacent sides of the metatarsal bones ; their
tendons are *inserted* into the base of the first phalanx, and into the
digital expansion of the tendons of the long extensor.

The *first dorsal interosseous* is *inserted* into the inner side of the
second toe, and is therefore an *adductor ;* the other three are *inserted*
into the outer side of the second, third, and fourth toes, and are there-
fore *abductors.*

Communicating arteries (perforantes), between the dorsum and sole
of the foot, pass between the bifid origins of these muscles.

<div align="center">*Plantar Region.*</div>

<div align="center">*First Layer.*</div>

<div align="center">Abductor pollicis,
Abductor minimi digiti,
Flexor brevis digitorum.</div>

Dissection. — The sole of the foot is best dissected by carrying an
incision around the heel, and along the inner and outer borders of the
foot, to the great and little toes.   This incision should divide the in-
tegument and superficial fascia, and both together should be dissected
from the deep fascia, as far forward as the base of the phalanges,
where they may be removed from the foot altogether.   The deep fascia
should then be removed, and the first layer of muscles will be brought
into view.

The *abductor pollicis* lies along the inner border of the foot; it *arises* by two heads, between which the tendons of the long flexors, arteries, veins, and nerves enter the sole of the foot. One head *arises* from the inner side of the tuberosity of the os calcis, the other from the internal annular ligament and plantar fascia. *Insertion*, into the base of the first phalanx of the great toe.

The *abductor minimi digiti* lies along the outer border of the sole of the foot. It *arises* from the outer side of the os calcis, and from the base of the metatarsal bone of the little toe, and is *inserted* into the base of the first phalanx of the little toe.

The *flexor brevis digitorum* (perforatus) is placed between the two preceding muscles. It *arises* from the under surface of the os calcis and plantar fascia, and is *inserted* by four tendons into the base of the second phalanx of the four lesser toes. Each tendon divides, previously to its insertion, to give passage to the tendon of the long flexor; hence its cognomen *perforatus*.

Fig. 92.*
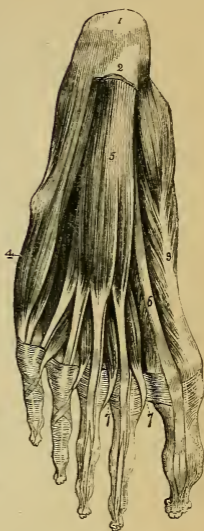

Second Layer.

Musculus accessorius,
Lumbricales.

Dissection. — The three preceding muscles must be divided from their origin, and anteriorly through their tendons, and removed, in order to bring into view the second layer.

---

* The first layer of muscles in the sole of the foot; this layer is exposed by the removal of the plantar fascia. 1. The os calcis. 2. The posterior part of the plantar fascia divided transversely. 3. The abductor pollicis. 4. The abductor minimi digiti. 5. The flexor brevis digitorum. 6. The tendon of the flexor longus pollicis muscle. 7, 7. The lumbricales. On the second and third toes, the tendons of the flexor longus digitorum are seen passing through the bifurcation of the tendons of the flexor brevis digitorum.

The *musculus accessorius arises* by two slips from either side of the under surface of the os calcis ; the inner slip being fleshy, the outer tendinous.   The muscle is *inserted* into the outer side of the tendon of the flexor longus digitorum.

The *lumbricales* (lumbricus, an earthworm) are four little muscles *arising* from the tibial side of the tendons of the flexor longus digitorum, and *inserted* into the expansion of the extensor tendons, and into the base of the first phalanx of the four lesser toes.

Third Layer.

Flexor brevis pollicis,
Adductor pollicis,
Flexor brevis minimi digiti,
Transversus pedis.

Dissection. — The tendons of the long flexors and the muscles connected with them must be removed, to see clearly the attachments of the third layer.

The *flexor brevis pollicis arises* by a pointed tendinous process from the os calcis, the side of the cuboid, and from the external and middle cuneiform bones; and is *inserted* by two heads into the base of the first phalanx of the great toe. Two sesamoid bones are developed in the tendons of insertion of these two heads, and the tendon of the flexor longus pollicis lies in the groove between them.

The *adductor pollicis arises* from the cuboid bone, from the sheath of the tendon of the peroneus longus, and from the base of the third and fourth metatarsal bones. It is *inserted* into the base of the first phalanx of the great toe.

The *flexor brevis minimi digiti arises* from the base of the metatarsal bone of

Fig. 93.*

---

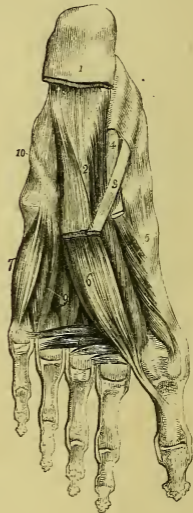

* The third and a part of the second layer of muscles of the sole of the foot. 1. The divided edge of the plantar fascia. 2. The musculus accessorius. 3. The tendon of the flexor longus digitorum, previously to its division. 4. The tendon of the flexor longus pollicis. 5. The flexor brevis pollicis.   6. The adductor pollicis. 7. The flexor brevis minimi digiti.   8. The transversus pedis.   9. Interossei muscles, plantar and dorsal. 10. A convex ridge formed by the tendon of the peroneus longus muscle in its oblique course across the foot.

the little toe, and from the sheath of the tendon of the peroneus longus. It is *inserted* into the base of the first phalanx of the little toe.

The *transversus pedis arises* by fleshy slips, from the heads of the metatarsal bones of the four lesser toes. Its tendon is *inserted* into the base of the first phalanx of the great toe.

Fourth Layer.

Interossei plantares.

The *plantar interossei* muscles are three in number, and are placed *upon* rather than between the metatarsal bones. They *arise* from the base of the metatarsal bones of the three outer toes, and are *inserted* into the inner side of the extensor tendon and base of the first phalanx of the same toes. In their action they are all *adductors*.

Actions. — All the preceding muscles act upon the toes; and the movements which they are capable of executing, may be referred to four heads, viz., flexion, extension, adduction, and abduction. In these actions they are grouped in the following manner :—

Flexion.	*Extension.*
Flexor longus digitorum,	Extensor longus digitorum.
Flexor brevis digitorum,	Extensor brevis digitorum.
Flexor accessorius,	
Flexor minimi digiti.	

Adduction.	*Abduction.*
Interossei, { one dorsal. three plantar.	Interossei, three dorsal, Abductor minimi digiti.

The great toe, like the thumb in the hand, enjoys an independent action, and is provided with distinct muscles to perform its movements. These movements are precisely the same as those of the other toes, viz. :—

Flexion.	*Extension.*
Flexor longus pollicis,	Extensor proprius pollicis,
Flexor brevis pollicis.	Extensor brevis digitorum.

Adduction.	*Abduction.*
Adductor pollicis.	Abductor pollicis.

The only muscles excluded from this table are the lumbricales, four small muscles, which, from their attachments to the tendons of the long flexor, appear to be assistants to their action ; and the transversus pedis, a small muscle placed transversely in the foot across the heads of the metatarsal bones, which has for its office the drawing together of the toes.

CHAPTER IV.

ON THE FASCIÆ.

Fascia (fascia, a bandage) is the name assigned to laminæ of various extent and thickness, which are distributed through the different regions of the body, for the purpose of investing or protecting the softer and more delicate organs. From a consideration of their structure, these fasciæ may be arranged into three classes : — cellular fasciæ, cellulo-fibrous fasciæ, and tendino-fibrous fasciæ.

The *cellular fascia* is best illustrated in the common subcutaneous investment of the entire body, the superficial fascia. This structure is situated immediately beneath the integument over every part of the frame, and is the medium of connection between that layer and the deeper parts. It is composed of cellular tissue containing in its areolæ a considerable abundance of adipose vesicles. The fat, being a bad conductor of caloric, serves to retain the warmth of the body ; while it forms at the same time a yielding tissue, through which the minute vessels and nerves may pass to the papillary layer of the skin, without incurring the risk of obstruction from injury or pressure upon the surface. By dissection, the superficial fascia may be separated into *two layers*, between which are found the superficial or cutaneous vessels and nerves ; as, the superficial epigastric artery, the saphenous veins, the radial and ulnar veins, the superficial lymphatic vessels, also the cutaneous muscles, as the platysma myoides, orbicularis palpebrarum, sphincter ani, &c. In some situations where the deposition of fat would have been injurious to the functions of the part, the cells of the cellular fascia are moistened by a serous exhalation, analogous to the secretion of serous membranes, as in the eyelids and scrotum.

The *cellulo-fibrous fascia* appears to result from a simple condensation of cellular tissue deprived of its fat, and intermingled with strong fibres disposed in various directions, so as to constitute an inelastic membrane of considerable strength. Of this structure is the deep fascia of the neck, some of the fasciæ of the cavities of the trunk, as the thoracic and transversalis fasciæ, and the sheaths of vessels.

The *tendino-fibrous fascia* is the strongest of the three kinds of investing membrane ; it is composed of strong tendinous fibres, running parallel with each other, and connected by other fibres of the same kind passing in different directions. When freshly exposed, it is brilliant and nacreous, and is tough, inelastic, and unyielding. In the

limbs it forms the deep fascia, enclosing and forming distinct sheaths to all the muscles and tendons. It is thick upon the outer and least protected side of the limb, and thinner upon its inner side. It is firmly connected to the bones and to the prominent points of each region, as to the pelvis, knee, and ankle, in the lower, and to the clavicle, scapula, elbow, and wrist in the upper extremity. It assists the muscles in their action, by keeping up a tonic pressure on their surface; and aids materially in the circulation of the fluids in opposition to the laws of gravity; and in the palm of the hand and sole of the foot is a powerful protection to the structures of which these organs are composed. In some situations its tension is regulated by muscular action, as by the tensor vaginæ femoris and gluteus maximus in the thigh, and by the biceps and palmaris longus in the arm; and in other situations it affords an extensive surface for the origin of the fibres of muscles.

The fasciæ may be arranged like the other textures of the body into—1. Those of the head and neck. 2. Those of the trunk. 3. Those of the upper extremity. 4. Those of the lower extremity.

FASCLÆ OF THE HEAD AND NECK.

The *temporal fascia* is a strong tendino-fibrous membrane which covers in the temporal muscle at each side of the head, and gives origin by its internal surface to the superior muscular fibres. It is attached to the whole extent of the temporal ridge above, and to the zygomatic arch below, where it is thick and divided into two layers, the external being connected to the upper border of the arch, and the internal to its inner surface. A small quantity of fat is usually found between these two layers, and a branch of the temporal artery.

The *superficial cervical fascia* contains between its layers the platysma myoides muscle.

The *deep cervical fascia* is a strong cellulo-fibrous layer which invests the muscles of the neck, and retains and supports the vessels and nerves. It commences posteriorly at the ligamentum nuchæ and passes forwards at each side beneath the trapezius muscle to the posterior border of the sterno-mastoid; here it divides into two layers which embrace that muscle and unite upon its anterior border to be continued onwards to the middle line of the neck, where it becomes continuous with the fascia of the opposite side. Besides constituting a sheath for the sterno-mastoid, it also forms sheaths for the other muscles of the neck over which it passes. If the superficial layer of the sheath of the sterno-mastoid be traced upwards, it will be found to pass over the parotid gland and masseter muscle, and be inserted into the zygomatic arch; and if it be traced downwards, it will be seen to pass in front of the clavicle and become lost upon the pectoralis major muscle. If the deep layer of the sheath be examined superiorly, it will be found attached to the styloid process from which it is reflected to the

Fig. 94.*
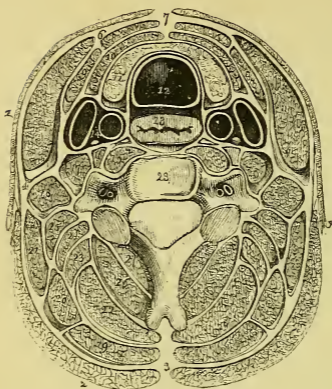

* A transverse section of the neck, showing the deep cervical fascia and its numerous prolongations, forming sheaths for the different muscles. As the figure is symmetrical, the figures of reference are placed only on one side. 1. The platysma myoides. 2. The trapezius. 3. The ligamentum nuchæ, from which the fascia may be traced forwards beneath the trapezius, enclosing the other muscles of the neck. 4. The point at which the fascia divides, to form a sheath for the sterno-mastoid muscle (5). 6. The point of reunion of the two layers of the sterno-mastoid sheath. 7. The point of union of the deep cervical fascia of opposite sides of the neck. 8. Section of the sterno-hyoid. 9. Omo-hyoid. 10. Sterno-thyroid. 11. The lateral lobe of the thyroid gland. 12. The trachea. 13. The œsophagus. 14. The sheath containing the common carotid artery, internal jugular vein, and pneumogastric nerve. 15. The longus colli. The nerve in front of the sheath of this muscle is the sympathetic. 16. The rectus anticus major. 17. Scalenus anticus. 18. Scalenus posticus. 19. The splenius capitis. 20. Splenius colli. 21. Levator anguli scapulæ. 22. Complexus. 23. Trachelo-mastoid. 24. Transversalis colli. 25. Cervicalis ascendens. 26. The semi-spinalis colli. 27. The multifidus spinæ. 28. A cervical vertebra. The transverse processes are seen to be traversed by the vertebral artery and vein.

angle of the lower jaw, forming the stylo-maxillary ligament; and if it be followed downwards, it will be found connected with the tendon of the omo-hyoid muscle, and may thence be traced behind the clavicle where it encloses the subclavius muscle, and being extended from the cartilage of the first rib to the coracoid process, constitutes the costo-coracoid membrane. In front of the sterno-mastoid muscle, the deep fascia, is attached to the border of the lower jaw and os hyoides and forms a distinct sheath for the submaxillary gland. Inferiorly it divides into two layers, one of which passes in front of the sternum, while the other is attached to its superior border.

FASCIÆ OF THE TRUNK.

The *thoracic fascia** is a dense layer of cellulo-fibrous membrane stretched horizontally across the superior opening of the thorax. It is firmly attached to the concave margin of the first rib, and to the inner surface of the sternum. In front it leaves an opening for the connection of the cervical with the thoracic portion of the thymus gland; and behind it forms an arch across the vertebral column, to give passage to the œsophagus.

At the point where the great vessels and trachea pass through the thoracic fascia, it divides into an ascending and descending layer. The *ascending layer* is attached to the trachea, and becomes continuous with the sheath of the carotid vessels, and with the deep cervical fascia; and the *descending layer* descends upon the trachea to its bifurcation, surrounds the large vessels arising from the arch of the aorta, and the upper part of the arch itself, and is continuous with the fibrous layer of the pericardium. It is connected also with the venæ innominatæ and superior cava, and is attached to the cellular capsule of the thymus gland.

" The thoracic fascia," writes Sir Astley Cooper, " performs three important offices :—

" 1st. It forms the upper boundary of the chest, as the diaphragm does the lower.

" 2nd. It steadily preserves the relative situation of the parts which enter and quit the thoracic opening.

" 3rd. It attaches and supports the heart in its situation, through the medium of its connection with the aorta and large vessels which are placed at its curvature."

---

* For an excellent description of this fascia, see Sir Astley Cooper's work on the " Anatomy of the Thymus Gland."

ABDOMINAL FASCÆ.

The lower part of the parietes of the abdomen, and the cavity of the pelvis, are strengthened by a layer of fascia which lines their internal surface, and at the bottom of the latter cavity is reflected inwards to the sides of the bladder. This fascia is continuous throughout the whole of the surface ; but for convenience of description is considered under the several names of transversalis fascia, iliac fascia, and pelvic fascia ; the two former meet at the crest of the ilium, and Poupart's ligament, and the latter is confined to the cavity of the true pelvis.

The fascia transversalis (Fascia* Cooperi) is a cellulo-fibrous lamella which lines the inner surface of the transversalis muscle. It is thick and dense below, near the lower part of the abdomen; but becomes thinner as it ascends, and is gradually lost in the subserous cellular tissue. It is attached inferiorly to the reflected margin of Poupart's ligament and to the crest of the ilium ; internally, to the border of the rectus muscle; and at the inner third of the femoral arch, is continued beneath Poupart's ligament, and forms the anterior segment of the crural canal, or sheath of the femoral vessels.

The internal abdominal ring is situated in this fascia, at about midway between the spine of the pubis, and the anterior superior spine of the ilium, and half an inch above Poupart's ligament ; it is bounded upon its inner side by a well-marked falciform border, but is ill defined around its outer margin. From the circumference of this ring is given off an infundibiliform process which surrounds the testicle and spermatic cord, constituting the fascia propria of the latter, and forms the first investment to the sac of oblique inguinal hernia. It is the strength of this fascia, in the interval between the edge of the rectus and the internal abdominal ring, that defends this portion of the parietes from the frequent occurrence of direct inguinal hernia.

INGUINAL HERNIA.

Inguinal hernia is of two kinds, oblique, and direct.

In *oblique inguinal hernia*, the intestine escapes from the cavity of the abdomen into the spermatic canal, through the *internal abdominal ring*, pressing before it a pouch of peritoneum which constitutes the *hernial sac*, and distending the infundibiliform process of the transversalis fascia. After emerging through the internal abdominal ring, it passes *first* beneath the lower and arched border of the transversalis muscle ; *then* beneath the lower border of the internal oblique muscle; and *finally*, through the external abdominal ring in the aponeurosis of

---

* Sir Astley Cooper first described this fascia in its important relation to inguinal hernia.

the external oblique. From the transversalis muscle it receives no investment; while passing beneath the lower border of the internal oblique, it obtains the cremaster muscle; and, upon escaping at the external abdominal ring, receives the intercolumnar fascia. So that the coverings of an oblique inguinal hernia, after it has emerged through the external abdominal ring, are, from the surface to the intestine, the

> Integument,
> Superficial fascia,
> Intercolumnar fascia,
> Cremaster muscle,
> Transversalis, or infundibiliform fascia,
> Peritoneal sac.

The spermatic canal, which, in the normal condition of the abdominal parietes serves for the passage of the spermatic cord in the male, and the round ligament with its vessels in the female, is about one inch and a half in length. It is bounded *in front* by the aponeurosis of the external oblique muscle; *behind*, by the transversalis fascia, and by the conjoined tendon of the internal oblique and transversalis muscle; *above*, by the arched borders of the internal oblique and transversalis; *below*, by the grooved border of Poupart's ligament; and at each extremity, by one of the abdominal rings, the internal ring at the inner termination, the external ring at the outer extremity. These relations may be more distinctly illustrated by the following plan—

Above.
Lower borders of internal oblique
and transversalis muscle.

In front		*Behind.*
Aponeurosis of external oblique.	Spermatic canal.	Transversalis fascia. Conjoined tendon of internal oblique and transversalis.
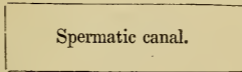

Below.
Grooved border of
Poupart's ligament.

There are three varieties of oblique inguinal hernia :— common, congenital and encysted.

Common oblique hernia is that which has been described above.

Congenital hernia results from the nonclosure of the pouch of peritoneum carried downwards into the scrotum by the testicle, during its descent in the fœtus.

The intestine at some period of life is forced into this canal, and descends through it into the tunica vaginalis, where it lies in contact with

the testicle ; so that congenital hernia has no proper sac, but is contained within the tunica vaginalis. The other coverings are the same as those of common inguinal hernia.

Encysted hernia (hernia infantilis, of Hey) is that form of protrusion in which the pouch of peritoneum forming the tunica vaginalis, being only partially closed, and remaining open externally to the abdomen, admits of the hernia passing into the scrotum, behind the tunica vaginalis. So that the surgeon in operating upon this variety, requires to divide three layers of serous membrane ; the first and second layers being those of the tunica vaginalis; and the third, the true sac of the hernia.

Direct inguinal hernia has received its name from passing *directly* through the external abdominal ring, and forcing before it the opposing parietes. This portion of the wall of the abdomen is strengthened by the conjoined tendon of the internal oblique and transversalis muscle, which is pressed before the hernia, and forms one of its investments. Its coverings are, the

> Integument,
> Superficial fascia,
> Intercolumnar fascia,
> Conjoined tendon,
> Transversalis fascia,
> Peritoneal sac.

Direct inguinal hernia differs from oblique in never attaining the same bulk, in consequence of the resisting nature of the conjoined tendon of the internal oblique and transversalis, and of the transversalis fascia ; in its direction, having a tendency to protrude from the middle line rather than towards it. Thirdly, in making for itself a new passage through the abdominal parietes, instead of following a natural channel ; and fourthly, in the relation of the neck of its sac to the epigastric artery ; that vessel lying to the outer side of the opening of the sac of direct hernia, and to the inner side of oblique hernia.

All the forms of inguinal hernia, are designated *scrotal,* when they have descended into that cavity.

The *fascia iliaca* is the tendino-fibrous investment of the psoas and iliacus muscles ; and, like the fascia transversalis, is thick below, and becomes gradually thinner as it ascends. It is attached superiorly along the edge of the psoas, to the anterior lamella of the aponeurosis of the transversalis muscle, to the ligamentum arcuatum internum, and to the bodies of the lumbar vertebræ, leaving arches corresponding with the constricted portions of the vertebræ for the passage of the lumbar vessels. Lower down it passes beneath the external iliac vessels, and is attached along the

margin of the true pelvis; externally, it is connected to the crest of the ilium; and inferiorly, to the outer two thirds of Poupart's ligament, where it is continuous with the fascia transversalis. Passing beneath Poupart's ligament, it surrounds the psoas and iliacus muscles to their termination, and beneath the inner third of the femoral arch forms the posterior segment of the sheath of the femoral vessels.

The *fascia pelvica* is attached to the inner surface of the pubis and along the margin of the brim of the pelvis, where it is continuous with the iliac fascia. From this extensive origin it descends into the pelvis and divides into two layers the pelvic and obturator.

*Fig. 95.**

---
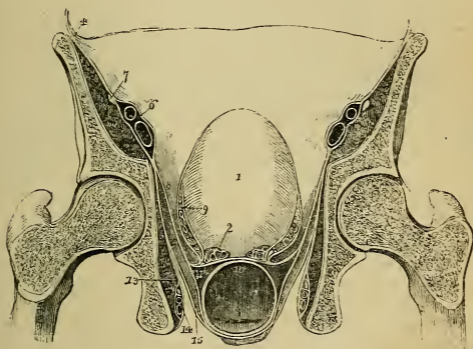

* A transverse section of the pelvis, showing the distribution of the pelvic fascia. 1. The bladder. 2. The vesiculæ seminales divided across. 3. The rectum. 4. The iliac fascia covering in the iliacus and psoas muscles 5; and forming a sheath for the external iliac vessels, 6. 7. The anterior crural nerve excluded from the sheath. 8. The pelvic fascia. 9. Its ascending layer, forming the lateral ligament of the bladder of one side, and a sheath to the vesical plexus of veins. 10. The recto-vesical fascia of Mr. Tyrrell formed by the middle layer. 11. The inferior layer surrounding the rectum and meeting at the middle line with the fascia of the opposite side. 12. The levator ani muscle. 13. The obturator internus muscle, covered in by the obturator fascia, which also forms a sheath for the internal pudic vessels and nerve, 14. 15. The layer of fascia which invests the under surface of the levator ani muscle, the anal fascia.

The *pelvic layer* or *fascia*, when traced from the internal surface of the pubis near to the symphysis, is seen to be reflected inwards to the neck of the bladder so as to form the *anterior vesical ligaments*. Traced backwards, it passes between the sacral plexus of nerves and the internal iliac vessels, and is attached to the anterior surface of the sacrum; and followed from the sides of the pelvis, it descends to the base of the bladder and divides into three layers, one *ascending*, is reflected to the side of that viscus, encloses the vesical plexus of veins, and forms the lateral ligaments of the bladder. A *middle layer* passes inwards between the base of the bladder and the upper surface of the rectum, and is named by Mr. Tyrrell the *recto-vesical fascia*; and an *inferior layer* passes beneath the rectum, and, with the layer of the opposite side, completely invests that intestine.

The *obturator fascia* passes directly downwards from the splitting of the layers of the pelvic fascia, and covers in the obturator internus muscle and the internal pudic vessels and nerve; it is attached to the ramus of the pubis and ischium in front, and below to the falciform margin of the great sacro-ischiatic ligament. Lying between these two layers of fascia is the levator ani muscle, which arises from their angle of separation. The levator ani is covered in inferiorly by a third layer of fascia, which is given off by the obturator fascia, and is continued downwards upon the surface of the muscle to the extremity of the rectum, where it is lost. This layer may be named from its position and inferior attachment the *anal fascia*.

In the perineum there are two fasciæ of much importance, the superficial and deep perineal fascia.

The *superficial perineal fascia* is a thin tendino-fibrous layer, which covers in the muscles of the genital portion of the perineum and the root of the penis. It is firmly attached at each side to the ramus of the pubis and ischium; posteriorly it is reflected backwards beneath the transversi perinei muscles to become connected with the deep perineal fascia; while anteriorly it is continuous with the dartos of the scrotum.

The *deep perineal fascia* (Camper's ligament, triangular ligament) is situated behind the root of the penis, and is firmly stretched across between the ramus of the pubis and ischium of each side so as to constitute a strong septum of defence to the outlet of the pelvis. At its inferior border it divides into two layers, one of which is continued forwards, and is continuous with the superficial perineal fascia; while the other is prolonged backwards to the rectum, and joining with the anal fascia, assists in supporting the extremity of the rectum. The deep perineal fascia is composed of two layers, which are separated from each other by several important parts, and traversed by the membranous portion of the urethra. The anterior layer is nearly plane in its direction and sends a sheath forwards around the anterior termination of the membranous urethra to be attached to the posterior part of the bulb. The posterior layer is oblique and sends a funnel-shaped

Fig. 96.*
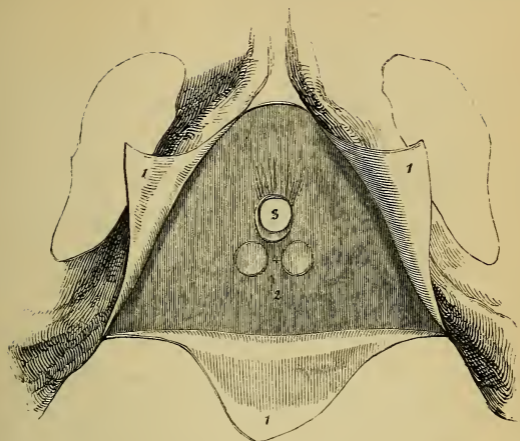

process backwards which invests the commencement of the membranous urethra and the prostate gland. The inferior segment of this funnel-shaped process is continued backwards beneath the prostate gland and the vesiculæ seminales, and is continuous with the recto-vesical fascia of Tyrrell, which is attached posteriorly to the recto-vesical fold of peritoneum, and serves the important office of retaining that duplicature in its proper situation.

Between the two layers of the deep perineal fascia is situated therefore the whole extent of the membranous portion of the urethra, the compressor urethræ muscle, Cowper's glands, the internal pudic and bulbous arteries, and a plexus of veins. Mr. Tyrrell considers the .

---

* The pubic arch with the attachments of the perineal fasciæ. 1, 1, 1. The superficial perineal fascia divided by a Λ shaped incision into three flaps; the lateral flaps are turned over the ramus of the pubis and ischium at each side, to which they are firmly attached; the posterior flap is continuous with the deep perineal fascia. 2. The deep perineal fascia. 3. The opening for the passage of the membranous portion of the urethra, previously to entering the bulb. 4. Two projections of the anterior layer of the deep perineal fascia, corresponding with Cowper's glands.

Fig. 97. *
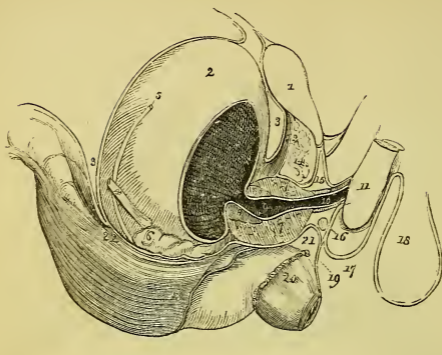

* A side view of the viscera of the pelvis, showing the distribution of the perineal and pelvic fasciæ. 1. The symphysis pubis. 2. The bladder. 3. The recto-vesical fold of peritoneum; passing from the anterior surface of the rectum to the posterior part of the bladder; from the upper part of the fundus of the bladder it is reflected upon the abdominal parietes. 4. The ureter. 5. The vas deferens crossing the direction of the ureter. 6. The vesicula seminalis of the right side. 7, 7. The prostate gland divided by a longitudinal section. 8, 8. The section of a ring of elastic tissue encircling the prostatic portion of the urethra at its commencement. 9. The prostatic portion of the urethra. 10. The membranous portion, enclosed by the compressor urethræ muscle. 11. The commencement of the corpus spongiosum penis, the bulb. 12. The anterior ligaments of the bladder formed by the reflection of the pelvic fascia, from the internal surface of the os pubis to the neck of the bladder. 13. The edge of the pelvic fascia at the point where it is reflected upon the rectum. 14. An interval between the pelvic fascia and deep perineal fascia, occupied by a plexus of veins. 15. The deep perineal fascia; its two layers. 16. Cowper's gland of the right side situated between the two layers below the membranous portion of the urethra. 17. The superficial perineal fascia ascending in front of the root of the penis to become continuous with the dartos of the scrotum (18). 19. The layer of the deep fascia which is prolonged to the rectum. 20. The lower part of the levator ani; its fibres are concealed by the anal fascia. 21. The inferior segment of the funnel-shaped process given off from the posterior layer of the deep perineal fascia, which is continuous with the recto-vesical fascia of Tyrrell. The attachment of this fascia to the recto-vesical fold of peritoneum is seen at 22.

anterior lamella alone as the deep perineal fascia and the posterior lamella, as a distinct layer of fascia covering in a considerable plexus of veins.

FASCIÆ OF THE UPPER EXTREMITY.

The *superficial fascia* of the upper extremity contains between its layers the superficial veins and lymphatics, and the superficial nerves.

The *deep fascia* is thin over the deltoid and pectoralis major muscles, and in the axillary space, but thick upon the dorsum of the scapula, where it binds down the infra-spinatus muscle. It is attached to the clavicle, acromion process and spine of the scapula. In the upper arm it is somewhat stronger, and is inserted into the condyloid ridges, forming the intermuscular septa. In the fore-arm it is very strong, and at the bend of the elbow its thickness is augmented by a broad band, which is given off from the inner side of the tendon of the biceps. It is firmly attached to the olecranon process, to the ulna, and to the prominent points about the wrist. Upon the front of the wrist it is continuous with the anterior annular ligament, which is considered by some anatomists to be formed by the deep fascia, but which I am more disposed to regard as a ligament of the wrist. On the posterior aspect of this joint it forms a strong transverse band, the *posterior annular ligament*, beneath which the tendons of the extensor muscles pass, in distinct sheaths.

The tendons, as they pass beneath the annular ligaments, are surrounded by synovial bursæ. The dorsum of the hand is invested by a thin fascia, which is continuous with the posterior annular ligament.

The *palmar fascia* is divided into three portions. A central portion, which occupies the middle of the palm, and two lateral portions, which spread out over the sides of the hand, and are continuous with the dorsal fascia. The central portion is strong and tendinous: it is narrow at the wrist, where it is attached to the annular ligament, and broad over the heads of the metacarpal bones, where it divides into eight slips, which are inserted into the sides of the bases of the phalanges of each finger. The fascia is strengthened at its point of division into slips by strong fasciculi of transverse fibres, and the arched interval left between the slips gives passage to the tendons of the flexor muscles. The arches between the fingers transmit the digital vessels and nerves, and lumbricales muscles.

FASCIÆ OF THE LOWER EXTREMITY.

The *superficial fascia* contains between its two layers the superficial vessels and nerves of the lower extremity. At the groin these two layers are separated from each other by the superficial lymphatic

glands, and the deeper layer is attached to Poupart's ligament, while the superficial layer is continued into the superficial fascia of the abdomen.

The *deep fascia* of the thigh is named, from its great extent, the *fascia lata ;* it is thick and strong upon the outer side of the limb, and thinner upon its inner and posterior side. That portion of fascia which invests the gluteus maximus is very thin, but that which covers in the gluteus medius is excessively thick, and gives origin, by its inner surface, to the superficial fibres of that muscle. The fascia lata is attached superiorly to Poupart's ligament, the crest of the ilium, sacrum, coccyx, tuberosity of the ischium, ramus of the ischium and pubis and body of the pubis ; in the thigh it is inserted into the linea aspera, and around the knee is connected with the prominent points of that joint. It possesses also two muscular attachments,—by means of the tensor vaginæ femoris, which is inserted between its two layers on the outer side, and the gluteus maximus which is attached to it behind.

In addition to the smaller openings in the fascia lata which transmit the small cutaneous vessels and nerves, there exists, at the upper and inner extremity of the thigh, an oblique foramen, which gives passage to the superficial lymphatic vessels, and the large subcutaneous vein of the lower extremity, the internal saphenous vein, and is thence named the *saphenous opening*. The existence of this opening has given rise to the division of the upper part of the fascia lata into two portions, an iliac portion and a pubic portion.

The *iliac portion* is situated upon the iliac side of the opening. It is attached to the crest of the ilium, and along Poupart's ligament to the spine of the pubis, from which point it is reflected downwards and outwards in an arched direction, and forms a falciform border, which constitutes the outer boundary of the saphenous opening. The edge of this border immediately overlays, and is reflected upon, the sheath of the femoral vessels, and the lower extremity of the curve is continuous with the pubic portion.

The *pubic portion*, occupying the pubic side of the saphenous opening, is attached to the spine of the pubis and pectineal line ; and, passing outwards behind the sheath of the femoral vessels, divides into two layers ; the anterior layer is continuous with that portion of the iliac fascia which forms the sheath of the iliacus and psoas muscles, and the posterior layer is lost upon the capsule of the hip-joint.

The interval between the falciform border of the iliac portion and the opposite surface of the pubic portion is closed by a fibrous layer, which is pierced by numerous openings for the passage of lymphatic vessels, and is thence named *cribriform fascia*. The cribriform fascia is connected with the sheath of the femoral vessels, and forms one of the coverings of femoral hernia. When the iliac portion of the fascia lata is removed from its attachment to Poupart's ligament and is turned aside, the sheath of the femoral vessels (the *femoral* or *crural*

Fig. 98.*
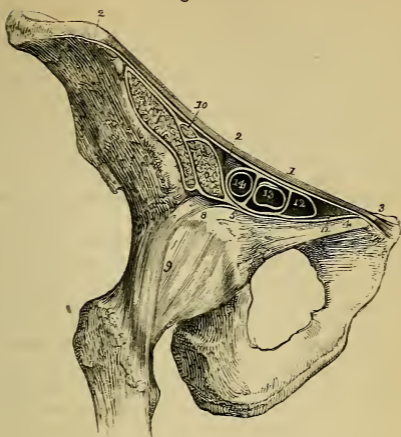

canal) is brought into view; and if Poupart's ligament be carefully divided, the sheath may be isolated, and its continuation with the transversalis and iliac fascia clearly demonstrated. In this view the sheath of the femoral vessels is an infundibiliform continuation of the abdominal fasciæ, closely adherent to the vessels, a little way down the thigh, but much larger than the vessels it contains at Poupart's ligament. If the sheath be opened, the artery and vein will be found

----

* A section of the structures which pass beneath the femoral arch. 1. Poupart's ligament. 2, 2. The iliac portion of the fascia lata, attached along the margin of the crest of the ilium, and along Poupart's ligament, to the spine of the pubis (3). 4. The pubic portion of the fascia lata, continuous at 3 with the iliac portion, and passing outwards behind the sheath of the femoral vessels to its outer border at 5, where it divides into two layers; one is continuous with the sheath of the psoas (6) and iliacus (7), and the other (8) is lost upon the capsule of the hip-joint (9). 10. The femoral nerve, enclosed in the sheath of the psoas and iliacus. 11. Gimbernat's ligament. 12. The femoral ring, within the femoral sheath. 13. The femoral vein. 14. The femoral artery: the two vessels and the ring are surrounded by the femoral sheath, and their septa are sent between the anterior and posterior walls of the sheath, dividing the artery from the vein, and the vein from the femoral ring.

lying side by side, and occupying the outer two-thirds of the sheath, leaving an infundibiliform interval between the vein and the inner wall of the sheath. The superior opening of this space is named the *femoral ring;* it is bounded in front by Poupart's ligament, behind by the os pubis, internally by Gimbernat's ligament, and externally by the femoral vein. The interval itself serves for the passage of the superficial lymphatic vessels from the saphenous opening to a lymphatic gland, which generally occupies the femoral ring; and from thence they proceed into the current of the deep lymphatics. The femoral ring is closed merely by a thin layer of subserous cellular tissue, which retains the lymphatic gland in its position, and is named *septum crurale,* and by the peritoneum. It follows from this description, that the femoral ring must be a weak point in the parietes of the abdomen, particularly in the female, where the *femoral arch,* or space included between Poupart's ligament and the border of the pelvis, is larger than in the male, while the structures which pass through it are smaller. It happens consequently, that if violent or continued pressure be made upon the abdominal viscera, a portion of intestine may be forced through the femoral ring into the infundibiliform space in the sheath of the femoral vessels, carrying before it the peritoneum and the septum crurale,—this constitutes *femoral hernia.* If the causes which give rise to the formation of this hernia continue, the intestine, unable to extend further down the sheath, from its close connection to the vessels will in the next place be forced forwards through the saphenous opening in the fascia lata, carrying before it two additional coverings, the sheath of the vessels, or fascia propria, and the cribriform fascia, and then curving upwards over Poupart's ligament, will become placed beneath the superficial fascia and integument.

The direction which the femoral hernia takes in its descent is at first *downwards,* then *forwards,* and then *upwards;* and in endeavouring to reduce it, the application of the taxis must have reference to this course, and be directed in precisely the reverse order. The coverings of femoral hernia are the

> Integument,
> Superficial fascia,
> Cribriform fascia,
> Fascia propria,
> Septum crurale,
> Peritoneal sac.

The *fascia of the leg* is strong in the anterior tibial region, and gives origin by its inner surface to the upper part of the tibialis anticus, and extensor longus digitorum muscles.

It is firmly attached to the tibia and fibula at each side, and becomes thickened inferiorly into a narrow band, the *anterior annular ligament,* beneath which the tendons of the extensor muscles pass into

the dorsum of the foot in distinct sheaths, lined by synovial bursæ. Upon the outer side it forms a distinct sheath which envelopes the peronei muscles, and ties them to the fibula. The anterior annular ligament is attached by one extremity to the outer side of the os calcis, and divides in front of the joint into two bands ; one of which is inserted into the inner malleolus, while the other spreads over the inner side of the foot, and becomes continuous with the internal portion of the plantar fascia.

The *fascia of the dorsum of the foot*, is a thin layer given off from the lower border of the anterior annular ligament, and continuous at each side with the lateral portions of the plantar fascia.

The *fascia of the posterior part of the leg* is much thinner than the anterior, and consists of two layers, superficial and deep. The *superficial* layer is continuous with the posterior fascia of the thigh, and is increased in thickness upon the outer side of the leg by an expansion derived from the tendon of the biceps ; it terminates inferiorly in the external and internal annular ligaments. The *deep layer* is stretched across between the tibia and fibula, and forms the *intermuscular fascia* between the superficial and deep layer of muscles. It covers in superiorly the popliteus muscle, receives a tendinous expansion from the semi-membranosus muscle, and is attached to the oblique line of the tibia.

The *internal annular ligament* is a strong fibrous band attached above to the internal malleolus, and below to the side of the inner tuberosity of the os calcis. It is continuous above with the posterior fascia of the leg, and below with the plantar fascia, and forms sheaths for the passage of the flexor tendons and vessels, into the sole of the foot.

The *external annular ligament*, shorter than the internal, extends from the extremity of the outer malleolus, to the side of the os calcis, and serves to bind down the tendons of the peronei muscles in their passage beneath the external ankle.

The *plantar fascia* consists of three portions, a middle and two lateral.

The *middle portion* is thick and dense, and is composed of strong tendinous fibres, closely interwoven with each other. It is attached posteriorly to the inner tuberosity of the os calcis, and terminates under the heads of the metatarsal bones in five fasciculi. Each of these fasciculi divides into two slips, which are inserted into each side of the bases of the first phalanges of the toes, leaving an interval between them for the passage of the flexor tendons. The point of division of this fascia into fasciculi and slips, is strengthened by transverse bands, which preserve the solidity of the fascia at its broadest part. The intervals between the toes give passage to the digital arteries and nerves and the lumbricales muscles.

The *lateral portions* are thin, and cover the sides of the sole of the

foot ; they are continuous behind, with the internal and external an-
nular ligaments ; on the inner side, with the middle portion, and exter-
nally, with the dorsal fascia.

Besides constituting a strong layer of investment and defence to the
soft parts situated in the sole of the foot ; these three portions of fascia
sends processes inwards, which form sheaths for the different muscles.
A strong septum is given off from each side of the middle portion of
the plantar fascia, which is attached to the tarsal bones, and divides
the muscles into three groups, a middle and two lateral ; and trans-
verse layers are stretched between these to separate the layers.   The
superficial layer of muscles derives a part of its origin from the plantar
fascia.

CHAPTER V.

ON THE ARTERIES.

THE arteries are the cylindrical tubes which convey the blood from the ventricles of the heart to every part of the body. They are dense in structure, and preserve for the most part the cylindrical form when emptied of their blood, which is their condition after death : hence they were considered by the ancients, as the vessels for the transmission of the vital spirits, * and were therefore named arteries (ἀηρ τηρεῖν, to contain air).

The artery proceeding from the left ventricle of the heart contains the pure or arterial blood, which is distributed throughout the entire system, and constitutes with its returning veins, the *greater* or *systemic circulation.* That which emanates from the right ventricle, conveys the impure blood to the lungs ; and with its corresponding veins establishes the *lesser* or *pulmonary circulation.*

The whole of the arteries of the systemic circulation proceed from a single trunk, named the *aorta,* from which they are given off as branches, and divide and subdivide to their ultimate ramifications, constituting the great arterial tree which pervades by its minute subdivisions, every part of the animal frame. The mode in which the division into branches takes place is deserving of remark. From the aorta the branches for the most part pass off at right angles, as if for the purpose of checking the impetus, with which the blood would otherwise rush along their cylinders from the main trunk ; but, in the limbs a very different arrangement is adopted ; the branches are given off from the principal artery at an acute angle, so that no impediment may be offered to the free circulation of the vital fluid. The division of arteries is usually dichotomous, as of the aorta into the two common iliacs, common carotid into the external and internal, &c. ; but in some few instances a short trunk divides suddenly into several branches which proceed in different directions ; this mode of division is termed an *axis,* as the thyroid and cœliac axis.

---

* To Galen is due the honour of having discovered, that arteries contained blood, and not air.

In the division of an artery into two branches, it is observed that the combined areæ of the two branches is greater than that of the single trunk ; and if the combined areæ of all the branches at the periphery of the body were compared with that of the aorta, it would be seen that the blood, in passing from the aorta into the numerous distributing branches, was flowing through a conical tube of which the apex might be represented by the aorta, and the base by the surface of the entire body. The advantage of this important principle in facilitating the circulation is sufficiently obvious; for the increased channel which is thus provided for the current of the blood, serves to compensate the retarding influence of friction, resulting from the distance of the heart, and the division of the vessels.

Communications between arteries are very free and numerous, and increase in frequency with the diminution in the size of the branches ; so that through the medium of the minute ramifications, the entire body may be considered as one uninterrupted circle of *inosculations*, or *anastomoses* (ἀνὰ between, στόμα mouth). This increase in the frequency of anastomosis in the smaller branches is a provision for counteracting the greater liability to impediment existing in them, than in the larger branches. Where freedom of circulation is of vital importance, this communication of the arteries is very remarkable, as in the circle of Willis in the cranium, or in the distribution of the arteries of the heart. It is also strikingly seen in situations where obstruction is most likely to occur, as in the distribution to the alimentary canal, around joints, or in the hand and foot. Upon this free communication existing everywhere between arterial branches is founded the principle of cure in the ligature of large arteries ; the ramifications of the branches given off from the artery above the ligature, inosculate with those which proceed from the trunk of the vessel below the ligature : these anastomosing branches enlarge and constitute a *collateral circulation*, in which, as is shown in the beautiful preparations made by Sir Astley Cooper, several large branches perform the office of the single obliterated trunk.

The arteries do not terminate directly in veins ; but in an intermediate system of vessels, which, from their minute size, are termed *capillaries* (capillus, a hair). The capillaries constitute a microscopic network, which is distributed through every part of the body, so as to render it impossible to introduce the smallest needle point beneath the skin without wounding several of these fine vessels. It is through the medium of the capillaries, that all the phenomena of nutrition and secretion are performed. They are remarkable for their uniformity of diameter, and for the constant divisions and communications which take place between them, without any alteration of size. They inosculate on one hand with the terminal ramusculi of the arteries ; and on the other with the minute radicles of the veins.

Arteries are composed of three coats, external, middle, and internal. The *external* or *cellular coat* is firm and strong, and serves at the

same time as the chief means of resistance of the vessel, and of connection to surrounding parts. It consists of condensed cellular tissue,
strengthened by an interlacement of glistening fibres which partially
encircle the cylinder of the tube in an oblique direction. Upon the
surface the cellular tissue is loose, to permit of the movements of the
artery in distension and contraction.

The *middle* or *fibrous* coat is composed of yellowish fibres of elastic
tissue, which are disposed in an oblique direction around the cylinder
of the vessel, and cross each other in their course. This coat is elastic
and fragile, and thicker than the external coat. Its elasticity enables
the vessel to accommodate itself to the quantity of blood which it may
contain ; and its fragility is exhibited in some cases of aneurism, and
in the division of the two internal coats in ligature of an artery.

The *internal* coat is a thin serous membrane which lines the interior
of the artery, and gives it the smooth polish which that surface
presents. It is continuous with the lining membrane of the heart, and
through the medium of the capillaries with the venous system.* The
internal is connected to the fibrous coat by a close cellular tissue which
is very liable to disease; and depositions of various kinds ; and is the
seat of the first changes which precede aneurism. The researches of
Henle have demonstrated an epithelium, composed of vesicles and
scales, with central nuclei, upon the surface of this internal coat, analogous to the epithelium of serous and mucous membranes.

The arteries in their distribution through the body are included
in a loose cellular investment which separates them from the surrounding tissues, and is called a *sheath*. Around the principal vessels the
sheath is an important structure ; it is composed of cellulo-fibrous
tissue, intermingled with tendinous fibres, and is continuous with the
fasciae of the region in which the arteries are situated, as with the
thoracic and cervical fasciae in the neck, transversalis and iliac fasciae,
and fascia lata in the thigh, &c. The sheath of the arteries contains
also their accompanying veins, and sometimes a nerve.

The coats of arteries are supplied with blood like other organs of the
body, and the vessels which are distributed to them are named *vasa
vasorum*. They are also provided with nerves ; but the mode of distribution of these nerves is at present undiscovered.

In the consideration of the arteries, we shall first describe the aorta,
and the branches of that trunk, with their subdivisions, which together
constitute the efferent portion of the systemic circulation, and then the
pulmonary artery as the efferent trunk of the pulmonary circulation.

AORTA.

The *aorta* arises from the left ventricle, at the middle of the root of
the heart, opposite the articulation of the fourth costal cartilage with
the sternum. It ascends at first to the right, then curves backwards
and to the left, and descends on the left side of the vertebral column to

the fourth lumbar vertebra.   Hence it is divided into—ascending arch
—and descending aorta.

Fig. 99.*
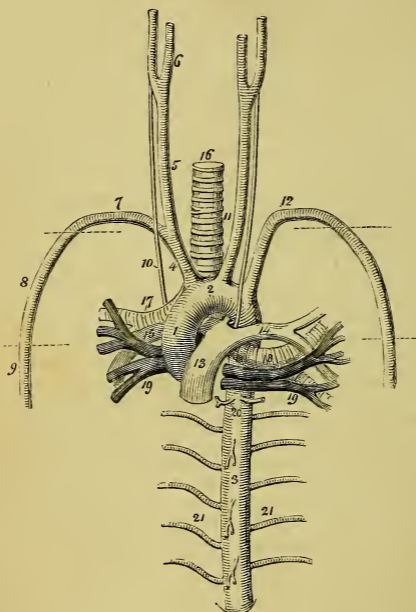

* The large vessels which proceed from the root of the heart, with
their relations ; the heart has been removed. 1. The ascending aorta.
2. The arch. 3. The thoracic portion of the descending aorta. 4.
The arteria innominata dividing into 5, the right carotid, which again
divides at 6, into the external and internal carotids ; and 7. The right
subclavian artery. 8. The axillary artery; its extent is designated by
a dotted line. 9. The brachial artery. 10. The right pneumo-gastric
nerve running by the side of the common carotid, in front of the right

Relations. — The *ascending aorta* has in relation with it, *in front*, the trunk of the pulmonary artery, thoracic fascia, and pericardium ; *behind*, the right pulmonary veins and artery ; to the *right side*, the right auricle and superior cava ; and to the *left*, the left auricle and the trunk of the pulmonary artery.

Plan of the *relations* of the ascending aorta.

In Front.

Pericardium,
Thoracic fascia,
Pulmonary artery.

Right Side.		*Left Side.*
Superior cava,	Ascending aorta.	Pulmonary artery,
Right auricle.		Left auricle.

Behind.

Right pulmonary artery,
Right pulmonary veins.

Arch. — The upper border of the arch is parallel with the upper border of the second sterno-costal articulation of the right side in front, and the second dorsal vertebra behind, and terminates opposite the lower border of the third.

The *anterior surface* of the arch is crossed by the left pneumogastric nerve, and by the cardiac branches of that nerve, and of the sympathetic.

subclavian artery, and behind the root of the right lung. 11. The left common carotid, having to its outer side the left pneumogastric nerve, which crosses the arch of the aorta, and as it reaches its lower border is seen to give off the left recurrent nerve. 12. The left subclavian artery becoming axillary, and brachial in its course, like the artery of the opposite side. 13. The trunk of the pulmonary artery connected to the concavity of the arch of the aorta by a fibrous cord, the remains of the ductus arteriosus. 14. The left pulmonary artery   15. The right pulmonary artery. 16. The trachea. 17. The right bronchus. 18. The left bronchus. 19, 19. The pulmonary veins. 17, 15, and 19, on the right side, and 14, 18, and 19, on the left, constitute the roots of the corresponding lungs, and the relative position of these vessels is carefully preserved. 20. Bronchial arteries. 21, 21. Intercostal arteries ; the branches from the front of the aorta above and below the number 3 are pericardiac and œsophageal branches.

The *posterior surface* of the arch is in relation with the bifurcation of the trachea and great cardiac plexus, the cardiac nerves, left recurrent nerve, and the thoracic duct.

The *superior border* gives off the three great arteries, viz. the innominata, left carotid, and left subclavian.

The *inferior border*, or concavity of the arch, is in relation with the remains of the ductus arteriosus, the cardiac ganglion and left recurrent nerve, and has passing beneath it the right pulmonary artery and left bronchus.

Plan of the *relations* of the arch of the Aorta.

Above.

Arteria innominata,
Left carotid,
Left subclavian.

In Front.		*Behind.*
Left pneumogastric nerve, Cardiac nerves.	Arch of the Aorta.	Bifurcation of the trachea, Great cardiac plexus, Cardiac nerves, Left recurrent nerve, Thoracic duct.

Below.

Cardiac ganglion,
Remains of ductus arteriosus,
Left recurrent nerve,
Right pulmonary artery,
Left bronchus.
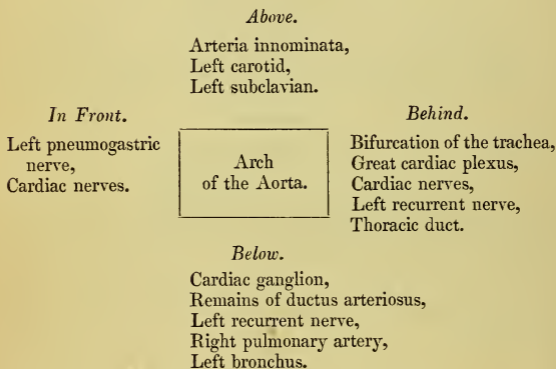

The *descending aorta* is subdivided in correspondence with the two great cavities of the trunk, into the thoracic and abdominal aorta.

The *thoracic aorta* is situated to the left side of the vertebral column, but approaches the middle line as it descends, and at the aortic opening of the diaphragm is altogether in front of the column. After entering the abdomen, it again falls back to the left side.
Relations.—It is in relation, *behind*, with the vertebral column and lesser vena azygos; *in front*, with the œsophagus and right pneumogastric nerve; to the *left side*, with the pleura; and to the *right*, with the thoracic duct.

Plan of the *relations* of the thoracic aorta.

In Front.

Œsophagus,
Right pneumogastric nerve.

Right Side.   *Left Side.*
Thoracic duct.   Thoracic Aorta.   Pleura.

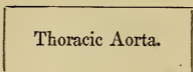

Behind.

Lesser vena azygos,
Vertebral column.

The *abdominal aorta* enters the abdomen through the aortic opening
of the diaphragm, and descends, lying rather to the left side of the
vertebral column, to the fourth lumbar vertebra, where it divides into
the two common iliac arteries.

Relations.—It is crossed, *in front*, by the left renal vein, pancreas,
transverse duodenum, and mesentery, and is embraced by the aortic
plexus ; and, *behind*, is in relation with the thoracic duct, receptaculum
chyli, and left lumbar veins.

On its *left side* is the left semilunar ganglion and sympathetic nerve;
and, on the *right*, the vena cava, right semilunar ganglion, and the
commencement of the vena azygos.

Plan of the *relations* of the abdominal aorta.

In Front.

Left renal vein,
Pancreas,
Transverse duodenum,
Mesentery,
Aortic plexus.
Right Side.   *Left Side.*
Vena cava,   Left semilunar gan-
Right semilunar gan-   Abdominal Aorta.   glion,
    glion,   Sympathetic nerve.
Vena azygos.

Behind.

Thoracic duct,
Receptaculum chyli,
Left lumbar veins.

R

Branches. — The branches of the aorta, arranged in a tabular form
are, —

Ascending aorta	.	.	Coronary.	

Arch of the aorta . . $\left\{\begin{array}{l}\text{Arteria innominata,} \\ \text{Left carotid,} \\ \text{Left subclavian.}\end{array}\right.$ $\left\{\begin{array}{l}\text{Right carotid,} \\ \text{Right subclavian.}\end{array}\right.$

Thoracic aorta . . $\left\{\begin{array}{l}\text{Pericardiac,} \\ \text{Bronchial,} \\ \text{Œsophageal,} \\ \text{Intercostal.}\end{array}\right.$

Abdominal aorta . . $\left\{\begin{array}{l}\text{Phrenic,} \\ \text{Cœliac axis,} \left\{\begin{array}{l}\text{Gastric,} \\ \text{Hepatic,} \\ \text{Splenic.}\end{array}\right. \\ \text{Supra-renal,} \\ \text{Renal,} \\ \text{Superior mesenteric,} \\ \text{Spermatic,} \\ \text{Inferior mesenteric,} \\ \text{Lumbar,} \\ \text{Sacra media,} \\ \text{Common iliacs.}\end{array}\right.$

The *coronary arteries* arise from the aortic sinuses at the commence-
ment of the ascending aorta, immediately above the free margin of the
semilunar valves. The *left*, or *anterior coronary*, passes forwards,
between the pulmonary artery and left appendix auriculæ, and divides
into two branches; one of which winds around the base of the left
ventricle, in the auriculo-ventricular groove, and inosculates with the
right coronary, forming an arterial circle around the base of the heart,
while the other passes along the line of union of the two ventricles,
upon the anterior aspect of the heart, to its apex, where it anastomoses
with the descending branch of the right coronary. It supplies the
left auricle and the adjoining sides of both ventricles.

The *right*, or *posterior coronary*, passes forwards, between the root
of the pulmonary artery and the right auricle, and winds along the
auriculo-ventricular groove, to the posterior median furrow, where it
descends upon the posterior aspect of the heart to its apex, and
inosculates with the left coronary. It is distributed to the right
auricle and to the posterior surface of both ventricles, and sends a
large branch along the sharp margin of the right ventricle to the apex
of the heart.

ARTERIA INNOMINATA.

The *arteria innominata* (fig. 99, No. 4) is the first artery given off by the arch of the aorta. It is an inch and a half in length, and ascends obliquely to the right sterno-clavicular articulation, where it divides into the right carotid and right subclavian arteries.

Relations.—It is in relation, *in front*, with the left vena innominata, and the origins of the sterno-thyroid and sterno-hyoid muscles. *Behind* with the trachea, pneumogastric nerve and cardiac nerves; *externally*, with the right vena innominata and pleura; and, *internally*, with the origin of the left carotid.

Plan of the *relations* of the arteria innominata.

In Front.

Left vena innominata,
Sterno-thyroid,
Sterno-hyoid.

Right Side.	Arteria innominata.	*Left Side.*
Right vena innominata,		Left carotid.
Pleura.		

Behind.

Trachea,
Pneumogastric nerve,
Cardiac nerves.

The arteria innominata occasionally gives off a small branch which ascends along the middle of the trachea to the thyroid gland. This branch has been described by Dr. Harrison as the *middle thyroid artery*, and a knowledge of its existence is extremely important in performing the operation of tracheotomy.

COMMON CAROTID ARTERIES.

The common carotid arteries (χάρα, the head) arise, the *right* from the bifurcation of the arteria innominata opposite the right sterno-clavicular articulation, the *left* from the arch of the aorta. It follows, therefore, that the right carotid is shorter than the left; it is also more anterior; and, in consequence of proceeding from a branch instead of from the main trunk, it is larger than its fellow.

The *right common carotid artery* (fig. 99, No. 5) ascends the neck perpendicularly, from the right sterno-clavicular articulation to a level with the upper border of the thyroid cartilage, where it divides into the external and internal carotid.

The *left common carotid* (fig. 99, No. 11) passes somewhat obliquely outwards from the arch of the aorta to the side of the neck, and thence upwards to a level with the upper border of the thyroid

cartilage, where it divides like the right common carotid into the external and internal carotid.

Relations.—The right common carotid rests, first, upon the longus colli muscle, then upon the rectus anticus major, the sympathetic nerve being interposed. The inferior thyroid artery and recurrent laryngeal nerve pass behind it at its lower part. To its *inner side* is the trachea, recurrent laryngeal nerve, and larynx; to its *outer side*, and enclosed in the same sheath, the jugular vein and pneumogastric nerve; and *in front* the sterno-thyroid, sterno-hyoid, sterno-mastoid, omo-hyoid, and platysma muscles, and the descendens noni nerve. The left common carotid, in addition to the relations just enumerated, which are common to both, is crossed near its commencement by the left vena innominata; it lies upon the trachea; then gets to its side, and is in relation with the œsophagus and thoracic duct: to facilitate the study of these relations, I have arranged them in a tabular form.

Plan of *relations* of the common carotid artery.

In Front.

Platysma,
Descendens noni nerve,
Omo-hyoid,
Sterno-mastoid,
Sterno-hyoid,
Sterno-thyroid.

Externally.		*Internally.*
Internal jugular vein,		Trachea,
Pneumogastric nerve.	Common Carotid Artery.	Larynx,
		Recurrent laryngeal nerve.

Behind.

Longus colli,
Rectus anticus major,
Sympathetic,
Inferior thyroid artery,
Recurrent laryngeal nerve.

Additional relations of the *left common carotid.*

In Front.	*Behind.*	*Internally.*
Left vena innominata.	Trachea.	Œsophagus.
	Thoracic duct.	

EXTERNAL CAROTID ARTERY.

The *external carotid artery* ascends perpendicularly from opposite the upper border of the thyroid cartilage, to the space between the neck of the lower jaw and the meatus auditorius.

Relations.—*In front* it is crossed by the posterior belly of the digastricus, stylo-hyoideus and platysma myoides muscles; by the lingual nerve near its origin; higher up it is situated in the substance of the parotid gland, and is crossed by the facial nerve. *Behind*, it is separated from the internal carotid by the stylo-pharyngeus and stylo-glossus muscles, glosso-pharyngeal nerve, and part of the parotid gland.

Plan of the *relations* of the external carotid artery.

In Front.

Platysma,
Digastricus,
Stylo-hyoid,
Lingual nerve,
Facial nerve,
Parotid gland.

External Carotid Artery.

Behind.

Stylo-pharyngeus,
Stylo-glossus,
Glosso-pharyngeal nerve,
Parotid gland.

Branches.—The branches of the external carotid are ten in number, and may be arranged into three groups, viz.

Anterior.	*Posterior.*
1. Superior thyroid,	4. Mastoid,
2. Lingual,	5. Occipital,
3. Facial.	6. Posterior auricular.

Superior.

7. Ascending pharyngeal,	9. Temporal,
8. Transverse facial,	10. Internal maxillary.

The *anterior branches* arise from the commencement of the external carotid, within a short distance of each other. The lingual and facial, bifurcate, not unfrequently, from a common trunk.

1. The SUPERIOR THYROID ARTERY curves downwards to the thyroid gland to which it is distributed, anastomosing with its fellow of the opposite side, and with the inferior thyroid arteries.

Fig. 100.*

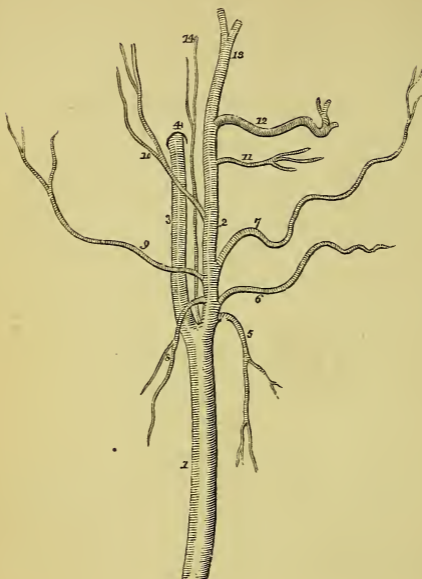

Branches.
Hyoid,
Laryngeal,
Muscular.

---

* The carotid arteries with the branches of the external carotid.
1. The common carotid.   2. The external carotid.   3. The internal
carotid.   4. The carotid foramen in the petrous portion of the tem-
poral bone.   5. The superior thyroid artery.   6. The lingual artery.
7. The facial artery.   8. The mastoid artery.   9. The occipital.   10.
The posterior auricular.   11. The transverse facial artery.   12. The
internal maxillary.   13. The temporal.   14. The ascending pharyn-
geal artery.

The *hyoid* branch is distributed to the insertion of the depressor muscles into the os hyoides, and to the integument.

The *laryngeal* pierces the thyro-hyoidean membrane, in company with the superior laryngeal nerve, and supplies the mucous membrane and muscles of the larynx.

The *muscular* branch is distributed to the depressor muscles of the os hyoides and larynx.

A small branch is generally found crossing the crico-thyroidean membrane, and sending its ramifications into the interior of the larynx; it may be called the *inferior laryngeal.*

2. The LINGUAL ARTERY crosses obliquely the great cornu of the os hyoides; secondly, it passes forwards parallel with the os hyoides; thirdly, it ascends to the under surface of the tongue; and fourthly, runs forward in a serpentine direction to its tip under the name of the *ranine artery.*

Relations.—The *first* part of its course rests upon the great cornu of the os hyoides, and the origin of the middle constrictor muscle of the pharynx; the *second* is situated between the middle constrictor and hyo-glossus muscles, the latter separating it from the lingual nerve; in the *third* part of its course, it lies between the hyo-glossus and genio-hyo-glossus; and in the fourth (ranine), rests upon the lingualis to the tip of the tongue.

Branches.

Hyoid,
Dorsalis linguæ,
Sublingual.

The *hyoid* branch is distributed to the origins of the elevator muscles of the os hyoides.

The *dorsalis linguæ* ascends along the posterior border of the hyo-glossus muscle to the dorsum of the tongue, and is distributed to the tongue and fauces, anastomosing with its fellow of the opposite side.

The *sublingual* branch runs along the anterior border of the hyo-glossus, and is distributed to the sublingual gland and muscles of the tongue.

3. FACIAL ARTERY.—The *facial artery* ascends obliquely to the submaxillary gland, in which it lies embedded. It then curves around the body of the lower jaw, close to the anterior inferior angle of the masseter muscle, ascends to the angle of the mouth, and thence to the angle of the eye, where it is named the *angular artery.* The facial artery is very tortuous in its course over the buccinator muscle to accommodate itself to the movements of the jaws.

Relations. — Below the jaw it passes beneath the digastricus and stylo-hyoid muscles; on the body of the lower jaw it is covered by the platysma myoides, and at the angle of the mouth by the depressor anguli oris and zygomatic muscles.

Its *branches* are divided into those which are given off below the jaw and those on the face: they may be thus arranged:—

Below the Jaw.

Inferior palatine,
Submaxillary,
Submental.

On the Face.

Masseteric,
Inferior labial,
Inferior coronary,
Superior coronary,
Lateralis nasi.

The *inferior palatine* branch ascends between the stylo-glossus and stylo-pharyngeus muscles, to be distributed to the tonsil and soft palate, and anastomoses with the posterior palatine branch of the internal maxillary.

The *submaxillary* are the numerous small branches supplying the submaxillary gland.

The *submental* branch runs forwards upon the mylo-hyoid muscle, under cover of the body of the lower jaw, and anastomoses with branches of the sublingual and inferior dental arteries.

The *masseteric* branches are distributed to the masseter and buccinator muscles.

The *inferior labial* branch is distributed to the muscles and integument of the lower lip.

The *inferior coronary* runs along the edge of the lower lip, close to the mucous membrane, and inosculates with the corresponding artery of the opposite side.

The *superior coronary* follows the same course along the upper lip, inosculating with the opposite superior coronary artery, and at the middle of the lip it sends branches upwards to supply the septum of the nose and the mucous membrane.

The *lateralis nasi* is distributed to the ala and septum of the nose.

The *inosculations* of the facial artery are very numerous: thus it anastomoses with the sublingual branch of the lingual, with the ascending pharyngeal, and posterior palatine arteries, with the inferior dental as it escapes from the mental foramen, infra-orbital at the infra-orbital foramen, transverse facial on the side of the face, and at the angle of the eye with the nasal and frontal branches of the ophthalmic artery.

4. The MASTOID ARTERY turns downwards, to be distributed to

the sterno-mastoid muscle, and the lymphatic glands of the neck ; sometimes it is replaced by two small branches.

5. The OCCIPITAL ARTERY passes backwards beneath the posterior belly of the digastricus, the tracchelo-mastoid, and sterno-mastoid muscles, to the occipital groove in the mastoid portion of the temporal bone.   It then ascends between the splenius and complexus muscles, and is distributed upon the occiput, anastomosing with the opposite occipital, the posterior auricular, and temporal arteries.   The lingual nerve curves around this artery near its origin from the external carotid.

Branches. — It gives off only two branches, inferior meningeal, and princeps cervicis.

The *inferior meningeal* ascends by the side of the internal jugular vein, and passes through the foramen lacerum posterius, to be distributed to the dura mater.

The *arteria princeps cervicis* is a large irregular branch.   It descends the neck between the complexus and semi-spinalis colli, and inosculates with the profunda cervicis of the subclavian.   This branch is the means of establishing a very important collateral circulation between the branches of the carotid and subclavian, in ligature of the common carotid artery.

6. The POSTERIOR AURICULAR ARTERY arises from the external carotid, above the digastric and stylo-hyoid muscles, and ascends beneath the lower border of the parotid gland, and behind the concha, to be distributed to the external ear and side of the head, anastomosing with the occipital and temporal arteries ; some of its branches pass through fissures in the fibro-cartilage, to be distributed to the anterior surface of the pinna.   The anterior auricular arteries are branches of the temporal.

Branches. — The posterior auricular gives off but one named branch, the *stylo-mastoid*, which enters the stylo-mastoid foramen to be distributed to the aquæductus Fallopii and tympanum.

7. The ASCENDING PHARYNGEAL ARTERY arises from the external carotid, near to its bifurcation, and ascends between the internal carotid and the side of the pharynx to the base of the skull, where it divides into branches which enter the foramina in that region, to be distributed to the dura mater.   It supplies the pharynx, tonsils, and Eustachian tube.

8. The TRANSVERSALIS FACIEI arises from the external carotid whilst that trunk is lodged within the parotid gland ; it crosses the masseter muscle, lying parallel with and a little above Stenon's duct; and is distributed to the muscles and integument on the side of the face, inosculating with the infra-orbital and facial arteries.

9. The TEMPORAL ARTERY is one of the two terminal branches of the external carotid.   It ascends over the root of the zygoma; and at about an inch and a half above the zygomatic arch, divides into an anterior and a posterior temporal branch.   The *anterior temporal* is dis-

tributed over the front of the temple and arch of the skull, and anastomoses with the opposite anterior temporal, and with the supra-orbital and frontal arteries. The *posterior temporal* curves upwards and backwards, and inosculates with its fellow of the opposite side, with the posterior auricular and occipital arteries.

The trunk of the temporal artery is covered in by the parotid gland and attrahens aurem muscle, and rests upon the temporal fascia.

Branches.

Anterior auricular,
Middle temporal.

The *anterior auricular arteries* are distributed to the anterior portion of the pinna.

The *middle temporal branch* passes through an opening in the temporal fascia immediately above the zygoma, and supplies the temporal muscle inosculating with the deep temporal arteries.

Dissection. — The *internal maxillary artery* passes inwards behind the neck of the lower jaw to the deep structures in the face; we require, therefore, to remove several parts for the purpose of seeing it completely. To obtain a good view of the vessel, the zygoma should be sawn across in front of the external ear, and the malar bone near to the orbit. Turn down the zygomatic arch with the masseter muscle. In doing this, a small artery and nerve will be seen crossing the sigmoid arch of the lower jaw, and entering the masseter muscle (the *masseteric*). Cut away the tendon of the temporal muscle from its insertion into the coronoid process, and turn it upwards towards its origin: some vessels will be seen entering its under surface; these are the *deep temporal.* Then saw the ramus of the jaw across its middle, and dislocate it from its articulation with the temporal bone. Be careful in doing this to carry the blade of the knife close to the bone, lest any branches of nerves should be injured. Next remove this portion of bone, and with it the external pterygoid muscle. The artery, together with the deep branches of the inferior maxillary nerve, will be seen lying upon the internal pterygoid. These are to be carefully freed of fat and cellular tissue, and then examined.

10. The INTERNAL MAXILLARY ARTERY (fig. 100, No. 12) is one of the two terminal branches of the external carotid. Commencing in the substance of the parotid gland, opposite the meatus auditorius externus, it passes in the first instance horizontally forwards behind the neck of the lower jaw; it next ascends obliquely between the two pterygoid muscles to the upper part of the tuberosity of the superior maxillary bone; and between the two heads of the external pterygoid muscle bends into the spheno-maxillary fossa. The artery may, therefore, in consideration of its course, be divided into three portions :—maxillary, pterygoid, and spheno-maxillary.

The internal maxillary artery frequently pursues another course,

which is that preferred by Dr. Harrison, and described by Haller. After passing behind the neck of the lower jaw, it curves around the lower border of the external pterygoid muscle near its origin, and ascends obliquely forwards upon the outer side of that muscle ; it then passes between the two heads of the external pterygoid and enters the pterygo-maxillary fossa.

Relations. — The *maxillary* portion is situated between the ramus of the jaw and internal lateral ligament, lying parallel with the auricular nerve ; the *pterygoid* portion between the two pterygoid muscles, and between the gustatory and dental nerves. The *pterygo-maxillary* portion lies between the two heads of the external pterygoid muscle, and in the spheno-maxillary fossa is in relation with Meckel's ganglion.

When the artery passes externally to the external pterygoid muscle, it lies between that muscle and the temporal, and passes between the two heads of the external pterygoid.

Branches.

Maxillary portion,
- Tympanic,
- Inferior dental,
- Arteria meningea media,
- Arteria meningea parva.

Pterygoid portion,
- Deep temporal branches,
- External pterygoid,
- Internal pterygoid,
- Masseteric,
- Buccal.

Pterygo-maxillary portion,
- Superior dental,
- Infra-orbital,
- Pterygo-palatine,
- Spheno-palatine,
- Posterior palatine,
- Vidian.

The *tympanic* branch is very small and not likely to be seen in an ordinary dissection ; it passes into the tympanum through the fissura Glaseri.

The *inferior dental* descends to the dental foramen, and enters the canal of the lower jaw in company with the dental nerve. At the chin it escapes with the nerve from the mental foramen, and anastomoses with the inferior labial and submental branches of the facial. It supplies the teeth of the lower jaw, sending small branches along the canals in their roots.

The *arteria meningea media* ascends to the foramen spinosum in the spinous process of the sphenoid bone, and entering the cranium, divides into an anterior and a posterior branch. The *anterior branch*

crosses the great ala of the sphenoid to the groove or canal in the anterior inferior angle of the parietal bone, and divides into branches, which ramify upon the external surface of the dura mater, and anastomose with corresponding branches from the opposite side. The posterior branch crosses the squamous portion of the temporal bone to the posterior part of the dura mater and cranium. The branches of the arteria meningea media are distributed chiefly to the bones of the skull; and in the middle fossa, it sends a small branch through the hiatus Fallopii to the facial nerve.

The *meningea parva* is a small branch which ascends to the foramen ovale, and passes into the skull to be distributed to the Casserian ganglion and dura mater.

The *muscular branches* are distributed, as their names imply, to the five muscles of the maxillary region; the *temporal* branches are two in number.

The *superior dental* artery is given off from the internal maxillary, just as that vessel is about to make its turn into the spheno-maxillary fossa. It descends upon the tuberosity of the superior maxillary bone, and sends its branches through several small foramina to supply the posterior teeth of the upper jaw. The terminal branches are continued forwards upon the alveolar process, to be distributed to the gums and to the sockets of the teeth.

The *infra-orbital* would appear, from its size, to be the proper continuation of the artery. It runs along the infra-orbital canal with the superior maxillary nerve, sending branches into the orbit and downwards through canals in the bone, to supply the mucous lining of the antrum and the teeth of the upper jaw, and escapes from the infra-orbital foramen; inosculating with the facial and transverse facial arteries.

The *pterygo-palatine* is a small branch which passes through the pterygo-palatine canal, and supplies the upper part of the pharynx and Eustachian tube.

The *spheno-palatine*, or nasal, enters the superior meatus of the nose through the spheno-palatine foramen in company with the nasal branches of Meckel's ganglion, and divides into two branches, one of which is distributed to the mucous membrane of the septum, while the other supplies the mucous membrane of the lateral walls of the nares.

The *posterior palatine* artery descends along the posterior palatine canal, in company with the posterior palatine branches of Meckel's ganglion, and is distributed to the palate; while in the posterior palatine canal it sends a small branch backwards, through the small posterior palatine foramen, to supply the soft palate.

The *Vidian branch* passes backwards along the pterygoid canal, and is distributed to the sheath of the Vidian nerve, and Eustachian tube.

INTERNAL CAROTID ARTERY.

The internal carotid artery curves slightly outwards from the bifurcation of the common carotid, and then ascends nearly perpendicularly to the carotid foramen in the petrous bone. It next passes *inwards* along the carotid canal, *forwards* by the side of the sella turcica, and *upwards* by the anterior clinoid process, where it pierces the dura mater and divides into three terminal branches. The course of this artery is remarkable for the number of angular curves which it forms; one or two of these flexures are sometimes seen in the cervical portion of the vessel near the base of the skull, and by the side of the sella turcica it resembles the italic letter *s.* placed horizontally.

Relations.—In the consideration of its connections, the artery is divisible into a cervical, petrous, cavernous, and cerebral portion. The *cervical portion* is in relation *posteriorly* with the rectus anticus major, sympathetic nerve, pharyngeal and laryngeal nerves, which cross behind it, and near the carotid foramen with the glosso-pharyngeal, pneumogastric and lingual nerves, and partly with the internal jugular vein. *Internally* it is in relation with the side of the pharynx, the tonsil, and the ascending pharyngeal artery. *Externally* with the internal jugular vein, glosso-pharyngeal, pneumogastric, and lingual nerves, and *in front* with the stylo-glossus, and stylo-pharyngeus muscles, glosso-pharyngeal nerve, and parotid gland.

Plan of the *relations* of the *cervical portion* of the internal carotid artery.

In Front.

Parotid gland,
Stylo-glossus muscle,
Stylo-pharyngeus muscle,
Glosso-pharyngeal nerve.

Internally.		*Externally.*
Pharynx,		Jugular vein,
Tonsil,	Internal Carotid Artery.	Glosso-pharyngeal,
Ascending pharyngeal artery.		Pneumogastric,
		Lingual nerve.

Behind.

Superior cervical ganglion,
Pneumogastric nerve,
Glosso-pharyngeal,
Pharyngeal nerve,
Superior laryngeal nerve,
Sympathetic nerve,
Rectus anticus major.

The *petrous portion* is in relation with the carotid plexus, and is covered in by the Casserian ganglion.

The *cavernous portion* is situated in the inner wall of the cavernous sinus, and is in relation by its outer side with the lining membrane of the sinus, the sixth nerve, and the ascending branches of the carotid plexus. The third, fourth, and ophthalmic nerves are placed in the outer wall of the cavernous sinus, and are separated from the artery by the lining membrane of the sinus.

The *cerebral portion* of the artery is lodged in the fissure of Sylvius.

Branches.—The cervical portion of the internal carotid gives off no branches; from the other portions are derived the following : —

> Tympanic,
> Anterior meningeal,
> Ophthalmic,
> Anterior cerebral,
> Middle cerebral,
> Posterior communicating.

The *tympanic* is a small branch which enters the tympanum through a minute foramen in the carotid canal.

The *anterior meningeal* is distributed to the dura mater and Casserian ganglion.

The *Ophthalmic artery* arises from the cerebral portion of the internal carotid, and enters the orbit through the foramen opticum, immediately to the outer side of the optic nerve. It then crosses the optic nerve, and runs along the inner wall of the orbit to the inner angle of the eye, where it divides into two terminal branches, the frontal and nasal.

Branches.—The branches of the ophthalmic artery may be arranged into two groups :—first, those distributed to the orbit and surrounding parts ; and secondly, those which supply the muscles and globe of the eye. They are—

First Group.	*Second Group.*
Lachrymal,	Muscular,
Supra-orbital,	Anterior ciliary,
Posterior ethmoidal,	Ciliary short and long,
Anterior ethmoidal,	Centralis retinæ.
Palpebral,	
Frontal,	
Nasal.	

The *lachrymal* is the first branch of the ophthalmic artery, and is usually given off before that artery enters the optic foramen. It follows the course of the lachrymal nerve, along the upper border of the external rectus muscle, and is distributed to the lachrymal gland and upper eyelid.

The *supra-orbital* artery follows the course of the frontal nerve, resting on the levator palpebræ muscle : it passes through the supra-orbital foramen, and is distributed to the muscles and integument of the forehead.

The *ethmoidal* arteries, *posterior* and *anterior*, pass through the ethmoidal foramina, and are distributed to the ethmoidal cells and nasal fossæ.

The *palpebral* arteries, *superior* and *inferior*, encircle the eyelids to which they are distributed.

The *frontal* artery, one of the terminal branches of the ophthalmic, emerges from the orbit at its inner angle, and is distributed upon the middle of the forehead.

The *nasal* artery, the other terminal branch of the ophthalmic, sends a branch to the ridge of the nose, and inosculates with the *angular artery*.

The *muscular branches,* usually two in number, *superior* and *inferior,* supply the muscles of the orbit ; and upon the anterior aspect of the globe of the eye give off the *anterior ciliary* arteries, which pierce the sclerotic near its margin of connection with the cornea, and supply the iris. It is the congestion of these vessels that gives rise to the vascular zone around the cornea in iritis.

The *ciliary arteries* are divisible into three groups, — short, long, and anterior.

The *short ciliary* are very numerous ; they pierce the sclerotic around the entrance of the optic nerve, and supply the choroid coat and ciliary processes. The *long ciliary,* two in number, pierce the sclerotic upon opposite sides of the globe of the eye, and pass forwards between it and the choroid to the iris to which they are distributed. The *anterior* are the branches of the muscular arteries.

The *centralis retinæ* artery pierces the optic nerve, and passes forwards in the centre of its cylinder to the retina, where it divides into branches, which form the inner layer of that membrane. It supplies the retina, hyaloid membrane, and zonula ciliaris ; and, by means of a branch sent forwards through the centre of the vitreous humour in a tubular sheath of the hyaloid membrane, the capsule of the lens.

The *Anterior cerebral artery* passes forwards in the great longitudinal fissure between the two hemispheres of the brain ; then curves backwards along the corpus callosum, and inosculates with the posterior cerebral artery. It gives branches to the inner surface of the hemispheres. The two anterior cerebral arteries are connected soon after their origin by a short anastomosing trunk, the *anterior communicating.*

The *Middle cerebral artery* passes outwards along the fissure of Sylvius, and divides into several large branches, which supply the anterior and middle lobes. Near its origin it gives off the numerous small branches which enter the substantia perforata, to be distributed to the corpus striatum.

The *Posterior communicating artery*, very variable in size, sometimes double, and sometimes altogether absent, passes backwards and inosculates with the posterior cerebral, a branch of the basilar artery.

SUBCLAVIAN ARTERY.

The *subclavian artery*, on the right side, arises from the arteria innominata, opposite the sterno-clavicular articulation, and on the left from the arch of the aorta. The right is consequently shorter than the left, and is situated nearer to the anterior wall of the chest; it is also greater in diameter, from being a branch of a branch, in place of a division from the main trunk.

The course of the subclavian artery is divisible, for the sake of precision and surgical observation, into three portions. The first portions of the right and left arteries differ in their course and relations in correspondence with their dissimilarity of origin. The other two portions are precisely alike on both sides.

The *first portion*, on the *right side*, ascends obliquely outwards to the inner border of the scalenus anticus. On the *left side* it ascends perpendicularly to the inner border of that muscle. The *second portion* curves outwards behind the scalenus anticus; and the *third portion* passes downwards and outwards beneath the clavicle, to the lower border of the first rib, where it becomes the axillary artery.

Relations.—The *first portion*, on the *right side*, is in relation in *front* with the internal jugular and subclavian veins, and is crossed by the pneumogastric nerve, cardiac nerves, and phrenic nerve. *Behind* and *beneath* it is invested by the pleura, and is crossed by the right recurrent laryngeal nerve and vertebral vein. The *first portion* on the *left side* is in relation in front with the pleura, the vena innominata, the pneumogastric and phrenic nerves (which lie parallel to it), and the left carotid artery. To its *inner side*, is the œsophagus; and *behind*, the thoracic duct, longus colli, and vertebral column.

Plan of the *relations* of the *first portion* of the *right* subclavian artery.

In Front.

Internal jugular vein,
Subclavian vein,
Pneumogastric nerve,
Cardiac nerves,
Phrenic nerve.

Right subclavian artery.

Behind.

Pleura,
Recurrent laryngeal nerve,
Vertebral vein.

Plan of the *relations* of the *first portion* of the *left* subclavian artery:

<div align="center">

In Front.
Pleura,
Vena innominata,
Pneumogastric nerve,
Phrenic nerve,
Left carotid artery.

</div>

Inner Side.
Œsophagus.

Left subclavian artery.

<div align="center">

Behind.
Thoracic duct,
Longus colli,
Vertebral column.

</div>

The *second portion* is situated between the two scaleni, and is supported by the margin of the first rib. The scalenus anticus separates it from the subclavian vein and phrenic nerve.

The *third portion* is in relation, *in front*, with the subclavian vein; *behind*, with the scalenus posticus; *below*, with the first rib; and, *above*, with the brachial plexus.

Plan of the *relations* of the *third portion* of the subclavian artery.

<div align="center">

Above.
Brachial plexus.

</div>

In Front.
Subclavian vein.

Subclavian artery, Third portion.

Behind.
Scalenus posticus.
<div align="center">

Below.
First rib.

</div>

Branches.—The branches of the subclavian are given off from the artery before it arrives at the margin of the first rib. The profunda cervicis and superior intercostal frequently encroach upon the second portion, and in varieties of origin a branch or branches may be found proceeding from the third portion.

<div align="right">s</div>

Fig. 101.*

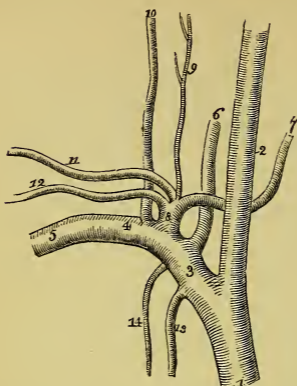

The primary branches are five in number, the three first being ascending, and the two latter descending; they are the—

Vertebral,

Thyroid axis, { Inferior thyroid,
Supra-scapular,
Posterior scapular,
Superficialis cervicis.

Profunda cervicis,
Superior intercostal,
Internal mammary.

The VERTEBRAL ARTERY is the largest of the branches of the subclavian artery; it ascends through the foramina in the transverse processes of all the cervical vertebræ, excepting the last; then winds backwards around the articulating process of the atlas; and piercing the dura mater, enters the skull through the foramen magnum. The

---

* The branches of the right subclavian artery. 1. The arteria innominata. 2. The right carotid. 3. The first portion of the subclavian artery. 4. The second portion. 5. The third portion. 6. The vertebral artery. 7. The inferior thyroid. 8. The thyroid axis. 9. The superficialis cervicis. 10. The profunda cervicis. 11. The posterior scapular or transversalis colli. 12. The supra-scapular. 13. The internal mammary artery. 14. The superior intercostal.

two arteries unite at the lower border of the pons Varolii, to form the *basilar artery.*

Dr. John Davy* has observed that, when the vertebral arteries differ in size, the left is generally the larger: thus in ninety-eight cases he found the left vertebral the larger twenty-six times, and the right only eight. In the same number of cases he found a small band stretching across the cylinder of the basilar artery, near the junction of the two vertebral arteries seventeen times, and in a few instances a small communicating trunk between the two vertebral arteries previously to their union. I have several times seen this communicating branch, and have a preparation now before me in which it is exhibited.

The BASILAR ARTERY, so named from its position at the base of the skull, runs forwards to the upper border of the pons Varolii, where it divides into four ultimate branches, two to either side.

Branches.—The branches of the vertebral and basilar arteries are the following :—

Vertebral, { Lateral spinal,
Anterior spinal,
Posterior spinal,
Posterior meningeal,
Inferior cerebellar.

Basilar, { Transverse,
Superior cerebellar,
Posterior cerebral.

The *lateral spinal* branches enter the intervertebral foramina, and are distributed to the dura mater of the spinal cord.

The *anterior spinal* is a small branch which unites with its fellow of the opposite side, on the front of the medulla oblongata. The artery formed by the union of these two vessels descends along the anterior aspect of the spinal cord, to which it distributes branches as far as the cauda equina.

The *posterior spinal* winds around the medulla oblongata to the posterior aspect of the cord, and descends on either side nearly as far as the cauda equina, communicating very freely with the spinal branches of the intercostal and lumbar arteries.

The *posterior meningeal*, often a branch of the inferior cerebellar, is a small branch to the dura mater, lining the inferior occipital fossæ.

The *inferior cerebellar* arteries wind around the upper part of the medulla oblongata to the under surface of the cerebellum, to which they are distributed.

---

* Edinburgh Medical and Surgical Journal, 1839.

The *transverse* branches of the basilar artery supply the pons Varolii, and adjacent parts of the brain.

The *superior cerebellar* arteries, two of the terminal branches of the basilar, are distributed to the upper surface of the cerebellum inosculating with the inferior cerebellar. This artery gives off a small branch which accompanies the seventh pair of nerves into the meatus auditorius internus.

The *posterior cerebral* arteries, the other terminal branches of the basilar, pass on each side to the posterior lobes of the cerebrum, and communicate on the corpus callosum with the anterior cerebral arteries. They are separated from the superior cerebellar artery, near their origin by the third pair of nerves, and are in close relation with the fourth pair, in their course around the crura cerebri. Anteriorly, near their origin, they give off a tuft of small vessels, which enter the locus perforatus, and they receive the posterior communicating arteries from the internal carotid.

The communications established between the anterior cerebral arteries in front, and the internal carotids and posterior cerebral arteries behind, by the communicating arteries, constitute the circle of Willis. This remarkable communication at the base of the brain is formed by the anterior communicating branch, anterior cerebrals, and internal carotid arteries in front, and by the posterior communicating, posterior cerebrals, and basilar artery behind.

The THYROID AXIS is a short trunk which divides almost immediately after its origin into four branches, some of which are occasionally branches of the subclavian artery itself.

The INFERIOR THYROID ARTERY ascends obliquely behind the sheath of the carotid vessels, to the inferior part of the thyroid gland, to which it is distributed, and sends branches to the trachea, lower part of the larynx, and œsophagus. It is in relation with the middle cervical ganglion of the sympathetic, which rests upon it.

The SUPRA-SCAPULAR ARTERY (transversalis humeri) passes obliquely backwards behind the clavicle, and over the ligament of the notch, to the supra-spinatus fossa. It crosses in its course the scalenus anticus muscle, phrenic nerve and subclavian artery, is distributed to the muscles on the dorsum of the scapula, and inosculates with the posterior scapular, and beneath the acromion process with the dorsal branch of the subscapular artery.

The POSTERIOR SCAPULAR ARTERY (transversalis colli) passes transversely across the subclavian triangle at the root of the neck, to the superior angle of the scapula. It then descends along the posterior border to its inferior angle, where it inosculates with the subscapular artery, a branch of the axillary. In its course across the neck, it passes in front of the scalenus anticus, and across the brachial plexus; in the rest of its course it is covered in by the trapezius, levator anguli scapulæ, rhomboideus minor, and rhomboideus major muscles. Sometimes it passes behind the scalenus anticus, and between the

Fig. 102.*
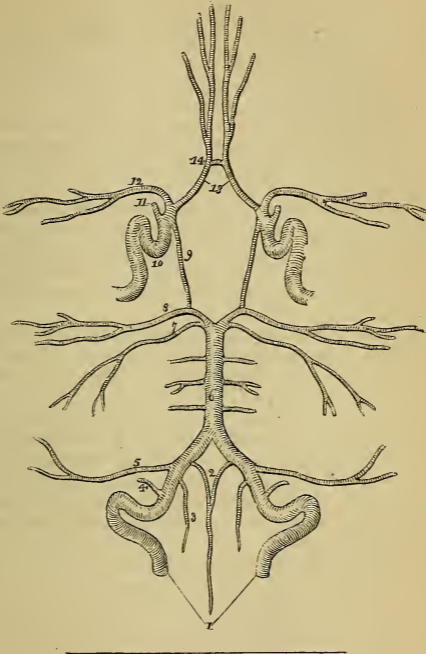

* The circle of Willis. The branches of the arteries have references only on one side, on account of their symmetrical distribution. 1. The vertebral arteries. 2. The two anterior spinal branches uniting to form a single vessel. 3. One of the posterior spinal arteries. 4. The posterior meningeal. 5. The inferior cerebellar. 6. The basilar artery giving off its transverse branches to either side. 7. The superior cerebellar artery. 8. The posterior cerebral. 9. The posterior communicating branch of the internal carotid. 10. The internal carotid artery, showing the curvatures it makes within the skull. 11. The ophthalmic artery divided across. 12. The middle cerebral artery. 13. The anterior cerebral arteries connected by, 14. The anterior communicating artery.

nerves, which constitute the brachial plexus. Cruveilhier considers this artery to arise more frequently from the third portion of the subclavian artery than from the first.

The posterior scapular gives branches to the neck, and opposite the angle of the scapula inosculates with the profunda cervicis. It supplies the muscles of the posterior border of the scapula, and establishes an important anastomotic communication between the branches of the external carotid, subclavian, and axillary arteries.

The SUPERFICIALIS CERVICIS ARTERY (cervicalis anterior) is a small vessel, which ascends upon the anterior tubercles of the transverse processes of the cervical vertebræ, and distributes branches to the deep muscles and glands of the neck.

The PROFUNDA CERVICIS (cervicalis posterior) passes backwards between the transverse processes of the seventh cervical and first dorsal vertebra, and then ascends the back part of the neck, between the complexus and semi-spinalis colli muscles. It inosculates above with the princeps cervicis of the occipital artery, and below with the posterior scapular.

The SUPERIOR INTERCOSTAL ARTERY descends behind the pleura upon the necks of the first two ribs, and inosculates with the first aortic intercostals. It gives off two branches which supply the two first intercostal spaces.

The INTERNAL MAMMARY ARTERY descends by the side of the sternum, resting upon the costal cartilages, to the diaphragm: it then pierces the anterior fibres of the diaphragm, and enters the sheath of the rectus, where it inosculates with the epigastric artery, a branch of the external iliac. In the upper part of its course it is crossed by the phrenic nerve, and lower down lies between the triangularis sterni and internal intercostal muscles.

The *Branches* of the internal mammary are,—

> Anterior intercostal,
> Mammary,
> Comes nervi phrenici,
> Mediastinal,
> Pericardiac,
> Musculo-phrenic.

The *anterior intercostals* supply the intercostal spaces on the front part of the chest, and inosculate with the aortic intercostal arteries. They give off several large branches to the mammary gland, which anastomose freely with the thoracic branches of the axillary artery.

The *comes nervi phrenici* is a long and slender branch which accompanies the phrenic nerve.

The *mediastinal* and *pericardiac* branches are small vessels distributed to the anterior mediastinum and pericardium.

The *musculo-phrenic* artery winds along the attachment of the diaphragm to the ribs, supplying that muscle and sending branches to

the inferior intercostal spaces. " The mammary arteries," says Dr. Harrison, " are remarkable for the number of their inosculations, and for the distant parts of the arterial system which they serve to connect. They anastomose with each other, and their inosculations, with the thoracic aorta, encircle the thorax. On the parietes of this cavity their branches connect the axillary and subclavian arteries; on the diaphragm they form a link in the chain of inosculations between the subclavian artery and abdominal aorta, and in the parietes of the abdomen they form an anastomosis most remarkable for the distance between those vessels which it serves to connect ; namely, the arteries of the superior and inferior extremities."

Varieties of the subclavian Arteries.—Varieties in these arteries are rare ; that which most frequently occurs is the origin of the right subclavian, from the left extremity of the arch of the aorta, below the left subclavian artery. The vessel, in this case, curves behind the œsophagus and right carotid artery, and sometimes between the œsophagus and trachea, to the upper border of the first rib, on the right side of the chest, where it assumes its ordinary course. In a case* of subclavian aneurism on the right side, above the clavicle, which happened during the present summer, Mr. Liston proceeded to perform the operation of tying the carotid and subclavian arteries at their point of division from the innominata. Upon reaching the point where the bifurcation should have existed, he found that there was no subclavian artery. With that admirable self-possession which distinguishes this eminent surgeon in all cases of emergency, he continued his dissection more deeply, towards the vertebral column, and succeeded in securing the artery. It was ascertained after death, that the arteria innominata was extremely short, and that the subclavian was given off within the chest from the posterior aspect of its trunk, and pursued a deep course to the upper margin of the first rib. In a preparation which was shown to me in Heidelberg some years since by Professor Tiedemann, the right subclavian artery arose from the thoracic aorta, as low down as the fourth dorsal vertebra, and ascended from that point to the border of the first rib. Varieties in the branches of the subclavian are not unfrequent ; the most interesting is the origin of the left vertebral, from the arch of the aorta, of which I possess several preparations.
AXILLARY ARTERY.

The *axillary artery* forms a gentle curve through the middle of the axillary space from the lower border of the first rib to the lower border of the latissimus dorsi, where it becomes the brachial.

Relations. — After emerging from beneath the margin of the costo-

---

* This case is recorded in the Lancet, Vol. I. 1839-40, pp. 37 and 419.

Fig. 103.*

---

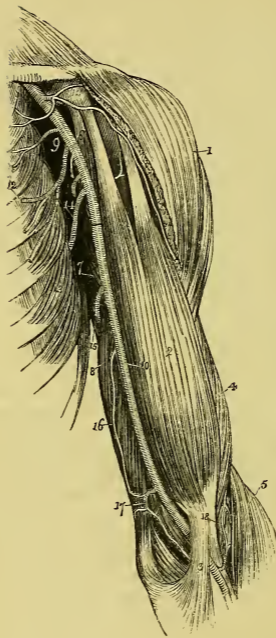

* The axillary and brachial arteries, with their branches. 1. The deltoid muscle. 2. The biceps. 3. The tendinous process given off from the tendon of the biceps, to the deep fascia of the fore-arm. It is this process which separates the median basilic vein from the brachial artery. 4. The outer border of the brachialis anticus muscle. 5. The supinator longus. 6. The coraco-brachialis. 7. The middle portion of the triceps muscle. 8. Its inner head. 9. The axillary artery. 10. The brachial artery, a dark line marks the limit between these

coracoid membrane, it is in relation with the axillary vein, which lies at first to the inner side, and then in front of the artery. Near the middle of the axilla it is embraced by the two heads of the median nerve, and is covered in by the pectoral muscles. Upon the *inner* or *thoracic side* it is in relation, first, with the first intercostal muscle; it next rests upon the first serration of the serratus magnus; and is then separated from the chest by the brachial plexus of nerves. By its *outer* or *humeral side* it is at first separated from the brachial plexus by a triangular cellular interval; it next rests against the tendon of the subscapularis muscle; and thirdly, upon the coraco-brachialis muscle.

The *relations* of the axillary artery may be thus arranged .—

In Front.	Inner or thoracic Side.	Outer or humeral Side.
Pectoralis major.	First intercostal muscle.	Plexus of nerves.
Pectoralis minor.	First serration of ser-	Tendon of sub-
Pectoralis major.	ratus magnus.	scapularis.
	Plexus of nerves.	Coraco-brachialis.

Branches. — The branches of the *axillary artery* are seven in number: —

> Thoracico-acromialis,
> Superior thoracic,
> Inferior thoracic,
> Thoracico-axillaris,
> Subscapular,
> Circumflex anterior,
> Circumflex posterior.

The thoracico-acromialis and superior thoracic, are found in the triangular space above the pectoralis minor.

The inferior thoracic and thoracico-axillaris, below the pectoralis minor.

---

two vessels. 11. The thoracico-acromialis artery dividing into its three branches; the number rests upon the coracoid process. 12. The superior and inferior thoracic arteries. 13. The serratus magnus muscle. 14. The subscapular artery. The posterior circumflex and thoracico-axillaris branches are seen in the figure between the inferior thoracic and subscapular. The anterior circumflex is observed crossing the neck of the humerus, between the two heads of the biceps. 15. The superior profunda artery. 16. The inferior profunda. 17. The anastomotica magna, inosculating inferiorly with the anterior ulnar recurrent. 18. The termination of the superior profunda, inosculating with the radial recurrent in the interspace between the brachialis anticus, and supinator longus.

And the three remaining branches below the lower border of the subscapularis.

The *thoracico-acromialis* is a short trunk which ascends to the space above the pectoralis minor muscle, and divides into three branches, — *thoracic*, which is distributed to the pectoral muscles and mammary gland ; *acromial*, which passes outwards to the acromion, and inosculates with branches of the supra-scapular artery; and *descending*, which follows the interspace between the deltoid and pectoralis major muscles, and is in relation with the cephalic vein.

The *superior thoracic* (short), runs along the upper border of the pectoralis minor, and is distributed to the pectoral muscles and mammary gland, inosculating with the intercostal and mammary arteries.

The *inferior thoracic* (long) runs along the lower border of the pectoralis minor, and is distributed to the pectoral and serratus muscles, and mammary gland, inosculating with the superior thoracic, intercostal, and mammary arteries.

The *thoracico-axillaris* is a small branch distributed to the plexus of nerves and glands in the axilla. It is frequently derived from one of the other thoracic branches.

The *subscapular artery*, the largest of the branches of the axillary, runs along the lower border of the subscapularis muscle, to the inferior angle of the scapula, where it inosculates with the posterior scapular, a branch of the subclavian. It supplies, in its course, the muscles on the under surface, and inferior border of the scapula, and side of the chest. At about an inch and a half from the axillary, it gives off a large branch, the *dorsalis scapulæ*, which passes backwards through the triangular space bounded by the teres minor, teres major, and scapular head of the triceps, and beneath the infra-spinatus to the dorsum of the scapula, where it is distributed, inosculating with the supra-scapular and posterior scapular arteries. The dorsalis scapulæ is often larger than the trunk from which it arises.

The *circumflex arteries* wind around the neck of the humerus. The *anterior*, very small, passes beneath the coraco-brachialis and short head of the biceps, and sends a branch upwards along the bicipital groove to supply the shoulder-joint.

The *posterior circumflex*, of larger size, passes backwards through the quadrangular space bounded by the teres minor and major, the scapular head of the triceps and the humerus, and is distributed to the deltoid muscle and joint. Sometimes this artery is a branch of the superior profunda of the brachial. It then ascends behind the tendon of the teres major, and is distributed to the deltoid without passing through the quadrangular space.

Varieties of the axillary Artery. — The most frequent peculiarity of this kind is the division of the vessel into two trunks of equal size.

A muscular trunk, which gives off some of the ordinary axillary branches, and supplies the upper arm, and a continued trunk, which represents the brachial artery. The next most frequent variety is the high division of the ulnar which passes down the arm by the side of the brachial artery, and superficially to the muscles proceeding from the inner condyle, to its ordinary distribution in the hand. In this course it lies immediately beneath the deep fascia of the fore-arm, and may be seen and felt pulsating beneath the integument. The high division of the radial from the axillary is rare. In one instance, I saw the axillary artery divide into three branches of nearly equal size, which passed together down the arm, and at the bend of the elbow, resolved themselves into radial, ulnar, and interosseous. But the most interesting variety, both in a physiological and surgical sense, is that described by Dr. Quain, in his "Elements of Anatomy." "I found in the dissecting-room, a few years ago, a variety not hitherto noticed; it was at first taken for the ordinary high division of the ulnar artery. The two vessels descended from the point of division at the border of the axilla, and lay parallel with one another in their course through the arm; but, instead of diverging, as is usual at the bend of the elbow, they converged, and united so as to form a short trunk which soon divided again into the radial and ulnar arteries in the regular way." In a subject, dissected during the past winter in Sydenham College, this variety existed in both arms; and I have seen several other instances of a similar kind.

BRACHIAL ARTERY.

The *brachial artery* passes down the inner side of the arm, from the lower border of the latissimus dorsi to the bend of the elbow, where it divides into the radial and ulnar arteries.

Relations. — In its course downwards, it rests upon the coraco-brachialis muscle, internal head of the triceps, and brachialis anticus. To its inner side is the ulnar nerve; to the outer side, the coraco-brachialis and biceps muscles; and in front it has the basilic vein, and is crossed by the median nerve. Its relations, within its sheath, are the venæ comites.

Plan of the *relations* of the brachial artery.

In Front.

Basilic vein,
Deep fascia,
Median nerve.

Inner Side.		*Outer Side.*
Ulnar nerve.	Brachial artery.	Coraco-brachialis, Biceps.

Behind.

Short head of triceps,
Coraco-brachialis,
Brachialis anticus.

The *branches* of the brachial artery are, the—

Superior profunda,
Inferior profunda,
Anastomotica magna.

The *superior profunda* arises opposite the lower border of the latis-simus dorsi, and winds around the humerus, between the triceps and the bone, to the space between the brachialis anticus and supinator longus, where it inosculates with the radial recurrent branch. It ac-companies the musculo-spiral nerve. In its course it gives off the pos-terior articular artery, which descends to the elbow-joint, and a more superficial branch which inosculates with the interosseous articular artery.

The *inferior profunda* arises from about the middle third of the brachial artery, and descends to the space between the inner condyle and olecranon in company with the ulnar nerve, where it inosculates with the posterior ulnar recurrent.

The *anastomotica magna* is given off nearly at right angles from the brachial, at about two inches above the joint. It passes directly in-wards, and divides into two branches which inosculate with the ante-rior and posterior ulnar recurrent arteries and inferior profunda.

Varieties of the brachial Artery. — The most frequent peculiarity in the distribution of branches from this artery is the high division of the radial, which arises generally from about the upper third of the brachial artery, and descends to its normal position at the bend of the elbow. The ulnar artery sometimes arises from the brachial at about

two inches above the elbow, and pursues either a superficial or deep course to the wrist : and in more than one instance I have seen the interosseous artery arise from the brachial a little above the bend of the elbow.

RADIAL ARTERY.

The *radial artery*, one of the divisions of the brachial, appears from its direction to be almost the continuation of that trunk. It runs along the radial side of the fore-arm, from the bend of the elbow to the wrist; it there turns around the base of the thumb, beneath its extensor tendons, and passes between the two heads of the first dorsal interosseous muscle, into the palm of the hand. It then crosses the metacarpal bones to the ulnar side of the hand, forming the *deep palmar arch*, and terminates by inosculating with the superficial palmar arch.

In the upper half of its course, the radial artery is situated between the supinator longus muscle, and pronator radii teres; in the lower half, between the tendons of the supinator longus and flexor carpi radialis. It rests in its course downwards, upon the tendon of the biceps, supinator brevis, pronator radii teres, radial origin of the flexor sublimis, flexor longus pollicis, and pronator quadratus; and is covered in by the integument and fasciæ. At the wrist it is situated beneath the extensor tendons of the thumb; and in the palm of the hand, beneath the flexor tendons. It is accompanied by venæ comites throughout its course, and for its middle third is in close relation with the radial nerve.
Plan of the *relations* of the radial artery in the fore-arm.

In Front.

|	Deep fascia.	
Inner Side.		*Outer Side.*
Pronator radii teres,		Supinator longus,
Flexor carpi radialis.	Radial Artery.	Radial nerve (middle third of its course).

Behind.

Tendon of the biceps,
Supinator brevis,
Pronator radii teres,
Flexor sublimis digitorum,
Flexor longus pollicis,
Pronator quadratus,
Wrist-joint.

Fig. 104.*

---

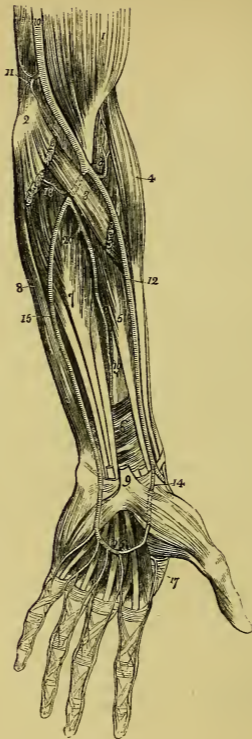

* The arteries of the fore-arm. 1. The lower part of the biceps muscle. 2. The inner condyle of the humerus with the humeral origin of the pronator radii teres and flexor carpi radialis divided across. 3. The deep portion of the pronator radii teres. 4. The supinator longus muscle. 5. The flexor longus pollicis. 6. The pronator quadratus. 7. The flexor profundus digitorum. 8. The flexor carpi ulnaris. 9. The annular ligament with the tendons passing beneath

The *Branches* of the radial artery may be arranged in three groups, corresponding with the three regions, the fore-arm, the wrist, and the hand; they are—

Fore-arm, { Recurrent radial,
             Muscular.

Wrist, { Superficialis volæ,
           Carpalis anterior,
           Carpalis posterior,
           Metacarpalis,
           Dorsales pollicis.

Hand, { Princeps pollicis,
          Radialis indicis,
          Interosseæ,
          Perforantes.

The *recurrent* branch is given off immediately below the elbow; it ascends in the space between the supinator longus and brachialis anticus to supply the joint, and inosculates with the terminal branches of the superior profunda.

The *muscular branches* are distributed to the muscles on the radial side of the fore-arm.

The *superficialis volæ* is given off from the radial artery while at the wrist. It passes between the fibres of the abductor pollicis muscle, and inosculates with the termination of the ulnar artery, completing the superficial palmar arch. This artery is very variable in size, being sometimes as large as the continuation of the radial, and at other times a mere muscular ramusculus, or entirely wanting.

The *carpal* branches are intended for the supply of the wrist, the anterior carpal *in front*, and the posterior, the larger of the two, *behind.*

---

it into the palm of the hand; the figure is placed on the tendon of the palmaris longus muscle, divided close to its insertion. 10. The brachial artery. 11. The anastomotica magna inosculating superiorly with the inferior profunda, and inferiorly with the anterior ulnar recurrent. 12. The radial artery. 13. The radial recurrent artery inosculating with the termination of the superior profunda. 14. The superficialis volæ. 15. The ulnar artery. 16. Its superficial palmar arch giving off digital branches to three fingers and a half. 17. Branches of the radial artery supplying one finger and a half. 18. The posterior ulnar recurrent. 19. The anterior interosseous artery. 20. The posterior interosseous, as it is passing through the interosseous membrane.

The *metacarpal* branch runs forwards on the second dorsal interosseous muscle, and is distributed to the adjoining sides of the index and middle fingers. Sometimes it is of large size, and the true continuation of the radial artery.

The *dorsales pollicis* are two small branches, running along the sides of the dorsal aspect of the thumb.

The *princeps pollicis* descends along the border of the metacarpal bone, between the abductor indicis and adductor pollicis to the base of the first phalanx, where it divides into two branches, which are distributed to the two sides of the palmar aspect of the thumb.

The *radialis indicis* is also situated between the abductor indicis and adductor pollicis, and runs along the radial side of the index finger, forming its collateral artery.

The *interosseæ* and *perforantes* are branches of the deep palmar arch, the former supplying the interosseous muscles, the latter passing between the two heads of the dorsal interossei, to inosculate with the carpal and metacarpal branches.

ULNAR ARTERY.

The *ulnar artery*, the other division of the brachial artery, crosses the arm obliquely to the commencement of its middle third; it then runs down the ulnar side of the fore-arm to the wrist, crosses the annular ligament, and forms the superficial palmar arch, which terminates by inosculating with the superficialis volæ.

Relations.—In the upper or oblique portion of its course, it lies between the superficial and deep layers of muscles of the fore-arm. In the second part of its course, it is placed between the flexor carpi ulnaris, and flexor sublimis digitorum. While crossing the annular ligament, it is protected from injury by a strong tendinous arch, thrown over it from the pisiform bone; and in the palm it rests upon the tendons of the flexor sublimis, being covered in by the palmaris brevis muscle and palmar fascia. It is accompanied in its course by the venæ comites, and is in relation with the ulnar nerve for the lower two-thirds of its extent.

Plan of the *relations* of the ulnar artery.

In Front.

Superficial layer of muscles,
Deep fascia.

In the Hand.

Tendinous arch from the pisiform bone,
Palmaris brevis muscle,
Palmar fascia.

Inner Side.   *Outer Side.*
Flexor carpi ulnaris, | Ulnar Artery. | Flexor sublimis digito-
Ulnar nerve (lower   rum.
    two-thirds).

Behind.

Deep layer of muscles,
Flexor profundus digitorum.

In the Hand.

Annular ligament,
Tendons of the flexor sublimis digitorum.

The *Branches* of the *ulnar artery* may be arranged like those of the
radial into three groups:—

Fore-arm ⎰ Anterior ulnar recurrent,
          ⎱ Posterior ulnar recurrent,
            Interosseous ⎰ Anterior interosseous.
                         ⎱ Posterior interosseous.
            Muscular.

Wrist . ⎰ Carpalis anterior,
          ⎱ Carpalis posterior.

Hand . Digitales.

The *anterior ulnar recurrent* arises immediately below the elbow,
and ascends in front of the joint between the pronator radii teres and
brachialis anticus, where it inosculates with anastomotica magna and
inferior profunda.

The *posterior ulnar recurrent*, larger than the preceding, arises im-
mediately below the elbow joint, and passes backwards beneath the
origins of the superficial layer of muscles; it then ascends between the
two heads of the flexor carpi ulnaris, and beneath the ulnar nerve,
and inosculates with the inferior profunda and anastomotica magna.

The *common interosseous artery* is a short trunk which arises from
the ulnar while situated between the superficial and deep muscles of
the fore-arm, and divides into two branches, the anterior and posterior
interosseous arteries.

The *anterior interosseous* passes down the fore-arm upon the in-
terosseous membrane, between the flexor profundus digitorum and
flexor longus pollicis, and at the upper border of the pronator qua-
dratus pierces that membrane, and descends to the back of the wrist,
where it inosculates with the posterior carpal branches of the radial
and ulnar.

T

The *posterior interosseous* artery passes back through an opening between the upper part of the interosseous membrane and the oblique ligament, and is distributed to the muscles on the posterior aspect of the fore-arm. It gives off a *recurrent branch*, which returns upon the elbow between the anconeus and supinator brevis muscles, and anastomoses with the posterior terminal branches of the superior profunda.

The *muscular branches* supply the muscles situated along the ulnar border of the fore-arm.

The *carpal branches*, *anterior* and *posterior*, are distributed to the anterior and posterior aspects of the wrist-joint, where they inosculate with corresponding branches of the radial artery.

The *digital branches* are given off from the superficial palmar arch, and are four in number. The first and smallest is distributed to the ulnar side of the little finger. The other three are short trunks, which divide between the heads of the metacarpal bones, and form the collateral branches of the radial side of the little finger, the ring and middle fingers, and the ulnar side of the index finger.

The *superficial palmar arch* receives the termination of the deep palmar arch from between the abductor minimi digiti and flexor brevis minimi digiti near their origins, and terminates by inosculating with the superficialis volæ upon the ball of the thumb. The communication between the superficial and deep arch is generally described as the communicating branch of the ulnar artery.

The mode of distribution of the arteries to the hand is subject to great variety.

BRANCHES OF THE THORACIC AORTA.

> Bronchial,
> Œsophageal,
> Intercostal.

The BRONCHIAL ARTERIES are four in number, and vary both in size and origin. They are distributed to the bronchial glands and tubes, and send branches to the œsophagus, pericardium, and left auricle of the heart. These are the nutritious vessels of the lungs.

The ŒSOPHAGEAL ARTERIES are numerous small branches, which are distributed to the œsophagus, and establish a chain of anastomosis along that tube: the superior inosculate with œsophageal branches of the inferior thyroid arteries, and the inferior with similar branches of the phrenic and gastric arteries.

The INTERCOSTAL, or posterior intercostal arteries, are ten in number on each side, the two superior spaces being supplied by the superior intercostal artery, a branch of the subclavian. The right intercostals are longer than the left, on account of the position of the aorta. They ascend somewhat obliquely from their origin, and cross the vertebral column behind the thoracic duct, vena azygos major, and

sympathetic nerve, to the intercostal spaces, the left passing beneath the vena azygos minor and sympathetic. In the intercostal spaces, or rather, upon the external intercostal muscles, each artery gives off a dorsal branch for the supply of the spinal cord and muscles of the back. It then comes into relation with its vein and nerve, the former being above, and the latter below, and divides into two branches which run along the borders of the contiguous ribs between the two planes of intercostal muscles, and anastomose with the anterior intercostal arteries, branches of the internal mammary. The branch corresponding with the lower border of each rib, is the larger of the two. They are protected from pressure during the action of the intercostal muscles, by little tendinous arches thrown across and attached by each extremity to the bone.

BRANCHES OF THE ABDOMINAL AORTA.

> Phrenic,
>
> Cœliac axis $\begin{cases} \text{Gastric,} \\ \text{Hepatic,} \\ \text{Splenic.} \end{cases}$
>
> Superior mesenteric,
> Spermatic,
> Inferior mesenteric,
> Supra-renal,
> Renal,
> Lumbar,
> Sacra media.

The PHRENIC ARTERIES are given off from the anterior part of the aorta as soon as that trunk has passed through the aortic opening. They are distributed to the under surface of the diaphragm, inosculating with branches of the internal mammary, inferior intercostal, epigastric, œsophageal, gastric, hepatic, and supra-renal arteries. They are frequently derived from the cœliac axis, or from one of its divisions, and sometimes they give off the supra-renal arteries.

The CŒLIAC AXIS is the first single trunk given off from the abdominal aorta. It arises opposite the upper border of the first lumbar vertebra, is about half an inch in length, and divides into three large branches—gastric, hepatic, and splenic.

Relations.—The trunk of the cœliac axis is in relation on each side with the semilunar ganglion, and is surrounded by the solar plexus. It is covered in and concealed in the examination of the abdomen by the lesser omentum.

The GASTRIC ARTERY (coronaria ventriculi), the smallest of the three branches of the cœliac axis, ascends between the two layers of of lesser omentum to the cardiac orifice of the stomach, then runs along the lesser curvature to the pylorus, and inosculates with the pyloric

Fig. 105.*
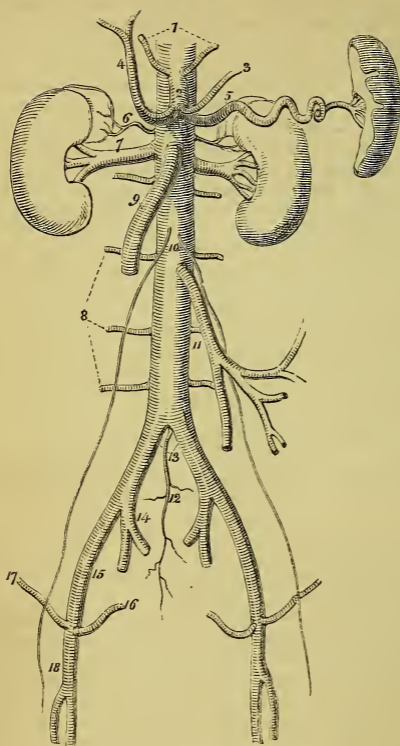

* The abdominal aorta, with its branches. 1. The phrenic arteries.
2. The cœliac axis. 3. The gastric artery. 4. The hepatic artery,
dividing into the right and left hepatic branches. 5. The splenic
artery, passing outwards to the spleen. 6. The supra-renal artery of
the right side. 7. The right renal artery, which is longer than the
left, passing outwards to the right kidney. 8. The lumbar arteries.
9. The superior mesenteric artery. 10. The two spermatic arteries.

branch of the hepatic. It is distributed to the lower extremity of the œsophagus and lesser curve of the stomach, and anastomoses with the œsophageal arteries and vasa brevia of the splenic artery.

The HEPATIC ARTERY curves forwards, and ascends along the right border of the lesser omentum to the liver, where it divides into two branches (right and left), which enter the transverse fissure, and are distributed along the portal canals to the right and left lobes. It is in relation in the right border of the lesser omentum, with the ductus communis choledochus and portal vein, and is surrounded by the hepatic plexus of nerves and numerous lymphatics.

The *branches* of the hepatic artery are the

> Pyloric,
>
> Gastro-duodenalis $\left\{ \begin{array}{l} \text{Gastro-epiploica dextra,} \\ \text{Pancreatico-duodenalis.} \end{array} \right.$
>
> Cystic.

The *pyloric branch* is distributed to the pylorus and lesser curve of the stomach, and inosculates with the gastric artery.

The *gastro-duodenalis artery* is a short but large trunk, which descends behind the pylorus, and divides into two branches the gastro-epiploica dextra, and pancreatico-duodenalis. Previously to its division, it gives off some inferior pyloric branches to the small end of the stomach.

The *gastro-epiploica dextra* runs along the great curve of the stomach lying between the two layers of the great omentum, and inosculates at about its middle with the gastro-epiploica sinistra, a branch of the splenic artery. It supplies the great curve of the stomach and the great omentum; hence the derivation of its name.

The *pancreatico-duodenalis* curves along the fixed border of the duodenum, partly concealed by the attachment of the pancreas, and is distributed to the pancreas and duodenum. It inosculates inferiorly with the first jejunal and pancreatic branches of the superior mesenteric artery.

The *cystic artery*, generally a branch of the right hepatic, is of small size, and ramifies between the coats of the gall bladder, previously to its distribution to the mucous membrane.

The SPLENIC ARTERY, the largest of the three branches of the cœliac axis, passes horizontally to the left along the upper border of the pancreas, and divides into five or six large branches which are distributed to the spleen. In its course it is tortuous and serpentine, and

---

11. The inferior mesenteric artery. 12. The sacra media. 13. The common iliacs. 14. The internal iliac of the right side. 15. The external iliac artery. 16. The epigastric artery. 17. The circumflexa ilii artery. 18. The femoral artery.

frequently makes several complete turns upon itself. It is accompanied by the splenic vein, and by the splenic plexus of nerves.

Fig. 106.*
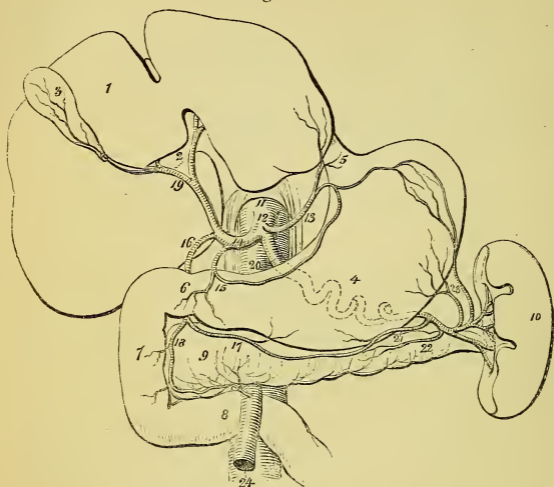

* The distribution of the branches of the cœliac axis.   1. The liver.
2. Its transverse fissure.   3. The gall-bladder.   4. The stomach.   5.
The entrance of the œsophagus.   6. The pylorus.   7. The duodenum,
its descending portion.   8. The transverse portion of the duodenum.
9. The pancreas.   10. The spleen.   11. The aorta.   12. The cœliac
axis.   13. The gastric artery.   14. The hepatic artery.   15. Its
pyloric branch.   16. The gastro-duodenalis.   17. The gastro-epi-
ploica dextra.   18. The pancreatico-duodenalis, inosculating with a
branch from the superior mesenteric artery.   19. The division of the
hepatic artery into its right and left branches ; the right giving off the
cystic branch.   20. The splenic artery, traced by dotted lines behind
the stomach to the spleen.   21. The gastro-epiploica sinistra, inosculat-
ing along the great curvature of the stomach with the gastro-epiploica
dextra.   22. The vasa brevia to the great end of the stomach, inoscul-
ating with branches of the gastric artery.   23. The pancreatica magna.   23. The vasa brevia to the
great end of the stomach, inosculating with branches of the gastric
artery.   24. The superior mesenteric artery, emerging from between
the pancreas and the transverse portion of the duodenum.

The *branches* of the splenic artery are—

> Pancreaticæ parvæ,
> Pancreatica magna,
> Vasa brevia,
> Gastro-epiploica sinistra.

The *pancreaticæ parvæ* are small nutrient branches distributed to the pancreas, as the splenic artery runs along its upper border. One of these, larger than the rest, follows the course of the pancreatic duct, and is called *pancreatica magna*.

The *vasa brevia* are five or six branches of small size which pass from the extremity of the splenic artery and its terminal branches, between the layers of the gastro-splenic omentum, to the great end of the stomach, to which they are distributed, inosculating with branches of the gastric artery and gastro-epiploica sinistra.

The *gastro-epiploica sinistra* appears the continuation of the splenic artery; it passes forwards from left to right, along the great curve of the stomach, lying between the layers of the great omentum, and inosculates with the gastro-epiploica dextra. It is distributed to the greater curve of the stomach and great omentum.

The SUPERIOR MESENTERIC ARTERY, the second of the single trunks, and the largest of the branches of the abdominal aorta, arises immediately below the cœliac axis, and behind the pancreas. It then passes forwards between the pancreas and transverse duodenum, and descends within the layers of the mesentery, to the right iliac fossa, where it terminates very much diminished in size. It forms a curve in its course, the convexity being directed towards the left, and the concavity to the right; it is in relation near its commencement with the portal vein; and is accompanied by two veins, and the superior mesenteric plexus of nerves.

The *branches* of the superior mesenteric artery are—

> Vasa intestini tenuis,
> Ilio-colica,
> Colica dextra,
> Colica media.

The *vasa intestini tenuis* arise from the convexity of the superior mesenteric artery. They are from fifteen to twenty in number, and are distributed to the small intestine from the duodenum to the termination of the ileum. In their course between the layers of the mesentery, they form a series of arches by the inosculation of their larger branches; from these are developed secondary arches, and from the latter a third series of arches, from which the branches arise which are to be distributed to the coats of the intestine. By means of these arches a direct communication is established, between all the branches from the convexity of the superior mesenteric artery; the superior

Fig. 107.*

---
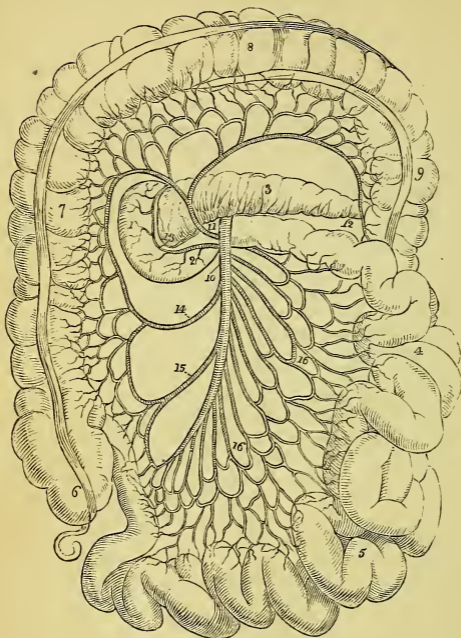

  * The course and distribution of the superior mesenteric artery. 1. The descending portion of the duodenum. 2. The transverse portion. 3. The pancreas. 4. The jejunum. 5. The ileum. 6. The cæcum, from which the appendix vermiformis is seen projecting. 7. The ascending colon. 8. The transverse colon. 9. The commencement of the descending colon. 10. The superior mesenteric artery. 11. The colica media. 12. The branch which inosculates with the colica sinistra. 13. The branch of the superior mesenteric artery, which inosculates with the pancreatico-duodenalis. 14. The colica dextra.

branches moreover supply the pancreas and duodenum, and inosculate with the pancreatico-duodenalis; and the inferior with the ileo-colica.

The *ileo-colic artery* is the last branch given off from the concavity of the superior mesenteric. It descends to the right iliac fossa, and divides into branches which communicate and form arches, from which branches are distributed to the termination of the ileum, the cœcum, and the commencement of the colon. This artery inosculates on the one hand with the last branches of the vasa intestini tenuis, and on the other with the colica dextra.

The *colica dextra* arises from about the middle of the concavity of the superior mesenteric, and divides into branches which form arches, and are distributed to the ascending colon. Its descending branches inosculate with the ileo-colica, and the ascending with the colica media.

The *colica media* arises from the upper part of the concavity of the superior mesenteric, and passes forwards between the layers of the transverse mesocolon, where it forms arches, and is distributed to the transverse colon. It inosculates on the right with the colica dextra; and on the left with the colica sinistra, a branch of the inferior mesenteric artery.

The SPERMATIC ARTERIES are two small vessels which arise from the front of the aorta below the superior mesenteric; from this origin each artery passes obliquely outwards, and accompanies the corresponding ureter along the front of the psoas muscle to the border of the pelvis, where it is in relation with the external iliac. It is then directed outwards to the internal abdominal ring, and follows the course of the spermatic cord along the spermatic canal, and through the scrotum to the testicle, to which it is distributed. The right spermatic artery lies in front of the vena cava, and both vessels are accompanied by their corresponding veins, and spermatic plexuses of nerves.

The spermatic arteries in the female descend into the pelvis and pass between the two layers of the broad ligaments of the uterus, to be distributed to the ovaries, Fallopian tubes, and round ligaments, along which they are continued to the inguinal canal and labia at each side.

The INFERIOR MESENTERIC ARTERY, smaller than the superior, arises from the abdominal aorta, about two inches below the origin of that vessel, and descends between the layers of the left mesocolon, to the left iliac fossa, where it divides into three *branches :—*

> Colica sinistra,
> Sigmoideæ,
> Superior hæmorrhoidal.

---

15. The ilio-colica. 16, 16. The branches from the convexity of the superior mesenteric to the small intestines.

The *colica sinistra* is distributed to the descending colon, and ascends to inosculate with the colica media. This is the largest arterial inosculation in the body.

The *sigmoideæ* are several large branches which are distributed to

Fig. 108.*

---
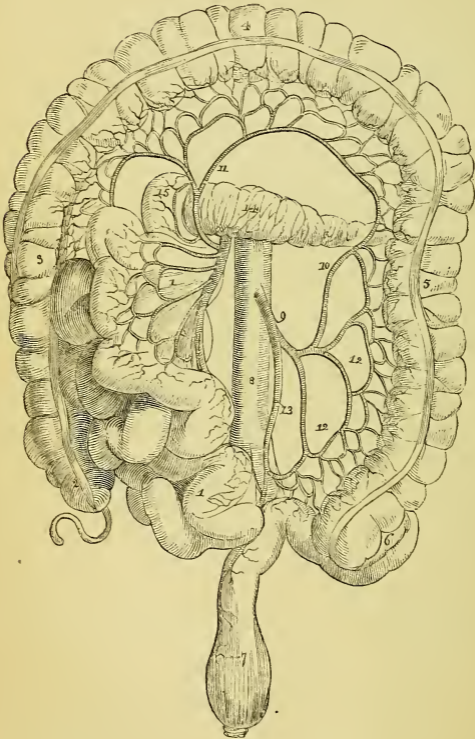

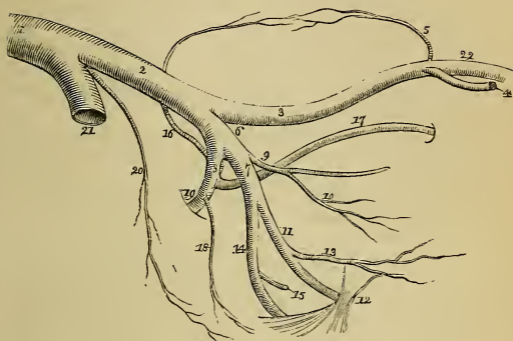

* The distribution and branches of the inferior mesenteric artery.
1, 1. The superior mesenteric artery with its branches and the small

the sigmoid flexure of the descending colon. They form arches, and inosculate above with the colica sinistra, and below with the superior hæmorrhoidal artery.

The *superior hæmorrhoidal* artery is the continuation of the inferior mesenteric. It crosses the ureter and common iliac of the left side, and descends between the two layers of the meso-rectum as far as the middle of the rectum to which it is distributed, anastomosing with the middle and external hæmorrhoidal arteries.

The SUPRA-RENAL are two small vessels, sometimes branches, of the phrenic or renal arteries, distributed to the supra-renal capsules.

The RENAL ARTERIES (emulgent) are two large trunks given off from the sides of the aorta immediately below the superior mesenteric artery; the right is longer than the left on account of the position of the aorta, and passes behind the vena cava to the kidney of that side. The left is somewhat higher than the right. They divide into several large branches previously to entering the kidney, and ramify very minutely in its vascular portion.

The LUMBAR ARTERIES correspond with the intercostals in the chest; they are five in number on each side, and curve around the bodies of the lumbar vertebræ beneath the psoas muscles, and divide into two branches; one of which passes backwards between the transverse processes and is distributed to the muscles of the back, whilst the other supplies the abdominal muscles. In passing between the psoas muscles and the vertebræ, they are protected by a series of tendinous arches, which defend them and the communicating branches of the sympathetic nerve from pressure, during the action of the muscle.

The SACRA MEDIA arises from the posterior part of the aorta at its bifurcation, and descends along the middle of the anterior surface of the sacrum to the coccyx. It distributes branches to the rectum and anterior sacral nerves, and inosculates with the lateral sacral arteries.

Varieties in the Branches of the abdominal Aorta. — The phrenic arteries are very rarely both derived from the aorta. One or both may be branches of the cœliac axis; one may proceed from the gastric artery, from the renal, or from the upper lumbar artery. There are occasionally three or more phrenic arteries. The cœliac axis is very variable in length, and gives off its branches irregularly. There are

---

intestines turned over to the right side. 2. The cæcum and appendix cæci. 3. The ascending colon. 4. The transverse colon. 5. The descending colon. 6. Its sigmoid flexure. 7. The rectum. 8. The aorta. 9. The inferior mesenteric artery. 10. The colica sinistra, inosculating with, 11. the colica media, a branch of the superior mesenteric artery. 12, 12. Sigmoid branches. 13. The superior hæmorrhoidal artery. 14. The pancreas. 15. The descending portion of the duodenum.

sometimes two or even three hepatic arteries, one of which may be derived from the gastric or even from the superior mesenteric. The colica media is sometimes derived from the hepatic artery. The spermatic arteries are very variable both in origin and number. The right spermatic may be a branch of the renal artery, and the left a branch of the inferior mesenteric. The supra-renal arteries may be derived from the phrenic or renal arteries. The renal arteries present several varieties in number; there may be three or even four arteries on one side, and one only on the other. When there are several renal arteries on one side, one may arise from the common iliac artery.

COMMON ILIAC ARTERIES.

The abdominal aorta divides opposite the fourth lumbar vertebra into the two common iliac arteries. Sometimes the bifurcation takes place as high as the third, and occasionally as low as the fifth lumbar vertebra. The common iliac arteries are about two inches and a half in length; they diverge from the termination of the aorta, and pass downwards and outwards to the margin of the pelvis opposite the sacro-iliac symphyses, where they divide into the internal and external iliac arteries.

The *left common iliac* is somewhat longer than the right and forms a more obtuse angle with the termination of the aorta; the angle of bifurcation is greater in the female than in the male.

Relations.—The relations of the two arteries are different on the two sides of the body. The *right* common iliac is in relation in front with the peritoneum, and is crossed near its bifurcation by the ureter. It is in relation posteriorly with the two common iliac veins, and externally with the psoas magnus. The *left* is in relation in front with the peritoneum, and is crossed by the rectum and inferior mesenteric artery, and at its bifurcation by the ureter. It is in relation behind with the left common iliac vein, and externally with the psoas magnus.

INTERNAL ILIAC ARTERY.

The internal iliac artery is a short trunk, which descends obliquely to the upper margin of the great sacro-ischiatic foramen, and divides into an anterior and posterior trunk.

Relations.—This artery rests externally upon the sacral plexus and origin of the pyriformis muscle; posteriorly it is in relation with the internal iliac vein, and anteriorly with the ureter.

Branches.—The branches of the anterior trunk are the—

Umbilical,
Middle vesical,
Middle hæmorrhoidal,
Ischiatic,
Internal pudic.

Fig. 109.*
* The distribution and branches of the iliac arteries. 1. The aorta. 2. The left common iliac artery. 3. The external iliac. 4. The epigastric artery. 5. The circumflexa ilii. 6. The internal iliac artery. 7. Its anterior trunk. 8. Its posterior trunk. 9. The umbilical artery giving off, 10. the superior vesical artery. After the origin of this branch, the umbilical artery becomes converted into a fibrous cord — the umbilical ligament. 11. The internal pudic artery passing behind the spine of the ischium (12) and lesser sacro-ischiatic ligament. 13. The middle hæmorrhoidal artery. 14. The ischiatic artery, also passing behind the anterior sacro-ischiatic ligament to escape from the pelvis. 15. Its inferior vesical branch. 16. The ilio-lumbar, the first branch of the posterior trunk (8) ascending to inosculate with the circumflexa ilii artery (5) and form an arch along the crest of the ilium. 17. The obturator artery. 18. The lateral sacral. 19. The gluteal artery escaping from the pelvis through the upper part of the great sacro-ischiatic foramen. 20. The sacra media. 21. The right common iliac artery cut off. 22. The femoral artery.

And of the posterior trunk the—

> Ilio-lumbar,
> Obturator,
> Lateral sacral,
> Gluteal.

The *umbilical artery* is the commencement of the fibrous cord into which the umbilical artery of the fœtus is converted after birth. In after life, the cord remains pervious for a short distance and constitutes the umbilical artery of the adult, from which the *superior vesical arteries* are given off to the fundus and side of the bladder.

The *middle vesical artery* is generally a branch of the umbilical, and sometimes of the internal iliac. It is somewhat larger than the superior vesical, and is distributed to the body of the bladder, vesiculæ seminales, and prostate gland.

The *middle hæmorrhoidal artery* is as frequently derived from the ischiatic or internal pudic as from the internal iliac. It is of variable size, and is distributed to the rectum, base of the bladder, vesiculæ seminales, and prostate gland, and inosculates with the superior and external hæmorrhoidal arteries.

The ISCHIATIC ARTERY is one of the terminal branches of the anterior division of the internal iliac. It passes downwards between the posterior border of the levator ani, and the pyriformis, to the lower border of the great ischiatic notch, and escapes from the pelvis below the pyriformis muscle. It then descends in the space between the trochanter major and the tuberosity of the ischium in company with the ischiatic nerves and divides into branches.

Its branches within the pelvis are *hæmorrhoidal* which supply the rectum conjointly with the middle hæmorrhoidal and sometimes take the place of that artery, and *inferior vesical* which are distributed to the base of the bladder, vesiculæ seminales, and prostate gland. The branches external to the pelvis, are four in number — coccygeal, inferior gluteal, comes nervi ischiatici, and muscular branches.

The *coccygeal* branch pierces the great sacro-ischiatic ligament, and is distributed to the coccygeus and levator ani muscles, and to the integument around the anus and coccyx.

The *inferior gluteal* branches supply the gluteus maximus muscle.

The *comes nervi ischiatici* is a small but regular branch, which accompanies the great ischiatic nerve to the lower part of the thigh.

The *muscular* branches supply the muscles of the posterior part of the hip and thigh, and inosculate with the internal and external circumflex arteries, the obturator, and the superior perforating artery.

The INTERNAL PUDIC ARTERY, the other terminal branch of the anterior trunk of the internal iliac, descends with the ischiatic artery to the lower border of the great ischiatic foramen. It emerges from the pelvis through the great sacro-ischiatic foramen below the pyriformis muscle, crosses the spine of the ischium, and re-enters the pelvis

through the lesser sacro-ischiatic foramen; it then crosses the internal obturator muscle to the ramus of the ischium, being situated at about an inch from the margin of the tuberosity, and bound down by the obturator fascia; it next ascends the ramus of the ischium, enters between the two layers of the deep perineal fascia lying along the

Fig. 110.*
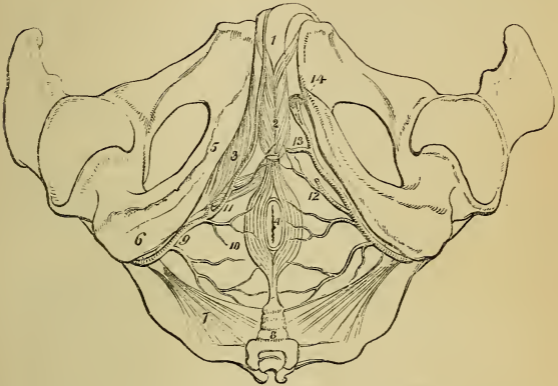

* The arteries of the perineum; on the right side the superficial arteries are seen, and on the left the deep. 1. The penis, consisting of corpus spongiosum and corpus cavernosum. The crus penis on the left side is cut through. 2. The acceleratores urinæ muscles, enclosing the bulbous portion of the corpus spongiosum. 3. The erector penis, spread out upon the crus penis of the right side. 4. The anus, surrounded by the sphincter ani muscle. 5. The ramus of the ischium and pubis. 6. The tuberosity of the ischium. 7. The lesser sacro-ischiatic ligament, attached by its small extremity to the spine of the ischium. 8. The coccyx. 9. The internal pudic artery, crossing the spine of the ischium, and entering the perineum. 10. External hæmorrhoidal branches. 11. The superficialis perinei artery, giving off a small branch, transversalis perinei, upon the transversus perinei muscle. 12. The same artery on the left side cut off. 13. The artery of the bulb. 14. The two terminal branches of the internal pudic artery; one is seen entering the divided extremity of the crus penis, the artery of the corpus cavernosum; the other, the dorsalis penis, ascends upon the dorsum of the organ.

border of the ramus of the pubis, and at the symphysis pierces the anterior layer of the deep perineal fascia, and very much diminished in size reaches the dorsum of the penis along which it runs, supplying that organ under the name of dorsalis penis.

Branches. —The branches of the internal pudic artery within the pelvis are the *hæmorrhoidal* which supplies the middle of the rectum, and frequently takes the place of the middle hæmorrhoidal branch of the internal iliac.

The *branches,* external to the pelvis, are the

> External hæmorrhoidal,
> Superficialis perinei,
>   Transversalis perinei,
> Arteria bulbosi,
> Arteria corporis cavernosi,
> Arteria dorsalis penis.

The *external hæmorrhoidal arteries* are three or four small branches, given off by the internal pudic while behind the tuberosity of the ischium. They are distributed to the anus, and to the muscles and fascia in the anal region of the perineum.

The *superficial perineal artery* is given off near the attachment of the crus penis ; it pierces the connecting layer of the superficial and deep perineal fascia, and runs forwards across the transversus perinei muscle, and along the groove between the accelerator urinæ and erector penis to the scrotum, to which it is distributed. It gives nutrient branches to the perineum as it passes forwards. One of these, larger than the rest, crosses the perineum, resting on the transversus perinei muscle, and is named the *transversalis perinei.*

The *artery of the bulb* is given off from the pudic nearly opposite the opening for the transmission of the urethra : it passes obliquely inwards between the two layers of the deep perineal fascia, and pierces the anterior layer to enter the corpus spongiosum, to which it is distributed.

The *artery of the corpus cavernosum* pierces the crus penis, and runs forwards in its interior, supplying its venous structure.

The *dorsal artery of the penis* ascends between the two crura and symphysis pubis to the dorsum penis, and runs forwards by the side of the suspensory ligament in the groove of the corpus cavernosum to the glans, distributing branches in its course to the body of the organ and to the integument.

The internal pudic artery is smaller in the female than in the male; its branches, with their distribution, are the same. The artery of the bulb supplies the vestibule and the meatus urinarius.

The *ilio-lumbar artery* ascends beneath the external iliac vessels and psoas muscle, to the posterior part of the crest of the ilium, along which it takes its course, supplying the adjoining muscles. It inos-

culates with the lumbar and gluteal arteries, and with the circum-flexa ilii.

The OBTURATOR ARTERY passes forwards a little below the brim of the pelvis, to the upper border of the obturator foramen.   It there es-capes from the pelvis through a tendinous arch formed by the obturator membrane, and divides into two branches; *anterior*, which rests upon the adductor brevis, supplying that muscle, together with the pec-tineus and adductor longus; and *posterior*, which follows the direction of the obturator externus muscle to the space between the gemellus inferior and quadratus femoris, where it inosculates with the ischiatic artery.   It sends a branch through the notch in the acetabulum to the hip-joint.

The LATERAL SACRAL is a small artery which descends along the side of the sacrum, and sends branches through the anterior sacral foramina to supply the sacral nerves.   It inosculates with the sacra media and with its fellow of the opposite side.   There are generally two lateral sacral arteries at each side.

The GLUTEAL ARTERY is the continuation of the posterior trunk of the internal iliac: it passes backwards through the upper part of the great sacro-ischiatic foramen, above the pyriformis muscle, and divides into three branches — superficial, deep superior, and deep inferior.

The *superficial branch* is directed backwards, between the gluteus maximus and medius, and divides into numerous branches, which are distributed to those muscles, and to the integument covering the sacrum and coccyx.

The *deep superior branch* passes along the superior curved line of the ilium, between the gluteus medius and minimus to the anterior superior spinous process, where it inosculates with the superficial cir-cumflexa ilii and external circumflex arteries.   There are frequently two arteries which follow this course.

The *deep inferior branches* are several large arteries which cross the gluteus minimus obliquely to the trochanter major, where they inosculate with branches of the external circumflex artery, and send branches through the gluteus minimus to supply the capsule of the hip-joint.

The UTERINE and VAGINAL arteries of the female are derived either from the internal iliac, or from the umbilical, internal pudic, or ischiatic arteries.   The former are very tortuous in their course, and ascend between the layers of the broad ligament, to be distributed to the uterus.   The latter ramify upon the exterior of the vagina, and supply its mucous membrane.

Varieties in the Branches of the internal iliac.—The most im-portant of the varieties occurring among these branches is the origin of the dorsal artery of the penis from the internal iliac or ischiatic. The artery in this case passes forwards by the side of the prostate gland, and through the upper part of the deep perineal fascia.   It would be endangered in the operation for lithotomy.   The dorsal

U

artery of the penis is sometimes derived from the obturator, and sometimes from one of the external pudic arteries. The artery of the bulb, in its normal course, passes almost transversely inwards to the corpus spongiosum. Occasionally, however, it is so oblique in its direction as to render its division in lithotomy unavoidable. The obturator artery may be very small or altogether wanting, its place being supplied by a branch from the external iliac or epigastric.

EXTERNAL ILIAC ARTERY.

The external iliac artery of each side passes obliquely downwards along the inner border of the psoas muscle, from opposite the sacro-iliac symphysis to the femoral arch, where it becomes the femoral artery.

Relations. — It is in relation *in front* with the peritoneum, and a thin layer of fascia, derived from the iliac fascia, which surrounds the artery and vein. At its commencement it is crossed by the ureter, and near its termination by the crural branch of the genito-crural nerve. *Externally*, it lies against the psoas muscle, from which it is separated by the iliac fascia ; and *posteriorly*, it is in relation with the external iliac vein, which, at the femoral arch becomes placed to its inner side. The artery is surrounded throughout the whole of its course by lymphatic vessels and glands.

Branches. — Besides several small branches which supply the glands surrounding the artery, the external iliac gives off two branches, the—

> Epigastric,
> Circumflexa ilii.

The *epigastric artery* arises from the external iliac near to Poupart's ligament; and passing forwards between the peritoneum and transversalis fascia, ascends obliquely to the border of the sheath of the rectus. It enters the sheath near to its lower third, passes upwards behind the rectus muscle, and inosculates near the ensiform cartilage with the termination of the internal mammary artery. It lies internally to the internal abdominal ring, and immediately above the femoral ring, and is crossed near its origin by the vas deferens in the male, and by the round ligament in the female.

The only branch of the epigastric artery worthy of distinct notice is the *cremasteric,* which accompanies the spermatic cord, and supplies the cremaster muscle.

The *circumflexa ilii* arises from the outer side of the external iliac, nearly opposite the epigastric artery. It ascends obliquely along Poupart's ligament, and curving around the crest of the ilium between the attachments of the internal oblique and transversalis muscles, inosculates with the ilio-lumbar, and inferior lumbar arteries. Opposite the anterior superior spinous process of the ilium, it gives off a large

branch which ascends between the internal oblique and transversalis, and divides into numerous branches for the supply of the abdominal muscles.

Varieties in the branches of the external iliac. — The epigastric artery not unfrequently * gives off the obturator, which descends in contact with the external iliac vein, to the obturator foramen. In this situation the artery would lie to the outer side of the femoral ring, and would not be endangered in the operation for dividing the stricture of femoral hernia. But occasionally the obturator passes along the free margin of Gimbernat's ligament in its course to the obturator foramen, and would completely encircle the neck of the hernial sac ; a position in which it could scarcely escape the knife of the operator.

In a preparation in the anatomical collection of Sydenham College, there is a large branch of communication between the epigastric and obturator arteries which takes this dangerous course.

FEMORAL ARTERY.

Emerging from beneath Poupart's ligament, the external iliac artery enters the thigh and becomes the femoral. The femoral artery passes down the inner side of the thigh, from Poupart's ligament, at a point midway between the anterior superior spinous process of the ilium and symphysis pubis, to the hole in the adductor magnus, at the junction of the middle with the inferior third of the thigh, where it becomes the popliteal artery.

The femoral artery and vein are enclosed in a firm sheath, *femoral* or *crural canal,* which is formed for the greater part of its extent by fibrous and cellular tissue, and by a process of fascia sent inwards from the fascia lata. Near Poupart's ligament this sheath is much larger than the vessels it contains, and is continuous with the fascia transversalis, and iliac fascia. If the sheath be opened at this point, the artery will be seen to be situated in contact with the outer wall of the sheath. The vein lies next to the artery, being separated from it by a fibrous septum, and between the vein and the inner wall of the sheath, and divided from the vein by another thin fibrous septum, is a triangular interval, into which the sac is protruded in femoral hernia. This space is occupied in the normal state of the parts by loose cellular tissue, and lymphatic vessels which pierce the inner wall of the sheath to make their way to a gland, situated in the femoral ring.

Relations. — The upper third of the femoral artery is superficial, being covered only by the integument and superficial and deep fasciæ. The lower two thirds are covered by the sartorius muscle. To its *outer*

---

* The proportion in which high division of the obturator artery from the epigastric occurs, is stated to be one in three.

Fig. 111. *
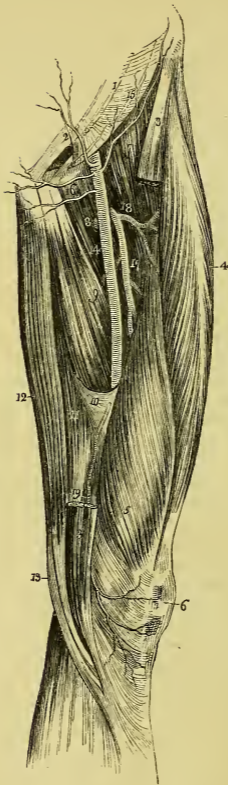

* A view of the anterior and inner aspect of the thigh, showing the
course and branches of the femoral artery.   1. The lower part of the
aponeurosis of the external oblique muscle; its inferior margin is
Poupart's ligament.   2. The external abdominal ring.   3, 3. The

side the artery is first in relation with the psoas, next with the rectus, and then with the vastus internus. *Behind* it rests upon the inner border of the psoas muscle ; it is next separated from the pectineus by the femoral vein, profunda vein and artery, and then lies on the adductor longus to its termination : near the lower border of the adductor longus, it is placed in an aponeurotic canal, formed by an arch of tendinous fibres, thrown from the border of the adductor longus, and the border of the opening in the adductor magnus, to the side of the vastus internus.

The immediate relations of the artery are the femoral vein, and two saphenous nerves. The vein at Poupart's ligament lies to the inner side of the artery ; but lower down gets altogether behind it. The short saphenous nerve lies to the outer side, and somewhat upon the sheath for the lower two thirds of its extent ; and the long saphenous is situated within the sheath for the same extent.

Plan of the *relations* of the femoral artery.

Front.

Fascia lata,
Saphenous nerves,
Sartorius,
Arch of the tendinous canal.

Inner Side.

Superiorly,
the
femoral vein.

Femoral artery.

Outer Side.

Psoas,
Rectus,
Vastus internus.

Behind.

Psoas muscle,
Femoral vein,
Adductor longus.

---

sartorius muscle ; its middle portion has been removed. 4. The rectus. 5. The vastus internus. 6. The patella. 7. The iliacus and psoas ; the latter being nearest the artery. 8. The pectineus. 9. The adductor longus. 10. The tendinous canal for the femoral artery formed by the adductor magnus, and vastus internus muscles. 11. The adductor magnus. 12. The gracilis. 13. The tendon of the semi-tendinosus. 14. The femoral artery. 15. The superficial circumflexa ilii taking its course along the line of Poupart's ligament, to the crest of the ilium. 2. The superficial epigastric artery. 16. The two external pudic arteries, superficial and deep. 17. The profunda artery giving off 18. its external circumflex branch ; and lower down the three perforantes. A small bend of the internal circumflex artery (8) is seen behind the inner margin of the femoral, just below the deep external pudic artery. 19. The anastomotica magna, descending to the knee, upon which it ramifies.

Branches. — The branches of the femoral artery are the—

> Superficial circumflexa ilii,
> Superficial epigastric,
> Superficial external pudic,
> Deep external pudic,
> Profunda $\begin{cases} \text{External circumflex,} \\ \text{Internal circumflex,} \\ \text{Three perforating.} \end{cases}$
> Muscular,
> Anastomotica magna.

The *superficial circumflexa ilii* artery arises from the femoral, immediately below Poupart's ligament, pierces the fascia lata, and passes obliquely outwards towards the crest of the ilium. It supplies the integument of the groin, the superficial fascia, and inguinal glands.

The *superficial epigastric* arises from the femoral, immediately below Poupart's ligament, pierces the fascia lata, and ascends obliquely towards the umbilicus between the two layers of superficial fascia. It inosculates with branches of the deep epigastric and of the internal mammary artery.

The *superficial external pudic* arises near to the superficial epigastric artery, pierces the fascia lata, near the saphenous opening, and passes transversely inwards crossing the spermatic cord, to be distributed to the integument of the penis and scrotum in the male, and to the labia in the female.

The *deep external pudic* arises from the femoral, a little lower down than the preceding: it passes inwards through the saphenous opening; and, piercing the pubic portion of the fascia lata, passes beneath that fascia to the inner border of the thigh, where it again pierces the fascia; and becoming superficial, is distributed to the integument of the scrotum and perineum.

The PROFUNDA FEMORIS arises from the femoral artery at two inches below Poupart's ligament: it passes downwards and backwards, and a little outwards, behind the adductor longus muscle, pierces the adductor magnus, and is distributed to the flexor muscles of the leg.

Relations.—In its course downwards it rests successively upon the conjoined tendon of the psoas and iliacus, the pectineus, adductor brevis, and adductor magnus muscles. To its *outer side*, the tendinous insertion of the vastus internus muscle intervenes between it and the femur, and *in front* it is separated from the femoral artery above by the profunda vein and femoral vein; and *below*, by the adductor longus muscle.

Plan of the *relations* of the profunda artery.

In Front.

Profunda vein,
Adductor longus.

Profunda Artery.	*Outer Side.* Vastus internus, Femur.

Behind.

Tendon of psoas and iliacus,
Pectineus,
Adductor brevis,
Adductor magnus.

Branches. — The branches of the profunda artery are the external circumflex, internal circumflex, and three perforating arteries.

The *external circumflex* artery passes outwards between the divisions of the crural nerve, then between the rectus and crureus muscles, and divides into three branches; *ascending*, which inosculates with the terminal branches of the gluteal artery; *descending*, which inosculates with the superior external articular artery; and *middle*, which continues the original course of the artery around the thigh, and anastomoses with branches of the ischiatic, internal circumflex, and superior perforating arteries. It supplies the muscles on the anterior and outer side of the thigh.

The *internal circumflex* artery winds around the inner side of the neck of the femur, passing between the pectineus and psoas, and along the border of the external obturator muscle, to the space between the quadratus femoris and upper border of the adductor magnus, where it anastomoses with the ischiatic, external circumflex, and superior perforating arteries. It supplies the muscles on the upper and inner side of the thigh, anastomosing with the obturator artery, and sends a small branch through the notch in the acetabulum into the hip-joint.

The *superior perforating* artery passes backwards between the pectineus and adductor brevis, pierces the adductor magnus, and is distributed to the posterior muscles of the thigh; inosculating freely with the circumflex and ischiatic arteries, and with the branches of the middle perforating artery.

The *middle perforating* artery pierces the adductor brevis and magnus, and is distributed like the superior; inosculating with the superior and inferior perforantes. This branch frequently gives off the nutritious artery of the femur.

The *inferior perforating* artery is given off below the adductor brevis, and pierces the adductor magnus, supplying it and the flexor muscles, and inosculating with the middle perforating artery above,

and the articular branches of the popliteal below. It is through the medium of these branches that the collateral circulation is maintained in the limb after ligature of the femoral artery.

The *muscular branches* are given off by the femoral artery throughout the whole of its course. They supply the muscles in immediate proximity with the artery.

The *anastomotica magna* arises from the femoral, while in the tendinous canal formed by the adductors and vastus internus. It runs along the tendon of the adductor magnus to the inner condyle, and inosculates with the superior internal articular artery : some of its branches are distributed to the vastus internus muscle and the crureus, and terminate by anastomosing with the descending branches of the external circumflex and superior external articular artery.

POPLITEAL ARTERY.

The popliteal artery commences from the termination of the femoral at the opening in the adductor magnus muscle, and passes obliquely outwards through the middle of the popliteal space to the lower border of the popliteus muscle, where it divides into the anterior and posterior tibial arteries.

Relations.—In its course downwards it rests first on the femur, then on the posterior ligament of the knee-joint, then on the fascia covering the popliteus muscle : superficial and external to it is the popliteal vein, and still more superficial and external, the popliteal nerve.

Plan of the *relations* of the popliteal artery.

*Front.**

Popliteal nerve,
Popliteal vein.

| Popliteal Artery. |

Behind.

Femur,
Ligamentum posticum Winslowii,
Popliteal fascia.

This expression, as in all cases of dissection of the posterior aspect of a limb, has relation to the dissector, and not to the limb itself.

Branches. — The branches of the popliteal artery are the,

> Superior external articular,
> Superior internal articular,
> Azygos articular,
> Inferior external articular,
> Inferior internal articular,
> Sural.

The *superior articular* arteries, *external* and *internal,* wind around the femur immediately above the condyles, to the front of the knee-joint, anastomosing with each other, with the external circumflex, the anastomotica magna, the inferior articular, and the recurrent of the anterior tibial. The external passes beneath the tendon of the biceps, and the internal through an arched opening beneath the tendon of the adductor magnus.

The *azygos articular* artery pierces the posterior ligament of the joint, the ligamentum posticum Winslowii, and supplies the synovial membrane, in its interior.

The *inferior articular* arteries wind around the head of the tibia immediately below the joint, and anastomose with each other, the superior articular arteries, and the recurrent of the anterior tibial. The external passes beneath the two external lateral ligaments of the joint, and the internal beneath the internal lateral ligament.

The *sural* arteries (sura, the calf) are muscular branches of large size and variable number, distributed to the gastrocnemius and soleus muscles.

ANTERIOR TIBIAL ARTERY.

The anterior tibial artery passes forwards between the two heads of the tibialis posticus muscle, and through the opening in the upper part of the interosseous membrane, to the anterior tibial region. It then runs down the anterior aspect of the leg to the ankle-joint, where it becomes the dorsalis pedis.

Relations. — In its course downwards it rests upon the interosseous membrane, the lower part of the tibia, and the anterior ligament of the joint. In the upper third of its course it is situated between the tibialis anticus and extensor longus digitorum, lower down between the tibialis anticus and extensor proprius pollicis ; and just before it reaches the ankle, it is crossed by the tendon of the extensor proprius pollicis, and becomes placed between that tendon and the tendons of the extensor longus digitorum. Its immediate relations are the venæ comites and the anterior tibial nerve, which lies at first to its outer side, and at about the middle of the leg becomes placed superficially to the artery.

*Fig. 112.**
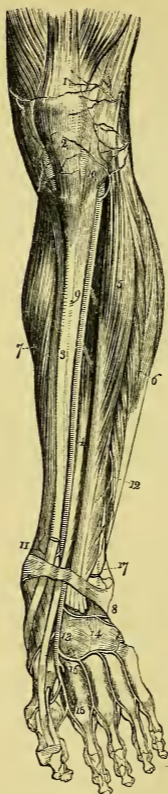

* The anterior aspect of the leg and foot, showing the anterior tibial and dorsalis pedis arteries, with their branches. 1. The tendon of insertion of the quadriceps extensor muscle. 2. The patella. 3. The tibia. 4. The extensor proprius pollicis muscle. 5. The extensor longus digitorum. 6. The peronei muscles. 7. The inner belly

Plan of the *relations* of the anterior tibial artery.

Inner Side.	*Front.*	*Outer Side.*
Tibialis anticus, Tendon of the extensor proprius pollicis.	Anterior Tibial Artery.	Extensor longus digitorum, Extensor proprius pollicis, Tendons of the extensor longus digitorum.

Behind.

Interosseous membrane,
Tibia,
Ankle-joint.

Branches. — The branches of the anterior tibial artery are the —

Recurrent,
Muscular,
External malleolar,
Internal malleolar.

The *recurrent* branch passes upwards to the front of the knee-joint upon which it is distributed, anastomosing with the articular arteries. It pierces the origin of the tibialis anticus muscle.

The *muscular* branches supply the muscles of the anterior tibial region.

The *malleolar arteries* are distributed to the ankle-joint ; the *external* passing beneath the tendons of the extensor longus digitorum and peroneus tertius, and inosculating with the anterior peroneal artery ; the *internal* beneath the tendons of the extensor proprius pollicis and tibialis anticus, inosculates with branches of the posterior tibial artery.

The DORSALIS PEDIS ARTERY is continued forwards along the tibial side of the dorsum of the foot, from the ankle to the base of the metatarsal bone of the great toe, where it divides into two branches, the dorsalis hallucis and communicating.

---

of the gastrocnemius and soleus. 8. The annular ligament beneath which the tendons and anterior tibial artery pass into the dorsum of the foot. 9. The anterior tibial artery. 10. Its recurrent branch inosculating with (2) the inferior articular and (1) the superior articular arteries, branches of the popliteal. 11. The internal malleolar artery. 17. The external malleolar inosculating with the anterior peroneal artery 12. 13. The dorsalis pedis artery. 14. The tarsea and metatarsea arteries ; the tarsea is nearest the ankle, the metatarsea is seen giving off interosseæ. 15. The dorsalis hallucis artery. 16. The communicating branch.

Relations.—The dorsalis pedis is situated along the outer border of the tendon of the extensor proprius pollicis; on its fibular side is the innermost tendon of the extensor longus digitorum, and near to its termination it is crossed by the inner tendon of the extensor brevis digitorum. It is accompanied by venæ comites, and has the continuation of the anterior tibial nerve to its outer side.

Plan of the *relations* of the dorsalis pedis artery.

In Front.

Deep fascia,
Inner tendon of the extensor
brevis digitorum.

Inner Side.		*Outer Side.*
Tendon of the extensor proprius pollicis.	Dorsalis pedis artery.	Tendon of the extensor longus digitorum, Border of the extensor brevis digitorum muscle.

Behind.

Bones of the tarsus, with
their ligaments.

Branches.—The branches of this artery are the—

Tarsea,
Metatarsea,—interosseæ,
Dorsalis hallucis,—collateral digital,
Communicating.

The *tarsea* arches transversely across the tarsus, supplying the articulations of the tarsal bones and the outer side of the foot; it anastomoses with the external malleolar and peroneal arteries.

The *metatarsea* forms an arch across the base of the metatarsal bones, and supplies the outer side of the foot; it sends branches (interosseæ) to the dorsal interossei muscles, and receives communicating branches (perforantes) from the plantar arch.

The *dorsalis hallucis* runs forwards upon the first dorsal interosseous muscle, and at the base of the first phalanx divides into two branches, one of which passes inwards beneath the tendon of the extensor proprius pollicis, and is distributed to the inner border of the great toe, while the other bifurcates for the supply of the adjacent sides of the great and second toes.

The *communicating artery* passes into the sole of the foot between the two heads of the first dorsal interosseous muscle, and inosculates with the termination of the external plantar artery.

POSTERIOR TIBIAL ARTERY.

The posterior tibial artery passes obliquely downwards along the tibial side of the leg, from the lower border of the popliteus muscle to the inner ankle, where it divides into the internal and external plantar arteries.

Relations. — In its course downwards it lies first upon the tibialis posticus, next upon the flexor longus digitorum, and then upon the tibia, and is covered in by the intermuscular fascia. It is accompanied by its venæ comites, and by the posterior tibial nerve, which lies at first to its outer side, then superficially to it, and again to its outer side.

Plan of the *relations* of the posterior tibial artery.

*In Front.**
The intermuscular fascia.

Inner Side.		*Outer Side.*
Vein.	Posterior tibial artery.	Posterior tibial nerve, Vein.

Behind.
Tibialis posticus,
Flexor longus digitorum,
Tibia.
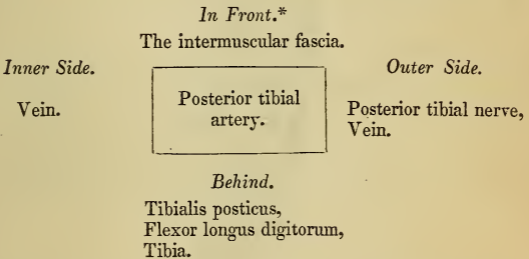

Branches.—The branches of the posterior tibial artery are the—

Peroneal,
Muscular,
Internal plantar,
External plantar.

The *peroneal artery* is given off from the posterior tibial at about two inches below the lower border of the popliteus muscle, and passes obliquely outwards to the fibula. It then runs downwards along the inner border of the fibula to its lower third, where it divides into the anterior and posterior peroneal artery.

Relations.—The peroneal artery rests upon the tibialis posticus muscle, and is covered in by the flexor longus pollicis, having the fibula to its outer side.

---

* See note in p. 296.

Fig. 113.*
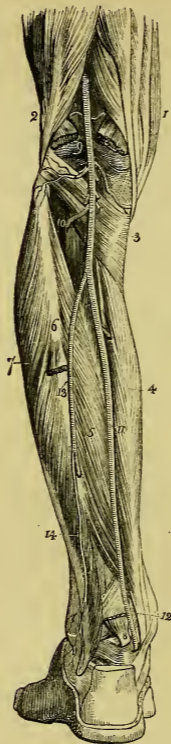

* A posterior view of the leg, showing the popliteal and posterior tibial arteries.   1. The tendons forming the inner hamstring.   2. The tendon of the biceps forming the outer hamstring.   3. The popliteus muscle.   4. The flexor longus digitorum.   5. The tibialis posticus.   6. The fibula; immediately below the figure is the origin of the flexor longus pollicis; the muscle has been removed in order to ex-

Plan of the *relations* of the peronea artery.

In Front.

Intermuscular fascia,
Flexor longus pollicis.

| Peroneal artery. |

Outer Side.
Fibula.

Behind.
Tibialis posticus.

Branches.—The branches of the peroneal artery are *muscular* to the neighbouring muscles, and the two terminal branches anterior and posterior peroneal.

The *anterior peroneal* pierces the interosseous membrane at the lower third of the leg, and is distributed on the front of the outer malleolus, anastomosing with the external malleolar and tarsal arteries.

The *posterior peroneal* continues onwards to the posterior aspect of the outer malleolus, anastomosing with the anterior peroneal, tarsal, external plantar, and posterior tibial arteries.

The *muscular branches* of the posterior tibial artery are distributed to the muscles on the posterior aspect of the leg.

PLANTAR ARTERIES.

The *internal plantar artery* proceeds from the bifurcation of the posterior tibial at the inner malleolus and passes along the inner

---

pose the peroneal artery.   7. The peronei muscles.   8. The lower part of the flexor longus pollicis muscle with its tendon.   9. The popliteal artery giving off its articular and muscular branches; the two superior articular are seen in the upper part of the popliteal space passing above the two heads of the gastrocnemius muscle, which are cut through near to their origin.   The two inferior are in relation with the popliteus muscle.   10. The anterior tibial artery passing through the angular interspace between the two heads of the tibialis posticus muscle.   11. The posterior tibial artery.   12. The relative position of the tendons and artery at the inner ankle from within outwards, previously to their passing beneath the internal annular ligament. 13. The peroneal artery, dividing into two branches; the anterior peroneal is seen piercing the interosseous membrane.   14. The posterior peroneal.

border of the foot between the abductor pollicis and flexor brevis digitorum muscles, supplying the inner border of the foot and great toe.

Fig. 114.*

---

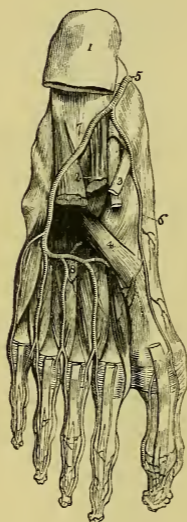

* The arteries of the sole of the foot; the first and a part of the second layer of muscles has been removed. 1. The under and posterior part of the os calcis; to which the origins of the first layer of muscles remain attached. 2. The musculus accessorius. 3. The long flexor tendons. 4. The tendon of the peroneus longus. 5. The termination of the posterior tibial artery. 6. The internal plantar. 7. The external plantar artery. 8. The plantar arch giving off four digital branches, which pass forwards on the interossei muscles to divide into collateral branches.

The *external plantar artery*, much larger than the internal, passes obliquely outwards between the first and second layers of the plantar muscles, to the fifth metatarsal space. It then turns horizontally inwards between the second and third layers, to the first metatarsal space, where it inosculates with the communicating branch from the dorsalis pedis. The horizontal portion of the artery describes a slight curve, having the convexity forwards; this is the plantar arch.

Branches.—The branches of the external plantar artery are the—

> Muscular,
> Digital,
> Posterior perforating.

The *muscular branches* are distributed to the muscles in the sole of the foot.

The *digital branches* are four in number:—the first is distributed to the outer side of the little toe; the three others pass forwards to the cleft between the toes, and divide into collateral branches, which supply the adjacent sides of the three external toes and the outer side of the second. At the bifurcation of the toes, a small branch is sent upwards from each digital artery, to inosculate with the interosseous branches of the metatarsea; these are the *anterior perforating* arteries.

The *posterior perforating* are three small branches which pass upwards between the heads of the three external dorsal interossei muscles, to inosculate with the arch formed by the metatarsea artery.

Varieties in the Arteries of the lower Extremity.—The femoral artery occasionally divides at Poupart's ligament into two branches, and sometimes into three; the former is an instance of the high division of the profunda artery; and in a case of the latter kind which occurred during my dissections, the branches were the profunda, the superficial femoral, and internal circumflex artery. Dr. Quain in his " Elements of Anatomy," records an instance of a high division of the femoral artery, in which the two vessels became again united in the popliteal region. The point of origin of the profunda artery varies considerably in different subjects, being sometimes nearer and sometimes farther from Poupart's ligament, but more frequently the former. The branches of the popliteal artery are very liable to variety in size; and in all these cases the compensating principle, so constant in the vascular system, is strikingly manifested. When the anterior tibial is of small size, the peroneal is large; and, in place of dividing into two terminal branches at the lower third of the leg, descends to the lower part of the interosseous membrane, and emerges upon the front of the ankle, to supply the dorsum of the foot: or the posterior tibial and plantar arteries are large; and the external plantar is continued between the heads of the first dorsal interosseous muscle, to be distri-

x

buted to the dorsal surface of the foot. Sometimes the posterior tibial artery is small and thread-like; and the peroneal, after descending to the ankle, curves inwards to the inner malleolus, and divides into the two plantar arteries. If the posterior tibial be sufficiently large to reach the ankle, it inosculates with the peroneal previously to its division. The internal plantar artery sometimes takes the distribution of the external plantar, which is short and diminutive, and the latter not unfrequently replaces a deficient dorsalis pedis.

The varieties of arteries are interesting in the practical application of a knowledge of their principal forms to surgical operations; in their transcendental anatomy, as illustrating the normal distribution in animals ; or in many cases, as diverticula permitted by Nature, to teach her observers two important principles :—*first*, in respect to herself, that, however, in her means she may indulge in change, the end is never overlooked, and a limb is as surely supplied by a leash of arteries, various in their course, as by those which we are pleased to consider normal in distribution ; and *secondly*, with regard to us ; that we should ever be keenly alive to what is passing beneath our observation, and ever ready in the most serious operation to deviate from our course and avoid, or give eyes to our knife, that it may see the concealed dangers which it is our pride to be able to contend with and vanquish.

PULMONARY ARTERY.

The pulmonary artery arises from the left side of the base of the right ventricle in front of the origin of the aorta, and ascends obliquely to the under surface of the arch of the aorta, where it divides into the right and left pulmonary arteries. In its course upwards and backwards it inclines to the left side, crossing the commencement of the aorta, and is connected to the under surface of the arch by a ligamentous cord, the remains of the ductus arteriosus.

Relations. — It is enclosed for one half of its extent by the pericardium, and receives the attachment of the fibrous portion of the pericardium by its upper portion. Behind it rests against the ascending aorta ; on either side is the appendix of the corresponding auricle and a coronary artery; and above, the cardiac ganglion and the remains of the ductus arteriosus.

The *right pulmonary artery* passes beneath the arch and behind the ascending aorta, and in the root of the lungs divides into three branches for the three lobes.

The *left pulmonary artery*, rather larger than the right, passes in front of the descending aorta, to the root of the left lung to which it is distributed. These arteries divide and subdivide in the structure of the lungs, and terminate in capillary vessels which form a network around the bronchial cells, and terminate in the radicles of the pulmonary veins.

Relations. — In the root of the *right lung* examined from above downwards, the pulmonary artery is situated between the bronchus, and pulmonary veins ; the former being above, the latter below ; while in the *left lung* the artery is the highest, next the bronchus, and then the veins. On both sides, from before backwards, the artery is situated between the veins and bronchus, the former being in front, and the latter behind.

CHAPTER VI.

OF THE VEINS.

THE veins are the vessels which return the blood to the auricles of the heart, after it has been circulated by the arteries through the various tissues of the body. They are much thinner in structure than the arteries, so that when emptied of their blood they become flattened and collapsed. The veins of the systemic circulation convey the dark-coloured and impure or *venous blood*, from the capillary system to the right auricle of the heart, and they are found after death to be more or less distended with that fluid. The veins of the pulmonary circulation resemble the arteries in containing during life the pure or arterial blood, which they transmit from the capillaries of the lungs to the left auricle.

The veins commence by minute radicles in the capillaries which are everywhere distributed through the textures of the body, and converge to constitute larger and larger branches, till they terminate in the large trunks which convey the venous blood directly to the heart. In diameter they are much larger than the arteries, and like those vessels their combined areæ would constitute a cone, whereof the apex would be placed at the heart, and the base at the surface of the body. It follows from this arrangement, that the blood in returning to the heart is passing from a larger to a smaller channel, and therefore increases in rapidity during its course.

Veins admit of a threefold division, into superficial, deep, and sinuses.

The *superficial veins* return the blood from the integument and superficial structures, and take their course between the layers of the superficial fascia ; they then pierce the deep fascia in the most convenient and protected situation, and terminate in the deep veins. They are unaccompanied by arteries, and are the vessels usually selected for venesection.

The *deep veins* are situated among the deeper structures of the body and generally in relation with the arteries ; in the limbs they are enclosed in the same sheath with those vessels, and they return the venous blood from the capillaries of the deep tissues. In company with all the smaller, and also with the secondary arteries, as the brachial, radial, and ulnar in the upper, and tibial and peroneal in the lower extremity, there are two veins, placed one on each side of

the artery, and named *venæ comites*. The larger arteries, as the axillary, subclavian, carotid, popliteal, femoral, &c., are accompanied by a single venous trunk. *Sinuses* differ from veins in their structure, and also in their mode of distribution, being confined to especial organs, and situated within their substance. The principal venous sinuses are those of the dura mater, of the diploë, of the cancellous structure of bones, and of the uterus.

The communications between veins are even more frequent than those of arteries, and they take place between the larger, as well as among the smaller vessels; the venæ comites communicate with each other very frequently in their course, by means of short transverse branches which pass from one to the other. These communications are strikingly exhibited in the frequent inosculations of the spinal veins, and in the various venous plexuses, as the spermatic plexus, vesical plexus, &c. The office of these inosculations is very apparent, as tending to obviate the obstructions to which the veins are particularly liable from the thinness of their coats, and from their inability to overcome much impediment by the force of their current.

Veins are composed of three tunics, an external, middle, and internal.

The *external* or *cellular coat* is dense and resisting, and resembles the cellular tunic of arteries. The *middle coat* is *fibrous* like that of arteries, but extremely thin; so that its existence is questioned by some anatomists. The *internal* coat is *serous*, and also similar to that of arteries; it is continuous with the lining membrane of the heart at one extremity, and with the lining of the capillaries at the other. At certain intervals the internal coat forms folds or duplicatures, which constitute valves. The valves of veins are generally composed of two semilunar folds, one on each side of the cylinder of the vessel, occasionally of a single duplicature having a spiral direction, and in rare instances of three. The free extremity of the valvular folds is concave, and directed forwards, so that while the current of blood would be permitted to flow freely towards the heart, the valves would become distended and the current intercepted if the stream became retrograde in its course. Upon the cardiac side of each valve the vein is expanded into two pouches (sinuses), corresponding with the segments of the valves, which give to the distended or injected vein a knotted appearance. The valves are most numerous in the veins of the extremities, particularly in the deeper veins, and they are generally absent in the smaller veins, and in the veins of the viscera, as in the portal and cerebral veins; they are also absent in the large trunks, as in the venæ cavæ, venæ azygos, innominatæ and iliac veins.

Sinuses are venous channels, excavated in the structure of an organ, and lined by the internal coat of the veins; of this structure are the sinuses of the dura mater, whose external covering is the fibrous membrane, and the internal, the serous layer of the veins. The external

investment of the sinuses of the uterus is the tissue of that organ; and that of the bones, the lining membrane of the cells and canals.

Veins, like arteries, are supplied with nutritious vessels, the vasa vasorum ; and it is to be presumed that nervous filaments are distributed to their coats.

I shall describe the veins according to the primary division of the body ; taking first, those of the head and neck; next those of the upper extremity; then those of the lower extremity; and lastly, the veins of the trunk.

VEINS OF THE HEAD AND NECK.

The veins of the head and neck may be arranged into three groups, viz. 1. Veins of the exterior of the head. 2. Veins of the diploë and interior of the cranium. 3. Veins of the neck.

The veins of the exterior of the head are the—

> Facial,
> Internal maxillary,
> Temporal,
> Temporo-maxillary,
> Posterior auricular,
> Occipital.

The *facial vein* commences upon the anterior part of the skull in a venous plexus, formed by the communications of the branches of the temporal, and descends along the middle line of the forehead, under the name of *frontal vein*, to the root of the nose, where it is connected with its fellow of the opposite side by a communicating trunk which constitutes the *nasal arch*. There are usually two frontal veins which communicate by a transverse inosculation ; but sometimes the vein is single and bifurcates at the root of the nose into the two angular veins. From the nasal arch, the frontal is continued downwards by the side of the root of the nose, under the name of the *angular vein ;* it then passes beneath the zygomatic muscles and becomes the facial vein, and descends along the anterior border of the masseter muscle, crossing the body of the lower jaw, by the side of the facial artery, to the submaxillary gland, and from thence to the internal jugular vein in which it terminates.

The *branches* which the facial vein receives in its course are, the *supra-orbital*, which joins the frontal vein; the *dorsal veins* of the nose, which terminate in the nasal arch; the *ophthalmic*, which communicates with the angular vein ; the *palpebral* and *nasal*, which also open into the angular vein, a considerable trunk; the *alveolar*, which returns the blood from the pterygo-maxillary fossa, from the infra-orbital, palatine, vidian, and spheno-palatine, and joins the facial beneath the zygomatic process of the superior maxillary bone, and the veins corresponding with the branches of the facial artery.

The *internal maxillary vein* receives the branches from the zygo-matic and pterygoid fossæ, these are so numerous and communicate so freely as to constitute a *pterygoid plexus*. Passing backwards behind the neck of the lower jaw, the internal maxillary joins with the temporal vein, and the common trunk resulting from this union consti-tutes the *temporo-maxillary vein*.

The *temporal vein* commences on the vertex of the head by a plexi-form network which is continuous with the frontal, the temporal, auricular, and occipital veins. The ramifications of this plexus form an anterior and a posterior branch which unite immediately above the zygoma, the trunk is here joined by another large vein, the *middle temporal*, which collects the blood from the temporal muscle, and around the outer segment of the orbit, and pierces the temporal fascia near the root of the zygoma. The temporal vein then descends between the meatus auditorius externus and the condyle of the lower jaw, and unites with the internal maxillary vein, to form the temporo-maxillary.

The *temporo-maxillary vein* formed by the union of the temporal and internal maxillary, passes downwards in the substance of the parotid gland to its lower border, where it becomes the external jugular vein. It receives in its course the *anterior auricular, masse-teric, transverse facial*, and *parotid veins*, and near its termination is joined by the posterior auricular vein.

The *posterior auricular vein* communicates with the plexus upon the vertex of the head, and descends behind the ear to the temporo-maxillary vein, immediately before that vessel merges in the external jugular. It receives in its course the veins from the external ear and the *stylo-mastoid* vein.

The *occipital vein* commencing posteriorly in the plexus of the vertex of the head, follows the direction of the occipital artery, and passing deeply beneath the muscles of the back part of the neck, terminates in the external jugular vein. This vein communicates with the lateral sinus by means of a large branch which passes through the mastoid foramen, the *mastoid vein*.

VEINS OF THE DIPLOË.

The diploë of the bones of the head is furnished in the adult with irregular sinuses, which are formed by a continuation of the serous membrane of the veins into the osseous canals in which they are lodged. At the middle period of life these sinuses are confined to the particular bones ; but in old age, after the ossification of the sutures, they may be traced from one bone to the next. They receive their blood from the capillaries supplying the cellular structure of the diploë, and terminate externally in the veins of the pericranium, and internally in the veins and sinuses of the dura mater. These veins are separated from the bony walls of the canals by a thin layer of marrow.

CEREBRAL AND CEREBELLAR VEINS.

The cerebral veins are remarkable for the absence of valves, and for the extreme tenuity of their coats. They may be divided into the superficial, and deep or ventricular veins.

The *superficial cerebral veins* are situated upon the surface of the hemispheres, lying in the grooves formed by the convexities of the convolutions. They are named from the position which they may chance to occupy upon the surface of this organ, either superior or inferior, internal or external, anterior or posterior.

The *superior cerebral veins*, seven or eight in number on each side, pass obliquely forwards, and terminate in the superior longitudinal sinus, in the opposite direction to the course of the stream of blood in the sinus.

The *deep* or *ventricular veins* commence within the lateral ventricles by two vessels, the *vena corporis striati* and the *veins* of the *choroid plexus*, which unite to form the two venæ Galeni.

The *venæ Galeni* pass backwards in the structure of the velum interpositum; and escaping through the fissure of Bichât, terminate in the straight sinus.

The *cerebellar veins* are disposed, like those of the cerebrum, on the surface of the lobes of the cerebellum ; they are situated some upon the superior, and some upon the inferior surface, while others occupy the borders of the organ. They terminate in the lateral and petrosal sinuses.

SINUSES OF THE DURA MATER.

The sinuses of the dura mater are irregular channels, formed by the splitting of the layers of that membrane, and lined upon their inner surface by a continuation of the serous layer of the veins. They may be divided into two groups : — 1. Those situated at the upper and back part of the skull. 2. The sinuses at the base of the skull. The former are, the

> Superior longitudinal sinus,
> Inferior longitudinal sinus,
> Straight sinus,
> Occipital sinuses,
> Lateral sinuses.

The *superior longitudinal sinus* is situated in the attached margin of the falx cerebri, and extends along the middle line of the arch of the skull, from the foramen cæcum in the frontal, to the inner tuberosity of the occipital bone, where it divides into the two lateral sinuses. It is triangular in form, is small in front, and increases gradually in size as it passes backwards ; it receives the superior cerebral veins which

open into it obliquely, numerous small veins from the diploë, and near the posterior extremity of the sagittal suture the *parietal veins*, from the pericranium and scalp. Examined upon its interior, it presents numerous transverse fibrous bands, the chordæ Willisii, which are stretched across its inferior angle; and some small white granular masses, the glandulæ Pacchioni; the oblique openings of the cerebral veins, with their valve-like margin, are also seen upon the walls of the sinus.

The termination of the superior longitudinal sinus in the two lateral sinuses forms a considerable dilatation, into which the straight sinus opens from the front, and the occipital sinuses from below. This dilatation is named the *torcular Herophili*,* and is the point of communication of six sinuses—the superior longitudinal, two lateral, two occipital, and the straight.

Fig. 115†.

---

* Torcular (a press), from a supposition entertained by the older anatomists that the columns of blood, coming in different directions, compressed each other at this point.

† The sinuses of the upper and back part of the skull. 1. The superior longitudinal sinus. 2, 2. The cerebral veins opening into the sinus. 3. The falx cerebri. 4. The inferior longitudinal sinus. 5. The straight or fourth sinus. 6. The venæ Galeni. 7. The torcular

The *inferior longitudinal sinus* is situated in the free margin of the falx cerebri ; it is cylindrical in form, and extends from near the crista galli to the anterior border of the tentorium, where it terminates in the straight sinus.   It receives in its course several veins from the falx.

The *straight* or *fourth sinus* is the sinus of the tentorium ; it is situated at the line of union of the falx with the tentorium ; is prismoid in form, and extends across the tentorium, from the termination of the inferior longitudinal sinus to the torcular Herophili. It receives the venæ Galeni, the cerebral veins from the inferior part of the posterior lobes, and the superior cerebellar veins.

The *occipital sinuses* are two canals of small size, situated in the attached border of the falx cerebelli ; they commence by several small veins around the foramen magnum, and terminate by separate openings in the torcular Herophili. They not unfrequently communicate with the termination of the lateral sinuses.

The *lateral sinuses*, commencing at the torcular Herophili, pass horizontally outwards, in the attached margin of the tentorium, and curve downwards and inwards along the base of the petrous portion of the temporal bone at each side to the foramina lacera posteriora, where they terminate in the internal jugular veins.   Each sinus rests successively in its course upon the transverse groove of the occipital bone, posterior inferior angle of the parietal, mastoid portion of the temporal, and again on the occipital bone. They receive the cerebral veins from the inferior surface of the posterior lobes, the inferior cerebellar veins, the superior petrosal sinuses, the mastoid, and posterior condyloid veins, and, at their termination, the inferior petrosal sinuses. These sinuses are often unequal in size, the right being much larger than the left.

The sinuses of the base of the skull are the —

> Cavernous,
> Inferior petrosal,
> Circular,
> Superior petrosal,
> Transverse.

The *cavernous sinuses* are named from presenting a cellular structure in their interior. They are situated on each side of the sella turcica, receiving, anteriorly, the ophthalmic veins through the sphenoidal fissures, and terminating posteriorly in the inferior petrosal sinuses.

Herophili.   8. The two lateral sinuses, with the occipital sinuses between them.   9. The termination of the inferior petrosal sinus of one side.   10. The dilatations corresponding with the jugular fossæ.   11. The internal jugular veins.

In the internal wall of each cavernous sinus is the internal carotid artery, accompanied by several filaments of the carotid plexus, and crossed by the sixth nerve ; and, in its external wall, the third, fourth, and ophthalmic nerves. These structures are separated from the blood flowing through the sinus, by the tubular lining membrane. The cerebral veins from the under surface of the anterior lobes, open into the cavernous sinuses. They communicate by means of the ophthalmic veins with the facial veins, by the circular sinus with each other, and by the superior petrosal with the lateral sinuses.

Fig. 116.*
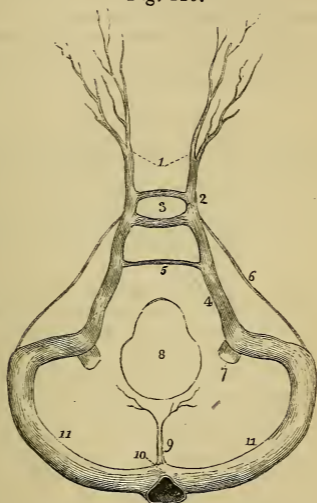

The *inferior petrosal sinuses* are the continuations of the cavernous sinuses backwards along the lower border of the petrous portion of the

---

* The sinuses of the base of the skull. 1. The ophthalmic veins. 2. The cavernous sinus of one side. 3. The circular sinus ; the figure occupies the position of the pituitary gland in the sella turcica. 4. The inferior petrosal sinus. 5. The transverse or anterior occipital sinus. 6. The superior petrosal sinus. 7. The internal jugular vein. 8. The foramen magnum. 9. The occipital sinuses. 10. The torcular Herophili. 11, 11. The lateral sinuses.

temporal bone at each side of the base of the skull, to the foramina lacera posteriora, where they terminate with the lateral sinuses in the commencement of the internal jugular veins.

The *circular sinus* is situated in the sella turcica, surrounding the pituitary gland, and communicates on each side with the cavernous sinus.

The *superior petrosal sinuses* pass obliquely backwards along the attached border of the tentorium, on the upper margin of the petrous portion of the temporal bone, and establish a communication between the cavernous and lateral sinus at each side. They receive one or two cerebral veins from the inferior part of the middle lobes, and a cerebellar vein from the anterior border of the cerebellum.

The *transverse sinus* (basilar, anterior occipital) passes transversely across the basilar process of the occipital bone, forming a communication between the two inferior petrosal sinuses.

VEINS OF THE NECK.

The veins of the neck which return the blood from the head are the—

> External jugular,
> Anterior jugular,
> Internal jugular,
> Vertebral.

The *external jugular vein* is formed by the union of the posterior auricular vein with the temporo-maxillary, and commences at the lower border of the parotid gland, in front of the sterno-mastoid muscle. It descends the neck in the direction of a line drawn from angle of the lower jaw to the middle of the clavicle, crosses the sterno-mastoid, and terminates near the posterior and inferior attachment of that muscle in the subclavian vein. In its course downwards it lies upon the anterior lamella of the deep cervical fascia, which separates it from the sterno-mastoid muscle, and is covered in by the platysma myoides and superficial fascia. At the root of the neck it pierces the deep cervical fascia; and is accompanied, for the upper half of its course, by the auricularis magnus nerve. The *branches* which it receives are the occipital and posterior cervical cutaneous, and, near its termination, the supra and posterior scapular.

The external jugular vein is very variable in size, and is occasionally replaced by two veins. In the parotid gland it receives a large communicating branch from the internal jugular vein.

The *anterior jugular vein* is a trunk of variable size, which collects the blood from the integument and superficial structures on the fore part of the neck. It passes downwards along the anterior border of the sterno-mastoid muscle, and opens into the subclavian vein, near the termination of the external jugular. The two veins communicate with each other, with the external and with the internal jugular veins.

The *internal jugular vein*, formed by the convergence of the lateral and inferior petrosal sinus, commences at the foramen lacerum posterius on each side of the base of the skull, and descends the side of the neck, lying, in the first instance, to the outer side of the internal carotid, and then upon the outer side of the common carotid artery to the root of the neck, where it unites with the subclavian, and constitutes the vena innominata. At its commencement, the internal jugular vein is posterior and external to the internal carotid artery and eighth and ninth pairs of nerves; lower down, the vein and artery are on the same plane, the glosso-pharyngeal and hypoglossal nerves passing forwards between them, the pneumogastric being between and behind in the same sheath, and the nervus accessorius crossing obliquely behind the vein.

The *branches* which the internal jugular receives in its course are, the *facial*, the *lingual*, the *inferior pharyngeal*, the *occipital*, and the *superior* and *inferior thyroid* veins.

The *vertebral vein* descends by the side of the vertebral artery in the canal formed by the foramina in the transverse processes of the cervical vertebræ, and terminates at the root of the neck in the commencement of the vena innominata. In the lower part of the vertebral canal it frequently divides into two branches, one of which advances forwards, while the other passes through the foramen in the transverse process of the seventh cervical vertebra, before opening into the vena innominata.

The *branches* which it receives in its course are the *posterior condyloid* vein, *muscular* branches, the *cervical meningo-rachidian* veins, and, near its termination, the *superficial* and *deep cervical* veins.

The *inferior thyroid veins*, two, and frequently more in number, are situated one on each side of the trachea, and receive the venous blood from the thyroid gland. They communicate with each other and with the superior thyroid veins, and form a plexus upon the front of the trachea. The right vein terminates in the right vena innominata, just at its termination in the superior cava, and the left in the left vena innominata.

VEINS OF THE UPPER EXTREMITY.

The veins of the upper extremity are the deep and superficial. The *deep* veins accompany the branches and trunks of the arteries, and constitute their *venæ comites*. The venæ comites of the radial and ulnar arteries are enclosed in the same sheath with those vessels, and terminate at the bend of the elbow in the brachial veins. The brachial venæ comites are situated one on each side of the artery, and open into the axillary vein; the axillary becomes the subclavian, and the subclavian unites with the internal jugular to form the vena innominata.

The *superficial veins* of the fore-arm are the —

> Anterior ulnar vein,
> Posterior ulnar vein,
> Basilic vein,
> Radial vein,
> Cephalic vein,
> Median vein,
> Median basilic,
> Median cephalic.

Fig. 117.*

The *anterior ulnar vein* collects the venous blood from the inner border of the hand, and from the vein of the little-finger, *vena salvatella*, and ascends the inner side of the fore-arm to the bend of the elbow, where it becomes the basilic vein.

The *posterior ulnar vein*, irregular in size and frequently absent, commences also upon the inner border and posterior aspect of the hand, and, ascending the fore-arm, terminates in front of the inner condyle, in the anterior ulnar vein.

The *basilic vein* (βασιλικος, royal, or principal) ascends from the common ulnar vein along the inner side of the upper arm, and near its middle pierces the fascia; it then passes upwards to the axilla, and becomes the axillary vein.

The *radial vein* commences in the large vein of the thumb, on the outer and posterior aspect of the hand, and ascends along the outer border of the fore-arm to the bend of the elbow, where it becomes the cephalic vein.

The *cephalic vein* (κεφαλη, the head) ascends along the outer side of the arm to its upper third; it then

---
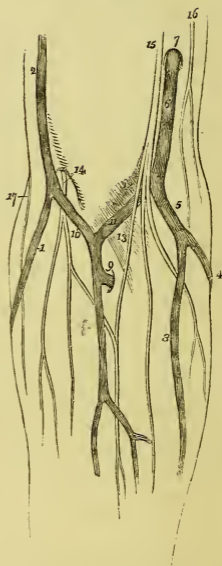

* The veins of the fore-arm and bend of the elbow. 1. The radial vein. 2. The cephalic vein. 3. The anterior ulnar vein. 4. The posterior ulnar vein. 5. The trunk formed by their union. 6. The basilic vein, piercing the deep fascia at 7. 8. The median vein. 9. A com-

enters the groove between the pectoralis major and deltoid muscles, where it is in relation with the descending branch of the thoracico-acromialis artery, and terminates beneath the clavicle in the subclavian vein.   A large communicating branch sometimes passes between the external jugular and this vein, which gives it the appearance of being derived directly from the head — hence its appellation.

The *median vein* is intermediate between the anterior ulnar and radial vein; it collects the blood from the anterior aspect of the fore-arm, communicating with the two preceding.   At the bend of the elbow, it receives a branch from the deep veins, and divides into two branches, the median cephalic and median basilic.

The *median cephalic vein*, generally the smaller of the two, passes obliquely outwards, in the groove between the biceps and supinator longus, to join the cephalic vein.   The branches of the external cutaneous nerve pass behind it.

The *median basilic vein* passes obliquely inwards, in the groove between the biceps and pronator radii teres, and terminates in the basilic vein.   This vein is crossed by one or two filaments of the internal cutaneous nerve, and is separated from the brachial artery by the aponeurotic slip given off by the tendon of the biceps.

AXILLARY VEIN.

The axillary vein is formed by the union of the venæ comites of the brachial artery with the basilic vein.   It lies in front of the artery, and receives numerous branches from the collateral veins of the branches of the axillary artery, and, at the lower border of the first rib, becomes the subclavian vein.

SUBCLAVIAN VEIN.

The subclavian vein crosses over the first rib and beneath the clavicle, and unites with the internal jugular vein to form the vena

---

municating branch between the deep veins of the fore-arm and the median vein.   10. The median cephalic vein.   11. The median basilic.   12. A slight convexity of the deep fascia, formed by the brachial artery.   13. The process of fascia, derived from the tendon of the biceps, and separating the median basilic vein from the brachial artery.   14. The external cutaneous nerve, piercing the deep fascia, and dividing into two branches, which pass behind the median cephalic vein.   15. The internal cutaneous nerve, dividing into branches, which pass in front of the median basilic vein.   16. The intercosto-humeral cutaneous nerve.   17. The spiral cutaneous nerve, a branch of the musculo-spiral.

innominata. It lies at first in front of the subclavian artery, and then in front of the scalenus anticus, which separates it from that vessel. The phrenic and pneumogastric nerves pass between the artery and vein. The veins opening into the subclavian, are, the cephalic below the clavicle, and the external and anterior jugulars above; occasionally some small veins from the neighbouring parts also terminate in it.

VEINS OF THE LOWER EXTREMITY.

The veins of the lower extremity are the deep and superficial. The *deep veins* accompany the branches of the arteries in pairs, and form the venæ comites of the anterior and posterior tibial and peroneal arteries. These veins unite in the popliteal region to form a single vein of large size — the popliteal — which successively becomes in its course the femoral and the external iliac vein.

POPLITEAL VEIN.

The popliteal vein ascends through the popliteal region, lying, in the first instance, directly upon the artery, and then getting somewhat to its outer side. It receives several muscular and articular veins, and the external saphenous vein. The valves in this vein are four or five in number.

FEMORAL VEIN.

The femoral vein, passing through the opening in the adductor magnus muscle, ascends the thigh in the sheath of the femoral artery, and entering the pelvis beneath Poupart's ligament, becomes the external iliac vein. In the lower part of its course it is situated upon the outer side of the artery, it then becomes placed behind that vessel, and, at Poupart's ligament, lies to its inner side. It receives the muscular and profunda veins, and, through the saphenous opening, the internal saphenous vein. The valves in this vein are four or five in number.

The *profunda vein* is formed by the convergence of the numerous small veins which accompany the branches of the artery; it is a vein of large size, lying in front of the profunda artery, and terminates in the femoral at about an inch and a half below Poupart's ligament.

The *superficial veins* are the external or short, and the internal or long saphenous.

The *external saphenous vein* collects the blood from the outer side of the foot and leg. It passes behind the outer ankle, and ascends along the posterior aspect of the leg, lying in the groove between the two bellies of the gastrocnemius muscle, and pierces the deep fascia in the popliteal region to join the popliteal vein. It receives several cutaneous branches in the popliteal region before passing through the

deep fascia, and is accompanied in its course by the external saphenous nerve.

The *internal saphenous vein* commences upon the dorsum and inner side of the foot. It ascends in front of the inner ankle, and along the inner side of the leg ; it then passes behind the inner condyle of the femur, and along the inner side of the thigh to the saphenous opening, where it pierces the sheath of the femoral vessels, and terminates in the femoral vein, at about one inch and a half below Poupart's ligament.

It receives in its course the cutaneous veins of the leg and thigh, and communicates freely with the deep veins. At the saphenous opening it is joined by the superficial epigastric and circumflexa ilii veins, and by the external pudic. The situation of this vein in the thigh is not unfrequently occupied by two or even three trunks of nearly equal size.

VEINS OF THE TRUNK.

The veins of the trunk may be divided into 1. The superior vena cava, with its formative branches. 2. The inferior vena cava, with its formative branches. 3. The azygos veins. 4. The vertebral and spinal veins. 5. The cardiac veins. 6. The portal vein. 7. The pulmonary veins.

SUPERIOR VENA CAVA, WITH ITS FORMATIVE BRANCHES.

Venæ Innominatæ.

The *venæ innominatæ* are two large trunks, formed by the union of the internal jugular and subclavian vein, at each side of the root of the neck.

The *right vena innominata*, about an inch and a quarter in length, lies superficially and externally to the arteria innominata, and descends almost vertically, to unite with its fellow of the opposite side in the formation of the superior cava. At the junction of the jugular and subclavian veins it receives from behind the ductus lymphaticus dexter, and lower down it has opening into it the *right vertebral, right internal mammary* and *right inferior thyroid* vein.

The *left vena innominata*, considerably longer than the right, extends almost horizontally across the roots of the three arteries arising from the arch of the aorta, to the right side of the mediastinum, where it unites with the right vena innominata, to constitute the superior cava.

It is in relation in front with the left sterno-clavicular articulation and the first piece of the sternum. At its commencement it receives the thoracic duct which opens into it from behind, and in its course is joined by the *left vertebral, left inferior thyroid, left mammary,* and by the *superior intercostal vein.* It also receives some small veins

Y

from the mediastinum and thymus gland. There are no valves in the venæ innominatæ.

SUPERIOR VENA CAVA.

The superior cava is a short trunk about three inches in length, formed by the junction of the two venæ innominatæ. It descends perpendicularly on the right side of the mediastinum, and entering the pericardium terminates in the upper part of the right auricle.

It is in relation *in front* with the thoracic fascia, which separates it from the thymus gland, and with the pericardium; *behind*, with the right pulmonary artery, and right superior pulmonary vein ; *internally*, with the ascending aorta; and *externally*, with the right phrenic nerve, and right lung. Immediately before entering the pericardium it receives the vena azygos major.

INFERIOR VENA CAVA, WITH ITS FORMATIVE BRANCHES.

Iliac Veins.

The *external iliac vein* lies to the inner side of the corresponding artery at the os pubis ; but gradually gets behind it as it passes upwards

Fig. 118.*

---
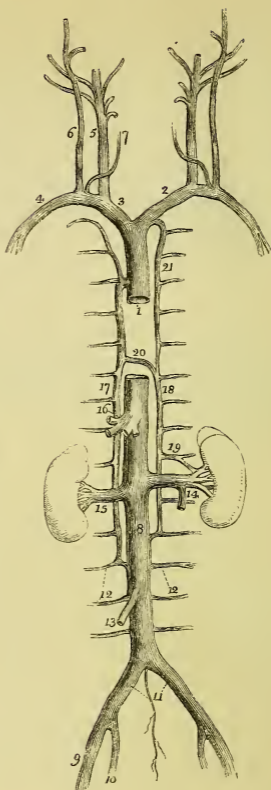

* The veins of the trunk and neck. 1. The superior vena cava. 2. The left vena innominata. 3. The right vena innominata. 4. The right subclavian vein. 5. The internal jugular vein. 6. The external jugular. 7. The anterior jugular. 8. The inferior vena cava.

along the brim of the pelvis, and terminates opposite the sacro-iliac symphysis by uniting with the internal iliac, to form the common iliac vein. Immediately above Poupart's ligament it receives the epigastric and the circumflexa ilii veins ; it has no valves.

The *internal iliac vein* is formed by vessels which correspond with the branches of the internal iliac artery ; it receives the returning blood from the gluteal, ischiatic, internal pudic, and obturator veins, externally to the pelvis; and from the vesical and uterine plexuses within the pelvis. The vein lies to the inner side of the internal iliac artery, and terminates by uniting with the external iliac vein, to form the common iliac.

The *vesical and prostatic plexus* is an important plexus of veins which surrounds the neck and base of the bladder and prostate gland, and receives its blood from the great dorsal vein of the penis, and from the veins of the external organs of generation. It is retained in connection with the sides of the bladder by a reflection of the pelvic fascia.

The *uterine plexus* is situated around the vagina, and upon the sides of the uterus, between the two layers of the broad ligaments.

The *common iliac veins* are formed by the union of the external and internal iliac vein on each side of the pelvis. The *right* common iliac shorter than the left, ascends obliquely behind the corresponding artery; and upon the intervertebral substance between the fourth and fifth lumbar vertebræ, unites with the vein of the opposite side, to form the inferior cava. The left common iliac, longer and more oblique than the right, ascends behind, and a little internally to the corresponding artery, and passes beneath the right common iliac artery, near to its origin, to unite with the left vein in the formation of the inferior vena cava. The right common iliac vein has no branch opening into it ; the left receives the vena sacra media. These veins have no valves.

INFERIOR VENA CAVA.

The inferior vena cava is formed by the union of the two common iliac veins, upon the intervertebral substance between the fourth and

---

9. The external iliac vein. 10. The internal iliac vein. 11. The common iliac veins ; the small vein between these is the vena sacra media. 12, 12. Lumbar vein. 13 The right spermatic vein. 14. The left spermatic, opening into the left renal vein. 15. The right renal vein. 16. The trunk of the hepatic veins. 17. The greater vena azygos, commencing inferiorly in the lumbar veins. 18. The lesser vena azygos, also commencing in the lumbar veins. 19. A branch of communication with the left renal vein. 20. The termination of the lesser in the greater vena azygos. 21. The superior intercostal vein ; communicating inferiorly with the lesser vena azygos, and terminating superiorly in the left vena innominata.

fifth lumbar vertebræ. It ascends along the front of the vertebral column, on the right side of the abdominal aorta, and passing through the fissure in the posterior border of the liver and the quadrilateral opening in the tendinous centre of the diaphragm, terminates in the inferior and posterior part of the right auricle. There are no valves in this vein.

It is in *relation* from below upwards, *in front* with the mesentery transverse duodenum, portal vein, pancreas, and liver which nearly and sometimes completely surrounds it ; *behind*, it rests upon the vertebral column and right crus of the diaphragm, from which it is separated by the right renal and lumbar arteries ; to the *right* it has the peritoneum and sympathetic nerve; and to the *left*, the aorta.

The *branches* which the inferior cava receives in its course, are the

> Lumbar,
> Right spermatic,
> Renal,
> Supra-renal,
> Phrenic,
> Hepatic.

The *lumbar veins*, three or four in number on each side, collect the venous blood from the muscles and integument of the loins, and from the spinal veins; the left are longer than the right from the position of the vena cava.

The *right spermatic vein* is formed by the two veins which return the blood from the venous plexus, situated in the spermatic cord. These veins follow the course of the spermatic artery, and unite to form the single trunk which opens into the inferior vena cava. The *left spermatic vein* terminates in the left renal vein.

The *ovarian veins* represent the spermatic veins of the male, and collect the venous blood from the uterine sinuses, the ovaries, round ligaments, and Fallopian tubes. They terminate as in the male.

The *renal* or *emulgent veins* return the blood from the kidneys ; their branches are situated in front of the divisions of the renal arteries, and the left opens into the vena cava somewhat higher than the right. The *left* is longer than the right in consequence of the position of the vena cava, and crosses the aorta immediately below the origin of the superior mesenteric artery. It receives the *left spermatic vein*, which terminates in it at right angles : hence the more frequent occurrence of varicocele on the left than on the right side.

The *supra-renal veins* terminate partly in the renal veins, and partly in the inferior vena cava.

The *phrenic veins* return the blood from the ramifications of the phrenic arteries; they open into the inferior cava.

The *hepatic veins* form two principal trunks and numerous smaller veins which open into the inferior cava, while that vessel is situated

in the posterior border of the liver. The hepatic veins commence in the liver by minute venules, the *intralobular* veins in the centre of each lobule ; these pour their blood into larger vessels, the *sublobular veins ;* and the sublobular veins constitute by their convergence and union, the hepatic trunks, which terminate in the inferior vena cava.

AZYGOS VEINS.

The azygos veins form a system of communication between the superior and inferior vena cava, and serve to return the blood from that part of the trunk in which those vessels are deficient, on account of their connection with the heart. This system consists of three vessels, the

<div style="text-align:center">

Vena azygos major,
Vena azygos minor,
Superior intercostal vein.

</div>

The *vena azygos major* commences in the lumbar region by a communication with the lumbar veins ; sometimes it is joined by a branch directly from the inferior vena cava, or by one from the renal vein. It passes through the aortic opening in the diaphragm, and ascends upon the right side of the vertebral column to the third dorsal vertebra, where it arches forwards over the right bronchus, and terminates in the superior cava. It receives all the intercostal veins of the right side, the vena azygos minor, and bronchial veins.

The *vena azygos minor* commences in the lumbar region, on the left side, by a communication with the lumbar or renal veins. It passes beneath the border of the diaphragm, and ascending upon the left side of the vertebral column, crosses the fifth or sixth dorsal vertebra to open into the vena azygos major. It receives the six or seven lower intercostal veins of the left side. The azygos veins have no valves.

The *superior intercostal vein* is the trunk formed by the union of the five or six upper intercostal veins of the left side. It communicates below with the vena azygos minor, and ascends to terminate in the left vena innominata.

VERTEBRAL AND SPINAL VEINS.

The numerous venous plexuses of the vertebral column and spinal cord may be arranged into three groups :—

<div style="text-align:center">

Dorsi-spinal,
Meningo-rachidian,
Medulli-spinal.

</div>

The *dorsi-spinal veins* form a plexus around the spinous, transverse and articular processes and arches of the vertebræ. They receive the

returning blood from the dorsal muscles and surrounding structures, and transmit it, in part to the meningo-rachidian, and in part to the vertebral, intercostal, lumbar, and sacral veins.

The *meningo-rachidian veins* are situated between the theca verte-bralis and the vertebræ. They communicate freely with each other by means of a complicated plexus. In front they form two longitudinal trunks, which extend the whole length of the column on each side of the posterior common ligament, and are joined on the body of each vertebra by transverse trunks, which pass beneath the ligament, and receive the large vertebral veins from the interior of each vertebra. They pour their blood into the vertebral veins in the neck, into the intercostal veins in the thorax, and into the lumbar and sacral veins in the loins and pelvis, by means of communicating trunks, which escape at the intervertebral foramina.

The *medulli-spinal veins* are situated between the pia mater and arachnoid; they communicate freely with each other, and form plexuses, and send branches through the intervertebral foramina with each of the spinal nerves, to join the veins of the trunk.

CARDIAC VEINS.

The veins returning the blood from the substance of the heart, are the—

> Great cardiac vein,
> Posterior cardiac veins,
> Anterior cardiac veins,
> Venæ Thebesii.

The *great cardiac vein* (coronary) commences at the apex of the heart, and ascends along the anterior ventricular groove to the base of the ventricles; it then curves around the left auriculo-ventricular groove to the posterior part of the heart, where it terminates in the right auricle. It receives in its course the left cardiac veins from the left auricle and ventricle, and the posterior cardiac veins from the posterior ventricular groove.

The *posterior cardiac vein*, frequently two in number, commences also at the apex of the heart, and ascends along the posterior ventricular goove, to terminate in the great cardiac vein. It receives the veins from the posterior aspect of the two ventricles.

The *anterior cardiac veins* collect the blood from the anterior surface of the right ventricle; one larger than the rest runs along the right border of the heart and joins the trunk formed by these veins, which curves around the right auriculo-ventricular groove, to terminate in the great cardiac vein near its entrance into the right auricle.

The *venæ Thebesii* are numerous minute venules which convey the venous blood directly from the substance of the heart into its four cavities. Their existence is denied by some anatomists.

PORTAL SYSTEM.

The portal system is composed of four large veins which return the blood from the chylo-poietic viscera; they are the—

> Inferior mesenteric vein,
> Superior mesenteric vein,
> Splenic vein,
> Gastric veins.

The *inferior mesenteric vein* receives its blood from the rectum by means of the hæmorrhoidal veins, and from the sigmoid flexure and descending colon, and ascends beneath the transverse duodenum and pancreas, to terminate in the splenic vein. Its hæmorrhoidal branches inosculate with the branches of the internal iliac vein, and thus establish a communication between the portal and general venous system.

The *superior mesenteric* vein is formed by branches which collect the venous blood from the capillaries of the superior mesenteric artery; they constitute by their junction a large trunk which ascends by the side of the corresponding artery, crosses the transverse duodenum, and unites behind the pancreas with the splenic in the formation of the portal vein.

The *splenic vein* commences in the structure of the spleen, and quits that organ by several large veins; it is larger than the splenic artery, and perfectly straight in its course. It passes horizontally inwards behind the pancreas, and terminates near its greater end by uniting with the superior mesenteric and forming the portal vein. It receives in its course the gastric and pancreatic veins, and near its termination the inferior mesenteric vein.

The *gastric veins* correspond with the gastric, gastro-epiploic, and vasa brevia arteries, and terminate in the splenic vein.

The VENA PORTÆ, formed by the union of the splenic and superior mesenteric veins behind the pancreas, ascends through the right border of the lesser omentum to the transverse fissure of the liver, where it divides into two branches, one for each lateral lobe. In the right border of the lesser omentum it is situated behind and between the hepatic artery and ductus communis choledochus, and is surrounded by the hepatic plexus of nerves and lymphatics. At the transverse fissure each primary branch divides into numerous secondary branches which ramify through the portal canals, and give off vaginal and interlobular veins, which terminate in the lobular venous plexus of the lobules of the liver. The portal vein within the liver receives the venous blood from the capillaries of the hepatic artery.

Fig. 119.*

---
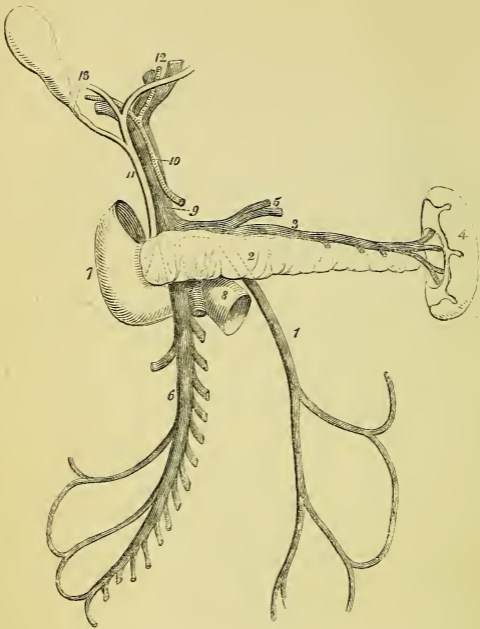

* The portal vein. 1. The inferior mesenteric vein; it is traced by means of dotted lines behind the pancreas, 2; to terminate in the splenic vein (3). 4. The spleen. 5. Gastric veins, opening into the splenic vein. 6. The superior mesenteric vein. 7. The descending portion of the duodenum. 8. Its transverse portion, which is crossed by the superior mesenteric vein and a part of the trunk of the superior mesenteric artery. 9. The portal vein. 10. The hepatic artery. 11. The ductus communis choledochus. 12. The division of the duct and vessels at the transverse fissure of the liver. 13. The cystic duct leading to the gall-bladder.

PULMONARY VEINS.

The pulmonary veins, four in number, return the arterial blood from the lungs to the left auricle of the heart; they differ from the veins in general, in the area of their cylinders, being very little larger than the corresponding arteries, and in accompanying singly each branch of the pulmonary artery. They commence in the capillaries upon the parietes of the bronchial cells, and unite to form a single trunk for each lobe. The vein of the middle lobe of the right lung unites with the superior vein so as to form the two trunks which open into the left auricle. Sometimes they remain separate, and then there are three pulmonary veins on the right side. The right pulmonary veins pass behind the superior vena cava to the left auricle, and the left behind the pulmonary artery; they both pierce the pericardium. Within the lung the branches of the pulmonary veins are behind the bronchial tubes, and those of the pulmonary artery in front; but at the root of the lungs the veins are in front, next the arteries, and then the bronchi. There are no valves in the pulmonary veins.

CHAPTER VII.

OF THE LYMPHATICS.

The lymphatic vessels, or absorbents, have received their double appellation from certain phenomena which they present; the former name is derivable from the peculiar limpid fluid (lympha, water) which they convey; and the latter, from their supposed property of absorbing foreign substances into the system. They are minute and delicate vessels, having a knotted appearance, and are distributed through every part of the body. Their office is to collect the products of digestion, and the detrita of nutrition, and convey them into the venous circulation near to the heart.

Lymphatic vessels commence in a delicate network which is distributed upon the cutaneous surface of the body, upon the various surfaces of organs and throughout their internal structure; and from this network the lymphatic vessels proceed, nearly in straight lines, in a direction towards the root of the neck. In their course they are intercepted by numerous small oval or rounded bodies — *lymphatic glands*—in which the entering or *inferent vessels* ramify to an extreme minuteness, and from which proceed the escaping or *efferent vessels* somewhat larger in size and fewer in number, to be again and again subdivided in other glands, and a little more increased in size.

Lymphatic vessels admit of a threefold division into superficial, deep, and lacteals. The *superficial lymphatic vessels*, upon the surface of the body, follow the course of the veins, and pierce the deep fascia in convenient situations, to join the deep lymphatics. Upon the surface of organs they converge to the nearest lymphatic trunks.

The *superficial lymphatic glands* are placed in the most protected situations of the superficial fascia, as in the hollow of the ham and groin in the lower extremity, and upon the inner side of the arm in the upper extremity. The *deep lymphatics* accompany the deeper veins; those from the lower parts of the body converging to the numerous glands seated around the iliac veins and inferior vena cava, and terminating in a large trunk situated upon the vertebral column — the thoracic duct. From the upper part of the trunk on the left side, and from the left side of the head and neck, they also proceed to the thoracic duct. Those on the right side of the head and neck, right upper extremity, and right side of the thorax, form a distinct duct

which terminates at the point of junction of the subclavian with the internal jugular vein on the right side of the root of the neck.

The *lacteals* are the lymphatics of the small intestines; they have received their distinctive appellation from conveying the milk-like product of digestion—the chyle—to the great centre of the lymphatic system — the thoracic duct. They are situated in the mesentery, and pass through the numerous mesenteric glands in their course.

The communications between lymphatic vessels are less frequent than those of arteries or veins; their anastomoses take place by means of branches of equal calibre that unite at acute angles, and constitute a combined trunk which is scarcely larger than either of the single branches by which it is formed.

Lymphatic vessels are composed of two coats; an external or cellular, and an internal or serous.

The *external coat* resembles the external tunic of veins and arteries, but is extremely thin and dense. The *internal coat* is continuous with the internal lining of the veins; and, like that membrane, is most probably provided with an epithelium. At short intervals this coat forms semilunar folds which are disposed in pairs in the cylinder of the vessel and constitute the valves. It is to these valves which are extremely numerous in lymphatics, that their peculiar knotted appearance is due, when filled with injection.

The lymphatic glands are small oval and somewhat flattened or rounded bodies, composed of a plexus of minute lymphatic vessels, associated with a plexus of blood-vessels, and enclosed in a thin cellular capsule. The larger glands have a lobed or cellular appearance. The lymphatic vessels and glands are supplied with arteries, veins, and nerves, like other structures.

I shall describe the lymphatic vessels and glands according to the arrangement adopted for the veins, commencing with those of the head and neck, and proceeding next to those of the upper extremity, lower extremity, and trunk.

LYMPHATICS OF THE HEAD AND NECK.

The *superficial lymphatic glands of the head and face* are small and few in number; they are the *occipital*, which are situated near the origin of the occipito-frontalis muscle; *posterior auricular*, behind the ear; *parotid*, in the parotid gland; *zygomatic*, in the zygomatic fossa; *buccal*, upon the buccinator muscle; and *submaxillary*, beneath the margin of the lower jaw. There are no deep lymphatic glands within the cranium.

The *superficial cervical lymphatic glands* are few in number; they are situated in the course of the external jugular vein, between the sterno-mastoid and trapezius muscles, at the root of the neck and about the larynx.

The *deep cervical glands* are very numerous and of large size; they

are situated around the internal jugular vein and sheath of the carotid arteries, by the side of the pharynx, œsophagus, and trachea, and extend from the base of the skull to the root of the neck, where they are continuous with the lymphatic vessels and glands of the thorax.

The *superficial lymphatic vessels of the head and face* are disposed in three groups; *occipital*, which takes the course of the occipital vein to the occipital and deep cervical glands; *temporal*, which follows the branches of the temporal vein to the parotid and deep cervical glands; and *facial*, which accompanies the facial vein to the submaxillary lymphatic glands.

The *deep lymphatic vessels of the head* are the *meningeal* and *cerebral*; the former are situated in connection with the meningeal veins, and escape through foramina at the base of the skull, to join the deep cervical glands. The *cerebral lymphatics*, according to Fohmann, are situated upon the surface of the pia mater. They pass most probably through the foramina at the base of the skull, to terminate in the deep cervical glands.

The *deep lymphatic vessels of the face* proceed from the nasal fossæ, mouth, and pharynx, and terminate in the submaxillary and deep cervical glands.

The *superficial* and *deep cervical lymphatic vessels* of the neck accompany the jugular veins, passing from gland to gland, and at the root of the neck communicate with the thoracic lymphatic vessels, and terminate, on the right side, in the ductus lymphaticus dexter, and, on the left, in the thoracic duct, near to its termination.

LYMPHATICS OF THE UPPER EXTREMITY.

The *superficial lymphatic glands* of the arm are not more than four or five in number, and of very small size. One or two are situated near the median, basilic, and cephalic veins, at the bend of the elbow; and one or two near to the basilic vein, on the inner side of the upper arm, immediately above the elbow.

The *deep glands* in the fore-arm are excessively small and infrequent; two or three may generally be found in the course of the radial and ulnar vessels. In the upper arm there is a chain of small glands, accompanying the brachial artery.

The *axillary glands* are numerous and of large size. Some are closely adherent to the vessels, others are dispersed in the loose cellular tissue of the axilla, and a small chain may be observed extending along the lower border of the pectoralis major to the mammary gland. Two or three subclavian glands are situated beneath the clavicle, and serve as the medium of communication between the axillary and deep cervical lymphatic glands.

The *superficial lymphatic vessels* of the upper extremity commence at the extremities of the fingers, and pass along the borders of the fingers to the dorsum of the hand; they next ascend the fore-arm,

some on its posterior and some on its anterior aspect, observing particularly the direction of the veins. At the bend of the elbow they converge, to form two groups which accompany the basilic and cephalic veins. The lymphatics of the basilic group communicate with the glands, situated immediately above the elbow, and ascend to join the axillary glands. Those of the cephalic group for the most part cross the upper part of the biceps muscle, and also enter the axillary glands, while two or three are continued onwards along the cephalic vein, in the interspace between the pectoralis major and deltoid muscle, to communicate with the subclavian glands.

The *deep lymphatics* accompany the vessels of the upper extremity, and communicate occasionally with the superficial lymphatics. They enter the axillary and subclavian glands and, at the root of the neck, terminate on the left side in the thoracic duct, and on the right side in the ductus lymphaticus dexter.

LYMPHATICS OF THE LOWER EXTREMITY.

The *superficial lymphatic glands* of the lower extremity are those of the groin, the *inguinal*, and one or two situated in the superficial fascia of the posterior aspect of the thigh, just above the popliteal region.

The *inguinal glands* are divisible into two groups, a superior group of small size, situated along the course of Poupart's ligament, and receiving the lymphatic vessels from the parietes of the abdomen and genital organs ; and an inferior group of larger glands clustered around the internal saphenous vein near to its termination, and receiving the superficial lymphatic vessels from the lower extremity.

The *deep lymphatic glands* are the *anterior tibial, popliteal, deep inguinal, gluteal,* and *ischiatic.*

The *anterior tibial* is generally a single gland, placed on the interosseous membrane, by the side of the anterior tibial artery in the upper part of its course.

The *popliteal glands,* four or five in number, are embedded in the loose cellular tissue and fat of the popliteal space.

The *deep inguinal glands* less numerous and smaller than the superficial, are situated near the femoral vessels in the groin, beneath the fascia lata.

The *gluteal* and *ischiatic glands* are placed above and below the pyriformis muscle at the great ischiatic foramen.

The *superficial lymphatic vessels* are divisible into two groups, internal and external ; the *internal* and principal group commencing on the dorsum and inner side of the foot, ascend the leg by the side of the internal saphenous vein, and passing behind the inner condyle of the femur, follow the direction of that vein to the groin, where they join the saphenous group of superficial inguinal glands. The greater part of the efferent vessels from these glands pierce the cribriform fascia of the saphenous opening and the sheath of the femoral vessels,

to join the lymphatic gland situated in the femoral ring, which serves to establish a communication between the lymphatics of the lower extremity and those of the trunk. The other efferent vessels pierce the fascia lata to join the deep glands. The vessels which pass upwards from the outer side of the dorsum of the foot, ascend upon the outer side of the leg, and curve inwards just below the knee, to unite with the lymphatics of the inner side of the thigh. The *external group* consists of a few lymphatic vessels which commence upon the outer side of the foot and posterior part of the ankle, and accompany the external saphenous vein to the popliteal region, where they enter the popliteal glands.

The *deep lymphatic vessels* accompany the deep veins, and communicate with the various glands in their course. After joining the deep inguinal glands they pass beneath Poupart's ligament, to communicate with the numerous glands situated around the iliac vessels. The deep lymphatics of the gluteal region follow the course of the branches of the gluteal and ischiatic arteries. The former join the glands situated upon the upper border of the pyriformis muscle, and the latter after communicating with the lymphatics of the thigh, enter the ischiatic glands.

LYMPHATICS OF THE TRUNK.

The lymphatics of the trunk may be arranged under three heads, superficial, deep, and visceral.

The *superficial lymphatic vessels* of the upper half of the trunk pass upwards and outwards on each side, and converge, some to the axillary glands, and others to the glands at the root of the neck. The lymphatics from the mammary glands follow the lower border of the pectoralis major, communicating with a chain of lymphatic glands, to the axillary glands. The superficial lymphatic vessels of the lower half of the trunk, of the gluteal region, perineum, and external organs of generation, converge to the superior group of superficial inguinal glands. Some small glands are situated on each side of the dorsal vein of the penis, from which as from the superficial lymphatics the efferent vessels pass into the superior group of superficial inguinal glands.

The *deep lymphatic glands of the thorax* are the intercostal, internal mammary, anterior mediastinal, and posterior mediastinal.

The *intercostal glands* are of small size, and are situated on each side of the vertebral column, near the articulations of the heads of the ribs, and in the course of the intercostal arteries.

The *internal mammary glands* also very small, are placed in the intercostal spaces, by the side of the internal mammary arteries.

The *anterior mediastinal glands* occupy the loose cellular tissue of the anterior mediastinum, resting some on the diaphragm, but the greater number upon the large vessels at the root of the heart.

The *posterior mediastinal glands* are situated along the course of the

aorta and œsophagus in the posterior mediastinum, and communicate above with the deep cervical glands, on each side with the intercostal, and below with the abdominal glands.

The *deep lymphatic vessels of the thorax* are the intercostal, internal mammary, and diaphragmatic.

The *intercostal* lymphatic vessels follow the course of the arteries of the same name ; and reaching the vertebral column, curve downwards, to terminate in the thoracic duct.

The *internal mammary* lymphatics commence in the parietes of the abdomen, communicating with the epigastric lymphatics. They ascend by the side of the internal mammary vessels, being joined in their course by the anterior intercostals, and terminate on the right side in the tributaries of the ductus lymphaticus dexter ; and on the left side in the thoracic duct. The *diaphragmatic* lymphatics pursue the direction of the corresponding veins, and terminate, some *in front* in the internal mammary vessels, and some *behind*, in the posterior mediastinal lymphatics.

The *deep lymphatic glands of the abdomen* are the lumbar glands ; they are very numerous, and are seated around the common iliac vessels, the aorta and vena cava.

The deep lymphatic glands of the pelvis are the external iliac, internal iliac, and sacral.

The *external iliac* are placed around the external iliac vessels, being in continuation by one extremity with the femoral lymphatics, and by the other with the lumbar glands.

The *internal iliac* glands are situated in the course of the internal iliac vessels, and the *sacral* glands are supported by the concave surface of the sacrum.

The *deep lymphatic vessels* are continued upwards from the thigh, beneath Poupart's ligament, and along the external iliac vessels to the lumbar glands, receiving in their course the epigastric, circumflex ilii, and ilio-lumbar lymphatic vessels. Those from the parietes of the pelvis, and from the gluteal, ischiatic, and obturator vessels, follow the course of the internal iliac arteries, and unite with the lumbar lymphatics. And the lumbar lymphatic vessels, after receiving all the lymphatics from the lower extremities, pelvis, and loins, terminate by several large trunks in the receptaculum chyli.

LYMPHATICS OF THE VISCERA.

The *lymphatic vessels of the lungs* are distributed over every part of the surface, and through the texture of these organs, and converge to the numerous glands situated around the bifurcation of the trachea and roots of the lungs—the bronchial glands. Some of these glands, of small size, may be traced in connection with the bronchial tubes for some distance into the lungs. The efferent vessels from the bronchial

glands unite with the tracheal and œsophageal glands, and terminate principally in the thoracic duct at the root of the neck, and partly in the ductus lymphaticus dexter. The *bronchial glands*, in the adult, present a variable tint of brown, and in old age a deep black colour. In infancy they have none of this pigment, and are not to be distinguished from lymphatic glands in other situations.

The *lymphatic vessels of the heart* originate in the subserous cellular tissue of the surface, and in the deeper tissues of the organ, and follow the course of the vessels, principally, along the right border of the heart to the glands situated around the arch of the aorta and bronchial glands, whence they proceed to the thoracic duct.

The *pericardiac* and *thymic* lymphatic vessels proceed to join the anterior mediastinal and bronchial glands.

The *lymphatic vessels of the liver* are divisible into the deep and superficial. The former take their course through the portal canals, and through the right border of the lesser omentum, to the lymphatic glands, situated in the course of the hepatic artery and along the lesser curve of the stomach. The *superficial* lymphatics are situated in the cellular structure of the proper capsule, over the whole surface of the liver. Those of the convex surface are divided into two sets :— 1. Those which pass from before backwards ; 2. Those which advance from behind forwards. The former unite to form trunks, which enter between the folds of the lateral ligaments at the right and left extremities of the organ, and of the coronary ligament in the middle. Some of these pierce the diaphragm and join the posterior mediastinal glands, others converge to the lymphatic glands situated around the inferior cava. Those which pass from behind forwards consist of two groups, one ascends between the folds of the broad ligament, and perforates the diaphragm, to terminate in the anterior mediastinal glands ; the other curves around the anterior margin of the liver to its concave surface, and from thence to the glands in the right border of the lesser omentum. The lymphatic vessels of the concave surface are variously distributed, according to their position ; those from the right lobe terminate in the lumbar glands ; those from the gall-bladder, which are large and form a remarkable plexus, enter the glands in the right border of the lesser omentum, and those from the left lobe converge to the lymphatic glands, situated along the lesser curve of the stomach.

The *lymphatic glands of the spleen* are situated around its hilus, and those of the *pancreas* in the course of the splenic vein. The *lymphatic vessels* of these organs pass through their respective glands, and join the aortic glands, previously to terminating in the thoracic duct.

The *lymphatic glands of the stomach* are of small size, and situated along the lesser and greater curves of that organ. The *lymphatic vessels*, as in other viscera, are superficial and deep, the former originating in the subserous and the latter in the submucous tissue ;

they pass from the stomach in four different directions, some ascend to the glands, situated along the lesser curve,—others descend to those occupying the greater curve,—a third set passes outwards to the splenic glands, and a fourth to the glands situated near the pylorus and aortic glands.

The *lymphatic glands of the small intestine* are situated between the layers of the mesentery, in the meshes formed by the superior mesenteric artery, and thence named *mesenteric glands.* These glands are most numerous and largest, superiorly, near the duodenum ; and, inferiorly, near the termination of the ileum.

The *lymphatic vessels* of the small intestines are of two kinds ; those of the structure of the intestines, which ramify upon its surface previously to entering the mesenteric glands ; and those which commence in the villi, upon the surface of the mucous membrane, and are named lacteals.

The *lacteals,* according to the most recent and best researches— those of Dr. Henle of Berlin—commence in the centre of each villus as a blind tubulus, which opens into a fine network, situated in the submucous tissue. From this areolar network the lacteal vessels proceed to the mesenteric glands, and from thence to the thoracic duct, in which they terminate.

The *lymphatic glands of the large intestines* are situated along the attached margin of the intestine, in the meshes formed by the arteries previously to their distribution. The *lymphatic vessels* take their course in two different directions, those of the cæcum, ascending and transverse colon, after traversing their proper glands, proceed to the mesenteric, and those of the descending colon and rectum to the lumbar glands.

The *lymphatic vessels of the kidney* follow the direction of the blood-vessels to the lumbar ganglia situated around the aorta and inferior vena cava ; those of the supra-renal capsules, which are very large and numerous, terminate in the renal lymphatics.

The *lymphatic vessels of the viscera of the pelvis* terminate in the sacral and lumbar ganglia.

The *lymphatic vessels of the testicle* take the course of the spermatic cord where they are of large size, as shown in the beautiful injections made by Sir Astley Cooper ; they terminate in the lumbar ganglia.

THORACIC DUCT.

The thoracic duct commences in the abdomen, by a considerable and somewhat triangular dilatation, the *receptaculum chyli,* which is situated upon the front of the body of the second lumbar vertebra, behind and between the aorta and inferior vena cava, and close to the tendon of the right crus of the diaphragm. From the upper part of the receptaculum chyli the thoracic duct ascends through the aortic opening in the diaphragm, and along the front of the vertebral

z

column, lying between the tho-
racic aorta and vena azygos, to
the fourth dorsal vertebra. It
then inclines to the left side,
passes behind the arch of the
aorta, and ascends by the side
of the œsophagus and behind
the perpendicular portion of
the left subclavian artery to
the root of the neck opposite
the seventh cervical vertebra,
where it makes a sudden curve
forwards and downwards, and
terminates at the point of
junction of the left subclavian
with the left internal jugular
vein.

The thoracic duct is equal
in size to the diameter of a
goose-quill at its commence-
ment from the receptaculum
chyli, diminishes considerably
in diameter towards the mid-
dle of the posterior mediasti-
num, and again becomes dilated
near its termination. At about
the middle of its course it
frequently divides into two
branches of equal size, which
reunite after a short course ;
and sometimes it gives off se-
veral branches, which assume
a plexiform arrangement in
this situation. Occasionally
the thoracic duct bifurcates at
the upper part of the thorax
into two branches, one of
which opens into the point of
junction between the right
subclavian and jugular veins,

Fig. 120.*
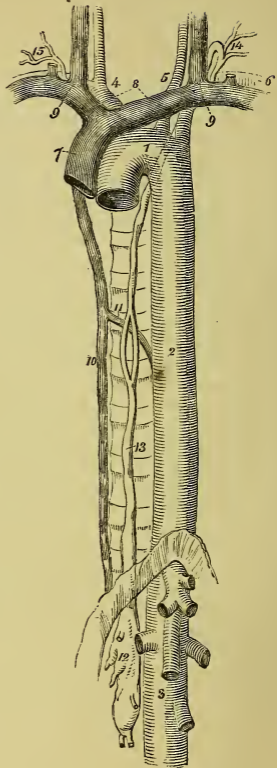

* The course and termination of the thoracic duct. 1. The
arch of the aorta. 2. The thoracic aorta. 3. The abdominal aorta ;
showing its principal branches divided near their origin. 4. The
arteria innominata, dividing into the right carotid and right sub-
clavian arteries. 5. The left carotid. 6. The left subclavian. 7. The

while the other proceeds to the normal termination of the duct on the left side. In rare instances the duct has been found to terminate in the vena azygos, which is its normal destination in some Mammalia.

The thoracic duct presents fewer valves in its course than lymphatic vessels generally ; at its termination it is provided with a pair of semilunar valves which prevent the admission of venous blood into its cylinder.

Branches. — The thoracic duct receives at its commencement four or five large lymphatic trunks which unite to form the receptaculum chyli ; it next receives the trunks of the lacteal vessels. Within the thorax it is joined by a large lymphatic trunk from the liver, and in its course through the posterior mediastinum, receives the lymphatic vessels both from the viscera and from the parietes of the thorax. At its curve forwards in the neck it is joined by the lymphatic trunks from the left side of the head and neck, left upper extremity, and from the upper part of the thorax, and thoracic viscera.

The *ductus lymphaticus dexter* is a short trunk which receives the lymphatic vessels from the right side of the head and neck, right upper extremity and right side of the thorax, and terminates at the junction of the right subclavian with the right internal jugular vein, at the point where these veins unite to form the right vena innominata. It is provided at its termination with a pair of semilunar valves, which prevent the entrance of blood from the veins.

---

superior cava, formed by the union of 8, the two venæ innominatæ ; and these by the junction 9, of the internal jugular and subclavian vein at each side. 10. The greater vena azygos. 11. The termination of the lesser in the greater vena azygos. 12. The receptaculum chyli ; several lymphatic trunks are seen opening into it. 13. The thoracic duct, dividing opposite the middle of the dorsal vertebræ into two branches which soon reunite ; the course of the duct behind the arch of the aorta and left subclavian artery is shown by a dotted line. 14. The duct making its turn at the root of the neck and receiving several lymphatic trunks previously to terminating in the posterior aspect of the junction of the internal jugular and subclavian vein. 15. The termination of the trunk of the ductus lymphaticus dexter.

CHAPTER VIII.

ON THE NERVOUS SYSTEM.

THE nervous system consists of a central organ, the cerebro-spinal centre or axis, and of numerous rounded and flattened white cords,— the nerves, which are connected by one extremity with the cerebro-spinal centre, and by the other are distributed to all the textures of the body. The sympathetic system is an exception to this description; for in place of one it has many small centres which are called ganglia, and which communicate very freely with the cerebro-spinal axis, and with its nerves.

The cerebro-spinal axis consists of two portions, the brain, an organ of large size, situated within the skull, and the spinal cord, a lengthened portion of the nervous centre continuous with the brain, and occupying the canal of the vertebral column.

The most superficial examination of the brain and spinal cord shows them to be composed of fibres, which in some situations are ranged side by side or collected into bundles, and in other situations are interlaced at various angles by cross fibres. The fibres are connected and held together by a delicate cellular web, which forms the bond of support to the entire organ. It is also observed that the cerebro-spinal axis presents two substances differing from each other in density and colour ; a grey or cineritious or cortical substance, and a white or medullary substance. The *grey substance* forms a thin lamella over the entire surface of the convolutions of the cerebrum, and the laminæ of the cerebellum : hence it has been named cortical ; but it is likewise situated in the centre of the spinal cord its entire length, and may be thence traced through the medulla oblongata, crura cerebri, thalami optici, and corpora striata ; it enters also into the composition of the locus perforatus, tuber cinereum, commissura mollis, pineal gland, and corpus rhomboideum.

The fibres of the cerebro-spinal axis are arranged into two classes, *diverging* and *converging*. The diverging fibres proceed from the medulla oblongata, and diverge to every part of the surface of the brain ; while the converging commence upon the surface, and proceed inwards towards the centre so as to connect the diverging fibres of opposite sides. In certain parts of their course the diverging fibres are separated by the grey substance, and increase in number so as to form a body of considerable size, which is called a ganglion. The position

and mutual relations of these fibres and ganglia may be best explained by reference to the mode of developement of the cerebro-spinal axis in animals and in man.

The centre of the nervous system in the lowest animals possessed of a lengthened axis, presents itself in the form of a double cord. A step higher in the animal scale, and knots or *ganglia* are developed upon one extremity of this cord ; such is the most rudimentary condition of the brain in the lowest forms of vertebrata. In the lowest fishes the anterior extremity of the double cord displays a succession of five pairs of ganglia. The higher fishes and amphibia appear to have a different disposition of these primitive ganglia. The first two have become fused into a single ganglion, and then follow only three pairs of symmetrical ganglia. But if the larger pair be unfolded after being hardened in alcohol, it will then be seen that the whole number of ganglia exists, but that four have become concealed by a thin covering that has spread across them. This condition of the brain carries us upwards in the animal scale even to Mammalia ; *e. g.*, in the dog or cat we find, first a single ganglion, the cerebellum, then three pairs following each other in succession ; and if we unfold the middle pair, we shall be at once convinced that it is indeed composed of two pairs of primitive ganglia concealed by an additional developement. Again it will be observed, that the primitive ganglia of opposite sides, at first separate and disjoined, become connected by means of transverse fibres of communication (*commissures, commissura, a joining*). The office of these commissures is the association in function of the two symmetrical portions. Hence we arrive at the general and important conclusion, that the brain among the lower animals consists of *primitive cords, primitive ganglia* upon those cords, and *commissures* which connect the substances of the adjoining ganglia, and associate their actions.

In the developement of the cerebro-spinal axis in man, the earliest indication of the spinal cord is presented under the form of a pair of minute longitudinal filaments placed side by side. Upon these, towards the anterior extremity, five pairs of minute swellings are observed, not disposed in a straight line as in fishes, but curved upon each other so as to correspond with the direction of the future cranium. The posterior pair soon becomes cemented upon the middle line, forming a single ganglion ; the second pair also unite with each other ; the third and fourth pairs, at first distinct, are speedily veiled by a lateral developement, which arches backwards and conceals them ; the anterior pairs, at first very small, decrease in size and become almost lost in the increased developement of the preceding pairs.

We see here a chain of resemblances corresponding with the progressive developement observed in the lower animals ; the human brain is passing through the phases of improving developement, which distinguishes the lowes from the lower creatures : and we are naturally led to the same conclusion with regard to the architecture of the

human brain, that we were led to establish as the principle of devel-opement in the inferior creatures—that it is composed of *primitive cords*, *primitive ganglia* upon those cords, *commissures* to connect those ganglia, and *developements* from those ganglia.

In the adult, the *primitive longitudinal cords* have become cemented together, to form the *spinal cord*. But, at the upper extremity, they separate from each other under the name of crura cerebri. The *first pair of ganglia* developed from the primitive cords, have grown into the *cerebellum* ; the *second pair* (the optic lobes of animals) have become the *corpora quadrigemina* of man. The *third pair*, the *optic thalami*, and the *fourth*, the *corpora striata*, are the *basis of the hemi-spheres*, which, the merest lamina in the fish, has become the largest portion of the brain in man. And the *fifth pair* (olfactory lobes), so large in the lowest forms, has dwindled into the *olfactory bulbs* of man.

The white substance of the brain and spinal cord when examined with the microscope, is found to consist of fibres varying in diameter, according to Krause, from the $\frac{1}{370}$ to the $\frac{1}{184}$ of a line. These fibres are composed of a thin and transparent neurilema, enclosing a soft homogeneous nervous substance, and they possess a remarkable tendency, when compressed, to assume a varicose appearance. The nervous fibres of the olfactory, optic, and auditory nerves have the same disposition to become varicose on pressure. The neurilema of the primitive fibre, according to Fontana, consists of two layers, of which the internal is thin and transparent, and the external cellular and less transparent.

The grey substance of the brain, according to Valentin, is composed of globules of considerable size, having a central nucleus, near the margin of which is another smaller nucleus, and frequently upon the surface of the globule, patches of pigment. Numerous minute fibres have been observed by Remak to proceed from the surface of these globules, and are supposed to maintain a communication with surround-ing globules. The various shades of grey observed in different parts of the brain, depend upon the greater or smaller number of globules existing in those parts. Two kinds of grey substance are described by Rolando as existing in the spinal cord ; the one is the ordinary grey matter of the cord, and the other forms part of the posterior cornua. The former resembles the grey matter of the brain, consisting of globules, while the latter is composed of small bodies resembling the blood corpuscules of the frog.

The nerves are divisible into two great classes,—those which pro-ceed directly from the cerebro-spinal axis, the cranial and spinal nerves, and constitute the system of animal life; and those which originate from a system of nervous centres, independent of the cerebro-spinal axis, but closely associated with that centre by numerous com-munications, the sympathetic system, or system of organic life.

The division of nerves into cranial and spinal is purely arbitrary,

and depends upon the circumstance of the former passing through the foramina of the cranium, and the latter through those of the vertebral column. With respect to origin,—all the cranial nerves, with the exception of the first, — olfactory, proceed from the spinal cord, or from its immediate continuation into the brain. The spinal nerves arise by two roots ; *anterior*, which proceeds from the anterior segment of the spinal cord, and possesses a motor function ; and *posterior*, which is connected with the posterior segment, and bestows the faculty of sensation. The motor nerves of the cranium are shown by dissection to be continuous with the motor portion of the cord, and form one system with the motor roots of the spinal cord ; while the nerves of sensation, always excepting the olfactory, are in like manner traced to the posterior segment of the cord, and form part of the system of sensation. To these two systems a third has been added by Sir Charles Bell,—the respiratory system,—which consists of nerves associated in the function of respiration, and arising from the side of the upper part of the spinal cord in one continuous line, which was thence named, by that distinguished physiologist, the respiratory tract. The microscope has succeeded in making no structural distinction between the anterior and posterior roots of the spinal nerves ; but the latter are remarkable from possessing a ganglion near to their attachment with the cord. This ganglion is observed upon the posterior roots of all the spinal nerves, and also upon the corresponding root of the fifth cranial nerve, which is thence considered a spinal cranial nerve. Upon others of the cranial nerves a ganglion is found, which associates them in their function with the nerves of sensation, and establishes an analogy with the spinal nerves.

The recent researches of Mr. Grainger have made an important addition to our knowledge of the mode of connection of the nerves with the spinal cord ; he has shown that both roots of the spinal nerves, as well as most of the cerebral, divide into two sets of filaments upon entering the cord, one set being connected to the grey substance, while the other is continuous with the white or fibrous part of the cord. The former he considers to be the agents of the excito-motory system of Dr. Marshall Hall ; and the latter, the communication with the brain and the medium for the transmission of sensation and volition. He has not been able to trace the fibres which enter the grey substance to their termination ; but he thinks it probable that the ultimate filaments of the posterior root join those of the anterior root ; or in the words of Dr. M. Hall's system, that the incident fibres (sensitive) are continuous with the reflex (motor).

The connection of a nerve with the cerebro-spinal axis is called, for convenience of description, its *origin :* this term must not, however, be received literally ; for each nerve is developed in the precise situation which it occupies in the body, and with the same relations that it possesses in after life. Indeed, we not unfrequently meet with instances in anencephalous fœtuses where the nerves are beautifully

and completely formed, while the brain and spinal cord are wholly wanting. The word origin must, therefore, be considered as a relict of the darkness of preceding ages, when the cerebro-spinal axis was looked upon as the tree from which the nerves pushed forth as branches. In their *distribution* the spinal nerves for the most part follow the course of the arteries, particularly in the limbs, where they lie almost constantly to the outer side and superficially to the vessels, as if for the purpose of receiving the first intimation of danger and communicating it to the muscles, that they may instantly remove the arteries from impending injury.

The microscopic examination of a cerebro-spinal nerve shows it to be composed of minute fibres, resembling those of the brain, and consisting of a neurilema enclosing a soft homogeneous nervous substance. The chief difference between the fibres of the nerves and the cerebral fibres is a somewhat greater opacity and more granular appearance of the contents of the minute cylinders of the former ; a greater thickness of their neurilema, and an indisposition to the formation of varicose enlargements upon compression. The neurilema presents the same two layers which exist in the cerebral fibres. The *primitive fibres*, or *filaments*, are assembled into small bundles and enclosed in a distinct sheath, constituting a *funiculus ;* the funiculi are collected into larger bundles or *fasciculi*, and a single or a number of fasciculi connected by cellular tissue, and invested by a membranous sheath, constitute a nerve. The funiculi, when freshly exposed, present a peculiar zigzag line across their cylinder, which is most probably produced by the arrangement of the primitive fibres, or possibly, by some condition of the neurilema. This appearance is destroyed by making extension upon the nerve.

Communications between nerves take place either by means of the funiculi composing a single nerve, or of the fasciculi in a nervous plexus. In these communications there is no fusion of nervous substance, the cord formed by any two funiculi is constantly enlarged, and corresponds accurately with their combined bulk. Microscopic examination substantiates this observation, and shows that the primitive fibre passes unchanged from one funiculus to the other, so that the primitive fibre is single and uninterrupted from its connection with the cerebro-spinal axis to its terminal distribution. A nervous plexus consists in a communication between the fasciculi and funiculi composing the nerves, which are associated in their supply of a limb or of a certain region of the body. During this communication there is an interchange of funiculi, and with the funiculi an interchange of fibres.

The *sympathetic system* consists of numerous ganglia, of communicating branches passing between the ganglia, of others passing between the ganglia and the cerebro-spinal axis, and of branches of distribution which are remarkable for their frequent and plexiform communications. The sympathetic nerves also differ from other nerves

in their colour, which is of a greyish pearly tint. Examined with the microscope the sympathetic nerves are seen to be composed of an admixture of grey and white fibres ; the white fibres belong to the cerebro-spinal system ; the grey are much smaller than the white, less transparent, and the neurilema is less easily distinguishable from its contents : some of the nerves are composed of grey fibres only, without any admixture of white. The sympathetic ganglia contain the globules observed in the grey substance of the brain ; they are firmer in structure and enclosed in a strong investing capsule. The fasciculi of fibres entering the ganglion become divided and form a plexus around the globules ; they then converge to constitute another fasciculus, by which they quit the ganglion.

The nervous system may be divided for convenience of description into 1. The brain. 2. The spinal cord. 3. The cranial nerves. 4. The spinal nerves. 5. The sympathetic system.

THE BRAIN.

The brain is a collective term which signifies those parts of the nervous system exclusive of the nerves themselves which are contained within the cranium ; they are the cerebrum, cerebellum, and medulla oblongata. These are invested and protected by the membranes of the brain, and the whole together constitute the encephalon (ἐν, κεφαλὴ, within the head).

MEMBRANES OF THE ENCEPHALON.

Dissection. — To examine the encephalon with its membranes, the upper part of the skull must be removed by sawing through the external table, and breaking the internal table with the chisel and hammer. After the calvarium has been loosened all round, it will require a considerable degree of force to tear the bone away from the dura mater. This adhesion is particularly firm at the sutures, where the dura mater is continuous with a membranous layer interposed between the edges of the bones ; in other situations, the connection results from numerous vessels which permeate the inner table of the skull. The adhesion subsisting between the dura mater and bone is greater in the young subject than in the adult.

Upon being torn away, the internal table will present the deeply grooved and ramified channels, corresponding with the branches of the arteria meningea media. Along the middle line will be seen a groove corresponding with the superior longitudinal sinus, and on either side may be frequently observed some depressed fossæ, corresponding with the Pacchionian bodies.

The membranes of the encephalon are the *dura mater, arachnoid membrane,* and *pia mater.*

The *dura mater* * is the firm, bluish, fibrous membrane, which is exposed on the removal of the calvarium. It lines the interior of the skull and spinal column, and sends processes inwards for the support and protection of the different parts of the brain. It also sends processes externally, which form sheaths for the nerves as they quit the skull and spinal column. Its external surface is rough and fibrous, and corresponds with the internal table of the skull. The internal surface is smooth, and lined by the thin varnish-like lamella of the arachnoid membrane. The latter is a serous membrane. Hence the dura mater becomes a *fibro-serous* membrane, being composed of its own proper fibrous structure, and the serous layer derived from the arachnoid. There are two other instances of fibro-serous membrane in the body, formed in the same way — the pericardium and tunica albuginea of the testicle.

On either side of the dura mater, the branches of the middle meningeal artery may be seen ramifying ; and in the middle line is a depressed groove, formed by the subsidence of the upper wall of the superior longitudinal sinus. If the sinus be opened along its course, it will be found to be a triangular channel, crossed at its lower angle by numerous white bands, called chordæ Willisii† ; granular bodies are also occasionally seen in its interior ; these are glandulæ Pacchioni.

The *glandulæ Pacchioni*‡ are small, round, whitish granulations, collected in clusters of variable size. They are found in three situations. 1. On the inner surface of the dura mater near the superior longitudinal sinus ; when large size they produce absorption of the dura mater, and considerable indentations on the inner wall of the skull. 2. In the superior longitudinal sinus. 3. On the arachnoid membrane investing the pia mater near to the margin of the hemispheres.

If the student cut through one side of the dura mater, and turn it upwards towards the middle line, he will observe the smooth internal surface of the dura mater. He will perceive also the large cerebral veins filled with dark blood, passing from behind forwards to open into the superior longitudinal sinus, and the firm connections by means of

---

* So named from a supposition that it was the source of all the fibrous membranes of the body.

† Willis lived in the seventeenth century ; he was a great defender of the opinions of Harvey.

‡ These bodies have no analogy whatsoever with glands. Their nature and use are but imperfectly known. They are not found in infancy. They are described as conglobate glands by Pacchioni, in an epistolary dissertation, " De Glandulis conglobatis Duræ Meningis indeque ortis Lymphaticis ad Piam Matrem productis," published in Rome, in 1705.

these veins and the Pacchionian bodies between the opposed surfaces of the arachnoid membrane.

If he separate these with his scalpel, he will see a vertical layer of dura mater descending between the hemispheres, and if he draw one side of the brain a little outwards, he will distinctly perceive its extent ; this is the falx cerebri.

The processes of dura mater which are sent inwards towards the interior of the skull, are the *falx cerebri, tentorium cerebelli,* and *falx cerebelli.*

The *falx cerebri* (falx, a sickle), so named from its sickle-like appearance, narrow in front, broad behind, and forming a sharp curved edge below, is attached in front to the crista galli process of the ethmoid bone, and behind to the tentorium cerebelli.

The *tentorium cerebelli* (tentorium, a tent) is a roof of dura mater, thrown across the cerebellum and attached at each side to the margin of the petrous portion of the temporal bone, behind to the transverse ridge of the occipital bone, which lodges the lateral sinuses, and to the clinoid processes in front. It supports the posterior lobes of the cerebrum and prevents their pressure * on the cerebellum, leaving only a small opening anteriorly, for the transmission of the crura cerebri.

The *falx cerebelli* is a small process attached to the vertical ridge of the occipital bone beneath the lateral sinus, and to the tentorium. It is received into the indentation between the two lateral lobes of the cerebellum.

The layers of the dura mater separate in several situations, so as to form irregular channels which receive the venous blood. These are the *sinuses* of the dura mater ; they are described at page 312, in the Chapter upon the Veins.

The student cannot see the tentorium and falx cerebelli until the brain is removed ; but he should consider the attachments of the tentorium upon the dried skull, for he will have to divide it in the removal of the brain. He should now proceed to that operation, for which purpose the dura mater is to be incised all round, on a level with the section through the skull, and the scissors are to be carried deeply between the hemispheres of the brain in front, to cut through the anterior part of the falx ; then draw the dura mater backwards, and leave it hanging by its attachment to the tentorium. Raise the anterior lobes of the brain carefully with the hand, and lift the olfactory bulbs from the cribriform fossæ with the handle of the scalpel. Then cut across the two optic nerves and internal carotid arteries. Next divide the infundibulum and third nerve, and carry the knife along the margin of the petrous bone at each side, so as to divide the

---

* In leaping animals, as the feline and canine genera, the tentorium forms a bony tent.

tentorium near its attachment. Cut across the fourth, fifth, sixth, seventh, and eighth nerves in succession with a sharp knife, and pass the scalpel as far down as possible into the vertebral canal, to sever the spinal cord, cutting first to one side and then to the other, in order to divide the vertebral arteries and first cervical nerves. Then let him press the cerebellum gently forwards with the fingers of the right hand, the hemispheres being supported with the left, and the brain will roll into his hand.

The *arteries* of the dura mater are the—

Anterior meningeal from the internal carotid.

Middle meningeal $\Big\}$ From the internal maxillary.
Meningeal parva

Inferior meningeal from the ascending pharyngeal and occipital arteries.

Posterior meningeal from the vertebral.

The *nerves* are derived from the nervi molles and vertebral plexus of the sympathetic, from the Casserian ganglion, the ophthalmic nerve, and sometimes from the fourth. The branches from the two last are given off while the nerves are situated by the side of the sella turcica ; they are recurrent and pass backwards between the layers of the tentorium, to the lining membrane of the lateral sinus.

Arachnoid membrane.

The *arachnoid* (ἀράχνη, εἶδος, like a spider's web), so named from its extreme tenuity, is the serous membrane of the cerebro-spinal centre, and, like other serous membranes, a shut sac. It envelopes the brain and spinal cord, and is reflected upon the inner surface of the dura mater, giving to that membrane its serous investment.

The arachnoid is thin and transparent on the upper surface of the brain, and may be demonstrated by inserting a blowpipe, and injecting beneath it a stream of air. In other situations, as at the base of the brain and between the cerebellum and medulla oblongata, it is semitransparent and dense in structure, and is rendered very evident by passing across from one convexity to another. In inflammation of the meninges, this membrane is often thickened and opaque.

The arachnoid is attached to the surface of the pia mater by a loose cellular tissue, the sub-arachnoidean. This tissue is filamentous at the base of the brain, between the hemispheres, and around the spinal cord, where the arachnoid is disposed very loosely.

The *sub-arachnoidean cellular tissue* is the seat of an abundant serous secretion, the *sub-arachnoidean fluid*, which fills all the vacuities existing between the arachnoid and pia mater, and distends the arachnoid of the spinal cord so completely, as to enable it to occupy the whole of the space included in the sheath of dura mater.

The arachnoid also secretes a serous fluid from its inner surface, which is small in quantity compared with the sub-arachnoidean liquid.

It does not enter into the ventricles of the brain, as imagined by Bichât, but is reflected inwards upon the venæ Galeni for a short distance only, and returns upon those vessels to the dura mater of the tentorium. It surrounds the nerves as they originate from the brain, and forms a sheath around them to their point of exit from the skull. It is then reflected back upon the inner surface of the dura mater.

There are no vessels apparent in the arachnoid, and no nerves have been traced into it.

Pia Mater.

The *pia mater* is a vascular membrane composed of innumerable vessels held together by a thin cellular layer. It invests the whole surface of the brain, dipping into its convolutions, and forming a fold in its interior called *velum interpositum*. It also forms folds in other situations, as in the fourth ventricle, and in the longitudinal grooves of the spinal cord.

This membrane differs very strikingly in its structure in different parts of the cerebro-spinal axis. Thus, on the surface of the cerebrum, in contact with the soft grey matter of the brain, it is excessively vascular, forming remarkable loops of anastomoses between the convolutions, and distributing multitudes of minute straight vessels to the grey substance. In the substantia perforata, again, and locus perforatus, it gives off tufts of small arteries, which pierce the white matter to reach the grey substance in the interior. But, upon the crura cerebri, pons Varolii, and spinal cord, its vascular character seems almost lost. It has become a *dense fibrous membrane*, difficult to tear off, and forming the proper sheath of the spinal cord.

The pia mater is the nutrient membrane of the brain, and derives its blood from the internal carotid and vertebral arteries.

Its *nerves* are the minute filaments of the sympathetic, which accompany the branches of the arteries.

CEREBRUM.

The *cerebrum* is divided into two hemispheres by the great longitudinal fissure, which lodges the falx cerebri, and marks the original development of the brain by two symmetrical halves.

Each hemisphere, upon its under surface, admits of a division into three lobes, anterior, middle, and posterior. The *anterior lobe* rests upon the roof of the orbit, and is separated from the middle by the fissure of Sylvius.* The *middle lobe* is received into the middle

---

* James Dubois, a celebrated professor of anatomy in Paris, where he succeeded Vidius in 1550, although known much earlier by his works and writings, but particularly by his violence in the defence of Galen. His name was Latinised to Jacobus Sylvius.

fossa, in the base of the skull, and is separated from the posterior by a slight impression produced by the ridge of the petrous bone. The *posterior lobe* is supported by the tentorium.

If the upper part of one hemisphere be removed with a scalpel, a centre of white substance will be observed, surrounded by a narrow border of grey, which follows the depressions of the convolutions, and presents a zigzag outline. This appearance is called *centrum ovale minus*. The divided surface will be seen to be studded with numerous small red points (*puncta vasculosa*) which are produced by the escape of blood from the divided ends of minute arteries and veins.

Now separate carefully the two hemispheres of the cerebrum, and a broad band of white substance will be seen to connect them. Remove the upper part of each hemisphere, with a knife, to a level with this white layer. The appearance resulting from this section is the centrum ovale majus.

The *centrum ovale majus* is the large centre of white substance presented to view on the removal of the upper part of both hemispheres ; it is surrounded by the thin stratum of grey substance, which follows in a zigzag line all the convolutions and the fissures between them. In the middle of the centrum ovale majus is the broad band which connects the two hemispheres to each other, the corpus callosum.

The *corpus callosum* (*callosus*, hard) is a dense layer of transverse fibres connecting the two hemispheres and constituting their *great commissure*. It is situated nearer to the anterior than the posterior part of the brain, and terminates anteriorly in a rounded border which may be traced downwards to the base of the brain, in front of the commissure of the optic nerves. Posteriorly it forms a thick rounded fold which is continuous with the fornix.

Beneath the posterior rounded border of the corpus callosum, is the *transverse fissure* of the cerebrum, which extends between the hemispheres and crura cerebri from the fissure of Sylvius on one side, to that on the opposite side of the brain. It is through this fissure that the pia mater communicates with the velum interpositum. And it was here that Bichât conceived the arachnoid to enter the ventricles ; hence it is also named the *fissure of Bichât*.

Along the middle line of the corpus callosum, is the *raphé*, a linear depression between two slightly elevated longitudinal bands ; and, on either side of the *raphé*, may be seen the *lineæ transversæ*, which mark the direction of the fibres of which the corpus callosum is composed.

If an incision be made through the corpus callosum on either side of the *raphé*, two irregular cavities will be opened, which extend from one extremity of the hemispheres to the other : these are the *lateral ventricles*. To expose them completely the upper boundary should be removed with the scissors.

Each *lateral ventricle* is divided into a *central cavity*, and three smaller cavities called *cornua.* The *anterior cornu* curves forwards

Fig. 121.*
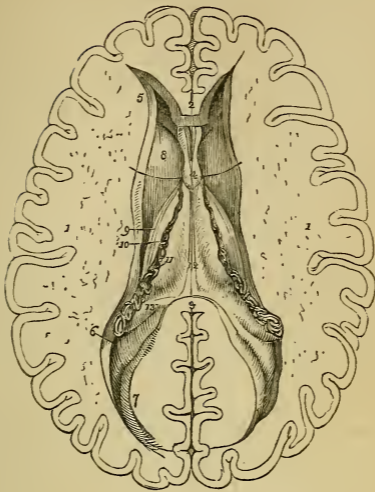

* The lateral ventricles of the cerebrum. 1, 1. The two hemi-spheres cut down to a level with the corpus callosum so as to consti-tute the centrum ovale majus. The surface is seen to be studded with the small vascular points — puncta vasculosa — and surrounded by a narrow margin which represents the grey substance. 2. A small por-tion of the anterior extremity of the corpus callosum. 3. Its posterior boundary; the intermediate portion forming the roof of the lateral ven-tricles has been removed so as to completely expose those cavities. 4. A part of the septum lucidum, showing an interspace between its layers—the fifth ventricle. 5. The anterior cornu of one side. 6. The commencement of the middle cornu. 7. The posterior cornu. 8. The corpus striatum of one ventricle. 9. The tenia semicircularis covered by the vena corporis striati and tenia Tarini. 10. A small part of the thalamus opticus. 11. The choroid plexus. This plexus communicates with that of the opposite ventricle through the foramen of Munro; a bristle is passed through this opening, and its extremities are seen resting on the corpus striatum at each side. 12. The fornix. 13. The commencement of the hippocampus major descending into the middle cornu. 14. The hippocampus minor.

and outwards in the anterior lobe ; the *middle cornu* descends into the middle lobe ; and the *posterior cornu* passes backwards in the posterior lobe, converging towards its fellow of the opposite side.   The central cavity is triangular in its form, being bounded above (*roof*) by the corpus callosum ; internally by the septum lucidum, which separates it from the opposite ventricle ; and below (*floor*) by the following parts, taken in their order of position from before backwards :—

> Corpus striatum,
> Tenia semicircularis,
> Thalamus opticus,
> Choroid plexus,
> Corpus fimbriatum,
> Fornix.

The *corpus striatum* is named from the striated lines of white and grey matter which are seen upon cutting into its substance.   It is grey on the exterior, and of a pyriform shape.   The broad end, directed forwards, rests against the corpus striatum of the opposite side ; the small end, backwards, is separated from its fellow by the interposition of the thalami optici.   The corpora striata are the superior ganglia of the cerebrum.

The *tenia semicircularis* (tenia, a fillet) is a narrow band of medullary substance, extending along the posterior border of the corpus striatum, and serving as a bond of connection between that body and the thalamus opticus.   The tenia is partly concealed by a large vein (*vena corporis striata*), formed by small vessels from the corpus striatum and thalamus opticus, and terminating in the venæ Galeni. The vein is overlaid by a yellowish band, a thickening of the lining membrane of the ventricle.   This was first noticed and described by Tarinus, under the name of the *horny band*.   We may, therefore, term it *tenia Tarini*.*

The *thalamus opticus* (thalamus, a bed) is an oblong body, having a thin coating of white substance on its surface ; it has received its name from being the origin of the optic nerve.   It is the inferior ganglion of the cerebrum.   The border only of the thalamus is seen in the floor of the lateral ventricle.   We must, therefore, defer its further description until we can examine it in its entire extent.

The *choroid plexus* (χόριον, εἶδος, resembling the chorion) is a vascular fringe extending obliquely across the floor of the lateral ventricle, and sinking into the middle cornu.   Anteriorly it is small and tapering, and communicates with the choroid plexus of the opposite ventricle, through a large oval opening, the *foramen of Munro*.   This foramen may be distinctly seen by pulling slightly on the plexus, and

---

* Peter Tarin, a French anatomist: his work, entitled "Adversaria Anatomica," was published in 1750.

pressing aside the septum lucidum with the handle of the knife. It is situated between the under surface of the fornix, and the anterior extremities of the thalami optici, and forms a transverse communication between the lateral ventricles, and below with the third ventricle.

The choroid plexus is variable in its appearance, and sometimes presents groups and clusters of small serous cysts, which have been mistaken for hydatids.

The *corpus fimbriatum* is a narrow white band, which is situated immediately behind the choroid plexus, and extends with it into the descending cornu of the lateral ventricle. It is the lateral thin edge of the fornix.

The *fornix* is a white layer of medullary substance, of which a portion only is seen in this view of the ventricle.

The *anterior cornu* is triangular in its form, sweeping outwards, and terminating by a point in the anterior lobe of the brain, at a short distance only from its surface.

The *posterior cornu* or *digital cavity* curves inwards, as it extends into the posterior lobe of the brain, and likewise terminates near to the surface. An elevation corresponding with a deep sulcus between two convolutions projects into the floor of this cornu, and is called *hippocampus minor.*

The *middle* or *descending cornu*, in descending into the middle lobe of the brain, forms a very considerable curve, and alters its direction several times as it proceeds. Hence it is described as passing backwards and outwards and downwards, and then turning forwards and inwards. This complex expression of a very simple curve has given birth to a symbol formed by the primary letters of these various terms; and by means of this the student recollects with ease the course of the cornu, BODFI. It is the largest of the three cornua.

The middle cornu should now be laid open, by inserting the little finger into its cavity, and making it serve as a director for the scalpel in cutting away the side of the hemisphere, so as to expose it completely.

Its *superior boundary* is formed by the under surface of the thalamus opticus, upon which are the two projections called corpus geniculatum internum and externum, and the *inferior wall* by the various parts which are often spoken of as the contents of the middle cornu: these are the—

> Hippocampus major,
> Pes hippocampi,
> Pes accessorius,
> Corpus fimbriatum,
> Choroid plexus,
> Fascia dentata,
> Transverse fissure.

The *hippocampus major* or *cornu Ammonis*, so called from its resemblance to a ram's horn, the famous crest of Jupiter Ammon, is a considerable projection from the inferior wall, and extends the whole length of the middle cornu. Its extremity is likened to the clubfoot of some animal, from its presenting a number of knuckle-like elevations upon the surface: hence it is named *pes. hippocampi*. The hippocampus major is the termination of the lateral edge of the hemisphere, which in this situation is very much attenuated and rolled upon itself. If it be cut across, the section will be seen to resemble the extremity of a convoluted scroll, consisting of alternate layers of white and grey substance. The hippocampus major is continuous superiorly with the fornix and corpus callosum.

The *pes accessorius* is a swelling somewhat resembling the hippocampus major, but smaller in size: it is situated on the outer wall of the cornu, and is frequently absent.

The *corpus fimbriatum* is the narrow white band which is prolonged from the central cavity of the ventricle, and is attached along the inner border of the hippocampus major to its termination.

Fascia dentata.—If the corpus fimbriatum be carefully raised, a narrow serrated band of grey substance will be seen beneath it: this is the fascia dentata.

Beneath the corpus fimbriatum will be likewise seen the *transverse fissure* of the brain, which has been before described as extending from the fissure of Sylvius on one side, across to the same fissure on the opposite side of the brain. It is through this fissure that the pia mater communicates with the *choroid plexus*, and the latter obtains its supply of blood. The fissure is bounded on one side by the corpus fimbriatum, and on the other by the under surface of the thalamus opticus.

The internal boundary of the lateral ventricle is the *septum lucidum*. This septum is thin and semi-transparent, and consists of two laminæ of cerebral substance attached above to the under surface of the corpus callosum at its anterior part, and below to the fornix. Between the two layers is a narrow space, the *fifth ventricle*, which is lined by a proper membrane. The *fifth ventricle* may be shown, by snipping through the septum lucidum transversely with the scissors.

The corpus callosum should now be cut across towards its anterior extremity, and the two ends carefully dissected away. The anterior portion will be retained only by the septum lucidum, but the posterior will be found incorporated with the white layer beneath, which is the fornix.

The *fornix* (arch) is a triangular lamina of white substance, broad behind, and extending into each lateral ventricle, and narrow in front, where it terminates in two crura, which arch downwards to the base of the brain. The two crura descend through the foramen commune anterius of the third ventricle, and terminate in the *corpora albicantia*. Opening transversely beneath these two crura, just as they are about

Fig. 122.*

---
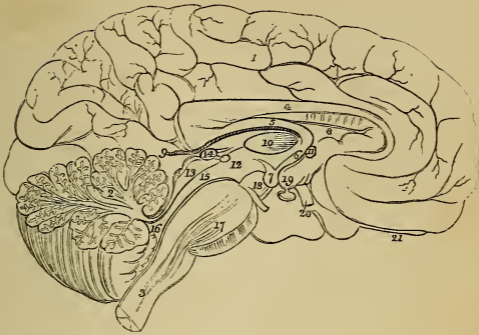

* The mesial surface of a longitudinal section of the brain. The incision has been carried along the middle line; between the two hemispheres of the cerebrum, and through the middle of the cerebellum and medulla oblongata. 1. The inner surface of the left hemisphere. 2. The divided surface of the cerebellum, showing the arbor vitæ. 3. The medulla oblongata. 4. The corpus callosum; rounded before to terminate in the base of the brain; and behind, to become continuous with, 5. the fornix. 6. One of the crura of the fornix descending to, 7. one of the corpora albicantia. 8. The septum lucidum. 9. The velum interpositum, communicating with the pia mater of the convolutions through the fissure of Bichât. 10. Section of the middle commissure situated in the third ventricle. 11. Section of the anterior commissure. 12. Section of the posterior commissure. The interspace between 10 and 11 is the foramen commune anterius, in which the crus of the fornix (6) is situated. The interspace between 10 and 12 is the foramen commune posterius. 13. The corpora quadrigemina, upon which is seen resting the pineal gland, 14. 15. The iter a tertio ad quartum ventriculum. 16. The fourth ventricle. 17. The pons Varolii, through which are seen passing the diverging fibres of the corpora pyramidalia. 18. The crus cerebri of the left side, with the third nerve arising from it. 19. The tuber cinereum, from which projects the infundibulum, having the pituitary gland appended to its extremity. 20. One of the optic nerves. 21. The left olfactory nerve terminating anteriorly in a rounded bulb.

to arch downwards, is the *foramen of Munro*, through which the two lateral ventricles communicate, and the choroid plexuses are connected anteriorly.

The lateral thin edges of the fornix are continuous posteriorly with the concave border of the hippocampus major at each side, and form the narrow white band called *corpus fimbriatum*. In the middle line the fornix is continuous with the corpus callosum, and at each side with the hippocampus major and minor. Upon the under surface of the fornix towards its posterior part, some transverse lines are seen passing between the diverging lateral fasciculi : this appearance is termed the *lyra*, from a fancied resemblance to the strings of a harp.

The fornix may now be removed by dividing it across anteriorly, and turning it backwards, at the same time separating its lateral connections with the hippocampi. If the student examine its under surface, he will perceive the lyra above described.

Beneath the fornix is the *velum interpositum*, a reflection of pia mater introduced into the interior of the brain, through the transverse fissure. The velum is connected at each side with the choroid plexus, and contains within its two layers two large veins, the *venæ Galeni*, which receive the blood from the ventricles, and terminate posteriorly in the straight sinus. Upon the under surface of the velum interpositum, are two fringe-like bodies which project into the third ventricle. These are the *choroid plexuses* of the *third ventricle*.

If the velum interpositum be raised and turned back, an operation which must be conducted with care, particularly at its posterior part, where it invests the pineal gland, the thalami optici and the cavity of the third ventricle will be exposed.

The *thalami optici* are two rounded oblong bodies, of a white colour superficially, inserted between the two diverging portions of the corpora striata. In the middle line a fissure exists between them, which is called the *third ventricle*. Posteriorly and inferiorly, they form the superior wall of the descending cornu, and present two rounded elevations called *corpus geniculatum externum* and *internum*. The *corpus geniculatum externum* is the larger of the two, and of a greyish colour ; it is the principal origin of the optic nerve. Inferiorly, the thalami are connected with the corpora albicantia by means of two white bands, which appear to originate in the white substance uniting the thalami to the corpora striata. In their interior the thalami are composed of white fibres mixed with grey substance. They are essentially the *inferior ganglia of the cerebrum*.

The *third ventricle* is the fissure between the thalami optici and corpora striata. It is bounded above by the under surface of the velum interpositum, from which are suspended the choroid plexuses of the third ventricle. Its *floor* is formed by the anterior termination of the corpus callosum, the tuber cinereum, corpora albicantia, and locus perforatus. *Laterally*, it is bounded by the

thalami optici and part of the corpora striata ; *anteriorly*, by the anterior commissure and crura of the fornix ; and *posteriorly*, by the posterior commissure and iter a tertio ad quartum ventriculum.

The third ventricle is crossed by three commissures, the anterior, middle, and posterior ; and between these are two spaces, called foramen commune anterius and foramen commune posterius.

The *anterior commissure* is a rounded white cord, communicating with the corpora striata ; the *middle*, or *soft commissure* consists of grey matter, and is very easily broken down ; it connects the adjacent sides of the thalami optici ; and the *posterior commissure* is a rounded white cord, connecting the two thalami optici posteriorly.

Between the anterior and middle commissure, is the space called *foramen commune anterius*, which, from leading downwards into the infundibulum, is also designated *iter ad infundibulum.* The crura of the fornix descend through this space, surrounded by grey matter, to the corpora albicantia. Between the middle and posterior commissure, is the *foramen commune posterius*, from which a canal leads backwards to the fourth ventricle, the *iter a tertio ad quartum ventriculum.*

Behind the third ventricle is placed the quadrifid ganglion, called optic lobes in the inferior animals, and *corpora quadrigemina* in man. The two anterior of these bodies are the larger, and are named *nates ;* the two posterior, *testes.* Their base is perforated from before backwards by a tubular canal, which serves to communicate the third and fourth ventricles, and is thence named the iter a tertio ad quartum ventriculum, or aqueduct of Sylvius. Resting upon the corpora quadrigemina and surrounded by a sheath of pia mater, obtained from the velum interpositum, with which it is liable to be torn off, unless very great care be used, is the *pineal gland.*

The *pineal gland* consists of soft grey substance, and is of a conical form ; hence one of its synonyms, *conarium.* It contains in its interior several brownish granules, which are composed of phosphate and carbonate of lime. It is connected to the thalami optici by two small rounded cords, called *peduncles,* and is very improperly called a gland.

Behind the corpora quadrigemina is the cerebellum, and beneath the cerebellum the fourth ventricle. The student must therefore divide the cerebellum down to the fourth ventricle, and turn its lobes aside to examine that cavity.

The *fourth ventricle* is the ventricle of the medulla oblongata, upon the posterior surface of which it is placed. It is an oblong quadrilateral cavity, *bounded on each side* by a thick cord passing between the cerebellum and corpora quadrigemina, called the *processus e cerebello ad testes,* and by the *corpus restiforme.* It is covered in *behind* by the arch of the cerebellum, which forms three remarkable projections into its cavity, named, from their resemblance, *uvula* and

tonsils ; and by a thin lamella of white substance, stretched between the two processus e cerebello ad testes, termed the *valve of Vieussens.*[*] This layer is easily broken down, and requires that care be used in its demonstration. In *front,* the fourth ventricle is bounded by the posterior surface of the medulla oblongata ; *above,* by the corpora qua-drigemina, and the termination of the iter a tertio ad quartum ventriculum ; and *below,* by a layer of pia mater and one of arachnoid, passing between the under surface of the cerebellum and the medulla oblongata, called the *valve of the arachnoid.*

We observe within the fourth ventricle the *choroid plexuses,* the *calamus scriptorius,* and *lineæ transversæ.*

The *choroid plexuses* resemble in miniature those of the lateral ventricles : they are formed by the pia mater, and lie against that part of the cerebellum called uvula and tonsils.

The anterior wall, or floor, of the fourth ventricle is formed of grey substance, which is continuous with that contained within the spinal cord. This grey substance is separated into two bands by a median fissure, which is continuous with the calamus scriptorius. The two bands are considered by Mr. Solly as the two *posterior pyramids ;* and he has observed in their structure such an arrangement of fibres as induces him to name them the " *posterior ganglia of the medulla oblongata,*" in opposition to the corpora olivaria, which he describes as the " *anterior ganglia of the medulla.*"

The *calamus scriptorius* is a groove upon the anterior wall, or floor, of the fourth ventricle. Its pen-like appearance is produced by the divergence of the posterior median columns, the feather by the lineæ transversæ. At the point of the pen is a small cavity lined with grey substance, and called the *ventricle of Arantius.*

The *lineæ transversæ* are irregular transverse lines upon the anterior wall of the ventricle, which in some degree resemble the plume of the pen. They are the filaments of origin of the auditory nerve.

There is no communication between the fourth ventricle and the subarachnoidean space, as imagined by Magendie.

LINING MEMBRANE OF THE VENTRICLES.

The lining membrane of the ventricles is a serous layer, quite distinct from the arachnoid, and having no communication with it. This membrane lines the whole of the interior of the lateral ventricles, and is connected above and below to the attached border of the choroid plexus, so as to exclude completely all communication between the ventricles and the exterior of the brain. It is reflected through the foramen of Munro on each side into the third ventricle, which it

---

[*] Raymond Vieussens, a great discoverer in the anatomy of the brain and nervous system. His " Neurographia Universalis " was published at Lyons, in 1685.

invests throughout. From the third it is conducted into the fourth ventricle, through the iter a tertio ad quartum ventriculum, and lines its interior, together with the layer of pia mater which forms its inferior boundary. In this manner a perfect communication is established between all the ventricles, with the exception of the fifth, which has its own proper membrane. It is this membrane which gives them their polished surface, and transudes the secretion which moistens their interior. When the fluid accumulates to an unnatural degree, it may then break down this layer and the layer of pia mater at the bottom of the fourth ventricle, and thus make its way into the subarachnoidean cellular tissue ; but in the normal condition no communication whatever can exist between the interior of the ventricles and the serous covering of the exterior of the brain.

CEREBELLUM.

The *cerebellum*, according to Cruveilhier, is seven times smaller than the cerebrum. Like that organ, it is composed of white and grey substance, whereof the grey is larger in proportion than the white. Its surface is formed by parallel *lamellæ*, separated by fissures; and at intervals deeper fissures exist, which divide it into larger segments, termed *lobules.* The cerebellum is divided into two lateral hemispheres, or lobes, two minor lobes called superior and inferior vermiform processes, and some small lobules.

The *lateral lobes* are separated from each other posteriorly by a depression which lodges the falx cerebelli, and above and below by the projection of the vermiform processes.

The *superior vermiform process*, a slightly elevated ridge along the middle of the upper surface of the cerebellum, is all that exists of that organ in birds, and forms the largest proportion of the cerebellum in many mammalia. It is situated along the middle line, and serves to connect the lateral lobes superiorly.

The *inferior vermiform process* forms a projection inferiorly, and is the means of connection between the lateral lobes below.

The principal lobules are the pneumogastric, the tonsils, uvula, and linguetta laminosa.

The *pneumogastric* lobule (flocculus) is situated on the anterior border of the cerebellum, near to the origin of the eighth pair of nerves, and is hence called pneumogastric. It is not unlike a convoluted shell in its form.

The *tonsils* and *uvula* resemble those organs in a swollen state very strikingly ; they project from the under surface of the cerebellum into the fourth ventricle.

The *linguetta laminosa* is a thin tonguelet of grey substance, marked by transverse furrows, extending forwards upon the valve of Vieussens from the grey substance of the cerebellum.

When cut into vertically, the cerebellum presents the appearance

termed *arbor vitæ.* If the incision be made through the outer third of the organ, a grey body, surrounded by a yellow zigzag line of horny structure, will be seen in the centre of the white substance: this is the *corpus rhomboideum,* or ganglion of the cerebellum.

The cerebellum is associated with the spinal cord and cerebrum by three pairs of peduncles, the

> Corpora restiformia,
> Processus e cerebello ad testes,
> Crura cerebelli.

The *corpora restiformia,* or *inferior peduncles,* diverge at the upper extremity of the medulla oblongata, and enter the cerebellum, forming, by their divergence, part of the lateral boundaries of the fourth ventricle. Their fibres surround the corpus rhomboideum, and are expanded into the lamellæ of the cerebellum.

The *processus e cerebello ad testes* are the *superior peduncles:* they ascend from the corpus rhomboideum on each side to the testis, and also form part of the lateral boundaries of the fourth ventricle. The valve of Vieussens, by connecting the two processus e cerebello ad testes from side to side, and the cerebellum and testes from behind forwards, also contributes to the antero-posterior communication.

The *crura cerebelli* are the terminations of the transverse fibres of the pons Varolii, or great commissure of the cerebellum, which serves to establish a transverse communication between the lateral lobes.

BASE OF THE BRAIN.

The student should now prepare to study the base of the brain: for this purpose the organ should be turned upon its incised surface; and if the dissection has hitherto been conducted with care, he will find the base perfectly uninjured. The arachnoid membrane, some parts of the pia mater, and the circle of Willis, must be carefully cleared away in order to expose all the structures. These he will find arranged in the following order from before backwards:—

> Longitudinal fissure,
> Olfactory nerves,
> Fissure of Sylvius,
> Substantia perforata,
> Commencement of the transverse fissure,
> Optic commissure,
> Tuber cinereum,
> Infundibulum,
> Corpora albicantia,
> Locus perforatus,
> Crura cerebri,
> Pons Varolii,
> Crura cerebelli,
> Medulla oblongata.

The *longitudinal* fissure is the space separating the two hemispheres: it is continued downwards to the base of the brain, and divides the two anterior lobes. In this fissure the anterior cerebral arteries ascend towards the corpus callosum; and, if the two lobes be slightly drawn asunder, the anterior extremity of the corpus callosum will be seen descending to the base of the brain.

On each side of the longitudinal fissure, upon the under surface of each anterior lobe, is the *olfactory nerve*, with its bulb.

The *fissure of Sylvius* bounds the anterior lobe posteriorly, and separates it from the middle lobe; it lodges the middle cerebral artery.

The *substantia perforata* is a triangular plane of white substance, situated at the inner extremity of the fissure of Sylvius. It is named *perforata*, from being pierced by a number of openings for small arteries, which enter the brain in this situation to supply the grey substance of the corpus striatum.

Passing backwards on each side beneath the edge of the middle lobe, is the commencement of the *great transverse fissure*, which extends beneath the hemispheres to the same point on the opposite side.

The *optic commissure* is situated on the middle line; it is the point of communication between the two optic nerves.

The *tuber cinereum* is an eminence of grey substance immediately behind the optic commissure, and connected with its posterior border. It forms part of the floor of the third ventricle.

The *infundibulum* is a tubular process of grey substance, opening from the centre of the tuber cinereum, and attached below to the *pituitary gland*, which is lodged in the sella turcica. This gland is retained within the sella turcica by the dura mater and arachnoid, and is with great difficulty removed with the brain. It is, therefore, better left in its place, where it is intended to study afterwards the base of the skull; for any attempt at removal would injure the cavernous sinuses. It consists of two lobes, but presents nothing glandular, either in structure or function.

The *corpora albicantia* are two rounded white bodies, placed side by side, of about the size of peas; hence their synonym, *pisiformia*. They are the anterior extremities of the crura of the fornix, and are connected with the thalami optici by two white cords, which may be easily traced.

The *locus perforatus* is a layer of whitish grey substance, connected in front with the corpora albicantia, and on each side with the crura cerebri, between which it is situated. It is perforated by several thick tufts of arteries, which are distributed to the thalami optici and third ventricle, of which it assists in forming the floor. It is sometimes called, pons Tarini.

The *crura cerebri* are two thick white cords which issue from beneath the pons Varolii, and diverge to each side to enter the thalami

Fig. 123.*
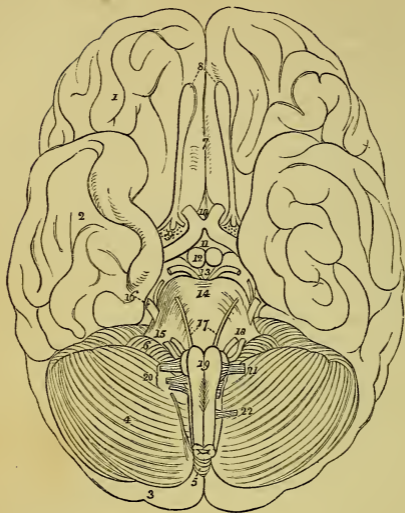

* The under surface or base of the brain. 1. The anterior lobe of one hemisphere of the cerebrum. 2. The middle lobe. 3. The posterior lobe almost concealed by, 4. the lateral lobe of the cerebellum. 5. The inferior vermiform process of the cerebellum. 6. The pneumogastric lobule. 7. The longitudinal fissure. 8. The olfactory nerves, forming their bulbous expansions. 9. The substantia perforata at the inner termination of the fissure of Sylvius; the three roots of the olfactory nerve are seen upon the substantia perforata. The commencement of the transverse fissure on each side, is concealed by the inner border of the middle lobe. 10. The commissure of the optic nerves. 11. The tuber cinereum, from which the infundibulum is seen projecting. 12. The corpora albicantia. 13. The locus perforatus bounded on each side by the crura cerebri, and by the third nerve. 14. The pons Varolii. 15. The crus cerebelli of one side. 16. The fifth nerve emerging from the anterior border of the crus cerebelli; the small nerve by its side is the fourth. 17. The sixth pair of nerves. 18. The seventh pair of nerves consisting of the auditory and facial. 19.

optici. The third nerve will be observed to arise from the inner side of each, and the fourth nerves wind around them from above. If the crus cerebri be cut across, it will be seen to present, in the centre of the section, a dark spot, the locus niger.

The *pons Varolii** (protuberantia annularis) is the broad transverse band of white fibres, which arches like a bridge across the upper part of the medulla oblongata ; and, contracting on each side into a thick rounded cord, enters the substance of the cerebellum under the name of crus cerebelli. There is a groove along its middle which lodges the basilar artery. The pons Varolii is the commissure of the cerebellum, and associates the two lateral lobes in their common function. Resting upon the pons, near its posterior border, is the sixth pair of nerves. On the anterior border of the crus cerebelli, at each side, is the thick bundle of filaments belonging to the fifth nerve, and, lying on its posterior border, the seventh pair of nerves.

The *medulla oblongata* is the upper enlarged portion of the spinal cord. Upon its anterior surface are seen two narrow projecting columns, the *corpora pyramidalia*. These bodies are broad above, and narrow below ; and, at the point where they enter the pons Varolii, they become considerably constricted. They are connected to each other in the middle fissure, at about an inch below the pons, by a *decussation* of their fibres, which form small interlacing bands crossing from side to side.

Externally to the corpora pyramidalia are two oblong and rounded bodies, supposed to resemble olives in their form, and hence called *corpora olivaria*. If these bodies be divided by a longitudinal section, a grey zigzag outline, resembling the corpus rhomboideum of the cerebellum, will be seen in the interior of each. This is the ganglion of the corpus olivare.

Behind the corpus olivare is a narrow white band, which descends along the side of the medulla oblongata at the bottom of the lateral sulcus. This is the situation of the *respiratory tract* of Sir Charles Bell.

The *corpora restiformia* (restis, a rope) are the remaining columns

---

The corpora pyramidalia of the medulla oblongata ; the corpus olivare and part of the corpus restiforme is seen at each side. Just below the number is the decussation of the fibres of the corpora pyramidalia. 20. The eighth pair of nerves. 21. The ninth or lingual nerve. 22. The anterior root of the first cervical spinal nerve.

* Constant Varolius, Professor of Anatomy in Bologna : died in 1578. He dissected the brain in the course of its fibres, beginning from the medulla oblongata ; a plan which has since been perfected by Vieussens, and by Gall and Spurzheim. The work containing his mode of dissection, " De Resolutione Corporis Humani," was published after his death, in 1591.

Fig. 124.*

---
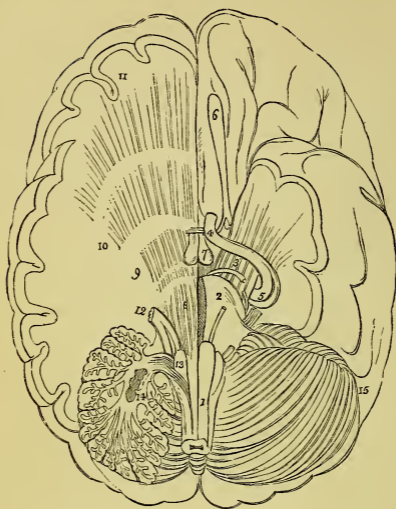

* The base of the brain, upon which several sections have been
made, showing the distribution of the diverging fibres. 1. The
medulla oblongata. 2. One half of the pons Varolii. 3. The crus
cerebri crossed by the optic nerve (4), and spreading out into the sub-
stance of the middle lobe. 5. The two roots of the optic nerve; the
nerves about the crus cerebri and cerebelli are the same as in the
preceding figure. 6. The olfactory nerve. 7. The corpora albicantia.
On the right side a portion of the brain has been removed to show the
distribution of the diverging fibres. 8. The fibres of the corpus pyra-
midale passing through the substance of the pons Varolii. 9. The
fibres passing through the thalamus opticus. 10. The fibres passing
through the corpus striatum. 11. Their distribution to the hemi-
spheres. 12. The fifth nerve; its two roots may be traced, the one
forwards to the fibres of the corpus pyramidale, the other backwards

of the medulla oblongata, and form its posterior segment. They diverge superiorly to enter the cerebellum. Between the two corpora restiformia posteriorly, are two other white bands, which diverge at the point of the calamus scriptorius, and join the corpora restiformia : these are the *posterior median fasciculi* of the medulla oblongata.

If a thin layer of the pons Varolii be carefully raised, or if a longitudinal incision be made across it, it may easily be seen that the corpus pyramidale passes through the pons into the crus cerebri. If the crus cerebri be traced forwards, it will be found to enter the thalamus opticus, and leaving it by its opposite border to plunge into the corpus striatum, and pass from thence onwards to the convolutions of the hemispheres.

From pursuing this remarkable course, and spreading out as they advance, these fibres have been called by Gall the *diverging fibres*. While situated within the pons it is found that the fibres of the *corpus pyramidale* separate and spread out, and have grey substance interposed between them ; and that they quit the pons much increased in number and bulk, so as to form the *crus cerebri*. The fibres of the crus cerebri again are separated in the thalamus opticus, and are intermingled with grey matter, and they also quit that body greatly increased in number and bulk. Precisely the same change takes place in the corpus striatum, and the fibres are now so extraordinarily multiplied as to be capable of forming a large proportion of the hemispheres, viz. the whole of the lower part of the anterior and middle lobes.

From observing this remarkable increase in the white fibres apparently from the admixture of grey substance, Gall and Spurzheim considered the latter as the material of increase or formative substance to the white fibres, and they are borne out in this conclusion by several collateral facts, among the most prominent of which is the great vascularity of the grey substance ; and the larger proportion of the nutrient fluid circulating through it, is fully capable of effecting the increased growth and nutrition of the structures by which it is surrounded. For a like reason the bodies in which this grey substance occurs, are called by the same physiologists "*ganglia of increase*," and by other authors simply ganglia. Thus the thalami optici and corpora striata are the ganglia of the cerebrum ; or, in other words, the *formative ganglia* of the hemispheres.

---

to the corpus restiforme. 13. The fibres of the corpus pyramidale which pass outwards with the corpus restiforme into the substance of the cerebellum ; these are the arciform fibres of Solly. 14. A section through one of the lateral lobes of the cerebellum, showing the corpus rhomboideum in the centre of its white substance ; the arbor vitæ is also beautifully seen. 15. The opposite lobe of the cerebellum.

Mr. Solly, in a recent work upon "the human brain," has designated the diverging fibres of the corpus pyramidale that pursue the course above described, "the *cerebral fibres;*" to distinguish them from another set of fibres discovered by that gentleman, which also proceed from the corpus pyramidale, and pass outwards beneath the corpus olivare to the cerebellum. These he names the "*arciform fibres,*" and divides them into two layers, the *superficial cerebellar,* and *deep cerebellar fibres.* They join the corpus restiforme, forming one fourth of its whole diameter, and spread out in the structure of the cerebellum.

The *corpora olivaria* owe their convex olive-shaped form to a "ganglion of increase" (the anterior ganglia of the medulla oblongata of Solly), situated in the interior of each.

The white fibres surrounding these ganglia form a fasciculus at each side, which is continued into the pons Varolii along with the corpora pyramidalia. Here its fibres are mixed with grey matter, and pass into the crus cerebri, forming its superior and inner segment. From the crus cerebri they traverse successively the thalamus opticus and corpus striatum, and become developed into the convolutions of the upper part of the hemispheres and posterior lobe.

The *corpora restiformia* diverge as they approach the cerebellum, and leaving between them the cavity of the fourth ventricle, enter the substance of the cerebellum under the form of two rounded cords. These cords envelope the corpora rhomboidea, or ganglia of increase, and then expand on all sides so as to constitute the cerebellum.

In addition to the diverging fibres which are thus shown to constitute both the cerebrum and cerebellum, by their increase and developement, another set of fibres are found to exist, which have for their office the association of the symmetrical halves, and distant parts of the same hemispheres.

These are called from their direction *converging fibres,* and from their office *commissures.* The commissures of the cerebrum and cerebellum are, the—

> Corpus callosum,
> Fornix,
> Septum lucidum,
> Anterior commissure,
> Middle commissure,
> Posterior commissure,
> Peduncles of the pineal gland,
> Processus e cerebello ad testes,
> Valve of Vieussens,
> Pons Varolii.

The *corpus callosum* is the commissure of the hemispheres. It is therefore of moderate thickness in the middle, where its fibres pass directly from one hemisphere to the other; thicker in front, where

the anterior lobes are connected; and thickest behind, where the fibres from the posterior lobes are assembled.

The *fornix* is an antero-posterior commissure, and serves to connect a number of parts. Below it is associated with the thalami optici ; on each side by means of the corpora fimbriata, with the middle lobes of the brain; and, above, with the corpus callosum, and consequently with the hemispheres.

The *septum lucidum* is a perpendicular commissure between the fornix and corpus callosum.

The *anterior commissure* connects together the anterior portions of the posterior lobes of the brain, and the corpora striata.

The *middle commissure* is a layer of grey substance, uniting the thalami optici.

The *posterior commissure* is a white rounded cord, connecting the thalami optici.

The *peduncles of the pineal gland* must also be regarded as commissures, assisted in their function by the grey substance of the gland.

The *processus e cerebello ad testes* are the means of communication between the white substance of the cerebellum and cerebrum ; and the linguetta laminosa and valve of Vieussens perform the same office to the grey substance.

The *pons Varolii* is the commissure to the two lobes of the cerebellum. It consists of transverse fibres, which are split into two layers by the passage of the fasciculi of the corpora pyramidalia and olivaria. These two layers, the superior and inferior, are collected together on each side, in the formation of the crura cerebelli.

SPINAL CORD.

The dissection of the spinal cord requires that the spinal column should be opened throughout its entire length by sawing through the laminæ of the vertebræ, close to the roots of the transverse processes, and raising the arches with a chisel, after the muscles of the back have been removed.

The *spinal column* contains the *spinal cord*, or medulla spinalis ; the *roots* of the *spinal nerves ;* and the membranes of the cord, viz., *dura mater, arachnoid, pia mater,* and *membrana dentata.*

The *dura mater (theca vertebralis)* is continuous with the dura mater of the skull : it is closely attached around the border of the occipital foramen, particularly in front, to the posterior common ligament. In the vertebral canal it is connected only by loose cellular tissue, containing an oily fluid, somewhat analagous to the marrow of long bones. On either side and below, it forms a sheath, for each of the spinal nerves, to which it is closely adherent. Upon its inner surface it is smooth, being lined by the arachnoid ; and on either side may be seen the double opening for the two roots of each of the spinal nerves.

The *arachnoid* is a continuation of the serous membrane of the brain. It encloses the cord very loosely, being connected to it only by long slender cellular filaments ; passes off on either side with the spinal nerves, to which it forms a sheath ; and is then reflected upon the dura mater, to constitute its serous surface. A connection exists in several situations between the arachnoid of the cord and that of the dura mater.

The space between the arachnoid and the spinal cord is identical with that already described as existing between the same parts in the brain, the *sub-arachnoidean space.* It is occupied in both by a serous fluid, sufficient in quantity to expand the arachnoid, and fill completely the cavity of the theca vertebralis. The *sub-arachnoidean fluid* keeps up a constant and gentle pressure upon the entire surface of the brain and spinal cord, and yields with the greatest facility to the various movements of the cord, giving to those delicate structures the advantage of the principles so usefully applied by Dr. Arnott in the hydrostatic bed.

The *pia mater* is the immediate investment of the cord ; and, like the other membranes, is continuous with that of the brain. It is not, however, like the pia mater cerebri, a vascular membrane ; but is dense and fibrous in its structure, and contains very few vessels. It invests the cord closely, and sends a duplicature into the sulcus longitudinalis anterior, and another, extremely delicate, into the sulcus longitudinalis posterior. It forms a sheath for each of the filaments of the nerves, and for the nerves themselves ; and, inferiorly, at the conical termination of the cord, is prolonged downwards as a slender ligament, which descends through the centre of the cauda equina, and is attached to the dura mater lining the canal of the sacrum.

The *membrana dentata* is a process of the pia mater sent off from each side of the cord throughout its entire length, and separating the anterior from the posterior roots of the spinal nerves. Between each of the nerves it forms a serration, which is attached to the dura mater, and unites the two layers of the arachnoid membrane at that point. The processes are about twenty in number at each side. Their use is to maintain the position of the spinal cord in the midst of the fluid by which it is surrounded.

The *spinal cord* extends from the pons Varolii to opposite the second lumbar vertebra, where it terminates in a rounded point : it is not of the same thickness throughout, but presents three enlargements. The uppermost of these is the *medulla oblongata*, the next corresponds with the origin of the nerves destined to the upper extremities ; and the lower enlargement is situated near to its termination, and corresponds with the attachment of the nerves which are intended for the supply of the lower limb.

In form, the spinal cord is a flattened cylinder, and presents on its anterior surface a groove, which extends into the cord to the depth of one third of its diameter. This is the *sulcus longitudinalis anterior.*

If the sides of the groove be gently separated, they will be seen to be connected at the bottom by a layer of medullary substance.

On the posterior surface another fissure exists, which is so narrow as to be hardly perceptible without careful examination. This is the *sulcus longitudinalis posterior.* It extends much more deeply into the cord than the anterior sulcus, and terminates in the grey substance of the interior. These two fissures divide the medulla spinalis into two lateral cords, which are connected to each other merely by the white layer which forms the bottom of the anterior longitudinal sulcus.

On either side of the sulcus longitudinalis posterior is a slight line, which bounds on each side the posterior median columns. These are most apparent at the upper part of the cord, near to the fourth ventricle, where they are separated by the point of the calamus scriptorius.

Two other lines are observed on the medulla, the anterior and posterior lateral sulci, corresponding with the attachment of the anterior and posterior roots of the spinal nerves. The *anterior lateral sulcus* is a mere line, marked only by the attachment of the filaments of the anterior roots. The *posterior lateral sulcus* is more evident ; and is formed by a narrow greyish fasciculus derived from the grey substance of the interior.

These sulci divide the medulla into four fasciculi or cords, viz.—

> Anterior columns,
> Lateral columns,
> Posterior columns,
> Median posterior columns.

The *anterior* are the *motor columns,* and give origin to the motor roots of the spinal nerves. They are continued upwards into the medulla oblongata, under the name of *corpora pyramidalia.*

The *lateral columns* are divided in their function between motion and sensation, and contain the fasciculus described by Sir Charles Bell as the respiratory tract. Some anatomists consider the anterior and lateral column on each side as a single column, under the name of *antero-lateral.*

The *posterior* are the *columns of sensation,* and give origin to the sensitive roots of the spinal nerves. Their superior terminations are named corpora restiformia.

The *median posterior columns* have no function at present assigned to them.

If a transverse section of the spinal cord be made, its internal structure may be seen and examined. It would then appear to be composed of two hollow cylinders of white matter, placed side by side, and connected by a narrow white commissure. Each cylinder is filled with grey substance, which is connected by a commissure of the same matter. The form of the grey substance, as observed in the section, is that of two half moons placed back to back, and joined by a transverse

band.   The horns of the moons correspond to the sulci of origin of the
anterior and posterior roots of the nerves.   The anterior horns do not
quite reach this surface ; but the posterior appear upon the surface, and
form a narrow grey line.

CRANIAL NERVES.

There are *nine pairs* of cranial nerves.   Taken in their order from
before, backwards, they are —

> 1st. Olfactory.
> 2nd. Optic.
> 3rd. Motores oculorum.
> 4th. Pathetici (trochleares).
> 5th. Trifacial (trigemini).
> 6th. Abducentes.
> 7th. { Facial (portio dura),
>   { Auditory (portio mollis).
> 8th. { Glosso-pharyngeal,
>   { Pneumogastric (vagus, par vagum),
>   { Spinal accessory.
> 9th. Lingual (hypoglossal).

Functionally or physiologically they are divided into four groups,
and in this order we shall examine them.

Nerves of

1. *Special sense*	.	.	{ 1st. Olfactory, { 2nd. Optic, { 7th. Auditory.
2. *Motion*	.	.	{ 3rd. Motores oculorum, { 6th. Abducentes, { 9th. Lingual.
3. *Respiration (Bell)*	.	.	{ 4th. Patheticus, { 7th. Facial, { 8th. Glosso-pharyngeal. Pneumogastric, Spinal accessory.
4. *Spinal*	.	.	5th. Trifacial.

NERVES OF SPECIAL SENSE.

1st pair, OLFACTORY.—This nerve rests against the under surface
of the anterior lobe of the brain, being lodged in the narrow interval
between two convolutions, and retained in its place by the arachnoid
membrane.

It arises by three roots, 1. *Internal*, from the substantia perforata.
2. *Middle*, from a papilla of grey matter embedded in the anterior

lobe.   3. *External*, from a long root which is traced for a consider-
able distance along the fissure of Sylvius, into the middle lobe.   The
union of these roots forms a greyish white nerve, prismoid in form,
and soft in structure, which expands into a *bulb (bulbus olfactorius)*,
and rests upon the cribriform plate.   Its branches are transmitted
through the numerous foramina in the cribriform plate, to be dis-
tributed to the mucous membrane of the nose.   The innermost are
reddish in colour and soft, and spread out upon the septum narium ;
the external branches are whiter and more firm, they pass through
bony canals in the outer wall of the nose, and communicate freely
with each other previously to their distribution upon the mucous
membrane of the superior and middle turbinated bones.

2nd pair, OPTIC.—The optic nerve arises by two roots ; *one* from
the *corpus geniculatum externum*, the *other* from the *corpora quadri-
gemina* or *optic lobes*.   It winds around the crus cerebri as a flattened
band, and unites with its fellow of the opposite side, to form the *com-
missure*.   The two nerves then diverge from each other, to enter the
orbit through the optic foramen, pierce the sclerotic and choroid coats
of the eyeball, and expand in the retina.   The optic commissure rests
upon the processus olivaris of the sphenoid bone, and its posterior
border is closely connected with the tuber cinereum ; in its interior
the innermost fibres of the two nerves cross each other, while the ex-
ternal proceed directly onwards in their course.   On entering the
orbit, the nerve obtains a firm sheath from the dura mater, which is
continuous with the sclerotic coat of the eyeball.   This sheath is
formed by the splitting of the dura mater at the foramen opticum into
two layers, the one surrounding the optic nerve, while the other is
continuous with the periosteum of the orbit.

7th pair, AUDITORY (*portio mollis*).—This nerve arises from the
anterior wall or floor of the fourth ventricle, by means of the white
fibres, *lineæ transversæ*, of the calamus scriptorius.   It winds around
the corpus restiforme, and emerges upon the posterior border of the
crus cerebelli : it then enters the meatus auditorius internus, together
with the facial nerve, which lies in a groove on its surface, and at the
bottom of the meatus divides into two branches, *cochlear* and *vesti-
bular*, which are distributed to the internal ear.   It is soft and pulpy
in texture.

NERVES OF MOTION.

We have already seen that the corpora pyramidalia are the conti-
nuations upwards of the anterior columns of the spinal cord, or motor
tract, and that these fasciculi are prolonged onwards through the pons
Varolii and crura cerebri into the ganglia of the hemispheres.   Now,
the three motor nerves arise from the cerebral portion of the motor
tract at different points of its course.

3rd pair, MOTORES OCULORUM.—The motor oculi nerve arises from

Fig. 125.*
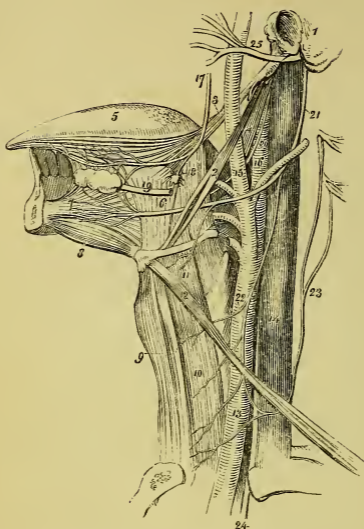

* The anatomy of the side of the neck, showing the nerves of the tongue. 1. A fragment of the temporal bone containing the meatus auditorius externus, mastoid, and styloid process. 2. The stylo-hyoid muscle. 3. The stylo-glossus. 4. The stylo-pharyngeus. 5. The tongue. 6. The hyo-glossus muscle, its two portions. 7. The genio-hyo-glossus muscle. 8. The genio-hyoideus; they both arise from the inner surface of the symphysis of the lower jaw. 9. The sterno-hyoid muscle. 10. The sterno-thyroid. 11. The thyro-hyoid, upon which the hyoid branch of the lingual nerve is seen ramifying. 12. The omo-hyoid crossing the common carotid artery (13), and internal jugular vein (14). 15. The external carotid giving off its branches. 16. The internal carotid. 17. The gustatory nerve giving off a branch to the submaxillary ganglion (18), and communicating a little further on with the lingual nerve. 19. The submaxillary, or Wharton's duct, passing forwards to the sublingual gland. 20. The glosso-pharyngeal nerve. 21. The lingual nerve curving around the occipital artery. 22. The descendens noni nerve, forming a loop with (23) the communicans noni, a branch formed by two filaments, one from the

the inner side of the crus cerebri, near to the pons Varolii. It pierces the dura mater immediately in front of the posterior clinoid process; descends obliquely along the external wall of the cavernous sinus; and entering the orbit between the two heads of the external rectus, immediately divides into two branches, superior and inferior. The *superior* branch ascends, and supplies the superior rectus and levator palpebræ. The *inferior* sends branches to the internal and inferior rectus, and a long branch to the inferior oblique muscle. From the latter a short thick branch is given off to the ciliary ganglion, forming its inferior root.

The fibres of origin of this nerve may be traced into the grey substance of the crus cerebri,* and as far as the motor tract,† and as far as the superior fibres of the crus cerebri.‡

6th pair, ABDUCENTES.—The abducens nerve arises from the upper part of the *corpus pyramidale,* close to the pons Varolii, several of its filaments of origin passing between the fasciculi of the pons. It pierces the dura mater upon the basilar process of the sphenoid bone, and ascends to the cavernous sinus. It then runs forward along the inner wall of the sinus, below the other nerves; and, resting against the internal carotid artery, passes between the two heads of the external rectus, and is distributed to that muscle. In the cavernous sinus it is joined by two filaments from the carotid plexus. Mr. Mayo has traced the origin of this nerve between the fasciculi of the corpora pyramidalia to the posterior part of the medulla oblongata; and Mr. Grainger has pointed out its connection with the grey substance of the spinal cord.

9th pair, LINGUAL (hypoglossal).—The ninth nerve, the true motor nerve of the tongue, arises by several filaments from the side of the corpus pyramidale of the medulla oblongata, and escapes from the skull through the anterior condyloid foramen. It then passes forward between the internal carotid artery and internal ingular vein, and descends along the anterior and inner side of the vein to a point parallel with the angle of the lower jaw. It next curves inwards around the occipital artery, with which it forms a loop, and crosses the lower part of the hyo-glossus muscle to the genio-hyo-glossus, in which it terminates. It is distributed to the muscles of the tongue, and principally to the genio-hyo-glossus. While resting on the hyo-glossus muscle it has a flattened appearance, and communicates beneath the mylo-hyoideus with the gustatory nerve.

---

second and one from the third cervical nerve. 24. The pneumogastric nerve, emerging from between the internal jugular vein and common carotid artery, and entering the chest. 25. The facial nerve, emerging from the stylo-mastoid foramen, and crossing the external carotid artery.

* Mayo.   † Solly.   ‡ Grainger.

The *Branches* of the lingual nerve are :—

Communicating branches with the Pneumogastric,
                                      Spinal accessory,
                                      First and second cervical nerves,
                                      Sympathetic.

Descendens noni,
Hyoidean branch,
Communicating filaments with the gustatory nerve.

The *communications* with the pneumogastric and spinal accessory take place through the medium of a plexiform interlacement of branches at the base of the skull, behind the internal jugular vein. The communications with the sympathetic nerve are derived from the superior cervical ganglion.

The *descendens noni* is a long slender twig, which quits the lingual just as that nerve is about to form its arch around the occipital artery, and descends upon the sheath of the carotid vessels. Just below the middle of the neck, it forms a loop with a long branch (communicans noni) from the second and third cervical nerves. From the convexity of this loop, branches are sent to the depressor muscles of the larynx. If the descendens noni be traced to its connection with the lingual nerve, and examined with care, it will be found to be formed by two filaments, one from the lingual, the other, of larger size, from the first and second cervical nerves.

The *hyoidean branch* is a small twig distributed to the insertions of the depressor muscles of the larynx.

The *communicating filaments* with the gustatory nerve are two or three small branches which ascend upon the anterior part of the hyoglossus muscle, and join corresponding branches sent downwards by the gustatory.

RESPIRATORY NERVES.

Under this head are grouped, by Sir Charles Bell, certain nerves which are associated in the movements of respiration. They all arise in the course of a distinct tract, situated between the corpus olivare and corpus restiforme on each side of the medulla oblongata, and which may be traced upwards to the corpora quadrigemina ; hence this portion of the brain has been named the respiratory tract.

4th pair, PATHETICI (trochlearis).—The fourth is the smallest cerebral nerve ; it arises from the valve of Vieussens and testis, and winds around the crus cerebri to the extremity of the petrous portion of the temporal bone, where it pierces the dura mater near to the oval opening for the fifth nerve, and passes along the outer wall of the cavernous sinus to the sphenoidal fissure. In its course through the sinus it is situated at first below the motor oculi, but afterwards ascends and becomes the highest of the nerves which enter the orbit through the sphenoidal fissure.

After reaching the orbit, it crosses the levator palpebræ muscle near to its origin, and is distributed upon the orbital surface of the superior oblique or trochlearis muscle; hence its synonyme *trochlearis*.

Branches.—While in the cavernous sinus, the fourth nerve gives off a recurrent branch; some filaments of communication to the ophthalmic nerve; and a branch to assist in forming the lachrymal nerve. The *recurrent branch* passes backwards between the layers of the tentorium and divides into two or three filaments, which are distributed to the lining membrane of the lateral sinus. In a preparation before me this branch is very distinct; but I have not always succeeded in finding it.

7th pair, FACIAL (*portio dura*). — The *facial nerve* arises from the respiratory tract, at the upper part of the medulla oblongata close to the lower border of the pons Varolii. It enters the meatus auditorius internus with the auditory nerve (portio mollis), and at the bottom of that cavity passes into the canal which is expressly intended for it, the aqueductus Fallopii. In this canal it directs its course at first forwards towards the hiatus Fallopii, where it forms a gangliform swelling, and receives the petrosal branch of the Vidian nerve. It then curves backwards towards the tympanum, and descends along its inner wall to the stylo-mastoid foramen. Emerging at the stylo-mastoid foramen, it passes forwards within the parotid gland, and crosses the external carotid artery to the ramus of the jaw. While situated within the gland, it is joined by a branch from the auricular nerve, and divides into two trunks — the *temporo-facial*, and *cervico-facial*—which communicate with each other and give off the numerous branches which constitute the *pes anserinus*, and are distributed over the whole of the side of the face, supplying the muscles.

The *Branches* of the *facial nerve* are —

Within the aqueductus Fallopii,	{	Tympanic, (Chorda tympani).*
After emerging at the stylo-mastoid foramen,	{	Communicating, Posterior auricular, Digastric, Stylo-hyoid.
On the face,	{	Temporo-facial, Cervico-facial.

The *tympanic* branches are two small filaments, which are distributed to the stapedius and tensor tympani muscles.

The *chorda tympani* quits the facial just before that nerve emerges

---

* The chorda tympani is not considered as a branch of the facial; but being in close connection with it, and being given off from it like a branch, I have inserted it here lest it should be overlooked.

Fig. 126.*

---
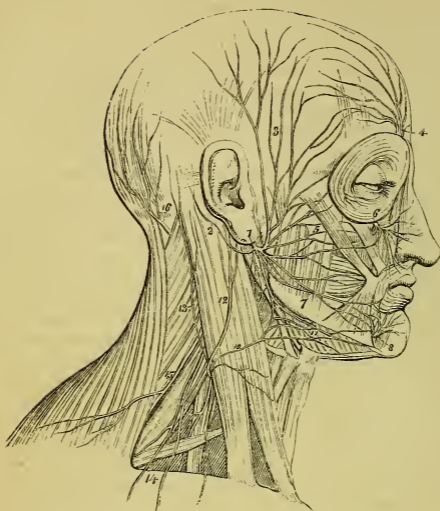

* The distribution of the facial nerve and the branches of the cervical plexus. 1. The facial nerve, escaping from the stylo-mastoid foramen, and crossing the ramus of the lower jaw; the parotid gland has been removed in order to see the nerve more distinctly. 2. The posterior auricular branch; the digastric and stylo-mastoid filaments are seen near the origin of this branch. 3. Temporal branches, communicating with (4) the branches of the frontal nerve. 5. Facial branches, communicating with (6) the infra-orbital nerve. 7. Facial branches, communicating with (8) the mental nerve. 9. Cervical branches, communicating with (10) the superficialis colli nerve, and forming a plexus (11) over the submaxillary gland. The distribution of the branches of the facial in a radiated direction over the side of the face constitutes the pes anserinus.   12. The auricularis magnus nerve, one of the ascending branches of the cervical plexus. 13. The occipitalis minor, ascending along the posterior border of the sterno-

from the stylo-mastoid foramen. Entering the tympanum at its posterior and superior angle, it crosses its cavity between the handle of the malleus and long process of the incus, to its anterior inferior angle. It then escapes through the fissura Glaseri, and joins the gustatory nerve at an acute angle between the two pterygoid muscles. Enclosed in the sheath of the gustatory nerve, it descends to the submaxillary gland, where it unites with the submaxillary ganglion.

The *communicating branches* are filaments which it receives from the glosso-pharyngeal and pneumogastric nerves.

The *posterior auricular* nerve ascends behind the ear, and crosses the mastoid process to the occipito-frontalis muscle ; it gives branches also to the attollens and retrahens muscles of the pinna.

The *digastric* branch supplies the posterior belly of the digastricus muscle.

The *stylo-hyoid* branch is distributed to the stylo-hyoid muscle.

The *temporo-facial* gives off a number of branches which are distributed over the temple and upper half of the face, supplying the muscles of this region, and communicating with the branches of the supra-orbital nerve. The inferior branches, which accompany Stenon's duct, form a plexus with the terminal branches of the infra-orbital nerve.

The *cervico-facial* divides into a number of branches that are distributed to muscles on the lower half of the face, and upper part of the neck. The cervical branches form a plexus with the superficialis colli nerve over the submaxillary gland.

The facial nerve has been named *sympatheticus minor*, on account of the number of communications which it maintains with other nerves. These will be best seen in a tabular arrangement :—

In the petrous bone it communicates with	Auditory nerve, Petrosal branch of Vidian, Otic ganglion.
At its exit from the stylo-mastoid foramen, with	Glosso-pharyngeal, Pneumogastric.
In the parotid gland, with	Anterior auricular, Auricularis magnus, Occipitalis minor.

mastoid muscle. 14. The superficial and deep descending branches of the cervical plexus. 15. The spinal accessory nerve, giving off a branch to the external surface of the trapezius muscle. 16. The occipitalis major nerve, a posterior branch of the second cervical nerve.

On the face and neck,
    with
$\left\{\begin{array}{l} \text{Supra-orbital,} \\ \text{Infra-orbital,} \\ \text{Temporo-malar,} \\ \text{Buccal,} \\ \text{Mental,} \\ \text{Superficialis colli.} \end{array}\right.$

8th pair.—This pair consists of three nerves, the *glosso-pharyngeal*, *pneumogastric*, and *spinal accessory*.

The GLOSSO-PHARYNGEAL NERVE arises by several filaments from the respiratory tract, between the corpus olivare and restiforme, and escapes from the skull at the innermost extremity of the jugular foramen through a distinct opening in the dura mater, lying anteriorly to the sheath of the pneumogastric and spinal accessory nerves, and internally to the jugular vein. It then passes forwards between the jugular vein and internal carotid artery, to the stylo-pharyngeus muscle, and descends along its inferior border to the hyo-glossus, beneath which it passes to be distributed to the mucous membrane of the tongue, and to the mucous glands of the mouth and tonsils. While situated in the jugular fossa, the nerve presents a gangliform swelling, which is called the ganglion of Andersch * (ganglion petrosum).

The fibres of origin of this nerve may be traced through the fasciculi of the corpus restiforme to the grey substance in the floor of the fourth ventricle.

The *Branches* of the glosso-pharyngeal nerve are—

Communicating branches with the Facial,
                                 Pneumogastric,
                                 Spinal accessory,
                                 Sympathetic.

Tympanic,
Muscular,
Pharyngeal.

The *Branches of communication* proceed from the ganglion and from the upper part of the trunk of the nerve, and are common to the facial, eighth pair, and sympathetic; they form a complicated plexus at the base of the skull.

The *tympanic* branch (Jacobson's nerve) enters a small bony canal in the petrous portion of the temporal bone, and divides into six branches, which are distributed upon the inner wall of the tympanum, and establish important communications with the sympathetic and fifth pair of nerves. The *branches* of distribution supply the fenestra rotunda, fenestra ovalis, and Eustachian tube: those of communication join the carotid plexus, the petrosal branch of the Vidian nerve, and the otic ganglion.

---

* Charles Samuel Andersch.   " Tractatus Anatomico-Physiologica de Nervis Corporis Humani Aliquibus, 1797."

The *muscular* branch divides into filaments, which are distributed to the stylo-pharyngeus and to the posterior belly of the digastricus and stylo-hyoideus muscle.

The *pharyngeal* branches are two or three filaments which unite with the pharyngeal branch of the pneumogastric nerve, to form the pharyngeal plexus.

The PNEUMOGASTRIC NERVE (vagus) arises by numerous filaments from the respiratory tract immediately below the glosso-pharyngeal, and passes out of the skull through the inner extremity of the jugular foramen in a distinct canal of the dura mater. While situated in this canal, it presents a small rounded ganglion ; and having escaped from the skull, a gangliform swelling, nearly an inch in length, and surrounded by an irregular plexus of white nerves, which communicate with each other, with the other divisions of the eighth pair, and with the trunk of the pneumogastric below the ganglion. This second, or *plexiform ganglion* (ganglion of the superior laryngeal branch, of Sir Astley Cooper), is situated, at first, behind the internal carotid artery, and then between that vessel and the internal jugular vein. The pneumogastric nerve then descends the neck within the sheath of the carotid vessels, lying behind and between the artery and vein, to the root of the neck. Here the course of the nerve at opposite sides becomes different.

The *right* passes between the subclavian artery and vein to the posterior mediastinum, then behind the root of the lung to the œsophagus, which it accompanies to the stomach, lying on its posterior aspect.

The *left* enters the chest parallel with the left subclavian artery, crosses the arch of the aorta, and descends behind the root of the lung, and along the anterior surface of the œsophagus, to the stomach.

The fibres of origin of the pneumogastric nerve, like those of the glosso-pharyngeal, may be traced through the fasciculi of the corpus restiforme into the grey substance of the floor of the fourth ventricle.

The *Branches* of the pneumogastric nerve are the following :—

Communicating branches with the Facial,
          Glosso-pharyngeal,
          Spinal accessory,
          Lingual,
          Sympathetic.

Pharyngeal,
Superior laryngeal,
Cardiac,
Inferior or recurrent laryngeal,
Pulmonary anterior,
Pulmonary posterior,
Œsophageal,
Gastric.

The *branches of communication* form part of the complicated plexus at the base of the skull. The branches to the ganglion of Andersch, and that to the facial nerve, are given off by the superior ganglion in the jugular fossa; the latter passes through a minute canal in the petrous bone, to the lower part of the aqueductus Fallopii.

The *pharyngeal* nerve arises from the pneumogastric, imme-

---
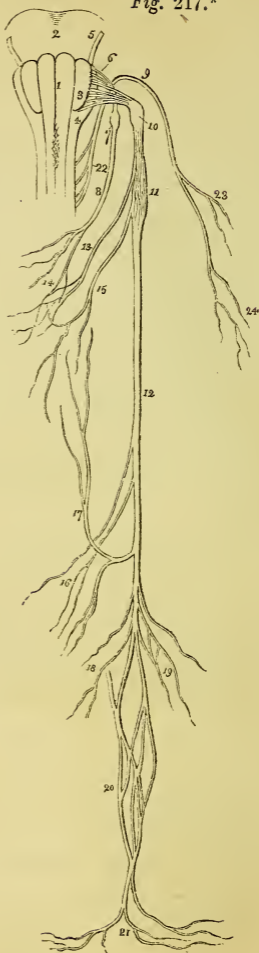

* Origin and distribution of the eighth pair of nerves. 1. The medulla oblongata. 2. The pons Varolii. 3. The corpus olivare. 4. The corpus restiforme. 5. The facial nerve. 6. The origin of the glosso-pharyngeal nerve. 7. The ganglion of Andersch. 8. The trunk of the nerve. 9. The spinal accessory nerve. 10. The ganglion of the pneumogastric nerve. 11. Its plexiform ganglion. 12. Its trunk. 13. Its pharyngeal branch forming the pharyngeal plexus (14), assisted by a branch from the glosso-pharyngeal (8), and one from the superior laryngeal nerve (15). 16. Cardiac branches. 17. Recurrent laryngeal branch. 18. Anterior pulmonary branches. 19. Posterior pulmonary branches. 20. Œsophageal plexus. 21. Gastric branches. 22. Origin of the spinal accessory nerve. 23. Its branches distributed to the sterno-mastoid muscle. 24. Its branches to the trapezius muscle.

Fig. 217.*

diately above the plexiform ganglion, and descends behind the internal carotid artery to the upper border of the middle constrictor, upon which it forms the *pharyngeal plexus*, assisted by branches from the glosso-pharyngeal, superior laryngeal, and sympathetic. The pharyngeal plexus is distributed to the muscles and mucous membrane of the pharynx.

The *superior laryngeal* nerve arises from the inferior ganglion of the pneumogastric, of which it appears almost a continuation; hence the ganglion has been named by Sir Astley Cooper the "*ganglion of the superior laryngeal branch.*" The nerve descends behind the internal carotid artery to the opening in the thyro-hyoidean membrane, through which it passes with the superior laryngeal artery, and is distributed to the mucous membrane of the larynx, communicating on the arytenoid muscle, and behind the cricoid cartilage, with the recurrent laryngeal nerve. Behind the internal carotid it gives off the *external laryngeal branch*, which sends a branch to the pharyngeal plexus, and then descends, to supply the inferior constrictor and crico-thyroid muscles and thyroid gland, and communicates by two or three branches with the recurrent laryngeal and sympathetic nerves.

Mr. John Hilton, demonstrator of anatomy in Guy's Hospital, who has made some able dissections of the nerves of the larynx, of which we refer the student to a masterly description in the 2nd. vol. of the Guy's Hospital Reports, concludes that the superior laryngeal nerve is the *nerve of sensation* to the larynx, being distributed solely (with the exception of its external laryngeal branch) to the mucous membrane, cellular tissue, and glands. If this fact be taken in connection with the observations of Sir Astley Cooper, and the dissections of the origin of the nerve by Mr. Edward Cock, we shall perceive that, both in the ganglionic origin of the nerve, and in its distribution, we have striking evidence of its sensitive function. The recurrent, or inferior laryngeal nerve, is the proper motor nerve, and is distributed to the muscles of the larynx.

The *cardiac* branches, two or three in number, arise from the pneumogastric in the lower part of the neck, and cross the lower part of the common carotid, to communicate with the cardiac branches of the sympathetic, and with the great cardiac plexus.

The *recurrent laryngeal*, or inferior laryngeal nerve, curves around the subclavian artery on the right, and the arch of the aorta on the left side. It ascends in the groove between the trachea and œsophagus, and piercing the lower fibres of the inferior constrictor muscle, enters the larynx close to the articulation of the inferior cornu of the thyroid with the cricoid cartilage. It is distributed to all the muscles of the larynx, with the exception of the crico-thyroid, and communicates with the superior laryngeal nerve. As it curves around the subclavian artery and aorta, it gives branches to the heart and root of the lungs; and, as it ascends the neck, it distributes filaments to the

œsophagus and trachea, and communicates with the external laryngeal nerve and sympathetic.

The *anterior pulmonary* branches are distributed upon the anterior aspect of the root of the lungs, forming, with branches from the great cardiac plexus, the *anterior pulmonary plexus*.

The *posterior pulmonary* branches, more numerous than the anterior, are distributed upon the posterior aspect of the root of the lungs, and are joined by branches from the great cardiac plexus, forming the *posterior pulmonary plexus*.

Upon the œsophagus the two nerves divide into numerous branches which communicate with each other and constitute the *œsophageal plexus* which completely surrounds the cylinder of the œsophagus, and accompanies it to the cardiac orifice of the stomach.

The *gastric* branches are the terminal filaments of the two pneumo-gastric nerves; they are spread out upon the anterior and posterior surfaces of the stomach, and are likewise distributed to the omentum, spleen, pancreas, liver, and gall-bladder, and communicate, particularly the right nerve, with the solar plexus.

The SPINAL ACCESSORY NERVE arises by several filaments from the respiratory tract as low down as the fourth or fifth cervical nerve, and ascends behind the ligamentum denticulatum, and between the anterior and posterior roots of the spinal nerves, to the foramen lacerum posterius. It communicates in its course with the posterior root of the first cervical nerve, and soon becomes applied against the ganglion of the pneumogastric and enclosed in the same canal of dura mater. In the jugular fossa it divides into two branches; the smaller joins the pneumogastric immediately below the superior ganglion, and contributes to the formation of the pharyngeal nerve; while the larger or true continuation of the nerve passes backwards behind the internal jugular vein, and descends obliquely to the upper part of the sterno-mastoid muscle. It then pierces the sterno-mastoid and passes obliquely across the neck, communicating with the cervical nerves, and is distributed to the trapezius. The spinal accessory sends numerous branches to the sterno-mastoid in its passage through that muscle.

The pneumogastric and spinal accessory nerves together resemble a spinal nerve, the former representing the posterior root with its ganglion, and the latter an anterior root.

5th pair, TRIFACIAL (trigeminus). — This nerve is analogous to the spinal nerves in its origin by two roots from the anterior and posterior columns of the spinal cord, and in the existence of a ganglion on the posterior root. Hence it ranges with the spinal nerves, and is considered as the cranial spinal nerve.

It arises by two roots, an *anterior root*, of small size, from the *corpus pyramidale*, and a *posterior root*, larger than the anterior, from the corpus restiforme. The two roots pass forwards through the pons Varolii to the anterior border of the crus cerebelli where the nerve makes its appearance on the brain. In this situation it consists of

seventy or eighty filaments held together by pia mater. The nerve then passes through an oval opening in the border of the tentorium, near to the extremity of the petrous bone, and spreads out into a large semilunar ganglion — the Casserian. If the ganglion be turned over, it will be seen that the anterior root lies against its under surface without having any connection with it, and may be traced onwards to the inferior maxillary nerve. The Casserian ganglion divides into three branches, the ophthalmic, superior maxillary, and inferior maxillary.

The OPHTHALMIC NERVE arises from the upper angle of the Casserian ganglion, beneath the dura mater, and passes forwards through the outer wall of the cavernous sinus, lying externally to the other nerves, and divides into three branches. Previously to its division, it gives off a small *recurrent nerve*, that passes backwards with the recurrent branch of the fourth nerve between the two layers of the tentorium to the lining membrane of the lateral sinus.

The *Branches* of the ophthalmic nerve are, the—

> Frontal,
> Lachrymal,
> Nasal.

The *frontal* nerve mounts above the levator palpebræ, and runs forward, resting upon that muscle, to the supra-orbital foramen, through which it escapes upon the forehead, and supplies the integument of that region.

It gives off one small branch, the *supra-trochlear*, which passes inwards above the pulley of the superior oblique muscle, and is distributed to the integument at the inner angle of the eye and root of the nose.

The *lachrymal* nerve, the smallest of the three branches of the ophthalmic receives a filament from the fourth nerve in the cavernous sinus, and passes outwards along the upper border of the external rectus muscle to the lachrymal gland where it divides into two branches. The superior branch passes over the gland and through a foramen in the malar bone, and is distributed upon the cheek, communicating with the temporo-malar and facial nerves. The inferior branch supplies the lower surface of the gland, and terminates in the integument of the upper lid communicating with the facial nerve.

The *nasal* nerve passes forwards between the two heads of the external rectus muscle, crosses the optic nerve in company with the ophthalmic artery, and enters the anterior ethmoidal foramen immediately above the internal rectus. It then traverses the upper part of the ethmoid bone to the cribriform plate, and passes downwards through the most anterior of its foramina into the nose, where it divides into two branches, *one* supplying the mucous membrane, near the anterior openings of the nares ; the *other*, passing out between the fibro-

Fig. 128.*
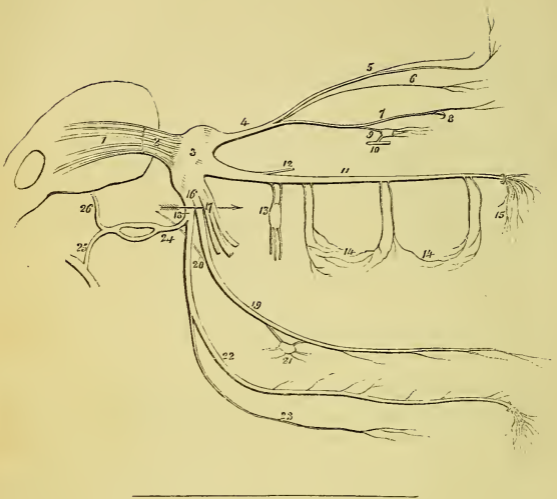

* A diagram, showing the fifth pair of nerves with its branches.
1. The origin of the nerve by two roots. 2. The nerve escaping from
the crus cerebelli. 3. The Casserian ganglion. 4. Its ophthalmic
division. 5. The frontal nerve, giving off the supra-trochlear branch,
and escaping on the forehead through the supra-orbital foramen. 6.
The lachrymal nerve. 7. The nasal nerve; passing at 8 through the
anterior ethmoidal foramen, and giving off the infra-trochlear branch.
9. The communication of the nasal nerve with the ciliary ganglion.
10. A small portion of the third nerve with which the ganglion is
seen communicating; the ganglion gives off the ciliary branches from
its anterior aspect. 11. The superior maxillary nerve. 12. Its
orbital branch. 13. The two branches communicating with Meckel's
ganglion; the three branches given off from the lower part of the
ganglion are the posterior palatine nerves. 14, 14. The superior
dental nerves, posterior, middle, and anterior. 15. The infra-orbital
branches distributed upon the cheek. 16. The inferior maxillary
nerve. 17. Its anterior or muscular trunk. 18. The posterior
trunk; the two divisions are separated by an arrow. 19. The

cartilages, is distributed to the integument at the extremity of the nose.

The *Branches* of the nasal nerve within the orbit are, the ganglionic, ciliary, and infra-trochlear; in the nose it gives one or two filaments to the anterior ethmoidal cells and frontal sinus. The *ganglionic branch* passes obliquely forwards to the superior angle of the ciliary ganglion forming its superior or long root. The *ciliary branches* are one or two filaments which are given off by the nasal as it crosses the optic nerve. They pierce the posterior part of the sclerotic and pass between that tunic and the choroid, to be distributed to the iris. The *infra-trochlear* is given off just as the nerve is about to enter the anterior ethmoidal foramen. It passes along the superior border of the internal rectus to the inner angle of the eye, where it communicates with the supra-trochlear nerve, and supplies the lachrymal sac, caruncula lachrymalis, conjunctiva, and inner angle of the orbit.

The SUPERIOR MAXILLARY NERVE proceeds from the middle of the Casserian ganglion; it passes forwards through the foramen rotundum, crosses the spheno-maxillary fossa, and enters the canal in the floor of the orbit, along which it runs to the infra-orbital foramen. Emerging on the face, beneath the levator labii superioris muscle, it divides into a leash of branches, which are distributed to the muscles and integument of the cheek, forming a plexus with the facial nerve.

The *Branches* of the superior maxillary nerve are divisible into three groups:—1. Those which are given off in the spheno-maxillary fossa. 2. Those in the infra-orbital canal; and 3. Those on the face. They may be thus arranged:—

Spheno-maxillary fossa,	Orbital, Two from Meckel's ganglion, Posterior dental.
Infra-orbital canal,	Middle dental, Anterior dental.
On the face,	Muscular, Cutaneous.

The *orbital* branch enters the orbit through the spheno-maxillary fissure, and divides into two branches; *lachrymal*, which ascends along the outer wall of the orbit to the lachrymal gland, and communicates with the lachrymal nerve; *temporo-malar*, which passes forwards and divides into two branches, one piercing the malar bone, is

---

gustatory nerve. 20. The chorda tympani joining it at an acute angle. 21. The submaxillary ganglion. 22. The inferior dental nerve. 23. Its mylo-hyoidean branch. 24. The auricular nerve, dividing behind the articulation of the lower jaw, to reunite and form a single trunk. 25. Its branch of communication with the facial nerve. 26. Its temporal branch.

distributed to the integument of the cheek, communicating with the facial nerve ; the other escaping through the outer wall of the orbit supplies the temporal muscle and integument in the temporal region, and communicates with the temporal, anterior auricular, and facial nerves.

The *two branches* from Meckel's ganglion ascend from that body to join the nerve, as it crosses the spheno-maxillary fossa.

The *posterior dental* branches pass through small foramina, in the posterior surface of the superior maxillary bone, and supply the posterior teeth.

The *middle* and *anterior dental* branches descend to the teeth, the former beneath the lining membrane of the antrum, the latter through distinct canals in the walls of the bone.

The *muscular* and *cutaneous branches* are the terminating filaments of the nerve ; they supply the muscles and integument of the cheek, and form an intricate plexus with branches of the facial nerve.

The INFERIOR MAXILLARY NERVE proceeds from the inferior angle of the Casserian ganglion ; it is the largest of the three divisions of the fifth nerve, and is augmented in size by the anterior or motor root which passes behind the ganglion, and unites with the inferior maxillary as it escapes through the foramen ovale. Emerging at the foramen ovale the nerve divides into two trunks, external and internal, which are separated from each other by the external pterygoid muscle.

The *external trunk* into which may be traced the whole of the motor root, immediately divides into five branches which are distributed to the muscles of the temporo-maxillary region ; they are—

The *masseteric*, which crosses the sigmoid notch with the masseteric artery to the masseter muscle.

Temporal, two branches passing between the upper border of the external pterygoid muscle and the temporal bone to the temporal muscle.

Buccal, a large branch which pierces the fibres of the external pterygoid, to reach the buccinator muscle.

External pterygoid, to the external pterygoid muscle.

Internal pterygoid, to the internal pterygoid muscle.

The *internal trunk* divides into three branches—

> Gustatory,
> Inferior dental,
> Anterior auricular.

The GUSTATORY NERVE descends between the two pterygoid muscles to the side of the tongue, where it becomes flattened, and divides into numerous filaments, which are distributed to the papillæ and mucous membrane.

Relations. — It lies at first between the two pterygoid muscles, next between the internal pterygoid and ramus of the jaw, then

between the stylo-glossus muscle and submaxillary gland ; lastly, it runs along the side of the tongue, resting upon the hyo-glossus muscle, and covered in by the mylo-hyoideus and mucous membrane.

The gustatory nerve while between the two pterygoid muscles, receives a branch from the inferior dental ; lower down it is joined at an acute angle by the chorda tympani which passes downwards in the sheath of the gustatory to the submaxillary gland, where it unites with the submaxillary ganglion. On the hyo-glossus muscle some branches of communication are sent to the lingual, and in the course of the nerve several small branches to surrounding parts.

The INFERIOR DENTAL NERVE passes downwards with the inferior dental artery, between the internal lateral ligament and the ramus of the lower jaw to the dental foramen. It then runs along the canal in the inferior maxillary bone, distributing branches to the teeth, and divides into two branches, incisive and mental. The *incisive* branch passes forwards, to supply the incisive teeth : and the *mental* branch escapes through the mental foramen, to be distributed to the muscles and integument of the chin, and communicate with the facial nerve.

It gives off but one branch, the *mylo-hyoidean*, which leaves the nerve just as it is about to enter the dental foramen. This branch pierces the insertion of the internal lateral ligament, and descends along a groove in the bone to the external surface of the mylo-hyoid muscle, to which it is distributed.

The ANTERIOR AURICULAR NERVE passes directly backwards behind the articulation of the lower jaw, against which it rests. In this situation it divides into two branches, which reunite, and form a kind of plexus. From the plexus two branches are given off — *one*, to communicate with the facial nerve in the parotid gland. The *other*, or *temporal branch*, ascends upon the root of the zygoma in front of the external ear, and is distributed to the pinna, the meatus, and the integument of the temple, communicating with the temporo-malar and facial nerves.

SPINAL NERVES.

There are thirty-one pairs of spinal nerves, each arising by two roots, an anterior or motor root, and a posterior or sensitive root.

The anterior roots arise from a narrow white line upon the anterior columns of the spinal cord, and gradually approach towards the anterior longitudinal sulcus as they descend.

The posterior roots, more regular than the anterior, arise from a narrow grey band formed by the internal grey substance of the cord. They are larger, and the filaments of origin more numerous than those of the anterior roots. A ganglion is found upon each of the posterior roots in the intervertebral foramina. The first cervical nerve forms an exception to these characters. Its posterior root is smaller than the

anterior ; there is frequently no ganglion upon it, and it often joins in whole or in part with the spinal accessory nerve.

After the formation of the ganglion, the two roots unite, and constitute a spinal nerve, which escapes through the intervertebral foramen, and divides into an anterior branch, for the supply of the front half of the body, and a posterior branch, for the posterior half.

The anterior branches, with the exception of the two first cervical nerves, are larger than the posterior; an arrangement which is proportioned to the larger extent of surface they are required to supply.

The *spinal nerves* are divided into—

Cervical	.	.	.	.	8 pairs
Dorsal	.	.	.	.	12
Lumbar	.	.	.	.	5
Sacral	.	.	.	.	6

The *cervical nerves* pass off transversely from the spinal cord ; the *dorsal* are oblique in their direction ; and the *lumbar* vertical, and form the large assemblage of nerves at the termination of the cord called *cauda equina.*

The CERVICAL NERVES increase in size from above downwards ; the first (sub-occipital) passes out of the spinal canal between the occipital bone and the atlas ; and the last, between the last cervical and first dorsal vertebra. Each nerve, at its escape from the intervertebral foramen, divides into an anterior and posterior branch. The anterior branches of the four upper cervical nerves form the *cervical plexus;* the posterior branches, the *posterior cervical plexus.*

The anterior branches of the four inferior cervical and first dorsal form the brachial plexus.

The CERVICAL PLEXUS is formed by loops of communication which pass from one nerve to another : the communicating branch between the first and second nerves is very small ; the others have several communicating branches which are of larger size. The plexus rests upon the levator anguli scapulæ and posterior scalenus muscles.

The branches of the cervical plexus may be arranged into three groups, superficial ascending, superficial descending ; and deep :—

Superficial
{
 Ascending. { Superficialis colli,
 Auricularis magnus,
 Occipitalis minor.
 Descending. { Acromiales,
 Claviculares.

Deep
{
 Communicating branches,
 Muscular,
 Communicans noni,
 Phrenic.

The *superficialis colli* crosses the sterno-mastoid muscle obliquely

and divides into two branches ; *one* is distributed to the integument on the side of the neck, the *other* ascends to the submaxillary region, and forms a plexus with the cervical branches of the facial nerve.

The *auricularis magnus*, the largest of the three, curves around the posterior border of the sterno-mastoid, and ascends by the side of the external jugular vein to the parotid gland, where it divides into two branches, one of which supplies the integument of the posterior, the other of the anterior aspect of the pinna and side of the face. It communicates with the facial nerve.

The *occipitalis minor* ascends along the posterior border of the sterno-mastoid muscle, and is distributed to the integument on the posterior part of the head.

The *acromiales* and *claviculares* are several large branches which descend over the clavicle, and are distributed to the integument of the chest and shoulder.

The *communicating branches* are filaments of communication with the sympathetic, the pneumogastric, and lingual nerves. The three first cervical nerves send branches to the first cervical ganglion, the fourth sends a branch to the trunk of the sympathetic, or to the middle cervical ganglion.

The *muscular branches* are distributed to the muscles of the neck.

The *communicans noni* is a long slender branch formed by filaments from the second and third cervical nerve : it descends and forms a loop with the descendens noni over the sheath of the carotid vessels.

The *phrenic nerve* is formed by filaments from the third, fourth, and fifth cervical nerves, receiving also a branch from the sympathetic. It descends to the root of the neck, resting upon the scalenus anticus muscle, then crosses the first portion of the subclavian artery, and enters the chest between it and the subclavian vein. Within the chest it passes through the middle mediastinum, between the pleura and pericardium to the diaphragm to which it is distributed, and communicates in the abdomen with the phrenic and solar plexus, and on the right side with the hepatic plexus. The left phrenic nerve is rather longer than the right, from the inclination of the heart to the left side.

POSTERIOR CERVICAL PLEXUS. — The posterior branches of the first, second, and third cervical nerves, form loops of communication with each other beneath the complexus muscle, and constitute the posterior cervical plexus. All the branches of the *posterior cervical plexus* are distributed to the muscles on the back part of the neck, with the exception of a large ascending branch of the second cervical nerve, the *occipitalis major*. This nerve pierces the complexus, and ascends with the occipital artery, to be distributed to the integument on the posterior part of the head. The posterior branches of the other cervical nerves are small, and supply the muscles of the back part of the neck.

AXILLARY PLEXUS.

The *axillary plexus* of nerves is formed by communications between the anterior branches of the four last cervical and first dorsal nerves. The plexus is broad in the neck, but narrows as it approaches the axillary artery, lying at first external to that vessel, then getting behind it, and at about the middle of the axilla completely surrounding it. At this point it divides into its six ultimate branches.

Its *branches* may be arranged into two groups, humeral and descending,—

Humeral Branches.	*Descending Branches.*
Short thoracic,	External cutaneous,
Long thoracic,	Internal cutaneous,
Supra-scapular,	Median,
Subscapular.	Ulnar,
	Musculo-spiral,
	Circumflex.

The *short thoracic nerves,* two or three in number, are distributed to the muscles and integument of the upper part of the thorax accompanying the superior and inferior thoracic arteries.

The *long thoracic* (external respiratory of Bell) is a long branch arising from the fourth and fifth cervical nerves, immediately after their escape from the intervertebral foramina. It passes down behind the plexus and upon the side of the chest, resting on the serratus magnus muscle, to which it is distributed.

The *supra-scapular nerve* passes backwards to the notch in the superior border of the scapula, through which it emerges into the supraspinous fossa, supplying the supra-spinatus and neighbouring muscles.

The *subscapular nerves* are three in number ; they pass inwards, and supply the subscapularis muscle. One of them, larger than the others, accompanies the subscapular artery, and distributes branches to the adjoining muscles.

The terminal branches of the plexus are arranged in the following order : the external cutaneous, and one head of the median to the outer side of the artery ; the other head of the median, internal cutaneous, and ulnar, upon its inner side ; and the circumflex and musculo-spiral behind.

The EXTERNAL CUTANEOUS NERVE (musculo-cutaneous, perforans Casserii) pierces the coraco-brachialis muscle, then passes between the biceps and brachialis anticus, to the outer side of the bend of the elbow, where it perforates the fascia, and divides into branches, which run behind the median cephalic vein, and supply the integument on the outer side of the fore-arm as far as the hand. It communicates on the fore-arm with branches of the internal cutaneous.

The INTERNAL CUTANEOUS NERVE is one of the internal and smallest of the branches of the axillary plexus : it pierces the fascia immediately below the axilla, and runs down the inner side of the

upper arm, to the bend of the elbow, where it divides into several branches, which pass *in front* of the median basilic vein, and are distributed to the integument on the inner side of the fore-arm as far as the hand, communicating in their course with branches of the external cutaneous.

Fig. 129.*

* The axillary plexus of nerves with its branches and their distribution. 1. The axillary plexus. 2. The short thoracic nerves. 3. The long thoracic or external respiratory of Bell. 4. The phrenic nerve. 5. The suprascapular nerve. 6. The subscapular nerves. 7. The external cutaneous nerve. 8. The point at which it pierces the coraco-brachialis muscle. 9. The internal cutaneous nerve ; the point at which it pierces the deep fascia. 10. The origin of the median nerve by two heads. 11. The bend of the elbow where the median passes between the two heads of the pronator radii teres, and of the flexor sublimis digitorum. 12. Its muscular branches. 13. Its anterior interosseous branch. 14. The point at which the nerve passes beneath the annular ligament and divides into five terminal branches. 15. The ulnar nerve giving off several muscular branches to the triceps. 16. The point at which it passes between the two heads of the flexor carpi ulnaris. 17. Its dorsal branch. 18. The termination of the nerve, dividing into a superficial and deep palmar branch. 19. The musculo-spiral nerve. 20. Muscular branches. 21. Spiral cutaneous nerve. 22. The posterior interosseous nerve piercing the supinator brevis muscle. 23. The radial nerve. The two last nerves are the terminal branches of the musculo-spiral. 24. The point at which the radial nerve pierces the deep fascia. 25. The circumflex nerve.
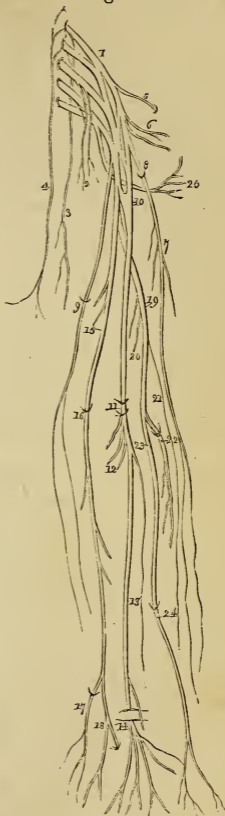

The MEDIAN NERVE has received its name from taking a course along the middle of the arm to the palm of the hand ; it is, therefore, intermediate in position, between the radial and ulnar nerves. It commences by two heads, which embrace the axillary artery ; lies at first to the outer side of the brachial artery, which it crosses at its middle ; and descends on its inner side to the bend of the elbow. It then passes between the two heads of the pronator radii teres and flexor sublimis digitorum muscles, and runs down the fore-arm, between the flexor sublimis and profundus, and beneath the annular ligament, into the palm of the hand.

The *Branches* of the median nerve are,—

   Muscular,   Superficial palmar,
   Anterior interosseus, Digital.

The *muscular branches* are distributed to the muscles on the anterior aspect of the fore-arm.

The *anterior interosseous* is a large branch accompanying the anterior interosseous artery, and supplying the deep layer of muscles in the fore-arm. It passes beneath the pronator quadratus muscle, and pierces the interosseous membrane near to the wrist. On reaching the posterior aspect of the wrist, it joins a large and remarkable ganglion, which gives off a number of branches for the supply of the joint.

The *superficial palmar branch* arises from the median nerve immediately above the annular ligament, and is distributed to the integument in the palm of the hand.

The *digital branches* are five in number ; two pass outwards to the thumb ; one to the radial side of the index finger ; one subdivides for the supply of the adjoining sides of the index and middle fingers ; and the remaining one, for the supply of the adjoining sides of the middle and ring fingers.

The ULNAR NERVE runs down the inner side of the arm, to the groove between the internal condyle and olecranon, resting upon the internal head of the triceps, and accompanied by the inferior profunda artery. At the elbow it is superficial, and supported by the inner condyle, against which it is easily compressed, giving rise to the thrilling sensation along the inner side of the fore-arm and little finger, ascribed to striking the " funny bone." It then passes between the two heads of the flexor carpi ulnaris and descends along the inner side of the fore-arm, crosses the annular ligament, and divides into two branches, superficial and deep palmar. At the commencement of the middle third of the fore-arm, it becomes applied against the artery, and lies to its ulnar side, as far as the hand.

The *Branches* of the ulnar nerve are,—

   Muscular in the upper arm, Superficial palmar,
   Muscular in the fore-arm,   Deep palmar.
   Dorsal branch.

The *muscular branches* in the upper arm are a few filaments distributed to the triceps.

The *muscular branches* in the fore-arm supply the muscles on its inner side.

The *dorsal branch* passes beneath the tendon of the flexor carpi ulnaris, at the lower third of the fore-arm, and divides into branches which supply two fingers and a half on the posterior aspect of the hand, and communicate with the radial nerve.

The *superficial palmar branch* divides into four filaments, which are distributed to the ulnar border of the hand, to the ulnar side of the little finger, to the adjoining borders of the little and ring fingers, and a communicating branch is sent to join the median nerve.

The *deep palmar branch* passes between the abductor and flexor minimi digiti, to the deep palmar arch, supplying all the deep parts in the palm of the hand.

The MUSCULO-SPIRAL NERVE is the largest branch of the plexus; it winds around the humerus in the spiral groove, accompanied by the superior profunda artery, to the space between the brachialis anticus and supinator longus muscles, and thence onwards to the bend of the elbow, where it divides into two branches, the posterior interosseous and radial nerve.

The *Branches* of the musculo-spiral nerve are,—

> Muscular,
> Spiral cutaneous,
> Radial,
> Posterior interosseous.

The *muscular branches* are distributed to the triceps.

The *spiral cutaneous nerve* pierces the deep fascia immediately below the insertion of the deltoid muscle, and passes down the outer side of the fore-arm as far as the wrist. It is distributed to the integument.

The *radial nerve* runs along the radial side of the fore-arm to the commencement of its lower third; it then passes beneath the tendon of the supinator longus to the back of the wrist and hand, where it supplies two fingers and a half, and communicates with the dorsal branch of the ulnar nerve. It gives off a few branches to the muscles on the radial side of the fore-arm.

In the upper third of the fore-arm it lies beneath the border of the supinator longus muscle. In the middle third it is in relation with the radial artery, lying to its outer side. It then quits the artery, and passes beneath the tendon of the supinator longus, to reach the back of the hand.

The *posterior interosseous nerve* separates from the radial at the bend of the elbow, pierces the supinator brevis muscle, and emerges from its lower border on the posterior aspect of the fore-arm, where it divides into branches which supply the whole of the muscles on the

posterior aspect of the fore-arm. One branch, longer than the rest, descends to the posterior part of the wrist-joint, and forms a large gangliform swelling (the common character of nerves which supply joints), from which numerous branches are distributed to the wrist-joint.

The CIRCUMFLEX NERVE passes over the border of the subscapularis muscle, and winds around the neck of the humerus, with the posterior circumflex artery, supplying the deltoid muscle and shoulder-joint.

DORSAL NERVES.

The dorsal nerves are twelve in number on each side; the first appears between the first and second dorsal vertebræ, and the last between the twelfth dorsal and first lumbar. Each nerve, as soon as it has escaped from the intervertebral foramen, divides into two branches, a dorsal branch and the true intercostal nerve.

The *dorsal branches* pass directly backwards between the transverse processes of the vertebræ, and are distributed to the muscles of the back.

The *intercostal nerve* receives one or two filaments from the adjoining ganglion of the sympathetic, and passes forwards in the intercostal space with the intercostal vessels, lying below the vein and artery. At the termination of the true ribs, the nerves pierce the intercostal and pectoral muscles, and are distributed to the integument of the mamma and front of the chest. Those which are situated between the false ribs pass behind the costal cartilages, and between the transversalis and obliquus internus muscles, and supply the rectus and the integument on the front of the abdomen. The first and last dorsal nerves are exceptions to this distribution. The anterior branch of the first dorsal nerve divides into two branches; a smaller, which takes the course of the intercostal space; and a larger, which crosses obliquely the neck of the first rib, to join the brachial plexus. The last dorsal nerve, next in size to the first, sends a branch of communication to the first lumbar nerve, to assist in forming the lumbar plexus.

The *branches* of each intercostal nerve are *muscular* to the intercostal and neighbouring muscles, and a *cutaneous* branch, which is given off at about the middle of the arch of the rib. The first dorsal nerve has no cutaneous branch. The cutaneous branches of the second and third intercostal nerves are named, from their origin and distribution, *intercosto-humeral*. They pierce the external intercostal muscle, and are distributed to the axilla and integument on the inner side of the arm. That from the second intercostal nerve is the largest, and extends along the upper arm as far as the elbow. It is sometimes called the nerve of Wrisberg.

The *cutaneous branches* of the intercostal nerves pierce the external intercostal muscle, and divide into two branches; the anterior pass through the serratus magnus and obliquus externus, and the posterior

through the latissimus dorsi to the integument on the side of the trunk.

The cutaneous branch of the last dorsal nerve is remarkably large ; it pierces the internal and external oblique muscles, crosses the crest of the ilium, and is distributed to the integument of the gluteal region.

LUMBAR NERVES.

There are five pairs of lumbar nerves, of which the first makes its appearance between the last dorsal and first lumbar vertebra, and the last between the fifth lumbar and the base of the sacrum. The *anterior* branches increase in size from above downwards, and form the lumbar plexus. The *posterior* branches diminish from above downwards ; they form loops of communication with each other, and are distributed to the muscles of the lumbar region, and to the integument over the sacrum.

The *lumbar plexus* is formed by the anterior branches of the last dorsal and four upper lumbar nerves. The posterior branches passing backwards, to be distributed to the muscles and integument of the the loins. The anterior branches increase in size from above downwards, and the posterior diminish in like proportion. The plexus is connected by communicating branches passing from one nerve to the other at their exit from the intervertebral foramina ; besides which, each trunk receives one or two filaments from the lumbar ganglia of the sympathetic.

The *Branches* of the *lumbar plexus* are the —

> Musculo-cutaneous,
> External cutaneous,
> Genito-crural,
> Crural,
> Obturator.

The *musculo-cutaneous nerves*, two in number, proceed from the first lumbar nerve. They cross the quadratus lumborum muscle; and, piercing the transversalis, divide into two branches ; a *cutaneous branch*, which passes through the muscle, and is distributed to the integument over the hip and buttock ; and a *muscular branch*, which winds along the crest of the ilium, and is distributed to the abdominal muscles, lying first between the transversalis and internal oblique, and then between the internal and the external oblique muscle. The *superior nerve*, after piercing the fibres of the internal oblique muscle, passes through the external ring with the spermatic cord, and is distributed to the scrotum ; hence it is often called *ilio-scrotal.* The inferior nerve supplies the abdominal muscles.

The *external cutaneous nerve* (inguino-cutaneous) proceeds from the second lumbar nerve. It pierces the posterior fibres of the psoas muscle; and crossing the iliacus obliquely to the anterior superior

spinous process of the ilium, passes into the thigh beneath Poupart's ligament. It then pierces the fascia lata at about two inches below the anterior superior spine of the ilium, and divides into two sets of branches, one of which crosses the tensor vaginæ femoris muscle to the outer and posterior side of the thigh; the other, consisting of two or three

Fig. 130.*
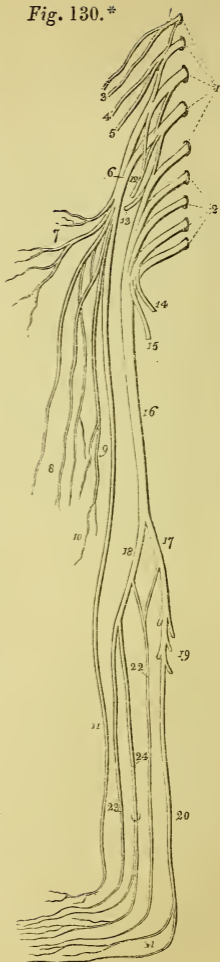

* The lumbar and sacral plexuses, with the nerves of the lower extremity. 1. The five lumbar nerves; the four superior, with a branch from the last dorsal, form the lumbar plexus. 2. The four upper sacral nerves which, with the last lumbar, form the sacral plexus. 3. The two musculo-cutaneous nerves, branches of the first lumbar nerve. 4. The external cutaneous nerve. 5. The genito-crural nerve. 6. The crural, or femoral nerve. 7. Its muscular branches. 8. Its cutaneous branches, middle cutaneous. 9. Its descending, or saphenous branches. 10. The short saphenous nerve. 11. The long, or internal saphenous. 12. The obturator nerve. 13. The gluteal nerve; a branch of the last lumbar, or lumbo-sacral nerve. 14. The internal pudic nerve. 15. The lesser ischiatic nerve. 16. The greater ischiatic nerve. 17. The popliteal nerve. 18. The peroneal nerve. 19. The muscular branches of the popliteal. 20. The posterior tibial nerve; dividing at 21, into the two plantar nerves. 22. The external saphenous nerve, formed by the union of the communicans poplitei and communicans peronei. 23. The anterior tibial nerve. 24. The musculo-cutaneous nerve, piercing the deep fascia, and dividing into two cutaneous branches, for the supply of the dorsum of the foot.

nerves, is distributed along the external and anterior border of the thigh, as far as the knee.

The *genito-crural* proceeds also from the second lumbar nerve. It traverses the psoas magnus from behind forwards, and runs down on its anterior surface to near Poupart's ligament, where it divides into two branches; *genital*, which passes through the internal abdominal ring, and is distributed to the spermatic cord; and *crural*, which pierces the fascia lata at about four inches below Poupart's ligament, and supplies the integument on the inner side of the thigh.

The CRURAL, or FEMORAL NERVE, is the largest of the divisions of the lumbar plexus; it is formed by the union of branches from the second, third, and fourth lumbar nerves, and, emerging from beneath the psoas muscle, passes downwards in the groove between it and the iliacus, and beneath Poupart's ligament into the thigh, where it divides into branches. At Poupart's ligament it is separated from the femoral artery by the breadth of the psoas muscle, which at this point is scarcely more than half an inch in diameter, and by the iliac fascia, beneath which it lies.

The *branches* of the crural nerve are, some muscular twigs to the psoas and iliacus muscles, and in the thigh, the

> Cutaneous,
> Muscular,
> Long saphenous nerve,
> Short saphenous nerve.

The *cutaneous branches* are three or four in number; they pierce the fascia lata, and are distributed to the integument on the front and inner side of the thigh, forming the middle and internal cutaneous nerves. Two of these nerves generally pass through the sartorius muscle before becoming cutaneous.

The *muscular branches* supply the muscles of the front and outer side of the thigh.

The *long saphenous* nerve inclines inwards to the sheath of the femoral vessels, and entering the sheath, accompanies the femoral artery to the tendinous canal formed by the adductor longus and vastus internus muscles. It then quits the artery, and, passing between the tendons of the sartorius and gracilis, descends along the inner side of the leg with the internal saphenous vein, crosses in front of the inner ankle, and is distributed to the integument on the inner side of the foot as far as the great toe.

The *short saphenous nerve* also inclines inwards to the sheath of the femoral vessels, and descends upon the sheath to the vastus internus muscle to which it is distributed.

The *obturator nerve* is formed by a branch from the third, and another from the fourth lumbar nerve. The nerve runs along the inner border of the brim of the pelvis, to the obturator foramen, where it

joins the obturator artery.   Having escaped from the pelvis, it divides into two branches—*anterior*, which passes in front of the adductor brevis, supplying that muscle, the pectineus, and adductor longus, and sending a branch downwards to join the long saphenous nerve ; and a *posterior* branch which passes downwards behind the adductor brevis, supplying it, the obturator externus, and the adductor magnus.

SACRAL NERVES.

There are six pairs of sacral nerves ; the first escapes from the vertebral canal through the first sacral foramina, and the two last between the sacrum and coccyx.   The posterior sacral nerves are small and pass through the posterior sacral foramina ; they form loops of communication with each other previously to their distribution to the integument of the sacral and gluteal region.   The anterior branches diminish in size from above downwards ; the three first, with one branch of the fourth, unite to form the sacral plexus ; the descending branch of the fourth, and the two last sacral, supply the muscles and integument of the anal region.

The *sacral plexus* is formed by the lumbo-sacral, and by the anterior branches of the four upper sacral nerves, and receives filaments from the sacral ganglia of the sympathetic.   The *lumbo-sacral* nerve is a large branch of communication between the lumbar and sacral plexus ; it consists of the whole of the anterior portion of the fifth nerve, and of a branch from the fourth, and gives off the gluteal nerve.   The plexus is in relation behind with the pyriformis muscle, and in front with the pelvic fascia, and with the branches of the internal iliac artery.

The *branches* of the sacral plexus are, the internal or visceral, which are distributed to the muscles, forming the parietes of the pelvis, and to the pelvic viscera ; viz. to the bladder, prostate gland, uterus, vagina, rectum, &c., and communicate very freely with the termination of the hypogastric plexus ; and the *external*, which are four in number —

> Gluteal,
> Internal pudic,
> Lesser ischiatic,
> Greater ischiatic.

The *gluteal nerve* is a branch of the lumbo-sacral ; it passes out of the pelvis with the gluteal artery, through the great sacro-ischiatic foramen, and divides into branches which take the course of the branches of the gluteal artery, and supply the gluteus medius and minimus, and tensor vaginæ femoris muscles.

The *internal pudic nerve* passes out of the pelvis through the great sacro-ischiatic foramen below the pyriformis muscle, and follows the course of the internal pudic artery. In its course beneath the obturator fascia, the nerve lies below the artery, and gives off filaments with each branch of that vessel. It is distributed to the perineum and external organs of generation.

The *lesser ischiatic nerve* passes out of the pelvis through the great sacro-ischiatic foramen below the pyriformis muscle, and divides into muscular and cutaneous branches. The muscular branches — *inferior gluteal*—are distributed to the gluteus maximus. The cutaneous branches are two in number ; one, the *perineo-cutaneous*, curves around the tuberosity of the ischium, and divides into a perineal branch which supplies the integument of the perineum and scrotum, and a cutaneous branch which passes down the inner side of the thigh as far as the knee; the other, the *middle posterior cutaneous* nerve, divides into filaments which are distributed to the integument on the posterior part of the thigh as far as the middle of the calf of the leg.

The GREAT ISCHIATIC NERVE is the largest nervous cord in the body; it is formed by the sacral plexus, or rather it is a prolongation of the plexus, and at its exit from the great sacro-ischiatic foramen beneath the pyriformis muscle, measures three quarters of an inch in breadth. It descends through the middle of the space between the trochanter major and tuberosity of the ischium, and along the posterior part of the thigh to about its lower third, where it divides into two large terminal branches, popliteal and peroneal. This division sometimes takes place at the plexus, and the two nerves descend together side by side; occasionally they are separated at their commencement by a part or the whole of the pyriformis muscle. The nerve in its course down the thigh rests upon the gemellus superior, tendon of the obturator internus, gemellus inferior, quadratus femoris, and adductor magnus muscle, and is covered in by the gluteus maximus, and the flexor muscles of the leg.

The *branches* of the great ischiatic nerve, previously to its division, are *muscular*, to the muscles in its course, and an *articular* branch, which descends to the knee-joint.

The POPLITEAL NERVE passes through the middle of the popliteal space, from the division of the great ischiatic nerve to the lower border of the popliteus muscle, where it passes with the artery beneath the arch of the soleus, and becomes the posterior tibial nerve. It is superficial in the whole of its course, and lies externally to the vein and artery.

The *branches* of the popliteal nerve are muscular or sural, which are distributed to the muscles of the calf; and the *communicans poplitei*, which unites with a similar branch, *communicans peronei*, from the peroneal nerve, to form the external saphenous nerve.

The *external saphenous nerve* is formed by the union of two branches, *communicans poplitei*, and *communicans peronei*, from the

two divisions of the great ischiatic nerve. The nerve thus formed pierces the deep fascia below the fleshy part of the gastrocnemius muscle, and descends by the side of the external saphenous vein, and behind the outer malleolus to the external border of the foot to which its branches are distributed. It supplies the integument in the course of the vein, and communicates on the foot with the external peroneal cutaneous nerve.

The POSTERIOR TIBIAL NERVE is continued along the posterior aspect of the leg from the lower border of the popliteus muscle to the posterior part of the inner ankle, where it divides into the internal and external plantar nerves. In the upper part of its course it lies to the outer side of the posterior tibial artery; it then becomes placed superficially to that vessel, and at the ankle is again situated to its outer side.

Its *branches* are few; they are intended for the supply of the deep layer of muscles of the leg.

The *internal plantar nerve*, larger than the external, lies in the fissure between the abductor pollicis and flexor brevis digitorum muscles, and divides into four branches, which pass forwards between the first and second layers of muscles, to be distributed to the three inner toes and one side of the fourth.

The *external plantar nerve*, the smaller of the two, follows the course of the external plantar artery, to the outer border of the musculus accessorius, beneath which it sends several large muscular branches to supply the sole of the foot. It then gives branches to the outer border of the foot, and sends forwards two digital branches to supply the little toe and one half the next.

The PERONEAL NERVE descends by the side of the tendon of the biceps to the head of the fibula, pierces the origin of the peroneus longus muscle, and divides into two branches, the anterior tibial, and musculo-cutaneous. It gives off but one branch in its course, the *communicans peronei*, which unites with the communicans poplitei, to form the external saphenous nerve.

The *anterior tibial nerve* commences at the bifurcation of the peroneal, upon the head of the fibula, and passes beneath the upper part of the extensor longus digitorum, to reach the outer side of the anterior tibial artery, just as that vessel has emerged through the opening in the interosseous membrane. It descends the anterior aspect of the leg with the artery; lying at first to its outer side, and then in front of it, and near the ankle, becomes again placed to its outer side. Reaching the ankle it passes beneath the annular ligament, and accompanies the dorsalis pedis artery, supplying the dorsum of the foot and the adjoining sides of the great and second toes, and communicating with the internal peroneal cutaneous nerve.

The *branches* given off by the anterior tibial nerve, are distributed to the muscles in its course.

The *musculo-cutaneous* nerve passes downwards in the direction of

the fibula, between the peroneus longus, and extensor longus digitorum ; and at the lower third of the leg pierces the deep fascia, and divides into two peroneal cutaneous branches. In its course between the muscles it gives off several branches for their supply.

The *peroneal cutaneous* nerves pass in front of the ankle-joint, and are distributed to the integument of the foot and of the toes ; the external supplying three toes and a half, and the internal one and a half.

SYMPATHETIC SYSTEM.

THE *sympathetic system* consists of a series of ganglia, extending along each side of the vertebral column from the head to the coccyx, communicating with all the other nerves of the body, and distributing branches to all the internal organs and viscera.

It communicates with the other nerves immediately at their exit from the cranium and vertebral canal. The fourth and sixth nerves, however, form an exception to this rule; for with these it unites in the cavernous sinus ; and with the olfactory, optic, and auditory, at their ultimate expansions.

The branches of distribution accompany the arteries which supply the different organs ; and form communications around them, which are called *plexuses ;* and take the name of the artery with which they are associated : thus we have the mesenteric plexus, hepatic plexus, splenic plexus, &c. All the *internal organs* of the head, neck, and trunk, are supplied with branches from the sympathetic, and some of them exclusively ; hence it is considered a nerve of *organic life.*

It is called the *ganglionic nerve,* from the circumstance of being formed by a number of *ganglia ;* and from the constant disposition which it evinces, in its distribution, to communicate and form small knots or ganglia.

There are *six* sympathetic ganglia in the head ; viz., the *ganglion of Ribes ;* the *ciliary,* or lenticular ; the *naso-palatine,* or Cloquet's ; the *spheno-palatine,* or Meckel's ; the *submaxillary ;* and the *otic,* or Arnold's : *three* in the *neck ; superior, middle,* and *inferior : twelve* in the *dorsal region ; four* in the lumbar region ; and four or five in the *sacral region.*

Each ganglion may be considered as a *distinct centre,* giving off branches in four different directions, viz., *superior* or *ascending,* to communicate with the ganglion above ; *inferior* or *descending,* to communicate with the ganglion below ; *external,* to communicate with the spinal nerves ; and *internal,* to communicate with the sympathetic filaments of the opposite side, and to be distributed to the viscera.

Fig. 131.*
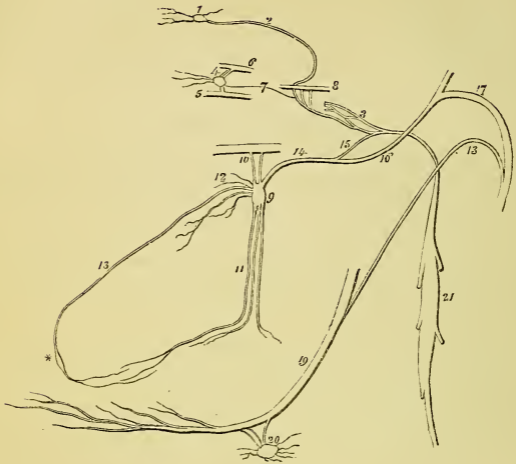

* The cranial ganglia of the sympathetic nerve. 1. The ganglion of Ribes. 2. The filament by which it communicates with the carotid plexus (3). 4. The ciliary or lenticular ganglion, giving off ciliary branches for the supply of the globe of the eye. 5. Part of the inferior division of the third nerve, receiving a short thick branch from the ganglion. 6. Part of the nasal nerve, receiving a longer branch from the ganglion. 7. A slender filament sent directly backwards from the ganglion to the sympathetic branches in the cavernous sinus. 8. Part of the sixth nerve in the cavernous sinus, receiving two branches from the carotid plexus. 9. Meckel's ganglion (spheno-palatine). 10. Its ascending branches, communicating with the superior maxillary nerve. 11. Its descending branches, the posterior palatine. 12. Its anterior branches, spheno-palatine or nasal. 13. The naso-palatine branch, one of the nasal branches. * The swelling which Cloquet imagines to be a ganglion. 14. The posterior branch of the ganglion, the Vidian nerve. 15. Its carotid branch, communicating with the carotid plexus. 16. Its petrosal branch, joining the angular

CRANIAL GANGLIA.

Ganglion of Ribes,
Ciliary, or lenticular ganglion,
Naso-palatine, or Cloquet's ganglion,
Spheno-palatine, or Meckel's ganglion,
Submaxillary ganglion,
Otic, or Arnold's ganglion.

1. The GANGLION OF RIBES is a small ganglion situated upon the anterior communicating artery, and formed by the union of the sympathetic filaments, which accompany the ramifications of the two anterior cerebral arteries. These filaments are derived from the carotid plexus at each side ; and, through their intervention, the ganglion of Ribes is brought into connection with the carotid plexus, and with the other ganglia of the sympathetic. This ganglion, though of very small size, is interesting, as being the superior point of union between the sympathetic chains of opposite sides of the body.

2. The CILIARY GANGLION (*lenticular*) is a small quadrangular flattened ganglion situated within the orbit, between the optic nerve and the external rectus ; it is in close contact with the optic nerve, and is surrounded by a quantity of fat, which renders its dissection difficult.

Its *branches of distribution* are the *ciliary*, which arise from its anterior angles by two groups ; the upper group, consisting of about four filaments ; and the lower, of five or six. They accompany the ciliary arteries in a waving course, and divide into a number of branches previously to piercing the sclerotic around the optic nerve : they supply the tunics of the eye. A small filament is said, by Tiedemann, to accompany the arteria centralis retinæ into the centre of the globe of the eye.

Its *branches of communication* are three. 1. From the posterior superior angle to the *nasal* branch of the ophthalmic nerve. 2. A short thick branch from the posterior inferior angle to the inferior division of the *third nerve*. 3. A long filament, which passes backwards to the cavernous sinus, and communicates with the *carotid plexus*.

3. The NASO-PALATINE GANGLION (Cloquet's), is a small lengthened body, situated in the naso-palatine canal. There is no difficulty in finding it in that situation, but it is still a question whether it be actually a ganglion. Arnold refuses to admit it in his plates of the

bend of the facial nerve. 17. The facial nerve. 18. The chorda tympani nerve, which descends to join the gustatory nerve. 19. The gustatory nerve. 20. The submaxillary ganglion, receiving the chorda tympani nerve from the gustatory. 21. The superior cervical ganglion of the sympathetic.

cranial nerves, and denies its existence ; Cruveilhier agrees with him in opinion. Mr. Charles Guthrie, demonstrator of anatomy in the Charing-Cross School of Medicine, has recently satisfied himself of its existence, and of its ganglionic nature.

Its *branches of distribution* are two or three small filaments to the anterior part of the palate ; *anterior palatine nerves.*

Its *branches of communication* are two long delicate filaments, which ascend upon the septum narium, beneath the mucous membrane, and pass across the posterior part of the roof of the nares, and through the spheno-palatine foramina, to terminate in the spheno-palatine ganglion at each side.

4. The SPHENO-PALATINE GANGLION (Meckel's) occupies the spheno-maxillary fossa, and is of considerable size.

Its branches are divisible into four groups : *ascending, descending, anterior* or *internal,* and *posterior.*

The *branches of distribution* are, the *internal* or *nasal,* four or five in number, which enter the nose through the spheno-palatine foramen, and supply the mucous membrane of the nares ; and the *descending* or *posterior palatine* branches, three in number, which pass downwards through the posterior palatine canal, and are distributed to the mucous membrane of the nose and antrum maxillare, to the velum palati, and to the palate.

The *branches of communication* are the *ascending* * two small branches which pass upwards to join the superior maxillary nerve; and the *posterior branch,* or *Vidian nerve.*

The *Vidian* † *nerve* passes directly backwards from the spheno-palatine ganglion, through the pterygoid or Vidian canal, to the fora-men lacerum basis cranii, where it divides into two branches, the *carotid* and *petrosal.* The *carotid branch* enters the carotid canal, and joins the carotid plexus. The *petrosal branch* enters the cranium through the foramen lacerum basis cranii, and passes backwards beneath the Casserian ganglion, and beneath the dura mater, lying in a groove upon the anterior surface of the petrous bone, to the hiatus Fallopii. Entering the hiatus Fallopii, it immediately joins the facial nerve, just as that cord is making its angular bend, previously to winding back along the inner wall of the tympanum. ‡   The petrosal

---

* Arnold figures, in his beautiful plates of the cranial nerves, two small ascending filaments which enter the orbit and join the optic nerve.

† Guido Guidi, latinised into Vidus Vidius, was professor of anatomy and medicine in the College of France in 1542. His work is posthumous, and was published in 1611.

‡ Here two rival opinions clash : one set of anatomists, and with them Swan and Arnold, believe that the petrosal branch unites with the substance of the facial nerve ; the two latter writers even go so far

branch accompanies the facial nerve, along the aquæductus Fallopii, enclosed in its neurilema, to within a few lines of the stylo-mastoid foramen. It then quits the facial nerve, returning upon itself at an acute angle, and enters the tympanum near the base of the pyramid. It now takes the name of *chorda tympani*, and crosses the tympanum enveloped in mucous membrane, between the handle of the malleus and long process of the incus to the fissura Glaseri ; passing through a small opening in this fissure, it descends behind the condyle of the lower jaw, and behind the auricular and inferior dental nerves to the gustatory nerve, which it joins at an acute angle.* Accompanying the gustatory, enclosed in its neurilema, to the submaxillary gland, it quits that nerve and communicates with the submaxillary ganglion.

The petrosal branch of the Vidian nerve receives a branch from the tympanic nerve while in the hiatus Fallopii.

The Vidian nerve thus becomes the medium of communication between the spheno-palatine ganglion and submaxillary ganglion ; and between both of these ganglia and the carotid plexus ; and through the tympanic nerve with the glosso-pharyngeal and pneumogastric nerves : and if the fusion of nervous substance be admitted, between the whole of these and the facial, the auditory, and the gustatory nerves.

5. The SUBMAXILLARY GANGLION is of small size, but very distinct, and is situated in the submaxillary gland.

Its *branches of distribution* are numerous, and ramify upon the ducts of the gland, and upon Wharton's duct.

Its *branches of communication* are,—1. one or two small branches which join the gustatory nerve ; and, 2. several minute branches which communicate with the sympathetic filaments ramifying upon the facial artery. It is associated with the carotid plexus, and the other cranial ganglia, by the petrosal branch of the Vidian.

---

as to describe a ganglionic enlargement upon the facial nerve at this point, and Arnold would seem to intimate that the nerve is actually a branch of this ganglion : while another set maintain that the petrosal branch merely accompanies the facial nerve, being enclosed in its neurilema. As the question is yet litigated, and as I am prepared with no positive proof to decide for either party, I shall at present adopt the latter view as the more convenient for description, and for explaining the connections between the different cranial ganglia. The latter opinion has for its supporters Cloquet, Ribes, and Hirzel.

* Here, again, the question of fusion of nervous substance, or mere contact, has been warmly agitated, but with no positive and unquestionable results.

6. The OTIC GANGLION (Arnold's)* is a small red body, resting against the inner surface of the inferior maxillary nerve, immediately below the foramen ovale ; it is in *relation externally* with the trunk of the inferior maxillary nerve, just at the point of union of the motor root ; *internally*, it rests against the cartilage of the Eustachian tube and tensor palati muscle ; and, *posteriorly*, it is in contact with the arteria meningea media. It is closely adherent to the internal ptery-goid nerve, and appears like a swelling upon that branch.

The branches of the otic ganglion are seven in number ; two of distribution, and five of communication.

The *branches of distribution* are,—1. a small filament to the tensor tympani muscle ; and, 2. one to the tensor palati muscle.

The *branches of communication* are,—1. two or three small branches to the motor root of the inferior maxillary nerve ; 2. two branches to the auricular nerve ; 3. a filament to the facial nerve ; 4. a long filament, the *nervus petrosus superficialis minor*, to communicate with the tympanic nerve (Jacobson's) in the tympanum ; and, 5. one or two small branches which join the sympathetic filaments of the arteria meningea media artery.

CAROTID PLEXUS.—The ascending branch of the superior cervical ganglion enters the carotid canal with the internal carotid artery, and divides into two branches, which form several loops of communication with each other around the artery. This constitutes the *carotid plexus.* They also form, frequently, a small gangliform swelling upon the under part of the artery, which is called the *carotid ganglion.* It is not, however, constant ; and, as it performs no especial function, we have not included it amongst the cranial ganglia of the sympathetic. A continuation of the carotid plexus onwards with the artery by the side of the sella turcica, is often called the cavernous plexus : this is an unnecessary and useless complication, and we therefore abstain from giving it a place in our description.

The carotid plexus is the centre of communication between all the cranial ganglia ; and being derived from the superior cervical ganglion, between the cranial ganglia and those of the trunk, it also communicates with the greater part of the cerebral nerves, and distributes filaments with each of the branches of the internal carotid, which accompany them in all their ramifications.

Thus, the *ganglion of Ribes* is formed by the union of the filaments which accompany the anterior cerebral arteries, and which meet on the anterior communicating artery. The *ciliary ganglion* communicates with the plexus by means of the long branch, which is sent back to join it in the cavernous sinus. The *spheno-palatine*, and with it

---

* Frederick Arnold, " Dissertatio Inauguralis de Parte Cephalica Nervi Sympathetici." Heidelberg, 1826 ; and " Ueber den Ohrkno-ten," 1828.

the *naso-palatine ganglion*, joins the plexus by means of the carotid branch of the Vidian. The *submaxillary ganglion* is also connected with it through the Vidian. And the *otic ganglion* is brought in relation with it by means of the tympanic nerve and Vidian.

It communicates with the third nerve in the cavernous sinus, and through the ciliary ganglion ; with the Casserian ganglion ; with the *ophthalmic* division of the fifth in the cavernous sinus, and by means of the ciliary ganglion ; with the superior maxillary, through the spheno-palatine ganglion ; and with the inferior maxillary, through the chorda tympani and Vidian. It sends two branches directly to the sixth nerve, which unite* with it as it crosses the cavernous sinus : it communicates with the facial and auditory nerves, through the medium of the petrosal branch of the Vidian ; and with the glosso-pharyngeal and pneumogastric nerves, through the *nervus petrosus superficialis minor*, a branch from the otic ganglion to the tympanic nerve.

CERVICAL GANGLIA.

The *superior cervical ganglion* is long and fusiform, of a greyish colour, and smooth on the surface, and of considerable thickness ; extending from within an inch of the carotid foramen in the petrous bone, to opposite the lower border of the third cervical vertebra. It is in relation, in front, with the sheath of the internal carotid artery and internal jugular vein ; and, behind, with the rectus anticus major muscle.

Its *Branches*, like those of all the sympathetic ganglia in the trunk, are divisible into *superior, inferior, external,* and *internal ;* to which may be added, as proper to this ganglion, *anterior*.

The *superior* is a single branch which ascends by the side of the internal carotid, and divides into two branches; one lying to the outer side, the other to the inner side of that vessel. The two branches enter the carotid canal, and communicate by means of several filaments sent from one to the other, to constitute the *carotid plexus*.

The *inferior* or descending branch, sometimes two, is the cord of communication with the middle cervical ganglion.

The *external branches* are numerous, and may be divided into two sets : 1. Those which communicate with the glosso-pharyngeal, pneumogastric, and lingual nerves ; and, 2. those which communicate with the three first cervical nerves.

The *internal branches* are three in number: 1. *Pharyngeal*, to

---

* Panizza, in his " Experimental Researches on the Nerves," denies this communication, and states very vaguely that " they are merely lost and entwined around it." — *Edinburgh Medical and Surgical Journal*, January 1836.

assist in forming the pharyngeal plexus; 2. *Laryngeal,* to join the superior laryngeal nerve and its branches; and, 3. The *superior cardiac nerve,* or nervus superficialis cordis.

The *anterior branches* accompany the carotid artery with its branches around which they form intricate plexuses; they are called, from the softness of their texture, *nervi molles.*

The *middle cervical ganglion* (thyroid ganglion) is of small size, and sometimes altogether wanting. It is situated opposite the fifth cervical vertebra, and rests upon the inferior thyroid artery. This relation is so constant, as to have induced Haller to name it the "thyroid ganglion."

Its *superior branch,* or branches, ascend to communicate with the superior cervical ganglion.

Its *inferior branches* descend to join the inferior cervical ganglion.

Its *external branches* communicate with the third, fourth, and fifth cervical nerves.

Its *internal branch* is the *middle cardiac nerve,* nervus cardiacus magnus.

The *inferior cervical ganglion* (vertebral ganglion) is much larger than the preceding, and is constant in its existence. It is of a semilunar form, and is situated upon the base of the transverse process of the seventh cervical vertebra, immediately behind the vertebral artery: hence its title to the designation "*vertebral ganglion.*"

Its *superior branches* communicate with the middle cervical ganglion.

The *inferior branches* pass some before and some behind the subclavian artery, to join the first thoracic ganglion.

The *external branches* consist of two sets; one which communicates with the sixth, seventh, and eighth cervical nerves; and one which accompanies the vertebral artery along the vertebral canal, forming the *vertebral plexus.* This plexus sends filaments to all the branches given off by the artery, and communicates in the skull with the filaments of the carotid plexus accompanying the branches of the internal carotid artery.

The *internal branch* is the *inferior cardiac nerve,* nervus cardiacus minor.

CARDIAC NERVES.*—The *superior cardiac nerve* (*nervus superficialis cordis*) arises from the lower part of the superior cervical ganglion; it then descends the neck behind the common carotid artery, and, parallel with the trachea, crosses the inferior thyroid artery, and accompanying the recurrent laryngeal nerve for a short distance, passes

---

* There is no constancy with regard to the origin and course of these nerves; therefore the student must not be disappointed in finding the description in discord with his dissection.

behind the arteria innominata to the concavity of the arch of the aorta, where it joins the *cardiac ganglion.*

In its course it receives branches from the pneumogastric nerve, and sends filaments to the thyroid gland and trachea.

The *middle cardiac nerve (nervus cardiacus magnus)* proceeds from the middle cardiac ganglion, or, in its absence, from the cord of communication between the superior and inferior. It is the largest of the three nerves, and lies nearly parallel with the recurrent laryngeal. At the root of the neck, it divides into several branches, which pass some before and some behind the subclavian artery ; it communicates with the superior and inferior cardiac, and with the pneumogastric and recurrent nerves, and descends to the bifurcation of the trachea, to the *great cardiac plexus.*

The *inferior cardiac nerve (nervus cardiacus minor)* arises from the inferior cervical ganglion, communicates freely with the recurrent laryngeal and middle cardiac nerves, and descends to the front of the trachea, to join the *great cardiac plexus.*

The *cardiac ganglion* is a ganglionic enlargement of variable size, situated beneath the arch of the aorta, to the right side of the ligament of the ductus arteriosus. It receives the superior cardiac nerves of opposite sides of the neck, and a branch from the pneumogastric nerve, and gives off numerous branches to the cardiac plexuses.

The *great cardiac plexus* is situated upon the bifurcation of the trachea, above the right pulmonary artery, and behind the arch of the aorta. It is formed by the convergence of the middle and inferior cardiac nerves, and by branches from the pneumogastric nerve.

The *anterior cardiac plexus* is situated in front of the ascending aorta, near to its origin. It is formed by the communications of filaments that proceed from three different sources ; 1st, from the superior cardiac nerves, crossing the arch of the aorta ; 2ndly, from the cardiac ganglion beneath the arch ; and, 3rdly, from the great cardiac plexus, passing between the ascending aorta and the right auricle. The anterior cardiac plexus supplies the anterior aspect of the heart, distributing numerous filaments with the left coronary artery, which form the *anterior coronary plexus.*

The *posterior cardiac plexus* is formed by numerous branches from the great cardiac plexus, and is situated upon the posterior part of the ascending aorta, near to its origin. It divides into two sets of branches ; one set accompanying the right coronary artery in the auriculo-ventricular sulcus ; the other set joining the artery on the posterior aspect of the heart. They both together constitute the *posterior coronary plexus.*

The great cardiac plexus likewise gives branches to the *auricles* of the heart, and others, to assist in forming the *anterior* and *posterior pulmonary plexuses.*

THORACIC GANGLIA.

The *thoracic ganglia* are twelve in number on each side. They are flattened and triangular or irregular in form, and present the peculiar grey colour and pearly lustre of the other sympathetic ganglia ; they rest upon the heads of the ribs, and are covered in by the pleura costalis. The two first and the last ganglia are usually the largest.

Their *Branches* are superior, inferior, external, and internal.

The *superior* and *inferior* are prolongations of the substance of the ganglia rather than branches ; the *former* to communicate with the ganglion above, the *latter* with that below.

The *external branches*, two or three in number, to each of the spinal nerves.

The *internal branches* of the five upper ganglia are *aortic*, and follow the course of the intercostal arteries to that trunk : the branches of the lower ganglia unite to form the two *splanchnic nerves*.

The *great splanchnic nerve* arises from the sixth dorsal ganglion, and receives branches from the seventh, eighth, ninth, and tenth, which increase it to a nerve of considerable size. It descends in front of the vertebral column, within the posterior mediastinum, pierces the diaphragm immediately to the outer side of each crus, and terminates in the *semilunar ganglion.*

The *lesser splanchnic nerve* (*renal*) is formed by filaments from the tenth, eleventh, and sometimes from the twelfth dorsal ganglia. It pierces the diaphragm, and descends to join the *renal plexus.*

The *semilunar ganglion* is a large, irregular, gangliform body, pierced by numerous openings, and appearing like the aggregation of a number of smaller ganglia, having spaces between them. It is situated by the side of the cœliac axis, and communicates with the ganglion of the opposite side, both above and below that trunk, so as to form a gangliform circle, from which branches pass off in all directions, like rays from a centre. Hence the entire circle has been named the *solar plexus.*

The *solar plexus* receives the great splanchnic nerves ; part of the lesser splanchnic nerves ; the termination of the right pneumogastric nerve ; some branches from the right phrenic nerve ; and, sometimes, one or two filaments from the left. It gives off numerous filaments, which accompany, under the name of *plexuses*, all the branches given off by the abdominal aorta. Thus, we have derived from the solar plexus the—

> Phrenic plexuses,
> Gastric plexus,
> Hepatic plexus,
> Splenic plexus,
> Supra-renal plexuses,

> Renal plexuses,
> Superior mesenteric plexus,
> Spermatic plexus,
> Inferior mesenteric plexus.

The *renal plexus* is formed chiefly by the lesser splanchnic nerve, but receives many filaments from the solar plexus.

The *spermatic plexus* is formed principally by the renal plexus.

The *inferior mesenteric plexus* receives filaments from the aortic plexus.

LUMBAR GANGLIA.

The *lumbar ganglia* are four in number on each side, of the peculiar pearly grey colour, fusiform, and situated upon the anterior part of the bodies of the lumbar vertebræ.

The *superior* and *inferior branches* of the lumbar ganglia are branches of communication with the ganglion above and below, as in the dorsal region.

The *external branches*, two or three in number, communicate with the lumbar nerves.

The *internal branches* consist of two sets; of which the upper pass inwards in front of the abdominal aorta, and form around that trunk a plexiform interlacement, which constitutes the *aortic plexus;* the lower branches cross the common iliac arteries, and unite over the promontory of the sacrum, to form the hypogastric plexus.

The *aortic plexus* is formed by branches from the lumbar ganglia, and receives filaments from the solar and superior mesenteric plexuses. It sends filaments to the inferior mesenteric plexus, and terminates in the hypogastric plexus.

The *hypogastric plexus* is formed by the termination of the aortic plexus, and by the union of branches from the lower lumbar ganglia. It is situated over the promontory of the sacrum, between the two common iliac arteries, and bifurcates inferiorly into two lateral portions, which communicate with the sacral ganglia and sacral plexuses of the spinal nerves. It distributes branches to all the viscera of the pelvis, and to the branches of the internal iliac artery.

SACRAL GANGLIA.

The *sacral ganglia* are four or five in number on each side. They are situated upon the sacrum, close to the anterior sacral foramina, and resemble the lumbar ganglia in form and mode of connection, although they are much smaller in size.

The *superior* and *inferior branches* communicate with the ganglia above and below.

The *external branches* communicate with the sacral and coccygeal nerves.

The *internal branches* communicate very freely with the lateral divisions of the hypogastric plexus, and are distributed to the pelvic viscera. The last sacral ganglia of opposite sides give off branches which join a small ganglion, situated on the first bone of the coccyx, called the *ganglion impar*, or *azygos*. This ganglion resembles in its position and function the ganglion of Ribes, serving to connect the inferior extremity of the sympathetic system, as does the former ganglion its upper extremity. It gives off a few small branches to the coccyx and rectum.

CHAPTER IX.

ORGANS OF SENSE.

THE organs of sense, the instruments by which the animal frame is brought into relation with surrounding nature, are five in number. Four of these organs are situated within the head, viz. the apparatus of smell, sight, hearing, and taste, and the remaining organ, of touch, is resident in the skin, and is distributed over the entire surface of the body.

THE NOSE AND NASAL FOSSÆ.

The organ of smell consists essentially of two parts : one external, *the nose ;* the other internal, the *nasal fossæ.*

The nose is the triangular pyramid projecting from the centre of the face, immediately above the upper lip. Superiorly, it is connected with the forehead, by means of a narrow bridge ; inferiorly, it presents two openings, the *nostrils,* which overhang the mouth, and are so constructed that the odour of all substances must be received by the nose, before they can be introduced within the lips. The septum between the openings of the nostrils is called the *columna.* Their entrance is guarded by a number of stiff hairs (*vibrissæ*), which project across the openings, and act as a filter in preventing the introduction of foreign substances, such as dust, or insects, with the current of air intended for respiration.

The anatomical elements of which the nose is composed are,— 1. Integument. 2. Muscles. 3. Bones. 4. Fibro-cartilages. 5. Mucous membrane. 6. Vessels and nerves.

1. The *integument* forming the tip (*lobulus*) and wings (*alæ*) of the nose is extremely thick and dense, so as to be with difficulty separated from the fibro-cartilage. It is furnished with a number of *sebaceous follicles,* which by their oily secretion, protect the extremity of the nose in excessive alternations of temperature. The sebaceous matter of these follicles becomes of a dark colour upon the surface, from the attraction of the carbonaceous matter floating in the atmosphere : hence the spotted appearance which the tip of the nose presents in large cities. When the integument is firmly compressed, the inspissated sebaceous secretion is squeezed out from the follicles, and, taking

the cylindrical form of their excretory ducts, has the appearance of small white maggots with black heads.

2. The *muscles* are brought into view by reflecting the integument: they are the pyramidalis nasi, compressor nasi, levator labii superioris alæque nasi, and depressor labii superioris alæque nasi. They have been already described with the muscles of the face.

3. The *bones* of the nose are the nasal, and nasal processes of the superior maxillary.

4. The *fibro-cartilages* give form and stability to the outwork of the nose, providing at the same time, by their elasticity, against injuries. They are five in number, the

> Fibro-cartilage of the septum,
> Two lateral fibro-cartilages,
> Two alar fibro-cartilages.

The *fibro-cartilage of the septum,* somewhat triangular in form, divides the nose into its two nostrils. It is connected above with the nasal bones and lateral fibro-cartilages; behind, with the ethmoidal septum and vomer; and, below, with the palate processes of the superior maxillary bone. The alar fibro-cartilages and columna move freely upon the fibro-cartilage of the septum, being but loosely connected with it by perichondrium.

The *lateral fibro-cartilages* are also triangular: they are connected, along the *middle line,* with the fibro-cartilage of the septum; *above,* with the nasal bones; *behind,* with the nasal processes of the superior maxillary; and, *below,* with the alar fibro-cartilages.

Alar fibro-cartilages. — Each of these cartilages is curved in such a manner as to correspond with the opening of the nostril, to which it forms a kind of rim. The inner portion is loosely connected with the same part of the opposite cartilage, so as to form the *columna.* It is expanded and thickened at the point of the nose to constitute the *lobe;* and, upon the side, forms a curve corresponding with the form of the ala. This curve is prolonged downwards and forwards in the direction of the posterior border of the ala by three or four small fibro-cartilaginous plates, which are appendages to the alar fibro-cartilage.

The whole of these fibro-cartilages are connected with each other, and to the bones, by perichondrium, which, from its membranous structure, permits of the freedom of motion existing between them.

5. The *mucous membrane,* lining the interior of the nose, is continuous with the skin externally, and with the pituitary membrane of the nasal fossæ within. Around the entrance of the nostrils it is provided with numerous *vibrissæ.*

6. *Vessels and nerves.* — The *arteries* of the nose are the lateralis nasi from the facial, and the nasalis septi from the superior coronary.

Its *nerves* are the facial, infra-orbital, and nasal branch of the ophthalmic.

NASAL FOSSÆ.

To obtain a good view of the *nasal fossæ*, the face must be divided through the nose by a vertical incision, a little to one side of the middle line.

The *nasal fossæ* are two irregular, compressed, cavities, extending backwards from the nose to the pharynx. They are bounded, *superiorly*, by the sphenoid and ethmoid bones. *Inferiorly*, by the hard palate; and in the *middle* line they are separated from each other by a bony, and fibro-cartilaginous septum. A plan of the boundaries of the nasal fossæ will be found at page 51.

Upon the outer wall of each fossa, in the dried skull, are three projecting processes, termed spongy bones. The two superior belong to the ethmoid, the inferior is a separate bone. In the fresh fossæ these are covered with mucous membrane, and serve to increase its surface by their projection and by their convoluted form. The space intervening between the two superior spongy bones is the *superior meatus*; the space between the middle and inferior bones is the *middle meatus*; and that between the inferior and floor of the fossa is the *inferior meatus*.

These *meatuses* are passages which extend from before backwards, and it is in rushing through and amongst these, that the atmosphere deposits its odorant particles upon the mucous membrane. There are several *openings* into the nasal fossæ: thus, in the *superior meatus*, are the openings of the sphenoidal and posterior ethmoidal cells; in the *middle*, the anterior ethmoidal cells, the frontal sinuses, and the antrum maxillare; and, in the *inferior meatus*, the termination of the nasal duct. In the dried bone there are two additional openings, the spheno-palatine and the anterior palatine foramen, the former being situated in the superior, and the latter in the inferior meatus.

The *mucous membrane* of the nasal fossæ is called *pituitary*, or *Schneiderian*.* The former name being derived from its secretion, the latter from Schneider, who was the first to show that the secretion of the nose proceeded from the mucous membrane, and not from the brain, as was formerly imagined. It is continuous with the general gastro-pulmonary mucous membrane, and may be traced through the openings in the meatuses, into the sphenoidal and ethmoidal cells; into the antrum maxillare; through the nasal duct to the surface of the eye, where it is continuous with the conjunctiva; along the Eustachian tubes into the tympanum and mastoid cells, to which it forms the lining membrane; and through the posterior nares into the pharynx and mouth, and thence through the lungs and alimentary canal.

---

* Conrad Victor Schneider, professor of medicine at Wittenberg. His work, entitled *De Catarrhis*, &c., was published in 1661.

The surface of this membrane is furnished with a columnar epithelium supporting innumerable cilia.

Vessels and *Nerves.*— The *arteries* of the nasal fossæ are the anterior and posterior ethmoidal, from the ophthalmic artery; and sphenopalatine, and pterygo-palatine from the internal maxillary.

The *nerves* are, the olfactory, the spheno-palatine branches from Meckel's ganglion, and the nasal branch of the ophthalmic. The ultimate filaments of the olfactory nerve terminate in minute papillæ.

THE EYE, WITH ITS APPENDAGES.

The form of the eyeball is that of a sphere, having the segment of a smaller sphere ingrafted upon its anterior surface, which increases its antero-posterior diameter. The axes of the two eyeballs are parallel with each other, but do not correspond with the axes of the orbits, which are directed outwards. The optic nerves follow the direction of the orbits, and therefore enter the eyeballs to their nasal side.

The *globe of the eye* is composed of *tunics* and *humours*. The *tunics* are three in number, the

1. Sclerotic and cornea,
2. Choroid, iris, and ciliary processes,
3. Retina and zonula ciliaris.

The *humours* are also three —

Aqueous,
Crystalline (lens),
Vitreous.

1. The *sclerotic* and *cornea* form the external tunic of the eyeball, and give to it its peculiar form. Four-fifths of the globe are invested by the sclerotic, the remaining fifth by the cornea.

The *sclerotic* (σκληρὸς, hard) is a dense fibrous membrane, thicker behind than in front. It is continuous, posteriorly, with the sheath of the optic nerve, which is derived from the dura mater, and it is pierced by that nerve as well as by the ciliary nerves and arteries. Anteriorly it presents a *bevelled edge*, which receives the cornea in the same way that a watch-glass is received by the groove in its case. Its anterior surface is covered by a thin tendinous layer, the *tunica albuginea*, derived from the expansion of the tendons of the four recti muscles. By its posterior surface it gives attachment to the two oblique muscles. The tunica albuginea is covered, for a part of its extent, by the mucous membrane of the front of the eye, the conjunctiva; and, by reason of the brilliancy of its whiteness, gives occasion to the common expression, "the white of the eye."

At the entrance of the optic nerve, the sclerotic forms a thin *cribriform lamella* (*lamina cribrosa*), which is pierced by a number of minute openings for the passage of the nervous filaments. One of

these openings, larger than the rest, and situated in the centre of the lamella, is the *porus opticus*, through which the arteria centralis retinæ enters the eye.

The *cornea* (corneus, horny) is the transparent projecting layer that forms the anterior fifth of the globe of the eye. In its form it re-

Fig. 132.*
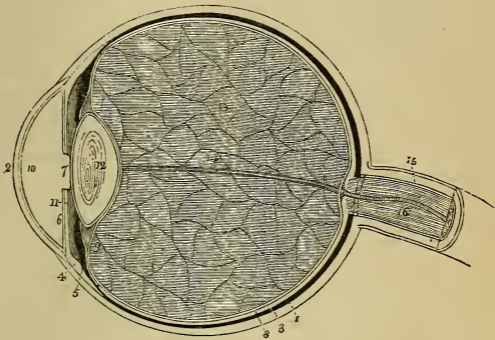

* A longitudinal section of the globe of the eye. 1. The sclerotic, thicker behind than in front. 2. The cornea, received within the anterior margin of the sclerotic, and connected with it by means of a bevelled edge. 3. The choroid, connected anteriorly with (4) the ciliary ligament, and (5) the ciliary processes. 6. The iris. 7. The pupil. 8. The third layer of the eye, the retina, terminating anteriorly by an abrupt border at the commencement of the ciliary processes. 9. The canal of Petit, which encircles the lens (12); the thin layer in front of this canal is the zonula ciliaris, a prolongation of the vascular layer of the retina to the lens. 10. The anterior chamber of the eye, containing the aqueous humour; the lining membrane by which the humour is secreted, is represented in the diagram. 11. The posterior chamber. 12. The lens, more convex behind than before, and enclosed in its proper capsule. 13. The vitreous humour enclosed in the hyaloid membrane, and in cells formed in its interior by that membrane. 14. A tubular sheath of the hyaloid membrane, which serves for the passage of the artery of the capsule of the lens. 15. The neurilema of the optic nerve. 16. The arteria centralis retinæ, embedded in its centre.

sembles a watch-glass. In structure it consists of five or six thin lamellæ, connected to each other by a delicate cellular tissue. It is covered by the conjunctiva in front, and lined by the membrane of the aqueous humour behind. By its edge, which is sharp and thin, it is received within the bevelled border of the sclerotic, to which it is very firmly attached. It is thicker than the anterior portion of the sclerotic.

The cornea is not perfectly circular, the transverse diameter being slightly greater than the vertical. This form is particularly evident in animals. The opacity of the cornea, produced by pressure on the globe, results from the infiltration of fluid into the cellular tissue connecting its layers. This appearance cannot be produced in a sound living eye.

Dissection.—The sclerotic and cornea are now to be dissected away from the second tunic ; this, with care, may be easily performed, the only connections subsisting between them being at the circumference of the iris, the entrance of the optic nerve, and the perforation of the ciliary nerves and arteries. Pinch up a fold of the sclerotic near its anterior circumference, and make a small opening into it, then raise the edge of the tunic, and with a pair of fine scissors, having a probe point, divide the entire circumference of the sclerotic, and cut it away bit by bit. Then separate it from its attachment around the circumference of the iris by a gentle pressure with the edge of the knife. The dissection of the eye must be conducted under water.

In the course of this dissection the *ciliary nerves* and *long ciliary arteries* will be seen passing forwards between the sclerotic and choroid, to be distributed to the iris.

2. The *second tunic* of the eyeball is formed by the *choroid*, *ciliary ligament* and *iris*, the *ciliary processes* being an appendage developed from its inner surface.

The *choroid* * is a vascular membrane of a rich chocolate-brown colour upon its external surface, and of a deep black colour within. It is connected to the sclerotic externally by an extremely fine cellular tissue, and by the passage of nerves and vessels. Internally it is in

---

* The word *choroid* has been very much abused in anatomical language ; it was originally applied to the membrane of the fœtus called chorion, from the Greek word χόριον, domicilium, that membrane being, as it were, the abode or receptacle of the fœtus. Χόριον comes from χωρέω, to take or receive. Now it so happens that the chorion in the ovum is a vascular membrane of a peculiar structure. Hence the term choroid, χόριον εἶδος, like the chorion, has been used indiscriminately to signify vascular structures, as in the choroid membrane of the eye, the choroid plexus, &c. and we find Cruveilhier in his admirable work on *Anatomy*, vol. iii. p. 463, saying in a note, " Choroïde est synonyme de vasculeuse."

simple contact with the third tunic of the eye, the retina. It is pierced posteriorly for the passage of the optic nerve, and is connected anteriorly with the iris, ciliary processes, and junction of the cornea and sclerotic, by a dense white structure, the *ciliary ligament*, which surrounds the circumference of the iris like a ring.

The choroid membrane is composed of three layers :—1. An *external* or *venous*, which consists principally of veins arranged in a peculiar manner : hence they have been named *venæ vorticosæ*. The marking upon the surface of the membrane produced by these veins, resembles so many centres, to which a number of curved lines converge. It is this layer which is connected with the ciliary ligament. 2. The *middle* or *arterial layer* (*tunica Ruyschiana**) is formed principally by the ramifications of minute arteries, and secretes upon its surface the pigmentum nigrum. It is reflected inwards at its junction with the ciliary ligament, so as to form the ciliary processes. 3. The *internal layer* is a delicate membrane (*membrana pigmenti*) which presents a beautiful appearance beneath the microscope ; it is composed of several laminæ of regular hexagonal cells, which contain the granules of pigmentum nigrum, and are arranged so as to resemble a tesselated pavement.

In animals the pigmentum nigrum, upon the posterior wall of the eyeball, is replaced by a layer of considerable extent, and of metallic brilliancy, called the tapetum.

The *ciliary ligament*, or circle, is the bond of union between the external and middle tunics of the eye, and serves to connect the cornea and sclerotic with the iris and external layer of the choroid. It is also the point to which the ciliary nerves and vessels proceed previously to their distribution, and it receives the anterior ciliary arteries through the anterior margin of the sclerotic. A minute vascular canal is situated within the ciliary ligament, called the ciliary canal, or the canal of Fontana,† from its discoverer.

The *iris* (iris, a rainbow) is so named from its variety of colour in different individuals : it forms a septum between the anterior and posterior chambers of the eye, and is pierced in its centre by a circular opening, which is called the pupil. By its periphery it is connected with the ciliary ligament, and by its inner circumference forms the

---

* Ruysch was born at the Hague in 1638, and was appointed professor of Anatomy at Amsterdam in 1665. His whole life was employed in making injected preparations, for which he is justly celebrated. He came to the conclusion that the body was entirely made up of vessels. He died at the advanced age of ninety-three years.

† Felix Fontana, an anatomist of Tuscany. His " Description of a New Canal in the Eye," was published in 1778, in a Letter to the Professor of Anatomy in Upsal.

margin of the pupil: its anterior surface looks towards the cornea, and the posterior towards the ciliary processes and lens.

It is composed of two layers, an *anterior*, or *muscular*, consisting of *radiating* fibres which converge from the circumference towards the centre, and have the power of dilating the pupil; and *circular*, which surround the pupil like a sphincter, and by their action produce contraction of its area. The posterior layer is of a deep purple tint, and is thence named *uvea*, from its resemblance in colour to a ripe grape.

The *ciliary processes* may be seen in two ways, either by removing the iris from its attachment to the ciliary ligament, when a front view of the processes will be obtained, or by making a transverse section through the globe of the eye, when they may be examined from behind, as in fig. 133.

Fig. 133.*

The ciliary processes consist of a number of triangular folds, formed apparently by the plaiting of the internal layer of the choroid. They are, according to Zinn, about sixty in number, and may be divided into large and small, the latter being situated in the spaces between

---

* The anterior segment of a transverse section of the globe of the eye, seen from within. 1. The divided edge of the three tunics; sclerotic, choroid (the dark layer), and retina. 2. The pupil. 3. The iris. 4. The ciliary processes. 5. The scalloped anterior border of the retina.

the former. The periphery is connected with the ciliary ligament, and is continuous with the internal layer of the choroid. The central border is free, and rests against the circumference of the lens. The anterior surface corresponds with the uvea ; the posterior receives the folds of the zonula ciliaris between its processes, and thus establishes a connection between the choroid and the third tunic of the eye. The ciliary processes are covered with a thick layer of pigmentum nigrum, which is more abundant upon them, and upon the anterior part of the choroid, than upon the posterior. When the pigment is washed off, the processes are of a whitish colour.

3. The *third tunic* of the eye is the *retina*, which is prolonged forwards to the lens by the *zonula ciliaris*.

Dissection.—If after the preceding dissection the choroid membrane be carefully raised and removed, the eye being kept under water, the retina may be seen very distinctly.

The *Retina* is composed of three layers :—

> *External*, or Jacob's membrane,
> *Middle*,   Nervous membrane,
> *Internal*,   Vascular membrane.

Jacob's membrane is extremely thin, and is seen as a flocculent film when the eye is suspended in water. Examined by the microscope, it is seen to be composed of granules having a tesselated arrangement. Dr. Jacob considers it a serous membrane.

The *nervous membrane* is the expansion of the optic nerve, and forms a thin semi-transparent bluish white layer, which envelopes the vitreous humour, and extends forwards to the commencement of the ciliary processes, where it terminates in an abrupt scalloped margin.

This layer has been observed by Treviranus to be composed of cylindrical fibres, which proceed from the optic nerve and bend abruptly inwards, near their termination, to form the internal papillary layer, which lies in contact with the hyaloid membrane ; each fibre constituting by its extremity a distinct papilla.

The *vascular membrane* consists of the ramifications of a minute artery, the arteria centralis retinæ, and its accompanying vein ; the artery pierces the optic nerve and enters the globe of the eye through the porus opticus in the centre of the lamina cribrosa. This artery may be seen very distinctly by making a transverse section of the eyeball. Its branches are continuous anteriorly with the zonula ciliaris.

This vascular layer forms distinct sheaths for the nervous papillæ, which constitute the inner surface of the retina.

The retina is deficient posteriorly at a spot corresponding with the axis of the globe of the eye. This spot is called the *foramen of*

Fig. 134.*

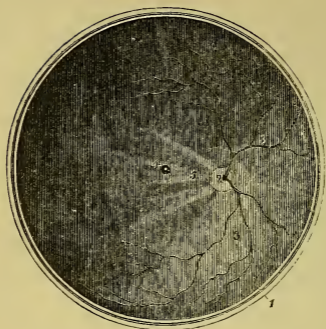

Soemmering,† and is surrounded by a yellow halo, the *limbus luteus.*
It exists only in animals having the axes of the eyeballs parallel with
each other, as man, quadrumana, and some reptiles, and is said to give
passage to a small lymphatic vessel.

The *zonula ciliaris* (zonula of Zinn)‡ is a thin vascular layer
which connects the anterior margin of the retina with the circum-
ference of the lens. It presents upon its surface a number of small
folds corresponding with the ciliary processes, between which they are
received. These processes are arranged in the form of rays around
the lens, and the spaces between them are stained by the pigmen-

---

* The posterior segment of a transverse section of the globe of the
eye, seen from within. 1. The divided edge of the three tunics. The
membrane covering the whole internal surface is the retina. 2. The
entrance of the optic nerve with the arteria centralis retinæ piercing
its centre. 3, 3. The ramifications of the arteria centralis. 4. The
foramen of Soemmering, in the centre of the axis of the eye ; the
shade from the sides of the section obscures the limbus luteus which
surrounds it. 5. Folds of the retina, which generally obscure the
foramen of Soemmering after the eye has been opened.

† Samuel Thomas Soemmering is celebrated for the beautiful and
accurate plates which accompany his works. The account " De
Foramine Centrali Retinæ Humanæ, Limbo Luteo cincto," was published
in 1779, in the *Commentationes Soc. Reg. Scient. Göttingensis.*

‡ John Gottfried Zinn, professor of Anatomy in Göttingen ; his
" Descriptio Anatomica Oculi Humani," was published in 1755 ; with
excellent plates. It was republished by Wrisberg in 1780.

tum nigrum of the ciliary processes. They derive their vessels from the vascular layer of the retina. The under surface of the zonula is in contact with the hyaloid membrane, and around the lens forms the anterior fluted wall of the *canal of Petit*.

The connection between these folds and the ciliary processes, may be very easily demonstrated by dividing an eye transversely into two portions, then raising the anterior half, and allowing the vitreous humour to separate from its attachment by its own weight. The folds of the zonula will then be seen to be drawn out from between the folds of the ciliary processes.

HUMOURS.—The *aqueous humour* is situated in the anterior and posterior chambers of the eye.

The *anterior chamber* is the space intervening between the cornea in front, and the iris and pupil behind.

The *posterior chamber*, smaller than the anterior, is the narrow space bounded by the posterior surface of the iris and pupil in front, and by the ciliary processes and lens behind.

The two chambers are lined by a thin layer, the *secreting membrane of the aqueous humour.*

The *vitreous humour* forms the principal bulk of the globe of the eye. It is enclosed in a delicate membrane, the *hyaloid*, which sends processes into its interior, forming cells in which the humour is retained. A small artery may sometimes be traced through the centre of the vitreous humour to the capsule of the lens ; it is surrounded by a tubular sheath of the hyaloid membrane. This vessel is easily injected in the fœtus.

The *crystalline humour* or *lens* is situated immediately behind the pupil, and is surrounded by the ciliary processes, which slightly overlap its margin. It is more convex on the posterior than on the anterior surface, and is embedded in the anterior part of the vitreous humour, from which it is separated by the hyaloid membrane. It is invested by a proper capsule, which contains a small quantity of fluid called *liquor Morgagni*,* and is retained in its place by the attachment of the zonula ciliaris.

The *lens* consists of concentric layers, of which the external are soft, the next firmer, and the central form a hardened nucleus. These layers are best demonstrated by boiling, or by immersion in alcohol, when they separate easily from each other. Another division of the lens takes place at the same time : it splits into three triangular segments, which have the sharp edge directed towards the centre, and the base towards the circumference. The concentric lamellæ are composed of minute parallel fibres, which are united with each other by

* John Baptist Morgagni was born in 1682. He was appointed Professor of Medicine in Bologna, and published the first part of his " Adversaria Anatomica," in 1706. He died in 1771.

means of scalloped borders ; the convexity on the one border fitting accurately the concave scallop upon the other.

Immediately around the circumference of the lens is a triangular canal, the *canal of Petit*,* which is bounded in front by the flutings of the zonula ciliaris ; behind, by the hyaloid membrane ; and within, by the border of the lens.

The *vessels* of the globe of the eye are the long and short and anterior ciliary arteries, and the arteria centralis retinæ. The *long ciliary arteries*, two in number, pierce the posterior part of the sclerotic, and pass forward on each side, between that membrane and the choroid, to the ciliary ligament, where they divide into two branches, which are distributed to the iris. The *short ciliary arteries* pierce the posterior part of the sclerotic coat, and are distributed to the internal layer of the choroid membrane. The *anterior ciliary* are branches of the muscular arteries. They enter the eye through the anterior part of the sclerotic, and are distributed to the iris. It is the increased number of these arteries in iritis that forms the peculiar red zone around the circumference of the cornea.

The *arteria centralis retinæ* enters the optic nerve at about half an inch from the globe of the eye, and passing through the porus opticus is distributed upon the inner surface of the retina, forming its vascular layer ; one branch pierces the centre of the vitreous humour, and supplies the capsule of the lens.

The *nerves* of the eyeball are the optic, two ciliary nerves from the nasal branch of the ophthalmic, and the ciliary nerves from the ciliary ganglion.

Observations. — The sclerotic is a tunic of protection, and the cornea a medium for the transmission of light. The choroid supports the vessels destined for the nourishment of the eye, and by its pigmentum nigrum absorbs all loose and scattered rays that might confuse the image impressed upon the retina. The iris, by means of its powers of expansion and contraction, regulates the quantity of light admitted through the pupil. If the iris be thin, and the rays of light pass through its substance, they are immediately absorbed by the uvea; and if that layer be insufficient, they are taken up by the black pigment of the ciliary processes.

In Albinoes, where there is an absence of pigmentum nigrum, the rays of light traverse the iris and even the sclerotic, and so overwhelm the eye with light, that sight is destroyed, except in the dimness of evening, or at night.

In the manufacture of optical instruments, care is taken to colour

---

* John Louis Petit, a celebrated French surgeon : he published several surgical and anatomical Essays, in the early part of the 18th century. He died in 1750.

their interior black with the same object, the absorption of scattered rays.

The transparent lamellated cornea and the humours of the eye have for their office the refraction of the rays in such proportion as to direct the image in the most favourable manner upon the retina. Where the refracting medium is too great, as in over convexity of the cornea and lens, the image falls short of the retina (myopia, near-sightedness); and where it is too little the image is thrown beyond the nervous membrane (presbyopia, far-sightedness).

These conditions are rectified by the use of spectacles, which provide a differently refracting medium external to the eye, and thereby correct the transmission of light.

APPENDAGES OF THE EYE.

The *appendages of the eye* (*tutamina oculi*) are the eyebrows, eyelids, eyelashes, conjunctiva, caruncula lachrymalis, and the lachrymal apparatus.

The *eyebrows* (*supercilia*) are two projecting arches of integument covered with short thick hairs, which form the upper boundary of the orbits. They are connected beneath with the orbicularis, occipito-frontalis, and corrugator supercilii muscles ; their use is to shade the eyes from a too vivid light, or protect them from particles of dust and moisture flowing over the forehead.

The *eyelids* (*palpebræ*) are two valvular layers placed in front of the eye, and serve to defend it from injury by their closure. When drawn open, they leave between them an elliptic space, the angles of which are called *canthi*. Near to the inner canthus two small projections, *lachrymal tubercles*, are observed on both lids, upon which are seen the openings of the lachrymal ducts (puncta lachrymalia).

The eyelids have, entering into their structure, *integument, orbicularis muscle, tarsal cartilages, Meibomian glands*, and *conjunctiva*.

The tegumentary cellular tissue of the eyelids is remarkable for its looseness and for the entire absence of adipose substance. It is particularly liable to serous infiltration. The fibres of the orbicularis muscle covering the eyelids, are extremely thin and pale.

The *tarsal cartilages* are two thin lamellæ of fibro-cartilage, which give form and support to the eyelids. The *superior* is of a semilunar form, broad in the middle, and tapering to each extremity. Its lower border is broad and flat, its upper is thin, and gives attachment to the levator palpebræ and to the fibrous membrane of the lids.

The *inferior fibro-cartilage* is a narrow elliptical band situated in the substance of the lower lid. Its upper border is flat, and corresponds with the flat edge of the upper cartilage. The lower is held in its place by the fibrous membrane. The cartilages do not extend quite so far as the angles of the lids.

The *fibrous membrane* of the lids is firmly attached to the periosteum, around the margin of the orbit, by its circumference, and to the tarsal cartilages by its central margin. It is thick and dense on the outer half of the orbit, but becomes thin to its inner side. Its use is to retain the tarsal cartilages in their place, and give support to the lids ; hence it has been named the *broad tarsal ligament.*

The *Meibomian glands* * are embedded in the internal surface of the cartilages, and are very distinctly seen on examining the inner surface of the lids. They have the appearance of parallel strings of pearls, about twenty or twenty-four upon each cartilage, and open by minute foramina upon the edges of the lids. They correspond in length with the breadth of the cartilage, and are consequently longer in the upper than in the lower lid.

Each gland consists of a single lengthened follicle or tube, into which a number of small clustered follicles open ; the latter are so numerous as almost to conceal the tube by which the secretion is poured out upon the margin of the lids. They are figured, after a very careful examination, in Dr. Quain's " Elements of Anatomy." Occasionally an arch is formed between two of them, as is seen in that figure, and produces a very graceful appearance.

The edges of the eyelids are furnished with a triple row of long thick hairs, which curve upwards from the upper lid, and downwards from the lower, so that they may not interlace with each other in the closure of the eyelids, and prove an impediment to the opening of the eyes. These are the *eyelashes* (*cilia*), important organs of defence to the sensitive surface of so delicate an organ as the eye.

The *conjunctiva* is the mucous membrane of the eye. It covers the whole of its anterior surface, and is then reflected upon the lids so as to form their internal layer. It is very thin, and closely adherent where it covers the cornea, and no vessels can be traced into it. Upon the sclerotica it is thicker and less adherent, and to the inner surface of the lids is connected by loose cellular tissue. It is continuous with the general gastro-pulmonary mucous membrane, and sympathises in its affections, as may be observed in various diseases. From the surface of the eye it may be traced through the lachrymal ducts into the lachrymal gland ; along the edges of the lids, it is continuous with the mucous lining of the Meibomian glands, and at the inner angle of the eye may be followed through the puncta lachrymalia into the lachrymal sac, and thence downwards through the nasal duct into the inferior meatus of the nose.

This membrane is coated with a lamellated epithelium composed of vesicles and flattened scales, with central nuclei.

The *caruncula lachrymalis* is the small reddish body which occupies

---

* Henry Meibomius, " de Vasis Palpebrarum Novis," 1666.

the inner angle or canthus of the eye. In health it presents a bright pink tint, in sickness it loses its colour and becomes pale. It consists of an assemblage of mucous follicles, and is the source of the whitish secretion which so constantly forms at the inner angle of the eye. It is frequently found studded with short hairs.

Immediately to the outer side of the caruncula, is a slight duplicature of the conjunctiva, called *plica semilunaris,* which is the rudiment of the third lid of animals, the *membrana nictitans* of birds.

Vessels and nerves. — The palpebræ are supplied internally with *arteries* from the ophthalmic, and externally from the facial and transverse facial. Their *nerves* are branches of the fifth and of the facial.

LACHRYMAL APPARATUS.

The *lachrymal apparatus* consists of the lachrymal gland with its excretory ducts; the puncta lachrymalia, and lachrymal ducts; the lachrymal sac and nasal duct.

The *lachrymal gland* is a small flattened bilobate body, situated at the upper and outer angle of the eye, resting upon the eyeball by its under surface, and against the wall of the orbit by the upper. Its secretion is poured out upon the surface of the conjunctiva by seven small excretory ducts.

Lachrymal ducts. — Near to the inner canthus are two slight projections on the edges of the eyelids. These are the lachrymal tubercles; and upon the point of each may be seen a small opening, the *punctum lachrymale,* the commencement of the corresponding lachrymal duct. From these points the *lachrymal ducts* proceed to the lachrymal sac. The *superior* duct at first ascends, and then turns suddenly inwards towards the sac, forming an abrupt angle. The inferior duct forms the same kind of angle, by descending at first, and then turning abruptly inwards. They are dense and elastic in structure, and remain constantly open, so that they act like capillary tubes in absorbing the tears from the surface of the eye. The two fasciculi of the tensor tarsi muscle are inserted into these ducts, and serve to draw them inwards.

The *lachrymal sac* is the upper extremity of the nasal duct, and is scarcely more dilated than the rest of the canal. It is lodged in the groove of the lachrymal bone, and is often distinguished internally from the nasal duct by a semilunar or circular valve. It consists of mucous membrane, but is covered in and retained in its place by a fibrous expansion, derived from the tendon of the orbicularis, which is inserted into the ridge on the lachrymal bone ; it is also covered by the tensor tarsi muscle, which arises from the same ridge, and in its action upon the lachrymal ducts may serve to compress the lachrymal sac.

The *nasal duct* is a short canal directed downwards, backwards, and

a little inwards to the inferior meatus of the nose, where it terminates by an expanded orifice. It is lined by the mucous membrane, which is continuous with the conjunctiva above and the pituitary membrane of the nose below. Obstruction from inflammation and suppuration of this duct constitute the disease called fistula lachrymalis.

Vessels and nerves. — The lachrymal gland is supplied with blood by the lachrymal branch of the ophthalmic artery, and with nerves by the lachrymal branch of the ophthalmic and orbital branch of the superior maxillary.

THE ORGAN OF HEARING.

The *ear* is composed of three parts. 1. *External ear.* 2. *Middle ear*, or *tympanum.* 3. *Internal ear*, or *labyrinth.*

The EXTERNAL EAR consists of two portions, the *pinna* and *meatus ;* the former representing a kind of funnel which collects the vibrations of the atmosphere, called sounds, and the latter a tube which conveys the vibrations to the tympanum.

The *pinna* presents a number of folds and hollows upon its surface, which have different names assigned to them. Thus the external folded margin is called the *helix* (ἕλιξ, a fold). The elevation parallel to and in front of the helix is called *antihelix* (ἀντὶ, opposite). The pointed process, projecting like a valve over the opening of the ear from the face, is called the *tragus* (τράγος, a goat), probably from being sometimes covered with bristly hair like that of a goat ; and a tubercle opposite to this is the *antitragus.* The lower dependent and fleshy portion of the pinna is the *lobulus.* The space between the helix and antihelix is named the *fossa innominata.* Another depression is observed at the upper extremity of the antihelix, which bifurcates and leaves a triangular space between its branches called the *scaphoid fossa ;* and the large central space to which all the channels converge is the *concha*, which opens directly into the *meatus.*

The pinna is composed of *integument, fibro-cartilage, ligaments*, and *muscles.*

The *integument* is thin, and closely connected with the fibrocartilage.

The *fibro-cartilage* gives form to the pinna, and is folded so as to produce the various convexities and grooves which have been described upon its surface.

The *helix* commences in the concha, and partially divides that cavity into two parts ; on its anterior border is a tubercle for the attachment of the attrahens aurem muscle, and a little above this a small vertical fissure, the *fissure of the helix.* The termination of the helix and antihelix forms a lengthened process, the *processus caudatus*, which is separated from the concha by an extensive fissure. Upon

the anterior surface of the tragus is another fissure, the *fissure of the tragus*, and, in the lobulus, the fibro-cartilage is wholly deficient. The fibro-cartilage of the meatus, at the upper and anterior part of the cylinder, is divided from the concha by a fissure which is closed in the entire ear by ligamentous fibres; it is firmly attached at its termination to the processus auditorius.

The *ligaments* of the external ear are those which attach the pinna to the side of the head; viz. the anterior, posterior, and ligament of the tragus; and those of the fibro-cartilage, which serve to preserve its folds and connect the opposite margins of the fissures. The latter are two in number,—the ligament between the concha and the processus caudatus, and the broad ligament which extends from the upper margin of the fibro-cartilage of the tragus to the helix, and completes the meatus.

The proper *muscles* of the pinna are the—

> Major helicis,
> Minor helicis,
> Tragicus,
> Antitragicus,
> Transversus auriculæ.

The *major helicis* is a narrow band of muscular fibres situated upon the anterior border of the helix, just above the tragus.

The *minor helicis* is placed upon the posterior border of the helix, at its commencement in the fossa of the concha.

The *tragicus* is a thin quadrilateral layer of muscular fibres, situated upon the tragus.

The *antitragicus* arises from the antitragus, and is inserted into the posterior extremity, or processus caudatus of the helix.

The *transversus auriculæ*, partly tendinous and partly muscular, extends transversely from the convexity of the concha to that of the helix, on the posterior surface of the pinna.

These muscles are rudimentary in the human ear, and deserve only the title of muscles in the ears of animals. Two other muscles are described by Mr. Tod,[*] the *obliquus auris* and *contractor meatús*, or *trago-helicus*.

The *meatus auditorius* is a canal, partly cartilaginous and partly osseous, about an inch in length, which extends inwards and a little forwards from the concha to the tympanum. It is narrower in the middle than at each extremity, forms an oval cylinder, the long diameter being vertical, and is slightly curved upon itself, the concavity looking downwards.

It is lined by an extremely thin pouch of cuticle, which, when

---

[*] " The Anatomy and Physiology of the Organ of Hearing," by David Tod, 1832.

withdrawn after maceration, preserves the form of the meatus. Some stiff short hairs are also found in its interior, which stretch across the tube, and prevent the ingress of insects and dust. Beneath the cuticle are a number of small *ceruminous follicles*, which secrete the wax of the ear.

Vessels and nerves.—The pinna is plentifully supplied with *arteries;* by the anterior auricular from the temporal, and by the posterior auricular from the external carotid.

Its *nerves* are derived from the auricular branch of the fifth, and the auricularis magnus of the cervical plexus.

TYMPANUM.—The tympanum is an irregular bony cavity, compressed from without inwards, and situated within the petrous bone. It is bounded *externally* by the meatus and membrana tympani; *internally*, by its inner wall; and in its *circumference* by the petrous bone and mastoid cells.

Fig. 135.*
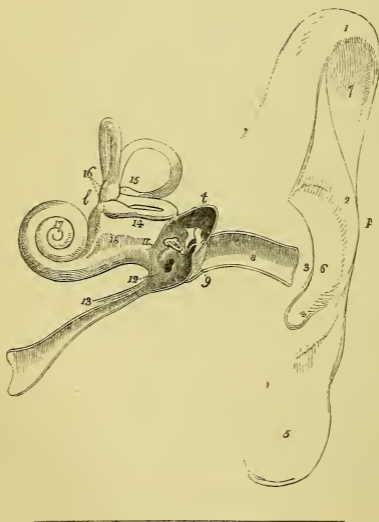

* A diagram of the ear. *p.* The pinna. *t.* The tympanum. *l.* The labyrinth. 1. The upper part of the helix. 2. The antihelix. 3.

The *membrana tympani* is stretched obliquely from above down-wards across the extremity of the meatus auditorius, and gives attach-ment by its centre and inner surface to the handle of the malleus. It is depressed towards the centre, being concave towards the meatus, and convex towards the tympanum, and is composed of *three layers,* an *external* cuticular, *middle* fibrous and muscular, and *internal* mucous, derived from the mucous lining of the tympanum.

The tympanum contains three small bones, *ossicula auditûs,* viz. the—

> Malleus,
> Incus,
> Stapes.

The *malleus (hammer)* consists of a head, neck, handle (*manu-brium*), and two processes, *long (processus gracilis),* and *short (proces-sus brevis).* It is attached by the manubrium to the membrana tym-pani, being enclosed between the mucous and fibrous layer, and ex-tending by its extremity to near the middle of the membrane. The long process descends to the fissura Glaseri, and gives attachment to the laxator tympani muscle. Into the short process is inserted the tendon of the tensor tympani, and the head of the bone articulates with the incus.

The *incus (anvil)* is named from an imagined resemblance to an anvil. It has also been likened to a bicuspid tooth, having one root longer, and widely separated from the other. It consists of two pro-cesses, which unite nearly at right angles, and at their junction form a flattened body, to articulate with the head of the malleus. The short process is free; the long process descends nearly parallel with the handle of the malleus, and curves inwards, near to its termination. At its extremity is a small globular projection, the *os orbiculare,* which is a distinct bone in the fœtus, but becomes anchylosed to the

---

The tragus.   4. The antitragus.   5. The lobulus.   6. The concha. 7. The upper part of the fossa innominata.   8. The meatus.   9. The membrana tympani, divided by the section.   10. The three little bones, crossing the area of the tympanum, malleus, incus, and stapes; the foot of the stapes blocks up the fenestra ovalis upon the inner wall of the tympanum.   11. The promontory.   12. The fenestra rotunda ; the dark opening above the ossicula leads into the mastoid cells.   13. The Eustachian tube ; the little canal upon this tube contains the tensor tympani muscle in its passage to the tympanum.   14. The vestibule.   15. The three semicircular canals, horizontal, perpendicular, and oblique.   16. The ampullæ upon the perpendicular and horizontal canals.   17. The cochlea.   18. The convexities of the two tubuli which communicate with the tympanum and vestibule; the one is the scala tympani, terminating at 12 ; the other is the scala vestibuli.

long process of the incus in the adult.   It articulates with the head of
the stapes.

The *stapes* is shaped like a stirrup, to which it bears a close re-
semblance.   Its head articulates with the os orbiculare, and the two
branches are connected by their extremities with a flat oval-shaped
plate, representing the foot of the stirrup, which fits accurately the
opening between the tympanum and the vestibule, the *fenestra ovalis.*
The neck of the stapes gives attachment to the stapedius muscle.

The *muscles* of the *tympanum* are four in number, the —

> Tensor tympani,
> Laxator tympani,
> Laxator tympani minor,
> Stapedius.

To these Mr. Tod has added five others, the *posterior mallei,*
superior capitis mallei, obliquus incudis externus posterior, triangu-
laris incudis, and *musculus,* or *structura stapedius inferior ;* for the
history of which we must refer the lover of minute anatomy to the
work previously quoted.

The *tensor tympani arises* from the spinous process of the sphenoid,
from the petrous portion of the temporal bone, and from the Eusta-
chian tube, and passes forwards in a distinct canal, separated from the
tube by the processus cochleariformis, to be *inserted* into the handle of
the malleus, immediately below the commencement of the processus
gracilis.

The *laxator tympani arises* from the spinous process of the sphenoid
bone, and passes through an opening in the fissura Glaseri, to be *in-*
serted into the long process of the malleus.

The *laxator tympani minor arises* from the upper margin of the
meatus, and is *inserted* into the handle of the malleus, near to the
processus brevis.

The *stapedius arises* from the interior of the pyramid, and escapes
from its summit to be *inserted* into the neck of the stapes.

The *openings* in the tympanum are ten in number, *five large* and
five small ; they are —

Large Openings.	Small Openings.
Meatus auditorius,	Entrance of the chorda tympani,
Fenestra ovalis,	Exit of the chorda tympani,
Fenestra rotunda,	For the laxator tympani,
Mastoid cells,	For the tensor tympani,
Eustachian tube.	For the stapedius.

The opening of the *meatus auditorius* has been previously described·
The *fenestra ovalis* is an oval opening, situated in the upper part of
the inner wall of the tympanum, directly opposite the meatus ; it is
the opening of communication between the tympanum and vestibule,

and is closed by the foot of the stapes and by the lining membranes of both cavities.

The *fenestra rotunda* is somewhat triangular in its form, and situated in the inner wall of the tympanum, below and rather posteriorly to the fenestra ovalis, from which it is separated by a bony elevation, called the *promontory*. It serves to establish a communication between the tympanum and the cochlea. In the fresh subject it is closed by a proper membrane, as well as by the mucous lining of both cavities.

The *mastoid cells* are very numerous, and occupy the whole of the interior of the mastoid process, and part of the petrous bone. They communicate by a large irregular opening with the upper and posterior circumference of the tympanum.

The *Eustachian tube* is a canal of communication extending obliquely between the pharynx and the anterior circumference of the tympanum. In structure it is partly fibro-cartilaginous and partly osseous, is broad and expanded at its pharyngeal extremity, and narrow and compressed at the tympanum.

The *smaller openings* serve for the transmission of the chorda tympani nerve, and three of the muscles of the tympanum.

The *opening* by which the *chorda tympani enters* the tympanum, is near the root of the pyramid, at about the middle of the *posterior wall*.

The *opening of exit* for the *chorda tympani*, is at the fissura Glaseri in the *anterior wall* of the tympanum.

The *opening for the laxator tympani muscle* is also situated in the fissura Glaseri, in the *anterior wall* of the tympanum.

The *opening for the tensor tympani muscle* is in the *anterior wall*, immediately above the opening of the Eustachian tube.

The *opening for the stapedius muscle* is at the apex of a conical bony eminence, called the pyramid, which is situated on the *posterior wall* of the tympanum, immediately behind the fenestra ovalis.

Directly *above* the fenestra ovalis is a *rounded ridge* formed by the projection of the *aquæductus Fallopii*.

Beneath the fenestra ovalis, and separating it from the fenestra rotunda, is the *promontory*, a rounded projection channelled upon its surface by three small grooves, which lodge the three tympanic branches of Jacobson's nerve.

The *foramina* and *processes of the tympanum* may be arranged, according to their situation, into four groups.

1. In the *external wall* is the *meatus auditorius*, closed by the *membrana tympani*.

2. In the *inner wall*, from above downwards, are the—

        Ridge of the aquæductus Fallopii,
        Fenestra ovalis,
        Promontory,
        Grooves for Jacobson's nerve,
        Fenestra rotunda.

3. In the *posterior wall* are the—

> Opening of the mastoid cells,
> Pyramid,
> Opening for the stapedius,
> Apertura chordæ (entrance).

4. In the *anterior wall* are the—

> Eustachian tube,
> Opening for the tensor tympani,
> Opening for the laxator tympani,
> Apertura chordæ (exit).

The tympanum is lined by a *vascular mucous membrane*, which invests the ossicula and chorda tympani, and forms the internal layer of the membrana tympani. From the tympanum it is reflected into the mastoid cells, which it lines throughout, and passes through the Eustachian tube to become continuous with the mucous membrane of the pharynx.

Vessels and *Nerves.* — The *arteries* of the tympanum are derived from the internal maxillary, internal carotid, and posterior auricular.

Its *nerves* are—1. Minute branches of the *facial*, which are distributed to the muscles. 2. The *chorda tympani*, which leaves the facial nerve near the stylo-mastoid foramen, and arches upwards to enter the tympanum at the root of the pyramid ; it then passes forwards between the handle of the malleus and long process of the incus, to the opening in the fissura Glaseri. 3. The *tympanic branches of Jacobson's nerve*, which are distributed to the membranes of the fenestra ovalis and fenestra rotunda, and to the Eustachian tube, and form a plexus by communicating with the carotid plexus and otic ganglion.

INTERNAL EAR.

The *internal ear* is called *labyrinth*, from the complexity of its communications ; it consists of a series of cavities which are channelled through the substance of the petrous bone, and is situated between the cavity of the tympanum and the meatus auditorius internus.

The *labyrinth* consists of the—

> Vestibule,
> Semicircular canals,
> Cochlea.

The VESTIBULE is a small oval cavity, situated immediately within the inner wall of the tympanum. It is named vestibule, from being, as it were, the hall of communication between the other cavities of the ear. It therefore presents a number of openings, corresponding with

these different cavities. They may be arranged, like those of the tympanum, into *large* and *small*.

The *large openings* are seven in number, viz. the —

> Fenestra ovalis,
> Scala vestibuli,
> Five openings of the three semicircular canals.

The *small openings* are the —

> Aquæductus vestibuli,
> Openings for small arteries,
> Three openings for branches of the auditory nerve.

The *fenestra ovalis* is closed by the lining membrane of the vestibule, and by the foot of the stapes. It is the opening into the tympanum.

The opening of the *scala vestibuli* is the communication between the vestibule and the cochlea.

The *aquæductus vestibuli* is the commencement of the small canal which opens upon the posterior surface of the petrous bone. It gives passage to a small artery, and to a small vein which terminates in the superior petrosal sinus.

The *openings* for the *arteries* and *nerves* are situated in the internal wall of the vestibule, and correspond with the termination of the meatus auditorius internus.

The SEMICIRCULAR CANALS are three bony passages which communicate with the vestibule; one is *perpendicular* in its direction, and corresponds with a tubercle upon the anterior surface of the petrous bone; another is *oblique;* and the third *horizontal.* Each canal presents a dilatation at one extremity, which is called *ampulla.* The two undilated extremities of the perpendicular and oblique canals unite to form a single tube; all the others open singly into the vestibule, hence the *five openings* of the *three canals.*

The vestibule contains two sacs, formed by the expansion of the auditory nerve. The larger of these is the *utriculus communis*, the smaller the *sacculus proprius.* The semicircular canals contain tubes of nervous membrane, which communicate with the utriculus communis, and form three dilatations, corresponding with the ampullæ at the extremities of the canals. These sacs, together with the nervous tubes lodged in the canals, contain a limpid secretion, which is called *liquor of Cotunnius.** The sacs likewise contain a calcareous deposit, which is analogous to the otolites, or calcareous crystalline masses

---

* Dominico Cotunnius, an Italian physician; his dissertation "De Aquæductibus Auris Humanæ Internæ," was published in Naples in 1761.

found in the vestibular sac of fishes. This deposit has been described by Breschet, and is called by him *otoconite* (οὖς, ὦτος, the ear; κόνις, dust).

The sacs and membranous canals do not completely fill the cavities of the bone; but leave a space which is occupied by another fluid, the liquor of Scarpa,* or *aqua labyrinthi*.

The vestibule and semicircular canals are lined by a thin *mucous membrane*, which secretes the aqua labyrinthi.

The COCHLEA (*snail shell*) is a spiral canal, which describes two turns and a half round a central pillar which is called *modiolus*. It is situated in the anterior part of the petrous bone, its base being directed backwards and inwards, and corresponding with the termination of the cul-de-sac of the meatus auditorius internus.

The canal of the cochlea is divided into two equal parts by a thin bony lamina, *lamina spiralis*, which is wound spirally around the modiolus. The two half canals, thus formed, are called *scala tympani* and *scala vestibuli*.

At the apex of the cochlea the two scalæ communicate and form a dilated cavity, which is termed the *cupola*. The *lamina spiralis* is not continued entirely across the canal of the cochlea, but is completed by the mucous membrane which lines its interior. Near to the termination of the scala tympani is the opening of a small canal, *aquæ-ductus cochleæ*, which passes backwards to the jugular fossa. It transmits a small vein from the cochlea, which opens into the commencement of the internal jugular vein.

The cavity of the cochlea is lined throughout by a thin mucous membrane, which is continuous with that of the vestibule, but which closes the fenestra rotunda. It is filled with the aqua labyrinthi.

The *openings* into the cochlea are, the fenestra rotunda from the tympanum, the opening into the vestibule, the aquæductus cochleæ, and the openings for the branches of the auditory nerve.

AUDITORY NERVE.—When the auditory nerve reaches the extremity of the meatus auditorius internus, it divides into two branches. 1. The larger, or *anterior*, to the cochlea. 2. The smaller, or *posterior*, to the vestibule and semicircular canals.

The *anterior branch* divides into a number of minute filaments which pierce the base of the cochlea, and expand in its mucous lining: others enter the modiolus, which is hollowed into canals to receive them; and pass off through small openings in its circumference, to spread out in the mucous membrane covering the lamina spiralis.

---

* Antonio Scarpa is celebrated for several beautiful surgical and anatomical monographs; as, for example, his work on " Aneurism," " De Auditu et Olfactu," &c. An account of the aqua labyrinthi will be found in his anatomical observations, " De Structurâ Fenestræ Rotundæ, et de Tympano Secundario."

The *posterior*, or *vestibular portion* of the nerve divides into three branches, which are distributed,—1. The larger, to form the utriculus communis and the membranous tubes of the perpendicular and horizontal canals. 2. To form the sacculus proprius. 3. The smallest, to form the membranous tube of the oblique canal. The extremities of the nervous filaments, both in the cochlea and vestibule, form a papillary layer upon the internal surface of the nervous membrane like that of the retina.

The *arteries* of the labyrinth are derived principally from the auditory branch of the superior cerebellar artery.

ORGAN OF TASTE.

The *tongue* is composed of muscular fibres, which are distributed in layers arranged in various directions : thus, some are disposed *longitudinally*; others *transversely*; others, again, *obliquely* and *vertically*. Between the muscular fibres is a considerable quantity of adipose substance.

The *tongue* is *connected* posteriorly with the os hyoides by muscular attachment, and to the epiglottis by mucous membrane, forming the three folds which are called *frœna epiglottidis*. On either side it is held in connection with the lower jaw by mucous membrane, and in front a fold of that membrane is formed beneath its under surface, which is named *frœnum linguæ*.

The surface of the tongue is covered by a dense layer analogous to the corium of the skin, which gives support to the papillæ. A *raphé* marks the middle line of the organ, and divides it into symmetrical halves.

The *papillæ* of the *tongue* are the —

> Papillæ circumvallatæ,
> Papillæ conicæ,
> Papillæ filiformes,
> Papillæ fungiformes.

The *papillæ circumvallatæ* are of large size, and from fifteen to twenty in number. They are situated on the dorsum of the tongue, near its root, and form a row upon each side, which meets its fellow at the middle line, like the two branches of the letter A. Each papilla resembles a cone, attached by the apex to the bottom of a cup-shaped depression: hence they are also named, papillæ *calyciformes*. This cup-shaped cavity forms a kind of fossâ around the papilla, whence their name, *circumvallatæ*.

At the meeting of the two rows of these papillæ upon the middle of the root of the tongue, is a deep mucous follicle called *foramen cæcum*.

The *papillæ conicæ* and *filiformes* cover the whole surface of the tongue in front of the circumvallatæ, but are most abundant near its

apex. They are conical and filiform in shape, and have their points directed backwards.

The *papillæ fungiformes* are irregularly dispersed over the dorsum of the tongue, and are easily recognised amongst the other papillæ by their rounded heads and larger size. A number of these papillæ will generally be observed at the tip of the tongue.

Behind the papillæ circumvallatæ, at the root of the tongue, are a number of *mucous glands*, which open upon the surface. They have been improperly described as papillæ by some authors.

Vessels and *Nerves.* — The tongue is abundantly supplied with blood by the lingual arteries.

The *nerves* are three in number, and of large size :—1. The *gustatory* branch of the fifth, which is distributed to the papillæ, and is the nerve of common sensation and of taste. 2. The *glosso-pharyngeal*, which is distributed to the mucous membrane, follicles, and glands of the tongue, is a nerve of sensation and motion ; it also serves to associate the tongue with the pharynx and larynx. Panizza's experiments, tending to prove that this is the true nerve of taste, are rendered questionable by recent experiments. 3. The *lingual*, which is the motor nerve of the tongue, and is distributed to the muscles.

The *mucous membrane*, which invests the tongue, is continuous with the cutis along the margins of the lips. On either side of the frænum linguæ, it may be traced through the sublingual ducts into the sublingual glands, and along Wharton's * ducts into the submaxillary glands ; from the sides of the cheeks it passes through the openings of Stenon's† ducts to the parotid gland ; in the fauces, it forms the assemblage of follicles called tonsils, and may be thence traced downwards into the larynx and pharynx, where it is continuous with the general gastro-pulmonary mucous membrane.

Beneath the mucous membrane of the mouth are a number of small *glandular granules*, which pour their secretion upon the surface. A considerable number of them are situated within the lips, in the palate, and in the floor of the mouth. They are named from the position which they may chance to occupy, *labial, palatine glands,* &c.

ORGAN OF TOUCH.

The *skin* is composed of three layers, viz. the

> Cutis,
> Rete mucosum,
> Cuticle.

---

* Thomas Wharton, an English physician, devoted considerable attention to the anatomy of the various glands ; his work, entitled " Adenographia," &c. was published in 1656.

† Nicholas Stenon, a Danish anatomist : he was made professor in Copenhagen in 1672.

The *cutis* (dermis), or true skin, covers the entire surface of the body, and is continuous with the mucous membrane which lines its cavities. It consists of two layers, a deep one called *corium*, and a superficial or *papillary layer*.

The *corium* is the base of support to the skin, and owes its density of structure to an interlacement of fibrous bands which form a firm

Fig. 136. *

---
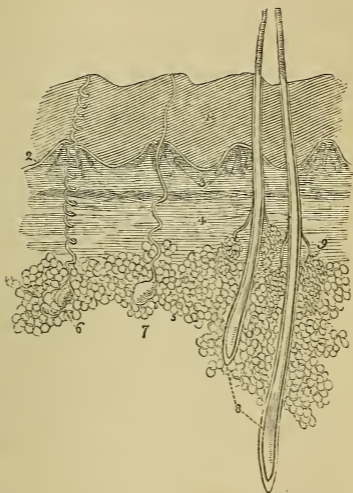

* The anatomy of the skin. 1. The cuticle, showing the oblique laminæ of which it is composed and the imbricated disposition of the ridges upon its surface. 2. The rete mucosum. 3. Two of the quadrilateral papillary masses, such as are seen in the palm of the hand or sole of the foot; they are composed of minute conical papillæ. 4. The deeper layer of the cutis, the corium. 5. Adipose vesicles; showing their appearance beneath the microscope. 6. A perspiratory gland with its spiral duct, such as is seen in the palm of the hand or sole of the foot. 7. Another perspiratory gland with a straighter duct, such as is seen in the scalp. 8. Two hairs from the scalp, enclosed in their follicles; their relative depth in the skin is preserved. 9. A pair of sebaceous glands, opening by short ducts into the follicle of the hair.

and elastic web. By its under surface it is connected with the common superficial fascia of the body, and presents a number of areolæ, in which are lodged small masses of adipose tissue.

On the upper surface, the fibres are more closely aggregated, and form a smooth plane for the support of the papillary layer.

The corium differs very much in thickness in different parts of the body; thus, on the lips, eyelids, and scrotum, it is extremely thin. On the head, back, soles of the feet, and palms of the hand, it is very thick; and on the more exposed parts of the body, it is much thicker than on those which are protected.

The *papillary layer* is soft, and formed by minute papillæ which cover every part of its surface. On the body generally, the papillæ are very small and irregular in their distribution: they are best seen in the palm of the hand or sole of the foot, where they are disposed in linear ridges, as indicated by the markings on the cuticle. The ridges of papillæ in these situations, are separated from each other by longitudinal furrows, and are divided by transverse furrows into small quadrilateral rounded masses. These quadrilateral masses are each composed of a considerable number of minute papillæ, which are conical in form and variable in length, one or two of the papillæ in each mass being generally longer than the rest. In the middle of the transverse furrow, between the papillæ, is the opening for the perspiratory duct.

The papillæ beneath the nail have a peculiar form and arrangement. At the root of the nail they are numerous, but small and very vascular; opposite to the part of the nail called *lunula*, they are scarcely raised above the surface, and less vascular; but beyond this point they form lengthened vascular plicæ, which afford a large surface for secretion. These lengthened papillæ deposit the horny secretion in longitudinal lamellæ, which give to the nail the ribbed appearance which it presents upon its surface.

Vessels and *Nerves.*— The papillæ are abundantly supplied with vessels and nerves, the former to enable them to perform the office of secretion in the production of the cuticle, the latter to give them the sensibility necessary to an organ of touch.

The *rete mucosum* is the soft medium which is situated between the papillary surface of the cutis and cuticle; after a careful maceration it may be separated as a distinct layer, particularly in the negro, where it is firmer than in the European, and contains the colouring matter of the skin.

The name rete mucosum, given to it by Malpighi, conveys a very inaccurate notion of its structure; for it is neither a network, nor is it mucous. It is thin upon the general surface of the body; but is thicker in the palm of the hand and sole of the foot, and presents a close correspondence with the thickness of the cuticle. Examined with the microscope, it is seen to be moulded accurately upon the papillæ, being thick in the spaces between these, and thin over their

convexities ; hence arises the appearance of a network. In the rete mucosum from the hand, these depressions are arranged in a linear series, as are the papillæ ; in other situations they are more irregular, but correspond always with the distribution of the papillæ.

The rete mucosum is the freshly secreted layer of cuticle, and gradually hardens as it approaches the surface. It has been shown by Henle to be composed of minute oval vesicular cells, which become converted in the hardened cuticle into flattened scales, each containing a central nucleus. The dark pigment of the negro exists in the form of small granules of colouring matter.

The *cuticle* (epidermis, scarf-skin) is the horny unorganised lamella which covers and protects the entire surface of the more delicate layers of the skin. In situations exposed to pressure, as the palm of the hand and sole of the foot, it is very thick ; on other parts it forms only a thin layer. The cuticle is marked on the surface by a network of lines : these are more numerous and larger near to joints, where they form deep wrinkles on account of the inelastic nature of its structure. Their appearance differs in different regions of the body ; but everywhere depends upon the same cause, the inelasticity of the cuticle. At the entrance to the cavities of the body, it is continuous with the epithelium or cuticular covering of the mucous membrane.

The cuticle is secreted by the cutis in the form of laminæ, the innermost and last-secreted layer being the rete mucosum. The laminæ are composed of minute scales with central nuclei, and are disposed obliquely, so as to project by their free extremities upon the surface of the skin ; in the palm of the hand and sole of the foot, these layers correspond with the elevations of the papillæ, and present an imbricated linear surface. This is particularly seen on the points of the fingers where the rows of papillæ have a circular arrangement.

Upon the inner surface of the cuticle a number of depressions and linear furrows are seen, corresponding with the projections of the papillæ. A number of conical processes are also observed on this surface, which correspond with the passage of hairs through the cuticle, and with the openings of the perspiratory ducts.

The *openings in the cuticle* are the *pores* or openings for the perspiratory ducts, the openings for the passage of the hairs, and those of the sebaceous follicles.

APPENDAGES TO THE SKIN.

The appendages to the skin are the nails, hairs, sebaceous glands, and perspiratory glands and ducts.

The *nails* are parts of the cuticle secreted in the same manner, composed of the same material, but disposed in a peculiar way to serve an especial purpose — the protection of the tactile extremities of the fingers. They are inserted by their root into a deep groove of the

skin (matrix), and are firmly attached to the papillary surface by the close connection of the papillæ with the longitudinal laminæ. The white semilunar segment near the root of the nail is called the *lunula*. The cuticle is closely connected with it all round, and in maceration the nail comes off with that layer.

The *hairs* have a very different structure and arrangement from that of the nails : they are inserted for a considerable depth within the integument, and terminate in conical or somewhat bulbous roots. Each hair is enclosed beneath the surface by a vascular secretory follicle, which regulates its form during its growth.

Hairs are very rarely completely cylindrical ; they are generally more or less compressed, and somewhat prismoid in form. The transverse section is reniform ; in texture it is dense and homogeneous towards the circumference, and porous and cellular in the centre like the pith of a plant.

The *sebaceous glands* are abundant in some parts of the skin, as in the armpits, the nose, &c., and vary in complexity of structure from a simple pouch-like follicle to a lobulated gland. At the extremity of the nose they have several lobes ; and in the scalp they are lobulated like a bunch of grapes, and terminate in the follicles of the hairs near the surface of the skin. They secrete an oily fluid which is poured out upon the surface of the skin, and tends to preserve the flexibility of the cuticle.

The *perspiratory ducts* are minute spiral tubes which commence in small lobulated glands, situated deeply in the integument beneath the corium and among the adipose vesicles. They are easily seen by examining a thin perpendicular section of the skin from the palm of the hand, with a lens of moderate power. Proceeding from the glands, the ducts ascend through the transverse fissure, between the quadrilateral masses of papillæ and through the rete mucosum, to terminate by open pores upon the surface of the cuticle. That portion of the tube which is situated in the cuticle, is pretty equally spiral; but that below the level of the papillary surface is very irregularly twisted, and is often nearly straight. In the scalp the tubes are serpentine, or but slightly curved.

A good view of the perspiratory ducts passing between the cutis and cuticle, may be obtained by peeling off the cuticle from the palm of the hand in a decomposing limb ; or by scalding a small portion of integument, and then separating the cuticle.

The *pores* are best observed during perspiration, when the fluid is seen oozing through their minute openings. In the hand and sole of the foot they are easily seen by the naked eye without this assistance. They are disposed at regular distances along the ridges of the cuticle, and give rise to the appearance of lines cutting the ridges transversely.

CHAPTER X.

OF THE VISCERA.

THAT part of the science of anatomy which treats of the viscera, is named splanchnology, from the Greek words σπλάνχνον, viscus, and λόγος. The viscera of the human body are situated in the three great internal cavities,—the cranio-vertebral, thorax, and abdomen. The viscera of the cranio-vertebral cavity—the brain and spinal cord, with the principal organs of sense—have been already described, in conjunction with the nervous system. The viscera of the chest are—the central organ of circulation, the heart; the organs of respiration, the lungs; and the thymus gland. The abdominal viscera admit of a subdivision into those which properly belong to that cavity, viz. the alimentary canal, liver, pancreas, spleen, kidneys, and supra-renal capsules, and those of the pelvis—the bladder and internal organs of generation.

THORAX.

The thorax is the conical cavity, situated at the upper part of the trunk of the body; it is narrow above and broad below, and is bounded *in front* by the sternum, six superior costal cartilages, ribs, and intercostal muscles; *laterally*, by the ribs and intercostal muscles; and, *behind*, by the same structures, and by the vertebral column, as low down as the upper border of the last rib and the first lumbar vertebra; *superiorly*, by the thoracic fascia and first ribs; and, *inferiorly*, by the diaphragm. It is much deeper on the posterior than on the anterior wall, in consequence of the obliquity of the diaphragm, and contains the heart, enclosed in its pericardium, with the great vessels; the lungs, with their serous coverings, the pleuræ; the œsophagus; some important nerves; and, in the fœtus, the thymus gland.

THE HEART.

The central organ of circulation, the heart, is situated between the two layers of pleura, which constitute the mediastinum, and is enclosed in a proper membrane, the pericardium.

Pericardium.—The pericardium is a fibro-serous membrane like the dura mater, and resembles that membrane in deriving its serous layer from the reflected serous membrane of the viscus which it encloses. It consists, therefore, of two layers, an external fibrous and an internal serous. The *fibrous* layer is attached, above, to the great vessels at the root of the heart, where it is continuous with the thoracic fascia; and below to the tendinous portion of the diaphragm. The serous membrane invests the heart with the commencement of its great vessels, and is then reflected upon the internal surface of the fibrous layer.

The heart is placed obliquely in the chest, the *base* being directed upwards and backwards towards the right shoulder; the *apex* forwards, and to the left, points to the space between the fifth and sixth ribs, at

*Fig. 137.**
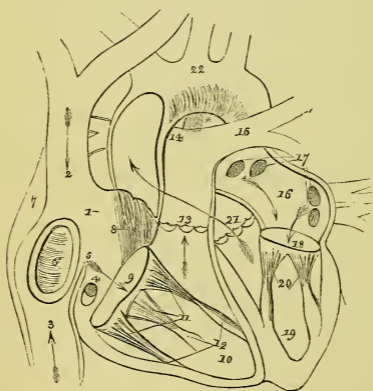

* The anatomy of the heart. 1. The right auricle. 2. The entrance of the superior vena cava. 3. The entrance of the inferior cava. 4. The opening of the coronary vein, half closed by the coronary valve. 5. The Eustachian valve. 6. The fossa ovalis, surrounded by the annulus ovalis. 7. The tuberculum Loweri. 8. The musculi pectinati in the appendix auriculæ. 9. The auriculo-ventricular opening. 10. The cavity of the right ventricle. 11. The tricuspid valve, attached by the chordæ tendineæ to the carneæ columnæ (12). 13. The pulmonary artery, guarded at its commencement by three semilunar valves. 14. The right pulmonary artery, passing beneath the arch and behind

about two or three inches from the sternum. Its *under side* is flattened, and rests upon the tendinous portion of the diaphragm; its *upper side* is rounded and convex, and formed principally by the right ventricle, and partly by the left. Surmounting the ventricles are the corresponding auricles, whose auricular appendages are directed forwards, and slightly overlap the root of the pulmonary artery. The pulmonary artery is the large anterior vessel at the root of the heart; it crosses obliquely the commencement of the aorta. The heart consists of two auricles and two ventricles, which are respectively named, from their position, right and left. The right is the venous side of the heart; it receives into its auricle the venous blood from every part of the body, by the superior and inferior cavæ and coronary vein. From the auricle the blood passes into the ventricle, and from the ventricle through the pulmonary artery, to the capillaries of the lungs. From these it is returned as arterial blood to the left auricle; from the left auricle it passes into the left ventricle; and from the left ventricle is carried through the aorta, to be distributed to every part of the body, and again returned to the heart by the veins. This constitutes the course of the *adult circulation*.

The heart is best studied *in situ*. If, however, it be removed from the body, it should be placed in the position indicated in the above description of its situation. A transverse incision should then be made along the ventricular margin of the right auricle, from the appendix to its right border, and crossed by a perpendicular incision, carried from the side of the superior to the inferior cava. The blood

---

the ascending aorta. 15. The left pulmonary artery, crossing in front of the descending aorta. * The remains of the ductus arteriosus, acting as a ligament between the pulmonary artery and arch of the aorta. The arrows mark the course of the venous blood through the right side of the heart. Entering the auricle by the superior and inferior cavæ, it passes through the auriculo-ventricular opening into the ventricle, and thence through the pulmonary artery to the lungs. 16. The left auricle. 17. The openings of the four pulmonary veins. 18. The auriculo-ventricular opening. 19. The left ventricle. 20. The mitral valve, attached by its chordæ tendineæ to two large columnæ carneæ, which project from the walls of the ventricle. 21. The commencement and course of the ascending aorta behind the pulmonary artery, marked by an arrow. The entrance of the vessel is guarded by three semilunar valves. 22. The arch of the aorta. The comparative thickness of the two ventricles is shown in the diagram. The course of the pure blood through the left side of the heart is marked by arrows. The blood is brought from the lungs by the four pulmonary veins into the left auricle, and passes through the auriculo-ventricular opening into the left ventricle, from whence it is conveyed by the aorta to every part of the body.

must then be removed. Some fine specimens of white fibrin are frequently found with the coagula; occasionally they are yellow and gelatinous. This appearance deceived the older anatomists, who called these substances " polypus of the heart:" they are also frequently found in the right ventricle, and sometimes in the left cavities.

The RIGHT AURICLE is larger than the left, and is divided into a principal cavity or sinus, and an appendix auriculæ. The interior of the sinus presents for examination five openings; two valves; two relics of fœtal structure; and two peculiarities in the proper structure of the auricle. They may be thus arranged:—

Openings . . . . .
$\left\{\begin{array}{l}\text{Superior cava,}\\ \text{Inferior cava,}\\ \text{Coronary vein,}\\ \text{Foramina Thebesii,}\\ \text{Auriculo-ventricular opening.}\end{array}\right.$

Valves . . . . . .
$\left\{\begin{array}{l}\text{Eustachian valve,}\\ \text{Coronary valve.}\end{array}\right.$

Relics of fœtal structure
$\left\{\begin{array}{l}\text{Annulus ovalis,}\\ \text{Fossa ovalis.}\end{array}\right.$

Structure of the auricle
$\left\{\begin{array}{l}\text{Tuberculum Loweri,}\\ \text{Musculi pectinati.}\end{array}\right.$

The *superior cava* returns the blood from the upper half of the body, and opens into the upper and front part of the auricle.

The *inferior cava* returns the blood from the lower half of the body, and opens into the lower and posterior wall, close to the partition between the auricles (septum auricularum). The direction of these two vessels is such, that a stream forced through the superior cava would be directed towards the auriculo-ventricular opening. In like manner, a stream rushing upwards by the inferior cava, would force its current against the septum auricularum; this is the proper direction of the two currents during fœtal life.

The *coronary vein* returns the venous blood from the substance of the heart; it opens into the auricle between the inferior cava and the auriculo-ventricular opening, under cover of the coronary valve.

The *foramina Thebesii* * are minute pore-like openings, by which the venous blood exhales directly from the muscular structure of the heart into the auricle, without entering the venous current. These openings are also found in the left auricle, and in the right and left ventricles.

---

* Adam Christian Thebesius. His discovery of the openings now known by his name is contained in his " Dissertatio Medica de Circulo Sanguinis in Corde," 1708.

The *auriculo-ventricular opening* is the large opening of communication between the auricle and ventricle.

The *Eustachian* valve* is a part of the apparatus of fœtal circulation, and serves to direct the placental blood from the inferior cava, through the foramen ovale into the left auricle. In the adult it is a mere vestige and imperfect, though sometimes it remains of large size. It is formed by a fold of the lining membrane of the auricle, containing some muscular fibres, is situated between the opening of the inferior cava and the auriculo-ventricular opening, and is generally connected with the coronary valve.

The *coronary valve* is a semilunar fold of the lining membrane, stretching across the mouth of the coronary vein, and preventing the reflux of the blood in the vein during the contraction of the auricle.

The *annulus ovalis* is situated on the septum auricularum, opposite the termination of the inferior cava. It is the rounded margin of the septum, which occupies the place of the foramen ovale of the fœtus.

The *fossa ovalis* is an oval depression corresponding with the foramen ovale in the fœtus. This opening is closed at birth by a thin valvular layer, which is continuous with the left margin of the annulus and is frequently imperfect at its upper part. The depression or fossa in the right auricle results from this arrangement. There is no fossa ovalis in the left auricle.

The *tuberculum Loweri* † is the portion of auricle intervening between the openings of the superior and inferior cavæ. Being thicker than the walls of the veins, it forms a projection, which was supposed, by Lower, to direct the blood from the superior cava into the auriculo-ventricular opening.

The *musculi pectinati* are small muscular columns situated in the appendix auriculæ. They are very numerous, and are arranged parallel with each other ; hence their cognomen, " *pectinati,*" like the teeth of a comb.

The RIGHT VENTRICLE is triangular and three-sided in its form. Its anterior side is convex, and forms the larger proportion of the front of the heart. The inferior side is flat, and rests upon the diaphragm ; and the inner side corresponds with the partition between the two ventricles, septum ventriculorum.

The right ventricle is to be laid open by making an incision parallel with, and a little to the right of, the middle line, from the pulmonary

---

* Bartholomew Eustachius, born at San Severino, in Naples, was Professor of Medicine in Rome, where he died in 1570. He was one of the founders of modern anatomy, and the first who illustrated his works with good engravings on copper.

† Richard Lower, M.D. " Tractatus de Corde ; item de Motu et Colore Sanguinis," 1669. His dissections were made upon quadrupeds, and his observations relate rather to animals than to man.

artery in front, to the apex of the heart, and thence by the side of the middle line behind, to the auriculo-ventricular opening.

It contains, to be examined, two openings, the auriculo-ventricular and that of the pulmonary artery; two apparatuses of valves, the tricuspid and semilunar; and a muscular and tendinous apparatus belonging to the tricuspid valves. They may be thus arranged:—

> Auriculo-ventricular opening,
> Opening of the pulmonary artery.
>
> Tricuspid valves,
> Semilunar valves.
>
> Chordæ tendineæ,
> Carneæ columnæ.

The *auriculo-ventricular opening* is surrounded by a fibrous ring, covered by the lining membrane of the heart. It is the opening of communication between the right auricle and ventricle.

The *opening of the pulmonary artery* is situated close to the septum ventriculorum, on the left side of the right ventricle, and upon the anterior aspect of the heart.

The *tricuspid valves* are three triangular folds of the lining membrane, strengthened by a thin layer of fibrous tissue. They are connected by their base around the auriculo-ventricular opening; and by their sides and apices, which are thickened, they give attachment to a number of slender tendinous cords, called chordæ tendineæ. The *chordæ tendineæ* are the tendons of the thick muscular columns (*columnæ carneæ*) which stand out from the walls of the ventricle, and serve as muscles to the valves. A number of these tendinous cords converge to a single muscular attachment. The tricuspid valves prevent the regurgitation of blood into the auricle during the contraction of the ventricle, and they are prevented from being themselves driven back, by the chordæ tendineæ and their muscular attachments.

This connection of the muscular columns of the heart to the valves, has caused their division into active and passive. The *active* valves are the tricuspid and mitral; the *passive* the mere folds of lining membrane, viz. the semilunar, Eustachian, and coronary.

Mr. T. W. King, of Guy's Hospital, has made the tricuspid valves a subject of special investigation, and has recorded his observations in a very interesting paper* in the Guy's Hospital reports. The valves consist, according to Mr. King, of *curtains, cords,* and *columns.* The

---

* " Essay on the Safety Valve Function in the Right Ventricle of the Human Heart," by T. W. King. Guy's Hospital Reports, vol. ii.

anterior valve or *curtain* is the largest, and is so placed as to prevent the filling of the pulmonary artery during the distension of the ventricle. The *right valve* or *curtain* is of smaller size, and is situated upon the right side of the auriculo-ventricular opening. The third valve, or "*fixed curtain,*" is connected by its cords to the septum ventriculorum. The *cords* (chordæ tendineæ) of the anterior curtain are attached, principally, to a long *column* (columna carnea), which is connected with the " right or thin and *yielding wall* of the ventricle." From the lower part of this column a transverse muscular band, the " *long moderator band,*" is stretched to the septum ventriculorum or " *solid wall* " of the ventricle. The right curtain is connected, by means of its *cords,* partly with the long column, and partly with its own proper column, the *second column,* which is also attached to the " *yielding wall* " of the ventricle. A third and smaller column is generally connected with the right curtain. The "*fixed curtain*" is named from its attachment to the " *solid wall* " of the ventricle, by means of cords only, without fleshy columns.

From this remarkable arrangement of the valves, it follows, that if the right ventricle be over distended, the thin or "*yielding wall*" will give way, and carry with it the columns of the anterior and right valves. The cords connected with these columns will draw down the edges of the corresponding valves, and produce an opening between the curtains, through which the superabundant blood may escape, and the ventricle be relieved from over pressure. This beautiful mechanism is therefore adapted, to fulfil the " function of a *safety valve.*"

The *columnæ carneæ* (fleshy columns) is a name expressive of the appearance of the internal walls of the ventricles, which seem formed of muscular columns interlacing in almost every direction. They are divided into three sets, according to the manner of their connection. 1. The greater number are attached by the whole of one side, and merely form convexities into the cavity of the ventricle. 2. Others are connected by both extremities, being free in the middle. 3. A few (columnæ papillares) are attached by one extremity to the walls of the heart, and by the other give insertion to the chordæ tendineæ.

The *semilunar valves,* three in number, are situated around the commencement of the pulmonary artery, being formed by a folding of its lining membrane, strengthened by a thin layer of fibrous tissue. They are attached by their convex borders, and free by the concave which are directed upwards in the course of the vessel, so that, during the current of the blood along the artery, they are pressed against the sides of the cylinder ; but if any attempt at regurgitation ensue, they are immediately expanded, and effectually close the entrance of the tube. The margins of the valves are thicker than the rest of their extent, and each valve presents in the centre of this margin a small

fibro-cartilaginous tubercle, called *corpus Arantii*,[*] which locks in with the two others during the closure of the valves, and secures the triangular space that would otherwise be left by the approximation of three semilunar folds.

Between the semilunar valves and the cylinder of the artery are three pouches, called the *pulmonary sinuses*. Similar sinuses are situated beneath the valves at the commencement of the aorta, and are much larger and more capacious than those of the pulmonary artery.

The *pulmonary artery* commences by a scalloped border, corresponding with the three valves, which are attached along its edge. It is connected to the ventricle by muscular fibres, and by the lining membrane of the heart.

The LEFT AURICLE is somewhat smaller than the right ; of a cuboid form, and situated more posteriorly. The *appendix auriculæ* is constricted at its junction with the auricle, and has an arborescent appearance ; it is directed forwards towards the root of the pulmonary artery, to which the auriculæ of both sides appear to converge.

The left auricle is to be laid open by a $\top$ shaped incision, the horizontal section being made along the border which is attached to the base of the ventricle.

It presents for examination five openings, and the muscular structure of the appendix ; these are,—

> Four pulmonary veins,
> Auriculo-ventricular opening,
> Musculi pectinati.

The *pulmonary veins*, two from the right and two from the left lung, open into the corresponding sides of the auricle. The two left pulmonary veins terminate frequently by a common opening.

The *auriculo-ventricular opening* is the aperture of communication between the auricle and ventricle.

The *musculi pectinati* are fewer in number than in the right auricle, and are situated only in the appendix auriculæ.

LEFT VENTRICLE.—The left ventricle is to be opened, by making an incision a little to the left of the septum ventriculorum, and continuing it around the apex of the heart, to the auriculo-ventricular opening behind.

The left ventricle is conical, both in external figure, and in the form of its internal cavity. It forms the apex of the heart, by projecting beyond the right ventricle, while the latter has the advantage in

---

[*] Julius Cæsar Arantius, Professor of Medicine in Bologna. He was a disciple of Vesalius, one of the founders of modern anatomy. His treatise " De Humano Fœtu," was published at Rome, in 1564.

length towards the base. Its walls are about seven lines in thickness, those of the right ventricle being about two lines and a half.

It presents for examination in its interior two openings, two valves, and the tendinous cords and muscular columns; they may be thus arranged :—

> Auriculo-ventricular opening,
> Aortic opening.
>
> Mitral valves,
> Semilunar valves.
>
> Chordæ tendineæ,
> Columnæ carneæ.

The *auriculo-ventricular opening* is a dense fibrous ring, covered by the lining membrane of the heart, but smaller in size than that of the right side.

The *mitral valves* are attached around the auriculo-ventricular opening, as are the tricuspid in the right ventricle. They are thicker than the tricuspid, and consist of only two segments, of which the larger is placed between the auriculo-ventricular opening and the commencement of the aorta, and acts the part of a valve to that foramen, during the filling of the ventricle. The difference in size of the two valves, both being triangular, and the space between them, has given rise to the idea of a "*bishop's mitre*," after which they are named. These valves, like the tricuspid, are furnished with an apparatus of tendinous cords, *chordæ tendineæ*, which are attached to two very large *columnæ carneæ*.

The *columnæ carneæ* admit of the same arrangement into three kinds, as on the right side. Those which are free by one extremity, the columnæ papillares, are only two in number, and much larger than those on the opposite side.

The *semilunar valves* are placed around the commencement of the aorta, like those of the pulmonary artery; they are similar in structure, and are attached to the scalloped border by which the aorta is connected with the ventricle. The tubercle in the centre of each fold is larger than those in the pulmonary valves, and it was these that Arantius particularly described; but the term "*corpora Arantii*," is now applied indiscriminately to both. The fossæ between the semilunar valves and the cylinder of the artery are much larger than those of the pulmonary artery; they are called the "*sinus aortici.*"

STRUCTURE OF THE HEART.

The arrangement of the fibres of the heart has been made the subject of careful and accurate investigation by Mr. Searle, to whose excellent article, "Fibres of the Heart," in the Cyclopædia of Anatomy and Physiology, I am indebted for the following summary of their distribution:—

For the sake of clearness of description, the fibres of the ventricles have been divided into three layers,— superficial, middle, and internal— all of which are disposed in a spiral direction around the cavities of the ventricles. The mode of formation of these three layers will be best understood by adopting the plan pursued by Mr. Searle in tracing the course of the fibres from the centre of the heart towards its periphery.

The left surface of the septum ventriculorum is formed by a broad and thick layer of fibres, which proceed backwards in a spiral direction around the posterior aspect of the left ventricle, and become augmented on the outer side of that ventricle, by other fibres derived from the bases of the two columnæ papillares. The broad and thick band formed by the fibres from these two sources, curves around the apex and lower third of the left ventricle, to the anterior border of the septum, where it divides into two bands,—a short or apicial band, and a long or basial band.

The *short* or *apicial band* is increased in thickness at this point by receiving a layer of fibres (derived from the root of the aorta and carneæ columnæ) upon its internal surface, from the right surface of the septum ventriculorum ; it is then continued onwards in a spiral direction from left to right, around the lower third of the anterior surface, and the middle third of the posterior surface of the right ventricle to the posterior border of the septum. From the latter point the short band is prolonged around the posterior and outer border of the left ventricle to the anterior surface of the base of that ventricle, and is inserted into the anterior border of the left auriculo-ventricular ring, and the anterior part of the root of the aorta and pulmonary artery.

The *long* or *basial band*, at the anterior border of the septum, passes directly backwards through the septum, forming its middle layer, to the posterior ventricular groove, where it becomes joined by fibres derived from the root of the pulmonary artery. It then winds spirally around the middle and upper third of the left ventricle to the anterior border of the septum, where it is connected by means of its internal surface with the superior fibres derived from the aorta, which form part of the right wall of the septum. From this point it is continued around the upper third of the anterior and posterior surface of the right ventricle to the posterior border of the septum, where it is connected with the fibres constituting the right surface of the septum ventriculorum. At the latter point the fibres of this band begin to be twisted upon themselves, like the strands of a rope, the direction of the twist being from below upwards. This arrangement of fibres is called, by Mr. Searle, " the rope ;" it is continued spirally upwards, forming the brim of the left ventricle, to the anterior surface of the base of that ventricle, where the twisting of the fibres ceases. The long band then curves inwards towards the septum, and spreads out upon the left surface of the septum into the broad and thick layer of fibres with which this description commenced.

The most inferior of the fibres of the left surface of the septum ventriculorum, after winding spirally around the internal surface of the apex of the left ventricle, so as to close its extremity, form a small fasciculus, which is excluded from the interior of the ventricle, and expands in a radiated manner over the surface of the heart, constituting its superficial layer of fibres. The direction of these fibres is, for the most part, oblique, passing from left to right on the anterior, and from right to left on the posterior surface of the heart, becoming more longitudinal near its base, and terminating by being inserted into the fibrous rings of the auriculo-ventricular openings, and of the pulmonary artery and aorta. Over the right ventricle the superficial fibres are increased in number by the addition of accessory fibres from the right surface of the septum, which pierce the middle layer, and take the same direction with the superficial fibres from the apex of the left ventricle, and of other accessory fibres from the surface of both ventricles.

From this description it will be perceived, that the *superficial layer* of fibres is very scanty, and is pretty equally distributed over the surface of both ventricles. The *middle layer* of both ventricles is formed by the two bands, short and long. But the *internal layer* of the two ventricles is very differently constituted: that of the left is formed by the spiral expansion of the fibres of the rope, and of the two columnæ papillares; that of the right remains to be described. The septum ventriculorum also consists of three layers, a *left layer*, the radiated expansion of the rope and carneæ columnæ; a *middle layer*, the long band; and a *right layer*, belonging to the proper wall of the right ventricle, and continuous both in front and behind with the long band, and in front also with the short band, and with the superficial layer of the right ventricle.

The *internal layer* of the *right ventricle* is formed by fasciculi of fibres which arise from the right segment of the root of the aorta, from the entire circumference of the root of the pulmonary artery, and from the bases of the columnæ papillares. The fibres from the root of the aorta, associated with some from the carneæ columnæ, constitute a layer which passes obliquely forwards upon the right side of the septum. The superior fibres coming directly from the aorta join the internal surface of the long band at the anterior border of the septum, while the lower two-thirds of the layer are continuous with the internal surface of the short band, some of its fibres piercing that band to augment the number of superficial fibres. The fibres derived from the root of the pulmonary artery, conjoined with those from the base of one of the columnæ papillares, curve forwards from their origin, and wind obliquely downwards and backwards around the internal surface of the wall of the ventricle to the posterior border of the septum, where they become continuous with the long band, directly that it has passed backwards through the septum.

Fibres of the Auricles.—The fibres of the auricles are disposed in

two layers, external and internal. The *internal layer* is formed of fasciculi which arise from the fibrous rings of the auriculo-ventricular openings, and proceed upwards, to enlace with each other, and constitute the appendices auricularum. These fasciculi are parallel in their arrangement, and in the appendices form projections and give rise to the appearance which is denominated musculi pectinati. In their course they give off branches which connect adjoining fasciculi, and form a columnar interlacement between them.

External Layer.—The fibres of the right auricle having completed the appendix, wind from left to right around the right border of this auricle, and along its anterior aspect, beneath the appendix, to the anterior surface of the septum. From the septum they are continued to the anterior surface of the left auricle, where they separate into three bands,—superior, anterior, and posterior. The *superior band* proceeds onwards to the appendix, and encircles the apex of the auricle. The *anterior band* passes to the left, beneath the appendix, and winds as a broad layer completely around the base of the auricle, and through the septum to the root of the aorta, to which it is partly attached, and from this point is continued onwards to the appendix, where its fibres terminate by interlacing with the musculi pectinati. The *posterior band* crosses the left auricle obliquely to its posterior part, and winds from left to right around its base, encircling the openings of the pulmonary veins; some of its fibres are lost upon the surface of the auricle, others are continued onwards to the base of the aorta; and a third set, forming a small band, is prolonged along the anterior edge of the appendix to its apex, where it is continuous with the *superior band.* The septum auricularum has four sets of fibres entering into its formation; 1. The fibres arising from the auriculo-ventricular rings at each side; 2. Fibres arising from the root of the aorta, which pass upwards to the transverse band, and to the root of the superior cava; 3. Those fibres of the anterior band that pass through the lower part of the septum in their course around the left auricle; and, 4. A slender fasciculus, which crosses through the septum from the posterior part of the right auriculo-ventricular ring to the left auricle.

It will be remarked from this description, that the left auricle is considerably thicker and more muscular than the right.

Vessels and Nerves.—The *arteries* supplying the heart are the anterior and posterior coronary.

The *veins* accompany the arteries, and empty themselves by the common coronary vein into the right auricle. The *lymphatics* terminate in the glands about the root of the heart. The *nerves* of the heart are derived from the cardiac plexuses, which are formed by communicating filaments from the sympathetic and pneumogastric.

ORGANS OF RESPIRATION AND VOICE.

The organs of respiration are the two lungs, with their air-tube, the trachea, to the upper part of which is adapted an apparatus of cartilages, constituting the organ of voice, or larynx.

THE LARYNX.

The *larynx* is situated at the forepart of the neck, between the trachea and the base of the tongue. It is composed of *cartilages, ligaments, muscles, vessels,* and *nerves,* and *mucous membrane.*

The *cartilages* are the—

> Thyroid,
> Cricoid,
> Two Arytenoid,
> Epiglottis.

The *thyroid* (θυρεὸς — εἶδος, like a shield) is the largest cartilage of the larynx: it consists of two lateral portions, or *alæ,* which meet at an acute angle in front, and form the projection which is known by the name of *pomum Adami.* Where the pomum Adami is prominent, a bursa mucosa is often found between it and the skin.

Each ala is quadrilateral, and forms a rounded border posteriorly, which terminates above, in the *superior cornu,* and below, in the *inferior cornu.* Upon the side of the ala is an *oblique line,* into which the sterno-thyroid muscle is inserted, and from which the thyro-hyoid takes its origin. Behind this is a *vertical line* which gives origin to the inferior constrictor muscle. In the *receding angle* formed by the meeting of the two alæ upon the inner side of the cartilage ; and near to its lower border, are attached the epiglottis, the chordæ vocales, the thyro-arytenoid, and thyro-epiglottidean muscles.

The *cricoid* (κρίκος — εἶδος, like a ring) is a ring of cartilage, narrow in front and broad behind, where it is surmounted by *two rounded surfaces,* which articulate with the arytenoid cartilages. Upon the middle line, posteriorly, is a *vertical ridge* which gives attachment to the œsophagus, and on each side of the ridge are the depressions which lodge the crico-arytenoidei postici muscles. On either side of the ring is a *glenoid cavity,* which articulates with the inferior cornu of the thyroid cartilage.

The *arytenoid cartilages* (ἀρυταίνα,* a pitcher), two in number, are

---

* This derivation has reference to the appearance of both cartilages taken together and covered by mucous membrane. In animals, which were the principal subjects of dissection among the ancients, the opening of the larynx with the arytenoid cartilages bears a striking resemblance to the mouth of a pitcher having a large spout.

triangular in form. They are broad below, where they articulate with
the upper border of the cricoid, and give attachment to the crico-
arytenoidei postici, crico-arytenoidei laterales, and thyro-arytenoidei
muscles, and chordæ vocales ; and pointed above, where they articulate
with two little curved cartilages, called *cornicula laryngis* (capitula
laryngis). On the posterior surface they are concave, and lodge the
arytenoideus muscle.

The *epiglottis* (ἐπιγλωττίς, upon the tongue) is a fibro-cartilage of a
yellowish colour, studded with a number of small mucous glands,
which are lodged in shallow pits upon its surface. It is shaped like a
cordate leaf, and is placed immediately in front of the opening of the
larynx, which it closes completely when the larynx is drawn up
beneath the base of the tongue. It is attached by its point to the
receding angle, between the two alæ of the thyroid cartilage.

Two small cartilaginous tubercles (cuneiform) are often found in the
folds of the mucous membrane which bound the opening of the larynx
laterally.

Ligaments.—The *ligaments* of the larynx are numerous, and may
be arranged into four groups : 1. Those which articulate the thyroid
with the os hyoides. 2. Those which connect it with the cricoid.
3. Ligaments of the arytenoid cartilages. 4. Ligaments of the epi-
glottis.

1. The ligaments which connect the thyroid cartilage with the os
hyoides are three in number : —

The two *thyro-hyoidean ligaments* pass between the superior cornua
of the thyroid and the extremities of the greater cornua of the os
hyoides : a sesamoid bone is found in each.

The *thyro-hyoidean membrane* is a broad membranous layer, occupy-
ing the entire space between the thyroid cartilage and os hyoides. It
is pierced by the superior laryngeal nerve and artery.

2. The ligaments connecting the thyroid to the cricoid cartilage are
also three in number :—

Two *capsular ligaments*, with their synovial membranes, which
form the articulation between the inferior cornua of the thyroid and
the sides of the cricoid, and the *crico-thyroidean membrane*, through
which the operation of laryngotomy is performed. The latter is
generally crossed by a small artery, the inferior laryngeal.

3. The ligaments of the arytenoid cartilages are four in number :—

Two *capsular ligaments* and synovial membranes, which articulate
the arytenoid cartilages with the cricoid ; and the *thyro-arytenoid
ligaments*, or *chordæ vocales*, which pass backwards from the receding
angle of the thyroid cartilage, near to its lower border, to be inserted
into the bases of the arytenoid cartilages. The space between these
two ligaments is the glottis, or rima glottidis.

4. The ligaments of the epiglottis are five in number : —

1. Three folds of mucous membrane, one at the middle, and one
at each side, called *fræna epiglottidis*, which hold the epiglottis back

to the tongue. 2. *Epiglotto-hyoidean ligament,* which connects the epiglottis to the posterior surface of the os hyoides. 3. The ligament which attaches the epiglottis to the receding angle of the thyroid cartilage.

The *Muscles* of the larynx are eight in number: the five larger are the muscles of the chordæ vocales and rima glottidis ; the three smaller are muscles of the epiglottis.

The five muscles of the chordæ vocales and rima glottidis are the—

> Crico-thyroid,
> Crico-arytenoideus posticus,
> Crico-arytenoideus lateralis,
> Thyro-arytenoideus,
> Arytenoideus.
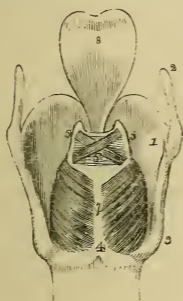

Fig. 138.*   *Fig.* 139.†
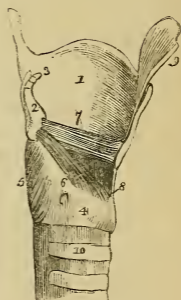

* A posterior view of the larynx. 1. The thyroid cartilage. 2. One of its ascending cornua. 3. One of the descending cornua. 4. The cricoid cartilage. 5, 5. The arytenoid cartilages. 6. The arytenoideus muscle, consisting of oblique and transverse fasciculi. 7. The crico-arytenoidei postici muscles. 8. The epiglottis.

† A side view of the larynx, one ala of the thyroid cartilage has been removed. 1. The remaining ala of the thyroid cartilage. 2. One of the arytenoid cartilages. 3. One of the cornicula laryngis. 4. The cricoid cartilage. 5. The crico-arytenoideus posticus muscle. 6. The crico-arytenoideus lateralis. 7. The thyro-arytenoideus. 8. The crico-thyroidean membrane. 9. One half of the epiglottis. 10. The upper part of the trachea.

The *crico-thyroid* muscle *arises* from the anterior surface of the cricoid cartilage, and is *inserted* into the lower and inner border of the thyroid.

The *crico-arytenoideus posticus arises* from the depression on the posterior surface of the cricoid cartilage, and is *inserted* into the outer angle of the base of the arytenoid.

The *crico-arytenoideus lateralis arises* from the upper border of the side of the cricoid, and is *inserted* into the outer angle of the base of the arytenoid cartilage.

The *thyro-arytenoideus arises* from the receding angle of the thyroid cartilage, close to the outer side of the chorda vocalis, and passes backwards parallel with the chord, to be *inserted* into the base of the arytenoid cartilage.

The *arytenoideus* muscle occupies the posterior concave surface of the arytenoid cartilages, between which it is stretched. It consists of three planes of transverse and oblique fibres ; hence it was formerly considered as several muscles, under the names of *transversi* and *obliqui.*

The three muscles of the epiglottis are the—

> Thyro-epiglottideus,
> Aryteno-epiglottideus superior,
> Aryteno-epiglottideus inferior (Hilton's muscle).

The *thyro-epiglottideus* appears to be formed by the upper fibres of the thyro-arytenoideus muscle : they spread out upon the external surface of the sacculus laryngis, on which they are lost ; a few of the anterior fibres being continued onwards to the side of the epiglottis.

The *aryteno-epiglottideus superior* consists of a few scattered fibres, which pass forwards in the fold of mucous membrane forming the lateral boundary of the entrance into the larynx, from the apex of the arytenoid cartilage to the side of the epiglottis.

The *aryteno-epiglottideus inferior.* — This muscle was discovered by Mr. Hilton, and is very important in relation to the sacculus laryngis, with which it is closely connected. It may be found by raising the mucous membrane immediately above the ventricle of the larynx. It *arises* by a narrow and fibrous origin from the arytenoid cartilage, just above the attachment of the chorda vocalis ; and passing forwards, and a little upwards, expands over the upper half, or two-thirds of the sacculus laryngis, and is *inserted* by a broad attachment into the side of the epiglottis.

Actions. — The crico-thyroid and arytenoid muscles are *contractors* of the rima glottidis ; the crico-arytenoideus posticus and lateralis, and the thyro-arytenoideus, are *dilators.*

The crico-thyroid muscles elongate, and thereby bring together the chordæ vocales, by drawing the thyroid cartilage downwards and forwards ; their posterior attachment at the arytenoid cartilages being

fixed. The arytenoid muscle approximates the arytenoid cartilages, and consequently the chordæ vocales, directly. The crico-thyroidei postici being attached to the outer angles of the bases of the arytenoid cartilages, draw them from each other, and stretch the chordæ vocales. The crico-arytenoidei laterales draw the arytenoid cartilages from each other, but relax the chordæ vocales; and the thyro-arytenoidei increase the width of the glottis, by directly relaxing the chordæ vocales.

The thyro-epiglottideus acts principally by compressing the glands of the sacculus laryngis and the sac itself: by its attachment to the epiglottis it would act feebly upon that valve. The aryteno-epiglottideus superior serves to keep the mucous membrane of the sides of the opening of the glottis tense, when the larynx is drawn upwards, and the opening closed by the epiglottis. Of the aryteno-epiglottideus, the " functions appear to be," writes Mr. Hilton, " to compress the subjacent glands which open into the pouch; to diminish the capacity of that cavity, and change its form; and to approximate the epiglottis and the arytenoid cartilage."

Mucous membrane. — The larynx is lined by the mucous membrane, which is continued from the mouth and pharynx, and prolonged onwards through the trachea and bronchi to the bronchial cells. The chordæ vocales form two horizontal projections of the mucous membrane, and constitute the lateral boundaries of the *glottis*, or *rima glottidis.* Immediately above the horizontal projection of the chorda vocalis, at each side, is a depressed fossa, the *ventricle of the larynx.* The superior boundary of the ventricle is an arched border of mucous membrane, which is very incorrectly termed the *superior chorda vocalis.* If the rounded extremity of a probe be introduced into the ventricle of the larynx, and then directed upwards, it will enter a considerable pouch, which has been recently described by Mr. Hilton as the *sacculus laryngis.* * From the ventricle of the larynx the saccu-

---

* This sac was discovered and described by Mr. Hilton before he was aware that it had already been pointed out by the older anatomists. I myself made a dissection, which I still possess, of the same sac in an enlarged state during the month of August, 1837, without any knowledge either of Mr. Hilton's labours, or Morgagni's account. The sac projected considerably above the upper border of the thyroid cartilage, and the extremity had been snipped off on one side in the removal of the muscles. The larynx was presented to me by Dr. George Moore of Camberwell: he had obtained it from a child who died of bronchial disease; and he conceived that this peculiar disposition of the mucous membrane might possibly explain some of the symptoms by which the case was accompanied. Cruveilhier made the same discovery in equal ignorance of Morgagni's description, for we read in a note at page 677, vol. ii. of his *Anatomie Descriptive,*—

lus is continued upwards, nearly as high as the upper border of the thyroid cartilage, and sometimes beyond it. When dissected from the interior of the larynx, it is found covered by the aryteno-epiglottideus muscle and a fibrous membrane, which is attached to the superior chorda vocalis below; to the epiglottis in front; and to the upper border of the thyroid cartilage above. If examined from the exterior of the larynx, it will be seen to be covered by the thyro-epiglottideus muscle. On the surface of its mucous membrane are the openings of sixty or seventy small follicular glands, which are situated in the sub-mucous tissue, and give its external surface a rough and ill-dissected appearance. This mucous secretion is intended for the lubrication of the chordæ vocales, and is directed upon them by two small valvular folds of mucous membrane, which are situated at the entrance of the sacculus.

The *entrance of the larynx* is formed by two folds of mucous membrane, stretched between the apices of the arytenoid cartilages and the sides of the epiglottis. The arytenoid glands and superior arytenoepiglottidean muscles are situated within these folds.

The *glands* of the larynx are, 1. The *epiglottic*—most improperly named—for it consists merely of a mass of fat, situated between the convexity of the epiglottis and the thyro-hyoid membrane. 2. The *arytenoid* glands, some small granules found in the folds of mucous membrane near the apex of the arytenoid cartilage.

Vessels and Nerves. — The *arteries* of the larynx are derived from the superior and inferior thyroid. The *nerves* are the superior laryngeal and recurrent laryngeal; both branches of the pneumogastric. The two nerves communicate with each other freely; but the superior laryngeal is distributed principally to the mucous membrane at the entrance of the larynx; the recurrent, to the muscles.

In children, and in the female, the larynx is less developed than in the adult male; the thyroid cartilage forms a more obtuse angle, and is less firm: in the male the angle is acute, and the cartilages often converted into bone.

––––––––––

" J'ai vu pour la première fois cette arrière cavité chez un individu affecté de phthisie laryngée, où elle était très-développée. Je fis des recherches sur le larynx d'autres individus, et je trouvai que cette disposition était constante. Je ne savais pas alors que Morgagni avait indiqué et fait représenter la même disposition." Cruveilhier compares its form very aptly to a " *Phrygian casque,*" and Morgagni's figure, Advers. 1. Epist. Anat. 8., plate 2. fig. 4., has the same appearance. But neither of these anatomists notice the follicular glands described by Mr. Hilton.

THE TRACHEA.

The TRACHEA extends from opposite the fifth cervical vertebra to opposite the third dorsal, where it divides into the two bronchi. The *right bronchus*, larger than the left, passes off nearly at *right angles*, to the upper part of the corresponding lung. The *left* descends *obliquely*, and passes beneath the arch of the aorta, to reach the left lung.

The *trachea* is composed of—

> Fibro-cartilaginous rings,
> Fibrous membrane,
> Mucous membrane,
> Longitudinal elastic fibres,
> Muscular fibres,
> Glands.

The *fibro-cartilaginous rings* are from fifteen to twenty in number, and extend for two-thirds around the cylinder of the trachea. They are deficient at the posterior part, where the tube is completed by fibrous membrane. The last ring has usually a triangular form in front. The rings are connected to each other by a membrane of *yellow elastic fibrous tissue*, which in the space between the extremities of the cartilages, posteriorly, forms a distinct layer.

The *longitudinal elastic fibres* are situated immediately beneath the mucous membrane on the posterior part of the trachea, and enclose the entire cylinder of the bronchial tubes to their ultimate terminations.

The *muscular* fibres form a thin layer, extending transversely between the extremities of the cartilages. On the posterior surface they are covered in by a cellulo-fibrous lamella, in which are lodged the *tracheal glands*. These are small flattened ovoid bodies, situated in great number between the fibrous and muscular layers of the membranous portion of the trachea, and also between the two layers of elastic fibrous tissue connecting the rings. They pour their secretion upon the mucous membrane.

Thyroid Gland.

The thyroid gland is one of those organs which it is found extremely difficult to classify from the absence of any positive knowledge with regard to its function. It is situated upon the trachea, and in an anatomical arrangement should therefore be considered in this place, although bearing no part in the function of respiration.

This gland consists of two lobes, which are placed one on each side of the trachea, and are connected with each other by means of an *isthmus*, which crosses its upper rings. There is considerable variety in the situation and breadth of this isthmus; which should be recollected in the performance of operations upon the trachea. In structure it appears to be composed of a dense cellular parenchyma, enclosing a great number of vessels. The gland is larger in young

subjects, and in females, than in the adult and males.   It is the seat of an enlargement called bronchocele, goître, or the Derbyshire neck.

A muscle is occasionally found connected with its upper border or with its isthmus; and attached, superiorly, to the body of the os hyoides, or to the thyroid cartilage.   It was named by Soemmering the " *levator glandulæ thyroideæ.*"

Vessels and Nerves. — It is abundantly supplied with blood by the superior and inferior thyroid arteries.   Sometimes an additional artery is derived from the arteria innominata, and ascends upon the front of the trachea to be distributed to the gland.   The wound of this vessel in tracheotomy, might be fatal to the patient.   The *nerves* are derived from the superior laryngeal and sympathetic.

THE LUNGS.

The lungs are two conical organs, situated one on each side of the chest, embracing the heart, and separated from each other by a membranous partition, the mediastinum.   On the external or thoracic side, they are convex and correspond with the form of the cavity of the chest ; internally, they are concave to receive the convexity of the heart.   Superiorly, they terminate in a tapering cone which extends above the level of the first rib, and inferiorly they are broad and concave, and rest upon the convex surface of the diaphragm.   Their posterior border is rounded and broad, the anterior sharp and marked by one or two deep fissures, and the inferior which surrounds the base is also sharp.

The colour of the lungs is pinkish grey, mottled, and variously marked with black.   The surface is figured with irregularly quadrilateral and pentagonal outlines which represent the lobules of the organ, and the area of each of these quadrilateral and pentagonal spaces is crossed by lighter lines.

Each lung is divided into two lobes, by a long and deep fissure which extends from the posterior surface of the upper part of the organ, downwards and forwards to near the anterior angle of its base.

In the right lung the upper lobe is subdivided by a second fissure, which extends obliquely forwards from the middle of the preceding to the anterior border of the organ, and marks off a small triangular lobe.

The *right lung* is larger than the left, in consequence of the inclination of the heart to the left side.   It is also shorter, from the great convexity of the liver, which presses the diaphragm upwards upon the right side of the chest considerably above the level of the left.   It has three lobes.

The left lung is smaller, has but two lobes ; but is longer than the right.

Each lung is retained in its place by its *root*, which is formed by the

pulmonary artery, pulmonary veins and bronchial tubes, together with the bronchial vessels and pulmonary plexuses of nerves. The large vessels of the root of each lung are arranged in a similar order from before, backwards, on both sides, viz.—

Pulmonary veins,
Pulmonary artery,
Bronchus.

From above, downwards, on the *right* side, this order is exactly reversed ; but on the *left* side the bronchus has to stoop beneath the arch of the aorta, which alters its position to the vessels. They are thus disposed on the two sides : —

Right.	*Left.*
Bronchus,	Artery,
Artery,	Bronchus,
Veins.	Veins.

Structure. — The lungs are composed of the ramifications of the bronchial tubes which terminate in bronchial cells (air cells), of the ramifications of the pulmonary artery and veins, bronchial arteries and veins, lymphatics and nerves. The whole of these structures being held together by cellular tissue, which constitutes their *parenchyma*.

Bronchial tubes. — The two bronchi proceed from the bifurcation of the trachea to their corresponding lungs. The right takes its course nearly at right angles with the trachea, and enters the upper part of the right lung, while the left, longer and smaller than the right, passes obliquely beneath the arch of the aorta, and enters the lung at about the middle of its root. Upon entering the lungs they divide into two branches, and each of these divides and subdivides dichotomously to their ultimate termination in small dilated sacs the bronchial or pulmonary cells.

The fibro-cartilaginous rings which are observed in the trachea become incomplete and irregular in shape in the bronchi, and in the smaller bronchial tubes are lost altogether. At the termination of these tubes the fibrous and muscular coats become extremely thin and are probably continued upon the lining mucous membrane of the air cells.

The *pulmonary artery*, conveying the dark and impure venous blood to the lungs, terminates in capillary vessels, which form a minute network upon the parietes of the bronchial cells, and then converge, to form the pulmonary veins by which the arterial blood, purified in its passage through the capillaries, is returned to the left auricle of the heart.

The *bronchial arteries*, branches of the thoracic aorta, ramify upon the bronchial tubes and in the tissue of the lungs, and supply them

with nutrition, while the venous blood is returned by the bronchial veins to the vena azygos.

The *lymphatics*, commencing upon the surface and in the substance of the lungs, terminate in the bronchial glands. These glands, very numerous and often of large size, are placed at the roots of the lungs, around the bronchi, and at the bifurcation of the trachea. In early life they resemble lymphatic glands in other situations; but in old age, and often in the adult, they are quite black, and filled with carbonaceous matter, and occasionally with calcareous deposits.

The *nerves* are derived from the pneumogastric and sympathetic. They form two plexuses,—*anterior pulmonary plexus*, situated upon the front of the root of the lungs, and composed chiefly of filaments from the great cardiac plexus; and posterior pulmonary plexus on the posterior aspect of the root of the lungs, composed principally of branches from the pneumogastric. The branches from these plexuses follow the course of the bronchial tubes, and are distributed to the bronchial cells.

PLEURÆ.

Each lung is enclosed, and its structure maintained, by a serous membrane—the pleura, which invests it as far as the root, and is thence reflected upon the parietes of the chest. That portion of the membrane which is in relation with the lung is called *pleura pulmonalis*, and that in contact with the parietes, *pleura costalis*. The reflected portion, besides forming the internal lining to the ribs and intercostal muscles, also covers the diaphragm and the thoracic surface of the vessels at the root of the neck.

The pleura must be dissected from off the root of the lung, to see the vessels by which it is formed and the pulmonary plexuses.

MEDIASTINUM.

The approximation of the two reflected pleuræ in the middle line of the thorax forms a septum which divides the chest into the two pulmonary cavities. This is the mediastinum. The two pleuræ are not, however, in contact with each other at the middle line in the formation of the mediastinum, but leave a space between them which contains all the viscera of the chest with the exception of the lungs. The mediastinum is divided into the *anterior*, *middle*, and *posterior*.

The *anterior mediastinum* is a triangular space, bounded in front by the sternum, and on each side by the pleura. It contains a quantity of loose cellular tissue, in which are found some lymphatic glands and vessels passing upwards from the liver; the remains of the thymus gland, the origins of the sterno-hyoid, and sterno-thyroid muscles, and the internal mammary vessels of the left side.

The *middle mediastinum* contains the heart enclosed in its peri-

cardium; the ascending aorta; the superior vena cava; the bifurcation of the trachea; the pulmonary arteries and veins; and the phrenic nerves.

The *posterior mediastinum* is bounded behind by the vertebral column, in front by the pericardium, and on each side by the pleura. It contains the descending aorta; the greater and lesser azygos veins, and superior intercostal vein; the thoracic duct; the œsophagus and pneumogastric nerves; and the great splanchnic nerves.

ABDOMEN.

The abdomen is the inferior cavity of the trunk of the body; it is *bounded in front* and *at the sides* by the lower ribs and abdominal muscles; *behind*, by the vertebral column and abdominal muscles; *above*, by the diaphragm; and, *below*, by the pelvis: and contains the alimentary canal, the organs subservient to digestion, viz. the liver, pancreas, and spleen, and the organs of excretion, the kidneys, with the supra-renal capsules.

Regions.—For convenience of description of the viscera, and reference to the morbid affections of this cavity, the abdomen is divided into certain districts or regions. Thus, if two transverse lines be carried around the body, the one parallel with the convexities of the ribs, the other with the highest points of the crests of the ilia, the abdomen will be divided into three zones. Again, if a perpendicular line be drawn at each side, from the cartilage of the eighth rib to the middle of Poupart's ligament, the three primary zones will each be subdivided into three compartments or regions, a middle and two lateral.

The middle region of the upper zone being immediately over the small end of the stomach, is called *epigastric* (ἐπὶ — γαστὴρ, over the stomach). The two lateral regions being under the cartilages of the ribs, are called *hypochondriac* (ὑπὸ — χόνδροι, under the cartilages). The middle region of the middle zone is the *umbilical* ; the two lateral, the *lumbar*. The middle region of the inferior zone is the *hypogastric* (ὑπὸ — γαστὴρ, below the stomach); and the two lateral, the *iliac*. In addition to these divisions, we constantly use the term *inguinal region*, in reference to the vicinity of Poupart's ligament.

Position of the Viscera.—In the *upper zone* will be seen the liver, extending across from the right to the left side; the stomach and spleen on the left, and the pancreas and duodenum behind. In the *middle zone* is the transverse portion of the colon, with the upper part of the ascending and descending colon, omentum, small intestines, mesentery; and, behind, the kidneys and supra-renal capsules. In the *inferior zone* is the lower part of the omentum and small intestines, the cæcum, ascending and descending colon, with the sigmoid flexure and ureters.

The smooth and polished surface, which the viscera and parietes

2 H

of the abdomen present, is due to the peritoneum which should in the next place be studied.

Fig. 140.*

---
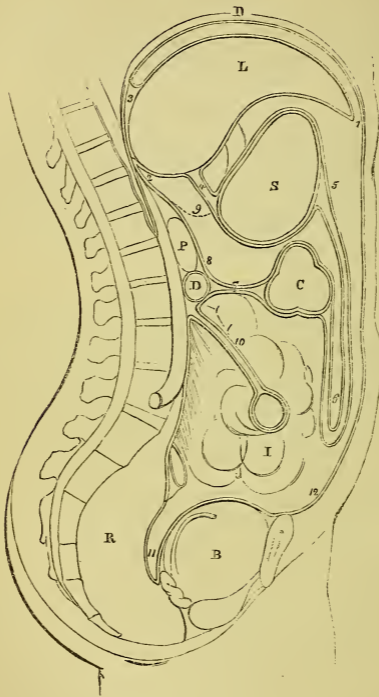

* The reflections of the peritoneum. D. The diaphragm. S. The stomach. C. The transverse colon. D. The transverse duodenum. P. The pancreas. I. The small intestines. R. The rectum. B. The urinary bladder. 1. The anterior layer of the peritoneum, lining the under surface of the diaphragm. 2. The posterior layer. 3. The two

PERITONEUM.

The *peritoneum* (περιτείνειν, to extend around) is a serous membrane, and therefore, a shut sac: a single exception exists in the human subject to this character. viz. in the female, where the peritoneum is perforated by the open extremities of the Fallopian tubes, and is continuous with their mucous lining.

The simplest idea that can be given of a serous membrane, which may apply equally to all, is, that it invests the viscus or viscera, and is then reflected upon the parietes of the containing cavity. If the cavity contain only a single viscus, the consideration of the serous membrane is extremely simple. But in the abdomen, where there are a number of viscera, the serous membrane passes from one to the other until it has invested the whole, before it is reflected on the parietes. Hence its reflections are a little more complicated.

In tracing the reflections of the peritoneum in the middle line, we commence with the diaphragm, which is lined by two layers, one from the parietes in front, *anterior*, and one from the parietes behind, *posterior*. These two layers of the same membrane, at the posterior part of the diaphragm, descend to the upper surface of the liver, forming the *coronary* and *lateral ligaments* of the liver. They then *surround* the *liver*, one going in front, the other behind that viscus, and, meeting at its under surface, pass to the stomach, forming the *lesser omentum*. They then, in the same manner, *surround* the *stomach*, and meeting at its lower border, descend for some distance in front of the intestines, and return to the transverse colon, forming the *great omentum*; they then *surround* the *transverse colon*, and pass directly backwards to the vertebral column, forming the transverse *meso-colon*. Here the two layers separate; the *posterior* ascends

----

layers passing to the posterior border of the liver, and forming the coronary ligament. 4. The lesser omentum; the two layers passing from the under surface of the liver to the lesser curve of the stomach. 5. The two layers meeting at the greater curve, then passing downwards and returning upon themselves, forming (6) the greater omentum. 7. The transverse meso-colon. 8. The posterior layer traced upwards in front of D, the transverse duodenum, and P, the pancreas, to become continuous with the posterior layer (2). 9. The foramen of Winslow; the dotted line bounding this foramen inferiorly, marks the course of the hepatic artery forwards, to enter between the layers of the lesser omentum. 10. The mesentery encircling the small intestine. 11. The recto-vesical fold, formed by the descending anterior layer. 12. The anterior layer traced upwards upon the internal surface of the abdominal parietes to the layer (1), with which the examination commenced.

in front of the pancreas and aorta, and returns to the posterior part of the diaphragm, where it forms the posterior layer with which we commenced. The *anterior* descends, *invests* all the *small intestines*, and returning to the vertebral column, forms the *mesentery*. It then descends into the pelvis in front of the rectum, which it holds in its place by means of a fold called *meso-rectum*, forms a pouch, the *recto-vesical fold*, between it and the bladder, ascends upon the posterior surface of the bladder, forming its false ligaments, and returns upon the anterior parietes of the abdomen to the diaphragm, whence we first traced it.

In the female, after descending into the pelvis in front of the rectum, it is reflected upon the posterior surface of the vagina and uterus. It then descends on the anterior surface of the uterus, and forms at either side the broad ligaments of that organ. From the uterus it ascends upon the posterior surface of the bladder and anterior parietes of the abdomen, and is continued, as in the male, to the diaphragm.

In this way the continuity of the peritoneum, as a whole, is distinctly shown, and it matters not where the examination commence, or where it terminate, still the same continuity of surface will be discernible throughout. If we trace it from side to side of the abdomen, we may commence at the umbilicus ; we then follow it outwards lining the inner side of the parietes to the ascending colon ; it surrounds that intestine ; it then surrounds the small intestine, and returning on itself forms the mesentery. It then invests the descending colon, and reaches the parietes on the opposite side of the abdomen, whence it may be traced to the exact point from which we started.

The viscera, which are thus shown to be invested by the peritoneum in its course from above downwards, are the—

> Liver,
> Stomach,
> Transverse colon,
> Small intestines,
> Pelvic viscera.

The folds, formed between these and between the diaphragm and the liver, are

(Diaphragm.)

Broad, coronary, and lateral ligaments.

(Liver.)

Lesser omentum.
(Stomach.)
Greater omentum.

> (Transverse colon.)
> Transverse meso-colon,
> Mesentery,
> Meso-rectum,
> Recto-vesical fold,

> False ligaments of the bladder.

And in the female, the

> Broad ligaments of the uterus.

The ligaments of the liver will be examined with that organ.

The *lesser omentum* is the duplicature passing between the liver and the upper border of the stomach. It is extremely thin, excepting at its right border, where it is free, and contains between its layers, the

> Hepatic artery,
> Ductus communis choledochus,
> Portal vein,
> Hepatic plexus of nerves,
> Lymphatics.

These structures are enclosed in a loose cellular tissue, called *Glisson's capsule.* * The relative position of the three vessels is,—the artery to the left, the duct to the right, and the vein between and behind.

If the finger be introduced behind this right border of the lesser omentum, it will be situated in an opening called the *foramen of Winslow.*† In *front* of the finger will lie the right border of the lesser omentum ; *behind* it the diaphragm covered by the ascending or posterior layer of the peritoneum ; *below,* the hepatic artery, curving forwards from the cœliac axis ; and, *above,* the lobus Spigelii. These, therefore, are the *boundaries of the foramen of Winslow,* which is nothing more than a constriction of the general cavity of the peritoneum at this point, arising out of the necessity for the hepatic and gastric arteries to pass forwards from the cœliac axis to reach their respective viscera.

If air be blown through the foramen of Winslow, it will descend behind the lesser omentum and stomach to the space between the descending and ascending pair of layers, forming the great omentum. This is sometimes called the lesser cavity of the peritoneum, and that external to the foramen the greater cavity ; in which case the

---

* Francis Glisson, Professor of Medicine in the University of Cambridge. His work, " De Anatomia Hepatis," was published in 1654.

† Jacob Benignus Winslow : his " Exposition Anatomique de la Structure du Corps Humain," was published in Paris in 1732.

foramen is considered as the means of communication between the two. There is a great objection to this division, as it might lead the inexperienced to believe that there were really two cavities. There is but one only, the foramen of Winslow being merely a constriction of that one, to facilitate the communication between the nutrient arteries and the viscera of the upper part of the abdomen.

The *great omentum* consists of *four layers of peritoneum*, the two which descend from the stomach, and the same two, returning upon themselves to the transverse colon. A quantity of adipose substance is deposited around the vessels which ramify through its structure. It would appear to perform a double function in the economy. 1st. Protecting the intestines from cold ; and, 2dly. Facilitating the movement of the intestines upon each other during their vermicular action.

The *transverse meso-colon* (μέσος, middle, being attached to the middle of the cylinder of the intestine) is the medium of connection between the transverse colon and the posterior wall of the abdomen. It also affords to the nutrient arteries a passage to reach the intestine ; and encloses between its layers, at the posterior part, the transverse portion of the duodenum.

The *mesentery* (μέσον ἔντερον, being connected to the middle of the cylinder of the small intestine) is the medium of connection between the small intestines and the posterior wall of the abdomen. It is oblique in its direction, being attached to the posterior wall, from the left side of the second lumbar vertebra to the right iliac fossa. It retains the small intestines in their places, and gives passage to the mesenteric arteries, veins, nerves, and lymphatics.

The *meso-rectum*, in like manner, retains the rectum in connection with the front of the sacrum. Besides this, there are some minor folds in the pelvis, as the *recto-vesical* fold, the *false ligaments of the bladder*, and *broad ligaments of the uterus*.

The *appendices epiploicæ* are small irregular pouches of peritoneum, filled with fat, and situated like fringes upon the large intestine.

Three other duplicatures of peritoneum are situated in the sides of the abdomen ; they are the gastro-splenic omentum, the ascending and descending meso-colon. The *gastro-splenic omentum* is the duplicature which connects the spleen to the stomach ; and the *ascending* and *descending meso-cola* are the folds which retain the corresponding portions of the colon in their situations.

Structure of serous membrane. — Serous membrane consists of two layers, an external or cellular layer, and an internal layer or epithelium. The *cellular layer* upon its outer surface is rough and vascular, and adherent to surrounding structures ; but on its inner surface is dense and smooth, and wholly deficient of vessels carrying red blood. The smooth and brilliant surface of serous membrane is due to a distinct epithelium, which has been shown by the excellent researches of Henle, to be composed of laminæ of vesicles, and of flattened polygonal scales with central nuclei, like the epithelium of mucous mem-

brane. Dr. Henle has observed this structure, which may be easily demonstrated with a good microscope upon the surface of all the serous membranes of the body, upon the surface of the lining membrane of arteries and veins, and upon synovial membranes.

The general characters of a serous membrane are its resemblance to a shut sac, and its secretion of a peculiar fluid, resembling the serum of the blood ; but neither of these characters is absolutely essential to the identity of a serous membrane ; for in the internal ear we have an instance of a mucous membrane being a shut sac, a condition not uncommon among animals.   Again, as we have shown above, the peritoneum in the female is perforated by the extremities of the Fallopian tubes ; while in reptiles there is a direct communication between its cavity and the medium in which they live.

From the variable nature of the secretion of these membranes, they have been divided into two classes—the true serous membranes, viz., the arachnoid, pericardium, pleuræ, peritoneum, and tunicæ vaginales, which pour out a secretion containing but a small proportion of albumen ; and the synovial membranes and bursæ which secrete a fluid containing a larger quantity of albumen.

ALIMENTARY CANAL.

The *alimentary canal* is a musculo-membranous tube, extending from the mouth to the anus.   It is variously named in the different parts of its course : hence it is divided into the

> Mouth,
> Pharynx,
> Œsophagus,
> Stomach,
> Small intestine $\begin{cases} \text{Duodenum,} \\ \text{Jejunum,} \\ \text{Ileum.} \end{cases}$
> Large intestine $\begin{cases} \text{Cæcum,} \\ \text{Colon,} \\ \text{Rectum.} \end{cases}$

The *mouth* is the irregular cavity which contains the organs of taste and the principal instruments of mastication.   It is bounded *in front* by the lips ; on either *side*, by the internal surface of the cheeks ; *above*, by the hard palate and teeth of the upper jaw ; *below*, by the tongue, by the mucous membrane stretched between the arch of the lower jaw and the under surface of the tongue, and by the teeth of the inferior maxilla ; and, *behind*, by the soft palate and fauces.

The *lips* are two fleshy folds, formed externally by common integument, and internally by mucous membrane, and containing between these two layers the muscles of the lips, a quantity of fat, and numer-

ous small labial glands. They are attached to the surface of the upper and lower jaw, and each lip is connected to the gum in the middle line by a fold of mucous membrane, the frænum labii superioris, and frænum labii inferioris, the former being the larger.

The *cheeks* (buccæ) are continuous on either hand with the lips, and form the sides of the face; they are composed of integument, a large quantity of fat, muscles, mucous membrane, and buccal glands.

The mucous membrane lining the cheeks is reflected above and below upon the sides of the jaws, and is attached posteriorly to the anterior margin of the ramus of the lower jaw. At about its middle, opposite to the second molar tooth of the upper jaw, is a papilla, upon which may be observed a small opening, the entrance of the duct of the parotid gland.

The *hard palate* is a dense structure, composed of mucous membrane, palatal glands, fibrous tissue, vessels, and nerves, and firmly connected to the palate processes of the superior maxillary and palate bones. It is bounded in front and on each side by the alveolar processes and gums, and is continuous behind with the soft palate. It is marked along the middle line by an elevated raphé, and presents upon each side of the raphé a number of transverse ridges and grooves. Near the anterior extremity, and immediately behind the middle incisor teeth, is a papilla which corresponds with the termination of the naso-palatine canal, and has been supposed to be endowed with a peculiar sensibility.

The *gums* are composed of a thick and dense mucous membrane, which is closely adherent to the periosteum of the alveolar processes, and embraces the necks of the teeth. They are remarkable for their hardness and insensibility, and for their close contact, without adhesion, to the surface of the tooth. From the neck of the tooth they are reflected into the alveolus, and become continuous with the periosteal membrane of that cavity.

The *tongue* has been already described as an organ of sense; it is invested by mucous membrane, which is reflected from its under part upon the inner surface of the lower jaw, and constitutes, with the muscles beneath, the floor of the mouth. Upon the under surface of the tongue, near to its anterior part, the mucous membrane forms a considerable fold, which is called the frænum linguæ; and on each side of the frænum is a large papilla, the commencement of the duct of the submaxillary gland, and several smaller openings, the ducts of the sublingual gland.

The *soft palate* (velum pendulum palati) is a fold of mucous membrane situated at the posterior part of the mouth. It is continuous, superiorly, with the hard palate, and is composed of mucous membrane, palatal glands, and muscles. Hanging from the middle of its inferior border is a small rounded process, the *uvula*; and passing outwards from the uvula on each side are two curved folds of the mucous membrane, the arches, or pillars of the palate. The *anterior pillar* is con-

tinued downwards to the side of the base of the tongue, and is formed by the projection of the palato-glossus muscle. The *posterior pillar* is prolonged downwards and backwards into the pharynx, and is formed by the convexity of the palato-pharyngeus muscle. These two pillars, closely united above, are separated below by a triangular interval or niche, in which the tonsil is lodged.

The *tonsils* (amygdalæ) are two glandular organs, shaped like almonds, and situated between the anterior and posterior pillar of the soft palate, on each side of the fauces. They are cellular in texture, and composed of an assemblage of mucous follicles, which open upon the surface of the gland. Externally, they are invested by the pharyngeal fascia, which separates them from the superior constrictor muscle and internal carotid artery, and prevents an abscess opening in that direction. In relation to surrounding parts, they correspond with the angle of the lower jaw.

The space included between the soft palate and the root of the tongue is the *isthmus of the fauces*. It is bounded *above* by the soft palate; on each *side*, by the pillars of the soft palate and tonsils; and *below*, by the root of the tongue. It is the opening between the mouth and pharynx.

SALIVARY GLANDS.

Communicating with the mouth are the excretory ducts of three pairs of salivary glands, the parotid, submaxillary, and sublingual.

The *parotid gland* (παρὰ, near, οὖς, ὦτος, the ear), the largest of the three, is situated immediately in front of the external ear, and extends superficially for a short distance over the masseter muscle, and deeply behind the ramus of the lower jaw. It reaches inferiorly to below the level of the angle of the lower jaw, and posteriorly to the mastoid process, slightly overlapping the insertion of the sterno-mastoid muscle. Embedded in its substance is the external carotid artery, temporo-maxillary vein, and facial nerve; and, emerging from its anterior border, the transverse facial artery, and branches of the pes anserinus; and, above, the temporal artery.

The duct of the parotid gland (Stenon's[*] duct) commences at the papilla upon the internal surface of the cheek, opposite the second molar tooth of the upper jaw; and, piercing the buccinator muscle, crosses the masseter to the anterior border of the gland, where it divides into several branches, which subdivide and ramify through its structure, to terminate in the small cæcal pouches of which the gland is composed. A small branch is generally given off from the duct while

---

[*] Nicholas Stenon, an anatomist of great research. He discovered the parotid duct while in Paris. He was appointed professor of medicine in Copenhagen in 1672. His work, " De Muscluis et Glandulis Observationes," was published in 1664.

crossing the masseter muscle, which forms, by its ramifications and terminal dilatations, a small glandular appendage, the socia parotidis. Stenon's duct is remarkably dense and of considerable thickness, while the area of its canal is extremely small.

The *submaxillary gland* is situated in the posterior angle of the submaxillary triangle of the neck. It rests upon the hyo-glossus and mylo-hyoideus muscles, and is covered in by the body of the lower jaw and by the deep cervical fascia. It is separated from the parotid gland by the stylo-maxillary ligament, and from the sublingual by the mylo-hyoideus muscle. Embedded among its lobules is the facial artery and the sub-maxillary ganglion.

The *excretory duct* (Wharton's) of the submaxillary gland commences upon the papilla, by the side of the frænum linguæ, and passes backwards beneath the mylo-hyoideus and resting upon the hyo-glossus muscle, to the middle of the gland, where it divides into numerous branches, which ramify through the structure of the gland to its cæcal terminations. It lies in its course against the mucous membrane forming the floor of the mouth, and causes a projecting ridge upon its surface.

The *sublingual* is an elongated and flattened gland, situated beneath the mucous membrane of the floor of the mouth, on each side of the frænum linguæ. It is in relation, *above*, with the mucous membrane ; *in front*, with the depression by the side of the symphysis of the lower jaw ; *externally*, with the mylo-hyoideus muscle ; and *internally*, with the lingual nerve and genio-hyo-glossus muscle.

It pours its secretion into the mouth by seven or eight small ducts, which commence by small openings on each side of the frænum linguæ.

Structure.—The salivary are conglomerate glands, consisting of lobes, which are made up of angular lobules, and these of still smaller lobules.

The smallest lobule is apparently composed of granules, which are minute cæcal pouches, formed by the dilatation of the extreme ramifications of the ducts. These minute ducts unite to form lobular ducts, and the lobular ducts constitute by their union a single excretory duct.

The cæcal pouches are connected by cellular tissue, so as to form a minute lobule ; the lobules are held together by a more condensed cellular layer ; and the larger lobes are enveloped by a dense cellulo-fibrous capsule, which is firmly attached to the deep cervical fascia.

Vessels and Nerves.—The parotid gland is abundantly supplied with *arteries* by the external carotid ; the submaxillary, by the facial ; and the sublingual, by the sublingual branch of the lingual artery.

The *nerves* of the parotid gland are derived from the auricular branch of the inferior maxillary nerve, from the auricularis magnus, and from the nervi molles of the external carotid artery. The submaxillary gland is supplied by the branches of the submaxillary gang-

lion, and by filaments from the mylo-hyoidean nerve; and the sublingual by filaments from the submaxillary ganglion and gustatory nerve.

PHARYNX.

The pharynx (φάρυγξ, the throat) is a musculo-membranous sac, situated upon the cervical portion of the vertebral column, and extending from the base of the skull to a point corresponding with the cricoid cartilage in front, and the fifth cervical vertebra behind. It is composed of mucous membrane, muscles, vessels, and nerves, and is invested by a strong fascia, situated between the mucous membrane and muscles, which serves to connect it with the basilar process of the occipital bone and with the petrous portions of the temporal bones. Upon its anterior part it is incomplete, and has opening into it seven foramina, viz.—

Fig. 141.*

Posterior nares, two,
Eustachian tubes, two,
Mouth,
Larynx,
Œsophagus.

The *posterior nares* are the two large openings at the upper and front part of the pharynx. On each side of these openings, and slightly above the posterior termination of the inferior turbinated bone, is the irregular depression in the mucous membrane, marking the
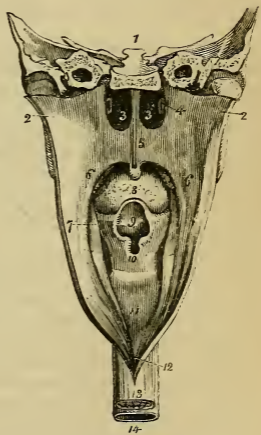

* The pharynx laid open from behind. 1. A section carried transversely through the base of the skull. 2, 2. The walls of the pharynx drawn to each side. 3, 3. The posterior nares, separated by the vomer. 4. The extremity of the Eustachian tube of one side. 5. The soft palate. 6. The posterior pillar of the soft palate. 7. Its anterior pillar; the tonsil is seen situated in the niche between the two pillars. 8. The root of the tongue, partly concealed by the uvula. 9. The epiglottis, overhanging (10) the opening of the glottis. 11. The posterior part of the larynx. 12. The opening into the œsophagus. 13. The external surface of the œsophagus. 14. The trachea.

entrance of the *Eustachian tube*.   Beneath the posterior nares is the large opening into the *mouth*, partly veiled by the soft palate ; and, beneath the root of the tongue, the opening of the larynx.   The *œsophageal* opening is the lower constricted portion of the pharynx.

Œsophagus. — The œsophagus (οἴειν, to bear, φάγειν, to eat) commences at the termination of the pharynx, opposite the lower border of the cricoid cartilage and fifth cervical vertebra, and descends the neck, behind and rather to the left of the trachea.   It then passes behind the arch of the aorta, and along the posterior mediastinum, lying in front of the thoracic aorta, to the œsophageal opening in the diaphragm, where it enters the abdomen, and terminates at the cardiac orifice of the stomach.

THE STOMACH.

The stomach is an expansion of the alimentary canal, situated in the left hypochondriac, and extending into the epigastric region.   On account of the peculiarity of its form, it is divided into a *greater*, or *splenic*, and a *lesser*, or *pyloric end*, a *lesser curvature* above, and a *greater curvature* below, a *cardiac orifice* and a *pyloric orifice*.   The great end is not only of large size, but expands beyond the point of entrance of the œsophagus.   The pylorus is the small and contracted extremity of the organ.   The two curvatures give attachment to the peritoneum ; the upper curve to the lesser omentum, and the lower to the greater omentum.

Small Intestines.—The small intestine is divisible into three portions, *duodenum, jejunum,* and *ileum*.

The *duodenum* (called δωδεκαδάκτυλον by Herophilus) is named from being equal in length to the breadth of twelve fingers.   Commencing at the pylorus, it ascends *obliquely* to the under surface of the liver ; it next descends *perpendicularly* in front of the right kidney, and then passes nearly *transversely* across the vena cava and aorta, opposite to the third lumbar vertebra.   It terminates in the jejunum on the left side of the second lumbar vertebra.   The *first* part of its course is completely enclosed by the peritoneum ; the *second*, is in apposition with the peritoneum only in front ; and the *third*, lies between the diverging layers of the transverse meso-colon.   The transverse portion of the duodenum is crossed by the superior mesenteric artery and vein, and the perpendicular portion is pierced obliquely by the ductus communis choledochus, and pancreatic duct, near to its lower angle.

The *jejunum* (jejunus, empty) is named from being generally found empty. It forms the upper two-fifths of the small intestine, commencing at the duodenum on the left side of the second lumbar vertebra, and terminating in the ileum.   It is thicker to the touch than the rest of the intestine, and has a pinkish tinge from containing more mucous membrane than the ileum.

The *ileum* (εἴλειν, to twist, to convolute) includes the remaining three-fifths of the small intestine. It is thinner in texture, and paler than the jejunum; but there is no mark by which to distinguish the termination of the one or the commencement of the other. It terminates in the right iliac fossa, by opening into the colon.

Large intestine. — The large intestine is divided into the *cæcum, colon,* and *rectum.*

The *cæcum* (cæcus, blind) is the blind pouch, or cul-de-sac, at the commencement of the large intestine. It is situated in the right iliac fossa, and is retained in its place by the peritoneum, which passes over its anterior surface; its posterior surface is connected by loose cellular tissue with the iliac fascia. Attached to its extremity is the appendix vermiformis, a long worm-shaped tube, the rudiment of the lengthened cæcum, found in all mammiferous animals except man and the higher quadrumana.

The *colon* is divided into *ascending, transverse,* and *descending.* The *ascending colon* passes upwards from the right iliac fossa, through the right lumbar region, to the under surface of the liver. It then bends inwards, and crosses the upper part of the umbilical region under the name of *transverse colon,* and on the left side descends (*descending colon*) through the left lumbar region to the left iliac fossa, where it makes a remarkable curve upon itself, which is called the *sigmoid flexure.*

The *rectum* is the termination of the large intestine. It has received its name, not so much from the direction of its course, as from the straightness of its form in comparison with the colon. It descends, from opposite the left sacro-iliac symphysis, in front of the sacrum, forming a gentle curve to the right side, and then returning to the middle line. At the lower part of the pelvis it becomes considerably dilated, and near the extremity of the coccyx curves backwards to terminate at the anus. The rectum, therefore, forms a double flexure in its course, the one being directed from side to side, the other from before backwards.

With reference to its relations, the rectum is divided into three portions; the *first,* including half its length, extends to about the middle of the sacrum, is completely surrounded by peritoneum, and connected to the sacrum by means of the meso-rectum. The *second portion,* about three inches in length, is closely attached to the surface of the sacrum, and covered by peritoneum only in front; it is in relation by its lower part with the base of the bladder, vesiculæ seminales, and the commencement of the prostate gland.

The *third portion* curves backwards from opposite the prostate gland to terminate at the anus; it is embraced by the levatores ani, and is about one inch and a half in length.

Structure of the Intestinal Canal.—The pharynx has three coats; a mucous coat, a fibrous coat derived from the pharyngeal fascia, and a muscular layer. The œsophagus has but two coats, the mucous and

muscular. The stomach and intestines have three, *mucous* and *muscular*, and an external *serous* investment, derived from the peritoneum.

Mucous coat.—The mucous membrane of the mouth invests the whole internal surface of that cavity, and is reflected along the parotid, submaxillary, and sublingual ducts, into the corresponding glands. It terminates anteriorly upon the outer margin of the red border of the lips, and posteriorly is continuous with the mucous lining of the pharynx. The mucous membrane of the pharynx is continuous with the mucous lining of the Eustachian tubes, the nares, the mouth, and the larynx. In the œsophagus it is disposed in *longitudinal plicæ*. In the stomach it is arranged in *rugæ* (wrinkles), and at the pylorus forms a spiral fold, called the *pyloric valve*. In the lower half of the duodenum, the whole length of the jejunum, and upper part of the ileum, it forms valvular folds called *valvulæ conniventes*. These folds do not entirely surround the cylinder of the intestine, but extend for about three-fourths of its circumference. In the lower half of the ileum the mucous lining is without folds; hence the thinness of the coats of this intestine as compared with the jejunum and duodenum. At the termination of the ileum in the cæcum, the mucous membrane forms two folds, which are strengthened by the muscular coat, and project into the cæcum. These are the *ilio-cæcal valve.* In the cæcum and colon, the mucous membrane is raised into crescentic folds, which correspond with the sharp edges of the sacculi; and, in the rectum, it forms three valvular folds,* one of which is situated near the commencement of the intestine; the second, extending from the side of the tube, is placed opposite the middle of the sacrum; and the third, which is the largest and most constant, projects from the anterior wall of the intestine opposite the base of the bladder.

Structure of Mucous Membrane. — This membrane is analogous to the cutaneous covering of the exterior of the body, and resembles that tissue very closely in its structure. It is composed of three layers, an *epithelium*, a *proper mucous*, and a *fibrous layer.*

The *epithelium* is the cuticle of the mucous membrane. Throughout the pharynx and œsophagus it resembles the cuticle, both in appearance and character. It is continuous with the cuticle of the skin at the margin of the lips, and terminates by an irregular border at the cardiac orifice of the stomach. In the mouth it is composed of laminæ of oval vesicles and thin angular scales, both possessing central nuclei. The vesicles form the deepest layer, and become gradually flattened and condensed as they approach the surface. In the stomach and intestines these bodies are pyriform in shape, and have a columnar

---

* Mr. Houston, " On the Mucous Membrane of the Rectum." Dublin Hospital Reports, Vol. V.

arrangement, the apices being applied to the papillary surface of the membrane, and the bases forming, by their approximation, the free intestinal surface. Each column is provided with a central nucleus, which gives its middle a swollen appearance; and, from the transparency of its structure, the nucleus may be seen through the base of the column, when examined from the surface. Around the circular villi the columns, from being placed perpendicularly to the surface, have a radiated arrangement.

The *proper mucous,* or *papillary layer,* is analogous to the papillary layer of the skin, and, like it, is the secreting structure by which the epithelium is produced. Its surface presents several varieties of appearance when examined in the different parts of its extent. In the stomach it forms polygonal cells, into the floor of which the gastric follicles open. In the small intestine it presents numerous minute, projecting papillæ, called villi. The villi are of two kinds, *cylindrical* and *laminated,* and so abundant as to give to the entire surface a beautiful velvety appearance. In the large intestine, the surface is composed of a fine network of minute polygonal cells, more numerous than those of the stomach, but resembling them in receiving the secretion from numerous perpendicular follicles into their floors.

The *fibrous layer* (sub-mucous, nervous) is the membrane of support to the mucous membrane, as is the corium to the papillary layer of the skin. It gives to the mucous membrane its strength and resistance, is but loosely connected with the mucous layer, but is firmly adherent to the muscular coat, and is called, in the older works on anatomy, the " *nervous coat.*"

In the loose cellular tissue connecting the mucous with the fibrous layer, are situated the glands and follicles belonging to the mucous membrane : these are the—

> Œsophageal glands,
> Gastric follicles,
> Duodenal glands (Brunner's),
> Glandulæ solitariæ,
> Glandulæ aggregatæ (Peyer's),
> Simple follicles (Lieberkühn's).

The *œsophageal glands* are small lobulated bodies, situated in the submucous tissue, and opening upon the surface of the œsophagus by a long excretory duct, which passes obliquely through the mucous membrane.

The *gastric follicles* are long tubular follicular glands, situated perpendicularly side by side in every part of the mucous membrane of the stomach. At their terminations they are dilated into small lateral pouches, which give them a clustered appearance. This character is more clearly exhibited at the pyloric than at the cardiac end of the

stomach. They are intended, very probably, for the secretion of the gastric fluid.

The *duodenal*, or *Brunner's* glands*, are small flattened granular bodies, compared collectively by Von Brunn to a second pancreas. They resemble in structure the small salivary glands so abundant beneath the mucous membrane of the mouth and lips; and, like them, they open upon the surface by minute excretory ducts. They are limited to the duodenum.

The *solitary glands* are of two kinds, those of the small and those of the large intestine. The former are small circular patches, surrounded by a zone or wreath of simple follicles. When opened, they are seen to consist of a small flattened saccular cavity, containing a mucous secretion, but having no excretory duct. They are chiefly found in the lower part of the ileum. The solitary glands of the large intestine are most abundant in the cæcum and appendix cæci; they are small circular projections, flattened upon the surface, and perforated in the centre by a minute excretory opening.

The *aggregate*, or *Peyer's† glands*, are situated near to the lower end of the ileum, and occupy that portion of the intestine which is opposite the attachment of the mesentery. To the naked eye they present the appearance of oval disks, covered with small irregular fissures; but with the aid of the microscope, they are seen to be composed of numerous small circular patches, surrounded by simple follicles, like the solitary glands of the small intestine. Each patch corresponds with a flattened and closed sac, situated beneath the membrane, but having no excretory opening, and the interspace between the patches is occupied by laminated villi.

The *simple follicles*, or follicles of Lieberkühn, are small pouches of the mucous layer, dispersed in immense numbers over every part of the mucous membrane.

Muscular coat.—The muscular coat of the pharynx consists of five pairs of muscles, which have been already described. The muscular coat of the rest of the alimentary canal is composed of two planes of fibres, an external *longitudinal*, and an internal *circular*.

The *œsophagus* is very muscular; its longitudinal fibres are continuous above with the pharynx, and are attached in front to the vertical ridge on the posterior surface of the cricoid cartilage. Below, both sets of fibres are continued upon the stomach. On the *stomach* the longitudinal fibres are most apparent along the lesser curve, and the circular at the smaller end. At the pylorus they are aggregated

---

* John Conrad von Brunn: "Glandulæ Duodeni seu Pancreas Secundarium," 1715.

† John Conrad Peyer, an anatomist of Schaffhausen, in Switzerland. His essay, "De Glandulis Intestinorum," was published in 1677.

into a thick circular ring, which, with the spiral fold of mucous membrane, constitutes the *pyloric valve.* At the great end of the stomach a new order of fibres is introduced, having for their object to strengthen that extremity of the organ. They are directed more or less horizontally from the great end towards the lesser end, and are generally lost upon the sides of the stomach at about its middle; these are the oblique fibres.

The *small intestine* is provided with both layers, equally distributed over the entire surface. At the termination of the ileum the circular fibres are continued into the two folds of the ilio-cæcal valve, while the longitudinal fibres pass onwards to the large intestine. In the *cæcum* and *colon* these longitudinal fibres are collected into *three bands,* which, being shorter than the intestine, give it the puckered and sacculated appearance which is characteristic of the large intestine. The circular fibres are very thin. In the *rectum* the three longitudinal bands spread out and form a thick and very muscular longitudinal layer.

The circular fibres are very much attenuated excepting at its lower extremity, where they are aggregated into the thick muscular ring which is called the internal sphincter ani.

SEROUS COAT. — The pharynx and œsophagus have no covering of serous membrane. The alimentary canal within the abdomen has a serous layer, derived from the peritoneum.

The *stomach* is completely surrounded by the peritoneum. The *first* or *oblique portion of the duodenum* is also completely included by the serous membrane. The *descending portion* has merely a partial covering on its anterior surface. The *transverse portion* is also behind the peritoneum, being situated between the two layers of the transverse meso-colon, and has but a partial covering. The rest of the *small intestines* are completely invested by it. The *cæcum* and *commencement of the colon* have the serous membrane only on their anterior two-thirds; to the rest of the colon it forms a complete covering. The upper third of the rectum is completely enclosed by the peritoneum; the middle third has an anterior covering only, and the inferior third none whatsoever.

The expression complete covering, in the above description, must be received with limitation. No peritoneal investment can be perfectly complete, as a certain space must necessarily be left uncovered in every viscus for the entrance and exit of vessels. This interval corresponds with the point of reflection of the serous membrane.

Vessels and Nerves. — The *arteries* of the alimentary canal, as they supply the tube from above downwards, are the ascending pharyngeal, superior thyroid, and inferior thyroid in the neck; œsophageal in the thorax; gastric, hepatic, splenic, superior and inferior mesenteric in the abdomen; and inferior mesenteric, iliac, and internal pudic in the pelvis. The *veins* from the abdominal alimentary canal unite to form

2 I

the vena portæ. The *lymphatics* and *lacteals* open into the thoracic duct.

The *nerves* of the pharynx and œsophagus are derived from the glosso-pharyngeal, pneumogastric, and sympathetic. The nerves of the stomach are the pneumogastric and sympathetic branches from the solar plexus ; and those of the intestinal canal are the superior and inferior mesenteric and hypogastric plexuses. The extremity of the rectum is supplied by the coccygeal nerves from the spinal cord.

THE LIVER.

The liver is a conglomerate gland of large size, appended to the alimentary canal, and performing the double office of separating impurities from the venous blood of the chylo-poietic viscera previously to its return into the general venous circulation, and of secreting a fluid necessary to chylification, the bile. It is the largest organ in the body, weighing about four pounds, and measuring through its longest diameter about twelve inches. It is situated in the right hypo-

Fig. 142.*
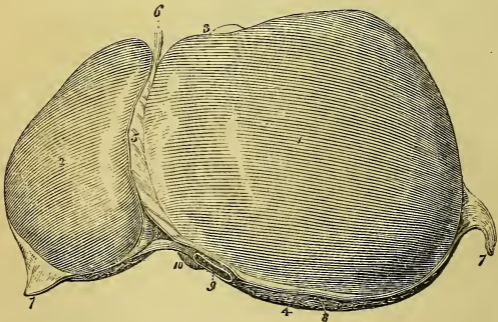

* The upper surface of the liver. 1. The right lobe. 2. The left lobe. 3. The anterior or free border. 4. The posterior or rounded border. 5. The broad ligament. 6. The round ligament. 7, 7. The two lateral ligaments. 8, 8. The space left uncovered by the peritoneum, and surrounded by the coronary ligament. 9. The inferior vena cava. 10. The point of the lobus Spigelii.

chondriac region, and extends across the epigastrium into the left hypochondriac, frequently reaching by its left extremity to the upper end of the spleen. It is placed obliquely in the abdomen; its convex surface looking upwards and forwards, and the concave downwards and backwards. The anterior border is sharp and free and marked by a deep notch, and the posterior rounded and broad. It is in relation, superiorly and posteriorly with the diaphragm, and inferiorly with the stomach, ascending portion of the duodenum, transverse colon, right supra-renal capsule and right kidney, and corresponds by its free border with the lower margin of the ribs.

The liver is retained in its place by five ligaments; four of which are formed by duplicatures of the peritoneum, and are situated upon the convex surface of the organ; the fifth being a fibrous cord which passes through a fissure in its under surface, from the umbilicus to the inferior vena cava. They are the—

Longitudinal,
Two lateral,
Coronary,
Round.

The *longitudinal ligament* (broad, ligamentum suspensorium hepatis) is an antero-posterior fold of peritoneum, extending from the notch on the anterior margin of the liver to its posterior border. Between its two layers in the anterior and free margin, is the round ligament.

The two *lateral ligaments* are formed by the two layers of peritoneum, which pass from the under surface of the diaphragm to the posterior border of the liver; they correspond with its lateral lobes.

The *coronary ligament* is formed by the separation of the two layers forming the lateral ligaments near their point of convergence. The posterior layer is continued unbroken from one lateral ligament into the other; but the anterior quits the posterior at each side, and is continuous with the corresponding layer of the longitudinal ligament. In this way a large oval surface on the posterior border of the liver is left uncovered by peritoneum, and is connected to the diaphragm by a dense cellular tissue. This space is formed principally by the right lateral ligament, and is pierced near its left extremity by the inferior vena cava, previously to the passage of that vessel through the tendinous opening in the diaphragm.

The *round ligament* is a fibrous cord resulting from the obliteration of the umbilical vein, and situated between the two layers of peritoneum in the anterior border of the longitudinal ligament. It may be traced from the umbilicus, along the longitudinal fissure upon the under surface of the liver to the inferior vena cava to which it is connected.

The under surface of the liver is marked by five fissures which divide its surface into five compartments or lobes, two principal and three minor lobes; they are the

Fissures.	*Lobes.*
Longitudinal fissure,	Right lobe,
Fissure for the ductus venosus,	Left lobe,
Transverse fissure,	Lobus quadratus,
Fissure for the gall bladder,	Lobus Spigelii,
Fissure for the vena cava.	Lobus caudatus.

Fig. 143.*
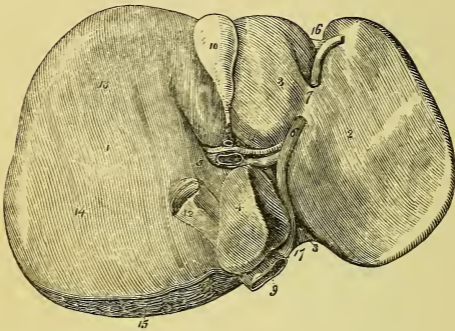

* The under surface of the liver. 1. The right lobe. 2. The left lobe. 3. The lobus quadratus. 4. The lobus Spigelii. 5. The lobus caudatus. 6. The longitudinal fissure, in which is seen the rounded cord; the remains of the umbilical vein. 7. The pons hepatis. 8. The fissure for the ductus venosus; the obliterated cord of the ductus is seen passing backwards to be attached to the coats of the inferior vena cava 9. 10. The gall-bladder lodged in its fossa. 11. The transverse fissure, containing from before backwards, the hepatic duct, hepatic artery, and portal vein. 12. The vena cava. 13. A depression corresponding with the curve of the colon. 14. A double depression produced by the right kidney and its supra-renal capsule. 15. The rough surface on the posterior border of the liver left uncovered by peritoneum; the cut edge of peritoneum, bounding it anteriorly, forms part of the coronary ligament. 16. The notch on the anterior border, separating the two lobes. 17. The notch on the posterior border, corresponding with the vertebral column.

The *longitudinal fissure* is a deep groove running from the notch upon the anterior margin of the liver, to the posterior border of the organ. At about one third from its posterior extremity it is joined by a short but deep fissure, the transverse, which meets it transversely from the under part of the right lobe.

The longitudinal fissure in front of this junction lodges the fibrous cord of the umbilical vein, and is generally crossed by a band of hepatic substance called the pons hepatis.

The *fissure for the ductus venosus* is the shorter portion of the longitudinal fissure, extending from the junctional termination of the transverse fissure to the posterior border of the liver, and containing a small fibrous cord, the remains of the ductus venosus. This fissure is therefore but a part of the longitudinal fissure.

The *transverse fissure* is the short and deep fissure, about two inches in length, through which the hepatic ducts, hepatic artery, and portal vein, enter the liver. Hence this fissure was considered by the older anatomists as the gate (porta) of the liver, the portal vein entering the organ at this point, the portal vein. At their entrance into the transverse fissure the branches of the hepatic duct are the most anterior, next those of the artery, and most posteriorly the portal vein.

The *fissure for the gall-bladder* is a shallow fossa extending forwards parallel with the longitudinal fissure from the right extremity of the transverse fissure to the free border of the liver, where it frequently forms a notch.

The *fissure for the vena cava* is a deep and short fissure occasionally a rounded tunnel, which proceeds from a little behind the right extremity of the transverse fissure to the posterior border of the liver, and lodges the inferior vena cava.

These five fissures taken collectively resemble an inverted ⅄, the base corresponding with the free margin of the liver, and the apex with its posterior border. Viewing them in this way, the two anterior branches represent the longitudinal fissure on the left, and the fissure for the gall-bladder on the right side; the two posterior, the fissure for the ductus venosus on the left, and the fissure for the vena cava on the right side, and the connecting bar the transverse fissure.

Lobes. — The *right lobe* is four or six times larger than the left, from which it is separated on the concave surface by the longitudinal fissure, and on the convex by the longitudinal ligament. It is marked upon its under surface by the transverse fissure, and by the fissures for the gall-bladder and vena cava, and presents three depressions, one in front for the curve of the ascending colon, and two behind for the right supra-renal capsule, and kidney.

The *left lobe* is small and flattened, convex upon its upper surface, and concave below, where it lies in contact with the anterior surface of the stomach. It is sometimes in contact by its extremity with the upper end of the spleen, and is in relation by its posterior border with the cardiac orifice of the stomach, and left pneumogastric nerve.

The lobus quadratus is a quadrilateral lobe situated upon the under surface of the right lobe: it is bounded *in front* by the free border of the liver; *behind*, by the transverse fissure; to the *right*, by the gall-bladder; and to the *left*, by the longitudinal fissure.

The *lobus Spigelii* * is a small triangular lobe, also situated upon the under surface of the right lobe: it is bounded *in front* by the transverse fissure; and *on the sides*, by the fissures for the ductus veno-sus and vena cava.

The *lobus caudatus* is a small tail-like appendage to the lobus Spigelii, from which it runs outwards like a crest into the right lobe, and serves to separate the right extremity of the transverse fissure from the commencement of the fissure for the vena cava. In some livers this lobe is extremely well marked, in others it is small and ill-defined.

Reverting to the comparison of the fissures with an inverted ⅄, it will be observed that the quadrilateral interval, in front of the trans-verse bar, represents the lobus quadratus; the triangular space behind the bar, the lobus Spigelii; and the apex of the letter, the point of union between the inferior vena cava, and the remains of the ductus venosus.

The *vessels* entering into the structure of the liver are also *five* in number; they are, the

> Hepatic artery,
> Portal vein,
> Hepatic veins,
> Hepatic ducts,
> Lymphatics.

The *hepatic artery, portal vein,* and *hepatic duct* enter the liver at the transverse fissure, and ramify through portal canals to every part of the organ. So that their general direction is from below upwards, and from the centre towards the circumference.

The *hepatic veins* commence at the circumference and proceed from before backwards, to open into the vena cava, on the posterior border of the liver. Hence the branches of the two veins cross each other in their course.

The portal vein, hepatic artery, and duct are moreover enveloped in a loose cellular tissue, the capsule of Glisson, which permits them to contract upon themselves when emptied of their contents; the hepatic veins, on the contrary, are closely adherent by their parietes

---

* Adrian Spigel, a Belgian physician, professor at Padua after Casserius in 1616. He assigned considerable importance to this little lobe, but it had been described by Sylvius full sixty years before him.

to the surface of the canals in which they run, and are unable to contract. By these characters the anatomist is enabled, in any section of the liver, to distinguish at once the most minute branch of the portal vein from the hepatic vein: the former will be found more or less collapsed, and always accompanied by an artery and duct, and the latter widely open and solitary.

The *lymphatics* are described in the Chapter dedicated to those vessels.

The *nerves* of the liver are derived from the systems both of animal and of organic life; the former proceed from the right phrenic and pneumogastric nerves, and the latter from the hepatic plexus.

Structure and Minute Anatomy of the Liver, according to Mr. Kiernan.

The *liver* is composed of *lobules*, of a connecting medium, called *Glisson's capsule*, of the ramifications of the *portal vein, hepatic duct, hepatic artery, hepatic veins, lymphatics*, and *nerves*, and is enclosed and retained in its proper situation by the peritoneum. I shall describe each of these structures singly, following rigidly the discoveries of Mr. Kiernan.

1. The *lobules* are small granular bodies, of about the size of a millet seed, of an irregular form, and presenting a number of rounded projecting processes upon their surface. When divided longitudinally, they have a foliated appearance, and transversely, a polygonal outline, with sharp or rounded angles, according to the smaller or greater quantity of Glisson's capsule contained in the liver. Each lobule is divided upon its exterior into a base and a capsular surface. The *base* corresponds with one extremity of the lobule, is flattened, and rests upon an hepatic vein, which is thence named *sublobular*. The *capsular surface* includes the rest of the periphery of the lobule, and has received its designation from being enclosed in a cellular capsule derived from the capsule of Glisson. In the centre of each lobule is a small vein, the *intralobular*, which is formed by the convergence of six or eight minute venules from the rounded processes situated upon the surface. The intralobular vein thus constituted, takes its course through the centre of the longitudinal axis of the lobule, pierces the middle of its base, and opens into the sublobular vein. The circumference of the lobule, with the exception of its base, which is always closely attached to a sublobular vein, is connected by means of its cellular capsule with the capsular surfaces of surrounding lobules. The cellular interval between the lobules is the *interlobular fissure*, and the angular interstices formed by the apposition of several lobules are the *interlobular spaces*.

The lobules of the centre of the liver are angular, and somewhat smaller than those of the surface, from the greater compression to which they are submitted. The superficial lobules are incomplete, and

Fig. 144.*
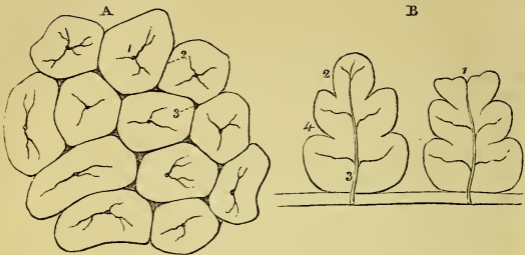

give to the surface of the organ the appearance, and all the advantages resulting from an examination, of a transverse section.

" Each lobule is *composed* of a plexus of biliary ducts, of a venous plexus formed by branches of the portal vein, of a branch (intralobular) of an hepatic vein, and of minute arteries; nerves and absorbents, it is to be presumed, also enter into their formation, but cannot be traced into them." " Examined with the microscope, a lobule is apparently composed of numerous minute bodies of a yellowish colour, and of various forms, connected with each other by vessels. These minute bodies are the *acini* of Malpighi." " If an uninjected lobule be examined and contrasted with an injected lobule, it will be found that the acini of Malpighi in the former are identical with the injected lobular biliary plexus in the latter, and the blood-vessels in both will be easily distinguished from the ducts."

Glisson's capsule is the cellular tissue which envelopes the hepatic artery, portal vein, and hepatic duct, during their passage through the right border of the lesser omentum, and which continues to surround them to their ultimate distribution in the substance of the lobules. It forms for each lobule a distinct capsule, which invests it on all sides with the exception of its base, connects all the lobules

---

* The lobules of the liver. A. The lobules as they are seen upon the surface of the liver, or when divided transversely. 1. The intralobular vein in the centre of each lobule. 2. The interlobular fissure. 3. The interlobular space. B. A longitudinal section of two lobules. 1. A superficial lobule, terminating abruptly, and resembling a section at its extremity. 2. A deep lobule, showing the foliated appearance of its section. 3. The intralobular vein, with its converging venules; the vein terminates in a sublobular vein. 4. The external, or capsular surface of the lobule.

together, and constitutes the proper capsule of the entire organ. But
" Glisson's capsule," observes Mr. Kiernan, " is not mere cellular
tissue; it is to the liver what the pia mater is to the brain; it is a
cellulo-vascular membrane in which the vessels divide and subdivide
to an extreme degree of minuteness; which lines the portal canals,
forming sheaths for the larger vessels contained in them, and a web in
which the smaller vessels ramify; which enters the interlobular
fissures, and with the vessels forms the capsules of the lobules; and
which finally enters the lobules, and with the blood-vessels expands
itself over the secreting biliary ducts." Hence arises a natural division
of the capsule into three portions, a *vaginal*, an *interlobular*, and a
lobular portion.

The vaginal portion is that which invests the hepatic artery,
hepatic duct, and portal vein, in the portal canals; in the larger canals
it completely surrounds these vessels, but in the smaller is situated
only on that side which is occupied by the artery and duct. The inter-
lobular portion occupies the interlobular fissures and spaces, and the
lobular portion forms the supporting tissue to the substance of the
lobules.

The *portal vein*, entering the liver at the transverse fissure, ramifies
through its structure in canals which resemble, by their surfaces, the
external superficies of the liver, and are formed by the capsular sur-
faces of the lobules,—" all their canals being," as it were, " tubular
inflections inwards of the superficies of the liver." These are the
portal canals, and contain, besides the portal vein with its ramifications,
the artery and duct with their branches.

In the larger canals, the vessels are separated from the parietes of
the cavity by a web of Glisson's capsule; but, in the smaller, the
portal vein is in contact with the surface of the canal for about two-
thirds of its cylinder, the opposite third being in relation with the
artery and duct and their investing capsule. If, therefore, the portal
vein were laid open by a longitudinal incision in one of these smaller
canals, the coats being transparent, the outline of the lobules, bounded
by their interlobular fissures, would be as distinctly seen as upon the
external surface of the liver, and the smaller venous branches would be
observed entering the interlobular spaces.

The branches of the portal vein are, the vaginal, interlobular, and
lobular. The *vaginal branches* are those which, being given off in the
portal canals, have to pass through the sheath (vagina) of Glisson's
capsule, previously to entering the interlobular spaces. In this course
they form an intricate plexus, the *vaginal plexus*, which, depending
for its existence on the capsule of Glisson, necessarily surrounds the
vessels, as does that capsule in the larger canals, and occupies the
capsular side only in the smaller canals. The *interlobular branches*
are given off from the vaginal portal plexus where it exists, and
directly from the portal veins, in that part of the smaller canals where
the coats of the vein are in contact with the walls of the canal. They

then enter the interlobular spaces and divide into branches, which cover with their ramifications every part of the surface of the lobules with the exception of their bases, and those extremities of the superficial lobules which appear upon the surfaces of the liver. The interlobular veins communicate freely with each other, and with the corresponding veins of adjoining fissures, and establish a general portal anastomosis throughout the entire liver. The *lobular branches* are derived from the interlobular veins; they form a plexus within each lobule, and converge from the circumference towards the centre, where they terminate in the minute radicles of the intralobular vein. " This plexus, interposed between the interlobular portal veins and the intra-lobular hepatic vein, constitutes the venous part of the lobule, and may be called the *lobular venous plexus*. The irregular islets of the substance of the lobules, seen between the meshes of this plexus by means of the microscope, are the acini of Malpighi, and are shown by Mr. Kiernan to be portions of the lobular biliary plexus.

The portal vein returns the venous blood from the chylopoietic viscera, to be circulated through the lobules; it also receives the venous blood which results from the distribution of the hepatic artery.

The *hepatic duct*, entering the liver at the transverse fissure, divides into branches, which ramify through the portal canals, with the portal vein and hepatic artery, to terminate in the substance of the lobules. Its branches, like those of the portal vein, are vaginal, interlobular, and lobular.

The *vaginal branches* ramify through the capsule of Glisson, and form a *vaginal biliary plexus*, which, like the vaginal portal plexus, surrounds the vessels in the large canals, but is deficient on that side of the smaller canals near which the duct is placed. The branches given off by the vaginal biliary plexus are interlobular and lobular. The *interlobular branches* proceed from the vaginal biliary plexus where it exists, and directly from the hepatic duct on that side of the smaller canals against which the duct is placed. They enter the interlobular spaces, and ramify upon the capsular surface of the lobules, in the interlobular fissures, where they communicate freely with each other. The *lobular ducts* are derived chiefly from the interlobular; but to those lobules forming the walls of the portal canals, they pass directly from the vaginal plexus. They enter the lobule and form a plexus in its interior, the *lobular biliary plexus*, which constitutes the principal part of the substance of the lobule. The ducts terminate most probably in cæcal extremities.

The coats of the ducts are very vascular, and supplied with a number of mucous follicles, which are distributed irregularly in the larger, but are arranged in two parallel longitudinal rows in the smaller ducts.

The *hepatic artery* enters the liver with the portal vein and hepatic duct, and ramifies with those vessels through the portal canals. Its

branches are the vaginal, interlobular, and lobular. The *vaginal branches*, like those of the portal vein and hepatic duct, form a *vaginal plexus;* which exists throughout the whole extent of the portal canals, with the exception of that side of the smaller canals which corresponds with the artery. The *inter-lobular branches*, arising from the vaginal plexus and from the parietal side of the artery in the smaller canals, ramify through the interlobular fissures, and are principally distributed to the coats of the interlobular ducts.

" From the superficial interlobular fissures, small arteries emerge, and ramify in the *proper capsule*, on the convex and concave surface of the liver, and in the ligaments. These are the *capsular arteries.*" Where the capsule is well developed, " these vessels cover the surfaces of the liver with a beautiful plexus," and " anastomose with branches of the phrenic, internal mammary, and supra-renal arteries," and with the epigastric.

The *lobular branches*, extremely minute and few in number, are the nutrient vessels of the lobules, and terminate in the lobular venous plexus.

All the venous blood resulting from the distribution of the hepatic artery, even that from the vasa vasorum of the hepatic veins, is returned into the portal vein.

The *hepatic veins* commence in the substance of each lobule by minute venules, which receive the blood from the lobular venous plexus, and converge to form the intralobular vein. The *intralobular vein* passes through the central axis of the lobule, and through the middle of its base, to terminate in a sublobular vein; and the union of the sublobular veins constitutes the hepatic trunks, which terminate in the inferior vena cava. The hepatic venous system consists, therefore, of three sets of vessels; intralobular veins, sublobular veins, and hepatic trunks.

The *sublobular veins* are contained in canals formed solely by the bases of the lobules, with which, from the absence of Glisson's capsule, they are in immediate contact. Their coats are thin and transparent; and, if they be laid open by a longitudinal incision, the bases of the lobules will be distinctly seen, separated by interlobular fissures, and perforated through the centre by the opening of the intralobular vein.

The *hepatic trunks* are formed by the union of the sublobular veins; they are contained in canals (hepatic venous) similar in structure to the portal canals, and lined by a prolongation of the proper capsule. They proceed from before backwards, and terminate by two large openings, corresponding to the right and left lobe of the liver in the inferior vena cava.

It is to Kiernan that anatomical science is indebted for the clear, distinct, and intelligible idea of the structure of this most complicated organ, which has been furnished by the researches of that anatomist. To value this knowledge as it deserves, we have but to reflect upon

the unsuccessful, though not fruitless, labours of those great dis-
coverers in structural anatomy, Malpighi and Ruysch, upon the same
subject. It is not, however, in an anatomical, or even a physiological
point of view merely, that we have to admire these discoveries; for
in their practical application to the elucidation of pathological appear-
ances, and the explanation of the phenomena of disease, they are still
more interesting.

Summary.—The liver has been shown to be composed of *lobules ;*
the lobules (excepting their bases) are invested and connected to-
gether, the vessels supported, and the whole organ enclosed by *Glis-
son's capsule ;* and they are so arranged, that the base of every lobule
in the liver is in contact with an hepatic vein (sublobular).

The *portal vein* distributes its numberless branches through portal
canals, which are channelled through every part of the organ ; it brings
the returning blood from the chylopoietic viscera ; it collects also the
venous blood from the ultimate ramifications of the hepatic artery in
the liver itself. It gives off branches in the canals, which are called
vaginal, and form a venous *vaginal plexus ;* these give off *interlobular
branches,* and the latter enter the lobules and form *lobular venous
plexuses,* from the blood circulating in which the bile is secreted.

The *bile* in the lobule is received by a network of minute ducts,
the *lobular biliary plexus ;* it is conveyed from the lobule into the
interlobular ducts ; it is thence poured into the biliary *vaginal plexus*
of the portal canals, and thence into the excreting ducts, by which it
is carried to the duodenum and gall-bladder, after being mingled in its
course with the mucous secretion from the numberless muciparous
follicles in the walls of the ducts.

The *hepatic artery* distributes branches through every portal canal;
gives off *vaginal branches* which form a vaginal hepatic plexus, from
which the *interlobular branches* arise, and these latter terminate
ultimately in the lobular venous plexuses of the portal vein. The
artery ramifies abundantly in the coats of the hepatic ducts, enabling
them to provide their mucous secretion ; and supplies the vasa vaso-
rum of the portal and hepatic veins, and the nutrient vessels of the
entire organ.

The *hepatic veins* commence in the centre of each lobule by minute
radicles, which collect the impure blood from the lobular venous plexus
and convey it into the *intralobular veins ;* these open into the *sub-
lobular veins,* and the sublobular veins unite to form the large hepatic
trunks by which the blood is conveyed into the vena cava.

The physiological deduction arising out of this anatomical arrange-
ment is, that the *bile is wholly secreted from venous blood,* and not
from a mixed, venous and arterial blood, as is believed by Müller ;
for although the portal vein receives its blood from two sources, viz.
from the chylopoietic viscera and from the capillaries of the hepatic
artery, yet the very fact of the blood of the latter vessel having passed

through its capillaries into the portal vein, or in extremely small quantity into the capillary network of the lobular venous plexus, is sufficient to establish its venous character. *

The pathological deductions depend upon the following facts:—Each lobule is a perfect gland ; of uniform structure, of uniform colour, and possessing the same degree of vascularity throughout. It is the seat of a double venous circulation, the vessels of the one (*hepatic*) being situated in the centre of the lobule, and those of the other (*portal*) in the circumference. Now the colour of the lobule, as of the entire liver, depends chiefly upon the proportion of blood contained within these two sets of vessels ; and so long as the circulation is natural, the colour will be uniform. But the instant that any cause is developed which shall interfere with the free circulation of either, there will be an immediate diversity in the colour of the lobule.

Thus, if there be any impediment to the free circulation of the venous blood through the heart or lungs, the circulation in the hepatic veins will be retarded, and the sublobular and the intralobular veins will become congested, giving rise to a more or less extensive redness in the centre of each of the lobules, while the marginal or non-congested portion presents a distinct border of a yellowish white, yellow, or green colour, according to the quantity and quality of the bile it may contain. " This is ' *passive congestion*' of the liver, the usual and natural state of the organ after death ;" and, as it commences with the hepatic vein, it may be called the first stage of *hepatic-venous* congestion.

But if the causes which produced this state of congestion continue, or be from the beginning of a more active kind, the congestion will extend through the lobular venous plexuses "into those branches of the portal vein situated in the *interlobular fissures*, but not to those in the *spaces*, which, being larger, and giving origin to those in the fissures, are the last to be congested." In this second stage the liver has a mottled appearance, the noncongested substance is arranged in isolated, circular, and ramose patches, in the centres of which the spaces and parts of the fissures are seen. This is an extended degree of *hepatic-venous congestion ;* it is " *active congestion*" of the liver, and very commonly attends diseases of the heart and lungs.

There is another form of partial venous congestion which commences in the portal vein ; this is, therefore, *portal venous congestion.* It is of very rare occurrence, and Mr. Kiernan has observed it in children only. " In this form the congested substance never assumes the deep red colour which characterises hepatic venous congestion ; the inter-

* For arguments upon this contested question, see the article "Liver," in the " Cyclopædia of Anatomy and Physiology," edited by Dr. Todd.

lobular fissures and spaces, and the marginal portions of the lobules are of a deeper colour than usual ; the congested substance is continuous and cortical, the non-congested substance being medullary, and occupying the centres of the lobules. The second stage of hepatic-venous congestion, in which the congested substance appears, but is not cortical, may be easily confounded with portal venous congestion.

These are instances of *partial congestion*, but there is sometimes *general congestion* of the organ. " In general congestion the whole liver is of a red colour, but the central portions of the lobules are usually of a deeper hue than the marginal portions."

GALL-BLADDER.

The gall-bladder is the reservoir for the bile, it is a pyriform sac, situated in a fossa, upon the under surface of the right lobe of the liver, and extending from the right extremity of the transverse fissure to its free margin. It is divided into a body, fundus, and neck—the fundus or broad extremity in the natural position of the liver is placed downwards, and frequently projects beyond the free margin of the liver, while the neck, small and constricted, is directed upwards. This sac is composed of three coats, serous, fibrous, and mucous. The *serous coat* is partial, is derived from the peritoneum, and covers that side only which is unattached to the liver. The *middle* or *fibrous coat* is a thin but strong cellulo-fibrous layer, intermingled with tendinous fibres. It is connected by one side to the liver, and by the other to the peritoneum. The *internal* or *mucous coat* is but loosely connected with the fibrous layer ; it is everywhere raised into minute rugæ which give it a beautifully reticulated appearance, and forms at the neck of the sac a spiral valve.

It is continuous through the hepatic duct with the mucous membrane lining all the ducts of the liver, and through the ductus communis choledochus, with the mucous membrane of the alimentary canal.

The *biliary ducts* are the ductus communis choledochus, the cystic and the hepatic duct.

The *ductus communis choledochus* (χολή bilis, δέχομαι recipio) is the common excretory duct of the liver and gall-bladder ; it is about three inches in length, and commences upon the papilla, situated on the inner side of the cylinder of the perpendicular portion of the duodenum. Passing obliquely between the mucous and muscular coats, it ascends behind the duodenum, and through the right border of the lesser omentum ; and divides into two branches, the cystic duct and hepatic duct. It is constricted at its commencement in the duodenum, and becomes dilated in its progress upwards.

The *cystic duct*, about an inch in length, passes outwards to the neck of the gall-bladder with which it is continuous.

The *hepatic duct* continues onwards to the transverse fissure of the

liver, and divides into two branches, which ramify through the portal canals to every part of the liver.

The *coats* of the hepatic ducts are an external or fibrous, and an internal or mucous.

The *external coat* is composed of a contractile fibrous tissue, which is probably muscular; but its muscularity has not yet been demonstrated in the human subject. The *mucous coat* is continuous on the one hand with the lining membrane of the hepatic ducts and gall-bladder, and on the other with that of the duodenum.

Vessels and Nerves. — The gall-bladder is supplied with blood by the cystic artery, a branch of the hepatic. Its veins return their blood into the portal vein. The nerves are derived from the hepatic plexus.

THE PANCREAS.

The Pancreas is a long, flattened, conglomerate gland, analagous to the salivary glands; it is situated transversely across the posterior wall of the abdomen, behind the stomach, and resting upon the aorta, vena portæ, inferior vena cava, and the origin of the superior mesenteric artery; opposite to the second lumbar vertebra. It is divided into a body, a greater and a smaller extremity; the great end or head is placed towards the right, and is surrounded by the curve of the duodenum; the lesser end extends to the left nearly as far as the spleen; along its upper border is the splenic artery and vein, and it is separated from the transverse portion of the duodenum below, by the superior mesenteric artery and portal vein.

In structure it is composed of reddish-yellow angular lobules; these consist of smaller lobules, and these latter are made up of the arborescent ramifications of minute ducts, terminating in cæcal pouches.

The pancreatic duct commences at the papilla upon the inner surface of the perpendicular portion of the duodenum close to the origin, and sometimes in common with the ductus communis choledochus, and passing obliquely between the mucous and muscular coats, runs from right to left through the middle of the gland, lying nearer to its anterior than to its posterior surface. At about the commencement of the apicial third of its course, it divides into two parallel terminal branches. It gives off numerous small branches, which are distributed through the lobules, and constitute by their ramifications the substance of the gland. One of these branches larger than the rest receives the secretion from the head of the pancreas, and pours it into the pancreatic duct near to the duodenum. It has been named the *ductus pancreaticus minor.*

Vessels and Nerves. — The arteries of the pancreas are branches of the splenic, hepatic, and superior mesenteric; the *veins* open into the splenic vein; the *lymphatics* terminate in the lumbar glands. The *nerves* are filaments of the splenic plexus.

THE SPLEEN.

The spleen is an oblong flattened organ of a dark bluish red colour, situated in the left hypochondriac region. The external surface is convex, the internal slightly concave and indented along the middle line, for the entrance and exit of vessels; this is the *hilus lienis*. The upper extremity is somewhat larger than the lower and rounded; the inferior is flattened; the posterior border is obtuse; the anterior is sharp and marked by several notches. The spleen is in relation by its external or convex surface with the diaphragm, by its concave surface with the great end of the stomach, by its upper end with the diaphragm, and sometimes with the extremity of the left lobe of the liver, and by its lower end with the anterior surface of the left kidney. It is connected to the stomach by the gastro-splenic omentum and the vessels contained in that duplicature. A second spleen (lien succenturiatus) is sometimes found appended to one of the branches of the splenic artery, near to the great end of the stomach; when it exists, it is round and of very small size, rarely larger than a hazel-nut. I have seen two and even three of these bodies. The spleen is invested by the peritoneum and by a *tunica propria* of yellow elastic tissue, which enables it to yield to the greater or less distension of its vessels. The elastic tunic forms sheaths for the vessels in their ramifications through the organ, and from these sheaths small fibrous bands are given off in all directions, which become attached to the internal surface of the elastic tunic, and constitute the cellular framework of the spleen. The substance occupying the interspaces of this tissue is soft and granular, and of a bright red colour; in animals it is interspersed with small white soft corpuscules.

Vessels and Nerves.—The *splenic artery* is of very large size in proportion to the bulk of the spleen; it is a division of the cœliac axis. The *splenic vein* returns its blood into the portal vein. The *lymphatics* are remarkable for their number and large size, and terminate in the lumbar glands. The *nerves* are the splenic plexus, derived from the solar plexus.

THE SUPRA-RENAL CAPSULES.

The supra-renal capsules are two small yellowish and flattened bodies surmounting the kidneys, and inclining inwards towards the vertebral column. The right is somewhat three-cornered in shape, the left more semilunar; they are connected to the kidneys by the common investing cellular tissue, and each capsule is marked upon its anterior surface by a fissure which appears to divide it into two lobes. They are larger in the fœtus than in the adult, and appear to perform some office connected with embryonic life. The

anatomy of these organs in the fœtus will be found in the succeeding Chapter.

In structure it is composed of two substances, cortical and medullary. The cortical substance is of a yellowish colour, and consists of straight parallel fibres placed perpendicularly side by side. The medullary substance is generally of a dark brown colour, double the quantity of the yellow substance, soft in texture, and contains within its centre the trunk of a large vein — the vena supra-renalis. It is the large size of this vein that gives to the fresh supra-renal capsule the appearance of a central cavity; the dark-coloured pulpy or fluid contents of the capsule, at a certain period after death, are produced by softening of the medullary substance. Dr. Nagel[*] has shown, by his injections and microscopic examinations, that the appearance of straight fibres in the cortical substance is caused by the direction of a plexus of capillary vessels. Of the numerous minute arteries, supplying the supra-renal capsule, he says, the greater number enter the cortical substance at every point of its surface, and, after proceeding for scarcely half a line in its substance, divide into a plexus of straight capillary vessels. Some few of the small arteries pierce the cortical layer and give off several branches in the medullary substance, which proceed in different directions, and re-enter the cortical layer to divide into a capillary plexus in a similar manner with the preceding. From the capillary plexus, composing the cortical layer, the blood is received by numerous small veins which form a venous plexus in the medullary substance and terminate at acute angles in the large central vein.

Vessels and Nerves.—The supra-renal arteries are derived from the aorta, from the renal, and from the phrenic arteries; they are remarkable for the innumerable minute arteries into which they divide previously to entering the capsule. The *supra-renal vein* collecting the blood from the medullary venous plexus and receiving several branches which pierce the cortical layer, opens directly into the vena cava on the right side, and into the renal vein on the left.

The *lymphatics* are large and very numerous; they terminate in the lumbar glands. The *nerves* are derived from the renal and from the phrenic plexus.

THE KIDNEYS.

The kidneys are situated in the lumbar regions behind the peritoneum, and on each side of the vertebral column, which they approach by their upper extremities. They are usually enclosed in a quantity of fat, and rest upon the diaphragm and the anterior lamella of the transversalis muscle, which separates them from the quadratus lumborum.

---

[*] Müller's Archiv. 1836.

The *right kidney* is somewhat lower than the left from the position of the liver, and is in relation by its anterior surface with the liver and descending portion of the duodenum which rest upon it, and is covered in by the ascending colon and by its flexure.

The *left kidney,* higher than the right, is covered in front by the spleen, descending colon with its flexure, and by a portion of the small intestines. The convex border of the kidney is turned outwards towards the parietes of the abdomen ; the concave border looks inwards towards the vertebral column, and is excavated by a deep fissure—the *hilus renalis*—in which are situated the vessels and nerves and pelvis of the kidney, the renal vein being the most anterior, next the renal artery, and lastly the pelvis.

The kidney is invested by a proper fibrous capsule, which is easily torn from its surface. When divided by a longitudinal incision carried from the convex to the concave border, it presents in its interior two structures, an external or vascular (cortical), and an internal or tubular (medullary) substance. The *tubular portion* is formed of pale reddish-coloured conical bodies corresponding by their bases with the vascular structure, and by their apices with the hilus of the organ ; these bodies are named cones, and are from eight to fifteen in number. The *vascular portion* is composed of bloodvessels, and of the plexiform convolutions of uriniferous tubuli, and not only forms the surface of the kidney, but dips between the cones and surrounds them nearly to their apices. The tubuli uriniferi communicate frequently with each other in the vascular structure of the kidney, and terminate in anastomosing loops and cæcal extremities. They are each surrounded by a fine network of capillary vessels. When examined with a lens of low power,

Fig. 145.*
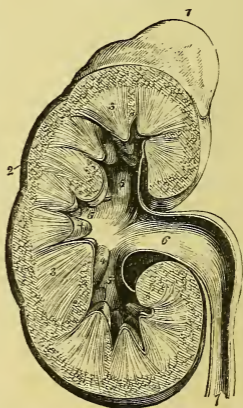

* A section of the kidney, surmounted by the supra-renal capsule. 1. The supra-renal capsule. 2. The vascular portion. 3, 3. Its tubular portion, consisting of cones. 4, 4. Two of the calices, receiving the apex of their corresponding cones. 5, 5, 5. The three infundibula. 6. The pelvis. 7. The ureter.

a multitude of small globular bodies, glomeruli (corpora Malpighiana) are seen to be interspersed through the vascular structure of the organ, and to be connected to the minute twigs of the arteries. They are about $\frac{1}{120}$th of an inch in diameter, are composed of an aggregated plexus of capillary vessels, and enclose a small central cavity, the use of which is as yet unknown.

The *cones* are composed of minute straight tubuli uriniferi of about the diameter of a fine hair; they divide into parallel branches in their course, and commence by minute openings upon the apex or papilla of each cone. The papillæ are invested by mucous membrane, which is continuous with the lining membrane of the tubuli, and forms a cup-like pouch, the *calyx* around each papilla.

The calices communicate with a common cavity of larger size, situated at each extremity, and in the middle of the organ ; and these three cavities — the *infundibula* — constitute by their union the large membranous sac, which occupies the hilus renalis, the *pelvis* of the kidney.

The kidney in the embryo and fœtus consists of lobules. See the anatomy of the fœtus in the succeeding Chapter.

The *ureter* (οὖρον, urine, τηρίειν, to keep), the excretory duct of the kidney, is a dilated tube of about the diameter of a goose-quill, and nearly eighteen inches in length; it is continuous superiorly with the pelvis of the kidney, and is constricted inferiorly, where it lies in an oblique direction between the muscular and mucous coats of the base of the bladder, and opens upon its mucous surface. Lying along the posterior wall of the abdomen, it crosses the psoas muscle, the common iliac artery, and the vas deferens.

The ureter, the pelvis, the infundibula, and the calices are composed of two coats, an external or fibrous coat, the tunica propria, and an internal mucous coat which is continuous with the mucous membrane of the bladder inferiorly, and with the lining of the tubuli uriniferi above.

Vessels and Nerves. — The renal artery is derived from the aorta ; it divides into several large branches before entering the hilus.

The *veins* terminate in the vena cava by a single large trunk, the left renal vein receiving the left spermatic vein. Injections thrown into the renal artery and returning by the vein generally make their way into those vessels by rupture ; and when the injection returns by the tubuli uriniferi, it always occurs from the bursting of the capillary vessels of the ducts into their cavities. The *lymphatic vessels* terminate in the lumbar glands.

The *nerves* are derived from the renal plexus, which is formed partly by the solar plexus, and partly by the lesser splanchnic nerve. The renal plexus gives branches to the spermatic plexus, and branches which accompany the ureters : hence the morbid sympathies which exist between the kidney, the ureter, and the testicle ;

Fig. 146.*
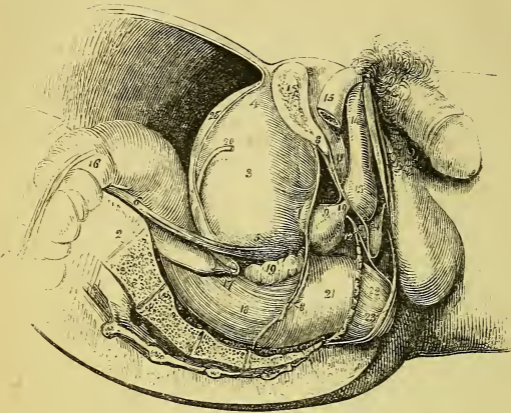

* A side view of the viscera of the male pelvis in situ. The right side of the pelvis has been removed by a vertical section through the os pubis near to the symphysis; and another through the middle of the sacrum. 1. The divided surface of the os pubis. 2. The divided surface of the sacrum. 3. The body of the bladder. 4. Its fundus; from the apex is seen passing upwards the urachus. 5. The base of the bladder. 6. The ureter. 7. The neck of the bladder. 8, 8. The pelvic fascia; the fibres immediately above 7 are given off from the pelvic fascia and represent the anterior ligaments of the bladder. 9. The prostate gland. 10. The membranous portion of the urethra, between the two layers of the deep perineal fascia. 11. The deep perineal fascia formed of two layers. 12. One of Cowper's glands between the two layers of deep perineal fascia, and beneath the membranous portion of the urethra. 13. The bulb of the corpus spongiosum. 14. The body of the corpus spongiosum. 15. The right crus penis. 16. The upper part of the first portion of the rectum. 17. The recto-vesical fold of peritoneum. 18. The second portion of the rectum. 19. The right vesicula seminalis. 20. The vas deferens. 21. The rectum covered with the descending layer of the deep perineal fascia, just as it is making its bend backwards to constitute the third

and by the communications with the solar plexus, with the stomach and diaphragm, and, indeed with the whole system.

THE PELVIS.

The cavity of the pelvis is that portion of the great abdominal cavity which is included within the bones of the pelvis, below the level of the linea-ilio-pectinea and the promontory of the sacrum. It is bounded by the cavity of the abdomen above, and the perineum below ; and its internal parietes are formed in front, below, and at the sides, by the peritoneum, pelvic fascia, levator ani muscles, obturator fasciæ, and muscles ; and behind, by the sacrum, and sacral plexus of nerves.

The *viscera of the pelvis* in the male are the urinary bladder, the prostate gland, vesiculæ seminales, and the rectum.

BLADDER.

The *bladder* is an oblong membranous viscus, situated behind the pubis and in front of the rectum. It is larger in its vertical axis than from side to side ; and is divided into body, fundus, base, and neck. The *body* comprehends the middle zone of the organ ; the *fundus*, its upper segment ; the *base*, the lower broad extremity, which rests upon the rectum ; and the *neck* the narrow constricted portion which is applied against the prostate gland.

This organ is retained in its place by ligaments which are divided into true and false ; the true ligaments are seven in number, two anterior, two lateral, two umbilical, and the urachus ; the false ligaments are folds of the peritoneum, and are four in number, two anterior and two posterior.

The *anterior ligaments* are formed by the pelvic fascia, which passes from the inner surface of the os pubis, on each side of the symphysis, to the front of the bladder.

The *lateral ligaments* are formed by the reflection of the pelvic fascia from the levatores ani muscles, upon the sides of the base of the bladder.

The *umbilical ligaments* are the fibrous cords which result from the obliteration of the umbilical arteries of the fœtus ; they pass forwards on each side of the fundus of the bladder, and ascend beneath the peritoneum to the umbilicus.

---

portion. 22. A part of the levator ani muscle investing the lower part of the rectum. 23. The external sphincter ani. 24. The interval between the deep and superficial perineal fascia ; they are seen to be continuous beneath the figure.

The *urachus* is a small fibrous cord formed by the obliteration of a tubular canal existing in the embryo ; it is attached to the apex of the bladder, and thence ascends to the umbilicus.

The *false ligaments* are folds of peritoneum, the two lateral correspond with the passage of the vasa deferentia, from the sides of the bladder to the internal abdominal ring, and the two posterior with the course of the umbilical arteries, to the fundus of the organ.

The bladder is composed of three coats, an external or serous coat, a muscular and a mucous coat. The *serous coat* is partial, and derived from the peritoneum, which invests the posterior surface and sides of the bladder, from about opposite the point of termination of the two ureters to its summit, whence it is guided to the anterior wall of the abdomen by the umbilical ligaments and urachus. The *muscular coat* consists of two layers, an external layer composed of longitudinal fibres, the detrusor urinæ ; and an internal layer of oblique and transverse fibres irregularly distributed. The anterior longitudinal fibres commence by four tendons (the tendons of the bladder, or of the detrusor urinæ), two superior from the os pubis, and two inferior from the ramus of the ischium on each side, and spread out as they ascend the anterior surface of the bladder to its fundus ; they then converge upon the posterior surface of the organ, and descend to its neck where they are inserted into the isthmus of the prostate gland, and into a ring of elastic tissue, which surrounds the commencement of the prostatic portion of the urethra. Some of the anterior fibres are also attached to this ring. The lateral fibres commence at the prostate gland, and the elastic ring of the urethra on one side, and spread out as they ascend upon the side of the bladder to descend upon the opposite side, and be inserted into the prostate and opposite segment of the same ring. Two bands of oblique fibres are described by Sir Charles Bell, as originating at the terminations of the ureters, and converging to the neck of the bladder ; the existence of these muscles is not well established.

It has been well shown by Mr. Guthrie, [*] that there are no fibres at the neck of the bladder capable of forming a sphincter vesicæ. The fibres corresponding with the trigonum vesicæ are transverse.

Sir Astley Cooper has demonstrated around the neck of the bladder within the prostate gland, a ring of elastic tissue, which has for its object the mechanical closure of the urethra against the involuntary passage of the urine. It is into this elastic ring that the longitudinal fibres of the detrusor urinæ are inserted, so that this muscle taking a fixed point at the os pubis will not only compress the bladder, and thereby tend to force its contents along the urethra ; but will at the

---

[*] " On the Anatomy and Diseases of the Neck of the Bladder and of the Urethra."

same time, by means of its attachment to this ring dilate the entrance of the urethra, and afford a free egress to the contents of the bladder.

The *mucous coat* is thin and smooth and exactly moulded upon the muscular coat, to which it is connected by a somewhat thick layer of submucous tissue, called by some anatomists, the nervous coat ; its papillæ are very minute, and there is scarcely a trace of mucous follicles. This mucous membrane is continuous through the ureters with the lining membrane of the uriniferous ducts and through the urethra, with that of the prostatic ducts, tubuli semeniferi, and Cowper's glands.

Upon the internal surface of the base of the bladder is a triangular smooth plane of a paler colour than the rest of the mucous membrane ; the trigonum vesicæ ; or *trigone vesicale*. This is the most sensitive part of the bladder, and the pressure of calculi upon it gives rise to great suffering. It is bounded on each side by the raised ridge, corresponding with the muscles of the ureters, at each posterior angle by the openings of the ureters, and in front by a slight elevation of the mucous membrane at the entrance of the urethra, called the *uvula vesicæ*.

The external surface of the base of the bladder corresponding with the trigonum, is also triangular, and is separated from the rectum merely by a thin layer of fibrous membrane, the recto-vesical fascia. It is bounded behind by the recto-vesical fold of peritoneum ; and on each side by the vas deferens, and vesicula seminalis, which converge almost to a point at the base of the prostate gland. It is through this space that the opening is made in the recto-vesical operation for puncture of the bladder.

PROSTATE GLAND.

The prostate gland (προΐστημι præponere) is situated in front of the neck of the bladder behind the deep perineal fascia and upon the rectum, through which it may be distinctly felt. It surrounds the commencement of the urethra for a little more than an inch of its extent, and resembles a Spanish chestnut both in size and form ; the base being directed backwards towards the neck of the bladder, the apex forwards, and the convex side towards the rectum. It is retained firmly in its position by the two superior, and the two inferior tendons of the bladder, by the attachments of the pelvic fascia, and by a process of the internal layer of the deep perineal fascia, which forms a sheath around the membranous urethra, and is inserted into the apex of the gland. It consists of three lobes, two lateral and a middle lobe or isthmus ; the lateral lobes are distinguished by an indentation upon its base, and by a slight furrow upon the upper and lower surface of the gland. The third lobe or isthmus is a small transverse band which passes between the two lateral lobes at the base of the organ. In structure the prostate gland is composed of ramified ducts, terminating

in lobules of follicular pouches which are so closely compressed as to give to a thin section of the gland a cellular appearance beneath the microscope. It is pale in texture and hard, splits easily in the course of its ducts, and is surrounded by a plexus of veins which are enclosed by the strong fibrous membrane with which it is invested. Its secretion is poured into the prostatic portion of the urethra by fifteen or twenty excretory ducts. The urethra in passing through the prostate lies one third nearer to its upper than its lower surface.

VESICULÆ SEMINALES.

Upon the under surface of the base of the bladder, and converging towards the base of the prostate gland, are two lobulated and some-what pyriform bodies, about two inches in length, the vesiculæ seminales. Their upper surface is in contact with the base of the bladder; the under side rests upon the rectum, separated only by the recto-vesical fascia; the larger extremities are directed backwards and out-wards, and the smaller ends almost meet at the base of the prostate. They enclose between them a triangular space, which is bounded posteriorly by the recto-vesical fold of peritoneum, and which corresponds with the trigonum vesicæ on the interior of the bladder. Each vesicula is formed by the convolutions of a single tube, which gives off several irregular cæcal branches. It is enclosed in a dense fibrous membrane, derived from the pelvic fascia, and is constricted beneath the isthmus of the prostate gland into a small excretory duct. The vas deferens, somewhat enlarged and convoluted, lies along the inner border of each vesicula, and is included in its fibrous investment. It communicates with the duct of the vesicula, beneath the isthmus of the prostate, and forms* the ejaculatory duct. The ejaculatory duct is about three quarters of an inch in length, and running forwards, first between the base of the prostate and the isthmus and then through the elastic tissue of the veru montanum, opens upon the mucous membrane of the urethra, near its fellow of the opposite side, at the anterior extremity of that process.

---

* It has been customary hitherto, in works on anatomy, to describe the course of excretory ducts as proceeding from the gland, and passing thence to the point at which the secretion is poured out. In the description of the vas deferens, with its connection' with the duct of the vesicula seminalis, I have adopted this plan, that I might not too far depart from established habit. But as it is more correct and consistent with the present state of science to consider the gland as a developement of the duct, I have pursued the latter principle in the description of the other glandular organs of the body.

MALE ORGANS OF GENERATION.

The organs of generation in the male are, the penis and the testes, with their appendages.

The *penis* is divided into a body, root, and extremity. The *body* is surrounded by a thin integument, which is remarkable for the looseness of its cellular connection with the deeper parts of the organ, and for containing no adipose tissue. The *root* is broad, and firmly adherent to the rami of the pubis and ischium by means of two strong processes, the crura, and is connected to the symphysis pubis by a fibrous membrane, the ligamentum suspensorium. The *extremity*, or *glans penis*, resembles an obtuse cone, somewhat compressed from above downwards, and of a deeper red colour than the surrounding skin. At its apex is a small vertical slit, the meatus urinarius, which is bounded by two more or less protuberant labia; and, extending backwards from the meatus, is a depressed raphé, to which is attached a loose fold of mucous membrane, the frænum præputii. The base of the glans is marked by a projecting collar, the *corona glandis*, upon which are seen a number of small papillary elevations, formed by the aggregation of minute sebaceous glands, the glandulæ Tysoni (odoriferæ). Behind the corona is a deep fossa, bounded by a circular fold of integument, the *præputium*, which, in the quiescent state of the organ, may be drawn over the glans, but, in its distended state, is obliterated, and serves to facilitate its enlargement. The internal surface of the prepuce is lined by mucous membrane, covered by a thin cuticle; this membrane, upon reaching the base of the glans, is reflected over the glans penis, and, at the meatus urinarius, becomes continuous with the mucous lining of the urethra.

The penis is composed of the corpus cavernosum and corpus spongiosum, and contains in its interior the largest portion of the urethra.

The *corpus cavernosum* is distinguished into two lateral portions (corpora cavernosa), by an imperfect septum and by a superior and inferior groove, and is divided posteriorly into two crura. It is firmly adherent, by means of its crura, with the ramus of the pubis and ischium. It forms, anteriorly, a single rounded extremity, which is received into a fossa in the base of the glans penis; the superior groove lodges the dorsal vessels of the organ, and the inferior receives the corpus spongiosum. Its fibrous tunic is thick, elastic, and extremely firm, and sends a number of fibrous bands and cords (trabeculæ) inwards from its inferior groove, which cross its interior in a radiating direction, and are inserted into the inner walls of the tunic. These trabeculæ are most abundant on the middle line, where they are ranged vertically, side by side, somewhat like the teeth of a comb, and constitute the imperfect partition of the corpus cavernosum, the *septum pecteniforme*. This septum is more complete at its posterior than towards its anterior part.

The tunic of the corpus cavernosum consists of strong longitudinal fibrous fasciculi, closely interwoven with each other. Its internal structure is composed of erectile tissue.

The *corpus spongiosum* is situated along the under surface of the corpus cavernosum, in its inferior groove. It commences by its posterior extremity between and beneath the crura penis, where it forms a considerable enlargement, the *bulb*, and terminates anteriorly by another expansion, the *glans penis*. Its middle portion, or body, is nearly cylindrical, and tapers gradually from its posterior towards its anterior extremity. The bulb is adherent to the deep perineal fascia by means of the tubular prolongation of the anterior layer, which surrounds the membranous portion of the urethra ; in the rest of its extent the corpus spongiosum is attached to the corpus cavernosum by cellular tissue, and by veins which wind around that body to reach the dorsal vein. It is composed of erectile tissue, enclosed by a dense fibrous tissue, much thinner than that of the corpus cavernosum, and contains in its interior the spongy portion of the urethra, which lies nearer to its upper than its lower wall.

Erectile tissue is a peculiar cellulo-vascular structure, entering in considerable proportion into the composition of the organs of generation. It consists essentially of a plexus of veins so closely convoluted and interwoven with each other, as to give rise to a cellular appearance when examined upon the surface of a section. The veins forming this plexus are smaller in the glans penis, corpus spongiosum, and circumference of the corpus cavernosum, than in the central part of the latter, where they are large and dilated. They have no other coat than the internal lining prolonged from the neighbouring veins ; and the interstices of the plexus are occupied by a peculiar reddish fibrous substance. They receive their blood from the capillaries of the arteries in the same manner with veins generally, and not by means of vessels having a peculiar form and distribution, as described by Müller. The helicine arteries of that physiologist have no existence.[*]

Vessels and Nerves.—The arteries of the penis are derived from the internal pudic ; they are the arteries of the bulb, arteries of the corpus cavernosum, and dorsales penis. Its *veins* are superficial and deep. The deep veins run by the side of the deep arteries, and terminate in the internal pudic veins. The superficial veins emerge in considerable number from the base of the glans, and converge on the dorsum penis, to form a large dorsal vein, which receives other veins from the corpus cavernosum and spongiosum in its course, and passes backwards

---

[*] See my investigations upon this structure in the " Cyclopædia of Anatomy and Physiology." Article, " Penis."

between two layers of the ligamentum suspensorium, and through the deep fascia beneath the arch of the pubis, to terminate in the prostatic and vesical plexus.

The *lymphatics* terminate in the inguinal glands. The *nerves* are derived from the internal pudic nerve, from the sacral plexus, and, as is shown by Professor Müller in his beautiful monograph, from the hypogastric plexus.

URETHRA.

The urethra is the membranous canal extending from the neck of the bladder to the meatus urinarius. It is sigmoid in its course, and is composed of two layers, a mucous coat and an elastic fibrous coat. The mucous coat is thin and smooth; it is continuous, internally, with the mucous membrane of the bladder; externally, with the investing membrane of the glans; and, in certain points of its extent, with the lining membrane of the numerous ducts of mucous glands,— of those of Cowper's glands, the prostate gland, vasa deferentia, and vesiculæ seminales. The elastic fibrous coat varies in thickness in the different parts of the course of the urethra: it is thick in the prostate gland, forms a firm investment for the membranous portion of the canal, and is thin in the spongy portion, where it serves as a bond of connection between the mucous membrane and the corpus spongiosum. The urethra is about nine inches in length, and is divided into a prostatic, membranous, and spongy portion.

The *prostatic portion*, a little more than an inch in length, is situated in the prostate gland, about one-third nearer to its upper than its lower surface, and extending from its base to its apex. Upon its lower circumference or floor is a longitudinal fold of mucous membrane —the *veru montanum*, or caput gallinaginis,—and on each side of the veru a depressed fossa—the *prostatic sinus*—in which are seen the numerous openings of the prostatic ducts. At the anterior extremity of the veru montanum are the openings of the two ejaculatory ducts, and between them a third opening, which leads backwards into a dilated sac—the sinus pocularis. The prostatic portion of the urethra, when distended, is the most dilated part of the canal; but, excepting during the passage of the urine, is completely closed by means of a ring of elastic tissue which encircles the urethra as far as the anterior extremity of the veru montanum. In the contracted state of the urethra, the veru montanum acts as a valve, being pressed upwards against the upper wall of the canal; but, during the action of the detrusor muscle of the bladder, the whole elastic ring is expanded by the muscular fibres which are inserted into it; and the veru is especially drawn downwards by two delicate tendons, which have been traced by Mr. Tyrrell, from the posterior fibres of the detrusor into the tissue of this process.

The discovery of this beautiful structure is due to our distinguished countryman, Sir Astley Cooper, and is one other instance of the mar-

vellous indications of design evinced in the structure of the animal frame. Instead of a muscular apparatus, liable to fatigue, Nature has employed, for the purpose of retaining the urine, an elastic substance, which closes the urethra constantly by an unwearying physical property. Expulsion, on the contrary, occurring only at intervals, demands the exercise of muscular action, that action being immediately applied to the elastic agent and drawing it aside. It is by means of this interesting provision that the semen and the last drops of urine are expelled from the urethra without a chance of reflux into the bladder, and that the urine is enabled to pass freely along its canal without danger of entering the prostatic or ejaculatory ducts.

The *membranous portion*, the narrowest part of the canal, is somewhat less than an inch in length. It is situated between the two layers of the deep perineal fascia, and is surrounded by the fan-like expansions of the upper and lower segments of the compressor urethræ muscle which meet at the *raphé* along its upper and lower surface. It is continuous posteriorly with the prostatic urethra, and anteriorly with the spongy portion of the canal. Its coverings are the mucous membrane, elastic fibrous layer, compressor urethræ muscle, and a partial sheath from the deep perineal fascia.

The *spongy portion* forms the rest of the extent of the canal, and is lodged in the corpus spongiosum from its commencement at the deep perineal fascia to the meatus urinarius. It is narrowest in the body, and becomes dilated at either extremity, posteriorly in the bulb, where it is named the bulbous portion, and anteriorly in the glans penis, where it forms the fossa navicularis. The meatus urinarius is the most constricted part of the canal; so that a catheter, which will enter that opening, may be passed freely through the whole extent of a healthy urethra. Opening into the bulbous portion are two small excretory ducts about three-quarters of an inch in length, which may be traced backwards between the coats of the urethra, and the bulb to the interval between the two layers of the deep perineal fascia, where they ramify in two small lobulated and somewhat compressed glands of about the size of peas. These are Cowper's glands; they are situated immediately beneath the membranous portion of the urethra, and are enclosed by the lower segment of the compressor urethræ muscle so as to be subject to muscular compression. Upon the whole of the internal surface of the spongy portion of the urethra, particularly along its upper wall, are numerous small openings or lacunæ which are the entrances of mucous glands situated in the submucous cellular tissue. The openings of these lacunæ are directed forwards, and are liable occasionally to intercept the point of a small catheter in its passage into the bladder. At about an inch and a half from the opening of the meatus one of these lacunæ is generally found much larger than the rest, and is named the *lacuna magna*. In a beautiful preparation of this lacuna, made by Sir Astley Cooper, the extremity of the canal presents several large primary ramifications.

TESTES.

The testes are two small glandular organs suspended from the abdomen by the spermatic cords, and enclosed in an external tegumentary covering, the scrotum.

The *scrotum* is distinguished into two lateral halves by a *raphé*, which is continued anteriorly along the under surface of the penis, and posteriorly along the middle of the perineum to the anus. Of these two lateral portions the left is somewhat longer than the right and corresponds with the greater length of the spermatic cord on the left side.

The scrotum is composed of two layers, the integument and a proper covering, the dartos; the integument is extremely thin, transparent, and abundant, and beset by a number of hairs which issue obliquely from the skin, and have prominent roots. The dartos is a thin layer of a peculiar contractile fibrous tissue, intermediate in properties between muscular fibre and elastic tissue; it forms the proper tunic of the scrotum, and sends inwards a distinct septum (septum scroti) which divides it into two cavities for the two testes. The dartos is continuous around the base of the scrotum with the common superficial fascia of the abdomen and perineum.

The *spermatic cord* is the medium of communication between the testes and the interior of the abdomen; it is composed of arteries, veins, lymphatics, nerves, the excretory duct of the testicle and its proper coverings. It commences at the internal abdominal · ring where the vessels of which it is composed converge, and passes obliquely along the spermatic canal; the cord then escapes at the external abdominal ring and descends through the scrotum to the posterior border of the testicle. The left cord is somewhat longer than the right, and permits of the greater depth of the left testicle.

The *arteries* of the spermatic cord are the spermatic artery from the aorta, the deferential artery, accompanying the vas deferens, from the superior vesical, and the cremasteric branch from the epigastric artery. The *spermatic veins* form a plexus which constitutes the chief bulk of the cord; they are provided with valves at short intervals, and the smaller veins have a peculiar tendril-like arrangement which has obtained for them the name of vasa pampiniformia. The *lymphatics* are of large size, and terminate in the lumbar glands. The *nerves* are the spermatic plexus, which is derived from the aortic and renal plexus, the genital branch of the genito-crural nerve, and the scrotal branch of the ilio-scrotal.

The *vas deferens*, the excretory duct of the testicle, is situated along the posterior border of the cord, where it may easily be distinguished by the hard and cordy sensation which it communicates to the fingers. Its parietes are very thick and tough, and its canal extremely small and lined by the mucous membrane continued from the urethra.

The *coverings of the spermatic cord* are the spermatic fascia, crèmaster muscle, and fascia propria.   The spermatic fascia is a prolongation of the intercolumnar fascia, derived from the borders of the external abdominal ring during the descent of the testicle in the fœtus. The cremasteric covering (erythroid) is the thin muscular expansion formed by the spreading out of the fibres of the cremaster, which is likewise carried down by the testis during its descent.   The fascia propria is a continuation of the infundibiliform process from the transversalis fascia which immediately invests the vessels of the cord, and is also obtained during the descent of the testis.

The *testis* (testicle) is a small oblong and rounded gland, somewhat compressed upon the sides and behind, and suspended in the cavity of the scrotum by the spermatic cord.

Its position in the scrotum is oblique; so that the upper extremity is directed upwards and forwards, and a little outwards; the lower, downwards and backwards, and a little inwards; the convex surface looks forwards and downwards, and the flattened surface to which the cord is attached, backwards and upwards.   Lying against its outer and posterior border is a flattened body which follows the course of the testicle, and extends from its upper to its lower extremity; this body is named, from its relation to the testis, *epididymis* (ἐπὶ upon, δίδυμος the testicle) ; it is divided into a central part or body, an upper extremity or globus major, and a lower extremity, globus minor (cauda) epididymis.   The globus major is situated upon the upper end of the testicle to which it is closely adherent; the globus minor is placed at its lower end, is attached to the testis by cellular tissue, and curves upwards, to become continuous with the vas deferens.   The testis is invested by three tunics—tunica vaginalis, tunica albuginea, and tunica vasculosa ; and is connected to the inner surface of the dartos by a large quantity of extremely loose cellular tissue, in which fat is never deposited, but which is very susceptible of serous infiltration.

The *tunica vaginalis* is a pouch of serous membrane derived from the peritoneum in the descent of the testis, and afterwards obliterated from the abdomen to within a short distance of the gland.   Like other serous coverings it is a shut sac, investing the organ and thence reflected so as to form a bag around its circumference ; hence it is divided into the *tunica vaginalis propria*, and *tunica vaginalis reflexa*. The tunica vaginalis propria covers the surface of the tunica albuginea and surrounds the epididymis, connecting it to the testis by means of a distinct duplicature.   The tunica vaginalis reflexa is attached by its external surface, through the medium of a quantity of loose cellular tissue, to the inner surface of the dartos.   Between the two layers is the smooth surface of the shut sac, moistened by its proper secretion.

The *tunica albuginea* (dura mater testis) is a thick fibrous membrane of a bluish white colour, and the proper tunic of the testicle. It is adherent externally to the tunica vaginalis propria, and from the union of a serous with a fibrous membrane is considered a fibro-serous

membrane, like the dura mater and pericardium.   After surrounding the testicle, the tunica albuginea is reflected from its posterior border into the interior of the gland, and forms a projecting longitudinal ridge, which is called the *mediastinum testis* (corpus Highmorianum*) from which numerous fibrous cords (trabeculæ, septula) are given off, to be inserted into the inner surafce of the tunic.   The mediastinum serves to contain the vessels and ducts of the testicle in their passage into the substance of the organ, and the fibrous cords are admirably fitted, as has been shown by Sir Astley Cooper, to prevent compression of the gland.   If a transverse section be made of the testis, and the surface of the mediastinum examined, it will be observed that the blood-vessels of the substance of the organ are situated near the posterior border of the mediastinum, while the divided ducts, rete testis, occupy a place nearer to the free margin.

Fig. 147.†
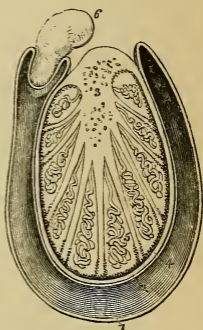

The *tunica vasculosa* (piamatertestis) is the nutrient membrane of the testis; it is situated immediately within the tunica albuginea and encloses the substance of the gland, sending processes inwards between the lobules, in the same manner that the pia mater is reflected between the convolutions of the brain.

The substance of the testis consists of numerous conical flattened *lobules* (lobuli testis), the bases being directed towards the surface of the organ, and the apices towards the mediastinum. The lobules are composed of a multitude of minute convoluted tubes, hav-

---

* Nathaniel Highmore, a physician of Oxford, in his " Corporis Humani Disquisitio Anatomica," published in 1651 : he considers the corpus Highmorianum as a duct formed by the convergence of the fibrous cords, which he mistakes for smaller ducts.

† A transverse section of the testicle. 1. The cavity of the tunica vaginalis ; the most external layer is the tunica vaginalis reflexa ; and that in contact with the organ, the tunica vaginalis propria. 2. The tunica albuginea. 3. The mediastinum testis, giving off numerous fibrous cords in a radiated direction to the internal surface of the tunica albuginea.   The cut extremities of the vessels in front of the number belong to the rete testis ; and those behind, to the arteries and veins of the organ. 4. The tunica vasculosa, or pia mater testis. 5, 5. The lobules, consisting of the convolutions of the tubuli seminiferi, and terminating by single ducts the vasa recta. 6. Section of the epididymis.

ing the same diameter throughout; these are the *tubuli seminiferi*, they are of a bright yellow colour, and terminate at the apices of the lobules in small straight ducts of somewhat larger size, the *vasa recta;* the vasa recta, entering the mediastinum, form a vertical plexus of ducts, the *rete testis*, which proceeds from below upwards and terminates at the upper extremity of the organ, in eight or ten larger ducts, which quit the testicle under the name of *vasa efferentia.* The vasa efferentia having emerged from the posterior part of the upper end of the organ form a series of conical convolutions, which are called *coni vasculosi;* from the bases of these cones tubes of larger size proceed, which constitute by their complex convolutions the body of the epididymis. The tubes become gradually larger towards the lower end of the epididymis, and terminate in a single large and convoluted duct, the vas deferens.

The *epididymis* is formed by the convolutions of the excretory seminal ducts, externally to the testis, previously to their termination in the vas deferens. The more numerous convolutions and the aggregation of the coni vasculosi at the upper end of the organ form the globus major, the continuation of the convolutions downwards is the body, and the smaller number of convolutions of the single tube at the lower extremity, the globus minor. The tubuli are connected together by a very delicate cellular tissue, and are enclosed by the tunica vaginalis.

A small convoluted duct, of variable length, is generally connected with the duct of the epididymis immediately before the commencement of the vas deferens. This is the vasculum aberrans of Haller; it is attached to the epididymis by the cellular tissue in which that body is enveloped. Sometimes it becomes dilated towards its extremity, but more frequently retains the same diameter throughout.

The *vas deferens* may be traced upwards in the course of the seminal fluid, from the globus minor of the epididymis along the posterior part of the spermatic cord to the internal abdominal ring. From the ring it is reflected inwards to the side of the fundus of the bladder, and descends along its posterior surface, crossing the direction of the ureter, to the inner border of the vesicula seminalis. In this situation it becomes somewhat larger in size and convoluted, and terminates at the base of the prostate gland, by uniting with the duct of the vesicula seminalis and constituting the ejaculatory duct. The ejaculatory duct, which is thus formed by the junction of the duct of the vesicula seminalis with the vas deferens, passes forwards to the anterior extremity of the veru montanum, where it terminates by opening into the prostatic urethra.

FEMALE PELVIS.

The peculiarities in the form of the female pelvis have already been examined with the anatomy of the bones. Its lining boundaries are the same with those of the male. The contents, are, the bladder, vagina, uterus with its appendages, and the rectum. Some portion of the small intestines also occupy the upper part of its cavity.

The *bladder* is in relation with the pubis in front, and with the vagina beneath. Its form corresponds with that of the pelvis, being broad from side to side, and often bulging more on one side than on the other. This is particularly evident after frequent parturition. The *coats* of the bladder are the same as those of the male.

The *urethra* is about an inch and a half in length, and is lodged in the upper wall of the vagina, in its course forwards, beneath the arch of the pubis, to the meatus urinarius. It is lined by mucous membrane, which is continuous internally with that of the bladder, and externally with the vulva, and is surrounded by a proper coat of elastic tissue, to which the muscular fibres of the detrusor urinæ are attached. It is to this tissue that is due the remarkable dilatability of the female urethra, and its speedy return to its original diameter. The meatus is encircled by a ring of fibrous tissue, which prevents it from distending with the same facility as the rest of the canal, hence it becomes necessary in performing this operation to divide its margin slightly with a knife.

Vagina.—The *vagina* is a membranous canal, leading from the vulva to the uterus, and corresponding in direction with the axis of the outlet of the pelvis. It is constricted at its commencement, but near the uterus becomes considerably dilated. Its length is very variable ; but it is always longer upon the posterior than upon the anterior wall, the former being usually about five or six inches in length, and the latter four or five. It is inserted into the cervix of the uterus, which projects into the upper extremity of the canal.

In *structure* the vagina is composed of a *mucous lining*, a layer of *erectile tissue,* and an external tunic of a *fibrous* structure, resembling the dartos of the scrotum. The upper half of the posterior wall of the vagina is covered, on its pelvic surface, by the peritoneum ; and in front, the peritoneum is reflected from its upper part to the posterior surface of the bladder.

The *mucous membrane* presents a number of *transverse papillæ* or *rugæ* upon its upper and lower surfaces, which extend outwards on each side from a middle *raphé*. The transverse papillæ and *raphé* are more apparent upon the upper than upon the lower surface, and the two raphé are called the *columns of the vagina*. The mucous membrane is covered by a thin cuticular epithelium, which is continued from the labia, and terminates by a fringed border at the inner margin of the os uteri.

The *external*, or *dartoid layer* of the vagina, serves to connect it to the surrounding viscera. Thus, it is very closely adherent to the under surface of the bladder, and drags that organ down with it in prolapsus uteri. To the rectum it is less closely connected, and that intestine is therefore less frequently affected in prolapsus.

UTERUS.

The *uterus* is a flattened organ of a pyriform shape, having the base directed upwards and forwards, and the apex downwards and backwards in the line of the axis of the inlet of the pelvis, and forming a considerable angle with the course of the vagina. In the unimpregnated state it is about three inches in length, two in breadth across its broadest part, and one in thickness, and is divided into fundus, body, cervix, and os uteri.

The *fundus* and *body* are enclosed in a duplicature of peritoneum, which is connected with the two sides of the pelvis, and forms a transverse septum between the bladder and rectum. The folds formed by this duplicature of peritoneum on either side of the organ are the *broad ligaments* of the uterus. The *cervix* is the lower portion of the organ which is distinguished from the body by a well-marked constriction ; to its upper part is attached the upper extremity of the vagina, and at its extremity is a transverse opening — the *os uteri* — bounded before and behind by two labia, the posterior labium being the larger and more projecting. The transverse opening of the os uteri is of considerable size, and is named the orificium uteri externum; the canal then becomes narrowed, and at the upper end of the cervix is constricted into a smaller opening — the orificium internum. At this point the canal of the cervix expands into the shallow triangular cavity of the uterus, the inferior angle corresponding with the orificium internum, and the two superior angles with the commencement of the Fallopian tubes. In the canal of the cervix uteri are two or three longitudinal folds to which numerous oblique folds converge so as to give the idea of branches from the stem of a tree ; hence this appearance has been denominated the *arbor vitæ uterina*. Between these folds, and around the os uteri, are occasionally seen some enlarged mucous follicles which have been named the *ocula of Naboth*.

Structure. — The uterus has three coats, an internal or *mucous*, a *fibrous* or muscular, and a *peritoneal coat*. In the unimpregnated state the fibrous structure is dense and pale, and very indistinct ; but in the impregnated uterus it is decidedly muscular, and may be clearly demonstrated. The fibres are then observed to be disposed in three layers, an *external*, consisting of *longitudinal fibres*; a *middle*, of *oblique fibres*, some of which pass off upon the Fallopian tubes, and others upon the round ligaments ; and a *third layer* consists of *concentric circles of fibres*, having their centre at the commencement of the Fallopian tubes. In the cervix uteri the fibres are circular.

Vessels and Nerves.—The *arteries* of the uterus are the uterine from the internal iliac, and the spermatic from the aorta. The *veins* are very large and remarkable; in the impregnated uterus they are called sinuses, and consist of canals channelled through the substance of the organ, being merely lined by the internal membrane of the veins. The *lymphatics* terminate in the lumbar glands.

The *nerves* are derived from the hypogastric and spermatic plexuses, and from the sacral plexus.

The *appendages of the uterus* are enclosed by the lateral duplicatures of peritoneum, called the broad ligaments. They are the *Fallopian tubes* and *ovaries*.

FALLOPIAN TUBES.

The *Fallopian* tubes* are two tubular prolongations which pass off, one on each side, from the upper angles of the uterus. At their commencement (*ostium uterinum*) they are small, but they gradually increase as they pass outwards, and terminate by expanded *fimbriated extremities* (*ostium abdominale*). One of these fringes, longer than the rest, is attached to the ovary, and serves to guide the tube in its seizure of that organ.

The tube is lined by mucous membrane, which is arranged in tortuous longitudinal folds; it is continuous internally with that of the uterus, and externally at the fimbriated extremity with the peritoneum. This is the only instance, in man, of a natural opening existing in a serous membrane. The external covering is derived from the peritoneum, and the middle coat is composed of a very vascular cellulofibrous tissue into which some few muscular fibres have been traced from the uterus.

OVARIES.

The *ovaries* are two oblong flattened bodies of a whitish colour, situated in the posterior folds of the broad ligaments. They are connected to the upper angles of the uterus at each side by a rounded cord, the *ligament of the ovary*.

The *structure* of the ovary is a spongy vascular tissue, containing *serous vesicles* (*Graafian*), and enclosed in a dense fibrous tunic, covered by peritoneum. These vesicles are simple cysts containing a transparent albuminous fluid, of various size, and from ten to fifteen in

---

* Gabriel Fallopius, a nobleman of Modena, was one of the founders of modern anatomy. He was Professor at Ferrara, then at Pisa, and afterwards succeeded Vesalius at Padua. His principal observations are collected in a work entitled, "Observationes Anatomicæ," which he published in 1561.

number in each ovary.   They are the ova in which the future embryo
is developed.   Bauer states, that the vesicles which are nearest the
surface have a minute floating body in their interior, which is the rudi-
ment of the germ.

After conception, a yellow spot is often found in one or both ovaries,
and has been named the *corpus luteum.*   It is formed of yellow, con-
densed substance, deposited in the place of the ovum, which has
escaped.   This was formerly considered a certain evidence of concep-
tion having taken place ; but nothing can be more fallacious.   It is
often absent in women who have borne children, and it has been found
in virgins, and even in a child five years of age.

Vessels and Nerves.—The *arteries* of the ovaries are the spermatic.
Its *nerves* are derived from the spermatic plexus.

The *round ligaments* are two cellulo-fibrous cords situated between
the layers of the broad ligaments, and extending from the upper angles
of the uterus, and along the spermatic canals to the labia majora, in
which they are lost.   They are accompanied by a small artery and by
several filaments of the spermatic plexus of nerves, and serve to retain
the uterus in connection with the anterior walls of the abdomen during
its increase in bulk.

EXTERNAL ORGANS OF GENERATION.

The female organs of generation are divided into the internal and
external ; the internal are contained within the pelvis, and have been
already described,—they are the vagina, uterus, ovaries, and Fallopian
tubes.   The external organs are the mons veneris, labia majora, labia
minora, clitoris, meatus urinarius, and the opening of the vagina.

The *mons veneris* is the eminence of integument, situated upon the
front of the pubis.   Its cellular tissue is loaded with adipose substance,
and the surface covered with hairs.

The *labia majora* are two large longitudinal folds of integument,
consisting of fat and loose cellular tissue.   They enclose an elliptic
opening called the *vulva,* which is bounded anteriorly by the com-
missura superior, and posteriorly by the commissura inferior.   Stretch-
ing across the posterior commissure is a small transverse fold, the
frænulum labiorum or fourchette, which is ruptured during parturi-
tion, and immediately within this fold is a small cavity, the *fossa
navicularis.*   The breadth of the perineum is measured from the pos-
terior commissure to the margin of the anus, and is usually not more
than an inch across.   The external surface of the labia is covered with
hairs ; the inner surface is smooth, and lined by mucous membrane,
which contains a number of sebaceous follicles, and is covered by a
thin cuticular epithelium.   The use of the labia majora is to favour
the extension of the vulva during parturition ; for, in the passage of
the head of the fœtus, the labia are completely unfolded and effaced.

The *labia minora*, or *nymphæ*, are two smaller folds situated within the labia majora. Superiorly they are divided into two processes, which surround the glans clitoridis, the superior fold forming the præputium clitoridis, and the inferior its frænulum. Inferiorly, they diminish gradually in size, and are lost on the sides of the opening of the vagina. The nymphæ consist of mucous membrane, covered by a thin cuticular epithelium. They are provided with a number of sebaceous follicles, and contain, in their interior, a layer of erectile tissue.

The *clitoris* is a small elongated organ situated in front of the pubis, and supported by a suspensory ligament. It is formed by a small body, which is analogous to the corpus cavernosum of the penis, and, like it, arises from the ramus of the pubis and ischium on each side, by two *crura*. The extremity of the clitoris is called its *glans*. It is composed of erectile tissue, enclosed in a dense layer of fibrous membrane, and is susceptible of erection. Like the penis, it is provided with two small muscles, the *erectores clitoridis*.

At about an inch beneath the clitoris is *the entrance of the vagina*, an elliptic opening, marked by a projecting margin. The entrance to the vagina is closed in the virgin by a membrane of a semilunar form, which is stretched across the opening; this is the *hymen*. Sometimes the membrane forms a complete septum, and gives rise to great inconvenience by preventing the escape of the menstrual effusion. It is then called an *imperforate hymen*. The *hymen* must not be considered a necessary accompaniment to virginity, for its existence is very uncertain. When present it assumes a variety of appearances : it may be a membranous fringe, with a round opening in the centre, or it is a semilunar fold, leaving an opening in front ; or a transverse septum, having an opening both in front and behind.

The rupture of the hymen or its rudimentary existence, gives rise to the appearance of granulations around the opening of the vagina : these are called *carunculæ myrtiformes*.

The triangular smooth surface between the clitoris and the entrance of the vagina, which is bounded on each side by the upper portions of the nymphæ, is the *vestibule*.

At the upper angle of the vagina is an elevation formed by the projection of the upper wall of the canal : and immediately in front of this tubercle, and surrounded by it, is the opening of the urethra, the *meatus urinarius*.

MAMMARY GLANDS.

The *mammæ* are situated in the pectoral region ; and are separated from the pectoralis major muscle by a thin layer of superficial fascia. They exist in the male as well as in the female, but in a rudimentary state, unless excited into growth by some peculiar action, such as the loss or atrophy of the testes.

Their base is somewhat elliptical, the long diameter corresponding

with the direction of the fibres of the pectoralis major muscle. The left mamma is generally a little larger than the right.

Near the centre of the convexity of each mamma is a small projection of the integument, called the *nipple*, which is surrounded by an *areola* having a coloured tint. In the female before impregnation, the colour of the areola is a delicate pink ; after impregnation it assumes a brownish hue which deepens in colour as pregnancy advances ; and after the birth of a child, the brownish tint continues through life.

The areola is furnished with a considerable number of *sebaceous follicles*, which secrete a peculiar substance for the protection of the delicate cuticle around the nipple, against the friction of dress. During suckling these follicles are very much increased in size, and have the appearance of small pimples, projecting from the skin. At this period they serve by their increased secretion to defend the nipple and areola from the excoriating action of the saliva of the infant.

In *structure*, the mamma is a conglomerate gland, and consists of lobes, which are held together by a dense and firm cellular tissue ; the lobes are composed of lobules ; and the lobules of minute cæcal vesicles, the ultimate termination of the excretory ducts.

The excretory ducts (tubuli lactiferi), from ten to fifteen in number, commence by small openings at the apex of the nipple, and pass inwards, parallel with each other, towards the central part of the gland, where they form dilatations (ampullæ) and give off numerous branches to ramify through the gland to their ultimate terminations in the minute lobules.

The ducts and cæcal vesicles are lined throughout by a mucous membrane, which is continuous at the apex of the nipple with the integument.

In the nipple the excretory ducts are surrounded by a tissue analogous to the dartos of the scrotum, to which they owe their power of erectility. There is no appearance of any structure resembling erectile tissue.

Vessels and Nerves.—The mammæ are supplied with *arteries* from the thoracic branches of the axillary, from the intercostals, and from the internal mammary.

The *lymphatics* follow the border of the pectoralis major to the axillary glands.

The *nerves* are derived from the thoracic, and intercostals.

CHAPTER XI.

ANATOMY OF THE FŒTUS.

THE medium weight of a child of the full period, at birth, is seven pounds ; and its length nineteen inches. The head is of large size, and lengthened from before backwards ; the face small. The upper extremities are greatly developed, and the thorax expanded and full. The upper part of the abdomen is large, from the great size of the liver ; the lower part is small and conical. And the lower extremities are very small in proportion to the rest of the body. The external genital organs are very large, and fully developed.

OSSEOUS SYSTEM. — The developement of the osseous system has been treated of in the first Chapter. The ligamentous system presents no peculiarity deserving of remark.

MUSCULAR SYSTEM. — The muscles of the fœtus at birth are large and fully formed. They are of a lighter colour than those of the adult, and of a softer texture. The transverse striæ upon the fibres of animal life are not distinguishable until the sixth month of fœtal life.

VASCULAR SYSTEM. — The circulating system presents several peculiarities : 1stly, in the heart ; there is a communication between the two auricles by means of the *forumen ovale.* 2dly, In the arterial system ; there is a communication between the pulmonary artery and descending aorta, by means of a large trunk — the *ductus arteriosus.* 3dly, Also in the arterial system ; the internal iliac arteries, under the name of hypogastric and *umbilical,* are continued from the fœtus to the placenta, to which they return the blood which has circulated in the system of the fœtus. 4thly, In the venous system ; there is a communication between the umbilical vein and the inferior vena cava, called the *ductus venosus.*

FŒTAL CIRCULATION.

The pure blood is brought from the placenta by the *umbilical vein.* The umbilical vein passes through the umbilicus and enters the liver, where it divides into several branches, which may be arranged under

Fig. 148.*

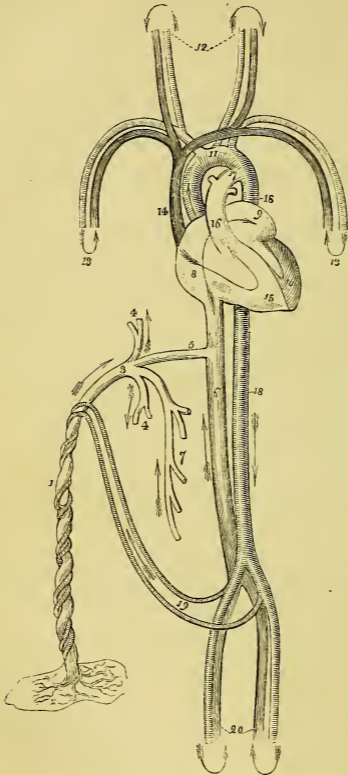

---
* The fœtal circulation. 1. The umbilical cord, consisting of the
umbilical vein and two umbilical arteries ; proceeding from the pla-
centa (2). 3. The umbilical vein dividing into three branches ; two

three heads : — 1st, Two or three which are distributed to the left lobe. 2dly. A single branch which communicates with the portal vein in the transverse fissure, and supplies the right lobe. 3dly. A large branch, the *ductus venosus*, which passes directly backwards and joins the inferior cava. In the inferior cava, the pure blood becomes mixed with that which is returning from the lower extremities, and is carried through the right auricle, guided by the Eustachian valve, and through the *foramen ovale* into the left auricle. From the left auricle it passes into the left ventricle, and from the left ventricle into the aorta, whence it is distributed, by means of the carotid and subclavian arteries, principally to the head and upper extremities. From the head and upper extremities, the impure blood is returned by the superior vena cava to the right auricle ; from the right auricle, it is propelled into the right ventricle ; and from the right ventricle into the pulmonary artery. In the adult, the blood would now be circulated through the lungs and decarbonised ; but in the fœtus the lungs are solid, and almost impervious. Only a small quantity of the blood passes therefore into the lungs ; the greater part rushes through the *ductus arteriosus*, into the commencement of the descending aorta.

Passing along the aorta, a small quantity of the impure blood is distributed by the external iliac arteries to the lower extremities ; the greater portion enters the internal iliacs, and is carried onwards by the

---

(4, 4.) to be distributed to the liver; and one (5), the ductus venosus, which enters the inferior vena cava 6. 7. The portal vein, returning the blood from the intestines, and uniting with the right hepatic branch. 8. The right auricle ; the course of the blood is denoted by the arrow, proceeding from 8 to 9, the left auricle. 10. The left ventricle ; the blood following the arrow to the arch of the aorta (11), to be distributed through the branches given off by the arch to the head and upper extremities. The arrows 12 and 13, represent the return of the blood from the head and upper extremities through the jugular and subclavian veins, to the superior vena cava (14), to the right auricle (8), and in the course of the arrow through the right ventricle (15), to the pulmonary artery (16). 17. The ductus arteriosus, which appears to be a proper continuation of the pulmonary artery, the offsets at each side are the right and left pulmonary artery cut off ; these are of extremely small size as compared with the ductus arteriosus. The ductus arteriosus joins the descending aorta (18, 18), which divides into the common iliacs, and these into the internal iliacs, which become the umbilical arteries (19), and return the blood along the umbilical cord to the placenta ; while the other divisions, the external iliacs (20), are continued into the lower extremities. The arrows at the terminations of these vessels mark the return of the venous blood by the veins to the inferior cava.

side of the bladder, and upwards along the anterior wall of the abdomen, and through the umbilicus, under the name of *umbilical arteries*, to the placenta, to which they return the blood that has been circulated through the system of the fœtus.

From a careful consideration of this circulation, we shall perceive—

1st. That the pure blood from the placenta is distributed in considerable quantity to the liver, before entering the general circulation. Hence arises the abundant nutrition of that organ, and its enormous size in comparison with the other viscera.

2dly. That the right auricle is the scene of meeting of a double current ; the one coming from the inferior cava, the other from the superior, and that they must cross each other in their respective course. How this crossing is effected the theorist will wonder ; not so the practical anatomist ; for a cursory examination of the fœtal heart will show, 1. That the direction of entrance of the two vessels is so opposite, that they may discharge their currents through the same cavity without admixture.   2. That the inferior cava opens almost directly into the left auricle.   3. That by the aid of the Eustachian valve, the current in the inferior cava will be almost entirely excluded from the right ventricle.

3dly. That the blood which circulates through the arch of the aorta comes directly from the placenta ; and, although mixed with the impure blood of the inferior cava, yet is propelled in so great abundance to the head and upper extremities, as to provide for the increased nutrition of those important parts, and prepare them, by their greater size and developement, for the functions which they are required to perform at birth.

4thly. That the blood circulating in the descending aorta is very impure, being obtained principally from the returning current in the superior cava ; a small quantity only being derived from the left ventricle.   Yet is it from this impure blood that the nutrition of the lower extremities is provided.   Hence we are not surprised at their insignificant developement at birth ; while we admire the providence of nature, that directs the nutrient current in abundance to the organs of sense, of prehension, and of deglutition, so necessary even at the instant of birth to the safety and welfare of the creature.

After birth, the *foramen ovale* becomes gradually closed by a membranous layer, which is developed from the margins of the opening from below upwards, and completely separates the two auricles.   The situation of the foramen is seen in the adult heart, upon the septum auricularum, and is called the *fossa ovalis* ; the projecting margin of the opening forms the *annulus ovalis*.

As soon as the lungs have become inflated by the first spasmodic act of inspiration, the blood of the pulmonary artery rushes through its right and left branches into the lungs, to be returned to the left auricle by the pulmonary veins.   Thus the pulmonary circulation is

established, then the *ductus arteriosus* contracts, and degenerates into an impervious fibrous cord, serving in after life merely as a bond of union between the left pulmonary artery and the concavity of the arch of the aorta.

The current through the umbilical cord being arrested, the *umbilical arteries* likewise contract and become impervious, and degenerate into the *umbilical ligaments* of the bladder.

The *umbilical vein* and *ductus venosus*, also deprived of their circulating current, become reduced to fibrous cords, the former forming the *round ligament* of the liver, and the latter a fibrous band which may be traced along the fissure for the ductus venosus to the inferior vena cava.

NERVOUS SYSTEM. — The brain is very soft, almost pulpy, and has a reddish tint throughout : the difference between the white and grey substance is not well marked. The nerves are firm and well developed.

ORGANS OF SENSE.

Eye. — The eyeballs are of large size and well developed at birth. The pupil is closed by a vascular membrane called the *membrana pupillaris*, which disappears at about the seventh month. Sometimes it remains permanently, and produces blindness. It consists of two thin membranous layers, between which the ciliary arteries are prolonged from the edge of the iris, and form arches by returning to it again, without anastomosing with those of the opposite side.

The removal of the membrane takes place by the contraction of their loops towards the edge of the pupil. The capsule of the lens is extremely vascular.

Ear. — The ear is remarkable for its early developement ; the labyrinth and ossicula auditûs are ossified at an early period, and the latter are completely formed before birth. The only parts remaining incomplete are the mastoid cells, and the meatus auditorius. The membrana tympani in the fœtal head is very oblique, occupying almost the basilar surface of the skull ; hence probably arises a deficient acuteness in the perception of sound. It is also extremely vascular.

Nose. — The sense of smell is very imperfect in the infant, as may be inferred from the small capacity of the nasal fossæ, and the non-developement of the ethmoid, sphenoid, frontal, and maxillary sinuses.

The THYROID GLAND is of large size in the fœtus, and is developed by two lateral halves, which approach and become connected at the middle line so as to form a single gland. It is doubtful whether it performs any especial function in fœtal life.

THYMUS GLAND.

The *thymus gland* * consists " of a thoracic and a cervical portion on each side. The former is situated in the anterior mediastinum, and the latter is placed in the neck just above the first bone of the sternum, and behind the sterno-hyoidei and sterno-thyroidei muscles." It extends upwards from the fourth rib as high as the thyroid gland, resting upon the pericardium, and separated from the arch of the aorta and great vessels by the thoracic fascia in the chest, and lying on each side of the trachea in the neck.

Although described usually as a single gland, it consists actually of two lateral, almost symmetrical glands, connected with each other by cellular tissue only, and having no structural communication : they may therefore be " properly called a right and left thymus gland."

Between the second and third months of embryo existence, the thymus is so small as to be only " just perceptible ;" and continues gradually increasing with the growth of the fœtus until the seventh. At the eighth month it is large ; but, during the ninth, it undergoes a sudden change, assumes a greatly increased size, and at birth weighs 240 grains. After birth it continues to enlarge until the expiration of the first year, when it ceases to grow, and gradually diminishes, until at puberty it has almost disappeared.

The thymus is a conglomerate gland, being composed of lobules disposed in a spiral form around a central cavity. The lobules are held together by a firm cellular tissue (" reticulated"), and the entire gland is enclosed in a coarse cellular capsule.

The *lobules* are very numerous, and vary in size from that of the head of a pin to a moderate-sized pea. Each lobule contains in its interior a small cavity, or " *secretory cell*," and several of these cells open into a small " *pouch*" which is situated at their base, and leads to the central cavity, the " *reservoir of the thymus*."

The *reservoir* is lined in its interior by a vascular mucous membrane, which is raised into ridges by a layer of ligamentous bands situated beneath it. The ligamentous bands proceed in various directions, and encircle the open mouths (*pores*) of the secretory cells and pouches. This ligamentous layer serves to keep the lobules together, and prevent the injurious distension of the cavity.

---

* In the description of this gland I have adhered closely to the history of it given by our great authority on this subject, Sir Astley Cooper, in his beautiful monograph " On the Anatomy of the Thymus Gland," 1832.

Fig. 149.*
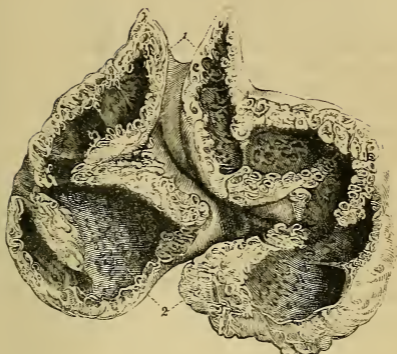

When either gland is carefully unravelled by removing the cellular capsule and vessels, and dissecting away the reticulated cellular tissue, which retains the lobules in contact, the reservoir, from being folded in a serpentine manner upon itself, admits of being drawn out into a lengthened tubular *cord*, † around which the lobules are clustered in a spiral manner, and resemble knots upon a cord, or a string of beads.

The reservoir, pouches, and cells, contain a white fluid " like chyle," or " like cream, but with a small admixture of red globules."

---

* A section of the thymus gland at the eighth month, showing its anatomy. This figure, and the succeeding, were drawn from two of Sir Astley Cooper's beautiful preparations, with the kind permission of their possessor. 1. The cervical portions of the gland ; the independence of the two lateral glands is well marked. 2. Secretory cells seen upon the cut surface of the section ; these are observed in all parts of the section. 3, 3. The pores or openings of the secretory cells and pouches; they are seen covering the whole internal surface of the great central cavity or reservoir. The continuity of the reservoir in the lower or thoracic portion of the gland, with the cervical portion is seen in the figure.

† See the beautiful plates in Sir Astley Cooper's work.

In an examination of the thymic fluid which I lately made, with a Powell microscope magnifying 500 times linear measure, I observed that the corpuscules were very numerous, smaller than the blood corpuscules, globular and oval in form, irregular in outline, variable in size, and provided with a small central nucleus.

In the human fœtus this fluid has been found by Sir Astley in too small proportion to be submitted to chemical analysis. But the thymic fluid of the fœtal calf, which exists in great abundance, gave the following analytical † results : — one hundred parts of the fluid contained sixteen parts of solid matter, which consisted of,

Incipient fibrine,
Albumen,
Mucus, and muco-extractive matter,
Muriate and phosphate of potass,
Phosphate of soda,
Phosphoric acid, a trace.

The *arteries* of the thymus gland are derived from the internal mammary, and from the superior and inferior thyroid.

The *veins* terminate in the left vena innominata, and some small branches in the thyroid veins.

The *nerves* are very minute, and are derived chiefly through the internal mammary plexus, from the superior thoracic ganglion of the sympathetic. Sir Astley Cooper has also seen a

Fig. 150.*

---
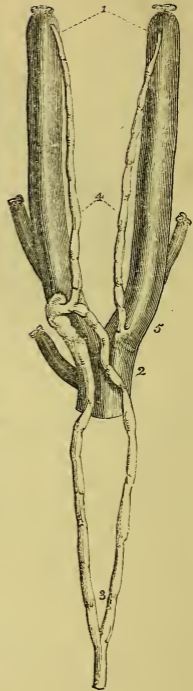

* The course and termination of the "absorbent ducts" of the thymus of the calf; from one of Sir Astley Cooper's preparations. 1. The two internal jugular veins. 2. The superior vena cava. 3. The thoracic duct, dividing into two branches, which re-unite previously to their termination in the root of the left jugular vein. 4. The two thymic ducts ; that on the left side opens into the thoracic duct, and that on the right into the root of the right jugular vein.

† This analysis was conducted by Dr. Dowler of Richmond.

branch from the junction of the pneumogastric and sympathetic pass to the side of the gland.

The *lymphatics* terminate in the general union of the lymphatic vessels at the junction of the internal jugular and subclavian veins. Sir Astley Cooper has injected them only once in the human fœtus, but in the calf he finds two large lymphatic ducts, which commence in the upper extremities of the glands, and pass downwards, to terminate at the junction of the jugular and subclavian vein at each side. These vessels he considers the " *absorbent ducts* of the glands ; ' *thymic ducts* ;' they are the carriers of the fluid from the thymus into the veins."

Sir Astley Cooper concludes his anatomical description of this gland with the following interesting physiological observation :—

" As the thymus secretes all the parts of the blood, viz. albumen, fibrine, and particles, is it not probable that the gland is designed to prepare a fluid well fitted for the fœtal growth and nourishment from the blood of the mother, before the birth of the fœtus, and, consequently, before chyle is formed from food ?—and this process continues for a short time after birth, the quantity of fluid secreted from the thymus gradually declining as that of chylification becomes perfectly established."

FŒTAL LUNGS.

The *lungs*, previously to the act of inspiration, are dense and solid in structure, and of a deep red colour ; their specific gravity is greater than water, in which they sink to the bottom, whereas lung which has respired will float upon that fluid. The specific gravity is, however, no test of the real weight of the lung ; the respired lung being actually heavier than the fœtal. Thus the weight of the fœtal lung, at about the middle period of uterine life, is to the weight of the body as 1 to 60.[*] But, after respiration, the relative weight of the lung to the entire body is as 1 to 30.

FŒTAL HEART.

The *heart* of the fœtus is large in proportion to the size of the body; it is also developed very early, representing at first a simple vessel, and undergoing various degrees of complication until it arrives at the compound character which it presents after birth.   The two ventricles form, at one period, a single cavity, which is afterwards divided into two by the septum ventriculorum.   The two auricles communicate up

---

[*] Cruveilheir, Anatomie Descriptive, vol. ii. p. 621.

to the moment of birth, the septum being incomplete, and leaving a large opening between them, the *foramen ovale* (foramen of Botal*).

The *ductus arteriosus* is another peculiarity of the fœtus connected with the heart; it is a communication between the pulmonary artery and the aorta. It degenerates into a fibrous cord after birth, from the double cause of a diversion in the current of the blood towards the lungs, and from the pressure of the left bronchus, caused by its distension with air.

VISCERA OF THE ABDOMEN.

At an early period of uterine life, and sometimes at the period of birth, as I have twice observed in the imperfectly developed fœtus, two minute fibrous threads may be seen, passing from the umbilicus to the mesentery. These are the remains of the omphalo-mesenteric vessels.

The *omphalo-mesenteric* are the first developed vessels of the germ: they ramify upon the vesicula umbilicalis, or yolk-bag, and supply the newly formed alimentary canal of the embryo. From them, as from a centre, the general circulating system is produced. After the establishment of the placental circulation, they cease to carry blood, and dwindle to the size of mere threads, which may be easily demonstrated in the early periods of uterine life; but are completely removed, except under peculiar circumstances, at a later period.

The *appendix vermiformis cæci* is long and of large size, and is continued directly from the central part of the cul-de-sac of the cæcum, of which it appears to be a constricted continuation. This is the character of the appendix cæci in the higher quadrumana.

The large intestines are filled with a dark green viscous secretion, called *meconium* (μήκων, poppy), from its resemblance to the inspissated juice of the poppy.

FŒTAL LIVER.

The *liver* is the first formed organ in the embryo. It is developed from the alimentary canal, and, at about the third week, fills the whole abdomen, and is one half the weight of the entire embryo. At the fourth month the liver is of immense size in proportion to the bulk of the fœtus. At birth it is of very large size, and occupies the whole upper part of the abdomen. The left lobe is as large as the right, and the falciform ligament corresponds with the middle line of the body.

---

* Leonard Botal, of Piedmont, was the first of the moderns who gave an account of this opening, in a work published in 1565. His description is very imperfect. The foramen was well known to Galen.

The liver diminishes rapidly after birth, probably from the obliteration of the umbilical vein.

KIDNEYS AND SUPRA-RENAL CAPSULES.

The *kidneys* present a lobulated appearance in the fœtus, which is the permanent type amongst some animals, as in the bear, the otter, and cetacea.

The *supra-renal capsules* are organs which appear, from their early and considerable developement, to belong especially to the economy of the fœtus. They are distinctly formed at the second month of embryo life, and are greater in size and weight than the kidneys. At the fourth month they are equalled in bulk by the kidneys, and at birth they are about one-third less than those organs.

VISCERA OF THE PELVIS.

The *bladder* in the fœtus is long and conical, and is situated altogether above the upper border of the pubis, which is as yet small and undeveloped. It is, indeed, an abdominal viscus, and is connected superiorly with a fibrous cord, called the *urachus*, of which it appears an expansion.

The *urachus* is continued upwards to the umbilicus, and becomes connected with the umbilical cord. In animals it is a pervious duct, and is continuous with one of the membranes of the embryo—the *allantois*. It has been found pervious in the human fœtus, and the urine has been passed through the umbilicus. Calculous concretions have also been found in its course.

The *uterus*, in the early periods of embryo existence, appears to be bifid, from the large size of the Fallopian tubes, and the small developement of the body of the organ. At the end of the fourth month, the body assumes a larger bulk, and the bifid appearance is lost. The cervix uteri in the fœtus is larger than the body of the organ.

The *ovaries* are situated, like the testicles, in the lumbar region, near to the kidneys, and descend from thence gradually into the pelvis.

TESTES.

The *testicles* in the embryo are situated in the lumbar regions, immediately below the kidneys. The spermatic canal, at this period, is occupied by a cellular cord of considerable thickness, called the *gubernaculum testis*. The cells of this structure appear to be filled with a gelatinous fluid; and its use would seem to be to keep the spermatic canal properly dilated, and to direct and precede the testicle in its course downwards. The upper extremity of the gubernaculum is attached to the posterior border of the testicle, and its lower end is connected with the cellular interior of the scrotum.

The *descent of the testicle* is very gradual and progressive. Between the fifth and sixth month it has reached the lower part of the psoas muscle, and during the seventh it makes its way through the spermatic canal, and is drawn onwards by the gubernaculum.

While situated in the lumbar region it is behind the peritoneum, and is covered on its anterior surface and sides by that membrane, which constitutes its proper serous covering, the *tunica vaginalis propria*. As it descends into the scrotum it carries with it its investing peritoneum, and thus forms a pouch of serous membrane, which communicates with the cavity of the peritoneum. This pouch being constricted by the spermatic canal, becomes gradually closed from above downwards, until it leaves only a small bag which surrounds the testicle, and forms the *tunica vaginalis reflexa.*

APPENDIX.

MUSCLES OF THE LEG.

Fibular Region.*

Peroneus longus,
Peroneus brevis.

Dissection.—These muscles are exposed by continuing the dissection of the anterior tibial region outwards beyond the fibula, to the border of the posterior tibial region.

The *peroneus longus* (περόνη, fibula, extensor tarsi fibularis longior) muscle *arises* from the upper third of the outer side of the fibula, and terminates in a long tendon, which passes behind the external malleolus, and obliquely across the sole of the foot, through the groove in the cuboid bone, to be *inserted* into the base of the metatarsal bone of the great toe. The upper part of its origin is pierced by the peroneal nerve; its tendon is thickened where it glides behind the external malleolus, and a sesamoid bone is frequently developed in that part which plays upon the cuboid bone.

The *peroneus brevis* (extensor tarsi fibularis brevior) lies beneath the peroneus longus; it *arises* from the lower two-thirds of the fibula, and terminates in a tendon which passes behind the external malleolus, and through a groove in the os calcis, to be *inserted* into the base of the metatarsal bone of the little toe.

Actions.—The peronei muscles are extensors of the foot, conjointly with the tibialis posticus. They antagonise the tibialis anticus and peroneus tertius, which are flexors of the foot. The whole of these muscles acting together, tend to maintain the flatness of the foot, so necessary to security in walking.

---

* The muscles of this region follow the deep posterior tibial group, and precede those of the foot at page 214.

INDEX.

THE END.